Editor R.H. Sills

Practical Algorithms in Pediatric **Hematology and** Oncology

> Practical Algorithms in Pediatrics Series Editor: **Z. Hochberg**



Practical Algorithms in Pediatric Hematology and Oncology

Editor Richard H. Sills, Albany, N.Y.

51 graphs, 2 tables, 2003



Basel · Freiburg · Paris · London · New York · Bangalore · Bangkok · Singapore · Tokyo · Sydney

Contents

- 1 Contributors
- 2 Preface Z. Hochberg
- 3 Introduction R.H. Sills

Red Cell Disorders

- 4 Initial evaluation of anemia R.H. Sills; A. Deters
- 6 Microcytic anemia R.H. Sills; A. Deters
- 8 Normocytic anemia R.H. Sills; A. Deters
- 10 Macrocytic anemia R.H. Sills; A. Deters
- 12 Pancytopenia R.H. Sills; A. Deters
- 14 Anemia in the neonate R.H. Sills; A. Deters
- 16 Neonatal anemia due to impaired RBC production R.H. Sills; A. Deters
- 18 Hemolytic anemia A. Deters; A.E. Kulozik
- 20 Hemoglobinuria A. Deters; A.E. Kulozik
- 22 Presumed iron deficiency anemia which fails to respond to oral iron R.H. Sills; A. Deters
- 24 Thalassemia A.E. Kulozik; A. Deters

- 26 Newborn screening for hemoglobinopathies M.M. Heeney; R.E. Ware
- 28 Sickle cell anemia with fever A.S. Al-Seraihy; R.E. Ware
- 30 Management of painful vaso-occlusive episodes in sickle cell disease M.M. Heeney; R.E. Ware
- 32 Evaluation and management of anemia in sickle cell disease A.S. Al-Seraihy; R.E. Ware
- 34 Polycythemia (erythrocytosis) A.E. Kulozik; A. Deters
- **36** Red cell transfusion C. Lawlor; N.L.C. Luban; J.C. Porter; R.H. Sills

White Cell Disorders

- 38 Leukocytosis L.A. Boxer
- 40 Eosinophilia L.A. Boxer
- 42 Neutropenia L.A. Boxer
- 44 The child with recurrent infection: leukocyte dysfunction L.A. Boxer

Reticuloendothelial Disorders

- 46 Lymphadenopathy
 1. Generalized lymphadenopathy
 P. Ancliff; I. Hann
- 48 Lymphadenopathy
 2. Localized adenopathy
 P. Ancliff; I. Hann
- 50 Splenomegaly P. Ancliff; I. Hann

Coagulation Disorders

- 52 Evaluation of a child with bleeding or abnormal coagulation screening tests P. de Alarcon; M.J. Manco-Johnson
- 54 Evaluation of a child with thrombocytopenia
 M. Cris Johnson; P. de Alarcon
- 56 Thrombocytopenia in the well neonate P. Waldron; P. de Alarcon
- 58 Thrombocytopenia in the ill neonate P. Waldron; P. de Alarcon
- 60 Platelet dysfunction K. Dunsmore; P. de Alarcon
- 62 Thrombocytosis M. Cris Johnson; P. de Alarcon
- 64 Treatment of bleeding in children with hemophilia M.A. Leary; R.H. Sills; M.J. Manco-Johnson

- Evaluation of a child with hemophilia who fails infusion therapy M.J. Manco-Johnson
- 68 Consumptive coagulopathy A. Deters; A.E. Kulozik
- **70** Thrombophilia evaluation in a newborn infant with thrombosis M.J. Manco-Johnson
- 72 Thrombophilia evaluation in a child with thrombosis M.J. Manco-Johnson

Malignant Disorders

- 74 Assessment of a child with suspected leukemia P. Ancliff; I. Hann
- **76** Assessment of a mediastinal mass M. Weyl Ben Arush; J.M. Pearce
- **78** Assessment of an abdominal mass M. Weyl Ben Arush; J.M. Pearce

- 80 Assessment of a pelvic mass M. Weyl Ben Arush; J.M. Pearce
- 82 Assessment of a soft tissue mass M. Weyl Ben Arush; J.M. Pearce
- 84 Assessment of bone lesions M. Weyl Ben Arush; J.M. Pearce
- 86 Initial management of a child with a newly diagnosed brain tumor S. Bailey
- 88 Supratentorial brain tumors S. Bailey
- **90** Brain tumors of the posterior fossa, brain stem and visual pathway S.Bailey
- 92 Initial management of a child with a tumor involving or near the spinal cord S. Bailey
- 94 Recognition and management of tumor lysis syndrome S. Bailey; R. Skinner

- **96** Recognition and management of superior vena cava syndrome S.R. Rheingold; A.T. Meadows
- 98 Febrile neutropenia P. Ancliff; I. Hann
- 100 Management of biopsy tissue in children with possible malignancies B.R. Pawel; P. Russo
- 102 Diagnosis and management of pulmonary infiltrates during chemotherapy P. Langmuir; A.T. Meadows
- 104 Monitoring for late effects in children with malignancies A.T. Meadows; W. Hobbie
- 106 Useful normal laboratory values R.H. Sills
- 108 Index of Signs and Symptoms
- 113 Abbreviations

Library of Congress Cataloging-in-Publication Data Practical algorithms in pediatric hematology and oncology / editor, Richard H. Sills. p. : cm.

Includes bibliographical references and index. ISBN 3-8055-7432-0 (spiral bound: alk. paper) 1. Pediatric hematology. 2. Cancer in children. I. Sills, Richard H., 1948-[DNLM: 1. Hematologic Diseases – diagnosis – Child. 2. Neoplasms – diagnosis – Child. 3. Decision Trees. 4. Diagnosis, Differential. WS 300 P8947 2003] RJ411.P73 2003 618.92'15-dc21 2002043379 Drug Dosage. The authors and the publisher have exerted every effort to ensure that drug selection and dosage set forth in this text are in accord with current recommendations and practice at the time of publication. However, in view of ongoing research, changes in government regulations, and the constant flow of information relating to drug therapy and drug reactions, the reader is urged to check the package insert for each drug for any change in indications and dosage and for added warnings and precautions. This is particularly important when the recommended agent is a new and/or infrequently employed drug. All rights reserved. No part of this publication may be translated into other languages, reproduced or utilized in any form or by any means, electronic or mechanical, including photocopying, recording, microcopying, or by any information storage and retrieval system, without permission in writing from the publisher.

Copyright 2003 by S. Karger AG, P.O. Box, CH–4009 Basel (Switzerland) www.karger.com Printed in Switzerland on acid-free paper by Rheinhardt Druck, Basel ISBN 3-8055-7432-0

Contributors

Pedro de Alarcon, MD

University of Virginia Health System Charlottesville, VA, USA

Amal S. Al-Seraihy, MD

Pediatric Sickle Cell Program Duke University Medical Center Durham, NC, USA

Phil Ancliff, MD

Great Ormond Street Hospital for Children NHS Trust London, UK

Simon Bailey, MD Royal Victoria Infirmary University of Newcastle upon Tyne Newcastle upon Tyne, UK

Laurence A. Boxer, MD C.S. Mott Children's Hospital University of Michigan Ann Arbor, MI, USA

Andrea Deters, MD

Charité-Virchow Medical Center Humboldt University Berlin Berlin, Germany

Kimberly Dunsmore, MD University of Virginia Health System Charlottesville, VA, USA

Ian Hann, MD Great Ormond Street Hospital for Children NHS Trust London, UK

Matthew M. Heeney, MD Pediatric Sickle Cell Program Duke University Medical Center Durham, NC, USA

Wendy Hobbie, PNP Children's Hospital University of Pennsylvania School of Medicine Philadelphia, PA, USA

M. Cris Johnson, MD University of Virginia Health System Charlottesville, VA, USA

Andreas E. Kulozik, MD, PhD

Department of Pediatric Oncology, Hematology and Immunology University of Heidelberg Heidelberg, Germany

Peter Langmuir, MD Children's Hospital University of Pennsylvania Medical School Philadelphia, PA, USA

Christopher Lawlor, MD Children's National Medical Center The George Washington University Medical Center Washington, DC, USA

Margaret A. Leary, MD Albany Medical College Albany, NY, USA

Naomi L.C. Luban, MD Children's National Medical Center The George Washington University Medical Center Washington, DC, USA

Marilyn J. Manco-Johnson, MD Mountain States Regional Hemophilia and Thrombosis Center University of Colorado Health Sciences Center and The Children's Hospital Denver, CO, USA

Anna T. Meadows, MD Children's Hospital University of Pennsylvania School of Medicine Philadelphia, PA, USA

Bruce R. Pawel, MD Children's Hospital University of Pennsylvania School of Medicine Philadelphia, PA, USA

Jennifer M. Pearce, MD Albany Medical College Albany, NY, USA

Joanne C. Porter, MD Albany Medical College Albany, NY, USA

Susan R. Rheingold, MD Children's Hospital University of Pennsylvania School of Medicine Philadelphia, PA, USA

Pierre Russo, MD Children's Hospital University of Pennsylvania School of Medicine Philadelphia, PA, USA

Richard H. Sills, MD Albany Medical College Albany, NY, USA

Rod Skinner, MD Royal Victoria Infirmary University of Newcastle upon Tyne Newcastle upon Tyne, UK

Peter Waldron, MD University of Virginia Health System Charlottesville, VA, USA

Russell E. Ware, MD, PhD Pediatric Sickle Cell Program Duke University Medical Center Durham, NC, USA

Myriam Weyl Ben Arush, MD Rambam Medical Center Haifa, Israel

Preface

The term 'algorithm' is derived from the name of the ninth century Arabic mathematician *Algawrismi*, who also gave his name to 'algebra'. His 'algorismus' indicated a step-by-step logical approach to mathematical problem solving. In reading the final product, written by some of the finest pediatric hematologist-oncologists in the world and edited by my friend Dr Richard Sills, it is obvious that the spirit of the algorismus has been utilized to its best.

Practical Algorithms in Pediatric Hematology and Oncology is intended as a pragmatic text for use at the patient's bedside. The experienced practitioner applies step-by-step logical problem solving for each patient individually. Decision trees prepared in advance have the disadvantage of unacquaintedness with the individual patient. Yet, for the physician who is less experienced with a given problem, a prepared algorithm would provide a logical, concise, and cost-effective approach prepared by a specialist who is experienced with the given problem. In the process of writing this book, I served as the lay non-specialist reader. Twenty-five years after completing my pediatric residency, I discover that Pediatric Hematology-Oncology has become a sophisticated specialty with solid scientific background of which I know so little. I would still refer my patients to a specialist with many of the diagnoses, symptoms and signs discussed here. But, with the help of this outstanding book, I would refer them after an educated initial workup, and would be better equipped to follow the specialist's management.

Ze'ev Hochberg, MD, DSc

Series Editor Practical Algorithms in Pediatrics Professor, Pediatric Endocrinology Meyer Children's Hospital Haifa, Israel

Introduction

Algorithms are practical tools to help us address diagnostic and therapeutic problems in a logical, efficient and cost-effective fashion. *Practical Algorithms in Pediatric Hematology and Oncology* uses this approach to assist the clinician caring for children with blood disorders and possible malignancies. The book is designed for the general practitioner and pediatrician who are not exposed to these problems on a daily basis as well as residents and trainees in Pediatrics and Pediatric Hematology and Oncology.

In addressing oncologic problems, our goal is to efficiently determine whether children have malignant or benign disorders, and to establish the specific diagnosis. Details of specific therapeutic regimens for malignant disorders are not addressed because they should be determined individually in consultation with a pediatric oncologist. Algorithms also address the management of complications which may occur at the time of clinical presentation, such as superior vena cava syndrome, febrile neutropenia, and tumor lysis syndrome as well as an approach to recognizing the late effects of treatment.

The algorithms addressing hematologic disorders also concentrate on diagnosis, but include issues of management of conditions such as sickle cell anemia, hemophilia and red blood cell transfusions.

The format is designed to provide as much information as possible. The diagnostic algorithms sequentially move to specific diagnoses, and when space allows, to therapy. To provide a better sense of which diagnoses are more likely, very common diagnoses causing each problem are noted in **bold** text, the usually larger number of common diagnoses in standard font and rare diagnoses in *italics*. No algorithm can contain every possible diagnosis; many rare diagnoses are not included while others may be listed in the algorithm but not the text. Cross-references to other algorithms make the book easier to use. An appendix of age-dependent normal values and a convenient list of all abbreviations used are also provided.

As with any approach that attempts to simplify complex problems, there will always be exceptions. Each algorithm must be used in the context of the individual findings of each patient under examination and in conjunction with the current published literature. The clinician must always be aware that any individual patient's presentation may be atypical enough, or confounded by concomitant disorders or complications, to render our aproaches invalid. In addition, advances in diagnosis and management can render current approaches obsolete.

We hope you will find the book helpful in managing the children under your care.

Richard H. Sills, MD

My thanks to all the students, residents, attending physicians and staff at Albany Medical College who graciously took the time to review and edit the algorithms, and to Irene and Sara for their support and love.

I dedicate this book to the memory of my father, Sidney Sills.

R.H. Sills · A. Deters

Initial evaluation of anemia

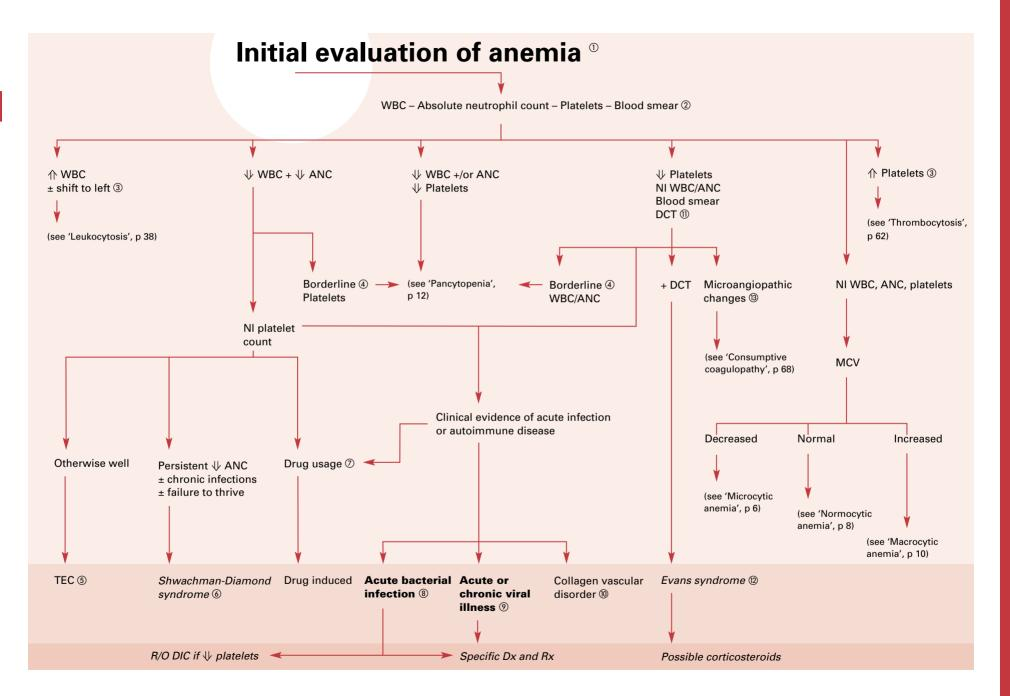

① — Outline of the initial steps when evaluating anemia in children. While some specific diagnoses are discussed here, most will be found in the seven other algorithms, which are referred to in this stepwise approach.

(2) — The wide availability of electronic cell counters provides the advantage of having the RBC indices, WBC, platelet count and usually ANC obtained automatically with the Hb. With these data, the first step in evaluating anemia is to determine whether other cell lines are also affected. Make sure that the WBC, absolute neutrophil count (ANC = % bands + % polymorphonuclear neutrophils × total WBC) and platelet count are normal. One-third of the children with newly diagnosed leukemia will have a normal total WBC, but their ANC is usually reduced. The peripheral smear should be reviewed to ensure that there are no errors with the automated counts, as they do occur. The RBC indices, particularly the MCV and RDW, can be extremely helpful in organizing the differential diagnosis.

③ — Leukocytosis and/or thrombocytosis frequently accompany anemia. Many infections and inflammatory disorders cause leukocytosis; a shift to more immature neutrophils and/or morphologic changes in neutrophils (toxic granulation, Döhle bodies and vacuolization) are often noted, particularly with infection. These same disorders frequently cause the anemia of acute infection or of chronic disease. If blasts are in the peripheral blood, leukemia is expected. Thrombocytosis is a very nonspecific finding, which in children is almost always reactive and related to infection, any inflammatory or neoplastic process, stress, hemolysis, blood loss and iron deficiency. Primary thrombocytosis due to the myeloproliferative disorder, called essential thrombocytosis or thrombocythemia, is extremely rare in children.

④ — Early in the development of pancytopenia some cell lines may fall below the normal range before others; however, if one cell line is severely affected, the others are usually approaching the lower limits of normal.

(s) — Leukopenia and neutropenia occur in at least 20% of patients with transient erythroblastopenia of childhood. The reticulocyte count is usually very low.

(a) — Shwachman-Diamond syndrome is a rare autosomal disorder characterized by metaphyseal dysplasia, exocrine pancreatic insufficiency, failure to thrive, and neutropenia. Anemia and/or thrombocytopenia may also be noted. Neutropenia and anemia are also associated with copper deficiency; this is very rare and associated with either severe malnutrition or the inadvertent deletion of copper from intravenous nutrition.

A wide variety of drugs cause anemia as well as neutropenia or thrombocytopenia.
 Cytotoxic drugs do this most commonly but others also do so on an idiosyncratic basis.
 Many of these drugs are used in acute infections already associated with anemia (such as trimethoprim/sulfamethoxazole or oxacillin), making it difficult to identify the actual cause of the anemia.

(8) — Acute bacterial infection can result in anemia with neutropenia and/or thrombocytopenia. If the patient appears septic and is thrombocytopenic, complicating DIC should be considered.

 O — Acute viral illness is the most common cause of anemia with thrombocytopenia or leukopenia. The abnormalities are more likely to be mild and are almost always transient. In more chronic infection such as HIV or EBV, the hematologic findings may persist. Consider HIV with positive risk factors, other symptoms and failure to resolve.
 Image: Image: Image: Image: State of the state of the

① — The direct Coombs test identifies immunoglobulin and/or complement on the RBC surface and usually indicates AIHA.

Image: Book of the syndrome is the combination of ITP and AIHA, although commonly only one of these disorders is apparent at any one time. It is associated with substantial morbidity and mortality.

Image: Microangiopathic changes are due to mechanical destruction and include fragmented RBCs, schistocytes, irregular spherocytes, and usually thrombocytopenia.

Selected reading

Lee M, Truman JT: Anemia, acute; in Johnston JM, Windle ML, Bergstrom SK, Gross S, Arceci RJ (eds): Pediatric Medicine, Emedicine. com, 2002 (http://www.emidicine.com)

Smith OP, Hann IM, Chessels TM, Reeves BR, Milla P: Haematologic abnormalities in Schwachman-Diamond syndrome. Br J Haematol 1996;94:279–284.

Truman JT, Lee M: Anemia, chronic; in Johnston JM, Windle ML, Bergstrom SK, Gross S, Arceci RJ (eds): Pediatric Medicine, Emedicine.com, 2002 (http://www.emidicine.com)

Walters MC, Abelson HT: Interpretation of the complete blood count. Pediatr Clin N Am 1996;43:623–637.

Welch JC, Lilleyman JS: Anaemia in children. Br J Hosp Med 1995;53:387–390.

R.H. Sills · A. Deters

Microcytic anemia

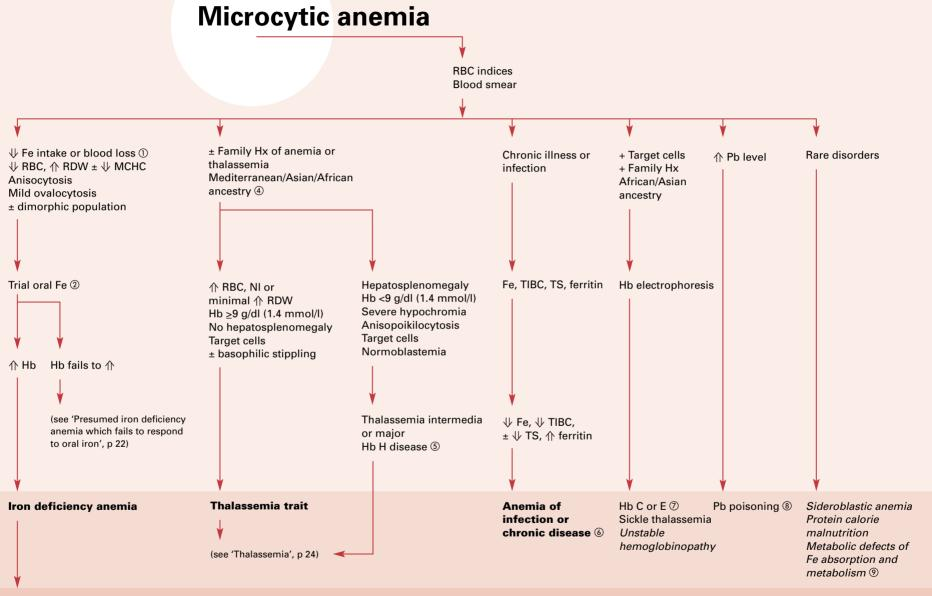

Continue Fe therapy ③

1) — Iron deficiency anemia (IDA) is most common in infants and young children with poor Fe intake (often cow's milk intake of a liter or more daily), but with malnutrition it is seen at any age. Blood loss should always be considered, but is more likely in older children and particularly in adolescent girls. An underlving bleeding disorder, such as von Willebrand disease, can cause excessive blood loss. Typical findings of IDA are \Downarrow RBC and \Uparrow RDW. Smear reveals hypochromia, microcytosis, and often ovalocytes. A dimorphic population (microcytic hypochromic cells mixed with normocytic, normochromic cells) is commonly present early in the disease or following the onset of Fe therapy.

② — The diagnosis of IDA is usually established by a successful trial of oral Fe therapy. Use ferrous sulfate in a dose of 2–3 mg/kg/day of elemental Fe (10–15 mg/kg/day of ferrous sulfate) divided t.i.d.; doses of up to 6 mg/ kg/day of elemental Fe are used for severe Fe deficiency to increase the Hb to safer levels more quickly. If there is no response in 2–3 weeks, see the algorithm for failure of IDA to respond to Fe. The etiology of the Fe deficiency is usually apparent and measurements of serum Fe (ψ), TIBC (\uparrow), TS (ψ), and ferritin (ψ) are not usually necessary.

③ — Fe treatment is usually continued for at least 3–4 months to correct the anemia and rebuild Fe stores. Changes in diet (particularly a decrease in cow's milk intake) and management of blood loss, when appropriate, are necessary to prevent recurrence.

(4) — Mediterranean, Asian or African ancestry is not universal, but is usually present. The Mentzer index (MCV/RBC) may be helpful to differentiate thalassemia minor. In IDA the index is generally >13, whereas in thalassemia trait it is usually <13. (s) — Hepatosplenomegaly, more severe anemia (typically Hb <9.0 g/dl, 1.4 mmol/l) and more severe hypochromia are consistent with β -thalassemia major or β -thalassemia intermedia, but are not expected in either α or β -thalassemia trait. Hb levels can be as high as 10.0 g/dl (1.51 mmol/l) in Hb H disease. Normoblastemia, the presence of nucleated erythrocytes in peripheral blood, is prominent in severe forms of β -thalassemia. However, small numbers of normoblasts may be seen in severe anemia of any etiology.

(ⓒ — The anemia of chronic disease can be associated with any severe infection or inflammatory disorder. It is usually normocytic, but microcytosis occurs in 20–30% of patients. Anemia is usually fairly mild with Hb levels 2–3 g/dl (0.31–0.47 mmol/l) below expected normals for age. The combinations of a low serum iron and TIBC, with an elevated ferritin, are typical and help to differentiate it from IDA.

 \bigcirc — Homozygous hemoglobin C or E disease, E-thalassemia and sickle thalassemia are associated with \Downarrow MCV and prominent numbers of target erythrocytes. These are also seen in E trait, but without anemia. Rare unstable hemoglobins may be associated with microcytic anemia and the Hb electrophoresis may be normal; they are suspected with hemolysis of unidentified etiology. Hb stability studies can establish this diagnosis.

(3) — Microcytic anemia in Pb poisoning is more often due to concomitant IDA and not the Pb poisoning itself; anemia is a late sign of Pb poisoning. Basophilic stippling is often but not consistently present. ⑦ — There are several rare etiologies of microcytosis. The hereditary sideroblastic anemias are a rare heterogenous group of disorders characterized by anemia, reticulocytopenia and abnormal patterns of iron deposition in marrow erythroblasts. Protein calorie malnutrition usually causes normocytic/normochromic anemia but it can cause microcytosis without IDA. There are a number of metabolic defects of Fe absorption and metabolism, but they are very rare.

Selected reading

Chui DH, Wage JS: Hydrops fetalis caused by alpha thalassemia: An emerging health care problem. Blood 1998;91:2213–2222.

Clark M, Royal J, Seeler R: Interaction of iron deficiency and lead and the hematologic findings in children with severe lead poisoning. Pediatrics 1988;81:247–254.

Glader BE, Look KA: Hematologic disorders in children from Southeast Asia. Pediatr Clin N Am 1996;43:665–681.

Kwiatkowski JL, West TB, Heidary N, Smith-Whitely K: Severe iron deficiency in young children. J Pediatr 1999;135:514–516.

Schwartz J, Landrigan PJ, Baker EL, et al: Lead-induced anemia: Dose-response relationships and evidence for a threshold. Am J Publ Hlth 1990;80;165–168. 8

R.H. Sills · A. Deters

Normocytic anemia

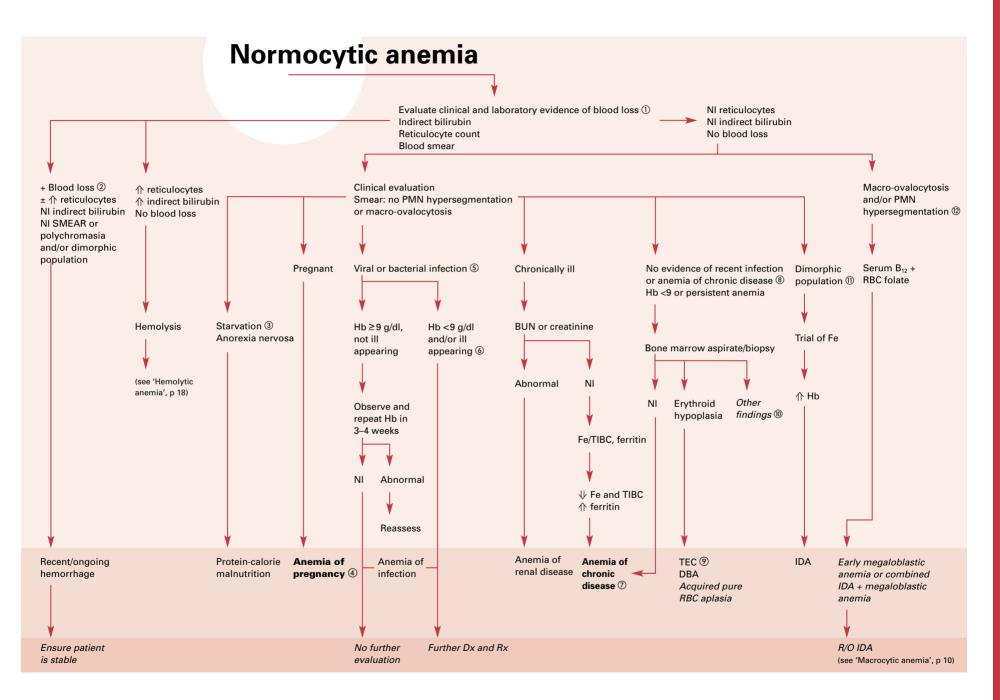

① — Acute blood loss is usually obvious and most often due to epistaxis, hematemesis, hematochezia, hematuria, menorrhagia and trauma. Chronic Gl blood loss may be occult and melena may not be recognized as significant; stools should be examined for occult blood. Consider blood sampling and postoperative losses. Typically, pallor is noted without icterus.

② — The reticulocytosis in response to hemorrhage is usually delayed 3–7 days after the onset of bleeding. Intercurrent infection or illness may also inhibit the reticulocyte response. Bilirubin should be normal (except in neonates with enclosed hemorrhage in whom it may be ↑). Smear usually reveals polychromasia from the reticulocytosis, and a dimorphic population in early or partially treated iron deficiency anemia.

③ — Severe protein-calorie malnutrition is associated with normocytic anemia; 1/3 of patients with anorexia nervosa have normocytic anemia.

④ — Hb levels fall to as low as 10 g/dl (1.55 mmol/l) normally in pregnancy because of hemodilution. Lower values require investigation. Fluid overload in the absence of pregnancy can cause dilutional anemia, but this is usually clinically evident.

(5) — The most common cause of anemia in children is viral and, less often, bacterial infection. If the anemia is mild (e.g. Hb \ge 9.0 g/dl, 1.4 mmol/l) and the child is not very ill, observe the child and repeat the Hb in 2–4 weeks. It will then usually be normal and no further investigation will be necessary; if the anemia persists then reassessment should be undertaken to ensure a more serious diagnosis if not being missed. During active inflammation, the fall in Hb has been estimated at 13% per week. (3) — Infections such as bacterial septicemia (staphylococcal, streptococcal, pneumococcal), *Bartonella, Clostridia,* malaria, and HIV are often associated with severe normocytic anemia

⑦ — The anemia of chronic disease is common. Hemoglobin is usually 7–11 g/dl (1.09–1.7 mmol/l) and the MCV is normal in most patients. Endocrinologic disorders such as hypothyroidism can also cause anemia.

(B) — If the anemia is mild (Hb 9–11, 1.4– 1.7 mmol/l) it may be reasonable to observe the child since it might be due to an unrecognized viral illness. If the anemia is more severe or there are concerning clinical signs, a bone marrow aspirate and biopsy should be done. A concerning laboratory finding is myelophthisic anemia (leukoerythroblastosis) which usually results from bone marrow invasion; it presents with erythroblasts and immature WBCs, teardrop-shaped RBCs and giant platelets in peripheral blood.

(9) — TEC is the most common cause of pure RBC aplasia in children. Other acquired etiologies are rare and usually occur in young adults and most have no recognized underlying disorder. Drug-induced RBC aplasia occurs with carbamazepine, phenytoin and valproate and usually resolves following discontinuation of the drug. Diamond-Blackfan anemia (DBA) is congenital pure RBC aplasia; although often macrocytic, it may be normocytic.

Other rare diagnoses based on marrow findings include myelodysplastic syndromes, congenital dyserthyropoietic anemias and myelofibrosis. ① — Particularly if the MCV is near the lower limit of normal, developing iron deficiency anemia should be considered. A dimorphic population of normal and hypochromic RBCs and an elevated RDW are usually evident and a trial of oral Fe is often diagnostic.

 \textcircled — Macro-ovalocytosis and PMN hypersegmentation (see 'Macrocytic anemia', p 10) may be evident before the development of macrocytosis in megaloblastic anemia. In addition, the combination of IDA with B₁₂ and/or folate deficiency may remain normocytic; macro-ovalocytosis and hypersegmentation are still expected as is a high RDW reflecting marked anisocytosis (variation in cell size). The potential irreversible neurologic damage associated with B₁₂ deficiency makes it critical to consider this diagnosis.

Selected reading

Abshire TC, Reeves JD: Anemia of inflammation in children. J Pediatr 1983;103:868.

Abshire TC: Anemia of inflammation. Pediatr Clin N Am 1996;43:623–637.

Beutler E: G6PD deficiency. Blood 1994;84:3613–3636.

Lee M, Trumann JT: Anemia acute; in *Johnston JM, Windle ML, Bergstrom SK, Gross S, Arceci RJ* (eds): Pediatric Medicine, Emedicine.com, 2002 (http://www.emedicine.com).

Sieff CA, Nisbet-Brown E, Nathan DG: Congenital bone marrow failure syndromes. Br J Haematol 2000;111:30–42.

S, Arceci RJ (eds): Pediatric Medicine, Emedicine.com, 2002 (http://www.emedince.com).

Vlachos A, Lipton JM: Bone marrow failure in children. Curr Opin Pediatr 1996;8:33–41.

R.H. Sills · A. Deters

Macrocytic anemia

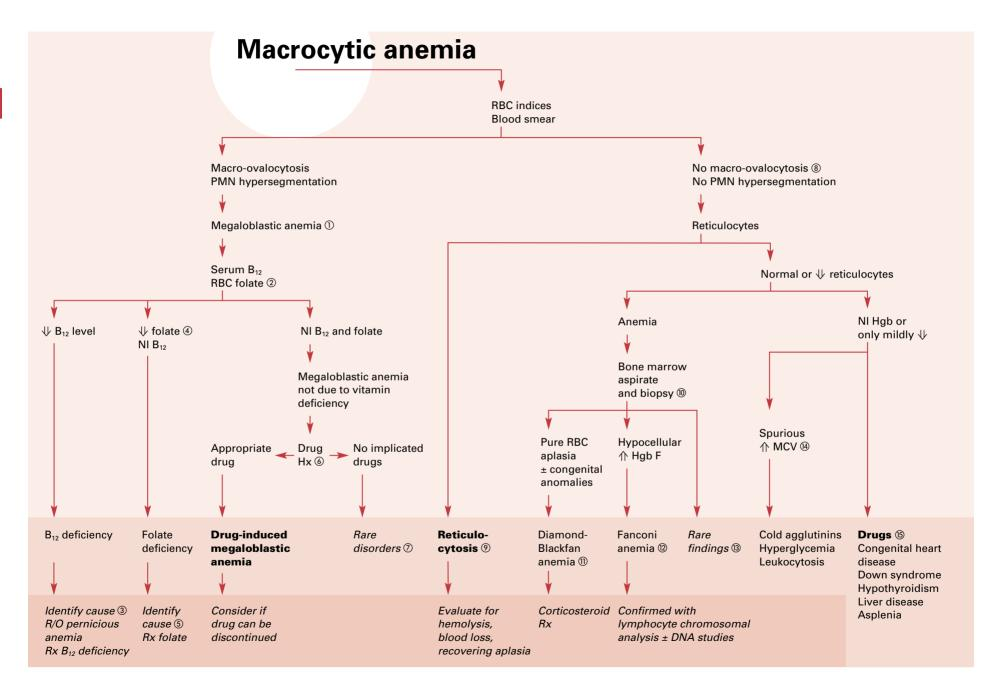

① — Megaloblastic anemia, most commonly due to B₁₂ or folate deficiency, is the result of impaired DNA synthesis. It is critical to differentiate the megaloblastic anemias from the other etiologies of macrocytosis. Hypersegmented neutrophils (≥5% of PMNs with 5 nuclear lobes and ≥ 1% with 6 lobes) are found in 98% of patients with megaloblastic hematopoiesis. The combination of macro-ovalocytosis and neutrophil hypersegmentation has a specificity of 96–98% and a positive predictive value of 94% for either folate or B₁₂ deficiency in studies in adults. In the absence of malnutrition, megaloblastic anemia is uncommon in children; no cases of folate or B₁₂ deficiency were observed in 146 American children evaluated because of macrocytosis.

O — Serum folate reflects recent intake while RBC folate reflects longer term intake and is a more reliable indicator of folate deficiency. Serum B₁₂ levels are usually diagnostic.

 $(3) - B_{12}$ deficiency is most commonly caused by pernicious anemia, but may also be due to ileal disease, malabsorption, vegan diet, and fish tapeworm. The most common etiology in infancy may be selective malabsorption of cobalamin (Imerslund-Gräsbeck disease).

(4) — It is critical to exclude B_{12} deficiency in megaloblastic patients because of its potential irreversible neurologic damage. Combined deficiency occurs, so even if folate levels are low B_{12} levels must be determined as well. Treatment of B_{12} deficiency with folate may correct the hematologic findings and the patient's improvement can mask the progression of neurologic disease. If the diagnosis is not certain, normal serum methylmalonic acid and total homocysteine levels effectively exclude B_{12} deficiency; a normal homocysteine alone suggests that it is not folate deficiency.

⑤ — Folate deficiency can be due to drugs (e.g. phenytoin, barbiturates, valproate, methotrexate, trimethoprim), malnutrition, malabsorption, diet of goat's milk, alcoholism, and increased cell turnover (hemolysis, pregnancy).

(6) — Drug-induced macrocytic anemias are the most common etiology of macrocytosis in children in industrialized nations. The pathogenesis is not always clear, but it is likely due to megaloblastic changes and/or marrow injury. The drugs most commonly involved are chemotherapeutic agents (e.g. 6-mercaptopurine and hydroxyurea), but also anticonvulsants (most often carbamazepine, valproic acid, phenytoin, phenobarbital), zidovudine, immunosuppressive agents and sulfa drugs.

⑦ — Megaloblastic anemias unrelated to vitamin deficiencies or drugs are rare and may be congenital (deficiency of transcobalamin II or intrinsic factor, other metabolic defects or congenital dyserythropoietic anemia), or acquired (myelodysplastic syndrome, alcoholism). BMA and BMB may be necessary to exclude myelodysplastic syndrome.

(8) — Even without macro-ovalocytosis and hypersegmentation, B₁₂ (particularly important given its neurologic complications) and folate levels should be obtained if an obvious etiology for the macrocytosis is not identified.

(9) — Reticulocytes are approximately 20% larger than mature RBCs so a substantially elevated reticulocyte count increases the overall MCV of an otherwise normocytic RBC population.

Image of the second second

① — Diamond-Blackfan anemia is congenital RBC aplasia, which usually presents in the first 3 months of life. Most are macrocytic especially if diagnosed after the first months of life. Associated congenital malformations are common. Most patients require long-term corticosteroid therapy. TEC is not a macrocytic process unless recovery is occurring with a reticulocytosis.

⑫ — Fanconi anemia does not usually present with isolated anemia, but the macrocytosis often precedes other hematologic changes. Congenital anomalies are typical but are absent in approximately 25% of patients. Marrow hypoplasia is usually noted, but hyperplasia with dyserythropoiesis (disordered cell development) can be seen. Hb F is 介. The most utilized diagnostic finding is enhanced chromosomal breakages in peripheral blood lymphocytes stimulated in culture. Other rare bone marrow failure syndromes, such as dyskeratosis congenita, should be considered if Fanconi anemia is excluded.

(B) — Other rare marrow disorders associated with macrocytosis include myelodysplasia, dyserythropoiesis and sideroblastic anemia. MDS is diagnosed on the basis of myelodysplastic changes in the marrow; the finding of a clonal chromosomal abnormality in a majority of patients is useful confirmation. Dyserythropoietic changes suggest the rare diagnosis of congenital dyserythropoietic anemia. Sideroblastic anemias demonstrate a ring of iron staining which surrounds the nucleus; some hereditary forms are associated with macrocytosis. () — Spurious macrocytosis is most often due to cold agglutinins which cause RBCs clumped together to be counted as a single cell; the same artifact decreases the RBC. Warming the sample normalizes the MCV. This cold agglutinin effect often occurs in the absence of hemolysis or anemia. Extreme hyperglycemia and leukocytosis occasionally cause spurious macrocytosis.

(b) — A number of disorders, most associated with no or minimal anemia, can alter RBC size. Normal neonates are often mistakenly identified as macrocytic because the normal MCV of a full-term neonate is 98–118 fl. Drugs can cause isolated macrocytosis, including those that usually cause obvious megaloblastic changes. Congenital heart disease (usually cyanotic) and, independently, Down syndrome are also associated with macrocytosis; the mechanism by which this occurs is not well understood. Excessive membrane lipids can cause macrocytosis, usually without anemia, in hypothyroidism, liver disease and after splenectomy. In these instances, the RBCs have a larger surface area causing them to spread more widely on blood smears, but this may not be associated with an actual increase in measured volume (MCV).

Selected reading

Bessman JD, Banks D: Spurious macrocytosis: A common clue to erythrocyte cold agglutinins. Am J Clin Pathol 1980;74:797–800.

Holt JT, DeWandler MJ, Arvan DA: Spurious elevation of the electronically determined mean corpuscular volume and hematocrit caused by hyperglycemia. Am J Clin Pathol 1982;77:561–567.

Lindenbaum J: Status of laboratory testing in the diagnosis of megaloblastic anemia. Blood 1983;61: 624–627.

McPhedran P, et al: Interpretation of electronically determined macrocytosis. Ann Intern Med 1973;78: 677–783.

Pappo AS, Fields BW, Buchanan GR: Etiology of red blood cell macrocytosis during childhood: Impact of new diseases and therapies. Pediatrics 1992;89:1063–1070.

Rasmussen SA, Fernhoff PM, Scanlon KS: Vitamin B₁₂ deficiency in children and adolescents. J Pediatr 2001;138:10–17.

R.H. Sills · A. Deters

Pancytopenia

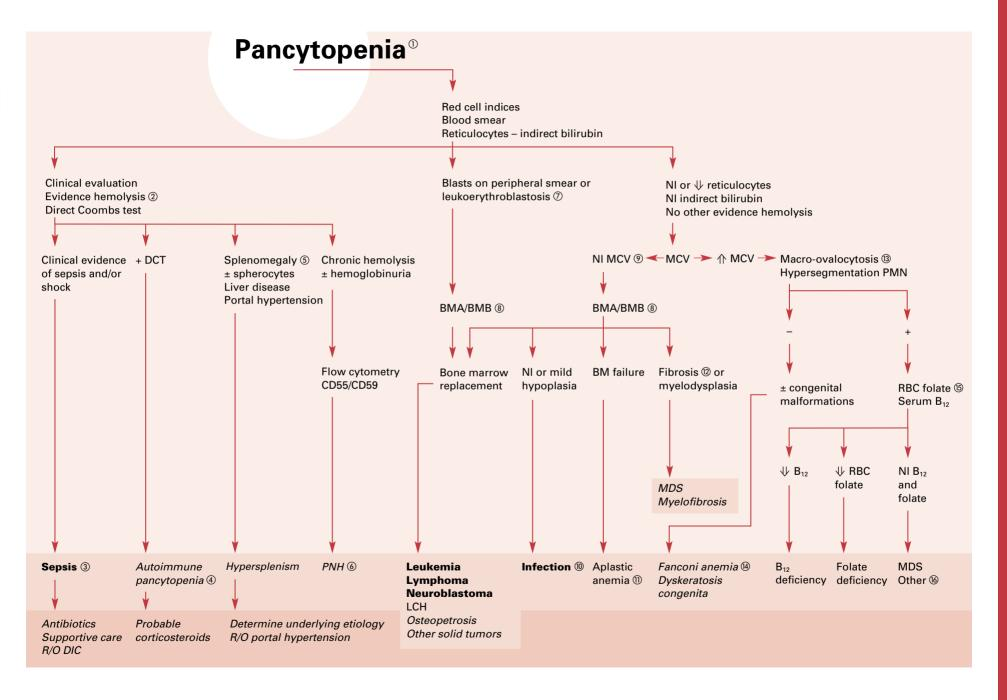

① — Pancytopenia consists of leukopenia, anemia and thrombocytopenia; if the WBC is normal, but the absolute neutrophil count is decreased (neutropenia), the patient should still be considered pancytopenic. More than 1/3 of the children with acute lymphoblastic anemia have a normal WBC, but most are neutropenic.

② — Evidence for hemolysis: indirect hyperbilirubinemia, reticulocytosis, abnormal smear (e.g., anisocytosis, RBC fragmentation, spherocytosis, elliptocytosis), ↑ RDW (reflecting the variation in cell size with ↑ numbers of larger reticulocytes and overall variation in cell size), ↓ haptoglobulin, hemoglobinuria (if the hemolysis is intravascular), and ↑ LDH (also ↑ in many malignancies).

③ — Sepsis can cause pancytopenia due to both diminished production and/or increased destruction. DIC should be considered in critically ill children.

④ — Concomitant AIHA, ITP and autoimmune neutropenia occurs occasionally and the direct Coombs test is almost always positive. It may occur in isolation or in association with collagen vascular disorders, particularly SLE.

(5) — Hypersplenism can result in mild-to-moderate (but rarely severe) pancytopenia from a combination of splenic sequestration and hemolytic anemia. Splenomegaly is usually prominent and its etiology is evident. Chronic liver disease and/or portal hypertension should be considered. Disorders such as cavernous transformation of the portal vein may present with only pancytopenia and/or splenomegaly.

(a) — Paroxysmal nocturnal hemoglobinuria is a rare acquired clonal disorder which typically presents with chronic hemolytic anemia. It can also cause varying degrees of marrow aplasia so it should be considered in the child with pancytopenia and a reticulocytosis. The traditional screening tests (sucrose hemolysis test and Ham test) should be replaced by specific flow cytometric analysis for deficient CD55 or CD59.

⑦— Blasts in peripheral blood are consistent with leukemia. Leukoerythroblastosis (myelophthisic anemia) is less common in children and usually results from bone marrow invasion. Anemia may be accompanied by several findings in peripheral blood, including erythroblasts (nucleated erythrocytes), more immature neutrophils, teardrop-shaped RBCs, and giant platelets. This is usually due to malignant replacement but is also caused by benign conditions such as osteopetrosis, storage disease, infection, myeloproliferative disorders, severe hemolytic disease, thalassemia major and hypoxia. Bone marrow examination should be performed.

(8) — When examining the bone marrow, an aspirate is always done; in addition to more routine morphologic studies, including special stains, samples for chromosomal and flow cytometric analysis should be obtained. Unless a diagnosis of leukemia is strongly suspected, a bone marrow biopsy should also be done to provide information concerning cellularity, myelofibrosis, infiltrative processes and storage diseases.

(9) — Bone marrow examination should be strongly considered in these children. If the pancytopenia is mild and consistent with a transient infection, marrow examination can be deferred.

(1) — Many viral and bacterial illnesses cause pancytopenia, but the marrow is rarely aplastic and recovery usually coincides with resolution of the infection. Examples include EBV, CMV, HIV, brucellosis, tuberculosis, Q fever, and Legionaires disease.

① — Aplastic anemia is idiopathic in approximately 3/4 of patients. Most others are drug- (chloramphenicol, gold compounds and non-steroidal anti-inflammatory agents most clearly implicated) or toxin-induced (most often benzene), related to infection (most often hepatitis not usually associated with a specific type), constitutional (Fanconi anemia, Shwachman-Diamond syndrome), and, very rarely, PNH.

Image of the second second

(③ — Pancytopenia is common in children with megaloblastic anemia. The simplest initial screen for megaloblastic anemia in the macrocytic patient is to review the peripheral smear. Hypersegmented neutrophils (≥5% of PMNs with 5 lobes and ≥1% with 6 lobes) are found in 98% of patients with megaloblastic anemias. The combination of macro-ovalocytosis and hypersegmentation has a specificity of 96–98% and the positive predictive value for either folate or B₁₂ deficiency is ~94% in adult studies.

() — Fanconi anemia is an autosomal-recessive disorder in which aplastic anemia develops later in the first decade. The MCV is often >100 fl even before anemia develops. Most patients have dysmorphic features which are present at birth. The hypersensitivity of chromosomes to diepoxybutane (DEB) establishes the diagnosis. Other rarer congenital aplastic anemias may be macrocytic, including dyskeratosis congenita.

 $(5 - Serum B_{12}$ levels are generally reliable but assays of RBC folate are more accurate than serum levels.

Selected reading

Alter BP, Young NS: The bone marrow failure syndromes; in Nathan DG, Orkin SH (eds): Hematology of Infancy and Childhood, ed 5. Philadelphia, Saunders, 1998, p 239.

Altschuler S (ed): Pediatric Medicine, Emedicine, 2002 (available at http://www.emedicine.com) has several chapters on anemia useful as references.

Schwartz CL, Cohen HT: Preleukemic syndromes and other syndromes predisposing to leukemia. Pediatr Clin North Am 1988;35:653–871.

R.H. Sills · A. Deters

Anemia in the neonate

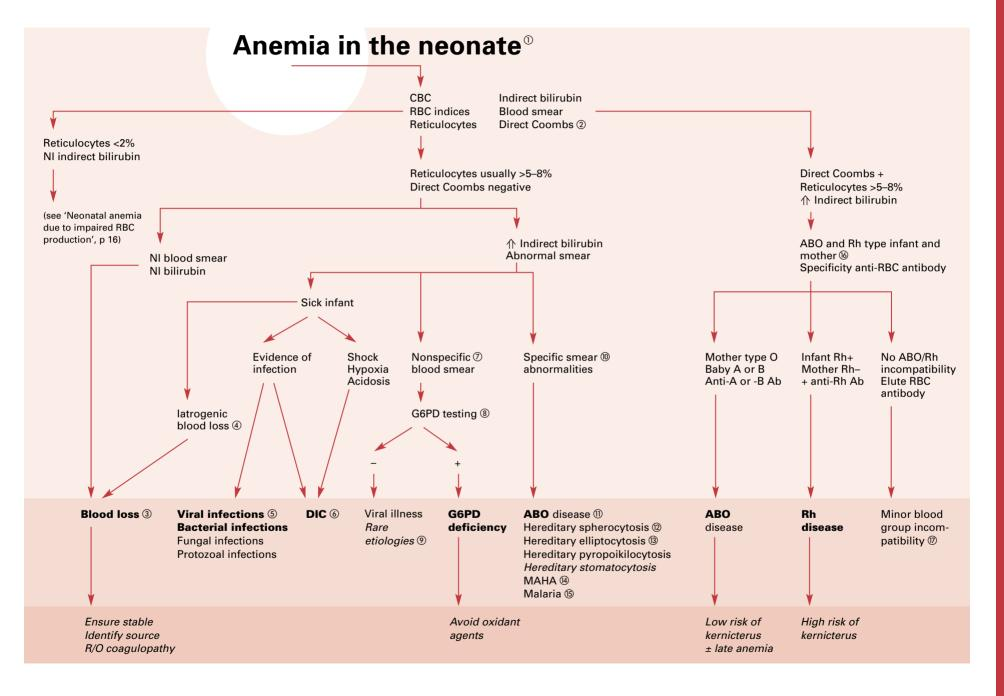

① — Neonatal pallor is a sign of asphyxia, shock, hypothermia and hypoglycemia as well as anemia. Pallor is usually apparent when the Hb is <7-8 g/dl (1.09–1.24 mmol/l). Neonatal anemia requires immediate investigation. Anemia at birth is usually due to hemorrhage or severe alloimmunization. Anemia manifesting in the first 2 days of life is often due to internal or external hemorrhage, while anemia after the first 48 h is usually hemolytic and associated with jaundice. When assessing whether a neonate is anemic, consider that capillary samples can average 3.5 g/dl (0.54 mmol/l) higher than venous samples. Hb also varies with age and with gestational age.

(2) — Reticulocyte counts vary from 3 to 7% of RBCs in the first 2 days of life, decreasing to 0–1% by 7 days. Most neonates with hemolysis have reticulocyte counts of 5–8% or higher. In the first few days of life, nucleated erythrocytes are normally seen in peripheral blood as are small numbers of spherocytes. As an indicator of hemolysis, indirect hyperbilirubinemia is limited by the frequency of hyperbilirubinemia in infants without hemolysis; however, hemolytic anemia in the neonate is almost always associated with a bilirubin level >10–12 mg/dl (171–180 μ mol/l).

③ — Anemia unaccompanied by jaundice is usually due to hemorrhage in the first 24-72 hours of life. Ensure that the infant is not dangerously hypovolemic and that blood loss is not continuing. With acute blood loss, the Hb may not fall immediately, the MCV will be normal and a reticulocytosis is usually delayed for 3-7 days. Obstetrical complications cause anemia in approximately 1% of newborns; common etiologies include abruptio placentae, placenta previa, twintwin transfusion, ruptured cord, emergency Caesarian section, cephalohematomas, and feto-maternal hemorrhage. The latter is very common and is most easily diagnosed using a Kleihauer-Betke test to identify fetal cells in maternal blood. Common etiologies of serious internal hemorrhage include intracranial or subgaleal, intra-abdominal (particularly hepatic or splenic rupture or hematomas), and pulmonary hemorrhage. latrogenic blood loss (phlebotomy, accidents with catheters) should be considered. The Apt test differentiates neonatal gastrointestinal hemorrhage from swallowed maternal blood. Bleeding disorders, such as vitamin K deficiency, DIC, neonatal alloimmune thrombocytopenia and hemophilia may be responsible for hemorrhage.

④ — latrogenic blood loss is a routine component of anemia in sick neonates.

(5) — Viral and bacterial infections are often associated with hemolysis as well as impaired erythroid production. The hemolysis is usually a direct result of infection, but in very ill infants may also be a consequence of DIC. Infection is often associated with hepatosplenomegaly. One-half of the newborns with toxoplasmosis have anemia, which may be severe. CMV, rubella and herpes simplex are usually associated with mild anemia. Bacterial infection, whether complicated by DIC or not, is often associated with anemia. Malaria must be considered in endemic areas.

(6) — Hemolytic anemia often accompanies neonatal asphyxia, regardless of etiology, and is often due to DIC. Shock, regardless of etiology, can trigger DIC.

⑦ — Anisocytosis, poikilocytosis, polychromasia, occasional spherocytes or fragmented erythrocytes, are findings which suggest hemolysis but are not specific.

(8) — G6PD screening tests are useful, but false-negative results are common in mild variants during a reticulocytosis. Perform the more accurate G6PD assay or alternatively repeat the screen once the reticulocyte is normal. Note that 3% of the world population is G6PD deficient, with neonates most often affected in Mediterranean and Chinese populations.

(9) — Rare etiologies of hemolytic anemia include other enzyme deficiencies (pyruvate kinase and glucose phosphate isomerase deficiencies most frequently), vitamin E deficiency, oxidizing agents, and metabolic disorders (e.g. galactosemia, amino acid disorders and lysosomal storage diseases).

Image of the predominant pattern of red cell fragmentation usually accompanied by thrombocytopenia. Malarial parasites may be seen on routine smears, but thick smears may be necessary when the intensity of parasitemia is low.

① — The direct Coombs test may be negative in ABO incompatibility, but this diagnosis may be confirmed by eluting and identifying anti-A or anti-B antibodies from neonatal erythrocytes.

0 — Half of the newborns with hereditary spherocytosis are icteric and some may require exchange transfusion. Anemia is frequent in the neonate but does not predict disease severity later in life. The family history will be negative in 1/4–1/3 of families.

Image: There is a strong relationship between hereditary elliptocytosis and hereditary pyropoikilocytosis; 1/3 of pyropoikilocytosis patients have family members with typical hereditary elliptocytosis and many patients with pyropoikilocytosis proceed to develop typical HE.

(4) — See the 'Consumptive coagulopathy' algorithm, p 68.

(b) — Malaria must be considered in endemic areas since transplacental infection rates are as high as 9%. Most neonates are asymptomatic, developing manifestations at 3–12 weeks of age. Progressive hemolytic anemia is common and severe disease can resemble erythroblastosis fetalis.

(6) — Hemolysis due to blood group incompatibility is very common in the first day of life. Maternal blood type should be determined if the baby is Rh+ or type A or B. The antigen specificity of anti-RBC antibodies in the neonate's sera or on RBCs should be determined when incompatibility is present or when the direct Coombs test is positive.

O — Clinically apparent minor blood group incompatibility is usually due to Kell, E or c antigen incompatibility. Elution of the specific antibody from the neonate's red cells allows identification of the specific antigen involved. Maternal autoimmune hemolytic anemia can cause transient neonatal hemolysis but this is rarely seen.

Selected reading

Blanchette VS, Zipursky A: Assessment of anemia in newborn infants. Clin Perinatol 1984;11:489–510.

Christensen RD: Hematologic Problems of the Neonate. Philadelphia, Saunders, 2000.

Matsunaga AT, Lubin BH: Hemolytic anemia in the newborn. Clin Perinatol 1995;22:803–828.

Neonatal anemia due to impaired RBC production

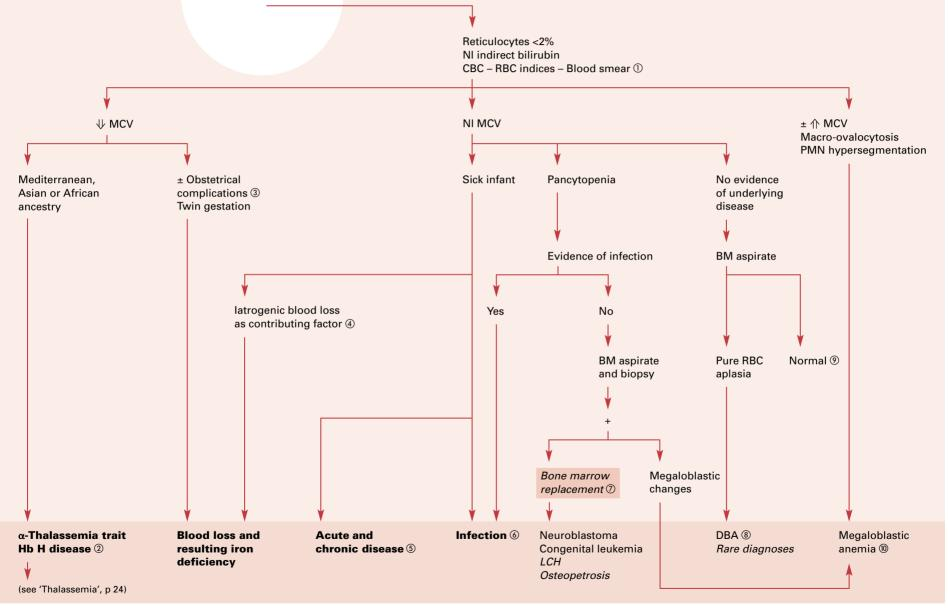

① — MCV normally varies with postnatal age as well as gestational age. The lower limit of normal in cord blood at term is 98, 95 in the first 3 days from capillary samples and 88 at 1 week of age.

O — α -Thalassemias manifest in the neonate because both Hb A and F contain α chains. Note that hydrops fetalis (which will be clinically obvious) and Hb H disease are almost never seen in people of African descent.

③ — Chronic blood loss, usually prenatal, causes iron deficiency and associated microcytosis. It is most often due to feto-maternal hemorrhage, twin-twin transfusions and placentae previa. The reticulocyte count is often decreased because iron deficiency inhibits reticulocyte production.

④ — Although iatrogenic and other types of blood loss are not disorders of impaired production, they often exacerbate anemia primarily due to impaired erythrocyte production. Blood loss can also cause Fe deficiency anemia.

⑤ — Critically ill neonates, usually with multiple medical problems, often develop anemia and reticulopenia. This is particularly common in infants with bronchopulmonary dysplasia.

(6) — Viral, bacterial and other infections can impair erythroid production in the neonate; specific viral agents include rubella, cytomegalovirus, adenovirus and parvovirus. ⑦ — Bone marrow replacement is uncommon in the neonate. It is most often caused by neuroblastoma and congenital leukemia, but is also seen with Langerhans cell histiocytosis (which is particularly severe in neonates) and osteopetrosis. Aplastic anemia in the neonate is very rare; most forms of hereditary aplastic anemia, such as Fancon's anemia, present later in life.

(8) — With no evident etiology for more severe or persistent anemia, Diamond-Blackfan anemia (congenital hypoplastic anemia) should be considered. Bone marrow aspirate reveals virtual absence of erythroid precursors. Other forms of hypoplastic anemia in neonates are rare and include drug-induced RBC aplasia, Aase syndrome (associated with skeletal anomalies), Pearson's syndrome (associated with hypoplastic sideroblastic anemia), and congenital dyserythropoietic anemia.

(9) — III neonates may have persistent anemia without a recognized etiology and a normal bone marrow. Most often these are ill neonates with multiple and persistent medical problems.

0 — Megaloblastic anemia is rare in the newborn. Initially, macrocytosis, then anemia, and finally pancytopenia develops. B₁₂ deficiency can be seen in breast-fed infants of vegan B₁₂-deficient mothers or infants with Gl abnormalities such as necrotizing enterocolitis or short gut syndrome. Folate deficiency is seen in infants receiving goat's milk or milk that has been boiled, and in those with malabsorption. A number of rare metabolic defects, including transcobalamin II deficiency and orotic aciduria, can cause megaloblastic anemia at birth or soon after. Macrocytosis is often not evident because of the relatively high normal MCV in newborns.

Selected reading

Blanchette VS, Zipurskey A: Assessement of anemia in newborn infants. Clin Perinatol 1984;11:489–510.

Christensen RD: Hematologic Problems of the Neonate. Philadelphia, Saunders, 2000. *Gallagher PG, Ehrenkrenz RA:* Nutritional anemias in infancy. Clin Perinatol 1995;22: 671–692.

Ohls RK, Hunter DD, Christensen RD: A randomized, placebo-controlled trial of recombinant erythropoietin as treatment for the anemia of bronchopulmonary dysplasia. J Pediatr 1993;123:996.

Quirolo K, Foote D, Vichinsky EP: Changing outcome of homozygous alpha thalassemia: Cautious optimism. J Pediatr Hematol/Oncol 2000;22:539–542.

A. Deters · A.E. Kulozik

Hemolytic anemia

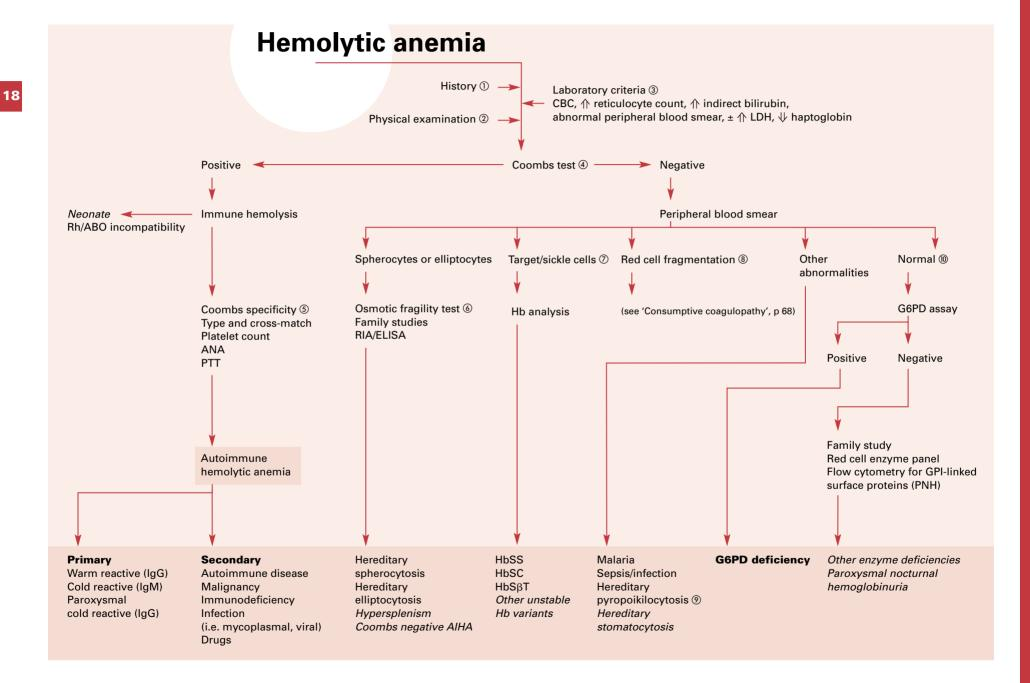

(1) — Symptoms that suggest severe hemolysis include headache, dizziness, syncope, fever, chills, dark urine (see on 'Hemoglobinuria', p 20) and abdominal/back pain. Possible precipitating factors include infection, medications, and foods (e.g. fava beans in G6PD deficiency). Past medical history should inquire about jaundice as a neonate or later. A history of recurrent infections, arthritis, rash, mouth ulcers or thyroid disease suggests autoimmune hemolysis. Family history should include ancestry (African, Mediterranean, or Arab ancestry suggests G6PD deficiency [mainly but not exclusively in males] or sickle cell disease) and address anemia, jaundice, splenectomy or unexplained gallstones (the latter especially in the vouna).

② — Clinical signs of anemia are dependent on Hb and cardiovascular dynamics: pallor, tachycardia, tachypnea, hypotension, or shock. Note fever as a sign for intravascular hemolysis, acute infection or autoimmune disease. Growth retardation suggests a longstanding anemia or autoimmune disease. Splenomegaly can be a cause or consequence of hemolytic anemia and petechiae or bruising are signs of coagulopathy or thrombocytopenia.

③ — CBC: A normal Hb does not exclude hemolysis. An increased reticulocyte count (ideally corrected for variation in RBC count) suggests hemolysis, but a low or normal reticulocyte count occurs when a hypoplastic crisis complicates hemolytic anemia. Microcytosis can be a sign of hemoglobinopathy or coexistent iron deficiency. Other criteria for hemolysis include elevated indirect bilirubin, decreased haptoglobin, free hemoglobin (acute/severe hemolytic anemia), and increased LDH (which is not very specific).

④ — Perform both direct and indirect Coombs tests. Direct Coombs test detects antibodies on the red cell surface, whereas indirect Coombs test identifies anti-erythrocyte antibodies in serum. Coombs negative autoimmune hemolytic anemia occurs, but is rare in children.

(5) — Determine thermal amplitude (warm [23°C] vs. cold [4/10°C]), antigen specificity of the antibody and whether IgG, C3 or both are present on red cells. These tests differentiate warm-reactive (mostly IgG) from cold-reactive autoantibodies (mostly IgM, the exception being paroxysmal cold hemoglobinuria). Knowing the antigen specificity will help choosing a safe blood product. Attempt to find compatible units of packed RBCs, but avoid transfusion if possible. Most cases of autoimmune hemolytic anemia in childhood are idiopathic or related to infection, and are transient. Concomitant thrombocytopenia, neutropenia, prolonged PTT, or positive ANA suggest underlying autoimmune or other systemic disease, and in these patients the autoimmune hemolytic anemia is much more likely to be chronic.

6 — Spherocytes or elliptocytes occur in many clinical settings. Hereditary spherocytosis and elliptocytosis are usually autosomaldominant and are common. Therefore, obtain blood smears from family members and look for splenomegaly. In hereditary spherocytosis, parents are normal in 5-10% of cases so that these patients are considered to have new mutations. In about 20% of cases both parents are clinically normal but have slight laboratory abnormalities that may suggest a carrier state as in autosomal-recessive diseases. Enhanced osmotic fragility usually confirms the diagnosis of hereditary spherocytosis. Membrane protein studies are helpful in selected cases. Coombs negative autoimmune hemolytic anemia can also cause spherocytosis and a pathological osmotic fragility; use RIA/ELISA to look for antiervthrocyte antibodies if there is reason to suspect the diagnosis of AIHA. With hereditary elliptocytosis, the diagnosis is usually made simply by the presence of large numbers of elliptocytes on smear. The majority of patients are asymptomatic.

⑦ — Obtain a quantitative Hb analysis (electrophoresis) and, if necessary, DNA analysis. This should identify a hemoglobinopathy such as sickle cell anemia and its related diseases or other unstable Hb variants such as Hb Köln causing inclusion body anemia.

(B) — Red cell fragmentation suggests a microangiopathic hemolytic process. Consider DIC or HUS in the acutely ill child, among other diagnoses. (see 'Consumptive coagulopathy'). History/physical examination may identify a cardiac prosthesis as a cause of hemolysis.

(9) — A variety of abnormalities on peripheral blood smear may lead to a diagnosis: malarial parasites, the classic fish mouth stomatocytes of hereditary stomatocytosis, the irregular fragments of pyropoikilocytosis, and findings of infection (toxic granulation, Döhle bodies, vacuolization, visible bacteria).

Image of the set of

Selected reading

Berman S: Pediatric Decision Making, ed 2. Philadelphia, Dekker, 1991.

Beutler E, Luzzatto L: Hemolytic anemia. Semin Hematol 1999;36(suppl 7):38–47.

Nathan and Oski's Hematology of Infancy and Childhood, ed 5. Philadelphia, Saunders, 1998.

A. Deters · A.E. Kulozik

Hemoglobinuria

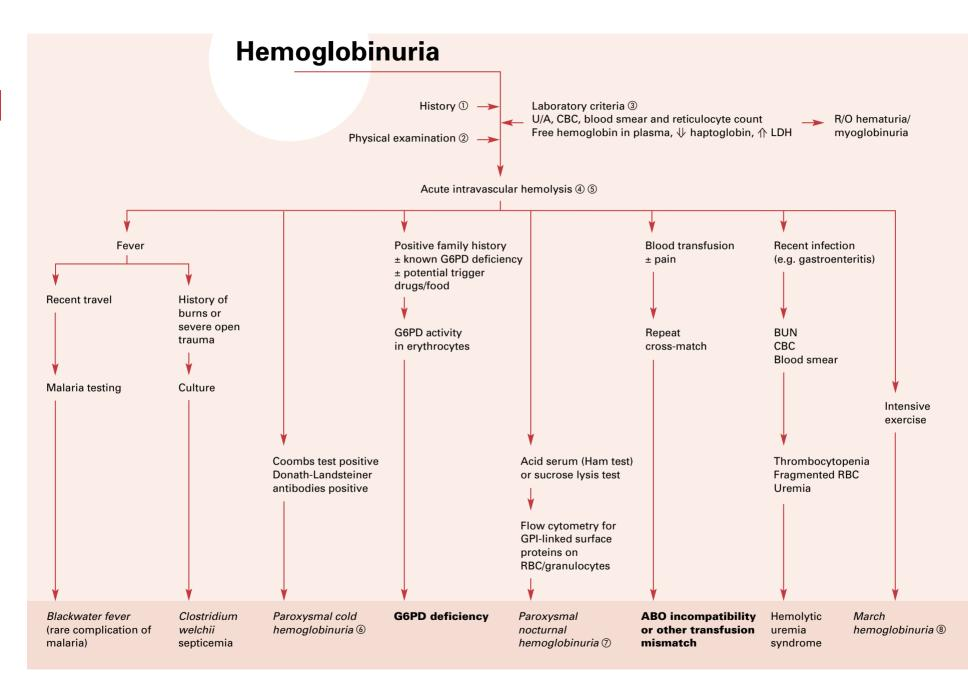

① — Note past medical and family history of hemolytic anemia, especially G6PD deficiency. Ask about potential trigger such as drugs, food, and recent travel (particularly to areas endemic for malaria). In cases with severe open trauma or burns, *Clostridium welchii* septicemia may cause acute hemolysis. Prior transfusion followed by abdominal pain and hemoglobinuria suggests a transfusion reaction. Consider hemolytic uremic syndrome in an acutely ill child with a history of recent gastroenteritis.

② — Look for clinical signs of anemia such as pallor, tachycardia/tachypnea, hypotension or shock. Note fever as a sign of intravascular hemolysis or acute infection.

③ — Hemoglobinuria occurs when the renal threshold for urinary excretion of Hb of approximately 150 mg/dl (0.023 mmol/l) is exceeded. Differentiate hematuria, and myoglobinuria from hemoglobinuria: urine test strips for Hb will be positive for all three. In hematuria, the color of centrifuged urine is normally clear and microscopic examination of unspun urine shows red blood cells. In myoglobinuria and hemoglobinuria, spun urine remains red. Myoglobinuria is excluded immunochemically. Additionally, in hemoglobinuria free Hb can be measured and even visually observed in plasma or serum.

④— If acute intravascular hemolysis is identified, look for the underlying disease as discussed under note 1 above (and see *'Hemolytic anemia'*, p 18). (5) — Beware of renal failure as a complication of hemoglobinuria. The mechanism for acute renal failure in hemoglobinuria is not completely understood. The following could be involved: (1) Intranephronal obstruction resulting from precipitation or polymerization of the globin portion of Hb with acidic mucoproteins. (2) Renal ischemia due to concomitant release of vasoconstrictive substances. (3) Direct nephrotoxicity of breakdown products such as ferrihemate resulting in tubular necrosis. As prophylactic measures use forced diuresis and alkalinization of urine to pH >7.0 using i.v. sodium bicarbonate. In prolonged oliguria/ anuria from acute renal failure, peritoneal or hemodialysis may be needed.

(6) — Paroxysmal cold hemoglobinuria (PCH) is a form of primary autoimmune hemolytic anemia characterized by cold reactive anti-erythrocyte autoantibodies of the IgG subtype (Donath-Landsteiner antibodies). This class of antibodies binds the polysaccharide P autoantigen on RBC surfaces and fixes complement at 4°C. On warming to 37°C, the complement is activated and hemolysis induced. PCH should be considered if the patient has hemoglobinuria and C3 alone is present on the RBC. Children may develop PCH after a viral-like illness.

 A rare cause for hemolysis in childhood is paroxysmal nocturnal hemoglobinuria (PNH), a clonal abnormality of the hematopoietic stem cell. It is characterized by a membrane protein that renders red blood cells susceptible to damage by serum complement.
 Classically, patients have intermittent episodes of dark urine, most commonly in the morning.

(8) — Hemoglobinuria can occur following strenuous physical exertion such as running on hard surfaces or after repeated blows to the hands from karate exercises. This phenomenon has been termed march hemoglobinuria and is caused by physical injury sustained by RBC in the affected blood vessels.

Selected reading

Massry and Glassock's Textbook of Nephrology, ed 4. Baltimore, Lippincott/Williams & Wilkins, 2001.

Nathan and Oski's Hematology of Infancy and Childhood, ed 5. Philadelphia, Saunders, 1998.

Packman CH: Pathogenesis and management of paroxysmal nocturnal haemoglobinuria. Blood Rev 1998;12:1–11.

Wynn RF, et al: Paroxysmal cold haemoglobinuria of childhood: A review of the management and unusual presenting features of six cases. Clin Lab Haematol 1998;20:373–375.

Presumed iron deficiency anemia which fails to respond to oral iron

Presumed iron deficiency anemia which fails to respond to oral iron[®]

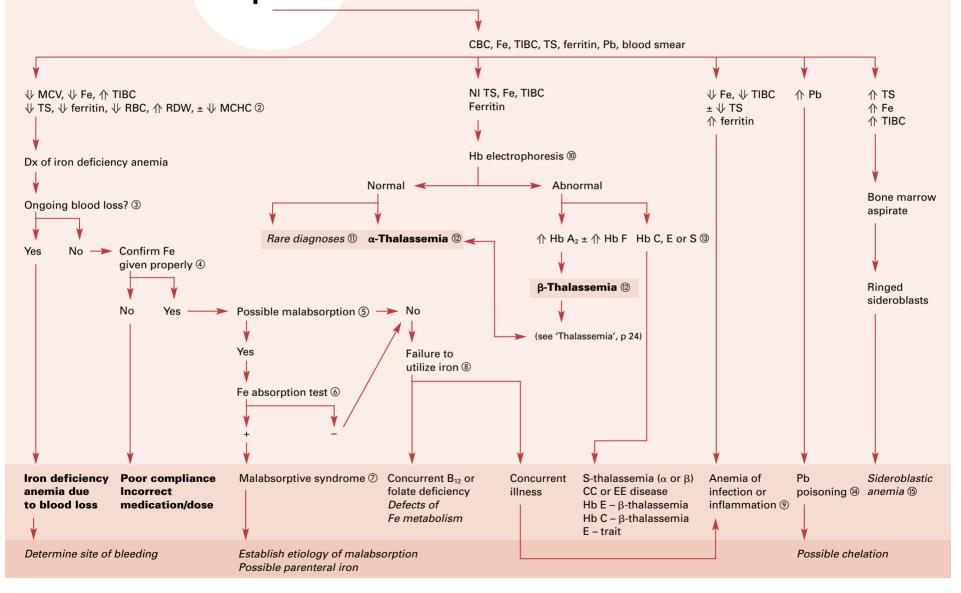

 Oral Fe therapy is 3 mg/kg/day of elemental Fe (maximum 200 mg) in the form of ferrous sulfate divided t.i.d. Doses up to 6 mg/kg/day of elemental iron (30 mg/kg/day of ferrous sulfate) may maximize the speed of response if the IDA is severe. A reticulocytosis is usually noted within 3–7 days and an increase in hemoglobin should be evident within 2–3 weeks.

(2) — These are the typical findings of IDA. However, false-negative and -positive results are frequent with these studies particularly in mild IDA. TS is the percentage of saturation of transferrin (TIBC) with Fe. The serum Fe and TIBC should be measured in the morning because of the diurnal variation in serum Fe. The blood smear demonstrates microcytosis, anisocytosis and mild ovalocytosis.

③ — Ongoing loss of blood (and therefore Fe) can result in failure to respond to oral Fe. Losses are most commonly due to gastrointestinal bleeding, menorrhagia, epistaxis, and in tropical areas, hookworm. Consider phlebotomy and blood donation losses when appropriate. Idiopathic pulmonary hemosiderosis is rare, but should be considered with chronic pulmonary symptoms.

(4) — Review type of Fe given, dosage and interval, and if administered properly or at all. Stools often turn black during Fe replacement, but melena should be excluded by testing for occult blood. Fe therapy does not result in false-positive tests for occult blood. The Afifi test can be used to document the presence of Fe in the stools of patients who are actually taking Fe.

(5) — Consider clues to an underlying malabsorptive state; diarrhea, bulky or fatty stools, failure to thrive, and increased gastric pH which inhibits Fe absorption (e.g. antacids, blocking agents). (§) — This study can document the failure of Fe absorption. Use ferrous sulfate in a dose of 10 mg/kg p.o., measuring serum Fe immediately before and 2 h later. The average increase in serum Fe is 274 µg/dl (49 µmol/l); an increase of <100 µg/dl (18 µmol/l) suggests malabsorption.

⑦ — Failure to absorb Fe is usually due to an underlying malabsorptive syndrome and further evaluation is indicated. IDA itself may impair intestinal absorption of Fe in some patients and may necessitate parenteral Fe for correction.

 $(\)$ — Concurrent acute or chronic illness or vitamin deficiency (e.g. B_{12} or folate) may impair a response to Fe in IDA. Metabolic defects in Fe metabolism can impair Fe utilization, but are very rare.

(④) — The clinical presentation is consistent with an underlying acute or chronic illness. The classic findings of the anemia of chronic disease are ↓ Fe as found in IDA, but it is differentiated by ↓ TIBC and ↑ ferritin. Microcytosis occurs in 20–30% of patients. Hb rarely falls below 7 g/dl (1.09 mmol/l).

0 — Obtain routine Hb electrophoresis and quantitative assays of Hb A₂ and F. The quantitative assays are necessary for the diagnosis of β -thalassemia as their measurement by routine Hb electrophoresis is inaccurate.

① — Other diagnoses are rare and include protein calorie malnutrition, congenital dyserythropoietic anemias and metabolic defects of Fe metabolism.

(② — Thalassemia minor is commonly confused with IDA. In thalassemia minor the RBC count is NI or \uparrow , RDW is NI or only slightly \uparrow and Hb is ≥9.0 g/dl (1.4 mmol/l). In IDA there is \Downarrow RBC, \uparrow RDW, and Hb often <9 g/dl (1.4 mmol/l). This may not be valid for more severe forms of thalassemia. (B) - MCV is decreased in hemoglobin CC disease, hemoglobin EE disease, E-β-thalassemia, C-β-thalassemia and may be decreased in either S-β-thalassemia or S-α-thalassemia. Individuals with E trait are microcytic but not anemic. Rare unstable hemoglobins may be associated with microcytic anemia and routine Hb electrophoresis may be normal; they are suspected with hemolysis of unidentified etiology. Hb stability studies are diagnostic.

() — Pb poisoning itself does not usually cause a microcytic anemia unless it is severe. However, it is often associated with IDA (in part because of the pica, which is a complication of IDA).

(b) — Sideroblastic anemias are a very rare heterogenous group of acquired and congenital disorders characterized by anemia, reticulocytopenia and abnormal patterns of iron deposition in marrow erythroblasts.

Selected reading

Gross SJ, et al: Malabsorption of iron in children with iron deficiency. J Pediatr 1976;88:795.

Macdougall LG: A simple test for the detection of iron in stools. J Pediatr 1970;76:764–765.

Moore DF Jr, Sears DA: Pica, iron deficiency and the medical history. Am J Med 1994;97:390–393.

Wharton BA: Iron deficiency in children: Detection and prevention. Br J Haematol 1999;106:270–280.

A.E. Kulozik · A. Deters

Thalassemia

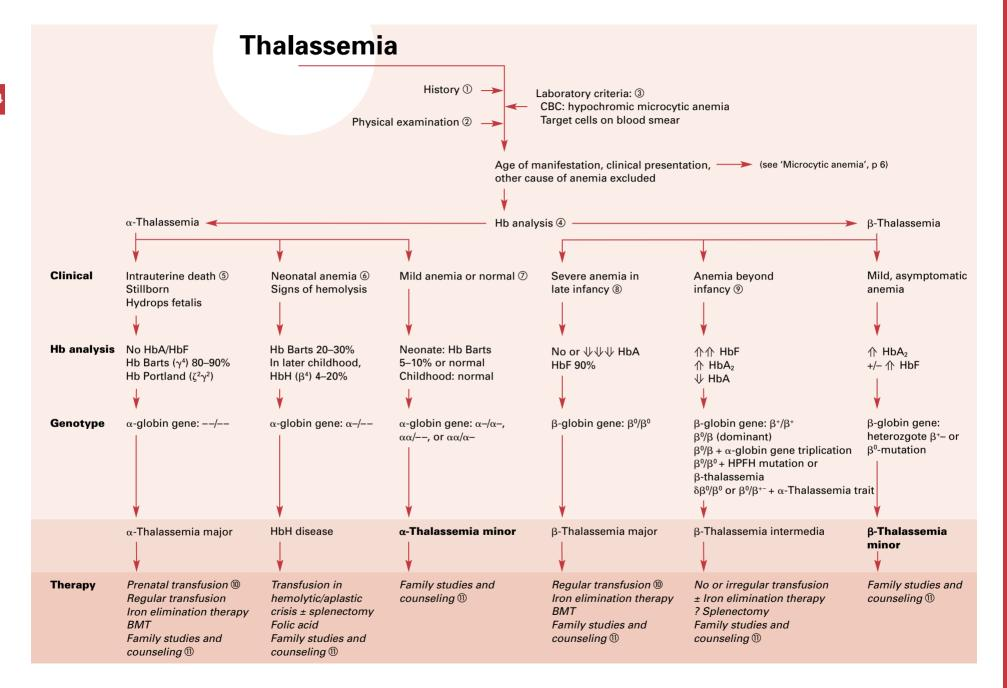

① — Consider age of presentation: patients with α -thalassemia major are symptomatic in the fetal or neonatal period, whereas patients with β -thalassemia usually develop symptoms in late infancy when fetal hemoglobin decreases and lack of HbA becomes apparent. Moderate to severe anemia in toddlers might be due to β -thalassemia intermedia. Ask for patients' ethnic origin, as the thalassemias are common in South East Asia, Mediterranean, Middle East and North/West Africa. Note positive family history especially for 'iron deficiency' that fails to respond to iron. The thalassemias are usually autosomal-recessive disorders.

② — Note signs of anemia (e.g. pallor, tachycardia, and tachypnea) and extramedullary erythropoiesis (e.g. hepatosplenomegaly). Patients with thalassemia major or thalassemia intermedia who are insufficiently transfused demonstrate typical bone deformities due to marrow hyperplasia.

③ — Perform a CBC and a blood smear. Most forms of thalassemia are associated with a hypochromic microcytic anemia of varying severity. Target cells, anisocytosis and poikilocytosis are seen in the peripheral blood smear. Exclude other causes of microcytic anemia such as iron deficiency. See the algorithms on (1) microcytic anemia, and (2) presumed iron deficiency anemia that fails to respond to iron.

4 — Diagnosis can usually be made clinically in combination with CBC and Hb analysis (Hb electrophoresis). In α- and β-thalassemia major, HbA is absent or severely decreased. In a-thalassemia major and HbH disease, a-globin deficiency leads to decreased (or absent) HbF ($\alpha_2\gamma_2$) and HbA formation $(\alpha_2\beta_2)$. Excess γ - and β -globin chains form Hb Barts (γ^4) and HbH (β^4), respectively. These γ - and β -globin tetramers precipitate and thus cause hemolysis. In the neonate, a-thalassemia minor can be identified by the presence of Hb Barts, but in later childhood Hb analysis is usually normal. In B-thalassemia major, fetal hemoglobin is increased to >90%. In β -thalassemia intermedia, fetal hemoglobin and HbA₂ are also increased whereas HbA is moderately decreased. In β-thalassemia minor, HbA₂ is characteristically increased to 3.5-6%. HbF levels are variable and often slightly increased.

(5) — The gene for α -globin on chromosome 16 is duplicated so there are normally 4 α -globin genes. α -Thalassemia major occurs when all 4 α -globin genes are deleted (--/--).

In contrast to β -thalassemia, 95% of the known molecular defects of α -thalassemia are caused by deletions of DNA (deletional α -thalassemia). Deletion of 4 α -globin genes is usually fatal leading to intrauterine death or a stillborn (Hb Barts hydrops fetalis syndrome). There also are non-deletional forms of α -thalassemia due to point mutations. At birth, unexpected hemoglobins occur in the absence of α chains; Hb Barts is absent during normal fetal development, and Hb Portland (2 ζ chains and 2 γ chains) normally occurs only in early embryonic development.

(6) — HbH disease is a chronic hemolytic disorder. HbH is found in small amounts as B chain synthesis increases following birth. Clinical severity is dependent on genotype. Classically, 3 of the 4 α -globin genes are deleted (α -/--). Clinically, this is usually mild (Hb range 7-12 g/dl [1.09-1.86 mmol/I]). In contrast, compound heterozygosity for deletional α-thalassemia and non-deletional α-thalassemia involving the α_2 -globin gene ($-/\alpha^T \alpha$; α^T noting a non-deletional mutated gene) causes more severe disease that might include transfusion dependency. The frequency of α -thalassemias depends on ethnic origin. In people of African descent, homozygous α^+ -thalassemia ($-\alpha/-\alpha$) is frequent (1.9%), but since the thalassemic genes are almost always paired with a normal gene on each chromosome, more severe disease (HbH disease and Hb Barts hydrops fetalis svndrome which require α ––/ conformation) is very rare. In Southeast Asia, all genetic variants are found. In Thailand, 10% of the population are heterozygous for α^+ -thalassemia $(-\alpha/\alpha\alpha)$ and 10% for α^0 -thalassemia $(--/\alpha\alpha)$. Because of these gene frequencies, 1% of the population suffer from HbH disease $(--/-\alpha)$ and Hb Barts hydrops fetalis syndrome (--/--) occurs in 1:2,000 newborns. DNA analysis may be required for diagnosis.

 \bigcirc — α -Thalassemia trait can result from the α -cis (--/ $\alpha\alpha$), or trans (α -/ α -) conformation. These children are asymptomatic but have a mild microcytic anemia. Mild elevations of Hb Barts are noted in the neonate but soon after the hemoglobin analysis is normal: HbH is not found. Individuals with a single gene deletion (- $\alpha/\alpha\alpha$) are hematologically normal but may have up to 1–2% Hb Barts in the neonatal period.

(8) — β -Thalassemia major is due to severe β -globin deficiency. The expression of the β -globin gene is inactivated in the β^0 form or expression is severely decreased in the β^+ form so that there is no or minimal HbA formation. Patients usually become symptomatic when HbF levels fall in late in-

fancy and patients become dependent on transfusions. The frequency of heterozygous β -thalassemia also depends on ethnic origin. In Mediterranean countries the gene frequency ranges from 2 to 20%.

O — β-Thalassemia intermedia is an ill-defined clinical form of β-thalassemia which varies in severity from an asymptomatic condition identified incidentally to relatively severe anemia requiring occasional transfusions. It results from a wide variety of distinct genotypes, including homozygosity for mild β+thalassemia, high persistent levels of fetal Hb, co-inheritance of α-thalassemia, and rare dominant forms of β-thalassemia. These patients may develop extramedullary erythropoiesis. Age of diagnosis, usually in the second year of life, is later than in β-thalassemia major.

 $\textcircledigmed 0$ — Patients with α - or β -thalassemia major are regularly transfusion dependent. For α -thalassemia major, early prenatal diagnosis is essential to institute prenatal transfusion therapy to allow survival. In both α - and β -thalassemia major, essential transfusions and increased iron resorption result in secondary hemosiderosis leading to dilatative cardiomyopathy, liver cirrhosis and extensive endocrine disorders. Therefore, iron chelation therapy with parenterally administered deferoxamine is important for increased life expectancy. Deferriprone, which can be given orally, is used in patients who fail to comply with deferoxamine. Matched related (unrelated) bone marrow transplantation is the only curative form of therapy.

① — Family studies are important to identify couples at risk for offspring with thalassemia major and to allow for prenatal diagnosis when appropriate.

Selected reading

Lucarelli G et al: Bone marrow transplantation in thalassemia: The experience of Pesaro. Ann NY Acad Sci 1998;850:270–275.

Nathan and Oski's Hematology of Infancy and Childhood, ed 5. Philadelphia, Saunders, 1998.

Olivieri NF: Medical progress: The (beta) thalassemias. N Engl J Med 1999;341:99–109.

Steinberg MH, Forget BG, Higgs DR, Nagel RL: Disorders of Hemoglobin. London, Cambridge University Press, 2001.

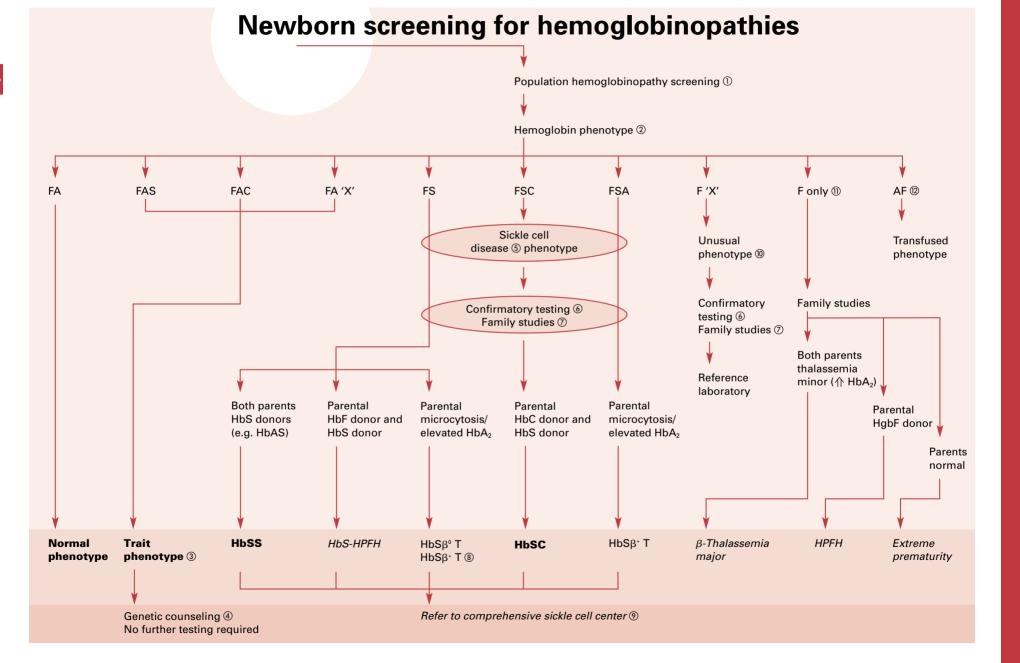

(1) — This is usually combined with other newborn screening using capillary blood blotted onto filter paper, and identifies a group of autosomally co-dominant inherited disorders of β-globin. Identification of homozygous β^s (HbSS or sickle cell anemia) at birth allows comprehensive clinical care and decreases mortality. Compound heterozygotes where β^{s} from one parent is co-inherited with another interacting β-globin variant such as C. D_{Puniab}, E or O_{Arab} have similar but often less severe clinical problems. Compound heterozygotes of β^s and β-thalassemia (HbSβ⁰T or HbSB⁺T) can be as clinically severe as HbSS depending on the severity of the B-thalassemia variant. Targeted screening of highrisk ethnic groups is more cost-effective than no screening, but universal population screening is recommended for most states in USA. Screening programs are also being used in Brazil, parts of France, the UK and a pilot program in Spain. Practitioners should be familiar with the screening programs in their area.

O — Hemoglobin phenotype nomenclature follows a standardized format in which the order of the letters indicates the relative quantity of hemoglobin present (i.e. HbFSA indicates HbF>HbS>HbA in the sample). Therefore, HbFSA (due to HbS β^*T) and HbFAS (due to sickle cell trait) are not equivalent, and have significantly different implications for treatment and follow-up. HbF is the predominant hemoglobin of gestational life; shortly after birth the level decreases steadily to <2% by 12 months of age in normal infants.

(3) — At birth, trait phenotypes are dominated by HbF, followed by HbA with either HbS, C or other β -globin variant (variously reported as 'X' for unknown, 'V' for variant, or 'U' for unknown). These require no specific hematological follow-up, but family studies with genetic counseling can clarify the risks of disease in future children, especially in populations with high carrier rates. Certain atypical results may require further elucidation with the aid of hemoglobin reference laboratories.

(4) — Trait phenotypes have no significant medical concerns but have the potential to result in affected offspring. The 'X' refers to unknown or variant β -globins (e.g. D, E, G). These may need further elucidation by more specialized techniques (high-performance liquid chromatography, or β -globin sequencing) by hemoglobin reference laboratories.

(§) — Identification of a disease phenotype is the primary goal of newborn hemoglobinopathy screening. These phenotypes can be divided into severe and less severe sickle hemoglobinopathies. The severe phenotypes, including HbSS, HbS β^0 thalassemia, HbSO_{Arab}, require medical and preventive care. The less severe phenotypes may include compound heterozygotes for HbS and non-sickle hemoglobinopathies (β^+ -thalassemia, HbC, HPFH) and require determination of the precise genotype and subsequent follow-up dictated by the exact hemoglobinopathy identified. Hemoglobin reference laboratories, in addition to family studies, may be required to elucidate the abnormality.

(6) — High HbF levels of prematurity (<34 weeks) and exogenous HbA at the time of newborn screen (transfusion, maternofetal transfusion) can mask disorders such as HbSS. Screening methods vary in sensitivity and accuracy. Sickle solubility tests are inadequately sensitive to the small quantities of HbS present at birth and cannot distinguish sickle cell disease from trait. Cellulose acetate electrophoresis is inexpensive, and widely used despite low sensitivity if HbS <10%; iso-electric focusing (IEF) gives improved resolution and is better suited to mass screening using filter paper blood samples; HPLC has advantages of high automation, speed, accuracy, reproducibility and the ability to accurately quantify many hemoglobin species, but is more expensive and may miss Hb Barts with standard set-up.

 \bigcirc — Testing both biological mother and father is necessary for diagnostic precision and genetic counseling. At a minimum it should include hemoglobin electrophoresis to identify the parents' donation of β -globin variants to their infants (i.e. HbF, HbC, HbS, etc.). Complete blood count (with RBC indices and RDW) and quantitative HbA₂ are helpful in identifying the microcytosis and increased HbA₂ of β -thalassemia carrier parents. Beware of revealing non-paternity.

(8) — Although typical of HbS β^0 -thalassemia, this may also represent HbS β^* -thalassemia when small amounts of HbA are missed.

(9) — The severe sickle cell phenotypes are best managed, when possible, with comprehensive sickle cell centers which emphasize parental education, symptom recognition, and preventive care measures including complete vaccination (including *Haemophilus influenzae* type b, *Streptococcus pneumoniae*, *Neisseria meningitides* and Hepatitis B), antibiotic prophylaxis and anticipatory guidance.

(0) — Homozygous non-sickle β-globinopathies have variable clinical severity. β-Globin variant β^E has a high frequency in Southeast Asian populations. Newborns with FE or FAE are usually asymptomatic, but compound heterozygote HbEβ⁰ thalassemia patients have the clinical features of β-thalassemia major and are usually transfusion dependent. Newborns with FC have either homozygous HbCC or HbC/β-thalassemia; these infants do not have a sickling hemoglobinopathy but should be followed intermittently with blood counts. The Hb Barts 'Fast Band' with an otherwise normal phenotype represents an α-thalassemia carrier. In high risk groups, this may represent Hb H disease (see 'Thalassemia', p 24). Hb Barts disappears guickly after the neonatal period. Other unusual phenotypes may require the aid of hemoglobin reference laboratories to help identify the β -globin mutation.

(2) — 'HbAF' is normally found only outside the neonatal period. In newborns it indicates transfusion of HbA (materno-fetal or therapeutic). Repeat testing at 3–4 months of age will help establish the correct diagnosis.

Selected reading

Loeber G, Webster D, Aznarez A: Quality evaluation of newborn screening programs. Acta Paediat Suppl 1999; 432:3–6.

Panepinto JA, Magid D, Rewers MJ, Lane PA: Universal versus targeted screening of infants for sickle cell disease: A cost effective analysis. J Pediatr 2000;136:201–208.

Reed W, Lane PA, Lorey F, et al: Sickle-cell disease not identified by newborn screening because of prior transfusion. J Pediatr 2000;136:248–250.

Strickland DK, Ware RE, Kinney TR: Pitfalls in newborn hemoglobinopathy screening: Failure to detect β^+ thalassemia. J Pediatr 1995;127:304–308.

Zimmerman SA, Ware RE, Kinney TR: Gaining ground in the fight against sickle cell disease. Contemp Pediatr 1999; 14:154–177.

Online references

Huisman THJ, Carver MFH, Efremov GD: A Syllabus of Human Hemoglobin Variants (1996). Accessed via www http://globin.cse.psu.edu/globin/html/huisman/variants/

Lane PA: Newborn Screening for Hemoglobin Disorders. Revised January 9, 2001. Accessed via www http://sickle.bwh.harvard.edu/screening.html

Sickle cell anemia with fever

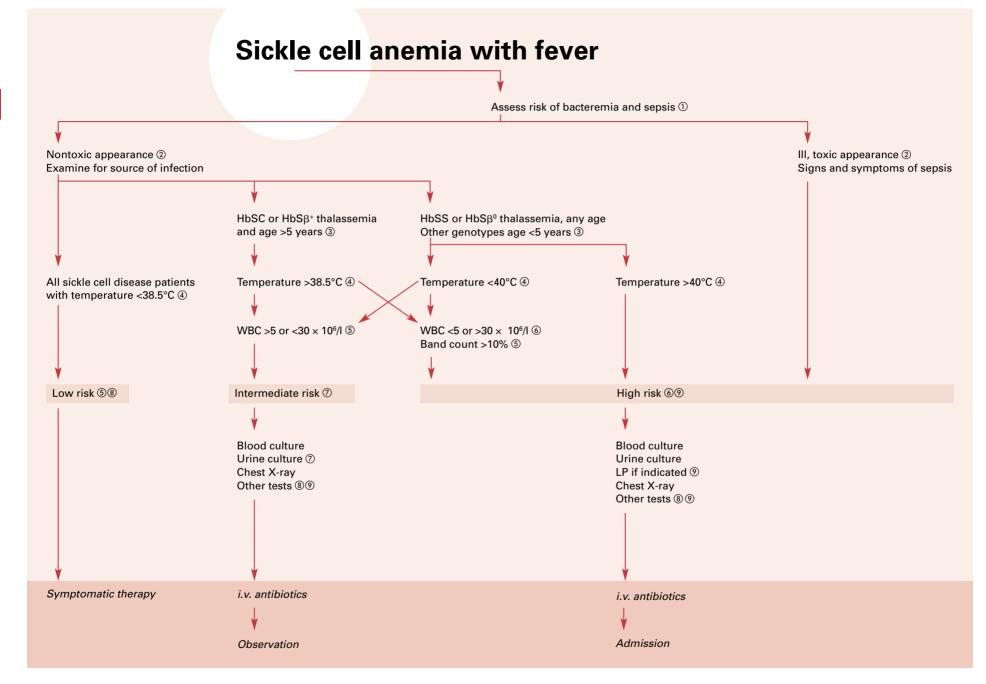

(1) — Fever is the only reliable indicator of potential infection in patients with SCD. There are no rapidly available laboratory tests on hand that can rule out all bacterial infections such as pneumococcal bacteremia. All febrile children with SCD must be evaluated for serious bacterial infection. For children with HbSS younger than 5 years of age, the risk of acquiring sepsis and meningitis is more than 15% and mortality rate is 30-50%. Work-up and management depend on the clinical evaluation considering age, specific hemoglobinopathy, and physical examination. CBC with differential, reticulocyte count, and blood culture must always be obtained. Chest X-ray should be included in the evaluation of young patients, those with any pulmonary symptoms, and those with leukocytosis or with increased circulating immature neutrophils. Routine U/A and culture is mandatory for all infants, and older children with urinary symptoms, but therapy should not be delayed while awaiting urine collection.

O — SCD patients with fever should be triaged rapidly and evaluated immediately. After taking a brief history, focused physical examination should be done with emphasis on vital signs, O₂ saturation, degree of pallor, cardiopulmonary status, evidence of systemic and localized infection, spleen size (compared with baseline) and neurological examination.

(3) — HbSC is generally milder disease than HbSS. However, children under 5 years of age with HbSC have an increased risk of bacteremia and fatal sepsis. In general, children with HbSC should be managed with the same degree of caution with regard to infection as those with HbSS. Children with HbS β^0 thalassemia are considered to be of the same clinical severity as those with HbSS. However, those with HbS β^+ thalassemia have a milder course, and their risk of infection is much less than high-risk patients.

④ — The height of initial fever is the most reliable indicator of septicemia. This is particularly true when the temperature is 40°C or greater, especially in children 24 months of age or younger, but sepsis can occur with any degree of fever. Recent antipyretics may reduce the fever but will not change the risk of bacteremia.

(5) — Low-risk patients can be managed symptomatically like patients without sickle cell disease, but the higher risk of acute chest syndrome, osteomyelitis and other complications must be considered. (a) — The WBC count tends to be higher among bacteremic children in the first 2 years of life. Most studies show that the WBC count is not reliable for predicting sepsis in an individual child with SCD. However, among children 24 months of age or younger who have the highest incidence of sepsis, the presence of leukopenia or extreme leukocytosis with high fever are ominous signs.

(7) — Intermediate risk patients should receive a longacting antibiotic (e.g. ceftriaxone 50 mg/kg) immediately after obtaining the blood culture. The presence of a focus of infection (e.g. otitis) does not alter the urgency of giving parenteral antibiotics. Urine culture and chest X-ray should be done if clinically indicated. Patients should be observed for several hours to ensure they are clinically stable. Only if the family is reliable can the patient be discharged home with specific plan for out-patient follow-up. Minimum follow-up includes phone contact the next day. Repeated physical examination and a second dose of ceftriaxone may be advisable in some cases. Physicians should consider admission if patient is less than 1 year, or has a previous history of bacteremia or sepsis, or becomes toxic, or receives clindamycin as a substitute for ceftriaxone, or if there is any concern about the follow-up.

(8) — Patients with chest X-ray infiltrate should have culture of blood, sputum and stool. Those with hypoxemia should receive supplemental oxygen to keep pulse-oximetry above 92%, and incentive spirometry to help prevent atelectasis. Blood transfusion should be given when oxygen carrying capacity is needed, but not as a routine. Because of the overwhelming incidence of pneumococcal pneumonia. patients should be treated with parenteral antibiotics (e.g. cefuroxime). Atypical pneumonia with Mycoplasma pneumoniae occurs commonly in SCD, and may lead to acute chest syndrome. Macrolide therapy (erythromycin or azithromycin) should be added to antibiotic coverage in treating SCD patients with pneumonia. A positive stool culture may be the only evidence for Salmonella pneumonia. Patients with clinical findings that are highly suggestive of septic arthritis or osteomyelitis should have needle aspiration and culture of the joint or bone. Antibiotic choice should include agents effective against Salmonella species and Staphylococcus aureus. Abdominal ultrasonography. liver function tests, amylase, and lipase should be considered for patients with RUQ, epigastric or severe abdominal pain to rule out cholelithiasis, cholecystitis, and pancreatitis.

9 — High-risk patients: Parenteral antibiotics should be administered immediately after obtaining the blood count and the blood culture, but before taking the radiograph and waiting for the laboratory results. Lumbar puncture should be performed on toxic children and those with signs of meningitis. Nontoxic children with temperature below 40°C. but with chest X-ray infiltrate, or with WBC >30 or <5 × 10⁶/l should be admitted and treated with parenteral antibiotics. Antibiotic choice should be selected based on the ability to kill both *Pneumococcus* and *H. influenzae* and to penetrate into the CSF. Toxic patients or patients suspected of having meningitis should be treated with ceftriaxone (50-75 mg/kg) or cefotaxime (45 mg/kg/dose), and vancomycin (10-15 mg/kg/dose for resistant organisms). If the patient is known or suspected to have allergy to cephalosporin, clindamycin can be substituted. Documented sepsis should be treated parenterally for a minimum of 1 week. Bacterial meningitis should be treated for a minimum of 10 days or 1 week after the CSF has been sterilized. Patients can be discharged from the hospital if afebrile for 24 h with 48 h negative cultures, able to take oral fluids well, with resolution of any respiratory symptoms and adequate oxygenation on room air, and no evidence of worsening of anemia (e.g. aplastic or sequestration crisis).

Selected reading

Cole TB, Smith SJ, Buchanan GR: Hematological alterations during acute infection in children with sickle cell disease. Pediatr Infec Dis J 1987; 6:454–457.

Lane PA, Rogers ZR, Woods GM, et al: Fatal pneumococcal septicemia in hemoglobin SC disease. J Pediatr 1995;127:685–690.

Rogers ZR, Morrison RA, Vedro DA: Outpatient management of febrile illness in infants and young children with sickle cell anemia. J Pediatr 1990;117:736–739.

West TB, West DW, Oheme-Frempong K: The presentation, frequency, and outcome of bacteremia among children with sickle cell disease and fever. Pediatr Emerg Care 1994;10:141–143.

Wilimas JA, Flynn PM, Harris S, et al: A randomized study of outpatient treatment with ceftriaxone for selected febrile children with sickle cell disease. N Engl J Med 1993;329:472–479.

Management of painful vaso-occlusive episodes in sickle cell disease

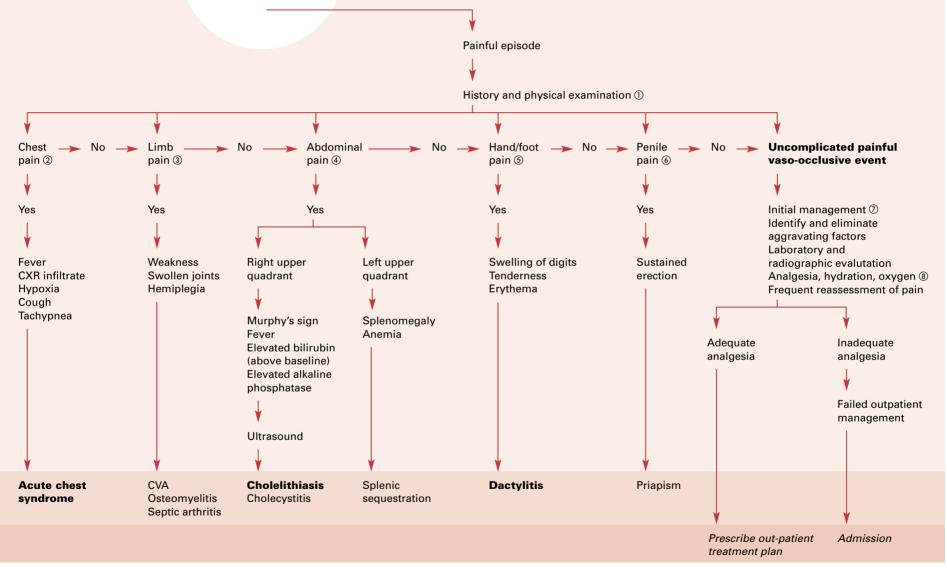

(1) — Evaluate the onset, location, severity, quality, duration and response to therapy of pain using observation and patient reporting. Obtain history of self-directed treatment and prior experiences with pain and analgesics. Use accepted pain scales (numerical, color, facial expression) for serial evaluation of treatment efficacy. Recognize signs of other disease complications (e.g. fever, cough, dyspnea, vomiting, swelling, neurologic deficit) as well as disorders affecting normal children (e.g. viral gastroenteritis, appendicitis). Evaluate vital signs, O₂ saturation, spleen size, pallor, icterus, hydration status, joints, extremities, penis and neurologic function, and compare to the patient's baseline.

(2) — Focus on the location of the pain (chest wall, pleural or cardiac) and symptoms suggestive of a complicating diagnosis. With rib or sternal pain, secondary splinting and decreased diaphragmatic excursion may lead to atelectasis, V/Q mismatch and acute chest syndrome (ACS) if pain is not properly treated with analgesics and supplemented with incentive spirometry. Cough, tachypnea, fever or hypoxia requires CXR (PA and lateral). ACS, the most common cause of mortality in SCD, is defined as a new infiltrate, hypoxia, leukocytosis ± fever, and necessitates prompt intervention. Its etiology is often multifactorial. Therapy of ACS is determined by its severity and may include incentive spirometry, supplemental O_2 if hypoxic, broad-spectrum antibiotics, transfusion/erythrocytapheresis, serial bronchoscopy and mechanical ventilation.

(3) — Limb and joint pain usually are due to a vaso-occlusive event, but one must differentiate limited mobility due to pain from neurologic deficit. Suspicion of neurologic deficit (e.g. hemiparesis, asymmetry in muscular tone, slurred speech/cranial nerve abnormality), should prompt immediate intervention and investigation of a possible cerebral vascular accident. Osteomyelitis (often with *Salmonel-Ia*), should be considered when focal tenderness, swelling or fluctuance and fever are present. Joint effusion and severely limited range of motion with fever can be caused by septic arthritis. Consider avascular necrosis of the femoral or humeral heads with chronic or recurrent pain localized to the hip or shoulder.

(4) — Common diagnoses for normal children with abdominal pain should be considered, especially if surgical intervention is needed. Splenic sequestration is associated with increasing splenomegaly and a >2 g/dl decrease in Hb; thrombocytopenia, shock and an adequate reticulocyte count are frequent. Serial ultrasound studies estimating splenic volume may be helpful. Constipation secondary to opioid analgesics may cause left sided or generalized abdominal pain. (5) — Dactylitis ('hand-foot syndrome') is painful swelling of the hands and feet secondary to infarction of the small bones. It can be limited to a single digit or be generalized to all four extremities. This vaso-occlusive event can be recurrent but is seen almost solely in infancy.

(6) — Priapism often starts at night and can be continuous or intermittent/stuttering. Timely detumescence is necessary to prevent future impotency secondary to fibrosis. Improvement should be observed within 24–36 h but complete resolution may require 5–10 days. Initially provide analgesia and hydration with progression to exchange transfusion/erythrocytapheresis if prolonged. Direct corporeal aspiration or irrigation with α -adrenergic agonists can be attempted by experienced personnel, while surgical corpus cavernosal shunting should be considered only if rigid tumescence persists despite exchange transfusion or erythrocytapheresis.

(7) — Factors that aggravate or heighten sensitivity to pain include anxiety, cold exposure/hypothermia, and dehydration, Laboratory evaluation: CBC, differential, reticulocytes with comparison to baseline values. Presenting signs and symptoms dictate additional studies. Transfusion is not indicated in an uncomplicated vaso-occlusive painful episode but obtain a type and screen and determine if the patient's RBC phenotype is known; this ensures availability of blood product and a reduced risk of allo-immunization (which can be a serious problem for these children) should complications require transfusion. No empiric radiographic investigations are required. CXR to R/O ACS is indicated with hypoxia or pulmonary symptoms. If CVA is suspected, delay MRI/MRA until therapeutic exchange transfusion/erythrocytopheresis is performed. Dehydration should be corrected with bolus isotonic fluid administration. Maintenance fluids should be 150% of normal maintenance, using 0.25-0.5 normal saline to prevent intracellular dehydration associated with hypernatremia (goal serum Na 130–135). When concerned about excessive hydration (e.g. suspicion of ACS, CVA or aplastic crisis), use moderate fluid administration to 75-100% maintenance to prevent complications of overhydration (e.g. pleural effusions, pulmonary edema, cerebral edema). Intravenous is the preferred route of fluid administration, but total fluid intake should include i.v. plus p.o. Empiric supplemental O₂ is not indicated in an uncomplicated painful episode unless evidence of hypoxia, tachypnea or dyspnea.

(8) — Vaso-occlusive pain is episodic, severe and should be considered a medical emergency. Analgesia is instituted quickly in a stepwise approach. Nonpharmacological treatment includes relaxation techniques, diversion and heating pads. Acetaminophen or NSAIDs may control mild pain and then weak opiods (e.g. codeine, oxycodone) are added. Stronger opioids (e.g. morphine, fentanyl, hydromorphone) are the mainstay of treatment of more severe pain, in combination with acetaminophen, NSAIDs and other adjuvant agents. Ambulatory treatment commenced early in an episode may abort debilitating pain and reduce hospitalization and school absence. Failure to achieve relief at home with oral hydration and analgesia necessitates parenteral opioid therapy. Patients may become tolerant to opioids so dosage should be titrated to effect. Physical dependence on opioid medication should never be mistaken for psychological dependence/addiction. As pain recedes, the opioid dosage can be tapered without withdrawal. Opioid toxicity includes hypoventilation and atelectasis (incentive spirometry required), constipation (stool softeners and cathartics required), nausea (antinauseants), urinary retention and pruritus (antihistamines and, if necessary, low-dose naloxone infusion).

Selected reading

Benjamin LJ, Dampier CD, Jacox AK, Odesina V, Phoenix D, Shapiro B, Strafford M, Treadwell M: Guideline for the Management of Acute and Chronic Pain in Sickle-Cell Disease. Glenview, APS Clinical Practice Guidelines Series, No 1, 1999.

Bruno D, Wigfall DR, Zimmerman SA, Rosoff PM, Wiener JS: Genitourinary complications of sickle cell disease. J Urol 2001; 166:803–811.

Frush K, Ware RE, Kinney TR: Emergency department visits by children with sickle hemoglobinopathies: Factors associated with hospital admission. Pediatr Emergency Care 1995;11:9–12.

Yaster M, Kost-Byerly S, Maxwell LG: The management of pain in sickle cell disease. Pediatr Clin N Am 2000;47:699–710.

Zimmerman SA, Ware RE, Kinney TR: Gaining ground in the fight against sickle cell disease. Contemp Pediatr 1999;14: 154–177.

National Institutes of Health, National Heart, Lung, and Blood Institute: Management and Therapy of Sickle Cell Disease, ed 3. NIH Publ 96-2117. Available at: http://www.nhlbi.nih.gov/health/prof/blood/sickle/sickmt.pdf

Evaluation and management of anemia in sickle cell disease

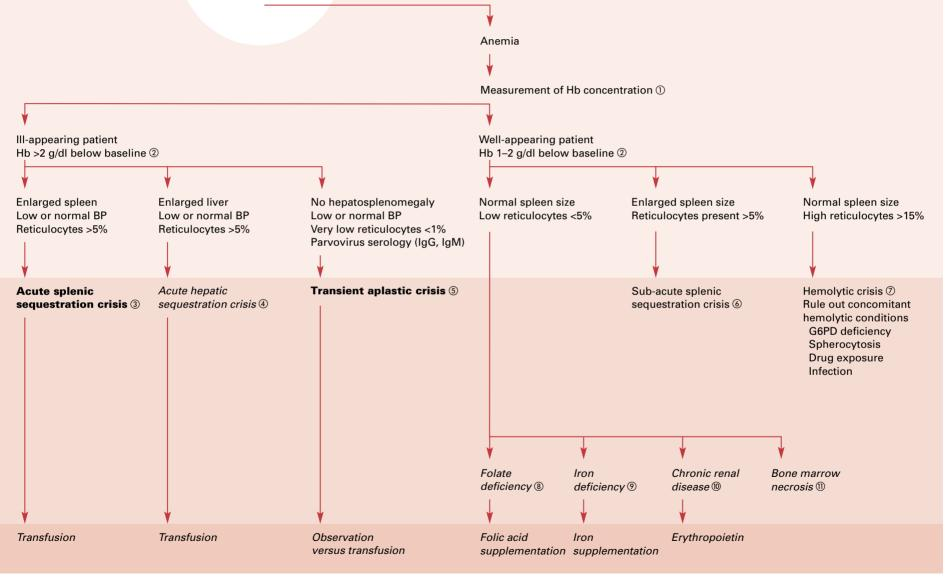

 \bigcirc — Although the degree of anemia in sickle cell disease is extremely variable among affected individuals, in any given patient the steady state Hb concentration after the age of 1 year, reticulocyte count, and degree of hemolysis are relatively constant. Measuring Hb concentration and comparing it with the baseline level is the first step to identifying an exacerbation of anemia.

O — Exacerbation of the usual degree of anemia is defined as a drop of more than 2 g/dl, or an absolute Hb concentration of less or equal to 5 g/dl. Patients with a slow and steady Hb drop are more stable than those with an acute drop who might present with shock.

(3) — Acute splenic sequestration crisis (ASSC) is a sudden pooling of a large amount of blood into the spleen leading to acute splenomegaly, profound anemia, hypotension, and in severe cases, hypovolemic shock. Death may occur in a few hours. ASSC usually occurs prior to autoinfarction of the spleen, with the vast majority occurring before 2 years and almost all before 6 years of age. ASSC is less common in HbSC disease, but may occur in older patients, since splenomegaly persists into adulthood. ASSC often occurs in association with non-specific viral or bacterial infection. Parents should be taught to palpate the spleen regularly, and seek immediate medical care if the spleen enlarges. Laboratory findings may include severe anemia with increased reticulocytes and nucleated red cells, an increased WBC with shift to the left, and a decreased platelet count due to platelet trapping. The immediate treatment of ASSC is directed toward correction of hypovolemia and anemia. Isotonic volume support can be used acutely while awaiting blood for transfusion. The goal of transfusion is primarily to prevent shock, not to restore Hb to normal or to the steady state level. After transfusion the spleen shrinks and Hb often increases more than predicted due to the release of trapped RBC from the spleen. ASSC recurs in approximately 50% of cases. Long-term management for recurrent ASSC may include chronic transfusion therapy in the very young patient in order to avoid splenectomy.

④ — Although uncommon hepatic sequestration crisis does occur and is characterized by rapid enlargement of the liver accompanied by drop in the Hb. It should be approached in the same manner as ASSC. (s) — Transient aplastic crisis (TAC) is an exacerbation of anemia due to transient cessation of erythropoiesis, and can occur in all chronic hemolytic anemias including SCD. An acute aplastic crisis is often associated with infection, and parvovirus B19 is the causative agent in most severe cases. Patients present with signs of severe anemia, although the condition is often discovered incidently during an evaluation for febrile illness. If anemia is severe enough the patient should be admitted for observation. The decision to transfuse RBC should be based first on clinical presentation, the degree of anemia, and reticulocyte count. The goal of transfusion is to prevent congestive heart failure and shock, which occurs when the Hb is below 4–5 g/dl. An increased risk of stroke has been associated with severe anemia.

Splenic sequestration is not always acute, but it can be subacute and even chronic. Splenomegaly associated with anemia and thrombocytopenia may be evidence of a subacute or chronic splenic sequestration. Close clinical observation and monitoring of the Hb concentration are mandatory. Many of these children eventually require splenectomy.

⑦— Hyperhemolytic crisis is very unusual, but may ensue in association with certain drugs, acute infection or G6PD deficiency. Patients show increased scleral icterus and may have abdominal pain, fall in Hb, increased reticulocyte count and bilirubin. After several days hemolysis subsides.

(8) — Folate deficiency as a cause of exaggerated anemia is a very rare event in the USA, but common worldwide. Nevertheless, it is a common practice to prescribe folic acid 1 mg to patients with SCD unless they have adequate dietary intake of folate. Macro-ovalocytosis from folate deficiency is difficult to recognize in a patient with recticulocytosis. Hypersegmentation of the neutrophil may provide a clue to the correct diagnosis.

Iron deficiency is not a major problem in SCD. The diagnosis can be established by measuring serum ferritin, and an increase in Hb and MCV in response to iron therapy. Iron supplementation should never be prolonged since iron overload is a common long-term problem in many patients with SCD. The diagnosis should be considered when the MCV falls below the patient's baseline.

Image: CD in older patients is associated with chronic renal disease. As a consequence of chronic renal failure, erythropoietin (Epo) production is impaired for the degree of the anemia. It is well established that administration of recombinant erythropoietin improves severe anemia in SCD patients with renal failure.

(1) — Bone marrow necrosis is a rare event in pediatric patients with SCD, and is typically due to repeated vasoocclusive infarction.

Selected reading

Balkaran B, Char G, Morris JS, Thomas PW, Serjeant BE, Serjeant GR: Stroke in a cohort of patients with homozygous sickle cell disease. J Pediatr 1992;120:360–366.

Goldstein AR, Anderson MJ, Serjeant GR: Parvovirus associated aplastic crisis in homozygous sickle cell disease. Arch Dis Child 1987;62:585–588.

Hemandez P, Dortics E, Espinoza E, Gonzalez X, Svarch E: Clinical features of hepatic sequestration in sickle cell anemia. Haematologia (Budap) 1989;22:69–74.

Kinney TR, Ware RE, Shultz WH: Long-term management of splenic sequestration in children with sickle cell disease. J Pediatr 1991;117:1941–1946.

Powell RW, Levine GL, Yang YM, Mankad VN: Acute splenic sequestration crisis in sickle cell disease early detection and treatment. J Pediatr Surg 1992;27:215–219.

Steinberg MH: Erythropoietin for anemia of renal failure in sickle cell disease. N Engl J Med 1991;324:1369–1370.

Steinberg MH, West MS, Gallagher D, Mentzer W, Cooperative Study of Sickle Cell Disease: Effect of G6PD deficiency upon sickle cell anemia. Blood 1988;71: 748–752.

Vichinsky E, Kleman K, Emury S, Lubin B: The diagnosis of iron deficiency anemia in sickle cell disease. Blood 1981;58:963–968.

Young N: Hematologic and hematopoietic consequences of B19 parvovirus. Semin Hematol 1988;25:159–172.

33

A.E. Kulozik · A. Deters

Polycythemia (erythrocytosis)

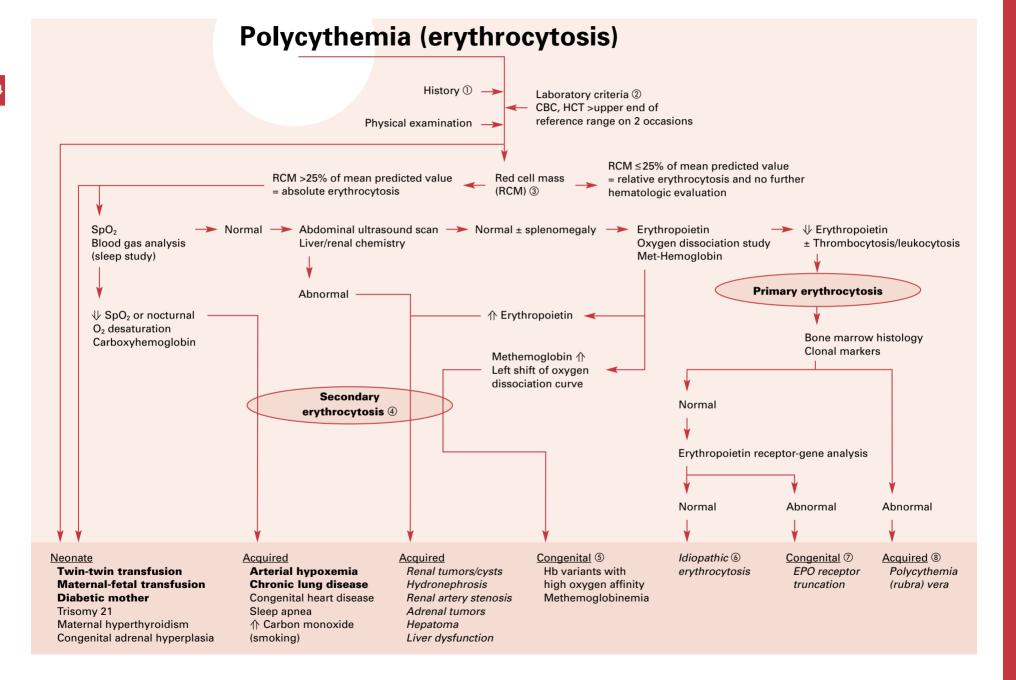

 Consider patient's age; in neonates, ask about delayed cord clamping, maternal diabetes or other causes for chronic fetal hypoxia. Consider symptoms and signs of pulmonary or cardiac disease, such as dyspnea and cyanosis. Note positive family history of erythrocytosis. Dehydration can cause an increased HCT, but since the red cell mass is normal this represents relative and not absolute erythrocytosis.

② — Erythrocytosis should be considered if the HCT is above the upper age related reference range on two separate occasions. Note thrombocytosis and/or leukocytosis as signs of polycythemia vera.

③ — Red cell mass is determined to differentiate between absolute and relative (or apparent) erythrocytosis by ⁵¹Cr- or ^{99m}Tc-red blood cell dilution method. In relative erythrocytosis, HCT is above normal range while red cell mass is not increased, e.g. due to reduced plasma volume. The erythrocytosis in these patients is not a clinical concern, although the cause of decreased plasma volume would be. In absolute erythrocytosis there is a true increase in red blood cell mass which needs investigation. When an underlying etiology of polycythemia is evident (e.g. chronic lung disease, congenital heart disease), evaluation of red cell mass may not be necessary.

(4) — Secondary erythrocytosis is due to an excess of erythropoietin as a manifestation of decreased tissue oxygenation or inappropriate erythropoietin secretion from a tumor. The former occurs as a consequence of decreased renal oxygen supply either due to arterial hypoxemia in chronic lung disease or congenital heart disease or due to impaired renal perfusion, e.g. in renal tumors/cysts, hydronephrosis, and renal artery stenosis. Often serum erythropoietin is increased. Impaired liver function or hepatic tumors can also cause increased erythropoietin levels. Erythropoietin producing adrenal tumors (e.g. adrenocortical carcinoma, pheochromocytoma, hemangioblastoma, e.g. in Hippel-Lindau disease) can cause secondary erythrocytosis.

(5) — Methemoglobinemia or hemoglobin variants with high oxygen affinity lead to decreased tissue oxygenation and therefore to secondary erythrocytosis. Ideally, perform an oxygen-dissociation curve of the patient's hemoglobin. Hemoglobin electrophoresis alone is insufficient, since many hemoglobins with abnormal oxygen affinity co-migrate with HbA and will be overlooked. Consider family studies and molecular genetic studies.

(6) — This heterogeneous group of patients with idiopathic erythrocytosis emerges from those patients with an absolute erythrocytosis without a cause of primary or secondary erythrocytosis. In some patients a cause for secondary erythrocytosis becomes apparent during follow-up.

⑦ — In primary erythrocytosis, erythropoiesis is defective, in contrast to the secondary type, where erythrocytosis is increased in response to increased erythropoietin secretion. Primary erythrocytosis can be caused by truncation of the cytoplasmic portion of the erythropoietin receptor that is responsible for switching off the signal following erythropoietin binding. Erythroid precursor cells are then hypersensitive to erythropoietin leading to erythroid hyperplasia. This condition was shown to be dominantly inherited, but spontaneous somatic mutations have also been recognized. Consider family studies and molecular genetic studies. (3) — Polycythemia (rubra) vera is a myeloproliferative, monoclonal disease that is very rare in childhood. Red cell mass must be increased and other common findings include normal arterial oxygen saturation, splenomegaly, thrombocytosis, leukocytosis and bone marrow hypercellularity. A useful marker is the ability of peripheral blood cell fractions to form endogenous erythroid colonies in the absence of erythropoietin.

Selected reading

Messinezy M, Pearson TC: The classification and diagnostic criteria of the erythrocytosis (polycythaemias). Clin Lab Haematol 1999; 21:301–316.

Nathan and Oski's Hematology of Infancy and Childhood, ed 5. Philadelphia, Saunders, 1998.

Pearson TC, et al: A Polycythemia Vera Update: Diagnosis, Pathobiology, and Treatment. Hematology (Am Soc Hematol Educ Program) 2000:51–68.

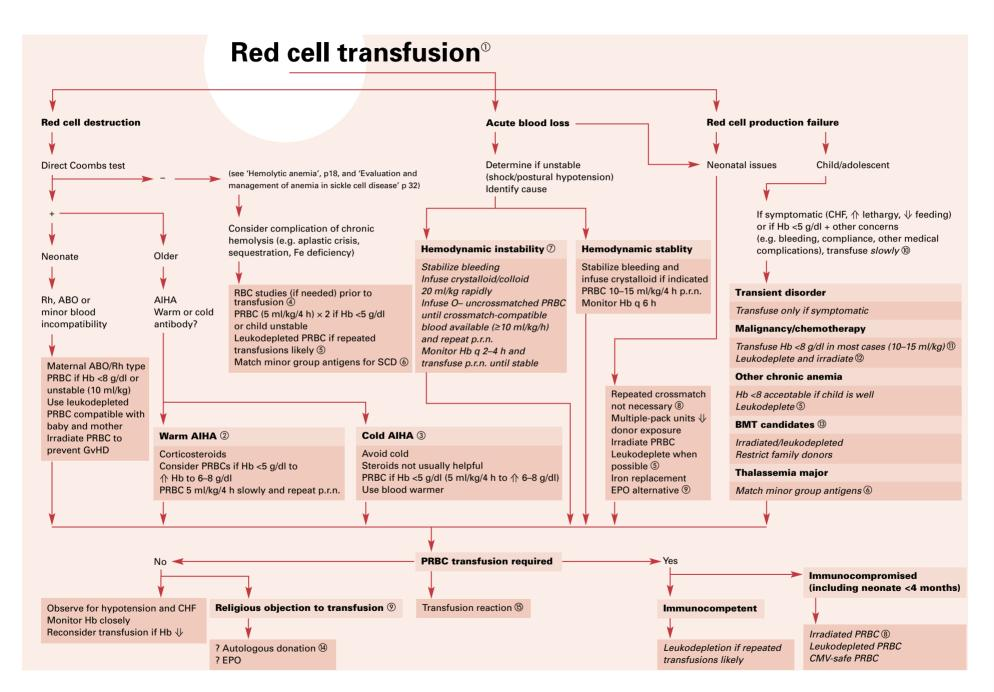

① — PRBC transfusions increase the oxygen-carrying capacity in anemic patients. One unit of PRBC derived from a routine blood donation preserved in CPDA-1 anticoagulant = 250-300 ml RBCs, Hct = 75-80% and shelf life = 35 days. Stored in additive preservatives, Hct = 52-60% and shelf life = 42 days. 10 ml/kg of PRBC should raise the Hb by 2–3 g/dl (0.31–0.47 mmol/l). Leukoreduction of PRBC usually uses special filters, preferably immediately after blood donation rather than before the actual transfusion. Washed PRBC are mainly used to prevent recurrent allergic reactions. Frozen PRBC are used for storage of rare phenotypes or autologous units. Units of blood must be infused within 4 h of leaving the blood bank. With appropriate testing of units, the current estimated risk of infection = 1:1,930,000 for HIV, <1:543,000 for hepatitis C and 1:138,700 for hepatitis B.

② — In warm AIHA, IgG antibodies react at 37°C. RES blockade with prednisone or equivalent, 2–10 mg/kg/day, is the first-line therapy. Transfuse if needed because of the risk of fatal anemia. The antibody usually reacts with Rh-like antigens present on RBCs so an incompatible crossmatch is common. Slowly infuse small volumes of the most compatible units after pretreatment with steroids.

③ — Cold AIHA is usually due to IgM antibodies reactive at 0–30°C, fixing complement and causing hemolysis even after the blood warms centrally to 37°C. When transfusing, use a servotemperature blood warmer to reduce hemolysis of transfused cells.

If the cause of hemolysis is unknown, obtain RBC enzyme, membrane and Hb analyses prior to transfusion so as not to mask the diagnosis once normal cells are transfused.

(5) — WBC depletion using third-generation prestorage leukodepletion filters for blood and blood products is recommended for immunocompromised children, infants who have an immature immune system, and those expected to receive multiple transfusions. The reduction in WBC contamination may decrease febrile reactions, exposure to HLA antigens, and risk of CMV transmission. Frozen, washed red cells eliminate some WBC, but additional time for preparation and loss of RBC volume limit use.

(6) — Patients of African descent have different rates of expression of common RBC antigens. 30% may become alloimmunized from chronic RBC transfusions. Alloimmunization may make it difficult or impossible to find compatible PRBC. To decrease this risk by ~80%, children with SCD should have a full RBC phenotype and should receive PRBC matched for C, D, E, and Kell antigens and any other specific antigen for which they have preexisting antibodies. This should also be done for patients with thalassemia major because they may require life-long transfusions. HbSS patients should be transfused, if necessary, to bring their Hb to 10 g/dl for general anesthesia, but preferably not higher.

⑦ — Massive blood loss requires urgent management of both hypovolemia and anemia. Rapidly infuse crystalloid/ colloid until PRBC are available. If hypotensive, group O Rhnegative uncrossmatched PRBC may be necessary until group-specific or crossmatch-compatible PRBC are available; transfuse 10–20 ml/kg/h if necessary to maintain the Hb level and blood volume. Once stable, slow down to 10–20 ml/kg/4 h as determined by clinical status and Hb. Dilutional thrombocytopenia, coagulopathy and metabolic complications may occur with massive transfusion (>75 ml/ kg/24 h); monitor and correct ionized hypocalcemia due to citrate toxicity. Hypothermia from refrigerated blood can be avoided by using a blood warmer.

(8) — Sick or premature newborns frequently require transfusions. The neonatal immune system typically does not respond to RBC antigen stimulation. If the initial ABO, Rh is compatible and antibody testing is negative, repeat crossmatching and antibody screening is unnecessary prior to subsequent transfusions. The blood bank should divide a compatible unit into multiple small aliquots for infants requiring multiple small volume transfusions which should be irradiated to prevent GvHD and be CMV safe, either prestorage leukodepleted or CMV-negative.

 Recombinant erythropoietin (EPO) support is effective in treating anemia associated with HIV, renal failure, and prematurity. Routine use of EPO in pediatric oncology patients remains controversial.

Image: Constant of the second seco

(1) — Myelosuppressive chemotherapy often requires PRBC support that can prevent GvHD and CMV transmission. In other chronic anemias the Hb may fall lower before PRBC are indicated. Irradiation of blood prevents transfusion-associated GvHD caused by engraftment of donor lymphocytes. Irradiated blood is indicated for fetuses requiring intrauterine transfusions, some neonates and infants up to 4 months, acquired or congenital immunodeficiency states, chemoradiotherapy, hematopoietic stem cell and solid organ transplant recipients, and those receiving blood from HLA homozygous or haploidentical donors including blood relatives.

Image: Bone marrow transplant candidates with aplastic anemia should be transfused only when absolutely necessary to minimize transfusion-induced HLA alloimmunization which complicates engraftment. Hb as low as 5–6 g/dl may be tolerated well. If forced to transfuse, avoid family members who may serve as transplant donors.

() — The medical, ethical and legal issues of religious objections to transfusions (e.g. Jehovah's Witnesses) are complex. The effectiveness of blood substitutes remains unproven. EPO increases hemoglobin but requires 2–3 weeks for a noticeable effect.

(b) — The incidence of transfusion reactions is allergic > febrile nonhemolytic > hemolytic > anaphylactic > septic. Allergic reactions cause pruritus, rash/urticaria and flushing at the infusion site and respond to briefly pausing the transfusion and giving antihistamines. Febrile/nonhemolytic reactions demonstrate fever elevated to >1°C \pm rigors, headache, malaise, and emesis; stop the transfusion, give antipyretics and initiate a blood bank transfusion reaction workup. Hemolytic reactions are characterized by fever, chills, back pain, Hburia, lowered BP, and DIC; stop the transfusion immediately and support BP and renal function with fluids/diuretics/pressors as needed. Blood bank transfusion reaction workup is critical. Septic contamination of blood and especially platelets causes febrile reactions, which can be fatal.

Selected reading

Lumadue JA, Ness PM: Current approaches to red cell transfusion. Semin Hematol 1996;33:277–289.

Roodie PH, Turner ML, Williamson LM: Leucocyte depletion of blood components. Blood Rev 2000;14:145–156.

Sandler SG, Sander DA: Transfusion reactions; in Phatak PD (ed): Medicine., emedicine.com, 2001 (http://www.emedicine.com) White Cell Disorders

L.A. Boxer

Leukocytosis

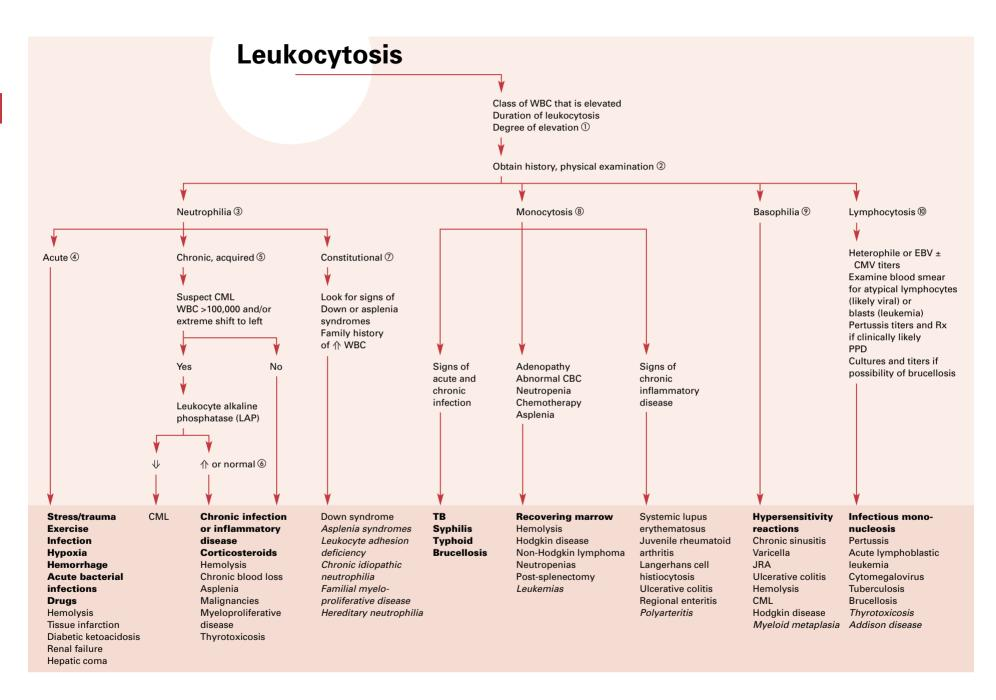

① — To evaluate the patient with leukocytosis, it is important to determine which class or classes of white blood cells are elevated. Next it is important to determine the duration and extent of the leukocytosis. Each blood count should be evaluated on the basis of the absolute number of cells/µl (e.g. the absolute eosinophil count) and *not* on the basis of the differential count percentage. A relatively high percentage of neutrophils may not be abnormal if the total WBC is not high. All normal ranges remain at ± 2 SD of large population samplings. Consideration must be made of the age of the patient because the leukocyte values change during childhood (see tables of normal values). Often the etiology of the leukocytosis will be evident (e.g. acute infection, drugs, trauma) and no specific evaluation is necessary.

② — Once the specific cell type that is elevated is determined, the clinician must review the history and physical examination of the patient and focus on those features that can differentiate the specific diagnosis under consideration.

③ — Neutrophilia refers to an alteration in the total number of neutrophils in the blood that is in excess of about 7,500 cells/µl in adults. During the first few days of life, the upper limit of the normal neutrophil count ranges from 7,000 to 13,000 cells/µl for neonates born prematurely and at term, respectively. It then drops to as low as 4,300 at 2 months of age, reaches 8,000 through most of childhood and then reaches the adult upper limit of 7,500. Africans have somewhat lower neutrophil counts than Caucasians. Neutrophilia arises from a disturbance in the normal equilibrium involving neutrophil bone marrow production, movement in and out of the marrow compartments into the marginating (found along endothelial cells in small blood vessels) and circulating pools, and neutrophil destruction.

④ — Acute neutrophilia occurs rapidly within minutes in response to exercise or epinephrine-induced reactions. It is caused by a shift of cells from the marginal to the circulating pool. Acute neutrophilia also occurs as a consequence of release of marrow cells from the storage pool. This mechanism produces acute neutrophilia in response to inflammation and infection. The neutrophilia arises following an increase in TNF, IL-1 and a cascade of other cytokine growth factors. Glucocorticoids may also cause the release of the neutrophils from the marrow reserve pool as well as slow the egress of neutrophils from the circulation into tissue. Acute neutrophilia is also seen in trauma, tissue infarction associated with sickle cell crisis and burns, hypoxia, diabetic ketoacidosis, renal failure, hepatic coma, hemolytic anemia, and hemorrhage. The specific etiology of the leukocytosis is often evident and usually transient, so further evaluation is often unnecessary. If the leukocytosis persists or increases in severity, evaluation may be indicated.

(5) — In patients with a longer history in whom neutrophilia is acquired, a different list of possibilities than for acute causes of neutrophilia needs to be considered and diagnostic evaluation is indicated more often. Neutrophil production rate can increase severalfold with chronic infections and in response to exogenously administered hematopoietic growth factors (G-CSF and GM-CSF). Chronic inflammation associated with vasculitis, pleuritis, or pericarditis, Hodgkin disease, and a variety of tumors including non-Hodgkin lymphomas initiate chronic neutrophilia. Elevated neutrophil counts can be the presenting sign of chronic myelogenous leukemia, but this is usually suspected on the basis of a profound shift to the left (with metamyelocytes, myelocytes and promyelocytes constituting an average of 25% of the neutrophilic series) and a total WBC usually >100,000/µl. In pursuing the differential diagnosis of chronic neutrophilia, the chemical stain of circulating white blood cell leukocyte alkaline phosphatase is useful. The result is near zero in chronic myelogenous leukemia (CML) and is normal to elevated in reactive secondary neutrophilias. If the result is low, bone marrow aspiration for cytogenetics to detect the chromosomal translocation t(9:22) should be performed to confirm the diagnosis of CML.

(6) — If the leukocyte alkaline phosphatase result is normal or elevated, specific measures to identify or rule out the causes of persistent reactive neutrophilia should be pursued. Chronic infection or inflammatory states (such as autoimmune disorders or inflammatory bowel disease) do this most commonly. Hemolysis and chronic blood loss can result in a mild-to-moderate leukocytosis (usually < 25,000 cells/µl).

⑦ — Sustained moderate neutrophilia occurs with anatomic or functional asplenia and arises from failure to remove circulating neutrophils by the spleen. Down syndrome and familial myeloproliferative disorders are also associated with neutrophilia. Neutrophilia is associated with functional disorders of the neutrophil associated with impaired adhesion or motility such as that found in patients with leukocyte adhesion deficiency types I and II. There is an autosomal-dominant form of hereditary neutrophilia as well as a form of chronic idiopathic neutrophilia.

L.A. Boxer

(8) — The upper range of normal of monocyte counts is 1,900 cells/ μ l in the neonate, as low as 900 at 1 year, and then 1,300 through adolescence.

O — Basophilia occurs when the basophil count exceeds 100–120 cells/µl. Basophilia is a nonspecific sign of a wide variety of disorders and is usually of limited diagnostic importance.

Image: Weight and the second secon

Selected reading

Dinauer MC: The phagocyte system and disorders of granulopoiesis and granulocyte function; in *Nathan DG, Orkin SH* (eds): Hematology of Infancy and Childhood, ed 5. Philadelphia, Saunders, 1998, chapt 22, pp 889–967.

Inoue S: Leukocytosis; in *Jones GR* (ed): Pediatric Medicine. emedicine 2002 (http://emedicine.com).

Stockman JA III, Ezekowitz RAB: Hematologic manifestation of systemic diseases; in Nathan DG, Orkin SH (eds): Hematology of Infancy and Childhood, ed 5. Philadelphia, Saunders, 1998, chapt 54, pp 1841–1892. White Cell Disorders

L.A. Boxer

Eosinophilia

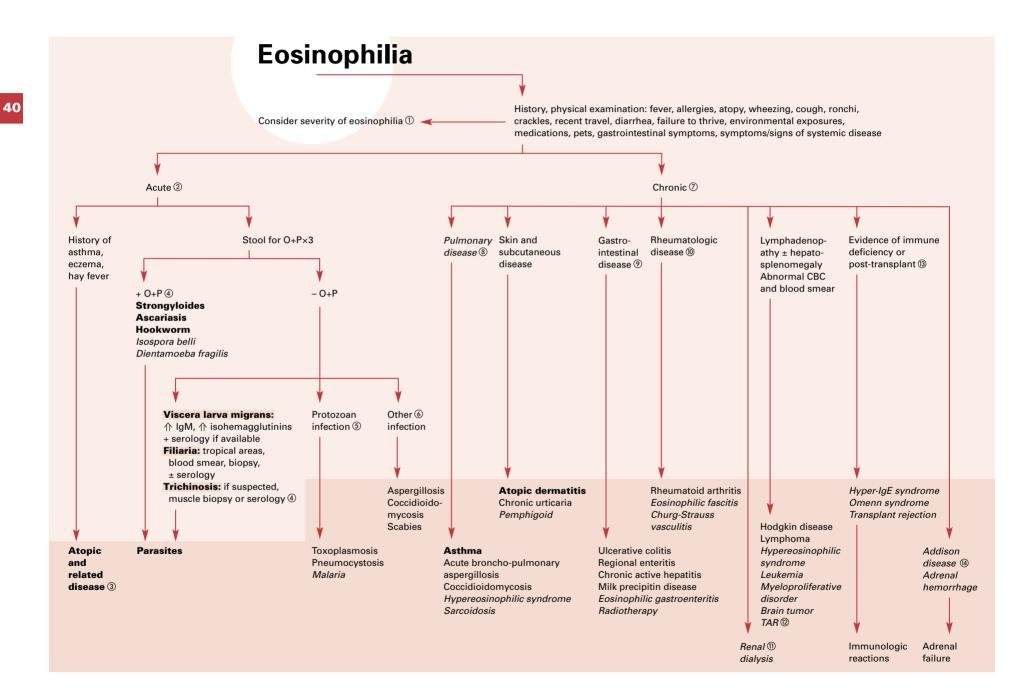

① — Mild eosinophilia (450–1,500 cells/µl) is very common and often transient. When chronic but clearly associated with atopic diseases further investigation may not be necessary. Moderately severe eosinophilia (1,500–5,000/µl) often has no obvious etiology and merits more intensive investigation. Severe eosinophilia (> 5,000/µl) is by far most commonly due to visceral larva migrans, but is rarely due to hypereosinophilic syndrome, and extremely rarely due to leukemia. Occasionally, disorders usually associated with moderate eosinophilia result in severe eosinophilia (e.g. trichinosis, hookworm, drugs, and Hodgkin disease).

② — Patients who present with acute eosinophilia need to be evaluated for the two most common causes, i.e. atopic and related diseases and parasitic infections. Atopic disease is the most common cause of eosinophilia in industrialized countries while parasitic disorders are more common elsewhere.

③ — Allergic rhinitis and asthma are commonly associated with eosinophilia. If the eosinophilia is mild, no further evaluation is usually indicated. Hypersensitivity reaction to drugs and foods is another cause.

④ — Parasitic diseases are extremely common worldwide. Certain parasites including helminths induce greater degrees of eosinophilia than protozoan infestations. The level of eosinophilia tends to parallel the magnitude and extent of tissue invasion especially by larvae. In evaluating the patient with unexplained eosinophilia, geographic and dietary histories are the keys to identifying potential exposure to helminthic parasites. Stool examinations for diagnostic ova and larvae should be performed, and for evaluation of Strongyloides infection, an enzyme-linked immunosorbent assay for antigens should be carried out. For a number of helminthic parasites that cause eosinophilia, diagnostic parasite stages are not present in feces; therefore, an examination of blood and appropriate tissue biopsy material as guided by the clinical findings and history of exposure may be needed to diagnose specific tissue infection including trichinosis, filaria/infections and visceral larva migrans.

Toxocara species causes visceral larva migrans, usually in young children with pica. Most children are asymptomatic but some develop the full-blown syndrome with fever, pulmonary symptoms, hepatomegaly, hypergammaglobulinemia and severe eosinophilia. Isohemagglutinins (anti-A, anti-B) are often elevated. Serologic tests are becoming more widely available, and demonstrate that approximately 5% of US schoolchildren are seroconverted.

(5) — Pneumocystis carinii infection and toxoplasmosis are protozoan infections associated with eosinophilia.

(6) — Allergic bronchopulmonary aspergillosis, coccidioidomycosis, malaria and scabies can cause eosinophilia.

⑦ — Eosinophils can be inappropriately stimulated by activated T cells releasing both IL-3 and IL-5. The eosinophil granule contents irritate and deform the normal structures they come in contact with including vascular walls, endocardial surfaces and mesenchymal tissues. Because of these effects, persistent eosinophilia signifies a serious parasitic infection or other serious disorders that stimulates eosinophilia through generalized T cell activation.

⑧ — Blood eosinophilia can infrequently accompany pleural fluid eosinophilia, secondary to chest eosinophilia including trauma and repeated thoracenteses. Both acute and chronic eosinophilic pneumonia can be seen with allergic bronchopulmonary aspergillosis.

(9) — Eosinophilic gastroenteritis, ulcerative colitis and regional enteritis are often associated with blood eosinophilia. Chronic active hepatitis, milk precipitin disease, and radiation therapy for intra-abdominal neoplasia can engender blood eosinophilia.

Image: Constant of the second seco

① — About one third of patients undergoing chronic hemodialysis develop blood eosinophilia, and, similarly, chronic peritoneal dialysis may cause an eosinophilic peritonitis accompanied with elevated blood eosinophils.

Image: Several immune deficiencies including the hyper-IgE syndrome, Omenn syndrome as well as transplant rejection of lung, kidney and liver are associated with blood eosino-philia.

() — Hypoadrenalism associated with Addison disease and adrenal hemorrhage are associated with blood eosinophilia.

Selected reading

Rothenberg ME: Eosinophilia. N Engl J Med 1998;338:1592–1600.

Rothschild BM: Hypereosinophilic syndrome; in *Oleske JM* (ed): Pediatric Medicine. emedicine, 2001 (http://emedicine.com).

Walsh GM: Human eosinophils: Their accumulation, activation and fate. Br J Haematol 1997;4:701–709.

Weller PF, Bubley GJ: The idiopathic hypereosinophilic syndrome. Blood 1994;83:2759–2779.

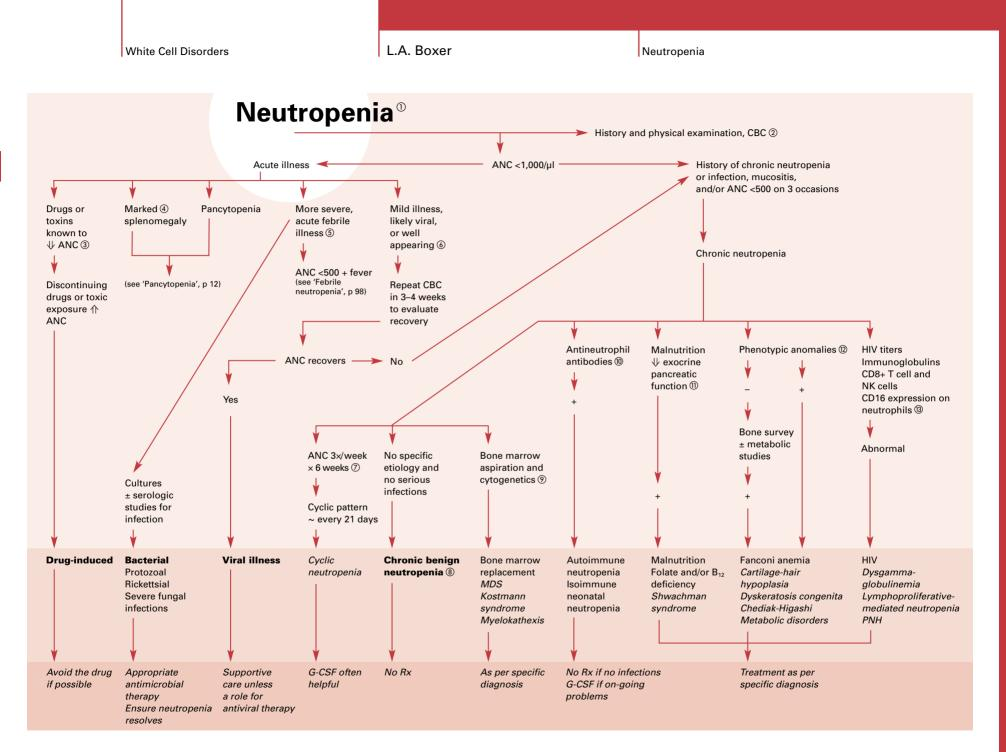

① — Leukopenia results from either neutropenia and/or leukopenia, but neutropenia is much more commonly an important clinical problem. The risks of neutropenia are discussed in *'Febrile neutropenia'* (p 98). Neutropenia is quantified using the absolute neutrophil count (ANC) = WBC × % (band + PMN). Although the lower limit of absolute neutrophil count is 1,500–1,800 at most ages, the risk of serious infection increases when the ANC is <500. Acute neutropenia is generally evaluated when the ANC is <1,000. The more extensive evaluation of chronic neutropenia is usually undertaken when the ANC is <500, in the absence of other clinical clues to a specific etiology. The average ANC is 200–600 cells/µl lower in people of African descent.

② — History and physical examination must consider whether the neutropenia is acute or chronic, occurrence of unexpected infections (cellulitis, abscess, stomatitis, pneumonia, perirectal infections, and the frequency, symptom-free interval, response to treatment), failure to thrive, drugs/toxins, family history of leukopenia or unusual infections. Physical examination focuses on failure to thrive or recent weight loss. Scarred tympanic membranes, postnasal drip or cervical adenopathy suggest chronic respiratory infection. Recurrent cough, wheezing or chest deformity may indicate pulmonary disease. Lymphadenopathy, hepatosplenomegaly, pallor, wasting or weight loss suggests a systemic disease. Gingivitis and aphthous ulcers often accompany chronic neutropenia. Documentation of fevers is important, but rectal temperatures should be avoided because of the risk of initiating perirectal cellulitis. Examine the entire CBC and blood smear.

③ — Drugs frequently cause neutropenia by immune, toxic, or hypersensitivity reactions. While neutropenia is expected with chemotherapy, drug-induced neutropenia usually involves an idiosyncratic reaction. This most commonly involves antimicrobials (penicillins and sulfonamides), antirheumatics (gold, phenylbutazone, penicillamine, ibuprofen), sedatives (barbiturates and benzodiazepines), phenothiazines, and antithyroid drugs. Toxic exposures are uncommon. Very rarely the neutrophil fails to recover after discontinuation of the drug.

④ — Marked splenomegaly (usually at or below the umbilicus) can cause hypersplenism with resulting neutropenia, usually accompanied by moderate thrombocytopenia and anemia. Milder degrees of splenomegaly often accompany many of the illnesses which cause neutropenia.

(5) — Bacterial sepsis frequently causes neutropenia, but also consider that pre-existing severe neutropenia can result in a high risk of bacterial or fungal sepsis. Empiric, broad-spectrum antibiotic therapy may be indicated, particularly if the ANC is below 500 cells/µl. The CBC should be repeated 3–4 weeks later to ensure that the neutropenia was a result of the infection and that it has resolved. If the neutropenia persists, further evaluation may be indicated. (i) — The overwhelmingly most common cause of transient neutropenia is viral infection. The neutropenia may persist for 3–8 days during acute viremia. These patients do not generally require the intensive use of broad-spectrum antibiotics during febrile episodes unless there is evidence suggesting a more chronic and severe form of neutropenia that is not likely to resolve quickly. The most reasonable approach in uncomplicated illnesses is simply to repeat the CBC 3–4 weeks later when the neutropenia has usually recovered. Persistent neutropenia raises the question of hepatitis (A, B or C), HIV, or an alternative, nonviral diagnosis such as autoimmune neutropenia.

 \bigcirc — Cyclic neutropenia is sporadic or inherited often in an autosomal-dominant fashion, and is characterized by regular, periodic (21 ± 4 days) oscillations in the number of peripheral neutrophils from a peak usually <1,900 cells/µl to profound neutropenia. The nadir is often accompanied by fever, stomatitis and cervical adenitis. Most of these children have symptoms, usually cyclical, which prompt further evaluation (including sequential neutrophil counts). These patients have mutations in the neutrophil elastase gene. G-CSF can be helpful in preventing infections.

(B) — No specific diagnosis is established in many children with chronic granulocytopenia. There is often no history of complicating infections in spite of fairly severe neutropenia. This was labeled as chronic benign granulocytopenia of childhood in young children, but most are now believed to have autoimmune neutropenia. There remain many children and young adults who have chronic benign neutropenia who are asymptomatic and no underlying diagnosis is ever established. Occasionally, these are familial.

(9) — Bone marrow replacement with leukemia, lymphoma or metastatic solid tumors that infiltrate the bone marrow more often cause pancytopenia rather than isolated neutropenia. Bone marrow biopsy is invaluable in assessing marrow cellularity, which is markedly diminished in aplastic anemia and myelofibrosis. Severe congenital neutropenia (Kostmann syndrome) is characterized by an arrest in myeloid maturation at the promyelocyte stage of the bone marrow resulting in an ANC less than 200/µl; it is also often caused by mutations in the neutrophil elastase gene. These patients suffer from recurrent severe pyogenic infections, especially of the skin, mouth, and rectum. Marrow cytogenetics is important for diagnosing myelodysplasia. Myelokathexis can also be diagnosed by marrow findings. In general, neutropenia is caused rarely by intrinsic defects in myeloid cells or their progenitors.

Image: This most common cause of chronic neutropenia in infants is identified by the presence of antineutrophil antibody. Most patients have a fairly benign clinical course with few if any infections. Isoimmune neutropenia, analogous to Rh isoimmunization, occurs transiently in neonates and may last for several weeks.

L.A. Boxer

 $\label{eq:product} \textcircled{M} = \mbox{Patients with a history of malabsorption from infancy should be evaluated for Shwachman syndrome; this includes skeletal films (25% have metaphyseal dysplasia), a bone marrow (aspirate, biopsy and cytogenetics), and an evaluation of exocrine pancreatic function. Severe malnutrition can cause neutropenia directly or via folate and/or vitamin B_12 deficiency (the latter two usually associated with anemia or pancytopenia, macrocytosis, macro-ovalocytosis and hypersegmentation of neutrophils).$

0 — Congenital neutropenias can be associated with specific physical findings, bone abnormalities or metabolic diseases (e.g. hyper-glycinuria, methylmalonic aciduria, tyrosinemia).

Image: Second Second

Selected reading

Bernini JC: Diagnosis and management of chronic neutropenia during childhood. Pediatr Clin North Am 1996;43:773–792.

Boxer LA, Blackwood RA: Leukocyte disorders: Quantitative and qualitative disorders of the neutrophil. Pediatr Rev 1996; 17:19–28.

Dale DC, Person RE, Bolyard AA, et al: Mutations in the gene encoding neutrophil elastase in congenital and cyclic neutropenia. Blood 2000;1996:2317–2322. White Cell Disorders

L.A. Boxer

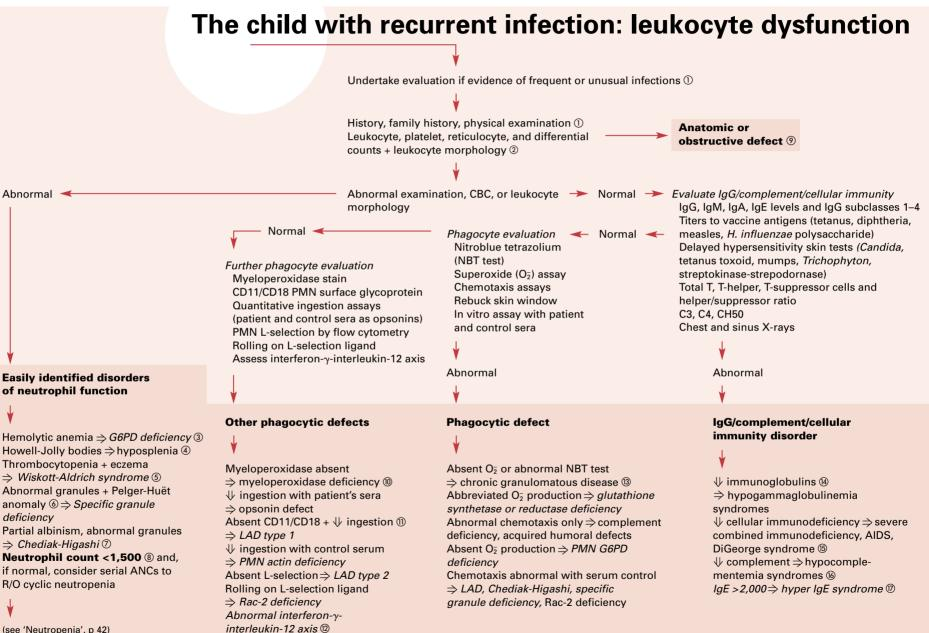

(see 'Neutropenia', p 42)

① — An evaluation should be initiated on patients who have one of the following clinical features: more than two systemic bacterial infections; three serious respiratory infections or bacterial infections per year; presence of an infection at an unusual site; infection with unusual pathogens (*Aspergillus* pneumonia, disseminated candidiasis, or infection with *Serratia marcescens, Nocardia* spp., *Burkholderia cepacia);* infections. In general, the more unusual the individual infection the less frequently it needs to occur before meriting further study. The evaluation is complicated by the knowledge that children with recurrent bacterial and fungal infection seldom have an identifiable defect of leukocyte function.

② — Attention to the values obtained in the complete blood count, differential count and morphology of the neutrophils may indicate some either quantitative or qualitative disorder of the neutrophil. When these studies are normal, the continuing evaluation becomes increasingly complex and dependent upon experienced laboratory support. Many of these tests are bioassays with substantial test-to-test variability. This further emphasizes the importance of carefully selecting which children merit further investigation.

③ — Findings consistent with both hemolytic anemia and recurrent infections with catalase-positive organisms should initiate quantitation of neutrophil G6PD levels. If the activity of G6PD is below 5%, this would be consistent with a variant form of CGD. Although hemolytic anemia due to G6PD is very common, neutrophil dysfunction causing infections is very rare because the level of G6PD must be less than 5% of total.

() — Howell-Jolly bodies observed on peripheral smear in a patient with a history of recurrent bacterial infections with encapsulated organism suggests functional or anatomical asplenia.

(5) — Patients who have a triad of symptoms including recurrent infections involving encapsulated bacteria, hemorrhage secondary to thrombocytopenia and platelet dysfunction, and atopic dermatitis should be evaluated for Wiskott-Aldrich syndrome.

(6) — Patients with a history of recurrent bacterial infections (especially soft tissue abscesses), Pelger-Huët anomaly (2-lobed neutrophil nuclei with a dumbbell shape) and absence of neutrophil specific granules should be evaluated for specific granule deficiency by quantitating absolute levels of neutrophil lactoferrin. ⑦ — Patients who present with a history of recurrent skin infections or more serious infections associated with an albinism-like phenotype should be evaluated for the presence of giant granules in their myeloid cells. If giant granules are present, these patients have features of Chediak-Higashi syndrome.

⑧ — Patients who have a history of recurrent mouth ulcers, gingivitis, and cellulitis and neutropenia should be further evaluated for a severe chronic neutropenia disorder.

(9) — Approximately 10% of children who present with a history of recurrent infections have underlying chronic disease or a structural defect that predisposes them to recurrent infections. Most children with a possible nonimmunologic cause for recurrent infections should undergo laboratory tests such as a complete blood count, chest X-ray, sweat test and cultures of involved sites.

Individuals with a history of recurrent *Candida* infection and diabetes should have their neutrophils evaluated for myeloperoxidase deficiency by performing a myeloperoxidase stain.

Individuals who have a history of delayed separation of the umbilical cord, persistent neutrophilia and a history of recurrent pyogenetic infections should have flow cytometry measurements of CD11/CD18 integrin expression on neutrophils. Individuals lacking expression of CD11/CD18 have leukocyte adhesion deficiency (LAD) type I. In contrast, patients with a history of pyogenic infection, neutrophilia, mental retardation, Bombay red cell phenotype likely have LAD type II. Their neutrophils normally express CD11/CD18 but are unable to express L-selectin on their surface.

0 — Infants presenting with a history of disseminated atypical microbacteria infection, recurrent *Salmonella* infection or fatal BCG infection following vaccination should have evaluation of the interferon- γ -interleukin-12 axis.

(B) — Patients who have recurrent lymphadenitis, hepatic abscesses, osteomyelitis at multiple sites or in the small bones of the hands or feet, or documentation of a family history of recurrent infections or unusual catalase-positive microbial infections suggest the disorder of chronic granulomatous disease. The diagnosis is usually made by using the dye NBT, in which the yellow, water-soluble tetrazolium dye is reduced to the blue insoluble form of formazan pigment by O_2 generated from normal Ig-activated phagocytes. Phagocytes from patients who have chronic granulomatous disease fail to reduce NBT because they cannot produce O_2 .

Individuals with recurrent pyogenetic infections involving multiple sites or organ systems should be evaluated for possible neutrophil dysfunction and opsonic defects involving antibody or complement levels because 80% of patients with primary immune deficiencies also have an antibody deficiency. Tests for antibody function as well as immunoglobulin level determinations are appropriate.

In contrast to the antibody deficiency disorders, defects in T cell function predispose individuals to opportunistic infections. Severe combined immunodeficiency syndrome with diversity of genetic causes and profound deficiencies of T and B cells usually presents in the first few months of life with diarrhea and failure to thrive. Diagnostically, the infant with severe combined immunodeficiency has lymphopenia. The lymphocytes of these children fail to proliferate in vitro when challenged with mitogens. The levels of serum immunoglobulin are low.

Individuals with a history of frequent infection with highgrade pathogens such as pneumococci and findings consistent with glomerulonephritis, vasculitis or systemic lupus erythematosus should have quantitation of C2, C3, C4 and CH50. Patients deficient in C5, C6, C7, C8 or C9 have a higher-than-normal prevalence of gonococcal and meningococcal disease because of a propensity to neisserial infections.

Patients who have a history of severe dermatitis, recurrent infections including pneumonia, staphylococci abscesses and eosinophilia should have IgE levels determined. If the levels exceed 2500 IU, the findings are consistent with hyper IgE syndrome. These patients as well as those with Chediak-Higashi syndrome and specific granule deficiency have impaired chemotaxis.

Selected reading

Boxer LA, Blackwood RA: Leukocyte disorders: Quantitative and qualitative disorders of the neutrophil, part II. Pediatr Rev 1996;17:47–50.

Hagey AE, Sakamoto K: White cell function; in Johnston JM (ed): Pediatric Medicine. Emedicine, 2002 (http://emedicine.com).

Lekstrom-Himes JA, Gallin JI: Immunodeficiency diseases caused by defects in phagocytes. N Engl J Med 2000;343: 1703–1714. P. Ancliff · I. Hann

Lymphadenopathy[®]. 1. Generalized lymphadenopathy

Flu-like symptoms, rhinitis, pharyngitis, malaise, headache ③ Fever expected but not specific Nodes relatively soft, often tender, non- erythematous, rash, mild-to-moderate hepatosplenomegaly Normal CBC or mild leukopenia, ± atypical lymphocytes, normal uric acid ESR often normal if viral illness	eralized adenopathy adenopathy a blood smear, ESR, LDH, a ght loss, night sweat, bond less, progressive node en es firm/rubbery and fixed to ormal CBC, smear, ↑ uric a risk for malignancy acid, Ca, P, K, BUN, CXR ph node biopsy and/or bo rate or biopsy ± cultures rrow studies first if CBC cc bone marrow involvement of - for malignancy le linfection or other inflammatory	wheezin wernth, surrounding erythema ④ uric acid, renal and hepatic function, ± CXR ⑤ a pain largement and/or supraclavicular adenopathy, to skin/underlying tissues ⑧ acid, ↑ LDH, abnormal CXR Still consider malignancy if no other etiology apparent ne marrow unsistent nt) + for malignancy ↑ uric acid, P, K, BUN (see 'Recognition and management of tumor lysis syndrome', p 94) Hodgkin disease ⑧ Non-Hodgkin lymphoma	g, facial , plethora or ea 10 Suggestive of colla disease or chronic Vasculitic rash, arth Symptoms often ch Medication use ± ↑ ESR, abnorma No Leukocyte assays for storage disease if very prominent splenomegaly ③ Positive Storage disease Gaucher	Inflammation uritis/arthralgia hronic I renal function Yes Yes Anti-ds-DNA antibodies and ACE Drug use ® Heumatoid arthritis SLE
Suspicion of malignancy still persists ⑦ Yes No				
Lymph node biopsyTreat/observe as appropriaand/or bone marrowfor the specific infectionaspirate ± biopsyor inflammatory disorder	ite	Chemotherapy ± radiation protocol for each specific malignancy or as per protocol for the specific histiocytic disorder	' Therapy as per spe storage disease	cific Therapy dependent on the specific diagnosis and the individual presentation

① — Lymph nodes are not generally palpable in the neonate. During childhood, nodes are not considered enlarged unless at least 1 cm in diameter for cervical and axillary nodes or 1.5 cm for inguinal nodes. Most children have shotty adenopathy in the cervical, posterior auricular and inguinal areas. Even using these standards, lymphadenopathy is still very common in children and is most often due to routine, uncomplicated intercurrent infections.

② — History should include travel (e.g. tuberculosis, histoplasmosis), possible food contamination (brucella, mycobacterium), pets (cats for cat scratch or toxoplasmosis), medications, allergies, and sexual history (HIV, lymphogranuloma venereum). Fever, drenching night sweats (classically necessitating changing of bedclothes) and weight loss of >10% in the previous 6 months represent the 'B' symptoms classically associated with Hodgkin disease; these are not specific for this disorder, but the latter two particularly necessitate further evaluation.

③ — Generalized (\geq 2 non-contiguous lymph node groups) lymphadenopathy is indicative of systemic disease. Localized enlargement suggests a local cause in the area of drainage. Concomitant splenomegaly suggests a systemic disorder, but this occurs with generalized adenopathy due to malignant or benign disorders. The evaluation of localized lymphadenopathy is continued in the next algorithm, *'Lymphadenopathy. 2. Localized adenopathy'*, p 48.

④ — Tenderness, warmth, and erythema are usually due to bacterial infection. Fluctuance suggests secondary abscess development. These findings are usually localized.

(5) — One of the difficult decisions is which initial laboratory studies to perform. Although the vast majority of minor lymphadenopathy and flu-like symptoms in children are due to minor viral illness, these can be presenting features of leukemia and other malignancies. In a child whose clinical picture is very typical of a viral illness and whose adenopathy is mild, it may be reasonable to simply follow the child without laboratory studies. However, if the history and physical examinations provide any concerns that this may be more than a simple, transient viral illness, laboratorv tests are essential, CBC, blood smear, ESR, LDH, uric acid, as well as renal and hepatic function studies, are reasonable initial screening studies. EBV titers are done if the clinical picture suggests infectious mononucleosis or if a substantial percentage of atypical lymphocytes are noted on blood smear. Clearly, normal blood cell counts and mildly raised transaminases suggest a viral illness whereas depressed hemoglobin and platelet count with 114 WBC would suggest bone marrow infiltration. Examination of the blood film may yield further clues before proceeding to possible lymph node biopsy and/or bone marrow examination. LDH often increases in malignant disorders, but also does in hepatic disease and hemolysis. Elevated uric acid, P and BUN and lowered Ca are components of tumor lysis syndrome and suggest a malignancy. A CXR should be done if there are any chest symptoms, adenopathy surrounding the thorax or concerns about malignancy; it may identify. among others, mediastinal adenopathy due to malignancy. mycobacterium or sarcoidosis. Mediastinal widening on CXR is most likely due to malignancy (see 'Assessment of a mediastinal mass', p 76).

(6) — 'Flu-like' symptoms without weight loss suggests a viral illness. Weight loss (especially >10%) infers a more serious diagnosis such as malignancy, tuberculosis, or HIV infection. The clinical picture, a high WBC or shift to the left and an elevated ESR suggest bacterial infection. Consider TB exposure, high-risk sexual activity, substance abuse, and history of transfusions.

⑦ — No specific diagnosis is established in many children who are presumed to have a viral illness. In such children, the possibility of an underlying malignancy should always be kept in mind. If the adenopathy continues to increase over a 2-week period or fails to resolve over a 6-week period, or there are other changes (e.g. development of a more firm or matted consistency of the nodes, supraclavicular adenopathy, weight loss, night sweats or respiratory distress), biopsy should then be done. (8) — Malignant nodes are often fixed to the skin and/or underlying tissues and the nodes are often large, firm or rubbery and may be matted together. Supraclavicular adenopathy is very concerning and usually indicative of malignancy or other serious pathology. It must be remembered that not all malignant infiltration presents with large lymph nodes. In particular, in acute lymphoblastic leukemia shotty lymphadenopathy can be a presenting feature – clues to this diagnosis will be obtained from the CBC. The lymphadenopathy of Hodgkin lymphoma may wax and wane leading to apparent 'responses' to antibiotic therapy and diagnostic delay. Note that tuberculous nodes can be firm, matted and fixed to surrounding tissues, leading to diagnostic confusion.

 O — Although storage diseases cause adenopathy, massive splenomegaly is usually much more obvious. Contemplation of such a diagnosis without splenomegaly should prompt repeat abdominal examination with splenic palpation beginning in the left iliac fossa.

(1) — A number of drugs can result in lymphadenopathy alone or as part of a systemic lupus erythematosus-like disorder, including phenytoin, isoniazid, hydralazine, dapsone, procainamide and allopurinol.

① — These symptoms suggest mediastinal adenopathy or a mass causing superior vena cava syndrome, or a malignant effusion (see 'Recognition and management of superior vena cava syndrome', p 96).

Selected reading

Ghirardelli ML, Jemos V, Gobbi PG: Diagnostic approach to lymph node enlargement. Haematologica 1999;84:242–247.

Grossman M, Shiramizu B: Evaluation of lymphadenopathy in children. Curr Opin Pediatr 1994;6:68–76.

Sills R, Jorgensen S: Lymphadenopathy. Emedicine Pediatric Medicine 2002 (http://emedicine.com).

P. Ancliff · I. Hann

Lymphadenopathy[®]. 2. Localized adenopathy

History: recent fever, weight loss, night sweats, duration of symptoms, 'B symptoms', recent injuries/wounds/infections/surgery/dental complications, pets, sexual history, recent travel

Examination: involves a single set of nodes or contiguous sets of nodes – size, consistency, warmth, erythema, tenderness, fluctuance, dental disease, rashes, wounds D

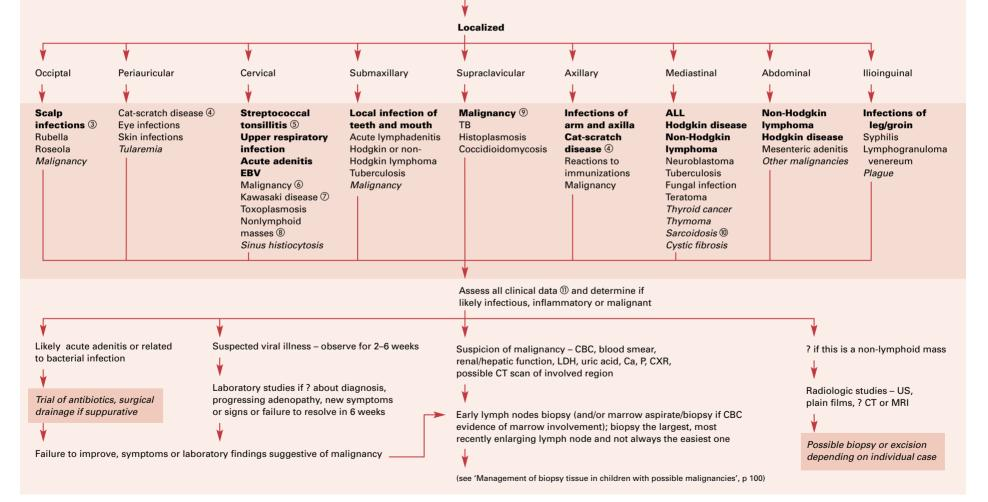

① — History should also include recent wounds or surgery, dermatologic or dental problems, food contamination, recent immunizations or injections, medications, allergies, illicit drug use, pets (e.g. cats for cat scratch or toxoplasmosis or other animals), and sexual history.

② — Normal node size varies with the group of nodes and age. Nodes are not generally palpable in the neonate but often become palpable in the first year. During childhood, nodes are not considered enlarged unless they are at least 1 cm in diameter for the cervical and axillary nodes or 1.5 cm for the inguinal nodes and 5 mm for the epitrochlear nodes. However, cervical lymph nodes up to 2.5 cm in diameter are not uncommon with intercurrent infections. Most children have shotty adenopathy in the cervical, posterior auricular and inguinal areas. Erythema, tenderness, warmth and fluctuance are most often due to bacterial adenitis. Signs of malignant adenopathy are described in 'Lymphadenopathy. 1. Generalized lymphadenopathy' (p 46).

③ — Occipital adenopathy is most often caused by scalp infections, often related to pediculosis capitus, tinea capitis, and secondary infection of seborrheic dermatitis.

(4) — Cat-scratch disease is caused by infection with the organism *Bartonella henselae*, typically following a scratch from a kitten or young cat. A papule develops at the site of the trauma and usually 1–2 weeks later localized lymphadenopathy develops which may persist for several months. A small percentage may suppurate and unless secondarily infected, bacteriological culture is negative. Serological testing is specific and quite sensitive. Lymph node biopsy shows granulomata and organisms (with a Warthin-Starry silver stain). Treatment is not always indicated in the immunocompetent host and needs discussion with the Infectious Disease Department. (s) — Cervical lymphadenopathy is common and is usually due to viral illnesses and group A streptococcal pharyngitis. Acute adenitis, in which the nodes become tender, erythematous and may suppurate, is usually caused by group A streptococcus or *Staphylococcus aureus*.

(a) — Acute leukemias, non-Hodgkin lymphoma, neuroblastoma and rhabdomyosarcoma predominate in this region in the first 6 years of life while Hodgkin disease and non-Hodgkin lymphoma are most common after 6 years of age. 80–90% of Hodgkin disease and 40% of non-Hodgkin lymphoma present with cervical adenopathy. Thyroid cancer, nasopharyngeal carcinoma and fibrosarcoma are much less common.

⑦ — An acute inflammatory condition characterized by combinations of prolonged (at least 5 days) high, often spiking fevers, bilateral conjunctivitis, strawberry tongue and injected nasopharyngeal mucosa, cervical lymphadenopathy, skin rashes, desquamation of the hands and feet, and most seriously coronary arteritis. High-dose aspirin is traditionally given for symptomatic relief. Intravenous immunoglobulin may reduce the frequency of coronary artery abnormalities.

(8) — Nonlymphoid masses can be mistaken for nodes, especially in the cervical region. Examples include cystic hygroma, goiter, thyroid carcinoma, branchial cleft cysts or sinuses, sternocleidomastoid tumors, teratomas, dermoid cysts and hemangiomas.

③ — Supraclavicular lymphadenopathy is very concerning, often indicating a malignant process located in the mediastinum or abdomen. Should baseline investigations prove unremarkable, these children certainly warrant consideration of an early biopsy.

(1) — Sarcoidosis classically presents with bilateral hilar lymphadenopathy. More severe cases also have pulmonary parenchymal infiltration and hypercalcemia. Elevated levels of serum angiotensin-converting enzyme (ACE) are a useful diagnostic pointer. (i) — Nodes larger than 1 cm, particularly in the cervical region, are usually due to common viral and bacterial illnesses. In these instances the nodes usually decrease in size within 2-6 weeks. Adenopathy persisting for more than 6 weeks or continuing to increase for more than 2 weeks is concerning, and biopsy should be considered in the absence of an established etiology (e.g. EBC, CMV). Firm nontender nodes are more likely malignant while nodes enlarged due to infection or inflammation are often tender. warm and may have overlying erythema and fluctuance. If there is concern in the clinical evaluation of malignancy. the studies noted should be obtained. Pancytopenia, neutropenia, thrombocytopenia, more-than-mild anemia, elevated LDH, P and uric acid are all red flags for malignancy and alone may justify lymph nodes biopsy. Mild anemia is common in infectious adenopathy. The location of the enlarged nodes is also important in considering biopsy: isolated low cervical and/or supraclavicular adenopathy is more likely to be malignant than high cervical adenopathy. However, biopsies of enlarged lymph nodes in the asymptomatic child have a low vield. The biopsy should usually examine a recently enlarging node and not the easily reached most superficial one.

Selected reading

Ghirardelli ML, Jemos V, Gobbi PG: Diagnostic approach to lymph node enlargement. Haematologica 1999;84:242–247.

Grossman M, Shiramizu B: Evaluation of lymphadenopathy in children. Curr Opin Pediatr 1994;6:68–76.

Sills R, Jorgensen S: Lymphadenopathy. Emedicine Pediatric Medicine 2002 (http://emedicine.com).

P. Ancliff · I. Hann

Splenomegaly

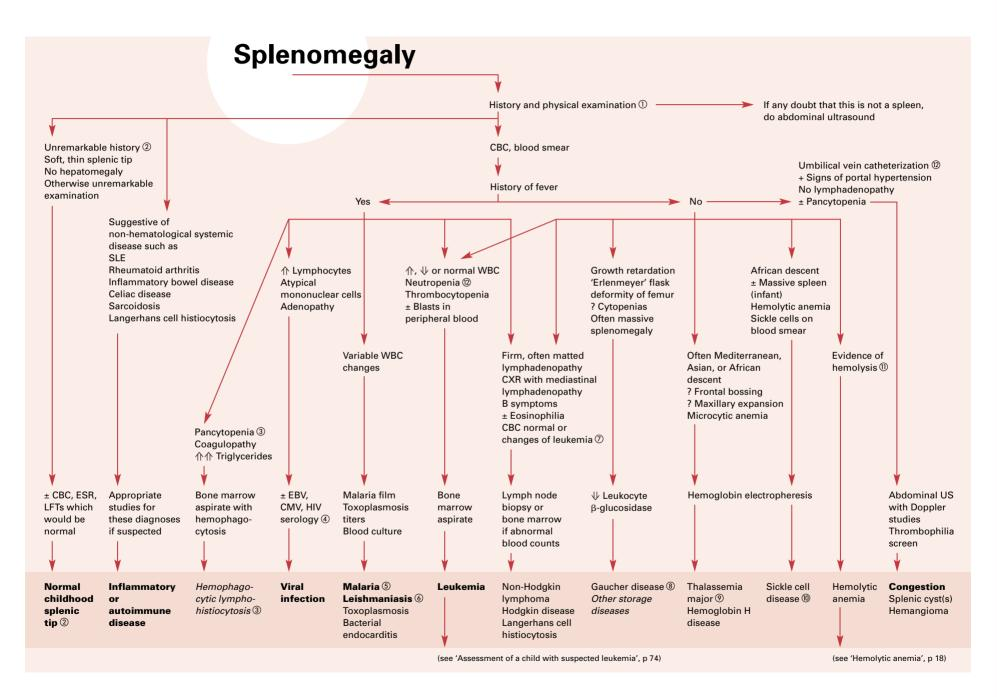

① — Massive splenomegaly, defined as a spleen below the level of the umbilicus, has few causes in children – splenic sequestration in sickle cell disease, thalassemia major, Gaucher disease and, occasionally, leukemia or portal hypertension. The causes of lesser degrees of splenomegaly are innumerable and require careful history and examination before extensive laboratory investigation. A very firm spleen is more consistent with non-infectious etiologies. Caution should be observed in assuming that a left upper quadrant abdominal mass is a spleen. Retroperitoneal tumors (neuroblastoma and Wilms tumor) can be mistaken for a spleen. Abdominal ultrasound can distinguish splenic from nonsplenic masses if in any doubt.

② — A soft, thin spleen tip can be palpated in 15% of neonates, 10% of healthy children and 5% of adolescents and is not indicative of any pathological process. Baseline investigations, particularly if there are other clinical concerning issues, should include a CBC, ESR, and kidney and liver profiles; however, a soft spleen tip in an otherwise well child does not always necessitate further investigation. Associated hepatomegaly can occur in most disorders causing splenomegaly, but would not be expected in the well child with a palpable spleen tip.

③ — A rare but important diagnosis as prompt treatment can be life-saving. Hemophagocytic lymphohistiocytosis is divided into primary – an autosomal-recessive disease that typically has a florid presentation in infancy, and secondary – (sporadic) that occurs at an older age. The diagnosis is made by the combination of peripheral cytopenias, bone marrow hemophagocytosis, coagulopathy (with hypofibrinogenemia predominating), ↑ ferritin (may be ↑↑↑) and ↑ fasting triglycerides. The primary form requires bone marrow transplantation for cure.

④ — Serologies are often not necessary in mild cases, so clinical judgement should be used. HIV should be considered with appropriate risk factors or chronicity.

(5) — Hyper-reactive malarial splenomegaly syndrome, formerly known as tropical splenomegaly, occurs widely throughout Africa, India and SE Asia and is probably caused by an immune 'over-reaction' to chronic malaria infection. It is characterised by massive splenomegaly, weight loss, \Uparrow anti-malaria antibody titres, \Uparrow serum IgM and a slow resolution with prolonged anti-malarial prophylaxis. (6) — Visceral leishmaniasis (Kala-Azar) is caused by protozoan organisms belonging to the *Leishmania donovani* complex transmitted by various species of sand fly. Visceral Leishmaniasis involves the liver, spleen, bone marrow and lymph nodes, and can be acquired on a short vacation to an affected area. Incubation is typically 1–3 months. Diagnosis is based upon identification of 'L-D bodies' in macrophages in the bone marrow or specific serology. Relatively easily treated in the immunocompetent host but can be much harder to eradicate in the immune suppressed.

⑦ — Sixty percent of children with ALL present with fever. Most have neutropenia, anemia and thrombocytopenia, and half of them have elevated WBCs. Those with low WBC counts may not have blasts in the peripheral blood. Children with lymphadenopathy due to non-Hodgkin lymphoma can also present with marrow involvement. The distinction between these disorders is ill defined, with many using the arbitrary criteria of more than 25% of blasts in the marrow as signifying leukemia and not lymphoma. With marrow involvement it may be possible to diagnosis the lymphoma using pathology and flow cytometry on bone marrow, avoiding lymph node biopsy.

8 — Gaucher disease is divided into 3 subtypes and is due to deficiency of the enzyme ß-glucosidase (glucocerebrosidase). Large lipid-filled macrophages (Gaucher cells) accumulate in the bone marrow, spleen and liver. Type I (
 prevalence in Ashkenazi Jews) is the most common and leads to splenomegaly which may be massive by adolescence. Hypersplenism (pooling of cellular components of blood within the spleen) is common. Bony abnormalities are caused by lipid accumulation in the bone marrow. The diagnosis is now established based on leukocyte β-glucosidase activity and no longer requires bone marrow examination. Types II and III are much rarer and are characterized by progressive neurological disease (absent in type I) and an extremely fulminant course. Replacement recombinant enzyme therapy (Cerezyme®) is now available and has produced benefit in type I disease. Niemann-Pick type B, Hunters and Hurlers disease are other rare causes of splenomegaly secondary to infiltration because of metabolic enzyme deficiency.

O — Untreated β -thalassemia major and intermedia can lead to massive splenomegaly, secondary to extra-medullary hematopoiesis. Hypertransfusion (typically aiming to keep the nadir Hb >10 g/dl) suppresses the extramedullary hematopoiesis and may reduce the splenomegaly. The carrier state of either α - or β -thalassemia minor is not associated with splenomegaly. The more severe forms of α -thalassemia (hemoglobin H disease and α -thalassemia major) are associated with splenomegaly.

0 — The spleen removes damaged red cells and thus is often palpable in the early years of life in a child with sickle cell disease. However, by adulthood the spleen has been replaced by a fibrous nubbin secondary to multiple vasoocclusive events – auto-splenectomy. Splenomegaly can persist into adulthood in patients with hemoglobin S-C disease and sickle cell β -thalassemia. Splenic sequestration crisis involves the sudden pooling of a large proportion of the blood volume in the spleen of infants with sickle cell disease with consequent and often massive splenomegaly; it can be rapidly fatal if not recognized and treated promptly. Parents should be taught splenic palpation to allow for early recognition and treatment.

① — Jaundice in the absence of any overt liver disease can be an early indicator of hemolysis. Pallor and anemia are usually noted. The hyperbilirubinemia is unconjugated (see 'Hemolytic anemia', p 18).

Selected reading

Hall GW, Hann IM: Investigating splenomegaly. Curr Paediatr 1998;8:220–224.

Hoie W, Sills R: Splenomegaly. Emedicine Pediatric Medicine, 2002 (http://emedicine.com).

Kumar M: Tropical splenomegaly. Emedicine Pediatric Medicine, 2002 (http://emedicine.com).

P. de Alarcon · M.J. Manco-Johnson

Evaluation of a child with bleeding or abnormal coagulation screening tests



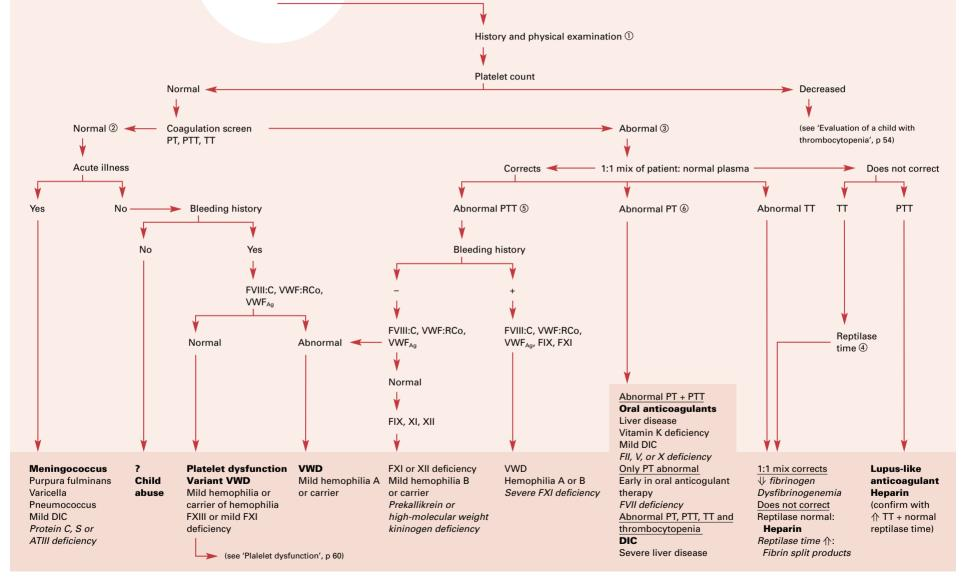

1) — Bleeding in a child can present as petechiae, purpura, epistaxis/mucosal bleeding, hematomas, gastrointestinal and genitourinary bleeding, excessive bleeding with procedures and surgery, as well as intracranial hemorrhage. Other children present with an incidental abnormal coagulation screen, often during presurgical screening, in the absence of clinical bleeding. Consider a platelet or vascular disorder if the bleeding is mucosal in nature or a clotting factor deficiency if it consists of deep-seated hematomas or hemarthroses. Nosebleeds and menorrhagia are the most common manifestations of von Willebrand disease (VWD). A family history of bleeding in only males suggests hemophilia A or B. A palpable, purpuric rash with the typical lower extremity predominance suggest the vasculitis of Henoch-Schönlein purpura. Less well localized rashes are often seen in viral illnesses, but an acutely ill child with a purpuric rash should be assumed to have meningococcemia or other bacterial septicemia until proven otherwise; although these children may develop DIC with low platelets and abnormal coagulation screen this often is not the case. A purpuric rash which becomes necrotic suggests purpura fulminans due to viral or bacterial infection, or a deficiency of a natural anticoagulant (protein C, S or antithrombin). Organomegaly suggests an infiltrative process: either malignancy or a storage disease.

2 — A normal platelet count and normal coagulation screen suggests several disorders. If there is an acute illness consider purpura fulminans or mild DIC with infection. If the bleeding history is negative and the child is healthy consider the possibility of a bruising in a normal, active child, or the possibility of child abuse; the appearance of linear bruises or burns is strongly suspicious of abuse. If there is a past history of bleeding consider VWD and obtain factor VIII coagulant (FVIII:C), ristocetin co-factor which is the functional von Willebrand factor assay (VWF:RCo), and von Willebrand antigen (VWF_{Ag}) activities. FA100 closure time, if available, may provide an indicator of VWD and other platelet dysfunctions that is more accurate than the bleeding time (see 'Platelet dysfunction', p 60). Mild hemophilia or a hemophiliac carrier may present with normal coagulation studies and a positive history; the PTT may not prolong until the factor level is <30% (normal ~50-150%) so mild deficiencies may be missed. Factor XIII deficiency is a rare coagulation disorder that presents with umbilical stump hemorrhage, soft tissue hematomas and poor

wound healing, but normal coagulation screen; a specific assay is required for this diagnosis. Vascular disorders causing purpura include Henoch-Schönlein purpura, infections, collagen vascular diseases, and collagen deficiencies (Ehlers-Danlos syndrome and Marfan syndrome).

3 — Normal platelet count and abnormal coagulation screen suggests a clotting factor deficiency or an anticoagulant. Repeating the abnormal test with a mixture of 1 part of patient plasma with 1 part normal plasma will normalize the test when a deficiency of a factor is present, but the screening test will remain abnormal after mixing if an anticoagulant is present. Lupus-like anticoagulants in children are frequent and transient postviral asymptomatic autoimmune reactions. Rarely, they cause thromboembolic disease and even less often bleeding problems. Lupus-like anticoagulants usually prolong the PTT. In the rare child in whom the anticoagulant results in acquired prothrombin deficiency, a bleeding tendency occurs and the PT is prolonged. The presence of a lupus-like anticoagulant should be confirmed by other phospholipid correction studies, including the platelet neutralization test and the Russell Viper venom test (RVVT). Heparin in the patient, or more often simply contaminating the sample, is frequent in the hospital setting.

④ — If heparin is present in the patient (or simply the laboratory sample), the TT will always be prolonged if the PTT is (the PT may be but is less sensitive to heparin). The reptilase (or Ancrod) time utilizes a snake enzyme which performs exactly like thrombin except that it is not inhibited by heparin. Therefore, a prolonged TT and a normal reptilase time confirm the presence of heparin. Prolongation of both the TT and reptilase times are consistent with a fibrinogen defect or increased FSP.

(5) — If the coagulation screening test corrects with a 1:1 mix of patient and normal plasma, there is a factor deficiency. A markedly abnormal PTT with no history of bleeding suggests factor XII deficiency. Mild abnormalities of the PTT alone are most often due to vWD, given the 1% incidence of this disorder in the general population, but can also be due to mild factor deficiencies in mild hemophilia A or B or in carriers, or due to factor XI deficiency. Severe prolongations of the PTT due to factor deficiencies are usually due to hemophilia, but consider DIC in acutely ill patients.

⑥ — A prolonged PT is usually associated with a prolonged PTT, most often due to oral anticoagulants, liver disease, and vitamin K deficiency, and rarely to isolated deficiencies of factors II, V or X. The TT will be normal with oral anticoagulants and vitamin K deficiency, but may be abnormal in liver disease because of hypofibrinogenemia and/or elevated FSP. Rare isolated factor VII deficiency can cause an isolated prolongation of the PT, but this is usually seen at the beginning of oral anticoagulation therapy or vitamin K deficiency; FVII, which is only measured by the PT, falls much faster (half-life 3–6 h) than the other vitamin K- and hepatic-dependent factors. Prolongation of the PTT should be noted within 24–48 h. An abnormal TT suggests heparin effect or fibrinogen defects.

Selected reading

Brogan PA, Raffles A: The management of fever and petechiae: Making sense of rash decisions. Arch Dis Child 2000;83:506–507.

Cohen AJ, Kessler CM: Treatment of inherited coagulation disorders. Am J Med 1995;99:675–682.

Leung AK, Chan KW: Evaluating the child with purpura. Am Fam Physician 2001;64:419–428.

Saulsbury FT: Henoch-Schonlein purpura in children: Report of 100 patients and review of the literature (review). Medicine 1999;78:395–409.

Wells LC, Smith JC, Weston VC, Collier J, Rutter N: The child with a non-blanching rash: How likely is meningococcal disease? Arch Dis Child 2001;85:218–222.

Werner EJ: von Willebrand disease in children and adolescents (review; 131 refs). Pediatr Clin North Am 1996; 43:683–707.

M. Cris Johnson · P. de Alarcon

Evaluation of a child with thrombocytopenia

Evaluation of a child with thrombocytopenia

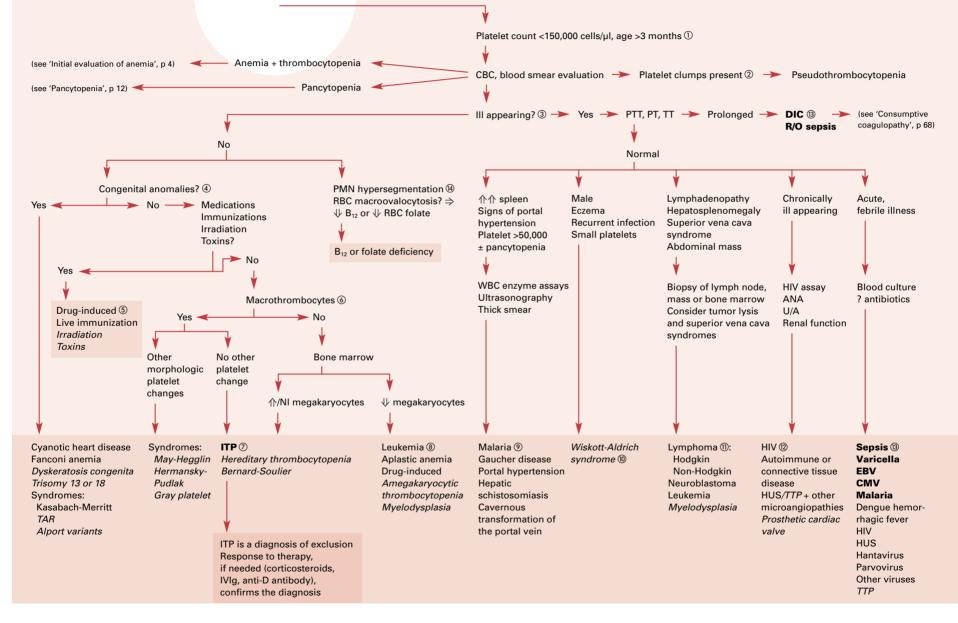

① — For infants <3 months of age, see 'Thrombocytopenia in the well neonate' (p 56). Assess bleeding manifestations including bruising, petechiae, epistaxis, and menorrhagia, as well as travel, immunizations, HIV risk factors, diet and medications. Extensive petechiae and mucosal bleeding are indicators of greater hemorrhagic risk. Look for congenital malformations, joint or skin changes, adenopathy, and hepatosplenomegaly.

② — Spurious thrombocytopenia (TP) is usually caused by in vitro platelet clumping in anticoagulant and occurs in about 1/1,000 samples. Platelet clumps are noted on blood smear. Spurious results also occur if platelets aggregate in the syringe before reaching the anticoagulant, especially with difficulty obtaining the specimen. If suspected, obtain a new sample.

③ — It remains difficult to easily distinguish disorders of platelet destruction and production. Newer studies, such as reticulated platelets may be helpful, but are not widely available. Bone marrow examination may still be difficult to interpret. Practically, it is more helpful to simply consider whether the child appears ill or well.

④— Several disorders, mostly rare, are associated with congenital anomalies. Children with congenital cyanotic heart disease may have moderate TP. Kasabach-Merritt svndrome is consumptive coagulopathy in a cavernous hemangioma. Although the hemangioma is usually obvious, it may be hidden in the viscera. Hemangiomas can resolve spontaneously, but corticosteroids and interferon may hasten involution. Radiation therapy is rarely used because of growth impairment and disfigurement. Compression or excision may be associated with uncontrollable hemorrhage. Fanconi anemia is a rare autosomal-recessive disorder usually associated with multiple physical anomalies. Mild-tomoderate TP or leukopenia as well as macrocytosis often precedes the eventual pancytopenia. TAR (thrombocytopenia and absent radii) is an autosomal-recessive syndrome with extremity deformity. Dyskeratosis congenita is a rare disorder with multiple anomalies (e.g. nail dystrophy, skin pigmentation, leukoplakia, eyes and teeth) in which TP or anemia precedes what ultimately becomes pancytopenia.

⑤ — Drug-induced TPs are most often due to quinine, quinidine, sulfa drugs, heparin and anticonvulsants. Attenuated vaccines, particularly measles and varicella, can cause mild-to-moderate thrombocytopenia. (i) — Macrothrombocytes are large platelets whose mean platelet volume (MPV) exceed the normal 7–11 fl. Young platelets resulting from rapid turnover are larger, but abnormally large platelets unrelated to platelet age occur in several rare platelet disorders.

(7) — ITP is the most common childhood TP. The usual presentation is acute onset of petechiae and bruising in an otherwise well child, often related to a recent viral infection. CBC shows isolated, marked TP and smear reveals giant platelets. Although it is a diagnosis of exclusion, a well-appearing child who abruptly develops profound TP with an otherwise normal CBC almost always has ITP. Bone marrow studies are not necessary unless the diagnosis is in question or possibly before starting corticosteroids, but would show increased or normal megakarvocytes. Most children have acute, self-limited disease; 90% regain normal platelet counts within 9-12 months. The most serious complication is intracranial hemorrhage (<<1%). Mild-to-moderate disease usually requires no specific therapy. If necessary, treatment options are: IVIG, Rh_o (D) immune globulin (only if the child is Rh+), corticosteroids, and splenectomy. The latter is used only for life-threatening bleeding in acute ITP, but may be used in severe chronic ITP. Platelets are administered only for life-threatening hemorrhage. Most children with chronic ITP ultimately do recover. A minority of children with chronic ITP have an underlying abnormality, such as SLE or HIV. The combination of ITP and autoimmune hemolytic anemia (Evan syndrome) is a much more serious disorder, and is identified by a positive direct Coombs test. ITP often precedes AIHA by months or years. Treatment is often necessarv.

(8) — Bone marrow examination is indicated when no etiology is apparent. If ITP is likely, a marrow aspirate is often sufficient. If marrow involvement is suspected, a marrow biopsy should also be done. Infiltrative marrow disorders commonly present with lethargy, fever, infection, and bone pain; a leukocytosis with blast cells on smear or pancytopenia is usually present. Replacement of normal marrow with blasts confirms the diagnosis, usually leukemia but occasionally a solid tumor. Marrow examination also identifies bone marrow failure; aplastic anemia usually presents with pancytopenia but may initially demonstrate only TP. Rarely, pure megakaryocytic hypoplasia, with isolated TP, occurs due to congenital disease or drugs. Hereditary TP, usually with autosomal-dominant inheritance, often presents with normal-sized platelets and normal numbers of megakaryocytes in the marrow.

(9) — The most common etiologies of hypersplenism (and the appropriate initial studies) include cavernous transformation of the portal vein, cirrhosis, and hepatic schistosomiasis (ultrasonography), malaria (thick smears) and Gaucher disease (leukocyte enzyme assay).

0 — Wiskott-Aldrich syndrome is a rare X-linked recessive immunodeficiency. Splenectomy can improve the TP, but is often followed by overwhelming sepsis and death.

① — These malignancies may present primarily with lymphadenopathy or masses. Pancytopenia is more common but isolated TP occurs.

0 — TP occurs in 5–10% of patients with HIV infection and may be the presenting symptom. The TP may respond to antiviral therapy as well as steroids, IVIG, and splenectomy; the TP can remit spontaneously.

^(B) — Septicemia can cause moderate TP in the absence of DIC. Other infections, particularly viral, cause TP. During acute *Plasmodium falciparum* attacks, the platelet count can fall as low as 10,000–20,000/µl.

() — Vitamin B₁₂ or folate deficiency can present with TP, but PMN hypersegmentation, RBC macroovalocytosis or macrocytosis anemia are almost always present (see *'Macrocytic anemia'*, p 10). TP occurs in Fe deficiency when the microcytic anemia is usually obvious.

Selected reading

Beardsley DS, Nathan DG: Platelet abnormalities in infancy and childhood; in *Nathan DG, Orkin SH* (eds): Hematology of Infancy and Childhood, ed 5. Philadelphia, Saunders, 1998, part 2, chapt 43, pp 1586–1630.

Bussel JB: Autoimmune thrombocytopenic purpura. Pediatr Clin North Am 1990;4:179–191.

Cheerva AC: Kasabach-Merritt syndrome; in *Jones GR* (ed): Pediatric Medicine. Emedicine.com 2002 (http://emedicine.com).

Meideiros D, Buchanan G: Current controversies in the management of idiopathic thrombocytopenic purpura during childhood. Pediatr Clin North Am 1996;43: 757–772.

P. Waldron · P. de Alarcon

Thrombocytopenia in the well neonate

Thrombocytopenia in the well neonate

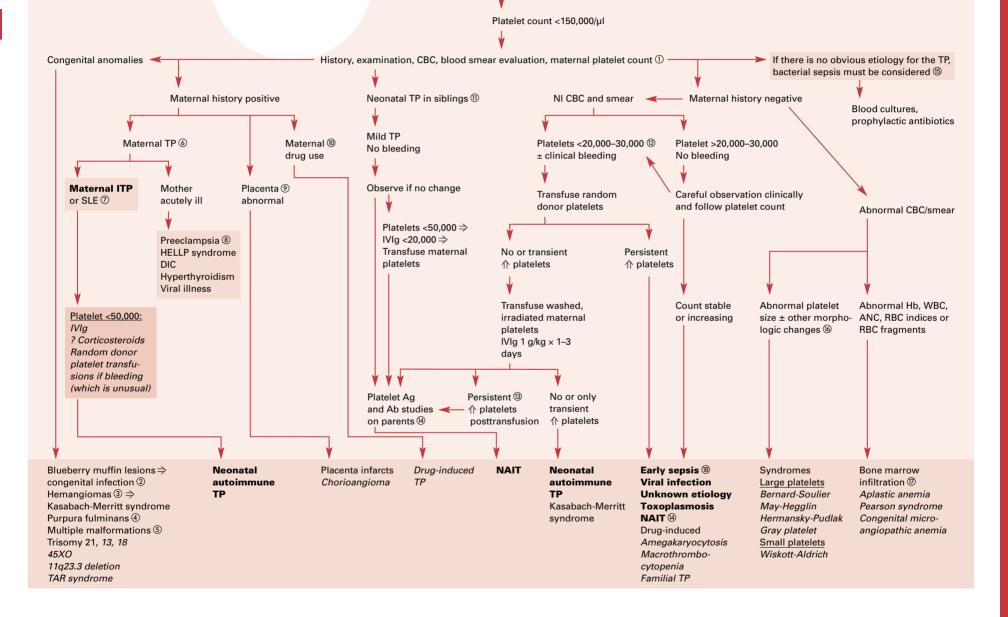

0 — Thrombocytopenia (TP) occurs in 0.5–0.9% of all newborns.

② — 'Blueberry muffin' lesions are palpable blue skin nodules due to congenital infection (e.g. toxoplasmosis, rubella, CMV) and, rarely, congenital leukemia or hemolytic disease.

③ — Kasabach-Merritt syndrome is localized consumptive coagulopathy within a cavernous hemangioma. The hemangioma is usually visible, but can be occult especially within the liver. Bruit may be heard over the site of the lesion.

④ — Purpura fulminans with DIC may be primary due to congenital, severe deficiency of protein C or protein S, or secondary to infection.

(5) — Seven percent of neonates with Down syndrome have TP; this is usually an isolated hematologic abnormality but can be associated with the transient myeloproliferative disorder, acute leukemia or polycythemia. In thrombocytopenia with absent radii (TAR) syndrome, platelets are typically decreased early in the first year of life, and then improve. Fanconi anemia rarely presents in the newborn with TP and absent or malformed thumbs.

(a) — Gestational TP is mild (usually >70,000), asymptomatic, occurs in 5% of pregnant women and is not associated with neonatal TP. It can be confused with more concerning causes for maternal TP.

Maternal ITP can cause neonatal autoimmune TP because of placental transfer of the maternal antibody directed against an antigen on both maternal and fetal platelets. It is among the more common causes of neonatal TP in well infants. The correlation between the maternal and fetal platelet counts is poor. Neonatal platelet counts are usually >50,000. The count often falls after birth to a nadir at days 1–3. Life-threatening hemorrhage is rare. Neither prenatal treatment nor Cesarean section is necessary. Maternal SLE or hyperthyroidism can cause similar autoimmune TP.

(I) HELLP (hemolysis, elevated liver enzymes, low platelets) syndrome or DIC secondary to infection, amniotic fluid embolus, or peripartum hemorrhage in the mother can produce DIC in the infant. A current or past history of infection during the pregnancy may be a clue to TP due to viral or bacterial infection. It remains controversial whether maternal hypertension alone causes newborn TP. O — Chorioangioma or multiple placental infarcts can cause neonatal DIC and TP.

10 — Maternal drug use rarely causes neonatal TP, but causative drugs include anticonvulsants, quinidine, and antineoplastic agents.

① — TP in siblings is suggestive of neonatal alloimmune thrombocytopenia (NAIT), autoimmune TP and the much less common familial forms of TP. If the maternal platelet count is normal, it is most likely due to NAIT. Parental studies (see *note 14*) will confirm the diagnosis.

12 — NAIT is the most common cause of severe TP in otherwise well infants, occurring in ~1/1,000-2,000 births. First pregnancies are affected as frequently as subsequent pregnancies. Antibody to the platelet antigen HPA-1 (PLA1) is involved in 75% of cases involving European descent; 2% of this population does not express the antigen. In people of eastern Asian ancestry HPA-4b is the most frequently identified alloantigen. Approximately 15% of infants at risk (antigen-negative mother and antigen-positive father) develop the disease. Unlike autoimmune TP, the TP (usually <20,000) and clinical manifestations (~20% of these infants develop intracranial hemorrhage, half in utero) are severe. Cranial ultrasonography is used to determine if intracranial bleeding has occurred. TP worsens in the first days of life. Random donor platelets are usually positive for the responsible antigen so they usually survive very transiently. However, maternal platelets are antigen negative and survive normally; these platelets should be gently washed to remove excess antibody and irradiated to prevent GVHD. An alternative is known antigen-negative platelets from a donor other than the mother, but these are not usually readily available. Intravenous IgG is used alone for more moderate TP and, when necessary, along with random donor platelets until maternal platelets are hopefully available; it is not clear that corticosteroids are helpful. The natural history is resolution by 3-4 weeks of age.

Image: The diagnosis of NAIT is presumed if maternal platelets are effective after random donor platelets fail to maintain the platelet count posttransfusion; this is determined by measuring platelet counts 1 and 4 h after transfusion.

() — Further testing is necessary for infants in whom NAIT is suspected but the TP was sufficiently mild that there was no test of the response to platelet transfusion. Parental platelet antigens are typed and the presence of maternal antiplatelet antibody directed against the father's platelets is evaluated. There is no need to study the infant. It can be determined if the father is homozygous or heterozygous for the offending antigen, delineating the potential risks for future children. If the father is heterozygous, the risk to future children is close to 50%. Given the risk of in utero intracranial hemorrhage, families at risk should be identified given the availability of prenatal diagnosis and in utero therapy. It is therefore critical to study families whose infants had unexplained thrombocytopenia, particularly in well, term infants.

(b - Thrombocytopenia may be the first and only initial sign of bacterial sepsis.

(b — The normal mean platelet volume is 6–10 fl; small or large platelet size can indicate different congenital syndromes, while large platelets can also reflect rapid platelet turnover. Size can also be estimated using the blood smear.

Persistent TP, neutropenia and/or anemia may suggest bone marrow failure or infiltration (e.g. neuroblastoma, leukemia, Langerhans cell histiocytosis, osteopetrosis). Bone marrow examination may be necessary.

(B) — The cause of TP is often not established, particularly if the platelet count is >50,000. Some may be due to infection, which is the most common of the established etiologies. Drug-induced TP can result from maternal or neonatal medications: the incidence of heparin-induced TP in neonates is unknown.

Selected reading

Blanchette VS: The management of alloimmune neonatal thrombocytopenia. Ballières Best Pract Res Clin Haematol 2000;13:365–390.

De Moerloose P, Boehlen F, Extermann P, Holfeld B: Neonatal thrombocytopenia: Incidence and characterization of maternal antiplatelet antibody by MAIPA assay. Br J Haematol 1998;100:735–740.

Sola MC, Del Vecchio A, Rimsza LM: Evaluation and treatment of thrombocytopenia in the neonatal intensive care unit. Clin Perinatol 2000;27:655–673.

P. Waldron · P. de Alarcon

Thrombocytopenia in the ill neonate

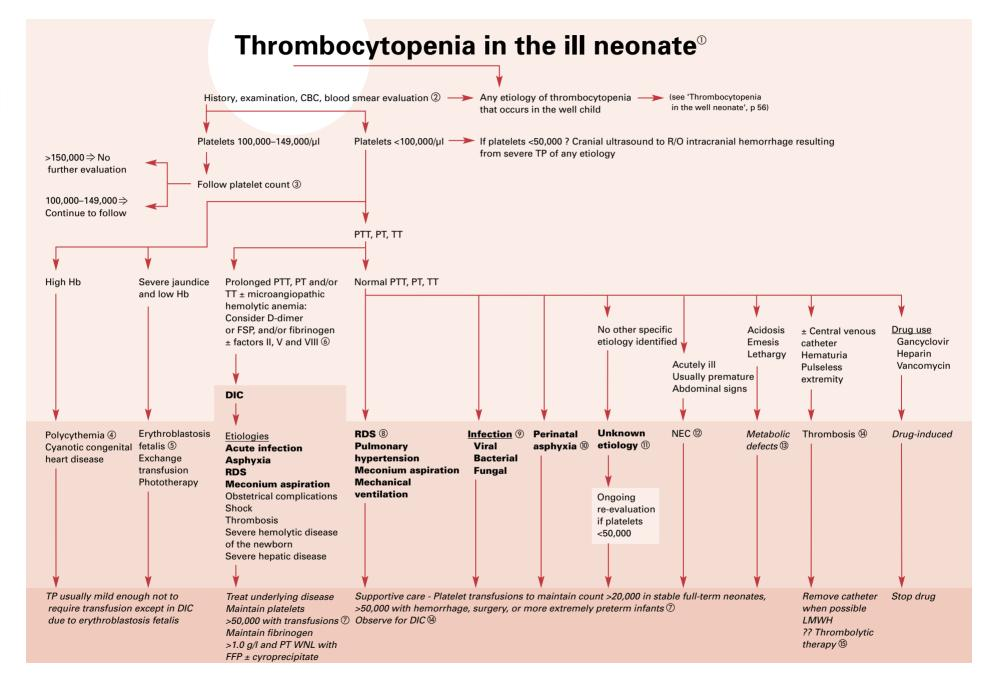

① — Thrombocytopenia (TP) is much more common in the ill neonate. Any disorder that affects a well neonate can also affect an ill neonate (such as neonatal alloimmune TP), but many other disorders are only likely to cause TP in a sick newborn. While 0.5–0.9% of all neonates have TP, it occurs in ~25% of neonates admitted to tertiary neonatal intensive care units, and in 20% of these the platelet count is below 50,000. The pattern of TP in ill neonates is often consistent; 75% have TP by day 2, the nadir is on day 4 and 86% are normal by day 10. The etiology of TP is not established in 60% of sick neonates.

2 — The normal platelet count in premature infants is in the same general range as more mature infants, older children and adults (150,000–400,000/µl).

(3) — The significance of platelet counts of 100,000–150,000 is unclear in this group; these babies are usually observed, but evaluated if the platelet count falls to <100,000. Depending on the clinical status of the infant, the count can be repeated daily if acutely ill or every few days if stable.

④ — Polycythemia alone or in association with cyanotic congenital heart disease causes TP.

(5) — TP occurs with erythroblastosis fetalis (especially with concurrent hepatic dysfunction and/or DIC), due to washout effect during double volume exchange transfusions and from a mild thrombocytopenic effect of phototherapy.

(6) — DIC is very likely with TP and prolongation of the PTT, PT and TT in a profoundly sick neonate. It is impossible to diagnose DIC without TP or at least a falling platelet count. A microangiopathic hemolytic anemia (which along with bleeding often causes substantial anemia) and/or elevated D-dimer helps confirm the diagnosis; given the frequent constraints on blood sampling in neonatal intensive care units, these studies are often used to establish a presumptive diagnosis of DIC. Other widely used confirmatory studies include fibrin split products, hypofibrinogenemia and decreased factors II, V and VIII, DIC is the second most common neonatal coagulopathy (after isolated TP); it is triggered by many disorders which cause tissue factor and cytokine release, resulting in excessive activation of coagulation factors and fibrinolysis, and ultimately a consumptive coagulopathy. The most common of those disorders are

noted in the algorithm. Treatment of DIC depends on the ability to diagnosis and treat the underlying cause. It is not clear that hemostatic management alone improves the prognosis.

(7) — There is no scientific evidence in neonates for a precise platelet number which necessitates platelet transfusion. A common approach is to transfuse to maintain a platelet count of 20,000 in all neonates in general, and a level of 50.000 in neonates with other hemostatic compromise. such as extreme prematurity, DIC, or hemostatic challenge, such as surgery. Random donor platelets which are ABO and Rh compatible are usually used, and it is reasonable to confirm a rise in platelet count an hour later (especially when the etiology of the TP is not clear and it is the first transfusion given). Transfusion of 0.2 units of platelets/kg of body weight should increase the platelet count 75,000-100,000; practically 10-15 ml/kg of standard platelet concentrates are given, and these transfused platelets should survive 3-5 days unless the TP is destructive in nature. If there is a question of survival of these platelets, check a count at 1 and 4 h and then daily. Platelet transfusions in the neonate are best irradiated (especially if from blood relatives), CMV safe and leukodepleted.

(8) — TP occurs in association with these respiratory disorders and is frequent during mechanical ventilation. Although some of these infants have DIC, in most the mechanism of TP is not known.

(9) — Infection is a very common cause of TP; 80% of neonates with proven infections develop TP. Bacterial sepsis usually causes leukocyte left shift followed by TP. 25% of septic neonates have TP at diagnosis and most have it within 36–48 h. Only a small minority have DIC, but when it occurs the platelets are more often <50,000. Fungal infections cause TP in almost three quarters of infants and it is the most consistent early laboratory finding. Viral infections often cause TP, but it is more frequent and severe with CMV. The platelet count is usually >20,000 in viral illness but TP may persist for up to 4 months. TP is rare in HIV infected neonates. Protozoan infections (toxoplasmosis and malaria) also cause TP.

0 — Perinatal asphyxia or intrauterine growth retardation often are associated with TP. The mechanism is not defined but may be part of a consumptive coagulopathy.

m — Neonates with no identified etiology usually have platelet counts of 50,000–100,000 and are more often preterm. If the TP is severe, ongoing reevaluation is more likely to reveal an etiology.

0-80--90% of infants with necrotizing enterocolitis have TP although most do not have DIC.

(B) — Several metabolic defects cause TP as well as lethargy, acidosis and failure to thrive, including isovaleric, propionic and methylmalonic acidemias as well as holocarboxylase synthetase deficiency.

() — Large thrombi consume platelets and can cause TP. These are most commonly associated with central venous catheters and the renal veins, but can also involve the sagittal sinus. A pulseless extremity due to arterial thrombosis may initiate DIC.

(f) — The treatment of thrombosis is complex. If a catheter is involved, it should be removed if possible. Low-molecular-weight heparin can be effective. The role of systemic thrombolytic therapy remains unclear.

Selected reading

Blanchette VS, Rand ML: Platelet disorders in newborn infants: Diagnosis and management. Semin Perinatol 1997;21:53–62.

Homans A: Thrombocytopenia in the neonate. Pediatr Clin North Am 1996;43:737–756.

Pramanik AK: Bleeding disorders in the neonate. Pediatr Rev 1992;13:163–173.

Sola MC, Del Vecchio A, Rimsza LM: Evaluation and treatment of thrombocytopenia in the neonatal intensive care unit. Clin Perinatol 2000;27:655–673.

K. Dunsmore · P. de Alarcon

Platelet dysfunction

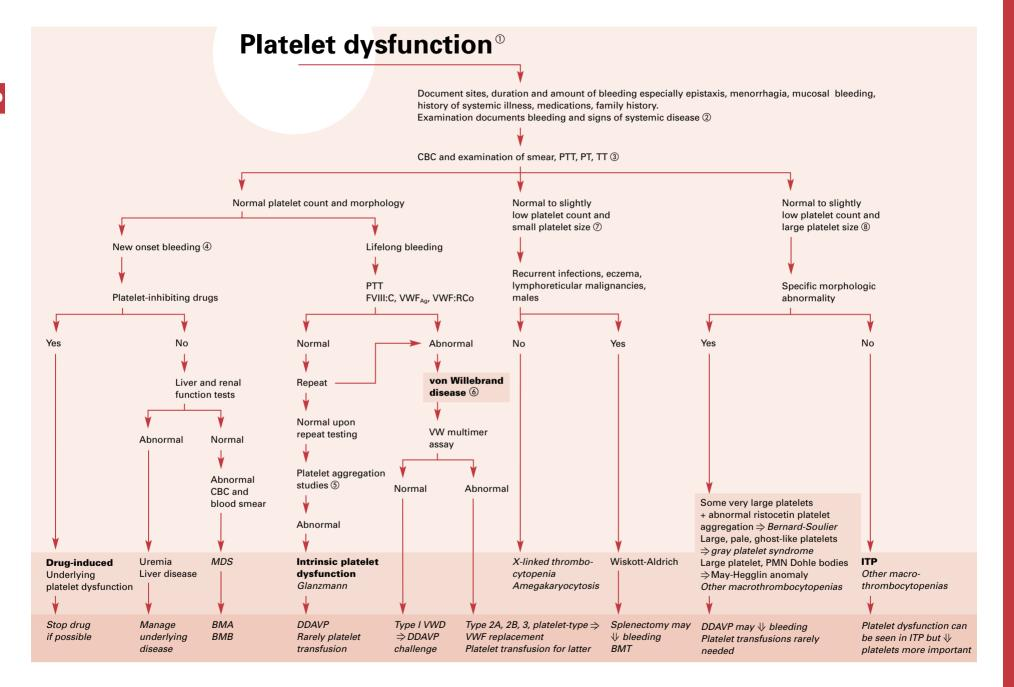

① — Consider platelet dysfunction in patients with bleeding symptoms and normal platelet counts, PTT, PT and TT. They should also be considered in occasional patients with mild thrombocytopenia who have bleeding symptoms disproportional in severity to the degree of thrombocytopenia. Whether acquired or inherited, these disorders are usually mild in severity and may not require any therapy. Bleeding is generally mucocutaneous in nature and not life threatening except in severe trauma, major surgery, the rare CNS hemorrhage or a concomitant coagulation defect. Clinically significant platelet dysfunction very rarely presents in the newborn.

(2) — Document the site and amount of bleeding and the duration of symptoms. Bleeding symptoms are most often epistaxis, oral bleeding, bruising, and menorrhagia; GI bleeding and CNS bleeding may occur, particularly in severe but rare disorders like Glanzmann thrombasthenia. Platelet dysfunction should not cause deep muscle hematomas or joint hemarthroses. Distinguish new onset from lifelong bleeding symptoms to discern whether the defect is likely acquired or hereditary. Review of systems should consider renal, liver, and myeloproliferative disorders. Family history should include gender of affected members, site and duration of bleeding and therapies instituted. Medication history should identify any agents which can cause platelet dysfunction (e.g. NSAIDs, penicillins, cephalosporins, antiplatelet agents). Physical examination should document sites of bleeding. Platelet disorders are not generally associated with splenomegaly or lymphadenopathy (except in the case of ITP and Wiskott-Aldrich syndrome). Eczema occurs in Wiskott-Aldrich.

③ — Examination of the blood smear and a CBC are essential. Platelet size measured by automated cell counts as the mean platelet volume (MPV) is now more widely available. Normal platelet size during childhood ranges from 7 to 11 fl. Normal platelet counts are similar in children and adults ranging from 150,000/mm³ to 400,000/mm³. PT, PTT and thrombin time (TT) should be normal unless von Willebrand disease (VWD) is prolonging the PTT (which it does not in most cases) or there is associated liver disease.

④ — Normal platelet counts and morphology occur with acquired defects such as medication-induced platelet dysfunction, uremia and liver disease. The platelet dysfunction in uremia is complex but is likely related to serum accumu-

61

lation of guanidinosuccinic acid and nitric oxide, which inhibit platelet aggregation. Dialysis removes these toxins and improves platelet function. DDAVP can improve platelet function.

(5) — In the presence of platelet-type bleeding symptoms and the absence of drugs, systemic disease or VWD, further testing for intrinsic platelet defects should be done. Bleeding times are too unreliable to be useful in most situations. PFA-100 analysis is a newer diagnostic test that is finding more utility than bleeding times, but is not widely available. Platelet aggregation studies can identify intrinsic platelet defects (as opposed to extrinsic defects like VWD where a plasma defect is not 'intrinsic' to the platelet). A heterogeneous group of inherited defects in platelet secretion and signal transduction constitute the most common intrinsic platelet dysfunction disorders. They are usually identified by abnormal platelet aggregation in response to epinephrine, collagen, ADP, or arachidonic acid. These disorders are generally very mild and respond to DDAVP therapy. Other rare disorders, such as Glanzmann thrombasthenia, and Bernard-Soulier, are much more severe and can cause lifethreatening bleeding. Glanzmann thrombasthenia is associated with abnormal platelet aggregation to epinephrine, ADP and collagen (but is normal with ristocetin) and a defect in the glycoprotein IIb-IIIa complex. These more severe disorders may require platelet transfusion. Platelet dysfunction due to diminished storage pools in platelet granules is associated with a distinct abnormality of ADP-induced aggregation. These disorders tend to be milder and include gray platelet, Hermansky-Pudlak, and Chediak-Higashi syndromes.

(§) — Platelet counts and morphology are normal in VWD. Affecting approximately 1% of the population, VWD is the most common bleeding disorder and should be excluded prior to further investigation in patients with bleeding symptoms, and normal platelet count and morphology. The diagnosis can be made by the coagulation tests outlined. There is considerable overlap of the normal range and the range of factor levels in patients with VWD. Blood type, hormones, stress and other factors may affect the vWF levels. Therefore, a single set of normal studies, particularly if the values are below the mean, do not exclude VWD; repeat assays, and even family studies, may be indicated to prove or exclude this diagnosis. If the screening tests suggest VWD, then multimer analysis should be done to subtype the disease. Types 1 and 2A can generally be treated with DDAVP, while type 2B will be worsened by DDAVP therapy. Types 2B and 3 generally require replacement with human factor VIII concentrates that also contain vWf. The rare platelet-type VWD requires platelet transfusion for treatment of bleeding episodes.

Small platelet size is associated with X-linked recessive Wiskott-Aldrich syndrome and a less severe variant X-linked thrombocytopenia. Wiskott-Aldrich is characterized by immunodeficiency, eczema and thrombocytopenia.
 Small platelet size is also associated with poor marrow production as seen in congenital amegakaryocytosis; these patients exhibit varying degrees of thrombocytopenia.

(§) — Large platelets are seen in Bernard-Soulier syndrome, with variable thrombocytopenia. Ristocetin-induced platelet aggregation is abnormal. A defective glycoprotein lb-IX-V complex is responsible for impaired platelet adhesion to vascular endothelium via the von Willebrand factor (vWf). Large platelets can also be seen in other disorders. In gray platelet syndrome, the large platelets appear gray on smear and lack α -granules. May-Hegglin anomaly is characterized by large platelets, variable thrombocytopenia and Döhle inclusion bodies in neutrophils. There are other rare macro-thrombocytopenias that may have mild platelet dysfunction. In ITP platelets are large due to increased platelet turnover; in addition to the thrombocytopenia, there may be some degree of platelet dysfunction due to the anti-platelet antibody.

Selected reading

Buchanan G: Quantitative and qualitative platelet disorders. Clin Lab Med 1999;19:71–86.

Geil JD: Von Willebrand disease; in *Johnston JM* (ed): Pediatric Medicine. Emedicine, 2002 (http://emedicine.com).

Noris M, Remuzzi G: Uremic bleeding: Closing the circle after 30 years of controversies? Blood 1999;94: 2569–2574.

Nurden A: Inherited abnormalities of platelets. Thromb Hemost 1999;82:468–480.

Storey R, Heptinstall S: Laboratory investigation of platelet function. Clin Lab Haem 1999;21:317–329.

M. Cris Johnson · P. de Alarcon

Thrombocytosis

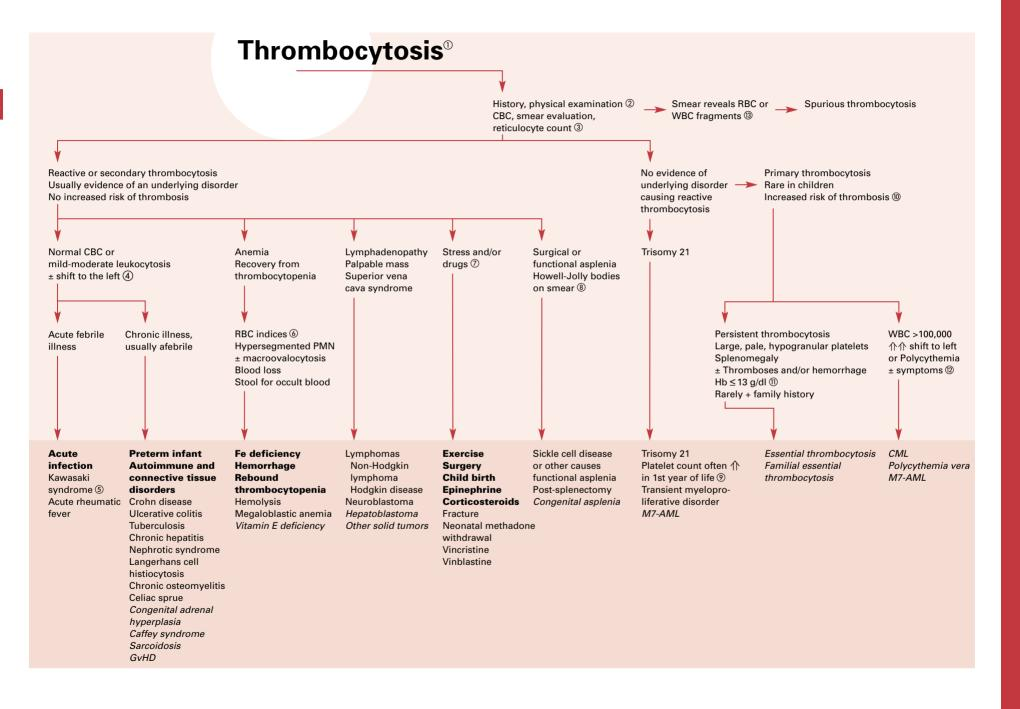

① — Thrombocytosis in children is almost always a reactive response secondary to an underlying process, most often infectious or inflammatory. Elaboration of cytokines such as interleukin-6 and C-reactive protein likely play a role in stimulating platelet production. The severity of the thrombocytosis parallels the disease activity of the underlying process, and is, in effect, an acute-phase reactant like the erythrocyte sedimentation rate. The thrombocytosis resolves when the underlying process does, and complicating thromboses probably do not occur. Therefore, therapy to reduce the platelet count or prevent thrombosis is not indicated in reactive thrombocytosis. Thrombocytosis is no more specific in the neonate, but mild thrombocytosis is very common in preterm infants.

② — History should focus on concurrent chronic disease, infection, complicating hemorrhage or thrombosis, anemia or icterus, rash, lymphadenopathy, polyuria/polydipsia, diet, medications, prior surgery and trauma. Physical examination should consider growth and development, rash, inflammation, lymphadenopathy, organomegaly, masses, conjunctivitis, and surgical scars.

(3) — If a transient thrombocytosis due to a benign intercurrent infection is suspected, simply repeat the platelet count in 3–4 weeks. If there is a serious concern, laboratory studies at a minimum should include CBC, reticulocyte count, and peripheral smear. ESR, PPD, hepatic function studies, chest X-ray, bone X-rays, ANA, ASO, urinalysis, cultures, bone marrow aspirate and biopsy, as well as levels of vitamin B₁₂ and E and folic acid may be indicated depending on the clinical evaluation. If there is a likely underlying disorder, laboratory studies should investigate that diagnosis and not the thrombocytosis.

④ — The most common cause of thrombocytosis is acute infection, in which the CBC may be normal or may demonstrate a mild leukocytosis, less often a leukopenia and often a normal blood count. Mild anemia may represent the anemia of acute or chronic infection/inflammation. Further evaluation is based upon the specific presentation of the patient.

(5) — In Kawasaki syndrome, the platelet count may exceed 1,000,000 cells/µl. Diagnostic criteria include fever for at least 5 days and at least four of the following five signs: bilateral bulbar conjunctival injection, oropharyngeal changes, skin changes in the peripheral extremities, primarily truncal rash and cervical adenopathy. Treat with intravenous gammaglobulin and high-dose aspirin as soon as possible after diagnosis.

63

(§) — A variety of hematologic conditions cause thrombocytosis; iron deficiency either at diagnosis or during therapy, hemorrhage, hemolysis and rebound from any thrombocytopenia (particularly common with chemotherapy). Thrombocytosis may persist in chronic conditions such as hemoglobinopathies. Megaloblastic anemia, usually presenting with macrocytosis and macro-ovalocytosis, may have an associated thrombocytosis. With newer infant formulas, vitamin E deficiency is uncommon.

 \bigcirc — The simple stress of exercise, surgery, childbirth, as well as several drugs, all commonly cause thrombocytosis.

(8) — One-third of the circulating platelets are normally sequestered within the spleen. Congenital or surgical asplenia shifts these platelets into the circulating pool, often causing a relative thrombocytosis. Although surgical asplenia is usually obvious, congenital or functional asplenia may not be. Howell-Jolly bodies in red blood cells are a clue to underlying asplenia. The sickle hemoglobinopathies are the most common cause of functional asplenia. After splenectomy platelet counts > 1,000,000 are not uncommon and the thrombocytosis may persist for years.

In Down syndrome, thrombocytosis is very common by the second month of life and often persists in the first year without other hematologic abnormalities. Less commonly, neonates with Down syndrome have thrombocytosis as a manifestation of the transient myeloproliferative disorder which occurs in these infants. Children with Down syndrome are at increased risk for acute megakaryoblastic leukemia (M7 variant of AML), of which thrombocytosis is rarely a presenting sign.

Image of the section of the secti

Image of the second contract of the second

tive conditions. The presence of large, hypogranular platelets is helpful but not diagnostic. Splenomegaly is usually present, but is nonspecific. Complicating thromboses occur in approximately one-quarter of patients, may be very serious (intracerebral, peripheral arterial, deep vein thromboses) and their occurrence is a very strong indication of essential thrombocytosis. Hemorrhage also can occur. In most children, who are asymptomatic, it is persistence of the thrombocytosis (usually at least 600,000 and often > 1,000,000) over months or years without any other etiology apparent which eventually leads to the diagnosis by exclusion. Therapies are available although children without thrombotic complications may not merit intervention. Families with an autosomal-dominant form of the disease have been identified.

Chronic myelogenous leukemia and polycythemia vera are both myeloproliferative disorders associated with thrombocytosis. In the former, a severe leukocytosis (averaging more than 300,000 cells/µl and almost always > 100,000 in children) and shift to the left (including meta-myelocytes, myelocytes and promyelocytes in peripheral blood) readily identifies this disorder. Polycythemia vera is extremely rare in children and when it occurs the polycythemia is usually the predominant concern; plethora, weakness, headache, hypertension and splenomegaly are usually noted. The M7 variant of AML rarely presents with thrombocytosis.

(B) — Red cell or white cell fragments, as found in microangiopathic hemolytic anemia, hemoglobin H disease and leukemias, can be mistaken for platelets in automated cell counters, which rely on cell size for identification. Peripheral smear review confirms this pseudothrombocytosis.

Selected reading

Beardsley DS, Nathan DG: Platelet abnormalities in infancy and childhood; in *Nathan DG, Orkin SH* (eds): Hematology of Infancy and Childhood, ed 5. Philadelphia, Saunders, 2002, p 1607.

Fandi ML, Putti MC, Fabris F, Sainati L, Zanesco L, Girolami A: Features of essential thrombocythemia in childhood: A study of five children. Br J Haematol 2000;108:86–89.

Inoue S: Thrombocytosis; in *Johnston TM* (ed): Pediatric Medicine. Emedicine, 2002 (http://www.emedicine.com).

Treatment of bleeding in children with hemophilia ^o

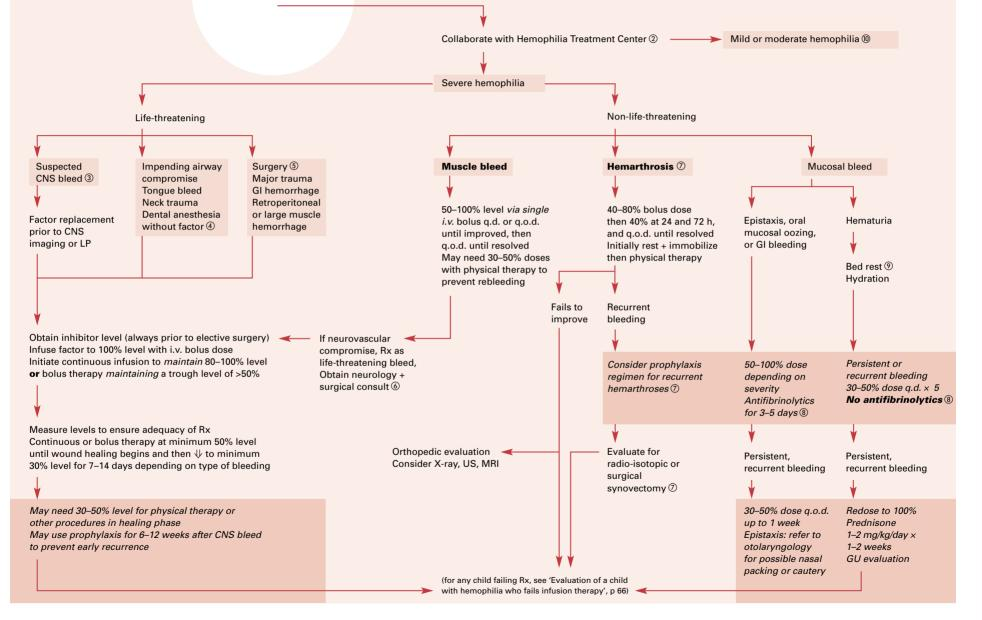

(1) — Hemophilia A (factor VIII deficiency) and B (factor IX deficiency) affect all racial groups worldwide, with hemophilia A responsible for ~85% of cases. Disease severity is defined by the plasma level of deficient factor; severe disease <1% (0.01 IU/mI), moderate 1–5%, and mild >5%, compared to NI = 100%. Most patients have severe disease. Primary treatment is factor replacement of either factor VIII or factor IX using either monoclonal antibody purified factor concentrates derived from human plasma or recombinant protein products. Viral screening of blood donors and viral inactivation processes have made plasma-derived products much safer, but children should be treated with recombinant products whenever possible. If neither product is available, cryoprecipitate is a source of factor VIII and fresh-frozen plasma a source of factor IX, but both should be avoided if at all possible because of the risk of viral transmission in these untreated plasma products. Factor dosage is measured in units which are equivalent to the amount of factor in a milliliter of 'normal' plasma. To replace factor VIII with either monoclonal or recombinant factor, 1 U/kg increases the plasma factor VIII level by 2%; if a level of 100% is required, give 50 U/kg. In the algorithm treatment is defined as the percent level of factor desired to treat different hemorrhages. Except as noted, this is the peak level from a single bolus of intravenous factor. For factor IX, 1 U/kg of factor IX with monoclonal concentrates increases the plasma level by 1% while the same dose of recombinant product produces a 0.4-0.8% increase. Because of this variability, recovery studies (factor levels before and $\frac{1}{4}$, 1, 2–4, 8–12 and 24 h after infusion, or at least a level 1 h postinfusion) should be performed on patients with hemophilia B to determine dosing. The NI T¹/₂ of factors VIII and IX are, respectively, ~12 and 24 h; the longer T1/2 of factor IX allows for less frequent dosing than factor VIII. Because infants and young children have a higher volume of distribution and clearance of factors, dose and frequency may be higher in younger patients. After calculating the dose, use the number of whole factor vials to bring you closest to that dose; do not waste parts of a vial. Factor is very expensive (USD >\$1/unit for recombinant and ~1/3 less for plasma-derived factor concentrates).

② — Rx should be provided in collaboration with a comprehensive hemophilia treatment center because this approach leads to lower morbidity and mortality. If patients cannot travel to centers, physician consultation with the center is critical. ③ — CNS hemorrhage is the most serious complication with prevalence and recurrence rates of ~10%. Symptoms may be delayed for days after trauma and often no trauma is recognized. A suspected CNS bleed must be treated urgently with factor prior to CNS imaging since function can rapidly deteriorate. Factor replacement must also precede lumbar puncture to prevent an epidural or subdural spinal hematoma.

() — Dental block anesthesia without prior factor replacement can result in dissecting hematomas, which can cause potentially fatal airway obstruction.

5 — Surgery without factor replacement is extremely dangerous. Prophylaxis for surgery or Rx of any life-threatening bleeding requires monitoring factor levels frequently to assure safe levels are maintained. Continuous infusions of factor are more effective, safe and cost effective in managing these serious complications (typical starting dose of factor VIII = 50 U/kg followed by \sim 4 U/kg/h). Inhibitor development is a critical complication (see 'Evaluation of a child with hemophilia who fails infusion therapy', p 66). Inhibitor assays are performed prior to elective procedures, during life-threatening events and annually as part of routine care. Serious blood loss can accompany mucosal, GI, retroperitoneal, and large muscle (iliopsoas, guadriceps and hamstring) hemorrhage. Iliopsoas bleeds can present with upward flexion of the thigh, lower quadrant tenderness, or paresthesias in the femoral nerve distribution. These major muscle hemorrhages require 10-14 days of factor replacement for full recovery and to prevent recurrence.

(6) — Compartment syndrome may result from bleeding into flexor muscle groups (e.g. forearm or calf). Impaired blood flow and peripheral nerve damage can be serious and deficits can be permanent. Factor replacement is imperative. Fasciotomy is rarely required.

⑦— Hemarthrosis is the most common debilitating complication of hemophilia and may occur without recognized trauma. Joint hemorrhage causes synovial thickening and friability, triggering chronic inflammation. This results in a 'target joint', prone to chronic arthritis, loss of mobility and recurrent hemorrhage. Prophylactic factor regimens are instituted, either following a small number of hemarthroses (1–3 in a single joint), or following the development of a 'target joint' either clinically or via evidence of synovitis

radiologically. Hemophilia specialists should be consulted to choose the regimen and when to institute it. Factor is usually infused 2–3 times weekly to prevent factor levels <1%. Prophylaxis can drastically improve quality of life by markedly reducing bleeding, but it is very costly. Target joints may also benefit from surgical synovectomy or radioisotopic synovectomy (using injection of the radioisotope [e.g., ³²P] into the joint) to control synovial inflammation. Hip hemorrhage can result in aseptic necrosis of the joint; both hip and shoulder hemarthroses are corrected to 100% immediately and managed aggressively until resolution.

(8) — Antifibrinolytics may be helpful for oral mucosal bleeding but are generally contraindicated in patients with hematuria. For oral mucosal bleeding (i.e. dental extractions), use ϵ -aminocaproic acid (75–100 mg/kg/dose every 6 h p.o. or i.v.) or tranexamic acid (10 mg/kg/dose i.v. or 25 mg/kg/ dose p.o.).

O — 10% of patients experience hematuria, which is seldom of medical significance. Factor replacement is often not helpful. Bed rest and hydration are first-line therapy, but steroids are occasionally useful.

Image: Constant of the second seco

Selected reading

Dimichele D, Neufeld EJ: Hemophilia: A new approach to an old disease. Hematol/Oncol Clins N Am 1998;12:1315–1344. http://www.haemophilia-forum.org and http/www.hemophilia.org

Manco-Johnson MJ, Nuss R, Geraghty S, et al: A prophylactic program in the United States: Experience and issues. Semin Hematol 1994;31(suppl 1):10–12.

M.J. Manco-Johnson

Evaluation of a child with hemophilia who fails infusion therapy

Child with hemophilia who manifests bleeding events that have become more frequent, more spontaneous or are unresponsive to standard therapy

Assess adherence to current treatment regimen, compliance with home Rx (product used, dosage, storage, and reconstitution), concurrent medications/treatments/exercise/physical therapy, prior inhibitor, new medical problems ①

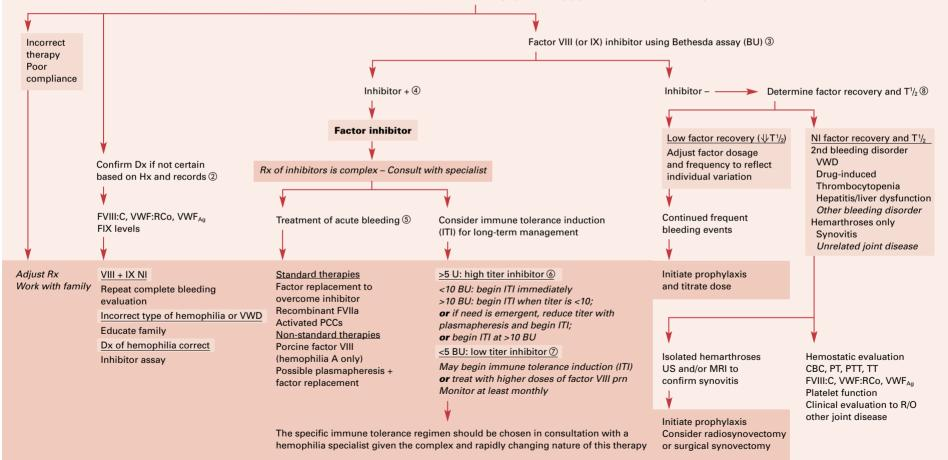

① — Ensure that the treatment plan is correct. For home therapy, assess if factor storage is appropriate to maintain potency and observe family administering the factor. It may be necessary to stop home therapy or provide more home supervision. Assess all medications, including NSAIDs, as a possible cause of treatment failure.

② — Ensure the diagnosis is hemophilia and the correct type. This is rarely a problem if the family is well known to the provider, but occurs with new families if decisions are based solely on history. Parents may confuse hemophilia A and B, VWD or another bleeding disorder, and rarely there is no bleeding disorder (Munchausen syndrome by proxy). If there is a question, FVIII:C, VWF:RCo, VWF_{Ag} and FIX assays to distinguish hemophilia A, B and VWD. The factor concentrates only contain the individual factor (e.g. factor VIII will not work in hemophilia B and even in VWD if the concentrate contains FVIII:C but not VWF it may fail).

③ — Development of an anti-factor VIII inhibitor complicates factor replacement in 5–10% of all patients with hemophilia A, but ≥20% of those with severe disease. The incidence of anti-factor IX antibodies is lower in hemophilia B at 3%. Inhibitors are IgG antibodies which develop after an average 10 days of exposure to factor replacement. Inhibitors are documented and quantitated with the Bethesda assay using timed incubations of normal and patient plasma; 1 Bethesda unit neutralizes 50% of the normal factor in the sample. If the assay is not readily available, an inhibitor is likely if the PTT of a mixture of both normal and patient plasma remains prolonged after 1–2 h of incubation at 37°C. These findings must be confirmed with the Bethesda assay as soon as possible.

(4) — Positive results should be confirmed. It is then critical to determine if the patient is a low responder ($^{1}/_{4}$ of patients who have 3–5 BU level titers and whose titers do not rise with additional treatment) or a high responder ($^{3}/_{4}$ of patients with >5 BU and an anamnestic response to additional factor therapy).

(§) — Management of acute bleeding in inhibitor patients is complex, extremely costly and produces inconsistent results. Simple factor replacement, often in high doses, may overcome modest inhibitors. More severe inhibitors are usually treated with recombinant activated factor VII (rVIIa – usual dosage 90–120 µg/kg) or activated prothrombin complex concentrates (PCC, usual dosage 75–100 IU/kg) both of which bypass the need for factors VIII or IX. Bleeding can be treated in many patients with porcine factor VIII. Plasma exchange and high-dose factor replacement is also an option with serious bleeding. The very high cost of these products may limit their use in many areas.

6 — High titer inhibitors are serious complications which do not increase the frequency of hemorrhage but greatly complicate its treatment. High titer inhibitors can render factor therapy ineffective. The long-term approach is to institute immune tolerance induction (ITI) to suppress inhibitor production. It is very costly but in ~70-80% of patients the inhibitor can be eradicated over a period of months. A variety of regimens have been tried; most use $\geq 100 \text{ U/kg/}$ day of factor daily for weeks to years until the inhibitor disappears. Immunomodulatory therapy (low-dose cyclophosphamide, IVIG, prednisone) has been added but is often avoided in children. Success is improved if ITI is begun early when the inhibitor is <10 BU. If the titer is >10 BU, it is not clear if it is better to start ITI immediately, wait until the titer falls to <10 BU and then start, or if urgent bleeding occurs to treat reduce the inhibitor titer with plasmapheresis and then begin ITI. Ongoing studies should soon define the best approach. Factor IX antibodies are somewhat less responsive (50%) with analogous regimens using factor IX, but anaphylactic reactions have been reported. Consultation with a hemophilia specialist is critical for the management of all children with hemophilia and inhibitors.

 \bigcirc — Low titer inhibitors can be transient ($\frac{1}{3}$ of patients), may persist but not increase over time, or may develop into high titer inhibitors. If the inhibitor is <5 BU ITI can be started, but it is reasonable to monitor the inhibitor and to treat bleeding, if necessary, with higher doses of factor to overcome the inhibitor; if the inhibitor is transient and resolves, no therapy is necessary. If it becomes anamnestic or persists at low titer, ITI is started.

(8) — If there is no inhibitor, determine recovery (R) and half-life (T¹/₂) of infused factor. Obtain baseline level, infuse factor and measure factor levels at $\frac{1}{4}-\frac{1}{2}$, 1, 2–4, 8–12 and 24 h. If R or $T^{1/2}$ is reduced, that patient may require higher or more frequent doses of factor; if bleeding persists, ongoing prophylactic factor therapy may be indicated (titrating the dose to the $T^{1/2}$) and a hemophilia specialist should be consulted. If $T_{1/2}^{1/2}$ is normal, joint bleeding may be due to synovitis or other joint disease and not ongoing hemorrhage. This can be confirmed by ultrasound and, if necessarv, MRI. Recurrent hemarthroses ± synovitis are an indication for prophylactic factor infusion and specialty consultation. Either radio- or surgical synovectomy may be indicated. If there is no other joint disease, or the recurrent bleeding is not in the joint, consider again if the diagnosis or correct or if there is a concomitant second bleeding disorder. Given that VWD occurs in 1% of the population, it may be mistaken for hemophilia A or may be a concomitant disorder with either form of hemophilia; factor VIII studies in the patient and family should be performed. Check for disorders potentially associated with hemophilia, such as HIV-induced TP or hepatitis-induced coagulopathy, as well as the much less likely possibility of some other coincidental bleeding disorder.

Selected reading

Briet E, Peters M: The incidence of inhibitors in hemophilia A and the induction of immune tolerance. Adv Exp Med Biol 2001;489:89–92.

DiMichele D, Neufeld EJ: Hemophilia: A new approach to an old disease. Hematol Oncol Clin North Am 1998;12:1315–1344.

Shapiro A: Inhibitor treatment – State of the art. Semin Hematol 2001;38(suppl 12):26–34. Coagulation Disorders

A. Deters · A.E. Kulozik

Consumptive coagulopathy

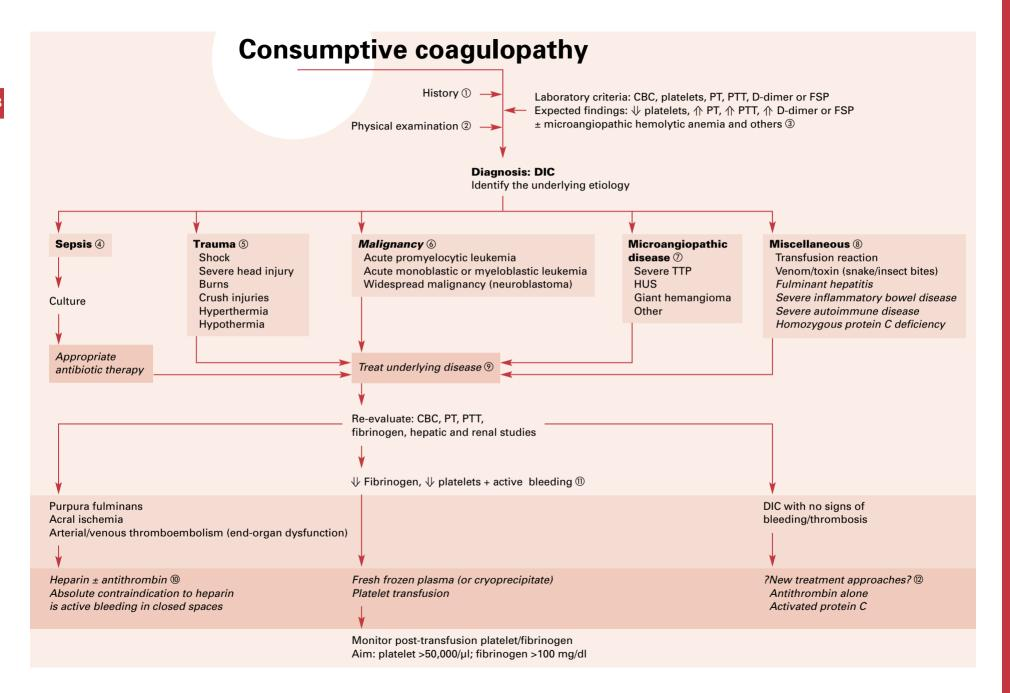

① — DIC can be induced by direct endothelial damage, antigen-antibody complexes, direct platelet activation and vascular stasis. Note predisposing factors in history of present illness and past medical history, such as infection, trauma, prior transfusion, and chronic disease (e.g. autoimmune or malignant systemic disease).

② — Note signs of trauma, hypothermia, and fever. Note signs of coagulopathy (e.g. petechiae, purpura or oozing from wounds) and, less commonly, signs of thrombosis (e.g. cutaneous infarction or acral gangrene). Evaluate cardiocirculatory status, note hypotension, signs of decreased microcirculation, and signs of organ dysfunction (e.g. CNS, pulmonary, or renal).

③ — The laboratory abnormalities of DIC reflect excessive thrombosis which results in depletion of platelets and coagulation factors as well as fibrinolysis. While there is no specific test to diagnose DIC, the classic and usually obvious findings are a prolonged PT and PTT in a thrombocytopenic patient, who has an obvious underlying cause of consumptive coagulopathy. Evidence of accompanying fibrinolysis (e.g. elevated D-dimer or fibrin degradation products [FSP]) confirms the diagnosis. Other abnormalities are frequently found but may not be necessary to establish a diagnosis. These include decreased levels of antithrombin III, protein C and S, and factors VIII:C, and V. Fibrinogen is often decreased, but as an acute phase reactant can be normal or increased. A microangiopathic hemolytic anemia can occur as the result of shearing effect on RBCs by the damaged vascular surfaces and by fibrin deposition; it is manifested by fragmented red cells (schistocytes) and helmet cells.

④ — Sepsis is a common cause of DIC. Sepsis-related DIC usually is a fulminant process with hemorrhage as the predominant manifestation. Gram-negative bacterial infections associated with endotoxin release are typical. Any sepsis syndrome, however, can lead to DIC.

(5) — Trauma, especially severe head injury, burns and crush injury, are associated with DIC due to release of tissue thromboplastin or as a consequence of hypotension.

(6) — Systemic malignancy may also induce DIC. This is a very frequent complication of acute promyelocytic leukemia, but also occurs in acute monoblastic or myelocytic leukemia. Coagulopathy is less common in ALL. DIC can also complicate other widespread malignant disorders such as neuroblastoma.

7 — Microangiopathic disorders such as HUS or TTP may lead to DIC following endothelial damage and/or direct platelet activation. In the Kasabach-Merritt syndrome, consumption of coagulation factors occurs within a giant hemangioma. Consider that the hemangioma may not always be evident on physical examination. Other disorders associated with microangiopathy include preeclampsia, HELLP syndrome, abruptio placentae, drugs (mostly chemotherapeutic agents), prosthetic cardiac valves or patches, and liver or kidney transplantation. Some patients with microangiopathy only manifest a microangiopathic hemolytic anemia and/or thrombocytopenia, while others also consume fibrinogen and develop DIC.

③ — Other causes for DIC include transfusion reactions, snake or insect bites, hereditary protein C deficiency (homozygous) and any severe inflammatory disorder.

The most effective therapy in DIC is treating the underlying disease and thereby eliminating activators of intravascular coagulation. The effectiveness of hemostatic therapy remains controversial and may not be effective if the underlying disease process cannot be successfully managed.

With purpura fulminans, acral ischemia and arterial or venous thromboembolism, treatment with heparin is recommended (± antithrombin). Heparin is usually given as a continuous infusion at 15–25 U/kg/h after an initial bolus of 50–75 U/kg or in a dose of 75–100 U/kg every 4 h. Antithrombin can be administered at doses ranging from 30 to 150 IU/kg/day, in order to attain normal antithrombin levels. Heparin is contraindicated when signs of active bleeding in closed spaces (e.g. intraspinal, intracranial) are present.

(1) — In severe DIC with active bleeding, FFP and platelets are given. Any volume loss is substituted with FFP. At least 10–15 ml FFP/kg are infused. Alternatively, cryoprecipitate can be given to provide FVIII:C and fibrinogen. Monitor posttransfusion platelet counts and coagulation parameters. Reasonable goals are platelet levels >50,000/µl and fibrinogen levels >100 mg/dl (1 g/l).

⁽²⁾ — In severe sepsis, newer treatment approaches have been evaluated for patients at risk for or in early phase of DIC. In adults, activated protein C has been shown to reverse the procoagulant and inflammatory effects of sepsis and to increase survival. Early substitution of antithrombin without additional heparin has also been shown to successfully treat consumptive coagulopathy with sepsis in childhood.

Selected reading

Bernard GR, et al: Efficacy and safety of recombinant human activated protein C for severe sepsis. N Engl J Med 2001;344: 699–709.

Kreuz WD, et al: Treatment of consumption coagulopathy with antithrombin concentrate in children with acquired antithrombin deficiency: A feasibility pilot study. Eur J Pediatr 1999;158(suppl 3):S187–191.

Mattay MA: Severe sepsis – A new treatment with both anticoagulant and antiinflammatory properties. N Engl J Med 2001;344: 759–762.

Rogers MC: Textbook of Pediatric Intensive Care, ed 3. Baltimore, Williams & Wilkins, 1996. Coagulation Disorders

M.J. Manco-Johnson

Thrombophilia evaluation in a newborn infant with thrombosis[®]

Infants (<28 days old) with arterial or venous thrombosis, confirmed with Doppler ultrasound or appropriate imaging technique Signs of stroke; altered level of consciousness, seizures, hemiparesis, or abnormal neurologic examinations (2)

CBC, smear, PT, PTT, fibrinogen, D-dimer ③ _____ Risk factor assessment ④

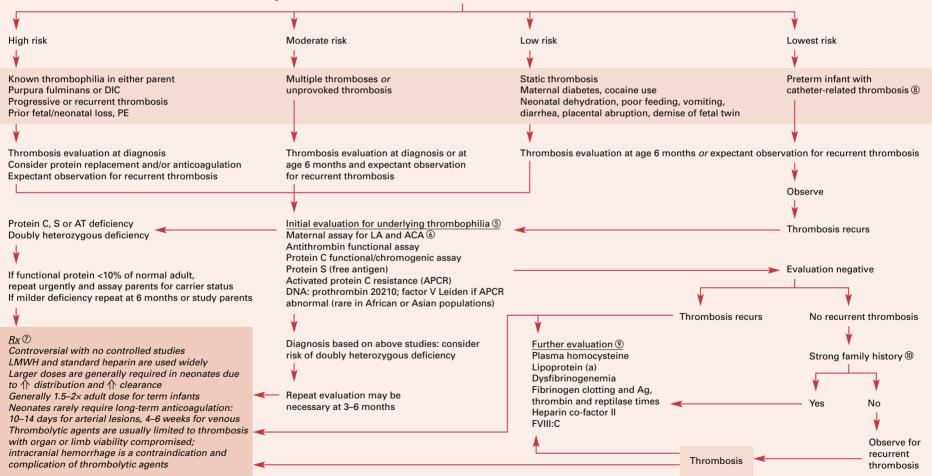

① — The risk of thrombosis is greatest in the neonatal period, at which time the pattern of thrombosis is different compared to older children. Thromboses are most common in the premature and other high-risk infants, have a predilection for arteries and the major vessels and are often related to umbilical catheters. Unprovoked thromboses occur and involve the inferior vena cava, renal veins and the cerebral venous sinuses as well as the aortic, femoral, renal and middle cerebral arteries. Thrombosis occurs in 2.4/1,000 neonatal intensive care admissions, but are very rare in healthy term infants. The probability of genetic thrombophilia in neonates with thrombosis has not yet been defined, but thrombosis does occur more frequently in the presence of several prothrombotic mutations.

2 — Clinical signs are often evident at delivery or within 24 h. A white pulseless extremity suggests a recent occlusion while a black, necrotic extremity reflects an earlier event. Circatricial amniotic bands may be noted. Enlarged kidneys and hematuria suggest a renal vein thrombosis. Stroke in term infants often presents with seizures and altered neurologic status in the first day of life but the signs may be subtle. Venous thrombosis, particularly involving the renal vein, is common while massive aortic thrombosis occurs in asphyxiated preterm infants with a UAC and pulseless, pale extremities and evidence of DIC. SVC thromboses present as edema of the arms and head, whereas IVC thrombosis cause swelling of the lower body and legs, usually associated with CVLs. Doppler ultrasound is the preferred diagnostic tool, except for CNS events which are best evaluated by MRI. Angiography can be performed through a CVL, particularly if ultrasound is negative but the clinical suspicion of thrombosis is high.

③ — These studies define DIC and other unexpected abnormalities. Thrombocytopenia often occurs with large thromboses, and with hematuria suggests renal vein thrombosis. Subtle DIC and fibrinolysis are so common in the sick neonate that markers such as AT and plasminogen are not very helpful.

④ — Several risk factors for thrombosis have been recognized. The most important maternal factor is diabetes mellitus, which is commonly associated with renal vein thrombosis; others include APLA syndrome, family history of thromboses suggestive of familial thrombophilia and maternal factors resulting in IUGR. The prime neonatal risk factor is a catheter (present in ~90% of cases); others are

systemic infection, congenital heart disease, dehydration and asphyxia, IUGR and polycythemia. Inherited thrombophilia, such as homozygous or heterozygous protein C. homozygous protein S, both heterozygous and the rare homozygous AT deficiency, factor V Leiden and prothrombin G20210A, have been associated with neonatal thrombosis. Purpura fulminans occurring within hours to days of birth is the classic presentation of homozygous protein C deficiency, but also occurs with severe protein S, AT deficiency or combined C and S deficiencies. Factor V Leiden has been reported in neonates with CNS arterial thrombi; other thrombophilias, such as methyltetrahydrofolate reductase deficiency and increased Lp(a) lipoprotein may be risk factors for thrombosis but have not been adequately studied. Overall, the role of inherited thrombophilia in neonates with thrombosis remains a concern but needs to be better defined.

(s) — Consider age-appropriate normals, but also the potential effects of consumption within thromboses, DIC and the depressing effect of intercurrent illnesses such as infection; protein C, S and AT generally require repetition at 3–6 months of age or by studying the parents. Tests for the DNA defects factor V Leiden and prothrombin G20210A need not be repeated, but note that these are very rare in individuals of African or Asian descent. There is no role for screening asymptomatic infants for hereditary thrombophilia.

(6) — Maternal antiphospholipid antibody can cause neonatal thrombosis due to transplacental transfer. Additional details in *'Thrombophilia evaluation in a child with thrombosis'* (p 72).

⑦ — There are no controlled therapeutic trials so treatment is controversial. Heparin has been used, but the greater predictability, safety, twice daily dosing, and subcutaneous administration of LMWH has led to its increased use. Since neonatal thrombosis does not usually recur after initial therapy is stopped, long-term coagulation is rarely needed. Extremely preterm infants with limited subcutaneous tissue or a history of bleeding within 72 h may be treated with standard heparin as it can be given intravenously and is cleared rapidly if bleeding necessitates premature discontinuation. Oral anticoagulation is much more difficult to dose and monitor, and carries a much greater risk of hemorrhage; it is fortunate it is rarely needed except in rare homozygous prothrombotic conditions (e.g. homozygous protein C deficiency). LMWH is often used if several weeks or a few months of therapy are necessary. Thrombolytic therapy is reserved for recent thrombotic lesions that compromise perfusion in vital areas; intracranial hemorrhage in the prior 10 days is a contraindication and cranial US should ensure it has not occurred. Intracranial bleeding is also a serious risk of this therapy.

(8) — Catheter-related thrombosis, usually involving umbilical arterial or venous catheter, are symptomatic in ~1% of infants with catheters, but asymptomatic thrombosis likely occurs in 20–30%. Serious complications (hypertension, endocarditis, organ infarction, death) are uncommon. Thromboses of the aorta, right atrium and SVC are associated with the highest mortality. Evaluate with ultrasound, but an angiogram through the catheter may be helpful.

O — The role of these prothrombotic defects in neonatal thrombosis remains undefined; therefore these studies are often reserved for children with recurrent thrombosis.

(1) — A family history of thrombosis, particularly in firstdegree relatives before age 40 years or in unusual sites, merits evaluation. Management of recurrent thrombosis beyond the neonatal is addressed in *'Thrombophilia evaluation in a child with thrombosis'* (p 72).

Selected reading

Edstrom CS, Christensen RD: Evaluation and treatment of thrombosis in the neonatal intensive care unit. Clin Perinatol 2000;27:623–638.

Manco-Johnson MJ, Grabowski EF, Hellgren M, et al: Laboratory testing for thrombophilia in pediatric patients. Thromb Haemost 2002;88:155–156.

Manco-Johnson MJ, Grabowski EF, Hellgren M, et al: Recommendations for tPA thrombolysis in children. Thromb Haemost 2002;88:157–158.

Monteleone RM: Thromboembolism; in Johnston JM (ed): Pediatric Medicine. Emedicine.com, 2002 (http://www.emedicine.com).

Schmidt B, Andrew M: Neonatal thrombosis: Report of a prospective Canadian and International registry. Pediatrics 1995;96:939–943. Coagulation Disorders

Thrombophilia evaluation in a child with thrombosis

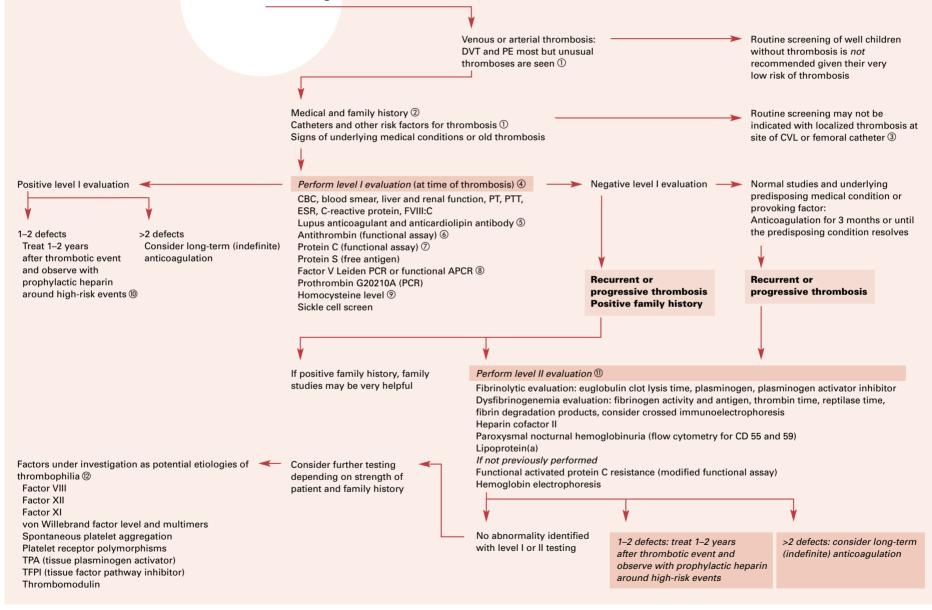

1 - Childhood thrombotic events, although rare, are increasingly being recognized in tertiary care. The rarity of thromboses in children requires some extrapolation from adult data, but there are important differences. Pediatric thromboses are most common in the first months of life or in adolescence. They are most often related to CVLs but there are many other risk factors. Several inherited prothrombotic defects are associated with thrombosis, but usually with multiple thrombophilic genes or acquired risk factors (e.g. indwelling catheter, malignancy [most often leukemias], congenital heart disease, trauma/surgery/immobilization, total parenteral nutrition, pregnancy and puerperium, medications [most importantly oral contraceptives], infection, nephrotic syndrome, SLE, sickle cell disease, polycythemia and liver failure). Most children already have an apparent underlying disease. Thromboses are often unusual: ischemic strokes, peripheral arterial disease (most often related to catheterization), and sagittal sinus, mesenteric, renal, or hepatic venous thrombosis. 20% of children have recurrent thromboses. A spontaneous thrombosis or stroke in an otherwise healthy child suggests a hereditary deficiency or an APLA. However, most children with inherited prothrombotic defects do not develop thrombosis so routine screening is not indicated. Also note that many of the factors decreased by congenital defects may also be decreased by some acquired conditions.

② — In addition to risk factor assessment, consider possible past thromboses (which are often clinically silent in children), other medical problems and medications and family history (particularly if ≥1 first-degree relative had thrombosis). Examination should evaluate signs of old thrombosis including limb swelling, dilated veins and skin changes.

③ — Approximately one-third of children with CVLs develop thrombosis; this is so common that routine screening for prothrombotic defects is not necessary.

④ — This initial evaluation is performed even if there is a family history of an inherited procoagulant defect, because the risk of a second defect in a child with a thrombosis justifies the additional evaluation. Acute-phase reactants and other general studies help to recognize underlying acquired risk defects. Elevated factor VIII coagulant (FVIII:C) activity is now known to be a specific risk factor for thrombophilia. (§) — Antiphospholipid antibodies (including lupus anticoagulants and anticardiolipin antibodies) are strong acquired risk factors for thrombosis. Most children do not have SLE. Confirming the diagnosis is complex, requiring at least two abnormal phospholipid- based assays (e.g. PTT), an inhibitory effect (failure to correct upon dilution with normal plasma) and correction of the abnormality with excessive phospholipid (hexagonal phospholipid assay). Anticardiolipin antibody and anti- β GP1 antibodies are assayed. Abnormalities that persist for 2–4 months constitute an anti-phospholipid antibody syndrome. More often these findings are transient and benign in children.

(s) — Antithrombin deficiency has a higher risk of thrombosis than the other common congenital disorders; its odds ratio in adults (increased risk of thrombosis compared to the general population) is 10–20:1. Its population incidence is 1/250–500. Most childhood thromboses are deep venous and are postpubertal. Rare homozygotes can have arterial thrombosis.

Protein C deficiency occurs in 0.2–0.4% of the population with an odds ratio for venous thrombosis of 6.5–8 in adults; oral anticoagulant use can induce skin necrosis. Protein S deficiency is less common but similar clinically except that arterial thromboses are more frequent. Normally 40% of the protein is both free and active. Both proteins C and S are vitamin K dependent and are reduced in infants and by oral anticoagulants; delay testing until the latter are stopped for 10 days. Both autosomal-dominant genes cause venous thrombosis but homozygotes have life-threatening purpura fulminans.

(8) — APCR, due to the factor V Leiden mutation in >95% of cases, occurs in 3–12% of Caucasians but is rare in other groups. There is a functional assay for APCR as well as DNA testing for V Leiden. The odds ratio for adult thrombosis is 3–7:1, but increases to 48:1 with oral contraceptive use. Thromboses usually follow puberty, but occur earlier with other risk factors. Prothrombin mutation G20210A occurs in 1–2% of European and Middle Eastern but is rare among Asian and African populations; the odds ratio for thrombosis in adults is 2–5:1. It is associated with an increased risk of both arterial and venous CNS thrombosis in children.

O — Hyperhomocysteinemia increases the risk of arterial stroke and venous thrombosis in children and adults, with an odds ratio of 2–5:1 and may be due to congenital or acquired factors. It can occur in as high as 5–10% of the population. Rare homozygotes for cystathionine β-synthetase deficiency are at much higher risk. Blood samples should be obtained fasting, kept cold and centrifuged quickly. Deficiencies of vitamin B₁₂, B₆ or folate can cause it but whether treatment decreases thrombosis is not known. Elevated lipoprotein(a), a low-density lipoprotein, is a risk factor for stroke in young adults. Sickle cell disease is a risk factor for stroke; a negative screen makes it unlikely but a positive screen is more often due only to sickle cell trait.

(1) — Treat 1–2 years with oral anticoagulants and then prophylactic LMWH or unfractionated heparin at time of high risk events (see ①). Although LMWH is an attractive option to oral anticoagulants, its long-term toxicity has not yet been evaluated. Its better therapeutic/safety record in the short run will make it attractive if longer-term follow-up confirms its safety, but it is much more expensive.

(1) — The level II evaluation examines less common procoagulant conditions, including abnormalities of fibrinolysis (as determined by a long euglobulin clot lysis time, low plasminogen, increased plasminogen activator inhibitor), dysfibrinogenemia, and low heparin cofactor II, and is used to exclude paroxysmal nocturnal hemoglobinuria and sickle cell disease.

Some of these studies may be indicated especially as
 experience defines their role as risk factor for thrombosis.

Selected reading

Chalmers EA: Heritable thrombophilia and childhood thrombosis. Blood Rev 2001;15:181–189.

Monteleone PM: Thromboembolism; in Johnston E (ed): Pediatric Medicine. Emedicine, 2002 (hptt://www.emedicine.com).

Nowak-Gottl U, Junker R, Kreuz W, von Eckardstein A, Kosch A, Nohe N, Schobess R, Ehrenforth S: Risk of recurrent venous thrombosis in children with combined prothrombotic risk factors. Blood 2001;97:858–862.

P. Ancliff · I. Hann

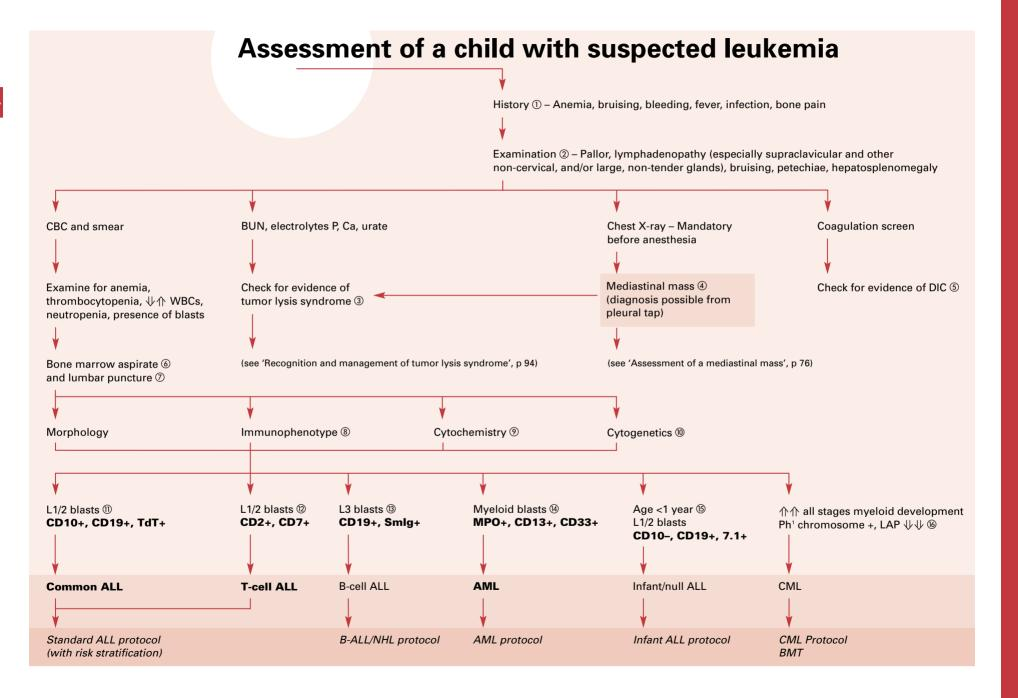

① — Among children with ALL at the time of diagnosis, approximately 60% have fever, 50% have bleeding, and over 20% have bone pain or limp. The symptoms are similar in children with AML although the proportion affected is somewhat less.

O — Bulky nontender nodes ± splenomegaly in an afebrile child are highly suggestive of a malignant process. Supraclavicular adenopathy is especially concerning.

③ — Critical management steps are outlined in the algorithm on *'Recognition and management of tumor lysis syndrome'* (p 94).

4 — The differential diagnosis of a mediastinal mass is discussed in the algorithm on this topic. The presence of an anterior mediastinal mass in a child with suspected leukemia is almost always associated with the presence of a T-cell ALL or non-Hodgkin lymphoma. Mediastinal masses can be a medical emergency. General anesthetic and sedation should be avoided as the muscle relaxation on the operating table allows the mass to fall posteriorly and compress the trachea deep within the mediastinum beyond the reach of a standard endotracheal tube. Often such cases are associated with pleural and/or pericardial effusion; a simple aspirate of the effusion usually yields adequate cells to allow a diagnosis to be reached and often enough to set up cytogenetic cultures. However, it is still important to perform a bone marrow aspirate to establish the degree of infiltration as soon as possible and certainly within 3 days of starting chemotherapy. Less than 20% blasts within the bone marrow would generally be called T cell-non-Hodgkin lymphoma, have a slightly better prognosis and less aggressive treatment.

(5) — Most common with acute promyelocytic leukemia. Also found in monocytic leukemias and to a lesser extent in any subtype of leukemia. A partial thromboplastin time (PTT) and prothrombin time (PT) should be performed as a minimum coagulation screen.

(6) — Even if the diagnosis of leukemia is not obvious at this stage, it is usual to aspirate sufficient marrow to allow all the investigations listed to be performed. Occasionally, the marrow can be fibrotic and insufficient marrow can be obtained by aspiration alone; a trephine bone marrow biopsy then becomes essential. \bigcirc — If the diagnosis is clearly ALL on the blood film, then it is usual to give the first intrathecal chemotherapy at this juncture (assuming the coagulation screen is normal or has been corrected according to institutional guidelines). However, a clean tap must be obtained first as the presence of CNS blasts at diagnosis may infer a worse prognosis.

(8) — Most laboratories have large standard panels of antibodies for flow cytometry that are performed in a designated order (according to morphology); only the characteristic antigens have been shown here. Terminology assigns a CD (cluster differentiation) number to identify most antigens. Flow cytometry has become a very powerful tool and enables the leukemic subtype to be confirmed within a few hours of the bone marrow aspirate. The most specific markers are noted in bolded text.

(9) — Cytochemistry has largely been replaced by flow cytometry in the majority of laboratories, but can be useful in difficult cases when it is hard to separate ALL from AML.

Image of the most of the most significant prognostic factor in AML. In ALL, translocations are less frequent and often of adverse prognostic significance (t(4;11), t(9;22)). However, standard G-banding techniques do not produce results for 14 days and can thus not be used in the initial assessment. The cytogenetics laboratory may also perform PCR to identify specific translocations and should store DNA and RNA for future studies.

① — A homogeneous population of cells with a very high nuclear/cytoplasmic ratio and the absence of prominent nucleoli typify L1 morphology. L2 cells have more pale blue cytoplasm and nucleoli. Distinction between the two is not of prognostic significance, but they must be separated from L3 blasts. L3 blasts signify a different disease, which needs different treatment and responds poorly with standard ALL therapy.

(2) — 'Hand-mirror' cells have been suggested to typify T-cell morphology, in which the nucleus of the cell forms the glass and the cytoplasm the handle. However, objective analysis of large numbers of cases does not support this view.

(B) — L3 blasts are striking for their deep blue vacuolated cytoplasm. However, care still needs to be applied, as not all cases are as obvious as those in hematological atlases. Their immunophenotype is characterized by the presence of immunoglobulin on the surface of the cell, signifying a more mature cell of origin than that of common ALL. The risk of tumor lysis syndrome is very high.

() — Myeloid blasts are typically larger and have more cytoplasm. Often the presence of myeloperoxidase positive granules or Auer rods confirms their lineage. However, it is not always possible to separate L2 ALL from AML and it is on this occasion where cytochemistry and extensive immunophenotyping become invaluable.

(b) — Infant ALL is characterized by the presence of 11q23 chromosomal translocations and a much worse prognosis than childhood ALL. The '7.1' antibody recognizes a surface antigen which is only expressed by cells carrying the 11q23 translocation. An accurate same-day diagnosis can thus be achieved. This is important particularly for the child in the second year of life as there is increasing evidence that such children without 11q23 have a much better prognosis and do not need the aggressive and dangerous infant chemotherapy.

(ⓑ — CML is usually easily diagnosed. WBC averages 250,000 but few blasts are noted and platelets are ↑ or normal. ↑↑ blasts only occur with conversion from chronic to blast phase. Juvenile myelomonocytic leukemia ('juvenile CML') is a rare but distinct entity, occurs at <2 years of age, is Ph¹ chromosome negative and associated with elevated fetal hemoglobin.

Selected reading

Acute Leukaemias; in Voute PA, Kalifa C, Barret A (eds): Cancer in Children, Clinical Management, ed 4. London, Oxford University Press, 1998.

Burnett AK: Treatment of acute myeloid leukaemia in younger patients. Best Pract Res Clin Haematol 2001;14:95–118.

Chessells JM: Pitfalls in the diagnosis of childhood leukaemia. Br J Haematol 2001;114:506–511.

Felix CA, Lange BJ, Chessells JM: Pediatric acute lymphoblastic leukemia: Challenges and controversies in 2000. Hematology (Am Soc Hematol Educ Program) 2000:285-302.

M. Weyl Ben Arush · J.M. Pearce

Assessment of a mediastinal mass

Assessment of a mediastinal mass

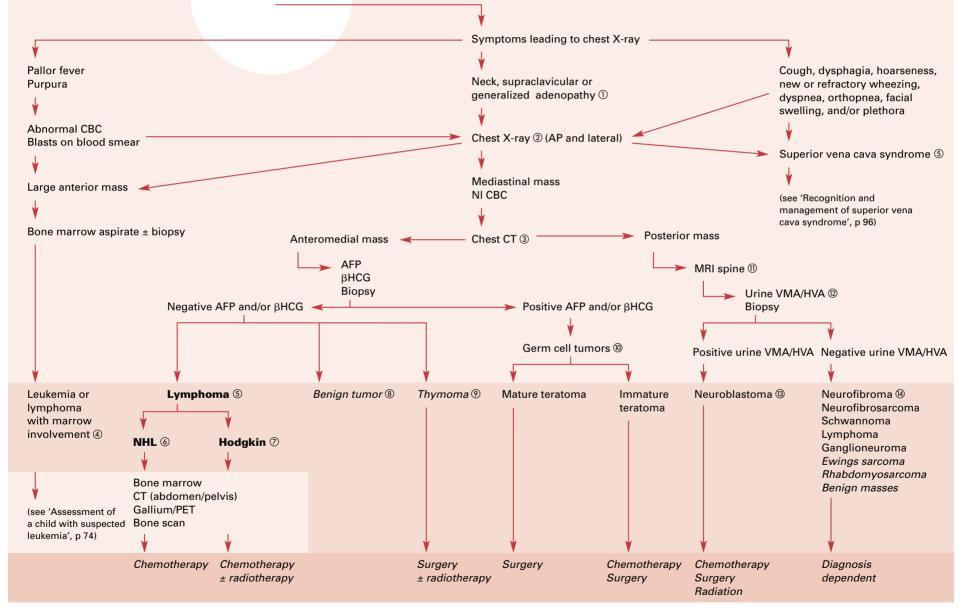

① — See algorithms on generalized and localized lymphadenopathy for additional details of clinical presentation. Cancerous nodes are generally very firm and fixed to underlying structures. It is often possible to discern several different nodes matted together. They are not warm, tender or fluctuant and do not respond to antibiotics. Supraclavicular adenopathy is most often associated with malignancy.

② — It is important to assess the airway with any anteromedial mediastinal mass – airway compression can be a life-threatening emergency. On plain chest X-ray the thymus may look like a mediastinal mass, but it has a characteristic shape and does not cause tracheal deviation. Presence of paratracheal and mediastinal adenopathy increases the suspicion of malignancy.

③ — Evaluation of chest masses by CT scan is usually sufficient, especially with the high resolution and thin sections of spiral CT when available. MRI is valuable in defining posterior mediastinal masses and potential spinal canal involvement, which is an oncologic emergency to preserve neural function.

④ — Diagnosis is confirmed by bone marrow examination. The arbitrary line between leukemia with adenopathy vs. lymphoma with marrow involvement is the percentage of blasts in the marrow. Greater than 25% blasts is defined as leukemia. T cell ALL is the leukemia most commonly associated with mediastinal masses, usually with a high WBC count.

(5) — Emergency low-dose radiation is indicated when there is life-threatening airway compromise from tracheal compression. Tissue radiation can make the pathologic diagnosis difficult. Ideally, biopsy of the mass occurs before radiation or from a node outside the radiation field. Chemotherapy can also be used before a biopsy, but within 24– 48 h all of the tumor will be affected and it may be difficult to impossible to make a pathologic diagnosis thereafter.

(6) — Mediastinal non-Hodgkin lymphoma is most commonly of T cell phenotype. It is possible to make the diagnosis from pleural fluid or bone marrow if those tissues are involved. Evaluate the spinal fluid for malignant involvement. Except for emergency radiation for the airway, therapy is based on chemotherapy alone. ⑦— 20–30% of children present with B symptoms (night sweats, weight loss of >10% body weight, and/or fevers >38°C). Nodes are generally not painful or tender but have a 'rubbery' firmness, and often have a variable growth rate. Gallium scan is positive in 40–60% of the cases and can be used to follow the disease response with treatment, but it is also positive in many nonmalignant inflammatory conditions. PET scanning is gaining favor as it is more specific to identification of lymphoma sites and as a marker of disease response is more highly predictive of cure.

(8) — Benign tumors are usually located in the anteromedial mediastinum: bronchogenic cysts, goiter, lipoma, lymphangioma, and enteric cysts are the most frequent and are diagnosed by open biopsy. In the posterior mediastinum, neurenteric cysts are generally associated with congenital abnormalities of the thoracic spine. The CT findings will often suggest these diagnoses.

(9) — Nearly one-half of these tumors are asymptomatic, but up to 30% of all patients, with or without symptoms, can have myasthenia gravis. The histologic diagnosis is made through open biopsy or mediastinoscopy. Treatment is surgical excision.

(10) — These tumors are usually asymptomatic until they reach a considerable size and may produce tracheal and bronchial compression. Tumor markers such as α -fetoprotein (AFP) and human chorionic gonadotrophin (β HCG), both detected in serum, may be the only clues to diagnosis. Interpreting AFP in infants can be difficult as they normally have a high level at birth and a variable half-life. Mature teratomas are negative for these markers and, therefore, the presence of a positive marker indicates a malignant component within the mass. A biopsy, open or by mediastinoscopy, is necessary to differentiate the subtype of germ cell tumor although treatment is currently the same for all groups. Completely mature teratomas respond only to surgical resection.

① — Posterior masses adjacent to the vertebra can invade the spinal cord. If the cord and clinical function are compromised it is possible to preserve neurologic function by immediate initiation of chemotherapy, spot radiation or surgical laminectomy with removal of tumor. Image: Construction of urinary HVA and/or VMA can be diagnostic of neuroblastoma. Minor elevations can be due to diet intake, as phenylalanine and tyrosine raise these levels. To be significant they should be 3 SD above the mean. VMA and HVA can be measured on spot urine samples by normalizing them against creatinine levels on the same sample.

Image: Second Second

() — Neurofibroma, neurofibrosarcoma, and malignant schwannomas are all derived from the neural crest and are most commonly seen in patients with neurofibromatosis. Enteric cysts and thoracic meningoceles are very rare. Very rarely, Ewing and rhabdomyosarcoma occur in the posterior mediastinum.

Selected reading

For chapters on non-Hodgkin lymphoma, Hodgkin disease, acute lymphoblastic leukemia and neuroblastoma see Emedicine Pediatric Medicine, E medicine, 2002 (http://emedicine.com).

Hudson MM, Donaldson SS: Hodgkin's disease. Pediatr Clin North Am 1997;44:891–906.

Shad A, Magrath I: Non-Hodgkin's lymphoma. Pediatr Clin North Am 1997;44:863–890.

Strollo DC, Rosado de Christenson ML, Jett JR: Primary mediastinal tumors. I. Tumors of the anterior mediastinum. Chest 1997;112:511–522.

Strollo DC, Rosado de Christenson ML, Jett JR: Primary mediastinal tumors. II. Tumors of the middle and posterior mediastinum. Chest 1997;112:1344–1357.

M. Weyl Ben Arush · J.M. Pearce

Assessment of an abdominal mass

Assessment of an abdominal mass

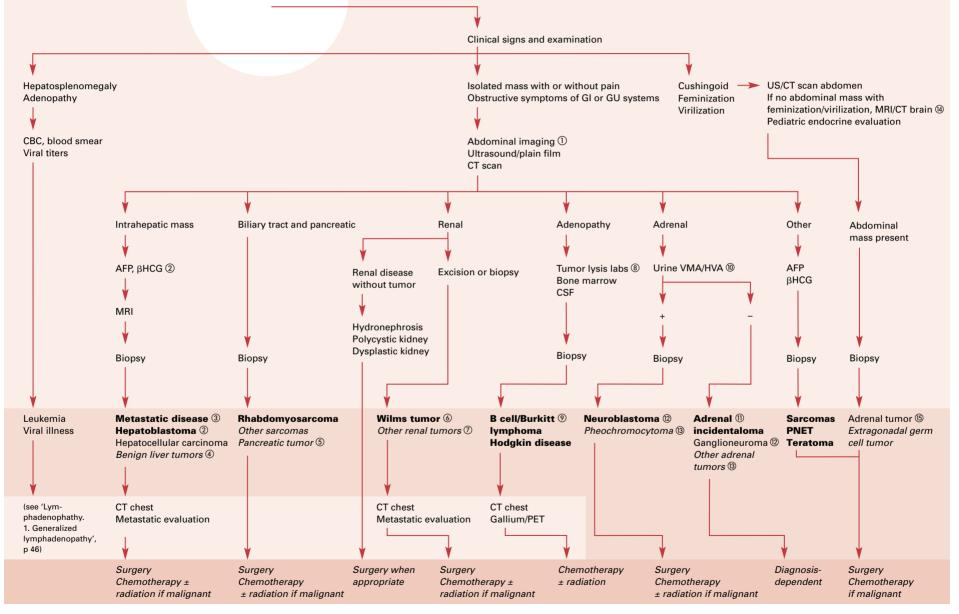

papillary-cystic tumors and hemangiomas. Malignant tumors are similar to those of adults.
(a) — Most children are asymptomatic and diagnosed because a flank mass is felt by a family member or physician. The tumor is generally ballotable and smooth. Those with symptoms have abdominal pain, fever, anemia (from intratumor hemorrhage), hematuria (20%) and/or hypertension. While most children with Wilms tumor are otherwise normal, there is an increased incidence in children with Beckwith-Wiedemann syndrome, aniridia, hemihypertrophy and

① — Plain X-rays are most helpful to evaluate for GI obstruction or to rule out constipation as a cause of the 'mass'. US is more useful for rapid evaluation of abdominal masses. In neonates, cystic and fluid filled masses are generally benign but solid masses must be considered malignant until proven otherwise. More than 50% of flank masses in the newborn are non-malignant renal anomalies. In Wilms tumor US can often clarify whether tumor extends into the inferior vena cava. CT with oral and i.v. contrast can define the extent of the mass, helping the surgeon decide whether to attempt total resection or biopsy only. High resolution spiral CT or MRI better define the extent

of hepatic lesions.

(2) — Hepatoblastoma is the most common pediatric liver tumor in most areas, but where chronic active hepatitis is common, hepatocellular carcinoma is more prevalent. Hepatoblastoma, an embryonal tumor, arises in normal liver, is most commonly unifocal and in the right lobe. However, it can be multifocal and involve the entire liver. Hepatocellular carcinoma is more frequent in older children, more likely involves both lobes at diagnosis, generally arises in already damaged liver tissue and is difficult to cure. Both present with hepatomegaly and abdominal pain and can have elevated AFP (in 90% of hepatoblastoma and 60% of hepatocellular carcinoma). Staging is dependent on site, vessel invasion, resectability and metastases. The combination of US, CT and MRI can define many of these issues, including vascular involvement.

(3) — The tumors which most often metastasize to the liver are Wilms tumor, neuroblastoma and ovarian tumors.

④ — One third of primary liver tumors are benign and include hemangioendothelioma, mesenchymal hamartoma, focal nodular hyperplasia and adenoma.

⑤ — Pancreatic tumors are rare but include benign papillary-cystic tumors and hemangiomas. Malignant tumors are similar to those of adults

genitourinary anomalies. Anaplastic histology confers a worse prognosis. In Europe it is common to make the diagnosis by biopsy and then chemotherapy is delivered before definitive resection. In the United States total resection is attempted at diagnosis, followed by chemotherapy – survival rates are the same with both approaches.

⑦— Non-Wilms renal tumors include *rhabdoid* (2% of renal tumors, probably neurogenic in origin, often presents with metastatic disease in the lung, liver or brain, and has a very poor prognosis), *clear cell sarcoma of the kidney* (4% of renal tumors, 40–60% have bone metastases, poor prognosis), *renal cell carcinoma* (very rare in children and behaves like adult cases) and *congenital mesoblastic nephroma* (two subtypes, one benign and one malignant, treated like Wilms tumor).

(8) — CSF and/or bone marrow involvement in B-cell lymphoma permits diagnosis without an abdominal biopsy as may paracentesis of malignant ascites. Tumor lysis syndrome can be present at diagnosis in these rapidly dividing tumors. See 'Recognition and management of tumor lysis syndrome', p 94.

 See 'Assessment of a pelvic mass' (p 80) for more information on B cell lymphomas. When Hodgkin disease arises in the abdomen, there may be no signs or symptoms until there is spread to clinically palpable nodes. Eosino- philia occurs in approximately 15% of patients (see 'Assess-ment of a mediastinal mass' (p 76).

Image: Construction of the second second

① — Incidentalomas are adrenal masses coincidentally identified by ultrasound, CT or MRI done for other reasons. They occur on about 3% of all abdominal CTs. They are small (usually <3 cm), may have calcifications and are probably residual from old adrenal trauma. 10% of these secrete catecholamines and need further intervention – the rest are 'incidental', benign and may be left alone.

0 — Embryonal neural tumors from the sympathetic nervous system range from malignant (neuroblastoma) to com-

pletely benign (ganglioneuroma). Prognosis is dependent on age (less than one improves prognosis), stage, tumor histology and resectability. Molecular biologic markers like MYCN gene amplification confer a worse prognosis. Cortical bony metastases confer a worse prognosis. Children less than 1 year of age with metastatic disease not involving cortical bone, and a small primary mass have stage IVs which can spontaneously regress without treatment.

Image: Bernom State S

() — CT/MRI of brain is necessary to identify pituitary tumors that can cause precocious puberty.

(5) — Adrenal tumors can cause Cushing syndrome or either feminization or virilization. Extragonadal abdominal germ cell tumors are generally retroperitoneal, usually in children under the age of 2 years, and can cause precocious puberty. They present with pain and/or obstructive symptoms of bowel or urinary tract. Hepatic teratomas are seen soon after birth and are associated with very elevated AFP levels.

Selected reading

Broecker B: Non-Wilms' renal tumors in children. Urol Clin North Am 2000;7:463–469.

Castleberry RP: Biology and treatment of neuroblastoma. Pediatr Clin North Am1997;44:919–937.

Graf N, Tournade MF, deKraker J: The role of preoperative chemotherapy in the management of Wilms tumor: The SIOP Studies. Urol Clin North Am 2000;27:443–454.

Neville HL, Ritchey ML: Wilms' tumor, overview of the National Wilms Tumor Study Group results. Urol Clin North Am 2000;27:435–442.

Schteingart DE: Management approaches to adrenal incidentalomas. Endocrinol Metab Clin 2000;29:127–139.

Stringer MD: Liver tumors. Semin Pediatr Surg 2000;9:196–208.

M. Weyl Ben Arush · J.M. Pearce

Assessment of a pelvic mass

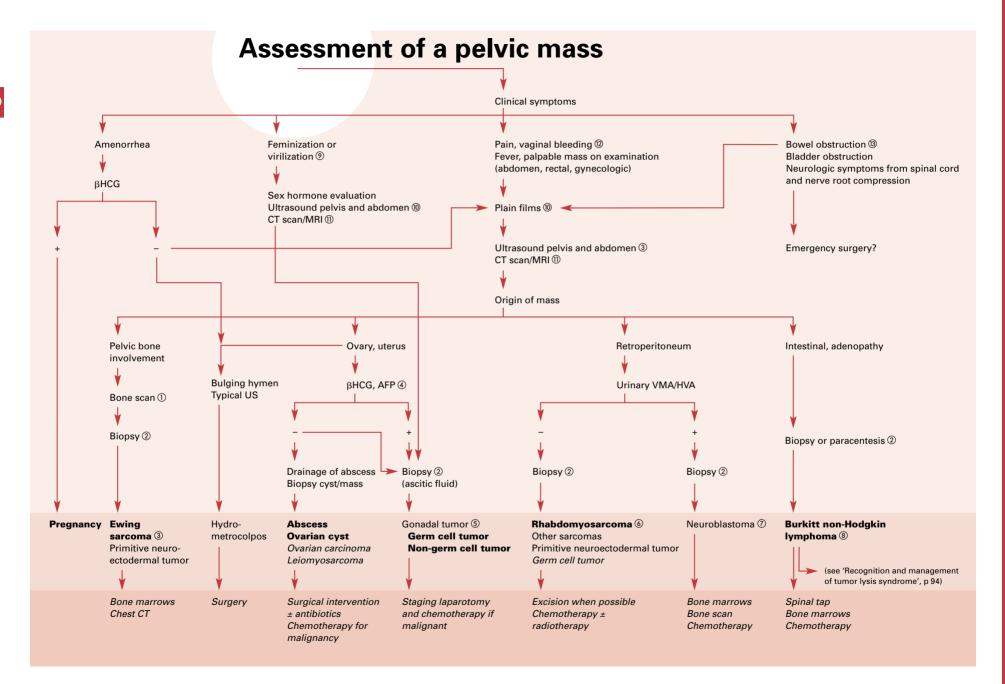

 \bigcirc — A bone scan can determine the extent of tumor in the pelvic bones and other distant sites of osseous involvement.

② — There are several options for obtaining tissue for histologic diagnosis. US-guided biopsy (fine-needle aspirate or needle-core biopsy), biopsy through rectoscopy or cystoscopy, laparoscopy or open biopsy through laparotomy. If the tumor has associated ascites, a paracentesis may yield diagnostic fluids (especially in GCT and lymphomas). The approach is determined by the skill and experience of the surgeon as well as the information needed (such as whether there are peritoneal studs in a GCT which may require direct visualization by laparotomy). Fine-needle aspirate may be performed in very sick children but in most cases does not provide enough material to obtain all of the histologic and molecular genetic information required.

③ — Ewing sarcoma and primitive peripheral neuroectodermal tumor (PNET) belong to the same family of neuralderived tumors. PNET tends to be more differentiated and has a higher incidence of positive pathology markers such as neuron-specific enolase (NSE) and S100 which are indicators of more mature neural differentiation within the tumor.

(4) — α -Fetoprotein (AFP) levels are normally very high in neonates and this may mask tumor-induced elevation of AFP. The majority of germ cell tumors (GCT) in neonates are benign, requiring surgical excision only. Sacrococcygeal tumors are more frequent in children under the age of three. Fifty percent of these are in neonates, primarily in girls.

5 — Gonadal tumors are ovarian and testicular. The majority of gonadal tumors are germ cell in origin and onethird of these GCT arise in the ovary; peak incidence is at 10 years of age, and 70% are mature teratomas which require surgical excision only. Ovarian tumors may not present until they are very large and may present with torsion or rupture. The pattern of spread of malignant GCT is ascites and peritoneal implants followed by metastases to lung, lymph nodes and liver. GCT occurring in extragonadal sites are most frequently benign mature teratomas, but they may contain some malignant components requiring therapy; therefore, careful pathologic study of the entire tumor is essential. The majority of malignant GCT involve extraembryonal differentiation and secrete either AFP and/or BHCG (AFP in yolk sac tumor and BHCG in choriocarcinoma). Elevation of these markers in the serum is of great value both in diagnosis and management. GCT can arise outside the gonad, most commonly as sacrococcygeal teratoma

identified as an external protuberance. GCT occasionally originate in the retroperitoneum. Non-GCT gonadal tumors include sex cord-stromal tumors (granulosa and Sertoli Leydig cell) or epithelial tumors. Ovarian carcinomas are extremely rare in childhood.

6 — Rhabdomyosarcoma (RMS) arises from mesenchymal cells committed to developing into striate muscle. The histologic subtypes are correlated with the prognosis. Botryoid and spindle-cell RMS are the rarest subtypes and have the best prognosis. Alveolar RMS (high incidence of a t2;13 chromosomal translocation) is generally seen in the extremities in adolescents, and has the worst prognosis. Two-thirds of all RMS are embryonal which are more often seen in the trunk of younger children and have an intermediate prognosis. About 25% of all RMS occur in the GU/retroperitoneal area and they can be very large masses before causing physical symptoms such as bladder obstruction. Botryoid RMS typically presents as a grape-like cluster protruding from the cervix or vagina in very young girls. RMS are sensitive to both chemotherapy and radiation with most successful treatment regimens incorporating both if the resection is not complete (for sarcomas other than rhabdomyosarcoma, see 'Assessment of a soft tissue mass', p 82).

⑦— Neuroblastoma rarely originates in the pelvis but when it does it can extend into the neural foramina and compress the nerve roots (see 'Assessment of an abdominal mass', p 78).

(8) — The pelvis/abdomen is the most frequent primary site (90%) of Burkitt (B cell) lymphoma. The most common presentation is a rapidly growing mass, often producing ascites. This leads to pain, abdominal swelling and intestinal obstruction, and can serve as a lead point for an intussusception. Tumor lysis is very common and often life threatening. Diagnosis can be made from tumor biopsy, ascitic fluid or involved bone marrow. The cells are clonal B cells with surface immunoglobulin and there are characteristic translocations seen that are pathognomonic (t8;14, t8;22 or t2;8). Chemotherapy is very effective.

(9) — Precocious puberty or virilization can result from ovarian non-germ cell (stromal) tumors, less often from germ cell tumors, and rarely from extragonadal pelvic germ cell tumors. Keep in mind that adrenal adenomas and carcinomas will cause similar symptoms. Pediatric endocrine assessment is indicated. Image: Plain X-rays and ultrasound can demonstrate calcifications in the case of benign gonadal tumors or neuroblastoma. US is very useful in assessing ureteral obstruction which could require emergency urinary diversion to preserve renal function. Ovarian masses can be determined to be cystic or solid and hydrometrocolpos can be identified.

① — Contrast-enhanced CT gives information on the primary tumor and intra-abdominal metastases. Spiral CT and MRI have the advantage of imaging the tumor in the coronal and sagittal planes. MRI better defines spinal cord invasion.

 Waginal bleeding can be due to a botryoid rhabdomyosarcoma which presents as a grape-like cluster of clear tissue protruding from the vagina or cervix, which should be excised or biopsied. Vaginal bleeding is also caused by feminization due to sex-hormone-secreting ovarian or adrenal tumors.

Image: Image:

Selected reading

Cheville JC: Classification and pathology of testicular germ cell and sex cord-stromal tumors. Urol Clin North Am 1999;26:595–609.

Groff DB: Pelvic neoplasms in children. J Surg Oncol 2000;77:65–71.

Pappo AS, Shapiro DN, Crist W: Rhabdomyosarcoma: Biology and treatment. Pediatr Clin North Am 1997;44: 953–972.

Pfeifer SM, Gosman GG: Evaluation of adnexal masses in adolescents. Pediatr Clin North Am 1999;46:573–592.

81

M. Weyl Ben Arush · J.M. Pearce

Assessment of a soft tissue mass

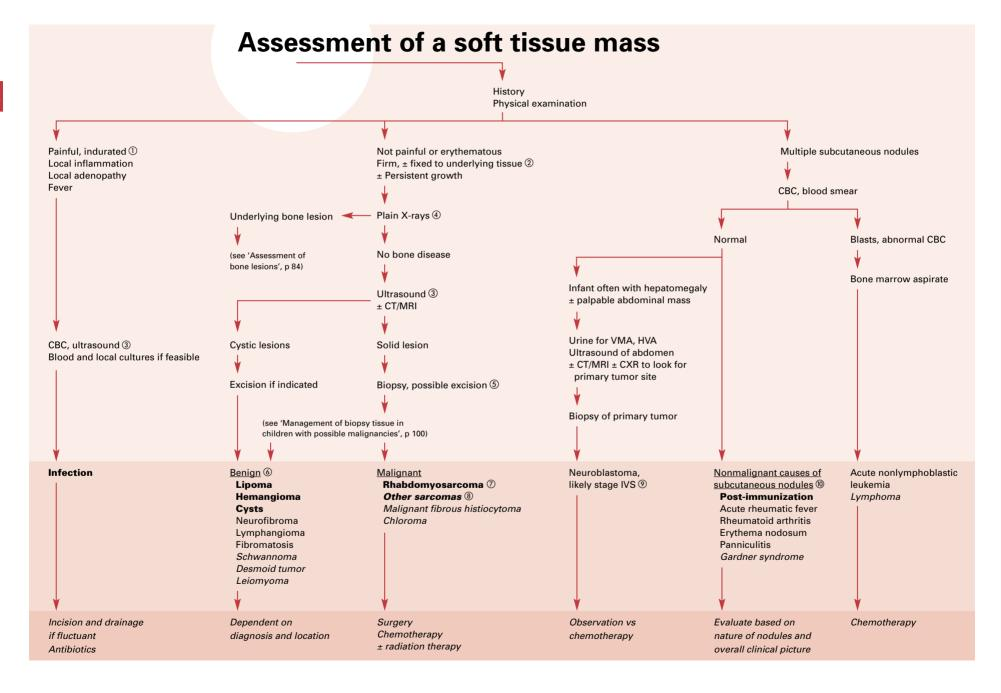

① — Pain, induration and inflammation are hallmarks of infection. Although superficial tumors can get irritated by trauma and demonstrate similar symptoms, infections are usually easily identified clinically. A trial of antibiotic therapy is reasonable before proceeding to an expensive evaluation. If there is fluid or fluctuance (which may be better defined by ultrasound), needle aspiration and culture or incision and drainage may take priority over other tests. Ultrasound can also help define the extent of a deep soft tissue infection.

② — Most tumors, whether benign or malignant, are painless and firm. Malignant lesions can be fixed to underlying tissue as they infiltrate tissue planes but even some benign lesions can be very infiltrative, aggressive and locally destructive.

③ — Ultrasound can be helpful if the soft tissue mass has no underlying bone pathology. It can distinguish cystic from solid lesions and is very helpful in identifying hemangiomas. In defining soft tissue masses, MRI appears to be superior to CT scan. The former can often identify vascular involvement without contrast enhancement.

④ — Plain X-rays may identify bone fractures, hematomas, calcifications, cystic components or a primary bone lesion with a soft tissue extension/reaction. In Langerhans cell histiocytosis, there may be soft tissue swelling over bony osteolytic lesions.

(5) — Fine-needle aspirates and needle core biopsies can establish malignancy but often do not provide adequate material to identify subtypes of sarcoma or to do necessary cytogenetic and molecular studies. Excisional biopsy may be done especially if likely benign or if significant damage can be avoided to normal tissue. Soft tissue cysts are almost always benign and are simply excised if clinically indicated.

(6) — Benign tumors can be locally invasive and destructive but do not metastasize. Lipomas are common and occur most in subcutaneous fat. Hemangiomas most commonly occur in the skin with 60% in the head and neck region. Large hemangiomas can produce serious complications such as airway obstruction or thrombocytopenia from platelet consumption. Most start in the neonatal period and often enlarge for the first few months following birth, followed by spontaneous involution. If they are causing symptomatology they will often regress in response to high dose corticosteroids and/or interferon- α . Neurofibromas and schwannomas primarily occur along peripheral nerves but can also occur in the central trunk. They are seen primarily in individuals with neurofibromatosis and can be very large and locally destructive. Surgical resection is the only effective treatment modality. Rarely, they can become malignant. Desmoid tumors are derived from fibroblasts and are locally very aggressive. They do respond to low-dose chemotherapy which can make resection easier. Fibromatosis arises from neoplastic myoblastic-fibroblastic tissue and is most common in early childhood. Infantile myofibromatosis arises as a solitary mass in the very young. Lymphangiomas are lymphatic malformations that can be localized or generalized, and commonly occur in the cervicofacial region, thorax or axilla. Leiomyoma is a very rare smooth muscle tumor and must be differentiated from leiomvosarcoma.

⑦— Rhabdomyosarcoma (RMS) is the most common soft tissue tumor (STS) in childhood (see 'Assessment of a pelvic mass', p 80, for more details on RMS in general).

⑧ — Non-rhabdomyosarcoma soft tissue tumors (NRSTS) are a heterogeneous group of tumors which range from well-differentiated and nonaggressive to aggressive and metastasizing. They are rare in children but increase in frequency with age. The most common sites are extremities, trunk wall and peritoneum. Involvement of regional nodes is less frequent than in rhabdomyosarcoma. In general, larger tumors have a worse prognosis. Because of their rarity, our therapeutic experience is limited. Complete surgical resection is critical. Most do respond to chemotherapy. Preresection chemotherapy may shrink an inoperable mass and make its complete resection possible. In metastatic disease chemotherapy is the prime treatment. Radiation therapy may be beneficial when the surgical margins are not free of tumor. Some NRSTS include: peripheral primitive neuroectodermal tumor is neural-derived and presents most commonly around the chest. Synovial sarcoma (40% of NRSTS) often has fibrous and glandular components with epithelial differentiation, usually around the knee or thigh. The translocation tX;18 is seen in this tumor. Fibrosarcoma (13% NRSTS) is the most common NRSTS in children less than one year of age. It arises from fibrous tissue and in children under age five it is usually low grade. In older children fibrosarcomas are much more aggressive with a high local recurrence rate and lung metastases. Malignant fibrous histiocytoma can be very aggressive locally and

also has the ability to metastasize. The cell of origin is not known in this tumor. Neurofibrosarcoma (10% NRSTS) and schwannomas arise from peripheral nerves, with almost 50% occurring in patients with neurofibromatosis (NF1). They have a very poor long-term prognosis. Alveolar soft part sarcoma is a slow-growing tumor arising in the head, neck and extremities. However, over 10-20 years it is almost universally fatal so aggressive surgical management is warranted at diagnosis. Hemangiopericytoma, angiosarcoma and hemangioendothelioma arise from vascular tissue with lymphangiosarcoma originating from vascular or lymphatic endothelium. Angiosarcomas most commonly present in the liver. Hemangiopericytomas have an infantile form that has an excellent prognosis. Leiomyosarcomas occur primarily in the uterus or the GI tract. Those in the GI tract are more likely to have metastases and a poorer prognosis. There is an increased incidence of this type of sarcoma in chronically immunosuppressed patients. Chloromas are soft tissue masses due to acute nonlymphoblastic leukemia, which may precede CBC changes.

(9) — Children with neuroblastoma can have subcutaneous nodules of tumor that can appear and regress without treatment. This is most common in stage IVS which by definition is children under the age of one with a small primary and no bone metastases. Urinary VMA/HVA are elevated in 95% of neuroblastomas (see 'Assessment of an abdominal mass', 78).

(10) — Many benign disorders cause subcutaneous nodules, a number of which are included in the algorithm.

Selected reading

Coffin CM: Soft tissue tumors in the first year of life: A report of 190 cases. Pediatr Pathol 1990;10:509–526.

Coffin CM: Pathologic evaluation of pediatric soft tissue tumors. Am J Clin Pathol 1998;109(suppl 1):S38–52.

Cripe T: Rhabdomyosarcoma. Emedicine Pediatric Medicine 2002 (http://emedicine.com).

Kimmelman A, Liang B: Familial neurogenic tumor syndromes. Hematol Oncol Clin North Am 2001;15: 1073–1084.

Prieto VG, Shea CR: Selected cutaneous vascular neoplasms. Dermatol Clin 1999;17:507–520.

Assessment of bone lesions

Symptoms: bone pain (often chronic, localized versus diffuse), limp (with/without pain), refusal to use limb, palpable, hard mass or pathologic fracture

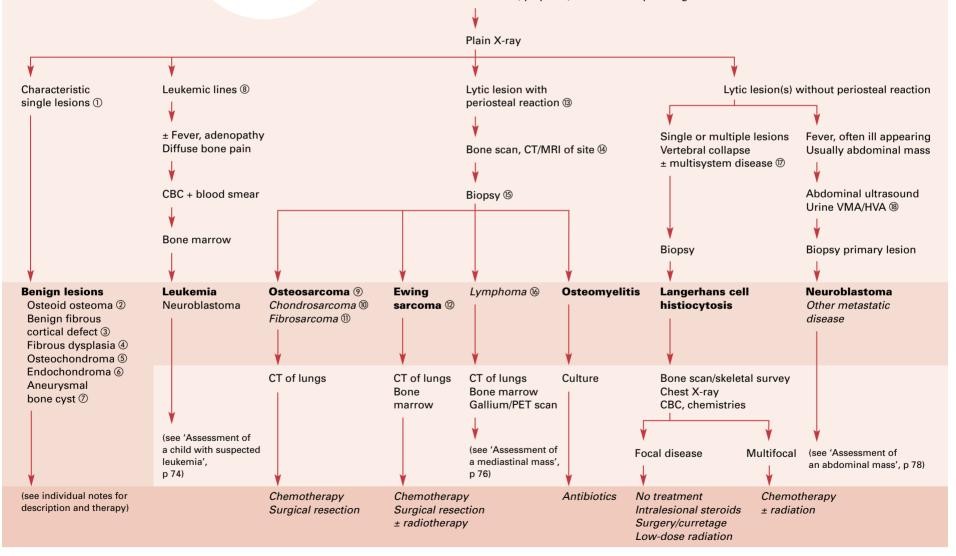

①— The radiologic appearance of most benign bone tumors establishes the diagnosis without CT, MRI or biopsy.

② — Occurs primarily in second decade, usually in lower extremities. Severe pain at rest is common. The characteristic X-ray pattern is a radiolucent nidus of osteoid tissue surrounded by sclerotic bone.

③ — Peak occurrence is at 4–10 years of age with 90% located in the distal femur. 50% of cases are bilateral. X-ray shows a loculated lesion with a sclerotic medullary border. They usually regress spontaneously.

The most common developmental osseous anomaly.
 It occurs primarily in adolescence, is more common in males, and can present with a pathologic fracture.
 Generally, resection is delayed until growth is complete.

(5) — The most common benign tumor of bone in adolescence generally occurs near the knee. If it causes pain it can be removed surgically. Classically, it is sessile and pediculated, arising from the cortex of a long tubular bone, adjacent to the epiphyses.

(6) — Single or multiple lesions of mature hyaline cartilage that can be locally aggressive and painful, and can undergo malignant degeneration. 30% arise in either metacarpals or metatarsals. Plain films show areas of rarefied bone and stippled calcifications.

 \bigcirc — These cysts affect any bone and appear as a lytic expansile lesion that is well demarcated. Treatment is surgical.

(8) — 25% of children with ALL present with symptoms of bone pain that can be multifocal. X-rays can be normal or show leukemic lines (faint lines that look like growth arrest).

(9) — Osteosarcoma is the most common malignant bone tumor with a peak incidence during adolescence and early adult life. It arises from mesenchyme and produces abnormal osteoid tissue. It can arise in any bone but mostly in the long bones with distal femur being the most common (followed by proximal humerus and proximal tibia). 15% are metastatic at diagnosis with the lungs most commonly involved. Osteosarcoma is relatively radiation resistant so therapy is based on chemotherapy and definitive resection at the time of limb salvage after several cycles of chemotherapy, when surgically possible. Tumors with >95% necrosis at the time of limb salvage have a better prognosis. (1) — Chondrosarcoma: most common in older adults and primarily in the pelvis.

① — Fibrosarcoma: primarily in distal extremities, behaves similarly to osteosarcoma but does not produce osteoid.

1 Ewing sarcoma originates in neural tissue of the intramedullary cavity but often invades cortex into surrounding soft tissue. Pathologically, it is a small round blue cell tumor similar to lymphoma and neuroblastoma. However, neural markers can be present and there is a characteristic chromosomal translocation t11:22 which forms a chimer between the EWS gene and a known oncogene, Fli1. Some tumors have a t21:22 translocation instead. Half of Ewing sarcomas occur in the axial skeleton and half in the extremities. 25-30% of the tumors are metastatic at diagnosis. It is both chemotherapy and radiation sensitive. Radiation is reserved for tumors that are unresectable after initial chemotherapy, or after partial excision. As with osteosarcoma, limb salvage procedures are used when possible and the degree of necrosis at the time of limb salvage is prognostically significant.

Image: Constructive bony lesions can have soft tissue extension (most common in Ewing sarcoma). In osteogenic sarcoma there may be calcifications from aberrant new bone formation. Any destructive lesion can show periosteal reactions – slower-growing lesions typically show onion-skinning (thin arches of concentric periosteum over the area of destroyed bone) while rapid growth causes Codmans triangle (rapidly elevated periosteum appears angulated) or a sunburst pattern. Only biopsy can definitively distinguish these lesions.

Image: CT and MRI can delineate the extent of the lesion, for both soft tissue and intraosseous extension. It is helpful to do these scans before the biopsy to help the surgeon analyze the best approach. Bone scans are necessary to look for evidence of distant bony metastases.

(b) — When a malignant bone tumor is anticipated, the biopsy is best done by an oncologic orthopedist experienced with limb salvage procedures. After biopsy and chemotherapy, the mass is removed while avoiding amputation when surgically possible. For local tumor control, the biopsy site must be excised so it is best that one surgeon does both procedures. Needle biopsies may provide enough tissue for a diagnosis, but not enough for important biologic studies, and the procedure may allow tumor spread into soft tissue sites.

(B) — Primary bone lymphoma is rare in children, occurring mainly in adolescents. Radiographically, it most resembles Ewing sarcoma. It is generally a large B cell lymphoma histologically. A bone lymphoma is considered disseminated at diagnosis and treated with aggressive chemotherapy with radiation reserved for resistant lesions.

⑦ — A well-circumscribed osteolytic lesion is typical of Langerhans cell histiocytosis. Isolated lesions often present as a lump, with or without pain. Any bone can be affected, but skull is the most common. Diagnosis is confirmed by biopsy. This nonmalignant disorder can be localized to one or more osseous sites or it can have multiorgan involvement (including pituitary with diabetes insipidus, skin rashes resembling seborrheic dermatitis, liver, lung and bone marrow). Treatment modalities include simple curettage or intralesional corticosteroids for isolated bony lesions, chemotherapy (depending on location and extent of the disease) and, occasionally, low-dose radiation. Smaller lesions in less critical, non-weight-bearing bones often resolve spontaneously without therapy.

Image: Bone metastases present as a lump or as a persistent area of pain. Most often due to neuroblastoma with positive urinary VMA and HVA, but rarely due to other malignancies.

Selected reading

Himelstein BP, Dormans JP: Malignant bone tumors of childhood. Pediatr Clin North Am 1996;43:967–984.

Hornicek FJ, Gebhardt MC, Sorger JI, Mankin HJ: Tumor reconstruction. Orthop Clin North Am 1999;30:673–684.

Leet Al: Evaluation of the acutely limping child. Am Fam Physician 2000;6:1011–1018.

Miller SL, Hoffer FA: Malignant and benign bone tumors. Radiol Clin North Am 2001;39:673–699.

Toretsky JA: Ewing sarcoma and primitive neuroectodermal tumors, see Emedicine – Pediatric Medicine, 2002 (http://emedicine.com)

85

S. Bailey

Initial management of a child with a newly diagnosed brain tumor

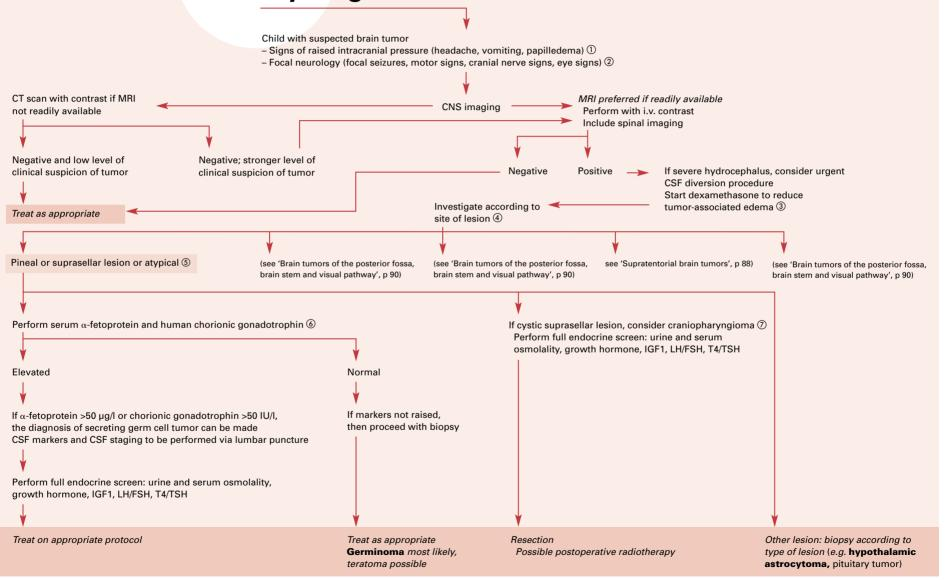

① — Raised intracranial pressure headaches are typically present on waking. However, this is not universally so. Vomiting may occur in isolation and an index of suspicion must be maintained. The headaches typically get worse over time and last for longer each day. Papilledema is a relatively late sign. In extremis the child will show signs of coning and become obtunded. A sixth nerve palsy may be present.

② — All unexplained focal seizures in children require CNS imaging as do unexplained neurological signs.

(3) — MRI with i.v. contrast is the preferred imaging study and should be done if available readily. CT imaging is more widely and often more rapidly available and if so should be done first. CT scanning should always be done with contrast when looking for brain tumors and is best read by a radiologist experienced in neuroradiology. CT scanning can occasionally miss a brain tumor so MRI should be performed if the clinical level of suspicion is strong. If the CT scan is positive, MRI scanning of head and spine is mandatory before definitive treatment is given. Postoperative imaging is very difficult to interpret especially when looking for spinal disease since a lot of post-surgical debris may be present.

(4) — If a biopsy is performed it must be noted that pathology of brain tumors can be very difficult. The results should be seen initially or reviewed by a neuropathologist with significant experience of pediatric brain tumors prior to the institution of therapy beyond the initial surgery. (5) — Given the close proximity or involvement of the hypothalamus/pituitary axis in suprasellar lesions, a basic pre-operative endocrine workup is essential to detect any gross endocrine disturbances. This should involve measures of both anterior and posterior pituitary function including growth hormone, IGF1, LH/FSH, T4/TSH. Diabetes insipidus must be considered; it is commonly the presenting feature in germinomas. It is advisable to involve a pediatric endocrinologist prior to surgery, as they may suggest more detailed investigations prior to surgery in certain cases but will certainly be needed for long term follow-up.

6 — Germ cell tumors are typically found in the pineal or suprasellar region but may be found elsewhere. A high index of suspicion of these tumors must be maintained especially if the lesion is not typical for any other type of tumor. Secreting germ cell tumors will have raised serum markers (α-fetoprotein and/or human chorionic gonadotrophin, HCG) in both the serum and/or the CSF. A diagnosis can be made on raised markers and biopsy is not needed. These tumors respond well to a combination of chemotherapy and radiotherapy. Germinomas may have marginally raised markers but do not reach the 50 µg/l level. These tumors respond very well to radiotherapy.

⑦ — Craniopharyngiomas present at a median of 8 years of age. The majority of these tumors are cystic. These children may present with raised ICP, visual changes, disorders in pituitary function and sometimes mental abnormalities. Most centers use postoperative radiotherapy.

Selected reading

Freeman CR, Farmer JP, Montes J: Low grade astrocytomas in children: Evolving management strategies. Int J Radiat Oncol Biol Phys 1998;41: 979–987.

Finlay JL: Chemotherapy for childhood brain tumours: An appraisal for the millennium. Child's Nerv Syst 1999;15: 496–497.

Heideman RL, Packer RJ, Albright LA, Freeman CR, Rorke LB: Tumours of the central nervous system; in *Pizzo PA*, *Poplack DG* (eds): Principles and Practice of Paediatric Oncology. Philadelphia, Lippincott-Raven, 1997, pp 633–697.

Plowman PN, Pearson ADJ: Tumours of the central nervous system; in *Pinkerton CR, Plowman PN* (eds): Paediatric Oncology: Clinical Practice and Controversies, ed 2. London, Chapman & Hall Medical, 1999, pp 320–356.

S. Bailey

Supratentorial brain tumors

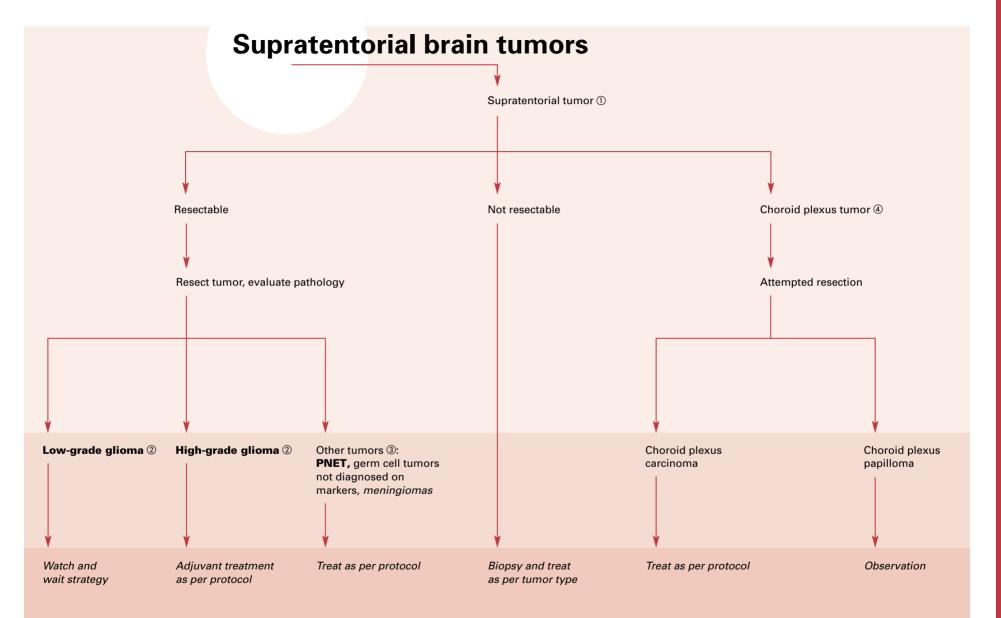

(1) — Supratentorial tumors may present in a variety of ways; focal seizures, headaches and neurological deficits are the most common. If a supratentorial tumor is not typical of any tumor type, then germ cell markers (α -fetoprotein, human chorionic gonadotrophin) need to be done prior to biopsy/resection; positive germ cell markers allow the diagnosis of a secreting germ cell tumor to be established without biopsy. Chemotherapy and radiotherapy, the best initial therapy for secreting germ cell tumors, can then be started.

② — Low-grade gliomas can be observed with serial MRI scanning unless resection has not been possible. If unresectable, either chemotherapy or radiotherapy are very good treatment options. High-grade gliomas (anaplastic astrocytomas and glioblastoma multiforme) need adjuvant treatment with radiotherapy ± chemotherapy. Survival rates for these tumors are only in the region of 20%. ③ — Other tumors such as PNET, germ cell tumors and meningeal tumors are treated according to the current treatment recommendations for those tumors.

④ — Choroid plexus tumors are usually easily recognizable on MRI scan. They are treated initially with surgery and if papillomatous then no further treatment is usually needed in the case of complete resection. Choroid plexus carcinomas, however, need adjuvant treatment usually with chemo- and radiotherapy.

Selected reading

Bailey S, Skinner R, Lucraft H, Perry R, Todd N, Pearson ADJ: Pineal tumours in the North of England, 1968–1993. Arch Dis Child 1996;75:181–186.

Heideman RL, Packer RJ, Albright LA, Freeman CR, Rorke LB: Tumours of the central nervous system; in Pizzo PA, Poplack DG (eds): Principles and Practice of Paediatric Oncology. Philadelphia, Lippincott-Raven, 1997, pp 633–697.

Kleiheus P, Cavenee WK (eds): Tumours of the Nervous System. Pathology and Genetics. WHO Classification of Tumours. New York, IARC Press, 2000.

Plowman PN, Pearson ADJ: Tumours of the central nervous system; in Pinkerton CR, Plowman PN (eds): Paediatric Oncology. Clinical Practice and Controversies, ed 2. London, Chapman & Hall Medical, 1999, pp 320–356.

Pollack IF, Boyett JM, Finlay JL: Chemotherapy for high grade gliomas of childhood. Child's Nerv Syst 1999;15:529–544.

Brain tumors of the posterior fossa, brain stem and visual pathway

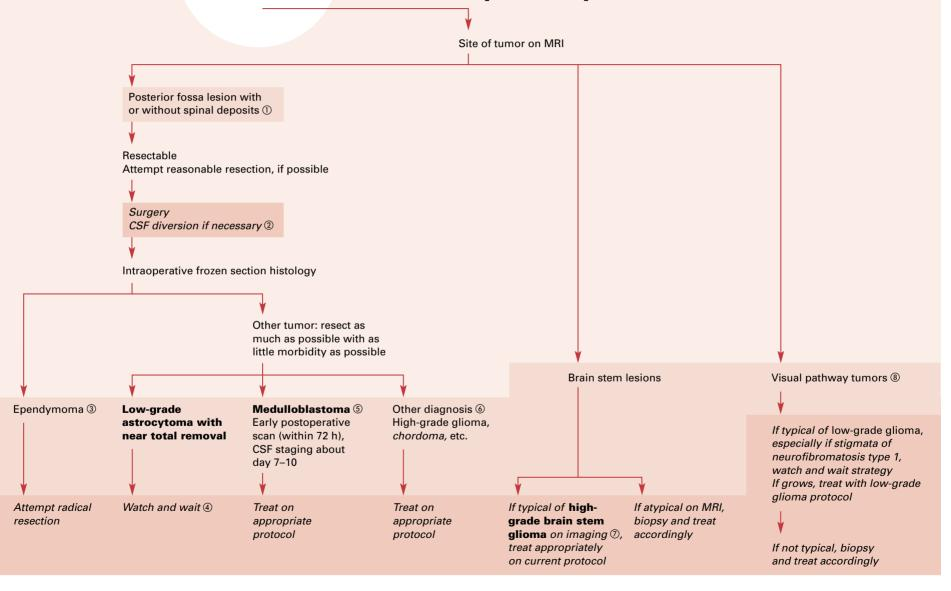

① — If a MRI scan shows a posterior fossa lesion it is critical to closely study the spinal imaging especially if a medulloblastoma or ependymoma is suspected. The presence of metastases alters the prognosis and may have a bearing on treatment decisions. Contrast must always be given for these scans.

② — If there is associated hydrocephalus (as is usually the case) CSF diversion may be necessary. Often removal of the tumor is sufficient to allow drainage although an external ventricular drain is usually left in for a few days. If further CSF diversion is needed a third ventriculostomy offers many advantages although a ventricular peritoneal shunt is often used. If an experienced pediatric neurosurgeon is not available then a temporary external ventricular drain (EVD) with resection a few days later may be the best option.

③ — Intraoperative frozen section is mandatory in cases where an ependymoma is suspected. Ependymomas require radical excision for cure and a more aggressive surgical approach is needed even at the cost of increased morbidity. It is not as critical to remove the entire tumor from a patient with medulloblastoma, as a small amount of residual tumor does not alter the prognosis.

④ — Low-grade astrocytomas often have a typical MRI appearance with a small enhancing nodule and a large cystic component. Treatment is usually surgical resection alone even if there is a small residual mass.

(5) — Medulloblastomas are usually treated with a combination of chemotherapy, and craniospinal radiotherapy with a boost in dose to the posterior fossa. CSF staging alters the prognosis but not necessarily the treatment. Medulloblastoma cells should be looked for in the CSF 7–10 days postsurgery as the presence of these may affect the prognosis. Early postoperative scan provides a better measure of residual tumor mass as well as a baseline for follow-up. Early postoperative scanning is indicated in most tumors except for low-grade astrocytomas in which it is best to wait 3 months unless there is a clinical indication for an earlier scan.

(6) — Other posterior fossa tumors are rare but include the high-grade gliomas and their variants which are treated as per high-grade gliomas elsewhere (see note 7 below). Chordomas are base of skull tumors that are very slow growing and cured by surgery alone. Chordomas are usually resistant to chemotherapy and radiotherapy.

 \bigcirc — If brain stem lesions look typical of an infiltrating high-grade glioma on MRI scan most centers do not biopsy these lesions but treat on their current protocol in which radiotherapy ± chemotherapy is the mainstay of treatment. These children do not have a good outlook with a survival rate of around 10%. They usually present with cranial nerve palsies and pyramidal signs. Atypical lesions require a tissue diagnosis. (3) — Biopsy is not usually performed in a child with a lesion typical of a visual pathway astrocytoma. Visual pathway tumors are common in children with neurofibromatosis type 1 but do occur in others as well. Visual pathway tumors, especially in those with NF1, often remain static with no further treatment although regular imaging as well as ophthalmologic assessment is mandatory. In those children needing treatment a combination of vincristine and carboplatin is often successful. If the lesions are not typical of low-grade glioma then biopsy may need to be performed.

Selected reading

Fisher PG, Breiter SN, Carson BS: A clinicopathologic reappraisal of brain stem tumour classification. Identification of pilocytic astrocytoma and fibrillary astrocytomas as specific entities. Cancer 2000;89:1569–1576.

Kuhl J: Modern treatment strategies in medulloblastoma. Child's Nerv Syst 1998; 14:2–5.

Shiffer D, Giordana MT: Prognosis of ependymoma. Child's Nerv Syst 1998;14:357–361.

S. Bailey

Initial management of a child with a tumor involving or near the spinal cord

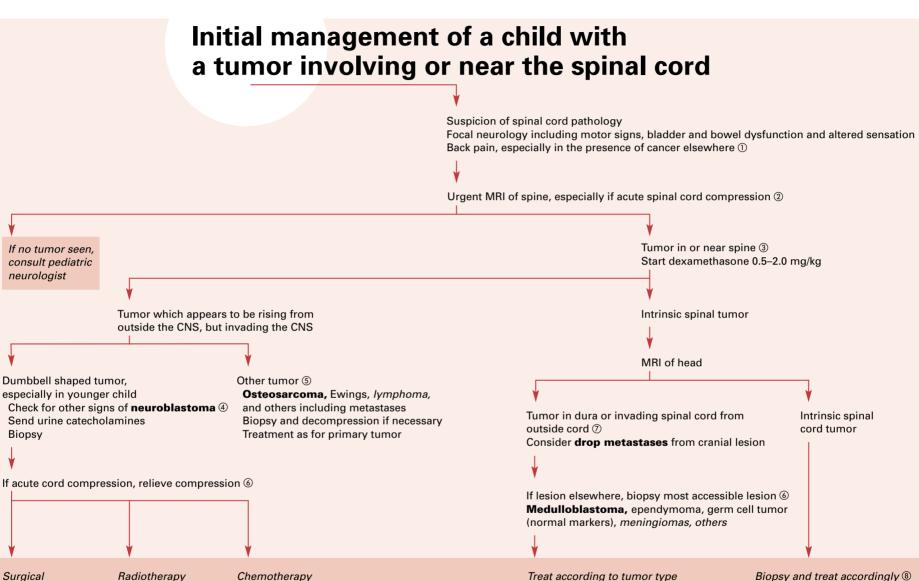

Biopsy and treat accordingly Myxopapillary ependymoma Astrocytomas

laminectomy

Treatment as for neuroblastoma Spinal cord tumors constitute 4% of childhood tumors. A high index of suspicion must be maintained, as the onset of symptoms is often insidious. Back pain in children (especially younger children) is not a common complaint and should always be treated seriously. A careful neurological examination must always be performed.

② — CT scanning is not sufficient for imaging suspected spinal pathology and MRI scan is mandatory. MRI scan must be performed even if there is only a suspicion of pathology as early detection may make treatment options easier. The films need to be reviewed by an experienced neuroradiologist, as subtle abnormalities are easy to miss. Approximately 50% of children with acute spinal cord compression will regain neurological function after treatment. However, urgent treatment is required as the longer the signs are present the less likely the child is to recover.

③ — Dexamethasone must be used with caution if a lymphoma is suspected. The administration of dexamethasone in such patients may result in tumor lysis and adequate hydration plus allopurinol/urate oxidase must first be commenced if a lymphoma is suspected. (See 'Recognition and management of tumor lysis syndrome', p 94).

④ — Tumors arising from outside the CNS are likely to be neuroblastomas in younger children. Lesions compressing the spinal cord are classically dumbbell in shape. Treatment of cord compression can be either surgical or medical in the first instance. A laminectomy and biopsy has the advantage of providing tissue for histology and biology of the tumor although radical surgery is not recommended. Radiotherapy and chemotherapy are also very effective especially if there is not a total loss of function. Treatment for the neuroblastoma should follow the national guidelines for treatment. For diagnosis, urine catecholamines (VMA, HVA) should be measured on a spot urine catecholamine/creatinine ratio; 24-hour urine collections are not necessary and only serve to prolong the time needed to make a diagnosis.

(5) — In older children and teenagers the most likely tumors to arise from outside the CNS are the bone tumors and in those cases laminectomy and biopsy is probably the best initial treatment. Metastatic disease needs to be evaluated but surgery is usually best for symptomatic control.

(6) — The decision whether to use laminectomy, chemotherapy or radiotherapy is complex and requires discussion with an oncologist, neurosurgeon and radiotherapist. The view generally held is that chemotherapy is the most appropriate treatment for neuroblastoma causing spinal cord compression (unless there is complete paralysis). Once the compression is managed, a chemotherapy treatment protocol is then followed.

⑦ — Intrinsic spinal tumors are usually metastases from intracranial lesions ('drop metastases') and in children medulloblastoma is the most likely cause. The treatment is usually in the form of a combination of radio- and chemotherapy. Ependymomas and germ cell tumors are the other CNS tumors of childhood that are most likely to have drop metastases. If a germ cell tumor is suspected then serum markers are mandatory before biopsy; if elevated then biopsy is not necessary.

(B) — Tumors that are isolated in the spinal cord are most likely to be myxopapillary ependymomas which are relatively indolent tumors unlike their supratentorial counterparts or astrocytomas (high or low grade). These tumors are treated as per the current national protocols.

Selected reading

Heideman RL, Packer RJ, Albright LA, Freeman CR, Rorke LB: Tumours of the central nervous system; in Pizzo PA, Poplack DG (eds): Principles and Practice of Paediatric Oncology. Philadelphia, Lippincott-Raven, 1997, pp 633–697.

Katzenstein HM, Kent PM, London WB, Cohn SL: Treatment and outcome of 83 children with intraspinal neuroblastoma: The Pediatric Oncology Group Experience. J Clin Oncol 2001;19:1047–1055.

Kleiheus P, Cavenee WK (eds): Tumours of the Nervous System. Pathology and Genetics. WHO Classification of Tumours. New York, IARC Press, 2000.

Nadkarni TD, Rekate HL: Pediatric intramedullary spinal cord tumours. Child's Nerv Syst 1999;15:17–28.

Plowman PN, Pearson ADJ: Tumours of the central nervous system; in Pinkerton CR, Plowman PN (eds): Paediatric Oncology. Clinical Practice and Controversies, ed 2. London, Chapman & Hall Medical, 1999, pp 320–356.

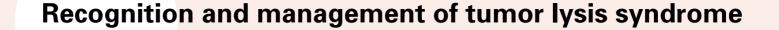

Tumor lysis syndrome

Anticipate problem (recognize tumor with a high risk of lysis) ① High count or bulky disease leukemia Non-Hodgkin lymphoma, especially Burkitt lymphoma Increased serum urate (uric acid) prior to starting treatment If high chance of severe tumor If metabolic instability lysis, consider insertion of is present, then attempt central venous line capable of emergency stabilization being used for hemodialysis/ before commencing hemofiltration treatment (2) Start hydration and xanthine oxidase inhibitor such as allopurinol (100 mg/m² 3×/day – oral or i.v.) or urate oxidase (uricozyme or rasburicase) (100 U/kg 1×/day i.v.) Hydration according to protocol (usually ≥ 3 liters/m²/day) ③ Fluid should contain only dextrose and NaCl but not potassium ④ Monitor patient closely and allow a minimum of 12 h prior to starting treatment unless there are special circumstances (5) Four-hourly urea, electrolytes, phosphate and urate in high-risk patients, less frequently if lower risk

Careful fluid balance (urine output should exceed 2 ml/kg/h) Monitor weight and blood pressure closely

Rising potassium (level >6 mmol/l) Kayexelate (1–2 g/kg/day p.o. 6 h or retention enema in 20% sorbitol) If ECG changes: salbutamol (albuterol), insulin/glucose, Ca gluconate If no response possible hemodialysis/ hemofiltration ⑦

Rising phosphate

If level >3 mmol/l (9.3 mg/dl) contact renal physician for hemodialysis/ hemofiltration ® There may be associated hypocalcemia Signs of fluid overload (rising weight and BP) or decrease in urine output Frusemide (furosemide) or mannitol (9) If continues to be problem consider hemodialysis/hemofiltration Rising uric acid; level >0.5 mmol/l (8.5 mg/dl) may need treatment Rising urea or creatinine associated with decrease in urine output Frusemide (furosemide) or mannitol Consider hemodialysis/hemofiltration ① — Tumor lysis syndrome (TLS) is a lifethreatening emergency that may result in death if not appropriately managed. It consists of the triad of hyperkalemia, hyperuricemia and hyperphosphatemia. TLS most commonly complicates Burkitt lymphoma, acute lymphoblastic leukemia (particularly with high WBC and/or bulky disease such as hepatosplenomegaly or mediastinal mass), and occurs less commonly in non-lymphoblastic leukemias and very rarely in other solid tumors.

② — Although tumor lysis usually occurs after instituting antineoplastic therapy, it may be evident prior to treatment. This usually occurs in Burkitt lymphoma and ALL with high WBC or bulky disease. Elevated K, P, or uric acid levels in these children require immediate treatment to stabilize the child prior to commencing therapy.

(3) — Tumor lysis occurs most commonly within 24 h of starting treatment although it can occur up to 5 days later. The likelihood of developing tumor lysis can be determined by a number of factors including tumor type, serum uric acid level prior to the starting of xanthine oxidase inhibitors or urate oxidase, very high lactate dehydrogenase levels (indicating tumor bulk) and abnormal electrolytes prior to starting treatment. Xanthine oxidase inhibitors block the conversion of hypoxanthine to xanthine and xanthine to uric acid. Urate oxidase converts uric acid to the more soluble allantoin and is thought to be more effective than xanthine oxidase inhibitors (but may not be universally available). If there is thought to be a high chance of tumor lysis, a central line capable of supporting hemofiltration should be inserted prior to starting treatment.

④ — Dialysis usually is only needed in the short term as kidney function usually returns to normal within a matter of days. Bicarbonate is not routinely used in hydration regimes for newly diagnosed hematological malignancies as it may increase the chance of calcium phosphate deposition in the kidneys. However, it is practice in some units to use sodium bicarbonate until the pH of the urine is 7.5 before chemotherapy (enhancing urate excretion), and then to discontinue it. Calcium phosphate crystals are more likely to occur if the phosphate × calcium product exceeds 4.6 mmol/l.

(5) — A number of special circumstances may warrant earlier commencement of treatment. A mediastinal mass compromising airway patency should be treated promptly. Children with a leukostasis syndrome should also have early commencement of chemotherapy. The leukostasis syndrome is due to aggregation of leukemic blasts in various organs, usually the lungs or the brain and is more likely when the leukocyte count is greater than $100 \times 10^9/I$. Children may present with progressive neurological or respiratory signs. Leukostasis syndrome is more common in patients with AML than in patients with ALL.

(6) — Six-hourly fluid balances and weights at least 12-hourly are necessary to adequately assess fluid status of patient. The urine output should be maintained at a minimum of 2 ml/kg/h and if necessary diuretics (frusemide or mannitol) should be used. Four-hourly electrolytes should be measured for the first 24 h if the child is at high risk of tumor lysis but less frequently in those at lower risk.

⑦ — If electrocardiographic changes of hyperkalemia occur then bicarbonate (0.5 mEq/kg as a bolus), calcium gluconate (0.5 ml/kg of 10% solution over 10 min) and glucose and insulin (0.5 g/kg of 10% glucose i.v. with 0.3 units of insulin per gram of glucose) should be given to stabilize the cardiac membrane. (3) — Hyperphosphatemia often occurs in association with hypocalcemia. Unless necessary calcium should not be given as it increases the chance of calcium phosphate deposition in the kidneys. If it is necessary, give calcium gluconate (0.5 ml/kg of 10% solution over 10 min). Aluminum hydroxide (50–150 mg/kg/day) may be used to treat hyperphosphatemia if necessary. The calcium × phosphate ratio should not exceed 4.6 mmol/l. A renal physician should be contacted if the value rises above this level.

(9) — Rising uric acids rarely occur in isolation to the degree that warrants treatment. If xanthine oxidase inhibitors are not sufficient then urate oxidase should be used instead.

Suggested reading

Chast RC, Lui-Yin JA: Acute tumour lysis syndrome. Br J Hosp Med 1993;49:488–492.

Coad NG, Mann JR: Metabolic problems in children with leukaemia and lymphoma; in *Oakhill A* (ed): The Supportive Care of the Child with Cancer. London, Butterworth, 1988, pp 76–87.

Fleming DR, Doukas MA: Acute tumour lysis in haematologic malignancies. Leuk Lymphoma 1992;8:315–318.

Jones DP, Mahmoud H, Chesney RW: Tumour lysis syndrome: Pathogenesis and management. Paediatr Nephrol 1995;9: 206–212.

Lange B, O'Neill JA Jr, Goldwein JW, Packer RJ, Ross AJ III: Oncologic emergencies; in Pizzo PA, Poplack DG (eds): Principles and Practice of Paediatric Oncology. Philadelphia, Lippincott-Raven, 1997, pp 1041–1043.

Ribiero RC, Pui C-H: Acute complications; in *Pui C-H* (ed): Childhood Leukaemias. London, Cambridge University Press, 1999, pp 443–449.

Silverman P, Distelhorst CW: Metabolic emergencies in clinical oncology. Semin Oncol 1989;16:504–515.

S.R. Rheingold · A.T. Meadows

Recognition and management of superior vena cava syndrome

Recognition and management of superior vena cava syndrome[®]

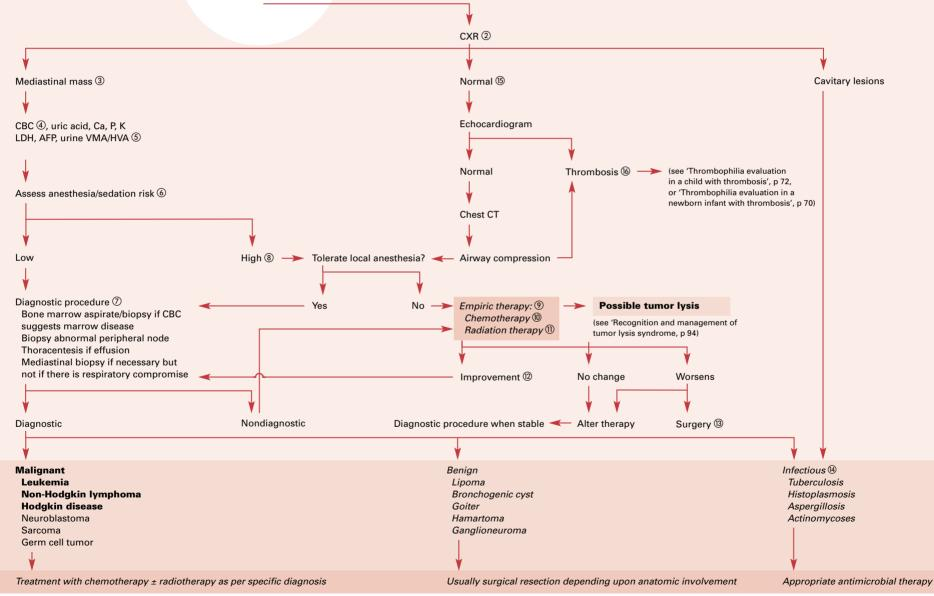

① — Superior vena cava (SVC) syndrome refers to signs and symptoms resulting from compression, obstruction, or thrombosis of the SVC. The classic signs and symptoms include plethora, facial edema, jugular venous distension, and respiratory symptoms such as dyspnea, orthopnea, cough, stridor, or wheezing. Anxiety, confusion, lethargy, headache, vision changes, and syncope indicate CO₂ retention and central venous stasis. Dysphagia can occur due to esophageal compression. The term superior mediastinal syndrome (often used synonymously with SVC syndrome in children) includes compression of the trachea.

② — The CXR often reveals a widened mediastinum or an anterior mediastinal mass, usually with a laterally deviated or compressed trachea. Pleural and pericardial effusions may need to be tapped both for symptomatic relief and diagnostic workup. Patients with mediastinal masses that are >45% of the transthoracic diameter on CXR are more likely to be symptomatic than those with ratios <30%.</p>

③ — Any child with a mediastinal mass should be closely examined for signs or symptoms of respiratory compromise. If there are any respiratory symptoms the patient should follow the high-risk pathway outlined even if there is no evidence of SVC syndrome.

④ — A CBC may reveal cytopenias or peripheral blasts. A tentative diagnosis may be made from peripheral blasts using morphology and immunocytochemistry. If left shifted, the WBC may be indicative of an infectious etiology.

(5) — Uric acid, LDH and ESR should be elevated in lymphomas. An AFP and β HCG may be elevated in germ cell tumors. Urine VMA/HVA will be elevated in neuroblastoma.

(6) — A patient in respiratory distress at presentation is high risk. In a mildly symptomatic or an asymptomatic child, a thorough airway evaluation is necessary before using sedatives or general anesthesia. This includes pulmonary function tests including a volume flow loop to assess pulmonary reserve and resilience and an echocardiogram to assess cardiac function. When possible, a CT scan should be obtained. In a child with SVC syndrome, diagnosis should be attempted by the least invasive means possible. Circulatory collapse or respiratory failure may occur in patients receiving sedation or general anesthesia.

 \bigcirc — If the CBC is abnormal a bone marrow aspirate or biopsy may reveal leukemic blasts, lymphoma, or metastatic

neuroblastoma. If the patient has an enlarged, suspicious, peripheral lymph node, biopsy can be performed using local anesthesia in an attempt to make the diagnosis. If an effusion is present, thoracentesis or pericardiocentesis can offer immediate relief from respiratory compromise or cardiac tamponade, as well as provide diagnostic material. Send all tissue for morphologic exam, immunocytohistochemistry, and cytogenetics. Mediastinal biopsy should be reserved only for those patients who have no evidence of respiratory compromise and less invasive means of diagnosis are unrevealing.

Image: Boundary Content of the second sec

(9) — If establishing a diagnosis is too risky it is usually in the patients best interest to start empiric pre-biopsy therapy. In such instances, the clinical, laboratory and radiologic data should support the likely diagnosis of a malignancy. Empiric therapy usually includes i.v. methylprednisolone at 2 mg/kg every 6 h concomitant with chemotherapy or radiation therapy. (see 'Recognition and management of tumor lysis syndrome', p 94).

Image of the standard stand

① — Radiation oncologists often use focused radiation portals to treat the tumor enveloping the trachea while attempting to leave viable tissue laterally that can be biopsied when the patient is stable. The dose of radiation is generally 100–200 cGy twice daily. Children must be monitored for postradiation respiratory worsening due to tracheal edema.

When the patient is stable, attempt to make the diagnosis. With emergent therapy lymph nodes may become palpable, and thus biopsied in 24–48 h. The patient may tolerate a mediastinal biopsy under general anesthesia. In a small percentage of cases no tissue or bone marrow will be obtainable for diagnosis and the patient should be treated

empirically for the most likely diagnosis based upon exam, laboratory and radiologic data, and response to therapy.

Image: Surgical resection is the only treatment for benign tumors, such as lipomas, goiter, bronchogenic cysts, and hamartomas. Surgery may be inevitable for a malignant tumor that does not respond to radiation or chemotherapy. In this setting a pediatric anesthesiologist, cardiopulmonary bypass, and rigid bronchoscopy must be available.

Infection is the second most common primary etiology of SVC syndrome. Mediastinal granulomas or fibrosis from tuberculosis, and fungi such as aspergillosis, histoplasmosis and actinomycoses cause compression of the SVC. Treatment consists of antibiotic or antifungal therapy in association with surgical debridement.

(fig) — In a child with no mediastinal mass or granulomas on CXR, an echocardiogram should be obtained emergently to look for a thrombosis of the SVC.

(B) — Patients are at increased risk for thrombosis if they have a history of cardiac anomalies or cardiac surgery or if they have a central line in place. If there are no contraindications the central line should be left in place initially for infusion of antithrombolytic therapy.

Selected reading

Bertsch H, Rudoler S, Needle NM, et al: Emergent/urgent therapeutic irradiation in pediatric oncology: Patterns of presentation, treatment, and outcome. Med Pediatr Oncol 1998;30:101–105.

Ingram L, Rivera G, Shapiro DDN: Superior vena cava syndrome associated with childhood malignancy: Analysis of 24 cases. Med Pediatr Oncol 1990;18:476.

King DR, Patrick LE, Ginn-Pease ME, et al: Pulmonary function is compromised in children with mediastinal lymphoma. J Pediatr Surg 1997;32:294–300.

Neuman GC, Weingarten AE, Abramowitz RM, et al: The anesthetic management of the patient with an anterior mediastinal mass. Anesthesiology 1984;60:144.

Rheingold SR, Lange BJ: Oncologic emergencies; in Pizzo PA, Poplack DG (eds): Principles and Practice of Pediatric Oncology, ed 4. Philadelphia, Lippincott/ Williams & Wilkins, 2002, pp 1177–1180.

P. Ancliff · I. Hann

Febrile neutropenia

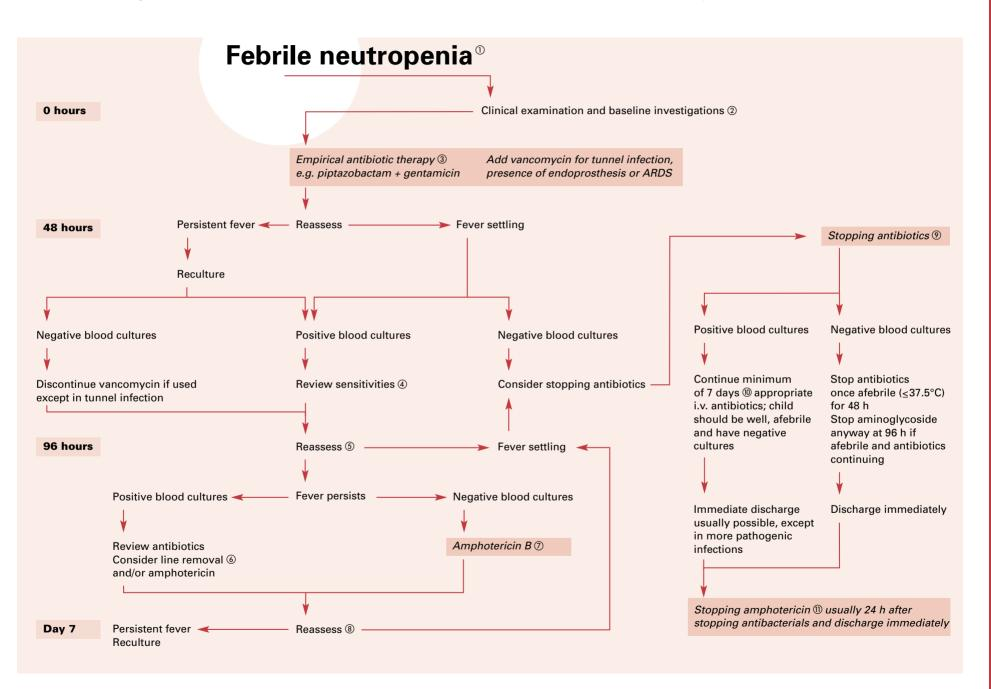

Important note: The above algorithm is based on a protocol agreed across all the London (UK) Paediatric Haematology centres. All large institutions should have a similar locally agreed protocol taking account of local patterns of infection and resistance. The above algorithm and notes are thus designed to show the principles of the management of febrile neutropenia, rather than recommend specific antibiotics.

- Febrile neutropenia is defined as: Neutropenia (<1×10⁹/l or 1,000/µl)
- and fever >38°C for more than 4 h or on 2 occasions at least 4 h apart
- or fever >38.5°C on one occasion
- *or* clinical suspicion of sepsis in the absence of fever.

Fever should be unrelated to the transfusion of blood products. Febrile neutropenia requires urgent investigation and empirical antibiotic therapy.

② — A thorough examination for sites of sepsis including any central venous access device. Blood cultures *before* the start of antibiotic therapy are imperative. Each lumen of a central line should be sampled and/or peripheral venous cultures taken. Urine should be sent for microscopy and culture and swabs taken from sites of overt infection. CXR if deemed clinically appropriate.

(3) — Most institutions still recommend an anti-pseudomonal penicillin and aminoglycoside as first-line therapy. The combination provides synergy against aerobic gram-negative bacteria. Oto- and nephrotoxicity are minimized by monitoring of drug levels and stopping the aminoglycoside at 96 h if blood cultures are negative. Single drug therapy with an antipseudomonal penicillin or third generation cephalosporin is not as effective, whereas monotherapy with a carbapenem (imipenem, meropenem) may be as effective, but is usually reserved for second-line or specific therapy. Viridans streptococci bacteremia in the neutropenic patient can lead to ARDS and there is evidence that the outcome is improved by the additional of vancomycin at the outset. In other situations, no benefit has been demonstrated for the initial inclusion of vancomycin. Many centers are now substituting teicoplanin for vancomycin because of decreased nephrotoxicity.

④ — Positive isolates should be discussed with the microbiology department and therapy optimized whilst maintaining broad-spectrum cover. High quality echocardiography should be arranged to look for signs of infective endocarditis if *Staphylococcus aureus* is isolated and the length of therapy discussed with microbiology, traditionally 4–6 weeks of highdose intravenous therapy has been the standard.

(5) — Arrange CXR (for aspergillus and interstitial pneumonitis) and consider echocardiography for vegetations, abdominal ultrasound for hepatosplenic candidiasis and high-resolution chest CT (aspergillus). Fungal infection is notoriously difficult to diagnose – it is thus now routine to initiate empirical amphotericin therapy at this stage.

(6) — Although microbiologists recommend immediate line removal when *S. aureus, Stenotrophomonas* spp. or *Pseudomonas* spp. are isolated, this is not always clinically feasible and as long as the patient shows clinical recovery, many units will try to salvage the line. Clearly, persistently positive cultures in the face of appropriate antibiotic therapy necessitates line removal.

⑦ — Conventional amphotericin B is an effective but nephrotoxic anti-fungal agent. Liposomal preparations are now available and are as efficacious, less nephrotoxic, but much more expensive. Most units begin with conventional amphotericin B and progress to the liposomal preparation when a predetermined rise in creatinine has occurred. (8) — Review antibiotics, consider second-line therapy. Ultrasound/echocardiogram if not already done. Repeat CXR. Consider drug fever – notoriously difficult to recognise. The addition of G-CSF may also be considered, but evidence to support its use in this situation is lacking. The evidence supporting the use of granulocyte transfusions is even less, although trials are now underway to try and identify particular situations where these may be of value.

(*) — It is argued that antibiotics should be continued until neutropenia resolves, irrespective of the clinical condition of the patient or culture results. However, the algorithm above is suggested as a way of optimizing therapy whilst minimizing toxicity, development of antibiotic resistance and potential development of fungal infection.

Image Description of the second state of th

① — Clearly, proven or suspicious fungal infections will require longer therapy and future prophylaxis. Oral itraconazole can be used for aspergillus infections and fluconazole for other fungal infections in the out-patient setting.

Selected reading

Donowitz GR, Maki DG, Crnich CJ, Pappas PG, Rolston KV: Infections in the neutropenic patient – new views of an old problem. Hematology (Am Soc Hematol Educ Program) 2001;113–139.

Management of biopsy tissue in children with possible malignancies

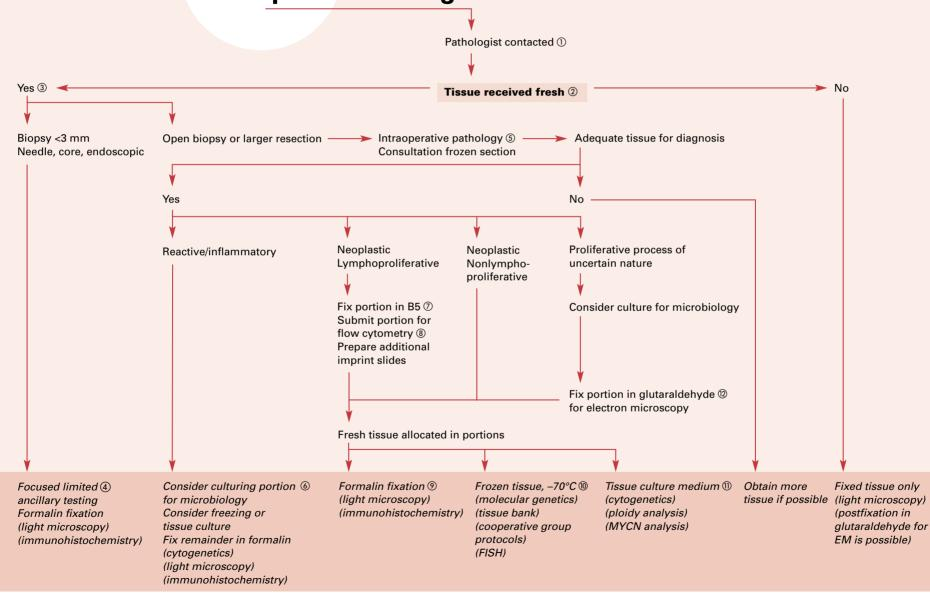

① — Prior consultation with the pathologist helps ensure that the contemplated procedure will be appropriate for making the diagnosis and that necessary ancillary studies are performed. As some studies require prompt processing of fresh tissue, these biopsies are best performed during normal working hours. If necessary to biopsy during off hours, arrangements to preserve tissue integrity are crucial.

② — With suspected malignancy, biopsy tissue should be sent fresh (without fixative) without delay. Small biopsies are placed on a moist, saline soaked sponge in a closed, properly labeled container, and not immersed in fluid. Larger specimens are also sent fresh. Once tissue is fixed, frozen section, culture, cytogenetic studies, and most molecular studies are not possible.

③ — Tumor may be sampled via fine-needle aspiration, percutaneous or fiberendoscopic needle (core) biopsy, wedge biopsy, excisional biopsy, or larger resection. Fine-needle aspiration samples are essentially limited to cytologic evaluation, and will not be discussed further. Needle biopsies are minimally invasive, but that is counterbalanced by the limited tissue available for potentially critical ancillary studies. Wedge and excisional open biopsies, with intraoperative pathologic assessment of sampling adequacy, usually provide sufficient tissue for both LM and ancillary studies. Major resection without an established histologic diagnosis is discouraged and amputation or limb resection never performed on the basis of frozen section. In certain situations such as suspected Wilms tumor, it is desirable to remove the organ primarily, as prior biopsy would increase tumor stage.

④ — The differential diagnosis determines how much of a limited tissue sample is used for ancillary studies, given that LM examination of properly fixed tissue is usually the most rewarding procedure.

(5) — The major indication for intraoperative pathology is immediate therapeutic need for diagnosis. This usually involves frozen section. Other indications for frozen section include assessment of tissue adequacy for diagnosis, and assessment of operative margins. As frozen section morphology is inferior to permanent sections and sampling is limited, intraoperative diagnoses are preliminary, subject to permanent section review, and may only be sufficient to describe a lesion's general nature (e.g. reactive, inflammatory, benign, malignant), without providing a specific diagnosis. Freezing can alter histology and is generally reserved for specimens >3 mm in size. Frozen section is discouraged in suspected lymphomas, as diagnostic features may be obscured. Touch imprints of the freshly cut lesional surface, stained with H&E and/or Wright-Giemsa are useful, and do not waste tissue. Although heavily calcified tissue cannot be cut frozen, many bone tumors have soft areas that can be cryosectioned. Frozen section can also determine which ancillary studies are most indicated. If additional tissue is available for permanent sections, keep the frozen tissue at –70°C, making it available for ancillary studies such as molecular genetics.

(s) — Sterile microbial tissue cultures can be obtained in the operating room, or in pathology prior to specimen fixation. Most inflammatory lesions are sent for routine bacterial, mycobacterial and fungal culture. Viral cultures may be useful.

⑦— Special fixatives provide superior nuclear detail to formalin and are useful in evaluating lymphomas. B5, containing mercuric chloride, is widely used.

(8) — Immunophenotyping using flow cytometry is critical in evaluating non-Hodgkin lymphomas. Fresh tissue placed in tissue culture medium (e.g. RPMI) is processed without delay. During off hours, tissue in RPMI should be refrigerated. The amount of tissue necessary is dependent upon the lesion's cellularity and cellular discohesiveness. In most pediatric lymphomas, a 5-mm³ piece is sufficient.

(9) — The most important pathologic technique remains LM examination of well-fixed tissue. With more available ancillarv tests, a tendency towards less invasive (and therefore smaller) biopsies, and cooperative group requirements for research, obtaining adequate tissue is critical. The fixative for LM is most often 10% neutral-buffered formalin, which is inexpensive, infiltrates tissue well, and is excellent for general histologic purposes. Fortunately, most commercial immunohistochemical reagents work in formalin-fixed, paraffin-embedded specimens. Immunohistochemistry is very useful in evaluating pediatric malignancies, with standardized antibodies available for many antigens found in many tumors. In-situ hybridization procedures such as the EBER stain for latent Epstein-Barr virus RNA also work well in paraffin. DNA can also be extracted from paraffin blocks and analyzed by PCR to determine lineage and clonality of lymphoid populations.

Image: Image: The second se

in alveolar RMS, Ewings/PNET, desmoplastic small round cell tumor, and synovial sarcoma are best assayed via RT-PCR in snap-frozen tissue. Any remaining sample from frozen section kept at -70°C can be used for RT-PCR, with assurance that lesional tissue is present. If possible, additional fresh tumor should be snap frozen in liquid nitrogen at -70°C. This tissue may be used for cooperative group protocols, other molecular studies, research, and for RT-PCR.

① — Fresh tissue, in culture medium such as RPMI, is used for conventional tissue cytogenetics. Characteristic chromosomal abnormalities occur in the Ewings/PNET family of tumors, RMS, synovial sarcomas, lymphoma/leukemias, retinoblastoma, Wilms tumor, and many rarer neoplasms. Cytogenetics may also be useful in 'reactive' processes such as inflammatory myofibroblastic tumors. Tumor cytogenetics is technically demanding, and variables such as tumor cellularity, viability, and proliferative activity can affect tissue growth in culture and the accrual of metaphase spreads. Optimization requires communication with and prompt submission of tissue to the cytogenetics laboratory. Fresh tissue in RPMI can be used for flow cytometry, ploidy analysis, and is the preferred substrate for MYCN analysis in cases of suspected NBL.

(2) — Electron microscopy can be useful in tumor diagnosis. Ultrastructural features can be diagnostic in many lesions (e.g. LCH, NBL, and RMS). Very little tissue is needed as several 1-mm³ blocks are sufficient. The sample must be placed in chilled glutaraldehyde; since it does not penetrate tissue well, small tissue sections are used. Tissue previously fixed in formalin before glutaraldehyde can be used, but inferior ultrastructural preservation is expected.

Selected reading

Barr FG, Chatten J, D'Cruz CM, Wilson AE, Nauta LE, Nycum LM, Biegel JA, Womer RB: Molecular assays for chromosomal translocations in the diagnosis of pediatric soft tissue sarcomas. JAMA 1995;273:553–557.

Parham DM, Head DR, Dias P, Ashmun RA, Germain GS, Houghton PJ: Diagnostic and biologic techniques; in Parham DM (ed): Pediatric Neoplasia: Morphology and Biology. Philadelphia, Lippincott-Raven, 1996, pp 13–32.

Triche TJ, Sorensen PHB: Molecular pathology of pediatric malignancies; in *Pizzo PA, Poplack DG (eds):* Principles and Practice of Pediatric Oncology, ed 4. Philadelphia, Lippincott-Raven, 2002, pp 161–204. 102

P. Langmuir · A.T. Meadows

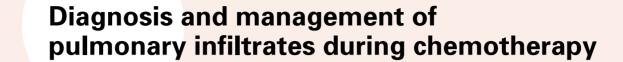

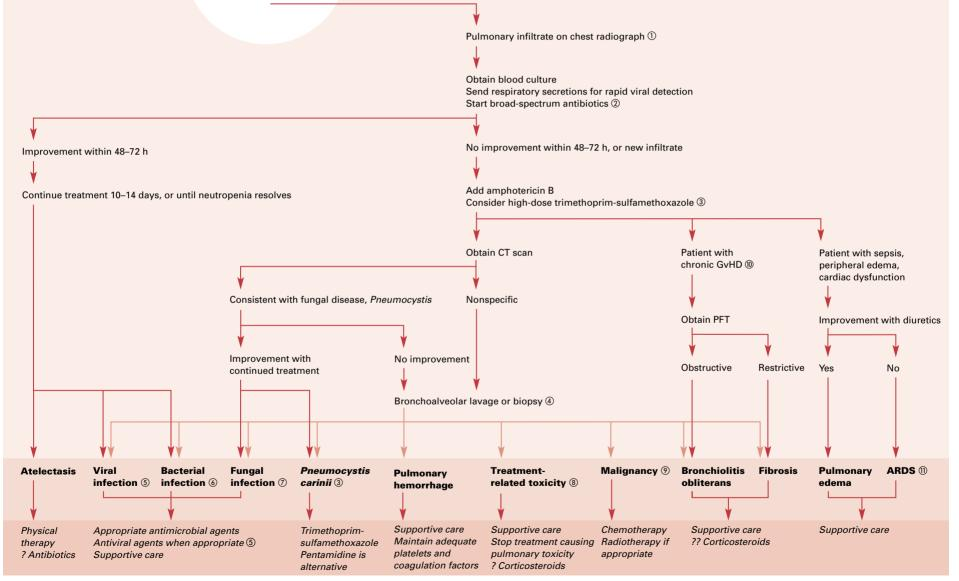

1) — Pulmonary infiltrates in patients who are receiving chemotherapy are most often due to infection, although other causes need to be considered. Patients with neutropenia (ANC <500, or <1,000 and falling) are at the highest risk of infection, in particular from bacteria or fungi. Some patients with a normal ANC, especially those with leukemia, lymphoma, or after BMT, may be immunocompromised for as long as several months after the completion of therapy. The pattern of infiltrate on the CXR may suggest a particular diagnosis, as a focal lesion is more likely to be bacterial, while nodular lesions are more likely either fungi or metastases. However, most patients with CXR findings will have diffuse infiltrates that are nonspecific. Moreover, many patients with fever and neutropenia will have a normal CXR even in the presence of pulmonary disease, and a CT scan may be necessary to identify lung lesions: in neutropenic patients, however, CT may underestimate the extent of disease. The initial empiric antibiotic treatment for patients with presumed pneumonia is the same as that for other patients with fever and neutropenia, but further evaluation of a pulmonary process is indicated if respiratory signs and symptoms, such as hypoxemia, tachypnea, cough, or dyspnea, persist despite initial antibiotic therapy.

② — Multiple diagnoses may be present in an individual patient; in particular, patients treated with broad-spectrum antibiotics for a presumed bacterial pneumonia are at risk for a secondary fungal infection. Patients at risk for CMV infection should have the serum CMV antigen level measured. In many cases, patients will improve without a specific diagnosis or pathogen being identified. The initial empiric antibiotic regimen should treat both gram-positive and gram-negative bacteria, including *Pseudomonas*, and may be tailored to the predominant organisms at the treating institution and local patterns of antibiotic resistance. A macrolide antibiotic may be necessary for mycoplasma pneumonia.

③ — A new infiltrate or persistent fever while on broadspectrum antibiotics is most commonly due to a fungal infection. Fluconazole may be adequate therapy for most *Candida* infections, but it is not effective against *Aspergillus* and some *Candida* species. Pneumonia due to *Pneumocystis carinii* is rare because of the regular use of trimethoprim-sulfamethoxazole as prophylaxis, but should be suspected in the patient with fulminant respiratory failure and alkalosis.

103

④ — The diagnosis of fungal or *Pneumocystis* pneumonia may be obtained from bronchoalveolar lavage (BAL), although this technique is not very sensitive for other pathogens. Samples from BAL or biopsy should be sent for histology, gram stain, culture (for bacterial, viral, and fungal causes), and silver stain or indirect immunofluorescent antibody testing for *Pneumocystis*. In patients who fail to improve with a combination of antibiotics and amphotericin B, a lung biopsy is more likely to provide a definitive diagnosis, especially if there are peripheral pulmonary lesions that are accessible by thoracoscopy. Thoracotomy carries a higher morbidity, but may be necessary in the patient whose lesions are less accessible. Sputum collection is usually impossible and rarely helpful in the neutropenic pediatric patient.

(5) — The most common viral causes of pneumonia are CMV, respiratory syncytial virus, influenza, and parainfluenza. Herpes simplex, varicella zoster, human herpesvirus 6 and adenovirus are other potential pathogens. CMV is especially common after BMT. Specific antiviral therapy may be indicated for respiratory syncytial (ribavirin), CMV (ganciclovir), and varicella zoster viruses (acyclovir or famciclovir).

(6) — The most common bacterial causes of pneumonia in the immunocompromised host are *Streptococcus pneumoniae, Staphylococcus aureus*, gram-negative bacillae (such as *Klebsiella, Pseudomonas, Escherichia coli, Serratia*, and *Enterobacter*), and *Mycoplasma. Streptococcus viridans* infections occur in some patients, particularly after high-dose cytarabine or stem cell transplantation, and are commonly associated with ARDS.

⑦— The most common causes of fungal infections in the lung are *Aspergillus* and, less frequently, *Candida* species. *Aspergillus* is typically associated with a 'halo sign' on high-resolution CT scan. *Candida* pneumonia usually results from hematogenous spread, and therefore fungal lesions are often seen in other organs. GM-CSF may be a useful adjunct in the treatment of fungal infections.

(8) — Pulmonary toxicity may result from a variety of chemotherapy agents, and may represent acute hypersensitivity reactions (all-trans retinoic acid, procarbazine, vinca alkaloids, cytarabine) or pathology that develops over weeks (bleomycin, methotrexate) to years after therapy (cyclophosphamide, BCNU, busulfan, methotrexate). Radiation pneumonitis may occur within 2–3 months after lung irradiation, and may respond to steroids, but late radiation fibrosis is less likely to be steroid-responsive.

(9) — Tumors that commonly metastasize to the lungs include Wilms tumor, Ewing sarcoma, rhabdomyosarcoma, and osteogenic sarcoma. Lymphoma, Langerhans cell histiocytosis, and posttransplant lymphoproliferative disease may also present with pulmonary disease.

Image Description of the state of the sta

① — Acute respiratory distress syndrome is often associated with bacterial or viral pneumonia, though a specific pathogen may not be identified.

Selected reading

Collin BA, Ramphal R: Pneumonia in the compromised host including cancer patients and transplant patients. Infect Dis Clin N Am 1998;12:781–805.

Ewig S, Glasmacher A, Ulrich B, et al: Pulmonary infiltrates in neutropenic patients with acute leukemia during chemotherapy: Outcome and prognostic factors. Chest 1998;114:444–451.

Heussel CP, Kauczor HU, Heussel GE, et al: Pneumonia in febrile neutropenic patients and in bone marrow and blood stem-cell transplant recipients: Use of highresolution computed tomography. J Clin Oncol 1999;17:796–805.

Murray PV, O'Brien MER, Padhani AR, et al: Use of first line bronchoalveolar lavage in the immunosuppressed oncology patient. Bone Marrow Transplant 2001;27: 967–971.

Pagani JJ, Kangarloo H: Chest radiography in pediatric allogeneic bone marrow transplantation. Cancer 1980; 46:1741–1745.

Shenep JL, Flynn PM: Pulmonary fungal infections in immunocompromised children. Curr Opin Pediatr 1997; 9:213–218.

Monitoring for late effects in children with malignancies

Patient's gender, age at treatment, surgery, chemotherapy regimen (including doses of critical drugs such as anthracyclines and alkylating agents), radiotherapy (doses and fields), autologous or allogeneic marrow transplant, nephrotoxicity, transfusions, treatment complications (e.g. pulmonary), chronic infection (e.g. hepatitis B or C), secondary neoplasia, genetic/familial predisposition to malignancy ①

Patient received chemotherapy ⑦	Patient received radiation therapy $^{\textcircled{0}}$
Determine specific chemotherapy used	Determine areas radiated
¥	↓
Corticosteroids (e.g. dexamethasone, prednisone) \Rightarrow avascular necrosis (8) \Rightarrow evaluate joint pain with X-ray/MRI	Inhibition of bone growth if growth plate irradiated \Rightarrow monitor growth curves, sitting height – growth hormone is not effective
Anthracyclines (doxorubicin, daunomycin, idarubicin) \Rightarrow cardiotoxicity \Rightarrow monitor echocardiogram/ECG every 3 years \circledast	Second malignancies in fields $\Rightarrow \uparrow$ secondary bone and soft tissue sarcomas beginning 7 years after therapy \Rightarrow clinical follow-up $\uparrow \uparrow$ risk breast Ca \Rightarrow self examination monthly, regular physical examinations, mammogram
Bleomycin/nitrosureas (carmustine/lomustine) \Rightarrow pulmonary fibrosis \Rightarrow CXR + PFT every 3–5 years	every 2 years >25 years of age ⁽³⁾ Head/neck ⁽⁴⁾
Cisplatin/carboplatin \Rightarrow auditory loss \Rightarrow audiologic evaluation every 5 years \Rightarrow audiologic augmentation if necessary	Cognition \Rightarrow learning disability \Rightarrow annual education assessment and intermittent neurocognitive testing Eye \Rightarrow cataracts \Rightarrow annual eye examination
Cisplatin/carboplatin/ifosfamide \Rightarrow renal tubular dysfunction \Rightarrow urinalysis, creatinine, and Mg yearly	Thyroid ⇒ hypothyroidism ⇒ annual T4 Thyroid cancer ⇒ annual thyroid palpation Dental ⇒ abnormal jaw and dental development + ⇒↑ caries ⇒ regular dental follow-up
Alkylating agents (mechlorethamine, melphalan, lomustine, carmustine, busulfan, cyclophosphamide, chlorambucil, procarbazine, cisplatin) \Rightarrow gonadal dysfunction (1) \Rightarrow monitor	Esophageal integrity ⇒monitor symptoms Pituitary Growth ⇒ growth hormone deficiency ⇒ monitor growth
pubertal development, testicular and penile size, amenorrhea, menstrual irregularity, impotence, fertility \Rightarrow FSH	Puberty \Rightarrow precocious or delayed within 2 years Thoracic ⁽⁶⁾
Alkylating agents (as above) also \Rightarrow secondary leukemia $\textcircled{1}$	Cardiac ⇒ dysfunction and ⇒ ↑ risk of anthracycline toxicity ⇒echocardiogram/ECG every 3 years Pulmonary ⇒ fibrosis ⇒ PFT + CXR every 3 years if >15 Gy
Topoisomerase inhibitors (etoposide [VP-16] and teniposide [VM-26]) \Rightarrow secondary leukemia (1) \Rightarrow CBC annually	Smoking cessation⇒ must be encouraged Scoliosis ⇒ screen annually (every 6 months prepuberty)
	Abdominal/pelvic Malabsorption ⇒ evaluate if symptoms Gonadal function ⇒ see note on alkylating agents Renal ⇒ nephritis ⇒ U/A, creatinine yearly
	 ✓ Corticosteroids (e.g. dexamethasone, prednisone) ⇒ avascular necrosis ® ⇒ evaluate joint pain with X-ray/MRI Anthracyclines (doxorubicin, daunomycin, idarubicin) ⇒ cardiotoxicity ⇒ monitor echocardiogram/ECG every 3 years ® Bleomycin/nitrosureas (carmustine/lomustine) ⇒ pulmonary fibrosis ⇒ CXR + PFT every 3–5 years Cisplatin/carboplatin ⇒ auditory loss ⇒ audiologic evaluation every 5 years ⇒ audiologic augmentation if necessary Cisplatin/carboplatin/ifosfamide ⇒ renal tubular dysfunction ⇒ urinalysis, creatinine, and Mg yearly Alkylating agents (mechlorethamine, melphalan, lomustine, carmustine, busulfan, cyclophosphamide, chlorambucil, procarbazine, cisplatin) ⇒ gonadal dysfunction ® ⇒ monitor pubertal development, testicular and penile size, amenorrhea, menstrual irregularity, impotence, fertility ⇒ FSH Alkylating agents (as above) also ⇒ secondary leukemia ® ⇒ CBC annually Topoisomerase inhibitors (etoposide [VP-16] and teniposide

 \bigcirc — This summary focuses on therapy-associated late effects that might be prevented or ameliorated by early detection. Recommendations are general and may require alterations depending on the specific patient. Patients should learn about their previous treatment and be made aware of potential late effects so that they can inform caregivers throughout their lives.

② — Uncomplicated biopsies do not usually have long-term effects, but intestinal obstruction may occur following diagnostic laparotomy, permanent alopecia or a skull defect can follow craniotomy, and respiratory compromise may occur postpneumonectomy. The removal of organs or limbs poses risks for additional late effects.

③ — The risk of overwhelming sepsis from encapsulated organisms necessitates immunization against *Pneumococcus, Haemophilus influenzae,* and *Meningococcus.* Prophylactic antibiotics and instructions should be given to seek medical attention with any febrile illness.

④ — Pelvic surgery may involve orchiectomy and oophorectomy, hysterectomy, cystectomy, lymph node dissection, or pelvic exenteration. Bilateral orchiectomy or oophorectomy requires hormonal replacement. Monitoring of hormone levels is necessary following removal of a single organ and radiation to the remaining partner. Innovative options for parenting for both males and females should be explored.

(5) — Amputation or limb salvage obligate examination of the surgical site and its function. Growing children require replacement prostheses so that an abnormal gait does not result in scoliosis.

(§) — Enucleation of a single eye is usually not limiting except in certain specialized occupations. Clear discharge from the socket is not unusual during respiratory infections but a purulent discharge may require therapy. Growth necessitates revision or a new prosthesis.

O — Chemotherapy is used to treat almost all pediatric neoplasms, but only some agents result in long-term problems. The total doses of anthracyclines, alkylating agents, and bleomycin should be calculated.

(8) — Corticosteroids can cause diminished bone mineralization causing avascular necrosis. Pain is the major symptom, growing adolescents are at highest risk, and MRI is necessary for the diagnosis. The probability of myocardial damage and conduction abnormalities increases with doses of doxorubicin >200 mg/m² and begins about 10 years after treatment ends. Echocardiogram and ECGs are recommended with frequency dependent upon the total dose and any changes observed. Depending on dose received, counseling should include prohibition of unusually strenuous activity and cocaine use.

Image: The set of t

① — Marrow stem cells are subject to mutations that lead to secondary myeloid leukemia following treatment with alkylators. The greatest risk occurs between 5 and 8 years from treatment, and is dose-related. Topoisomerase II inhibitors, such as etoposide, are also associated with secondary leukemia. Schedule and total dose may be related to level of risk. These leukemias usually occur between 2 and 4 years after treatment. There is no way to predict who will be affected or how to prevent these leukemias.

 Radiotherapy (RT) has profound effects on the growing bones, soft tissues, and viscera of children, with the late effects determined by the age of the child, the dose, and the organs or tissues in the field. RT to bone and soft tissues is associated primarily with growth reduction, especially if the growth plates are exposed/involved.

Image: The risk of secondary sarcomas of bone and soft tissue is greatest after doses >40 Gy. The risk of breast cancer is increased beginning 10 years after treatment in girls who have received doses >30 Gy, but lower doses with longer latent periods can also cause it. A baseline mammogram, followed by periodic physical examinations and mammograms is recommended for girls who have received chest RT beginning 10 years after treatment or by 25 years of age.

If to the head and neck may affect the thyroid gland, salivary glands, developing dentition, pituitary gland and brain; young children are at greatest risk, including the development of benign and malignant tumors even after relatively low doses. Hypothyroidism, and, rarely, hyperthyroidism, can result from doses >20 Gy. Learning disabilities are seen with doses >20 Gy and are more severe if methotrexate follows RT.

(B) — Thoracic or spinal RT can potentiate the effects on the heart and lungs of anthracyclines, bleomycin, and the nitrosoureas. Young children and those who received doses >15 Gy are at higher risk for cardiac and pulmonary dysfunction. Regular cardiac and pulmonary function testing should be performed, with the frequency depending on the age at treatment (young children are more vulnerable), the RT dose, concomitant chemotherapy, and co-morbidities during therapy. Smoking and occupations involving exposure to respiratory toxins should be strongly discouraged.

(b) — Abdominal and pelvic RT, in addition to the general risk of carcinogenesis, can cause adhesions and subsequent intestinal obstruction associated with abdominal surgery. Mucosal damage after abdominal doses in the range of 25 Gy can cause lactose intolerance and malabsorption. When both ovaries are exposed to 10 Gy or more, prepubertal girls may fail to achieve menarche and post-pubertal survivors are at risk of premature ovarian failure; both groups will require hormone replacement. Small-for-dates babies have been noted following abdominal RT. Although male germ cells are readily destroyed with as little as 1 Gy, doses >30 Gy are necessary to abolish male hormone production. In the absence of kidney shielding, radiation nephritis can occur with doses as low as 12 Gy.

Selected reading

Dreyer Z, Blatt J, Bleyer A: Late effects of childhood cancer and its treatment; in *Pizzo P, Poplack D* (eds): Principles and Practice of Pediatric Oncology, ed 4. Philadelphia, Lippincott Williams & Wilkins, 2002, pp 1431–1461.

Friedman D, Meadows AT: Pediatric tumors; in Neugut AI, Meadows AT, Robinson E (eds): Multiple Primary Cancers. Philadelphia, Lippincott Williams & Wilkins, 1999, pp 235–256.

Keene N, Hobbie W, Ruccione K: Childhood Cancer Survivor: A Practical Guide to Your Future. Sebastopol, O'Reilly, 2000.

Schwartz C, Hobbie W, Constine L, Ruccione K: Survivors of Childhood Cancer: Assessment and Management. Baltimore, Mosby, 1994. R.H. Sills

Useful normal laboratory values

Normal blood count values from birth to 18 years

Age	Hb g/dl	RBC × 10 ¹² /I	НСТ	MCV fl	WBC × 10º/l	Neutrophils × 10º/l	Lymphocytes × 10º/l	Monocytes × 10 ⁹ /l	Eosinophils × 10º/l	Basophils × 10º/l	Platelets × 10 ⁹ /l
Birth (term infants)	14.9–23.7	3.7–6.5	0.47-0.75	100–125	10.0–26.0	2.7–14.4	2.0- 7.3	0.00–1.9	0.00-0.85	0.00-0.10	150–450
2 weeks	13.4–19.8	3.9-5.9	0.41-0.65	88–110	6.0-21.0	1.5- 5.4	2.8- 9.1	0.10-1.7	0.00-0.85	0.00-0.10	170-500
2 months	9.4–13.0	3.1–4.3	0.28-0.42	84- 98	5.0-15.0	0.7- 4.8	3.3–10.3	0.40-1.2	0.05-0.90	0.02-0.13	210-650
6 months	10.0–13.0	3.8-4.9	0.30-0.38	73- 84	6.0-17.0	1.0- 6.0	3.3–11.5	0.20–1.3	0.10-1.10	0.02-0.20	210-560
1 year	10.1–13.0	3.9–5.1	0.30-0.38	70- 82	6.0-16.0	1.0- 8.0	3.4–10.5	0.20-0.9	0.05-0.90	0.02-0.13	200-500
2–6 years	11.0–13.8	3.9–5.0	0.32-0.40	72– 87	6.0-17.0	1.5- 8.5	1.8- 8.4	0.15–1.3	0.05–1.10	0.02-0.12	210-490
6–12 years	11.1–14.7	3.9–5.2	0.32-0.43	76- 90	4.5-14.5	1.5- 8.0	1.5- 5.0	0.15–1.3	0.05-1.00	0.02-0.12	170-450
12–18 years											
Female	12.1–15.1	4.1–5.1	0.35-0.44	77- 94	4.5-13.0	1.5- 6.0	1.5- 4.5	0.15–1.3	0.05–0.80	0.02-0.12	180-430
Male	12.1–16.6	4.2–5.6	0.35–0.49	77- 92	4.5–13.0	1.5- 6.0	1.5- 4.5	0.15–1.3	0.05–0.80	0.02-0.12	180–430

Compiled from various sources. Red cell values at birth derived from skin puncture blood; most other data from venous blood.

Reproduced with permission from Elsevier Science, from *Hinchliffe RF:* Reference values; in *Lilleyman J, Hann I, Blanchette V (eds):* Pediatric Hematology, ed 2. London, Churchill Livingstone, 1999, p 2.

Tests	Day 1 (n)	Day 5 (n)	Day 30 (n)	Day 90 (n)	Day 180 (n)	Adult (n)
PT, s	13.0 ± 1.43 (61) ¹	12.4 ± 1.46 (77) ^{1, 2}	11.8 ± 1.25 (67) ^{1, 2}	11.9 ± 1.15 (62) ¹	$12.3 \pm 0.79 \ (47)^1$	12.4 ± 0.78 (29)
PTT, s	42.9 ± 5.80 (61)	42.6 ± 8.62 (76)	40.4 ± 7.42 (67)	$37.1 \pm 6.52 \ (62)^1$	$35.5 \pm 3.71 (47)^{1}$	33.5 ± 3.44 (29)
Fibrinogen, g/l	$2.83 \pm 0.58 \ (61)^1$	$3.12 \pm 0.75 (77)^{1}$	$2.70 \pm 0.54 \ (67)^{1}$	$2.43 \pm 0.68 \ (60)^{1,2}$	2.51 ± 0.68 (47) ^{1, 2}	2.78 ± 0.61 (29)
FII, U/ml	0.48 ± 0.11 (61)	0.63 ± 0.15 (76)	0.68 ± 0.17 (67)	0.75 ± 0.15 (62)	0.88 ± 0.14 (47)	1.08 ± 0.19 (29)
FV, U/ml	0.72 ± 0.18 (61)	0.95 ± 0.25 (76)	0.98 ± 0.18 (67)	0.90 ± 0.21 (62)	0.91 ± 0.18 (47)	1.06 ± 0.22 (29)
FVII, U/ml	0.66 ± 0.19 (60)	0.89 ± 0.27 (75)	0.90 ± 0.24 (67)	0.91 ± 0.26 (62)	0.87 ± 0.20 (47)	1.05 ± 0.19 (29)
FVIII:C, U/ml	$1.00 \pm 0.39 \ (60)^{1,2}$	0.88 ± 0.33 (75) ^{1, 2}	0.91 ± 0.33 (67) ^{1, 2}	0.79 ± 0.23 (62) ^{1, 2}	0.73 ± 0.18 (47) ²	0.99 ± 0.25 (29)
VWF _{Ag} , U/ml	1.53 ± 0.67 (40) ²	1.40 ± 0.57 (43) ⁺	$1.28 \pm 0.59 \ (40)^2$	$1.18 \pm 0.44 \ (40)^2$	$1.07 \pm 0.45 \ (46)^2$	0.92 ± 0.33 (29) ²
FIX, U/ml	0.53 ± 0.19 (59)	0.53 ± 0.19 (75)	0.51 ± 0.15 (67)	0.67 ± 0.23 (62)	0.86 ± 0.25 (47)	1.09 ± 0.27 (29)
FX, U/ml	0.40 ± 0.14 (60)	0.49 ± 0.15 (76)	0.59 ± 0.14 (67)	0.71 ± 0.18 (62)	0.78 ± 0.20 (47)	1.06 ± 0.23 (29)
FXI, U/ml	0.38 ± 0.14 (60)	0.55 ± 0.16 (74)	0.53 ± 0.13 (67)	0.69 ± 0.14 (62)	0.86 ± 0.24 (47)	0.97 ± 0.15 (29)
FXII, U/ml	0.53 ± 0.20 (60)	0.47 ± 0.18 (75)	0.49 ± 0.16 (67)	0.67 ± 0.21 (62)	0.77 ± 0.19 (47)	1.08 ± 0.28 (29)
FXIIIa, U/mI	0.79 ± 0.26 (44)	$0.94 \pm 0.25 (49)^{1}$	$0.93 \pm 0.27 \ (44)^{1}$	$1.04 \pm 0.34 \ (44)^{1}$	$1.04 \pm 0.29 (41)^{1}$	1.05 ± 0.25 (29)
FXIIIb, U/ml	0.76 ± 0.23 (44)	$1.06 \pm 0.37 (47)^{1}$	1.11 ± 0.36 (45) ¹	$1.16 \pm 0.34 \ (44)^{1}$	$1.10 \pm 0.30 \ (41)^{1}$	0.97 ± 0.20 (29)
Plasminogen CTA, U/ml	1.95 ± 0.35 (44)	2.17 ± 0.38 (60)	1.98 ± 0.36 (52)	2.48 ± 0.37 (44)	3.01 ± 0.40 (47)	3.36 ± 0.44 (29)
AT	0.63 ± 0.12 (58)	0.67 ± 0.13 (74)	0.78 ± 0.15 (66)	0.97 ± 0.12 (60) ¹	$1.04 \pm 0.10 \ (56)^{1}$	1.05 ± 0.13 (28)
HCII	0.43 ± 0.25 (56)	0.48 ± 0.24 (72)	0.47 ± 0.20 (58)	0.72 ± 0.37 (58)	1.20 ± 0.35 (55)	0.96 ± 0.15 (29)
Protein C	0.35 ± 0.09 (41)	0.42 ± 0.11 (44)	0.43 ± 0.11 (43)	0.54 ± 0.13 (44)	0.59 ± 0.11 (52)	0.96 ± 0.16 (28)
Protein S	0.36 ± 0.12 (40)	0.50 ± 0.14 (48)	0.63 ± 0.15 (41)	0.86 ± 0.16 (46) ¹	$0.87 \pm 0.16 \ (49)^{1}$	0.92 ± 0.16 (29)

Reference values for coagulation tests and inhibitors of coagulation in the healthy full-term infant during the first 6 months of life and in adults

NOTE: All factors except fibrinogen and plasminogen are expressed as units per milliliter where pooled plasma contains 1.0 U/ml. Plasminogen units are those recommended by the Committee on Thrombolytic Agents (CTA). All values are expressed as mean ± 1 SD.

¹ Values that do not differ statistically from the adult values.

² These measurements are skewed because of a disproportionate number of high values. The lower limit that excludes the lower 2.5th percentile of the population has been given in the respective figures. The lower limit for factor VIII was 0.50 U/ml at all time points for the infant.

Modified with permission from Andrew M, Paes B, Milner R, Johnston M, Mitchell L, Tollefsen DM, Powers P: Development of the human coagulation system in the full-term infant. Blood 1987;70:165–172.

Index of Signs and Symptoms

Abdominal mass 78 ABO incompatibility 14, 20 Abscess 80 Acquired pure RBC aplasia 8 Actinomycoses 96 Acute broncho-pulmonary aspergillosis 40 Acute chest syndrome 30 Acute cord compression 92 Acute lymphoblastic leukemia 20, 76, 94 B cell 38, 48 common 74 infant/null 74 T cell 74 Acute monoblastic leukemia 68,74 Acute nonlymphoblastic leukemia 82 Acute promyelocytic leukemia 68 Acute rheumatic fever 62, 82 Addison disease 38, 40 Adenitis, acute 48 Adenopathy 38,78 generalized 46,76 localized 46, 48 neck 76 supraclavicular 76 Adrenal failure 40 Adrenal hemorrhage 40 Adrenal incidentaloma 78 Adrenal tumor 34, 78 Alport variants 54 Amegakaryocytosis 56, 60 Amenorrhea 80 Anemia 54,74 aplastic 12, 54, 56 chronic disease 6, 8, 22 drug-induced 4, 8, 10 infection 6, 8, 12, 22 inflammation 22 initial evaluation 4 macrocytic 10 megaloblastic 16 microcvtic 6

neonate 14, 16 normocvtic 8 pregnancy 8 Aneurysmal bone cyst 84 Antineutrophil antibodies 42 Aplastic anemia 8, 10, 12, 54, 56 Arterial hypoxemia 34 Ascariasis 40 Aspergillosis 40,96 Asphyxia 58 Asplenia 10, 38 Asthma 40 Astrocytoma, low grade 90 Atelectasis 102 Atopic dermatitis 40 Atopic disease 40 Autoimmune disease 4, 18, 50, 54, 62, 68 Autoimmune hemolytic anemia 12, 18, 20, 36 Autoimmune neutropenia 42 Autoimmune pancytopenia 12

B Back pain 92

Basophilia 38 Benign tumor 76 Bernard-Soulier syndrome 54, 56 Biopsy 100 Blackwater fever 20 Bladder dysfunction 80, 92 Bleeding 52 lifelong 60 new onset 60 Blood loss 14, 16, 22, 36, 62 Bone lesions 84 Bone marrow infiltration 56 replacement 4, 12, 16, 42 transplant candidates 36 Bone pain 46, 74, 84 Bowel dysfunction 92 Bowel obstruction 80

Brain stem tumor 90 Brain tumor 40, 88, 90 newly diagnosed 86 Bronchiolitis obliterans 102 Bronchogenic cyst 96 Brucellosis 38 Bruising 52, 54, 60, 74 Burkitt lymphoma 78, 80, 94

C Caffey syndrome 62

Carbon monoxide (smoking), elevated 34 Cartilage-hair hypoplasia 42 Catheters, thrombosis risk factor 72 Cat-scratch disease 48 Cavitary lesions 96 Celiac sprue 62 Central nervous system bleed 64 Chediak-Higashi 42, 44 Chest pain 30 Child abuse 52 Cholecystitis 30 Cholelithiasis 30 Chondrosarcoma 84 Chorioangioma 56 Choroid plexus carcinoma 88 Choroid plexus papilloma 88 Chronic blood loss 38 Chronic hepatitis 62 Chronic idiopathic neutrophilia 38 Chronic inflammatory disease 38 Chronic myelogenous leukemia 38, 62 Chronic neutropenia 42 Chronic renal disease 32 Churg-Strauss vasculitis 40 Clostridium welchii septicemia 20 Coagulation screening test, abnormal 52 Coagulation tests, reference values 107 Cocaine use 70 Coccidioidomycosis 40, 48 Cold agglutinins 10 Congenital adrenal hyperplasia 34, 62

Α

Congenital asplenia 62 Congenital heart disease 10, 34 Congenital leukemia 16, 74 Congenital microangiopathic anemia 56 Connective tissue disorders 54, 62 Consumptive coagulopathy 68 Corpuscular volume, mean 4 decreased 4, 6 increased 4, 10 normal 4, 8 Cough 76 Crohn disease 62 Cyanotic heart disease 54, 58 Cystic fibrosis 48 Cytomegalovirus 16, 36, 38, 54

D Dactylitis 30

F

Dengue hemorrhagic fever 54 Desmoid tumor 82 Diabetic ketoacidosis 38 Diabetic mother 34 Diamond-Blackfan anemia 8, 10, 16 Dientamoeba fragilis 40 DiGeorge syndrome 44 Disseminated intravascular coagulation 4, 14, 52, 54, 56, 58 Döhle bodies 60 Down syndrome 10, 38 Drop metastases 92 Dysfibrinogenemia 52 Dysgammaglobulinemia 42 Dyskeratosis congenita 12, 42, 54 Dysphagia 76 Dyspnea 76

Eczema 40, 60 Endocarditis, bacterial 50 Endochondroma 84 Enteritis, regional 40 Eosinophilia 40 Eosinophilic fascitis 40 Eosinophilic gastroenteritis 40 Ependymoma 90, 92 Epstein-Barr virus 38, 46, 48, 50, 54 Erythema nodosum 82 Erythroblastosis fetalis 24, 58 Erythroblastosis fetalis 24, 58 Erythropoietin receptor truncation 34 Evans syndrome 4 Ewing sarcoma 76, 80, 84, 92 Exchange transfusion 36, 58 Exercise 38 Extragonadal germ cell tumor 76, 78

F

G

Н

Facial swelling 46, 76 Factor inhibitor 66 Factor recovery 66 Factor VIII 52, 64, 66, 72 Factor IX 52, 64, 66 Factor XI 72 deficiency 52 Factor XII 52,72 Fanconi anemia 10, 12, 42, 54 Febrile neutropenia 98 Feminization 78,80 Femur deformity 50 Fever 20, 98 Fibrinogen 52, 68, 72 Fibromatosis 82 Fibrosarcoma 84 Fibrosis 12, 102 Fibrous cortical defect 84 Fibrous dysplasia 84 Fibrous histiocytoma, malignant 82 Filaria 40 Flu-like symptoms 46 Focal neurology 86 Folate deficiency 10, 12, 22, 32, 42 Fracture 62 pathologic 84 Fragmented RBC 20 Fulminant hepatitis 68 Functional asplenia 62 Fungal infection 102

Ganglioneuroma 76, 78, 96 Gardner syndrome 82 Gaucher disease 50, 54 Germ cell tumor 80, 88, 92, 96 Germinoma 86 Glanzmann thrombasthenia 60 Glioma 88, 90 Glucose-6-phosphate dehydrogenase deficiency 14, 18, 20, 44 Goiter 96 Gonadal tumor 80 Graft-vs-host disease 62 Gray platelet syndrome 54 Hamartoma 96 Hand/foot syndrome 30 Hantavirus 54 Hemangioma 50,82 Hemarthrosis 64, 66 Hematuria 58 Hemodynamic instability 36 Hemodynamic stability 36 Hemoglobin analysis 18, 24, 26 Hemoglobin C disease 6 Hemoglobin E disease 6 Hemoglobin H disease 6, 16, 24, 50 Hemoglobin SS 18, 26, 28, 30, 32, 50 Hemoglobinopathy, unstable 6 Hemoglobinuria 20 Hemolysis 8, 38, 62 evidence 12 intravascular 4 Hemolytic anemia 4, 8, 12, 14, 18, 20, 38, 50, 58, 62 Hemolytic uremia syndrome 18, 20, 54, 68 Hemophagocytic lymphohistiocystosis 50 Hemophilia 52, 66 treatment 64 Hemorrhage 8, 38, 62, 64 Heparin 52, 68, 70, 72 Hepatic disease 38, 58 Hepatitis 40, 66 Hepatoblastoma 62,78 Hepatocellular carcinoma 78 Hepatoma 34 Hepatosplenomegaly 50, 74, 78 Hereditary elliptocytosis 14, 18 Hereditary neutrophilia 38 Hereditary pyropoikilocytosis 14, 18 Hereditary spherocytosis 14, 18 Hereditary stomatocytosis 14, 18 Hermansky-Pudiak syndrome 54, 56 Histoplasmosis 48, 96 Hodgkin disease 38, 40, 46, 48, 50, 54, 62, 76.78.96 Homozygous protein C deficiency 68 Hookworm 40 Howell-Jolly bodies 62 Human immunodeficiency virus 42, 54 Hydrometrocolpos 80 Hydronephrosis 34 Hypereosinophilic syndrome 40 Hyperglycemia 10

Hyper-IgE syndrome 40 Hypersegmentation, neutrophils 8, 10, 12 Hypersplenism 12, 18 Hyperthermia 68 Hypothalamic astrocytoma 86 Hypothermia 68 Hypothyroidism 10 Hypoxia 38

latrogenic blood loss 16 Idiopathic erythrocytosis 34 Immune deficiency 40 Immune thrombocytopenic purpura 54, 56,60 Incorrect medication/dose 22 Infection(s) 12 bacterial 4, 14, 38, 102 fungal 14 protozoal 14 viral 14 Inflammatory bowel disease 68 Infusion therapy, failure 66 Iron absorption and metabolism, metabolic defects 6, 22 Iron deficiency 6, 8, 16, 22, 32, 62 Iron deficiency anemia, presumed 22 Isoimmune neonatal neutropenia 42 Isospora belli 40

J Juvenile rheumatoid arthritis 38, 40, 46, 82

Kasabach-Merritt syndrome 54, 56, 68 Kawasaki disease 48, 62 Kostmann syndrome 42

Langerhans cell histiocytosis 12, 16, 38, 50, 62, 84 Late effects, monitoring 104 Lead poisoning 6, 22 Leiomyoma 82 Leiomyosarcoma 80 Leishmaniasis 50 Leukemia 12, 38, 40, 46, 50, 54, 74, 76, 78, 84, 96 Leukocyte adhesion deficiency 38 Leukocyte dysfunction 44 Leukocytosis 10, 38 Leukoervthroblastosis 12 Limb pain 30 Limp 84 Lipoma 82, 96 Liver disease 10, 34, 52, 60 Lupus anticoagulant 52, 70, 72 Lymphadenopathy 40, 48, 74 drug-induced 46 generalized 46 localized 48 Lymphangioma 82 Lymphocytosis 38 Lymphogranuloma venereum 48 Lymphoma 12, 40, 54, 82, 84, 92 marrow involvement 76 Lymphoreticular malignancies 60

Macro-ovalocytosis 8, 10, 12, 16 Macrothrombocytopenia 56, 60 Malaria 14, 18, 40, 50, 54 Malnutrition 42 March hemoglobinuria 20 Maternal diabetes 70 Maternal hyperthyroidism 34 Maternal immune thrombocytopenic purpura 56 Maternal-fetal transfusion 34 May-Hegglin anomaly 54, 56, 60 Mechanical ventilation 58 Meconium aspiration 58 Mediastinal mass 74, 76, 96 Medulloblastoma 90, 92 Megaloblastic anemia 10, 12, 16, 62 drug-induced 10 early 8 not due to vitamin deficiency 10 Meningioma 88 Meningococcus 52 Mesenteric adenitis 48 Metabolic disorders 42, 58, 94 Methadone withdrawal, neonatal 62 Methemoglobinemia 34 Microangiopathic hemolytic anemia 4, 14, 54,68 Milk precipitin disease 40 Minor blood group incompatibility 14

Monocytosis 38 Mucosal bleed 64 Muscle bleed 64 Myelodysplastic syndrome 12, 42, 54, 60 Myeloid metaplasia 38 Myelokathexis 42 Myeloproliferative disease, familial 38 Myeloproliferative disorder 40 transient 62

Ν

 \cap

Ρ

Nephrotic syndrome 62 Nerve root compression 80 Neuroblastoma 12, 16, 46, 54, 62, 68, 76, 78, 80, 82, 84, 92, 96 Neurofibroma 76,82 Neurofibrosarcoma 76 Neutropenia 38, 42 Neutropenia bacterial 42 chronic benign 42 cvclic 42 drug-induced 42 febrile 98 lymphoproliferative-mediated 42 viral 42 Neutrophil function disorders 44 Neutrophilia 38 Night sweat 46 Non-Hodgkin lymphoma 38, 46, 48, 50, 54, 62, 76, 94, 96 Nontoxic appearance 28 Normal laboratory values 106

Omenn syndrome 40 Orthopnea 76 Osteochondroma 84 Osteoid osteoma 84 Osteomyelitis 30, 62, 84 Osteopetrosis 12 Osteoporosis 16 Osteosarcoma 84, 92 Ovarian carcinoma 80 Ovarian cyst 80

Pallor 74 Pancreatic tumor 78 Pancytopenia 12, 42, 50, 54 Panniculitis 82 Parasites 40 Paroxysmal cold hemoglobinuria 20 Paroxysmal nocturnal hemoglobinuria 12, 18, 20, 42 Parvovirus 32, 54 Pearson syndrome 56 Pelvic mass 80 Pemphigoid 40 Perinatal asphyxia 58 Pertussis 38 Petechiae 74 Phagocytic defects 44 Pheochromocytoma 78 Phototherapy 58 Pituitary tumor 86 Placenta infarcts 56 Plague 48 Platelet dysfunction 52, 60 Plethora 46,76 Pneumococcus 28, 52 Pneumocvstis carinii 40, 102 Polyarteritis 38 Polycythemia 34, 58, 62 Portal hypertension 12, 50, 54 Posterior fossa tumor 90 Post-splenectomy 38, 62 Pregnancy 80 Priapism 30 Primitive neuroectodermal tumor 78, 80, 88 Prosthetic cardiac valve 54 Protein calorie malnutrition 6,8 Protozoan infection 40 Pseudothrombocytopenia 54 Pulmonary embolism 70 Pulmonary hemorrhage 102 Pulmonary hypertension 58 Pulseless extremity 58 Purpura fulminans 52, 56, 70

R Radiotherapy 40 Raised intracranial pressure 86 Rebound thrombocytopenia 62 Red cell transfusion 36 Regional enteritis 38 Religious objection to transfusion 36 Renal artery stenosis 34 Renal dialysis 40 Renal failure 38, 94 Renal tumor/cyst 34 Reptilase time 52 Respiratory distress syndrome 58 Reticulocytosis 10 Rh disease 14 Rhabdomyosarcoma 46, 76, 78, 80, 82 Rheumatoid arthritis 28, 40, 46, 82 Roseola 48 Rubella 48

Sarcoidosis 40, 46, 48, 62 Sarcoma 78,96 Scabies 40 Schistosomiasis, hepatic 54 Schwannoma 76,82 Seizures 70 Sepsis 12, 18, 54, 56, 68 Septic arthritis 30 Serum sickness 46 Shwachman-Diamond syndrome 4, 42 Sickle cell anemia, fever 28 Sickle cell disease 26, 30, 50, 62 anemia, evaluation, management 32 Sickle thalassemia 6, 26 Sideroblastic anemia 6, 22 Sinus histiocytosis 48 Sleep apnea 34 Soft tissue mass 82 Spinal cord compression 80 Spinal cord tumor 92 Splenic cysts 50 Splenic sequestration 30, 32 Splenic tip 50 Splenomegaly 12, 42, 50 Storage disease 46, 50 Stress/trauma 38 Stroke 30, 70 Strongyloides 40 Superior vena cava syndrome 46, 62, 76.96 Supratentorial tumor 88 Svnovitis 66 Syphilis 38, 48 Systemic lupus erythematosus 38, 46, 56

Teratoma 48, 76, 78

Thalassemia intermedia 6, 24

Thalassemia major 6, 24, 36 α-Thalassemia 22 maior 24 minor 6, 16, 24 **B-Thalassemia 22** intermedia 24 major 24, 26 minor 6, 16, 24 S-Thalassemia 22, 24 Thrombocytopenia 4, 20, 54, 56, 58, 66 abnormal radii 40 amegakaryocytic 54 hereditary 54 X-linked 60 Thrombocytosis 62 Thrombophilia 70,72 Thrombosis 58, 70, 72 Thrombotic thrombocytopenic purpura 54,68 Thymoma 48,76 Thyrotoxicosis 38 Tissue biopsy management 100 Tissue factor pathway inhibitor 72 Tissue plasminogen activator 72 Tonsillitis, streptococcal 48 Toxoplasmosis 40, 48, 50, 56 Transfusion mismatch 20 Transfusion reaction 36, 68 Transient aplastic crisis 32 Transient erythroblastopenia of childhood 4,8 Transplant rejection 40 Trauma 68 Treatment-related toxicity 102 Trichinosis 40 Trisomy 13 54, 56 Trisomy 18 54, 56 Trisomy 21 34, 56, 62 Tuberculosis 38, 48, 62, 96 Tularemia 48 Tumor lysis syndrome 74, 94 Typhoid 38 Twin-twin transfusion 34

U Ulcerative colitis 38, 40, 62 Unstable hemoglobin variants 18 Uremia 20, 60 Urticaria, chronic 40 $\begin{array}{lll} & \mbox{V} & \mbox{Vaccine antigens 44} \\ & \mbox{Vaginal bleeding 80} \\ & \mbox{Varicella 38, 52} \\ & \mbox{Venom 68} \\ & \mbox{Viral illness 4, 78} \\ & \mbox{Viral infection 50, 102} \\ & \mbox{Viral infection 50, 102} \\ & \mbox{Viral infection 78, 80} \\ & \mbox{Viscera larva migrans 40} \\ & \mbox{Viscera larva migrans 40} \\ & \mbox{Visual pathway tumor 90} \\ & \mbox{Vitamin B}_{12} \mbox{deficiency 10, 12, 22, 42} \\ & \mbox{Vitamin E deficiency 62} \\ & \mbox{von Willebrand disease 60, 66} \\ & \mbox{variant 52} \end{array}$

W Weight loss 46 Wheezing 46, 76 Wilms tumor 78 Wiskott-Aldrich syndrome 44, 54, 56, 60

Abbreviations

Ab ACD ACE ACL	Antibody Acid citrate dextrose Angiotensin converting enzyme	CVL CXR DBA DCT
ACE	Anticardiolipin antibody Acute chest syndrome	DCT
ACS	Alpha fetoprotein	DDAVI
Ag	Antigen	DDAVI
AIHA	Autoimmune hemolytic anemia	DIC
ALL	Acute lymphoblastic leukemia	DIO
AML	Acute myeloblastic leukemia	DVT
ANA	Antinuclear antibody	Dx
ANC	Absolute neutrophil count	EBV
APCR	Activated protein C resistance	ECG
APLA	Antiphospholipid antibody	ELISA
ARDS	Adult respiratory distress	
	syndrome	EM
ASO	Ánti-streptolysin O	Epo
ASSC	Acute splenic sequestration crisis	ESR
AT	Antithrombin	FFP
BCNU	Carmustine	FII
BM	Bone marrow	FISH
BMA	Bone marrow aspirate	FIX
BMB	Bone marrow biopsy	fl
BMT	Bone marrow transplant	FSH
BP	Blood pressure	FSP
BT	Brain tumor	FV
BU	Bethesda units	FVII
BUN	Blood urea nitrogen	FVIII:C
CBC	Complete blood count	FX
CD	Cluster of differentiation (in flow	FXI
	cytometry)	FXII
CGD	Chronic granulomatous disease	FXIII
CHF	Congestive heart failure	G-CSF
CML	Chronic myelogenous leukemia	
CMV	Cytomegalovirus	G6PD
CNS	Central nervous system	0.07
CPDA-1	Citrate-phosphate-dextrose-	GCT
005	adenine	GI
CSF CT	Cerebrospinal fluid	GM-CS
CVA	Computerized tomography Cerebrovascular accident	CDI
CVA	Cerebrovascular accident	GPI

CVL	Central venous line		
CXR	Chest X-ray		
DBA	Diamond Blackfan anemia		
DCT	Direct Coombs test or direct		
201	antiglobulin test		
DDAVP	1-deamino-8-D-arginine		
DD/WI	vasopressin		
DIC	Disseminated intravascular		
DIC	coagulation		
DVT	5		
Dvi Dx	Deep vein thrombosis		
	Diagnosis		
EBV	Epstein-Barr virus		
ECG	Electrocardiogram		
ELISA	Enzyme-linked immunoabsorbent		
	assay		
EM	Electron microscopy		
Еро	Erythropoietin		
ESR	Erythrocyte sedimentation rate		
FFP	Fresh frozen plasma		
FII	Factor II (prothrombin)		
FISH	Fluorescence in situ hybridization		
FIX	Factor IX		
fl	Femtoliter		
FSH	Follicle stimulating hormone		
FSP	Fibrin split products		
FV	Factor V		
FVII	Factor VII		
FVIII:C	Factor VIII coagulant activity		
FX	Factor X		
FXI	Factor XI		
FXII	Factor XII		
FXIII	Factor XIII		
G-CSF	Granulocyte colony stimulating		
0-001	factor		
G6PD			
GOFD	Glucose 6-phosphate		
COT	dehydrogenase		
GCT	Germ cell tumor		
GI	gastrointestinal		
GM-CSF			
	stimulating factor		
GPI	Glycosyl-phosphatidylinositol		

GU	Genitourinary
GVHD	Graft-verses-host disease
H&E	Hematoxylin and eosin stain
Hb	Hemoglobin
HbA	Hemoglobin A – adult hemoglobin
HbA ₂	Hemoglobin A ₂
HbF	Hemoglobin F – fetal hemoglobin
HbH	Hemoglobin H
HBL	Hepatoblastoma
HbS	Hemoglobin S - sickle hemoglobin
HbSβ⁺T	Sickle β⁺ thalassemia
HbSβ⁰T	Sickle βº thalassemia
HbS _β T	Sickle β thalassemia
HbSC	Hemoglobin S-C disease
HbSS	Homozygous sickle cell anemia
HCG	Human chorionic gonadotrophin
HCT	Hematocrit
HE	Hereditary elliptocytosis
HELLP	Syndrome of hemolysis, elevated
	liver enzymes, low platelets
HLA	Human leucocyte antigen
HPFH	Hereditary persistence of fetal
	hemoglobin
HUS	Hemolytic uremic syndrome
HVA	Homovanillic acid
Hx	History
ICH	Intracerebral hemorrhage
IDA	Iron deficiency anemia
IGF-1	Insulin growth factor-1
IL	Interleukin
ITI	Immune tolerance induction
ITP	Immune thrombocytopenic
	purpura
IUGR	Intrauterine growth retardation
lVlg	Intravenous immunoglobulin
JRA	Juvenile rheumatoid arthritis
LAP	Leukocyte alkaline phosphatase
LCH	Langerhans cell histiocytosis
LDH	Lactate dehydrogenase
LFTs	Liver function tests
LH	Luteinizing hormone

LM	Light microscopy	RCM	Red cell mass
LMWH	Low molecular weight heparin	RDW	Red cell distribution width
LP	Lumbar puncture	RES	Reticuloendothelial system
MAHA	Microangiopathic hemolytic	RETIC	Reticulocyte count
	anemia	rFVIIa	Recombinant activated factor VII
MCHC	Mean corpuscular hemoglobin	RIA	Radioimmunoassay
	concentration	RMS	Rhabdomyosarcoma
MCV	Mean corpuscular volume	RT	Radiotherapy
MDS	Myelodysplastic syndrome	RT-PCR	Reverse transcriptase
MetHb	Methemoglobin		polymerase chain reaction
MOPP	Mechloramine, vincristine, pred-	RUQ	Right upper quadrant
	nisone, procarbazine	Rx	Treatment
MPS	Myeloproliferative syndrome	SCD	Sickle cell disease
MPV	Mean platelet volume	SI	Serum iron
MRA	Magnetic resonance angiography	SLE	Systemic lupus erythematosus
MRI	Magnetic resonance imaging	SMEAR	Blood smear
NAIT	Neonatal alloimmune thrombo-	SVC	Superior vena cava
	cytopenia	TAR	Thrombocytopenia-absent radii
NBL	Neuroblastoma		syndrome
NBT	Nitroblue tetrazolium	TEC	Transient erythroblastopenia of
NEC	Necrotizing enterocolitis		childhood
NF1	Neurofibromatosis type 1	TIBC	Total iron binding capacity
NHL	Non-Hodgkin lymphoma	TNF	Tissue necrosis factor
NI	Normal	TP	Thrombocytopenia
NRBC	Nucleated erythrocytes	TPA	Tissue plasminogen activator
NRSTS	Non-rhabdomyosaroma soft	TS	Transferrin saturation
	tissue sarcoma	TSH	Thyroid stimulating hormone
NSAID	Nonsteroidal antiinflammatory	TT	Thrombin time
	drugs	TTP	Thrombotic thrombocytopenic
O+P	Stool sample for ova and		purpura
	parasites	U/A	Urine analysis
PCC	Prothrombin complex	UA	Uric acid
	concentrates	UAC	Umbilical arterial catheter
PCR	Polymerase chain reaction	US	Ultrasound
PE	Pulmonary embolism	V/Q	Ventilation/perfusion
PET	Positron emission tomography	VMA	Vanillylmandelic acid
PEx	Physical examination	VWD	von Willebrand disease
PFT	Pulmonary function tests	VWF	von Willebrand factor
PK	Pyruvate kinase	VWF:RCc	von Willebrand factor activity
PMN	Polymorphonuclear neutrophil		(ristocetin co-factor activity)
PNET	Primitive neuroectodermal tumor	VWF_{Ag}	von Willebrand antigen activity
PNH	Paroxysmal nocturnal hemo-	W/U	Workup
	globinuria	WAS	Wiskott-Aldrich syndrome
PRBC	Packed red blood cells	WBC	White blood cell
PT	Prothrombin time	XR	X-ray
PTT	Partial thromboplastin time		
R/O	Rule out	\downarrow	Decreased
RBC	Red blood cell	介	Increased

Diagnoses in **bolded** text represent very common etiologies of that problem.

Diagnoses in *italicized* text represent rare etiologies of that problem.