TUDYWARE

# MEDICAL TERMINOLOGY FOR HEALTH PROFESSIONS

Sixth Edition

ANN EHRLICH

CAROL L. SCHROEDER

# MEDICAL TERMINOLOGY FOR HEALTH PROFESSIONS

Sixth Edition

This page intentionally left blank

# MEDICAL TERMINOLOGY FOR HEALTH PROFESSIONS

Sixth Edition

ANN EHRLICH CAROL L. SCHROEDER



Australia Brazil Japan Korea Mexico Singapore Spain United Kingdom United States

# CENGAGE Learning

#### Medical Terminology for Health Professions, Sixth Edition

by Ann Ehrlich and Carol L. Schroeder

Vice President, Career and Professional Editorial: Dave Garza Director of Learning Solutions: Matthew Kane Acquisitions Editor: Matthew Seeley Managing Editor: Marah Bellegarde Editorial Assistant: Megan Tarquinio Senior Product Manager: Debra Myette-Flis Vice President, Career and Professional Marketing: Jennifer McAvey Senior Marketing Manager: Michele C. McTighe Production Director: Carolyn S. Miller Senior Content Project Manager: James Zayicek Senior Art Director: Jack Pendleton

Technology Project Manager: Benjamin Knapp

COPYRIGHT © 2009, Delmar Cengage Learning

ALL RIGHTS RESERVED. No part of this work covered by the copyright hereon may be reproduced or used in any form or by any means—graphic, electronic, or mechanical, including photocopying, recording, taping, Web distribution or information storage and retrieval systems—without the written permission of the publisher.

For product information and technology assistance, contact us at Cengage Learning Academic Resource Center, 1-800-423-9706

For permission to use material from this text or product, submit all requests online at **cengage.com/permissions**. Further permissions questions can be e-mailed to **permissionrequest@cengage.com.** 

Library of Congress Control Number: 2008922083

ISBN-13: 978-1-4180-7252-0 ISBN-10: 1-4180-7252-4

Delmar Cengage Learning

5 Maxwell Drive Clifton Park, NY 12065-2919 USA

Cengage Learning Products are represented in Canada by Nelson Education. Ltd.

For your lifelong learning solutions, delmar.cengage.com Visit our corporate web site at cengage.com

#### NOTICE TO THE READER

Publisher does not warrant or guarantee any of the products described herein or perform any independent analysis in connection with any of the product information contained herein. Publisher does not assume, and expressly disclaims, any obligation to obtain and include information other than that provided to it by the manufacturer.

The reader is expressly warned to consider and adopt all safety precautions that might be indicated by the activities described herein and to avoid all potential hazards. By following the instructions contained herein, the reader willingly assumes all risks in connection with such instructions.

The publisher makes no representations or warranties of any kind, including but not limited to, the warranties of fitness for particular purpose or merchantability, nor are any such representations implied with respect to the material set forth herein, and the publisher takes no responsibility with respect to such material. The publisher shall not be liable for any special, consequential, or exemplary damages resulting, in whole or part, from the reader's use of, or reliance upon, this material.

Printed in United States of America 1 2 3 4 5 XXX 12 11 10 09 08

# Contents

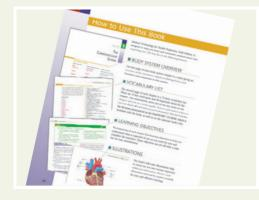

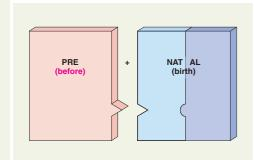

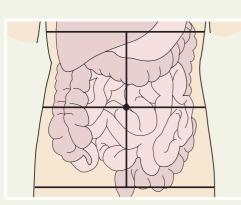

# Preface

To the Learner / xiii To the Instructor / xv Acknowledgments / xxi How to Use This Book / xxii How to Use StudyWARE<sup>TM</sup> / xxv

# Chapter 1: Introduction to Medical Terminology

1

xiii

**Overview of Introduction to Medical Terminology / 1** Vocabulary Related to the Introduction to Medical Terminology / 2 Primary Medical Terms / 3 Word Parts Are the Key / 3 Word Roots / 4 Suffixes / 4 Prefixes / 7 Determining Meanings on the Basis of Word Parts / 8 **Medical Dictionary Use / 9 Pronunciation / 10** Spelling Is Always Important / 11 **Using Abbreviations / 11** Singular and Plural Endings / 11 Basic Medical Terms to Describe Diseases / 11 Look-Alike Sound-Alike Terms and Word Parts / 11 Abbreviations Related to the Introduction to Medical Terminology / 15 Learning Exercises / 16 The Human Touch: Critical Thinking Exercise / 25

# Chapter 2: The Human Body in Health and Disease

26

Overview of the Human Body in Health and Disease / 26 Vocabulary Related to the Human Body in Health and Disease / 27 Anatomic Reference Systems / 28 Structures of the Body / 34 Cells / 34 Genetics / 35 Tissues / 37 Glands / 38 Body Systems and Related Organs / 39 Pathology / 39 Aging / 41 Abbreviations Related to the Human Body in Health and Disease / 41 Learning Exercises / 42 The Human Touch: Critical Thinking Exercise / 51

### Word Part Review

Word Part Practice Session / 52 Word Part Post-Test / 55

### Chapter 3: The Skeletal System

Overview of Structures, Combining Forms, and Functions of the Skeletal System / 58 Vocabulary Related to the Skeletal System / 59 Structures and Functions of the Skeletal System / 60 The Structure of Bones / 60 Joints / 61 The Skeleton / 63 Medical Specialties Related to the Skeletal System / 71 Pathology of the Skeletal System / 72 Diagnostic Procedures of the Skeletal System / 78 Treatment Procedures of the Skeletal System / 78 Abbreviations Related to the Skeletal System / 82 Learning Exercises / 84 The Human Touch: Critical Thinking Exercise / 93

## **Chapter 4: The Muscular System**

94

52

58

**Overview of Structures, Combining Forms, and Functions** of the Muscular System / 94 Vocabulary Related to the Muscular System / 95 Functions of the Muscular System / 96 Structures of the Muscular System / 96 **Types of Muscle Tissue / 96** Muscle Contraction and Relaxation / 98 **Contrasting Muscle Motion / 99** How Muscles Are Named / 101 Medical Specialties Related to the Muscular System / 102 Pathology of the Muscular System / 102 Diagnostic Procedures of the Muscular System / 110 Treatment Procedures of the Muscular System / 111 Abbreviations Related to the Muscular System / 112 Learning Exercises / 114 The Human Touch: Critical Thinking Exercise / 123

# Chapter 5: The Cardiovascular System 124

Overview of Structures, Combining Forms, and Functions of the Cardiovascular System / 124 Vocabulary Related to the Cardiovascular System / 125 Functions of the Cardiovascular System / 126 Structures of the Cardiovascular System / 126

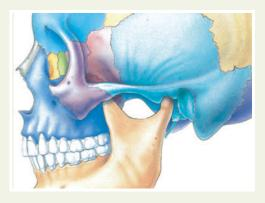

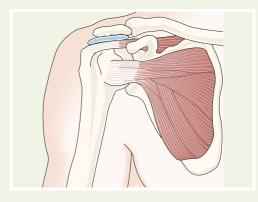

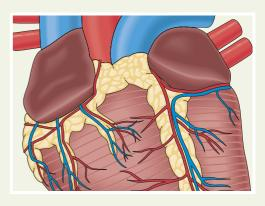

The Blood Vessels / 131 Blood / 134 Medical Specialties Related to the Cardiovascular System / 136 Pathology of the Cardiovascular System / 136 Diagnostic Procedures of the Cardiovascular System / 145 Treatment Procedures of the Cardiovascular System / 146 Abbreviations Related to the Cardiovascular System / 150 Learning Exercises / 151 The Human Touch: Critical Thinking Exercise / 160

# Chapter 6: The Lymphatic and Immune Systems

Overview of Structures, Combining Forms, and Functions of the Lymphatic and Immune Systems / 161 Vocabulary Related to the Lymphatic and Immune Systems / 162 Introduction / 163 Medical Specialties Related to the Lymphatic and Immune Systems/163 Functions of the Lymphatic System / 163 Structures of the Lymphatic System / 163 Functions and Structures of the Immune System / 168 Pathogenic Organisms / 174 Oncology / 176 Abbreviations Related to the Lymphatic and Immune Systems / 181 Learning Exercises / 183 The Human Touch: Critical Thinking Exercise / 192

161

# Chapter 7: The Respiratory System 193

Overview of Structures, Combining Forms, and Functions of the Respiratory System / 193 Vocabulary Related to the Respiratory System / 194 Functions of the Respiratory System / 195 Structures of the Respiratory System / 195 Respiration / 199 Medical Specialties Related to the Respiratory System / 201 Pathology of the Respiratory System / 201 Diagnostic Procedures of the Respiratory System / 209 Treatment Procedures of the Respiratory System / 210 Abbreviations Related to the Respiratory System / 212 Learning Exercises / 214 The Human Touch: Critical Thinking Exercise / 223

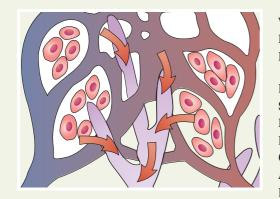

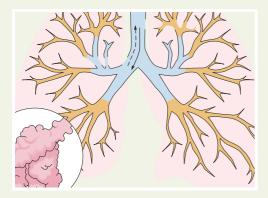

### Chapter 8: The Digestive System

224

Overview of Structures, Combining Forms, and Functions of the Digestive System / 224 Vocabulary Related to the Digestive System / 225 Structures of the Digestive System / 226 Digestion / 233 Medical Specialties Related to the Digestive System / 234 Pathology of the Digestive System / 234 Diagnostic Procedures of the Digestive System / 243 Treatment Procedures of the Digestive System / 244 Abbreviations Related to the Digestive System / 246 Learning Exercises / 248 The Human Touch: Critical Thinking Exercise / 257

## **Chapter 9: The Urinary System**

258

285

Overview of Structures, Combining Forms, and Functions of the Urinary System/258 Vocabulary Related to the Urinary System / 259 Functions of the Urinary System / 260 Structures of the Urinary System / 260 The Excretion of Urine / 262 Medical Specialties Related to the Urinary System / 262 Pathology of the Urinary System / 263 Diagnostic Procedures of the Urinary System / 268 Treatment Procedures of the Urinary System / 270 Abbreviations Related to the Urinary System / 274 Learning Exercises / 275 The Human Touch: Critical Thinking Exercise / 284

#### Chapter 10: The Nervous System

Overview of Structures, Combining Forms, and Functions of the Nervous System / 285 Vocabulary Related to the Nervous System / 286 Functions of the Nervous System / 287 Structures of the Nervous System / 287 The Central Nervous System / 290 The Peripheral Nervous System / 295 The Autonomic Nervous System / 296 Medical Specialties Related to the Nervous System / 296 Pathology of the Nervous System / 297 Diagnostic Procedures of the Nervous System / 304 Treatment Procedures of the Nervous System / 304 Mental Health / 305 Abbreviations Related to the Nervous System / 309 Learning Exercises / 310 The Human Touch: Critical Thinking Exercise / 319

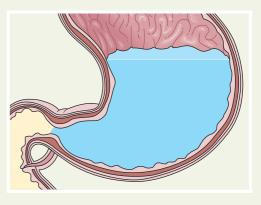

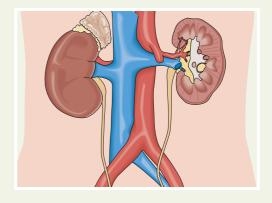

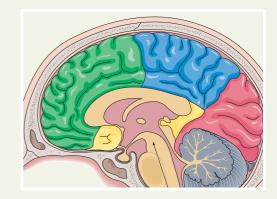

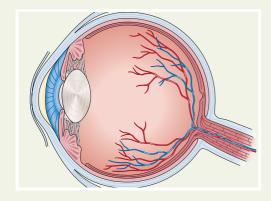

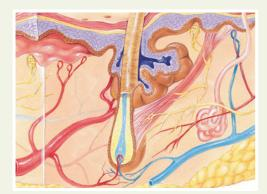

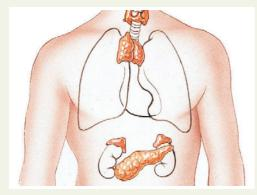

# Chapter 11: Special Senses: The Eyes and Ears

320

**Overview of Structures, Combining Forms, and Functions** of the Eyes and Ears / 320 Vocabulary Related to the Special Senses / 321 Functions of the Eyes / 322 Structures of the Eyes / 322 Medical Specialties Related to the Eyes / 326 Pathology of the Eyes and Vision / 326 **Diagnostic Procedures of the Eyes and Vision / 331** Treatment Procedures of the Eyes and Vision / 331 Functions of the Ears / 333 Structures of the Ears / 333 Medical Specialties Related to the Ears / 335 Pathology of the Ears and Hearing / 335 **Diagnostic Procedures of the Ears and Hearing / 336** Treatment Procedures of the Ears and Hearing / 337 Abbreviations Related to the Special Senses / 338 Learning Exercises / 340 The Human Touch: Critical Thinking Exercise / 349

# Chapter 12: Skin: The Integumentary System

350

Overview of Structures, Combining Forms, and Functions of the Integumentary System / 350 Vocabulary Related to the Integumentary System / 351 Functions of the Integumentary System / 352 Structures of the Skin and Its Related Structures / 352 Medical Specialties Related to the Integumentary System / 355 Pathology of the Integumentary System / 355 Diagnostic Procedures of the Integumentary System / 364 Treatment Procedures of the Integumentary System / 365 Abbreviations Related to the Integumentary System / 367 Learning Exercises / 368 The Human Touch: Critical Thinking Exercise / 377

# Chapter 13: The Endocrine System 378

Overview of Structures, Combining Forms, and Functions of the Endocrine System / 378 Vocabulary Related to the Endocrine System / 379 Functions of the Endocrine System / 380 Structures of the Endocrine System / 380 Medical Specialties Related to the Endocrine System / 382 Pathology of the Endocrine System / 383 The Pituitary Gland / 383 The Pineal Gland / 385 The Thyroid Gland / 385 The Parathyroid Glands / 387 The Thymus / 387 The Pancreatic Islets / 388 The Adrenal Glands / 391 The Gonads / 392 Abbreviations Related to the Endocrine System / 394 Learning Exercises / 395 The Human Touch: Critical Thinking Exercise / 404

### Chapter 14: The Reproductive Systems 405

**Overview of Structures, Combining Forms, and Functions of** the Reproductive Systems / 405 Vocabulary Related to the Reproductive Systems / 406 Terms Related to the Reproductive Systems of Both the Sexes / 407 Functions of the Male Reproductive System / 407 Structures of the Male Reproductive System / 407 Medical Specialties Related to the Male Reproductive System / 409 Pathology of the Male Reproductive System / 409 Diagnostic Procedures of the Male Reproductive System / 411 Treatment Procedures of the Male Reproductive System / 411 Sexually Transmitted Diseases / 412 Functions of the Female Reproductive System / 413 Structures of the Female Reproductive System / 413 Medical Specialties Related to the Female Reproductive System and Childbirth / 416 Pathology of the Female Reproductive System / 417 **Diagnostic Procedures of the Female Reproductive System / 419** Treatment Procedures of the Female Reproductive System / 420 Pregnancy and Childbirth / 422 Pathology of Pregnancy and Childbirth / 425 Assisted Reproduction / 427 Abbreviations Related to the Reproductive Systems / 427 Learning Exercises / 429 The Human Touch: Critical Thinking Exercise / 439

# Chapter 15: Diagnostic Procedures and Pharmacology

440

Overview of Diagnostic Procedures and Pharmacology / 440 Vocabulary Related to Diagnostic Procedures and Pharmacology / 441 Basic Examination Procedures / 442 Basic Examination Positions / 445 Laboratory Tests / 446

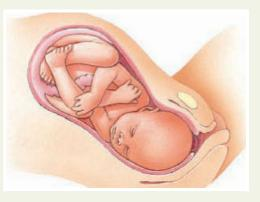

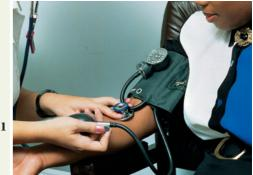



Endoscopy / 450 Centesis / 451 Imaging Techniques / 451 Pharmacology / 457 Abbreviations Related to Diagnostic Procedures and Pharmacology / 461 Learning Exercises / 462 The Human Touch: Critical Thinking Exercise / 472

# Comprehensive Medical Terminology Review

473

Overview of Comprehensive Medical Terminology Review / 473 Study Tips / 474 Review Session / 477 Simulated Final Test / 487

Appendix A: Prefixes, Combining Forms, and Suffixes / 497 Appendix B: Abbreviations and Their Meanings / 515

Index / 533 Flash Cards / 582

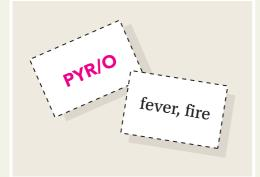

This page intentionally left blank

# Preface

# TO THE LEARNER

Welcome to the world of medical terminology! Learning this special language is an important step in preparing for your career as a health care professional. Here's good news: Learning medical terms is much easier than learning a foreign language because you are already familiar with quite a few of the words—such as *appendicitis* and *tonsillectomy*. Understanding new words becomes easier with the discovery that many of these terms are made up of interchangeable word parts that are used in different combinations. Once you understand this, you'll be well on your way to translating even the most difficult medical terms, including words you have never seen before. You'll be amazed to see how quickly your vocabulary will grow!

This book, and the accompanying teaching materials, are designed to make the process as simple as possible. Review the introductory sections at the beginning of the book, including "How to Use This Book" and "How to Use StudyWARE<sup>™</sup>," so you can find your way around easily. Once you get comfortable with the format, you'll discover you are learning faster than you ever imagined possible.

## **CHAPTER ORGANIZATION**

The text is designed to help you master the medical terminology. It is organized into 15 chapters, a Word Part Review, a Comprehensive Review Section, two appendices, an index, and removable flash cards. To gain the most benefit from your use of this text, take advantage of the many features, including the "Learning Exercises" plus the "Human Touch" stories and discussion that are included at the end of each chapter.

Each chapter begins with a **vocabulary list** consisting of 15 word parts and 60 medical terms selected from among the primary terms in the chapter. These important words are pronounced on the StudyWARE<sup>TM</sup> CD-ROM, as well as on the optional Audio CDs.

**Primary terms** are the most important terms in a chapter. When first introduced, the term appears in boldface and, if appropriate, is followed by the "sounds-like pronunciation." Only primary terms are used as correct answers in the exercises and tests.

*Secondary terms* appear in *orange* italics. These terms, which are included to clarify the meaning of a primary term, are used as distracters, but not as correct answers, in exercises or tests.

## **Introductory Chapters and Word Part Review**

**Chapters 1 and 2** create the foundation that enables you to master the rest of the book. Chapter 1 introduces key word parts—the building blocks of most medical terms. Chapter 2 introduces more word parts and provides an overview of basic terms used throughout the health field.

After studying these chapters, complete the **Word Part Review** that follows Chapter 2. These practice activities and the accompanying test will help you determine whether you've mastered the concept of these all-important building blocks. If you are having trouble here, it is important to put more effort into learning these basics.

# **Body System Chapters**

**Chapters 3 through 14** are organized by body system. Because each body system stands alone, you can study these chapters in any sequence. Each chapter begins with an overview of the structures and functions of that system so you can relate these to the specialists, pathology, diagnostics, and treatment procedures that follow.

**Chapter 15** introduces basic diagnostic procedures, examination positions, imaging techniques, laboratory tests, and pharmacology. This chapter can be studied at any point in the course.

## **Comprehensive Medical Terminology Review**

This section, which follows Chapter 15, is designed to help you prepare for your final examination. It includes study tips, practice exercises, and a simulated final test; however, be aware that none of these questions are from the actual final test.

## **Appendices**

**Appendix A: Prefixes, Combining Forms, and Suffixes** is a convenient alphabetic reference for medical word parts. When you don't recognize a word part, you can look it up here.

**Appendix B: Abbreviations and Their Meanings** is an extensive list of commonly used abbreviations and their meanings. Abbreviations are important in medicine and using them *accurately* is essential!

### LEARNING SUPPLEMENTS

The following supplements are included with your textbook to provide even more help as you study.

- Flash Cards. Improve your knowledge and test your mastery by using the flashcards created from the cards provided in the last section of the book. Remove these perforated pages carefully and then separate the cards. Flash cards are an effective study aid for use even when you only have a small amount of time.
- **StudyWARE<sup>TM</sup> CD-ROM.** This interactive software packaged with the book offers an exciting way to gain additional practice (while having fun) through exercises, game activities, and audio for each chapter. See "How to Use StudyWARE<sup>TM</sup>" on page xxv for details.

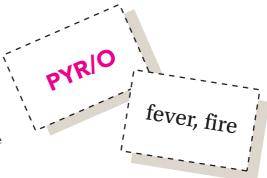



# TO THE INSTRUCTOR

From the very first edition, *Medical Terminology for Health Professions* has been dedicated to breaking new ground that will make learning medical terminology faster and easier. In this sixth edition, the authors have maintained this standard of providing high-quality teaching materials for the mastery of medical terminology.

In the preparation of the sixth edition, all medical term definitions and illustrations have been reviewed and updated as appropriate. To continue the emphasis on including up-to-date information, 75 new medical terms have been added. To prevent student overload, obsolete terms have been deleted or are now shown as secondary terms that students are not required to memorize.

The changes in this new edition can easily be incorporated into your lesson plans with the help of the "Correlation Guide" found on the Electronic Classroom Manager CD-ROM.

# **NEW FEATURES IN THE SIXTH EDITION**

An exciting new feature has been added to this sixth edition to provide even greater flexibility for instructors and to make learning easier for students.

# Introducing the Simplified Syllabus

In response to the needs of those instructors who face the challenge of teaching a "brief" medical terminology course, the authors have developed a new feature titled "The Simplified Syllabus." By using these specialized teaching materials, which are based only on the 60 terms and 15 word parts from the vocabulary list for each chapter, you can hold your students responsible only for this key information. These materials include:

- A Simplified Syllabus Workbook with written questions plus, just for fun, a crossword puzzle at the end of each chapter. This workbook is designed to provide students with additional practice in working with the terms they are learning.
- A Simplified Syllabus Computerized Test Bank with questions using these key terms and word parts for each chapter plus a midterm and final test.
- **Simplified Syllabus Activities** are included in the Instructors Manual, which is part of the Electronic Classroom Manager CD-ROM.
- Audio CDs feature all of the Simplified Syllabus terms pronounced and defined. This creates a flexible study aid for use by your students. (For details, see Audio CDs below.)

# SPECIAL RESOURCES TO ACCOMPANY THE BOOK

# **Audio CDs**

The Audio CDs include the pronunciation of the 60 terms from the vocabulary list for each chapter. After a pause, the word is pronounced again and then defined. These Audio CDs are a valuable, flexible learning aid for use whenever and wherever the learner needs to study. Three Audio CDs, ISBN 1-4180-7258-3



# The Electronic Classroom Manager

The Electronic Classroom Manager is a robust computerized tool for your instructional needs! A must-have for all instructors, this comprehensive and convenient CD-ROM contains:

- **Textbook Teaching Resources** is an overview of the teaching resource featured in the text.
- Conversion Guide helps you make the change from the fifth to the sixth edition of *Medical Terminology for Health Professions*.
- Textbook Learning Exercises Answer Keys are arranged for ease of printing, with one chapter per page.
- Workbook Answer Keys are also included.
- Exam View<sup>®</sup> Computerized Testbank contains two banks of prepared questions: The Standard Tests include 100 questions per chapter plus a 50-question midterm test that covers Chapters 1 through 8, and a 100-question final test covering the entire text. The Simplified Syllabus test bank includes 75 questions per chapter plus a 50-question midterm test that covers Chapters 1 through 8, and a 100-question final test covering the entire text. You can use these questions to create your own review materials or tests. This versatile program enables you to create your own tests and to write additional questions.
- PowerPoint Presentations, including animations, are designed to aid you in planning your class presentations. If a learner misses a class, a printout of the slides for a lecture makes a helpful review page. To facilitate correcting Learning Exercises in class, answer keys are included in the PowerPoint<sup>®</sup> slides.
- The Instructor's Manual includes a wide variety of valuable resources to help you plan the course and implement activities by chapter. The availability of this manual in an electronic format increases its value as a teaching resource. This manual includes:
  - Course Planning Tips, including a sample 16-week syllabus and a sample course outline
  - **Tips for New Teachers** that include practical ideas to help new teachers and their students have a successful experience.
  - The **Teaching Tools by Chapter** feature includes personal response device questions, four classroom quizzes (two for the standard course and two for the new Simplified Syllabus) with answer keys, classroom activities, a crossword puzzle and answer, and two case histories: a Medical Mystery story and a real-life case study, both with discussion questions with answers.
  - Review Activities for Midterm and Final Tests

Electronic Classroom Manager, ISBN 1-4180-7255-9

# WebTUTOR<sup>™</sup> Advantage

Designed to complement the textbook, WebTUTOR<sup>TM</sup> is a content-rich, Web-based teaching and learning aid that reinforces and clarifies complex concepts. Animations enhance learning and retention of material. The WebCT<sup>TM</sup> and Blackboard<sup>TM</sup> platforms also provide rich communication tools to instructors and students, including a course calendar, chat, email, and threaded discussions. WebTUTOR<sup>™</sup> Advantage on WebCT<sup>™</sup>, ISBN 1-4180-7257-5 Text Bundled with WebTUTOR<sup>™</sup> Advantage on WebCT<sup>™</sup>, ISBN 1-4283-1497-0 Text Bundled with WebTUTOR<sup>™</sup> Advantage on WebCT<sup>™</sup> and Audio CDs, ISBN 1-4283-1501-2 WebTUTOR<sup>™</sup> Advantage on Blackboard<sup>™</sup>, ISBN 1-4180-7256-7 Text Bundled with WebTUTOR<sup>™</sup> Advantage on Blackboard<sup>™</sup>, ISBN 1-4283-1498-9 Text Bundled with WebTUTOR<sup>™</sup> Advantage on Blackboard<sup>™</sup> and Audio CDs, ISBN 1-4283-1502-0

# WebTUTOR<sup>TM</sup> Toolbox

With WebTUTOR<sup>™</sup> Toolbox, you get the same rich communication tools and functionality of this Web-based teaching and learning aid. Chapter components include Goal Statements, Advance Preparation, and FAQs.

WebTUTOR<sup>™</sup> Toolbox on WebCT<sup>™</sup>, ISBN 1-4180-7260-5 Text Bundled with WebTUTOR<sup>™</sup> Toolbox on WebCT<sup>™</sup>, ISBN 1-4283-1504-7 Text Bundled with WebTUTOR<sup>™</sup> Toolbox on WebCT<sup>™</sup> and Audio CDs, ISBN 1-4283-1496-2 WebTUTOR<sup>™</sup> Toolbox on Blackboard<sup>™</sup>, ISBN 1-4180-7259-1 Text Bundled with WebTUTOR<sup>™</sup> Toolbox on Blackboard<sup>™</sup>, ISBN 1-4283-1499-7 Text Bundled with WebTUTOR<sup>™</sup> Toolbox on Blackboard<sup>™</sup> and Audio CDs, ISBN 1-4283-1503-9

# **ADDITIONAL RESOURCES**

## **Online Companion**

Visit the online companion for additional student and instructor resources including:

- Instructor's Manual Microsoft Word files (password protected)
- Spanish glossary
- Competitive Conversion Grids to help you make the change from your current book
- Link to our Podcast site

To access the online companion, go to http://www.delmar.cengage.com/companions

# **Mobile Downloads**

Expand your knowledge with Delmar, Cengage Learning mobile downloads including audio and interactive games for iPods, MP3 players, and cell phones! Now you can study anywhere, anytime, and make learning fun! Visit http://www.podcasts.cengage.com/healthcare



# Delmar's Medical Terminology Student Theater: An Interactive Video Program

Organized by body system, this CD-ROM is invaluable to learners trying to master the complex world of medical terminology. The program is designed for allied health and nursing students who are enrolled in medical terminology courses. A series of video clips leads learners through the various concepts, interspersing lectures with illustrations to emphasize key points. Quizzes and games allow learners to assess their understanding of the video content.

ISBN: 1-4283-1863-1

# Delmar Learning's Anatomy and Physiology Image Library CD-ROM, Third Edition

This CD-ROM includes over 1,050 graphic files. These files can be incorporated into a Power Point<sup>®</sup>, Microsoft<sup>®</sup> Word presentation, used directly from the CD-ROM in a classroom presentation, or used to make color transparencies. The Image Library is organized around body systems and medical specialties. The library includes various anatomy, physiology, and pathology graphics of different levels of complexity. Instructors can search and select the graphics that best apply to their teaching situation. This is an ideal resource to enhance your teaching presentation of medical terminology or anatomy and physiology.

ISBN: 1-4180-3928-4

## **Complete Medical Terminology Online Course**

Designed as a standalone course, this eliminates the need for a separate book. Everything is online! Content is presented in four major sections: Study, Practice, Tests, and Reports. The Study section includes the content from the text, along with graphics, animations, and audio links. The Practice section includes exercises and games to reinforce learning. The Test section includes tests with a variety of question types for each chapter. A midterm and a final exam are also available. The Report section features learner reports and instructor reports.

Individual Course, ISBN: 0-7668-2738-0 Educational Course, ISBN: 0-7668-2737-2

# Delmar's Medical Terminology Audio Library

This extensive audio library of medical terminology includes four Audio CDs

with over 3,700 terms pronounced, and a software CD-ROM. The CD-ROM presents terms organized by body systems, medical specialty, and general medical term categories. The user can search for a specific term by typing in the term or key words, or click on a category to view an alphabetical list of all terms within the category. The user can hear the correct pronunciation

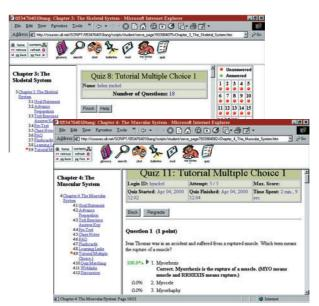





of one term or listen to each term on the list pronounced automatically. Definitions can be viewed after hearing the pronunciation of terms.

Institutional Version, ISBN: 1-4018-3223-7 Individual Version, ISBN: 1-4018-3222-9

# **Delmar's Medical Terminology CD-ROM Institutional Version**

This is an exciting interactive reference, practice, and assessment tool designed to complement any medical terminology program. Features include the extensive use of multimedia animations, video, graphics, and activities—to present terms and word-building features. Difficult functions, processes, and procedures are included, so learners can more effectively learn from a textbook.

ISBN: 0-7668-0979-X

# Delmar's Medical Terminology Flash! Computerized Flash Cards

Learn and review over 1,500 medical terms using this unique electronic flash card program. Flash! is a computerized flash card-type question-and-answer association program designed to help users learn correct spellings, definitions, and pronunciations. The use of graphics and audio clips make it a fun and easy way for users to learn and test their knowledge of medical terminology.

ISBN: 0-7668-4320-3

# **Fundamentals of Anatomy and Physiology Online Course**

This fully developed online course introduces learners with little or no prior biology knowledge to the complex and exciting world of anatomy and physiology. The course is a complete interactive online learning solution. Chapter content is organized around body systems and focuses on how each system works together to promote homeostasis. Full-color art, 3D anatomical animations, audio, and "bite-size" chunks of content fully engage the learner. Interactive games such as image labeling, concentration, and championship reinforce learning. Powerful customization tools allow administrators to individualize the course and assessment tools, while extensive tracking features allow administrators to monitor learner performance and progress.

Anatomy & Physiology Online—Academic Individual Access Code, ISBN 1-4180-0131-7 Anatomy & Physiology Online—Academic Institutional Access Code, ISBN 1-4180-0130-9



## **VALUE PACKAGE**

You can order the Audio CDs separately—or package them with *Medical Terminology for Health Professions,* Sixth Edition, in a convenient and affordable package.

# Text and Audio CDs Value Package

With these three audio CDs, users learn the definitions of some of the most difficult medical terms and how to pronounce those terms. The audio CDs include 60 difficult terms from each chapter that are listed on the vocabulary list.

Text and Audio CDs, ISBN 1-4283-1500-4

# Acknowledgments

Special thanks to Don Jacobsen for his help in "pronouncing" the medical terms and to Katrina Schroeder and Laura Ehrlich for their work on the "Human Touch" stories in this text. We also appreciate the special contributions of Sara Barton, Shabir Bhimji MD, Patrick McKenna MD, Lyndsey Schorr, and Winnie Yu to the Instructor's Manual.Thanks also to the editorial and production staff of Delmar Learning for their very professional and extremely helpful assistance in making this revision possible.

We are particularly grateful to the reviewers who continue to be a valuable resource in guiding this book as it evolves. Their insights, comments, suggestions, and attention to detail were very important creating this text.

Ann Ehrlich Carol L. Schroeder

# REVIEWERS

#### Richard T. Boan, PhD

Coordinator of Allied Health Sciences Health Sciences Department Midlands Technical College Columbia, South Carolina

**Gerry A. Brasin, CMA, AS, CPC** Education Coordinator

Premier Education Group Springfield, Massachusetts

Betty Earp, BSN, RN Nurse Assistant Coordinator

Mesa Community College Mesa, Arizona

**Deborah Babb Huber, BAAS** Medical Transcription Instructor Pulaski Technical College North Little Rock, Arkansas

#### Jane W. Dumas, MSN

Allied Health Department Chairperson Remington College—Cleveland West Campus North Olmsted, Ohio

Darlene Kenny, MLT (ASCP) Allied Health Instructor Tri-State Business Institute Erie, Pennsylvania

Laurie Post, RN, MSN Nursing and Business Instructor Blue Mountain Community College Pendleton, Oregon

Jane Zaccardi, MA, RNCS Adjunct Faculty Evening/Weekend PN Program Johnson County Community College Area Vocational Schools Overland Park, Kansas

# How to Use This Book

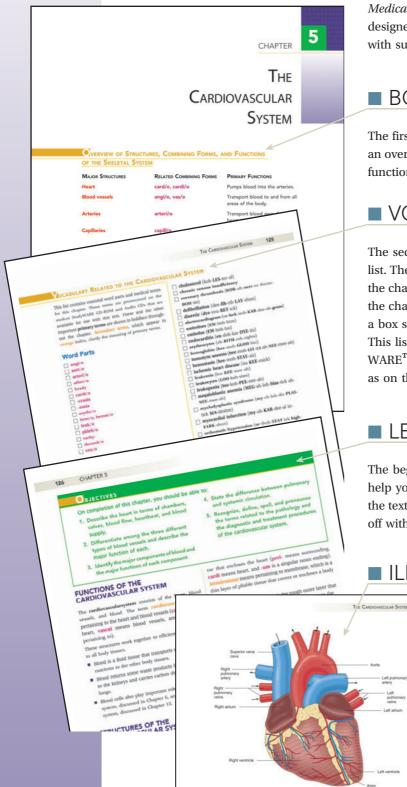

*Medical Terminology for Health Professions,* Sixth Edition, is designed to help you learn and remember medical terms with surprising ease. The key lies in the following features.

# BODY SYSTEM OVERVIEW

The first page of each body system chapter is a chart giving an overview of the structures, related combining forms, and functions most important to that system.

# VOCABULARY LIST

The second page of each chapter is a 75-item vocabulary list. These are 15 key word parts and 60 important terms for the chapter. This immediately alerts you to the key terms in the chapter and acts as a review guide. Next to each term is a box so you can check off each term as you've learned it. This list includes the 60 terms pronounced on the Study-WARE<sup>™</sup> CD-ROM, which is included with the book, as well as on the optional Audio CDs.

# LEARNING OBJECTIVES

The beginning of each chapter lists learning objectives to help you understand what is expected of you as you read the text and complete the exercises. These objectives are set off with a color bar for easy identification.

# ILLUSTRATIONS

The book's full-color illustrations help to clarify the text and contain important additional information. Review each illustration and read its caption carefully for easy and effective learning.

# SOUNDS-LIKE **PRONUNCIATION SYSTEM**

The "sounds-like" pronunciation system makes pronunciation easy by respelling the word with syllables you can understand—and say—at a glance. Simply pronounce the term just as it appears in parentheses, accenting the syllables as follows:

- **Primary** (strongest) accent: capital letters and bold type
- **Secondary accent:** lowercase letters and bold type

# WORD PARTS

Because word parts are so important to learning medical terminology, whenever a term made up of word parts is introduced, the definition is followed (in parentheses) by the word parts highlighted in magenta and defined.

# PRIMARY AND SECONDARY TERMS

- Primary terms are the most important medical words in a chapter. When first introduced, the term appears in **boldface** and, if appropriate, is followed by the "sounds-like" pronunciation. These are the words you need to concentrate on learning. Only primary terms are used as correct answers in the exercises and tests.
- Secondary terms appear in orange italics. These terms are included to clarify the meaning of a primary term. Although used as distracters in exercises, the secondary terms are not used as correct answers in exercises or tests.

#### affect the liver, gastrointestinal tract, or arms. This occurs because the right side of the heart is not efficiently pumping blood to and from the rest of the body, with the exception of the lungs.

Cardiomegaly (kar-dee-oh-MEG-ah-lee) is the abnormal enlargement of the heart that is frequently associated with heart failure when the heart enlarges in an effort to compensate for the loss of its pumping ability (cardi/o means heart, and -megaly means abnormal enlargement).

#### Carditis

Carditis (kar-DYE-tis) is an inflammation of the heart (card means heart, and -itis means inflammation). Note the spelling of carditis: In this term, the word root (combining form) card/o is used to avoid having a double i when it is joined with the suffix -itis.

- Endocarditis (en-doh-kar-DYE-tis) is an inflammation of the inner lining of the heart (endo- means within, card means heart, and -itis means inflammation).
  - Formed Elements of the Blood The for

tents of the blood include the leukocytes, and throm! Erythrocytes (ch. RITH roh sights), also know Focute by through the full mark sights), also known as red blood cells (RRC) are mature red blood cells produced by the red bane marrow (crythr/o means red, and cytes teams cells). The primary role of these cells is to ansport oxygen to the distance. This oxygen is trans-vited by the hemoglobin (hee-moh-GIOII-bin) an an containing pigment of the ervthroevtee. taining pigment of the erythrocytes.

Leukocytes (LOO-kob-sites), also known as white blo a return the blood cells involved in defending b (body against infective organisms and foreign stances (budy against infective organisms and foreign stances (budy or means while, and eyres means of the budy of the standard state of budy or the standard of the budy of the standard state of budy of the standard of the standard state of budy of the standard state of budy of the standard of the standard state of budy of the standard state of budy of the state of the state of budy of the state o instances (teux/o instants trint, and trint instance) ophils (NEW-troh-fills), which are formed in red

bone marrow and men migrate to insues nonsupno the body. Eosinophils destroy parasitic organisms at play a major role in allergic reactions. Lymphocytes (LIM-loh sights) are formed it Symposizes to to environmental and the sphere (Symphy's mean matrixe, Symph nodes, and the sphere (Symphy's mean hymph, and "system means cells). Lymphocytes identify foreign substances and source (Insection in System) is. rign substances and germs (bacteria or viruses) in e body and produce an them. Lymphocytes are discussed furth ibodies that spe nocytes (MON oh sights) are formed in red to fically

ough phagocytosis, neutrophils play a major role i

arrow, are the least common type of WBC. tone instrum, are use reaso common type or more Basophils are responsible for the symptoms of allergy

Ensinophils (ee-ah-SIN-ah-fills) are formed in red marrow and then migrate to tissues throughout

teria, viruses, and fungi. Phone

is by

#### FUNCTIONS OF THE CARDIOVASCULAR SYSTEM

The cardiovascul diovascularsystem consists) of the heart, and blood. The term cardiovascular nd blood vessels (c ul means blood vessels, and -ar me heart, va ing to).

- Blood is a fluid tissue that transports oxygen and
- strients to the other body tis Blood returns some waste products from th
- o the kidneys and carries carbon dioxide back to the
- od cells also play important : em, discussed in Chapter 6, em, discussed in Chapter 13

### STRUCTURES OF THE CARDIOVASCULAR SYSTEM

The major structures of the cardiovascular s heart, blood vessels, and blood

The Heart

The heart is a hollow It is a very effective pume that furnishes the pow

sac that encloses the heart (peri- means surrounding cardi means heart, and -um is a singular noun ending) nbranous means pertaining to layer of pliable tissue that co ning to m

- . The is the to ns a fibrous sac that surrounds and p heart
- the pericardium, which is the inner lay the pericardium, also forms the outer layer of the heart. When referred to as the outer layer of the it is known as the epicardium (see Figure 5.3). Pericardial fluid is found between these two lay where it acts as a lubricant to prevent friction we the heart beats. which is the in

#### The Walls of the Heart

The walls of the heart are made up of three layers: the epicardium, myocardium, and endocardium (Figure 5.3). The epicardium (ep-th-KAR-dee-um) is the extension of the heart and the inner layer of the perica

means upon, cardi means heart, and alar noun ending).

The myocardium (myo-h-KAR-dee-um), also know as myocardial muscle, is the middle and thickest the heart's three layers and consists of specialized beart, a

#### Bacterial endocarditis is an inflammation of the lining or valves of the heart caused by the presence of bacteria in the bloodstream. One cause of this condition is bleeding during dental surgery because it allows bacteria from the mouth to enter the bloodstream

THE CARDIOVASCULAR SYSTEM

139

- Myocarditis (my-oh-kar-DYE-tis) is an inflammation of the myocardium (my/o means muscle, card means heart, and -itis means inflammation). This uncommon condition can develop as a complication of a viral infection.
- Pericarditis (pehr-ih-kar-DYE-tis) is an inflammation of the pericardium that causes an accumulation of fluid within the pericardial sac (peri- means surrounding card means heart, and -itis means inflammation). This fluid restricts the beating of the heart and reduces the ability of the heart to pump blood throughout the body.

#### Diseases of the Myocardium

Th.

the in

bone

including bac

the process of destroying pathogs

 Basophils (BAY-soh-fills), which are form owing them.

Cardiomyopathy (kar-dee-oh-my-OP-pah-thee) is the term used to describe all diseases of the heart muscle (cardi/o means heart, my/o means muscle, and -pathy sease). means di

			CHAPTER
	LEARNING EXERCISES		5
ATCHING WORD PARTS 1			
ite the correct answer in the n	niddle column.		
Definition	Correct Answ	ver Po	ssible Answers
. aorta		an	gi/o
artery		ao	rt/o
plaque, fatty substance		ar	teri/o
relating to blood or lymph ve	ssels	at	her/o
slow	·		
ATCHING WORD PARTS 2			
		tr.	
160 CHAPTER 5	INC. F	XERCISE	
	TOUCH: CRITICAL THINKING EX MOY and usersions are designed to summaine existing as response. There are no signs or wrong assesses of any exponse. There are no signs or wrong assesses as	tion through class discussion or	wers
THE HUMAN	NOT and questions are designed to stimulate critical as response. There are no light or service acovers to architect a 42-year-fold settires, were recumming the fi- tar hard, and 42-year-fold settires, were recumming the fit has a setting of the setting of the setting of the gradients of the setting of th	these questions.	
The following	Work and quereloss are designed to simulate are response. There are no tight or wrong answers to archant, a 42-year-old sentences, was reasoning the fi- gin her dest again. Third time using the distribution and stability of and the eigenretise the haid left modelring hashand. Jinowy and steplassight: Mousie had pre- lamband. Jinowy and steplassight: Mousie had pre- lamband.	really hurt. She sat down to com-	ch. m
			30 30
time of owing	human growts are her deciser. Are set on a set of the reasonation of the set	and the pain moved up int	io both idiate
pour	its ky fingers around little h	heartburn. Server	and a state of the
Ano	der seure of pulie stehterend tis het foreren auronaute st of her jasse, Ransk throught, "probably hat at mitte st of her arm, it couldr't be my nearl, could til" my light arm, it couldr't be my heath, could til" her in the state of the state of the steht her effect. This is the state of the state of the state of the state of the her in the state of the state of the state of the her in the state of the st	menting else. Melonie's prom dr	her
side	s of her juan it couldn't be my	something welked in help!"	
-T	on't think about the pain. Cutching her con-	my God! Help.	-
	where strempted	whether be a camdidate for heart di	action of the second seco
		At Integrat the	
	<ul> <li>source of second or context</li> <li>What information in the way indicates that Rand</li> <li>Discuss why Randi thought this way not a beart</li> <li>What can Melonie do immediately to try to are</li> <li>What can Melonie do immediately to try to are</li> <li>Assuming that Randi is basing a beart analy is anotypicate to ensure or quickly.</li> </ul>	1 1 1 1 1 1 1 1 1 1 1 1 1 1 1 1 1 1 1	

# LEARNING EXERCISES

Each chapter includes 100 Learning Exercises in a variety of formats that require a one- or two-word written answer. Writing terms, rather than just circling a multiple choice option, reinforces learning and provides practice in writing and spelling these terms.

# THE HUMAN TOUCH: CRITICAL THINKING EXERCISE

A "real-life" mini-story and related critical thinking questions at the end of each chapter that involve patients and pathology helps you apply what you are learning to the real world. There are no right or wrong answers, just questions to get you started thinking about and using the new terms you have learned.

# How to Use

# STUDYWARE<sup>™</sup> TO ACCOMPANY *MEDICAL TERMINOLOGY* FOR HEALTH PROFESSIONS, SIXTH EDITION

# ■ MINIMUM SYSTEM REQUIREMENTS

- Operating system: Microsoft Windows 2000, Windows XP, Windows Vista
- Processor: Pentium PC 500 MHz or higher (750 Mhz recommended)
- Memory: 64 MB of RAM (128 MB recommended)
- Screen resolution: 800 × 600 pixels
- Color depth: 16-bit color (thousands of colors)
- Macromedia Flash Player 9. The Macromedia Flash Player is free, and can be downloaded from http://www.adobe.com/products/flashplayer/

# INSTALLATION INSTRUCTIONS

- Insert disc into CD-ROM drive. The StudyWare<sup>™</sup> installation program should start automatically. If it does not, go to step 2.
- 2. From My Computer, double-click the icon for the CD drive.
- 3. Double-click the *setup.exe* file to start the program.

# TECHNICAL SUPPORT

Telephone: 1-800-648-7450; Monday-Friday 8:30 A.M.-5:30 P.M. Eastern Time

E-mail: delmar.help@cengage.com

 $\mathsf{StudyWARE}^{\mathsf{TM}}$  is a trademark used herein under license.

Microsoft<sup>®</sup> and Windows<sup>®</sup> are registered trademarks of the Microsoft Corporation.

Pentium<sup>®</sup> is a registered trademark of the Intel Corporation.

# GETTING STARTED

The StudyWARE<sup>™</sup> software helps you learn terms and concepts in *Medical Terminology to Health Professions*, Sixth Edition. As you study each chapter in the text, be sure to explore the activities in the corresponding chapter in the software. Use StudyWARE<sup>™</sup> as your own private tutor to help you learn the material in your text.

Getting started is easy. Install the software by inserting the CD-ROM into your computer's CD-ROM drive and following the on-screen instructions.

When you open the software, enter your first and last name so the software can store your quiz results. Then choose a chapter from the menu to take a quiz or explore one of the activities.

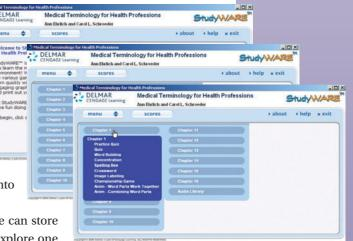



# MENUS

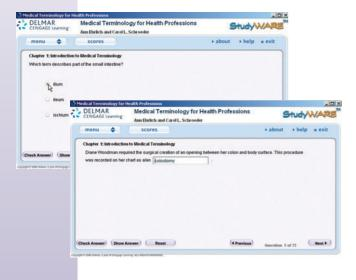

Activities. Activities include image labeling, spelling bee, concentration, crossword puzzles, and Championship game. Have fun while increasing your knowledge!

You can access the menus from wherever you are in the program. The menus include Quizzes, Scores, Activities, and Audio Library.

**Quizzes.** Quizzes include Multiple Choice, True/False, Fill-in, and Word-Building questions. You can take the quizzes in both practice mode and quiz mode. Use practice mode to improve your mastery of the material. You have multiple tries to get the answers correct. Instant feedback tells you whether you're right or wrong and helps you learn quickly by explaining why an answer was correct or incorrect. Use quiz mode when you are ready to test yourself and keep a record of your scores. In quiz mode, you have one try to get the answers right, but you can take each quiz as many times as you want.

**Scores.** You can view your last scores for each quiz and print your results to hand in to your instructor.

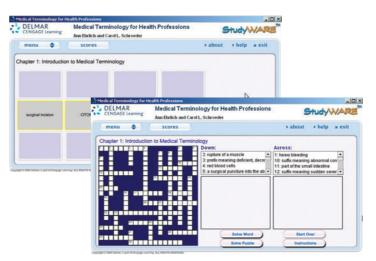



**Audio Library.** The StudyWARE<sup>™</sup> Audio Library is a reference that includes audio pronunciations and definitions for over 950 medical terms! Use the audio library to practice pronunciation and review definitions for medical terms. You can browse terms by chapter or search by key word. Listen to pronunciations of the terms you select, or listen to an entire list of terms.

# Introduction to Medical Terminology

# Overview of Introduction to Medical Terminology

Primary Medical Terms	Primary terms are a new feature in this edition to enable you to prioritize terms in your study of medical terminology.	
Word Parts Are the Key	Introduction to word parts and how they create complex medical terms.	
Word Roots	The word parts that usually, but not always, indicate the part of the body involved. When a vowel, usually the letter "o," is added to the end of a word root, this is now referred to as a "combining form."	
Suffixes	The word part attached at the end of a word that usually, but not always, indicates the procedure, condition, disorder, or disease.	
Prefixes	The word part attached at the beginning of a word that usually, but not always, indicates location, time, number, or status.	
Determining Meanings on the Basis of Word Parts	Knowledge of word parts helps to decipher medical terms.	
Medical Dictionary Use	Guidelines to make the use of a medical dictionary easier.	
Pronunciation	Using the easy-to-use "sounds-like" pronunciation system.	
Spelling Is Always Important	A one-letter spelling error can change the entire meaning of a term.	
Using Abbreviations	Caution is always important when using abbreviations.	
Singular and Plural Endings	Unusual singular and plural endings used in medical terms.	
<b>Basic Medical Terms</b>	Terms used to describe disease conditions.	
Look-Alike Sound-Alike Terms and Word Parts	Clarification of confusing terms that look or sound alike.	

# VOCABULARY RELATED TO THE INTRODUCTION TO MEDICAL TERMINOLOGY

This list contains essential word parts and medical terms for this chapter. These terms are pronounced on the student StudyWARE<sup>™</sup>CD-ROM and Audio CDs that are available for use with this text. These and the other important **primary terms** are shown in boldface throughout the chapter. *Secondary terms*, which appear in *orange* italics, clarify the meaning of primary terms.

### Word Parts

- -algia
- dys-
- -ectomy
- hyper-
- hypo-
- -itis-osis
- -ostomy
- -otomy
- -rrhage
- -rrhaphy
- -rrhea
- -rrhexis
- -sclerosis

#### **Medical Terms**

- **abdominocentesis** (ab-**dom**-ih-noh-sen-**TEE**-sis)
- acronym (ACK-roh-nim)
- acute
- angiography (an-jee-OG-rah-fee)
- **appendectomy** (ap-en-**DECK**-toh-mee)
- arteriosclerosis (ar-tee-ree-oh-skleh-ROH-sis)
- **arthralgia** (ar-**THRAL**-jee-ah)
- **colostomy** (koh-**LAHS**-toh-mee)
- **cyanosis** (sigh-ah-NOH-sis)
- dermatologist (der-mah-TOL-oh-jist)
- diagnosis (dye-ag-NOH-sis)
- diarrhea (dye-ah-REE-ah)
- edema (eh-DEE-mah)
- endarterial (end-ar-TEE-ree-al)
- eponym (EP-oh-nim)
- erythrocyte (eh-RITH-roh-sight)
- **fissure** (FISH-ur)

- **fistula** (FIS-tyou-lah)
- **gastralgia** (gas-**TRAL**-jee-ah)
- **gastritis** (gas-**TRY**-tis)
- **gastroenteritis** (gas-troh-en-ter-EYE-tis)
- **gastrosis** (gas-**TROH**-sis)
- hemorrhage (HEM-or-idj)
- hepatomegaly (hep-ah-toh-MEG-ah-lee)
- **hypertension** (high-per-TEN-shun)
- hypotension (high-poh-TEN-shun)
- infection (in-FECK-shun)
- inflammation (in-flah-MAY-shun)
- interstitial (in-ter-STISH-al)
- intramuscular (in-trah-MUS-kyou-lar)
- laceration (lass-er-AY-shun)
- lesion (LEE-zhun)
- **mycosis** (my-KOH-sis)
- **myelopathy** (my-eh-**LOP**-ah-thee)
- **myopathy** (my-**OP**-ah-thee)
- **myorrhexis** (**my**-oh-**RECK**-sis)
- natal (NAY-tal)
- neonatology (nee-oh-nay-TOL-oh-jee)
- **neuritis** (new-**RYE**-tis)
- otorhinolaryngology (oh-toh-rye-noh-lar-in-GOLoh-jee)
- **palpation** (pal-**PAY**-shun)
- **palpitation** (pal-pih-TAY-shun)
- **pathology** (pah-**THOL**-oh-jee)
- **phalanges** (fah-LAN-jeez)
- **poliomyelitis** (poh-lee-oh-my-eh-LYE-tis)
- **prognosis** (prog-**NOH**-sis)
- **prostate** (**PROS**-tayt)
- **pyoderma (pye-**oh-**DER**-mah)
- **pyrosis** (pye-**ROH**-sis)
- remission
- sign
- **supination** (soo-pih-NAY-shun)
- **suppuration** (sup-you-RAY-shun)
- supracostal (sue-prah-KOS-tal)
- **symptom** (SIMP-tum)
- **syndrome** (SIN-drohm)
- **tonsillitis** (ton-sih-LYE-tis)
- Trauma (TRAW-mah)
- **triage** (tree-AHZH)
- viral (VYE-ral)

3

# 

On completion of this chapter, you should be able to:

- 1. Identify the roles of the four types of word parts used in forming medical terms.
- 2. Using your knowledge of word parts, analyze unfamiliar medical terms.
- 3. Describe the steps in locating a term in a medical dictionary.
- 4. Define the commonly used prefixes, word roots, combining forms, and suffixes introduced in this chapter.
- 5. Pronounce medical terms correctly using the "sounds-like" system.
- 6. Recognize the importance of always spelling medical terms correctly.
- 7. State why caution is important when using abbreviations.
- 8. Recognize, define, spell, and pronounce the medical terms in this chapter.

# PRIMARY MEDICAL TERMS

In this book, you will be introduced to many medical terms; however, mastering them will be easier than you anticipate because this book has this new feature to make learning easier:

- Primary terms appear in boldface. Learning these terms should be your highest priority as only primary terms are used as correct answers in the Learning Exercises and tests.
- Secondary terms appear in orange italics. Some of these terms are the "also known as" names for conditions or procedures. Other secondary terms clarify words used in the definitions of primary terms.

# WORD PARTS ARE THE KEY

Learning medical terminology is much easier once you understand how word parts work together to form medical terms. This book includes many aids to help you continue reinforcing your word building skills.

- The types of word parts and the rules for their use are explained in this chapter. Learn these rules and follow them.
- When a term is made up of recognizable word parts, these word parts and their meanings are included with the definition of that term. These word parts appear in magenta.
- The Learning Exercises for each chapter include a "Challenge Word Building" section to help develop your skills in working with word parts.

After Chapter 2, there is a Word Part Review. This section provides additional word part practice and enables you to evaluate your progress toward mastering the meaning of these word parts.

# The Four Types of Word Parts

Four types of word parts may be used to create medical terms. Guidelines for their use are shown in Table 1.1.

- A word root contains the basic meaning of the term. This word part usually, *but not always*, indicates the involved body part. For example, the word root meaning stomach is gastr.
- A combining form is a word root with a vowel at the end so that a suffix beginning with a consonant can be added. When a combining form appears alone, it is shown with a slash (/) between the word root and the combining vowel. For example, the combining form meaning stomach is gastr/o.

#### **TABLE 1.1**

#### WORD PART GUIDELINES

- **1.** A word root cannot stand alone. A suffix must be added to complete the term.
- **2.** The rules for creating a combining form by adding a vowel apply when a suffix beginning with a consonant is added to a word root. These rules are explained in Table 1.3.
- **3.** When a prefix is necessary, it is always placed at the beginning of the word.

- A suffix usually, *but not always*, indicates the procedure, condition, disorder, or disease. A suffix *always* comes at the end of a word.
- A prefix usually, but not always, indicates location, time, number, or status. A prefix always comes at the beginning of a word.

# WORD ROOTS

Word roots act as the foundation of most medical terms. They usually, *but not always*, describe the part of the body that is involved (Figure 1.1). As shown in Table 1.2, some word roots indicate color.

## **Combining Form Vowels**

A combining form vowel is added to the end of a word root under certain conditions to make the resulting medical term easier to pronounce. The rules for the use of combining form vowels are explained in Table 1.3.

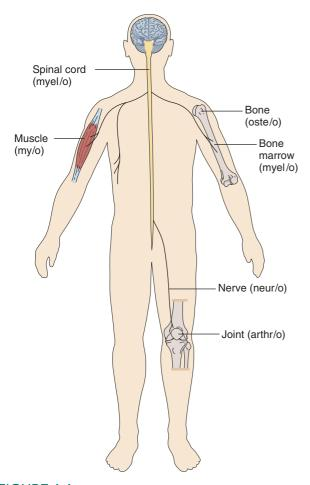

FIGURE 1.1 Word roots, shown here as combining forms, usually indicate the involved body part.

- The letter "o" is the most commonly used combining vowel.
- When a word root is shown alone as a combining form, it includes a slash (/) and the combining vowel.

# **SUFFIXES**

A suffix is a word part that is added to the end of a word to complete that term. In medical terminology, suffixes usually, *but not always*, indicate a procedure, condition, disorder, or disease. For example, **tonsill/o** means tonsils. The suffix that is added completes the term and tells what is happening to the tonsils (Figure 1.2).

- Tonsillitis (ton-sih-LYE-tis) is an inflammation of the tonsils (tonsill means tonsils, and -itis means inflammation).
- A tonsillectomy (ton-sih-LECK-toh-mee) is the surgical removal of the tonsils (tonsill means tonsils, and -ectomy means surgical removal).

# **Suffixes as Noun Endings**

A *noun* is a word that is the name of a person, place, or thing. In medical terminology, some suffixes change the word root into a noun. For example, the **cranium** (**KRAY**-nee-um) is the portion of the skull that encloses the brain (**crani** means skull, and **-um** is a noun ending). Other suffixes complete the term by changing the word root into a noun. Suffixes that are commonly used as "Noun Endings" are listed in a table at the beginning of Appendix A.

# Suffixes Meaning "Pertaining To"

An *adjective* is a word that defines or describes a thing. In medical terminology, many suffixes meaning "pertaining to" change the word root into an adjective. For example, the term **cardiac** is an adjective that means pertaining to the heart (**cardi** means heart, and **-ac** means pertaining to). Commonly used suffixes meaning "pertaining to" are listed in a table at the beginning of Appendix A.

# **Suffixes Meaning Abnormal Condition**

In medical terminology, many suffixes, such as **-osis**, mean "abnormal condition or disease." For example, **gastrosis** (gas-**TROH**-sis) means any disease of the stomach (**gastr** means stomach, and **-osis** means abnormal condition or disease). These suffixes are also listed in a table at the beginning of Appendix A.

#### **TABLE 1.2**

WORD ROOTS/COMBINING FORMS INDICATING COLOR

cyan/o means blue	<b>Cyanosis</b> ( <b>sigh</b> -ah- <b>NOH</b> -sis) is blue discoloration of the skin caused by a lack of adequate oxygen in the blood ( <b>cyan</b> means blue, and <b>-osis</b> means abnormal condition or disease).
erythr/o means red	An <b>erythrocyte</b> (eh- <b>RITH</b> -roh-sight) is a mature red blood cell ( <b>erythr/o</b> means red, and <b>-cyte</b> means cell).
leuk/o means white	A <b>leukocyte</b> ( <b>LOO</b> -koh-sight) is a white blood cell ( <b>leuk/o</b> means white, and <b>-cyte</b> means cell).
<b>melan/o</b> means black	<b>Melanosis</b> ( <b>mel</b> -ah- <b>NOH</b> -sis) is any condition of unusual deposits of black pigment in body tissues or organs ( <b>melan</b> means black, and <b>-osis</b> means abnormal condition or disease).
poli/o means gray	<b>Poliomyelitis</b> ( <b>poh</b> -lee-oh- <b>my</b> -eh- <b>LYE</b> -tis) is a viral infection of the gray matter of the spinal cord ( <b>poli/o</b> means gray, <b>myel</b> means spinal cord, and <b>-itis</b> means inflammation).

#### **TABLE 1.3**

RULES FOR USING COMBINING FORM VOWELS

1. A combining vowel is used when the suffix begins with a consonant.

For example, when **neur/o** (nerve) is joined with the suffix **-plasty** (surgical repair), the combining vowel "o" *is used* because **-plasty** begins with a consonant.

**Neuroplasty** (**NEW**-roh-**plas**-tee) is the surgical repair of a nerve (**neur/o** means nerve, and **-plasty** means surgical repair).

2. A combining vowel is not used when the suffix begins with a vowel (a, e, i, o, u).

For example, when **neur/o** (nerve) is joined with the suffix **-itis** (inflammation), no combining vowel is used because **-itis** begins with a vowel.

**Neuritis** (new-**RYE**-tis) is inflammation of a nerve or nerves (**neur** means nerve, and **-itis** means inflammation).

3. A combining vowel is used when two or more word roots are joined.

For example, gastroenteritis combines two word roots with a suffix. When **gastr/o** (stomach) is joined with **enter/o** (small intestine), the combining vowel *is used* with **gastr/o**. A combining vowel *is not used* with **enter/o** because it is joining the suffix **-itis**, which begins with a vowel.

**Gastroenteritis** (gas-troh-en-ter-EYE-tis) is an inflammation of the stomach and small intestine (gastr/o means stomach, enter means small intestine, and -itis means inflammation).

# **Suffixes Related to Pathology**

**Pathology** (pah-**THOL**-oh-jee) is the study of all aspects of diseases (**path** means disease, and **-ology** means study of). Suffixes related to pathology describe specific disease conditions.

 -algia means pain and suffering. Gastralgia (gas-TRALjee-ah), also known as *stomach ache*, means pain in the stomach (**gastr** means stomach, and **-algia** means pain).

-dynia also means pain. Gastrodynia (gas-troh-DIN-ee-ah) also means pain in the stomach (gastr/o means stomach, and -dynia means pain). Although -dynia has the same meaning as -algia, it is not used as commonly.

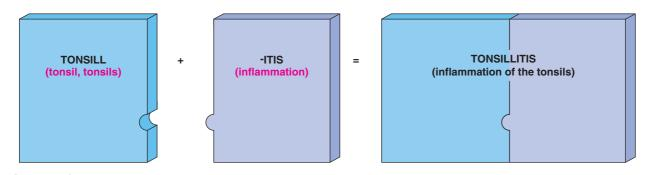

FIGURE 1.2 The term tonsillitis is created by adding the suffix -itis to the word root tonsill.

- -itis means inflammation. Gastritis (gas-TRY-tis) is an inflammation of the stomach (gastr means stomach, and -itis means inflammation).
- -malacia means abnormal softening. Arteriomalacia (ar-tee-ree-oh-mah-LAY-shee-ah) is the abnormal softening of the walls of an artery or arteries (arteri/o means artery, and -malacia means abnormal softening). Notice that -malacia is the opposite of -sclerosis.
- -megaly means enlargement. Hepatomegaly (hep-ahtoh-MEG-ah-lee) is abnormal enlargement of the liver (hepat/o means liver, and -megaly means enlargement).
- -necrosis means tissue death. Arterionecrosis (ar-teeree-oh-neh-KROH-sis) is the tissue death of an artery or arteries (arteri/o means artery, and -necrosis means tissue death).
- -sclerosis means abnormal hardening. Arteriosclerosis (ar-tee-ree-oh-skleh-ROH-sis) is the abnormal hardening of the walls of an artery or arteries (arteri/o means artery, and -sclerosis means abnormal hardening). Notice that -sclerosis is the opposite of -malacia.
- -stenosis means abnormal narrowing. Arteriostenosis (ar-tee-ree-oh-steh-NOH-sis) is the abnormal narrowing of an artery or arteries (arteri/o means artery, and -stenosis means abnormal narrowing.)

# **Suffixes Related to Procedures**

Some suffixes identify the procedure that is performed on the body part identified by the word root.

- -centesis is a surgical puncture to remove fluid for diagnostic purposes or to remove excess fluid.
   Abdominocentesis (ab-dom-ih-noh-sen-TEE-sis) is the surgical puncture of the abdominal cavity to remove fluid (abdomin/o means abdomen, and -centesis means a surgical puncture to remove fluid).
- -graphy means the process of producing a picture or record. Angiography (an-jee-OG-rah-fee) is the process

of producing a radiographic (x-ray) study of the blood vessels after the injection of a contrast medium to make these blood vessels visible (**angi/o** means blood vessel, and **-graphy** means the process of recording).

- -gram means a picture or record. An angiogram

   (AN-jee-oh-gram) is the film produced by angiography
   (angi/o means blood vessel, and -gram means a picture or record).
- -plasty means surgical repair. Myoplasty (MY-oh-plastee) is the surgical repair of a muscle (myo means muscle, and -plasty means surgical repair).
- -scopy means visual examination. Arthroscopy (ar-THROS-koh-pee) is the visual examination of the internal structure of a joint (arthr/o means joint, and -scopy means visual examination).

### The "Double R" Suffixes

Suffixes beginning with two "Rs," which are often referred to as the "double RRs," can be particularly confusing. They are grouped together here to help you understand the word parts and to remember the differences.

- -rrhage and -rrhagia mean bleeding; however, they are most often used to describe sudden, severe bleeding. A hemorrhage (HEM-or-idj) is the loss of a large amount of blood in a short time (hem/o means blood, and -rrhage means bursting forth of blood).
- -rrhaphy means surgical suturing to close a wound and includes the use of sutures, staples, or surgical glue.
   Myorrhaphy (my-OR-ah-fee) is the surgical suturing of a muscle wound (my/o means muscle, and -rrhaphy means surgical suturing).
- -rrhea means flow or discharge and refers to the flow of most body fluids. Diarrhea (dye-ah-REE-ah) is the frequent flow of loose or watery stools (dia- means through, and -rrhea means flow or discharge).

7

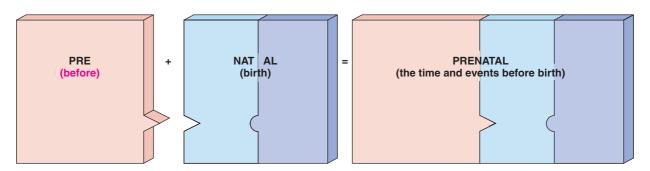

FIGURE 1.3 The term prenatal is created by joining the suffix -al to the word root nat and then adding the prefix pre-.

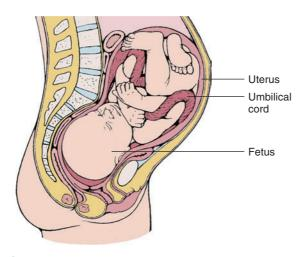

FIGURE 1.4 Shown here, as a diagram, is the *prenatal* development of a fetus (baby).

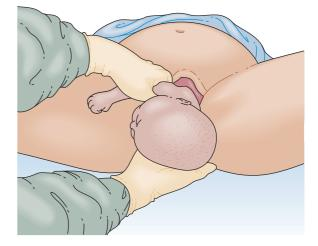

FIGURE 1.5 Shown here is a *perinatal* event of the baby's head emerging during a normal birth.

 -rrhexis means rupture. Myorrhexis (my-oh-RECKsis) is the rupture of a muscle (my/o means muscle, and -rrhexis means rupture).

#### PREFIXES

A prefix is added to the beginning of a word to influence the meaning of that term. Prefixes usually, *but not always*, indicate location, time, or number. The term **natal** (**NAY**-tal) means pertaining to birth (**nat** means birth, and **-al** means pertaining to). The following examples show how prefixes change the meaning of this term (Figures 1.3–1.6).

- Prenatal (pre-NAY-tal) means the time and events before birth (pre- means before, nat means birth, and -al means pertaining to).
- Perinatal (pehr-ih-NAY-tal) refers to the time and events surrounding birth (peri- means surrounding, nat means birth, and -al means pertaining



**FIGURE 1.6** A joyful *postnatal* event as the new parents bond with their new baby.

to). This is the time just before, during, and just after birth.

Postnatal (pohst-NAY-tal) refers to the time and events after birth (post- means after, nat means birth, and -al means pertaining to).

# **Contrasting and Confusing Prefixes**

Some prefixes are confusing because they are similar in spelling, but opposite in meaning. The more common prefixes of this type are summarized in Table 1.4.

### DETERMINING MEANINGS ON THE BASIS OF WORD PARTS

Knowing the meaning of the word parts often makes it possible to figure out the definition of an unfamiliar medical term.

# **Taking Terms Apart**

To determine a word's meaning by looking at the component pieces, you must first separate it into word parts.

- Always start at the end of the word, with the suffix, and work toward the beginning.
- As you separate the word parts, identify the meaning of each. Identifying the meaning of each part should give you a definition of the term.

- Because some word parts have more than one meaning, it also is necessary to determine the context in which the term is being used. As used here, *context* means to determine which body system this term is referring to.
- If you have any doubt, use your medical dictionary to double-check your definition.
- Be aware that not all medical terms are made up of word parts.

#### An Example

Look at the term **otorhinolaryngology** (**oh**-toh-**rye**-noh**lar**-in-**GOL**-oh-jee) as shown in Figure 1.7. It is made up of two combining forms, a word root, and a suffix. This is how it looks when the word parts have been separated by working from the end to the beginning.

- The suffix -ology means the study of.
- The word root laryng means larynx and throat. The combining vowel *is not used* here because the word root is joining a suffix that begins with a vowel.
- The combining form rhin/o means nose. The combining vowel *is used* here because the word root rhin is joining another word root.

#### **TABLE 1.4**

**CONTRASTING PREFIXES** 

ab- means away from.

**Abnormal** means not normal or away from normal.

dys- means bad, difficult, or painful.

**Dysfunctional** means an organ or body part that is not working properly.

hyper- means excessive or increased.

**Hypertension** (high-per-**TEN**-shun) is higher than normal blood pressure.

inter- means between or among.

**Interstitial** (in-ter-**STISH**-al) means between, but not within, the parts of a tissue.

sub- means under, less, or below.

**Subcostal** (sub-**KOS**-tal) means below a rib or ribs.

**ad-** means toward or in the direction of.

**Addiction** means drawn toward or a strong dependence on a drug or substance.

eu- means good, normal, well, or easy.

**Euthyroid** (you-**THIGH**-roid) means a normally functioning thyroid gland.

hypo- means deficient or decreased.

**Hypotension** (high-poh-**TEN**-shun) is lower than normal blood pressure.

intra- means within or inside.

**Intramuscular** (in-trah-**MUS**-kyou-lar) means within the muscle.

super-, supra- mean above or excessive.

**Supracostal** (sue-prah-KOS-tal) means above or outside the ribs.

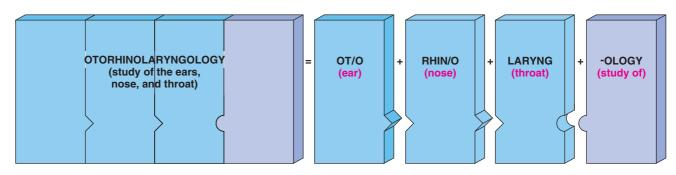

FIGURE 1.7 To determine the meaning of a medical term, the word parts are separated beginning at the end of the word and working toward the front.

- The combining form ot/o means ear. The combining vowel *is used* here because the word root ot is joining another word root.
- Together they form otorhinolaryngology, which is the study of the ears, nose, and throat (ot/o means ear, rhin/o means nose, laryng means throat, and -ology means study of). Note: Laryng/o also means larynx and this is discussed in Chapter 7.
- Because this is such a long name, this specialty is frequently referred to as *ENT* (ears, nose, and throat). A shortened version of this term is **otolaryngology** (**oh**-toh-**lar**-in-**GOL**-oh-jee), which is the study of the ears and larynx or throat (**ot**/**o** means ears, **larynx** means larynx, and **-ology** means study of).

### **Guessing at Meanings**

When you are able to guess at the meaning of a term on the basis of word parts that it is made up of, you must always double-check for accuracy because some terms have more than one meaning. For example, look at the term **lithotomy** (lih-**THOT**-oh-mee):

- On the basis of word parts, a lithotomy is a surgical incision for the removal of a stone (lith means stone, and -otomy means a surgical incision). This meaning is discussed further in Chapter 9.
- However, lithotomy is also the name of an examination position in which the patient is lying on the back with the feet and legs raised and supported in stirrups. The term is used to describe this position because in the early days, this was the preferred position for lithotomy surgery. This term is discussed further in Chapter 15.
- This type of possible confusion is one of the many reasons why a medical dictionary is an important medical terminology tool.

### **MEDICAL DICTIONARY USE**

Learning to use a medical dictionary and other resources to find the definition of a term is an important part of mastering the correct use of medical terms. The following tips for dictionary use apply whether you are working with a traditional book-form dictionary or with electronic dictionary software on your computer.

### If You Know How to Spell the Word

When starting to work with an unfamiliar print dictionary, spend a few minutes reviewing its user guide, table of contents, and appendices. The time you spend reviewing now will be saved later when you are looking up unfamiliar terms.

- On the basis of the first letter of the word, start in the appropriate section of the dictionary. Look at the top of the page for clues. The top left word is the first term on the page. The top right word is the last term on that page.
- Next, look alphabetically for words that start with the first and second letters of the word you are researching. Continue looking through each letter until you find the term you are looking for.
- When you think you have found it, check the spelling very carefully, letter by letter, working from left to right.
   Terms with similar spellings have very different meanings.
- When you find the term, carefully check *all* of the definitions.

# If You Do Not Know How to Spell the Word

Listen carefully to the term and write it down. If you cannot find the word on the basis of your spelling, start looking for alternative spellings based on the beginning sound as shown in Table 1.5. Note: All of these examples are in this text. However, you could practice looking them up in the dictionary!

#### **TABLE 1.5**

GUIDELINES TO LOOKING UP THE SPELLING OF UNFAMILIAR TERMS

If it sounds like	It may begin with	Example
F	F	flatus (FLAY-tus) [see Chapter 8]
	РН	phlegm (FLEM) [see Chapter 7]
J	G	gingivitis (jin-jih-VYE-tis) [see Chapter 8]
	J	jaundice (JAWN-dis) [see Chapter 8]
К	С	crepitus (KREP-ih-tus) [see Chapter 3]
	СН	cholera (KOL-er-ah) [see Chapter 8]
	К	kyphosis (kye-FOH-sis) [see Chapter 3]
	QU	quadriplegia (kwad-rih-PLEE-jee-ah) [see Chapter 4]
S	С	cytology (sigh-TOL-oh-jee) [see Chapter 2]
	PS	psychologist (sigh-KOL-oh-jist) [see Chapter 10]
	S	serum (SEER-um) [see Chapter 5]
Z	Х	xeroderma (zee-roh-DER-mah) [see Chapter 12]
	Z	zygote (ZYE-goht) [see Chapter 14]

#### Look Under Categories

Most print dictionaries use categories such as *Diseases* and *Syndromes* to group disorders with these terms in their titles. For example:

- Venereal disease would be found under Disease, venereal. These sexually transmitted diseases are discussed further in Chapter 14.
- *Fetal alcohol syndrome* would be found under *Syndrome, fetal alcohol.* This condition is discussed further in Chapter 2.
- When you come across a term such as one of these and cannot find it listed by the first word, the next step is to look under the appropriate category.

#### **Multiple Word Terms**

When you are looking for a term that includes more than one word, begin your search with the last term. If you do not find it there, move forward to the next word.

• For example, *congestive heart failure* is sometimes listed under *heart failure, congestive*. This term is discussed in Chapter 5.

# Searching for Definitions on the Internet

Internet search engines are valuable resources in finding definitions and details about medical conditions and terms; however, it is important that you rely on a site, such as the National Institutes of Health (NIH) web site (www.nih.gov), which is known to be a reputable information source. For better results, an Internet search should include visits to at least two different sites. If there is a major difference in the definitions here, go on to a third site.

#### PRONUNCIATION

A medical term is easier to understand, and remember, when you know how to pronounce it properly. To help you master the pronunciation of new terms, a commonly accepted pronunciation of that word appears (in parentheses) next to the term. Audio for the terms on the vocabulary list is available on the student StudyWARE<sup>TM</sup> CD-ROM.

The "sounds-like" pronunciation system is used in this textbook. Here the word is respelled using normal English

letters to create sounds that are familiar. To pronounce a new word, just say it as it is spelled in the parentheses.

- The part of the word that receives the primary (most) emphasis when you say it is shown in uppercase boldface letters. For example, edema (eh-DEE-mah) describes swelling caused by excess fluid in the body tissues.
- A part of the word that receives secondary (less) emphasis when you say it is shown in boldface lowercase letters. For example, **appendicitis** (ah-**pen**dih-**SIGH**-tis) means an inflammation of the appendix (**appendic** means appendix, and -**itis** means inflammation).

## **A Word of Caution**

Frequently, there is more than one correct way to pronounce a medical term.

- The pronunciation of many medical terms is based on their Greek, Latin, or other foreign origin. However, there is a trend toward pronouncing terms as they would sound in English.
- The result is more than one "correct" pronunciation for a term. The text shows the most commonly accepted pronunciation.
- If your instructor prefers an alternative pronunciation, follow the instructions you are given.

#### SPELLING IS ALWAYS IMPORTANT

Accuracy in spelling medical terms is extremely important!

- Changing just one or two letters can completely change the meaning of a word—and this difference literally could be a matter of life or death for the patient.
- The section "Look-Alike Sound-Alike Terms and Word Parts" later in this chapter will help you become aware of some terms and word parts that are frequently confused.
- The spelling shown in this text is commonly accepted in the United States (US). You may encounter alternative spellings used in England, Australia, and Canada.

#### **USING ABBREVIATIONS**

Abbreviations are frequently used as a shorthand way to record long and complex medical terms; Appendix B contains an alphabetized list of many of the more commonly used medical abbreviations.

- Abbreviations can also lead to confusion and errors! Therefore, it is important that you be very careful when using or interpreting an abbreviation.
- For example, the abbreviation *BE* means both "below elbow" (as in amputation) and "barium enema." Just imagine what a difference a mix-up here would make for the patient!
- Most clinical agencies have policies for accepted abbreviations. It is important to follow this list for the facility where you are working.
- If there is any question in your mind about which abbreviation to use, always follow this rule: *When in doubt, spell it out.*

#### SINGULAR AND PLURAL ENDINGS

Many medical terms have Greek or Latin origins. As a result of these different origins, there are unusual rules for changing a singular word into a plural form. In addition, English endings have been adopted for some commonly used terms.

- Table 1.6 provides guidelines to help you better understand how these plurals are formed.
- Also, throughout the text, when a term with an unusual singular or plural form is introduced, both forms are included. For example, the **phalanges** (fah-LAN-jeez) are the bones of the fingers and toes (singular, *phalanx*) (Figure 1.8).

# BASIC MEDICAL TERMS TO DESCRIBE DISEASES

Some of the basic medical terms used to describe diseases and disease conditions are shown in Table 1.7.

#### LOOK-ALIKE SOUND-ALIKE TERMS AND WORD PARTS

This section highlights some frequently used terms and word parts that are confusing because they look and sound alike. However, the meanings are very different, and it is important that you pay close attention to these terms and word parts as you encounter them in the text.

#### arteri/o, ather/o, and arthr/o

arteri/o means artery. Endarterial (end-ar-TEE-ree-al) means pertaining to the interior or lining of an artery (end- means within, arteri means artery, and -al means pertaining to). See Chapter 5.

#### **TABLE 1.6**

#### GUIDELINES TO UNUSUAL PLURAL FORMS

Guideline	Singular	Plural
If the singular term ends in the suffix <b>-a</b> , the plural is usually formed by changing the ending to <b>-ae</b> .	bursa vertebra	bursae vertebrae
If the singular term ends in the suffix <b>-ex</b> or <b>-ix</b> , the plural is usually formed by changing these endings to <b>-ices</b> .	appendix index	appendices indices
If the singular term ends in the suffix <b>-is</b> , the plural is usually formed by changing the ending to <b>-es</b> .	diagnosis metastasis	diagnoses metastases
If the singular term ends in the suffix <b>-itis</b> , the plural is usually formed by changing the <b>-is</b> ending to <b>-ides</b> .	arthritis meningitis	arthritides meningitides
If the singular term ends in the suffix <b>-nx</b> , the plural is usually formed by the <b>-x</b> ending to <b>-ges</b> .	phalanx meninx	phalanges meninges
If the singular term ends in the suffix <b>-on</b> , the plural is usually formed by changing the ending to <b>-a</b> .	criterion ganglion	criteria ganglia
If the singular term ends in the suffix <b>-um</b> , the plural usually is formed by changing the ending to <b>-a</b> .	diverticulum ovum	diverticula ova
If the singular term ends in the suffix <b>-us</b> , the plural is usually formed by changing the ending to <b>-i</b> .	alveolus malleolus	alveoli malleoli

- ather/o means plaque or fatty substance. An atheroma (ath-er-OH-mah) is a fatty deposit within the wall of an artery (ather means fatty substance, and -oma means tumor). See Chapter 5.
- arthr/o means joint. Arthralgia (ar-THRAL-jee-ah) means pain in a joint or joints (arthr means joint, and -algia means pain). See Chapter 3.

## -ectomy, -ostomy and -otomy

- -ectomy means surgical removal. An appendectomy (ap-en-DECK-toh-mee) is the surgical removal of the appendix (append means appendix, and -ectomy means surgical removal). See Chapter 8.
- -ostomy means the surgical creation of an artificial opening to the body surface. A colostomy (koh-LAHS-toh-mee) is the surgical creation of an artificial excretory opening between the colon and the body surface (col means colon, and -ostomy means the creation of an artificial opening). See Chapter 8.

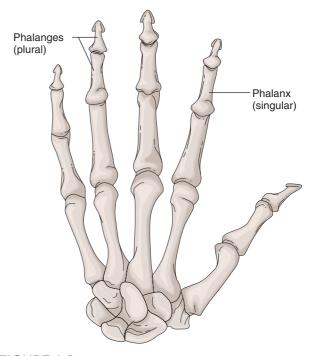

**FIGURE 1.8** Singular and plural endings. A phalanx is one finger or toe bone. Phalanges are more than one finger or toe bones.

#### **TABLE 1.7**

BASIC MEDICAL TERMS TO DESCRIBE DISEASE CONDITIONS

A <b>sign</b> is objective evidence of disease such as a fever. <i>Objective</i> means the sign can be evaluated or mea- sured by the patient or others.	A <b>symptom</b> ( <b>SIMP</b> -tum) is subjective evidence of a disease, such as pain or a headache. <i>Subjective</i> means that it can be evaluated or measured only by the patient.	A <b>syndrome</b> ( <b>SIN</b> -drohm) is a set of the signs and symptoms that occur together as part of a specific disease process.
A <b>diagnosis</b> ( <b>dye</b> -ag- <b>NOH</b> -sis) is the identification of a dis- ease (plural, <i>diagnoses</i> ).To <i>diagnose</i> is the process of reaching a diagnosis.	A <b>differential diagnosis</b> , which is also known as to <i>rule out</i> (R/O) is an attempt to determine which one of several dis- eases can be producing the signs and symptoms that are present.	A <b>prognosis</b> (prog- <b>NOH</b> -sis) is a prediction of the probable course and outcome of a disorder (plural, <i>prognoses</i> ).
An <b>acute</b> condition has a rapid onset, a severe course, and a relatively short duration.	A <b>chronic</b> condition is of long duration. Although such diseases can be controlled, they are rarely cured.	A <b>remission</b> is the temporary, partial, or complete disappearance of the symptoms of a disease without having achieved a cure.
A <b>disease</b> is a condition in which one or more body parts are not functioning normally. Some diseases are named for their signs and symptoms. For example, <i>chronic fatigue syndrome</i> is a persistent overwhelming fa- tigue of unknown origin (see	An <b>eponym</b> ( <b>EP</b> -oh-nim) is a disease, structure, operation, or procedure named for the person who discovered or de- scribed it first. For example, <i>Alzheimer's</i> <i>disease</i> is named for German neurologist Alois Alzheimer (see Chapter 10).	An <b>acronym</b> ( <b>ACK</b> -roh-nim) is a word formed from the initial letter of the major parts of a compound term. For example, the acronym <b>laser</b> stands for light <b>a</b> mplification by <b>s</b> timulated <b>e</b> mission of <b>r</b> adiation (see Chapter 12).

-otomy means cutting or a surgical incision.
 A colotomy (koh-LOT-oh-mee) is a surgical incision into the colon (col means colon, and -otomy means a surgical incision). See Chapter 8.

#### Fissure and Fistula

Chapter 4).

- A fissure (FISH-ur) is a groove or crack-like sore of the skin (see Chapter 12). This term also describes normal folds in the contours of the brain (see Chapter 10).
- A fistula (FIS-tyou-lah) is an abnormal passage, usually between two internal organs, or leading from an organ to the surface of the body. A fistula may be due to surgery, injury, or the draining of an abscess.

## **lleum and llium**

The ileum (ILL-ee-um) is the last and longest portion of the small intestine. *Memory aid:* ileum is spelled with an e as in intestine. See Chapter 8. The ilium (ILL-ee-um) is part of the hip bone. *Memory aid:* ilium is spelled with an i as in hip. See Chapter 3.

## Infection and Inflammation

- An infection (in-FECK-shun) is the invasion of the body by a pathogenic (disease producing) organism. The infection can remain localized (near the point of entry) or can be systemic (affecting the entire body). Signs and symptoms of infection include malaise, chills and fever, redness, heat and swelling, or exudate from a wound. *Malaise* is a feeling of general discomfort or uneasiness that is often the first indication of an infection or other disease. An *exudate* is fluid, such as pus, that leaks out of an infected wound.
- Inflammation (in-flah-MAY-shun) is a localized response to an injury or destruction of tissues. The

cardinal signs (indications) of inflammation are

(1) erythema (redness), (2) hyperthermia (heat),

(3) *edema* (swelling), and (4) *pain*. These are caused by extra blood flowing into the area as part of the healing process.

Although the suffix -itis means inflammation, it also is commonly used to indicate infection.

#### **Laceration and Lesion**

- A laceration (lass-er-AY-shun) is a torn or jagged wound or an accidental cut wound. See Chapter 12.
- A lesion (LEE-zhun) is a pathologic change of the tissues due to disease or injury. See Chapter 12.

#### **Mucous and Mucus**

- The adjective mucous (MYOU-kus) describes the specialized mucous membranes that line the body cavities. See Chapter 7.
- The noun mucus (MYOU-kus) is the name of the fluid secreted by the mucous membranes. See Chapter 7.

## myc/o, myel/o, and my/o

- myc/o means fungus. Mycosis (my-KOH-sis) describes any abnormal condition or disease caused by a fungus (myc means fungus, and -osis means abnormal condition or disease).
- myel/o means bone marrow or spinal cord. The term myelopathy (my-eh-LOP-ah-thee) describes any pathologic change or disease in the spinal cord (myel/o means spinal cord or bone marrow, and -pathy means disease).
- my/o means muscle. The term myopathy (my-OP-ahthee) describes any pathologic change or disease of muscle tissue (my/o means muscle, and -pathy means disease).

#### -ologist and -ology

- -ologist means specialist. A dermatologist (der-mah-TOL-oh-jist) is a physician who specializes in diagnosing and treating disorders of the skin (dermat means skin, and -ologist means specialist).
- -ology means the study of. Neonatology (nee-oh-nay-TOL-oh-jee) is the study of disorders of the newborn (neo- means new, nat means birth, and -ology means study of).

## **Palpation and Palpitation**

- Palpation (pal-PAY-shun) is an examination technique in which the examiner's hands are used to feel the texture, size, consistency, and location of certain body parts. See Chapter 15.
- Palpitation (pal-pih-TAY-shun) is a pounding or racing heart. See Chapter 5.

#### **Prostate and Prostrate**

- The prostate (PROS-tayt) is a male gland that lies under the urinary bladder and surrounds the urethra.
- Prostrate (PROS-trayt) means to collapse and be lying flat or to be overcome with exhaustion.

## pyel/o, py/o, and pyr/o

- pyel/o means renal pelvis, which is part of the kidney.
   Pyelitis (pye-eh-LYE-tis) is an inflammation of the renal pelvis (pyel means renal pelvis, and -itis means inflammation). See Chapter 9.
- **py/o** means pus. **Pyoderma (pye**-oh-**DER**-mah) is any acute, inflammatory, pus-forming bacterial skin infection such as impetigo (**py/o** means pus, and -**derma** means skin). See Chapter 12.
- **pyr/o** means fever or fire. **Pyrosis** (pye-**ROH**-sis), also known as *heartburn*, is discomfort due to the regurgitation of stomach acid upward into the esophagus (**pyr** means fever or fire, and **-osis** means abnormal condition or disease). See Chapter 8.

## **Supination and Suppuration**

- **Supination** (**soo**-pih-**NAY**-shun) is the act of rotating the arm so that the palm of the hand is forward or upward. See Figure 1.7 in Chapter 4.
- Suppuration (sup-you-RAY-shun) is the formation or discharge of pus. See Chapter 9.

## **Triage and Trauma**

- **Triage** (tree-AHZH) is the medical screening of patients to determine their relative priority of need and the proper place of treatment. For example, emergency personnel arriving on an accident scene must identify which of the injured require care first and determine where they can be treated most effectively.
- Trauma (TRAW-mah) means wound or injury. These are the types of injuries that might occur in an accident, shooting, natural disaster, or fire.

## **Viral and Virile**

- Viral (VYE-ral) means pertaining to a virus (vir means virus or poison, and -al means pertaining to).
- Virile (VIR-ill) means having the nature, properties, or qualities of an adult male.

#### ABBREVIATIONS RELATED TO THE INTRODUCTION TO MEDICAL TERMINOLOGY

Table 1.8 presents an overview of the abbreviations related to the terms introduced in this chapter. Note: To avoid errors or confusion, always be cautious when using abbreviations.

#### **TABLE 1.8**

ABBREVIATIONS RELATED TO THE INTRODUCTION TO MEDICAL TERMINOLOGY

appendectomy or appendicitis = AP	<b>AP =</b> appendectomy or appendicitis
chronic fatigue syndrome = CFS	<b>CFS</b> = chronic fatigue syndrome
<b>diagnosis</b> = DG, Dg, Diag, diag, DX, Dx	DG, Dg, Diag, diag, DX, Dx = diagnosis
differential diagnosis= D/D, DD, DDx, diaf. Diag	D/D, DD, DDx, diaf. diag = differential diagnosis
hemorrhage = He	<b>He</b> = hemorrhage
inflammation = Inflam, Inflamm	Inflam, Inflamm = inflammation
intramuscular = IM	<b>IM</b> = intramuscular
pathology = PA, Pa, path	Pa, PA, Path = pathology
postnatal = PN	<b>PN</b> = postnatal
<b>prognosis</b> = prog, progn, Prx, Px	prog, progn, Prx, Px = prognosis

## LEARNING EXERCISES

#### MATCHING WORD PARTS 1

Write the correct answer in the middle column.

	Definition	Correct Answer	Possible Answers
1.1.	bad, difficult, painful		-algia
1.2.	excessive, increased		dys-
1.3.	enlargement		-ectomy
1.4.	pain, suffering		-megaly
1.5.	surgical removal		hyper-

\_\_\_\_\_

## MATCHING WORD PARTS 2

Write the correct answer in the middle column.

	Definition	Correct Answer	Possible Answers
1.6.	abnormal condition or disease		hypo-
1.7.	abnormal softening		-itis
1.8.	deficient, decreased		-malacia
1.9.	inflammation		-necrosis
1.10.	tissue death		-osis

## MATCHING WORD PARTS 3

Write the correct answer in the middle column.

	Definition	Correct Answer	Possible Answers
1.11.	bleeding, bursting forth		-ostomy
1.12.	creation of an artificial opening		-otomy
	to the body surface		

1.13.	surgical incision	 -plasty
1.14.	surgical repair	 -rrhage
1.15.	surgical suturing	 -rrhaphy

## MATCHING WORD PARTS 4

Write the correct answer in the middle column.

Definition	Correct Answer	Possible Answers
1.16. visual examination		-rrhea
1.17. rupture		-rrhexis
1.18. abnormal narrowing		-sclerosis
1.19. abnormal hardening		-scopy
1.20. flow or discharge		-stenosis

## DEFINITIONS

Select the correct answer and write it on the line provided.

1.21.	The term	describes any p	pathologic change or diseas	e in the spinal cord.
	myelopathy	myopathy	pyelitis	pyrosis
1.22.	The medical term for high	er than normal blood press	ure is	
	hepatomegaly	hypertension	hypotension	supination
1.23.	The term	means pertain	ing to birth.	
	natal	perinatal	postnatal	prenatal
1.24.	Pain is classified as a	·		
	diagnosis	sign	symptom	syndrome
1.25.	In the term myopathy, the	suffix - <b>pathy</b> means		
	abnormal condition	disease	inflammation	swelling

## MATCHING TERMS AND DEFINITIONS 1

Write the correct answer in the middle column.

Definition	Correct Answer	Possible Answers
1.26. white blood cell		acute
1.27. prediction of the outcome of a disease		edema
1.28. swelling caused by excess fluid in the		leukocyte
body tissues		
1.29. sudden onset		prognosis
1.30. turning the palm of the hand upward		supination

#### MATCHING TERMS AND DEFINITIONS 2

Write the correct answer in the middle column.

Definition	<b>Correct Answer</b>	Possible Answers
1.31. examination procedure		laceration
1.32. male gland		lesion
1.33. pathologic tissue change		palpitation
1.34. pounding heart		palpation
1.35. torn, ragged wound, or an		prostate
accidental cut wound		

#### WHICH WORD?

Select the correct answer and write it on the line provided.

1.36. The medical term \_\_\_\_\_\_ describes an inflammation of the stomach.

gastritis gastrosis

1.37. The formation of pus is called \_\_\_\_\_\_.

supination suppuration

1.38. The term meaning wound or injury is			
trauma	triage		
1.39. The term	means pertaining to a virus.		
viral	virile		
1.40. An	is the surgical removal of the appendix.		
appendectomy	appendicitis		
SPELLING COUNTS			
Find the misspelled word in each sentence. Then write that word, spelled correctly, on the line provided.			
1.41. A disease named for the person who discovered it is known as an enaponym.			
1.42. A localized response to injury or tissue destruction is called inflimmation.			
1.43. A fisure of the skin is a groove or crack-like sore of the skin.			
1.44. The medical term meaning the inflammation of a nerve or nerves is neuroitis.			
1.45. The medical term meaning inflammation of the tonsils is tonsilitis.			

## MATCHING TERMS

Write the correct answer in the middle column.

Definition	Correct Answer	Possible Answers
1.46. abnormal condition or disease		syndrome
of the stomach		
1.47. a set of signs and symptoms		gastralgia
1.48. rupture of a muscle		gastrosis
1.49. stomach pain		pyoderma
1.50. any acute pus-forming bacterial		myorrhexis
skin infection		

## TERM SELECTION

Select	the correct answer	and write it on the line pro	wided.	
1.51. 7	The abnormal harde	ning of the walls of an arte	ry or arteries is called	·
	arteriosclerosis	arteriostenosis	arthrostenosis	atherosclerosis
1.52. A	A fever is considered	l to be a	·	
	prognosis	sign	symptom	syndrome
1.53. A	In inflammation of	the stomach and small inte	stine is known as	·
	gastralgia	gastroenteritis	gastritis	gastrosis
1.54. 7	The term meaning p	ain in a joint or joints is		
	arthralgia	arthritis	arthrocentesis	atherosclerosis
1.55. A	۱	is a physician w	who specializes in diagnosing	g and treating diseases and disorders
C	of the skin.			
	dermatologist	dermatology	neurologist	neurology
<u>Senti</u>	ENCE COMPLETION	ı		
Write	the correct term on	the line provided.		
1.56. I	ower than normal l	blood pressure is called	·	
1.57. Т	The process of recor	ding a radiographic study o	of the blood vessels after the	e injection of a contrast medium is
k	mown as			
1.58. Т	The term meaning a	bove or outside the ribs is		
1.59. A	A/An	diagnosis is	also known as a rule out.	
1.60. A	A/An	is an abnor	mal passage, usually betwee	n two internal organs, or leading from
а	an organ to the surface of the body.			

#### TRUE/FALSE

If the statement is true, write **True** on the line. If the statement is false, write **False** on the line.

- 1.61. \_\_\_\_\_ An erythrocyte is commonly known as a red blood cell.
- 1.62. \_\_\_\_\_ Arteriomalacia is abnormal hardening of blood vessels of the walls of an artery or arteries.
- 1.63. \_\_\_\_\_ A colostomy is the surgical creation of an opening between the colon and the body surface.
- 1.64. \_\_\_\_\_ Malaise is often the first symptom of inflammation.
- 1.65. \_\_\_\_\_ An infection is the invasion of the body by a disease producing organism.

#### WORD SURGERY

Divide each term into its component word parts. Write these word parts, in sequence, on the lines provided. When

necessary, use a slash (/) to indicate a combining vowel. (You may not need all of the lines provided.)

1.66. **Otorhinolaryngology** is the study of the ears, nose, and throat.

1.67. The term mycosis means any abnormal condition or disease caused by a fungus.

1.68. **Poliomyelitis** is a viral infection of the gray matter of the spinal cord.

1.69. **Neonatology** is the study of disorders of the newborn.

1.70. The term **endarterial** means pertaining to the interior or lining of an artery.

#### **CLINICAL CONDITIONS**

Write the correct answer on the line provided.

1.71. Miguel required a/an \_\_\_\_\_\_ injection. This term means that the medication was placed directly within the muscle.

#### 22 CHAPTER 1

- 1.72. Mrs. Tillson underwent \_\_\_\_\_\_\_\_ to remove excess fluid from her abdomen.
- 1.73. The term **laser** is a/an \_\_\_\_\_\_\_. This means that it is a word formed from the initial letter of the major parts of a compound term.
- 1.75. In case of a major disaster Cheng Lee, who is a trained paramedic, helps to perform \_\_\_\_\_\_

This is the screening of patients to determine their relative priority of need and the proper place of treatment.

1.76. Gina's physician ordered laboratory tests that would enable him to establish a differential

to identify the cause of her signs and symptoms.

- 1.77. Jennifer plans to go to graduate school so she can specialize in \_\_\_\_\_\_\_. This specialty is concerned with the study of all aspects of diseases.
- 1.78. John Randolph's cancer went into \_\_\_\_\_\_\_. Although this is not a cure, his symptoms disappeared and he felt much better.
- 1.79. Mr. Jankowski describes that uncomfortable feeling as heartburn. The medical term for this condition

is \_\_\_\_\_ .

1.80. Phyllis was having a great fun traveling until she ate some contaminated food and devel-

oped \_\_\_\_\_\_. She felt miserable and needed to stay in her hotel because of the frequent

flow of loose or watery stools.

#### WHICH IS THE CORRECT MEDICAL TERM?

Select the correct answer and write it on the line provided.

1.81. The term \_\_\_\_\_\_ describes the surgical repair of a nerve.

 neuralgia
 neuritis
 neurology
 neuroplasty

 1.82. The term \_\_\_\_\_\_ means loss of a large amount of blood in a short time.
 diarrhea
 hemorrhage
 hepatorrhagia
 otorrhagia

 1.83. The term \_\_\_\_\_\_ means the tissue death of an artery or arteries.
 arteriomalacia
 arterionecrosis
 arteriosclerosis
 arteriostenosis

1.84. The term	means between, but not within, the parts of a tissue.			
interstitial	intermuscular intramuscula			
1.85. The term	means enlargement	of the liver.		
hepatitis hepatomegaly		nephromegaly	nephritis	

#### CHALLENGE WORD BUILDING

These terms are *not* found in this chapter; however, they are made up of the following familiar word parts. If you need help in creating the term, refer to your medical dictionary.

<b>neo-</b> = new	<b>arteri/o</b> = artery	-algia = pain and suffering
	<b>arthr/o</b> = joint	-itis = inflammation
	<b>cardi/o</b> = heart	-ologist = specialist
	<b>nat/o</b> = birth	-otomy = a surgical incision
	<b>neur/o</b> = nerve	<b>-rrhea</b> = flow or discharge
	<b>rhin/o</b> = nose	-scopy = visual examination

1.86. A medical specialist concerned with the diagnosis and treatment of heart disease is a/an \_\_\_\_\_

1.87. The term meaning a runny nose is
1.88. The term meaning the inflammation of a joint or joints is
1.89. A medical specialist in disorders of the newborn is a/an
1.90. The term meaning a surgical incision into a nerve is a/an
1.91. The term meaning the visual examination of the internal structure of a joint is
1.92. The term meaning pain in the nose is
1.93. The term meaning pain in a nerve or nerves is
1.94. The term meaning a surgical incision into the heart is a/an
1.95. The term meaning an inflammation of the nose is

#### 24 CHAPTER 1

#### LABELING EXERCISES

1.96. The combining form meaning spinal cord is

\_\_\_\_\_/\_\_\_\_.

1.97. The combining form meaning muscle is

\_\_\_\_/\_\_\_\_.

1.98. The combining form meaning bone marrow is

\_\_\_\_\_/\_\_\_.

1.99. The combining form meaning nerve is

\_\_\_\_\_/\_\_\_\_.

1.100. The combining form meaning joint is

\_\_\_\_\_/\_\_\_\_.

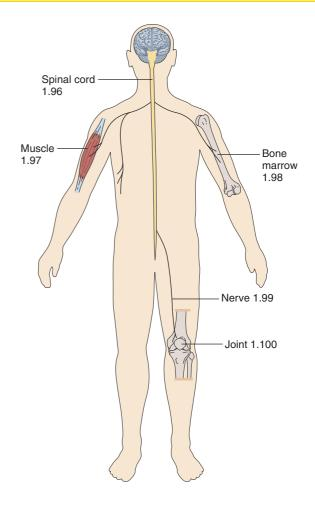

## THE HUMAN TOUCH: CRITICAL THINKING EXERCISE

The following story and questions are designed to stimulate critical thinking through class discussion or as a brief essay response. There are right or wrong answers to these questions.

Baylie Hutchins sits at her kitchen table with her medical terminology book opened to the first chapter, highlighter in hand. Her 2-year-old son, Mathias, plays with a box of Animal Crackersin his highchair, some even finding his mouth. "Arteri/o, ather/o, and arthr/o," she mutters, lips moving to shape unfamiliar sounds. "They're too much alike and they mean totally different things." Mathias sneezes loudly, and spots of Animal Cracker rain on the page, punctuating her frustration.

"Great job, Thias," she says wiping the text with her finger. "I planned on using the highlighter to mark with, not your lunch." Mathias giggles and peeks through the tunnel made by one small hand.

"Mucous and mucus," she reads aloud, each sounding the same. Then she remembers her teacher's tip for remembering the difference, "The long word's the membrane and the short one's the secretion."

Mathias picks up an Animal Crackerand excitedly shouts "Tiger, Mommy! Tiger!" "That's right, Thias. Good job!"

Turning back to the page she stares at the red words -rrhagia, -rrhaphy, -rrhea, and -rrhexis. Stumbling over the pronunciation, Baylie closes her eyes and tries to silence the voices in her head. "You can't do anything right," her ex-husband says. "Couldn't finish if your life depended on it," her mother's voice snaps.

Baylie keeps at it. "Rhin/o means nose," highlighting those three words, "and a rhinoceros has a big horn on his nose."

"Rhino!" Matthias shouts, holding up an AnimalCracker. Baylie laughs. We both have new things to learn, she realizes. And we can do it!

#### **Suggested Discussion Topics**

- **1.** Baylie needs to learn medical terminology because she wants a career in the medical field. What study habits would help Baylie accomplish this task?
- **2.** A support group could help empower Baylie to accomplish her goals. What people would you suggest for this group and why?
- 3. How can this textbook and other resource materials help her, and you, learn medical terminology?
- **4.** Discuss strategies that the instructor could use, and has already used, to help Baylie improve her terminology skills.

CHAPTER

# The Human Body in Health and Disease

## Overview of the Human Body in Health and Disease

Anatomic Reference Systems	Terms used to describe the location of body planes, directions, and cavities.
Structures of the Body	The cells, tissues, and glands that form the body systems that work together to enable the body to function properly.
Genetics	The genetic components that transfer characteristics from parents to their children.
Tissues	A group of similarly specialized cells that work together to perform specific functions.
Glands	A group of specialized cells that are capable of producing secretions.
Body Systems and Related Organs	Organs are somewhat independent parts of the body that perform specific functions. Organs with related functions are organized into body systems.
Pathology	The study of the nature and cause of disease that involve changes in structure and function.

## VOCABULARY RELATED TO THE HUMAN BODY IN HEALTH AND DISEASE

This list contains essential word parts and medical terms for this chapter. These terms are pronounced on the student StudyWARE<sup>™</sup> CD-ROM and Audio CDs that are available for use with this text. These and the other important **primary terms** are shown in boldface throughout the chapter. *Secondary terms*, which appear in *orange* italics, clarify the meaning of primary terms.

## **Word Parts**

- aden/o
- adip/o
- anter/o
- caud/o
- cephal/o
- cyt/o
- endo-
- exo-hist/o
- -ologist
- □ -ology
- □ path/o
- poster/o
- -stasis

## **Medical Terms**

- **abdominal cavity** (ab-**DOM**-ih-nal)
- □ adenectomy (ad-eh-NECK-toh-mee)
- adenocarcinoma (ad-eh-noh-kar-sih-NOH-mah)
- 🔲 adenoma (ad-eh-NOH-mah)
- adenomalacia (ad-eh-noh-mah-LAY-shee-ah)
- adenosclerosis (ad-eh-noh-skleh-ROH-sis)
- 🗌 anaplasia (an-ah-PLAY-zee-ah)
- anatomy (ah-NAT-oh-mee)
- anomaly (ah-NOM-ah-lee)
- anterior (an-TEER-ee-or)
- 🔲 aplasia (ah-PLAY-zee-ah)
- □ bloodborne transmission
- Caudal (KAW-dal)
- **cephalic** (seh-**FAL**-ick)
- □ chromosomes (KROH-moh-sohmes)
- □ communicable disease (kuh-MEWnih-kuh-bul)
- congenital disorder (kon-JEN-ih-tahl)
- **cytoplasm** (**SIGH**-toh-plazm) distal (DIS-tal) □ dorsal (DOR-sal) dysplasia (dis-PLAY-see-ah) endemic (en-DEM-ick)  $\square$ endocrine glands (EN-doh-krin) epidemic (ep-ih-DEM-ick) **epigastric region** (ep-ih-GAS-trick) etiology (ee-tee-OL-oh-jee)  $\square$ exocrine glands (ECK-soh-krin) functional disorder genetic disorder geriatrician (jer-ee-ah-TRISH-un) hemophilia (hee-moh-FILL-ee-ah) histology (hiss-TOL-oh-jee) **homeostasis** (hoh-mee-oh-STAY-sis) hyperplasia (high-per-PLAY-zee-ah)  $\square$ **hypertrophy** (high-**PER**-troh-fee) hypogastric region (high-poh-GAS-trick) **hypoplasia** (high-poh-PLAY-zee-ah) iatrogenic illness (eye-at-roh-JEN-ick)  $\square$ idiopathic disorder (id-ee-oh-PATH-ick) infectious disease (in-FECK-shus) **inguinal** (**ING**-gwih-nal) medial (MEE-dee-al) **mesentery** (MESS-en-terr-ee) midsagittal plane (mid-SADJ-ih-tal) **nosocomial infection** (nos-oh-KOH-mee-al in-FECK-shun) **pandemic** (pan-**DEM**-ick) pelvic cavity (PEL-vick)  $\square$ peritoneum (pehr-ih-toh-NEE-um) peritonitis (pehr-ih-toh-NIGH-tis) phenylketonuria (fen-il-kee-toh-NEW-ree-ah)  $\square$ **physiology** (fiz-ee-OL-oh-jee) **posterior** (pos-**TEER**-ee-or)  $\square$ **proximal** (**PROCK**-sih-mal) **retroperitoneal** (ret-roh-pehr-ih-toh-NEE-al) □ stem cells □ thoracic cavity (thoh-RAS-ick) **transverse plane** (trans-VERSE) **umbilicus** (um-**BILL**-ih-kus) vector-borne transmission ventral (VEN-tral)

## BJECTIVES

On completion of this chapter, you should be able to:

- Define anatomy and physiology and the uses of anatomic reference systems to identify the anatomic position plus body planes, directions, and cavities.
- 2. Recognize, define, spell, and pronounce the terms related to cells, and genetics.
- 3. Recognize, define, spell, and pronounce the terms related to the structure,

function, pathology, and procedures of tissues, and glands.

- 4. Identify the major organs and functions of the body systems.
- 5. Recognize, define, spell, and pronounce the terms used to describe pathology, the modes of transmission, and the types of diseases.

## **ANATOMIC REFERENCE SYSTEMS**

Anatomic reference systems are used to describe the locations of the structural units of the body. The simplest anatomic reference is the one we learn in childhood: our right hand is on the right, and our left hand on the left.

In medical terminology, there are several additional ways to describe the location of different body parts. These anatomical reference systems include:

- Body planes
- Body directions
- Body cavities
- Structural units

When body parts function together to perform a related function they are grouped together and are known as a body system (see Table 2.1).

#### Anatomy and Physiology Defined

- Anatomy (ah-NAT-oh-mee) is the study of the structures of the body.
- Physiology (fiz-ee-OL-oh-jee) is the study of the functions of the structures of the body (physi means nature or physical, and -ology means study of).

#### The Anatomic Position

The **anatomic position** describes the body assuming that the individual is standing in the standard position that includes:

- Standing up straight so that the body is erect and facing forward.
- Holding the arms at the sides with the hands turned with the palms turned toward the front. This position is shown in Figure 2.1.

#### **The Body Planes**

**Body planes** are imaginary vertical and horizontal lines used to divide the body into sections for descriptive purposes (Figures 2.1 and 2.2). These planes are aligned to a body standing in the anatomic position.

#### The Vertical Planes

A **vertical plane** is an up-and-down plane that is a right angle to the horizon.

- The midsagittal plane (mid-SADJ-ih-tal), also known as the *midline*, is the sagittal plane that divides the body into *equal* left and right halves (see Figure 2.1).
- A sagittal plane (SADJ-ih-tal) is a vertical plane that divides the body into *unequal* left and right portions.
- A frontal plane is a vertical plane that divides the body into anterior (front) and posterior (back) portions. Also known as the *coronal plane*, it is located at right angles to the sagittal plane (see Figure 2.2).

#### The Horizontal Plane

A **horizontal plane** is a flat crosswise plane, such as the horizon.

A transverse plane (trans-VERSE) is a horizontal plane that divides the body into superior (upper) and inferior (lower) portions. A transverse plane can be at the waist or at any other level across the body (see Figure 2.2).

#### **Body Direction Terms**

The relative location of sections of the body, or of an organ, can be described through the use of pairs of contrasting body direction terms. These terms are illustrated in Figures 2.3 and 2.4.

#### **TABLE 2.1**

#### MAJOR BODY SYSTEMS

Body System	Major Structures	Major Functions
Skeletal System (Chapter 3)	bones, joints, and cartilage	Supports and shapes the body. Protects the internal organs. Forms some blood cells and stores minerals.
Muscular System (Chapter 4)	muscles, fascia, and tendons	Holds the body erect. Makes movement possible. Moves body fluids and generates body heat.
Cardiovascular System (Chapter 5)	heart, arteries, veins, capillaries, and blood	Blood circulates throughout the body to transport oxygen and nutrients to cells, and to carry waste products to the kidneys where waste is removed by filtration.
Lymphatic System (Chapter 6)	lymph, lymphatic vessels, and lymph nodes	Removes and transports waste products from the fluid between the cells. Destroys harmful sub- stances such as pathogens and cancer cells in the lymph nodes. Returns the filtered lymph to the bloodstream where it becomes plasma again.
Immune System (Chapter 6)	tonsils, spleen, thymus, skin, and specialized blood cells	Defends the body against invading pathogens and allergens.
Respiratory System (Chapter 7)	nose, pharynx, trachea, larynx, and lungs	Brings oxygen into the body for transportation to the cells. Removes carbon dioxide and some water waste from the body.
Digestive System (Chapter 8)	mouth, esophagus, stomach, small intestines, large intestines, liver, and pancreas	Digests ingested food so it can be absorbed into the bloodstream. Eliminates solid waste.
Urinary System (Chapter 9)	kidneys, ureters, urinary bladder, and urethra	Filters blood to remove waste. Maintains the electrolyte and fluid balance within the body.
Nervous System (Chapter 10)	nerves, brain, and spinal cord	Coordinates the reception of stimuli. Transmits messages throughout the body.
Special Senses (Chapter 11)	eyes and ears	Receive visual and auditory information and trans- mit it to the brain.
Integumentary System (Chapter 12)	skin, sebaceous glands, and sweat glands	Protects the body against invasion by bacteria. Aids in regulating the body temperature and water content.
Endocrine System (Chapter 13)	adrenal glands, gonads, pancreas, parathyroids, pineal, pituitary, thymus, and thyroid	Integrates all body functions.
Reproductive Systems (Chapter 14)	Male: penis and testicles Female: ovaries, uterus, and vagina	Produces new life.

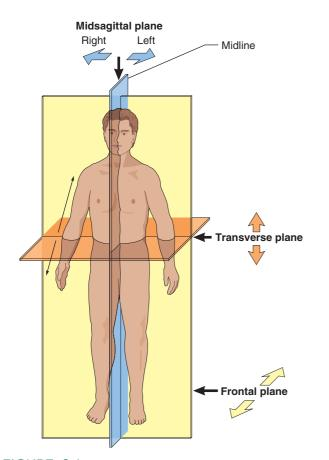

**FIGURE 2.1** Body planes are imaginary lines used to divide the body for descriptive purposes. The midsagittal plane, shown in blue, divides the body into *equal* left and right halves.

- Ventral (VEN-tral) refers to the front, or belly side, of the organ or body (ventr means belly side of the body, and -al means pertaining to). Ventral is the opposite of *dorsal*.
- Dorsal (DOR-sal) refers to the back of the organ or body (dors means back of the body, and -al means pertaining to). Dorsal is the opposite of *ventral*.
- Anterior (an-TEER-ee-or) means situated in the front. It also means on the front or forward part of an organ (anter means front or before, and -ior means pertaining to). For example, the stomach is located anterior to (in front of) the pancreas. Anterior is also used in reference to the ventral surface of the body. Anterior is the opposite of *posterior*.
- Posterior (pos-TEER-ee-or) means situated in the back. It also means on the back part of an organ (poster means back or toward the back, and -ior means pertaining to). For example, the pancreas is located posterior to (behind) the stomach. The term posterior is also used in reference to the dorsal surface of the body. Posterior is the opposite of *anterior*.

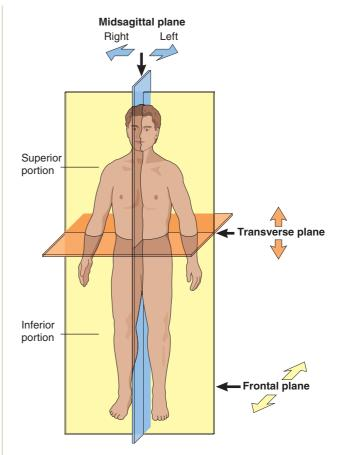

**FIGURE 2.2** The transverse plane, shown in orange, divides the body into superior (upper) and inferior (lower) portions. The frontal plane, shown in yellow, divides the body into anterior (front) and posterior (back) portions.

- **Superior** means uppermost, above, or toward the head. For example, the lungs are located superior to (above) the diaphragm. Superior is the opposite of *inferior*.
- Inferior means lowermost, below, or toward the feet. For example, the stomach is located inferior to (below) the diaphragm. Inferior is the opposite of *superior*.
- Cephalic (seh-FAL-ick) means toward the head (cephal means head, and -ic means pertaining to). Cephalic is the opposite of *caudal*.
- Caudal (KAW-dal) means toward the lower part of the body (caud means tail or lower part of the body, and -al means pertaining to). Caudal is the opposite of *cephalic*.
- Proximal (PROCK-sih-mal) means situated nearest the midline or beginning of a body structure. For example, the proximal end of the humerus (bone of the upper arm) forms part of the shoulder. Proximal is the opposite of *distal*.
- Distal (DIS-tal) means situated farthest from the midline or beginning of a body structure. For example,

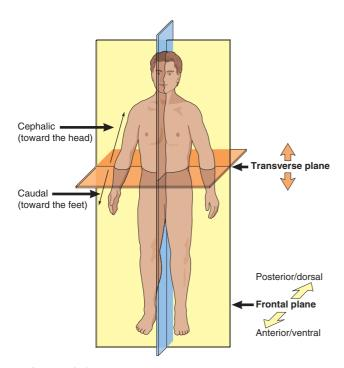

FIGURE 2.3 Body directions: *Cephalic* means toward the head, and *caudal* means toward the feet. *Anterior* means toward the front, and the front of the body is known as the *ventral surface*. *Posterior* means toward the back, and the back of the body is known as the *dorsal surface*.

the distal end of the humerus forms part of the elbow (see Figure 2.4). Distal is the opposite of *proximal*.

- Medial (MEE-dee-al) means the direction toward, or nearer, the midline. For example, the medial ligament of the knee is near the inner surface of the leg (see Figure 2.4). Medial is the opposite of *lateral*.
- Lateral means the direction toward or nearer the side and away from the midline. For example, the lateral ligament of the knee is near the side of the leg. Lateral is the opposite of *medial*. *Bilateral* means relating to, or having, two sides.

#### **Major Body Cavities**

The two major **body cavities**, which are the dorsal and the ventral cavities, are spaces within the body that contain and protect internal organs (Figure 2.5).

#### The Dorsal Cavity

The **dorsal cavity**, which is located along the back of the body and head, contains organs of the nervous system that coordinate body functions and is divided into two portions:

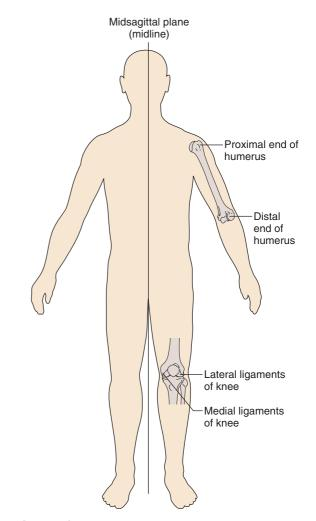

**FIGURE 2.4** Body directions: *Proximal* means situated nearest the midline, and *distal* means situated farthest from the midline. *Medial* means toward or nearer the midline, and *lateral* means toward the side and away from the midline.

- The cranial cavity, which is located within the skull, surrounds and protects the brain. *Cranial* means pertaining to the skull.
- The spinal cavity, which is located within the spinal column, surrounds and protects the spinal cord.

#### The Ventral Cavity

The **ventral cavity**, which is located along the front of the body, contains the body organs that maintain homeostasis. **Homeostasis** (**hoh**-mee-oh-**STAY**-sis) is the processes through which the body maintains a constant internal environment (**home/o** means constant, and -**stasis** means control).

The thoracic cavity (thoh-RAS-ick), also known as the *chest cavity* or *thorax*, surrounds and protects the heart and the lungs. The *diaphragm* is a muscle that separates the thoracic and abdominal cavities.

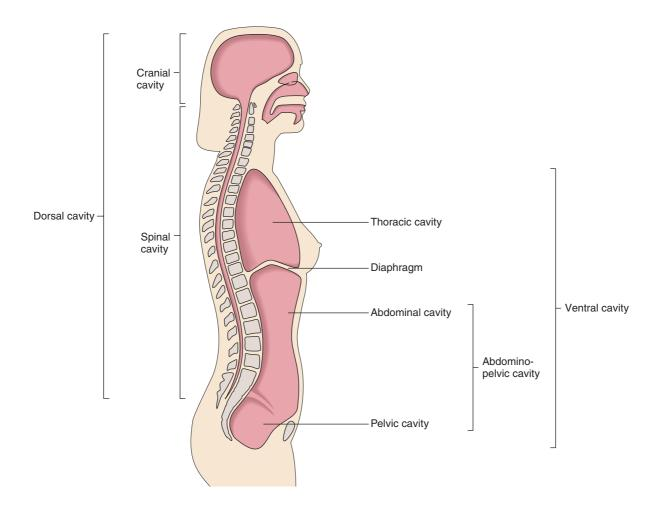

FIGURE 2.5 The major body cavities.

- The abdominal cavity (ab-DOM-ih-nal) contains primarily the major organs of digestion. This cavity is frequently referred to simply as the abdomen (AB-doh-men).
- The pelvic cavity (PEL-vick) is the space formed by the hip bones and it contains primarily the organs of the reproductive and excretory systems.
- There is no physical division between the abdominal and pelvic cavities. The term **abdominopelvic cavity** (ab-**dom**-ih-noh-**PEL**-vick) refers to as these two cavities as a single unit (**abdomin/o** means abdomen, **pelv** means pelvis, and -ic means pertaining to).
- The term **inguinal** (**ING**-gwih-nal), which means relating to the groin, refers to the entire lower area of the abdomen. This includes the *groin* which is the crease at the junction of the trunk with the upper end of the thigh.

#### **Regions of the Thorax and Abdomen**

**Regions of the thorax and abdomen** are a descriptive system that divides the abdomen and lower portion of the thorax into nine parts (Figure 2.6).

- The hypochondriac regions (high-poh-KON-dree-ack) are located on the left and right sides of the body and are covered by the lower ribs (hypo- means below, chondr/i means cartilage, and -ac means pertaining to). As used here, the term hypochondriac means below the ribs. This term also describes an individual with an abnormal concern about his or her health (see Chapter 10).
- The epigastric region (ep-ih-GAS-trick) is located above the stomach (epi- means above, gastr means stomach, and -ic means pertaining to).
- The lumbar regions (LUM-bar) are located on the left and right sides near the inward curve of the spine (lumb means lower back, and -ar means pertaining to).

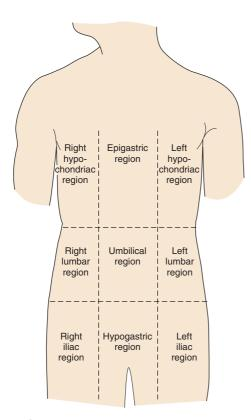

FIGURE 2.6 Regions of the thorax and abdomen.

The term *lumbar* describes the part of the back between the ribs and the pelvis.

- The umbilical region (um-BILL-ih-kal) surrounds the umbilicus (um-BILL-ih-kus) which is commonly known as the *belly button* or *navel*. This pit in the center of the abdominal wall marks the point where the umbilical cord was attached before birth.
- The iliac regions (ILL-ee-ack) are located on the left and right sides over the hip bones (ili means hip bone, and -ac mean pertaining to). The iliac region is named for the wide portion of the hip bone.
- The hypogastric region (high-poh-GAS-trick) is located below the stomach (hypo- means below, gastr means stomach, and -ic means pertaining to).

#### **Quadrants of the Abdomen**

Describing where an abdominal organ or pain is located is made easier by dividing the abdomen into four imaginary quadrants. The term **quadrant** means divided into four. As shown in Figure 2.7 the quadrants of the abdomen are the:

- Right upper quadrant (RUQ)
- Left upper quadrant (LUQ)

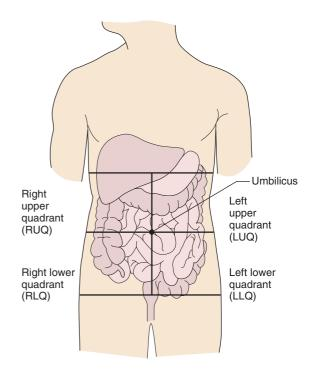

FIGURE 2.7 Division of the abdomen into quadrants.

- Right lower quadrant (RLQ)
- Left lower quadrant (LLQ)

#### The Peritoneum

The **peritoneum** (**pehr**-ih-toh-**NEE**-um) is a multilayered membrane that protects and holds the organs in place within the abdominal cavity. A *membrane* is a thin layer of tissue that covers a surface, lines a cavity, or divides a space or organ.

- The parietal peritoneum (pah-RYE-eh-tal pehr-ih-toh-NEE-um) is the outer layer of the peritoneum that lines the interior of the abdominal wall. *Parietal* means cavity wall.
- The visceral peritoneum (VIS-er-al pehr-ih-toh-NEEum) is the inner layer of the peritoneum that surrounds the organs of the abdominal cavity. *Visceral* means relating to the internal organs.
- The mesentery (MESS-en-terr-ee) is a fused double layer of the parietal peritoneum that attaches parts of the intestine to the interior abdominal wall.
- Retroperitoneal (ret-roh-pehr-ih-toh-NEE-al) means located behind the peritoneum (retro- means behind, periton means peritoneum, and -eal means pertaining to). For example, the location of the kidneys is retroperitoneal with one on each side of the spinal column.

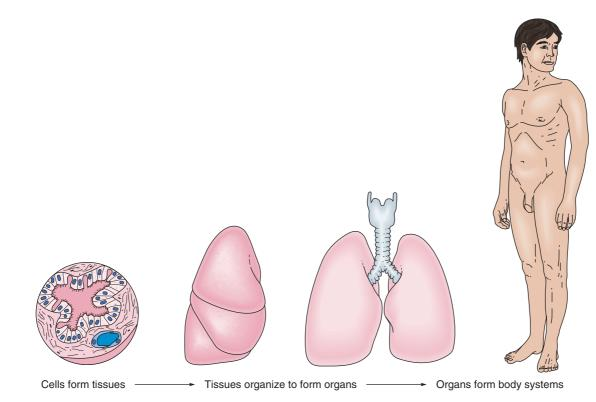

FIGURE 2.8 The human body is highly organized, from the single cell to the total organism.

Peritonitis (pehr-ih-toh-NIGH-tis) is inflammation of the peritoneum (periton means peritoneum, and -itis means inflammation).

#### STRUCTURES OF THE BODY

The body is made up of increasing larger, and more complex, structural units. From smallest to largest these are: cells, tissues, organs, and the body systems (Figure 2.8). Working together, these structures form the complete body and enable it to function properly.

#### CELLS

**Cells** are the basic structural and functional units of the body. Cells are specialized and grouped together to form tissues and organs.

 Cytology (sigh-TOL-oh-jee) is the study of the anatomy, physiology, pathology, and chemistry of the cell (cyt means cell, and -ology means study of).

## The Structure of Cells

The cell membrane (MEM-brain) is the tissue that surrounds and protects the contents of the cell by separating them from its external environment (see Figure 2.9).

- Cytoplasm (SIGH-toh-plazm) is the material within the cell membrane that is *not* part of the nucleus (cyt/o means cell, and -plasm means formative material of cells).
- The nucleus (NEW-klee-us), which is surrounded by the nuclear membrane, is a structure within the cell that has two important functions: (1) it controls the activities of the cell, and (2) it helps the cell divide.

## **Stem Cells**

Stem cells differ from other kinds of cells in the body because of two characteristics:

- Stem cells are unspecialized cells that are able to renew themselves for long periods of time by cell division. This is in contrast to other types of cells that have a specialized role and die after a determined lifespan.
- Under certain conditions stem cells can be transformed into cells with special functions such as the cells of the heart muscle that make the heartbeat possible or the specialized cells of the pancreas that are capable of producing insulin.

#### **Adult Stem Cells**

Adult stem cells, also known as *somatic stem cells*, are undifferentiated cells found among differentiated cells in a tissue or organ. Normally the primary role of these cells is to maintain and repair the tissue in which they are found. The term *undifferentiated* means not having a specialized function or structure. In contrast the term *differentiated* means having a specialized function or structure.

Stem cells potentially have many therapeutic uses, including being transplanted from one individual to another. Cells for this purpose are harvested from the *hemopoietic* (blood forming) tissue of the donor's bone marrow. However unless there is an excellent match between the donor and recipient, there is the possibility of rejection known as *graft versus host disease*.

#### **Embryonic Stem Cells**

**Embryonic stem cells** are undifferentiated cells that are unlike any specific adult cell; however, they have the important ability to form *any* adult cell.

- These cells can proliferate (grow rapidly) indefinitely in a laboratory, and could therefore potentially provide a source for adult muscle, liver, bone, or blood cells.
- Because these cells are more primitive than adult stem cells, an embryonic stem cell transplant does not require as perfect a match between the patient and donor as the transplantation of adult stem cells.
- Embryonic stem cells come from the *cord blood* found in the umbilical cord and placenta of a newborn infant. Embryonic stem cells from cord blood can be harvested at the time of birth without danger to mother or child. These cells are kept frozen until needed for treatment purposes.
- Embryonic stem cells can also be obtained from surplus embryos produced by in vitro (test tube) fertilization (see Chapter 14). With the informed consent of the donor couple, stem cells obtained in this manner are being used for important medical and scientific research.

#### GENETICS

A **gene** is a fundamental physical and functional unit of heredity. Genes control hereditary disorders and all physical traits such as hair, skin, and eye color.

**Genetics** is the study of how genes are transferred from parents to their children and the role of genes in

health and disease (gene means producing, and -tics means pertaining to). A specialist in this field is known as a geneticist (jeh-NET-ih-sist).

#### **Dominant and Recessive Genes**

Each newly formed individual receives two genes of each genetic trait: one from the father and one from the mother.

- When a **dominant gene** is inherited from either parent, the offspring *will* inherit that genetic condition or characteristic. For example, freckles are a physical trait that is transmitted by a dominant gene. So too is the hereditary disorder Huntington's disease which is discussed later in this chapter.
- When the same recessive gene is inherited from both parents, the offspring *will have* that condition. For example, *sickle cell anemia* is a group of inherited red blood cell disorders that are transmitted by a recessive gene. When this gene is transmitted by both parents, the child *will have* sickle cell anemia.
- When a recessive gene is inherited from only one parent, and a normal gene is inherited for the other parent, the offspring *will not have* the condition. Although this child will not develop sickle cell anemia, he or she does have *sickle cell anemia trait*. Children with this trait can transmit the sickle cell gene to their offspring. Sickle cell anemia is discussed further in Chapter 5.

#### The Human Genome

A **genome** (JEE-nohm) is the complete set of genetic information of an individual. The Human Genome Project was formed to study this genetic code in all people, and found that it is over 99% identical among humans throughout the world. The first complete mapping of the human genome was just published in 2003. Having access to this data is a very important step in studying the use of genetics in health and science.

#### Chromosomes

**Chromosomes** (**KROH**-moh-sohmes) are the genetic structures located within the nucleus of each cell (see Figure 2.9). These chromosomes are made up of the DNA molecules containing the body's genes. Packaging genetic information into chromosomes helps a cell keep a large amount of genetic information neat, organized, and compact. Each chromosome contains about 100,000 genes.

 A *somatic cell* is any cell in the body except the gametes (sex cells). *Somatic* means pertaining to the

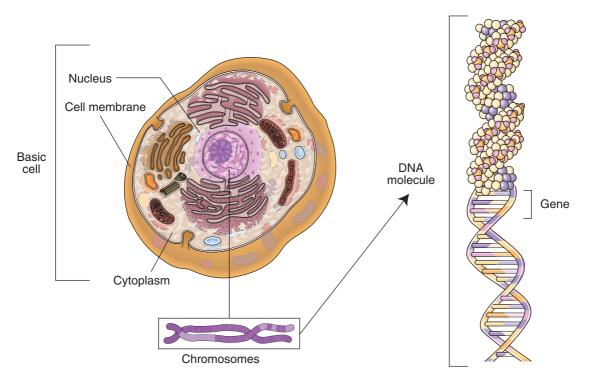

FIGURE 2.9 Basic cell and DNA molecule.

body in general. Somatic cells contain 46 chromosomes arranged into 23 pairs. There are 22 identical pairs of chromosomes, plus another pair. In a typical female, this pair consists of XX chromosomes. In a typical male, this pair consists of an XY chromosome pair. It is this chromosome pair that determines the sex of the individual.

- A sex cell (sperm or egg), also known as a gamete, is the only type of cell that does not contain 46 chromosomes. Instead each ovum (egg) or sperm has 23 single chromosomes. In a female, one of these will be an X chromosome. In a male one of these will be either an X or a Y chromosome. When a sperm and ovum join, the newly formed offspring receives 23 chromosomes from each parent, for a total of 46.
- It is the X or Y chromosome from the father that determines the gender of the child.
- A defect in chromosomes can lead to birth defects. For example, individuals with Down syndrome have 47 chromosomes instead of the usual 46. Down syndrome is discussed later in this chapter.

#### DNA

**DNA** is the abbreviation for *deoxyribonucleic acid*. The basic structure of the DNA molecule, which is located on the pairs of chromosomes in the nucleus of each cell, is

the same for all living organisms. Human DNA contains thousands of genes that provide the information essential for heredity, determining our physical appearance, disease risks, and other traits (see Figure 2.9).

- DNA is packaged in a chromosome as two spiraling strands that twist together to form a double helix. A *helix* is a shape twisted like a spiral staircase. A *double helix* consists of two of these strands twisted together.
- DNA is found in the nucleus of all types of cells except erythrocytes (red blood cells). The difference here is due to the fact that erythrocytes do not have a nucleus.
- The DNA for each individual is different and no two DNA patterns are exactly the same. The only exception to this rule is identical twins, which are formed from one fertilized egg that divides. Although their DNA is identical, these twins do develop fingerprints and other characteristics that make each of them unique.
- A very small sample of DNA, such as from human hair or tissue can be used to identify individuals in criminal investigations, paternity suits, or genealogy research.

## **Genetic Mutation**

A **genetic mutation** is a change of the sequence of a DNA molecule. Potential causes of genetic mutation include exposure to radiation or environmental pollution.

- A somatic cell mutation is a change within the cells of the body. These changes affect the individual but cannot be transmitted to the next generation.
- A *gametic cell mutation* is a change within the genes in a gamete (sex cell) that *can* be transmitted by a parent to his or her children.
- Genetic engineering is the manipulating or splicing of genes for scientific or medical purposes. The production of human insulin from modified bacteria is an example of one result of genetic engineering.

#### **Genetic Disorders**

A **genetic disorder**, also known as a *hereditary disorder*, is a pathological condition caused by an absent or defective gene. Some genetic disorders are obvious at birth. Other may manifest (become evident) at any time in life. The following are examples of genetic disorders.

- Cystic fibrosis (CF) is a genetic disorder that is present at birth and affects both the respiratory and digestive systems (see Chapter 7).
- Down syndrome (DS) is a genetic variation that is associated with characteristic facial appearance, learning disabilities, and physical abnormalities such as heart valve disease.
- Hemophilia (hee-moh-FILL-ee-ah) is a group of hereditary bleeding disorders in which a blood-clotting factor is missing. This blood coagulation disorder is characterized by spontaneous hemorrhages or severe bleeding following an injury.
- Huntington's disease (HD) is a genetic disorder that is passed from parent to child. Each child of a parent with the gene for Huntington's disease has a 50–50 chance of inheriting this defective gene. This condition causes nerve degeneration with symptoms that most often appear in midlife. (*Degeneration* means worsening condition.) This damage eventually results in uncontrolled movements and the loss of some mental abilities.
- Muscular dystrophy (DIS-troh-fee) is the term used to describe a group of genetic diseases that are characterized by progressive weakness and degeneration of the skeletal muscles that control movement (see Chapter 4).
- Phenylketonuria (fen-il-kee-toh-NEW-ree-ah), which is commonly known as *PKU*, is a genetic disorder in which the essential digestive enzyme phenylalanine hydroxylase is missing. PKU can be detected by a blood test performed on infants at birth. With careful

dietary supervision, children born with PKU can lead normal lives. Without early detection and treatment, PKU causes severe mental retardation.

Tay-Sachs disease (TAY SAKS) is a fatal genetic disorder in which harmful quantities of a fatty substance build up in tissues and nerve cells in the brain. Both parents must carry the mutated gene in order to have an affected child. The most common form of the disease affects babies who appear healthy at birth and seem to develop normally for the first few months. Development then slows and a relentless deterioration of mental and physical abilities results in progressive blindness, paralysis, and early death.

## TISSUES

A **tissue** is a group or layer of similarly specialized cells that join together to perform certain specific functions. The four main types of tissue are epithelial, connective, muscle, and nerve.

- Histology (hiss-TOL-oh-jee) is the study of the structure, composition, and function of tissues (hist means tissue, and -ology means a study of).
- A histologist (hiss-TOL-oh-jist) is a specialist in the study of the organization of tissues at all levels (hist means tissue, and -ologist means specialist).

#### **Epithelial Tissues**

**Epithelial tissues (ep**-ih-**THEE**-lee-al) form a protective covering for all of the internal and external surfaces of the body. These tissues also form glands.

- **Epithelium** (**ep**-ih-**THEE**-lee-um) is the specialized epithelial tissue that forms the epidermis of the skin and the surface layer of mucous membranes. The *epidermis*, which is the outer layer of the skin, is discussed in Chapter 12.
- Endothelium (en-doh-THEE-lee-um) is the specialized epithelial tissue that lines the blood and lymph vessels, body cavities, glands, and organs.

#### **Connective Tissues**

**Connective tissues** support and connect organs and other body tissues. The four kinds of connective tissue are:

- Dense connective tissues, such as bone and cartilage, form the joints and framework of the body (see Chapter 3).
- Adipose tissue, also known as *fat*, provides protective padding, insulation, and support (adip means fat, and -ose means pertaining to).

- **Loose connective tissue** surrounds various organs and supports both nerve cells and blood vessels.
- Liquid connective tissues, which are blood (Chapter 5) and lymph (Chapter 6), transport nutrients and waste products throughout the body.

#### **Muscle Tissue**

**Muscle tissue** contains cells with the specialized ability to contract and relax (see Chapter 4).

## **Nerve Tissue**

**Nerve tissue** contains cells with the specialized ability to react to stimuli and to conduct electrical impulses (see Chapter 10).

#### **Pathology of Tissue Formation**

Disorders of the tissues, which are frequently due to unknown causes, can occur before birth as the tissues are forming or appear later in life.

#### **Incomplete Tissue Formation**

- Aplasia (ah-PLAY-zee-ah) is the defective development, or the congenital absence, of an organ or tissue (a- means without, and -plasia means formation). Compare aplasia with *hypoplasia*.
- Hypoplasia (high-poh-PLAY-zee-ah) is the incomplete development of an organ or tissue usually due to a deficiency in the number of cells (hypo- means deficient, and -plasia means formation). Compare hypoplasia with *aplasia*.

#### **Abnormal Tissue Formation**

- Anaplasia (an-ah-PLAY-zee-ah) is a change in the structure of cells and in their orientation to each other (ana- means excessive, and -plasia means formation). This abnormal cell development is characteristic of tumor formation in cancers. Contrast anaplasia with *hypertrophy*.
- Dysplasia (dis-PLAY-see-ah) is abnormal development or growth of cells, tissues, or organs (dys- means bad, and -plasia means formation).
- Hyperplasia (high-per-PLAY-zee-ah) is the enlargement of an organ or tissue because of an abnormal increase in the number of cells in the tissues (hypermeans excessive, and -plasia means formation). Contrast hyperplasia with hypertrophy.
- Hypertrophy (high-PER-troh-fee) is a general increase in the bulk of a body part or organ that is due to an

increase in the size, but not in the number, of cells in the tissues (**hyper**- means excessive, and **-trophy** means development). This enlargement is not due to tumor formation. Contrast hypertrophy with *anaplasia* and *hyperplasia*.

#### GLANDS

A **gland** is a group of specialized epithelial cells that are capable of producing secretions. A *secretion* is the substance produced by a gland. The two major types of glands are exocrine and endocrine glands (Figure 2.10).

- Exocrine glands (ECK-soh-krin), such as sweat glands, secrete chemical substances into ducts that lead either to other organs or out of the body (exo- means out of, and -crine means to secrete). See Chapter 12.
- Endocrine glands (EN-doh-krin), which produce hormones, do not have ducts (endo-means within, and -crine means to secrete). These hormones are secreted directly into the bloodstream, which are then transported to organs and structures throughout the body (see Chapter 13).

# Pathology and Procedures of the Glands

- Adenitis (ad-eh-NIGH-tis) is the inflammation of a gland (aden means gland, and -itis means inflammation).
- An adenocarcinoma (ad-eh-noh-kar-sih-NOH-mah) is a malignant tumor that originates in glandular tissue (aden/o means gland, carcin means cancerous, and -oma means tumor). *Malignant* means harmful, capable of spreading, and potentially life threatening.
- An adenoma (ad-eh-NOH-mah) is a benign tumor that arises in, or resembles, glandular tissue (aden means gland, and -oma means tumor). *Benign* means not life threatening.
- Adenomalacia (ad-eh-noh-mah-LAY-shee-ah) is the abnormal softening of a gland (aden/o means gland, and -malacia means abnormal softening). Adenomalacia is the opposite of *adenosclerosis*.
- Adenosis (ad-eh-NOH-sis) is any disease condition of a gland (aden means gland, and -osis means an abnormal condition or disease).
- Adenosclerosis (ad-eh-noh-skleh-ROH-sis) is the abnormal hardening of a gland (aden/o means gland, and -sclerosis means abnormal hardening). Adenosclerosis is the opposite of *adenomalacia*.

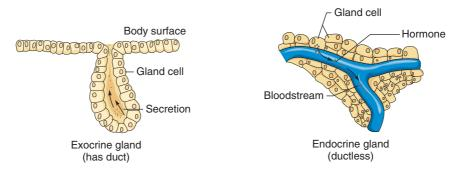

FIGURE 2.10 Exocrine glands secrete their chemical substances into ducts that lead either to other organs or out of the body. Endocrine glands pour their secretions directly into the bloodstream.

An adenectomy (ad-eh-NECK-toh-mee) is the surgical removal of a gland (aden means gland, and -ectomy means surgical removal).

# BODY SYSTEMS AND RELATED ORGANS

A body **organ** is a somewhat independent part of the body that performs a specific function. For purposes of description, the related tissues and organs are described as being organized into body systems with specialized functions. These body systems are explained in Table 2.1.

#### PATHOLOGY

**Pathology** (pah-**THOL**-oh-jee) is the study of the nature and cause of disease that involves changes in structure and function. Pathology also means a condition produced by disease. The word root (combining form) **path/o** and the suffix **-pathy** mean disease; however, they also mean suffering, feeling, and emotion.

- A pathologist (pah-THOL-oh-jist) specializes in the laboratory analysis of tissue samples to confirm or establish a diagnosis (path means disease, and -ologist means specialist). These tissue specimens can be removed in biopsies, during operations, or in postmortem examinations. *Postmortem* means after death and a postmortem examination is also known as an autopsy (AW-top-see).
- Etiology (ee-tee-OL-oh-jee) is the study of the causes of diseases (eti- means cause, and -ology means study of). Disease-producing organisms are discussed further in Chapter 6.

#### **Disease Transmission**

A *pathogen* is a disease-producing microorganism such as a virus. *Transmission* is the spread of a disease. *Contamination* means that a pathogen is possibly present. Contamination occurs through a lack of proper hygiene standards or by failure to take appropriate infection control precautions.

- A communicable disease (kuh-MEW-nih-kuh-bul), also known as a *contagious disease*, is any condition that is transmitted from one person to another either by direct or by indirect contact with contaminated objects. *Communicable* means capable of being transmitted.
- Indirect contact transmission refers to situations in which a susceptible person is infected by contact with a contaminated surface.
- Bloodborne transmission is the spread of a disease through contact with blood or other body fluids that are contaminated with blood. Examples of bloodborne transmission are human immunodeficiency virus (HIV), hepatitis B, and most sexually transmitted diseases (STDs). These disorders are discussed in Chapters 6 and 14.
- Airborne transmission occurs through contact with contaminated respiratory droplets spread by a cough or sneeze. Examples include tuberculosis, flu, colds, and measles (see Chapter 7).
- Food-borne and waterborne transmission, also known as *fecal-oral transmission*, is caused by eating or drinking contaminated food or water that has not been properly treated to remove contamination or kill pathogens that are present (see Chapter 8).

Vector-borne transmission is the spread of certain disease due to the bite of a vector. As used here, the term *vector* describes insects or animals such as flies, mites, fleas, ticks, rats, and dogs that are capable of transmitting a disease. Mosquitoes are the most common vectors, and the diseases they transmit include malaria and West Nile virus.

## **Outbreaks of Diseases**

An **epidemiologist** (**ep**-ih-**dee**-mee-**OL**-oh-jist) is a specialist in the study of outbreaks of disease within a population group (**epi**- means above, **dem** means population, and **-ologist** means specialist).

- Endemic (en-DEM-ick) refers to the ongoing presence of a disease within a population, group, or area (enmeans within, dem means population, and -ic means pertaining to). For example, the common cold is endemic because it is always present within the general population.
- An epidemic (ep-ih-DEM-ick) is a sudden and widespread outbreak of a disease within a specific population group or area (epi- means above, dem means population, and -ic means pertaining to). For example, a sudden widespread outbreak of measles is an epidemic.
- Pandemic (pan-DEM-ick) refers to an outbreak of a disease occurring over a large geographic area, possibly worldwide (pan- means entire, dem means population, and -ic means pertaining to). For example, the worldwide spread of AIDS is pandemic.

#### **Types of Diseases**

- A functional disorder produces symptoms for which no physiological or anatomical cause can be identified.
   For example, a panic attack is a functional disorder (see Chapter 10).
- An iatrogenic illness (eye-at-roh-JEN-ick) is an unfavorable response due to prescribed medical treatment.
   For example, severe burns resulting from radiation therapy are iatrogenic.
- An idiopathic disorder (id-ee-oh-PATH-ick) is an illness without known cause (idi/o means peculiar to the individual, path means disease, and -ic means pertaining to). *Idiopathic* means without known cause.
- An infectious disease (in-FECK-shus) is an illness caused by living pathogenic organisms such as bacteria and viruses (see Chapter 6).

- A nosocomial infection (nos-oh-KOH-mee-al in-FECK-shun) is a disease acquired in a hospital or clinical setting. *Nosocomial* means hospital-acquired. For example, MRSA infections are often spread in hospitals (see Chapter 6).
- An organic disorder (or-GAN-ick) produces symptoms caused by detectable physical changes in the body. For example, chickenpox, which has a characteristic rash, is an organic disorder caused by a virus (see Chapter 6).

#### **Congenital Disorders**

A **congenital disorder** (kon-**JEN**-ih-tahl) is an abnormal condition that exists at the time of birth. *Congenital* means existing at birth. These conditions can be caused by a developmental disorder before birth, prenatal influences, premature birth, or injuries during the birth process.

#### **Developmental Disorders**

A **developmental disorder**, also known as a *birth defect*, can result in an anomaly or malformation such as the absence of a limb or the presence of an extra toe. An **anomaly** (ah-**NOM**-ah-lee) is a deviation from what is regarded as normal.

The term atresia (at-TREE-zee-ah) describes the congenital absence of a normal opening or the failure of a structure to be tubular. For example, an *anal atresia* is the congenital absence of the opening at the bottom end of the anus.

#### **Prenatal Influences**

**Prenatal influences** are the mother's health, behavior, and the prenatal medical care she does, or does not, receive before delivery.

- An example of a problem with the mother's health is an *rubella* infection. Birth defects often develop if a pregnant woman contracts this viral infection early in her pregnancy (see Chapter 6).
- An example of a problem caused by the mother's behavior is fetal alcohol syndrome (FAS) which is caused by the mother's consumption of alcohol during the pregnancy. This resulting condition of the baby is characterized by physical and behavioral traits, including growth abnormalities, mental retardation, brain damage, and socialization difficulties.
- An example of a problem caused by the lack of adequate prenatal medical care is premature delivery or a low birth-weight baby.

#### Premature Birth and Birth Injuries

- Premature birth, which is a birth that occurs earlier than 37 weeks of development, can cause serious health problems because the baby's body systems have not had time to form completely. Breathing difficulties and heart problems are common in premature babies.
- Birth injuries are congenital disorders that were not present before the events surrounding the time of birth. For example, *cerebral palsy*, which is the result of brain damage, can be caused by premature birth or inadequate oxygen to the brain during the birth process (see Chapter 10).

#### AGING

Aging is the normal progression of the life cycle that will eventually end in death. During the latter portion of life, individuals become increasingly at higher risk of developing health problems that are chronic or eventually fatal. As the average life span is becoming longer, a larger portion of the population is affected by such disorders related to aging.

- The study of the medical problem and care of the aged is known as geriatrics (jer-ee-AT-ricks) or as gerontology. Both of these terms have the same meaning; however, geriatrics is the preferred term.
- A physician who specializes in the care of older people is known as a geriatrician (jer-ee-ah-TRISH-un) or as a gerontologist. Both of these terms have the same meaning; however, geriatrician is the preferred term.

#### ABBREVIATIONS RELATED TO THE HUMAN BODY IN HEALTH AND DISEASE

Table 2.2 presents an overview of the abbreviations related to the terms introduced in this chapter. Note: To avoid errors or confusion, always be cautious when using abbreviations.

#### **TABLE 2.2**

ABBREVIATIONS RELATED TO THE HUMAN BODY IN HEALTH AND DISEASE

anterior = A	A = anterior
<b>abdomen</b> = Abd, Abdo	Abd, Abdo = abdomen
anatomy = anat	anat = anatomy
communicable disease = CD	<b>CD</b> = communicable disease
<b>chromosome or chromosomes</b> = CH, chr	<b>CH, chr</b> = chromosome or chromosomes
cytology, cytoplasm = cyt	<b>cyt</b> = cytology, cytoplasm
dorsal = D	D = dorsal
epidemic = epid	epid = epidemic
<b>hemophilia</b> = HEM, hemo	HEM, hemo = hemophilia
<b>histology</b> = HIS, Histo, histol	HIS, Histo, histol = histology
physiology, posterior = P	<b>P</b> = physiology, posterior
umbilical = umb	<b>umb</b> = umbilical
ventral = V, vent, ventr	V, vent, ventr = ventral

# LEARNING EXERCISES

## MATCHING WORD PARTS 1

Write the correct answer in the middle column.

	Definition	Correct Answer	Possible Answers
2.1.	fat		aden/o
2.2.	front		adip/o
2.3.	gland		anter/o
2.4.	specialist		-ologist
2.5.	study of		-ology

#### MATCHING WORD PARTS 2

Write the correct answer in the middle column.

	Definition	Correct Answer	Possible Answers
2.6.	cell		caud/o
2.7.	head		cephal/o
2.8.	lower part of the body		cyt/o
2.9.	out of		endo-
2.10	within		exo-

#### MATCHING WORD PARTS 3

Write the correct answer in the middle column.

	Definition	Correct Answer	Possible Answers
2.11.	back .		hist/o
2.12.	control		path/o

2.13.	disease, suffering, emotion			-plasia	
2.14.	formation			poster/o	
2.15.	tissue			-stasis	
DEFI	NITIONS				
Selec	t the correct answer and write	it on the line provided.			
2.16.	A/An	An is acquired in a hospital setting.			
	iatrogenic illness	idiopathic disease	nosocomial infection	organic disorder	
2.17.	When a		is inherited from c	only one parent, the	
	offspring will have that genetic	condition or characteristic.			
	dominant gene	genome	recessive gene	recessive trait	
2.18.	The		contains the major org	gans of digestion.	
	abdominal cavity	cranial cavity	dorsal cavity	pelvic cavity	
2.19.	The term means the direction toward or nearer the midline.				
	distal	lateral	medial	proximal	
2.20.	2.20. The primary role of the undifferentiated cells is to				
	maintain and repair the tissue in which they are found.				
	adult stem	cord blood	embryonic stem	hemopoietic	
2.21.	The genetic disorder		is cha	racterized by a missing	
	digestive enzyme.				
	Down syndrome	Huntington's disease	phenylketonuria	Tay-Sachs disease	
2.22.	2. The inflammation of a gland is known as				
	adenectomy	adenitis	adenoma	adenosis	
2.23.	The		is the outer layer of th	e peritoneum that lines the	
	interior of the abdominal wall.				
	mesentery	parietal peritoneum	retroperitoneum	visceral peritoneum	

44	CHAPTER 2						
2 24	А	is fundamental physic	al and functional uni	it of heredity			
2.24.	cell	gamete	gene	genome			
2.25	The study of the structure	a composition and function	of tissues is known				
2.25.	The study of the structur	The study of the structure, composition, and function of tissues is known as					
	anatomy	cytology	histology	physiology			
Mat	CHING <b>R</b> EGIONS OF THI	E THORAX AND ABDOMEN					
Write	the correct answer in the	e middle column.					
	Definition	Correct An	swer	Possible Answers			
2.26.	above the stomach			epigastric region			
2.27.	belly button area			hypochondriac region			
2.28.	below the ribs			hypogastric region			
2.29.	below the stomach			iliac region			
2.30.	hipbone area			umbilicus region			
Wн	CH Word?						
Selec	t the correct answer and	write it on the line provided.					
2.31.	The term	refers to the e	ntire lower portion o	f the abdomen.			
	inguinal	umbilicus					
2.32.	The study of how traits a	re transferred from parents t	o their children and	the role of genes in health and disease			
	is known as						
	cytology	genetics					
2.33.	A specialist in the study	of the outbreaks of disease is	a/an				
	epidemiologist	pathologist					
2.34.	The		excrete the	rir secretions through ducts.			
	endocrine glands	exocrine glands					
2.35.	The location of the stomach is to the diaphragm.						
	inferior	superior					

#### **SPELLING COUNTS**

Find the misspelled word in each sentence. Then write that word, spelled correctly, on the line provided.

2.36. The mesantry is a fused double layer of the parietal peritoneum.

- 2.37. Hemaphilia is a group of hereditary bleeding disorders in which one of the factors needed to clot the blood is missing.
- 2.38. Hypretrophy is a general increase in the bulk of a body part or organ due to an increase in the size, but not in the number, of cells in the tissues.
- 2.39. The protective covering for all of the internal and external surfaces of the body is formed by epithealial tissues. \_\_\_\_\_
- 2.40. An abnomolly is any deviation from what is regarded as normal.

#### MATCHING PATHOLOGY OF TISSUE FORMATION

Write the correct answer in the middle column.

Definition	Correct Answer	Possible Answers
2.41. the abnormal development		anaplasia
of tissues and cells		
2.42. a change in the structure of cells		aplasia
and in their orientation to each		
other		
2.43. an abnormal increase in the		dysplasia
number of normal cells in		
normal arrangement in a tissue		
2.44. incomplete development of an		hyperplasia
organ or tissue		
2.45. the defective development or		hypoplasia
congenital absence of an organ		
or tissue		

# TERM SELECTION

Select	t the correct answer and write	it on the line provided.				
2.46.	The term meaning situated n	earest the midline or beginnir	g of a body structure is	·		
	distal	lateral	medial	proximal		
2.47.	The term meaning situated in	the back is	·			
	anterior	posterior	superior	ventral		
2.48.	The body is divided into ante	rior and posterior portions by	the	plane.		
	frontal	horizontal	sagittal	transverse		
2.49.	The body is divided into equa	al vertical left and right halves	by the	plane.		
	coronal	midsagittal	sagittal	transverse		
2.50.	Part of the elbow is formed b	y the	end of the humerus.			
	distal	lateral	medial	proximal		
SENT	TENCE COMPLETION					
Write	the correct term on the line p	provided.				
2.51.			is a genetic abnormality that	is associated with a		
	characteristic facial appearance, cognitive impairment, and physical abnormalities such as heart valve disease.					

2.52. The study of the functions of the structures of the body is known as \_\_\_\_\_\_.

2.53. The heart and the lungs are surrounded and protected by the \_\_\_\_\_\_ cavity.

2.54. An unfavorable response to prescribed medical treatment, such as severe burns resulting from radiation therapy, is known as a/an \_\_\_\_\_\_ illness.

2.55. The genetic structures located within the nucleus of each cell are known as \_\_\_\_\_\_. These structures are made up of the DNA molecules containing the body's genes.

#### WORD SURGERY

Divide each term into its component word parts. Write these word parts, in sequence, on the lines provided. When necessary use a slash (/) to indicate a combining vowel. (You may not need all of the lines provided.)

2.56. An **adenectomy** is the surgical removal of a gland.

2.57. Hormones are secreted directly into the bloodstream by the endocrine glands.

\_\_\_\_\_

2.58. A histologist is a specialist in the study of the organization of tissues at all levels.

2.59. The term **retroperitoneal** means located behind the peritoneum.

2.60. A pathologist specializes in the laboratory analysis of tissue samples to confirm or establish a diagnosis.

2.61. The study of the causes of diseases is known as etiology.

\_

2.62. The term **homeostasis** means maintaining a constant internal environment.

\_\_\_\_\_

\_\_\_\_\_

2.63. A pandemic is an outbreak of a disease occurring over a large geographic area, possibly worldwide.

\_\_\_\_\_

- 2.64. The **epigastric** region is located above the stomach.
- 2.65. An **idiopathic** disorder is an illness without known cause.

#### **CLINICAL CONDITIONS**

Write the correct answer on the line provided.

2.66. Mr. Tseng died of cholera during a sudden and widespread outbreak of this disease in his village. Such an outbreak

is described as being a/an \_\_\_\_\_.

#### 48 CHAPTER 2

2.67.	Brenda	Farmer's	doctor	could	not find	any	physical	changes	to	explain	her	symptoms.	The	doctor	refers	to	this
	as a/an				(	lisoro	ler.										

2.68.	Gerald Car	lson was	infected v	with hepatitis	B through	tra	nsmission.

- 2.69. In order to become a specialist in the structure and functions of cells, Lee Wong signed up for courses
  - in \_\_\_\_\_ .

2.70. Malaria and the West Nile virus are spread by mosquitoes. This is known as \_\_\_\_\_\_-

\_\_\_\_\_ transmission.

- 2.71. Jose Ortega complained of pain in the lower right area of his abdomen. Using the system that divides the abdomen into four sections, his doctor recorded the pain as being in the lower right \_\_\_\_\_\_.
- 2.72. Ralph Jenkins was very sick after drinking contaminated water during a camping trip. His doctor says that he contracted the illness through \_\_\_\_\_\_ transmission.
- 2.73. Tracy Ames has a bladder inflammation. This organ of the urinary system is located in the \_\_\_\_\_\_ cavity.
- 2.74. Mrs. Reynolds was diagnosed as having inflammation of the peritoneum. The medical term for this condition

is \_\_\_\_\_ .

2.75. Ashley Goldberg is fascinated by genetics. She wants to specialize in this field and is studying to become a/an \_\_\_\_\_\_\_\_.

#### WHICH IS THE CORRECT MEDICAL TERM?

Select the correct answer and write it on the line provided.

\_\_\_\_\_ region.

2.76. Debbie Sanchez fell against a rock and injured her left hip and upper leg. This area is known as the left

hypochondriac	iliac	lumbar	umbilical
2.77. A	is the complete s	set of genetic information of a	n individual.
cell	gamete	gene	genome

2.78.	An	is a malignant tumor that originates in glandular tissue.					
	adenocarcinoma	adenitis	adenoma	adenosis			
2.79.	79. Nerve cells and blood vessels are surrounded and supported by connective ti						
	adipose	epithelial	liquid	loose			
2.80.	Maternal alcohol consumpt	ion during pregnancy can c	cause				
	cerebral palsy	Down syndrome	fetal alcohol syndrome	genetic disorders			

#### CHALLENGE WORD BUILDING

These terms are *not* found in this chapter; however, they are made up of the following familiar word parts. If you need help in creating the term, refer to your medical dictionary.

<b>gastr</b> / <b>o</b> = stomach	- <b>algia</b> = pain
<b>laryng/o</b> = larynx	-ectomy = surgical removal
<b>my/o</b> = muscle	-itis = inflammation
<b>nephr/o</b> = kidney	-osis = abnormal condition or disease
<b>neur/o</b> = nerve	-plasty = surgical repair

2.81. The term meaning the surgical repair of a muscle is \_\_\_\_\_\_.

2.82. The term meaning muscle pain is \_\_\_\_\_\_.

2.83. The term meaning an abnormal condition of the stomach is \_\_\_\_\_\_

2.84. The term meaning inflammation of the larynx is \_\_\_\_\_\_.

2.85. The term meaning the surgical removal of part of a muscle is a/an \_\_\_\_\_\_

2.86. The term meaning pain in the stomach is \_\_\_\_\_\_.

2.87. The term meaning surgical removal of the larynx is \_\_\_\_\_\_.

2.88. The term meaning an abnormal condition of the kidney is \_\_\_\_\_\_.

2.89. The medical term meaning surgical repair of a nerve is \_\_\_\_\_\_.

2.90. The term meaning inflammation of the kidney is \_\_\_\_\_\_.

#### 50 CHAPTER 2

#### LABELING EXERCISES

Identify the numbered items in the accompanying figures.

2.91.	This is the right	region.
2.92.	This is the	_ region.
2.93.	This is the	_ region.
2.94.	This is the left	region.
2.95.	This is the left	region.

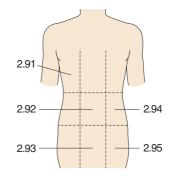

- 2.96. This is the \_\_\_\_\_ plane, which is also known as the midline.
- 2.97. This is the \_\_\_\_\_\_ surface,

which is also known as the ventral surface.

2.98. This arrow is pointing in a/an

\_\_\_\_\_ direction.

2.99. This is the \_\_\_\_\_\_ surface,

which is also known as the dorsal surface.

2.100. This is the \_\_\_\_\_ plane,

which is also known as the coronal plane.

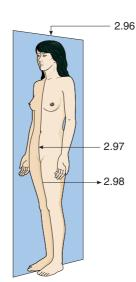

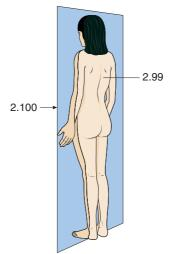

# THE HUMAN TOUCH: CRITICAL THINKING EXERCISE

The following story and questions are designed to stimulate critical thinking through class discussion or as a brief essay response. There are no right or wrong answers to these questions.

The sign read in the fifth floor restroom read, "Dirty hands spread disease. Always use soap." Dave rinsed his hands with water, gave his hair a quick "finger-comb," and then rushed into the hallway, already late for biology class.

There was an overwhelming smell as he entered the classroom, and he could immediately tell why: on each counter was sitting the day's project, a fetal pig. "Do these things have to stink?" he asked his teacher. "Well, Dave, if they didn't 'stink' of the formaldehyde, they would be rotting and could be spreading diseases. Now let's get started," the teacher said. At the end of class period, they were told, "Be sure to wash your hands thoroughly before leaving this classroom."

This reminded Dave of the lectures they had earlier in the semester about diseases caused by pathogens and how these diseases are spread. As he looked around the classroom, Dave was aware of the other students. Most were gathering up their books to go directly to lunch without washing their hands, Gail and Susan were sharing a bottle of water, Beth was rubbing her eyes, and Jim was coughing without covering his mouth! Suddenly, Dave had a mental image of pathogens everywhere: lying on hands and counter tops, floating in the air—and all of these pathogens were looking for someone to infect! Dave shook his head to get rid of this mental image. Then he went to the sink and carefully washed his hands again—this time with soap.

#### **Suggested Discussion Topics**

- **1.** Identify and discuss the examples of the potential disease transmission methods that are included in Dave's story and describe what should have been done to eliminate these risks.
- **2.** Describe how bloodborne, airborne, and food-borne diseases are transmitted and give an example of each type of transmission.
- **3.** Discuss what might happen in a school if a cafeteria worker has a food-borne disease, and after a trip to the lavatory, did not wash his or her hands. Instead, the worker went right back to work without putting on gloves, preparing salads and putting fresh fruit out for lunch.
- **4.** When treating a bloody wound the caregiver is required to wear protective gloves. Discuss the possible reasons for this. Is this step taken to protect the patient against diseases on the caregiver's hands? Is this step required to protect the caregiver from a bloodborne disease that the patient might have?

# Word Part Review

In the first two chapters of your textbook, you were introduced to many word parts. The next 14 chapters cover the body systems. You will find that mastering this information is much easier if you have already learned *at least* the word parts in these first two chapters.

This special section, which is divided into two parts, is designed to reinforce your knowledge of these word parts and to confirm your mastery of them.

- The Word Part Practice Session includes 50 questions to provide additional word part practice, as well as opportunities to combine vowels correctly and build unfamiliar terms based on familiar word parts.
- The Post-Test that follows includes 50 questions designed to enable you to evaluate your mastery of these word parts. If you are having problems here, now is the time to ask your teacher for help.

# WORD PART PRACTICE SESSION

# **MATCHING PREFIXES #1**

Write the correct answer in the middle column.

	Definition	<b>Correct</b> Answer	Possible Answers
WP.1.	bad, difficult, painful		intra-
WP.2.	between, among		hyper-
WP.3.	deficient, decreased		inter-
WP.4.	excessive, increased		hypo-
WP.5.	within, inside		dys-

MATCHING PREFIXES #2

Write the correct answer in the middle column.

	Definition	Correct Answer	Possible Answers
WP.6.	above, excessive		pre-
WP.7.	before		peri-

WP.8.	many	 poly-
WP.9.	surrounding	 sub-
WP.10.	under, less, below	 supra-

# MATCHING SUFFIXES #1

Write the correct answer in the middle column.

Definition	<b>Correct Answer</b>	<b>Possible Answers</b>
WP.11. inflammation		-algia
WP.12. pain, suffering		-centesis
WP.13. the process of producing		
a picture or record		-ectomy
WP.14. surgical puncture to		-itis
remove fluid		
WP.15. surgical removal		-graphy

# MATCHING SUFFIXES #2

Write the correct answer in the middle column.

Definition	Correct Answer	<b>Possible Answers</b>
WP.16. surgical repair		-dynia
WP.17. abnormal softening		-malacia
WP.18. pain		-necrosis
WP.19. tissue death		-oma
WP.20. tumor or neoplasm		-plasty

# MATCHING SUFFIXES #3

Write the correct answer in the middle column.

	Definition	<b>Correct Answer</b>	<b>Possible Answers</b>
WP.21.	abnormal condition, disease		-ac
WP.22.	abnormal hardening		-ostomy

WP.23. cutting, surgical incision		-osis
WP.24. pertaining to		-otomy
WP.25. surgical creation of an opening		-sclerosis

#### **MATCHING SUFFIXES #4**

Write the correct answer in the middle column.

Definition	<b>Correct Answer</b>	Possible Answers
WP.26. abnormal flow, discharge		-rrhagia
WP.27. abnormal tightening or		-rrhaphy
narrowing		
WP.28. bleeding		-rrhea
WP.29. rupture		-rrhexis
WP.30. to suture		-stenosis

# TRUE/FALSE

If the statement is true, write **True** on the line. If the statement is false, write **False** on the line.

- WP.31. \_\_\_\_\_ myc/o means mucous.
- WP.32. \_\_\_\_\_ peri- means surrounding.
- WP.33. \_\_\_\_\_ hyper- means below, under, decreased.
- WP.34. \_\_\_\_\_ ather/o means plaque or fatty substance.
- WP.35. \_\_\_\_\_\_ -gram means the process of producing a picture or record.
- WP.36. \_\_\_\_\_ arthr/o means joint.
- WP.37. \_\_\_\_\_ -ologist means study of.
- WP.38. \_\_\_\_\_\_ -megaly means enlargement.
- WP.39. \_\_\_\_\_\_ -centesis means to see or a visual examination.

# WORD BUILDING

Write the word you created on the line provided.

WP.40. The term \_\_\_\_\_\_ means the surgical repair of the nose. (rhin/o means nose.)

WP.41. The term \_\_\_\_\_\_ means the surgical removal of a kidney. (nephr/o means kidney.)

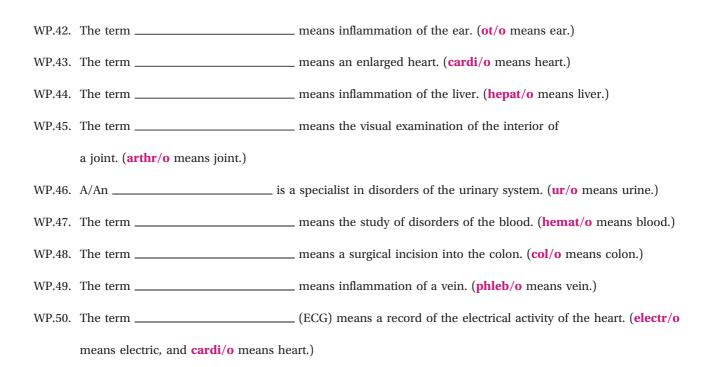

# WORD PART POST-TEST

Write the word part on the line provided.

PT.1.	The suffix meaning surgical removal is
PT.2.	The prefix meaning under, less, or below is
PT.3.	The suffix meaning surgical repair is
PT.4.	The combining form meaning fungus is
PT.5.	The combining form meaning joint is
PT.6.	The combining form meaning muscle is
PT.7.	The prefix meaning between, among is
PT.8.	The combining form meaning bone marrow <i>or</i> spinal cord is
PT.9.	The suffix meaning to see or a visual examination is
PT.10.	The suffix meaning the study of is

# MATCHING WORD PARTS #1

Write the correct answer in the middle column.

Definition	<b>Correct Answer</b>	Possible Answers
PT.11. tumor		arteri/o
PT.12. surgical suturing		-oma
PT.13. surrounding		peri-
PT.14. rupture		-rrhaphy
PT.15. artery		-rrhexis

# MATCHING WORD PARTS #2

Write the correct answer in the middle column.

Definition	<b>Correct Answer</b>	Possible Answers
PT.16. abnormal hardening		-itis
PT.17. bad, difficult, painful		-ostomy
PT.18. inflammation		-osis
PT.19. surgical creation of an opening		dys-
PT.20. abnormal condition or disease		-sclerosis

# TRUE/FALSE

If the statement is true, write **True** on the line. If the statement is false, write **False** on the line.

- PT.21. \_\_\_\_\_ The combining form hem/o means blood.
- PT.22. \_\_\_\_\_ The suffix -algia means pain.
- PT.23. \_\_\_\_\_ The combining form **oste/o** means bone.
- PT.24. \_\_\_\_\_ The prefix hyper- means deficient or decreased.
- PT.25. \_\_\_\_\_ The combining form **rhin/o** means nose.
- PT.26. \_\_\_\_\_ Tonsillitis is an inflammation of the tonsils.
- PT.27. \_\_\_\_\_ A myectomy is a surgical incision into a muscle.
- PT.28. \_\_\_\_\_ Gastralgia is pain in the stomach.
- PT.29. \_\_\_\_\_ A gerontologist specializes in the diseases of women.
- PT.30. \_\_\_\_\_ The combining form cyan/o means gray.

# Word Building

Write the word you created on the line provided.	
Regarding Nerves (neur/o means nerve)	
PT.31. A surgical incision into a nerve is a/an	
PT.32. The study of the nervous system is known as	·
PT.33. The surgical repair of a nerve or nerves is a/an	
PT.34. The term meaning to suture the ends of a severed nerve is	
PT.35. Abnormal softening of the nerves is called	
PT.36. A specialist in diagnosing and treating disorders of the nervo	us system is a/an
PT.37. The term meaning inflammation of a nerve or nerves is	<i>.</i>
Relating to Blood Vessels (angi/o means relating to the blood ves	ssels)
PT.38. The death of the walls of blood vessels is	
PT.39. The abnormal hardening of the walls of blood vessels is	
PT.40. The abnormal narrowing of a blood vessel is	
PT.41. The surgical removal of a blood vessel is a/an	
PT.42. The process of recording a picture of blood vessels is called	1
Missing Words	
Write the missing word on the line provided.	
PT.43. The surgical repair of an artery is a/an	(arteri/o means artery.)
PT.44. The medical term meaning inflammation of the larynx is _	
(laryng/o means larynx.)	
PT.45. The surgical removal of all or part of the colon is a/an	(col/o means colon.)
PT.46. The abnormal softening of muscle tissue is	(my/o means muscle.)
PT.47. The term meaning any abnormal condition of the stomach	is
(gastr/o means stomach.)	
PT.48. The term meaning the study of the heart is	(cardi/o means heart.)
PT.49. The term meaning inflammation of the colon is	(col/o means colon.)
PT.50. The term meaning a surgical incision into a vein is	( <b>phleb/o</b> means vein.)

CHAPTER

# The Skeletal System

# Overview of Structures, Combining Forms, and Functions of the Skeletal System

Major Structures	Related Combining Forms	PRIMARY FUNCTIONS
Bones	oss/e, oss/i, oste/o, ost/o	Act as the framework for the body, protect the internal organs, and store the mineral calcium.
Bone Marrow	<b>myel/o</b> (also means spinal cord)	Red bone marrow forms some blood cells.Yellow bone marrow stores fat.
Cartilage	chondr/o	Creates a smooth surface for motion within the joints and protects the ends of the bones.
Joints	arthr/o	Work with the muscles to make a variety of motions possible.
Ligaments	ligament/o	Connect one bone to another.
Synovial Membrane	synovi/o, synov/o	Forms the lining of synovial joints and secretes synovial fluid.
Synovial Fluid	synovi/o, synov/o	Lubricant that makes smooth joint movements possible.
Bursa	burs/o	Cushions areas subject to friction during movement.

# VOCABULARY RELATED TO THE SKELETAL SYSTEM

This list contains essential word parts and medical terms for this chapter. These terms are pronounced on the student StudyWARE<sup>TM</sup> CD-ROM and Audio CDs that are available for use with this text. These and the other important **primary terms** are shown in boldface throughout the chapter. *Secondary terms*, which appear in *orange* italics, clarify the meaning of primary terms.

# Word Parts

- ankyl/o
- arthr/o
- chondr/o
- cost/o
- crani/o
- -desis
- kyph/o
- lord/o
- -lysis
- myel/o
- oss/e, oss/i, ost/o, oste/o
- scoli/o
- spondyl/o
- synovi/o, synov/o
- um -um

# **Medical Terms**

- acetabulum (ass-eh-TAB-you-lum)
- □ allogenic (al-oh-JEN-ick)
- ankylosing spondylitis (ang-kih-LOH-sing spon-dih-LYE-tis)
- arthrodesis (ar-throh-DEE-sis)
- arthrolysis (ar-THROL-ih-sis)
- arthroscopy (ar-THROS-koh-pee)
- autologous (aw-TOL-uh-guss)
- Chondroma (kon-DROH-mah)
- Chondromalacia (kon-droh-mah-LAY-shee-ah)
- **comminuted fracture** (KOM-ih-newt-ed)
- □ compression fracture
- **costochondritis** (kos-toh-kon-DRIGH-tis)
- **craniostenosis** (kray-nee-oh-steh-NOH-sis)
- **crepitation** (krep-ih-TAY-shun)
- ☐ dual x-ray absorptiometry (ab-sorp-shee-OM-eh-tree)
- ☐ fibrous dysplasia (dis-PLAY-see-ah)
- ☐ hallux valgus (HAL-ucks VAL-guss)
- hemarthrosis (hem-ar-THROH-sis)

- hemopoietic (hee-moh poy-ET-ick)
- ☐ internal fixation
- **juvenile rheumatoid arthritis (ROO**-mah-toyd ar-**THRIGH**-tis)
- kyphosis (kye-FOH-sis)
- laminectomy (lam-ih-NECK-toh-mee)
- lordosis (lor-DOH-sis)
- lumbago (lum-BAY-goh)
- □ malleolus (mal-LEE-oh-lus)
- **manubrium** (mah-**NEW**-bree-um)
- **metacarpals** (met-ah-**KAR**-palz)
- metatarsals (met-ah-TAHR-salz)
- **myeloma** (**my**-eh-**LOH**-mah)
- open fracture
- □ orthopedic surgeon (or-thoh-PEE-dick)
- orthotic (or-THOT-ick)
- **osteitis** (oss-tee-EYE-tis)
- osteoarthritis (oss-tee-oh-ar-THRIGH-tis)
- □ osteochondroma (oss-tee-oh-kon -DROH-mah)
- osteoclasis (oss-tee-OCK-lah-sis)
- osteomalacia (oss-tee-oh-mah-LAY-shee-ah)
- **osteomyelitis** (**oss**-tee-oh-**my**-eh-**LYE**-tis)
- osteonecrosis (oss-tee-oh-neh-KROH-sis)
- osteopenia (oss-tee-oh-PEE-nee-ah)
- **osteoporosis** (**oss**-tee-oh-poh-**ROH**-sis)
- □ osteoporotic hip fracture (oss-tee-oh-pah-ROT-ick)
- **osteorrhaphy** (oss-tee-OR-ah-fee)
- **Paget's disease (PAJ**-its)
- □ pathologic fracture
- percutaneous vertebroplasty (per-kyou-TAY-neeus VER-tee-broh-plas-tee)
- periostitis (pehr-ee-oss-TYE-tis)
- **podiatrist** (poh-**DYE**-ah-trist)
- **prosthesis** (pros-**THEE**-sis)
- ☐ **rheumatoid arthritis** (**ROO**-mah-toyd ar-**THRIGH**-tis)
- □ rickets (RICK-ets)
- **scoliosis** (skoh-lee-OH-sis)
- Spina bifida (SPY-nah BIF-ih-dah)
- □ spiral fracture
- **spondylolisthesis** (spon-dih-loh-liss-THEE-sis)
- **spondylosis** (**spon**-dih-**LOH**-sis)
- subluxation (sub-luck-SAY-shun)
- synovectomy (sin-oh-VECK-toh-mee)
- vertebrae (VER-teh-bray)

# 

On completion of this chapter, you should be able to:

- 1. Identify and describe the major functions and structures of the skeletal system.
- 2. Describe three types of joints.
- 3. Differentiate between the axial and appendicular skeletons.
- 4. Identify the medical specialists who treat disorders of the skeletal system.
- 5. Recognize, define, spell, and pronounce terms related to the pathology and the diagnostic and treatment procedures of the skeletal system.

# STRUCTURES AND FUNCTIONS OF THE SKELETAL SYSTEM

The **skeletal system** consists of the bones, bone marrow, cartilage, joints, ligaments, synovial membrane, synovial fluid, and bursa. This body system also has many important functions:

- Bones act as the framework of the body.
- Bones support and protect the internal organs.
- Joints work in conjunction with muscles, ligaments, and tendons, making possible the wide variety of body movements. (Muscles and tendons are discussed in Chapter 4.)
- Calcium, which is required for normal nerve and muscle function, is stored in bones.
- Red bone marrow, which has an important function in the formation of blood cells, is located within spongy bone.

# THE STRUCTURE OF BONES

Bone is the form of connective tissue that is the second hardest tissue in the human body. Only dental enamel is harder than bone.

# The Tissues of Bone

Although it is a dense and rigid tissue, bone is also capable of growth, healing, and reshaping itself (Figure 3.1).

- Periosteum (pehr-ee-OSS-tee-um) is the tough, fibrous tissue that forms the outermost covering of bone (perimeans surrounding, oste means bone, and -um is a noun ending).
- **Compact bone** is the dense, hard, and very strong bone that forms the protective outer layer of bones.

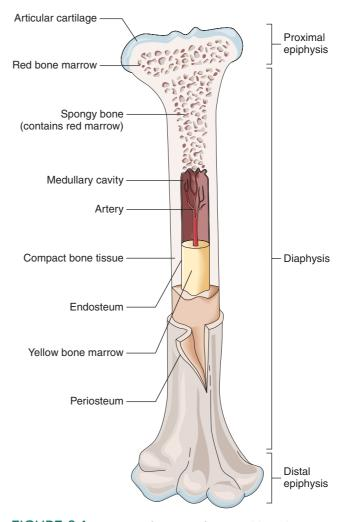

FIGURE 3.1 Anatomic features of a typical long bone.

- Spongy bone is lighter, and not as strong, as compact bone. This type of bone is commonly found in the ends and inner portions of long bones such as the femur. Red bone marrow is located within this spongy bone.
- The medullary cavity (MED-you-lehr-ee) is located in the shaft of a long bone and is surrounded by compact

bone. *Medullary* means pertaining to the inner section.

The endosteum (en-DOS-tee-um) is the tissue that lines the medullary cavity (end- means within, oste means bone, and -um is a noun ending).

# **Bone Marrow**

- Red bone marrow, which is located within the spongy bone, is hemopoietic tissue that manufactures red blood cells, hemoglobin, white blood cells, and thrombocytes. These types of cells are discussed in Chapter 5. Hemopoietic (hee-moh poy-ET-ick) means pertaining to the formation of blood cells (hem/o means blood, and -poietic means pertaining to formation). This term is also spelled *hematopoietic*.
- Yellow bone marrow, which functions as a fat storage area, is composed chiefly of fat cells and is located in the medullary cavity.

# Cartilage

- Cartilage (KAR-tih-lidj) is the smooth, rubbery, blue-white connective tissue that acts as a shock absorber between bones. Cartilage, which is more elastic than bone, also makes up the flexible parts of the skeleton such as the outer ear and the tip of the nose.
- Articular cartilage (ar-TICK-you-lar KAR-tih-lidj) covers the surfaces of bones where they come together to form joints. This cartilage makes smooth joint movement possible and protects the bones from rubbing against each other (see Figures 3.1 and 3.4).
- The meniscus (meh-NIS-kus) is the curved fibrous cartilage found in some joints, such as the knee and the temporomandibular joint of the jaw (see Figure 3.5).

# **Anatomic Landmarks of Bones**

- The diaphysis (dye-AF-ih-sis) is the shaft of a long bone (see Figure 3.1).
- The epiphysis (eh-PIF-ih-sis), which is covered with articular cartilage, is the wide end of a long bone. The *proximal epiphysis* is the end of the bone located nearest to the midline of the body. The *distal epiphysis* is the end of the bone located farthest away from the midline.

- A foramen (foh-RAY-men) is an opening in a bone through which blood vessels, nerves, and ligaments pass (plural, *foramina*). For example, the spinal cord passes through the *foramen magnum* of the occipital bone.
- A process is a normal projection on the surface of a bone that serves as an attachment for muscles and tendons. For example, the *mastoid process* is the bony projection located on temporal bones just behind the ears (see Figure 3.7).

# JOINTS

**Joints**, which are also known as *articulations*, are the place of union between two or more bones. Joints are classified according to either their construction or based on the degree of movement they allow.

# **Fibrous Joints**

**Fibrous joints**, consisting of inflexible layers of dense connective tissue, hold the bones tightly together. In adults these joints, which are also known as *sutures*, do not allow any movement (see Figure 3.7). In newborns and very young children some fibrous joints are movable before they have solidified.

The fontanelles (fon-tah-NELLS), also known as the soft spots, are normally present on the skull of a newborn (Figure 3.2). These flexible soft spots facilitate the passage of the infant through the birth canal. They also allow for the growth of the skull during the first year. As the child matures, and the sutures close, the fontanelles gradually harden.

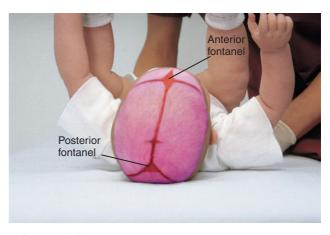

FIGURE 3.2 Fontanelles of an infant's skull provide the flexibility required during birth and the first year of growth.

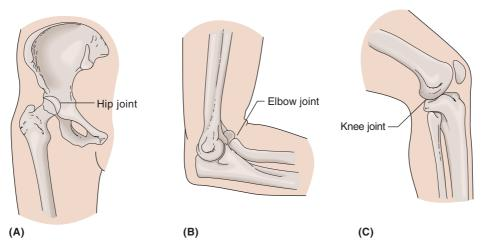

FIGURE 3.3 Examples of synovial joints. (A) Ball and socket joint of the hip. (B) Hinge joint of the elbow. (C) Hinge joint of the knee.

# **Cartilaginous Joints**

**Cartilaginous joints (kar**-tih-**LADJ**-ih-nus) allow only slight movement and consist of bones connected entirely by cartilage. Examples include:

- Cartilaginous joints, such as where the ribs connect to the sternum (breast bone), are shown in Figure 3.10. These joints allow movement during breathing.
- The pubic symphysis (PEW-bick SIM-fih-sis) is the cartilaginous joint known that allows some movement to facilitate childbirth. This joint is located between the pubic bones in the anterior (front) of the pelvis as shown in Figure 3.14.

# **Synovial Joints**

A **synovial joint** (sih-**NOH**-vee-al) is created where two bones articulate to permit a variety of motions. As used here the term *articulate* means to come together. These joints are also described based on their type of motion (Figure 3.3).

- Ball and socket joints, such as the hips and shoulders, allow a wide range of movement in many directions (Figure 3.3A).
- *Hinge joints*, such as the knees and elbows, are synovial joints that allow movement primarily in one direction or plane (Figure 3.3B and 3.3C).

## **Components of Synovial Joints**

**Synovial joints** consist of several components that make complex movements possible (Figure 3.4).

The synovial capsule is the outermost layer of strong fibrous tissue that resembles a sleeve as it surrounds the joint.

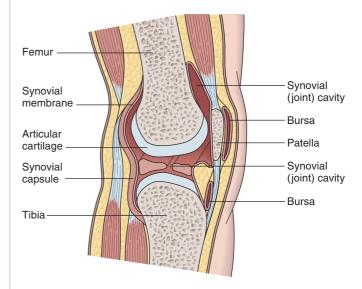

FIGURE 3.4 A lateral view of the knee showing the structures of a *synovial joint* and *bursa*.

- **Synovial membrane** lines the capsule and secretes synovial fluid.
- Synovial fluid, which flows within the synovial cavity, acts as a lubricant to make the smooth movement of the joint possible.
- Ligaments (LIG-ah-mentz) are bands of fibrous tissue that form joints by connecting one bone to another bone, or joining a bone to cartilage. Complex hinge joints, such as the knee, are made up of a series of ligaments that permit movement in different directions (see Figure 3.5).
- A bursa (BER-sah) is a fibrous sac that acts as a cushion to ease movement in areas that are subject to friction

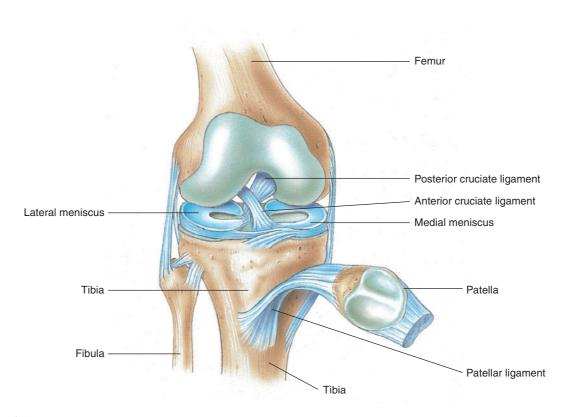

FIGURE 3.5 Major ligaments of the knee. This anterior view of the knee shows the complex system of ligaments that make its movements possible.

such as in the shoulder, elbow, and knee joints where a tendon passes over a bone (plural, *bursae*).

# THE SKELETON

The typical adult human skeleton consists of approximately 206 bones as shown in Figure 3.6. Depending upon the age of the individual, the exact number of ranges from 206 to 350 bones. For descriptive purposes, the skeleton is divided into the axial and appendicular skeletal systems.

# **Axial Skeleton**

The **axial skeleton** protects the major organs of the nervous, respiratory, and circulatory systems. *Axial* means pertaining to an axis, which is an imaginary line that runs lengthwise through the center of the body.

The axial skeleton consists of 80 bones including those of the skull; the ribs, sternum, and thoracic vertebrae of the thoracic cavity; and the other vertebrae of the spinal column.

# **Appendicular Skeleton**

The **appendicular skeleton** makes body movement possible and also protects the organs of digestion, excretion, and

reproduction. The term *appendicular* means referring to an appendage. An *appendage* is anything that is attached to a major part of the body.

The appendicular skeleton consists of 126 bones that are organized into the *upper extremities* (shoulders, arms, forearms, wrists, and hands) and the *lower extremities* (hips, thighs, legs, ankles, and feet).

# **Bones of the Skull**

The **skull** consists of the eight bones that form the cranium, 14 bones that form the face, and six bones in the middle ear. As you study the following bones of the skull, refer to Figures 3.7 and 3.8.

# Bones of the Cranium

The **cranium** (**KRAY**-nee-um), which is made up of the following eight bones, is the portion of the skull that encloses the brain (**crani** means skull, and **-um** is a noun ending).

- The **frontal bone** forms the forehead.
- The two parietal bones (pah-RYE-eh-tal) form most of the roof and upper sides of the cranium.
- The occipital bone (ock-SIP-ih-tal) forms the posterior floor and walls of the cranium.

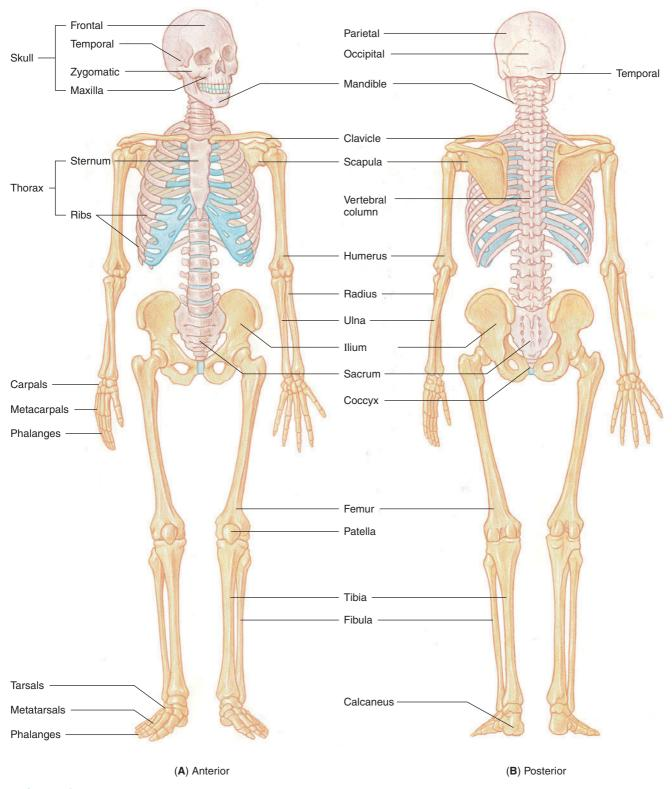

FIGURE 3.6 Anterior and posterior views of the human skeleton.

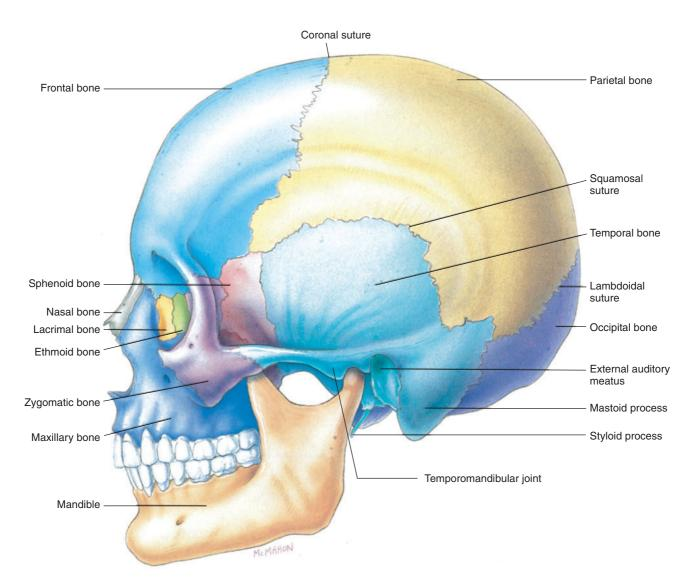

FIGURE 3.7 Lateral view of the adult human skull.

- The two **temporal bones** form the sides and base of the cranium.
- The sphenoid bone (SFEE-noid) forms part of the base of the skull and parts of the floor and sides of the orbit. The *orbit* is the bony socket that surrounds and protects the eyeball.
- The ethmoid bone (ETH-moid) forms part of the posterior portion of the nose, the orbit, and the floor of the cranium.

# **Auditory Ossicles**

The six tiny bones of the middle ear, known as the **auditory ossicles** (**OSS**-ih-kulz), are discussed in Chapter 11.

The external auditory meatus (mee-AY-tus), which is located in the temporal bone on each side of the skull, is the opening of the external auditory canal of the outer ear. A *meatus* is the external opening of a canal.

# **Bones of the Face**

The face is made up of the following 14 bones:

- The two nasal bones that form the upper part of the bridge of the nose.
- The two zygomatic bones (zye-goh-MAT-ick), also known as the *cheekbones*, articulate with the frontal bone (forehead).
- The two maxillary bones (MACK-sih-ler-ee), also known as the maxillae, form most of the upper jaw (singular, maxilla).
- The two palatine bones (PAL-ah-tine) form part of the hard palate of the mouth and the floor of the nose.

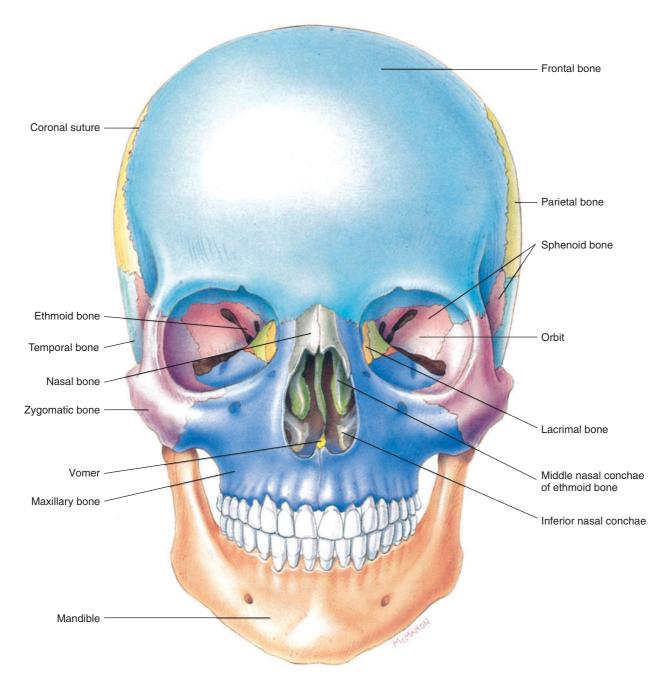

FIGURE 3.8 Anterior view of the adult human skull.

- The two lacrimal bones (LACK-rih-mal) make up part of the orbit at the inner angle of the eye.
- The two inferior conchae (KONG-kee or KONG-kay) are the thin, scroll-like bones that form part of the interior of the nose (singular, *concha*).
- The vomer bone (VOH-mer) forms the base for the nasal septum. The *nasal septum* is the cartilage wall that divides the two nasal cavities.
- The mandible (MAN-dih-bul), also known as the *jawbone*, is the only movable bone of the skull. The

mandible is attached to the skull at the **temporomandibular joint** (**tem**-poh-roh-man-**DIB**-you-lar), which is also known as the *TMJ* (see Figure 3.7).

# Thoracic Cavity

The **thoracic cavity** (thoh-**RAS**-ick), also known as the *rib cage*, is the bony structure that protects the heart and lungs. It consists of the ribs, sternum, and upper portion of the spinal column extending from the neck to the diaphragm, not including the arms (Figure 3.9).

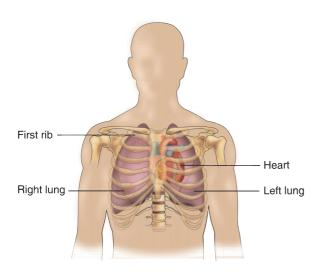

FIGURE 3.9 The *thoracic cavity* protects the heart and lungs.

#### **Ribs**

The 12 pairs of **ribs**, which are also known as *costals*, attach posteriorly to the thoracic vertebrae (**cost** means rib, and **-al** means pertaining to) (Figure 3.10).

- The first seven pairs of ribs, called *true ribs*, are attached anteriorly to the sternum.
- The next three pairs of ribs, called *false ribs*, are attached anteriorly to cartilage that joins with the sternum.
- The last two pairs of ribs, called *floating ribs*, are only attached posteriorly.

#### Sternum

The **sternum** (**STER**-num), also known as the *breastbone*, forms the middle of the front of the rib cage and is divided into three parts (see Figure 3.10).

- The **manubrium** (mah-**NEW**-bree-um) is the bony structure that forms the upper portion of the sternum.
- The body of the sternum is the bony structure that forms the middle portion of the sternum.
- The xiphoid process (ZIF-oid) is the structure made of cartilage that forms the lower portion of the sternum.

# **Shoulders**

The shoulders form the **pectoral girdle** (**PECK**-toh-rahl), which supports the arms and hands; this also known as the *shoulder girdle*. As used here, the term *girdle* means a

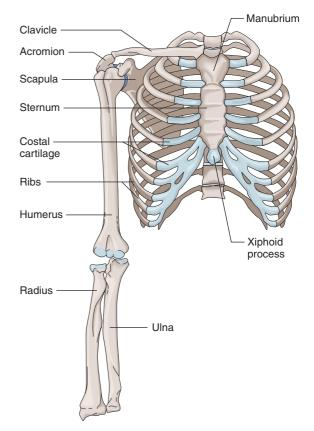

FIGURE 3.10 Anterior view of the ribs, shoulder, and arm. (Cartilaginous structures are shown in blue.)

structure that encircles the body. As you study the bones of the shoulder, refer to Figures 3.6 and 3.10.

- The clavicle (KLAV-ih-kul), also known as the *collar bone*, is a slender bone that connects the manubrium of the sternum to the scapula.
- The scapula (SKAP-you-lah) is also known as the shoulder blade (plural, scapulae).
- The acromion (ah-KROH-mee-on) is an extension of the scapula that forms the high point of the shoulder.

# Arms

As you study the following bones of the arms, refer to Figures 3.6 and 3.10.

- The **humerus** (**HEW**-mer-us) is the bone of the upper arm (plural, *humeri*).
- The **radius** (**RAY**-dee-us) is the smaller and shorter bone in the forearm. The radius runs up the thumb side of the forearm.
- The **ulna** (**ULL**-nah) is the larger and longer bone of the forearm. The proximal end of the ulna articulates

with the distal end of the humerus to form the elbow joint.

The olecranon process (oh-LEK-rah-non), commonly known as the *funny bone*, is a large projection on the upper end of the ulna. This forms the point of the elbow and exposes a nerve that tingles when struck.

# Wrists, Hands, and Fingers

As you study the following bones of the wrist and hand, refer to Figure 3.11.

The eight carpals (KAR-palz) are the bones that form the wrist. These bones form the carpal tunnel, a narrow bony passage through which passes the median nerve and the tendons of the fingers. Carpal tunnel syndrome is described in Chapter 4.

- The metacarpals (met-ah-KAR-palz) are the five bones that form the palms of the hand.
- The phalanges (fah-LAN-jeez) are the 14 bones of the fingers (singular, *phalanx*). The bones of the toes are also known as phalanges.
- Each of the four fingers has three bones. These are the distal (outermost), middle, and proximal (nearest the hand) phalanges.
- The thumb has two bones. These are the distal and proximal phalanges.

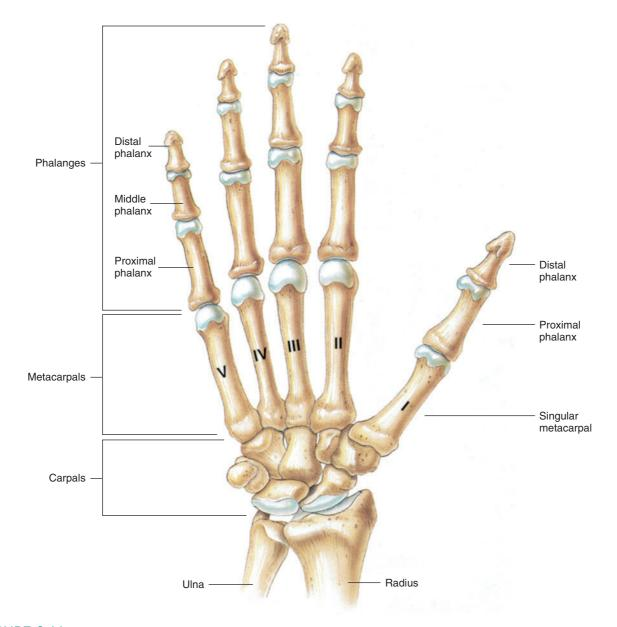

FIGURE 3.11 Superior view of the bones of the lower left arm, wrist, and hand.

# **The Spinal Column**

The **spinal column**, also known as the *vertebral column*, supports the head and body, and protects the spinal cord. This structure consists of 26 **vertebrae** (**VER**-teh-bray). A vertebra is a single segment of the spinal column. *Vertebral* means pertaining to the vertebrae.

# Structures of a Vertebra

The **vertebrae** (**VER**-teh-bray) are the bony structure units of the spinal column. As you study the following structures, refer to Figure 3.12.

- The *body of the vertebra* is the solid anterior portion.
- The *lamina* (LAM-ih-nah) is the posterior portion of a vertebra (plural, *laminae*). The transverse and spinous processes extend from this area.
- The *vertebral foramen* is the opening in the middle of the vertebra. The spinal cord passes through this opening.

# **Types of Vertebrae**

As you study the types of vertebrae refer to Figure 3.13.

- The cervical vertebrae (SER-vih-kal) are the first set of seven vertebrae that form the neck. They are also known as C1 through C7. *Cervical* means pertaining to the neck.
- The thoracic vertebrae (thoh-RASS-ick) make up the second set of 12 vertebrae. They form the outward curve of the spine and are known as T1 through T12. *Thoracic* means pertaining to the thoracic cavity.

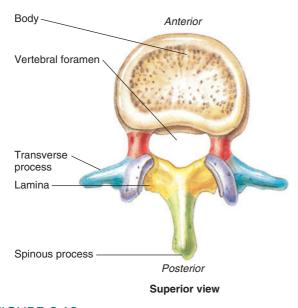

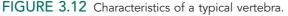

The lumbar vertebrae (LUM-bar) make up the third set of five vertebrae and form the inward curve of the lower spine. They are known as L1 through L5. The lumbar vertebrae are the largest and strongest of the vertebrae and bear most of the body's weight. *Lumbar* means relating to the part of the back and sides between the ribs and the pelvis.

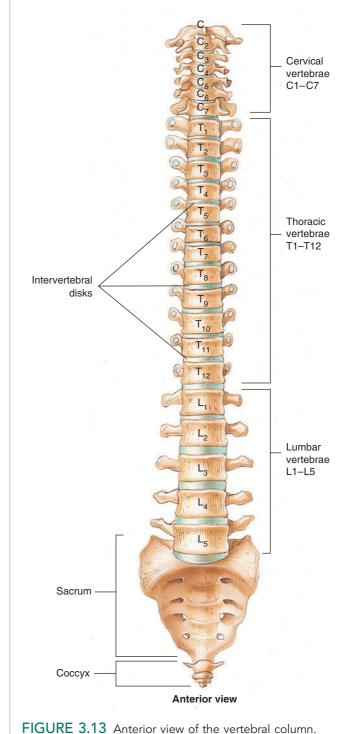

# Sacrum and Coccyx

The remaining two vertebrae are the sacrum and coccyx. As you study these structures, refer to Figures 3.13 and 3.14.

- The sacrum (SAY-krum) is the slightly curved, triangular-shaped bone near the base of the spine that forms the lower portion of the back. At birth, the sacrum is composed of five separate bones; however they fuse together in the young child to form a single bone.
- The coccyx (KOCK-sicks), also known as the *tailbone*, forms the end of the spine and is actually made up of four small vertebrae that are fused together.

#### Intervertebral Disks

The **intervertebral disks** (**in**-ter-**VER**-teh-bral), which are made of cartilage, separate and cushion the vertebrae from each other. These disks act as shock absorbers and allow for movement of the spinal column (see Figure 3.20A).

# **Pelvic Girdle**

The **pelvic girdle**, which protects internal organs and supports the lower extremities, is also known as the *pelvis* or *hips*. The pelvis is a cup-shaped ring of bone at the lower end of the trunk that consists of the *ilium*, *ischium*, and *pubis* (see Figures 3.14 and 3.16).

- The ilium (ILL-ee-um) is the broad blade-shaped bone that forms the back and sides of the pubic bone.
- The sacroiliac (say-kroh-ILL-ee-ack) is the slightly movable articulation between the sacrum and posterior portion of the ilium (sacr/o means sacrum, ili means ilium, and -ac means pertaining to).
- The ischium (ISS-kee-um), which forms the lower posterior portion of the pubic bone, bears the weight of the body when sitting.

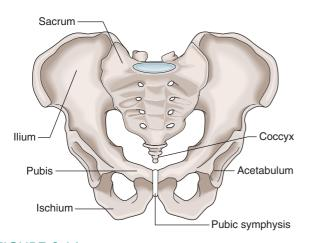

FIGURE 3.14 Anterior view of the pelvis.

- The pubis (PEW-bis), which forms the anterior portion of the pubic bone, is located just below the urinary bladder.
- The ileum, ischium, and pubis are separate at birth; however, they fuse to form the left and right **pubic bones**. These bones are held securely together by the pubic symphysis.
- The acetabulum (ass-eh-TAB-you-lum), also known as the *hip socket*, is the large circular cavity in each side of the pelvis that articulates with the head of the femur to form the hip joint (see Figures 3.14 and 3.16).

# Legs and Knees

As you study the following bones, refer to Figures 3.15 and 3.16.

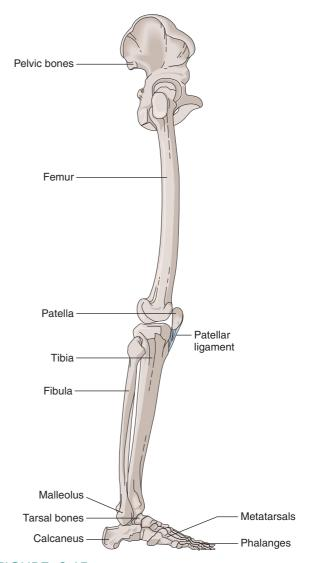

FIGURE 3.15 Lateral view of bones of the lower extremity.

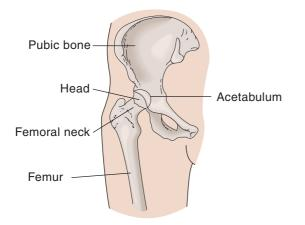

**FIGURE 3.16** Structures of the proximal end of the femur and the acetabulum (hip socket).

## Femur

The **femur** (**FEE**-mur) is the upper leg bone. Also known as the *thigh bone*, it is the largest bone in the body.

- The *head of the femur* articulates with the acetabulum (hip socket).
- The *femoral neck* is the narrow area just below the head of the femur. *Femoral* means pertaining to the femur.

## **Knees**

The **knees** are the complex joints that make possible movement between the upper and lower leg (see Figure 3.5).

- The patella (pah-TEL-ah), also known as the *kneecap*, is the bony anterior portion of the knee.
- The term **popliteal** (pop-LIT-ee-al) means referring to the posterior space behind the knee where the ligaments, vessels, and muscles related to this joint are located.
- The cruciate ligaments (KROO-shee-ayt), which are shown in Figure 3.5, make possible the movements of the knee. These are known as the *anterior* and *posterior cruciate ligaments* because they are shaped like a cross.

## Lower Leg

The lower leg is made up of two bones: the *tibia* and the *fibula* (see Figure 3.15).

- The tibia (TIB-ee-ah), also known as the *shinbone*, is the larger weight-bearing bone in the anterior of the lower leg.
- The fibula (FIB-you-lah) is the smaller of the two bones of the lower leg.

The malleolus (mal-LEE-oh-lus) is the rounded bony protuberance on each side of the ankle (plural, *malleoli*).

# **The Ankles**

The **ankles**, which form the joint between the lower leg and the foot, are each made up of seven short **tarsal** (**TAHR**-sal) bones. These bones are similar to the bones of the wrist, but are larger in size (Figure 3.17).

- The talus (TAY-luss) is the anklebone that articulates with the tibia and fibula (see Figures 3.15 and 3.17).
- The calcaneus (kal-KAY-nee-uss), also known as the *heel bone*, is the largest of the tarsal bones (Figures 3.15 and 3.17).

# The Feet and Toes

The feet and toes are made up of the following bones.

- The five **metatarsals** (met-ah-**TAHR**-salz) form that part of the foot to which the toes are attached.
- The phalanges are the bones of the toes. The great toe has two phalanges. Each of the other toes has three phalanges. The bones of the fingers are also called phalanges.

# MEDICAL SPECIALTIES RELATED TO THE SKELETAL SYSTEM

- A chiropractor (KYE-roh-prack-tor) holds a Doctor of Chiropractic degree and specializes in the manipulative treatment of disorders originating from misalignment of the spine. *Manipulative treatment* involves manually adjusting the positions of the bones.
- An orthopedic surgeon (or-thoh-PEE-dick), also known as an orthopedist, is a physician who specializes in diagnosing and treating diseases and disorders involving the bones, joints, and muscles.
- An osteopath (oss-tee-oh-PATH) holds a Doctor of Osteopathy (DO) degree and uses traditional forms of medical treatment in addition to specializing in treating health problems by spinal manipulation (oste/o means bone, and -path means disease). This type of medical practice is known as osteopathy; however, that term is also used to mean any bone disease.
- A podiatrist (poh-DYE-ah-trist) holds a Doctor of Podiatry (DP) or Doctor of Podiatric Medicine (DPM) degree and specializes in diagnosing and treating disorders of the foot (pod mean foot, and -iatrist means specialist).

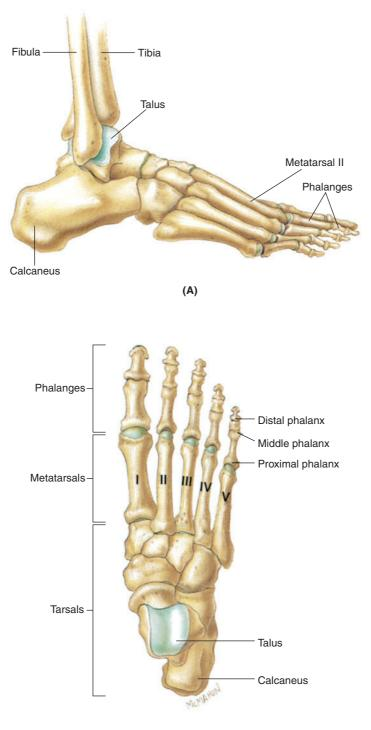



FIGURE 3.17 Bones of the right ankle and foot. (A) Lateral view. (B) Superior view.

# PATHOLOGY OF THE SKELETAL SYSTEM

# **Joints**

 Ankylosis (ang-kih-LOH-sis) is the loss, or absence, of mobility in a joint due to disease, injury, or a surgical procedure (**ankyl** means crooked, bent, or stiff, and **-osis** means abnormal condition or disease). *Mobility* means being capable of movement.

Arthrosclerosis (ar-throh-skleh-ROH-sis) is stiffness of the joints, especially in the elderly (arthr/o means joint, and -sclerosis means abnormal hardening).

- Bursitis (ber-SIGH-tis) is an inflammation of a bursa (burs means bursa, and -itis means inflammation).
- Chondromalacia (kon-droh-mah-LAY-shee-ah) is the abnormal softening of cartilage (chondr/o means cartilage, and -malacia means abnormal softening).
- A chondroma (kon-DROH-mah) is a slow-growing benign tumor derived from cartilage cells (chondr means cartilage, and -oma means tumor).
- Costochondritis (kos-toh-kon-DRIGH-tis) is an inflammation of the cartilage that connects a rib to the sternum (cost/omeans rib, chondr means cartilage, and -itis means inflammation).
- Hallux valgus (HAL-ucks VAL-guss), also known as a *bunion*, is an abnormal enlargement of the joint at the base of the great toe (*hallux* means big toe, and *valgus* means bent).
- Hemarthrosis (hem-ar-THROH-sis) is blood within a joint (hem means blood, arthr means joint, and -osis means abnormal condition or disease). This condition is frequently due to a joint injury. It also can occur spontaneously in patients taking blood-thinning medications or those having a blood clotting disorder such as hemophilia (see Chapters 2 and 5).
- Synovitis (sin-oh-VYE-tiss) is inflammation of the synovial membrane that results in swelling and pain of the affected joint (synov means synovial membrane, and -itis means inflammation). This condition can be caused by arthritis, trauma, infection, or irritation produced by damaged cartilage.

#### Dislocation

- Dislocation, also known as *luxation* (luck-SAY-shun), is the total displacement of a bone from its joint (Figure 3.18).
- Subluxation (sub-luck-SAY-shun) is the partial displacement of a bone from its joint.

# Arthritis

Arthritis (ar-THRIGH-tis) is an inflammatory condition of one or more joints (arthr means joint, and -itis means inflammation). There are many different forms and causes of arthritis. *Rheumatism* is an obsolete term for arthritis to describe any painful disorder of the joints; however, in lay language, this word is still in use.

#### Osteoarthritis

**Osteoarthritis** (**oss**-tee-oh-ar-**THRIGH**-tis), also known as *wear-and-tear arthritis*, is most commonly associated

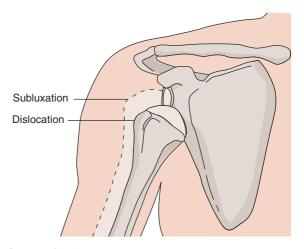

**FIGURE 3.18** Subluxation and dislocation shown on a posterior view of the left shoulder.

with aging (oste/o means bone, arthr means joint, and -itis means inflammation) (Figure 3.19).

- This condition is described as a *degenerative joint disease* because it is characterized by the wearing away of the articular cartilage within the joints.
   *Degenerative* means the breaking down or impairment of a body part.
- Spondylosis (spon-dih-LOH-sis), which is also known as *spinal osteoarthritis*, is a degenerative disorder that can cause the loss of normal spinal structure and function (spondyl means vertebrae, and -osis means abnormal condition or disease).

## **Gouty Arthritis**

**Gouty arthritis (GOW**-tee ar-**THRIGH**-tis), also known as *gout*, is a type of arthritis characterized by deposits of uric acid in the joints. *Uric acid* is a byproduct that is normally excreted by the kidneys. Gout develops when excess uric acid, which is present in the blood, forms crystals in the joints of the feet and legs.

#### **Rheumatoid Arthritis**

**Rheumatoid arthritis** (**ROO**-mah-toyd ar-**THRIGH**-tis), commonly known by its abbreviation RA, is a chronic autoimmune disorder in which the joints and some organs of other body systems are attacked. *Autoimmune disorders* are described in Chapter 6.

 As RA progressively attacks the synovial membranes they inflamed and thickened so that the joints are increasingly swollen, painful, and immobile.

# **Ankylosing Spondylitis**

Ankylosing spondylitis (ang-kih-LOH-sing spon-dih-LYEtis) is a form of rheumatoid arthritis that primarily causes inflammation of the joints between the vertebrae. *Ankylosing* means the progressive stiffening of a joint or joints, and *spondylitis* means inflammation of the vertebrae.

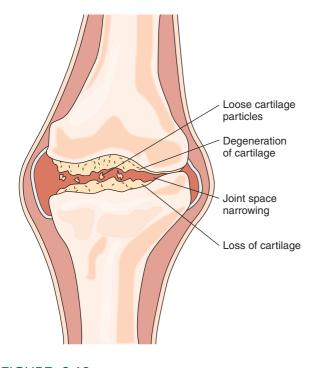

FIGURE 3.19 Damage to the knee joint caused by osteoarthritis.

# Juvenile Rheumatoid Arthritis

**Juvenile rheumatoid arthritis** is an autoimmune disorder that affects children aged 16 years or less with symptoms that include stiffness, pain, joint swelling, skin rash, fever, slowed growth, and fatigue.

# **The Spinal Column**

- A herniated disk (HER-nee-ayt-ed), also known as a slipped or ruptured disk, is the breaking apart of an intervertebral disk that results in pressure on spinal nerve roots (Figure 3.20B).
- Lumbago (lum-BAY-goh), also known as *low back pain*, is pain of the lumbar region of the spine (lumb means lumbar, and -ago means diseased condition).
- Spondylolisthesis (spon-dih-loh-liss-THEE-sis) is the forward slipping movement of the body of one of the lower lumbar vertebrae on the vertebra or sacrum below it (spondyl/o means vertebrae, and -listhesis means slipping).
- Spina bifida (SPY-nah BIF-ih-dah) is a congenital defect that occurs during early pregnancy when the spinal canal fails to close completely around the spinal cord to protect it. *Spina* means pertaining to the spine. *Bifida* means split. Some cases of spina bifida are due to a lack of the nutrient folic acid during the early stages of pregnancy.

### **Curvatures of the Spine**

• **Kyphosis** (kye-**FOH**-sis) is an abnormal increase in the outward curvature of the thoracic spine as viewed from

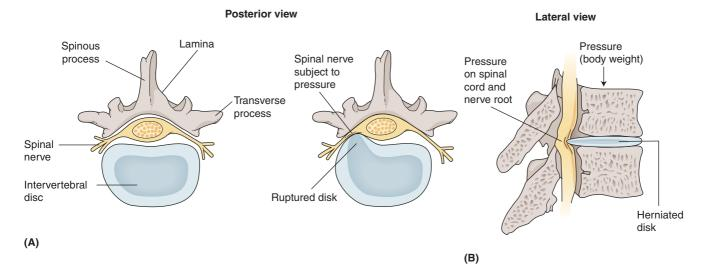

FIGURE 3.20 (A) Superior view of a normal intervertebral disk. (B) Superior and lateral views of a ruptured disk causing pressure on a spinal nerve.

the side (**kyph** means hump and **-osis** means abnormal condition or disease). This condition, also known as *humpback* or *dowager's hump*, is frequently associated with aging (see Figure 3.21A).

- Lordosis (lor-DOH-sis) is an abnormal increase in the forward curvature of the lumbar spine (lord means bent backward, and -osis means abnormal condition or disease). This condition is also known as *swayback* (see Figure 3.21B).
- Scoliosis (skoh-lee-OH-sis) is an abnormal lateral (sideways) curvature of the spine (scoli means curved, and -osis means abnormal condition or disease) (see Figure 3.21C).

#### **Bones**

- Craniostenosis (kray-nee-oh-steh-NOH-sis) is a malformation of the skull due to the premature closure of the cranial sutures (crani/o means skull, and -stenosis means abnormal narrowing).
- Fibrous dysplasia (dis-PLAY-see-ah) is a bone disorder of unknown cause that destroys normal bone structure and replaces it with fibrous (scar-like) tissue. This leads to uneven growth, brittleness, and deformity of the affected bones.
- Ostealgia (oss-tee-AL-jee-ah), also known as osteodynia, mean pain in a bone (oste means bone, and -algia means pain).
- Osteitis (oss-tee-EYE-tis), also spelled ostitis, is an inflammation of bone (oste means bone, and -itis means inflammation).

- Osteomalacia (oss-tee-oh-mah-LAY-shee-ah), also known as *adult rickets*, is abnormal softening of bones in adults (oste/o means bone, and -malacia means abnormal softening). This condition is usually caused by a deficiency of vitamin D, calcium, and/or phosphate. Compare with *rickets*.
- Osteomyelitis (oss-tee-oh-my-eh-LYE-tis) is an inflammation of the bone marrow and adjacent bone (oste/o means bone, myel means bone marrow, and -itis means inflammation). The bacterial infection that causes osteomyelitis often originates in another part of the body and spreads to the bone via the blood.
- Osteonecrosis (oss-tee-oh-neh-KROH-sis) is the death of bone tissue due to a lack of insufficient blood supply (oste/o means bone, and -necrosis means tissue death).
- Paget's disease (PAJ-its), also known as osteitis deformans, is a bone disease of unknown cause. This condition is characterized by the excessive breakdown of bone tissue, followed by abnormal bone formation. The new bone is structurally enlarged, but weakened and filled with new blood vessels.
- Periostitis (pehr-ee-oss-TYE-tis) is an inflammation of the periosteum (peri- means surrounding, ost means bone, and -itis means inflammation). This condition is often associated with shin splints which are discussed in Chapter 4.
- Rickets (RICK-ets), also known as *infantile osteomalacia*, is a deficiency disease occurring in children.

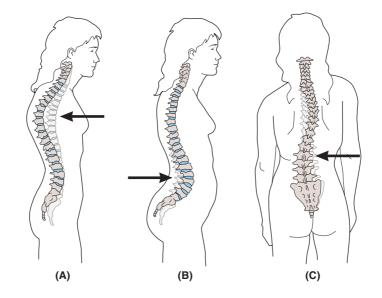

FIGURE 3.21 Abnormal curvatures of the spine. (A) *Kyphosis*. (B) *Lordosis*. (C) *Scoliosis*. (Normal curvatures are shown in shadow.)

This condition, which is characterized by defective bone growth, results from a vitamin D deficiency that is sometimes due to insufficient exposure to sunlight.

- Short stature, formerly known as *dwarfism*, is condition resulting from the failure of the bones of the limbs to grow to an appropriate length. The average adult height is no more than 4'10" and these individuals are appropriately referred to as "*little people*."
- The term talipes (TAL-ih-peez), also known as clubfoot, describes any congenital deformity of the foot involving the talus (ankle bones).

#### **Bone Tumors**

- Primary bone cancer is a relatively rare malignant tumor that originates in a bone. *Malignant* means becoming progressively worse and life-threatening. As an example, *Ewing's sarcoma* is a tumor that occurs in the bones of the upper arm, legs, pelvis, or rib. The peak incidence is between ages 10 and 20 years.
- The term secondary bone cancer describes tumors that have metastasized (spread) to bones from other organs such as the breasts and lungs. Additional malignancies and tumors are discussed in Chapter 6.
- A myeloma (my-eh-LOH-mah) is a type of cancer that occurs in blood-making cells found in the red bone marrow (myel means bone marrow, and -oma means tumor). This condition can cause pathologic fractures and is often fatal.
- An osteochondroma (oss-tee-oh-kon-DROH-mah) is a benign bony projection covered with cartilage (oste/o means bone, chondr means cartilage, and -oma means tumor). *Benign* means something that is not lifethreatening and does not recur. This type of tumor is also known as an *exostosis* (plural, *exostoses*).

## Osteoporosis

**Osteoporosis** (**oss**-tee-oh-poh-**ROH**-sis) is a marked loss of bone density and an increase in bone porosity that is frequently associated with aging (**oste/o** means bone, **por** means small opening, and **-osis** means abnormal condition or disease).

Osteopenia (oss-tee-oh-PEE-nee-ah) is thinner than average bone density in a young person (oste/o means bone, and -penia means deficiency). This term is used to describe the condition of someone who does not yet have osteoporosis, but is at risk for developing it.

# **Osteoporosis Related Fractures**

Osteoporosis is primarily responsible for three types of fractures:

- A compression fracture, also known as a *vertebral crush fracture*, occurs when the bone is pressed together (compressed) on itself. These fractures are sometimes caused by the spontaneous collapse of weakened vertebrae or can be due to an injury. This results in pain, loss of height, and development of the spinal curvature known as *dowager's hump* (Figure 3.22).
- A Colles' fracture, which is named for the Irish surgeon Abraham Colles, is also known as a *fractured wrist*. This fracture occurs at the lower end of the radius when a person tries to stop a fall by landing on his or her hands. The impact of this fall causes the bone weakened by osteoporosis to break (Figure 3.23).
- An osteoporotic hip fracture (oss-tee-oh-pah-ROT-ick), also known as a *broken hip*, is usually caused by weakening of the bones due to osteoporosis and can occur either spontaneously or as the result of a fall. Complications from these fractures can result in the loss of function, mobility, independence, or death. *Osteoporotic* means pertaining to or caused by the porous condition of bones.

# **Fractures**

A **fracture**, which is a *broken bone*, is described in terms of its complexity (Figure 3.24).

- A closed fracture, also known as a simple fracture or a complete fracture, is one in which the bone is broken, but there is no open wound in the skin (see also Figure 3.25).
- An open fracture, also known as a *compound fracture*, is one in which the bone is broken and there is an open wound in the skin.
- A comminuted fracture (KOM-ih-newt-ed) is one in which the bone is splintered or crushed. *Comminuted* means crushed into small pieces.
- A greenstick fracture, or *incomplete fracture*, is one in which the bone is bent and only partially broken. This type of fracture occurs primarily in children.
- An oblique fracture occurs at an angle across the bone.
- A **pathologic fracture** occurs when a weakened bone breaks under normal strain. This is due to bones being

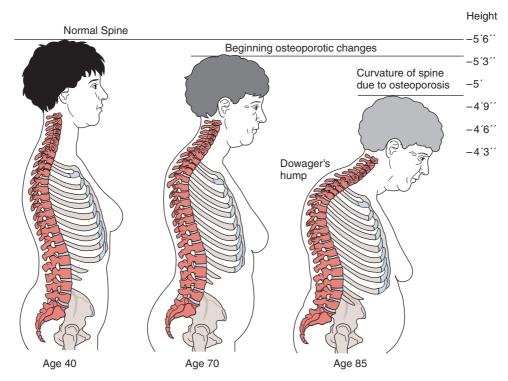

FIGURE 3.22 Curvature of the spine and related body changes due to osteoporosis.

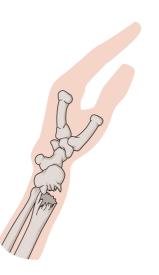

FIGURE 3.23 A Colles' fracture of the left wrist.

weakened by osteoporosis or to a disease process such as cancer.

A spiral fracture is a fracture in which the bone has been twisted apart. This type of fracture occurs as the result of a severe twisting motion such as in a sports injury.

- A stress fracture, which is an overuse injury, is a small crack in the bone that often develops from chronic, excessive impact. Additional overuse and sports injuries are discussed in Chapter 4.
- A **transverse fracture** occurs straight across the bone.

# Additional Terms Associated with Fractures

- A fat embolus (EM-boh-lus) can form when a long bone is fractured and fat cells from yellow bone marrow are released into the blood. An *embolus* is any foreign matter circulating in the blood that can become lodged and block the blood vessel.
- Crepitation (krep-ih-TAY-shun), also known as crepitus, is the grating sound heard when the ends of a broken bone move together. This term also describes the crackling sound heard in lungs affected with pneumonia and the clicking sound heard in the movements of some joints.
- As the bone heals, a callus (KAL-us) forms as a bulging deposit around the area of the break. This tissue eventually becomes bone. A *callus* is also a thickening of the skin caused by repeated rubbing.

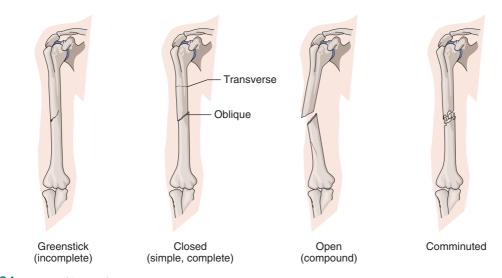

FIGURE 3.24 Types of bone fractures.

# DIAGNOSTIC PROCEDURES OF THE SKELETAL SYSTEM

- A radiograph, also known as an *x-ray*, is the use of x-radiation to visualize bone fractures and other abnormalities (Figure 3.25).
- Arthroscopy (ar-THROS-koh-pee) is the visual examination of the internal structure of a joint (arthr/o means joint, and -scopy means visual examination) using an *arthroscope*.
- A bone marrow biopsy is a diagnostic test that may be necessary after abnormal types or numbers of red or white blood cells are found in a complete blood count test.
- Bone marrow aspiration is the use of a syringe to withdraw the liquid bone marrow. This procedure is used to obtain tissue for diagnostic purposes or to collect bone marrow for medical procedures such as stem cell transplantation.
- Magnetic resonance imaging (MRI) is used to image soft tissue structures such as the interior of complex joints. It is not the most effective method of imaging hard tissues such as bone.
- Bone scans, a form of nuclear medicine, and arthrocentesis are discussed in Chapter 15.

# **Bone Density Testing**

**Bone density testing** is used to determine losses or changes in bone density. These tests are used to diagnose

conditions such as osteoporosis, osteomalacia, osteopenia, and Paget's disease.

- Ultrasonic bone density testing is a screening test for osteoposoris or other conditions that cause a loss of bone mass. In this procedure, sound waves are used to take measurements of the calcenaeous (heel) bone. If the results indicate risks, more definitive testing is indicated.
- Dual x-ray absorptiometry (ab-sorp-shee-OM-ehtree) is a low-exposure radiographic measurement of the spine and hips to measure bone density. This test produces more accurate results than ultrasonic bone density testing.

# TREATMENT PROCEDURES OF THE SKELETAL SYSTEM

# **Bone Marrow Transplants**

A **bone marrow transplant** (BMT) is used to treat certain types of cancers, such as leukemia and lymphomas, that affect bone marrow. Leukemia is discussed in Chapter 5, and lymphomas are discussed in Chapter 6.

- In this treatment, initially both the cancer cells and the patient's bone marrow are destroyed with high-intensity radiation and chemotherapy.
- Next, healthy bone marrow stem cells are transfused into the recipient's blood. These cells migrate to the spongy bone, where they multiply to form cancer-free red bone marrow.

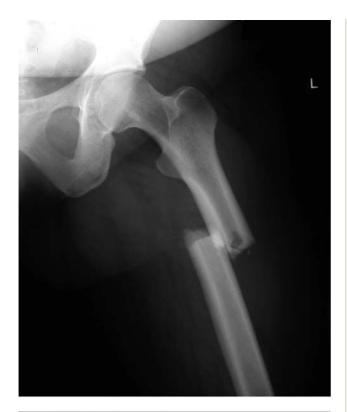



**FIGURE 3.25** Radiographs of a *closed fracture* of the femur. Top: an anteroposterior (AP) view. Bottom: a lateral view of the same fracture. This view more exactly locates the ends of the fracture.

## Allogenic Bone Marrow Transplant

An **allogenic bone marrow transplant** uses healthy bone marrow cells from a compatible donor, often a sibling. However, unless this is a perfect match, there is the danger that the recipient's body will reject the transplant. **Allogenic** (al-oh-JEN-ick) means originating within another.

## Autologous Bone Marrow Transplant

In an **autologous bone marrow transplant**, the patient receives his own bone marrow cells which have been harvested, cleansed, treated, and then stored before the remaining bone marrow is destroyed. **Autologous** (aw-**TOL**-uh-guss) means originating within an individual.

# **Medical Devices**

- An orthotic (or-THOT-ick) is a mechanical appliance, such as a leg brace or splint, that is specially designed to control, correct, or compensate for impaired limb function.
- A prosthesis (pros-THEE-sis) is a substitute for a diseased or missing body part, such as a leg that has been amputated (plural, *prostheses*).

### Joints

- Arthrodesis (ar-throh-DEE-sis), also known as *surgical ankylosis*, is the surgical fusion (joining together) of two bones to stiffen a joint, such as an ankle, elbow, or shoulder (arthr/o means joint, and -desis means surgical fixation of bone or joint). This procedure is performed to treat severe arthritis or a damaged joint. Compare with *arthrolysis*.
- Arthrolysis (ar-THROL-ih-sis) is the surgical loosening of an ankylosed joint (arthr/o means joint, and -lysis means loosening or setting free). Note: The suffix -lysis also means breaking down or destruction and may indicate either a pathologic state or a therapeutic procedure. Compare with arthrodesis.
- Arthroscopic surgery (ar-throh-SKOP-ick) is a minimally invasive procedure for the treatment of the interior of a joint. For example, torn cartilage can be removed with the use of an arthroscope and instruments inserted through small incisions (see Figure 3.26).
- A bursectomy (ber-SECK-toh-mee) is the surgical removal of a bursa (burs means the bursa, and -ectomy means surgical removal).
- Chondroplasty (KON-droh-plas-tee) is the surgical repair of damaged cartilage (chondr/o means cartilage, and -plasty means surgical repair).
- A synovectomy (sin-oh-VECK-toh-mee) is the surgical removal of a synovial membrane from a joint (synov means synovial membrane, and -ectomy means surgical removal). One use of this procedure, which can be performed endoscopically, is to repair joint damage caused by rheumatoid arthritis.

## Joint Replacement

Based on its word parts, the term **arthroplasty** (**AR**-throh**plas**-tee) means the surgical repair of a damaged joint (**arthr/o** means joint, and **-plasty** means surgical repair);

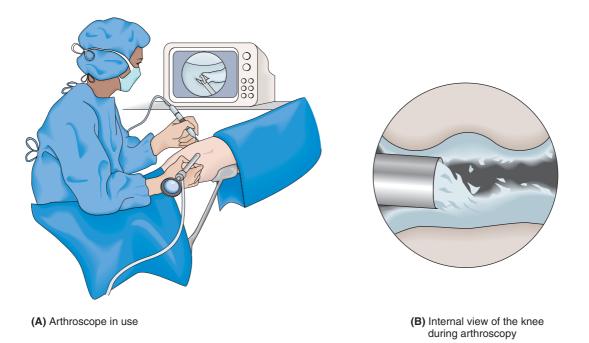

FIGURE 3.26 Arthroscopic surgery. (A) The physician views progress on a monitor. (B) Internal view as diseased tissue is removed during surgery.

however, this term has come to mean the surgical placement of an artificial joint. These procedures are named for the involved joint and the amount of the joint that is replaced (see Figures 3.27 and 3.28).

- The joint replacement part is a prosthesis that this is commonly referred to as an *implant*.
- A total knee replacement (TKR) means that all of the parts of the knee were replaced. This procedure is also known as a *total knee arthroplasty* (Figure 3.27).
- A partial knee replacement (PKR) describes a procedure in which only part of the knee is replaced.
- A total hip replacement (THR), also known as a *total hip arthroplasty*, is performed to restore a damaged hip to full function. During the surgery, a plastic lining is fitted into the acetabulum to restore a smooth surface. The head of the femur is removed and replaced with a metal ball attached to a metal shaft that is fitted into the femur. These smooth surfaces restore the function of the hip joint.
- Bone-conserving hip resurfacing is an alternative to removing the head of the femur. Function is restored to the hip by placing a metal cap over the head of the femur to allow it to move smoothly over a metal lining in the acetabulum (see Figure 3.28).
- Revision surgery is the replacement of a worn or failed implant.

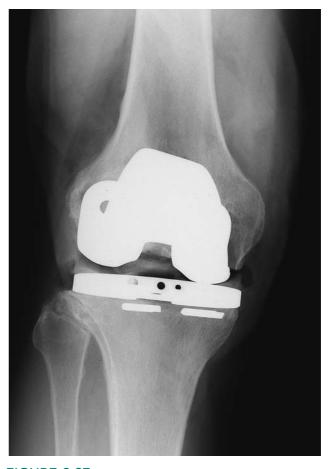

**FIGURE 3.27** Radiograph (x-ray) of a *total knee replacement*. On the film the metallic components appear brighter than the bone.

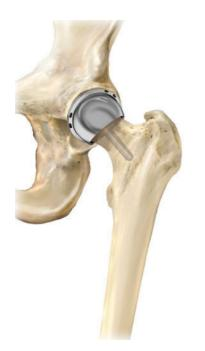

FIGURE 3.28 Bone-conserving hip resurfacing. (Courtesy of Birmingham HIP Resurfacing System.)

# **Spinal Column**

- A percutaneous diskectomy (per-kyou-TAY-nee-us dis-KECK-toh-mee) is performed to treat a herniated intervertebral disk. In this procedure, a thin tube is inserted through the skin of the back to suction out the ruptured disk or to vaporize it with a laser. *Percutaneous* means performed through the skin.
- A percutaneous vertebroplasty (per-kyou-TAY-nee-us VER-tee-broh-plas-tee) is performed to treat osteoporo-sis-related compression fractures (vertebr/o means vertebra, and -plasty means surgical repair). In this minimally invasive procedure, bone cement is injected to stabilize compression fractures within the spinal column.
- A laminectomy (lam-ih-NECK-toh-mee) is the surgical removal of a lamina, or posterior portion, of a vertebra (lamin means lamina, and -ectomy means surgical removal) (see Figure 3.20A).
- Spinal fusion is a technique to immobilize part of the spine by joining together (fusing) two or more verte-brae. *Fusion* means to join together.

# **Bones**

 A craniectomy (kray-nee-EK-toh-mee) is the surgical removal of a portion of the skull (crani means skull, and -ectomy means surgical removal). This procedure is performed to treat craniostenosis or to relieve increased intracranial pressure due to swelling of the brain. The term *intracranial pressure* describes the amount of pressure inside the skull.

- A craniotomy (kray-nee-OT-oh-mee) is a surgical incision or opening into the skull (crani means skull, and -otomy means a surgical incision). This procedure is performed to gain access to the brain to remove a tumor, to relieve intracranial pressure, or to obtain access for other surgical procedures.
- A cranioplasty (KRAY-nee-oh-plas-tee) is the surgical repair of the skull (crani/o means skull, and -plasty means surgical repair).
- Osteoclasis (oss-tee-OCK-lah-sis) is the surgical fracture of a bone to correct a deformity (oste/o means bone, and -clasis means to break).
- An ostectomy (oss-TECK-toh-mee) is the surgical removal of bone (ost means bone, and -ectomy means the surgical removal).
- Osteoplasty (OSS-tee-oh-plas-tee) is the surgical repair of a bone or bones (oste/o means bone, and -plasty means surgical repair).
- Osteorrhaphy (oss-tee-OR-ah-fee) is the surgical suturing, or wiring together, of bones (oste/o means bone, and -rrhaphy means surgical suturing).
- Osteotomy (oss-tee-OT-oh-mee) is a surgical incision or sectioning of a bone (oste means bone, and -otomy means a surgical incision).
- A periosteotomy (pehr-ee-oss-tee-OT-oh-mee) is an incision through the periosteum to the bone (perimeans surrounding, oste means bone, and -otomy means surgical incision).

# **Treatment of Fractures**

- Closed reduction, also known as *manipulation*, is the attempted realignment of the bone involved in a fracture or joint dislocation. The affected bone is returned to its normal anatomic alignment by manually applied forces and then is usually immobilized to maintain the realigned position during healing (Figure 3.29).
- When a closed reduction is not practical, a surgical procedure known as an *open reduction* is required to realign the bone parts.
- **Immobilization**, also known as *stabilization*, is the act of holding, suturing, or fastening the bone in a fixed position with strapping or a cast.

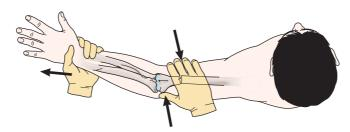

FIGURE 3.29 Closed reduction of a fractured left humerus.

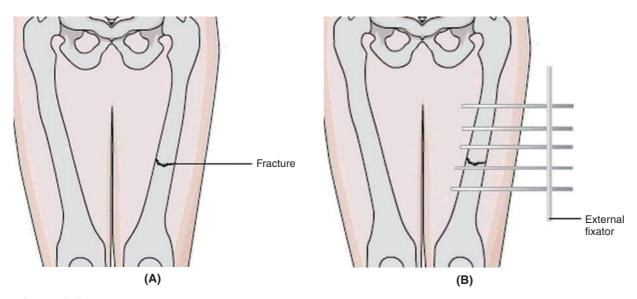

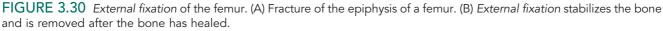

 Traction is a pulling force exerted on a limb in a distal direction in an effort to return the bone or joint to normal alignment.

#### **External and Internal Fixation**

- External fixation is a fracture treatment procedure in which pins are placed through the soft tissues and bone so that an external appliance can be used to hold the pieces of bone firmly in place during healing. When healing is complete, the appliance is removed (Figure 3.30).
- Internal fixation, also known as open reduction internal fixation (ORIF), is a fracture treatment in

which a plate or pins are placed directly into the bone to hold the broken pieces in place. This form of fixation is *not* usually removed after the fracture has healed (Figure 3.31).

# ABBREVIATIONS RELATED TO THE SKELETAL SYSTEM

Table 3.1 presents an overview of the abbreviations related to the terms introduced in this chapter. Note: To avoid errors or confusion, always be cautious when using abbreviations.

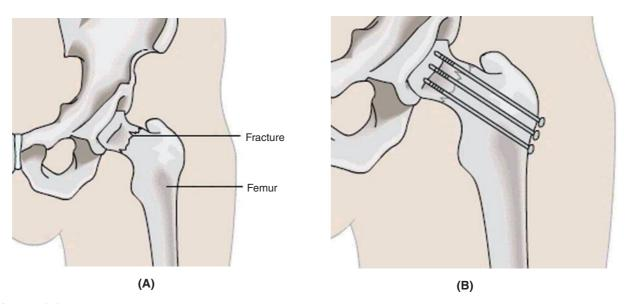

FIGURE 3.31 Internal fixation of fractured hip. (A) Fracture of the femoral neck. (B) Internal fixation pins are placed to stabilize the bone. These pins are not removed after the bone has healed.

## **TABLE 3.1**

ABBREVIATIONS RELATED TO THE SKELETAL SYSTEM

<b>bone density testing</b> = BDT	<b>BDT</b> = bone density testing
closed reduction = CR	<b>CR</b> = closed reduction
fracture = Fx	<b>Fx</b> = fracture
osteoarthritis = OA	<b>OA</b> = osteoarthritis
osteoporosis = OP	<b>OP</b> = osteoporosis
temporomandibular joint = TMJ	<b>TMJ</b> = temporomandibular joint
total hip arthroplasty = THA	<b>THA</b> = total hip arthroplasty
total joint arthroplasty = TJA	<b>TJA</b> = total joint arthroplasty
total knee arthroplasty = TKA	<b>TKA</b> = total knee arthroplasty



# LEARNING EXERCISES

## MATCHING WORD PARTS 1

Write the correct answer in the middle column.

	Definition	Correct Answer	Possible Answers
3.1.	hump		ankyl/o
3.2.	cartilage		arthr/o
3.3.	crooked, bent, or stiff		-um
3.4.	joint		kyph/o
3.5.	noun ending		chondr/o

#### MATCHING WORD PARTS 2

Write the correct answer in the middle column.

Definition	Correct Answer	Possible Answers
3.6. cranium, skull		cost/o
3.7. rib		crani/o
3.8. setting free, loosening		-desis
3.9. spinal cord, bone marrow		-lysis
3.10. surgical fixation of a bone		myel/o
or joint		

#### MATCHING WORD PARTS 3

Write the correct answer in the middle column.

Definition	Correct Answer	Possible Answers
3.11. vertebra, vertebrae		oste/o
3.12. curved		spondyl/o

3.13.	bent backward	 lord/o
3.14.	synovial membrane	 synovi/o, synov/o
3.15.	bone	 scoli/o

## DEFINITIONS

Select the correct answer and write it on the line provided.

3.16.	The shaft of a long bone is known as the				
	diaphysis	distal epiphysis	endosteum	proximal epiphysis	
3.17.	Seven short	bones make up e	each ankle.		
	carpal	metatarsal	phalanx	tarsal	
3.18.	The upper portion of the ster	num is the		·	
	clavicle	mandible	manubrium	xiphoid process	
3.19.	A		is movable.		
	cartilaginous joint	fibrous joint	suture joint	synovial joint	
3.20.	The	bone is located just belo	w the urinary bladder.		
	ilium	ischium	pubis	sacrum	
3.21.	The opening in a bone through	which the blood vessels, nerve	es, and ligaments pass is a		
	foramen	foramina	process	symphysis	
3.22.	A/An		connects one bone to a	nother bone.	
	articular cartilage	ligament	synovial membrane	tendon	
3.23.	The hip socket is known as the	ne	_ ·		
	acetabulum	malleolus	patella	trochanter	
3.24.	The bones of the fingers and	toes are known as the	·		
	carpals	metatarsals	tarsals	phalanges	

3.25. A normal projection on the surface of a bone that serves as an attachment for muscles and tendons is known

as a/an	·		
cruciate	exostosis	popliteal	process

#### **MATCHING STRUCTURES**

Write the correct answer in the middle column.

Definition	Correct Answer	Possible Answers
3.26. breastbone		clavicle
3.27. cheekbones		olecranon process
3.28. collarbone		sternum
3.29. kneecap		patella
3.30. point of the elbow		zygomatic

#### WHICH WORD?

Select the correct answer and write it on the line provided.

3.31. The surgical procedure for loosening of an ankylosed joint is known as \_\_\_\_\_\_.

arthrodesis arthrolysis

3.32. The bone disorder of unknown cause that destroys normal bone structure and replaces it with fibrous (scar-like)

	tissue is known as	
	fibrous dysplasia	Paget's disease
3.33.	An	bone marrow transplant uses bone marrow from a donor.
	allogenic	autologous
3.34.	A percutaneous	is performed to treat osteoporosis related compression fractures.
	diskectomy	vertebroplasty
3.35.	The medical term for the form	n of arthritis that is commonly known as wear-and-tear
	arthritis is	·

osteoarthritis rheumatoid arthritis

#### **SPELLING COUNTS**

Find the misspelled word in each sentence. Then write that word, spelled correctly, on the line provided.

3.36. The medical term for the condition commonly known as low back pain is lumbaego.

3.37. The surgical fracture of a bone to correct a deformity is known as osteclasis.

- 3.38. Ankylosing spondilitis is a form of rheumatoid arthritis characterized by progressive stiffening of the spine. \_\_\_\_\_
- 3.39. An osterrhaphy is the surgical suturing, or wiring together, of bones.

3.40. Crepetation is the sound that is heard when the ends of a broken bone move together.

#### **ABBREVIATION IDENTIFICATION**

Write the correct answer on the line provided.

3.41.	BMT	
3.42.	CR	
3.43.	Fx	
3.44.	RA	
3.45.	TMJ	

#### **TERM SELECTION**

Select the correct answer and write it on the line provided. 3.46. The term meaning the death of bone tissue is \_\_\_\_\_ osteitis deformans osteomyelitis osteoporosis osteonecrosis 3.47. An abnormal increase in the forward curvature of the lower or lumbar spine is known as \_\_\_\_\_ lordosis scoliosis spondylosis kyphosis 3.48. The condition known as \_\_\_\_\_ \_\_\_\_\_ \_\_\_\_\_ is a congenital defect. juvenile arthritis osteoarthritis rheumatoid arthritis spina bifida

3.49.	A malignant tumor compose	d of cells derived from blo	ood-forming tissues of th	e bone marrow is known as	
	a/an		·		
	chondroma	Ewing's sarcoma	myeloma	osteochondroma	
3.50.	The bulging deposit that form	ns around the area of the	break during the healing	g of a fractured bone is	
	a				
	callus	crepitation	crepitus	luxation	
<u>Sen</u>	TENCE COMPLETION				
Write	e the correct term on the line	provided.			
3.51.	A/An	is performed to tre	eat a patient with cranios	tenosis or to relieve increased	
	intracranial pressure.				
3.52.	The partial displacement of a	a bone from its joint is kn	own as	·	
3.53.	The procedure that stiffens a	joint or joins several vert	ebrae is	This is also known	
	as surgical ankylosis or fusion.				
3.54.	The surgical procedure to rep	place a joint with an artifi	cial joint is known as	·	
3.55.	A medical term for the condi	tion commonly known as	a bunion is	·	
Wo	rd Surgery				
Divid	le each term into its compone	nt word parts. Write these	e word parts, in sequence	e, on the lines provided. When	
nece	ssary use a slash (/) to indicat	e a combining vowel. (Yo	u may not need all of the	e lines provided.)	
3.56.	A <b>bursectomy</b> is the surgica	l removal of a bursa.			

.....

\_

\_

3.57. An **osteochondroma** is a benign bony projection covered with cartilage.

\_\_\_\_\_

3.58. Osteomalacia, also known as adult rickets, is abnormal softening of bones in adults.

3.59. **Periostitis** is an inflammation of the periosteum.

\_\_\_\_

\_

3.60. **Spondylolisthesis** is the forward movement of the body of one of the lower lumbar vertebra on the vertebra below it.

#### TRUE/FALSE

If the statement is true, write **True** on the line. If the statement is false, write **False** on the line.

- 3.61. \_\_\_\_\_\_ Osteopenia is thinner than average bone density. This term is used to describe the condition of someone who does not yet have osteoporosis, but is at risk for developing it.
- 3.62. \_\_\_\_\_ Paget's disease is caused by a deficiency of calcium and vitamin D in early childhood.
- 3.63. \_\_\_\_\_ Costochondritis is an inflammation of the cartilage that connects a rib to the sternum.
- 3.64. \_\_\_\_\_ Dislocation is the partial displacement of a bone from its joint.
- 3.65. \_\_\_\_\_\_ Arthroscopic surgery is a minimally invasive procedure for the treatment of the interior of a joint.

#### **CLINICAL CONDITIONS**

Write the correct answer on the line provided.

- 3.66. When Bobby Kuhn fell out of a tree, the bone in his arm was partially bent and partially broken. Dr. Grafton described this as a/an \_\_\_\_\_\_ fracture and told the family that this type of fracture occurs primarily in children.
- 3.67. Eduardo Sanchez was treated for an inflammation of the bone and bone marrow. The medical term for this condition is \_\_\_\_\_\_\_.
- 3.68. Beth Hubert's breast cancer spread to her bones. These new sites are referred to
  - as \_\_\_\_\_\_ .
- 3.69. Mrs. Morton suffers from dowager's hump. The medical term for this abnormal curvature of the spine is \_\_\_\_\_\_\_.
- 3.70. Henry Turner wears a brace to improve the impaired function of his leg. The medical term for this orthopedic appliance is a/an \_\_\_\_\_\_\_.

- 3.71. As the result of a head injury in an auto accident, Cheng required a/an \_\_\_\_\_\_\_ to relieve the rapidly increasing intracranial pressure within his skull.
- 3.72. Mrs. Gilmer has leukemia and requires a bone marrow transplant. Part of the treatment was the harvesting of her bone marrow so she could receive it later as a/an \_\_\_\_\_\_ bone marrow transplant.
- 3.73. Betty Greene has been running for several years; however, now her knees hurt. Dr. Morita diagnosed her condition as \_\_\_\_\_\_\_\_\_\_, which is an abnormal softening of the cartilage in these joints.
- 3.74. Patty Turner (age 7) has symptoms that include a skin rash, fever, slowed growth, fatigue, and swelling in the joints. She was diagnosed as having juvenile \_\_\_\_\_\_ arthritis.
- 3.75. Heather Lewis has a very sore shoulder. Dr. Plunkett diagnosed this as an inflammation of the bursa and said that Heather's condition is \_\_\_\_\_\_\_.

#### WHICH IS THE CORRECT MEDICAL TERM?

Select the correct answer and write it on the line provided.

- 3.76. Rodney Horner is being treated for a \_\_\_\_\_\_ fracture in which the ends of the bones were crushed together.
- Colles'
   comminuted
   compound
   spiral

   3.77.
   Alex Jordon fell and injured her knee. Her doctor performed a/an \_\_\_\_\_\_ to surgically repair the damaged cartilage.
  - arthroplasty chondritis chondroplasty osteoplasty
- 3.78. Mrs. Palmer is at high risk for osteoporosis. To obtain a definitive evaluation of the status of her bone density, Mrs. Palmer's physician ordered a/an \_\_\_\_\_\_ test.
- - . This procedure exerts a pulling force on the distal end of the affected limb.

	r mis procoudro	chorto a panno io	tee on the alotai		
external fixation	immobilization	inter	nal fixation	traction	

- 3.80. Baby Juanita was treated for \_\_\_\_\_\_\_, which is a congenital deformity of the foot involving the talus (ankle bones). Her family calls this condition clubfoot.
  - osteomalacia rickets scoliosis talipes

#### CHALLENGE WORD BUILDING

These terms are *not* found in this chapter; however, they are made up of the following familiar word parts. If you need help in creating the term, refer to your medical dictionary.

poly-	arthr/o	-ectomy
	chondr/o	-itis
	cost/o	-malacia
	crani/o	-otomy
	oste/o	-pathy
		-sclerosis
3.81. Abnormal hardening of bon	e is known as	
3.82. The surgical removal of a ril	o or ribs is a/an	·
3.83. Any disease of cartilage is known as		
3.84. A surgical incision into a joint is a/an		
3.85. Inflammation of cartilage is known as		
3.86. The surgical removal of a jo	int is a/an	·
3.87. Inflammation of more than	one joint is known as	
3.88. Any disease involving the bo	ones and joints is known as	
3.89. A surgical incision or divisio	n of a rib or ribs is a/an	·
3.90. Abnormal softening of the sl	kull is known as	

#### 92 CHAPTER 3

# LABELING EXERCISES

Identify the numbered items on the accompanying figures.

3.91.	 vertebrae

- 3.92. \_\_\_\_\_
- 3.93. \_\_\_\_\_

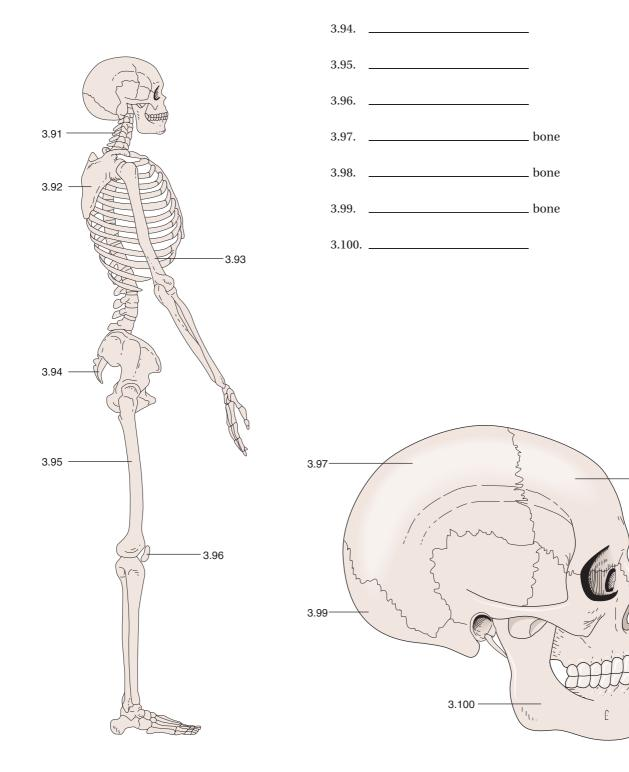

3.98

# THE HUMAN TOUCH: CRITICAL THINKING EXERCISE

The following story and questions are designed to stimulate critical thinking through class discussion or as a brief essay response. There are no right or wrong answers to these questions.

Dr. Johnstone didn't like what he saw. The x-rays of Gladys Gwynn's hip showed a fracture of the femoral neck and severe osteoporosis of the hip. Mrs. Gwynn had been admitted to the orthopedic ward of Hamilton Hospital after a fall that morning at Sunny Meadows, an assisted-living facility. The accident had occurred when Sheri Smith, a new aide, lost her grip while helping Mrs. Gwynn in the shower.

A frail but alert and cheerful woman of 85, Gladys Gwynn has osteoarthritis and osteoporosis that have forced her to rely on a walker. Although her finances were limited, she has been living at Sunny Meadows since her husband's death 4 years ago. Dr. Johnstone knewthat she didn'thave any close relatives and he didnot think that she had signed a health care power of attorney designating someone to help with medical decisions like this.

A total hip replacement would be the logical treatment for a younger patient because it could restore some of her lost mobility. However, for a frail patient like Mrs. Gwynn, internal fixation of the fracture might be the treatment of choice. This would repair the break, but not improve her mobility.

Dr. Johnstone needs to make a decision soon, but he knows that Mrs. Gwynn is groggy from pain medication. With one more look at the x-ray, Dr. Johnstone sighedand walked toward Mrs. Gwynn's room.

#### **Suggested Discussion Topics**

- Because of the pain medication, Gladys Gwynn is unable to speak for herself. Since she has no relatives to help, is it appropriate for Dr. Johnstone to make the decision about surgery for her? Under the circumstances, is it possible that when Gladys moved into Sunny Meadows they had her sign a Health Care Power of Attorney to someone at the facility?
- **2.** Because the accident happened when Sheri Smith was helping Mrs. Gwynn, do you think Sheri should be held responsible for the accident? Given that Sheri is an employee of Sunny Meadows should that facility be held responsible?
- **3.** The recovery time for internal fixation surgery is shorter than that following a total hip replacement. The surgery is also less expensive and has a less strenuous recovery period; however, Mrs. Gwynn probably will not be able to walk again. Given the patient's condition, and the limited dollars available for health care, which procedure should be performed?
- 4. Would you have answered Question 3 differently if Mrs. Gwynn were your mother?

CHAPTER

# The Muscular System

# Overview of Structures, Combining Forms, and Functions of the Muscular System

Major Structures	Related Combining Forms	PRIMARY FUNCTIONS
Muscles	muscul/o, my/o, myos/o	Make body movement possible, hold body erect, move body fluids, and produce body heat.
Fascia	fasci/o	Cover, support, and separate muscles.
Tendons	ten/o, tend/o, tendin/o	Attach muscles to bones.

# VOCABULARY RELATED TO THE MUSCULAR SYSTEM

This list contains essential word parts and medical terms for this chapter. These terms are pronounced on the student StudyWARE<sup>TM</sup> CD-ROM and Audio CDs that are available for use with this text. These and the other important **primary terms** are shown in boldface throughout the chapter. *Secondary terms*, which appear in *orange* italics, clarify the meaning of primary terms.

#### **Word Parts**

bi-cele
dysfasci/o
fibr/o
-ia
-ic
kines/o, kinesi/o
my/o
-plegia
-rrhexis
tax/o
ten/o, tend/o, tendin/o
ton/o

🗌 tri-

## **Medical Terms**

- **abduction** (ab-**DUCK**-shun)
- adduction (ah-DUCK-shun)
- **adhesion** (ad-**HEE**-zhun)
- ataxia (ah-TACK-see-ah)
- atonic (ah-TON-ick)
- atrophy (AT-roh-fee)
- □ bradykinesia (brad-ee-kih-NEE-zee-ah)
- **carpal tunnel syndrome (KAR**-pul)
- □ chronic fatigue syndrome
- **circumduction** (ser-kum-DUCK-shun)
- **contracture** (kon-**TRACK**-chur)
- dorsiflexion (dor-sih-FLECK-shun)
- dyskinesia (dis-kih-NEE-zee-ah)
- **dystaxia** (dis-**TACK**-see-ah)
- dystonia (dis-TOH-nee-ah)
- electromyography (ee-leck-troh-my-OGrah-fee)
- □ **electroneuromyography** (ee-**leck**-troh-**new**-rohmy-**OG**-rah-fee)
- epicondylitis (ep-ih-kon-dih-LYE-tis)
- ergonomics (er-goh-NOM-icks)

- exercise physiologist (fiz-ee-OL-oh-jist)
- **fasciitis** (fas-ee-EYE-tis)
- ☐ **fibromyalgia syndrome** (**figh**-broh-my-**AL**-jee-ah)
- **ganglion cyst (GANG-**glee-on **SIST**)
- ☐ heel spur
- hemiparesis (hem-ee-pah-REE-sis)
- hemiplegia (hem-ee-PLEE-jee-ah)
- hyperkinesia (high-per-kye-NEE-zee-ah)
- hypertonia (high-per-TOH-nee-ah)
- hypokinesia (high-poh-kye-NEE-zee-ah)
- hypotonia (high-poh-TOH-nee-ah)
- ☐ impingement syndrome (im-PINJ-ment SIN-drohm)
- ☐ intermittent claudication (klaw-dih-KAY-shun)
- **muscular dystrophy (DIS-**troh-fee)
- ☐ myasthenia gravis (my-as-THEE-nee-ah GRAH-vis)
- **myocele** (MY-oh-seel)
- myoclonus (my-oh-KLOH-nus)
- myofascial release (my-oh-FASH-ee-ahl)
- **myolysis** (my-**OL**-ih-sis)
- **myoparesis** (my-oh-PAR-eh-sis)
- **myorrhaphy** (my-**OR**-ah-fee)
- **myotonia** (**my**-oh-**TOH**-nee-ah)
- nocturnal myoclonus (nock-TER-nal my-oh-KLOH-nus)
- **oblique** (oh-**BLEEK**)
- paralysis (pah-RAL-ih-sis)
- **paraplegia** (par-ah-PLEE-jee-ah)
- **physiatrist** (fiz-ee-AT-rist)
- plantar fasciitis (PLAN-tar fas-ee-EYE-tis)
- **polymyositis** (pol-ee-my-oh-SIGH-tis)
- pronation (proh-NAY-shun)
- **quadriplegia** (kwad-rih-PLEE-jee-ah)
- sarcopenia (sar-koh-PEE-nee-ah)
- shin splint
- **singultus** (sing-**GUL**-tus)
- Spasmodic torticollis (spaz-MOD-ick tor-tih-KOL-is)
- **sphincter** (SFINK-ter)
- 🗌 sprain
- □ tenodesis (ten-ODD-eh-sis)
- **tenodynia** (ten-oh-DIN-ee-ah)
- ☐ tenolysis (ten-OL-ih-sis)
- **tenorrhaphy** (ten-**OR**-ah-fee)

# 

On completion of this chapter, you should be able to:

- Describe the functions and structures of the muscular system including muscle fibers, fascia, tendons, and the three types of muscle.
- 2. Recognize, define, spell, and pronounce the terms related to muscle movements and explain how the muscles are named.
- 3. Recognize, define, pronounce, and spell the terms related to the pathology and the diagnostic and treatment procedures of the muscular system.

# FUNCTIONS OF THE MUSCULAR SYSTEM

- Muscles hold the body erect and make movement possible.
- Muscle movement generates nearly 85% of the heat that keeps the body warm.
- Muscles move food through the digestive system.
- Muscle movement, such as walking, aids the flow of blood through veins as it returns to the heart.
- Muscle action moves fluids through the ducts and tubes associated with other body systems.

# STRUCTURES OF THE MUSCULAR SYSTEM

The body has more than 600 muscles, which make up about 40%-45% of the body's weight. Skeletal muscles are made up of fibers, are covered with fascia, and are attached to bones by tendons.

#### **Muscle Fibers**

**Muscle fibers** are the long, slender cells that make up muscles. Each muscle consists of a group of fibers that are held together by connective tissue and enclosed in a fibrous sheath.

#### Fascia

**Fascia** (**FASH**-ee-ah) is the sheet of fibrous connective tissue that covers, supports, and separates muscles or groups of muscles (plural, *fasciae* or *fascias*). Fascia is flexible to allow muscle movements; however, it does not have elastic properties to accommodate the swelling of the enclosed tissues.

 Myofascial (my-oh-FASH-ee-ahl) means pertaining to muscle tissue and fascia (my/o means muscle, fasci means fascia, and -al means pertaining to).

#### Tendons

- A tendon is a narrow band of nonelastic, dense, fibrous connective tissue that attaches a muscle to a bone. Do not confuse tendons with ligaments, which connect one bone to another bone (Figure 4.1).
- For example, the *Achilles tendon* attaches the gastrocnemius muscle (the major muscle of the calf of the leg) to the heel bone (see Figure 4.11).
- An *aponeurosis* is a sheetlike fibrous connective tissue that resembles a flattened tendon that serves as a fascia to bind muscles together or as a means of connecting muscle to bone (plural, *aponeuroses*). As an example, the abdominal aponeurosis can be seen in Figure 4.10.

## **TYPES OF MUSCLE TISSUE**

The three types of muscle tissue are skeletal, smooth, and myocardial (Figure 4.2). These muscle types are described according to their appearance and function.

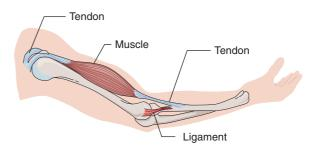

FIGURE 4.1 Tendons attach muscle to bone. Ligaments join bone to bone.

# **Skeletal Muscles**

- Skeletal muscles are attached to the bones of the skeleton and make body motions possible (see Figure 4.2A).
- Skeletal muscles are also known as *voluntary muscles* because we have conscious (voluntary) control over these muscles.
- Skeletal muscles are also known as *striated muscles* because under a microscope, the dark and light bands

in the muscle fibers create a striped appearance. *Striated* means striped.

# **Smooth Muscles**

**Smooth muscles** are located in the walls of internal organs such as the digestive tract, blood vessels, and ducts leading from glands (see Figure 4.2B). Their function is to move and control the flow of fluids through these structures.

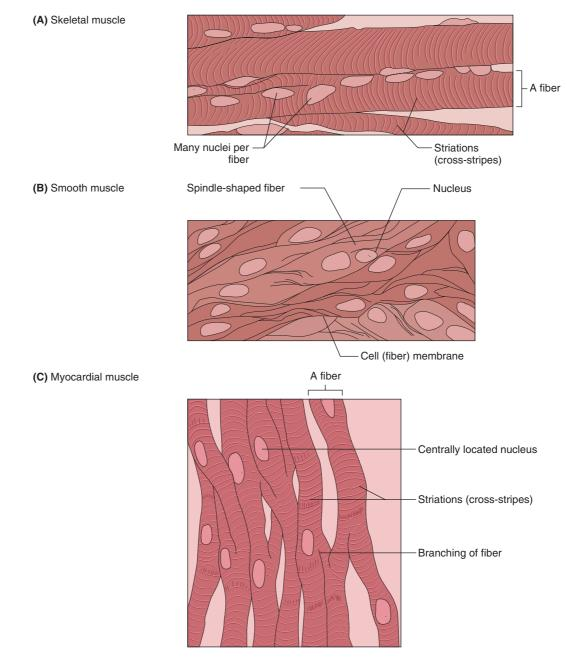

FIGURE 4.2 Types of muscle tissue. (A) Skeletal muscle. (B) Smooth muscle. (C) Myocardial muscle.

- Smooth muscles are also known as *involuntary muscles* because they are under the control of the autonomic nervous system and are *not* under voluntary control. The autonomic nervous system is discussed in Chapter 10.
- Smooth muscles are also known as *unstriated muscles* because they do *not* have the dark and light bands that produce the striped appearance seen in striated muscles.
- Smooth muscles are also known as *visceral muscles* because they are found in the large internal organs (except the heart) and in hollow structures such as those of the digestive and urinary systems. *Visceral* means relating to the internal organs.

## **Myocardial Muscle**

**Myocardial muscles** (**my**-oh-**KAR**-dee-al), also known as *myocardium* or *cardiac muscle*, form the muscular walls of the heart (**my/o** means muscle, **cardi** means heart, and **-al** means pertaining to) (see Figure 4.2C).

Myocardial muscle is like striated skeletal muscle in appearance, but is similar to smooth muscle in that its action is involuntary. It is the constant contraction and relaxation of the myocardial muscle that causes the heartbeat. This topic is discussed in Chapter 5.

# MUSCLE CONTRACTION AND RELAXATION

A wide range of muscle movements are made possible by the combination of specialized muscle types, muscle innervation, and organization into antagonistic muscle pairs.

#### **Muscle Innervation**

**Muscle innervation** (**in**-err-**VAY**-shun) is the stimulation of a muscle by an impulse transmitted by a motor nerve. Motor nerves enable the brain to stimulate a muscle to contract. When the stimulation stops, the muscle relaxes.

If the nerve impulse is disrupted because of injury or disease, the muscle will be unable to function properly or can be paralyzed and unable to contract.

Neuromuscular (new-roh-MUS-kyou-lar) means pertaining to the relationship between nerve and muscle (neur/o means nerve, muscul means muscle, and -ar means pertaining to).

#### **Antagonistic Muscle Pairs**

All muscles are arranged in antagonistic pairs. The term *antagonistic* refers to working in opposition to each other. Muscles within each pair are made up of specialized cells that can change length or shape by contracting and relaxing. When one muscle of a pair contracts, the other muscle of the pair relaxes. It is these contrasting actions that make motion possible.

- Contraction is the tightening of a muscle. As the muscle contracts, it becomes shorter, and thicker, causing the belly (center) of the muscle to enlarge.
- Relaxation occurs when a muscle returns to its original form. As the muscle relaxes it becomes longer, and thinner, and the belly is no longer enlarged.

As an example, the triceps and biceps work as a pair to make movement of the arm possible (Figure 4.3).

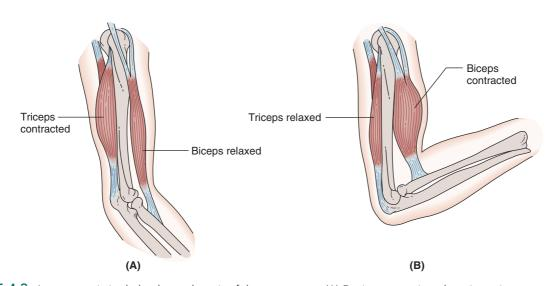

FIGURE 4.3 An antagonistic skeletal muscle pair of the upper arm. (A) During extension, the triceps is contracted and the biceps is relaxed. (B) During flexion, the triceps is relaxed and the biceps is contracted.

#### **CONTRASTING MUSCLE MOTION**

These muscle motions, which occur as pairs of opposites, are described in the following text, contrasted in Table 4.1, and illustrated in Figures 4.4 through 4.8.

#### **Abduction and Adduction**

Abduction (ab-DUCK-shun) is the movement of a limb *away from* the midline of the body (**ab**- means away from, **duct** means to lead, and **-ion** means action). An *abductor* is a muscle that moves a part away from the midline.

In contrast, **adduction** (ah-**DUCK**-shun) is the movement of a limb *toward* the midline of the body (**ad**- means toward, **duct** means to lead, and **-ion** means action). An *adductor* is a muscle that moves a part toward the midline (Figure 4.4).

#### **Flexion and Extension**

**Flexion** (**FLECK**-shun) means decreasing the angle between two bones by bending a limb at a joint (**flex** means to bend, and **-ion** means action). A *flexor* is a muscle that bends a limb at a joint.

In contrast, **extension** means increasing the angle between two bones or the straightening of a limb (**ex**-means away from, **tens** means to stretch out, and **-ion** means action). An *extensor* is a muscle that straightens a limb at a joint (Figure 4.5).

 Hyperextension is the extreme or overextension of a limb or body part beyond its normal limit. For example,

#### **TABLE 4.1**

**CONTRASTING MUSCLE MOTIONS** 

<b>Abduction</b> moves away from the midline. During abduction, the arm moves outward away from the side of the body.	<b>Adduction</b> moves toward the midline. During adduction, the arm moves inward toward the side of the body.
<b>Flexion</b> decreases an angle, as in bending a joint. During flexion, the knee or elbow are bent.	<b>Extension</b> increases an angle, as in straightening a joint. During extension, the knee or elbow are straightened.
<b>Elevation</b> raises a body part. During elevation, the <i>levator anguli oris</i> raises the corner of the mouth in a smile.	<b>Depression</b> lowers a body part. During depression, the <i>depressor anguli oris</i> lowers the corner of the mouth in a frown.
Rotation turns a bone on its own axis.	<b>Circumduction</b> is the circular movement at the far end of a limb.
<b>Supination</b> turns the palm of the hand upward or forward.	<b>Pronation</b> turns the palm of the hand downward or backward.
<b>Dorsiflexion</b> bends the foot upward at the ankle.	Plantar flexion bends the foot downward at the ankle.

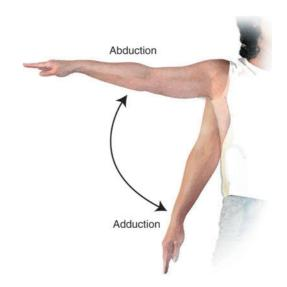

FIGURE 4.4 Abduction moves the arm away from the body. Adduction moves the arm toward the body.

movement of the head far backward or far forward beyond the normal range of motion causes hyperextension of the muscles of the neck.

#### **Elevation and Depression**

**Elevation** is the act of raising or lifting a body part, such as raising the ribs when breathing in (see Chapter 7). A *levator* is a muscle that raises a body part.

In contrast, **depression** is the act of lowering a body part, such as lowering the ribs when breathing out. A *depressor* is a muscle that lowers a body part.

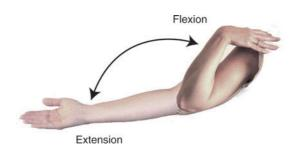

**FIGURE 4.5** *Extension* increases the angle of the elbow and moves the hand away from the body. *Flexion* decreases the angle of the elbow and moves the hand toward the body.

## **Rotation and Circumduction**

**Rotation** is a circular movement around an axis such as the shoulder joint. An *axis* is an imaginary line that runs lengthwise through the center of the body.

In contrast, **circumduction** (**ser**-kum-**DUCK**-shun) is the circular movement of a limb at the far end. An example of circumduction is the swinging motion of the far end of the arm (Figure 4.6).

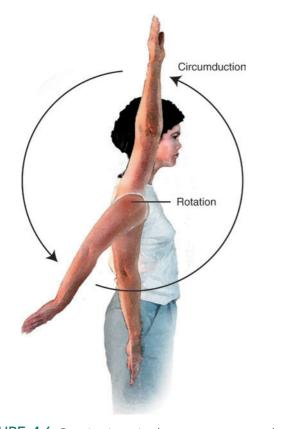

**FIGURE 4.6** *Rotation* is a circular movement around an axis such as the shoulder joint. *Circumduction* is the circular movement at the far end of a limb.

- A *rotator muscle* turns a body part on its axis. For example, the head of the humerus (the bone of the upper arm) rotates within the shoulder joint.
- The *rotator cuff* is the group of muscles and their tendons that hold the head of the humerus securely in place as it rotates within the shoulder joint (see Figure 4.13).

#### **Supination and Pronation**

**Supination** (**soo**-pih-**NAY**-shun) is the act of rotating the arm or the leg so that the palm of the hand, or sole of the foot, is turned forward or upward.

In contrast, **pronation** (proh-**NAY**-shun) is the act of rotating the arm or leg so that the palm of the hand or sole of the foot is turned downward or backward (Figure 4.7).

#### **Dorsiflexion and Plantar Flexion**

**Dorsiflexion** (**dor**-sih-**FLECK**-shun) is the movement that bends the foot upward at the ankle. Pointing the toes and foot upward decreases the angle between the top of the foot and the front of the leg.

In contrast, **plantar flexion** (**PLAN**-tar **FLECK**-shun) is the movement that bends the foot downward at the ankle. *Plantar* means pertaining to the sole of the foot. Pointing the toes and foot downward increases the angle between the top of the foot and the front of the leg (Figure 4.8).

#### HOW MUSCLES ARE NAMED

As you study this section, refer to Figures 4.9 through 4.12. Figures 4.10 and 4.11 show the superficial muscles that are located just under the skin.

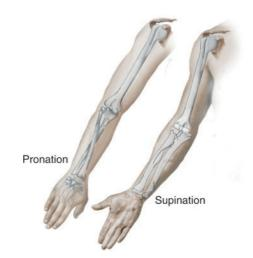

**FIGURE 4.7** Supination is turning the arm so the palm of the hand is turned upward. *Pronation* is turning the arm so the palm of the hand is turned downward.

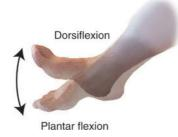

**FIGURE 4.8** Dorsiflexion bends the foot upward at the ankle. *Plantar flexion* bends the foot downward at the ankle.

# Muscles Named for Their Origin and Insertion

The movements of skeletal muscles are made possible by two points of attachment known as the origin and insertion. Some muscles are also named for these points.

- The origin, which is the less moveable attachment, is the place where the muscle begins. The origin is located nearest the midline of the body or on a less moveable part of the skeleton.
- The insertion, which is the more moveable attachment, is the place where the muscle ends by attaching to a bone or tendon. In contrast to the origin, this that is farthest from the midline of the body.
- For example, the *sternocleidomastoid* muscle, which is shown in Figure 4.9, helps bend the neck and rotate the head. This muscle is named for its two points of origin and one point of insertion. The origins of this muscle are near the midline at the sternum (breastbone) and the clavicle (collar bone). The insertion of this muscle, which is away from the midline, is into the mastoid process of the temporal bone (located just behind the ear).

## **Muscles Named for Their Action**

Some muscles are named for their action, such as flexion or extension.

For example, the *flexor carpi muscles* and the *extensor carpi muscles* are the pair of muscles that make flexion (bending) and extension (straightening) of the wrist possible (see Figure 4.10). *Carpi* means wrist or wrist bones.

# **Muscles Named for Their Location**

Some muscles are named for their location on the body or the organ they are near:

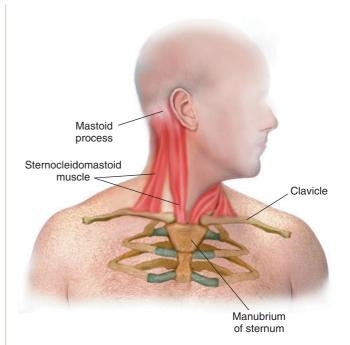

**FIGURE 4.9** The sternocleidomastoid muscle is named for its *origins* and *insertion*.

- For example, the *pectoralis major* is a thick, fanshaped muscle situated on the anterior chest wall (see Figure 4.10). In the male, this muscle makes up the bulk of the chest muscles. In the female, this muscle lies under the breast. *Pectoral* means relating to the chest.
- Other muscles indicate their location by including the terms *lateralis* and *medialis* in their names. *Lateralis* means toward the side. *Medialis* means toward the midline. For example, the *vastus lateralis* and the *vastus medialis* (see Figure 4.10). These muscles flex and extend the leg at the knee.
- Some muscles indicate their location by including external and internal in their names. *External*, or *superficial* mean near the surface and *internal* means deeper location. The *external oblique* and *internal oblique* flex and rotate the spinal column and compress the abdomen.

#### **Muscles Named for Fiber Direction**

Some muscles are named for the direction in which their fibers run (Figure 4.12).

• **Oblique** (oh-**BLEEK**) means slanted or at an angle. As an example, the *external oblique* and *internal oblique* muscles have a slanted alignment.

- Rectus (RECK-tus) means in straight alignment with the vertical axis of the body. As an example, the *rectus abdominis* muscle has a straight alignment.
- A sphincter (SFINK-ter) is a ring-like muscle that tightly constricts the opening of a passageway. A sphincter is named for the passage involved. As an example, the *anal sphincter* closes the anus.
- Transverse (trans-VERSE) means in a crosswise direction. An example is the *transverse abdominis* muscle, which has a crosswise alignment.

# Muscles Named for Number of Divisions

Muscles may be named according to the number of divisions forming them (see Figure 4.3).

- The biceps brachii (BRAY-kee-eye), also known as the biceps, is formed from two divisions (bi- means two, and -ceps means head). This muscle of the anterior upper arm flexes the elbow.
- The triceps brachii (BRAY-kee-eye), also known as the *triceps*, is formed from three divisions (tri- means three, and -ceps means head). This muscle of the posterior upper arm extends the elbow.

#### **Muscles Named for Their Size or Shape**

Some muscles are named because they are broad or narrow or large or small.

- For example, the gluteus maximus (GLOO-tee-us) is the largest muscle of the buttock (see Figure 4.11).
- Other muscles are named because they are shaped like a familiar object. For example, the **deltoid muscle** is shaped like an inverted triangle or the Greek letter delta. The deltoid forms the muscular cap of the shoulder (see Figures 4.10 and 4.11).

#### **Muscles Named for Strange Reasons**

Some muscles, such as the hamstrings, have seemingly strange names. The reason this group of muscles is so named is because these are the muscles by which a butcher hangs a slaughtered pig.

The hamstring group, located at the back of the upper leg, consists of three separate muscles: the *biceps femoris, semitendinosus*, and *semimembranosus* muscles. The primary functions of the hamstrings are knee flexion and hip extension (see Figure 4.11).

# MEDICAL SPECIALTIES RELATED TO THE MUSCULAR SYSTEM

- An exercise physiologist (fiz-ee-OL-oh-jist) is a specialist who works under the supervision of a physician to develop, implement, and coordinate exercise programs, and administer medical tests to promote physical fitness.
- A neurologist (new-ROL-oh-jist) is a physician who specializes in treating the causes of paralysis and similar muscular disorders in which there is a loss of function.
- A physiatrist (fiz-ee-AT-rist) is a physician who specializes in physical medicine and rehabilitation with the focus on restoring function. *Rehabilitation* is restoration, following disease, illness, or injury, of the ability to function in a normal or near-normal manner.
- A rheumatologist (roo-mah-TOL-oh-jist) is a physician who specializes in the diagnosis and treatment of arthritis and disorders such as osteoporosis, fibromyalgia and tendonitis that are characterized by inflammation in the joints and connective tissues.
- A sports medicine physician specializes in treating sports-related injuries of the bones, joints, and muscles.

# PATHOLOGY OF THE MUSCULAR SYSTEM

#### Fibers, Fascia, and Tendons

- Fasciitis (fas-ee-EYE-tis), which is also spelled *fascitis*, is inflammation of a fascia (fasci means fascia, and -itis means inflammation).
- Fibromyalgia syndrome (figh-broh-my-AL-jee-ah) is a debilitating chronic condition characterized by fatigue, diffuse and or specific muscle, joint, or bone pain, and a wide range of other symptoms (fibr/o means fibrous connective tissue, my means muscle, and -algia means pain). *Debilitating* means a condition causing weakness. Contrast fibromyalgia syndrome with *chronic fatigue syndrome*.
- Tenodynia (ten-oh-DIN-ee-ah), also known as *tenal-gia*, is pain in a tendon (ten/o means tendon, and -dynia means pain).
- Tendinitis (ten-dih-NIGH-tis) is an inflammation of the tendons caused by excessive or unusual use of the joint (tendon means tendon, and -itis means inflammation). The terms *tendonitis, tenonitis,* and *tenontitis* all have the same meaning.

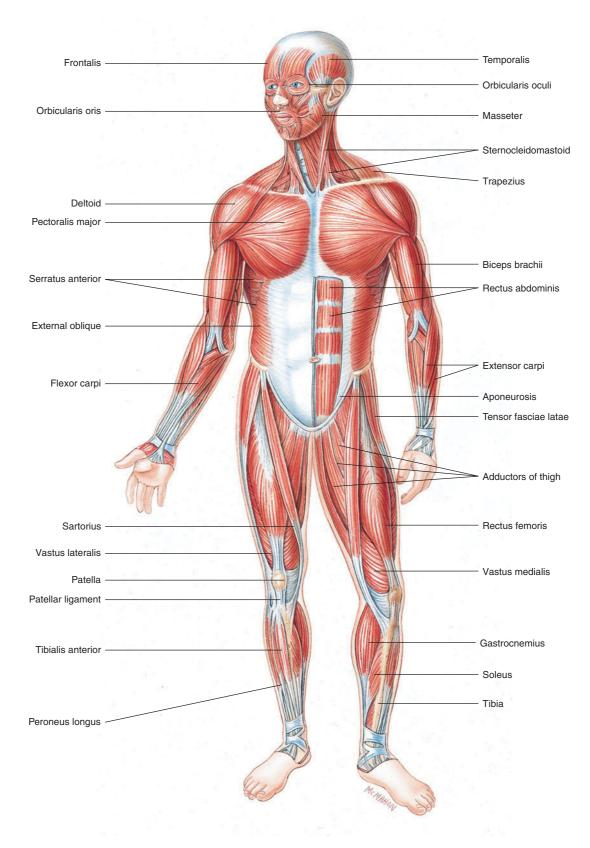

FIGURE 4.10 Superficial muscles of body (anterior view).

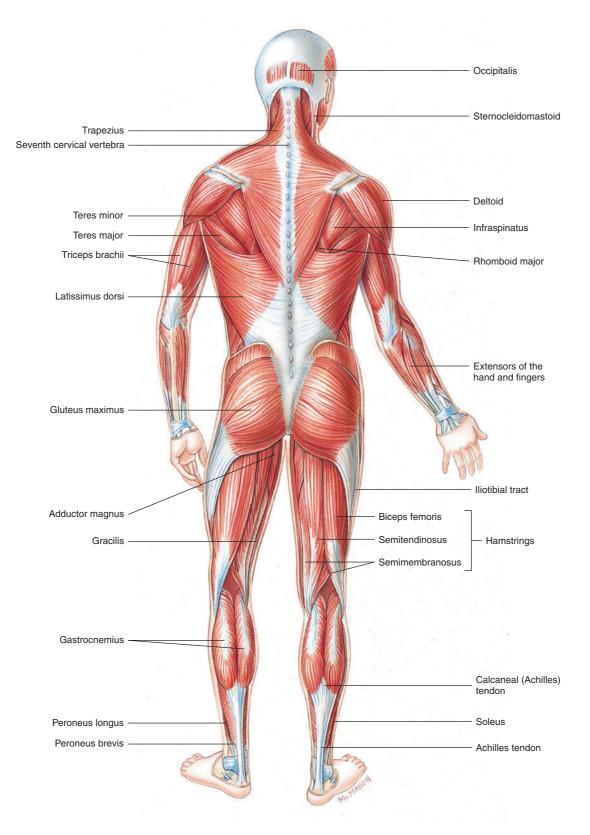

FIGURE 4.11 Superficial muscles of body (posterior view).

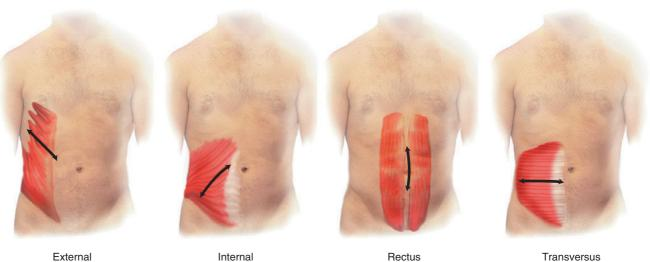

External oblique

Internal oblique Rectus abdominis

Transversus abdominis

FIGURE 4.12 Examples of muscles named for their direction.

#### **Chronic Fatigue Syndrome**

**Chronic fatigue syndrome** (CFS) is a disorder of unknown cause that affects many body systems. It is discussed in this chapter because many of the symptoms are similar to those of the fibromyalgia syndrome.

- CFS is a debilitating and complex disorder characterized by profound fatigue that is not improved by bed rest and may be made worse by physical or mental activity.
- Those with CFS often function at a much lower level of activity than they were capable of before the beginning of the illness. This persistent overwhelming fatigue lasts more than 2 months and does not improve with bed rest.

## **Muscle Disorders**

- An adhesion (ad-HEE-zhun) is a band of fibrous tissue that holds structures together abnormally. Adhesions can form in muscles, or in internal organs, as the result of an injury or surgery.
- Atrophy (AT-roh-fee) means weakness or wearing away of body tissues and structures. Atrophy of a muscle or muscles can be caused by pathology or by disuse of the muscle over a long period of time.
- Myalgia (my-AL-jee-ah), also known as *myodynia*, is tenderness or pain in the muscles (my means muscle, and -algia means pain).
- A myocele (MY-oh-seel) is the herniation (protrusion) of muscle substance through a tear in the fascia surrounding it (my/o means muscle, and -cele means a

hernia). A *hernia* is the protrusion of a part or structure through the tissues normally containing it.

- Myolysis (my-OL-ih-sis) is the degeneration of muscle tissue (my/o means muscle, and -lysis means destruction or breaking down in disease). *Degeneration* means deterioration or breaking down. *Deterioration* means the process of becoming worse.
- Myomalacia (my-oh-mah-LAY-shee-ah) is abnormal softening of muscle tissue (my/o means muscle, and -malacia means abnormal softening).
- Myorrhexis (my-oh-RECK-sis) is the rupture or tearing of a muscle (my/o means muscle, and -rrhexis means rupture).
- Polymyositis (pol-ee-my-oh-SIGH-tis) is a muscle disease characterized by the simultaneous inflammation and weakening of voluntary muscles in many parts of the body (poly- means many, myos means muscle, and -itis means inflammation). The affected muscles are typically those closest to the trunk or torso, and the resulting weakness can be severe.
- Sarcopenia (sar-koh-PEE-nee-ah) is the loss of muscle mass, strength, and function that comes with aging (sarc/o means flesh, and -penia means deficiency). A weight or resistance training program can significantly improve muscle mass and slow, but not stop this process.

#### **Muscle Tone**

**Muscle tone**, also known as *tonus*, is the state of balanced muscle tension (contraction and relaxation) that makes

normal posture, coordination, and movement possible. As used here the term *tonic* means pertaining to muscle tone.

- Atonic (ah-TON-ick) means lacking normal muscle tone or strength (a- means without, ton means tone, and -ic means pertaining to).
- Dystonia (dis-TOH-nee-ah) is a condition of abnormal muscle tone that causes the impairment of voluntary muscle movement (dys- means bad, ton means tone, and -ia means condition).
- Hypertonia (high-per-TOH-nee-ah) is a condition of excessive tone of the skeletal muscles (hyper- means excessive, ton means tone, and -ia means condition). Hypertonia is the opposite of *hypotonia*.
- Hypotonia (high-poh-TOH-nee-ah) is a condition in which there is diminished tone of the skeletal muscles (hypo- means deficient, ton means tone, and -ia means condition). Hypotonia is the opposite of *hypertonia*.
- Myotonia (my-oh-TOH-nee-ah) is a neuromuscular disorder characterized by the slow relaxation of the muscles after a voluntary contraction (my/o means muscle, ton means tone, and -ia means condition).

#### **Voluntary Muscle Movement**

- Ataxia (ah-TACK-see-ah) is the inability to coordinate muscle activity during voluntary movement (a- means without, tax means coordination, and -ia means condition). These movements, which are often shaky and unsteady, are most frequently caused by abnormal activity in the cerebellum (see Chapter 10).
- Dystaxia (dis-TACK-see-ah), also known as *partial ataxia*, is a mild form of ataxia (dys- means bad, tax means coordination, and -ia means condition).
- A contracture (kon-TRACK-chur) is the permanent tightening of fascia, muscles, tendons, ligaments, or skin that occurs when normally elastic connective tissues are replaced with nonelastic fibrous tissues. The most common causes of contractures are scarring or the lack of use due to immobilization or inactivity.
- Intermittent claudication (klaw-dih-KAY-shun) is pain in the leg muscles that occurs during exercise and is relieved by rest. *Intermittent* means coming and going at intervals, and *claudication* means limping. This condition, which is due to poor circulation, is associated with peripheral vascular disease (see Chapter 5).

- A spasm is a sudden, violent, involuntary contraction of one or more muscles.
- A **cramp** is a localized muscle spasm named for its cause, such as a heat cramp or writer's cramp.
- Spasmodic torticollis (spaz-MOD-ick tor-tih-KOL-is), also known as *wryneck*, is a stiff neck due to spasmodic contraction of the neck muscles that pull the head toward the affected side. *Spasmodic* means relating to a spasm, and *torticollis* means a contraction, or shortening, of the muscles of the neck.

#### **Muscle Function**

- Bradykinesia (brad-ee-kih-NEE-zee-ah) is extreme slowness in movement (brady- means slow, kines means movement, and -ia means condition). This is one of the symptoms of Parkinson's disease, which is discussed in Chapter 10.
- Dyskinesia (dis-kih-NEE-zee-ah) is the distortion or impairment of voluntary movement such as in a tic or spasm (dys- means bad, kines means movement, and -ia means condition). A *tic* is a spasmodic muscular contraction that often involves parts of the face. Although these movements appear purposeful, they are not under voluntary control.
- Hyperkinesia (high-per-kye-NEE-zee-ah), also known as *hyperactivity*, is abnormally increased muscle function or activity (hyper- means excessive, kines means movement, and -ia means condition). Hyperkinesia is the opposite of *hypokinesia*.
- Hypokinesia (high-poh-kye-NEE-zee-ah) is abnormally decreased muscle function or activity (hypomeans deficient, kines means movement, and -ia means condition). Hypokinesia is the opposite of hyperkinesia.

#### **Myoclonus**

**Myoclonus** (**my**-oh-**KLOH**-nus) is the sudden, involuntary jerking of a muscle or group of muscles (**my**/**o** means muscle, **clon** mean violent action, and **-us** is a singular noun ending).

- Nocturnal myoclonus (nock-TER-nal my-oh-KLOHnus) is jerking of the limbs that can occur normally as a person is falling asleep. *Nocturnal* means pertaining to night.
- Singultus (sing-GUL-tus), also known as *hiccups*, is myoclonus of the diaphragm that causes the characteristic hiccup sound with each spasm.

#### Myasthenia Gravis

**Myasthenia gravis** (my-as-THEE-nee-ah GRAH-vis) is a chronic autoimmune disease that affects the neuromuscular junction and produces serious weakness of voluntary muscles. *Myasthenia* means muscle weakness (my means muscle, and -asthenia means weakness or lack of strength). *Gravis* comes from the Latin meaning grave or serious.

#### Muscular Dystrophy

The condition commonly known as **muscular dystrophy** (**DIS**-troh-fee) is properly referred to as *muscular dystrophies*. This general term describes a group of more than 30 genetic diseases that are characterized by progressive weakness and degeneration of the skeletal muscles that control movement, without affecting the nervous system. There is no specific treatment to stop or reverse any form of muscular dystrophy. Three of the most common forms are described below.

- Duchenne muscular dystrophy (DMD) is the most common form of muscular dystrophy. This condition affects primarily boys with onset between the ages of 3 and 5 years. The disorder progresses rapidly so that most of these boys are unable to walk by age 12 and later need a respirator to breathe.
- Becker muscular dystrophy (BMD) is very similar to, but less severe than, Duchenne muscular dystrophy.

#### **Repetitive Stress Disorders**

**Repetitive stress disorders**, also known as *repetitive motion disorders*, are a variety of muscular conditions that result from repeated motions performed in the course of normal work, daily activities, or recreation such as sports. The symptoms caused by these frequently repeated motions involve muscles, tendons, nerves, and joints.

- Compartment syndrome involves the compression of nerves and blood vessels due to swelling within the enclosed space created by the fascia that separates groups of muscles. This syndrome can be caused by trauma, tight bandages or casts, or by repetitive activities such as running.
- Overuse injuries are minor tissue injuries that have not been given time to heal. Such injuries can be caused by spending hours at the computer keyboard or by lengthy sports training sessions.
- Overuse tendinitis (ten-dih-NIGH-tis), also known as overuse tendinosis, is inflammation of tendons caused

by excessive or unusual use of a joint (**tendin**- means tendon, and **-itis** means inflammation).

Stress fractures, which are also overuse injuries, are discussed in Chapter 3.

#### Myofascial Pain Syndrome

**Myofascial pain syndrome** is a chronic pain disorder that affects muscles and fascia throughout the body. This condition, which is caused by the development of trigger points, produces local and referred muscle pain. *Trigger points* are tender areas that most commonly develop where the fascia comes into contact with a muscle. *Referred pain* describes pain that originates in one area of the body, but felt in another.

#### **Rotator Cuff Injuries**

- Impingement syndrome (im-PINJ-ment) occurs when inflamed and swollen tendons are caught in the narrow space between the bones within the shoulder joint. A common sign of impingement syndrome is discomfort when raising your arm above your head.
- Rotator cuff tendinitis (ten-dih-NIGH-tis) is an inflammation of the tendons of the rotator cuff (Figure 4.13). This condition is often named for the cause, such as *tennis shoulder* or *pitcher's shoulder*.
- A ruptured rotator cuff develops when rotator cuff tendinitis is left untreated or if the overuse continues. This occurs as the irritated tendon weakens and tears.

#### Carpal Tunnel Syndrome

The carpal tunnel is a narrow, bony passage under the carpal ligament that is located one-fourth of an inch below the inner surface of the wrist. *Carpal* means pertaining to the wrist. The median nerve, and the tendons that bend the fingers, pass through this tunnel (Figure 4.14).

**Carpal tunnel syndrome** symptoms occur when the tendons that pass through the carpal tunnel are chronically overused and become inflamed and swollen.

- This swelling creates pressure on the median nerve as it passes through the carpal tunnel.
- This pressure causes pain, burning, and paresthesia in the thumb, index finger, and middle finger. The ring finger and little finger are not affected because these fingers are innervated by a different nerve. *Paresthesia* is an abnormal sensation such as burning, tingling, or numbness and is discussed in Chapter 10.
- **Carpal tunnel release** is the surgical enlargement of the carpal tunnel or cutting of the carpal ligament to

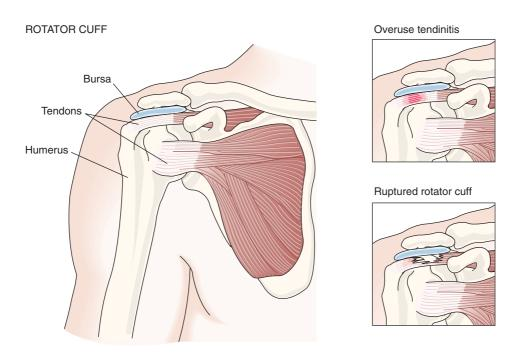

FIGURE 4.13 Diagrammatic views of the rotator cuff in health (left) and with injuries (right).

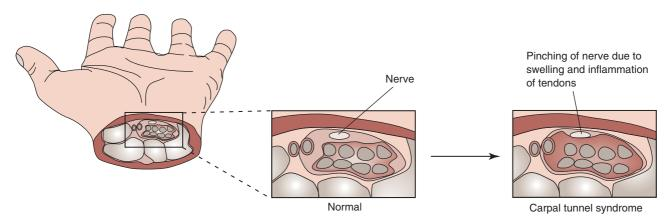

FIGURE 4.14 When the tendons that pass through the carpal tunnel become inflamed and swollen, they pinch the nerve and cause *carpal tunnel syndrome*.

relieve nerve pressure. This treatment is used to relieve the pressure on tendons and nerves in severe cases of carpal tunnel syndrome.

#### **Ganglion Cyst**

A **ganglion cyst** (**GANG**-glee-on **SIST**) is a harmless fluidfilled swelling that occurs most commonly on the outer surface of the wrist. This condition, which can be caused by repeated minor injuries, is usually painless and does not require treatment. (Do not confuse this use of the term ganglion here with the nerve ganglions described in Chapter 10.)

#### **Epicondylitis**

**Epicondylitis** (**ep**-ih-**kon**-dih-**LYE**-tis) is inflammation of the tissues surrounding the elbow (**epi**- means on, **condyl** means condyle, and **-itis** means inflammation).

Lateral epicondylitis, also known as tennis elbow, is characterized by pain on the outer side of the forearm. Medial epicondylitis, also known as golfer's elbow, is characterized by pain on the palm-side of the forearm.

#### Ankle and Foot Problems

- A heel spur is a calcium deposit in the plantar fascia near its attachment to the calcaneus (heel) bone that can be one of the causes of *plantar fasciitis*.
- Plantar fasciitis (PLAN-tar fas-ee-EYE-tis) is an inflammation of the plantar fascia on the sole of the foot. This condition causes foot or heel pain when walking or running (Figure 4.15).

#### **Sports Injuries**

The following injuries are frequently associated with sports overuse; however, some may also be caused by other forms of trauma.

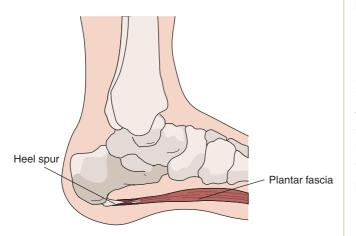

FIGURE 4.15 A heel spur and plantar fasciitis.

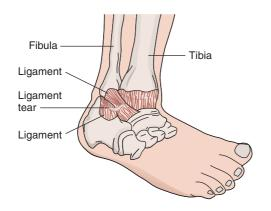

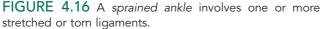

- A sprain is an injury to a joint, such as ankle, knee, or wrist that usually involves a stretched or torn ligament (Figure 4.16).
- A strain is an injury to the body of the muscle or to the attachment of a tendon. Strains usually are associated with overuse injuries that involve a stretched or torn muscle or tendon attachment.
- A shin splint is a painful condition caused by the muscle tearing away from the tibia (shin bone). Shin splints can develop in the anterolateral (front and side) muscles or in the posteromedial (back and middle) muscles of the lower leg (Figures 4.10 and 4.11). This type of injury is usually caused by repeated stress to the lower leg, such as running on hard surfaces.
- A hamstring injury can be a strain or tear on any of the three hamstring muscles that straighten the hip and bend the knee. When these muscles contract too quickly, an injury can occur that is characterized by sudden and severe pain in the back of the thigh.
- Achilles tendinitis (ten-dih-NIGH-tis) is a painful inflammation of the Achilles tendon caused by excessive stress being placed on that tendon.

## **Spinal Cord Injuries**

As described in Chapter 3, the spinal cord is surrounded and protected by the bony vertebrae. This protection is essential because the spinal cord is soft, with the consistency of toothpaste.

- The type of paralysis caused by a spinal cord injury (SCI) is determined by the level of the vertebra closest to the injury. The higher on the spinal cord the injury occurs, the greater the area of the body that may be affected.
- An injury occurs when a vertebra is broken and a piece of the broken bone is pressing into the spinal cord. The cord can also be injured if the vertebrae are pushed or pulled out of alignment.
- When the spinal cord is injured, the ability of the brain to communicate with the body below the level of the injury may be reduced or lost altogether. When that happens, the affected parts of the body will not function normally.
- An *incomplete injury* means that the person has some function below the level of the injury, even though that function isn't normal.
- A *complete injury* means that there is complete loss of sensation and muscle control below the level of the

injury; however, a complete injury does not mean that there is no hope of any improvement.

#### **Types of Paralysis**

Paralysis (pah-RAL-ih-sis) is the loss of sensation and voluntary muscle movements in a muscle through disease or injury to its nerve supply. Damage can be either temporary or permanent (plural, paralyses).

- **Myoparesis** (**my**-oh-**PAR**-eh-sis) is a weakness or slight muscular paralysis (my/o means muscle, and -paresis means partial or incomplete paralysis).
- Hemiparesis (hem-ee-pah-REE-sis) is slight paralysis or weakness affecting one side of the body (hemimeans half, and -paresis means partial or incomplete paralysis). Contrast hemiparesis with hemiplegia.
- Hemiplegia (hem-ee-PLEE-jee-ah) is total paralysis affecting only one side of the body (hemi- means half, and -plegia means paralysis). This form of paralysis is usually associated with a stroke or brain damage. Damage to one side of the brain causes paralysis on the opposite side of the body. An individual affected with hemiplegia is known as a *hemiplegic*. Contrast with hemiparesis.
- **Paraplegia** (par-ah-PLEE-jee-ah) is the paralysis of both legs and the lower part of the body. An individual affected with paraplegia is known as a *paraplegic*.

- Quadriplegia (kwad-rih-PLEE-jee-ah) is paralysis of all four extremities (quadr/i means four, and -plegia means paralysis). An individual affected with quadriplegia is known as a *quadriplegic*.
- **Cardioplegia** (kar-dee-oh-PLEE-jee-ah), also known as *cardiac arrest*, is paralysis of heart muscle (cardi/o means heart, and -plegia means paralysis). This can be caused by a direct blow or trauma. Temporary stopping of cardiac activity can be induced by using drugs.

#### DIAGNOSTIC PROCEDURES OF THE **MUSCULAR SYSTEM**

- **Deep tendon reflexes** (DTR) are tested with a reflex hammer that is used to strike a tendon (Figure 4.17). A *reflex* is an involuntary response to a stimulus. No response, or an abnormal response, can indicate a disruption of the nerve supply to the involved muscles. Reflexes also are lost in deep coma or because of medication such as heavy sedation.
- **Range of motion testing** (ROM) is a diagnostic procedure to evaluate joint mobility and muscle strength (Figure 4.18). Range of motion exercises are used to increase strength, flexibility, and mobility.

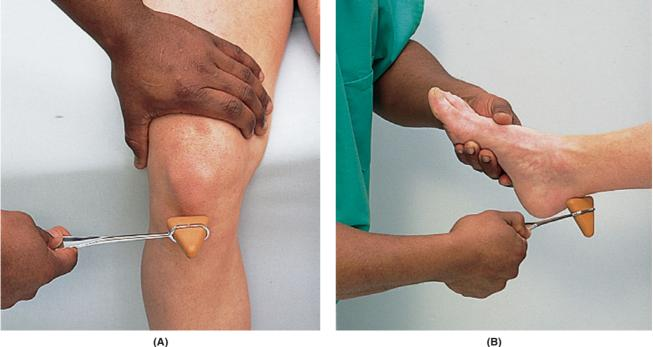

(A)

FIGURE 4.17 Assessment of deep tendon reflexes. (A) Testing the patellar reflex. (B) Testing the Achilles tendon reflexe.

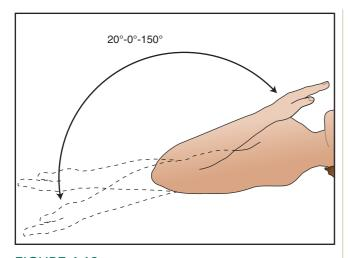

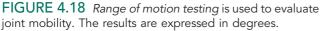

- Electromyography (ee-leck-troh-my-OG-rah-fee) is a diagnostic test that measures the electrical activity within muscle fibers in response to nerve stimulation (electr/o means electricity, my/o means muscle, and -graphy means the process of producing a picture or record). The resulting record is called an *electromyogram*. Electromyography is most frequently used when people have symptoms of weakness, and examination shows impaired muscle strength.
- Electroneuromyography (ee-leck-troh-new-roh-my-OG-rah-fee), also known as *nerve conduction studies*, is a diagnostic procedure for testing and recording neuromuscular activity by the electric stimulation of the nerve trunk that carries fibers to and from the muscle (electr/o means electricity, neur/o means nerve, my/o means muscle, and -graphy means the process of producing a picture or record). The primary goal of this examination is to determine the site of a nerve lesion or of muscle pathology.

# TREATMENT PROCEDURES OF THE MUSCULAR SYSTEM

#### **Medications**

An antispasmodic, also known as an anticholingeric, is administered to suppress smooth muscle contractions of the stomach, intestine, or bladder. For example, *atropine* is an antispasmodic that can be administered preoperatively to relax smooth muscles during surgery.

- A skeletal muscle relaxant is administered to relax certain muscles and to relieve the stiffness, pain, and discomfort caused by strains, sprains, or other muscle injuries. These medications act on the central nervous system and may have a negative interaction with alcohol and some antidepressants (see Chapter 10).
- A neuromuscular blocker, also known as a *neuro-muscular blocking agent*, is a drug that causes temporary paralysis by blocking the transmission of nerve stimuli to the muscles. These drugs are used as an adjunct to anesthesia during surgery to cause skeletal muscles to relax. As used here, *adjunct* means in addition to.

#### **Ergonomics**

**Ergonomics** (er-goh-**NOM**-icks) is the study of the human factors that affect the design and operation of tools and the work environment. This term is usually applied to the design of equipment and workspaces, with the goal of reducing injuries, strain and stress.

## **Occupational and Physical Therapy**

**Occupational therapy** consists of activities to promote recovery and rehabilitation to assist patients in normalizing their ability to perform the **activities of daily living** (ADL). These activities include bathing, grooming, brushing teeth, eating, and dressing.

**Physical therapy** is treatment to prevent disability or to restore functioning through the use of exercise, heat, massage, and other methods to improve circulation, flexibility, and muscle strength.

- Myofascial release is a specialized soft tissue manipulation technique used to ease the pain of conditions such as fibromyalgia, myofascial pain syndrome, movement restrictions, temporomandibular joint disorders (TMJ), and carpal tunnel syndrome.
- Therapeutic ultrasound utilizes high-frequency sound waves to treat muscle injuries by generating heat deep within muscle tissue. This heat eases pain, reduces muscle spasms, and accelerates healing by increasing the flow of blood into the target tissues.

#### RICE

The most common first aid treatment of muscular injuries is known by the acronym **RICE**. These letters stand for **R**est, **I**ce, **C**ompression, and **E**levation. Rest and ice are recommended for the first few days after the injury to ease pain. Compression, such as wrapping with a stretch bandage, and elevation help to minimize swelling.

After the first few days, as the pain decreases, using heat, accompanied by stretching and light exercises, helps to bring blood to the injured area to speed healing.

#### Fascia

- A fasciotomy (fash-ee-OT-oh-mee) is a surgical incision through the fascia to relieve tension or pressure (fasci means fascia, and -otomy means a surgical incision). Without this procedure, the pressure causes a loss of circulation that damages the affected tissues.
- Fascioplasty (FASH-ee-oh-plas-tee) is the surgical repair of fascia (fasci/o means fascia, and -plasty means surgical repair).

#### **Tendons**

- Tenodesis (ten-ODD-eh-sis) is the surgical suturing of the end of a tendon to a bone (ten/o means tendon, and -desis means to bind or tie together). Tenodesis is the opposite of *tenolysis*.
- Tenolysis (ten-OL-ih-sis), also known as *tendolysis*, is the release of a tendon from adhesions (ten/o means tendon, and -lysis means to set free). Tenolysis is the opposite of *tenodesis*.
- A tenectomy (teh-NECK-toh-mee), also known as a *tenonectomy*, is the surgical resection of a portion of a tendon or tendon sheath (ten means tendon, and -ectomy means surgical removal). The term *resection* describes the removal of tissue or part or all of an organ by surgery.
- Tenoplasty (TEN-oh-plas-tee), also known as *tendi-noplasty*, is the surgical repair of a tendon (ten/o means tendon, and -plasty means surgical repair).

- Tenorrhaphy (ten-OR-ah-fee) is surgical suturing together of the divided ends of a tendon (ten/o means tendon, and -rrhaphy means surgical suturing).
- A tenotomy (teh-NOT-oh-mee), also known as a tendotomy, is the surgical division of a tendon for relief of a deformity caused by the abnormal shortening of a muscle, such as strabismus (ten means tendon, and -otomy means surgical incision). Strabismus is discussed in Chapter 11.

#### **Muscles**

- A myectomy (my-ECK-toh-mee) is the surgical excision of a portion of a muscle (my means muscle, and -ectomy means surgical removal). *Excision* means cutting out or removal.
- Myoplasty (MY-oh-plas-tee) is the surgical repair of a muscle (my/o means muscle, and -plasty means surgical repair).
- Myorrhaphy (my-OR-ah-fee) is the surgical suturing a muscle wound (my/o means muscle, and -rrhaphy means surgical suturing).
- A myotomy (my-OT-oh-mee) is a surgical incision into a muscle (my means muscle, and -otomy means surgical incision).

# ABBREVIATIONS RELATED TO THE MUSCULAR SYSTEM

Table 4.2 presents an overview of the abbreviations related to the terms introduced in this chapter. Note: To avoid errors or confusion, always be cautious when using abbreviations.

## TABLE 4.2

Abbreviations Related to the Muscular System

carpal tunnel syndrome = CTS	<b>CTS</b> = carpal tunnel syndrome
electromyography = EMG	EMG = electromyography
fibromyalgia syndrome = FMS	FMS = fibromyalgia syndrome
hemiplegia = hemi	<b>hemi</b> = hemiplegia
impingement syndrome = IS	<b>IS</b> = impingement syndrome
intermittent claudication = IC	<b>IC</b> = intermittent claudication
muscular dystrophy = MD	<b>MD</b> = muscular dystrophy
myasthenia gravis = MG	<b>MG</b> = myasthenia gravis
polymyositis = PM	<b>PM</b> = polymyositis
quadriplegia, quadriplegic = quad	<b>quad</b> = quadriplegia, quadriplegic
repetitive stress disorder = RSD	<b>RSD</b> = repetitive stress disorder

# LEARNING EXERCISES

# MATCHING WORD PARTS 1

Write the correct answer in the middle column.

	Definition	Correct Answer	<b>Possible Answers</b>
4.1.	condition		-cele
4.2.	fascia		fasci/o
4.3.	fibrous connective tissue		fibr/o
4.4.	hernia, swelling		-ia
4.5.	movement, motion		kines/o, kinesi/o

# MATCHING WORD PARTS 2

Write the correct answer in the middle column.

Definition	Correct Answer	Possible Answers
4.6. coordination		my/o
4.7. muscle		-rrhexis
4.8. rupture		tax/o
4.9. tendon		tend/o
4.10. tone		ton/o

## MATCHING MUSCLE DIRECTIONS AND POSITIONS

Write the correct answer in the middle column.

Definition	Correct Answer	<b>Possible Answers</b>
4.11. cross-wise		lateralis
4.12. ring-like		oblique
4.13. slanted at an angle		rectus

The Muscular	<b>S</b> YSTEM	115
--------------	----------------	-----

4.14	. straight			sphincter
4.15	. toward the side			transverse
_				
DEFI	NITIONS			
Select	t the correct answer and wri	te it on the line provided.		
4.16.	The	muscles are under volu	ntary control.	
	involuntary	nonstriated	skeletal	visceral
4.17.	A/An		is thickening on the surfa	ace of the calcaneus bone.
	heel spur im	pingement syndrome	overuse injury	shin splint
4.18.	Turning the hand so the pa	lm is upward is called	·	
	extension	flexion	pronation	supination
4.19.	One of the symptoms of Pa	rkinson's disease is	, which is e	extreme slowness of
	movement.			
	bradykinesia	dyskinesia	hypotonia	myotonia
4.20.	A/An		is a physician who spe	cializes in physical
	medicine and rehabilitation	with the focus on restoring fu	nction.	
	exercise physiologist	physiatrist	physiologist	rheumatologist
4.21.	The term		means pertaining to	muscle tissue and fascia.
	aponeurosis	fibrous sheath	myocardium	myofascial
4.22.	A/An	is a narrow band of no	nelastic, fibrous tissue that att	aches a muscle to bone.
	aponeurosis	fascia	ligament	tendon
4.23.	A band of fibers that holds	structures together abnormally	is a/an	These bands can
	form as the result of an inju	ary or surgery.		
	adhesion	aponeurosis	atrophy	contracture

4.24.	The paralysis of both legs	and the lower part of the	body is known as	·
	hemiparesis	hemiplegia	paraplegia	quadriplegia
4.25.	The medical term meaning	g pain in a tendon is	or to	enalgia.
	tenodesis	tenodynia	tendinosis	tenolysis
Авы	REVIATION IDENTIFICATION	N		
Write	e the correct answer on the	line provided.		
4.26.	CTS	-		
4.27.	DTR			_
4.28.	ROM			_
4.29.	RSD			_
4.30.	SCI			_
	CH WORD?	te it on the line provided	1	
		_		
4.31.				n
	-		hat involve a stretched or torn	muscle or tendon attachment.
	sprain	strain		
4.32.	A		is a drug that ca	uses temporary muscle paralysis
	by blocking the transmission	on of nerve stimuli to the	muscles.	
	neuromuscular blocker	skeletal muscle relax	ant	
4.33.	The condition of abnorma	l muscle tone that results	in impairment of voluntary n	nuscle movement is known
	as	·		
	dystaxia	dystonia		
4.34.	Inflamed and swollen tend	lons caught in the narrow	space between the bones wit	hin the shoulder joint cause the
	condition known as			
	impingement syndrome	intermittent claudica	tion	

116

CHAPTER 4

4.35. The study of the human factors that affect the design and operation of tools and the work environment is known

as	
ergonomics	kinesiology

#### SPELLING COUNTS

Find the misspelled word in each sentence. Then write that word, spelled correctly, on the line provided.

- 4.36. An antispasmydic is administered to suppress smooth muscle contractions of the stomach, intestine or bladder.
- 4.37. The medical term for hiccups is singulutas.
- 4.38. Myasthenia gravias is a chronic autoimmune disease that affects the neuromuscular junction and produces serious weakness of voluntary muscles.
- 4.39. A ganglian cyst is a harmless fluid-filled swelling that occurs most commonly on the outer surface of the wrist.
- 4.40. Pronetion is the movement that turns the palm of the hand downward or backward.

#### **TERM SELECTION**

Select the correct answer and write it on the line provided.

4.41.	The term	means the rupture of a muscle is.		
	myocele	myorrhaphy	myorrhexis	myotomy
4.42.	The term meaning the breaking	ng down of muscle tissue is _		
	Myoclonus	myolysis	myomalacia	myoparesis
4.43.	The term	means abnormally decreased muscle function or activity.		
	hyperkinesia	hypertonia	hypokinesia	hypotonia
4.44.	A/An	injury can be a strain or tear on any of the three muscles that straighten		
	hip and bend the knee.			
	Achilles tendon	hamstring	myofascial	shin splint

4.45.	The specialized soft tissue manipulation technique used to ease the pain of conditions such as fibromyalgia,				
	movement restrictions, and temporomandibular joint disorders is known				
	as		·		
	myofascial release o	ccupational therapy	RICE	therapeutic ultrasound	
SEN.	TENCE COMPLETION				
Write	e the correct term on the line pro	vided.			
4.46.	The process of recording the str	ength of muscle contraction	ons as the resul	t of electrical stimulation is	
	called	(EMG).			
4.47.	An inflammation of the tissues s	surrounding the elbow is l	cnown as	·	
4.48.	The debilitating chronic conditio	n characterized by fatigue,	diffuse and or s	specific muscle, joint, or bone pain, and a	
	wide range of other symptoms is	s known as		syndrome (FMS).	
4.49.	The movement during which th	e knees or elbows are ber	t to decrease th	ne angle of the joints is known	
	as				
4.50.	An inflammation of the plantar	fascia that causes foot or 1	heel pain when	walking or running is known	
	as		·		
4.51.	Pain in the leg muscles that occ	urs during exercise and is	relieved by res	t is known	
	as		This cond	lition is due to poor circulation and is	
	associated with peripheral vascu	ılar disease.			
4.52.	The release of a tendon from adh	esions is known as		This procedure is the opposite of	
	tenodesis.				
4.53.	A/An	is a physician who spe	ecializes in the	diagnosis and treatment of arthritis and	
	other diseases of the joints that	are characterized by infla	mmation in the	connective tissues.	
4.54.	A weakness or slight muscular p	aralysis is known as			
4.55.	A stiff neck due to spasmodic co	ntraction of the neck mus	cles that pull th	e head toward the affected side is known	
	as		or wryneck		

## WORD SURGERY

Divide each term into its component word parts. Write these word parts, in sequence, on the lines provided. When necessary, use a slash (/) to indicate a combining vowel. (You may not need all of the lines provided.)

- 4.56. **Electroneuromyography** is a procedure for testing and recording neuromuscular activity by the electric stimulation of the nerve trunk.
- 4.57. Hyperkinesia means abnormally increased motor function or activity.
- 4.58. Myoclonus is the sudden, involuntary jerking of a muscle or group of muscles.
- 4.59. **Polymyositis** is a muscle disease characterized by the inflammation and weakening of voluntary muscles in many parts of the body at the same time.
- 4.60. Sarcopenia is the age-related reduction in skeletal muscle mass in the elderly.

#### **TRUE/FALSE**

If the statement is true, write **True** on the line. If the statement is false, write **False** on the line.

4.61. \_\_\_\_\_ Overuse tendinitis is inflammation of tendons caused by excessive or unusual use of a joint.

4.62. \_\_\_\_\_\_ Hemiplegia is the total paralysis of the lower half of the body.

- 4.63. \_\_\_\_\_ A spasm is a sudden, violent, involuntary contraction of one or more muscles.
- 4.64. \_\_\_\_\_\_ Ataxia is the distortion of voluntary movement such as in a tic or spasm.
- 4.65. \_\_\_\_\_\_ Striated muscles are located in the walls of internal organs such as the digestive tract, blood vessels, and ducts leading from glands.

#### **CLINICAL CONDITIONS**

Write the correct answer on the line provided.

4.66. George Quinton developed a swelling on the outer surface of his wrist. His doctor diagnosed this as being a/an

\_\_\_\_\_ and explained that this was a harmless fluid-filled

swelling.

4.67. Raul Valladares has a protrusion of a muscle substance through a tear in the fascia surrounding it. This condition is known as a/an \_\_\_\_\_\_\_.

4.68.	Louisa Ferraro experienced		of her leg muscles due to th	ne disuse of these muscles over
	a long period of time.			
4.69.	Jasmine Franklin has		This is a condition in which th	ere is diminished tone of the
	skeletal muscles.			
4.70.	Carolyn Goodwin complained	of profound fatigue	that is not improved by bed rest an	nd was made worse by physical
	or mental activity. After ruling	out other causes, h	ner physician diagnosed her condit	ion as being
			syndrome (CFS).	
4.71.	Chuan Lee, who is a runner, red	juired treatment for		. This
	condition is a painful inflamm	ation of the Achilles	s tendon caused by excessive stress	being placed on that tendon.
4.72.	For the first several days after	his fall, Bob Hill su	ffered severe muscle pain. This co	ndition is known
	as	_ or myodynia.		
4.73.	Jose could not play for his team	because of a/an		This is
	a painful condition caused by	the muscle tearing	away from the tibia.	
4.74.	Due to a spinal cord injury, N	arissa Giannati sufl	fers from	, which is paralysis of
	all four limbs.			
4.75.	Duncan McDougle has slight	oaralysis on one sid	le of his body. This condition, whic	ch was caused by a stroke, is
	known as			
<u>Wн</u>	CH IS THE CORRECT MEDIC	L TERM?		
Selec	t the correct answer and write	it on the line provi	ded.	
4.76.	The term	describes	a neuromuscular disorder characte	erized by the slow relaxation of
	the muscles after a voluntary	contraction.		
	atonic	dystaxia	dystonia	myotonia
4.77.	The term	, which is	s also known as tendinoplasty, is th	ne surgical repair of a tendon.
	tenectomy	tenodesis	tenolysis	tenoplasty
4.78.	During	, the arm m	noves inward and toward the side o	of the body.

abduction adduction circumduction rotation

4.79.	4.79. Abnormal softening of a muscle is known as				
	myomalacia	myorrhaphy	myorrhexis	myosclerosis	
4.80.	4.80. The term means bending the foot upward at the ankle.				
	abduction	dorsiflexion	elevation	plantar flexion	

## CHALLENGE WORD BUILDING

These terms are *not* found in this chapter; however, they are made up of the following familiar word parts. If you need help in creating the term, refer to your medical dictionary.

	poly-	card/o	-desis
		fasci/o	-ectomy
		herni/o	-itis
		my/o	-necrosis
		sphincter/o	-otomy
		-algia	-pathy
			-rrhaphy
4.81.	Any abnormal condition of skeletal	muscles is known as	·
4.82.	Pain in several muscle groups is ki	nown as	
4.83.	. The death of individual muscle fibers is known as		
4.84.	Surgical suturing of torn fascia is k	nown as	
4.85.	A surgical incision into a muscle is	a/an	
4.86.	The surgical attachment of a fascia	to another fascia or to a tendon	is known as
4.87.	Inflammation of the muscle of the	heart is known as	·
4.88.	The surgical removal of fascia is a/	an	
4.89.	The surgical suturing of a defect in	a muscular wall, such as the rep	pair of a hernia, is
	a/an		
4.90.	An incision into a sphincter muscle	e is a/an	·

#### **122** CHAPTER 4

#### LABELING EXERCISES

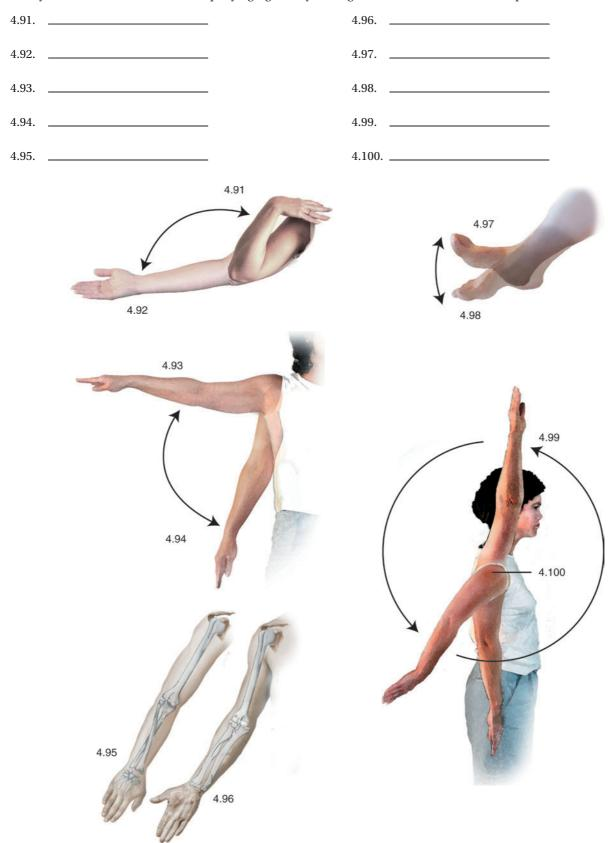

Identify the movements in the accompanying figures by writing the correct term on the line provided.

## THE HUMAN TOUCH: CRITICAL THINKING EXERCISE

The following story and questions are designed to stimulate critical thinking through class discussion or as a brief essay response. There are no right or wrong answers to these questions.

"Leg muscles save back muscles ... Mandatory OSHA meeting Tuesday at noon. Bring lunch," states the company memo. Sandor Padilla, a 28-year-old cargo loader, sighs. "Third meeting this year and its not even June yet!" He has only 2 minutes to reach the tarmac. "Oh well, cargo waits for no man," he thinks as he jogs off to work.

Sandor enjoys his job. It keeps him fit, but lets his mind follow more creative avenues. Today, his thoughts stray to his daughter Reina's fifth birthday party, just 2 weeks away. "A pony or a clown? Hot dogs or tacos?" he muses. Single parenting has its moments. As he is busy thinking of other things, the heavy crate slips, driving him into a squatting position that injures his thigh muscles. His cry of pain brings Janet Wilson, his supervisor, running to help.

The first aid station ices his leg to reduce swelling and pain. After the supervisor completes the incident report, Sandor is taken to the emergency room. Dr. Basra, the orthopedic specialist on call, diagnoses myorrhexis of the left rectus femoris. A myorrhaphy is required to treat this injury. After several days in the hospital, Sandor is sent home with a Vicodin prescription for pain and orders for physical therapy sessions three times a week. He is not expected to return to work for at least 90 days.

AirFreight Systems receives the first report of injury and compares it with the supervisor's incident report. Ruling: Safety Violation. No Liability. Return to work in 30 days or dismissal.

#### **Suggested Discussion Topics**

- **1.** On what basis do you think AirFreight determined that this was a safety violation?
- 2. Use lay terms to explain Sandor's injury and the treatment that was required.
- **3.** He attends the meetings; however on the day of the accident, he was busy thinking about his daughter's birthday party and not about his work. Could the responsibility for this accident be considered negligence on Sandor's part? Do you think Sandor should be held responsible, or blameless, is in this situation? If you think he was responsible, what did he do wrong?
- **4.** It was determined that AirFreight was not responsible for the accident. Therefore do you think the company can take away Sandor's job if he does not return in 30 calendar days?

CHAPTER

# The Cardiovascular System

## **Overview of Structures, Combining Forms, and Functions**

## OF THE CARDIOVASCULAR SYSTEM

Major Structures	Related Combining Forms	PRIMARY FUNCTIONS
Heart	card/o, cardi/o	Pumps blood into the arteries.
Blood Vessels	angi/o, vas/o	Transport blood to and from all areas of the body.
Arteries	arteri/o	Transport blood away from the heart to all parts of the body.
Capillaries	capill/o	Permit the exchange of nutrients and waste products between the blood and the cells.
Veins	phleb/o, ven/o	Return blood from all body parts to the heart.
Blood	hem/o, hemat/o	Brings oxygen and nutrients to the cells and carries away waste.

## VOCABULARY RELATED TO THE CARDIOVASCULAR SYSTEM

This list contains essential word parts and medical terms for this chapter. These terms are pronounced on the student StudyWARE<sup>™</sup>CD-ROM and Audio CDs that are available for use with this text. These and the other important **primary terms** are shown in boldface throughout the chapter. *Secondary terms*, which appear in *orange* italics, clarify the meaning of primary terms.

## Word Parts

- angi/o
- aort/o
- arteri/o
- ather/o
- brady-
- cardi/o
- -crasia
- 🗌 -emia
- erythr/o
- hem/o, hemat/o
- leuk/o
- phleb/o
- tachy-
- thromb/o
- ven/o

#### **Medical Terms**

- □ ACE inhibitor
- anemia (ah-NEE-mee-ah)
- aneurysm (AN-you-rizm)
- angina (an-JIH-nuh)
- angioplasty (AN-jee-oh-plas-tee)
- anticoagulant (an-tih-koh-AG-you-lant)
- aplastic anemia (ay-PLAS-tick ah-NEE-mee-ah)
- arrhythmia (ah-RITH-mee-ah)
- atherectomy (ath-er-ECK-toh-mee)
- **atheroma** (ath-er-OH-mah)
- atherosclerosis (ath-er-oh-skleh-ROH-sis)
- □ atrial fibrillation
- automated external defibrillator (dee-fih-brih-LAY-ter)
- □ beta-blocker
- blood dyscrasia (dis-KRAY-zee-ah)
- District bradycardia (brad-ee-KAR-dee-ah)
- cardiac arrest
- cardiac catheterization (KAR-dee-ack kath-eh-tereye-ZAY-shun)
- **cardiomyopathy** (kar-dee-oh-my-**OP**-pah-thee)
- **carotid endarterectomy** (kah-**ROT**-id **end**-ar-ter-**ECK**-toh-mee)

- □ cholesterol (koh-LES-ter-ol)
- □ chronic venous insufficiency
- □ coronary thrombosis (KOR-uh-nerr-ee throm-BOH-sis)
- defibrillation (dee-fih-brih-LAY-shun)
- ☐ diuretic (dye-you-RET-ick)
- electrocardiogram (ee-leck-troh-KAR-dee-oh-gram)
- embolism (EM-boh-lizm)
- embolus (EM-boh-lus)
- endocarditis (en-doh-kar-DYE-tis)
- erythrocytes (eh-RITH-roh-sights)
- hemoglobin (hee-moh-GLOH-bin)
- hemolytic anemia (hee-moh-LIT-ick ah-NEE-mee-ah)
- hemostasis (hee-moh-STAY-sis)
- ischemic heart disease (iss-KEE-mick)
- leukemia (loo-KEE-mee-ah)
- leukocytes (LOO-koh-sites)
- leukopenia (loo-koh-PEE-nee-ah)
- ☐ megaloblastic anemia (MEG-ah-loh-blas-tick ah-NEE-mee-ah)
- myelodysplastic syndrome (my-eh-loh-dis-PLAStick SIN-drohm)
- ☐ myocardial infarction (my-oh-KAR-dee-al in-FARK-shun)
- orthostatic hypotension (or-thoh-STAT-ick highpoh-TEN-shun)
- paroxysmal atrial tachycardia (par-ock-SIZ-mal tack-ee-KAR-dee-ah)
- pericardium (pehr-ih-KAR-dee-um)
- pernicious anemia (per-NISH-us ah-NEE-mee-ah)
- **phlebitis** (fleh-**BYE**-tis)
- **Raynaud's phenomenon** (ray-NOHZ)
- **septicemia** (sep-tih-SEE-mee-ah)
- □ sickle cell anemia
- **tachycardia** (tack-ee-KAR-dee-ah)
- ☐ thallium stress test (THAL-ee-um)
- **thrombocytopenia (throm**-boh-**sigh**-toh-**PEE**-nee-ah)
- □ thrombolytic (throm-boh-LIT-ick)
- **thrombosis** (throm-**BOH**-sis)
- thrombotic occlusion (throm-BOT-ick ah-KLOOzhun)
- **thrombus** (THROM-bus)
- □ transfusion reaction
- **valvulitis** (val-view-LYE-tis)
- varicose veins (VAR-ih-kohs VAYNS)
- ventricular fibrillation (ven-TRICK-you-ler fihbrih-LAY-shun)
- ventricular tachycardia (ven-TRICK-you-ler tackee-KAR-dee-ah)

## BJECTIVES

On completion of this chapter, you should be able to:

- 1. Describe the heart in terms of chambers, valves, blood flow, heartbeat, and blood supply.
- 2. Differentiate among the three different types of blood vessels and describe the major function of each.
- 3. Identify the major components of blood and the major functions of each component.

#### FUNCTIONS OF THE CARDIOVASCULAR SYSTEM

The **cardiovascularsystem** consists of the heart, blood vessels, and blood. The term *cardiovascular* means pertaining to the heart and blood vessels (**cardi/o** means heart, **vascul** means blood vessels, and **-ar** means pertaining to).

These structures work together to efficiently pump blood to all body tissues.

- Blood is a fluid tissue that transports oxygen and nutrients to the other body tissues.
- Blood returns some waste products from these tissues to the kidneys and carries carbon dioxide back to the lungs.
- Blood cells also play important roles in the immune system, discussed in Chapter 6, and in the endocrine system, discussed in Chapter 13.

#### STRUCTURES OF THE CARDIOVASCULAR SYSTEM

The major structures of the cardiovascular system are the heart, blood vessels, and blood.

#### **The Heart**

The **heart** is a hollow, muscular organ located between the lungs. It is a very effective pump that furnishes the power to maintain the blood flow needed throughout the entire body (Figures 5.1 and 5.2). The pointed lower end of the heart is known as the *apex*.

#### The Pericardium

The **pericardium** (pehr-ih-**KAR**-dee-um), also known as the *pericardial sac*, is the double-walled membranous

- 4. State the difference between pulmonary and systemic circulation.
- 5. Recognize, define, spell, and pronounce the terms related to the pathology and the diagnostic and treatment procedures of the cardiovascular system.

sac that encloses the heart (**peri**- means surrounding, **cardi** means heart, and **-um** is a singular noun ending). *Membranous* means pertaining to membrane, which is a thin layer of pliable tissue that covers or encloses a body part.

- The *parietal pericardium* is the tough outer layer that forms a fibrous sac that surrounds and protects the heart.
- The *visceral pericardium*, which is the inner layer of the pericardium, also forms the outer layer of the heart. When referred to as the outer layer of the heart, it is known as the epicardium (see Figure 5.3).
- Pericardial fluid is found between these two layers, where it acts as a lubricant to prevent friction when the heart beats.

## The Walls of the Heart

The walls of the heart are made up of three layers: the epicardium, myocardium, and endocardium (Figure 5.3).

- The epicardium (ep-ih-KAR-dee-um) is the external layer of the heart and the inner layer of the pericardium (epi- means upon, cardi means heart, and -um is a singular noun ending).
- The myocardium (my-oh-KAR-dee-um), also known as myocardial muscle, is the middle and thickest of the heart's three layers and consists of specialized cardiac muscle tissue (my/o means muscle, cardi means heart, and -um is a singular noun ending). The constant contraction and relaxation of this muscle creates the pumping movement that maintains the flow of blood throughout the body. This muscle tissue is discussed in Chapter 4.
- The endocardium (en-doh-KAR-dee-um), which consists of epithelial tissue, is the inner lining of the heart (endo- means within, cardi means heart, and -

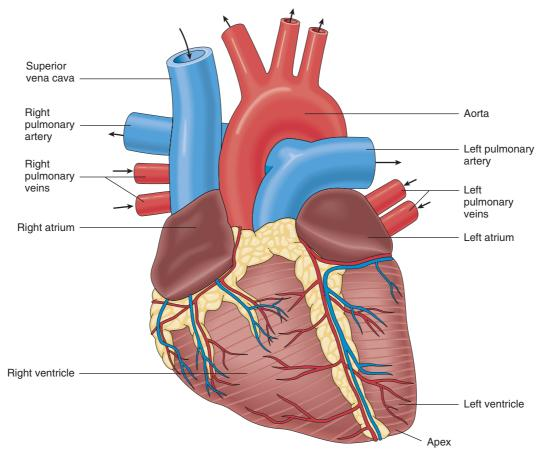

#### FIGURE 5.1 Anterior external view of the heart.

**um** is a singular noun ending). This surface comes into direct contact with the blood as it is being pumped through the heart.

#### Blood Supply to the Myocardium

The myocardium, which beats constantly, must have a continuous supply of oxygen and nutrients plus prompt waste removal in order to survive. If for any reason this blood supply is disrupted, the myocardium in the affected area dies.

The **coronary arteries** (**KOR**-uh-**nerr**-ee), which supply oxygen-rich blood to the myocardium, are shown in red in Figure 5.4. The veins, which are shown here in blue, remove waste products from the myocardium.

### The Chambers of the Heart

The heart is divided into left and right sides. Each side is subdivided to form the four chambers of the heart (see Figure 5.2).

 The atria (AY-tree-ah) are the two upper chambers of the heart. They are the receiving chambers, and all blood vessels coming into the heart enter here (singular, *atrium*).

- The atria are separated by the *interatrial septum*. A *septum* is a wall that separates two chambers.
- The ventricles (VEN-trih-kuhls) are the two lower chambers of the heart. They are the pumping chambers, and all blood vessels leaving the heart emerge from the ventricles. A *ventricle* is defined as a normal hollow chamber of the heart or the brain (see Chapter 10).
- The ventricles of the heart, which are separated by the *interventricular septum*, are the pumping chambers (inter- means between, ventricul means ventricle, and -ar means pertaining to). The walls of the ventricles are thicker than those of the atria because the ventricles must pump blood throughout the body.

## The Valves of the Heart

The flow of blood through the heart is controlled by four valves: the tricuspid, pulmonary semilunar, mitral, and aortic semilunar valves. If any of these valves is not working correctly, blood does not flow properly through

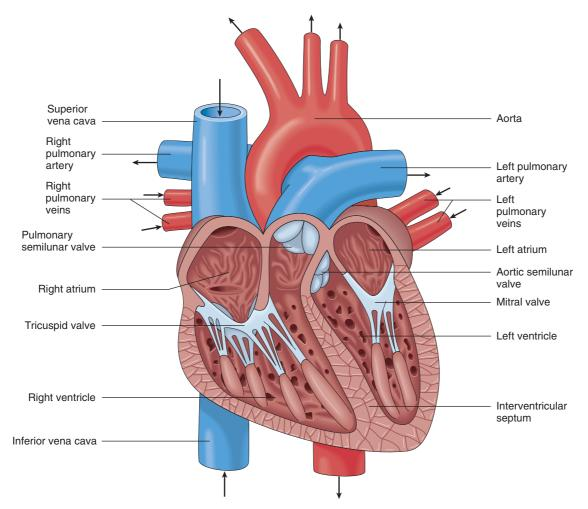

FIGURE 5.2 Anterior cross-section view of the heart.

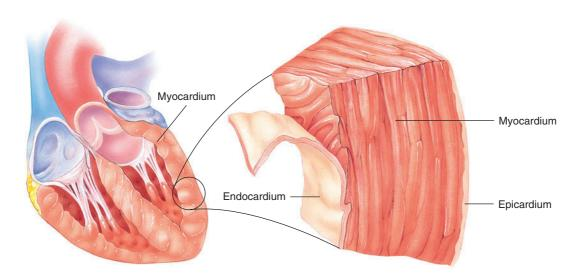

FIGURE 5.3 A simplified view of the tissues of the heart walls.

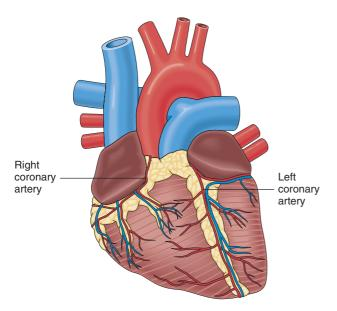

**FIGURE 5.4** The coronary arteries supply blood to the myocardium.

the heart and cannot be pumped effectively to all parts of the body (Figures 5.2 and 5.5).

- The tricuspid valve (try-KUS-pid) controls the opening between the right atrium and the right ventricle.
   *Tricuspid* means having three cusps (points), which describes the shape of this valve.
- The pulmonary semilunar valve (sem-ee-LOO-nar) is located between the right ventricle and the pulmonary artery. *Pulmonary* means pertaining to the lungs, and *semilunar* means half-moon; this valve is shaped like a half-moon.

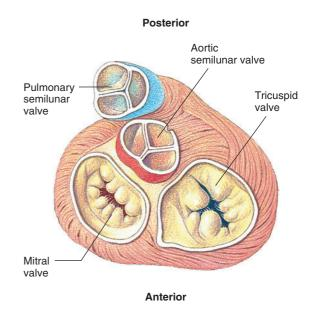

**FIGURE 5.5** The valves of the heart. This is viewed from above with the atria removed.

- The mitral valve (MY-tral), also known as the *bicuspid valve*, is located between the left atrium and left ventricle. *Mitral* means shaped like a bishop's miter (hat). *Bicuspid* means having two cusps (points), which describes the shape of this valve.
- The aortic semilunar valve (ay-OR-tick sem-ee-LOOnar) is located between the left ventricle and the aorta. *Aortic* means pertaining to the aorta, and *semilunar* means half-moon.
- The flow of blood through the heart is summarized in Table 5.1. The red arrows indicate oxygenated blood,

#### **TABLE 5.1**

#### BLOOD FLOW THROUGH THE HEART

$\downarrow$	The <b>right atrium</b> (RA) receives oxygen-poor blood from all tissues, except the lungs, through the superior and inferior venae cavae. Blood flows out of the RA through the tricuspid valve into the right ventricle.
$\downarrow$	The <b>right ventricle</b> (RV) pumps the oxygen-poor blood through the pulmonary semilunar valve and into the pulmonary artery, which carries it to the lungs.
$\downarrow$	The <b>left atrium</b> (LA) receives oxygen-rich blood from the lungs through the four pulmonary veins. The blood flows out of the LA, through the mitral valve, and into the left ventricle.
$\downarrow$	The <b>left ventricle</b> (LV) receives oxygen-rich blood from the left atrium. Blood flows out of the LV through the aortic semilunar valve and into the aorta, which carries it to all parts of the body, except the lungs.
$\downarrow$	Oxygen-poor blood is returned by the venae cavae to the right atrium and the cycle continues.

and blue arrows indicate deoxygenated blood. *Oxygenated* means oxygen-rich or containing an adequate supply of oxygen. *Deoxygenated* means oxygenpoor or not yet containing an adequate supply of oxygen.

#### Systemic and Pulmonary Circulation

Blood is pumped through the systemic and pulmonary circulation systems. Together these systems allow blood to bring oxygen to the cells and to remove waste products (Figure 5.6).

#### **Pulmonary Circulation**

**Pulmonary circulation** is the flow of blood only between the heart and lungs.

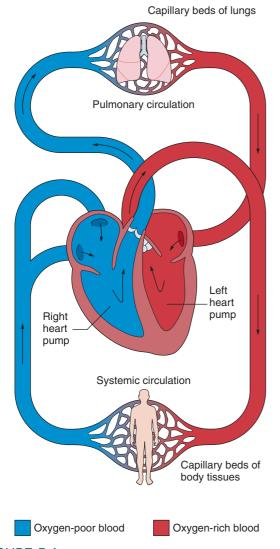

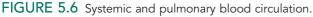

- The pulmonary arteries carry deoxygenated blood out of the right ventricle and into the lungs. This is the only place in the body where deoxygenated blood is carried by arteries instead of veins.
- In the lungs, carbon dioxide from the body is exchanged for oxygen from the inhaled air.
- The pulmonary veins carry the oxygenated blood from the lungs into the left atrium of the heart. This is the only place in the body where veins carry oxygenated blood.

#### Systemic Circulation

**Systemic circulation** includes the flow of blood to all parts of the body *except* the lungs.

- Oxygenated blood flows out of the left ventricle and into arterial circulation.
- The veins carry deoxygenated blood into the right atrium.
- From here, the blood flows into the pulmonary circulation before being pumped out of the heart into the arteries again.

## **The Heartbeat**

To pump blood effectively throughout the body, the contraction and relaxation (beating) of the heart must occur in exactly the correct sequence.

- The rate and regularity of the heart beat is determined by *electrical impulses* from nerves that stimulate the myocardium of the chambers of the heart.
- Also known as the *conduction system*, these electrical impulses are controlled by the sinoatrial (SA) node, atrioventricular (AV) node, and bundle of His (Figure 5.7).

#### The Sinoatrial Node

- The sinoatrial node (sigh-noh-AY-tree-ahl), which is often referred to as the *SA node*, is located in the posterior wall of the right atrium near the entrance of the superior vena cava (see Figure 5.7).
- The SA node establishes the basic rhythm and rate of the heartbeat. For this reason, it is known as the *natural pacemaker* of the heart.
- Electrical impulses from the SA node start each wave of muscle contraction in the heart.
- The impulse in the right atrium spreads over the muscles of both atria, causing them to contract simultaneously. This contraction forces blood into the ventricles.

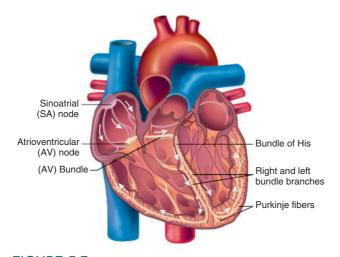

**FIGURE 5.7** An electrical impulse from the SA node travels to the AV node and causes the ventricle to contract.

#### The Atrioventricular Node

- The impulses from the SA node also travel to the atrioventricular node (ay-tree-oh-ven-TRICK-you-lahr), which is also known as the AV node.
- The AV node is located on the floor of the right atrium near the interatrial septum (see Figure 5.7). From here, it transmits the electrical impulses onward to the bundle of His.

#### The Bundle of His

- The bundle of His (HISS) is a group of fibers located within the interventricular septum. These fibers carry an electrical impulse to ensure the sequence of the heart contractions (see Figure 5.7). These electrical impulses travel onward to the right and left ventricles and the Purkinje fibers.
- Purkinje fibers (per-KIN-jee) are specialized conductive fibers located within the walls of the ventricles. These fibers relay the electrical impulses to the cells of the ventricles, and it is this stimulation that causes the ventricles to contract. This contraction of the ventricles forces blood out of the heart and into the aorta and pulmonary arteries (see Figure 5.7).

#### **Electrical Waves**

The activities of the electrical conduction system of the heart can be visualized as wave movements on a monitor or an electrocardiogram (Figure 5.8).

- The *P* wave is due to the stimulation (contraction) of the atria.
- The *QRS complex* shows the stimulation (contraction) of the ventricles. The atria relax as the ventricles contract.

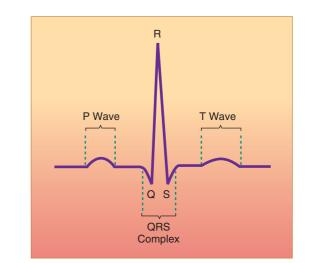

**FIGURE 5.8** The waves of contraction and relaxation of the heart can be visualized on a monitor or as an electrocardiogram (EKG).

• The *T wave* is the recovery (relaxation) of the ventricles.

#### THE BLOOD VESSELS

There are three major types of blood vessels: arteries, capillaries, and veins. These vessels form the arterial and venous circulatory systems (Figures 5.9 and 5.10).

#### **Arteries**

- The arteries are large blood vessels that carry blood away from the heart to all regions of the body.
- The walls of the arteries are composed of three layers. This structure makes them muscular and elastic so they can expand and contract with the pumping beat of the heart. The term *endarterial* means pertaining to the inner portion of an artery or within an artery.
- *Arterial blood* is bright red in color because it is oxygen-rich. It is the pumping action of the heart that causes blood to spurt out when an artery is cut.
- The aorta (ay-OR-tah), which is the largest blood vessel in the body, is the main trunk of the arterial system and begins from the left ventricle of the heart (Figures 5.1 and 5.9).
- The carotid arteries (kah-ROT-id) are the major arteries that carry blood upward to the head. The *common carotid* located on each side of the neck divides into the *internal carotid*, which brings oxygen-rich blood to the brain, and the *external carotid*, which brings blood to the face. Any

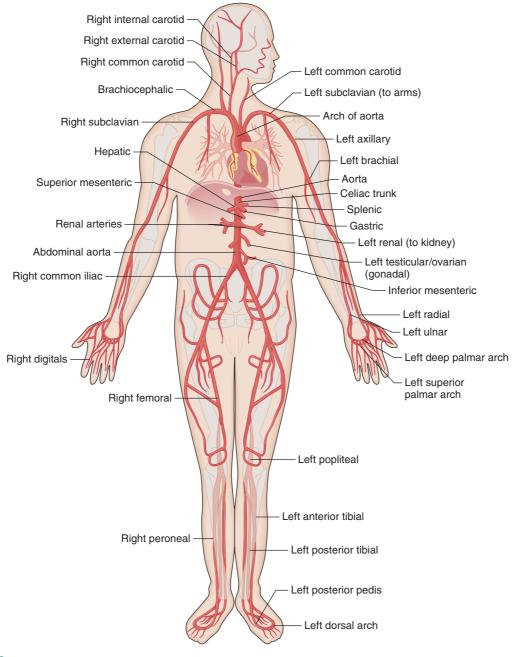

FIGURE 5.9 Anterior view of arterial circulation.

disruption in this flow of blood can result in a stroke or other brain damage.

The arterioles (ar-TEE-ree-ohlz) are the smaller, thinner branches of arteries that carry blood to the capillaries.

#### Veins

**Veins** form a low-pressure collecting system to return oxygen-poor blood to the heart (Figures 5.10 and 5.11).

- The walls of the veins are thinner and less elastic than those of the arteries.
- Veins have valves that enable blood to flow only toward the heart and prevent it from flowing away from the heart (see Figure 5.11).
- Venules (VEN-youls) are smallest veins that join to form the larger veins.
- Superficial veins are located near the body surface.
   Deep veins are located within the tissues and away from the body surface.

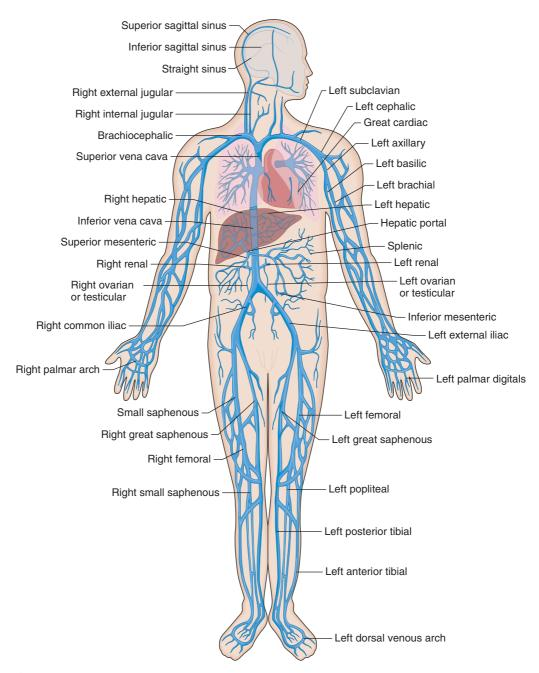

FIGURE 5.10 Anterior view of venous circulation.

#### The Venae Cavae

- The venae cavae (VEE-nee KAY-vee) are the two largest veins in the body. These are the veins that return blood into the heart (singular, *vena cava*).
- The *superior vena cava* transports blood from the upper portion of the body to the heart (Figures 5.1 and 5.2).
- The *inferior vena cava* transports blood from the lower portion of the body to the heart (Figure 5.2).

## Capillaries

**Capillaries**, which are only one epithelial cell in thickness, are the smallest blood vessels in the body. The capillaries form networks of expanded vascular beds that have the important role of delivering oxygen and nutrients to the cells of the tissues (Figure 5.12). *Vascular* means pertaining to blood vessels.

 Arterioles deliver blood to the capillaries. Here the rate of flow of arterial blood slows as it enters one end of the bed.

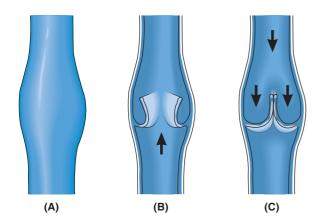

**FIGURE 5.11** Veins contain valves to prevent the backward flow of blood. (A) External view of the vein shows wider area of valve. (B) Internal view with the valve open as blood flows through it toward the heart. (C) Internal view with the valve closed to prevent the back flow of blood.

- The capillaries further slow the flow of blood to allow plasma to flow into the tissues for the exchange of oxygen, nutrients, and waste materials with the surrounding cells.
- Ninety percent of this fluid, which is now oxygen-poor, leaves the opposite end of the capillary bed through the venules, and it continues to flow as venous blood that increases in speed as it begins its return journey to the heart. The remaining 10% of this fluid is left behind in the tissues and becomes lymph (see Chapter 6).

#### **Pulse and Blood Pressure**

The **pulse** is the rhythmic pressure against the walls of an artery caused by the contraction of the heart. The *pulse rate* is discussed in Chapter 15.

- Blood pressure is the measurement of the amount of systolic and diastolic pressure exerted against the walls of the arteries. How to record blood pressure is discussed in Chapter 15.
- Systolic pressure (sis-TOL-ick), which occurs when the ventricles contract, is the highest pressure against the walls of an artery. The term *systole* means contraction of the heart, and *systolic* means pertaining to this contraction phase.
- Diastolic pressure (dye-ah-STOL-ick), which occurs when the ventricles are relaxed, is the lowest pressure against the walls of an artery. The term *diastole* means relaxation of the heart, and *diastolic* means pertaining to this relaxation phase.

#### BLOOD

**Blood** is the fluid tissue in the body. It is composed of 55% liquid plasma and 45% formed elements. As you study these elements, refer to Figure 5.13.

#### Plasma

**Plasma** (**PLAZ**-mah) is a straw-colored fluid that contains nutrients, hormones, and waste products. Plasma is 91% water. The remaining 9% consists mainly of proteins, including the clotting proteins.

- Fibrinogen (figh-BRIN-oh-jen) and prothrombin (proh-THROM-bin) are the clotting proteins found in plasma. They have an important role in clot formation to control bleeding.
- Serum (SEER-um) is plasma fluid after the blood cells and the clotting proteins have been removed.

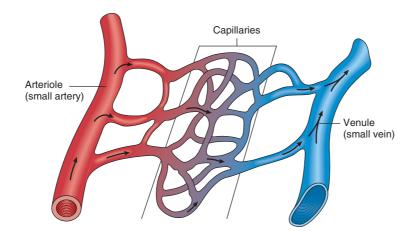

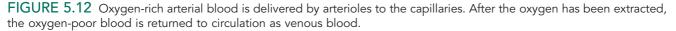

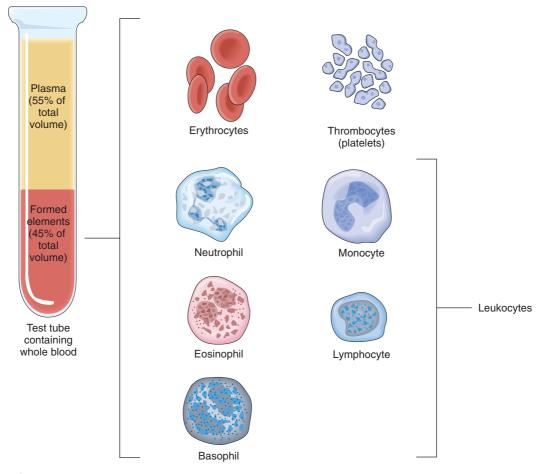

FIGURE 5.13 The major fluid and formed components of blood.

#### Formed Elements of the Blood

The formed elements of the blood include the erythrocytes, leukocytes, and thrombocytes.

#### Erythrocytes

**Erythrocytes** (eh-**RITH**-roh-sights), also known as *red blood cells* (RBC), are mature red blood cells produced by the red bone marrow (**erythr**/**o** means red, and **-cytes** means cells). The primary role of these cells is to transport oxygen to the tissues. This oxygen is transported by the **hemoglobin** (**hee**-moh-**GLOH**-bin), which is the iron-containing pigment of the erythrocytes.

#### Leukocytes

**Leukocytes** (**LOO**-koh-sites), also known as *white blood cells* (WBC), are the blood cells involved in defending the body against infective organisms and foreign substances (**leuk/o** means white, and **-cytes** means cells). The following are the major groups of leukocytes:

 Neutrophils (NEW-troh-fills), which are formed in red bone marrow, are the most common type of WBC. Through phagocytosis, neutrophils play a major role in the immune system's defense against pathogens including bacteria, viruses, and fungi. *Phagocytosis* is the process of destroying pathogens by surrounding and swallowing them.

- Basophils (BAY-soh-fills), which are formed in red bone marrow, are the least common type of WBC.
   Basophils are responsible for the symptoms of allergies.
- Eosinophils (ee-oh-SIN-oh-fills) are formed in red bone marrow and then migrate to tissues throughout the body. Eosinophils destroy parasitic organisms and play a major role in allergic reactions.
- Lymphocytes (LIM-foh-sights) are formed in red bone marrow, lymph nodes, and the spleen (lymph/o means lymph, and -cytes means cells). Lymphocytes identify foreign substances and germs (bacteria or viruses) in the body and produce antibodies that specifically target them. Lymphocytes are discussed further in Chapter 6.
- Monocytes (MON-oh-sights) are formed in red bone marrow, lymph nodes, and the spleen. Through

phagocytosis, monocytes provide immunological defenses against many infectious organisms.

#### Thrombocytes

**Thrombocytes** (**THROM**-boh-sights), also known as *platelets*, are the smallest formed elements of the blood (**thromb/o** means clot, and **-cytes** means cells). The thrombocytes play an important role in the clotting of blood.

- When a blood vessel is damaged, the thrombocytes are activated and become sticky.
- This action causes the thrombocytes to clump together to form a clot that stops the bleeding.

#### **Blood Types**

**Blood types** are classified according to the presence, or absence, of certain antigens. An *antigen* is any substance that the body regards as being foreign.

The four major blood types are **A**, **AB**, **B**, and **O**. The A, AB, and B groups are based on the presence of the A and/or B antigens on the red blood cells. In type O blood, both antigens are absent.

#### The Rh Factor

The **Rh factor** refers to the presence, or absence of the Rh antigen on red blood cells. Because this antigen was first found in Rhesus monkeys, this factor was named for them.

- About 85% of Americans are *Rh positive* (Rh+). This means that these individuals *have* the Rh antigen.
- The remaining 15% are *Rh negative* (Rh–). This means that these individuals *do not have* the Rh antigen.
- The Rh factor is an important consideration in crossmatching blood for transfusions (see Chapter 15).
- The Rh factor can cause difficulties when an Rhpositive infant is born to an Rh-negative mother (see Chapter 14).

## **Blood Gases**

**Blood gases** are gases that are normally dissolved in the liquid portion of blood. The major blood gases are *oxygen*  $(O_2)$ , *carbon dioxide*  $(CO_2)$ , and *nitrogen*  $(N_2)$ .

#### MEDICAL SPECIALTIES RELATED TO THE CARDIOVASCULAR SYSTEM

 A cardiologist (kar-dee-OL-oh-jist) is a physician who specializes in diagnosing and treating abnormalities, diseases, and disorders of the heart (**cardi** means heart, and **-ologist** means specialist).

- A hematologist (hee-mah-TOL-oh-jist) is a physician who specializes in diagnosing and treating abnormalities, diseases, and disorders of the blood and bloodforming tissues (hemat means blood, and -ologist means specialist).
- A vascular surgeon is a physician who specializes in the diagnosis, medical management, and surgical treatment of disorders of the blood vessels.

#### PATHOLOGY OF THE CARDIOVASCULAR SYSTEM

Disorders of the heart can be present from before birth or develop at any time throughout life.

#### **Congenital Heart Defects**

**Congenital heart defects** are structural abnormalities caused by the failure of the heart to develop normally before birth (Figure 5.14). *Congenital* means present at birth. Some congenital heart defects are apparent at birth, whereas others may not be detected until later in life.

#### **Coronary Artery Disease**

**Coronary artery disease** is atherosclerosis of the coronary arteries that reduces the blood supply to the heart muscle. This creates an insufficient supply of oxygen that can cause angina (pain), a myocardial infarction (heart attack), or death. *End-stage coronary artery disease* is characterized by unrelenting angina pain and a severely limited lifestyle.

#### **Atherosclerosis**

Atherosclerosis (ath-er-oh-skleh-ROH-sis) is hardening and narrowing of the arteries caused by a buildup of cholesterol plaque on the interior walls of the arteries (ather/o means plaque or fatty substance, and -sclerosis means abnormal hardening) (Figures 5.14 and 5.15).

- This type of **plaque** (**PLACK**), which is found within the lumen of an artery, is a fatty deposit that is similar to the buildup of rust inside a pipe. (This substance is not the same as *dental plaque*, which is discussed in Chapter 8.)
- The plaque can protrude outward into the lumen of the vessel or protrude inward into the wall of the vessel.
   The *lumen* is the opening within these vessels through which the blood flows.

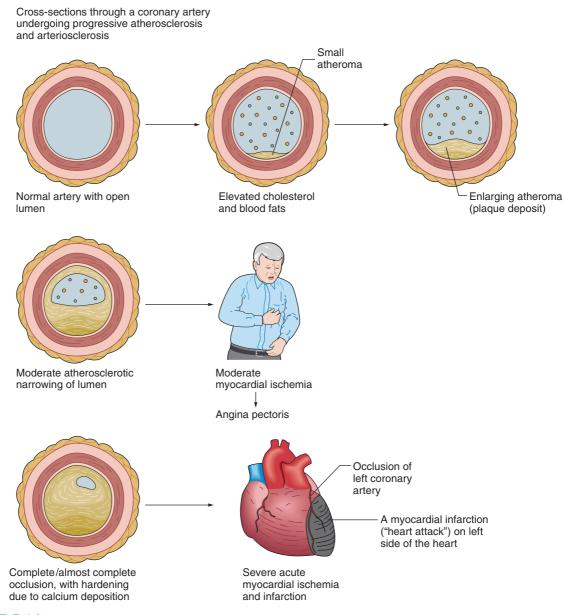

FIGURE 5.14 The progression of coronary heart disease resulting in a myocardial infarction.

An atheroma (ath-er-OH-mah), which is a characteristic of atherosclerosis, is a deposit of plaque on or within the arterial wall (ather means plaque, and -oma means tumor).

#### **Ischemic Heart Disease**

**Ischemic heart disease** (iss-**KEE**-mick) is a group of cardiac disabilities resulting from an insufficient supply of oxygenated blood to the heart. These diseases are usually associated with coronary artery disease. *Ischemic* means pertaining to the disruption of the blood supply.

• **Ischemia** (iss-**KEE**-mee-ah) is a condition in which there is an insufficient oxygen supply due to a restricted

blood flow by to a part of the body (**isch** means to hold back, and **-emia** means blood). For example, *cardiac ischemia* is the lack of blood flow and oxygen to the heart muscle.

#### Angina

**Angina** (an-**JIH**-nuh), also known as *angina pectoris*, is a condition of episodes of severe chest pain due to inadequate blood flow to the myocardium. These episodes are due to ischemia of the heart muscle.

#### Myocardial Infarction

A **myocardial infarction** (**my**-oh-**KAR**-dee-al in-**FARK**shun), also known as a *heart attack*, is the occlusion of

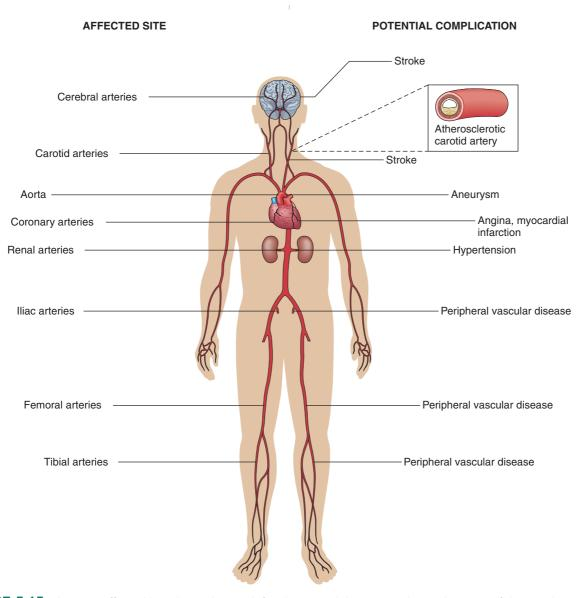

**FIGURE 5.15** The sites affected by atherosclerosis (left column) and the potential complications of this condition (right column).

one or more coronary arteries caused by plaque buildup. As used here, *occlusion* means total blockage.

- Infarction means a sudden insufficiency of blood. An infarct is a localized area of dead tissue caused by a lack of blood.
- This damage to the myocardium impairs the heart's ability to pump blood throughout the body (see Figure 5.14).
- The most frequently recognized symptoms of a myocardial infarction include pain in the middle of the chest that may spread to the back, jaw, or left arm. Many individuals having a heart attack have mild symptoms or none at all.

#### **Heart Failure**

**Heart failure**, which is also referred to as *congestive heart failure*, occurs most commonly in the elderly. This is a chronic condition in which the heart is unable to pump out all of the blood that it receives. The decreased pumping action causes congestion. *Congestion* means a fluid buildup (Figure 5.16).

- Left-sided heart failure, which is also known as pulmonary edema, causes an accumulation of fluid in the lungs. This occurs because the left side of the heart is not efficiently pumping blood to and from the lungs.
- *Right-sided heart failure* causes fluid buildup beginning with the feet and legs. This swelling can also

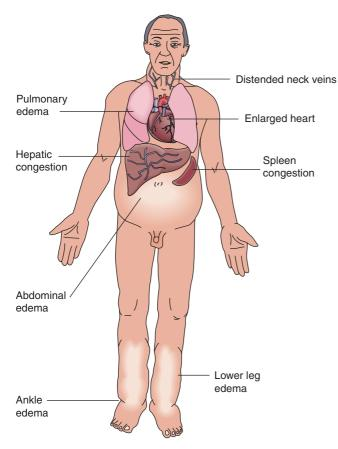

FIGURE 5.16 Signs of congestive heart failure.

affect the liver, gastrointestinal tract, or arms. This occurs because the right side of the heart is not efficiently pumping blood to and from the rest of the body, with the exception of the lungs.

Cardiomegaly (kar-dee-oh-MEG-ah-lee) is the abnormal enlargement of the heart that is frequently associated with heart failure when the heart enlarges in an effort to compensate for the loss of its pumping ability (cardi/o means heart, and -megaly means abnormal enlargement).

#### Carditis

**Carditis** (kar-**DYE**-tis) is an inflammation of the heart (**card** means heart, and **-itis** means inflammation). Note the spelling of *carditis*: In this term, the word root (combining form) **card/o** is used to avoid having a double *i* when it is joined with the suffix **-itis**.

Endocarditis (en-doh-kar-DYE-tis) is an inflammation of the inner lining of the heart (endo- means within, card means heart, and -itis means inflammation).

- Bacterial endocarditis is an inflammation of the lining or valves of the heart caused by the presence of bacteria in the bloodstream. One cause of this condition is bleeding during dental surgery because it allows bacteria from the mouth to enter the bloodstream.
- Myocarditis (my-oh-kar-DYE-tis) is an inflammation of the myocardium (my/o means muscle, card means heart, and -itis means inflammation). This uncommon condition can develop as a complication of a viral infection.
- Pericarditis (pehr-ih-kar-DYE-tis) is an inflammation of the pericardium that causes an accumulation of fluid within the pericardial sac (peri- means surrounding, card means heart, and -itis means inflammation). This fluid restricts the beating of the heart and reduces the ability of the heart to pump blood throughout the body.

#### **Diseases of the Myocardium**

- Cardiomyopathy (kar-dee-oh-my-OP-pah-thee) is the term used to describe all diseases of the heart muscle (cardi/o means heart, my/o means muscle, and -pathy means disease).
- Dilated cardiomyopathy is a disease of the heart muscle that causes the heart to become enlarged, and to pump less strongly. The progression of this condition is usually slow and only presents with symptoms when quite advanced. Dilated means the expansion of a hollow structure.

#### **Heart Valves**

- A heart murmur is an abnormal sound heard when listening to the heart or neighboring large blood vessels. Heart murmurs are most often caused by defective heart valves.
- Valvulitis (val-view-LYE-tis) is an inflammation of a heart valve (valvul means valve, and -itis means inflammation).
- Valvular prolapse (VAL-voo-lar proh-LAPS) is the abnormal protrusion of a heart valve that results in the inability of the valve to close completely (valvul means valve, and -ar means pertaining to). *Prolapse* means the falling or dropping down of an organ or internal part. This condition is named for the affected valve, such as a *mitral valve prolapse*.
- Valvular stenosis (steh-NOH-sis) is a condition in which there is narrowing, stiffening, thickening, or blockage of one or more valves of the heart. *Stenosis* is the abnormal narrowing of an opening. These

conditions are named for the affected valve, such as *aortic valve stenosis*.

#### **Cardiac Arrest and Arrhythmias**

**Cardiac arrest** is an event in which the heart abruptly stops or develops a very abnormal arrhythmia that prevents it from pumping blood. **Sudden cardiac death** results if treatment is not provided within a few minutes.

The term **arrhythmia** (ah-**RITH**-mee-ah) describes an abnormality, or the loss of the normal rhythm, of the heartbeat.

- Bradycardia (brad-ee-KAR-dee-ah) is an abnormally slow resting heart rate (brady- means slow, card means heart, and -ia means abnormal condition). This term is usually applied to rates less than 60 beats per minute. Bradycardia is the opposite of *tachycardia*.
- Tachycardia (tack-ee-KAR-dee-ah) is an abnormally rapid resting heart rate (tachy- means rapid, card means heart, and -ia means abnormal condition). This term is usually applied to rates greater than 100 beats per minute. Tachycardia is the opposite of *bradycardia*.
- Palpitation (pal-pih-TAY-shun) is a pounding or racing heart with or without irregularity in rhythm. This is associated with certain heart disorders; however, it also occur as part of a panic attack (see Chapter 10).

#### Atrial and Ventricular Fibrillation

- Atrial fibrillation, also known as *A fib*, occurs when the normal rhythmic contractions of the atria are replaced by rapid irregular twitching of the muscular heart wall. This condition causes an irregular and quivering action of the atria (Figure 5.17A). The term *fibrillation* means a fast, uncontrolled heart beat.
- Paroxysmal atrial tachycardia (par-ock-SIZ-mal tack-ee-KAR-dee-ah), also known as *PAT*, is an episode that begins and ends abruptly during which there are very rapid and regular heartbeats that originate in the atrium (Figure 5.17B). PAT is caused by an abnormality in the body's electrical system.
   *Paroxysmal* means pertaining to sudden occurrence. Compare with *ventricular tachycardia*.
- Ventricular fibrillation (ven-TRICK-you-ler fih-brih-LAY-shun), also known as *V fib*, is the rapid, irregular, and useless contractions of the ventricles. Instead of pumping strongly, the heart muscle quivers ineffectively. This condition is the cause of many sudden cardiac deaths (Figure 5.17C).

• Ventricular tachycardia, also known as *V tach*, a very rapid heart beat that begins within the ventricles. This condition is potentially fatal because the heart is beating so rapidly that it is unable to adequately pump blood through the body. For some patients, this condition can be controlled with an implantable cardioverter defibrillator. Compare with *paroxysmal atrial tachycardia*.

#### **Blood Vessels**

- Angiitis (an-jee-EYE-tis), also known as *vasculitis*, is the inflammation of a blood or lymph vessel (angi means vessel, and -itis means inflammation). Note: This term is also spelled *angitis*.
- Angiostenosis (AN-jee-oh-steh-NOH-sis) is the abnormal narrowing of a blood vessel (angi/o means vessel, and -stenosis means abnormal narrowing).
- A hemangioma (hee-man-jee-OH-mah) is a benign tumor made up of newly formed blood vessels (hem means blood, angi means blood or lymph vessel, and -oma means tumor) (see birthmarks in Chapter 12).
- Hypoperfusion (high-poh-per-FYOU-zhun) is a deficiency of blood passing through an organ or body part. *Perfusion* is the flow of blood through the vessels of an organ.
- Polyarteritis (pol-ee-ar-teh-RYE-tis), also known as polyarteritis nodosa, is a form of angiitis involving several medium and small arteries at the same time (poly- means many, arter means artery, and -itis mean inflammation). Polyarteritis is a serious blood vessel disease that occurs when certain immune cells attack the affected arteries.

#### Peripheral Vascular Disease

The term **peripheral vascular disease** refers to disorders of the blood vessels located outside the heart and brain. These disorders usually involve narrowing of the vessels that carry blood to the legs, arms, stomach, or kidneys.

- Peripheral arterial occlusive disease, also known as peripheral artery disease, is an example of a peripheral vascular disease caused by atherosclerosis. It is a common, and serious, problem affecting more than 20% of patients over 70 years of age. Impaired circulation to the extremities and vital organs causes changes in the skin color and temperature, plus intermittent claudication (see Chapter 4).
- Raynaud's phenomenon (ray-NOHZ) is a peripheral arterial occlusive disease in which intermittent attacks are triggered by cold or stress. The symptoms, which are due to constricted circulation, include pallor

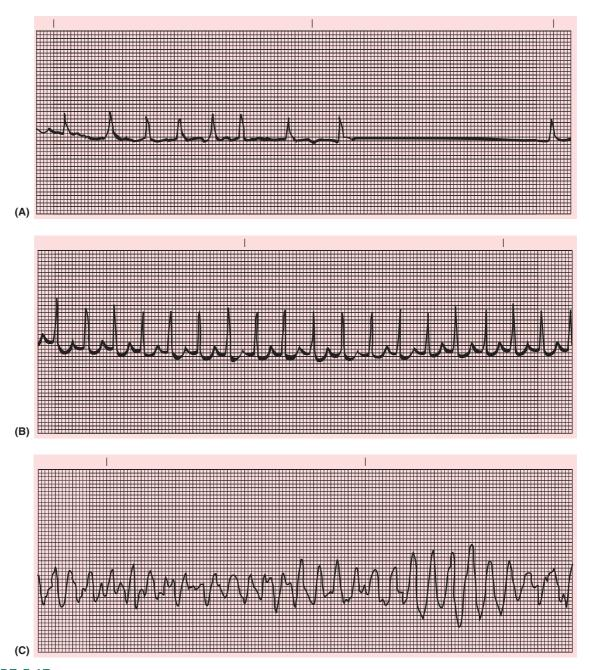

FIGURE 5.17 Electrocardiograms showing disruptions of heart rhythms. (A) Atrial fibrillation. (B) Paroxysmal atrial tachycardia. (C) Ventricular fibrillation.

(paleness), cyanosis (blue color), and then redness of the fingers and toes.

#### **Arteries**

- An aneurysm (AN-you-rizm) is a localized weak spot, or balloon-like enlargement, of the wall of an artery. The rupture of an aneurysm can be fatal because of the rapid loss of blood. Aneurysms are named for the artery involved such as *aortic aneurysms*, *abdominal aortic aneurysms*, and *popliteal aneurysms*.
- Arteriosclerosis (ar-tee-ree-oh-skleh-ROH-sis), also known as *hardening of the arteries*, is any of a group of diseases characterized by thickening and the loss of elasticity of arterial walls (arteri/o means artery, and -sclerosis mean abnormal hardening).

#### Veins

Chronic venous insufficiency, also known as venous insufficiency, is a condition in which venous circulation is inadequate due to partial vein blockage or leakage of

venous valves. This condition primarily affects the feet and ankles, and the leakage of venous blood into the tissues causes discoloration of the skin.

- Phlebitis (fleh-BYE-tis) is the inflammation of a vein (phleb means vein, and -itis mean inflammation). This usually occurs in a superficial vein (Figure 5.18).
- Varicose veins (VAR-ih-kohs VAYNS) are abnormally swollen veins, usually occurring in the superficial veins of the legs. Varicose veins occur when the valves in the veins malfunction and allow blood to pool in these veins, causing them to enlarge.

## **Thromboses and Embolisms**

Thromboses and embolisms are both serious conditions that can result in the blockage of a blood vessel.

#### **Thrombosis**

A **thrombosis** (throm-**BOH**-sis) is the abnormal condition of having a thrombus (**thromb** means clot, and **-osis** means abnormal condition or disease) (plural, *thromboses*) (Figure 5.19).

- A thrombus (THROM-bus) is a blood clot attached to the interior wall of an artery or vein (thromb means clot, and -us is a singular noun ending) (plural, *thrombi*).
- A thrombotic occlusion (throm-BOT-ick ah-KLOOzhun) is the blocking of an artery by a thrombus.
   *Thrombotic* means caused by a thrombus. As used here, occlusion means blockage.
- A coronary thrombosis (KOR-uh-nerr-ee throm-BOH-sis) is damage to the heart muscle caused by a thrombus blocking a coronary artery (coron means crown, and -ary means pertaining to; thromb means clot, and -osis means abnormal condition).
- A deep vein thrombosis (DVT), also known as a *deep* venous thrombosis, is the condition of having a

thrombus attached to the wall of a deep vein. Sometimes such a blockage forms in the legs of a bedridden patient or in someone who has remained seated too long on an airplane. The danger is that the thrombus will break loose and travel to a lung where it can be fatal (see Figure 5.18).

#### Embolism

An **embolism** (**EM**-boh-lizm) is the sudden blockage of a blood vessel by an embolus (**embol** means something inserted, and **-ism** means condition). The embolism is often named for the causative factor, such as an *air embolism* or a *fat embolism* (Figure 5.20).

An embolus (EM-boh-lus) is a foreign object, such as a blood clot, quantity of air or gas, or a bit of tissue or tumor that is circulating in the blood (embol means something inserted, and -us is a singular noun ending) (plural, emboli).

#### **Blood Disorders**

- Blood dyscrasia (dis-KRAY-zee-ah) is any pathologic condition of the cellular elements of the blood (dysmeans bad, and -crasia means a mixture or blending).
- Hemochromatosis (hee-moh-kroh-mah-TOH-sis), also known as *iron overload disease*, is a genetic disorder in which the intestines absorb too much iron (hem/o means blood, chromat means color, and -osis means abnormal condition or disease). The excess iron that is absorbed enters the bloodstream and accumulates in organs where it causes damage.
- The term leukopenia (loo-koh-PEE-nee-ah) describes any situation in which the total number of leukocytes in the circulating blood is less than normal (leuk/o means white, and -penia means deficiency). Since these cells combat infection, this condition can place patients at an increased of risk.

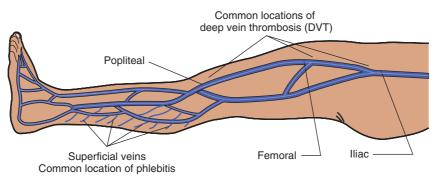

FIGURE 5.18 Common sites for the development of phlebitis and deep vein thrombosis.

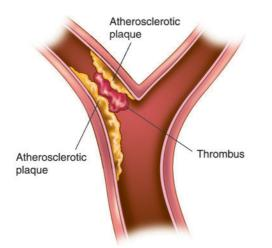

FIGURE 5.19 A thrombus is a blood clot attached to the interior wall of an artery or vein.

- Polycythemia (pol-ee-sy-THEE-mee-ah) is an abnormal increase in the number of red cells in the blood due to excess production of these cells by the bone marrow.
- Septicemia (sep-tih-SEE-mee-ah), formerly known as blood poisoning, is a systemic condition caused by the spread of microorganisms and their toxins via the circulating blood.
- Thrombocytopenia (throm-boh-sigh-toh-PEE-neeah) is a condition in which there is an abnormally small number of platelets circulating in the blood (thromb/o means thrombus, cyt/o means cell and -penia means deficiency). Because these cells help the blood to clot, this condition is sometimes associated with abnormal bleeding.

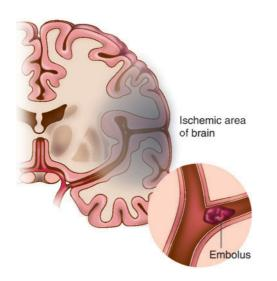

**FIGURE 5.20** An embolus is a foreign object circulating in the blood.

- Thrombocytosis (throm-boh-sigh-TOH-sis) is an abnormal increase in the number of platelets in the circulating blood (thromb/o means thrombus, cyt means cell, and -osis means abnormal condition).
- A **hemorrhage** (**HEM**-or-idj) is the loss of a large amount of blood in a short time. This term also means to bleed.
- A **transfusion reaction** is a serious, and potentially fatal, complication of a blood transfusion in which a severe immune response occurs because the patient's blood and the donated blood do not match.

#### **Cholesterol**

- Cholesterol (koh-LES-ter-ol) is a fatty substance that travels through the blood and is found in all parts of the body. It aids in the production of cell membranes, some hormones, and vitamin D. Some cholesterol comes from dietary sources, and some is created by the liver. Excessively high levels of certain types of cholesterol can lead to heart disease (see Table 5.2).
- Hyperlipidemia (high-per-lip-ih-DEE-mee-ah), also known as *hyperlipemia*, is the general term used to described elevated levels of cholesterol and other fatty substances in the blood (hyper- means excessive, lipid means fat, and -emia means blood condition).

#### Leukemia

- Myelodysplastic syndrome (my-eh-loh-dis-PLAStick), previously known as *preleukemia*, is a group of bone marrow disorders that are characterized by the insufficient production of one or more types of blood cells due to dysfunction of the bone marrow.
- Leukemia (loo-KEE-mee-ah) is a type of cancer characterized by a progressive increase in the number of abnormal leukocytes (white blood cells) found in blood forming tissues, other organs, and in the circulating blood (leuk means white, and -emia means blood condition).

#### Anemias

Anemia (ah-NEE-mee-ah) is a lower than normal number of erythrocytes (red blood cells) in the blood (an- means without or less than, and -emia means blood condition). The severity of this condition is usually measured by a decrease in the amount of hemoglobin in the blood. When inadequate hemoglobin is present, all parts of the body receive less oxygen and have less energy than is needed to function properly.

Aplastic anemia (ay-PLAS-tick ah-NEE-mee-ah) is characterized by an absence of *all* formed blood elements caused by the failure of blood cell production

#### **TABLE 5.2**

#### INTERPRETING CHOLESTEROL LEVELS

<b>Total cholesterol</b> is measured in terms of milligrams (mg) per deciliter (dL) of blood. A <i>milligram</i> is equal to one thousandth of a gram. A <i>deciliter</i> is equal to one tenth of a liter.	Desirable levels are below 200 mg/dL. Borderline high levels are 200–239 mg/dL. High levels are 240 mg/dL and above.
<b>Low-density lipoprotein cholesterol</b> (LDL) is referred to as <i>bad cholesterol</i> because excess quantities of LDL contribute to plaque buildup in the arteries.	Optimal levels are below 100 mg/dL. Near optimal is between 100 and 129 mg/dL. Borderline high is between 130 and 159 mg/dL. High is between 160 and 189 mg/dL. Very high is 190 mg/dL and above.
<b>High-density lipoprotein cholesterol</b> (HDL) is referred to as <i>good cholesterol</i> because it carries unneeded cholesterol back to the liver for processing and does not contribute to plaque buildup.	Bad levels are below 40 mg/dL. Better levels are between 40 and 59 mg/dL. Best levels are 60 mg/dL and above.
<b>Triglycerides</b> (try- <b>GLIS</b> -er-eyeds) are combinations of fatty acids attached to glycerol that are also found normally in the blood in limited quantities.	Desirable levels are below 150 mg/dL. Borderline high levels are between 150 and 199 mg/dL. High levels are between 200 and 499 mg/dL. Very high levels are 500 or above.
Source: National Heart, Lung, and Blood Institute, 2006.	

in the bone marrow (a- means without, **plast** means growth, and -**ic** means pertaining to). Anemia, a low red blood cell count, leads to fatigue and weakness. Leukopenia, a low white blood cell count, causes an increased risk of infection. Thrombocytopenia, a low platelet count, results in bleeding especially from mucus membranes and skin.

- Hemolytic anemia (hee-moh-LIT-ick ah-NEE-meeah) is a condition of an inadequate number of circulating red blood cells due to the premature destruction of red blood cells by the spleen (hem/o means relating to blood, and -lytic means to destroy). *Hemolytic* means pertaining to breaking down of red blood cells.
- Iron-deficiency anemia is the most common form of anemia. Iron, an essential component of hemoglobin, is normally obtained through food diet and by recycling iron from old red blood cells. Without sufficient iron to help create hemoglobin, blood cannot carry oxygen effectively.
- Megaloblastic anemia (MEG-ah-loh-blas-tick ah-NEE-mee-ah) is a blood disorder characterized by anemia in which the red blood cells are larger than normal. This condition usually results from a deficiency of folic acid or of vitamin B<sub>12</sub>.

- Pernicious anemia (per-NISH-us ah-NEE-mee-ah) is caused by a lack of the protein *intrinsic factor* (IF) that helps the body absorb vitamin B<sub>12</sub> from the gastrointestinal tract. Vitamin B<sub>12</sub> is necessary for the formation of red blood cells.
- Sickle cell anemia is a genetic disorder that causes abnormal hemoglobin, resulting in some red blood cells assuming an abnormal sickle shape (Figure 5.21). This sickle shape interferes with normal blood flow, resulting in damage to most of the body systems. The genetic transmission of sickle cell anemia is discussed in Chapter 2.
- Thalassemia (thal-ah-SEE-mee-ah) is an inherited blood disorder that causes mild or severe anemia due to reduced hemoglobin and fewer red blood cells than normal. *Cooley's anemia* is the name that is sometimes is used to refer to any type of thalassemia that requires treatment with regular blood transfusions.

#### Hypertension

**Hypertension**, commonly known as *high blood pressure*, is the elevation of arterial blood pressure to a level that is likely to cause damage to the cardiovascular system. Hypertension is the opposite of *hypotension*.

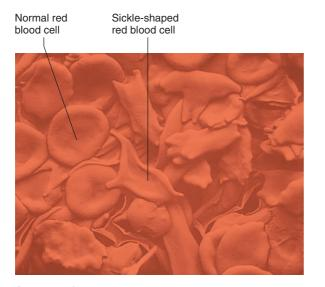

**FIGURE 5.21** Normal and sickle-shaped red blood cells magnified through a scanning electron microscope. (Courtesy of Philips Electronic Instruments Company.)

- Essential hypertension, also known as primary or idiopathic hypertension, is consistently elevated blood pressure of unknown cause. Idiopathic means a disease of unknown cause. The classifications of blood pressure for adults with this condition are summarized in Table 5.3.
- Secondary hypertension is caused by a different medical problem, such as a kidney disorder or a tumor on the adrenal glands. When the other problem is cured, the secondary hypertension is usually resolved.
- Malignant hypertension is characterized by very high blood pressure. This condition, which can be fatal, is usually accompanied by damage to the organs, the brain, and optic nerves, or failure of the heart and kidneys.

#### **Hypotension**

**Hypotension** (**high**-poh-**TEN**-shun) is lower than normal arterial blood pressure. Symptoms can include dizziness, lightheadedness, or fainting. Hypotension is the opposite of *hypertension*.

Orthostatic hypotension (or-thoh-STAT-ick high-poh-TEN-shun), also known as *postural hypotension*, is low blood pressure that occurs upon standing up. *Orthostatic* means relating to an upright or standing position.

## DIAGNOSTIC PROCEDURES OF THE CARDIOVASCULAR SYSTEM

- Blood tests and ultrasonic diagnostic procedures are discussed in Chapter 15.
- Angiography (an-jee-OG-rah-fee) is a radiographic (x-ray) study of the blood vessels after the injection of a contrast medium (angi/o means blood vessel, and -graphy means the process of recording). The resulting film is an *angiogram* (Figure 5.22).
- Cardiac catheterization (KAR-dee-ack kath-eh-tereye-ZAY-shun) is a diagnostic procedure in which a catheter is passed into a vein or artery and then guided into the heart (Figure 5.23). When the catheter is in place, a contrast medium is introduced to produce an angiogram to determine how well the heart is working. This procedure is also used during treatment. See the section on clearing blocked arteries later in this chapter.
- Digital subtraction angiography (DSA) combines angiography with computerized components to clarify the view of the area of interest by removing the soft tissue and bones from the images.
- Duplex ultrasound is a diagnostic procedure to image the structures of the blood vessels and the flow of blood

#### **TABLE 5.3**

BLOOD PRESSURE CLASSIFICATIONS FOR ADULTS

Category	Systolic (mm Hg)	Diastolic (mm Hg)
Normal blood pressure	less than 120	less than 80
Prehypertension	120–139	80–89
Stage 1 Hypertension	140–159	90–99
Stage 2 Hypertension	160 and higher	100 and higher

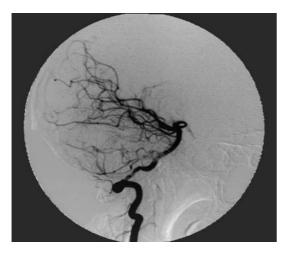

**FIGURE 5.22** In an angiogram, the blood vessels (in black) are made visible through the use of a contrast medium.

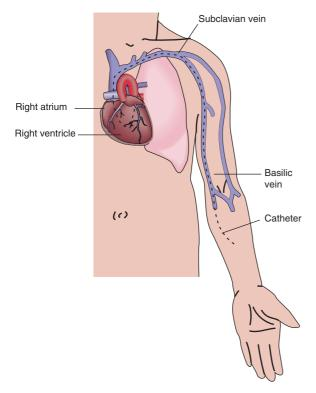

**FIGURE 5.23** Cardiac catheterization is a diagnostic procedure in which a catheter is passed into a vein or artery and then guided into the heart.

through these vessels. This is a combination of *diagnostic ultrasound* to shows the structure of the blood vessels and *Doppler ultrasound* to show the movement of the red blood cells through these vessels. Diagnostic and Doppler ultrasound are discussed in Chapter 15.

Phlebography (fleh-BOG-rah-fee), also known as venography, is a radiographic test that provides an image of the leg veins after a contrast dye is injected into a vein in the patient's foot (phleb/o means vein, and -graphy means the process of recording). The resulting film is a *phlebogram*. This is a very accurate test for detecting deep vein thrombosis.

#### Electrocardiography

**Electrocardiography** (ee-**leck**-troh-kar-dee-**OG**-rah-fee) is the noninvasive process of recording the electrical activity of the myocardium (**electr/o** means electric, **cardi/o** means heart, and **graphy** means the process of recording a picture or record). A *noninvasive* procedure does not require the insertion of an instrument or device through the skin or a body opening for diagnosis or treatment.

- An electrocardiogram (ee-leck-troh-KAR-dee-ohgram) is a record of the electrical activity of the myocardium (electr/o means electric, cardi/o means heart, and -gram means picture or record). See Figure 5.17.
- A Holter monitor is a portable electrocardiograph that is worn by an ambulatory patient to continuously monitor the heart rates and rhythms over a 24-hour period.
- A stress test is performed to assess cardiovascular health and function during and after stress. This involves monitoring with an electrocardiogram while the patient exercises on a treadmill.
- A thallium stress test (THAL-ee-um) is performed to evaluate how well blood flows through the coronary arteries of the heart muscle during exercise.

## TREATMENT PROCEDURES OF THE CARDIOVASCULAR SYSTEM

#### **Medications**

Many heart conditions are controlled with medications; however, successful treatment depends on patient compliance. *Compliance* is the accuracy and consistency with which the patient follows the physician's instructions.

#### **Antihypertensives**

An **antihypertensive** (an-tih-**high**-per-**TEN**-siv) is a medication administered to lower blood pressure. Some of these drugs are also used to treat other heart conditions.

- An ACE inhibitor (*Angiotensin-Converting Enzyme*) blocks the action of the enzyme that causes the blood vessels to contract resulting in hypertension. When this enzyme is blocked, the blood vessels are able to dilate (enlarge), and this reduces the blood pressure. These medications are used primarily to treat hypertension and heart failure.
- A beta-blocker reduces the workload of the heart by slowing the rate of the heart beat. They are commonly prescribed to lower blood pressure, relieve angina, or to treat heart failure.
- Calcium channel blocker agents cause the heart and blood vessels to relax by decreasing the movement of calcium into the cells of these structures. This relaxation reduces the workload of the heart by increasing the supply of blood and oxygen. Some calcium channel blocking agents are used to treat hypertension or to relieve and control angina.
- A diuretic (dye-you-RET-ick) is administered to stimulate the kidneys to increase the secretion of urine to rid the body of excess sodium and water. These medications are administered to treat hypertension and heart failure by reducing the amount of fluid circulating in the blood.

#### **Additional Medications**

- An antiarrhythmic (an-tih-ah-RITH-mick) is a medication administered to control irregularities of the heartbeat.
- An anticoagulant (an-tih-koh-AG-you-lant) slows coagulation and prevents new clots from forming.
   *Coagulation* is the process of clotting blood (see Coumadin).
- Aspirin in very small daily dose, such as an 81 mg baby aspirin, may be recommended to reduce the risk of a heart attack or stroke by slightly reducing the ability of the blood to clot.
- Cholesterol-lowering drugs, such as *statins*, are used to combat hyperlipidemia by reducing the undesirable cholesterol levels in the blood.
- Coumadin, which is the brand name for *warfarin*, is an anticoagulant administered to prevent blood clots from forming or growing larger. This medication is often prescribed for patients with clotting difficulties, certain types of heartbeat irregularities, or after a heart attack or after heart valve replacement surgery.
- Digitalis (dij-ih-TAL-is), also known as *digoxin*, strengthens the contraction of the heart muscle, slows

the heart rate, and helps eliminate fluid from body tissues. It is often used to treat heart failure or certain types of arrhythmias.

- A thrombolytic (throm-boh-LIT-ick), also known as a *clot-busting drug*, dissolves or causes a thrombus to break up (thromb/o means clot, and -lytic means to destroy).
- Tissue plasminogen activator (plaz-MIN-oh-jen) is a thrombolytic that is administered to some patients having a heart attack or stroke. If administered within a few hours after symptoms begin, this medication can dissolve the damaging blood clots.
- A vasoconstrictor (vas-oh-kon-STRICK-tor) causes blood vessels to narrow. Examples of uses of these medications include antihistamines and decongestants. A vasoconstrictor is the opposite of a *vasodilator*.
- A vasodilator (vas-oh-dye-LAYT-or) causes blood vessels to expand. A vasodilator is the opposite of a vasoconstrictor.
- Nitroglycerin is a vasodilator that is prescribed to prevent or relieve the pain of angina by dilating the blood vessels to the heart. This increases the blood flow and oxygen supply to the heart. Nitroglycerin can be administered sublingually (under the tongue), transdermally (through the skin), or orally as a spray.

### **Clearing Blocked Arteries**

- Percutaneous transluminal coronary angioplasty (PTCA), commonly referred to simply as angioplasty (AN-jee-oh-plas-tee), is also known as a *balloon angioplasty*. This is a procedure in which a small balloon on the end of a catheter is used to open a partially blocked coronary artery by flattening the plaque deposit and stretching the lumen (see Figure 5.24).
- A stent is a wire-mesh tube that is commonly placed after the artery has been opened. This provides support to the arterial wall, keeps the plaque from expanding again, and prevents restenosis (Figure 5.25).
- Restenosis describes the condition when an artery that has been opened by angioplasty closes again (remeans again, and -stenosis means narrowing).
- An atherectomy (ath-er-ECK-toh-mee) is the surgical removal of plaque buildup from the interior of an artery (ather means plaque, and -ectomy means surgical removal). A stent may be put in place after the atherectomy to prevent the artery from becoming blocked again.

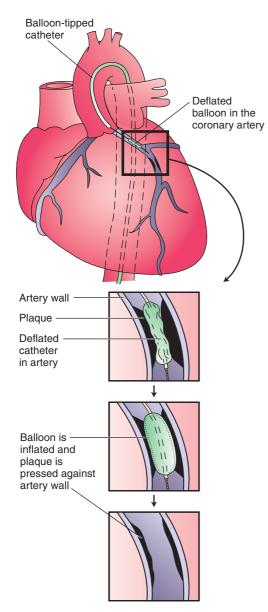

FIGURE 5.24 Balloon angioplasty is performed to reopen a blocked coronary artery.

A carotid endarterectomy (kah-ROT-id end-ar-ter-ECK-toh-mee) is the surgical removal of the lining of a portion of a clogged carotid artery leading to the brain. This procedure is performed to reduce the risk of a stroke caused by a disruption of the blood flow to the brain. Strokes are discussed in Chapter 10.

## **Coronary Artery Bypass Graft**

**Coronary artery bypass graft** (CABG) is also known as *bypass surgery* (Figure 5.26). In this surgery, which requires opening the chest, a piece of vein from the leg or chest is implanted on the heart to replace a blocked

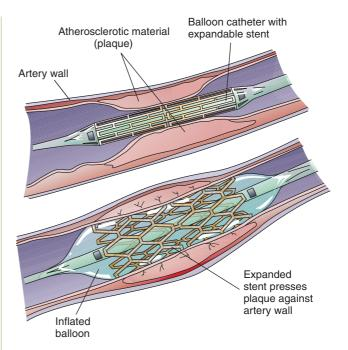

**FIGURE 5.25** A stent is placed to prevent restenosis of a treated artery.

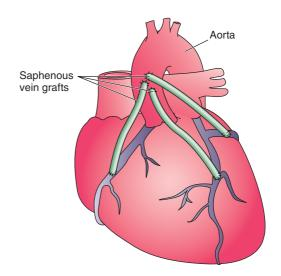

**FIGURE 5.26** Coronary artery bypass surgery is performed to allow the flow of blood by placing vein grafts to bypass blocked arteries.

coronary artery and to improve the flow of blood to the heart.

A minimally invasive coronary artery bypass, also known as a *keyhole bypass* or a *buttonhole bypass*, is an alternative technique for some bypass patients. This procedure is performed with the aid of a fiber optic camera through small openings between the ribs.

#### **Treatment of Cardiac Arrhythmias**

- Defibrillation (dee-fih-brih-LAY-shun), also known as *cardioversion*, is the use of electrical shock to restore the heart's normal rhythm. This shock is provided by a device known as a *defibrillator*.
- An automated external defibrillator (AED) is designed for use by nonprofessionals in emergency situations when defibrillation is required. This piece of equipment automatically samples the electrical rhythms of the heart and, if necessary, externally shocks the heart to restore a normal cardiac rhythm (Figure 5.27).
- An artificial pacemaker is used primarily as treatment for bradycardia or atrial fibrillation. This electronic device can be attached externally or implanted under the skin with connections leading into the heart to regulate the heartbeat.
- An implantable cardioverter defibrillator (KAR-dee-oh-ver-ter dee-fib-rih-LAY-ter) is a double-action pacemaker. (1) It constantly regulates the heartbeat to ensure that the heart does not beat too slowly. (2) If a dangerous disruption of the heart's rhythm occurs, it acts as an automatic defibrillator (Figure 5.28).
- Valvoplasty (VAL-voh-plas-tee), also known as *val-vuloplasty*, is the surgical repair or replacement of a heart valve (valv/o means valve, and -plasty means surgical repair).
- Cardiopulmonary resuscitation, commonly known as *CPR*, is an emergency procedure for life support

consisting of artificial respiration and manual external cardiac compression. *Cardiopulmonary* means per-taining to the heart and lungs.

#### **Blood Vessels, Blood, and Bleeding**

- An aneurysmectomy (an-you-riz-MECK-toh-mee) is the surgical removal of an aneurysm (aneurysm means aneurysm, and -ectomy means surgical removal).
- An aneurysmorrhaphy (an-you-riz-MOR-ah-fee), also known as *aneurysmoplasty*, is the surgical suturing of an aneurysm (aneurysm/o means aneurysm, and -rrhaphy means surgical suturing).
- An arteriectomy (ar-teh-ree-ECK-toh-mee) is the surgical removal of part of an artery (arteri means artery, and -ectomy means surgical removal).
- Hemostasis (hee-moh-STAY-sis) means to stop or control bleeding (hem/o means blood, and -stasis means stopping or controlling). This could be accomplished by the formation of a blood clot by the body or through the external application of pressure to block the flow of blood.

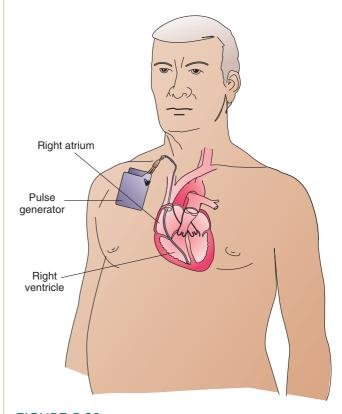

FIGURE 5.27An automated external defibrillator (AED)is designed for use by nonprofessionals in emergency<br/>situations when defibrillation is required.

**FIGURE 5.28** An implantable cardioverter defibrillator constantly regulates the heartbeat and, if necessary, acts as an automatic defibrillator.

Plasmapheresis (plaz-mah-feh-REE-sis) is the removal of whole blood from the body and separation of the blood's cellular elements. The red blood cells and platelets are suspended in saline or a plasma substitute and returned to the circulatory system. For blood donors, this makes more frequent donations possible. Patients with certain autoimmune disorders receive their own red blood cells and platelets back cleansed of antibodies.

## ABBREVIATIONS RELATED TO THE CARDIOVASCULAR SYSTEM

Table 5.4 presents an overview of the abbreviations related to the terms introduced in this chapter. Note: To avoid errors or confusion, always be cautious when using abbreviations.

#### **TABLE 5.4**

Abbreviations Related to the Cardiovascular System

anticoagulant = AC	AC = anticoagulant
atrial fibrillation = AF	<b>AF</b> = atrial fibrillation
cardiac catheterization = card cath, CC	card cath, CC = cardiac catheterization
cholesterol = C	C = cholesterol
chronic venous insufficiency = CVI	<b>CVI</b> = chronic venous insufficiency
coronary artery disease = CAD	<b>CAD</b> = coronary artery disease
<b>Electrocardiogram</b> = EKG, ECG	EKG, ECG = electrocardiogram
ischemic heart disease = IHD	<b>IHD</b> = ischemic heart disease
minimally invasive direct coronary artery bypass = MIDCAB	<b>MIDCAB</b> = minimally invasive direct coronary artery bypass
myocardial infarction = MI	<b>MI</b> = myocardial infarction
peripheral artery disease = PAD	<b>PAD</b> = Peripheral artery disease
peripheral vascular disease = PVD	<b>PVD</b> = peripheral vascular disease
thallium stress test = TST	<b>TST</b> = thallium stress test
tissue plasminogen activator = tPA	<b>tPA</b> = tissue plasminogen activator
ventricular fibrillation = VF	<b>VF</b> = ventricular fibrillation

## LEARNING EXERCISES

#### MATCHING WORD PARTS 1

Write the correct answer in the middle column.

	Definition	Correct Answer	Possible Answers
5.1.	aorta		angi/o
5.2.	artery		aort/o
5.3.	plaque, fatty substance		arteri/o
5.4.	relating to blood or lymph vessels		ather/o
5.5.	slow		brady-

#### MATCHING WORD PARTS 2

Write the correct answer in the middle column.

Definition	Correct Answer	Possible Answers
5.6. blood or blood condition		cardi/o
5.7. heart		-crasia
5.8. mixture or blending		ven/o
5.9. red		-emia
5.10. vein		erythr/o

#### MATCHING WORD PARTS 3

Write the correct answer in the middle column.

	Definition	Correct Answer	Possible Answers
5.11. w	vhite		hem/o
5.12. v	ein _		leuk/o

CHAPTER

5

5.13.	fast, rapid			phleb/o		
5.14.	clot			tachy-		
5.15.	blood, relating to blood			thromb/o		
DEEL	NITIONS					
Select	t the correct answer and write	it on the line provided.				
5.16.	16. The term meaning white blood cells is					
	erythrocytes	leukocytes	platelets	thrombocytes		
5.17.	Commonly known as the nate	ural pacemaker, the medical n	ame of the structure is			
	the		·			
	atrioventricular node	bundle of His	Purkinje fiber	sinoatrial node		
5.18.	The myocardium receives its h	blood supply from the				
	aorta	coronary arteries	inferior vena cava	superior vena cava		
5.19.	The	are formed in red bone ma	arrow and then migrate to tiss	ues throughout the body.		
	These blood cells destroy para	asitic organisms and play a ma	ajor role in allergic reactions.			
	basophils	eosinophils	erythrocytes	monocytes		
5.20.	The bicuspid heart valve is al	so known as the	valve.			
	-					
	aortic	mitral	pulmonary	tricuspid		
5.21.	The		pumps blood into the pul	monary artery, which		
	carries it to the lungs.					
	left atrium	left ventricle	right atrium	right ventricle		
5.22.	The	are the smallest formed el	ements in the blood, and they	play an important role in		
	blood clotting.					
	erythrocytes	leukocytes	monocytes	thrombocytes		
5.23. A foreign object, such as a bit of tissue or air, circulating in the blood is known as a/an						
	embolism	embolus	thrombosis	thrombus		

5.24.	The carries blood to all parts of the body except			f the body except
	the lungs.			
	left atrium	left ventricle	right atrium	right ventricle
5.25.	The	are the most common type of white blood cell.		
	erythrocytes	leukocytes	neutrophils	thrombocytes

## MATCHING STRUCTURES

Write the correct answer in the middle column.

Definition	Correct Answer	Possible Answers
5.26. a hollow, muscular organ		endocardium
5.27. cardiac muscle		epicardium
5.28. external layer of the heart		heart
5.29. inner lining of the heart		myocardium
5.30. sac enclosing the heart		pericardium

## WHICH WORD?

Selec	t the correct answer and write	it on the line provided.		
5.31.	High-density		is also known as good cholesterol.	
	lipoprotein cholesterol	total cholesterol		
5.32.	An abnormally slow resting heart rate is described as			
	bradycardia	tachycardia		
5.33.	In	fibrillation, instead of pumping strongly	y, the heart muscle quivers ineffectively.	
	atrial	ventricular		
5.34.	The highest pressure against	the blood vessels is	pressure, and it occurs when the	
	ventricles contract.			
	diastolic	systolic		

5.35.	The diagnostic	procedure that image	ges the structures	of the blood	vessels and the	flow of blood the	rough these vessels	s

5.35. The diagnostic procedure that images the structures of the blood vessels and the flow of blood through these vesse	ls
is known as	
digital angiography duplex ultrasound	
Spelling Counts	
Find the misspelled word in each sentence. Then write that word, spelled correctly, on the line provided.	
5.36. The autopsy indicated that the cause of death was a ruptured aneuryism.	
5.37. A deficiency of blood passing through an organ or body part is known as hypoprefusion.	
5.38. An arrhythemia is an abnormal heart rhythm in which the heartbeat is faster, or slower than	
normal.	
5.39. Raynoud's phenomenon is a condition with symptoms that include of intermittent attacks of pallor, cyanosis, an	d
redness of the fingers and toes.	
5.40. An implantable cardiovarter defibrillator is a double-action pacemaker.	
ABBREVIATION IDENTIFICATION	
In the space provided, write the words that each abbreviation stands for.	
5.41. <b>CAD</b>	
5.42. EKG, ECG	
5.43. <b>Hb</b> or <b>HB</b>	

5.44. **MI** 

5.45. VF

#### TERM SELECTION

Select the correct answer and write it on the line provided.

5.46. The systemic condition caused by the spread of microorganisms and their toxins via the circulating blood is known

as \_\_\_\_

dyscrasia

endocarditis

\_ .

pericarditis

septicemia

5.47.	A/An		reduces the workload of	the heart by slowing the
	rate of the heartbeat.			
	ACE inhibitor	beta-blocker	calcium blocker	statin inhibitor
5.48.	The blood disorder characteri	zed by anemia in which the r	ed blood cells are larger than	normal is known
	as	anemia.		
	aplastic	hemolytic	megaloblastic	pernicious
5.49.	A/An	is administered to lower	r high blood pressure.	
	antiarrhythmic	antihypertensive	digitalis	diuretic
5.50.	A bacterial infection of the lin	ing or valves of the heart is k	nown as bacterial	· .
	endocarditis	myocarditis	pericarditis	valvulitis
SENT	ENCE COMPLETION			
Write	the correct term on the line p	rovided.		
5.51.	Plasma with the clotting prote	eins removed is known as	· .	
5.52.	Having an abnormally small n	umber of platelets in the circu	lating blood is known as	
5.53.	The surgical removal of the li	ning of a portion of a clogged	carotid artery leading to the	brain is known
	as a/an		·	
5.54.	The abnormal protrusion of a	heart valve that results in the	e inability of the valve to close	e completely is known
	as a/an			
5.55.	The medication	is prescribed	to prevent or relieve the pain	of angina by relaxing the
	blood vessels to the heart.			
Wor	RD SURGERY			
Divid	e each term into its componer	nt word parts. Write these wor	d parts, in sequence, on the l	ines provided. When

necessary use a slash (/) to indicate a combining vowel. (You may not need all of the lines provided.)

5.56. Aneurysmorrhaphy means the surgical suturing a ruptured aneurysm.

5.57. Aplastic anemia is characterized by an absence of *all* formed blood elements.

5.58. Electrocardiography is the process of recording the electrical activity of the myocardium.

5.59. **Polyarteritis** is a form of angiitis involving several medium and small arteries at the same time.

5.60. **Valvoplasty** is the surgical repair or replacement of a heart valve.

#### **TRUE/FALSE**

If the statement is true, write **True** on the line. If the statement is false, write **False** on the line.

- 5.61. \_\_\_\_\_ A thrombus is a clot or piece of tissue circulating in the blood.
- 5.62. \_\_\_\_\_ Hemochromatosis is also known as iron overload disease.
- 5.63. \_\_\_\_\_\_ Plasmapheresis is the removal of whole blood from the body, separation of its cellular elements, and

reinfusion of these cellular elements suspended in saline or a plasma substitute.

5.64. \_\_\_\_\_ A vasoconstrictor is a drug that enlarges the blood vessels.

5.65. \_\_\_\_\_ Peripheral vascular disease is a disorder of the blood vessels located outside the heart and brain.

#### **CLINICAL CONDITIONS**

Write the correct answer on the line provided.

5.66. Alberta Fleetwood has a/an \_\_\_\_\_\_\_. This condition is a benign tumor made up of newly formed blood vessels.

- 5.67. After his surgery, Ramon Martinez developed a deep vein \_\_\_\_\_\_ (DVT) in his leg.
- 5.68. During her pregnancy, Polly Olson suffered from abnormally swollen veins in her legs. The medical term for this condition is \_\_\_\_\_\_\_ veins.
- 5.69. Thomas Wilkerson suffers from episodes of severe chest pain due to inadequate blood flow to the myocardium. This is a condition is known as \_\_\_\_\_\_\_.

- 5.70. When Mr. Klein stands up too quickly, his blood pressure drops. His physician describes this as postural or \_\_\_\_\_\_\_.
- 5.71. Juanita Gomez was diagnosed as having \_\_\_\_\_\_\_. This cancerous

blood condition was previously known as preleukemia.

- 5.72. Dr. Lawson read her patient's \_\_\_\_\_\_. This diagnostic record is also known as an ECG or EKG.
- 5.73. Jason Turner suffered from cardiac arrest. The paramedics arrived promptly and saved his life by using \_\_\_\_\_\_ (CPR).
- 5.74. Darlene Nolan was diagnosed as having a deep vein thrombosis. Her doctor immediately prescribed a/an \_\_\_\_\_\_ to cause the thrombus to dissolve.
- 5.75. Hamilton Edwards Sr. suffers from \_\_\_\_\_\_ heart disease (IHD). This is a group of cardiac disabilities resulting from an insufficient supply of oxygenated blood to the heart.

#### WHICH IS THE CORRECT MEDICAL TERM?

Select the correct answer and write it on the line provided.

5.76.	A/An	, which is a characteristic of atherosclerosis, is a deposit of plaque on or within			
	the arterial wall.				
	angiitis	angiostenosis	arteriosclerosis	atheroma	
5.77.	The term	means to stop or co	ontrol bleeding.		
	hemochromatosis	hemostasis	plasmapheresis	transfusion reaction	
5.78.	Inflammation of a vein is kno	wn as	·		
	angiitis	arteritis	phlebitis	phlebostenosis	
5.79.	Blood	is any pathologic cond	ition of the cellular element	s of the blood.	
	anemia	dyscrasia	hemochromatosis	septicemia	
5.80.	The surgical removal of an ar	neurysm is a/an	·		
	aneurysmectomy	aneurysmoplasty	aneurysmorrhaphy	aneurysmotomy	

#### 158 CHAPTER 5

#### CHALLENGE WORD BUILDING

These terms are *not* found in this chapter; however, they are made up of the following familiar word parts. If you need help in creating the term, refer to your medical dictionary.

	peri-	angi/o	-itis
		arter/o	-necrosis
		cardi/o	-rrhaphy
		phleb/o	-rrhexis
		-ectomy	-stenosis
5.81.	Inflammation of an artery or arterie	es is known as	
5.82.	The surgical removal of a portion o	f a blood vessel is a/an	
5.83.	The abnormal narrowing of the lum	nen of a vein is known as	
5.84.	The surgical removal of a portion o	f the tissue surrounding the h	neart is a/an
5.85.	To surgically suture the wall of the	heart is a/an	·
5.86.	Rupture of a vein is known as	·.	
5.87.	The suture repair of any vessel, esp	ecially a blood vessel, is a/an	
5.88.	Rupture of the heart is known as		
5.89.	To suture the tissue surrounding th	e heart is a/an	
5.90.	The tissue death of the walls of the	blood vessels is known as	

•

#### LABELING EXERCISES

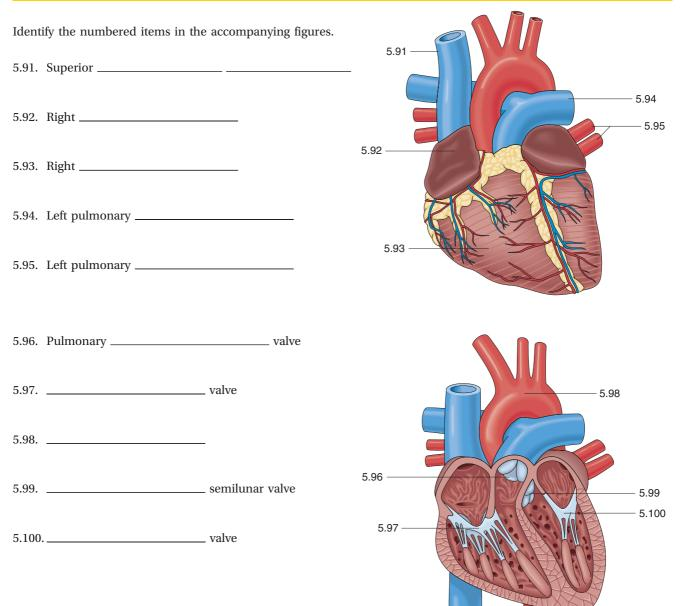

### THE HUMAN TOUCH: CRITICAL THINKING EXERCISE

The following story and questions are designed to stimulate critical thinking through class discussion or as a brief essay response. There are no right or wrong answers to these questions.

Randi Marchant, a 42-year-old waitress, was vacuuming the family room when she felt that painful squeezing in her chest again. Third time today, but this one really hurt. She sat down to catch her breath and stubbed out the cigarette she had left smoldering in the half-filled ashtray by the couch. Randi's husband, Jimmy and stepdaughter Melonie had pestered her until she finally had taken time off work to see her doctor. Dr. Harris found that her blood pressure was 158/88—probably owing to the noon rush stress at work, she rationalized. At least her cholesterol test was only 30 points above average this time. It had been slowly coming down, even though she cheated on her diet.

Another wave of pain tightened its icy fingers around her heart, and the pain moved up into both sides of her jaw. Randi thought, "Probably just a little heartburn. Since the pain doesn't radiate down my left arm, it couldn't be my heart, could it?"

"Don't think about the pain," she told herself. "Think of something else. Melonie's prom dress needs altering." Randi fell to the floor, clutching her chest, just as Melonie walked in. She saw her stepmother slumped on the floor and screamed, "Oh my God! Help, somebody, help!"

#### **Suggested Discussion Topics**

- 1. What information in the story indicates that Randi might be a candidate for heart disease?
- 2. Discuss why Randi thought this was not a heart attack.
- 3. What can Melonie do immediately to try to save Randi's life?
- **4.** Assuming that Randi is having a heart attack, discuss why it is important that she receive appropriate treatment quickly.

# The Lymphatic and Immune Systems

### Overview of Structures, Combining Forms, and Functions

#### OF THE LYMPHATIC AND IMMUNE SYSTEMS

Major Structures	Related Combining Forms	PRIMARY FUNCTIONS
Lymph	lymph/o	The fluid that removes cellular waste products, pathogens, and dead blood cells from the tissues.
Lymphatic Vessels and Ducts	lymphangi/o	Returns lymph from the tissue to the circulatory system.
Lymph Nodes	lymphaden/o	Filter pathogens and harmful substances from the lymph.
Tonsils and Adenoids	tonsill/o, adenoid/o	Protect the entry into the respiratory system.
Spleen	<b>splen/o</b> (Notice that this combining form is spelled with only one <i>e</i> .)	Filters foreign materials from the blood. Maintains the appropriate balance between cells and plasma in the blood. Destroys worn-out blood cells, releases hemoglobin, acts as a blood reservoir, and stores platelets.
Bone Marrow	myel/o	Produces blood cells (see Chapter 3). This word part also refers to the spinal cord.
Lymphocytes	lymphocyt/o	The specialized white blood cells that play an important role in immune reactions.
Thymus	thym/o	Secretes the endocrine thymosin that aids in the maturation of T lymphocytes for use by the immune system.
Immune System	immun/o	Defends the body against harmful substances, such as pathogenic microorganisms, allergens, toxins, and malignant cells.

### CABULARY RELATED TO THE LYMPHATIC AND IMMUNE SYSTEMS

☐ herpes zoster (HER-peez ZOS-ter)

deh-FISH-en-see)

☐ Hodgkin's lymphoma (HODJ-kinz lim-FOH-mah)

□ human immunodeficiency virus (im-you-noh-

immunodeficiency disorder (im-you-noh-deh-

This list contains essential word parts and medical terms for this chapter. These terms are pronounced on the student StudyWARE<sup>TM</sup> CD-ROM and Audio CDs that are available for use with this text. These and the other important **primary terms** are shown in boldface throughout the chapter. *Secondary terms*, which appear in *orange* italics, clarify the meaning of primary terms.

chapter. Secondary terms, which appear in orange italics,	FISH-en-see)
clarify the meaning of primary terms.	immunoglobulins (im-you-noh-GLOB-you-lins)
	immunosuppressant (im-you-noh-soo-PRES-ant)
Word Parts	immunotherapy (ih-myou-noh-THER-ah-pee)
🗆 enti	infectious mononucleosis (mon-oh-new-klee-
anti-	OH-sis)
□ carcin/o □ immun/o	infiltrating ductal carcinoma (in-FILL-trate-ng
□ lymph/o	DUK-tal kar-sih-NOH-mah)
□ lymph/o	interferon (in-ter-FEAR-on)
□ lymphangi/o	Iymphadenitis (lim-fad-eh-NIGH-tis)
neo-, ne/o	Iymphadenopathy (lim-fad-eh-NOP-ah-thee)
- oma	Iymphangioma (lim-fan-jee-OH-mah)
	Iymphedema (lim-feh-DEE-mah)
phag/o	Iymphocytes (LIM-foh-sights)
□ plasm	Iymphokines (LIM-foh-kyens)
sarc/o	🔲 lymphoma (lim-FOH-mah)
splen/o	<b>lymphoscintigraphy</b> ( <b>lim</b> -foh-sin- <b>TIH</b> -grah-fee)
□ spici/o	macrophage (MACK-roh-fayj)
$\Box$ tox/o	🔲 malaria (mah-LAY-ree-ah)
	<b>mammography</b> (mam- <b>OG</b> -rah-fee)
Medical Terms	metastasis (meh-TAS-tah-sis)
Medical Terms	<b>metastasize</b> (meh- <b>TAS</b> -tah-sighz)
acquired immunodeficiency syndrome (im-you-	🔲 myoma (my-OH-mah)
noh-deh- <b>FISH</b> -en-see)	🔲 myosarcoma (my-oh-sahr-KOH-mah)
allergen (AL-er-jen)	non-Hodgkin's lymphoma (non-HODJ-kinz lim-
anaphylaxis (an-ah-fih-LACK-sis)	FOH-mah)
antibiotic	opportunistic infection (op-ur-too-NIHS-tick)
<b>antibody</b> (AN-tih-bod-ee)	osteosarcoma (oss-tee-oh-sar-KOH-mah)
antifungal (an-tih-FUNG-gul)	<b>parasite</b> ( <b>PAR</b> -ah-sight)
🗌 antigen (AN-tih-jen)	<b>pathogen</b> (PATH-oh-jen)
antigen-antibody reaction	<b>rabies (RAY</b> -beez)
autoimmune disorder (aw-toh-ih-MYOUN)	<b>rickettsia</b> (rih- <b>KET</b> -see-ah)
Discribing bacilli (bah-SILL-eye)	<b>rubella</b> (roo- <b>BELL</b> -ah)
<b>bacteria</b> (back- <b>TEER</b> -ree-ah)	🔲 sarcoma (sar-KOH-mah)
Carcinoma (kar-sih-NOH-mah)	<b>spirochetes</b> (SPY-roh-keets)
carcinoma in situ (kar-sih-NOH-mah in	splenomegaly (splee-noh-MEG-ah-lee)
SIGH-too)	staphylococci (staf-ih-loh-KOCK-sigh)
<b>complement</b> (KOM-pleh-ment)	streptococci (strep-toh-KOCK-sigh)
cytomegalovirus (sigh-toh-meg-ah-loh-VYE-rus)	☐ <b>teletherapy</b> ( <b>tel</b> -eh- <b>THER</b> -ah-pee)
cytotoxic drug (sigh-toh-TOK-sick)	☐ tetanus (TET-ah-nus)
🗌 ductal carcinoma in situ	<b>toxoplasmosis</b> (tock-soh-laz-MOH-sis)
hemolytic (hee-moh-LIT-ick)	□ varicella (var-ih-SEL-ah)

#### BJECTIVES

On completion of this chapter, you should be able to:

- 1. Identify the medical specialists who treat disorders of the lymphatic and immune systems.
- 2. Describe the major functions and structures of the lymphatic and immune systems.
- 3. Recognize, define, spell, and pronounce the major terms related to the pathology, diagnostic, and treatment procedures of the lymphatic and immune systems.
- 4. Recognize, define, spell, and pronounce terms related to oncology.

#### INTRODUCTION

The lymphatic and immune systems work in close cooperation to protect and maintain the health of the body. Some functions and structures of these systems are performed by specialized structures or shared structures. Additional roles are performed by other body systems.

#### MEDICAL SPECIALTIES RELATED TO THE LYMPHATIC AND IMMUNE SYSTEMS

- An allergist (AL-er-jist) specializes in diagnosing and treating conditions of altered immunologic reactivity, such as allergic reactions.
- An immunologist (im-you-NOL-oh-jist) specializes in diagnosing and treating disorders of the immune system (immun means protected, and -ologist means specialist).
- An oncologist (ong-KOL-oh-jist) is a physician who specializes in diagnosing and treating malignant disorders such as tumors and cancer (onc means tumor, and -ologist means specialist).

# FUNCTIONS OF THE LYMPHATIC SYSTEM

The lymphatic system performs three primary functions in cooperation with other body systems. These are:

- Absorbing fats and fat-soluble vitamins from the small intestine.
- Removing waste from the tissues.
- Providing aid to the immune system.

# Absorption of Fats and Fat-Soluble Vitamins

Food is digested in the small intestine. From here, the nutrients, fats, and fat-soluble vitamins are absorbed for use throughout the body.

- The *villi* are small finger-like projections that line the small intestine. These structures contain blood vessels and **lacteals** (LACK-tee-ahls), which are specialized structures of the lymphatic system.
- The blood vessels in the villi absorb most of the nutrients from the digested food directly into the bloodstream. This is discussed further in Chapter 8.
- Fats and fat-soluble vitamins that cannot be absorbed directly into the bloodstream are absorbed and transported by the lacteals of the lymphatic system.

#### Waste Removal from the Tissues

The lymphatic system removes waste products and excess fluids created by the cells. It also destroys pathogens and takes away foreign substances that are present in the tissues.

#### **Cooperating with the Immune System**

The lymph nodes play an active role in cooperation with the immune system to protect the body against invading microorganisms and diseases. These functions are described in the discussion of the immune system.

### STRUCTURES OF THE LYMPHATIC SYSTEM

The major structures of the lymphatic system are lymph, lymphatic vessels and ducts, and lymph nodes. Additional structures include the tonsils, thymus, spleen, lacteals, Peyer's patches, the vermiform appendix, and lymphocytes (Figure 6.1). Lymphocytes, which are specialized white blood cells, have roles in both the lymphatic and immune systems and are discussed under the heading of "Specialized Cells of the Antigen-Antibody Reaction."

#### Lymphatic Circulation

**Lymphatic circulation** transports lymph from tissues throughout the body and eventually returns this fluid to

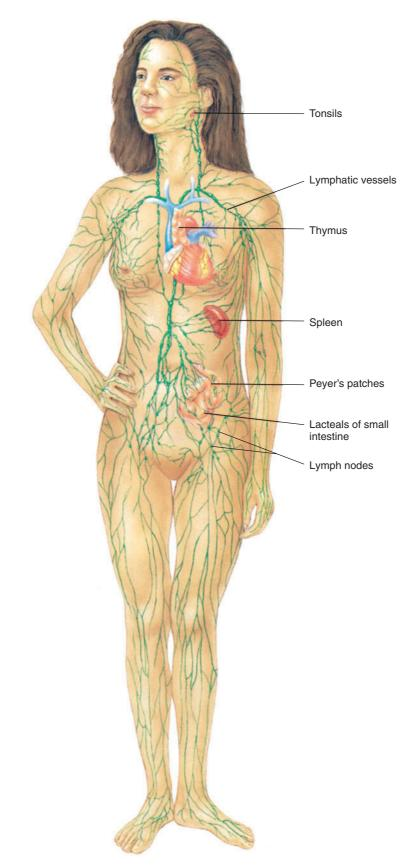

 $\ensuremath{\textit{FIGURE}}$  6.1 The vessels and organs of the lymphatic system.

the venous circulation. **Lymph** is a clear, watery fluid that transports waste products and proteins out of the spaces between the cells of the body tissues. It also destroys bacteria or other pathogens that are present in the tissues.

Because the lymphatic vessels are closely aligned with those of the cardiovascular system, the lymphatic system is sometimes referred to as the *secondary circulatory system*. Despite the similarities, there are major differences between these two circulatory systems. While studying this section, compare Figures 6.1 and 5.9.

- Blood circulates throughout the entire body. Lymph flows in only one direction, from its point of origin until its return to the venous circulation in the region of the neck.
- Blood flows in an open system in which it leaves, and re-enters, the blood vessels through the capillaries.
   Lymphatic circulation is a closed system. From the time lymph enters the lymphatic capillaries, it does not leave the lymphatic vessels again until it returns to the venous circulation.
- Blood is pumped throughout the body by the heart. The lymphatic system does not have a pump-like organ. Instead, lymph must depend on help from the movements of nearby muscles and blood vessels to aid in its flow.
- The color of blood makes the arteries and veins readily visible. Lymph is a clear fluid, and the lymphatic vessels are not readily visible.
- Blood is filtered by the kidneys, and waste products are excreted by the urinary system. Lymph is filtered by lymph nodes located along the lymphatic vessels throughout the body.

#### **Interstitial Fluid and Lymph Creation**

**Interstitial fluid** (in-ter-**STISH**-al), also known as *inter-cellular* or *tissue fluid*, is plasma from arterial blood that flows out of the capillaries and into the spaces between the cells. This interstitial fluid transports food, oxygen, and hormones to the cells.

- About 90% of this fluid is reabsorbed by the capillaries and returned to the venous circulation. *Reabsorbed* means to be taken up again by the body.
- The remaining 10% of the interstitial fluid that was not reabsorbed becomes lymph. It is transported by the lymphatic vessels and is filtered by lymph nodes located along these vessels.

#### Lymphatic Capillaries

**Lymphatic capillaries** are microscopic, blind-ended tubes located near the surface of the body. The capillary walls are only one cell in thickness. These cells separate briefly to allow lymph to enter the capillary, and the action of the cells as they close forces the lymph to flow forward (Figure 6.2).

#### Lymphatic Vessels and Ducts

Lymph flows from the lymphatic capillaries into the progressively larger **lymphatic vessels**, which are located deeper within the tissues. Like veins, lymphatic vessels have valves to prevent the backward flow of lymph.

The larger lymphatic vessels eventually join together to form two ducts. Each duct drains a specific part of the body and returns the lymph to the venous circulation (see Figure 6.1).

- The right lymphatic duct collects lymph from the right side of the head and neck, the upper right quadrant of the body and the right arm. The right lymphatic duct empties into the right subclavian vein.
- The **thoracic duct**, which is the largest lymphatic vessel in the body, collects lymph from the left side of the head and neck, the upper left quadrant of the trunk, the left arm, and the entire lower portion of the trunk and both legs. The thoracic duct empties into the left subclavian vein.

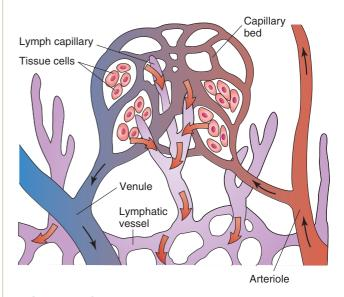

**FIGURE 6.2** Lymph capillaries begin as blind-ended tubes. Lymph enters between the cells of the capillary wall and flows into progressively larger lymphatic vessels.

#### Lymph Nodes

Each small, bean-shaped **lymph node** contains specialized lymphocytes that are capable of destroying pathogens. Unfiltered lymph flows into the nodes, and here the lymphocytes destroy harmful substances such as bacteria, viruses, and malignant cells. Additional structures within the node filter the lymph to remove additional impurities. After these processes are complete, the lymph leaves the node and continues its journey to again become part of the venous circulation.

There are between 400 and 700 lymph nodes located along the larger lymphatic vessels, and approximately half of these nodes are in the abdomen. Most of the others nodes are positioned on the branches of the larger lymphatic vessels throughout the body. The exceptions are the three major groups of lymph nodes that are named for their locations (see Figure 6.1).

- Cervical lymph nodes (SER-vih-kal) are located along the sides of the neck (cervic means neck, and -al means pertaining to).
- Axillary lymph nodes (AK-sih-lar-ee) are located under the arms in the area known as the armpits (axill means armpit, and -ary means pertaining to).
- Inguinal lymph nodes (ING-gwih-nal) are located in the inguinal (groin) area of the lower abdomen (inguin means groin, and -al means pertaining to).

#### Additional Structures of the Lymphatic System

The remaining structures of this body system are made up of lymphoid tissue. The term *lymphoid* means pertaining to the lymphatic system or resembling lymph or lymphatic tissue. Although these structures consist of lymphoid tissue, their primary roles are in conjunction with the immune system (Figure 6.3).

#### The Tonsils

The **tonsils** (**TON**-sils) are three masses of lymphoid tissue that form a protective ring around the back of the nose and the upper throat (Figure 6.4). These structures play an important role in the immune system by preventing pathogens from entering the body through the nose and mouth.

- The adenoids (AD-eh-noids), also known as the nasopharyngeal tonsils, are located in the nasopharynx, which is described in Chapter 7.
- The palatine tonsils (PAL-ah-tine) are located on the left and right sides of the throat in the area that is visible

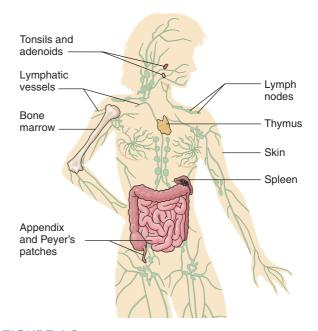

FIGURE 6.3 Many important roles in the immune system are filled by structures consisting of lymphoid tissues.

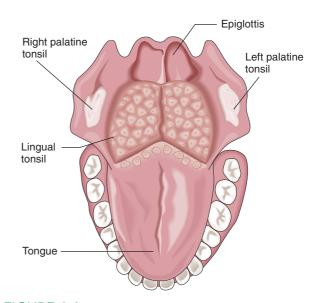

**FIGURE 6.4** The tonsils form a protective ring around the entrance to the respiratory system.

through the mouth. *Palatine* means referring to the hard and soft palates.

The lingual tonsils (LING-gwal) are located at the base of the tongue. *Lingual* means pertaining to the tongue.

#### The Thymus

The **thymus** (**THIGH**-mus) is located superior to (above) the heart (see Figure 6.3). Although it is composed largely

of lymphoid tissue, the thymus is an endocrine gland that assists the immune system (see Chapter 13).

### Peyer's Patches and the Vermiform Appendix

These structures, which consist of lymphoid tissue, work with the immune system to protect against the entry of pathogens through the digestive system (see Figure 6.3).

- Peyer's patches (PIE-erz) are located on the walls of the ileum. The *ileum* is last section of the small intestine.
- The vermiform appendix hangs from the lower portion of the cecum. The *cecum* is the first section of the large intestine. Recent research indicates that the appendix plays an important role in the immune system.

#### The Spleen

The **spleen** is a saclike mass of lymphoid tissue located in the left upper quadrant of the abdomen, just inferior to (below) the diaphragm and posterior to (behind) the stomach (Figure 6.5).

- The spleen filters microorganisms and other foreign material from the blood.
- The spleen forms lymphocytes and monocytes, which are specialized white blood cells with roles in the immune system.

- The spleen has the hemolytic (hee-moh-LIT-ick) function of destroying worn-out red blood cells and releasing their hemoglobin for reuse (hem/o means blood, and -lytic means to destroy).
- The spleen also stores extra erythrocytes (red blood cells) and maintains the appropriate balance between these cells and the plasma of the blood.

# Pathology and Diagnostic Procedures of the Lymphatic System

- Lymphadenitis (lim-fad-eh-NIGH-tis), also known as swollen glands, is an inflammation of the lymph nodes (lymphaden means lymph node, and -itis means inflammation). The terms lymph nodes and lymph glands are sometimes used interchangeably. Swelling of the lymph nodes is frequently an indication of the presence of an infection.
- Lymphadenopathy (lim-fad-eh-NOP-ah-thee) is any disease process affecting a lymph node or nodes (lymphaden/o means lymph node, and -pathy means disease).
- A lymphangioma (lim-fan-jee-OH-mah) is a benign tumor formed by an abnormal collection of lymphatic vessels due to a congenital malformation of the lymphatic system (lymphangi means lymph vessel, and -oma means tumor).

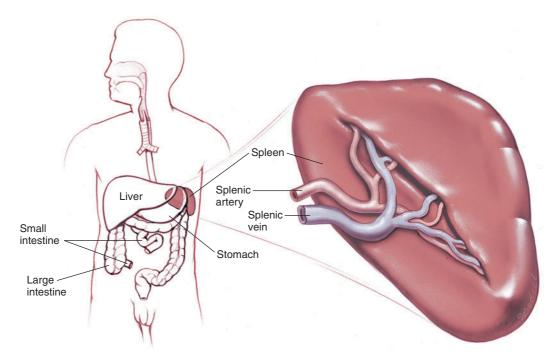

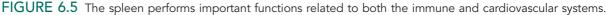

- Splenomegaly (splee-noh-MEG-ah-lee) is an abnormal enlargement of the spleen (splen/o means spleen, and -megaly means abnormal enlargement). This condition can be due to bleeding caused by an injury, an infectious disease such as mononucleosis, or abnormal functioning of the immune system.
- Splenorrhagia (splee-noh-RAY-jee-ah) is bleeding from the spleen (splen/o means spleen, and -rrhagia means bleeding).
- *Tonsillitis* and *tonsillectomy* are discussed in Chapter 1.
- Lymphoscintigraphy (lim-foh-sin-TIH-grah-fee) is a diagnostic test that is performed to detect damage or malformations of the lymphatic vessels.

#### Lymphedema

**Lymphedema** (**lim**-feh-**DEE**-mah) is swelling due to an abnormal accumulation of lymph fluid within the tissues (**lymph** means lymph, and **-edema** means swelling).

- Primary lymphedema is a hereditary disorder due to malformation of the lymphatic system. This condition, which can appear at any time in life, most commonly produces swelling in the feet and legs.
- Secondary lymphedema is caused by damage to the lymphatic system that most commonly produces swelling in the limb nearest to the damaged lymphatic vessels. Cancer treatment (surgery, chemotherapy, and/or radiation) and trauma (burns, injuries, and scarring) are the most frequent causes of this condition.

### FUNCTIONS AND STRUCTURES OF THE IMMUNE SYSTEM

#### **Functions of the Immune System**

The primary function of the immune system is to maintain good health and to protect the body from harmful substances including:

- Pathogens, which are disease-producing microorganisms.
- Allergens, which are substances that produce allergic reactions.
- **Toxins**, which are poisonous or harmful substances.
- Malignant cells, which are potentially life-threatening cancer cells.

The immune system first attempts to prevent the entry of these harmful substances into the body. If they do gain entry, the immune system immediately begins working to destroy them.

#### Structures of the Immune System

Unlike other body systems, the immune system is not contained within a single set of organs or vessels. Instead, its functions depend on structures from several other body systems.

#### The First Lines of Defense

- Intact skin wraps the body in a physical barrier that prevents invading organisms from entering the body.
   Intact means there are no cuts, scrapes, open sores, or breaks in the skin.
- The **respiratory system** traps breathed-in foreign matter with nose hairs and the moist mucous membrane lining of the respiratory system. The tonsils form a protective ring around the entrance to the throat. If foreign matter gets past these barriers, coughing and sneezing help to expel it from the respiratory system.
- The digestive system uses the acids and enzymes produced by the stomach to destroy invaders that are swallowed or consumed with food.
- The structures of the lymphatic system, and specialized white blood cells, work together in specific ways to attack and destroy pathogens that have succeeded in entering the body.

#### The Antigen-Antibody Reaction

An **antigen-antibody reaction**, also known as the *immune reaction*, involves binding antigens to antibodies. This reaction labels a potentially dangerous antigen so it can be recognized, and destroyed, by other cells of the immune system.

- An antigen (AN-tih-jen) is any substance that the body regards as being foreign, and includes viruses, bacteria, toxins, and transplanted tissues. The immune system immediately responds to the presence of any antigen.
- An **allergen** (**AL**-er-jen) is a substance that produces an allergic reaction in an individual.
- An antibody (AN-tih-bod-ee) is a disease-fighting protein created by the immune system in response to the presence of a specific antigen (the prefix antimeans against). The terms *antibody* and *immunoglobulin* are often used interchangeably.

#### Immunoglobulins

**Immunoglobulins** (**im**-you-noh-**GLOB**-you-lins) bind with specific antigens in the antigen-antibody response. The five primary types of immunoglobulins, which are secreted by plasma cells, are also known as antibodies (see Table 6.1). **Plasma cells** are specialized white blood cells that produce antibodies coded to destroy specific antigens.

#### Specialized Cells of the Antigen-Antibody Reaction

The immune response requires the actions of many specialized cells.

#### Lymphocytes

**Lymphocytes** (**LIM**-foh-sights) are white blood cells that are formed in bone marrow as stem cells (**lymph/o** means lymph, and **-cytes** means cells). These cells undergo further maturation and differentiation in lymphoid tissues throughout the body.

These changes enable these lymphocytes to act as specialized antibodies that are capable of attacking specific antigens. *Maturation* means the process of becoming mature. *Differentiation* means to be modified to perform a specific function.

#### **B** Cells

**B cells**, also known as *B lymphocytes*, are specialized lymphocytes that produce and secrete antibodies. Each lymphocyte makes a specific antibody that is capable of destroying a specific antigen.

- B cells are most effective against viruses and bacteria circulating in the blood.
- When a B cell is confronted with the antigen that it is coded to destroy, that B cell is transformed into a *plasma B cell*. These cells are capable of producing

and secreting antibodies that are coded to destroy a specific antigen.

#### **Dendritic Cells**

**Dendritic cells** (den-**DRIT**-ic) are specialized white blood cells that patrol the body searching for antigens that produce infections. When such a cell is found the dendritic cells grab, swallow, and internally break apart the captured antigen.

Fragments of the destroyed antigen are then moved to the surface of the cell where these fragments are displayed on tentacle-like extensions of the dendritic cell. The purpose of this display is to alert, and activate, T cells to protect against this specific antigen.

#### **T** Cells

**T cells**, also known as *T lymphocytes*, are small lymphocytes that mature in the thymus as a result of exposure to the hormone *thymosin*, which is secreted by the thymus.

- T cells contribute to the immune defense by coordinating immune defenses and by killing infected cells on contact.
- Interferon (in-ter-FEAR-on) is a family of proteins produced by the T cells whose specialty is fighting viruses by slowing or stopping their multiplication.
- Lymphokines (LIM-foh-kyens), which are produced by the T cells, direct the antigen-antibody response by signaling between the cells of the immune system. Lymphokines attract macrophages to the infected site and prepare them to attack the invaders.

#### **TABLE 6.1**

#### IMMUNOGLOBULINS AND THEIR ROLES

*Immunoglobulin G* (IgG) is the most abundant class of antibodies, and they are found in blood serum and lymph. These antibodies are active against bacteria, fungi, viruses, and foreign particles.

*Immunoglobulin A* (IgA) is the class of antibodies produced predominantly against ingested antigens. These antibodies are found in body secretions such as saliva, sweat, or tears, and function to prevent the attachment of viruses and bacteria to the epithelial surfaces that line most organs.

*Immunoglobulin M* (IgM) is the class of antibodies that are found in circulating body fluids. These are the first antibodies to appear in response to an initial exposure to an antigen.

*Immunoglobulin D* (IgD) is the class of antibodies found only on the surface of B cells. These antibodies are important in B cell activation which is discussed later in this chapter.

*Immunoglobulin E* (IgE) is the class of antibodies produced in the lungs, skin, and mucous membranes. These antibodies are responsible for allergic reactions.

Note: Synthetic immunoglobulins, which are used as medications, are discussed later in this chapter.

- A macrophage (MACK-roh-fayj) is a type of white blood cell that surrounds and kills invading cells (macro- means large, and -phage means a cell that eats). Macrophages also remove dead cells and stimulate the action of other immune cells.
- A phagocyte (FAG-oh-sight) is a large white blood cell that can destroy substances such as cell debris, dust, pollen, and pathogens by the process of phagocytosis (phag/o means to eat or swallow, and -cyte means cell). *Phagocytosis* is the process of destroying pathogens by surrounding and swallowing them.

#### Complement

**Complement** (**KOM**-pleh-ment) is a group of proteins that normally circulate in the blood in an inactive form and are activated by contact with nonspecific antigens such as foreign blood cells or bacteria. Complement then marks these foreign invaders and attracts phagocytes to destroy these antigens.

#### Immunity

**Immunity** is the state of being resistant to a specific disease.

- *Natural immunity* is passed from the mother to her fetus (developing child) before birth. This immunity lasts only a short time.
- Passive immunity is passed from the mother to her child after birth through breast milk.
- Acquired immunity, also known as active immunity, is the production of antibodies against a specific antigen by the immune system either by contracting an infectious disease such as chickenpox, or by vaccination against a disease such as poliomyelitis (polio).
- Vaccination, also known as immunization, is providing protection for susceptible individuals from communicable diseases by the administration of a vaccine to provide acquired immunity against a specific disease. A vaccine is a preparation containing an antigen, consisting of whole or partial disease-causing organisms, which have been killed or weakened.

## Pathology and Diagnostic Procedures of the Immune System

The effectiveness of the immune system depends upon the individual's

General health. If the immune system is compromised by poor health, it cannot be fully effective.

- Age. Older individuals usually have more acquired immunity; however, their immune systems tend to respond less quickly and effectively to new challenges. Babies and very young children do not yet have as much acquired immunity, and their bodies sometimes have difficulty resisting challenges to the immune system.
- *Heredity*. Genes and genetic disorders affect the individual's general health and the functioning of his or her immune system.

#### Allergic Reactions

- An allergic reaction occurs when the body's immune system reacts to a harmless allergen such as pollen, food, or animal dander as if it were a dangerous invader.
- An allergy, also known as *hypersensitivity*, is an overreaction by the body to a particular antigen.
- A localized allergic response, also known as a *cellular response*, includes redness, itching, and burning where the skin has come into contact with an allergen. For example, contact with poison ivy can cause a localized allergic response in the form of an itchy rash (see Chapter 12). Although the body reacts mildly the first time it is exposed to the allergen, sensitivity is established, and future contacts can cause much more-severe symptoms.
- A systemic reaction, which is also described as anaphylaxis (an-ah-fih-LACK-sis) or as *anaphylactic shock*, is a severe response to an allergen. As shown in Figure 6.6, the symptoms of this response develop quickly. Without medical aid, the patient can die within a few minutes.
- A scratch test is a diagnostic test to identify commonly troublesome allergens such as tree pollen and ragweed.
   Swelling and itching indicate an allergic reaction (see Figure 6.7).
- Antihistamines are medications administered to relieve or prevent the symptoms of hay fever, which is a common allergy to wind-borne pollens, and other types of allergies. Antihistamines work by preventing the effects of *histamine*, which is a substance produced by the body that causes the itching, sneezing, runny nose, and watery eyes of an allergic reaction.

#### **Autoimmune Disorders**

An **autoimmune disorder** (**aw**-toh-ih-**MYOUN**), also known as an *autoimmune disease*, is any of a large group of diseases characterized by a condition in which

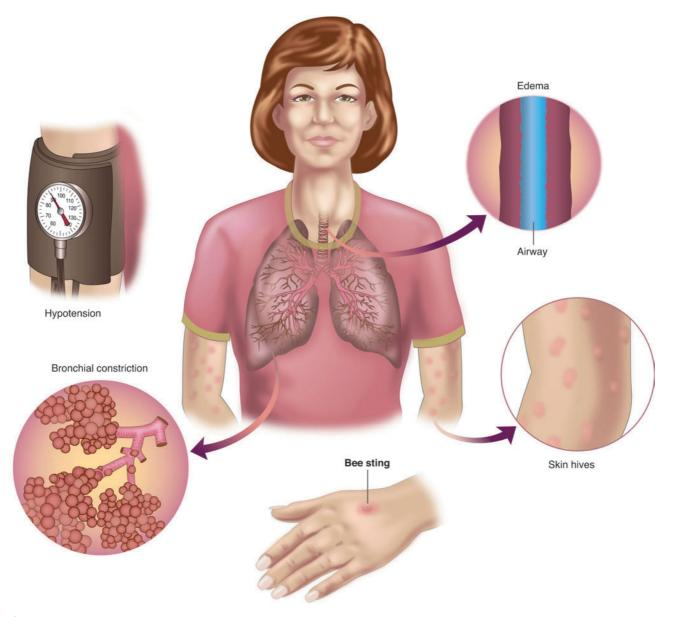

FIGURE 6.6 A severe anaphylactic allergic reaction involves several body systems and requires prompt treatment. Shown here are the many systems that may respond to a bee sting.

the immune system produces antibodies against its own tissues. This abnormal functioning of the immune system appears to be genetically transmitted and predominantly occurs in women during the childbearing years. Autoimmune disorders affect most body systems. For examples, see Table 6.2.

#### Immunodeficiency Disorders

An **immunodeficiency disorder** (**im**-you-noh-deh-**FISH**en-see) occurs when the immune response is compromised. *Compromised* means weakened, reduced, absent, or not functioning properly.

#### The Human Immunodeficiency Virus

The **human immunodeficiency virus (im**-you-noh-deh-**FISH**-en-see), commonly known as *HIV*, is a bloodborne infection in which the virus damages or kills the cells of the immune system, causing it to progressively fail, thus leaving the body at risk of developing many lifethreatening opportunistic infections (Figure 6.8). In the early stages of HIV, medical intervention can prolong the patient's life.

An opportunistic infection (op-ur-too-NIHS-tick) is caused by a pathogen that does not normally produce

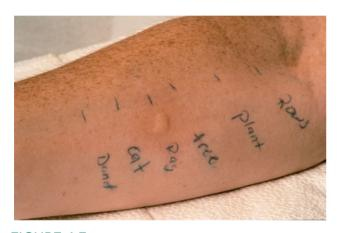

FIGURE 6.7 In scratch tests, allergens are placed on the skin, the skin is scratched, and the allergen is labeled. Reactions usually occur within 20 minutes. Pictured is a reaction to ragweed.

an illness in healthy humans. However, when the host is debilitated, these pathogens are able to cause an infection. *Debilitated* means weakened by another condition. Because the immune systems of patients with HIV or AIDS are weakened, many opportunistic infections can develop.

- Acquired immunodeficiency syndrome, commonly known as *AIDS*, is the most advanced, and fatal, stage of an HIV infection.
- Kaposi's sarcoma (KAP-oh-seez sar-KOH-mah) is an example of an opportunistic infection that is frequently associated with HIV. This cancer causes patches of abnormal tissue to grow under the skin, in the lining of the mouth, nose, and throat, or in other organs.

- ELISA, which is the acronym for *enzyme-linked immunosorbent assay*, is a blood test used to screen for the presence of HIV antibodies.
- A Western blot test is a blood test that produces more accurate results than the ELISA test. The Western blot test is performed to confirm the diagnosis when the results of the ELISA test are positive. This is necessary because the ELISA test sometimes produces a *false positive* result in which the test erroneously indicates the presence of HIV.

#### **Treatment of the Immune System**

A variety of treatment procedures are used to correct or control the symptoms of disorders of the immune system.

#### Immunotherapy

**Immunotherapy** (ih-**myou**-noh-**THER**-ah-pee) is a disease treatment that involves either stimulating or repressing the immune response (**immun/o** means immune, and **-therapy** means treatment).

- In the treatment of cancers, immunotherapy is used to stimulate the immune response to fight the malignancy. *Stimulate* means to cause greater activity.
- In the treatment of allergies, immunotherapy is used to repress the body's sensitivity to a particular allergen.
   *Repress* means to decrease, slow, or stop a normal response. This treatment is also known as *allergy desensitization*.

#### **Antibody Therapy**

 Synthetic immunoglobulins, also known as immune serum, are used as a postexposure preventive

#### **TABLE 6.2**

EXAMPLES OF AUTOIMMUNE DISORDERS AND THE AFFECTED BODY SYSTEMS

Body System	Autoimmune Disorder
Skeletal System	Rheumatoid arthritis affects joints and connective tissue.
Muscular System	Myasthenia gravis affects nerve and muscle synapses.
Cardiovascular System	Pernicious anemia affects the red blood cells.
Digestive System	Crohns disease affects the intestines, ileum, or the colon.
Nervous System	Multiple sclerosis affects the brain and spinal cord.
Integumentary System	Scleroderma affects the skin and connective tissues.
Endocrine System	Graves disease affects the thyroid gland.

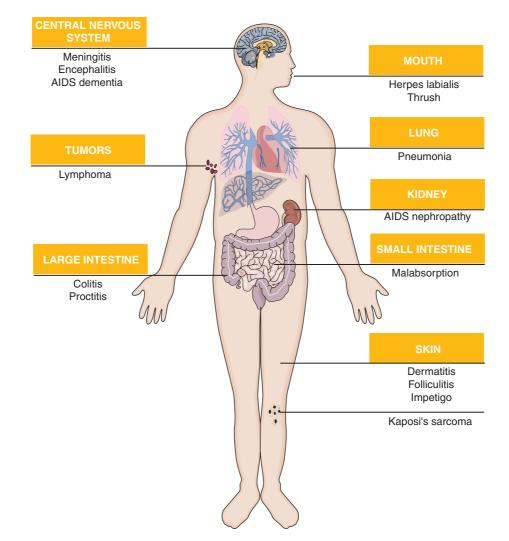

FIGURE 6.8 Pathologies associated with AIDS. (Each condition is discussed in the appropriate body system chapter.)

measure against certain viruses, including rabies and some types of hepatitis. *Postexposure* means that the patient has been exposed to the virus, for example, has been bitten by an animal with rabies. The goal of this treatment is to prevent the disease from developing.

- Synthetic interferon is used in the treatment of multiple sclerosis, hepatitis C, and some cancers.
- Monoclonal antibodies are any of a class of antibodies produced in the laboratory by identical offspring of a clone of specific cells. These artificially produced antibodies are used to enhance the patient's immune response to certain malignancies, including some non-Hodgkin's lymphoma, melanoma, breast cancer and colon cancer. *Monoclonal* means pertains to a single clone of cells. As used here, a *clone* is an exact replica of a group of bacteria.

#### Immunosuppression

**Immunosuppression** (im-you-noh-sup-**PRESH**-un) is treatment to repress or interfere with the ability of the immune system to respond to stimulation by antigens.

- An immunosuppressant (im-you-noh-soo-PRES-ant) is a substance that prevents or reduces the body's normal immune response. This medication is administered to prevent the rejection of donor tissue and to depress autoimmune disorders.
- A corticosteroid drug (kor-tih-koh-STEHR-oid) is a hormone-like preparation administered primarily as an anti-inflammatory and as an immunosuppressant. The natural production of corticosteroids by the endocrine system is discussed in Chapter 13.
- A cytotoxic drug (sigh-toh-TOK-sick) is a medication that kills or damages cells (cyt/o means cell, tox means

poison, and **-ic** means pertaining to). These drugs are used as immunosuppressants or as antineoplastics. Antineoplastics are discussed under "Chemotherapy" later in this chapter.

#### PATHOGENIC ORGANISMS

A **pathogen** (**PATH**-oh-jen) is a microorganism that causes a disease in humans. A *microorganism* is a living organism that is so small it can be seen only with the aid of a microscope. *Pathogenic* means capable of producing disease (Figure 6.9).

#### **Bacteria**

**Bacteria** (back-**TEER**-ree-ah) are one-celled microscopic organisms (singular, *bacterium*). Most bacteria are not harmful to humans. Bacteria that are pathogenic in humans include bacilli, rickettsia, spirochetes, staphylo-cocci, and streptococci.

- Bacilli (bah-SILL-eye) are rod-shaped spore-forming bacteria (singular, *bacillus*). Tetanus (TET-ah-nus) is caused by the bacillus *Clostridium tetani*, and is transmitted through a cut or wound. Tetanus is commonly known as *lockjaw* because it produces muscle spasms that are so severe a patient cannot open his or her mouth or swallow.
- A rickettsia (rih-KET-see-ah) is a small bacterium that lives in lice, fleas, ticks, and mites (plural, *rickettsiae*).
   Rocky Mountain spotted fever, which is caused by

*Rickettsia rickettsii*, is transmitted to humans by the bite of an infected tick. The signs and symptoms of this serious disease include a fever of sudden onset, headache, and muscle pain followed by the development of a rash.

- Spirochetes (SPY-roh-keets) are spiral-shaped bacteria that have flexible walls and are capable of movement. Lyme disease, which is caused by the spirochete *Borrelia burgdorferi*, is transmitted to humans by the bite of an infected deer tick. Symptoms include fever, headache, fatigue, and a characteristic skin rash. If left untreated, this infection can spread to the joints, heart, and nervous system.
- Staphylococci (staf-ih-loh-KOCK-sigh) are a group of about 30 species of bacteria that form irregular groups or clusters resembling grapes (singular, *staphylococcus*). Most staphylococci are harmless and reside normally on the skin and mucous membranes of humans and other organisms; however, others are capable of producing very serious infections.
- Staphylococcus aureus (staf-ih-loh-KOCK-us OR-eeus), also known as *staph aureus*, is a form of staphylococci that commonly infects wounds and causes serious problems such as toxic shock syndrome or produces food poisoning. *Toxic shock syndrome* is a rare but potentially fatal disease caused by bacterial toxins.
- Streptococci (strep-toh-KOCK-sigh) are bacteria that form a chain (singular, *streptococcus*). Many streptococcal

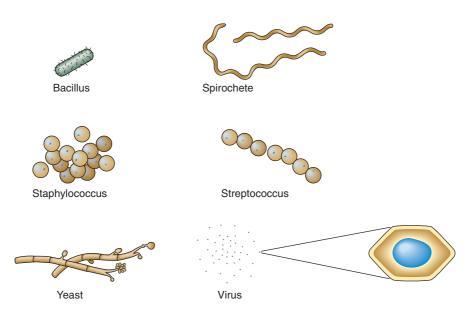

FIGURE 6.9 Shown here are examples of types of pathogens. The single virus shown at the right is magnified to illustrate details of its structure.

species are harmless; however, other members of this group are responsible for illnesses including *strep throat, meningitis* (see Chapter 10), *endocarditis* (see Chapter 5), and *necrotizing fasciitis* (see Chapter 12).

#### Septic Shock

**Septic shock** is a serious condition that occurs when an overwhelming bacterial infection affects the body. Toxins released by these pathogens can produce direct tissue damage resulting in low blood pressure. This damage causes vital organs (the brain, heart, kidneys, and liver) to not function properly or to fail completely. Septic shock occurs most often in the very old and the very young. It also occurs in those with underlying or debilitating illnesses.

#### Antibiotic Resistant Bacteria

- Antibiotic resistant bacteria, also known as *super-bugs*, develop when an antibiotic fails to kill all of the bacteria it targets. When this occurs the surviving bacteria become resistant to that particular drug. When more and more bacteria become resistant to first-line treatments, the consequences are severe, as illnesses last longer, and the risks of complications and death increase.
- Methicillin-resistant Staphylococcus aureus, commonly known as MRSA, is resistant to most antibiotics. The first symptom of MRSA looks like small, red bumps with a black top. These bumps soon become red-hot abscesses that require immediate care. MRSA infections are serious, difficult to treat, and can be fatal. Originally these infections were nosocomial (hospital acquired); however, MRSA infections are increasingly present in the general population.

#### Fungus, Yeast, and Parasites

- A fungus (FUNG-gus) is a simple parasitic organism (plural, *fungi*). Some of these fungi are harmless to humans, others are pathogenic. Tinea pedis, commonly known as *athlete's foot*, is a fungal infection that commonly develops between the toes and on the feet.
- Yeast is a type of fungus. Candidiasis (kan-dih-DYEah-sis), formerly known as *moniliasis*, is now also known as a *yeast infection* or *thrush*. These infections, which are caused by the pathogenic yeast *Candida albicans*, occur on the skin or mucous membranes in the warm, moist areas such as the vagina or the mouth.

- A parasite (PAR-ah-sight) is a plant or animal that lives on, or within, another living organism at the expense of that organism. For example, malaria (mah-LAY-ree-ah) is a disease caused by a parasite that lives in certain mosquitoes that is transferred to humans by the bite of an infected mosquito. Symptoms develop from 7 days to 4 weeks after being infected and include fever, shaking chills, headache, muscle aches, and tiredness.
- Another parasite is toxoplasmosis (tock-soh-plaz-MOH-sis) which is most commonly transmitted from animals (pets) to humans by contact with contaminated feces. If a woman contracts this condition during pregnancy, it can result in abnormalities in the developing child such as microcephalus or hydrocephalus. *Microcephalus* is an abnormally small head and underdeveloped brain. *Hydrocephalus* is a condition in which excess cerebrospinal fluid accumulates in the ventricles of the brain. For this reason, it is recommended that pregnant women not perform tasks such as cleaning a kitty-litter box.

#### Viruses

**Viruses** (**VYE**-rus-ez) are very small infectious agents that live only by invading other cells (singular, *virus*). After invading the cell, the virus reproduces and then breaks the cell wall to release the newly formed viruses. These viruses spread to other cells and repeat the process.

#### **Viral Infections**

- Herpes zoster (HER-peez ZOS-ter), which is also known as *shingles*, is an acute viral infection characterized by painful skin eruptions that follow the underlying route of an inflamed nerve. This inflammation occurs when the dormant varicella (chickenpox) virus is reactivated later in life. A vaccine is available to prevent such a reoccurance.
- Infectious mononucleosis (mon-oh-new-klee-OHsis), also known as *mono*, is caused by the *Epstein-Barr virus (EBV)*. This condition is characterized by fever, a sore throat, and enlarged lymph nodes. Swelling of the spleen or liver involvement can also develop.
- Measles is an acute, highly contagious infection caused by the *rubeola virus* and transmitted by respiratory droplets. Symptoms include a high fever, a runny nose, coughing, photophobia, and a red, itchy rash over the entire body. *Photophobia* means sensitivity to light. Complications of measles can be serious.
- Mumps is an acute viral disease characterized by the swelling of the parotid glands, which are the salivary

glands located just in front of the ears. In adults, mumps can also cause painful swelling of the ovaries or testicles.

- Rubella (roo-BELL-ah), also known as *German measles* or 3-day measles, is a viral infection characterized by a low-grade fever, swollen glands, inflamed eyes, and a fine, pink rash. Although not usually severe or long lasting, rubella is serious in a woman during early pregnancy because of its ability to cause defects in a developing fetus. Measles and rubella share similar symptoms, and in fact the term "German" measles comes from the Latin word "germanus," meaning similar.
- The measles, mumps, and rubella vaccination (MMR) can prevent these three viral conditions.
- Rabies (RAY-beez) is an acute viral infection that is most commonly transmitted to humans by the bite or saliva of an infected animal. In humans, signs and symptoms of rabies usually occur 30–90 days after the bite. Once symptoms develop, rabies is almost always fatal. If at risk, it is necessary to undergo testing immediately so that postexposure treatment can be started as quickly as possible.
- Varicella (var-ih-SEL-ah), also known as *chickenpox*, is caused by the herpes virus *Varicella zoster* and is highly contagious. This condition is characterized by a fever and a rash consisting of hundreds of itchy, fluid-filled blisters that burst and form crusts.
- West Nile virus is spread to humans by the bite of an infected mosquito. A mild form of this condition has flu-like symptoms. A more severe variety spreads to the spinal cord and brain.

#### **Cytomegalovirus**

**Cytomegalovirus** (sigh-toh-meg-ah-loh-VYE-rus) (CMV) is a member of the herpesvirus family that cause a variety of diseases (cyt/o means cell, megal/o means large, vir means virus, and -us is a singular noun ending).

- CMV is found in most body fluids and can be present as a *silent infection* in which the individual has no signs or symptoms of the infection.
- CMV can potentially cause a serious illness when the individual has a weakened immune system.
- CMV can be transmitted from the mother to her unborn child. This transmission can cause serious congenital disabilities in the child.

#### **Medications to Control Infections**

 Antibiotics are medications that are capable of inhibiting growth, or killing pathogenic bacterial microorganisms (**anti**- means against, **bio** means life, and **-tic** means pertaining to). *Inhibit* means to slow the growth or development. Antibiotics are not effective against viral infections.

- A bactericide is a substance that causes the death of bacteria (bacteri means bacteria, and -cide means causing death). This group of antibiotics includes penicillins and cephalosporins. A bacteriostatic is an agent that slows or stops the growth of bacteria (bacteri means bacteria, and -static means causing control). This group of antibiotics includes tetracycline, sulfonamide, and erythromycin.
- An antifungal (an-tih-FUNG-gul) is an agent that destroys or inhibits the growth of fungi (anti- means against, fung means fungus, and -al means pertaining to). Lotrimin is an example of a topical antifungal that is applied to treat, or prevent, athlete's foot. This type of medication is also known as an antimycotic.
- An antiviral drug (an-tih-VYE-ral), such as acyclovir, is used to treat viral infections or to provide temporary immunity (anti- means against, vir means virus, and -al means pertaining to).

#### ONCOLOGY

**Oncology** (ong-**KOL**-oh-jee) is the study of the prevention, causes, and treatment of tumors and cancer (**onc** means tumor, and **-ology** means study of). Most cancers are named for the part of the body where the cancer originated. Cancer can attack all body systems and is the second leading cause of death in the United States after heart conditions.

#### **Tumors**

A **tumor**, which is also known as a *neoplasm*, is a growth of tissue that forms an abnormal mass. Within this mass, the multiplication of cells is uncontrolled, abnormally rapid, and progressive (**neo-** means new or strange, and **-plasm** means formation).

- A tumor can be *benign* (not life-threatening) or *malignant* (harmful, capable of spreading, and potentially life-threatening).
- A benign tumor is a noncancerous growth; however, these tumors can cause problems by placing pressure on adjacent structures. For example, a myoma (my-OH-mah) is a benign tumor made up of muscle tissue (my means muscle, and -oma means tumor).

- A malignant tumor is harmful, capable of spreading to distant body sites including other body system, can become progressively worse, and is progressively lifethreatening. For example, a myosarcoma (my-oh-sahr-KOH-mah) is a malignant tumor derived from muscle tissue (myo means muscle, sarc means flesh, and -oma means tumor).
- Angiogenesis (an-jee-oh-JEN-eh-sis) is the process through which the tumor supports its growth by creating its own blood supply (angi/o means vessel, and -genesis means reproduction). Angiogenesis is the opposite of *antiangiogenesis*.
- Antiangiogenesis is a form of treatment that disrupts this blood supply to the tumor (anti- means against, angi/o means vessel, and -genesis means reproduction). Antiangiogenesis is the opposite of angiogenesis.

#### Cancer

**Cancer** is a class of diseases characterized by the uncontrolled division of cells and the ability of these cells to invade other tissues, either by invasion through direct growth into adjacent tissue or by spreading into distant sites by metastasizing.

- To metastasize (meh-TAS-tah-sighz) is the process by which cancer spreads from one place to another. The cancer moves from the primary site and metastasizes (spreads) to a secondary site.
- A metastasis (meh-TAS-tah-sis) is a new cancer site that results from the spreading process (meta- means beyond, and -stasis means stopping). The metastasis can be within the same body system or within another body system at a distance from the primary site (plural, metastases).

#### Carcinomas

A **carcinoma** (**kar**-sih-**NOH**-mah) is a malignant tumor that occurs in epithelial tissue (**carcin** means cancer, and **-oma** means tumor). Epithelial tissue forms the protective covering for all of the internal and external surfaces of the body (Figure 6.10).

- Carcinomas tend to infiltrate and produce metastases that can affect any organ or part of the body.
- Carcinoma in situ (kar-sih-NOH-mah in SIGH-too) describes a malignant tumor in its original position that has not yet disturbed or invaded the surrounding tissues. *In situ* means in the place where the cancer first occurred.
- For example, an adenocarcinoma (ad-eh-noh-karsih-NOH-mah) is any one of a large group of carcino-

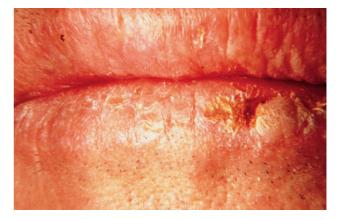

FIGURE 6.10 Carcinoma of the lip. (Courtesy of Dr. Joseph Konzelman, School of Dentistry, Medical College of Georgia.)

mas derived from glandular tissue (**aden**/**o** means gland, **carcin** means cancer, and **-oma** means tumor).

#### Sarcomas

A **sarcoma** (sar-**KOH**-mah) is a malignant tumor that arises from connective tissues, including hard tissues, soft tissues, and liquid tissues (**sarc** means flesh, and **-oma** means tumor) (plural, *sarcomas* or *sarcomata*).

- Hard tissue sarcomas arise from bone or cartilage (see Chapter 3). For example, an osteosarcoma (oss-tee-ohsar-KOH-mah) is a malignant tumor usually involving the upper shaft of long bones, the pelvis, or knee (oste/o means bone, sarc means flesh, and -oma means tumor).
- Soft tissue sarcomas arise from tissues such as muscle, connective tissues such as tendons, blood and lymphatic vessels, nerves, and fat. For example, a synovial sarcoma (sih-NOH-vee-al sar-KOH-mah) is a malignant tumor of the tissue surrounding a synovial joint. The most common locations are the knee, ankle, shoulder, and hip.
- *Liquid tissue sarcomas* arise from blood and lymph. One example is **leukemia** (loo-**KEE**-mee-ah), which affects the blood, and is discussed in Chapter 5.

#### Staging

**Staging** is the process of classifying tumors with respect to how far the disease has progressed, the potential for its responding to therapy, and the patient's prognosis. Specific staging systems are used for different types of cancer (see Figure 6.11).

#### Lymphomas

Lymphoma (lim-FOH-mah) is a general term applied to malignancies affecting lymphoid tissues (lymph means

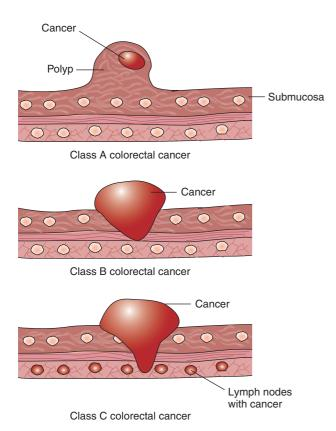

**FIGURE 6.11** Stages of colorectal cancer. *Class A:* The cancerous tumor has formed within a polyp inside the colon, but has not yet invaded the surrounding tissue. *Class B:* The cancer has invaded the underlying tissue. *Class C:* The cancer has spread to the underlying tissues and nearby lymph nodes.

lymph, and **-oma** means tumor). This includes lymph nodes, the spleen, liver, and bone marrow. The two most common types of lymphomas are Hodgkin's lymphoma and non-Hodgkin's lymphoma.

- Hodgkin's lymphoma (HODJ-kinz lim-FOH-mah), also known as *Hodgkin's disease*, is distinguished from other lymphomas by the presence of large, cancerous lymphocytes known as *Reed-Sternberg cells*.
- Non-Hodgkin's lymphoma is the term used to describe all lymphomas *other than* Hodgkin's lymphoma. There are many different types of non-Hodgkin's lymphoma, some aggressive (fast-growing) and some indolent (slow-growing).

#### **Breast Cancer**

**Breast cancer** is a carcinoma that develops from the cells of the breast and can spread to adjacent lymph nodes and other body sites (Figure 6.12). There are several types of breast cancer named for their location or amount of spreading.

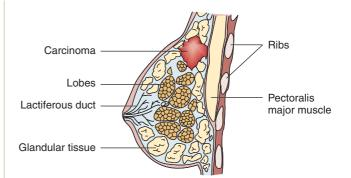

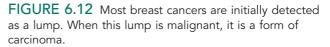

- Ductal carcinoma in situ is breast cancer at its earliest stage before the cancer has broken through the wall of the milk duct. At this stage, the cure rate is nearly 100%.
- Infiltrating ductal carcinoma (in-FILL-trate-ng DUKtal kar-sih-NOH-mah), also known as *invasive ductal carcinoma*, starts in the milk duct, breaks through the wall of that duct, and invades the fatty breast tissue. This form of cancer accounts for the majority of all breast cancers. *Infiltrating* and *invasive* are terms used to describe cancer that has spread beyond the layer of tissue in which it developed and the cancer is now growing into surrounding, healthy tissues.
- Infiltrating lobular carcinoma, also known as *inva-sive lobular carcinoma*, is cancer that starts in the milk glands (lobules), breaks through the wall of the gland, and invades the fatty tissue of the breast. Once this cancer reaches the lymph nodes, it can rapidly spread to distant parts of the body.
- Inflammatory breast cancer (IBC) is the most aggressive and least common form of breast cancer. IBC grows rapidly, and symptoms include pain, rapid increase in the breast size, redness or a rash on the breast, and the swelling of nearby lymph nodes. IBC can be detected by magnetic resonance imaging (MRI); however, it is not detected by mammography or ultrasound.
- Male breast cancer can occur in the small amount of breast tissue that is normally present in men. The types of cancers are similar to those occurring in women.

#### **Detection of Breast Cancer**

Early detection of breast cancer is very important and utilizes the following techniques.

 Breast self-examination is an essential self-care procedure for the early detection of breast cancer. The focus of this self-examination is checking for a new lump or for changes in an existing lump, shape of the nipple, or the skin covering the breast.

- Professional palpation of the breast is performed to feel the texture, size, and consistency of the breast.
   *Palpation* is explained in Chapter 15.
- Mammography (mam-OG-rah-fee) is a radiographic examination of the breasts to detect the presence of tumors or precancerous cells (mammo/o means breast, and -graphy means the process of producing a picture or record) (Figure 6.13). The resulting record is a mammogram (Figure 6.14).
- Ultrasound is used as an initial follow-up test when an abnormality is found by mammography. (Ultrasound is discussed further in Chapter 15.)
- A surgical biopsy (BYE-op-see) is the removal of a small piece of tissue for examination to confirm or establish a diagnosis (bi- means pertaining to life, and -opsy means view of). After a diagnosis has been established, treatment is then based on the stage of the cancer.
- A needle breast biopsy is a technique in which an x-ray-guided needle is used to remove small samples of tissue from the breast. It is less painful and disfiguring than a surgical biopsy.

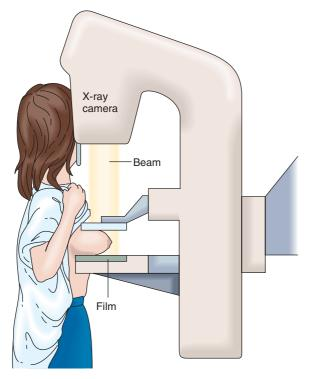

FIGURE 6.13 In mammography, the breast is gently flattened and radiographed from various angles.

- In a sentinel-node biopsy, after the sentinel lymph node has been identified, only this and the other affected nodes are removed for biopsy. If the cancer has not spread, this spares the remaining nodes in that group. The *sentinel node* is the first lymph node to come into contact with cancer cells as they leave the organ of origination and start spreading into the rest of the body.
- Lymph node dissection is a surgical procedure in which all of the lymph nodes in a major group are removed to determine or slow the spread of cancer. For example, an *axillary lymph node dissection* (ALND) is sometimes performed as part of the surgical treatment of the breast.

#### Surgical Treatment of Breast Cancer

- A **lumpectomy** is the surgical removal of only the cancerous tissue and a surrounding margin of normal tissue (Figure 6.15).
- A mastectomy (mas-TECK-toh-mee) is the surgical removal of the entire breast and nipple (mast means breast, and -ectomy means surgical removal). Although simply described as a mastectomy, this procedure often includes the removal of axillary lymph nodes under the adjacent arm.
- A **modified radical mastectomy** is the surgical removal of the entire breast and all of the axillary lymph nodes under the adjacent arm (Figure 6.16).
- A **radical mastectomy** is the surgical removal of an entire breast and many of the surrounding tissues.

#### **Cancer Treatments**

The most common forms of cancer treatments are surgery, chemotherapy, and radiation therapy.

#### Surgery

Most commonly cancer surgery involves removing the malignancy plus a margin of normal surrounding tissue. It may also involve the removal of one or more nearby lymph nodes to detect whether the cancer has stated to spread.

#### Chemotherapy

**Chemotherapy** is the use of chemical agents and drugs in combinations selected to destroy malignant cells and tissues.

• **Chemoprevention** is the use of natural or synthetic substances such as drugs or vitamins to reduce the risk of developing cancer, or to reduce the chance that cancer will recur. Chemoprevention may also be used

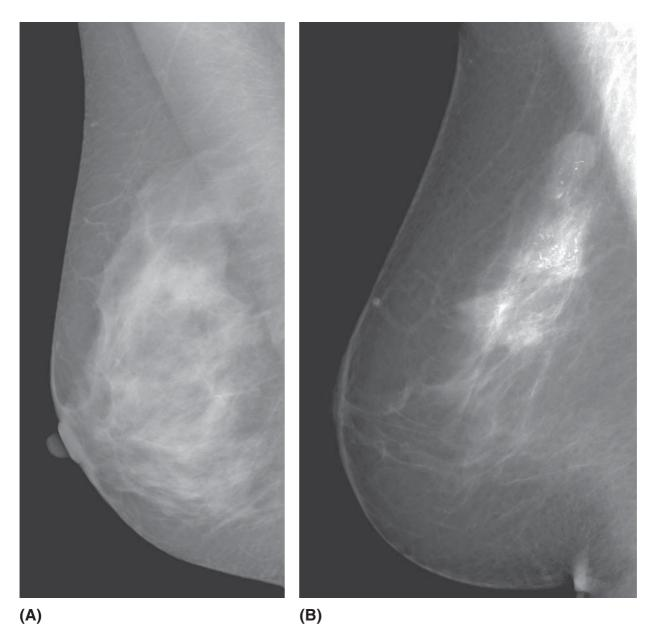

FIGURE 6.14 (A) A normal mammogram in which no abnormal mass is visible. (B) A mammogram in which breast cancer is visible. (Films courtesy of Lonie R. Salkoski, M.D., University of Wisconsin School of Medicine and Public Health, Madison, WI.)

to reduce the size or slow the development of an existing tumor.

- An antineoplastic (an-tih-nee-oh-PLAS-tick) is medication that blocks the development, growth, or proliferation of malignant cells (anti- means against, ne/o means new, plast means growth or formation, and -ic means pertaining to). *Proliferation* means to increase rapidly.
- Cytotoxic drugs, which are also used for both immunosuppression and chemotherapy, are discussed earlier in this chapter.

#### **Radiation Therapy**

**Radiation therapy** is used in the treatment of some cancers, with the goal of destroying the cancer while sparing healthy tissues.

- Brachytherapy (brack-ee-THER-ah-pee) is the use of radioactive materials in contact with, or implanted into, the tissues to be treated (brachy- means short, and -therapy means treatment).
- Teletherapy (tel-eh-THER-ah-pee) is radiation therapy administered at a distance from the body (telemeans distant, and -therapy means treatment). With

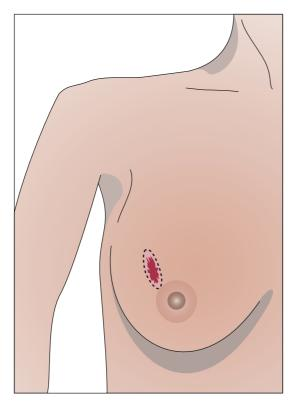

**FIGURE 6.15** A lumpectomy is the removal of the cancerous tissue plus a margin of healthy tissue.

the assistance of three-dimensional computer imaging, it is possible to aim doses more precisely.

#### **Additional Therapies**

- Adjuvant therapy (AD-jeh-vant) is used after the primary treatments have been completed to decrease the chance that a cancer will recur. The term *adjuvant* refers to an agent intended to increase the effectiveness of a drug; however, adjuvant treatments for cancer can also include chemotherapy, hormone therapy, radiation, immunotherapy, or targeted therapy.
- Targeted therapy is a developing form of anti-cancer drug therapy that uses drugs or other substances to

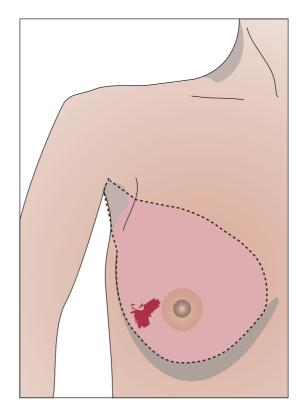

FIGURE 6.16 A modified radical mastectomy is the removal of the entire breast and the adjacent lymph nodes.

identify and attack specific cancer cells without harming normal cells. A monoclonal antibody is a type of targeted therapy.

#### ABBREVIATIONS RELATED TO THE LYMPHATIC AND IMMUNE SYSTEMS

Table 6.3 presents an overview of the abbreviations related to the terms introduced in this chapter. Note: To avoid errors or confusion, always be cautious when using abbreviations.

#### **TABLE 6.3**

Abbreviations Related to the Lymphatic and Immune Systems

antibody = A, Ab	A, Ab = antibody
antigen = AG, Ag	AG, Ag = antigen
carcinoma = CA, Ca	<b>CA, Ca</b> = carcinoma
carcinoma in situ = CIS	<b>CIS</b> = carcinoma in situ
ductal carcinoma in situ = DCIS	<b>DCIS</b> = ductal carcinoma in situ
herpes zoster = HZ	HZ = herpes zoster
Hodgkin's lymphoma = HL	<b>HL</b> = Hodgkin's lymphoma
immunoglobulin = IG	<b>IG</b> = immunoglobulin
lymphedema = LE	LE = lymphedema
metastasis = MET	<b>MET</b> = metastasis
metastasize = met	<b>met</b> = metastasize
non-Hodgkin's lymphoma = NHL	<b>NHL</b> = non-Hodgkin's lymphoma
rickettsia = Rick	<b>Rick</b> = rickettsia
varicella = VSZ	<b>VSZ</b> = varicella

### LEARNING EXERCISES

CHAPTER

6

#### MATCHING WORD PARTS 1

Write the correct answer in the middle column.

	Definition	Correct Answer	Possible Answers
6.1.	against		anti-
6.2.	eat, swallow		lymphaden/o
6.3.	lymph node		lymphangi/o
6.4.	lymph vessel		phag/o
6.5.	poison		tox/o

#### MATCHING WORD PARTS 2

Write the correct answer in the middle column.

	Definition	Correct Answer	Possible Answers
6.6.	flesh		immun/o
6.7.	formation		onc/o
6.8.	protected, safe		-plasm
6.9.	spleen		sarc/o
6.10.	tumor		splen/o

#### MATCHING TYPES OF PATHOGENS

Write the correct answer in the middle column.

Definition	Correct Answer	Possible Answers
6.11. bacteria capable of movement		parasites
6.12. chain-forming bacteria		spirochetes
6.13. cluster-forming bacteria		staphylococci

6.14.	live only by invading cells			streptococci	
6.15.	live within other organisms			viruses	
DEFI	NITIONS				
Selec	t the correct answer and write	e it on the line provided.			
6.16.	6. The has/have a hemolytic function.			unction.	
	appendix	lymph nodes	spleen	tonsils	
6.17.	Inflammation of the lymph	nodes is known as			
	adenoiditis	lymphadenitis	lymphedema	tonsillitis	
6.18.	The medical term for the co	ndition is commonly known a	s shingles is		
	cytomegalovirus	herpes zoster	rubella	varicella	
6.19.	The family of proteins whose	e specialty is fighting viruses l	by slowing or stopping their i	nultiplication is known	
	as		·		
	complement	immunoglobulin	interferon s	ynthetic immunoglobulin	
6.20.	The		plays important roles i	n both the immune and	
	endocrine systems.				
	bone marrow	liver	spleen	thymus	
6.21.	The protective ring of lymph	noid tissue surrounding the in	ternal openings of the nose a	nd mouth is formed by	
	the				
	lacteals	lymph nodes	tonsils	villi	
6.22.	Secondary	can be caused by cancer treatments, burns, or trauma.			
	lymphadenitis	lymphangioma	lymphadenopathy	lymphedema	
6.23.	Fats and fat-soluble vitaming	s are absorbed by the		that	
	are located in the villi that line the small intestine.				
	lacteals	lymph nodes	Peyer's patches	spleen	

vermiform appendix

6.24.	The parasite		is most of	commonly transmitted from pets to		
	humans by contact with contaminated feces.					
	herpes zoster	malaria	rabies	toxoplasmosis		
6.25.	A/An	is a type of wh	ite blood cell that surrounds a	nd kills invading cells. This type of		
	cell also removes dead cells	and stimulates the ac	tion of other immune cells.			
	B lymphocyte	macrophage	platelet	T lymphocyte		
ΜΑΤ	CHING STRUCTURES					
Write	Write the correct answer in the middle column.					
	Definition		Correct Answer	Possible Answers		
6.26.	filter harmful substances from	n lymph		complement		
6.27.	lymphoid tissue hanging fro	m the		intact skin		
	lower portion of the cecum					
6.28.	marks foreign invaders and	attracts		lymph nodes		
	phagocytes					
6.29.	stores extra erythrocytes			spleen		

WHICH WORD?

6.30. wraps the body in a physical barrier

Select the correct answer and write it on the line provided.

6.31.	. The direct the antigen-antibody response by signaling between the cells of the		
	immune system.		
	Lymphokines	macrophages	
6.32.	A	_ drug is a medication that kills or damages cells.	
	corticosteroid	cytotoxic	
6.33.	The	are specialized white blood cells that produce	
	antibodies coded to destroy specific antigens.		
	complement cells	plasma cells	

6.34.	The antibody therap	by known as		_ is used to treat multiple	
	sclerosis, hepatitis (	C, and some cancers.			
	monoclonal antib	odies synthetic interfer	on		
6.35.	Infectious mononue	cleosis is caused by a			
	spirochete	virus			
Spel	LING COUNTS				
Find	the misspelled word	in each sentence. Then write t	nat word, spelled correctly, on the lin	e provided.	
6.36.	A sarkoma is a mal	ignant tumor that arises from c	onnective tissue.		
6.37.		-	aryngeal tonsils, are located in the		
	nasopharynx				
6.38.	Lymphangiscintigra	phy is a diagnostic test that is j	performed to detect damage or malfor	rmations of the lymphatic	
	vessels.				
6.39.	. Antiobiotics are commonly used to combat bacterial infections.				
6.40.	). Varizella is commonly known as chickenpox				
ABBREVIATION IDENTIFICATION					
In the space provided, write the words that each abbreviation stands for.					
6.41.	CIS				
6.42.	DCIS				
6.43.	LE				
6.44.	MMR				
6.45.	Rick				
TERM	SELECTION				
Selec	t the correct answer	and write it on the line provide	d.		
6.46.	A/An		is not life-threatening a	nd not recurring.	
	benign tumor	carcinoma in situ	invasive neoplasm	malignant tumor	

6.47. An opportunistic infection commonly associated with HIV is \_\_\_\_\_

	Hodgkin's disease	Kaposi's sarcoma	myasthenia gravis	tinea pedis
6.48.	Malaria is caused by a		that is transferred to humans	by the bite of an infected
	mosquito.			
	parasite	rickettsiae	spirochete	virus
6.49.	Bacilli, which are rod-shaped	spore-forming bacteria	a, cause	
	Lyme disease	measles	rubella	tetanus
6.50.	Swelling of the parotid glands	s is a symptom of		
	measles	mumps	shingles	rubella
SENT	TENCE COMPLETION			
Write	the correct term on the line p	provided.		
6.51.	A severe systemic reaction to	a foreign substance ca	using serious symptoms that o	develop very quickly is
	known as	·		
6.52.	In	, radioactive materia	als are implanted into the tissu	les to be treated.
6.53.	When testing for HIV, a/an			test produces more accurate
	results than the ELISA test.			
6.54.	54. A/An is a benign tumor formed by an abnormal collection of lymphatic vessels.			
6.55.	After primary cancer treatmen	ts have been completed	l,	_ therapy is used to decrease the
	chances that the cancer will re	ecur.		
WORD SURGERY				
Divide each term into its component word parts. Write these word parts, in sequence, on the lines provided. When				
necessary, use a slash (/) to indicate a combining vowel. (You may not need all of the lines provided.)				
6.56. An <b>antineoplastic</b> is a medication that blocks the development, growth, or proliferation of malignant cells.				

6.57. Metastasis is the term describing the new site that results from the spreading of a cancer process.

6.58. Osteosarcoma is a malignant tumor usually involving the upper shaft of long bones, the pelvis, or knee.

6.59. Cytomegalovirus is a member of the herpesvirus family that cause a variety of diseases.

6.60. Antiangiogenesis is a form of cancer treatment that cuts off the blood supply to the tumor.

#### TRUE/FALSE

If the statement is true, write **True** on the line. If the statement is false, write **False** on the line.

6.61. \_\_\_\_\_\_ Inflammatory breast cancer is the most aggressive, and least familiar, form of breast cancer.

6.62. \_\_\_\_\_ Lymph carries nutrients and oxygen to the cells.

- 6.63. \_\_\_\_\_ A myosarcoma is a benign tumor derived from muscle tissue.
- 6.64. \_\_\_\_\_ Reed-Sternberg cells are present in Hodgkin's lymphoma.
- 6.65. \_\_\_\_\_\_ Septic shock is caused by a viral infection.

#### **CLINICAL CONDITIONS**

Write the correct answer on the line provided.

- 6.66. Dr. Wei diagnosed her patient as having an enlarged spleen due to damage caused by his injuries. The medical term for this condition is \_\_\_\_\_\_\_.
- 6.67. At the beginning of the treatment of Juanita's breast cancer, a/an \_\_\_\_\_-node biopsy was performed.
- 6.68. Mr. Grossman described his serious illness as being caused by a "superbug infection." His doctor describes these bacteria as being \_\_\_\_\_\_\_.
- 6.69. Dorothy Peterson was diagnosed with breast cancer. She and her doctor agreed upon treating this surgically with a/an \_\_\_\_\_\_\_. This is a procedure in which the tumor and a margin of healthy tissue are removed.
- 6.70. Every day since his kidney transplant, Mr. Lanning must take a/an \_\_\_\_\_\_ to prevent rejection of the donor organ.

- 6.71. Rosita Sanchez is 2 months pregnant, and she and her doctor are worried because her rash was diagnosed as \_\_\_\_\_\_\_\_. They are concerned because this condition can produce defects in Rosita's developing child.
- 6.72. Tarana Inglis took \_\_\_\_\_\_\_ to relieve the symptoms of her allergies.
- 6.73. The \_\_\_\_\_\_\_ virus is carried by birds and transmitted to humans

through the bites of mosquito or tick. If untreated, the inflammation can spread to the spinal cord and brain.

- 6.74. John Fogelman was diagnosed with having a/an \_\_\_\_\_\_. This is a malignant tumor that arises from connective tissues, including hard tissues, soft tissues, and liquid tissues.
- 6.75. Jane Doe is infected with HIV. One of her medications is acyclovir, which is a/an \_\_\_\_\_\_ drug.

#### WHICH IS THE CORRECT MEDICAL TERM?

Select the correct answer and write it on the line provided.

6.76.	6, also known as <i>B lymphocytes</i> , are specialized lymphocytes that produce and			
secrete antibodies. Each lymphocyte makes a specific antibody that is capable of destroying a specifi				
	B cells	complement	immunoglobulins	T cells
6.77.		is an autoimmune disorder.		
	Graves' disease	mumps	rubella s	econdary lymphedema
6.78.	The	lymph nodes are located in the groin.		
	axillary	cervical	inguinal	subcutaneous
6.79.	A/An	is any one of a large gr	oup of carcinomas derived fro	om glandular tissue.
	adenocarcinoma	lymphoma	myosarcoma	туота
6.80.	A/An	drug is used either as a	n immunosuppressant or as a	an antineoplastic.
	corticosteroid	cytotoxic	immunoglobulin	monoclonal

#### CHALLENGE WORD BUILDING

These terms are *not* found in this chapter; however, they are made up of the following familiar word parts. If you need help in creating the term, refer to your medical dictionary.

adenoid/o	-ectomy
lymphaden/o	-itis
lymphang/o	-ology
immun/o	-oma
splen/o	-rrhaphy
tonsill/o	
thym/o	

6.81. The study of the immune system is known as
6.82. Surgical removal of the spleen is a/an
6.83. Inflammation of the thymus is known as
6.84. Inflammation of the lymph vessels is known as
6.85. The term meaning to suture the spleen is
6.86. The surgical removal of the adenoids is a/an
6.87. The surgical removal of a lymph node is a/an
6.88. A tumor originating in the thymus is known as
6.89. Inflammation of the tonsils is known as
6.90. Inflammation of the spleen is known as

#### LABELING EXERCISES

Identify the numbered items on the accompanying figures.



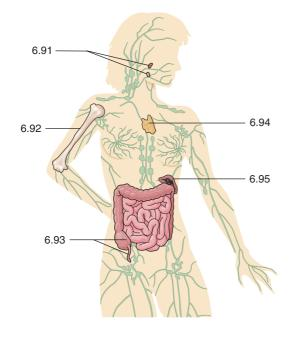

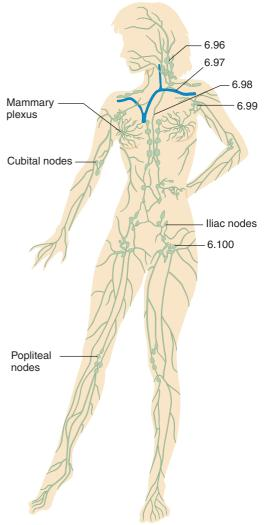

#### THE HUMAN TOUCH: CRITICAL THINKING EXERCISE

The following story and questions are designed to stimulate critical thinking through class discussion or as a brief essay response. There are no right or wrong answers to these questions.

Hernani Fermin, a 35-year-old married father, was diagnosed HIV positive 2 years ago. He is a sales representative for a nationally recognized pharmaceutical company, and his hectic travel schedule was beginning to take a toll on his health. A few weeks ago, his doctor suggested he rethink his career goals. "You know, stress and this disease don't mix," Dr. Wettstein reminded him. "Why don't you look for something closer to home?"

That evening over lasagna, his wife Emily suggested teaching. Hernani had enjoyed sharing the challenging concepts of math and science with seventh graders during the 6 years he had taught in a rural school upstate. It was only the financial demands of Kim and Kili's birth 7 years ago that had tempted him into the better paying field of pharmaceuticals.

Hernani sent out resumes for the next 5 weeks. Finally, one was well received by South Hills Middle School. They had an opening in their math department, plus a need for someone to coach afterschool athletics, and they wanted to meet with him. He hadn't interviewed since the twins were born. He thought about the questions normally asked—would there be some questions about his health? Being HIV positive shouldn't have any bearing on his ability to teach, but parents might be concerned about having him coach. And it might disqualify him for the school's health insurance policy. Hernani believed in honesty, but what would happen if he revealed his HIV status?

#### **Suggested Discussion Topics**

- **1.** Do you think Hernani should reveal his HIV status to South Hills Middle School? If so, why? If not, why not?
- **2.** Do you think South Hills Middle School would hire Hernani for a coaching job if they knew he was HIV positive? Why or why not? Would the possibility of a team or coaching injury, and the bloodborne transmission of HIV, affect their decision?
- **3.** If South Hills Middle School decided that Hernani was not suitable for a coaching job, would they consider him for a different teaching position?
- **4.** How would you feel if your child were in a class Hernani was teaching or on one of the teams he was coaching? Why?

CHAPTER

## The Respiratory System

#### Overview of Structures, Combining Forms, and Functions of the Respiratory System

MAJOR STRUCTURES	Related Combining Forms	PRIMARY FUNCTIONS
Nose	nas/o	Exchanges air during inhaling and exhaling; warms, moisturizes, and filters inhaled air.
Sinuses	sinus/o	Produce mucus for the nasal cavities, make bones of the skull lighter, aid in sound production.
Pharynx	pharyng/o	Transports air back and forth between the nose and the trachea.
Larynx	laryng/o	Makes speech possible.
Epiglottis	epiglott/o	Closes off the trachea during swallowing.
Trachea	trache/o	Transports air back and forth between the pharynx and the bronchi.
Bronchi	bronch/o, bronchi/o	Transports air from the trachea into the lungs.
Alveoli	alveol/o	Air sacs that exchange gases with the pulmonary capillary blood.
Lungs	pneum/o, pneumon/o, pulmon/o	Bring oxygen into the body and remove carbon dioxide and some water waste from the body.

## **W**OCABULARY RELATED TO THE RESPIRATORY SYSTEM

This list contains essential word parts and medical terms for this chapter. These terms are pronounced on the student StudyWARE<sup>TM</sup> CD-ROM and Audio CDs that are available for use with this text. These and the other important **primary terms** are shown in boldface throughout the chapter. *Secondary terms*, which appear in *orange* italics, clarify the meaning of primary terms.

out the chapter. Secondary terms, which appear in	🔲 emphysema (em-fih-SEE-mah)
orange italics, clarify the meaning of primary terms.	🔲 empyema (em-pye-EE-mah)
	endotracheal intubation (en-doh-TRAY-kee-al
Word Parts	in-too-BAY-shun)
□ bronch/o, bronchi/o	epistaxis (ep-ih-STACK-sis)
□ cyan/o	hemoptysis (hee-MOP-tih-sis)
□ laryng/o	hemothorax (hee-moh-THOH-racks)
$\Box$ ox/i, ox/o, ox/y	hypercapnia (high-per-KAP-nee-ah)
□ pharyng/o	hyperpnea (high-perp-NEE-ah)
phon/o	hypopnea (high-poh-NEE-ah)
□ pleur/o	hypoxemia (high-pock-SEE-mee-ah)
□ preu/o	hypoxia (high-POCK-see-ah)
pneum/o, pneumon/o, pneu-	laryngectomy (lar-in-JECK-toh-mee)
□ pileum/o, pileumon/o, pileu-	laryngitis (lar-in-JIGH-tis)
somn/o	🔲 laryngoplegia (lar-ing-goh-PLEE-jee-ah)
□ spir/o	laryngoscopy (lar-ing-GOS-koh-pee)
□ tachy-	<b>mediastinum</b> (mee-dee-as-TYE-num)
☐ thorac/o, -thorax	<b>nebulizer</b> ( <b>NEB-</b> you-lye-zer)
Trache/o	otolaryngologist (oh-toh-lar-in-GOL-oh-jist)
	<b>pertussis</b> (per- <b>TUS</b> -is)
Medical Terms	<b>pharyngitis</b> (fah-rin- <b>JIGH</b> -tis)
	pharyngoplasty (fah-RING-goh-plas-tee)
anoxia (ah-NOCK-see-ah)	pleurectomy (ploor-ECK-toh-mee)
anthracosis (an-thrah-KOH-sis)	□ pleurisy (PLOOR-ih-see)
antitussive (an-tih-TUSS-iv)	pleurodynia (ploor-oh-DIN-ee-ah)
<b>aphonia</b> (ah- <b>FOH</b> -nee-ah)	<b>pneumoconiosis</b> (new-moh-koh-nee-OH-sis)
apnea (AP-nee-ah)	<b>pneumonectomy</b> ( <b>new</b> -moh- <b>NECK</b> -toh-mee)
asbestosis (ass-beh-STOH-sis)	<b>pneumothorax</b> (new-moh-THOR-racks)
asphyxia (ass-FICK-see-ah)	<b>polysomnography</b> ( <b>pol</b> -ee-som- <b>NOG</b> -rah-fee)
asphyxiation (ass-fick-see-AY-shun)	pulmonologist (pull-mah-NOL-oh-jist)
aspiration pneumonia (ass-pih-RAY-shun)	<b>pulse oximeter</b> (ock- <b>SIM</b> -eh-ter)
asthma (AZ-mah)	<b>pyothorax</b> ( <b>pye</b> -oh- <b>THOH</b> -racks)
atelectasis (at-ee-LEK-tah-sis)	sinusitis (sigh-nuh-SIGH-tis)
<b>bradypnea</b> (brad-ihp-NEE-ah)	☐ tachypnea (tack-ihp-NEE-ah)
<b>bronchodilator</b> (brong-koh-dye-LAY-tor)	thoracentesis (thoh-rah-sen-TEE-sis)
<b>bronchorrhea</b> (brong-koh-REE-ah)	thoracostomy (thoh-rah-KOS-toh-mee)
<b>bronchoscopy</b> (brong- <b>KOS</b> -koh-pee)	tracheostomy (tray-kee-OS-toh-mee)
<b>bronchospasm</b> (brong-koh-spazm)	tracheotomy (tray-kee-OT-oh-mee)

□ croup (KROOP)

**cystic fibrosis (SIS**-tick figh-**BROH**-sis)

**diphtheria** (dif-**THEE**-ree-ah)

**dyspnea** (**DISP**-nee-ah)

dysphonia (dis-FOH-nee-ah)

**tuberculosis** (too-ber-kew-LOH-sis)

□ Cheyne-Stokes respiration (CHAYN-STOHKS)

#### BJECTIVES

On completion of this chapter, you should be able to:

- 1. Identify and describe the major structures and functions of the respiratory system.
- 2. Recognize, define, spell, and pronounce terms related to the pathology and the

diagnostic and treatment procedures of the respiratory system.

## FUNCTIONS OF THE RESPIRATORY SYSTEM

The functions of the respiratory system are to

- Bring oxygen from the inhaled air into the blood for delivery to the body cells.
- Expel waste products (carbon dioxide and some water waste) returned to the lungs by the blood.
- Produce the airflow through the larynx that makes speech possible.

## STRUCTURES OF THE RESPIRATORY SYSTEM

The **respiratory system** brings oxygen into the body for transportation to the cells. It also removes carbon dioxide and some water waste from the body. For descriptive purposes, the respiratory system is divided into upper and lower respiratory tracts (Figures 7.1 and 7.2).

The upper respiratory tract consists of the nose, mouth, pharynx, epiglottis, larynx, and trachea.

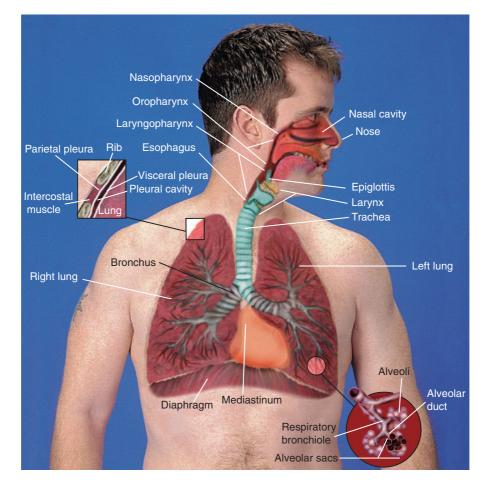

FIGURE 7.1 Structures of the respiratory system.

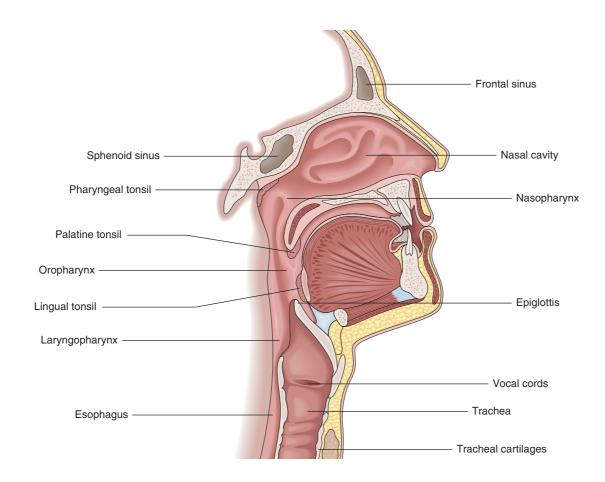

#### FIGURE 7.2 Structures of the upper respiratory tract.

The lower respiratory tract consists of the bronchial tree and lungs. These structures are located within, and protected by, the thoracic cavity which is also known as the *rib cage*.

#### The Nose

Air enters the body through the **nose** and passes through the *nasal cavity*, which is the interior portion of the nose.

- The nasal septum (NAY-zal SEP-tum) is a wall of cartilage that divides the nose into two equal sections. A *septum* is a wall that separates two chambers.
- Cilia (SIL-ee-ah), the thin hairs located just inside the nostrils, filter incoming air to remove debris.
- Mucous membranes (MYOU-kus) are the specialized tissues that line the respiratory, digestive, reproductive, and urinary systems.
- Mucus (MYOU-kus), which is secreted by the mucous membranes, protects and lubricates these tissues. In the nose mucus helps to moisten, warm, and filter the air as

it enters. Notice the different spellings; however, they have the same pronunciation. Mucous is the name of the tissue; mucus is the secretion that flows from the tissue.

The olfactory receptors (ol-FACK-toh-ree) are nerve endings that act as the receptors for the sense of smell. They are also important to the sense of taste. These receptors are located in the mucous membrane in the upper part of the nasal cavity.

#### The Tonsils

The **tonsils** form a protective circle of lymphatic tissue around the entrance to the respiratory system and are discussed in Chapter 6.

#### **The Paranasal Sinuses**

The **paranasal sinuses**, which are air-filled cavities lined with mucous membrane, are located in the bones of the skull. These sinuses are connected to the nasal cavity via short ducts (**para**- means near, **nas** means nose, and **-al** means pertaining to).

The functions of these sinuses are (1) to make the bones of the skull lighter, (2) to help produce sound by giving resonance to the voice, and (3) to produce mucus to provide lubrication for the tissues of the nasal cavity. The four paired sinuses are located on either side of the nose and are named for the bones in which they are located.

- The frontal sinuses are located in the frontal bone just above the eyebrows. An infection here can cause severe pain in this area.
- The sphenoid sinuses, which are located in the sphenoid bone, are close to the optic nerves and an infection here can damage vision.
- The maxillary sinuses, which are the largest of the paranasal sinuses, are located in the maxillary bones. An infection in these sinuses can cause pain in the posterior maxillary teeth.
- The ethmoid sinuses, which are located in the ethmoid bones, are irregularly shaped air cells that are separated from the orbital (eye) cavity by only a thin layer of bone.

#### **The Pharynx**

The **pharynx** (**FAR**-inks), which is commonly known as the *throat*, receives the air after it passes through the nose. The pharynx is made up of three divisions (see Figure 7.2).

- The nasopharynx (nay-zoh-FAR-inks), which is the first division, is posterior to the nasal cavity and continues downward to behind the mouth (nas/o means nose, and -pharynx means throat). This portion of the pharynx is used only by the respiratory system for the transport of air and opens into the oropharynx.
- The oropharynx (oh-roh-FAR-inks), which is the second division, is the portion that is visible when looking into the mouth (or/o means mouth, and -pharynx means throat). The oropharynx is shared by the respiratory and digestive systems and transports air, food, and fluids downward to the laryngopharynx (see Figure 7.2).
- The laryngopharynx (lah-ring-goh-FAR-inks), which is the third division, is also shared by both the respiratory and digestive systems (laryng/o means larynx, and -pharynx means throat). Air, food, and fluids continue downward to the openings of the esophagus and trachea where air enters the trachea and food and fluids flow into the esophagus. See Protective Swallowing Mechanisms below.

#### The Larynx

The **larynx** (**LAR**-inks), also known as the *voice box*, is a triangular chamber located between the pharynx and the trachea (Figure 7.3).

- The larynx is protected and supported by a series of nine separate cartilages. The *thyroid cartilage* is the largest, and when enlarged, it is commonly known as the *Adam's apple*.
- The larynx contains the *vocal cords*. During breathing, the cords are separated to let air pass. During speech, they close together, and sound is produced as air is expelled from the lungs, causing the cords to vibrate against each other.

#### **Protective Swallowing Mechanisms**

The respiratory and digestive systems share part of the pharynx. During swallowing, there is the risk of a blocked airway or pneumonia caused by food or water going into the trachea and entering the lungs instead of traveling into the esophagus. Two protective mechanisms act automatically during swallowing to ensure that *only* air goes into the lungs.

- During swallowing, the soft palate, which is the muscular posterior portion of the roof of the mouth, moves up and backward to close off the nasopharynx. This movement prevents food or liquid from going up into the nose. Structures of the mouth are discussed further in Chapter 8.
- At the same time, the epiglottis (ep-ih-GLOT-is), which is a lid-like structure located at the base of the tongue, swings downward and closes off the laryngopharynx so that food does not enter the trachea and the lungs.

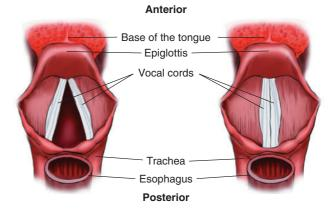

**FIGURE 7.3** View of the larynx and vocal cords from above. Shown on the left, the vocal cords are open during breathing. On the right, the vocal cords vibrate together during speech.

#### **The Trachea**

The **trachea** (**TRAY**-kee-ah), commonly known as the *windpipe*, is the tube located directly in front of the esophagus that extends from the neck to the chest. Its role is to transport air to, and from, the lungs (Figure 7.4).

The trachea is held open by a series of C-shaped cartilage rings. The wall between these rings is flexible, and this feature makes it possible for the trachea to adjust to different body positions.

#### The Bronchi

The **bronchi** (**BRONG**-kye) are formed where the trachea divides into two branches known as the *primary bronchi* (singular, *bronchus*). Because of the similarity of these branching structures to an inverted tree, this is referred to as the *bronchial tree* with one branch going into each lung.

 Within the lung, each primary bronchus divides and subdivides into increasingly smaller **bronchioles** (**BRONG**-kee-ohlz), which are the smallest branches of the bronchi.

#### The Alveoli

**Alveoli** (al-**VEE**-oh-lye), also known as *air sacs*, are the very small grape-like clusters found at the end of each bronchiole (singular, *alveolus*). Each lung contains millions of alveoli that are filled with air from the bronchioles (Figures 7.1 and 7.4).

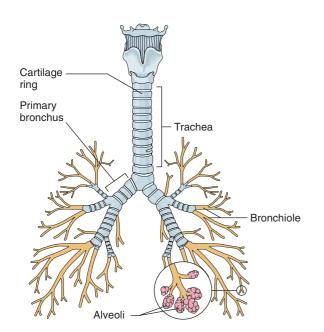

FIGURE 7.4 The trachea, bronchial tree, and alveoli.

- A network of microscopic pulmonary capillaries surrounds the thin, elastic walls of the alveoli.
- During respiration, the exchange of oxygen and carbon dioxide between the alveolar air and the pulmonary capillary blood occurs through the walls of the alveoli.

#### The Lungs

The **lungs**, which are the organs of respiration, are divided into lobes (Figure 7.5). A *lobe* is a subdivision or part of an organ.

- The right lung has three lobes: the superior, middle, and inferior.
- The left lung has only two lobes: the superior and inferior. It is slightly smaller than the right lung because of the space taken up by the heart.

The lungs produce a detergent-like substance, known as a *surfactant*, which reduces the surface tension of the lungs. This allows air to flow over the lungs and be absorbed more easily.

#### The Mediastinum

The **mediastinum** (**mee**-dee-as-**TYE**-num) is the cavity located between the lungs. This cavity contains connective tissue and organs, including the heart and its veins and arteries, the esophagus, trachea, bronchi, the thymus gland, and lymph nodes (see Figure 7.1).

#### **The Pleura**

The **pleura** (**PLOOR**-ah) is a thin, moist, and slippery membrane that covers the outer surface of the lungs and lines the inner surface of the rib cage (Figure 7.6).

- The parietal pleura (pah-RYE-eh-tal) is the outer layer of the pleura that lines the walls of the thoracic cavity, covers the diaphragm, and forms the sac containing each lung. *Parietal* means relating to the walls of a cavity.
- The visceral pleura (VIS-er-al) is the inner layer of pleura that surrounds each lung. *Visceral* means relating to the internal organs.
- The pleural cavity, also known as the pleural space, is the airtight area between the layers of the pleural membranes. This space contains a thin layer of fluid that allows the membranes to slide easily during breathing.

#### The Diaphragm

The **diaphragm** (**DYE**-ah-fram) is the muscle that separates the thoracic cavity from the abdomen. It is the

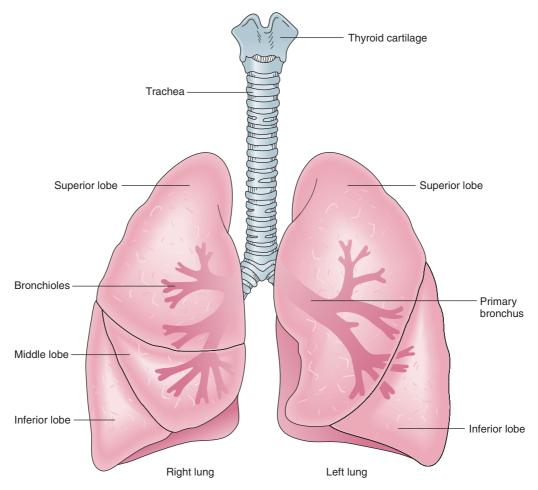

FIGURE 7.5 External view of the lungs. Note the three lobes of the right lung and the two lobes of the left lung.

contraction and relaxation of this muscle that makes breathing possible. The **phrenic nerves** (**FREN**-ick) stimulate the diaphragm and cause it to contract (Figure 7.7).

#### RESPIRATION

**Respiration** is the exchange of oxygen and carbon dioxide that is essential to life. A single respiration consists of one inhalation and one exhalation (Figure 7.8).

#### Inhalation and Exhalation

**Inhalation** (**in**-hah-**LAY**-shun) is the act of taking in air as the diaphragm contracts and pulls downward (Figure 7.8 left). This action causes the thoracic cavity to expand. This produces a vacuum within the thoracic cavity that draws air into the lungs.

**Exhalation** (ecks-hah-LAY-shun) is the act of breathing out. As the diaphragm relaxes, it moves upward, causing the thoracic cavity to become narrower. This action forces air out of the lungs (Figure 7.8 right).

#### **External Respiration**

**External respiration** is the act of bringing air into and out of the lungs and exchanging gases from this air (Figure 7.9).

- As air is *inhaled* into the alveoli, oxygen immediately passes into the surrounding capillaries and is carried by the erythrocytes (red blood cells) to all body cells.
- At the same time, the waste product carbon dioxide that has passed into the bloodstream is transported into the airspaces of the lungs to be *exhaled*.

#### Internal Respiration

**Internal respiration** is the exchange of gases within the cells of the body organs, cells, and tissues (see Figure 7.9).

- In this process, oxygen passes from the bloodstream into the cells.
- The cells give off the waste product carbon dioxide, and this passes into the bloodstream.
- The bloodstream transports the carbon dioxide to the lungs where it is expelled during exhalation.

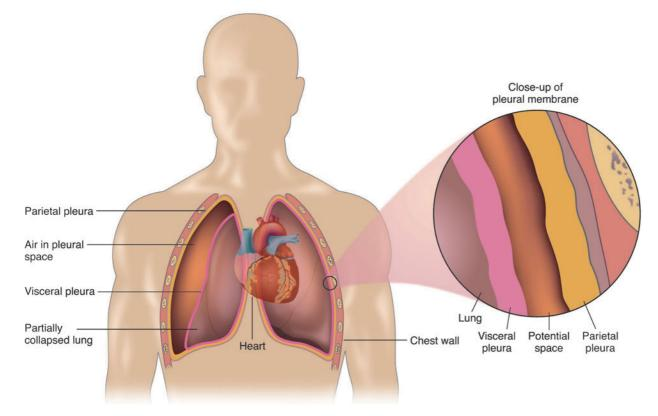

FIGURE 7.6 The pleura allows the lungs to move smoothly within the chest.

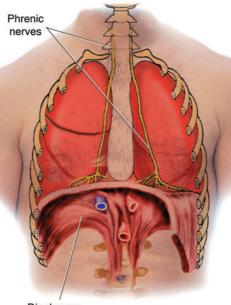

Diaphragm

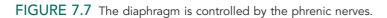

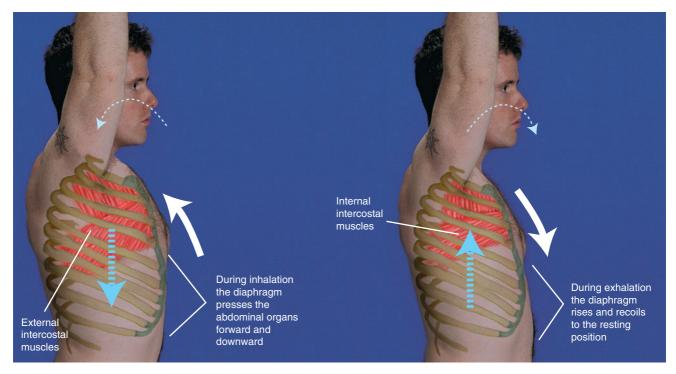

FIGURE 7.8 Movements of the diaphragm and thoracic cavity produce inhalation (left) and exhalation (right).

#### MEDICAL SPECIALTIES RELATED TO THE RESPIRATORY SYSTEM

- An otolaryngologist (oh-toh-lar-in-GOL-oh-jist), also known as an ENT, is a physician with specialized training in the diagnosis and treatment of diseases and disorders of the ears, nose, throat, and related structures of the head and neck (ot/o means ear, laryng/o means larynx, and -ologist means specialist).
- A pulmonologist (pull-mah-NOL-oh-jist) is a physician who specializes in diagnosing and treating diseases and disorders of the lungs and associated tissues (pulmon means lung, and -ologist means specialist).

## PATHOLOGY OF THE RESPIRATORY SYSTEM

## Chronic Obstructive Pulmonary Diseases

**Chronic obstructive pulmonary disease**, also known as *COPD*, is a lung disease in which it is hard to breathe. In this condition, damage to the bronchi partially obstructs them, making it difficult to get air in and out. Most people with COPD, who are usually smokers or former smokers, also have both chronic bronchitis and emphysema.

#### **Chronic Bronchitis**

In **chronic bronchitis** (brong-**KYE**-tis), the airways have become inflamed and thickened, and there is an increase in the number and size of mucus-producing cells (**bronch** means bronchus, and **-itis** means inflammation). This results in excessive mucus production, which in turn causes coughing and difficulty getting air in and out of the lungs.

#### Emphysema

**Emphysema** (em-fih-SEE-mah) is the progressive loss of lung function that is characterized by (1) a decrease in the total number of alveoli, (2) the enlargement of the remaining alveoli, and (3) the progressive destruction of the walls of the remaining alveoli.

As the alveoli are destroyed, breathing becomes increasingly rapid, shallow, and difficult. In an effort to compensate for the loss of capacity, the lungs expand, and the chest sometimes assumes an enlarged barrel shape (Figure 7.10).

#### Asthma

**Asthma** (AZ-mah) is a chronic allergic disorder characterized by episodes of severe breathing difficulty, coughing, and wheezing. These episodes are known as *asthmatic attacks*. *Wheezing* is a breathing sound caused by a partially obstructed airway. The frequency and severity of asthmatic attacks is influenced by a variety of factors

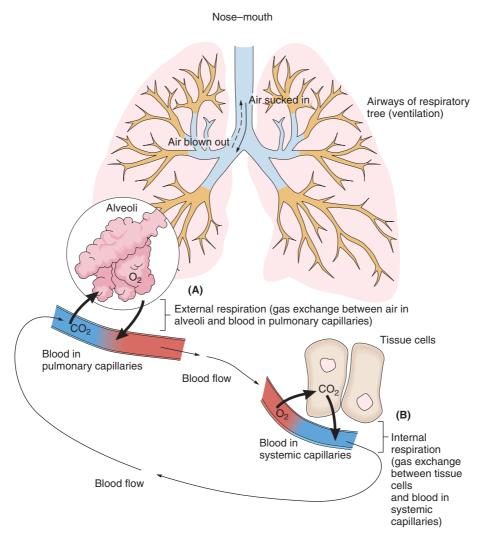

FIGURE 7.9 External and internal respiration compared. (A) External respiration occurs in the lungs. (B) Internal respiration occurs within the cells and tissues.

including allergens, environmental agents, exercise, or infection.

- Figure 7.11A shows the exterior of the airway before an attack. Figure 7.11B shows the factors within and surrounding the airway that cause breathing difficulty during an attack.
- Airway inflammation is the swelling and clogging of the airways with mucus. This usually occurs after the airway has been exposed to inhaled allergens.
- A bronchospasm (brong-koh-spazm) is a contraction of the smooth muscle in the walls of the bronchi and bronchioles that tighten and squeeze the airway shut (bronch/o means bronchi, and -spasm means involuntary contraction).
- Exercise-induced bronchospasms (EIB) are the narrowing of the airways that develops after 5–15 minutes

of physical exertion. This also can be due to cold weather or allergies.

#### **Asthma Treatment**

Most asthmatics take two kinds of medicines. *Controller medicines*, such as inhaled corticosteroids, are taken daily to prevent attacks. These medications help to control inflammation and to stop the airways from reacting to the factors that trigger the asthma.

*Quick-relief*, or *rescue medicines*, are taken at the first sign of an attack to dilate the airways and make breathing easier. These medications are known as bronchodilators and are discussed later in this chapter under medications.

#### **Upper Respiratory Diseases**

Upper respiratory infections and *acute nasopharyn-gitis* are among the terms used to describe the

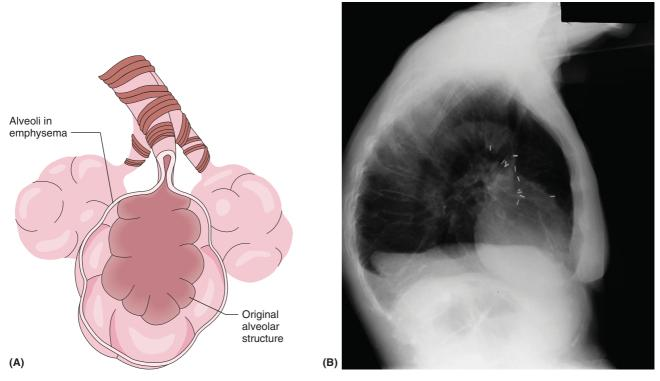

FIGURE 7.10 Emphysema. (A) Changes in the alveoli as the disease progresses. (B) Lateral x-ray showing lung enlargement and abnormal barrel chest in emphysema.

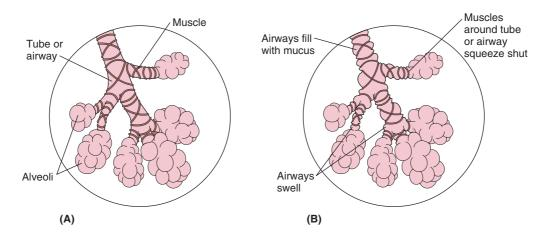

FIGURE 7.11 Changes in the airways during an asthma episode. (A) Before the episode, the muscles are relaxed and the airways are open. (B) During the episode, the muscles tighten and the airways fill with mucus.

*common cold*. An upper respiratory infection can be caused by any one of 200 different viruses.

- Allergic rhinitis (rye-NIGH-tis), commonly referred to as an *allergy*, is an allergic reaction to airborne allergens that causes an increased flow of mucus (rhin means nose, and -itis means inflammation). Allergies are discussed in Chapter 6.
- Croup (KROOP) is an acute respiratory syndrome in children and infants characterized by obstruction of the larynx, hoarseness, and a barking cough.
- Diphtheria (dif-THEE-ree-ah), now largely prevented through immunization, is an acute bacterial infection of the throat and upper respiratory tract. The diphtheria bacteria produce toxins that can damage the heart muscle and peripheral nerves.

- Epistaxis (ep-ih-STACK-sis), also known as a *nose-bleed*, is bleeding from the nose that is usually caused by an injury, excessive use of blood thinners, or bleeding disorders.
- Influenza (in-flew-EN-zah), also known as the *flu*, is an acute, highly contagious viral respiratory infection that is spread by respiratory droplets and occurs most commonly in epidemics during the colder months. There are many strains of the influenza virus. Some strains can be prevented by annual immunization.
- Pertussis (per-TUS-is), also known as *whooping cough*, is a contagious bacterial infection of the upper respiratory tract that is characterized by recurrent bouts of a paroxysmal cough, followed by breathlessness, and a noisy inspiration. *Paroxysmal* means sudden or spasm-like.
- Rhinorrhea (rye-noh-REE-ah), also known as a *runny* nose, is the watery flow of mucus from the nose (rhin/o means nose, and -rrhea means abnormal discharge).
- Sinusitis (sigh-nuh-SIGH-tis) is an inflammation of the sinuses (sinus means sinus, and -itis means inflammation).

#### **Pharynx and Larynx**

- Pharyngitis (fah-rin-JIGH-tis), also known as a *sore throat*, is an inflammation of the pharynx (pharyng means pharynx, and -itis means inflammation).
- Laryngoplegia (lar-ing-goh-PLEE-jee-ah) is paralysis of the larynx (laryng/o means larynx, and -plegia means paralysis).
- A laryngospasm (lah-RING-goh-spazm) is the sudden spasmodic closure of the larynx (laryng/o means larynx, and -spasm means a sudden involuntary contraction).

#### **Voice Disorders**

- Aphonia (ah-FOH-nee-ah) is the loss of the ability of the larynx to produce normal speech sounds (a- means without, phon means voice or sound, and -ia means abnormal condition).
- Dysphonia (dis-FOH-nee-ah) is any change in vocal quality, including hoarseness, weakness, or the cracking of a boy's voice during puberty (dys- means bad, phon means voice or sound, and -ia means abnormal condition).
- Laryngitis (lar-in-JIGH-tis) is an inflammation of the larynx (laryng means larynx, and -itis means inflam-

mation). This term is also commonly used to describe voice loss that is caused by this inflammation.

#### **Trachea and Bronchi**

- Tracheorrhagia (tray-kee-oh-RAY-jee-ah) is bleeding from the mucous membranes of the trachea (trache/o means trachea, and -rrhagia means bleeding).
- Bronchorrhea (brong-koh-REE-ah) is an excessive discharge of mucus from the bronchi (bronch/o means bronchus, and -rrhea means abnormal flow).

#### **Pleural Cavity**

- Pleurisy (PLOOR-ih-see), also known as *pleuritis*, is an inflammation of the pleura that produces sharp chest pain with each breath. Pleurisy can be caused by influenza or by damage to the lung beneath the pleura (pleur means pleura, and -isy is a noun ending).
- Pleurodynia (ploor-oh-DIN-ee-ah) is pain in the pleura that occurs in relation to breathing movements (pleur/o means pleura, and -dynia means pain).
- A pneumothorax (new-moh-THOR-racks) is the accumulation of air in the pleural space causing a pressure imbalance that prevents the lung from fully expanding or can cause it to collapse (pneum/o means lung or air, and -thorax means chest). This can have an external cause such as a stab wound through the chest wall. It can be caused internally by a rupture in the pleura that allows air to leak into the pleural space (Figure 7.12).

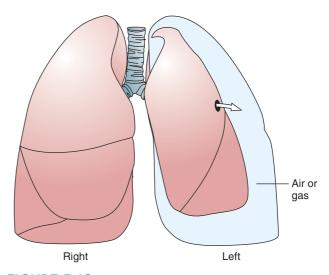

**FIGURE 7.12** Pneumothorax is an accumulation of air or gas in the pleural space that causes the lung to collapse. In the left lung, a perforation in the pleura allowed air to escape into the pleural space.

- Pleural effusion (eh-FEW-zhun) is the abnormal accumulation of fluid in the pleural space. This produces a feeling of breathlessness because it prevents the lung from fully expanding. *Effusion* is the escape of fluid from blood or lymphatic vessels into the tissues or into a body cavity (Figure 7.13).
- Hemothorax (hee-moh-THOH-racks) is a collection of blood in the pleural cavity (hem/o means blood, and -thorax means chest). This condition often results from chest trauma, such as a stab wound, or it can be caused by disease or surgery.
- Hemoptysis (hee-MOP-tih-sis) is coughing up of blood or bloodstained sputum derived from the lungs or bronchial tubes as the result of a pulmonary or bronchial hemorrhage (hem/o means blood, and -ptysis means spitting).
- Pyothorax (pye-oh-THOH-racks) is the presence of pus in the pleural cavity between the layers of the pleural membrane (py/o means pus, and -thorax means chest). This condition is also known as *empyema of the pleural cavity*. An **empyema** (em-pye-EE-mah) is a collection of pus within a body cavity.

#### Lungs

Acute respiratory distress syndrome (ARDS) is not a specific disease. Instead, it is a form of the sudden onset of severe lung dysfunction affecting both lungs, making breathing extremely difficult. This syndrome is caused by trauma (injury), sepsis (systemic infection), diffuse (wide spread) pneumonia, or shock.

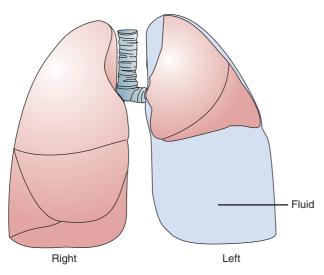

FIGURE 7.13 In pleural effusion, fluid in the pleural cavity prevents the lung from fully expanding.

- Atelectasis (at-ee-LEK-tah-sis) is the collapse of part or all of a lung by blockage of the air passages or by very shallow breathing (atel means incomplete, and -ectasis means stretching or enlargement).
- A collapsed lung is unable to expand to receive air due to a pneumothorax or atelectasis.
- Pulmonary edema (eh-DEE-mah) is an accumulation of fluid in lung tissues. *Edema* means swelling.
- Pneumorrhagia (new-moh-RAY-jee-ah) is bleeding from the lungs (pneum/o means lungs, and -rrhagia means bleeding).

#### **Tuberculosis**

**Tuberculosis** (too-**ber**-kew-**LOH**-sis) (TB), which is an infectious disease caused by *Mycobacterium tuberculosis,* usually attacks the lungs; however, it can also affect other parts of the body.

- TB occurs most commonly in individuals whose immune systems are weakened by another condition. A healthy individual can carry TB without showing symptoms of the disease.
- Multidrug-resistant tuberculosis is a dangerous form of tuberculosis because the germs have become resistant to the effect of the primary TB drugs.

## Pneumonia Named for the Affected Lung Tissue

**Pneumonia** (new-**MOH**-nee-ah) is a serious infection or inflammation of the lungs in which the smallest bronchioles and alveoli fill with pus and other liquid (**pneumon** means lung, and **-ia** means abnormal condition). There are two types of pneumonia named for the parts of the lungs affected (Figure 7.14). These are:

- Bronchopneumonia (brong-koh-new-MOH-nee-ah) is a localized form of pneumonia that often affects the bronchioles and surrounding alveoli (bronch/o means bronchial tubes, pneumon means lung, and -ia means abnormal condition).
- Lobar pneumonia affects larger areas of the lungs, often including one or more sections, or lobes, of a lung.
   *Double pneumonia* is lobar pneumonia involving both lungs, and is usually a form of bacterial pneumonia.

#### Pneumonia Named for the Causative Agent

As many as 30 causes of pneumonia have been identified; however, the most common causative agents are inhaled substances, bacteria, fungi, and viruses.

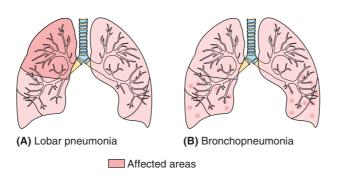

FIGURE 7.14 Types of pneumonia are usually named for the causative agent or for the area of the lung that is involved. (A) Lobar pneumonia affects larger areas of the lungs. (B) Bronchopneumonia affects the bronchioles and surrounding alveoli.

- Aspiration pneumonia (ass-pih-RAY-shun) can occur when a foreign substance, such as vomit, is inhaled into the lungs. As used here, *aspiration* means inhaling or drawing a foreign substance into the upper respiratory tract.
- Bacterial pneumonia, which is often caused by *Streptococcus pneumoniae*, is the only form of pneumonia that can be prevented through vaccination.
- Mycoplasma pneumonia (my-koh-PLAZ-mah new-MOH-nee-ah) is a milder but longer lasting form of the disease caused by the bacteria *Mycoplasma pneumo-niae*. It is sometimes referred to as *walking pneumonia* because often the patient is not bedridden.
- Pneumocystis carinii pneumonia (new-moh-SIS-tis kah-RYE-nee-eye new-MOH-nee-ah) is an opportunis-tic infection caused by the fungus *Pneumocystis carinii*. Opportunistic infections are discussed in Chapter 6.
- Viral pneumonia, which is caused by several different types of viruses, accounts for approximately half of all pneumonias.

#### Interstitial Lung Diseases

**Interstitial lung diseases (in-**ter-**STISH**-al) are a group of almost 200 diseases that cause inflammation and scarring of the alveoli and their supporting structures. *Interstitial* means pertaining to between, but not within, the parts of a tissue. These lung conditions lead to a reduction of oxygen being transferred to the blood.

- Interstitial fibrosis is another name for the inflammation and thickening of the walls of the alveoli. *Fibrosis* is a condition in which normal tissue is replaced by fibrotic (hardened) tissue.
- Many connective tissue diseases such as rheumatoid arthritis, scleroderma, and lupus can cause interstitial lung disease. These conditions are also caused by environmental and occupational toxins that are inhaled.

## Environmental and Occupational Lung Diseases

- Pneumoconiosis (new-moh-koh-nee-OH-sis) is fibrosis of the lung tissues caused by dust in the lungs that usually develops after prolonged environmental or occupational contact (pneum/o means lung, coni means dust, and -osis means abnormal condition or disease).
- Anthracosis (an-thrah-KOH-sis), also known as *coal miner's pneumoconiosis* or *black lung disease*, is caused by coal dust in the lungs (anthrac means coal dust, and -osis means abnormal condition or disease).
- Asbestosis (ass-beh-STOH-sis) is caused by asbestos particles in the lungs and usually occurs after working with asbestos (asbest means asbestos, and -osis means abnormal condition or disease).
- Byssinosis (biss-ih-NOH-sis), also known as brown lung disease, is caused by inhaling cotton dust into the lungs and usually occurs after working in a textile factory (byssin means cotton dust, and -osis means abnormal condition or disease).
- Silicosis (sill-ih-KOH-sis) is caused by inhaling silica dust in the lungs and usually occurs after working in occupations including foundry work, quarrying, ceramics, glass work, and sandblasting (silic means glass, and -osis means abnormal condition or disease).

#### **Pulmonary Fibrosis**

**Pulmonary fibrosis** (figh-**BROH**-sis) is the formation of scar tissue in the lung, resulting in decreased lung capacity and increased difficulty in breathing. This condition can be caused by autoimmune disorders, infections, dust, gases, toxins, and some drugs.

#### Cystic Fibrosis

**Cystic fibrosis (SIS**-tick figh-**BROH**-sis) is a genetic disorder in which the lungs and pancreas are clogged

with large quantities of abnormally thick mucus. Treatment for cystic fibrosis includes:

- Digestive enzymes are administered to aid the digestive system.
- Antibiotics are administered to control lung infections.
- Postural drainage is performed with the patient positioned at various angles to allow gravity to help drain secretions from the lungs.
- Chest percussion is also performed to remove excess mucus from the lungs. Percussion is described in Chapter 15.

#### Lung Cancer

**Lung cancer**, which is the leading cause of cancer death in the United States, is a condition in which cancer cells form in the tissues of the lung. Important risk factors for lung cancer are tobacco smoking and inhaling second-hand smoke (Figure 7.15).

The two tests most commonly used to diagnose lung cancer are chest x-rays and sputum cytology. *Sputum cytology* is a procedure in which a sample of mucus is coughed up from the lungs and then examined under a microscope to detect cancer cells.

#### **Breathing Disorders**

The general term *breathing disorders* describes abnormal changes in the rate or depth of breathing. Specific terms describe in greater detail the changes that are occurring (Figure 7.16).

 Eupnea (youp-NEE-ah) is easy or normal breathing (eu- means good, and -pnea means breathing). This is the baseline for judging some breathing disorders (Figure 7.16A). Eupnea is the opposite of *apnea*.

- Apnea (AP-nee-ah) is the absence of spontaneous respiration (a- means without and -pnea means breathing) (Figure 7.16D). Apnea is the opposite of *eupnea*.
- Sleep apnea syndromes are a group of potentially fatal disorders in which breathing repeatedly stops during sleep for long-enough periods to cause a measurable decrease in blood oxygen levels. *Snoring*, which can be a symptom of sleep apnea, is noisy breathing caused by vibration of the soft palate during sleep.
- Bradypnea (brad-ihp-NEE-ah) is an abnormally slow rate of respiration usually of less than 10 breaths per minute (brady- means slow, and -pnea means breathing) (Figure 7.16C). Bradypnea is the opposite of *tachypnea*.
- Tachypnea (tack-ihp-NEE-ah) is an abnormally rapid rate of respiration usually of more than 20 breaths per minute (tachy- means rapid, and -pnea means breathing) (Figure 7.16B). Tachypnea is the opposite of *bradypnea*.
- Cheyne-Stokes respiration (CHAYN-STOHKS) is a pattern of alternating periods of hypopnea or apnea, followed by hyperpnea (Figure 7.16E).
- Dyspnea (DISP-nee-ah), also known as *shortness* of breath (SOB), is difficult or labored breathing (dysmeans painful, and -pnea means breathing). Shortness of breath is frequently one of the first symptoms of heart failure. It can also be caused by strenuous physical exertion or can be due to lung damage that produces dyspnea even at rest.

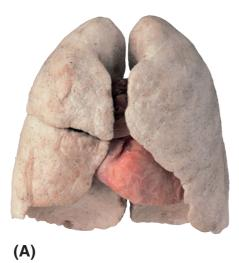

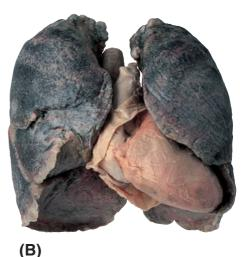

FIGURE 7.15 Photographs of actual lung and heart specimens. (A) Healthy lungs of a nonsmoker. (B) Damaged lungs from a smoker. (Copyright Gunther von Hagens, Institute for Plastination, Heidelburg, Germany.)

(A) Eupnea (normal)

(B) Tachypnea

(C) Bradypnea

(D) Apnea

(E) Cheyne-Stokes

antas antas antas antas

FIGURE 7.16 Respiratory patterns. (A) Eupnea is normal breathing. (B) Tachypnea is abnormally rapid breathing. (C) Bradypnea is abnormally slow breathing. (D) Apnea is the absence of breathing. (E) Cheyne-Stokes is an alternating series of abnormal patterns.

- Hyperpnea (high-perp-NEE-ah), which is commonly associated with exertion, is breathing that is deeper and more rapid than is normal at rest (hyper- means excessive, and -pnea means breathing). Hyperpnea is the opposite of hypopnea.
- Hypopnea (high-poh-NEE-ah) is shallow or slow respiration (hypo- means decreased, and -pnea means breathing). Hypopnea is the opposite of *hyperpnea*.
- Hyperventilation (high-per-ven-tih-LAY-shun) is an abnormally rapid rate of deep respiration that is usually associated with anxiety (hyper- means excessive, and -ventilation means breathing). This causes changes in the blood gas levels due to a decrease in carbon dioxide at the cellular level.

#### Lack of Oxygen

- Airway obstruction, commonly known as *choking*, occurs when food or a foreign object blocks the airway and prevents air from entering or leaving the lungs. This is a life-threatening emergency requiring immediate action by performing the *abdominal thrust maneuver*. This is also known as the *Heimlich maneuver*.
- Anoxia (ah-NOCK-see-ah) is the absence of oxygen from the body's gases, blood, or tissues (an- means without, ox means oxygen, and -ia means abnormal condition). If anoxia continues for more than 4–6 minutes, irreversible brain damage can occur.
- Asphyxia (ass-FICK-see-ah) is the condition that occurs when the body cannot get the air it needs to function. In this life-threatening condition, oxygen levels in the blood

drop quickly, carbon dioxide levels rise, and unless the patient's breathing is restored within a few minutes, death or serious brain damage follows.

- Asphyxiation (ass-fick-see-AY-shun), also known as suffocation, is any interruption of normal breathing resulting in asphyxia. Asphyxiation can be caused by an airway obstruction, drowning, smothering, choking, or inhaling gases such as carbon monoxide instead of air.
- Cyanosis (sigh-ah-NOH-sis) is a bluish discoloration of the skin caused by a lack of adequate oxygen (cyan means blue, and -osis means abnormal condition or disease).
- Hypercapnia (high-per-KAP-nee-ah) is the abnormal buildup of carbon dioxide in the blood (hyper- means excessive, capn means carbon dioxide, and -ia means abnormal condition).
- Hypoxemia (high-pock-SEE-mee-ah) is a condition of having below-normal oxygen level in the blood (hypmeans deficient, ox means oxygen, and -emia means blood). This condition is less severe than anoxia. Compare with hypoxia.
- Hypoxia (high-POCK-see-ah) is the condition of having below-normal oxygen levels in the body tissues and cells; however, it is less severe than anoxia (hyp- means deficient, ox means oxygen, and -ia means abnormal condition). Compare with *hypoxemia*.
- Altitude hypoxia, also known as altitude sickness, is a condition that can be brought on by the decreased oxygen in the air at higher altitudes, usually above 8,000 feet.

- Respiratory failure (RF), also known as *respiratory acidosis*, is a condition in which the level of oxygen in the blood becomes dangerously low or the level of carbon dioxide becomes dangerously high.
- Smoke inhalation is damage to the lungs in which particles from a fire coat the alveoli and prevent the normal exchange of gases.

#### Sudden Infant Death Syndrome

**Sudden infant death syndrome**, also known as *SIDS* or *crib death*, is the sudden and unexplainable death of an apparently healthy sleeping infant between the ages of 2 weeks and 1 year. This happens more often among babies who sleep on their stomach. For this reason, it is recommended that infants be put down to sleep on their back or side.

## DIAGNOSTIC PROCEDURES OF THE RESPIRATORY SYSTEM

- The *respiratory rate*, which is an important vital sign, is discussed in Chapter 15.
- Bronchoscopy (brong-KOS-koh-pee) is the visual examination of the bronchi using a bronchoscope (bronch/o means bronchus, and -scopy means direct visual examination). A *bronchoscope* is a flexible, fiber optic device that is passed through the nose and down the airways. It can also be used for operative procedures, such as tissue repair, or the removal of a foreign object.
- Chest imaging, also known as a *chest x-ray*, is a valuable tool for diagnosing pneumonia, lung tumors, pneumothorax, pleural effusion, tuberculosis, and emphysema (see Figure 7.10B).
- Laryngoscopy (lar-ing-GOS-koh-pee) is the visual examination of the larynx using a laryngoscope inserted through the mouth and placed into the pharynx to examine the larynx (laryng/o means larynx, and -scopy means a direct visual examination). *Mirror laryngoscopy* is a simpler version of this test in which the larynx is viewed by shining a light on an angled mirror held at the back of the soft palate.
- A peak flow meter is a handheld device often used to test those with asthma to measure how quickly the patient can expel air (Figure 7.17).
- Polysomnography (pol-ee-som-NOG-rah-fee), also known as a *sleep apnea study*, measures physiolog-



**FIGURE 7.17** A peak flow meter is often used to test those with asthma to measure how quickly the patient can expel air.

ical activity during sleep and is most often performed to detect nocturnal defects in breathing associated with sleep apnea (**poly**- means many, **somn/o** means sleep, and **-graphy** means the process of recording).

- Pulmonary function tests (PFT) are a group of tests that measure volume and flow of air by utilizing a spirometer. These tests are measured against a norm for the individual's age, height, and sex.
- A spirometer (spih-ROM-eh-ter) is a recording device that measures the amount of air inhaled or exhaled (volume) and the length of time required for each breath (spir/o means to breathe, and -meter means to measure).
- A pulse oximeter (ock-SIM-eh-ter) is an external monitor placed on the patient's finger or earlobe to measure the oxygen saturation level in the blood (ox/i means oxygen, and -meter means to measure). In a normal reading, 95%-100% of the blood is saturated by oxygen (Figure 7.18).
- Sputum (SPYOU-tum) is phlegm ejected through the mouth that can be examined for diagnostic purposes.
   Phlegm (FLEM) is thick mucus secreted by the tissues lining the respiratory passages.

#### **Tuberculosis Testing**

 Tuberculin skin testing is a screening test for tuberculosis in which the skin of the arm is injected with a harmless antigen extracted from TB bacteria. The

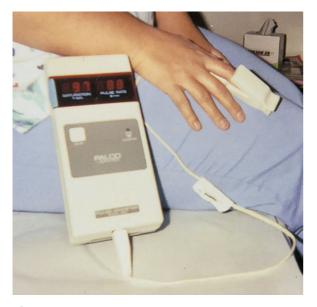

**FIGURE 7.18** A pulse oximeter is applied to a finger to provide continuous reassessment of the patient's levels of oxygenation.

*tuberculin tine test* is performed using an instrument with several small prongs called tines. A positive result indicates the possibility of exposure to the disease, and this response warrants further testing.

The Mantoux PPD skin test is considered a more accurate skin test for diagnosing tuberculosis. A very small amount of PPD tuberculin (a purified protein derivative) is injected just under the top layer of the skin on the forearm. The site is checked for a reaction 48–72 hours later.

## TREATMENT PROCEDURES OF THE RESPIRATORY SYSTEM

#### **Medications and Their Administration**

- An antitussive (an-tih-TUSS-iv), commonly known as cough medicine, is administered to prevent or relieve coughing (anti- means against, tuss means cough, and -ive means performs).
- A bronchodilator (brong-koh-dye-LAY-tor) is a medication that expands the opening of the passages into the lungs. At the first sign of an asthma attack, the patient uses a metered-dose inhaler to self-administer the bronchodilator.
- A metered-dose inhaler mixes a single dose of the medication with a puff of air and pushes it into the mouth via a chemical propellant (Figure 7.19).

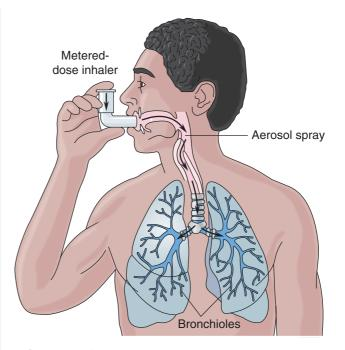

**FIGURE 7.19** The metered-dose inhaler delivers medication for inhalation directly into the airways.

A nebulizer (NEB-you-lye-zer), also known as an atomizer, pumps air or oxygen through a liquid medicine to turn it into a vapor, which is then inhaled by the patient via a face mask or mouth piece.

#### The Nose, Throat, and Larynx

- Endotracheal intubation (en-doh-TRAY-kee-al in-too-BAY-shun) is the passage of a tube through the nose or mouth into the trachea to establish or maintain an open airway (endo- means within, trache means trachea, and -al means pertaining to). *Intubation* is the insertion of a tube, usually for the passage of air or fluids.
- Functional endoscopic sinus surgery (FESS) is a procedure performed using an endoscope in which chronic sinusitis is treated by enlarging the opening between the nose and sinus.
- A laryngectomy (lar-in-JECK-toh-mee) is the surgical removal of the larynx (laryng means larynx, and -ectomy means surgical removal).
- A laryngoplasty (lah-RING-goh-plas-tee) is the surgical repair of the larynx (laryng means larynx, and -plasty means surgical repair).
- Pharyngoplasty (fah-RING-goh-plas-tee) is the surgical repair of the pharynx (pharyng/o means pharynx, and -plasty means surgical repair).

- A pharyngotomy (far-ing-GOT-oh-mee) is a surgical incision of the pharynx (pharyng means pharynx and -otomy means a surgical incision).
- Septoplasty (SEP-toh-plas-tee) is the surgical repair or alteration of parts of the nasal septum (sept/o means septum, and -plasty means surgical repair).

#### The Trachea

- Tracheoplasty (TRAY-kee-oh-plas-tee) is the surgical repair of the trachea (trache/o means trachea, and -plasty means surgical repair).
- A tracheostomy (tray-kee-OS-toh-mee) is the creation of a stoma into the trachea and inserting a tube to facilitate the passage of air or the removal of secretions (trache means trachea, and -ostomy means surgically creating an opening). Placement of this tube can be temporary or permanent. As used here, a *stoma* means a surgically created opening on a body surface (Figure 7.20).
- A tracheotomy (tray-kee-OT-oh-mee) is usually an emergency procedure in which an incision is made into the trachea to gain access to the airway below a blockage (trache means trachea, and -otomy means surgical incision).

#### The Lungs, Pleura, and Thorax

A lobectomy (loh-BECK-toh-mee) is the surgical removal of a lobe of the lung (lob means lobe, and -ectomy means surgical removal). This term is also used to describe the removal of a lobe of the liver, brain, or thyroid gland.

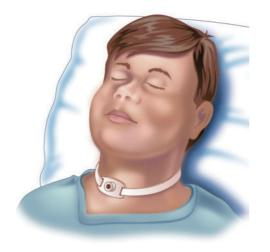

FIGURE 7.20 A tracheostomy tube creates an open airway for a patient who is unable to maintain his own airway.

- A pleurectomy (ploor-ECK-toh-mee) is the surgical removal of part of the pleura (pleur means pleura, and -ectomy means surgical removal).
- A pneumonectomy (new-moh-NECK-toh-mee) is the surgical removal of all or part of a lung (pneumon means lung, and -ectomy means surgical removal).
- Thoracentesis (thoh-rah-sen-TEE-sis) is the surgical puncture of the chest wall with a needle to obtain fluid from the pleural cavity (thor/a means chest, and -centesis means surgical puncture to remove fluid). This procedure is performed for diagnostic purposes or to drain excess fluid from severe pleural effusion.
- A thoracostomy (thoh-rah-KOS-toh-mee) is the surgical creation of an opening into the chest cavity (thorac means thorax or chest, and -ostomy means the surgical creation of an opening). This procedure is performed to establish drainage of empyema, which is pus in the pleural space.
- A thoracotomy (thoh-rah-KOT-toh-mee) is a surgical treatment of lung cancer by removing all or part of a lung (thorac means chest, and -otomy means surgical incision). This surgery involves cutting between the ribs on one side of the thorax and then removing the affected portion of the lung. A thoracotomy is also used for the visual examination of internal organs and the procurement of tissue specimens from the thorax.
- Video-assisted thoracic surgery (VATS) is the use of a video-assisted thoracoscope to view the inside of the chest cavity through very small incisions. A *thoracoscope* is a specialized endoscope used for treating the thorax. This procedure is used to obtain biopsy specimens to diagnose certain types of pneumonia, infections, or tumors of the chest wall. It is also used to treat repeatedly collapsing lungs.

#### **Respiratory Therapy**

- Diaphragmatic breathing, also known as *abdominal breathing*, is a relaxation technique used to relieve anxiety.
- A CPAP device (continuous positive airway pressure) is also known as a positive pressure ventilation device. This is treatment for sleep apnea that includes a mask, tubes, and a fan to create air pressure that pushes the tongue forward to maintain an open airway. Although this does not cure sleep apnea, it

does reduce snoring and prevents dangerous apnea disturbances.

- A respirator is an apparatus for administering artificial respiration in cases of respiratory failure. For example, when a spinal cord injury destroys the natural breathing mechanism, the patient can continue to breathe through the use of a respirator. The term *respirator* also refers to any device that controls the quality of the air a person inhales. For example, it can also be a disposable dust mask or a piece of scuba diving equipment.
- A ventilator is a mechanical device for artificial ventilation of the lungs that is used to replace or supplement the patient's natural breathing function (Figure 7.21). The ventilator forces air into the lungs; exhalation takes place passively as the lungs contract.

#### Supplemental Oxygen

**Supplemental oxygen** is administered when the patient is unable to maintain an adequate oxygen saturation level in the blood. This oxygen is administered by the following methods.

- A *nasal cannula* is a small tube that divides into two nasal prongs (Figure 7.22).
- A *rebreather mask* allows the exhaled breath to be partially reused, delivering up to 60% oxygen.
- A non-rebreather mask allows higher levels of oxygen to be added to the air taken in by the patient.

## ABBREVIATIONS RELATED TO THE RESPIRATORY SYSTEM

Table 7.1 presents an overview of the abbreviations related to the terms introduced in this chapter. Note: To avoid errors or confusion, always be cautious when using abbreviations.



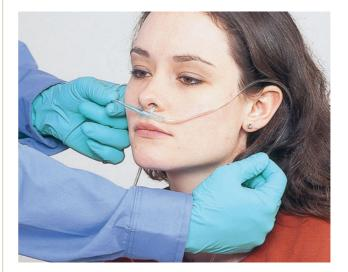

**FIGURE 7.22** One method of delivering supplemental oxygen is through a nasal cannula.

#### **TABLE 7.1**

ABBREVIATIONS RELATED TO THE RESPIRATORY SYSTEM

<b>bronchitis</b> = BR, Br	<b>BR, Br</b> = bronchitis
<b>bronchoscopy</b> = BRO, bronch	BRO, bronch = bronchoscopy
Cheyne-Stokes breathing = CSB	<b>CSB</b> = Cheyne-Stokes breathing
cystic fibrosis = CF	<b>CF</b> = cystic fibrosis
diphtheria = diph	<b>diph</b> = diphtheria
Pneumocystis carinii pneumonia = PCP	<b>PCP</b> = Pneumocystis carinii pneumonia
pneumothorax = Pno	<b>Pno</b> = pneumothorax
positive pressure ventilation = PPV	<b>PPV</b> = positive pressure ventilation
sleep apnea syndromes = SAS	<b>SAS</b> = sleep apnea syndromes
upper respiratory infection = URI	<b>URI</b> = upper respiratory infection



### LEARNING EXERCISES

#### MATCHING WORD PARTS 1

Write the correct answer in the middle column.

	Definition	Correct Answer	Possible Answers
7.1.	blue		cyan/o
7.2.	sleep		laryng/o
7.3.	to breathe		pharyng/o
7.4.	throat		somn/o
7.5.	voice box		spir/o

\_\_\_\_\_

#### MATCHING WORD PARTS 2

Write the correct answer in the middle column.

Definition	Correct Answer	Possible Answers
7.6. lung		bronch/o
7.7. oxygen		ox/o
7.8. multilayered membrane		phon/o
7.9. bronchus		pleur/o
7.10. voice or sound		pneum/o

#### MATCHING WORD PARTS 3

Write the correct answer in the middle column.

	Definition	Correct Answer	Possible Answers
7.11.	windpipe		-pnea
7.12.	rapid		pulmon/o

7.13.	lung			tachy-
7.14.	chest			-thorax
7.15.	breathing			trache/o
DEFI	NITIONS			
Selec	t the correct answer and write	it on the line provided.		
	The heart, aorta, esophagus, a	-		
7.10.				
	dorsal cavity	manubrium	mediastinum	pleura
7.17.	The		acts as a lid over the ent	rance to the esophagus.
	Adam's apple	epiglottis	larynx	thyroid cartilage
7.18.	The innermost layer of the pl	eura is known as the		·
	parietal pleura	pleural space	pleural cavity	visceral pleura
7.19.	The	sinuses are located just a	bove the eyes.	
	ethmoid	frontal	maxillary	sphenoid
7.20.	The smallest divisions of the	bronchial tree are the		
	alveoli	alveolus	bronchioles	bronchi
7.21.	7.21. During respiration, the exchange of gases takes place through the walls of the			
	alveoli	arteries	capillaries	veins
7.22.	The term meaning spitting bl	ood or blood-stained sputum	is	_ ·
	effusion	epistaxis	hemoptysis	hemothorax
7.23.	Black lung disease is the lay	term for	·	
	anthracosis	byssinosis	pneumoconiosis	silicosis
7.24.	The term	means an abnorma	lly rapid rate of respiration.	
	apnea	bradypnea	dyspnea	tachypnea
7.25.	The term meaning any voice	impairment is	·.	
	aphonia	dysphonia	laryngitis	laryngoplegia

#### MATCHING STRUCTURES

Write the correct answer in the middle column.

Definition	Correct Answer	Possible Answers
7.26. first division of the pharynx		laryngopharynx
7.27. second division of the pharynx		larynx
7.28. third division of the pharynx		nasopharynx
7.29. voice box		oropharynx
7.30. windpipe		trachea

#### WHICH WORD?

Select the correct answer and write it on the line provided.

7.31. The exchange of gases within the cells of the body is known

	as		
	external respiration	internal respiration	
7.32.	The term that describes the lu	ing disease caused by cotton dust is	
	byssinosis	silicosis	
7.33.	The form of pneumonia that can be prevented through vaccination		
	is	·	
	bacterial pneumonia	viral pneumonia	
7.34.	a. The term commonly known as shortness of breath is		
	dyspnea	eupnea	
7.35.	The emergency procedure to	gain access below a blocked airway is known as a	
	tracheostomy	tracheotomy	

#### SPELLING COUNTS

Find the misspelled word in each sentence. Then write the word, spelled correctly, on the line provided.

7.36. The thick mucus secreted by the tissues that line the respiratory passages is called flem.

7.37. The medical term meaning an accumulation of pus in the pleural cavity is emphyema.

7.38. The medical name for the disease commonly known as whooping cough is pertussosis.

7.39. The frenic nerve stimulates the diaphragm and causes it to contract.

7.40. An antitussiff is administered to prevent or relieve coughing.

#### **ABBREVIATION IDENTIFICATION**

In the space provided, write the words that each abbreviation stands for.

7.41.	ARDS	
7.42.	CF	
7.43.	FESS	
7.44.	SIDS	
7.45.	URI	

#### TERM SELECTION

Select the correct answer and write it on the line provided.

7.46.	. Inhaling a foreign substance into the upper respiratory tract can cause			pneumonia.	
	aspiration	inhalation	inspiration	respiration	
7.47.	7. The term meaning abnormally rapid deep breathing				
	dyspnea	hyperpnea	hypopnea	hyperventilation	
7.48.	8. The term meaning the surgical repair of the trachea is				
	pharyngoplasty	tracheoplasty	tracheostomy	tracheotomy	
7.49.	49. The diaphragm is relaxed during				
	exhalation	inhalation	internal respiration	singultus	

7.50. The chronic allergic disorder characterized by episodes of severe breathing difficulty, coughing, and wheezing is known as \_\_\_\_\_\_\_.

bronchospasm

laryngospasm

#### SENTENCE COMPLETION

allergic rhinitis

Write the correct term on the line provided.

7.51. The term meaning an absence of spontaneous respiration is \_\_\_\_\_\_.

7.52. The sudden spasmodic closure of the larynx is a/an \_\_\_\_\_\_.

asthma

7.53. The term meaning bleeding from the lungs is \_\_\_\_\_\_.

7.54. The term meaning pain in the pleura or in the side is \_\_\_\_\_\_.

7.55. A contraction of the smooth muscle in the walls of the bronchi and bronchioles that tighten and squeeze the airway

shut is known as a/an \_\_\_\_\_.

#### WORD SURGERY

Divide each term into its component word parts. Write these word parts, in sequence, on the lines provided. When

necessary use a slash (/) to indicate a combining vowel. (You may not need all of the lines provided.)

- 7.56. Bronchorrhea means an excessive discharge of mucus from the bronchi.
- 7.57. The **oropharynx** is visible when looking at the back of the mouth.
- 7.58. **Polysomnography** measures physiological activity during sleep and is most often performed to detect nocturnal defects in breathing associated with sleep apnea.

7.59. Pneumorrhagia is bleeding from the lungs.

7.60. Rhinorrhea, also known as a runny nose, is an excessive flow of mucus from the nose.

#### TRUE/FALSE

If the statement is true, write **True** on the line. If the statement is false, write **False** on the line.

- 7.61. \_\_\_\_\_\_ A pulse oximeter is a monitor placed in the ear to measure the oxygen saturation level in the blood.
- 7.62. \_\_\_\_\_ In atelectasis, the lung fails to expand because air cannot pass beyond the bronchioles that are blocked by secretions.
- 7.63. \_\_\_\_\_ Croup is an allergic reaction to airborne allergens.
- 7.64. \_\_\_\_\_\_ Hypoxemia is the condition of below-normal oxygenation of arterial blood.
- 7.65. \_\_\_\_\_ Emphysema is the progressive loss of lung function in which the chest sometimes assumes an enlarged barrel shape.

#### **CLINICAL CONDITIONS**

Write the correct answer on the line provided.

7.66. Baby Jamison was born with \_\_\_\_\_\_ (CF). This is a genetic

disorder in which the lungs are clogged with large quantities of abnormally thick mucus.

7.67. Dr. Lee surgically removed a portion of the pleura. This procedure is known as a/an \_\_\_\_\_

7.68. Wendy Barlow required the surgical repair of her larynx. This procedure is known as

a/an \_\_\_\_\_\_.

7.69. During his asthma attacks, Jamaal uses an inhaler containing a \_\_\_\_\_\_. This medication expands the opening of the passages into his lungs.

7.70. Each year, Mr. Partin receives a flu shot to prevent \_\_\_\_\_\_.

7.71. When hit during a fight, Marvin Roper's nose started to bleed. The medical term for this condition

is \_\_\_\_\_\_ .

- 7.72. The doctor's examination revealed that Juanita Martinez has an accumulation of blood in the pleural cavity. This diagnosis is recorded on her chart as a/an \_\_\_\_\_\_\_.
- 7.73. Duncan McClanahan had a/an \_\_\_\_\_\_ performed to correct damage to the septum of his nose.

#### **220** CHAPTER 7

- 7.74. Suzanne Holderman is suffering from an inflammation of the bronchial walls. The medical term for Suzanne's condition is \_\_\_\_\_\_\_\_\_.
- 7.75. Ted Coleman required the permanent placement of a breathing tube. The procedure for the placement of this tube is called a/an \_\_\_\_\_\_\_.

#### WHICH IS THE CORRECT MEDICAL TERM?

Select the correct answer and write it on the line provided.					
7.76.	An inflammation of the pleura that produces sharp chest pain with each breath is known				
	as				
	atelectasis	emphysema	pleurodynia	pleurisy	
7.77.	The substance ejected through	the mouth and used for diagno	stic purposes in respiratory	v disorders is known	
	as				
	phlegm	pleural effusion	saliva	sputum	
7.78.	The term meaning a bluish discoloration of the skin caused by a lack of adequate oxygen				
	is				
	asphyxia	cyanosis	epistaxis	hypoxia	
7.79.	. The medical term meaning paralysis of the vocal bands is				
	aphonia	dysphonia	laryngitis	laryngoplegia	
7.80.	The pattern of alternating per	he pattern of alternating periods of rapid breathing, slow breathing, and the absence of breathing is known			
	as				
	anoxia	Cheyne-Stokes respiration	eupnea	tachypnea	

#### CHALLENGE WORD BUILDING

These terms are *not* found in this chapter; however, they are made up of the following familiar word parts. If you need help in creating the term, refer to your medical dictionary.

	bronch/o	-itis			
	epiglott/o	-ologist			
	laryng/o	-plasty			
	pharyng/o	-plegia			
	pneumon/o	-rrhagia			
	trache/o	-rrhea			
		-scopy			
		-stenosis			
7.81. An abnormal discharge from the pharynx is known as					
7.82. Inflammation of the lungs is known as					
7.83. A specialist in the study of the larynx is a/an					
7.84.	7.84. Bleeding from the larynx is known as				
7.85.	7.85. Inflammation of both the pharynx and the larynx is known as				
7.86.	.86. Abnormal narrowing of the lumen of the trachea is known as				
7.87.	.87. The surgical repair of a bronchial defect is a/an				
7.88.	8. Inflammation of the epiglottis is known as				
7.89.	39. The inspection of both the trachea and bronchi through a bronchoscope is a/an				
7.90.	90. Paralysis of the walls of the bronchi is known as				

#### **222** CHAPTER 7

#### LABELING EXERCISES

Identify the parts of numbered items on accompanying figure



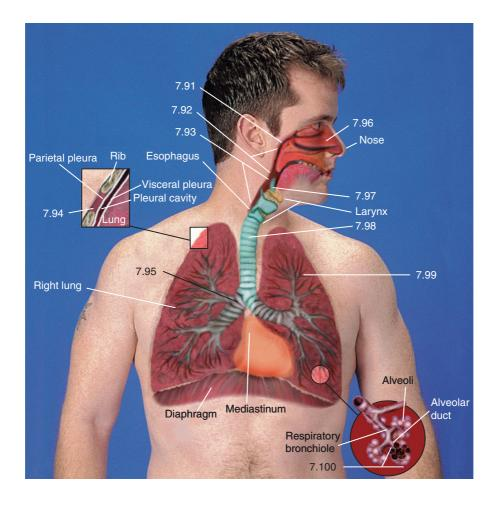

#### THE HUMAN TOUCH: CRITICAL THINKING EXERCISE

The following story and questions are designed to stimulate critical thinking through class discussion or as a brief essay response. There are no right or wrong answers to these questions.

Sylvia Gaylord works as a legal aide on the twelfth floor of a tall glass-and-steel monument to modern architectural technology. On clear days, the views are spectacular. From her cubicle, Sylvia's eye catches the edge of the beautiful blue and white skyscape as she reaches for her inhaler. This is the third attack since she returned from lunch 4 hours ago—her asthma is really bad today. But if she leaves work early again, her boss will write her up for it. Sylvia concentrates on breathing normally.

Her roommate, Kelly, is a respiratory therapist at the county hospital. Kelly says Sylvia's asthma attacks are probably triggered by the city's high level of air pollution. That can't be true. They both run in the park every morning before work, and Sylvia rarely needs to use her inhaler. The problems start when she gets to work. The wheezing and coughing were so bad today that by the time she got up the elevator and into her cubicle, she could hardly breathe.

Last night, the cable news ran a story on the unhealthy air found in some buildings. They called it "sick building syndrome" and reported that certain employees developed allergic reactions just by breathing the air. "Hmmm," she thought, "It seems like more and more people are getting sick in our office. John has had the flu twice. Sid's bronchitis turned into bronchopneumonia, and Nging complains of sinusitis. Could this building have an air quality problem?"

#### **Suggested Discussion Topics**

- 1. Discuss which environmental factors might cause an asthma attack.
- 2. Discuss what Sylvia might do to find out if her building has an air quality problem.
- 3. What factors did Sylvia and Kelly consider as possible triggers for Sylvia's frequent attack?
- **4.** If Sylvia's inhaler does not control her attack and her condition worsens, what steps should be taken promptly? Why?

CHAPTER

# The Digestive System

## Overview of Structures, Combining Forms, and Functions

#### OF THE DIGESTIVE SYSTEM

Major Structures	Related Combining Forms	PRIMARY FUNCTIONS
Mouth	or/o, stomat/o	Begins preparation of food for digestion.
Pharynx	pharyng/o	Transports food from the mouth to the esophagus.
Esophagus	esophag/o	Transports food from the pharynx to the stomach.
Stomach	gastr/o	Breaks down food and mixes it with digestive juices.
Small Intestine	enter/o	Completes digestion and absorption of most nutrients.
Large Intestine	col/o, colon/o	Absorbs excess water and prepares solid waste for elimination.
Rectum and Anus	an/o, proct/o, rect/o	Control the excretion of solid waste.
Liver	hepat/o	Secretes bile and enzymes to aid in the digestion of fats.
Gallbladder	cholecyst/o	Stores bile and releases it to the small intestine as needed.
Pancreas	pancreat/o	Secretes digestive juices and enzymes into small intestine as needed.

#### VOCABULARY RELATED TO THE DIGESTIVE SYSTEM

This list contains essential word parts and medical terms for this chapter. These terms are pronounced on the student StudyWARE<sup>TM</sup> CD-ROM and Audio CDs that are available for use with this text. These and the other important **primary terms** are shown in boldface throughout the chapter. *Secondary terms*, which appear in *orange* italics, clarify the meaning of primary terms.

#### **Word Parts**

- an/o
- chol/e
- cholecyst/o
- Col/o, colon/o
- -emesis
- enter/o
- esophag/o
- gastr/o
- hepat/o
- -lithiasis
- -pepsia
- -phagia
- proct/o
- rect/o
- sigmoid/o

#### **Medical Terms**

- 🗌 aerophagia (ay-er-oh-FAY-jee-ah)
- amebic dysentery (ah-MEE-bik DIS-en-ter-ee)
- **anastomosis** (ah-**nas**-toh-**MOH**-sis)
- □ anorexia nervosa (an-oh-RECK-see-ah ner-VOH-sah)
- antiemetic (an-tih-ee-MET-ick)
- □ aphthous ulcers (AF-thus UL-serz)
- ascites (ah-SIGH-teez)
- **bariatrics** (bayr-ee-AT-ricks)
- **borborygmus** (bor-boh-RIG-mus)
- **botulism** (**BOT**-you-lizm)
- □ bulimia nervosa (byou-LIM-ee-ah ner-VOH-sah)
- □ cachexia (kah-KEKS-eeh-ah)
- **cheilosis** (kee-LOH-sis)
- □ cholangiography (koh-LAN-jee-og-rah-fee)
- **cholangitis** (koh-lan-JIGH tis)
- Cholecystalgia (koh-lee-sis-TAL-jee-ah)
- □ cholecystectomy (koh-lee-sis-TECK-toh-mee)
- Cholecystitis (koh-lee-sis-TYE-tis)
- choledocholithotomy (koh-led-oh-koh-lih-THOToh-mee)

- **cholelithiasis** (koh-lee-lih-THIGH-ah-sis)
- **cholera** (KOL-er-ah)
- **cirrhosis** (sih-**ROH**-sis)
- **colonoscopy** (koh-lun-OSS-koh-pee)
- Crohn's disease
- diverticulitis (dye-ver-tick-you-LYE-tis)
- diverticulosis (dye-ver-tick-you-LOH-sis)
- dyspepsia (dis-PEP-see-ah)
- dysphagia (dis-FAY-jee-ah)
- emesis (EM-eh-sis)
- enteritis (en-ter-EYE-tis)
- eructation (eh-ruk-TAY-shun)
- esophageal varices (eh-sof-ah-JEE-al VAYRih-seez)
- esophagogastroduodenoscopy (eh-sof-ah-goh-gastroh-dew-oh-deh-NOS-koh-pee)
- **gastroduodenostomy** (gas-troh-dew-oh-deh-NOS-toh-mee)
- ☐ gastroesophageal reflux disease (gas-troh-eh-sofah-JEE-al REE flucks)
- **gastrostomy tube** (gas-**TROS**-toh-mee)
- hematemesis (hee-mah-TEM-eh-sis)
- Hemoccult test (HEE-moh-kult)
- hepatitis (hep-ah-TYE-tis)
- herpes labialis (HER-peez lay-bee-AL-iss)
- hiatal hernia (high-AY-tal HER-nee-ah)
- □ hyperemesis (high-per-EM-eh-sis)
- □ ileus (ILL-ee-us)
- inguinal hernia (ING-gwih-nal HERnee-ah)
- **jaundice** (JAWN-dis)
- melena (meh-LEE-nah)
- morbid obesity (MOR-bid oh-BEE-sih-tee)
- nasogastric intubation (nay-zoh-GAS-trick in-too-BAY-shun)
- **obesity (**oh-**BEE**-sih-tee)
- **periodontium** (**pehr**-ee-oh-**DON**shee-um)
- **peristalsis** (**pehr**-ih-**STAL**-sis)
- **proctopexy** (**PROCK**-toh-**peck**-see)
- regurgitation (ree-gur-jih-TAY-shun)
- salmonellosis (sal-moh-nel-LOH-sis)
- ☐ sigmoidoscopy (sig-moi-DOS-koh-pee)
- stomatorrhagia (stoh-mah-toh-RAY-jee-ah)
- **trismus** (**TRIZ**-mus)
- ulcerative colitis (UL-ser-ay-tiv koh-LYE-tis)
- **volvulus** (VOL-view-lus)
- xerostomia (zeer-oh-STOH-mee-ah)

### BJECTIVES

On completion of this chapter, you should be able to:

- 1. Identify and describe the major structures and functions of the digestive system.
- 2. Describe the processes of digestion, absorption, and metabolism.
- 3. Recognize, define, spell, and pronounce terms related to the pathology and the diagnostic and treatment procedures of the digestive system.

# STRUCTURES OF THE DIGESTIVE SYSTEM

The major structures of the digestive system include the oral cavity (mouth), pharynx (throat), esophagus, stomach, small intestine, large intestine, rectum, and anus.

The *accessory organs* of the digestive system aid with digestion, but are not part of the digestive system. These organs include the liver, gallbladder, and pancreas (Figure 8.1).

#### The Gastrointestinal Tract

The structures of the digestive system are also described as the **gastrointestinal tract** or *GI tract* (**gastr/o** means stomach, **intestin** means intestine, and **-al** means pertaining to).

- The *upper GI tract* consists of the mouth, esophagus, and stomach.
- The *lower GI tract* is made up of the small and large intestines (sometimes referred to as the *bowels*), plus the rectum, and anus.

#### The Oral Cavity

The major structures of the **oral cavity**, also known as the *mouth*, are the lips, hard and soft palates, salivary glands, tongue, teeth, and the periodontium (Figure 8.2).

#### The Lips

The **lips**, also known as *labia*, form the opening to the oral cavity (singular, *labium*). The term *labia* is also used to describe parts of the female genitalia (see Chapter 14).

During eating, the lips hold food in the mouth and aid the tongue and cheeks in guiding food between the teeth for chewing. The lips also have important roles in breathing, speaking, and the expression of emotions. The upper and lower *labial frenum* are narrow bands of tissue that attach the lips to the jaws (see Figure 8.2).

#### The Palate

The **palate** (**PAL**-at) forms the roof of the mouth (see Figure 8.2).

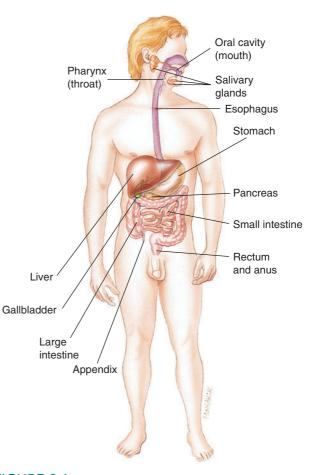

**FIGURE 8.1** Major structures and accessory organs of the digestive system.

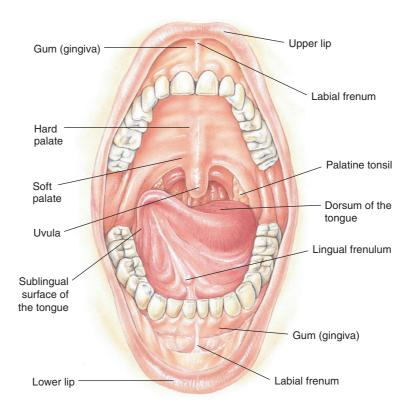

FIGURE 8.2 Structures of the tongue and oral cavity.

- The hard palate is the bony anterior portion of the palate that is covered with specialized mucous membrane. *Rugae* are irregular ridges or folds in this mucous membrane (singular, *ruga*).
- The soft palate is the flexible posterior portion of the palate. It has the important role of closing off the nasal passage during swallowing to prevent food and liquid from moving upward into the nasal cavity.
- The uvula (YOU-view-lah) hangs from the free edge of the soft palate. During swallowing, it moves upward with the soft palate. It also plays an important role in snoring and in the formation of some speech sounds.

#### The Tongue

The **tongue** is very strong, flexible, and muscular. It aids in speech and moves food during chewing and swallowing (see Figure 8.2).

The upper surface of the tongue is the *dorsum*. This surface has a tough protective covering and, in some areas, small bumps known as **papillae** (pah-**PILL**-ee) (singular, *papilla*). These papillae contain *taste buds*, which are the sensory receptors for the sense of taste.

- The *sublingual surface* of the tongue, and the tissues that lie under the tongue, are covered with delicate highly vascular tissues. *Sublingual* means under the tongue. *Highly vascular* means containing many blood vessels.
- It is the presence of this rich blood supply under the tongue that makes it suitable for administering certain medications by placing them sublingually where they are quickly absorbed into the bloodstream.
- The *lingual frenum* attaches the tongue to the floor of the mouth and limits its motion.

#### Soft Tissues of the Oral Cavity

- The periodontium (pehr-ee-oh-DON-shee-um) consists of the bone and soft tissues that surround and support the teeth (peri- means surrounding, odonti means the teeth, and -um is the noun ending).
- The gingiva (JIN-jih-vah), commonly known as the gums, is the specialized mucous membrane that surrounds the teeth, covers the bone of the dental arches, and lines the cheeks.

#### **The Dental Arches**

The boney structures of the oral cavity consist of the *maxillary* and *mandibular arches*. These structures, which are commonly referred to as the *upper and lower jaws*, firmly hold the teeth in position to facilitate chewing and speaking.

The **temporomandibular joint** (**tem**-poh-roh-man-**DIB**-you-lar), commonly known as the *TMJ*, is formed at the back of the mouth where the maxillary and mandibular arches come together. The maxillary arch, which is part of the skull, does not move. The mandibular arch, which is a separate bone, is the moveable component of this joint.

#### The Teeth

The term **dentition** (den-**TISH**-un) refers to the natural teeth arranged in the upper and lower jaws.

- The human dentition includes four types of teeth: incisors and canines (also known as cuspids) that are used for biting and tearing, plus premolars (also known as bicuspids) and molars that are used for chewing and grinding.
- The primary dentition, also known as the *deciduous dentition* or *baby teeth*, consists of 20 teeth that are normally lost during childhood and are replaced by the permanent teeth. These teeth include: 8 incisors, 4 canines, 8 molars, and no premolars.

- The permanent dentition consists of 32 teeth that are designed to last a lifetime. These teeth include:
   8 incisors, 4 canines, 8 premolars, and 12 molars.
- Edentulous (ee-DEN-too-lus) means without teeth. This term describes the situation after the natural permanent teeth have been lost.
- As used in dentistry, occlusion (ah-KLOO-zhun) describes any contact between the chewing surfaces of the upper and lower teeth.
- Malocclusion (mal-oh-KLOO-zhun) is any deviation from the normal positioning of the upper teeth against the lower teeth.

#### Structures and Tissues of the Teeth

The *crown* is the portion of a tooth that is visible in the mouth. It is covered with *enamel*, which is the hardest substance in the body (Figure 8.3).

- The *roots* of the tooth hold it securely in place within the dental arch. The roots are protected by *cementum*, which is strong, but not as hard as enamel.
- The *cervix* (neck) of the tooth is where the crown and root meet.
- Dentin makes up the bulk of the tooth structure and is protected on the outer surfaces by the enamel and cementum.

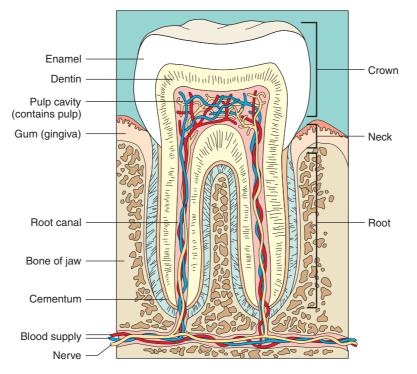

FIGURE 8.3 Structures and tissues of the tooth.

The *pulp* consists of a rich supply of blood vessels and nerves that provide nutrients and innervation to the tooth. In the crown, the pulp is located in the *pulp cavity*. In the roots, the pulp continues through the *root canals*.

#### Saliva and Salivary Glands

**Saliva** is a colorless liquid that moistens the mouth, begins the digestive process, and lubricates food during chewing and swallowing. The three pairs of **salivary glands** (**SAL**-ih-ver-ee) secrete saliva that is carried by ducts into the mouth (Figure 8.4).

- The *parotid glands* are located on the face in front of and slightly lower than each ear. The ducts for these glands are on the inside of the cheek near the upper molars.
- The *sublingual glands* and their ducts are located on the floor of the mouth under the tongue.
- The *submandibular glands* and their ducts are located on the floor of the mouth near the mandible.

#### **The Pharynx**

The **pharynx** (**FAR**-inks), which is the common passageway for both respiration and digestion, is discussed in Chapter 7.

The epiglottis (ep-ih-GLOT-is) is a lid-like structure that closes off the entrance to the trachea (windpipe) to prevent food and liquids from moving from the pharynx during swallowing. This is discussed further in Chapter 7.

#### The Esophagus

The **esophagus** (eh-**SOF**-ah-gus) is the muscular tube through which ingested food passes from the pharynx to the stomach (see Figure 8.1).

The lower esophageal sphincter, also known as the cardiac sphincter or the gastroesophageal sphincter, is a muscular ring controls the flow between the esophagus and stomach (see Figure 8.5). This sphincter normally opens to allow the flow of food into the stomach and closes to prevent the stomach contents from regurgitating into the esophagus. *Regurgitating* means to flow backward.

#### The Stomach

The **stomach** is a sac-like organ composed of the *fundus* (upper, rounded part), *body* (main portion), and *antrum* (lower part) (Figure 8.5).

- Rugae (ROO-gay) are the folds in the mucosa lining the stomach. Glands located within these folds produce gastric juices that aid in digestion and mucus to create a protective coating on the lining of the stomach.
- The **pylorus** (pye-**LOR**-us) is the narrow passage that connects the stomach with the small intestine.

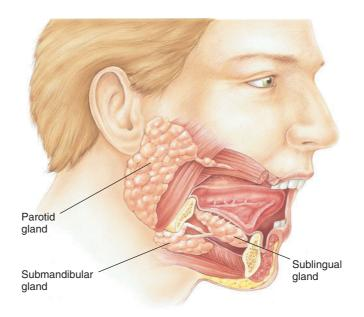

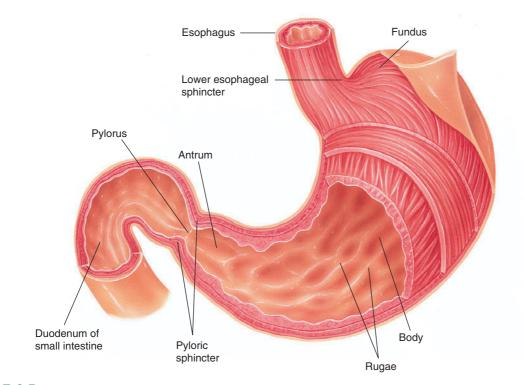

FIGURE 8.5 Structures of the stomach.

The pyloric sphincter (pye-LOR-ick) is the ring-like muscle that controls the flow from the stomach to the duodenum of the small intestine.

#### **The Small Intestine**

The **small intestine** extends from the pyloric sphincter to the first part of the large intestine. The small intestine is a coiled organ up to 20 feet in length (see Figure 8.1). The small intestine consists of three sections where food is digested and the nutrients are absorbed into the bloodstream.

- The duodenum (dew-oh-DEE-num) is the first portion of the small intestine. The duodenum extends from the pylorus to the jejunum.
- The jejunum (jeh-JOO-num) is the middle portion of the small intestine. The jejunum extends from the duodenum to the ileum.
- The ileum (ILL-ee-um), which is the last and longest portion of the small intestine, extends from the jejunum to the cecum of the large intestine.

#### The Large Intestine

The **large intestine** extends from the end of the small intestine to the anus. It is about twice as wide as the small intestine, but only one-fourth as long. It is here that the waste products of digestion are processed in

preparation for excretion through the anus. The major parts of the large intestine are the cecum, colon, rectum, and anus (Figure 8.6).

#### The Cecum

The **cecum** (**SEE**-kum) is a pouch that lies on the right side of the abdomen. It extends from the end of the ileum to the beginning of the colon.

- The ileocecal sphincter (ill-ee-oh-SEE-kull) is the ringlike muscle that controls the flow from the ileum of the small intestine into the cecum of the large intestine (see Figure 8.6).
- The vermiform appendix, commonly called the *appendix*, hangs from the lower portion of the cecum. The term *vermiform* refers to a worm-like shape. The appendix, which consists of lymphoid tissue, is discussed in Chapter 6.

#### The Colon

The **colon**, which is the longest portion of the large intestine, is subdivided into four parts (see Figure 8.6):

- The ascending colon travels upward from the cecum to the undersurface of the liver. Ascending means upward.
- The transverse colon passes horizontally from right to left toward the spleen. *Transverse* means across.

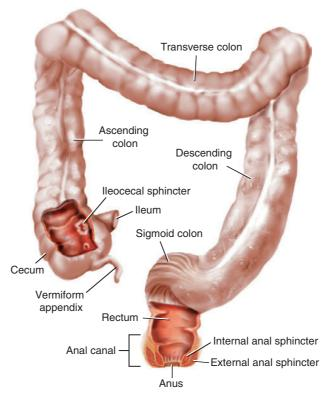

FIGURE 8.6 Structures of the large intestine.

- The descending colon travels down the left side of the abdominal cavity to the sigmoid colon. *Descending* means downward.
- The sigmoid colon (SIG-moid) is an S-shaped structure that continues from the descending colon above and joins with the rectum below. *Sigmoid* means curved like the letter *S*.

#### The Rectum and Anus

- The rectum, which is the widest division of the large intestine, makes up the last 4 inches of the large intestine and ends at the anus.
- The anus is the lower opening of the digestive tract. The flow of waste through the anus is controlled by the *internal anal sphincter* and the *external anal sphincter*.
- The term *anorectal* refers to the anus and rectum as a single unit (an/o means anus, rect means rectum, and -al means pertaining to).

#### **Accessory Digestive Organs**

The accessory organs of the digestive system are so named because they play a key role in the digestive process, but are not part of the gastrointestinal tract (Figure 8.7).

#### The Liver

The **liver** is a large organ located in the right upper quadrant of the abdomen (see Figures 8.7 and 8.8). It has several important functions related to removing toxins from the blood and turning food into the fuel and nutrients the body needs. The term *hepatic* means pertaining to the liver (**hepat** means liver, and **-ic** means pertaining to).

- The liver removes excess *glucose*, commonly known as blood sugar from the bloodstream and stores it as *glycogen*, which is a form of starch. When the blood sugar level is low, the liver converts glycogen back into glucose and releases it for use by the body.
- The liver also destroys old erythrocytes (red blood cells), removes toxins from the blood, and manufactures some blood proteins. Bilirubin (bill-ih-ROO-bin), which is the pigment produced from the destruction of hemoglobin, is released by the liver in bile.
- Bile, which aids in the digestion of fats, is a digestive juice secreted by the liver. Bile travels from the liver to the gallbladder, where it is concentrated and stored.

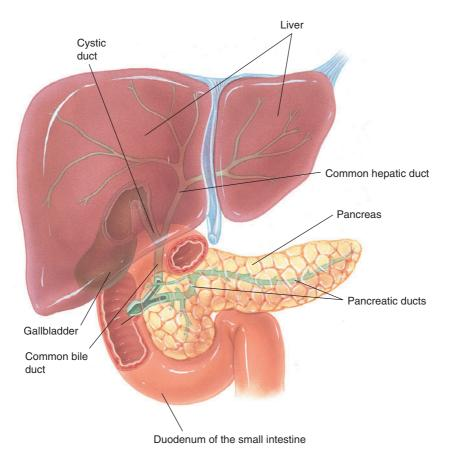

FIGURE 8.7 Accessory digestive organs: the liver, gallbladder, and pancreas.

#### The Biliary Tree

The **biliary tree** (**BILL**-ee-air-ee) provides the channels through which bile is transported from the liver to the small intestine. *Biliary* means pertaining to bile.

- Small ducts in the liver join together like branches to form the biliary tree. The trunk, which is just outside the liver, is known as the *common hepatic duct*.
- The bile travels from the liver through the common hepatic duct to the gallbladder where it enters and exits through the narrow *cystic duct*.
- The cystic duct leaving the gallbladder rejoins the common hepatic duct to form the *common bile duct*. The common bile duct joins the *pancreatic duct*, and together they enter the duodenum of the small intestine.

#### The Gallbladder

The **gallbladder** is a pear-shaped organ about the size of an egg located under the liver. It stores and concentrates the bile for later use (see Figures 8.7 and 8.8).

- The term cholecystic means pertaining to the gallbladder (cholecyst means gallbladder, and -ic means pertaining to).
- When bile is needed, the gallbladder contracts, forcing the bile out through the biliary tree.

#### **The Pancreas**

The **pancreas** (**PAN**-kree-as) is a soft, 6 inch long oblong gland that is located behind the stomach (see Figures 8.7 and 8.8). This gland has important roles in both the digestive and endocrine systems. The digestive functions are discussed here. The endocrine functions, plus the pathology and procedures related to the pancreas, are discussed in Chapter 13.

The pancreas produces and secretes *pancreatic juices* that aid in digestion and contain sodium bicarbonate to help neutralize stomach acids and digestive enzymes. *Pancreatic* means pertaining to the pancreas (pancreat means pancreas, and -tic means pertaining to.)

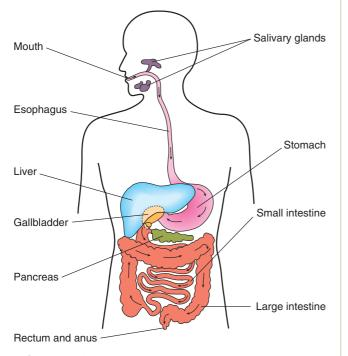

FIGURE 8.8 A schematic diagram showing the pathway of food through the digestive system.

The pancreatic juices leave the pancreas through the pancreatic duct that joins the common bile duct just before the entrance into the duodenum.

#### DIGESTION

**Digestion** is the process by which complex foods are broken down into nutrients in a form the body can use. The flow of food through the digestive system is shown in Figure 8.8.

- Digestive enzymes are responsible for the chemical changes that break foods down into simpler forms of nutrients for use by the body.
- A *nutrient* is a substance, usually from food, that is necessary for normal functioning of the body. The primary nutrients are *carbohydrates*, *fats*, and *proteins*. *Vitamins* and *minerals* are essential nutrients, which are required only in small amounts.

#### **Metabolism**

The term **metabolism** (meh-**TAB**-oh-lizm) includes all of the processes involved in the body's use of nutrients (**metabol** means change, and **-ism** means condition). It consists of two parts: anabolism and catabolism.

- Anabolism (an-NAB-oh-lizm) is the building up of body cells and substances from nutrients. Anabolism is the opposite of *catabolism*.
- Catabolism (kah-TAB-oh-lizm) is the breaking down of body cells or substances, releasing energy and carbon dioxide. Catabolism is the opposite of *anabolism*.

#### **Absorption**

**Absorption** (ab-**SORP**-shun) is the process by which completely digested nutrients are transported to the cells throughout the body.

- The mucosa that lines the small intestine is covered with finger-like projections called villi (VILL-eye) (singular, villus). Each villus contains blood vessels and lacteals.
- The blood vessels absorb nutrients directly from the digestive system into the bloodstream for delivery to the cells of the body.
- Fats and fat-soluble vitamins cannot be transported directly by the bloodstream. Instead the *lacteals*, which are specialized structures of the lymphatic system, absorb these nutrients and transport them via lymphatic vessels. As these nutrients are being transported, they are filtered by the lymph nodes in preparation for their delivery to the bloodstream. (Lacteals are discussed in Chapter 6.)

# The Role of the Mouth, Salivary Glands, and Esophagus

- Mastication (mass-tih-KAY-shun), also known as chewing, breaks food down into smaller pieces, mixes it with saliva, and prepares it to be swallowed.
- A **bolus** (**BOH**-lus) is a mass of food that has been chewed and is ready to be swallowed. The term bolus is also used in relation to the administration of medication and is discussed in Chapter 15.
- During swallowing, food travels from the mouth into the pharynx and on into the esophagus.
- In the esophagus, food moves downward through the action of gravity and peristalsis. Peristalsis (pehr-ih-STAL-sis) is a series of wave-like contractions of the smooth muscles in a single direction.

#### The Role of the Stomach

The *gastric juices* of the stomach contain hydrochloric acid and digestive enzymes to begin the digestive

process. Few nutrients enter the bloodstream through the walls of the stomach.

The churning action of the stomach works with the gastric juices by converting the food into chyme.
 Chyme (KYM) is the semifluid mass of partly digested food that passes out of the stomach, through the pyloric sphincter, and into the small intestine.

#### The Role of the Small Intestine

The conversion of food into usable nutrients is completed as the chyme is moved through the small intestine by peristaltic action.

- In the duodenum, chyme is mixed with pancreatic juice and bile. The bile breaks apart large fat globules so enzymes in the pancreatic juices can digest the fats. This action is called *emulsification* and must be completed before the nutrients can be absorbed into the body.
- The jejunum secretes large amounts of digestive enzymes and continues the process of digestion.
- The primary function of the ileum is the absorption of nutrients from the digested food.

#### The Role of the Large Intestine

The role of the entire large intestine is to receive the waste products of digestion and store them until they are eliminated from the body.

- Food waste enters the large intestine in liquid form. Excess water is reabsorbed into the body through the walls of the large intestine, helping to maintain the body's fluid balance, and the remaining waste forms into feces. Feces (FEE-seez), also known as *stools*, are solid body wastes expelled through the rectum and anus.
- Defecation (def-eh-KAY-shun), also known as a *bowel movement*, is the evacuation or emptying of the large intestine.
- The large intestine contains billions of bacteria, most of them harmless, which help break down organic waste material. This process produces gas. Borborygmus (bor-boh-RIG-mus) is the rumbling noise caused by the movement of gas in the intestine.
- Flatulence (FLAT-you-lens), also known as *flatus*, is the passage of gas out of the body through the rectum.

#### MEDICAL SPECIALTIES RELATED TO THE DIGESTIVE SYSTEM

- Bariatrics (bayr-ee-AT-ricks) is the branch of medicine concerned with the prevention and control of obesity and associated diseases.
- A dentist holds a Doctor of Dental Surgery (DDS) or Doctor of Medical Dentistry (DMD) degree and specializes in diagnosing and treating diseases and disorders of teeth and tissues of the oral cavity.
- A gastroenterologist (gas-troh-en-ter-OL-oh-jist) is a physician who specializes in diagnosing and treating diseases and disorders of the stomach and intestines (gastr/o means stomach, enter means small intestine, and -ologist means specialist).
- An internist is a physician who specializes in diagnosing and treating diseases and disorders of the internal organs and related body systems.
- An orthodontist (or-thoh-DON-tist) is a dental specialist who prevents or corrects malocclusion of the teeth and related facial structures (orth means straight or normal, odont means the teeth, and -ist means specialist).
- A periodontist (pehr-ee-oh-DON-tist) is a dental specialist who prevents or treats disorders of the tissues surrounding the teeth (peri- means surrounding, odont means the teeth, and -ist means specialist).
- A proctologist (prock-TOL-oh-jist) is a physician who specializes in disorders of the colon, rectum, and anus (proct means anus and rectum, and -ologist means specialist).

# PATHOLOGY OF THE DIGESTIVE SYSTEM

#### **Tissues of the Oral Cavity**

- Aphthous ulcers (AF-thus UL-serz), also known as *canker sores* or *mouth ulcers*, are grey-white pits with a red border in the soft tissues lining the mouth. Although the exact cause is unknown, the appearance of these very common sores is associated with stress, certain foods, or fever.
- Cheilosis (kee-LOH-sis), also known as *cheilitis*, is a disorder of the lips characterized by crack-like sores at the corners of the mouth (cheil means lips, and -osis means abnormal condition or disease).

- Herpes labialis (HER-peez lay-bee-AL-iss), also known as *cold sores* or *fever blisters*, are blister-like sores on the lips and adjacent facial tissue that are caused by the *oral herpes simplex virus type 1* (HSV-1). Most adults have been infected by this extremely common virus, and in some, it becomes re-activated periodically, causing cold sores.
- **Oral thrush** develops when the fungus *Candida albicans* grows out of control. The symptoms are creamy white lesions on the tongue or inner cheeks, and this condition occurs most often in infants, older adults with weakened immune systems, or individuals who have been taking antibiotics.
- Stomatomycosis (stoh-mah-toh-my-KOH-sis) is any disease of the mouth due to a fungus (stomat/o means mouth or oral cavity, myc means fungus, and -osis means abnormal condition or disease). See oral thrush.
- Stomatorrhagia (stoh-mah-toh-RAY-jee-ah) describes bleeding from any part of the mouth (stomat/o means mouth or oral cavity, and -rrhagia means bursting forth of blood).
- The term trismus (TRIZ-mus) describes any restriction to the opening of the mouth caused by trauma, surgery, or radiation associated with the treatment of oral cancer. This condition causes difficulty in speaking and affects the patient's nutrition due to impaired ability to chew and swallow.
- Xerostomia (zeer-oh-STOH-mee-ah), also known as *dry mouth*, is the lack of adequate saliva due to

diminished secretions by the salivary glands (**xer/o** means dry, **stom** means mouth, and **-ia** means pertaining to). This condition can be due to medications or radiation of the salivary glands, and can cause discomfort, difficulty in swallowing, changes in the taste of food, and dental decay.

#### **Cleft Lip and Cleft Palate**

- A cleft lip, also known as a *harelip*, is a birth defect in which there is a deep groove of the lip running upward to the nose as a result of the failure of this portion of the lip to close during prenatal development.
- A cleft palate is the failure of the palate to close during the early development of the fetus. This opening can involve the upper lip, hard palate, and/or soft palate. If not corrected, this opening between the nose and mouth makes it difficult for the child to eat and speak. Cleft lip and cleft palate can occur singly or together and usually can be corrected surgically (Figure 8.9).

#### **Dental Diseases**

Acute necrotizing ulcerative gingivitis (ANUG), also known as *trench mouth*, is caused by the abnormal growth of bacteria in the mouth. As this condition progresses, the inflammation, bleeding, deep ulceration, and the death of gum tissue become more severe. *Necrotizing* means causing ongoing tissue death.

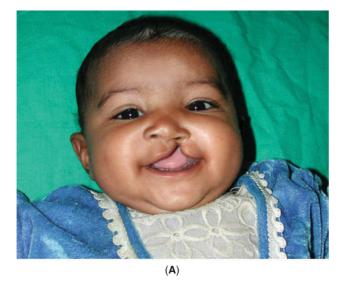

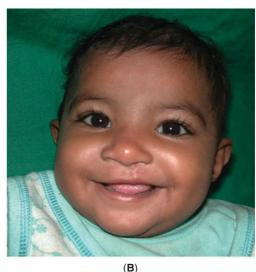

FIGURE 8.9 A child with a cleft palate before and after treatment. (A) Before treatment. (B) After treatment. (Photos courtesy of The Smile Train: www.smiletrain.org.)

- Bruxism (BRUCK-sizm) is the involuntary grinding or clenching of the teeth that usually occurs during sleep and is associated with tension or stress. Bruxism wears away tooth structure, damages periodontal tissues, and injures the temporomandibular joint.
- Dental calculus (KAL-kyou-luhs), also known as *tartar*, is dental plaque that has calcified (hardened) on the teeth. These deposits irritate the surrounding tissues and cause increasingly serious periodontal diseases. The term *calculus* is also used to describe hard deposits, such as gallstones or kidney stones, which form in other parts of the body.
- Dental caries (KAYR-eez), also known as *tooth decay* or a *cavity*, is an infectious disease caused by bacteria that destroy the enamel and dentin of the tooth. If the decay process is not arrested, the pulp can be exposed and become infected.
- Dental plaque (PLACK), which is a major cause of dental caries and periodontal disease, forms as soft deposits in sheltered areas near the gums and between the teeth. Dental plaque consists of bacteria and bacterial by-products. In contrast, the *plaque* associated with heart conditions consists of deposits of cholesterol that form within blood vessels.
- Gingivitis (jin-jih-VYE-tis) is the earliest stage of periodontal disease, and the inflammation affects only the gums (gingiv means gums, and -itis means inflammation).
- Halitosis (hal-ih-TOH-sis), also known as *bad breath*, is an unpleasant odor coming from the mouth that can be caused by dental diseases or respiratory or gastric disorders (halit means breath, and -osis means abnormal condition or disease).
- Periodontal disease, also known as *periodontitis*, is an inflammation of the tissues that surround and support the teeth (peri- means surrounding, odont means tooth or teeth, and -al means pertaining to). This progressive disease is classified according to the degree of tissue involvement. In severe cases, the gums and bone surrounding the teeth are involved.
- A temporomandibular disorder (tem-poh-roh-man-DIB-you-lar) part of the group of complex symptoms that include pain, headache, or difficulty in chewing that are related to the functioning of the temporomandibular joint.

#### The Esophagus

 Dysphagia (dis-FAY-jee-ah) is difficulty in swallowing (dys- means difficult, and -phagia means swallowing).

- Gastroesophageal reflux disease (gas-troh-eh-sof-ah-JEE-al REE-flucks), also known as *GERD*, is the upward flow of acid from the stomach into the esophagus (gastr/o means stomach, esophag means esophagus, and -eal means pertaining to). *Reflux* means a backward or return flow. When this occurs, the stomach acid irritates and damages the delicate lining of the esophagus.
- Pyrosis (pye-ROH-sis), also known as *heartburn*, is the burning sensation caused by the return of acidic stomach contents into the esophagus (pyr means fever or fire, and -osis means abnormal condition or disease).
- Esophageal varices (eh-sof-ah-JEE-al VAYR-ih-seez) are enlarged and swollen veins at the lower end of the esophagus (singular, *varix*). Severe bleeding occurs if one of these veins ruptures.
- A hiatal hernia (high-AY-tal HER-nee-ah) is a condition in which a portion of the stomach protrudes upward into the chest, through an opening in the diaphragm (hiat means opening, and -al means pertaining to). A *hernia* is the protrusion of a part or structure through the tissues that normally contain it. This condition can cause esophageal reflux and pyrosis (Figure 8.10).

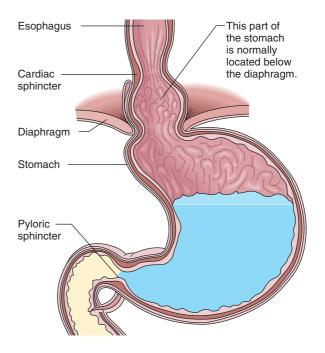

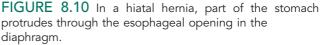

#### **The Stomach**

- Gastritis (gas-TRY-tis) is a common inflammation of the stomach lining that is often caused by the bacterium *Helicobacter pylori* (gastr means stomach, and -itis means inflammation).
- Gastroenteritis (gas-troh-en-ter-EYE-tis) is an inflammation of the mucous membrane lining the stomach and intestines (gastr/o means stomach, enter means small intestine, and -itis means inflammation).
- Gastrorrhea (gas-troh-REE-ah) is the excessive secretion of gastric juice or mucus in the stomach (gastr/o is stomach, and -rrhea means flow or discharge).

#### **Peptic Ulcers**

**Peptic ulcers (UL**-serz) are sores that affect the mucous membranes of the digestive system (**pept** means digestion, and **-ic** means pertaining to). An *ulcer* is an erosion of the skin or mucous membrane. Peptic ulcers are caused by the bacterium *Helicobacter pylori* or by medications, such as aspirin, that irritate the mucous membranes (Figure 8.11).

- *Gastric ulcers* are peptic ulcers that occur in the stomach.
- Duodenal ulcers are peptic ulcers that occur in the upper part of the small intestine.
- A *perforating ulcer* is a complication of a peptic ulcer in which the ulcer erodes through the entire thickness of the organ wall.

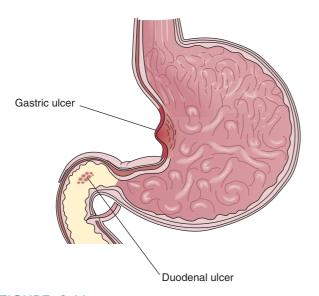

FIGURE 8.11 The locations of gastric and duodenal ulcers.

#### **Eating Disorders**

- Anorexia (an-oh-RECK-see-ah) is the loss of appetite for food, especially when caused by disease.
- Anorexia nervosa (an-oh-RECK-see-ah ner-VOH-sah) is an eating disorder characterized by a false perception of body appearance. This leads to an intense fear of gaining weight and refusal to maintain a normal body weight. Voluntary starvation and excessive exercising often cause the patient to become emaciated. *Emaciated* means abnormally thin.
- Bulimia nervosa (byou-LIM-ee-ah ner-VOH-sah) is an eating disorder characterized by frequent episodes of binge eating followed by compensatory behaviors such as self-induced vomiting or the misuse of laxatives, diuretics, or other medications. The term *bulimia* means continuous, excessive hunger.
- Cachexia (kah-KEKS-eeh-ah) is a condition of physical wasting away due to the loss of weight and muscle mass that occurs in patients with diseases such as advanced cancer or AIDS. Although these patients are eating enough, the wasting happens because their bodies are unable to absorb the nutrients.
- Pica (PYE-kah) is an abnormal craving or appetite for nonfood substances, such as dirt, paint, or clay that lasts for at least 1 month. Pica is not the same as the short-lasting abnormal food cravings that are sometimes associated with pregnancy.

#### **Nutritional Conditions**

- Dehydration is a condition in which fluid loss exceeds fluid intake and disrupts the body's normal electrolyte balance.
- Malnutrition is a lack of proper food or nutrients in the body due to a shortage of food, poor eating habits, or the inability of the body to digest, absorb, and distribute these nutrients.
- Malabsorption (mal-ab-SORP-shun) is a condition in which the small intestine cannot absorb nutrients from food that passes through it.

#### Obesity

**Obesity** (oh-**BEE**-sih-tee) is an excessive accumulation of fat in the body. The term *obese* is usually used to refer to individuals who are more than 20%–30% over the established weight standards for their height, age, and gender. The term *gender* refers to the differences between men and women.

- Morbid obesity (MOR-bid oh-BEE-sih-tee) is the condition of weighing two to three times, or more, than the ideal weight or having a body mass index value greater than 39. As used here, the term *morbid* means a diseased state.
- The body mass index (BMI) is a number that shows body weight adjusted for height. The results fall into one of these categories: underweight, normal, overweight, or obese. A high BMI is one of many factors related to developing chronic diseases such as heart disease, cancer, or diabetes.
- Obesity is frequently present as a comorbidity with conditions such as hypertension (Chapter 5) and diabetes (Chapter 13). *Comorbidity* means the presence of more than one disease or health condition in an individual at a given time.

#### Indigestion and Vomiting

- Aerophagia (ay-er-oh-FAY-jee-ah) is the excessive swallowing of air while eating or drinking, and is a common cause of gas in the stomach (aer/o means air, and -phagia means swallowing).
- Dyspepsia (dis-PEP-see-ah), also known as *indiges-tion*, is pain or discomfort in digestion (dys- means painful, and -pepsia means digestion).
- Emesis (EM-eh-sis), also known as *vomiting*, is the reflex ejection of the stomach contents through the mouth. Note that emesis is used both as a stand alone term and as a suffix.
- **Eructation** (eh-ruk-**TAY**-shun) is the act of belching or raising gas orally from the stomach.
- Hematemesis (hee-mah-TEM-eh-sis) is the vomiting of blood (hemat means blood, and -emesis means vomiting).
- Hyperemesis (high-per-EM-eh-sis) is extreme, persistent vomiting that can cause dehydration (hyper-means excessive, and -emesis means vomiting). During the early stages of pregnancy, this is known as *morning sickness*.
- Nausea (NAW-see-ah) is the urge to vomit.
- Regurgitation (ree-gur-jih-TAY-shun) is the return of swallowed food into the mouth.

#### **Intestinal Disorders**

 Colorectal carcinoma, also known as colon cancer, often first manifests itself in polyps in the colon (see Figure 6.11).

- Diverticulosis (dye-ver-tick-you-LOH-sis) is the presence of a number of diverticula in the colon (diverticul means diverticulum, and -osis means abnormal condition or disease). A diverticulum (dye-ver-TICK-youlum) is a small pouch or sac occurring in the lining or wall of a tubular organ such as the colon (plural, *diverticula*).
- Diverticulitis (dye-ver-tick-you-LYE-tis) is the inflammation of one or more diverticula in the colon (diverticul means diverticulum, and -itis means inflammation).
- Enteritis (en-ter-EYE-tis) is an inflammation of the small intestine caused by eating or drinking substances contaminated with viral and bacterial pathogens (enter means small intestine, and -itis means inflammation).

#### lleus

**Ileus (ILL**-ee-us) is the partial or complete blockage of the small and/or large intestine. It is caused by the cessation (stopping) of intestinal peristalsis. Symptoms of ileus can include severe pain, cramping, abdominal distention, vomiting, and the failure to pass gas or stools.

*Postoperative ileus* is a temporary impairment of bowel motility that is considered to be a normal response to abdominal surgery. It is often present for 24–72 hours depending on what part of the digestive system was treated.

#### Irritable Bowel Syndrome

**Irritable bowel syndrome (IBS)**, also known as *spastic colon*, is a common condition of unknown cause with symptoms that can include intermittent cramping, abdominal pain, bloating, constipation, and/or diarrhea. This condition, which is usually aggravated by stress, is *not* caused by pathogens (bacteria or viruses) or by structural changes.

#### Inflammatory Bowel Diseases

**Inflammatory bowel disease** (IBD) is the general name for diseases that cause inflammation in the intestines. The two most common inflammatory bowel diseases are ulcerative colitis and Crohn's disease.

- These conditions are grouped together because both are chronic, incurable, and can affect the large and small intestines. They also have similar symptoms, which include abdominal pain, weight loss, fatigue, fever, rectal bleeding, and diarrhea.
- These conditions tend to occur at intervals of active disease known as *flares* alternating with periods of remission. These disorders are treated with

medication and surgery to remove diseased portions of the intestine.

#### **Ulcerative colitis**

**Ulcerative colitis (UL**-ser-**ay**-tiv koh-**LYE**-tis) is a chronic condition of unknown cause in which repeated episodes of inflammation in the rectum and large intestine cause ulcers and irritation (**col** means colon, and **-itis** means inflammation) (Figure 8.12).

- Ulcerative colitis usually starts in the rectum and progresses upward to the lower part of the colon; however, it can affect the entire large intestine.
- Ulcerative colitis affects only the innermost lining and not the deep tissues of the colon.

#### Crohn's disease

**Crohn's disease** (CD) is a chronic autoimmune disorder that can occur anywhere in the digestive tract; however, it is most often found in the ileum and in the colon.

- In contrast to ulcerative colitis, CD generally penetrates every layer of tissue in the affected area. This commonly results in scarring and thickening of the walls of the affected structures.
- The term *regional ileitis* is used to describe CD that affects the ileum. Ileitis is an inflammation of the ileum.

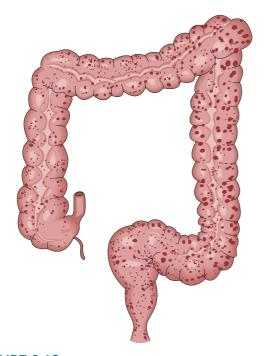

FIGURE 8.12 Ulcerative colitis causes ulcers and irritation in the rectum and large intestine.

The term *Crohn's colitis* is used to describe CD that affects the colon. Colitis is an inflammation of the colon. Note: This term is not the same as the condition ulcerative colitis.

#### Intestinal Obstructions

An **intestinal obstruction** is the partial or complete blockage of the small and/or large intestine caused by a physical obstruction. This blockage can result from many causes such as scar tissue or a tumor.

- Intestinal adhesions abnormally hold together parts of the intestine that normally should be separate. This condition, which is caused by inflammation or trauma, can lead to intestinal obstruction.
- In a *strangulating obstruction*, the blood flow to a segment of the intestine is cut off. This can lead to gangrene and perforation. *Gangrene* is tissue death that is usually associated with a loss of circulation. As used here, a *perforation* is a hole through the wall of a structure.
- Volvulus (VOL-view-lus) is the twisting of the intestine on itself that causes an obstruction (see Figure 8.13).
   Volvulus is a condition that usually occurs in infancy.
- Intussusception (in-tus-sus-SEP-shun) is the telescoping of one part of the small intestine into the opening of an immediately adjacent part. This is a rare condition sometimes found in infants and young children (see Figure 8.14).
- An inguinal hernia (ING-gwih-nal HER-nee-ah) is the protrusion of a small loop of bowel through a weak place in the lower abdominal wall or groin. This condition can be caused by obesity, pregnancy, heavy lifting, or straining to pass a stool.

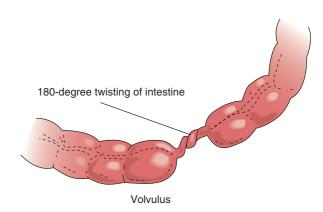

FIGURE 8.13 Volvulus is the twisting of the bowel on itself.

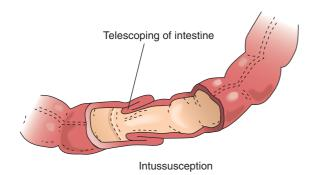

FIGURE 8.14 Intussusception is the telescoping of the bowel on itself.

A strangulated hernia occurs when a portion of the intestine is constricted inside the hernia and its blood supply is cut off.

#### Infectious Diseases of the Intestines

Infectious diseases of the intestines can be transmitted through contaminated food and water or through poor sanitation practices. The more common of these diseases are described in Table 8.1.

#### **Anorectal Disorders**

- An anal fissure is a small crack-like sore in the skin of the anus that can cause severe pain during a bowel movement. As used here, a *fissure* is a groove or cracklike sore of the skin.
- Bowel incontinence (in-KON-tih-nents) is the inability to control the excretion of feces. (Urinary incontinence is discussed in Chapter 9.)
- **Constipation** is defined as having a bowel movement fewer than three times per week. With constipation,

#### **TABLE 8.1**

INFECTIOUS DISEASES OF THE INTESTINES

Disease and Mode of Transmission	Causative Agent and Symptoms
<b>Amebic dysentery</b> (ah- <b>MEE</b> -bik <b>DIS</b> -en- <b>ter</b> -ee), also known as <i>amebiasis</i> , is transmitted by food or water that is contaminated due to poor sanitary conditions.	Caused by: The one-celled parasite Entamoeba histolytica. Symptoms: In the mild form, symptoms include loose stools, stomach pain, and stomach cramping. In the severe form, there can be bloody stools and fever.
<b>Botulism</b> ( <b>BOT</b> -you-lizm), also known as food poisoning, is a rare, but very serious, condition transmitted through contaminated food or an infected wound.	Caused by: The toxin produced by the bacterium Clostridium botulinum. This is among the most poisonous toxins known to man. Symptoms: Paralysis and sometimes death.
<b>Cholera</b> ( <b>KOL</b> -er-ah) is transmitted through contact with contaminated food or water.	Caused by: The bacterium Vibrio cholerae. Symptoms: Starts with diarrhea and can progress to profuse diarrhea, vomiting, and rapid dehydration that can be fatal if not treated.
<b>E. coli</b> is transmitted through contaminated foods that have not been properly cooked.	Caused by: The bacterium Escherichia coli. Symptoms: Bloody diarrhea and abdominal cramping that can be severe, or fatal, in the very young and the elderly.
<b>Salmonellosis</b> ( <b>sal</b> -moh-nel- <b>LOH</b> -sis), also referred to as <i>salmonella</i> , is transmitted by food that is contaminated by feces.	Caused by: The bacteria Salmonella. Symptoms: Severe diarrhea, vomiting, abdominal cramps, and high fever.
<b>Typhoid fever</b> , also known as <u>enteric fever</u> , is caused by eating food that has been handled by a typhoid-carrier. A <u>carrier</u> is someone who is infected with the bacteria but is not sick.	Caused by: The bacterium Salmonella typhi. Symptoms: Headache, delirium, cough, watery diarrhea, rash, and a high fever.

stools are usually hard, dry, small in size, and difficult to eliminate.

- Diarrhea (dye-ah-REE-ah) is an abnormal frequent flow of loose or watery stools that can lead to dehydration (dia- means through, and -rrhea means flow or discharge).
- Hemorrhoids (HEM-oh-roids), also known as *piles*, occur when a cluster of veins, muscles, and tissues slip near or through the anal opening. The veins can become inflamed, resulting in pain, fecal leakage, and bleeding.
- Melena (meh-LEE-nah) is the passage of black, tarry, and foul-smelling stools (melan means black or dark, and -a is a noun ending). This appearance of the stools is caused by the presence of digested blood and often indicates an injury or disorder in the upper part of the gastrointestinal tract. In contrast, *bright red blood in the stool* usually indicates that the blood is coming from the lower part of the gastrointestinal tract.

#### **The Liver**

Liver disorders are a major concern because the functioning of the liver is essential to the digestive process.

 Hepatitis (hep-ah-TYE-tis) is an inflammation of the liver (hepat means liver, and -itis means inflammation). The five viral varieties of hepatitis are shown in Table 8.2.

- Hepatomegaly (hep-ah-toh-MEG-ah-lee) is the abnormal enlargement of the liver (hepat/o means liver, and -megaly means enlargement).
- Jaundice (JAWN-dis) is a yellow discoloration of the skin, mucous membranes, and the eyes. This condition is caused by greater-than-normal amounts of bilirubin in the blood.

#### Cirrhosis

**Cirrhosis** (sih-**ROH**-sis) is a progressive degenerative disease of the liver that is often caused by excessive alcohol use or by viral hepatitis B or C (**cirrh** means yellow or orange, and **-osis** means abnormal condition or disease). *Degenerative* means progressive deterioration resulting in the loss of tissue or organ function.

The progress of cirrhosis is marked by the formation of areas of scarred liver tissue that are filled with fat. The liver damage causes abnormal conditions throughout the other body systems (Figure 8.15).

- Ascites (ah-SIGH-teez) is an abnormal accumulation of serous fluid in the peritoneal cavity. As used here, the term *serous* means a substance having a watery consistency.
- The term *caput medusae* describes the distended and engorged veins that are visible radiating from the umbilicus.
- The term *hobnail liver* describes the lumpy appearance of the liver surface due to cirrhosis.

#### **TABLE 8.2**

HEPATITIS FROM A TO E

HAV	<b>Hepatitis A virus</b> is the most prevalent type of hepatitis. This condition is caused by the highly contagious HAV virus and is transmitted mainly through contaminated food and water.
ΗΒV	<b>Hepatitis B virus</b> is a bloodborne disease that is transmitted through contact with blood and other body fluids that are contaminated with this virus. A vaccine is available to provide immunity against HBV.
HCV	<b>Hepatitis C virus</b> is a bloodborne disease that is spread through contact with blood and other body fluids that are contaminated with this virus. HVC is a described as a silent epidemic because it can be present in the body for years, and destroy the liver, before any symptoms appear. There is no vaccine available to prevent this form of hepatitis.
HDV	<b>Hepatitis D virus</b> is bloodborne disease that only occurs as a co-infection with B infection. Although there is no specific vaccine for HDV, hepatitis B vaccine should be given to prevent a HBV/HDV co-infection.
HEV	<b>Hepatitis E virus</b> , which is transmitted through contaminated food and water, is not common in the United States.

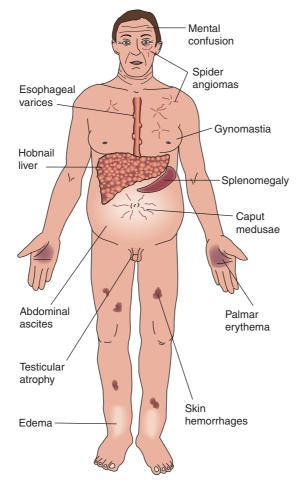

FIGURE 8.15 Clinical conditions associated with cirrhosis of the liver.

#### Nonalcoholic Fatty Liver Disease

The term **nonalcoholic fatty liver disease** (NAFLD) describes a range of conditions characterized by an accumulation of fat within the liver that affect people who drink little or no alcohol. Those with this condition most commonly are middle-aged individuals who are obese and may also have diabetes and elevated cholesterol.

**Steatosis (stee**-ah-**TOH**-sis), which is the mildest type of this condition, is characterized by accumulations of fat within the liver that usually does not cause liver damage (**steat**/o means fat, and **-osis** means abnormal condition).

**Nonalcoholic steatohepatitis** (NASH), which is a more serious form of this condition, consists of fatty accumulations plus liver-damaging inflammation (steat/o means fat, hepat means liver, and -itis mean inflammation). In some cases, this will progress to cirrhosis, irreversible liver scarring, or liver cancer.

#### The Gallbladder

- Cholangitis (koh-lan-JIGH-tis) is an acute infection of the bile duct characterized by pain in the upper-right quadrant of the abdomen, fever, and jaundice (choleang means bile duct, and -itis means inflammation).
- Cholecystalgia (koh-lee-sis-TAL-jee-ah) is pain in the gallbladder (cholecyst means gallbladder, and -algia means pain).
- Cholecystitis (koh-lee-sis-TYE-tis) is inflammation of the gallbladder, usually associated with gallstones blocking the flow of bile (cholecyst means gallbladder, and -itis means inflammation).
- A gallstone, also known as *biliary calculus* or a *cholelith*, is a hard deposit formed in the gallbladder and bile ducts due to the concretion of bile components (plural, *calculi*). The formation of stones is discussed further in Chapter 9.

Cholelithiasis (koh-lee-lih-THIGH-ah-sis) is the presence of gallstones in the gallbladder or bile ducts (chole means bile or gall, and -lithiasis means presence of stones).

#### **The Pancreas**

Disorders of the pancreas are discussed in Chapter 13.

# DIAGNOSTIC PROCEDURES OF THE DIGESTIVE SYSTEM

- Abdominal computed tomography (CT) is a radiographic procedure that produces a detailed cross-section of the tissue structure within the abdomen, showing, for example, the presence of a tumor or obstruction. CT scans are discussed in Chapter 15.
- An abdominal ultrasound is a noninvasive test used to visualize internal organs by using very high frequency sound waves.
- An anoscopy (ah-NOS-koh-pee) is the visual examination of the anal canal and lower rectum (an/o means anus, and -scopy means visual examination). An *anoscope*, which is a short speculum, is used for this procedure. A *speculum* is an instrument used to enlarge the opening of any body cavity to facilitate inspection of its interior.
- A capsule endoscopy is a tiny video camera in a capsule that the patient swallows. For approximately 8 hours as it passes through the small intestine, this camera transmits images of the walls of the small intestine. The images are detected by sensor devices attached to the patient's abdomen and transmitted to a data recorder worn on the patient's belt.
- Cholangiography (koh-LAN-jee-og-rah-fee) is a radiographic examination of the bile ducts with the use of a contrast medium (cholangi/o means bile duct, and -graphy means the process of recording). This test is used to identify obstructions in the liver or bile ducts that slow or block the flow of bile from the liver. The resulting record is a cholangiogram.
- An esophagogastroduodenoscopy (eh-sof-ah-goh-gastroh-dew-oh-deh-NOS-koh-pee) is an endoscopic procedure that allows direct visualization of the upper GI tract which includes the esophagus, stomach, and upper duodenum (esophag/o means

esophagus, **gastr/o** means stomach, **duoden/o** means duodenum, and **-scopy** means visual examination).

- An upper GI series and a lower GI series are radiographic studies to examine the digestive system. A contrast medium is required to make these structures visible. A *barium swallow* is used for the upper GI series, and a *barium enema* is used for the lower GI series.
- Hemoccult test (HEE-moh-kult), also known as the *fecal occult blood test*, is a laboratory test for hidden blood in the stools (hem means blood, and -occult means hidden). A test kit is used to obtain the specimens at home, and these are then evaluated in a laboratory or physician's office.
- Stool samples are specimens of feces that are examined for content and characteristics. For example, fatty stools might indicate the presence of pancreatic problems. Cultures of the stool sample can be examined in the laboratory for the presence of bacteria or *O & P*. This abbreviation stands for ova (parasite eggs) and parasites.

#### **Endoscopic Procedures**

An **endoscope** is an instrument used for visual examination of internal structures (**endo**- means within, and **-scope** means an instrument for visual examination). The following endoscopic examinations are used as preventive measure for the early detection of polyps that may be cancerous. *Polyps* are mushroom-like growths from the surface of mucous membrane. Not all polyps are malignant.

- Colonoscopy (koh-lun-OSS-koh-pee) is the direct visual examination of the inner surface of the entire colon from the rectum to the cecum (colon/o means colon, and -scopy means visual examination). A *virtual colonoscopy* uses x-rays and computers to produce two- and three-dimensional images of the colon.
- Sigmoidoscopy (sig-moi-DOS-koh-pee) is the endoscopic examination of the interior of the rectum, sigmoid colon, and possibly a portion of the descending colon (sigmoid/o means sigmoid colon, and -scopy is the visual examination).
- An enema is the placement of a solution into the rectum and colon to empty the lower intestine through bowel activity. An enema is part of the preparation for an endoscopic examination; however, enemas are also used to treat severe constipation.

# TREATMENT PROCEDURES OF THE DIGESTIVE SYSTEM

#### **Medications**

- Antacids, which neutralize the acids in the stomach, are taken to relieve the discomfort of conditions such as pyrosis or to help peptic ulcers heal.
- Acid reducers, which decrease the amount of acid produced by the stomach, are used to treat the symptoms of conditions such as gastroesophageal reflux disease.
- An antiemetic (an-tih-ee-MET-ick) is a medication that is administered to prevent or relieve nausea and vomiting (anti- means against, emet means vomit, and -ic means pertaining to).
- Laxatives are medications, or foods, given to stimulate bowel movements. *Bulk-forming laxatives*, such as bran, treat constipation by helping fecal matter retain water and remain soft as it moves through the intestines.
- Oral rehydration therapy (ORT) is a treatment in which a solution of electrolytes is administered in a liquid preparation to counteract the dehydration that can accompany severe diarrhea, especially in young children.

#### The Oral Cavity and Esophagus

- A dentalprophylaxis (proh-fih-LACK-sis) is the professional cleaning of the teeth to remove plaque and calculus. The term *prophylaxis* also refers to a treatment intended to prevent a disease or stop it from spreading. Examples include vaccination to provide immunity against a specific disease.
- A gingivectomy (jin-jih-VECK-toh-mee) is the surgical removal of diseased gingival tissue (gingiv means gingival tissue, and -ectomy means surgical removal).
- Maxillofacial surgery (mack-sill-oh-FAY-shul) is specialized surgery of the face and jaws to correct deformities, treat diseases, and repair injuries.
- Palatoplasty (PAL-ah-toh-plas-tee) is surgical repair of a cleft lip and/or palate (palat/o means palate, and -plasty means surgical repair) (see Figure 8.9).
- Stomatoplasty (STOH-mah-toh-plas-tee) is the surgical repair of the mouth (stomat/o means mouth or oral cavity, and -plasty means surgical repair).

#### The Stomach

- A gastrectomy (gas-TRECK-toh-mee) is the surgical removal of all or a part of the stomach (gastr means stomach, and -ectomy means surgical removal).
- Nasogastric intubation (nay-zoh-GAS-trick in-too-BAY-shun) is the placement of a feeding tube through the nose and into the stomach (nas/o means nose, gastr means stomach, and -ic means pertaining to). This tube, which is placed temporarily, provides nutrition for patients who cannot take sufficient nutrients by mouth (see Figure 8.16).
- A gastrostomy tube (gas-TROS-toh-mee) is a surgically placed feeding tube from the exterior of the body into the stomach (gastr means stomach, and -ostomy means surgically creating an opening). This tube, which is placed permanently, provides nutrition for patients who cannot swallow or take sufficient nutrients by mouth (see Figure 8.16).
- Total parenteral nutrition (pah-REN-ter-al) is administered to patients who cannot, or should not, get their nutrition through eating. All of the patient's nutritional requirements are met through a nutritional liquid that is administered intravenously for 10–12 hours, once a

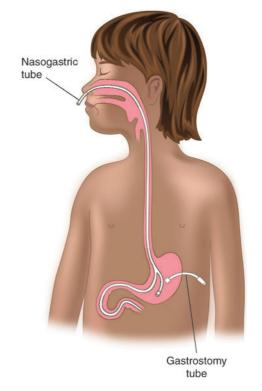

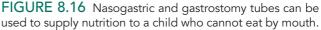

day or five times a week. *Parenteral* means not in, or through, the digestive system.

#### **Bariatric Surgery**

**Bariatric surgery** is performed to treat morbid obesity by restricting the amount of food that can enter the stomach and be digested. These procedures limit food intake and force dietary changes that enable weight reduction.

- *Gastric bypass surgery* surgically makes the stomach smaller and causes food to bypass the first part of the small intestine. This procedure is not reversible.
- A *Gastric lap-band* procedure involves placing a band around the exterior of the stomach to restrict the amount of food that can enter the stomach. This procedure has the advantage of being reversible through the removal of the band.

#### The Intestines

- A colectomy (koh-LECK-toh-mee) is the surgical removal of all, or part of, the colon (col means colon, and -ectomy means surgical removal).
- A diverticulectomy (dye-ver-tick-you-LECK-toh-mee) is the surgical removal of a diverticulum (diverticul means diverticulum, and -ectomy means surgical removal).
- A gastroduodenostomy (gas-troh-dew-oh-deh-NOS-toh-mee) is the establishment of an anastomosis between the upper portion of the stomach, and the duodenum (gastr/o means stomach, duoden means first part of the small intestine, and -ostomy means surgically creating an opening). This procedure is performed to treat stomach cancer or to remove a malfunctioning pyloric valve (see Figure 8.17). An

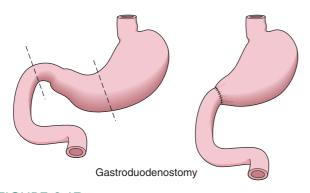

**FIGURE 8.17** In a gastroduodenostomy, an anastomosis is formed where the stomach and duodenum are surgically joined.

**anastomosis** (ah-**nas**-toh-**MOH**-sis) is a surgical connection between two hollow or tubular structures (plural, *anastomoses*).

An **ileectomy** (**ill**-ee-**ECK**-toh-mee) is the surgical removal of the ileum (**ile** means the ileum, and **-ectomy** means surgical removal. Note: This term is spelled with a double *e*.)

#### **Ostomies**

An **ostomy** (**OSS**-toh-mee) is a surgical procedure to create an artificial opening between an organ and the body surface. This opening is called a *stoma*. Ostomy can be used alone as a noun to describe a procedure or as a suffix with the word part that describes the organ involved.

- An ileostomy (ill-ee-OS-toh-mee) is the surgical creation of an artificial excretory opening between the ileum, at the end of the small intestine, and the outside of the abdominal wall (ile means small intestine, and -ostomy means surgically creating an opening).
- A colostomy (koh-LAHS-toh-mee) is the surgical creation of an artificial excretory opening between the colon and the body surface (col means colon, and -ostomy means surgically creating an opening). The segment of the intestine below the ostomy is usually removed, and the fecal matter flows through the stoma into a disposable bag. A colostomy can be temporary, to divert feces from an area that needs to heal (Figure 8.18).

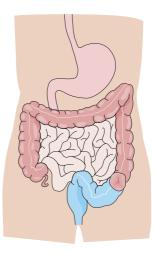

**FIGURE 8.18** Colostomy sites are named for part of the bowel removed. Shown here is a sigmoid colostomy. The stoma is located at the end of the remaining intestine, which is shown in brown. The portion that has been removed is shown in blue.

#### The Rectum and Anus

- A hemorrhoidectomy (hem-oh-roid-ECK-toh-mee) is the surgical removal of hemorrhoids (hemorrhoid means piles, and -ectomy means surgical removal). *Rubber band ligation* is often used instead of surgery. Rubber bands cut off the circulation at the base of the hemorrhoid, causing it to eventually fall off. *Ligation* means the tying off of blood vessels or ducts.
- A proctectomy (prock-TECK-toh-mee) is the surgical removal of the rectum (proct means rectum, and -ectomy means surgical removal).
- Proctopexy (PROCK-toh-peck-see) is the surgical fixation of a prolapsed rectum to an adjacent tissue or organ (proct/o means rectum, and -pexy means surgical fixation). *Prolapse* means the falling or dropping down of an organ or internal part. This can be performed as a laparoscopic procedure in which a laparoscope and instruments are inserted into the abdomen through small incisions. A *laparoscope* is a specialized endoscope used for the examination and treatment of abdominal conditions.
- Proctoplasty (PROCK-toh-plas-tee) is the surgical repair of the rectum (proct/o means rectum, and -plasty means surgical repair).

#### **The Liver**

A hepatectomy (hep-ah-TECK-toh-mee) is the surgical removal of all or part of the liver (hepat means liver, and -ectomy means surgical removal).

- Hepatorrhaphy (hep-ah-TOR-ah-fee) means surgical suturing of the liver (hepat/o means liver, and -rrhaphy means surgical suturing).
- A liver transplant is an option for a patient whose liver has failed for a reason other than liver cancer. Because liver tissue regenerates, a *partial liver transplant*, in which only part of the organ is donated, can be adequate. A partial liver can be donated by a living donor whose blood and tissue types match.

#### The Gallbladder

- A choledocholithotomy (koh-led-oh-koh-lih-THOToh-mee) is an incision into the common bile duct for the removal of gallstones (choledoch/o means the common bile duct, lith means stone, and -otomy means surgical incision).
- A cholecystectomy (koh-lee-sis-TECK-toh-mee) is the surgical removal of the gallbladder. An open cholecys-tectomy is performed through an incision in the right side of the upper abdomen. A laparoscopic cholecystectomy, also known as a lap choley, is the surgical removal of the gallbladder using a laparoscope and other instruments inserted through three or four small incisions in the abdominal wall.

#### ABBREVIATIONS RELATED TO THE DIGESTIVE SYSTEM

Table 8.3 presents an overview of the abbreviations related to the terms introduced in this chapter. Note: To avoid errors or confusion, always be cautious when using abbreviations.

#### **TABLE 8.3**

ABBREVIATIONS RELATED TO THE DIGESTIVE SYSTEM

<b>bilirubin</b> = BIL, Bil, bili	<b>BIL, Bil, bili</b> = bilirubin
<b>cholecystectomy</b> = CCE, chole	<b>CCE, chole</b> = cholecystectomy
cirrhosis = CIR, CIRR	<b>CIR, CIRR</b> = cirrhosis
colonoscopy = COL	<b>COL</b> = colonoscopy
colorectal carcinoma = CRC	<b>CRC</b> = colorectal carcinoma
esophagogastroduodenoscopy = EGD	<b>EGD</b> = esophagogastroduodenoscopy
esophageal varices = EV	<b>EV</b> = esophageal varices
gastroenteritis = GE	<b>GE</b> = gastroenteritis
ileocecal sphincter = ICS	ICS = ileocecal sphincter
inguinal hernia = IH	IH = inguinal hernia
intestinal obstruction = IO	<b>IO</b> = intestinal obstruction
<b>jaundice</b> = j, jaund	<b>j, jaund</b> = jaundice
morbid obesity = MO	<b>MO</b> = morbid obesity
peptic ulcers = PU	PU = peptic ulcers
temporomandibular disorders = TMD	<b>TMD</b> = temporomandibular disorders
total parenteral nutrition = TPN	<b>TPN</b> = total parenteral nutrition
ulcerative colitis = UC	<b>UC</b> = ulcerative colitis

## LEARNING EXERCISES

#### MATCHING WORD PARTS 1

Write the correct answer in the middle column.

	Definition	Correct Answer	Possible Answers
8.1.	anus		an/o
8.2.	bile, gall		chol/e
8.3.	large intestine		col/o
8.4.	swallowing		enter/o
8.5.	small intestine		-phagia

## Matching Word Parts 2

Write the correct answer in the middle column.

Definition	Correct Answer	Possible Answers
8.6. stomach		cholecyst/o
8.7. liver		esophag/o
8.8. gallbladder		gastr/o
8.9. esophagus		hepat/o
8.10. presence of stones		-lithiasis

## MATCHING WORD PARTS 3

Write the correct answer in the middle column.

	Definition	Correct Answer	Possible Answers
8.11.	sigmoid colon		-pepsia
8.12.	anus and rectum		-emesis

8.13.	digestion			proct/o	
8.14.	vomiting			rect/o	
8.15.	rectum			sigmoid/o	
	IITIONS				
Select	the correct answer and write	it on the line provided.			
8.16.	The visual examination of th	e anal canal and lower rectur	m is known as	·	
	anoscopy	colonoscopy	proctoscopy	sigmoidoscopy	
8.17.	The term	means any disease	e of the mouth due to a fungu	s.	
	salmonellosis	stomatomycosis	stomatoplasty	stomatorrhagia	
				C	
8.18.	The	is the last and longest p	portion of the small intestine.		
	cecum	ileum	jejunum	pylorus	
8.19.	The liver removes excess	fro	om the bloodstream.		
	bilirubin	glucose	glycogen	lipase	
8.20.	The liver secretes	, which is	stored in the gallbladder for l	ater use.	
	bile	glycogen	insulin	pepsin	
8.21.	The		travels upward from the	e cecum to the under	
	surface of the liver.		-		
	ascending colon	descending colon	sigmoid colon	transverse colon	
8.22.	The process of the building up	of body cells and substances fi	rom nutrients is known as		
	anabolism	·	defecation	mastication	
	anabonsm	catabolism	delecation	masucation	
8.23.	8.23. The receptors of taste are located on the dorsum of the				
	hard palate	rugae	tongue	uvula	
8.24.	8.24. The bone and soft tissues that surround and support the teeth are known as the				
	dentition	gingiva	occlusion	periodontium	

8.25. The condition characterized by the telescoping of one part of the intestine into another

is			
borborygmus	flatus	intussusception	volvulus

#### MATCHING STRUCTURES

Write the correct answer in the middle column.

Definition	Correct Answer	<b>Possible Answers</b>
8.26. connects the small and large intestine		cecum
8.27. S-shaped structure of the large intestine		duodenum
8.28. widest division of the large intestine		jejunum
8.29. middle portion of the small intestine		rectum
8.30. first portion of the small intestine		sigmoid colon

#### WHICH WORD?

Select	Select the correct answer and write it on the line provided.				
8.31.	1. The medical term meaning vomiting blood is				
	hematemesis	hyperemesis			
8.32.	The		virus is transmitted by the fecal oral route.		
	hepatitis A	hepatitis B			
8.33.		is a form of food poisoning that is	often fatal.		
	Botulism	Bulimia			
8.34.	The medical term meaning i	nflammation of the small intestine i	is		
	colitis	enteritis			
8.35.	The	hangs from the free edge of th	ne soft palate.		
	rugae	uvula			

#### SPELLING COUNTS

Find the misspelled word in each sentence. Then write that word, spelled correctly, on the line provided.

- 8.36. An ilectomy is the surgical removal of the last portion of the small intestine.
- 8.37. The epaglottis is a lid-like structure that prevents food and liquids from moving from the pharynx during swallowing.
- 8.38. Surgical suturing of the liver is known as hepatarrhaphy.
- 8.39. A proctoplexy is the surgical fixation of the rectum to some adjacent tissue or organ.
- 8.40. The lack of adequate saliva due to the absence of or diminished secretions by the salivary glands is known as zerostomia.

#### **ABBREVIATION IDENTIFICATION**

In the space provided, write the words that each abbreviation stands for.

8.41.	CCE	
8.42.	CRC	
8.43.	GERD	
8.44.	IBS	
8.45.	PU	

#### TERM SELECTION

Selec	t the correct answer and write	it on the line provided.			
8.46.	The surgical removal of all or	part of the stomach is a	·		
	gastrectomy	gastritis	gastroenteritis	gastrotomy	
8.47.	7. The medical term meaning difficulty in swallowing is				
	anorexia	dyspepsia	dysphagia	pyrosis	
8.48.	The infectious intestinal disea	se known as		is caused by	
	the one-celled parasite Entan	noeba histolytica.			
	amebic dysentery	cholera	salmonella	typhoid fever	

8.49.	The progressive degeneration of the liver in which scar tissue replaces normal tissue is						
	called		·				
	cirrhosis	hepatitis D	hepatitis E	hepatomegaly			
8.50	The pigment produced by the destruction of hemoglobin in the liver is called						
	bile	bilirubin	hydrochloric acid	pancreatic juice			
SEN.	TENCE COMPLETION	1					
Write	e the correct term on	the line provided.					
8.51.	1. The excessive swallowing of air while eating or drinking is known as						
8.52.	2. The return of swallowed food to the mouth is known as						
8.53.	A yellow discoloration	on of the skin caused by greater	r-than-normal amounts of bilirul	oin in the blood is			
	called						
8.54.	The is the ring-like muscle that controls the flow from						
	the stomach to the	small intestine.					
8.55.	5. The medical term for the solid body wastes that are expelled through the rectum is/are						
Wo	rd <b>S</b> urgery						
Divid	e each term into its	component word parts. Write th	nese word parts, in sequence, on	the lines provided. When			
nece	ssary use a slash (/) t	to indicate a combining vowel. (	You may not need all of the line	es provided.)			
8.56.	An <b>esophagogastro</b> GI tract.	oduodenoscopy is an endoscop	pic procedure that allows direct	visualization of the upper			
8.57.	A <b>periodontist</b> is a	dental specialist who prevents	or treats disorders of the tissue	es surrounding the teeth.			

8.58. A **sigmoidoscopy** is the endoscopic examination of the interior of the rectum, sigmoid colon, and possibly a portion of the descending colon.

\_\_\_\_\_

- 8.59. An antiemetic is a medication that is administered to prevent or relieve nausea and vomiting.
- 8.60. A **gastroduodenostomy** is the establishment of an anastomosis between the upper portion of the stomach and the duodenum.

#### TRUE/FALSE

If the statement is true, write **True** on the line. If the statement is false, write **False** on the line.

- 8.61. \_\_\_\_\_ Cholangitis is an acute infection of the bile duct characterized by pain in the upper right quadrant of the abdomen, fever, and jaundice.
- 8.62. \_\_\_\_\_ Cholangiography is an endoscopic diagnostic procedure.
- 8.63. \_\_\_\_\_ Acute necrotizing ulcerative gingivitis is caused by the abnormal growth of bacteria in the mouth.
- 8.64. \_\_\_\_\_ Bruxism means to be without natural teeth.
- 8.65. \_\_\_\_\_\_ A choledocholithotomy is an incision in the common bile duct for the removal of gallstones.

#### **CLINICAL CONDITIONS**

Write the correct answer on the line provided.

- 8.66. James Ridgeview was diagnosed as having \_\_\_\_\_\_\_, which is the partial or complete blockage of the small and/or large intestine.
- 8.67. Chang Hoon suffers from \_\_\_\_\_\_\_. This condition is an abnormal accumulation of serous fluid in the peritoneal cavity.
- 8.68. Rita Martinez is a dentist. She described her patient Mr. Espinoza as being \_\_\_\_\_\_, which means that he was without natural teeth.
- 8.69. Baby Kilgore was vomiting almost continuously. The medical term for this excessive vomiting

is \_\_\_\_\_\_ .

8.70. A/An \_\_\_\_\_\_ was performed on Mr. Schmidt to create an artificial excretory opening between his colon and body surface.

#### **254** CHAPTER 8

- 8.71. After eating, Mike Delahanty often complained about heartburn. The medical term for this condition is \_\_\_\_\_\_\_.
- 8.72. After the repeated passage of black, tarry, and foul-smelling stools, Catherine Baldwin was diagnosed as having \_\_\_\_\_\_\_. This condition is caused by the presence of digested blood in the stools.
- 8.73. Alberta Roberts was diagnosed as having an inflammation of one or more diverticula. The medical term for this condition is \_\_\_\_\_\_\_\_.
- 8.74. Carlotta has are blister-like sores on her lips and adjacent facial tissue. She says they are cold sores; however, the medical term for this condition is \_\_\_\_\_\_\_.
- 8.75. Lisa Wilson saw her dentist because she was concerned about bad breath. Her dentist refers to this condition

as \_\_\_\_\_ .

#### WHICH IS THE CORRECT MEDICAL TERM?

Select the correct answer and write it on the line provided.

8.76.	The	test detects hidden blood in the stools.			
	anoscopy	colonoscopy	enema	Hemoccult	
8.77. A/An is a surgical connection between two hollow or tubular structu				ar structures.	
	anastomosis	ostomy	stoma	sphincter	
8.78.	8. The eating disorder characterized by voluntary starvation and excessive exercising because of an intense fear of				
	gaining weight is known as				
	anorexia	anorexia nervosa	bulimia	bulimia nervosa	
8.79. The hardened deposit that forms on the teeth and irritate the surrounding tissues is known as				wn as	
	dental				
	calculus	caries	decay	plaque	
8.80. The surgical repair of the rectum is known as					
	anoplasty	palatoplasty	proctopexy	proctoplasty	

#### CHALLENGE WORD BUILDING

These terms are *not* found in this chapter; however, they are made up of the following familiar word parts. If you need help in creating the term, refer to your medical dictionary.

	col/o	-algia			
	enter/o	-ectomy			
	esophag/o	-itis			
	gastr/o	-megaly			
	hepat/o	-ic			
	proct/o	-pexy			
	sigmoid/o	-rrhaphy			
8.81. Surgical suturing of a stomach wound is known as					
8.82. Pain in the esophagus is known as					
8.83. The surgical removal of all or part of the sigmoid colon is a/an					
8.84. Pain in and around the anus and rectum is known as					
8.85. The surgical fixation of the stomach to correct displacement is a/an					
8.86. Inflammation of the sigmoid colon is known as					
8.87. The surgical removal of all or part of the esophagus and stomach is a/an					
8.88. The te	3.88. The term meaning relating to the liver and intestines is				
8.89. Abnor	89. Abnormal enlargement of the liver is known as				
8.90. Inflam	3.90. Inflammation of the stomach, small intestine, and large intestine is known as				

#### **256** CHAPTER 8

#### LABELING EXERCISES



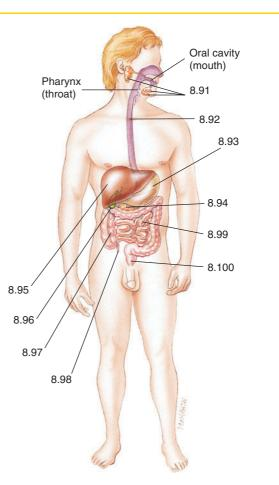

## THE HUMAN TOUCH: CRITICAL THINKING EXERCISE

The following story and questions are designed to stimulate critical thinking through class discussion or as a brief essay response. There are no right or wrong answers to these questions.

"Stick the landing and our team walks away with the gold!" Coach Schaefer meant to be supportive as she squeezed Claire's shoulder. "What you mean is beat Leia's score for the Riverview team and we'll win," Claire thought sarcastically. She watched as Leia's numbers were shown from her last vault. A 6.8 out of a possible 7. "Great, just great! She chooses a less difficult vault, but with that toothpick body she gets more height than I ever will!" She wondered if Leia was naturally that thin, or did she use the secret method—you can't gain weight if the food doesn't stay in your stomach.

All season it had been that way. Everyone seemed to be watching the rivalry between West High's Claire and Riverview's "tiny-mighty" Leia. Claire was pretty sure that her 10-pound weight loss had improved both her floor routine and her tricky dismount off the beam. "I'm less than a half point behind, so coach should be happy," she thought. But just last week, Coach Schaefer had a long talk with her when she got dizzy and fell off the balance beam. Coach had asked Claire the one question she hoped she'd never have to answer: "Just what have you been doing to lose the weight?"

Claire felt her hands sweat. "Just stick the landing," she told herself, but her body had a different agenda. Starved for fuel, her muscles failed, she fell, and the gold slipped out of reach.

#### **Suggested Discussion Topics**

- 1. What do you think Claire is doing to lose weight?
- 2. What effects would anorexia or bulimia nervosa have on the long-term health of a young woman?
- **3.** Athletes sometimes abuse their bodies through dieting or drugs to achieve peak performances. What should the groups that oversee competitive athletics do about this practice?
- **4.** Imagine you have a daughter. How would you know if she had an eating disorder? How could you help her?

CHAPTER

# The Urinary System

## Overview of Structures, Combining Forms, and Functions

## OF THE URINARY SYSTEM

Major Structures	Related Combining Forms	PRIMARY FUNCTIONS
Kidneys	nephr/o, ren/o	Filter the blood to remove waste products, maintain electrolyte concentrations, and remove excess water to maintain the fluid volume within the body.
Renal Pelvis	pyel/o	Collects urine produced by the kidneys.
Urine	ur/o, urin/o	Liquid waste products to be excreted.
Ureters	ureter/o	Transport urine from the kidneys to the bladder.
Urinary Bladder	cyst/o	Stores urine until it is excreted.
Urethra	urethr/o	Transports urine from the bladder through the urethral meatus, where it is excreted.
Prostate	prostat/o	A gland of the male reproductive system that surrounds the male urethra. Disorders of this gland can disrupt the flow of urine.

## **V**OCABULARY RELATED TO THE URINARY SYSTEM

This list contains essential word parts and medical terms for this chapter. These terms are pronounced on the student StudyWARE<sup>TM</sup> CD-ROM and Audio CDs that are available for use with this text. These and the other important **primary terms** are shown in boldface throughout the chapter. *Secondary terms*, which appear in *orange* italics, clarify the meaning of primary terms.

#### **Word Parts**

- -cele
- cyst/o
- 🗌 dia-
- -ectasis
- **glomerul**/o
- lith/o
- lysisnephr/o
- -pexy
- □ pyel/o
- -tripsy
- $\Box$  ur/o
- ureter/o
- urethr/o
- 🗌 -uria

#### **Medical Terms**

- **ablation** (ab-LAY-shun)
- anuria (ah-NEW-ree-ah)
- □ benign prostatic hypertrophy (pros-TAT-ick high-PER-troh-fee)
- **catheterization** (kath-eh-ter-eye-ZAY-shun)
- **cystitis** (sis-**TYE**-tis)
- **cystocele** (SIS-toh-seel)
- **cystolith** (SIS-toh-lith)
- **cystopexy** (sis-toh-peck-see)
- **cystoscopy** (sis-**TOS**-koh-pee)
- dialysis (dye-AL-ih-sis)
- diuresis (dye-you-REE-sis)
- enuresis (en-you-REE-sis)
- **epispadias** (ep-ih-SPAY-dee-as)
- extracorporeal shockwave lithotripsy (LITH-ohtrip-see)
- **glomerulonephritis** (gloh-mer-you-loh-neh-FRY-tis)
- hemodialysis (hee-moh-dye-AL-ih-sis)
- hydronephrosis (high-droh-neh-FROH-sis)
- hydroureter (high-droh-you-REE-ter)

- hyperproteinuria (high-per-proh-tee-in-YOU-ree-ah)
- ☐ hypoproteinemia (high-poh-proh-tee-in-EE-mee-ah)
- ☐ hypospadias (high-poh-SPAY-dee-as)
- incontinence (in-KON-tih-nents)
- interstitial cystitis (in-ter-STISH-al sis-TYE-tis)
- □ intravenous pyelogram (in-trah-VEE-nus PYE-ehloh-gram)
- □ **lithotomy** (lih-**THOT**-oh-mee)
- **nephrectasis** (neh-**FRECK**-tah-sis)
- **nephrolith** (NEF-roh-lith)
- **nephrolithiasis** (nef-roh-lih-THIGH-ah-sis)
- **nephrolysis** (neh-**FROL**-ih-sis)
- **nephropathy** (neh-**FROP**-ah-thee)
- **nephroptosis** (**nef**-rop-**TOH**-sis)
- nephropyosis (nef-roh-pye-OH-sis)
- nephrostomy (neh-FROS-toh-me)
- **nephrotic syndrome** (neh-**FROT**-ick)
- neurogenic bladder (new-roh-JEN-ick)
- nocturia (nock-TOO-ree-ah)
- **nocturnal enuresis (en**-you-**REE**-sis)
- 🗌 oliguria (ol-ih-GOO-ree-ah)
- □ percutaneous nephrolithotomy (per-kyou-TAYnee-us nef-roh-lih-THOT-oh-mee)
- **peritoneal dialysis** (**pehr**-ih-toh-**NEE**-al dye-**AL**-ih-sis)
- **polycystic kidney disease (pol**-ee-SIS-tick)
- **polyuria** (pol-ee-YOU-ree-ah)
- prostate-specific antigen
- **prostatism** (**PROS** tah-tizm)
- **pyeloplasty** (**PYE**-eh-loh-**plas**-tee)
- **pyelotomy** (**pye**-eh-**LOT**-oh-mee)
- suprapubic catheterization (soo-prah-PYOU-bick kath-eh-ter-eye-ZAY-shun)
- uremia (you-REE-mee-ah)
- ureterectasis (you-ree-ter-ECK-tah-sis)
- ureterolith (you-REE-ter-oh-lith)
- ureterorrhagia (you-ree-ter-oh-RAY-jee-ah)
- ureterorrhaphy (you-ree-ter-OR-ah-fee)
- urethritis (you-reh-THRIGH-tis)
- **urethropexy** (you-**REE**-throh-**peck**-see)
- urethrorrhagia (you-ree-throh-RAY-jee-ah)
- urethrostenosis (you-ree-throh-steh-NOH-sis)
- urethrostomy (you-reh-THROS-toh-mee)
- vesicovaginal fistula (ves-ih-koh-VAJ-ih-nahl FIStyou-lah)
- □ voiding cystourethrography (sis-toh-you-ree-THROG-rah-fee)
- □ Wilms tumor

#### BJECTIVES

On completion of this chapter, you should be able to:

- 1. Describe the major functions of the urinary system.
- 2. Name and describe the structures of the urinary system.

# FUNCTIONS OF THE URINARY SYSTEM

The urinary system performs many functions that are important in maintaining homeostasis. *Homeostasis* is the process through which the body maintains a constant internal environment (**home/o** means constant, and **-stasis** means control). These functions include:

- Maintaining the proper balance of water, salts, and acids in the body by filtering the blood as it flows through the kidneys.
- Constantly filtering the blood to remove urea and other waste materials from the bloodstream. Urea (you-REEah) is the major waste product of protein metabolism.
- Converting these waste products and excess fluids into urine in the kidneys and excreting them from the body via the urinary bladder.

# STRUCTURES OF THE URINARY SYSTEM

The urinary system, also referred to as the **urinary tract**, consists of two kidneys, two ureters, one bladder, and a urethra (Figure 9.1). The adrenal glands, which are part of the endocrine system, are located on the top of the kidneys.

#### The Kidneys

The **kidneys** constantly filter the blood to remove waste products and excess water. These are excreted as urine, which is 95% water and 5% other wastes.

- The term renal (REE-nal) means pertaining to the kidneys (ren means kidney or kidneys, and -al means pertaining to).
- The two kidneys are located retroperitoneally with one on each side of the vertebral column below the diaphragm.
   *Retroperitoneal* means pertaining to being located behind the peritoneum. The *peritoneum* is the membrane that lines the abdominal cavity.

- 3. Recognize, define, spell, and pronounce terms related to the pathology and the diagnostic and treatment procedures of the urinary system.
- The renal cortex (REE-nal KOR-tecks) is the outer region of the kidney. It contains over one million microscopic units called nephrons. The *cortex* is the outer portion of an organ.
- The medulla (meh-DULL-ah) is the inner region of the kidney; it contains most of the urine-collecting tubules.
   A *tubule* is a small tube.

#### Nephrons

A **nephron** (**NEF**-ron) is a functional unit of the kidney. These units form urine by the processes of filtration, reabsorption, and secretion (Figure 9.2). *Reabsorption* is the return to the blood of some of the substances that were removed during filtration.

- Each nephron contains a glomerulus (gloh-MER-youlus), which is a cluster of capillaries surrounded by a cup-shaped membrane called the Bowman's capsule (plural, glomeruli).
- Blood enters the kidney through the renal artery and flows into the nephrons. After being filtered in the capillaries of the glomerulus, the blood leaves the kidney through the renal vein.
- Waste products that were filtered out of the blood remain behind in the kidney where they pass through a series of urine-collecting tubules. When this process has been completed, the urine is transported to the renal pelvis where it is collected in preparation for entry into the ureters.
- Urochrome (YOU-roh-krome) is the pigment that gives urine its normal yellow-amber or straw color (ur/o means urine, and -chrome means color). The color of urine can be influenced by normal factors such as the amount of liquid consumed, and can also be changed by diseases and medications.

#### **The Renal Pelvis**

The **renal pelvis** is the funnel-shaped area within each kidney that is surrounded by renal cortex and medulla. This is where the newly formed urine collects before it flows into the ureters.

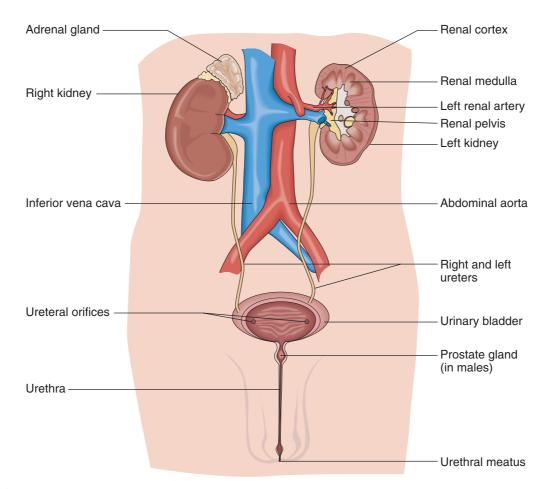

**FIGURE 9.1** The primary structures of the urinary system as shown here in a male are the kidneys, ureters, urinary bladder, and urethra. The adrenal gland, positioned on top of each kidney, is a structure of the endocrine system. The prostrate gland, which is part of the male reproductive system, surrounds the urethra.

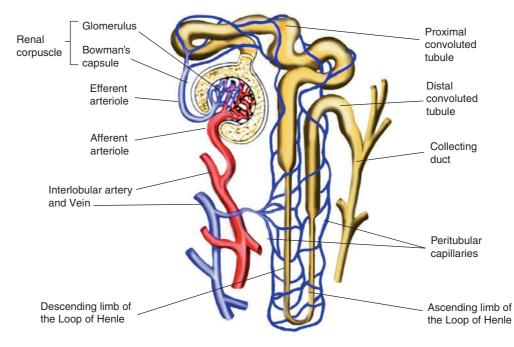

FIGURE 9.2 A nephron unit and its associated structures.

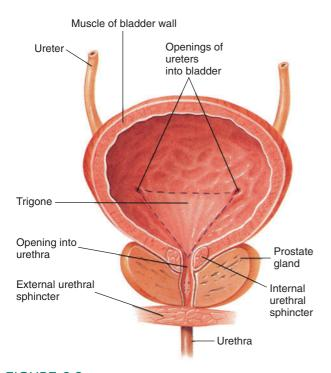

**FIGURE 9.3** The structures of the urinary bladder in the male.

## **The Ureters**

The **ureters** (you-**REE**-ters) are two narrow tubes, each about 10–12 inches long, which transport urine from the kidney to the bladder. *Peristalsis*, which is a series of wave-like contractions, moves urine down each ureter to the bladder. Urine drains from the ureters into the bladder through the *ureteral orifices* in the wall of the urinary bladder (see Figure 9.1).

## **The Urinary Bladder**

The **urinary bladder** is a hollow muscular organ that is a reservoir for urine before it is excreted from the body (Figure 9.3).

- The bladder is located in the anterior portion of the pelvic cavity behind the pubic symphysis. The bladder stores about one pint of urine.
- Like the stomach, the bladder is lined with rugae, which are folds that allow it to expand and contract.
- The trigone (TRY-gon) is the smooth triangular area on the inner surface of the bladder located between the openings of the ureters and urethra (see Figure 9.3).

## The Urethra

The **urethra** (you-**REE**-thrah) is the tube extending from the bladder to the outside of the body. Caution: The spellings of *ureter* and *urethra* are very similar!

- Two *urinary sphincters*, one located at either end of the urethra, control the flow of urine from the bladder into the urethra and out of the urethra through the urethral meatus. A *sphincter* is a ring-like muscle that closes a passageway (see Figure 9.3).
- The urethral meatus (you-REE-thrahl mee-AY-tus), also known as the *urinary meatus*, is the external opening of the urethra. *Meatus* means the external opening of a canal.
- The **female urethra** is approximately 1.5 inches long, and the urethral meatus is located between the clitoris and the opening of the vagina (see Chapter 14). In the female, the urethra conveys only urine.
- The male urethra is approximately 8 inches long, and the urethral meatus is located at the tip of the penis (see Figure 9.1). This urethra transports both urine and semen.
- The prostate gland (PROS-tayt), which is part of the male reproductive system, surrounds the urethra (see Figure 9.3). Most disorders of the prostate affect the male's ability to urinate.

## THE EXCRETION OF URINE

**Urination**, also known as *voiding* or *micturition*, is the normal process of excreting urine.

- As the bladder fills up with urine, pressure is placed on the base of the urethra, resulting in the urge to **urinate** or *micturate*.
- Urination requires the coordinated contraction of the bladder muscles and relaxation of the sphincters. This action forces the urine through the urethra and out through the urinary meatus.

## MEDICAL SPECIALTIES RELATED TO THE URINARY SYSTEM

- A nephrologist (neh-FROL-oh-jist) is a physician who specializes in diagnosing and treating diseases and disorders of the kidneys (nephr means kidney, and -ologist means specialist).
- A **urologist** (you-**ROL**-oh-jist) is a physician who specializes in diagnosing and treating diseases and

disorders of the urinary system of females and the genitourinary system of males (**ur** means urine, and **-ologist** means specialist). The term *genitourinary* refers to both the genital and urinary organs.

## PATHOLOGY OF THE URINARY SYSTEM

## **Renal Failure**

**Renal failure**, also known as *kidney failure*, is the inability of one or both of the kidneys to perform their functions. The body cannot replace damaged nephrons, and when too many nephrons have been destroyed, the result is kidney failure.

- Uremia (you-REE-mee-ah), also known as *uremic poisoning*, is a toxic condition resulting from renal failure in which kidney function is compromised and urea is retained in the blood (ur means urine, and -emia means blood condition).
- Acute renal failure (ARF) has sudden onset and is characterized by uremia. It can be fatal if not reversed promptly. This condition can be caused by many factors, including a sudden drop in blood volume or blood pressure due to injury or surgery.
- Chronic renal failure is the progressive loss of renal function, sometimes leading to uremia, which is caused by a variety of conditions such as kidney disease, diabetes mellitus, or hypertension.
- End-stage renal disease (ESRD) refers to the late stages of chronic renal failure in which there is irreversible loss of the function of both kidneys. Without dialysis or a kidney transplant, this condition is fatal.
- Hemolytic uremic syndrome (hee-moh-LIT-ick you-REE-mick) is a condition in which *hemolytic anemia* and *thrombocytopenia* cause acute renal failure and possibly death. This syndrome can be the result of an *Escherichia coli* (*E. coli*) infection in young children and the elderly. (These blood disorders are discussed in Chapter 5, and *Escherichia coli* is discussed in Chapter 8.)

## **Nephrotic Syndrome**

**Nephrotic syndrome** (neh-**FROT**-ick) is a condition in which very high levels of protein are lost in the urine and abnormally low levels of protein are present in the blood (**nephr/o** means kidney, and **-tic** means pertaining to). This is the result of damage to the kidney's glomeruli.

**Nephrosis** (neh-**FROH**-sis) is any degenerative kidney disease causing nephrotic syndrome *without* inflammation

(**nephr** means kidney, and **-osis** means abnormal condition or disease). The following are characteristics of diseases that are caused by the malfunctioning of the kidneys.

- Anuria (ah-NEW-ree-ah) is the absence of urine formation by the kidneys (an- means without, and -uria means urine).
- Edema (eh-DEE-mah) is excessive fluid in the body tissues.
- Hyperproteinuria (high-per-proh-tee-in-YOU-ree-ah) is the presence of abnormally high concentrations of protein in the *urine* (hyper- means excessive, protein means protein, and -uria means urine). This condition is often associated with *hypoproteinemia*.
- Hypoproteinemia (high-poh-proh-tee-in-EE-mee-ah) is the presence of abnormally low concentrations of protein in the *blood* (hypo- means deficient or decreased, protein means protein, and -emia means blood condition). This condition is often associated with *hyperproteinuria*.
- Hypertension and high cholesterol, which are discussed in Chapter 5, are also part of the nephrotic syndrome.

## Nephropathy

The term **nephropathy** (neh-**FROP**-ah-thee) means any disease of the kidney (**nephr** means kidney, and **-pathy** means disease). This definition includes both degenerative and inflammatory conditions.

 Diabetic nephropathy is a kidney disease characterized by hyperproteinuria, which is the result of thickening and hardening of the glomeruli caused by long-term diabetes mellitus.

## **The Kidneys**

- Hydronephrosis (high-droh-neh-FROH-sis) is the dilation (swelling) of one or both kidneys (hydr/o means water, nephr means kidney, and -osis means abnormal condition or disease). This condition can be caused by problems associated with the backing up of urine due to an obstruction such as a stricture in the ureter or blockage in the opening from the bladder to the urethra, or in the urethra itself (Figure 9.4). A stricture is an abnormal band of tissue that narrows or completely blocks a body passage.
- Nephrectasis (neh-FRECK-tah-sis) is the distention of the pelvis of the kidney (nephr means kidney, and -ectasis means enlargement or stretching). *Distention* means enlarged or stretched.

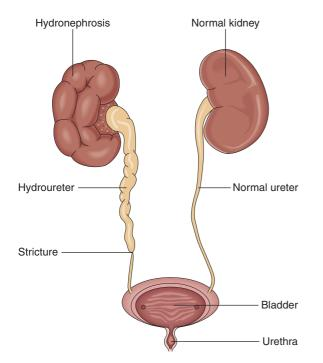

**FIGURE 9.4** A stricture of the ureter can cause both hydronephrosis and hydroureter.

 Nephritis (neh-FRY-tis) is an inflammation of the kidney or kidneys (nephr means kidney, and -itis means inflammation). The two most common causes of nephritis are infection or an autoimmune disease.

- Glomerulonephritis (gloh-mer-you-loh-neh-FRY-tis), also known as *Bright's disease*, is a type of kidney disease caused by inflammation of the glomeruli that causes red blood cells and proteins to leak into the urine (glomerul/o means glomeruli, nephr means kidney, and -itis means inflammation).
- Nephroptosis (nef-rop-TOH-sis), also known as a *floating kidney*, is the prolapse of a kidney (nephr/o means kidney, and -ptosis means droop or prolapse).
   *Prolapse* means slipping or falling out of place.
- Nephropyosis (nef-roh-pye-OH-sis), also known as *pyonephrosis*, is suppuration of the kidney (nephr/o means kidney, py means pus, and -osis means abnormal condition or disease). *Suppuration* means the formation or discharge of pus.
- Polycystic kidney disease (pol-ee-SIS-tick) is a genetic disorder characterized by the growth of numerous fluid-filled cysts in the kidneys (poly- means many, cyst means cyst, and -ic means pertaining to). These cysts, which slowly replace much of the mass of the kidney, reduce the kidney function, and this eventually leads to kidney failure (Figure 9.5).
- Renal colic (REE-nal KOLL-ick) is an acute pain in the kidney area that is caused by blockage during the passage of a kidney stone. *Colic* means spasmodic pains in the abdomen.

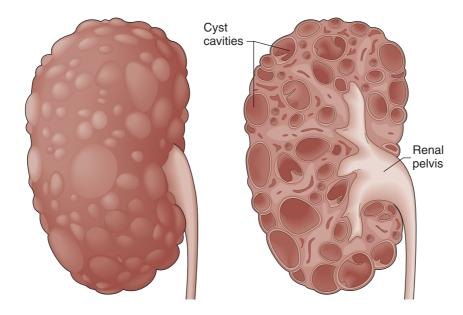

FIGURE 9.5 Polycystic kidney disease: On the left is the exterior of a kidney with polycystic disease. On the right is a cross-section through a kidney with polycystic disease.

A Wilms tumor is a malignant tumor of the kidney that occurs in young children. There is a high cure rate for this condition when this condition is treated promptly.

## **Stones**

A **stone**, also known as *calculus*, is an abnormal mineral deposit that has formed within the body (plural, *calculi*). These stones vary in size from small sand-like granules to the size of marbles and are named for the organ or tissue where they are located. In the urinary system, stones are formed when waste products in the urine crystallize.

The term **nephrolithiasis** (**nef**-roh-lih-**THIGH**-ah-sis) describes the presence of stones in the kidney (**nephr/o** means kidney, and **-lithiasis** means the presence of stones). As these stones travel with the urine, they are named for the location where they become lodged (Figure 9.6).

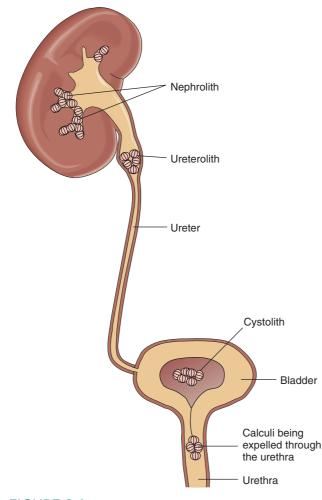

**FIGURE 9.6** Potential locations of renal calculi (stones) as they move through the urinary system.

- A nephrolith (NEF-roh-lith), also known as *renal calculus* or a *kidney stone*, is found in the kidney (nephr/o means kidney, and -lith means stone).
- A ureterolith (you-REE-ter-oh-lith) is a stone located anywhere along the ureter (ureter/o means ureter, and -lith means stone).
- A cystolith (SIS-toh-lith) is a stone located within the urinary bladder (cyst/o means bladder, and -lith means stone).

## **The Ureters**

- Hydroureter (high-droh-you-REE-ter) is the distention of the ureter with urine that cannot flow because the ureter is blocked (hydr/o means water, and -ureter means ureter) (see Figure 9.4).
- Ureterectasis (you-ree-ter-ECK-tah-sis) is the distention of a ureter (ureter means ureter, and -ectasis means enlargement).
- Ureterorrhagia (you-ree-ter-oh-RAY-jee-ah) is the discharge of blood from the ureter (ureter/o means ureter, and -rrhagia means bleeding).

## **Urinary Tract Infections**

A **urinary tract infection** (UTI) usually begins in the bladder; however, these infections can affect all, or parts, of the urinary system (Figure 9.7A). These infections occur more frequently in women because of the urethra is short and located near the openings to the vagina and rectum.

- Urethritis (you-reh-THRIGH-tis) is an inflammation of the urethra (urethr means urethra, and -itis means inflammation) (see Figure 9.7B).
- Cystitis (sis-TYE-tis) is an inflammation of the bladder (cyst mean bladder, and -itis means inflammation) (see Figure 9.7C).
- Pyelitis (pye-eh-LYE-tis) is an inflammation of the renal pelvis (pyel means renal pelvis, and -itis means inflammation) (see Figure 9.7D).
- Pyelonephritis (pye-eh-loh-neh-FRY-tis) is an inflammation of both the renal pelvis and of the kidney (pyel/o means renal pelvis, nephr means kidney, and -itis means inflammation). This is usually caused by a bacterial infection that has spread upward from the bladder (see Figure 9.7E).

## **The Urinary Bladder**

 Cystalgia (sis-TAL-jee-ah) and cystodynia both mean pain in the urinary bladder (cyst means bladder, and -algia means pain).

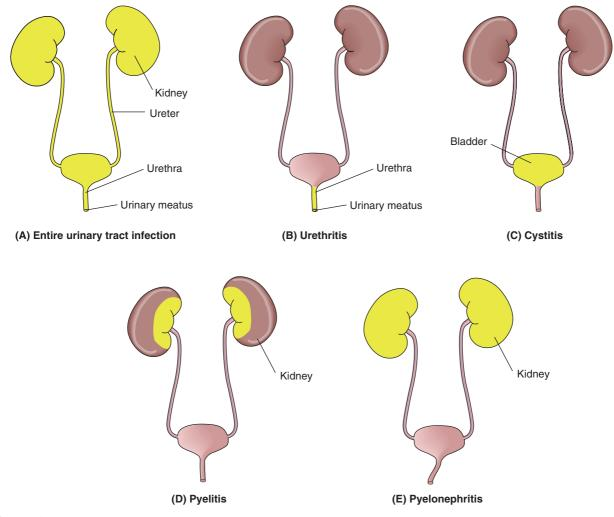

**FIGURE 9.7** Infections of the urinary tract: (A) Entire urinary tract infection; (B) Urethritis; (C) Cystitis; (D) Pyelitis; and (E) Pyelonephritis.

- A cystocele (SIS-toh-seel), also known as a *fallen bladder*, is a hernia of the bladder through the vaginal wall (cyst/o means bladder, and -cele means hernia).
- Interstitial cystitis (in-ter-STISH-al sis-TYE-tis) is a chronic inflammation within the walls of the bladder. The symptoms of this condition are similar to those of cystitis; however, they do not respond to traditional treatment. *Interstitial* means relating to spaces within a tissue or organ.
- Trigonitis (tryg-oh-NYE-tis) is an inflammation of the urinary bladder that is localized in the region of the trigone (trigon means trigone, and -itis means inflammation).
- A vesicovaginal fistula (ves-ih-koh-VAJ-ih-nahl FIStyou-lah) is an abnormal opening between the bladder and vagina that allows the constant flow of urine from the bladder into the vagina (vesic/o means bladder,

**vagin** means vagina, and **-al** means pertaining to). A *fistula* is an abnormal passage between two internal organs (Figure 9.8).

### Neurogenic Bladder

**Neurogenic bladder** (new-roh-**JEN**-ick) is a urinary problem caused by interference with the normal nerve pathways associated with urination (**neur/o** means nervous system, and **-genic** means created by).

- Depending on the type of neurological disorder causing the problem, the bladder may empty spontaneously, resulting in incontinence. As used here, *incontinence* means the inability to control the voiding of urine. In contrast, the problem can prevent the bladder from emptying at all. This results in urinary retention with overflow leakage.
- Some of the causes of this condition are a tumor of the nervous system, trauma, neuropathy, or an inflammatory

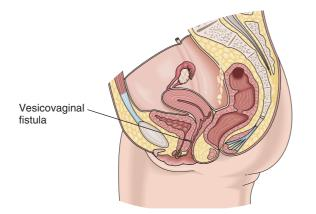

FIGURE 9.8 A vesicovaginal fistula allows urine to flow into the vagina.

condition such as multiple sclerosis. *Neuropathy* is a peripheral nervous system disorder affecting nerves anywhere except the brain or the spinal cord.

## The Urethra

- Urethrorrhagia (you-ree-throh-RAY-jee-ah) is bleeding from the urethra (urethr/o means urethra, and -rrhagia means bleeding).
- Urethrorrhea (you-ree-throh-REE-ah) is an abnormal discharge from the urethra (urethr/o means urethra, and -rrhea means flow or discharge). This condition is associated with some sexually transmitted diseases (see Chapter 14).
- Urethrostenosis (you-ree-throh-steh-NOH-sis) is narrowing of the urethra (urethr/o means urethra, and -stenosis means tightening or narrowing). This condi-

tion occurs almost exclusively in men and is often associated with prostate enlargement.

## Abnormal Urethral Openings

- Epispadias (ep-ih-SPAY-dee-as) is a congenital abnormality of the urethral opening. In the male with epispadias, the urethral opening is located on the upper surface of the penis. In the female with epispadias, the urethral opening is in the region of the clitoris.
- Hypospadias (high-poh-SPAY-dee-as) is a congenital abnormality of the urethral opening. In the male with hypospadias, the urethral opening is on the under surface of the penis. In the female with hypospadias, the urethral opening is into the vagina.
- Paraspadias (par-ah-SPAY-dee-as) is a congenital abnormality in males in which the urethral opening is on the side of the penis.

## The Prostate Gland

- Benign prostatic hypertrophy (pros-TAT-ick high-PER-troh-fee), also known as an *benign prostatic hyperplasia, enlarged prostate*, or *prostatomegaly*, is an abnormal enlargement of the prostate gland that occurs most often in men over age 50 (see Figure 9.9). This condition can make urination difficult.
   *Hypertrophy* is the general increase in bulk of a body part or organ that is not due to tumor formation.
- Prostatism (PROS-tah-tizm) is the condition of having symptoms resulting from compression or obstruction of the urethra due to benign prostatic hypertrophy

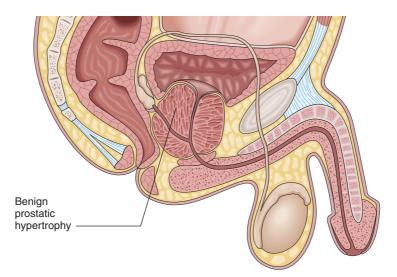

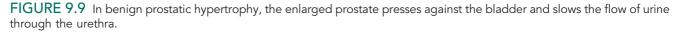

(**prostat** means prostate gland, and **-ism** means condition of). This can produce difficulties with urination and with urinary retention.

- Prostate cancer is one of the most common cancers among men. The disease can grow slowly with no symptoms, or it can grow aggressively and spread throughout the body.
- Prostatitis (pros-tah-TYE-tis) is an inflammation of the prostate gland (prostat means prostate gland, and -itis means inflammation).

## Urination

- Diuresis (dye-you-REE-sis) is the increased output of urine (diur means increasing the output of urine, and -esis means an abnormal condition).
- Dysuria (dis-YOU-ree-ah) is difficult or painful urination (dys- means painful, and -uria means urination). This condition is frequently associated with urinary tract infections.
- Enuresis (en-you-REE-sis) is the involuntary discharge of urine (en- means into, and -uresis means urination).
- Nocturnal enuresis (nock-TER-nal en-you-REE-sis) is urinary incontinence during sleep. It is also known as *bed-wetting*. *Nocturnal* means pertaining to night.
- Nocturia (nock-TOO-ree-ah) is excessive urination during the night (noct means night, and -uria means urination).
- Oliguria (ol-ih-GOO-ree-ah) means scanty urination (olig means scanty, and -uria means urination). Oliguria is the opposite of *polyuria*.
- Polyuria (pol-ee-YOU-ree-ah) means excessive urination (poly- means many, and -uria means urination).
   Polyuria is the opposite of *oliguria*.
- Urinary hesitancy is difficulty in starting a urinary stream. This condition is most common in older men with enlarged prostate glands. In younger people, the inability to urinate when another person is present is known as *bashful bladder syndrome*.
- **Urinary retention** is the inability to empty the bladder. This condition is also more common in men, and is frequently associated with an enlarged prostate gland.

### Incontinence

**Incontinence** (in-**KON**-tih-nents) means the inability to control the excretion of urine and feces.

Urinary incontinence is the inability to control the voiding of urine.

- Stress incontinence is the inability to control the voiding of urine under physical stress such as running, sneezing, laughing, or coughing.
- Overactive bladder (OAB), also known as *urge incontinence*, occurs when the detrusor muscle in the wall of the bladder is too active (see Figure 9.3).
   Symptoms can include urinary frequency, urgency, and accidental urination due to a sudden and unstoppable need to urinate.

## DIAGNOSTIC PROCEDURES OF THE URINARY SYSTEM

- Urinalysis (you-rih-NAL-ih-sis) is the examination of urine to determine the presence of abnormal elements (urin means urine, and -analysis means a study of the parts). These tests are discussed further in Chapter 15.
- A **bladder ultrasound** is the use of a handheld ultrasound transducer to measure the amount of urine remaining in the bladder after urination. A normal bladder holds between 300 and 400 ccs of urine. When more than this amount is still present after urination, the bladder is described as being distended (enlarged).
- Catheterization (kath-eh-ter-eye-ZAY-shun) is the insertion of a tube into the bladder in order to procure a sterile specimen for diagnostic purposes. It is also used to remove urine from the bladder when the patient is unable to urinate for other reasons. Another use is to place medication into the bladder.
- Cystography (sis-TOG-rah-fee) is a radiographic examination of the bladder after instillation of a contrast medium via a urethral catheter (cyst/o means bladder, and -graphy means the process of creating a picture or record). The resulting film is a *cystogram*.
- Cystoscopy (sis-TOS-koh-pee) is the visual examination of the urinary bladder using a cystoscope (cyst/o means bladder, and -scopy means visual examination) (Figure 9.10). A specialized cystoscope is also for treatment procedures such as the removal of tumors or the reduction of an enlarged prostate gland.
- An intravenous pyelogram (in-trah-VEE-nus PYE-ehloh-gram), also known as *excretory urography*, is a radiographic study of the kidneys and ureters (pyel/o means renal pelvis, and -gram means a picture or record). A contrast medium is administered intravenously to clearly define these structures in the resulting image. This examination is used to diagnose

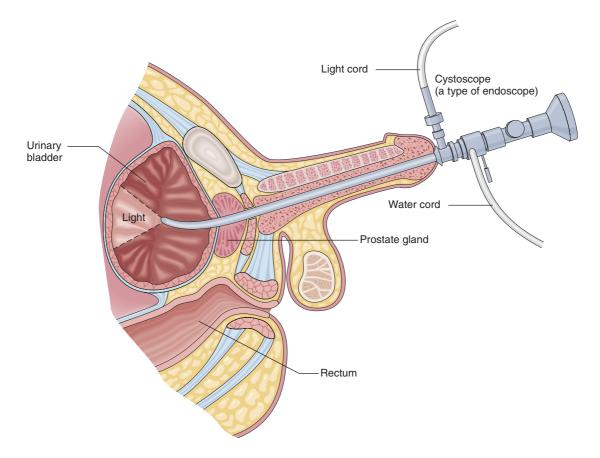

FIGURE 9.10 Use of a cystoscope to examine the interior of the bladder in a male.

changes in the urinary tract resulting from kidney stones, infections, enlarged prostate, tumors, and internal injuries after an abdominal trauma (Figure 9.11).

- Computed tomography, also known as a *CAT scan*, is more commonly used as a primary tool for evaluation of the urinary system because it can be rapidly performed and provides additional imaging of the abdomen, which may reveal other potential sources for the patient's symptoms.
- A KUB (Kidneys, Ureters, Bladder) is a radiographic study of these structures without the use of a contrast medium. This study is also referred to as a *flat-plate of the abdomen*.
- Retrograde urography is a radiograph of the urinary system taken after dye has been placed in the urethra through a sterile catheter and caused to flow upward (backward) through the urinary tract.
- Voiding cystourethrography (sis-toh-you-ree-THROGrah-fee) is a diagnostic procedure in which a fluoroscope is used to examine the flow of urine from the bladder and

through the urethra (**cyst/o** means bladder, **urethr/o** means urethra, and **-graphy** means the process of producing a picture or record). This procedure is often performed after cystography.

## Diagnostic Procedures of the Prostate Gland

- A digital rectal examination is performed on men to screen for prostate enlargement, infection, and indications of prostate cancer. As used here, the term *digital* means performed with a gloved finger placed in the rectum to palpate the prostate gland. *Palpate* means the use of the hands to examine a body part.
- The prostate-specific antigen blood test is used to screen for prostate cancer. Commonly referred to as the *PSA test*, it measures the amount of prostatespecific antigen that is present in a blood specimen. The *prostate-specific antigen* is a protein produced by the cells of the prostate gland. The higher a man's PSA level, the more likely it is that cancer is present.

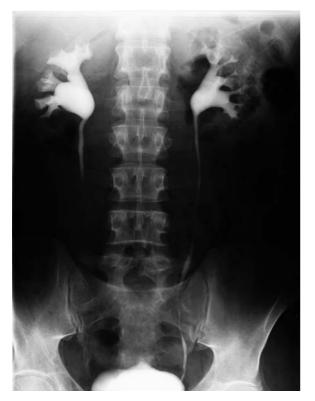

**FIGURE 9.11** An intravenous pyelogram (IVP) showing the internal structures of the kidneys and ureters.

## TREATMENT PROCEDURES OF THE URINARY SYSTEM

## **Medications**

 Diuretics (dye-you-RET-icks) are medications administered to increase urine secretion in order to rid the body of excess water and salt.

## **Dialysis**

**Dialysis** (dye-**AL**-ih-sis) is a procedure to remove waste products from the blood of a patient whose kidneys no longer function (**dia**- means complete or through, and -**lysis** means separation). The two types of dialysis in common use are hemodialysis and peritoneal dialysis.

## Hemodialysis

**Hemodialysis** (hee-moh-dye-AL-ih-sis) is the process by which waste products are filtered directly from the patient's blood (hem/o means blood, dia means complete or through, and **-lysis** means separation). Treatment is performed on a hemodialysis unit which is commonly referred to as an *artificial kidney* (Figure 9.12).

 A shunt implanted in the patient's arm is connected to the hemodialysis unit and arterial blood flows through

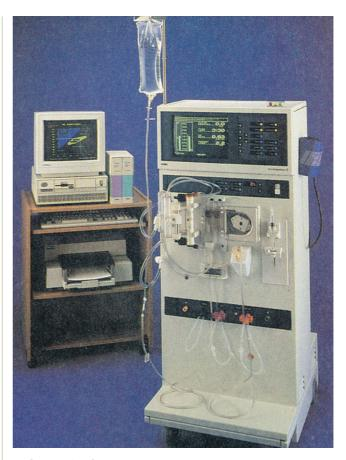

**FIGURE 9.12** In a hemodialysis unit, waste is filtered from the patient's blood. Then the filtered blood is returned to the patient's body.

the filters of the unit. A *shunt* is an artificial passage that allows the blood to flow between the body and the hemodialysis unit.

- The filters contain *dialysate*, which is a solution made up of water and electrolytes. This solution cleanses the blood by removing waste products and excess fluids. *Electrolytes* are the salts that conduct electricity and are found in the body fluid, tissue, and blood.
- The cleansed blood is returned to the body through a vein.
- These treatments each take several hours and must be repeated about three times a week.

### **Peritoneal Dialysis**

In **peritoneal dialysis** (**pehr**-ih-toh-**NEE**-al dye-**AL**-ih-sis) the lining of the peritoneal cavity acts as the filter to remove waste from the blood. The dialysate solution flows into the peritoneal cavity and the fluid is exchanged through a catheter implanted in the abdominal wall. This type of dialysis is used for renal failure and certain types of poisoning (Figure 9.13).

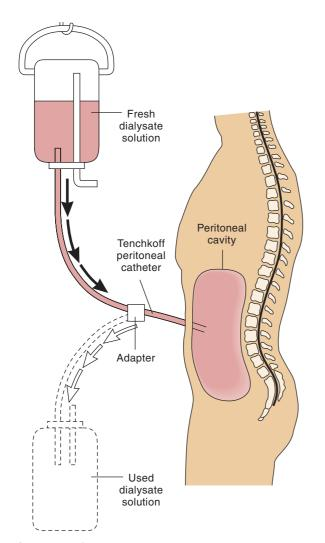

FIGURE 9.13 Peritoneal dialysis removes waste through a fluid exchange in the peritoneal cavity.

- Continuous ambulatory peritoneal dialysis provides ongoing dialysis as the patient goes about his or her daily activities. In this procedure, a dialysate solution is instilled from a plastic container worn under the patient's clothing. About every 4 hours, the used solution is drained back into this bag and the bag is discarded. A new bag is then attached, the solution is instilled, and the process continues.
- Continuous cycling peritoneal dialysis uses a machine to cycle the dialysate fluid during the night while the patient sleeps.

## **The Kidneys**

Nephrolysis (neh-FROL-ih-sis) is the freeing of a kidney from adhesions (nephr/o means kidney, and -lysis means setting free). An *adhesion* is a band of fibers that holds structures together abnormally.

- Note: The suffix -lysis means setting free; however, it also means destruction. Therefore, the term *nephrolysis* can also describe a pathologic condition in which there is the destruction of renal cells.
- A nephropexy (NEF-roh-peck-see), also known as *nephrorrhaphy*, is the surgical fixation of a floating kidney (nephr/o means kidney, and -pexy means surgical fixation).
- A nephrostomy (neh-FROS-toh-mee) is the establishment of an opening from the pelvis of the kidney to the exterior of the body (nephr means kidney and -ostomy means creating an opening). In a kidney affected by hydronephrosis, this allows bypassing of the ureter because the urine from the kidney is drained directly through the back.
- Pyeloplasty (PYE-eh-loh-plas-tee) is the surgical repair of the renal pelvis (pyel/o means the renal pelvis, and -plasty means surgical repair).
- A pyelotomy (pye-eh-LOT-oh-mee) is a surgical incision into the renal pelvis (pyel means the renal pelvis, and -otomy means surgical incision). This procedure is performed to correct an obstruction of the junction between the renal pelvis and the ureter.
- Renal transplantation, commonly known as a *kidney transplant*, is the grafting of a donor kidney into the body to replace the recipient's failed kidneys. A single transplanted kidney, from either a living or nonliving donor, is capable of adequately performing all kidney functions (Figure 9.14).

## **Removal of Kidney Stones**

- Extracorporeal shockwave lithotripsy (ESWL) is the destruction of stones with the use of high-energy ultrasonic waves traveling through water or gel (Figure 9.15). The fragments of these stones are then excreted in the urine. *Extracorporeal* means situated or occurring outside the body. Lithotripsy (LITH-oh-trip-see) means to crush a stone (lith/o means stone, and -tripsy means to crush).
- A nephrolithotomy (nef-roh-lih-THOT-oh-mee) is the surgical removal of a nephrolith (kidney stone) through an incision in the kidney (nephr/o means kidney, lith means stone, and -otomy means surgical incision).
- A percutaneous nephrolithotomy (per-kyou-TAY-nee-us nef-roh-lih-THOT-oh-mee) is performed by making a small incision in the back and inserting a nephroscope to crush and remove a kidney stone. *Percutaneous* means performed through the skin. A *nephroscope* is a specialized endoscope used in the treatment of the kidneys.

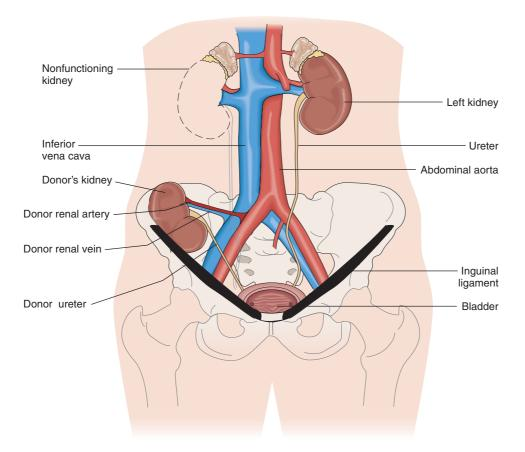

FIGURE 9.14 In a kidney transplant, the nonfunctioning kidney is not removed. Instead, the donor kidney and its associated structures are sutured into place at a lower point in the abdomen.

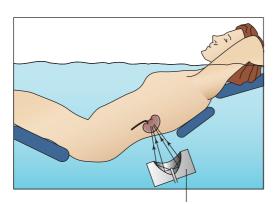

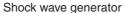

FIGURE 9.15 Lithotripsy utilizes shock waves traveling through water or a gel to destroy kidney stones.

## **The Ureters**

A ureterectomy (you-ree-ter-ECK-toh-mee) is the surgical removal of a ureter (ureter means ureter, and -ectomy means surgical removal).

- Ureteroplasty (you-REE-ter-oh-plas-tee) is the surgical repair of a ureter (ureter/o means ureter, and -plasty means surgical repair).
- Ureterorrhaphy (you-ree-ter-OR-ah-fee) is the surgical suturing of a ureter (ureter/o means ureter, and -rrhaphy means surgical suturing).

## **The Urinary Bladder**

- A cystectomy (sis-TECK-toh-mee) is the surgical removal of all or part of the urinary bladder (cyst means bladder, and -ectomy means surgical removal).
- Cystopexy (sis-toh-peck-see) is the surgical fixation of the bladder to the abdominal wall (cyst/o means bladder, and -pexy means surgical fixation).
- Cystorrhaphy (sis-TOR-ah-fee) is the surgical suturing of the bladder (cyst/o means bladder, and -rrhaphy means surgical suturing).
- A lithotomy (lih-THOT-oh-mee) is a surgical incision for the removal of a stone from the

bladder (**lith** means stone, and **-otomy** means surgical incision). This term also is used to describe a physical examination position (see Chapter 15).

## **Catheterization**

**Catheterization** is performed to withdraw urine for diagnostic purposes, to control incontinence, or to place fluid, such as a chemotherapy solution, into the bladder (Figure 9.16).

- Urethral catheterization is performed by inserting a tube along the urethra and into the bladder.
- An indwelling catheter is one that remains inside the body for a prolonged time (see Figure 9.16A).
- Suprapubic catheterization (soo-prah-PYOU-bick kath-eh-ter-eye-ZAY-shun) is the placement of a catheter into the bladder through a small incision made through the abdominal wall just above the pubic bone (see Figure 9.16B).

## **The Urethra**

- A meatotomy (mee-ah-TOT-oh-mee) is a surgical incision made in the urinary meatus to enlarge the opening (meat means meatus, and -otomy means surgical incision).
- Urethropexy (you-REE-throh-peck-see) is the surgical fixation of the urethra (urethr/o means urethra, and -pexy means surgical fixation). This procedure is usually performed to correct urinary stress incontinence.

- Urethrostomy (you-reh-THROS-toh-mee) is the surgical creation of a permanent opening between the urethra and the skin (urethr means urethra, and -ostomy means creating an opening).
- A urethrotomy (you-reh-THROT-oh-mee) is a surgical incision into the urethra for relief of a stricture (urethr means urethra, and -otomy means surgical incision).

## **Prostate Treatment**

- Ablation (ab-LAY-shun), which is the term used to describe some types of treatment of prostate cancer, describes the removal of a body part or the destruction of its function by surgery, hormones, drugs, heat, chemicals, electrocautery, or other methods.
- A **prostatectomy** (**pros**-tah-**TECK**-toh-mee) is the surgical removal of all or part of the prostate gland (**prostat** means prostate, and **-ectomy** means surgical removal). This procedure is performed to treat prostate cancer or to reduce an enlarged prostate gland.
- A *radical prostatectomy*, which is performed through the abdomen, is the surgical removal of the entire prostate gland, the seminal vesicles, and some surrounding tissues.
- A transurethral prostatectomy, also known as a *TURP*, is the removal of an overgrowth of tissue from the prostate gland through a resectoscope (Figure 9.17). A *resectoscope* is a specialized endoscopic instrument that resembles a cystoscope.

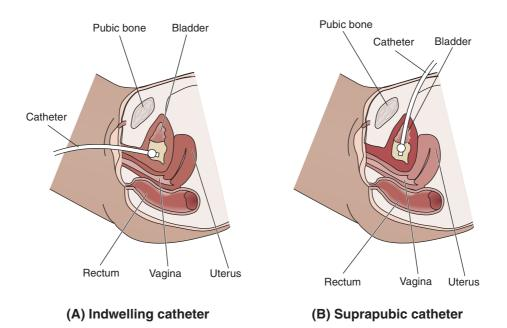

FIGURE 9.16 Types of urinary catheterization. (A) An indwelling catheter. (B) A suprapubic catheter.

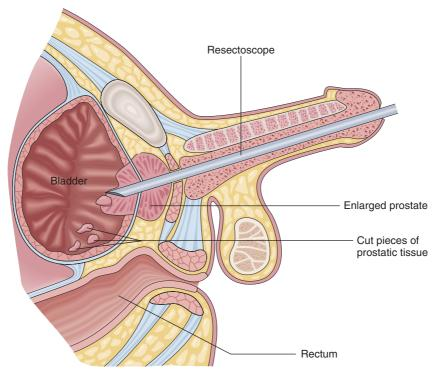

FIGURE 9.17 A transurethral prostatectomy (TURP) being performed to relieve benign prostatic hypertrophy.

 Radiation therapy and hormone therapy are additional treatments used to control prostate cancer.

## **Urinary Incontinence Treatment**

- **Kegel exercises**, which were named for Dr. Arnold Kegel, are a series of pelvic muscle exercises used to strengthen the muscles of the pelvic floor to control urinary stress incontinence in women.
- Bladder retraining is a program of urinating on a schedule with increasingly longer time intervals

between scheduled urination. The goal is to reestablish voluntary bladder control and to break the cycle of frequency, urgency, and urge incontinence.

## ABBREVIATIONS RELATED TO THE URINARY SYSTEM

Table 9.1 presents an overview of the abbreviations related to the terms introduced in this chapter. Note: To avoid errors or confusion, always be cautious when using abbreviations.

### **TABLE 9.1**

 ABBREVIATIONS RELATED TO THE URINARY SYSTEM

 benign prostatic hypertrophy = BPH
 BPH = benign prostatic hypertrophy

 catheterization = cath
 cath = catheterization

 chronic renal failure = CRF
 CRF = chronic renal failure

 cystoscopy = cysto
 cysto = cystoscopy

 intravenous pyelogram = IVP
 IVP = intravenous pyelogram

 polycystic kidney disease = PKD
 PKD = polycystic kidney disease

## LEARNING EXERCISES

## MATCHING WORD PARTS 1

Write the correct answer in the middle column.

	Definition	Correct Answer	Possible Answers
9.1.	bladder		-cele
9.2.	glomerulus		cyst/o
9.3.	hernia, tumor, cyst		glomerul/o
9.4.	kidney		lith/o
9.5.	stone, calculus		nephr/o

## MATCHING WORD PARTS 2

Write the correct answer in the middle column.

Definition	Correct Answer	Possible Answers
9.6. drooping down		-tripsy
9.7. renal pelvis		pyel/o
9.8. setting free, separation		-ptosis
9.9. surgical fixation		-pexy
9.10. to crush		-lysis

## MATCHING WORD PARTS 3

Write the correct answer in the middle column.

Definition	Correct Answer	Possible Answers
9.11. complete, through		-uria
9.12. enlargement, stretching		urethr/o
9.13. ureter		ureter/o

CHAPTER

9

9.14.	urethra		ect	asis
9.15.	urination, urine		dia	
DEFI	NITIONS			
Selec	t the correct answer and write	it on the line provided.		
9.16.	Urine is carried from the kidr	neys to the urinary bladder by	the	
	glomeruli	nephrons	urethras	ureters
9.17.	A stone in the urinary bladde	r is known as a		
	cholelith	cystolith	nephrolith	ureterolith
9.18.	The increased output of urine	e is known as	·	
	anuria	diuresis	dysuria	oliguria
9.19.	Before entering the ureters, u	rine collects in the		·
	glomeruli	renal cortex	renal pelvis	urinary bladder
9.20.	Urine leaves the bladder thro	ugh the		
	prostate	trigone	ureter	urethra
9.21.	Urine gets its normal yellow-a	amber or straw color from the	pigment known as	
	albumin	bilirubin	hemoglobin	urochrome
9.22.	In the male, the		carries both	urine and semen.
	prostate gland	renal pelvis	ureter	urethra
9.23.	A specialist who treats the ge	nitourinary system of males is	a/an	
	gynecologist	nephrologist	neurologist	urologist
9.24.	In	, the urethral opening is or	n one side of the penis.	
	epispadias	hyperspadias	hypospadias	paraspadias
9.25.	The term	describes treatment	in which a body part is remo	oved or its function is
	destroyed. This type of procee	dure is frequently used to trea	t prostate cancer.	
	ablation	adhesion	lithotomy	meatotomy

## **MATCHING STRUCTURES**

Write the correct answer in the middle column.

	Definition	Correct Answer	Possible Answers
9.26.	the opening through which urine		urethral meatus
	leaves the body		
9.27.	the portion of a nephron that is		urethra
	active in filtering urine		
9.28.	the outer layer of the kidney		ureters
9.29.	the tube from the bladder to the		renal cortex
	outside of the body		
9.30.	the tubes that carry urine from the		glomerulus
	kidney to the bladder		

## WHICH WORD?

Select the correct answer and write it on the line provided. 9.31. A surgical incision into the renal pelvis is \_\_\_\_\_\_. pyelotomy pyeloplasty 9.32. The discharge of blood from the ureter is \_\_\_\_\_\_. ureterorrhagia urethrorrhagia 9.33. The term meaning excessive urination is \_\_\_\_\_\_. incontinence polyuria 9.34. The term meaning inflammation of the bladder is \_\_\_\_\_ \_\_\_\_\_. cystitis pyelitis 9.35. The major waste product of protein metabolism is \_\_\_\_\_\_. urine urea

278	CHAPTER	9
2/0	CHAITER	/

## **SPELLING COUNTS**

Find the misspelled word in each sentence. Then write that word, spelled correctly, on the line provided.

9.36. A Williams tumor is a malignant tumor of the kidney that occurs in children.

- 9.37. Being unable to control excretory functions is known as incontinance.
- 9.38. The process of withdrawing urine from the bladder is known as catherozation.
- 9.39. Kagel exercises are a series of pelvic muscle exercises used to strengthen the muscles of the pelvic floor to control urinary stress incontinence.

9.40. A vescikovaginal fistula is an abnormal opening between the bladder and vagina.

### **ABBREVIATION IDENTIFICATION**

In the space provided, write the words that each abbreviation stands for.

9.41.	BPH	
9.42.	ESRD	
9.43.	ESWL	
9.44.	IVP	
9.45.	OAB	

## **TERM SELECTION**

Select the correct answer and write it on the line provided.

9.46.	The absence of urine formation by the kidneys is known as			
	anuria	nocturia	oliguria	polyuria
9.47.	The surgical suturing of the bl	adder is known as	·	
	cystorrhaphy	cystorrhagia	cystorrhexis	nephrorrhaphy
9.48.	The term meaning the freeing	of a kidney from adhesions i	s	- •
	nephrolithiasis	nephrolysis	nephropyosis	pyelitis
9.49.	The term meaning scanty urin	ation is		
	diuresis	dysuria	enuresis	oliguria

9.50.	The process of artificially filteri	ng waste products from the	e patient's blood is known a	15	
	diuresis	hemodialysis	homeostasis	hydroureter	
SENT	TENCE COMPLETION				
Write	the correct term on the line p	provided.			
9.51.	An inflammation of the urina	ry bladder that is localized	in the region of the trigo	ne is known	
	as				
9.52.	The condition of having a sto	ne lodged in a ureter is kr	nown as	·	
9.53.	The placement of a catheter in	nto the bladder through a s	mall incision made throug	the abdominal wall just above	
	the pubic bone is known as _			·	
9.54.	The surgical fixation of the bl	adder to the abdominal w	all is a/an		
9.55.	A/An		of the prostate (T	URP) is the removal of all or part	
	of the prostate through the u	rethra.			
Wor	Word Surgery				
Divid	e each term into its componer	nt word parts. Write these	word parts, in sequence, o	on the lines provided. When	
neces	sary use a slash (/) to indicate	a combining vowel. (You	may not need all of the li	nes provided.)	
9.56.	56. Hyperproteinuria is abnormally high concentrations of protein in the urine.				

9.57. Hydronephrosis is the dilation of the renal pelvis of one or both kidneys.

\_\_\_\_

9.58. Voiding **cystourethrography** is a diagnostic procedure in which a fluoroscope is used to examine the flow of urine from the bladder and through the urethra.

\_\_\_\_

\_\_\_\_

9.59. A **nephrolithotomy** is the surgical removal of a kidney stone through an incision in the kidney.

9.60. Lithotripsy means to crush a stone.

\_\_\_\_

\_\_\_\_\_

\_\_\_\_

\_\_\_\_\_

\_

#### 280 CHAPTER 9

## TRUE/FALSE

If the statement is true, write **True** on the line. If the statement is false, write **False** on the line.

- 9.61. \_\_\_\_\_\_ Stress incontinence is the inability to control the voiding of urine under physical stress such as running, sneezing, laughing, or coughing.
- 9.62. \_\_\_\_\_ Prostatism is a malignancy of the prostate gland.
- 9.63. \_\_\_\_\_ Urethrorrhea is bleeding from the urethra.
- 9.64. \_\_\_\_\_ Renal colic is an acute pain in the kidney area that is caused by blockage during the passage of a kidney stone.
- 9.65. \_\_\_\_\_ Acute renal failure has sudden onset and is characterized by uremia.

## **CLINICAL CONDITIONS**

Write the correct answer on the line provided.

- 9.66. Mr. Baldridge suffers from excessive urination during the night. The medical term for this
  - is \_\_\_\_\_ .
- 9.67. Rosita LaPinta inherited \_\_\_\_\_\_\_kidney disease. These cysts slowly reduce the kidney function, and this eventually leads to kidney failure.
- 9.68. Doris Volk has a chronic bladder condition involving inflammation within the wall of the bladder. This is known as \_\_\_\_\_\_.
- 9.69. John Danielson has an enlarged prostate gland. This caused narrowing of the urethra, which is known as \_\_\_\_\_\_\_\_.
- 9.70. Norman Smith was born with the opening of the urethra on the upper surface of the penis. This is known

as \_\_\_\_\_\_ .

 9.72. Roberta Gridley is scheduled for surgical repair of damage to the ureter. This procedure is

a/an \_\_\_\_\_\_.

- 9.73. When Larry's \_\_\_\_\_ blood test showed a very high PSA level, his physician was concerned about the possibility of prostate cancer.
- 9.74. Dr. Morita's patient was diagnosed as having \_\_\_\_\_\_\_, which is also known as Bright's disease. This is a type of kidney disease caused by inflammation of the glomeruli that causes red blood cells and proteins to leak into the urine.
- 9.75. Mrs. Franklin describes her condition as a floating kidney. The medical term for this condition, in which there is a downward displacement of the kidney, is \_\_\_\_\_\_.

## WHICH IS THE CORRECT MEDICAL TERM?

9.76. Acute renal failure has sudden onset and is characterized by \_\_\_\_\_\_\_. This condition can be caused by many factors, including a sudden drop in blood volume or blood pressure due to injury or surgery. anuria dysuria enuresis uremia 9.77. The term \_\_\_\_\_\_ is urinary incontinence during sleep. It is also known as bed-wetting. nocturnal enuresis overactive bladder stress incontinence urinary incontinence 9.78. The term meaning the distention of the ureter is \_\_\_\_\_ ureteritis ureterectasis ureterolith urethrostenosis 9.79. The presence of abnormally *low* concentrations of protein in the blood is known as \_\_\_\_\_ hypertrophy hyperproteinuria hypocalcemia hypoproteinemia 9.80. A specialist in diagnosing and treating diseases and disorders of the kidneys is a/an \_\_\_\_\_ gynecologist nephrologist proctologist urologist

Select the correct answer and write it on the line provided.

## CHALLENGE WORD BUILDING

These terms are *not* found in this chapter; however, they are made up of the following familiar word parts. If you need help in creating the term, refer to your medical dictionary.

cyst/o	-cele
nephr/o	-itis
pyel/o	-lysis
ureter/o	-malacia
urethr/o	-ostomy
	-otomy
	-plasty
	-ptosis
	-rrhexis
	-sclerosis

9.81. The creation of an artificial opening between the urinary bladder and the exterior of the body is

### LABELING EXERCISES

Identify the numbered items on the accompanying figure.



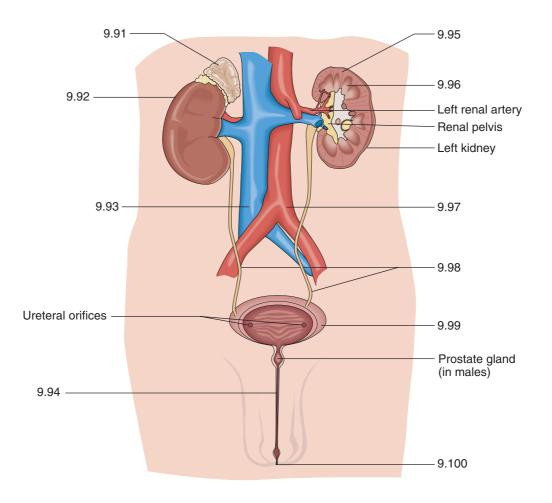

## THE HUMAN TOUCH: CRITICAL THINKING EXERCISE

The following story and questions are designed to stimulate critical thinking through class discussion or as a brief essay response. There are no right or wrong answers to these questions.

"Mom, they want me to play for the National Women's Hockey League!" Josie yelled as she ran into the living room. She had just finished practice, and the scouts had told her afterwards how impressed they were with her moves. Finally, her life long dream of winning an Olympic gold medal for Canada might actually come true! She'd had to make some sacrifices, like living at home after high school, but it looked like that would all pay off. As soon as she saw the looks on the faces of her parents, her smile disappeared.

"Honey, we just got back from the doctor. It turns out that your brother's recurrent bouts of pyelonephritis have led to irreversible renal damage. The nephrologist is recommending that Xavier have a kidney transplant," her mom explained with a pained look. "We know that he has a better chance if he has a related donor, but he could always go on hemodialysis and wait for a cadaver donor ..."

Josie saw her dreams of a hockey career fade away. After Xavier's third bout with nephrotic syndrome, the whole family had been tested for compatibility in case he needed a transplant. Josie was the only one with a positive cross-match. The doctors had explained to her then what it would mean if she decided to donate one of her kidneys, but Josie had brushed it off, assuming that her brother would get better. Now the voices of the doctors came back to her. "No contact sports after a nephrectomy," she heard them say, "There's too big a risk of rupturing the remaining kidney."

Josie was faced with the toughest decision of all: she loved Xavier, but hockey was her life.

#### **Suggested Discussion Topics**

- 1. Discuss the long-term repercussions of being a living organ donor.
- **2.** Imagine that you are Josie's mom or dad and one of your children has the opportunity to save the life of another one of your children. Would you encourage him or her to donate an organ?
- **3.** If Josie decides to donate her kidney and then later chooses to continue playing hockey, what advice should her parents give her?
- 4. What options might be open to Josie's brother other than having his sister donate a kidney?

# The Nervous System

## Overview of Structures, Combining Forms, and Functions

## OF THE NERVOUS SYSTEM

Major Structures	Related Combining Forms	PRIMARY FUNCTIONS
Brain	cerebr/o, encephal/o	Coordinates all body activities by receiv- ing and transmitting messages throughout the body.
Spinal Cord	myel/o	Transmits nerve impulses between the brain, arms and legs, and lower part of the body.
Nerves	neur/i, neur/o	Receive and transmit messages to and from all parts of the body.
Sensory Organs and Receptors		Receive external stimulation and transmit these stimuli to the sensory neurons.
Eyes (sight)		See Chapter 11.
Ears (hearing)		See Chapter 11.
Nose (smell)		See Chapter 7.
Skin (touch)		See Chapter 12.
Tongue (taste)		See Chapter 8.

## **W**OCABULARY RELATED TO THE NERVOUS SYSTEM

This list contains essential word parts and medical terms for this chapter. These terms are pronounced on the student StudyWARE<sup>TM</sup> CD-ROM and Audio CDs that are available for use with this text. These and the other important **primary terms** are shown in boldface throughout the chapter. *Secondary terms*, which appear in *orange* italics, clarify the meaning of primary terms.

out the chapter. Secondary terms, which appear in	☐ dura mater (DOO-rah MAH-ter)
orange italics, clarify the meaning of primary terms.	☐ <b>dyslexia</b> (dis- <b>LECK</b> -see-ah)
	c echoencephalography (eck-oh-en-sef-ah-LOG-
Word Parts	rah-fee)
Caus/o	electroencephalography (ee-leck-troh-en-sef-ah-
	LOG-rah-fee)
contus/o	encephalitis (en-sef-ah-LYE-tis)
—	epidural anesthesia (ep-ih-DOO-ral an-es-THEE
<pre>encephal/o -esthesia</pre>	zee-ah)
esthet/o	epilepsy (EP-ih-lep-see)
—	factitious disorder (fack-TISH-us)
□ -graphy	Guillain-Barré syndrome (gee-YAHN-bah-RAY
□ klept/o	SIN-drohm)
<ul> <li>mania</li> <li>mening/o</li> </ul>	hallucination (hah-loo-sih-NAY-shun)
	hemorrhagic stroke (hem-oh-RAJ-ick)
myel/o	hydrocephalus (high-droh-SEF-ah-lus)
neur/i, neur/o	hyperesthesia (high-per-es-THEE-zee-ah)
- phobia	hypochondriasis (high-poh-kon-DRY-ah-sis)
<pre>psych/o</pre>	<b>ischemic stroke</b> (iss- <b>KEE</b> -mick)
	🗌 lethargy (LETH-ar-jee)
Marker I Tamar	<b>meningitis</b> (men-in-JIGH-tis)
Medical Terms	<b>meningocele</b> (meh-NING-goh-seel)
acrophobia (ack-roh-FOH-bee-ah)	<b>migraine headache</b> (MY-grayn)
Alzheimer's disease (ALTZ-high-merz)	<b>multiple sclerosis</b> (skleh- <b>ROH</b> -sis)
amyotrophic lateral sclerosis (ah-my-oh-	<b>myelitis</b> (my-eh-LYE-tis)
TROH-fick)	myelography (my-eh-LOG-rah-fee)
anesthetic (an-es-THET-ick)	narcolepsy (NAR-koh-lep-see)
anesthetist (ah-NES-theh-tist)	neurotransmitters (new-roh-trans-MIT-erz)
anxiety disorders	obsessive-compulsive disorder
autism (AW-tizm)	🗌 panic attack
Bell's palsy	🔲 paresthesia (pair-es-THEE-zee-ah)
carotid ultrasonography (ul-trah-son-OG-rah-fee)	Parkinson's disease
🗌 causalgia (kaw-ZAL-jee-ah)	peripheral neuropathy (new-ROP-ah-thee)
cerebral contusion (SER-eh-bral kon-TOO-zhun)	posttraumatic stress disorder
cerebral palsy (SER-eh-bral PAWL-zee)	Reye's syndrome
cerebrovascular accident (ser-eh-broh-VAS-	schizophrenia (skit-soh-FREE-nee-ah)
kyou-lar)	🔲 sciatica (sigh-AT-ih-kah)
cervical radiculopathy (rah-dick-you-LOP-ah-thee)	shaken baby syndrome
<b>claustrophobia</b> (klaws-troh-FOH-bee-ah)	Syncope (SIN-koh-pee)
cognition (kog-NISH-un)	☐ trichotillomania (trick-oh-till-oh-MAY-nee-ah)
🗌 coma (KOH-mah)	trigeminal neuralgia (try-JEM-ih-nal new-
concussion (kon-KUSH-un)	RAL-jee-ah)

□ cranial hematoma (hee-mah-TOH-mah)

delirium tremens (dee-LIR-ee-um TREE-mens)

☐ **delirium** (dee-**LIR**-ee-um)

delusion (dee-LOO-zhun)

dementia (dee-MEN-shee-ah)

## BJECTIVES

On completion of this chapter, you should be able to:

- 1. Describe the functions and structures of the nervous system.
- 2. Identify the major divisions of the nervous system and describe the structures of each by location and function.
- 3. Identify the medical specialists who treat disorders of the nervous system.
- 4. Recognize, define, spell, and pronounce terms related to the pathology and the diagnostic and treatment procedures of the nervous system.
- 5. Recognize, define, spell, and pronounce terms related to the pathology and the diagnostic and treatment procedures of mental health disorders.

## FUNCTIONS OF THE NERVOUS SYSTEM

The nervous system, with the brain as its center, coordinates and controls all bodily activities. When the brain ceases functioning, the body dies.

## STRUCTURES OF THE NERVOUS SYSTEM

The major structures of the nervous system are the nerves, brain, spinal cord, and sensory organs. The sensory organs, which are the eyes, ears, nose, skin, and tongue, are discussed in other chapters.

## **Divisions of the Nervous System**

For descriptive purposes, the nervous system is divided into two primary parts: the central and peripheral nervous systems (see Figure 10.1).

- The central nervous system (CNS) includes the brain and spinal cord. The functions of the central nervous system are to receive and process information, and to regulate all bodily activity.
- The peripheral nervous system (PNS) includes the 12 pairs of cranial nerves extending from the brain and the 31 pairs of peripheral spinal nerves extending outward from the spinal cord. The function of the peripheral nervous system is to transmit nerve signals to, and from, the central nervous system.

## **The Nerves**

A **nerve** is one or more bundles of neurons that connect the brain and the spinal cord with other parts of the body.

A **tract** is a bundle or group of nerve fibers located within the brain or spinal cord.

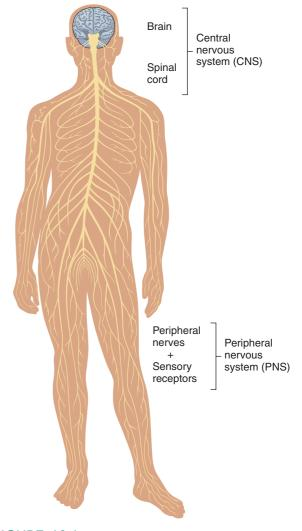

**FIGURE 10.1** The structural organization of the central and peripheral nervous systems.

- Ascending nerve tracts carry nerve impulses *toward* the brain.
- **Descending nerve tracts** carry nerve impulses *away from* the brain.
- A ganglion (GANG-glee-on) is a nerve center made up of a cluster of nerve cell bodies outside the central nervous system (plural, *ganglia* or *ganglions*). Note: The term ganglion also describes a benign, tumor-like cyst.
- The term innervation (in-err-VAY-shun) means the supply of nerves to a specific body part.
- A plexus (PLECK-sus) is a network of intersecting spinal nerves (plural, *plexuses*) (see Figure 10.9). This term also describes a network of intersecting blood or lymphatic vessels.
- Receptors are sites in the sensory organs (eyes, ears, skin, nose, and taste buds) that receive external stimulation. The receptors send the stimulus through the sensory neurons to the brain for interpretation.
- A stimulus is anything that excites (activates) a nerve and causes an impulse (plural, *stimuli*). An *impulse* is a wave of excitation transmitted through nerve fibers and neurons.

## **The Reflexes**

A **reflex** (**REE**-flecks) is an automatic, involuntary response to some change, either inside or outside the body. Examples of reflex actions include:

- Changes in the heart rate, breathing rate, and blood pressure.
- Coughing and sneezing.

Responses to painful stimuli.

Deep tendon reflexes are discussed in Chapter 4.

## The Neurons

**Neurons** (**NEW**-ronz) are the basic cells of the nervous system that allow different parts of the body to communicate with each other.

- The body has billions of neurons carrying nerve impulses throughout the body via an electrochemical process. This process creates patterns of neuron electrical activity known as *brain waves*. Different types of brain waves are produced during periods of intense activity, rest, and sleep.
- The three types of neurons are described according to their function. The system of naming the neurons is summarized in Table 10.1. The *memory aid* A-C-E will help you remember their names, and S-A-M will help you remember their functions.

## **Neuron Parts**

Each neuron consists of a cell body, several dendrites, a single axon, and terminal end fibers (Figure 10.2).

- The dendrites (DEN-drytes) are the root-like processes that receive impulses and conduct them to the cell body. A *process* is a structure that extends out from the cell body.
- The axon (ACK-son) is a process that extends away from the cell body and conducts impulses away from the nerve cell. An axon can be more than three feet long. Many, but not all, axons are protected by a myelin sheath, which is a white fatty tissue covering.

### **TABLE 10.1**

TYPES OF NEURONS AND THEIR FUNCTIONS

Types of Neurons	Neuron Functions
"ACE"	"SAM"
Afferent neurons (AF-er-ent) Afferent means toward.	Also known as <u>sensory neurons</u> , these neurons emerge from sensory organs and the skin to carry the impulses from the sensory organs <i>toward</i> the brain and spinal cord.
Connecting neurons	Also known as associative neurons, these neurons link sensory and motor neurons.
<b>Efferent neurons</b> ( <b>EF</b> -er-ent) Efferent means away from.	Also known as motor neurons, these neurons carry impulses away from the brain and spinal cord and toward the muscles and glands.

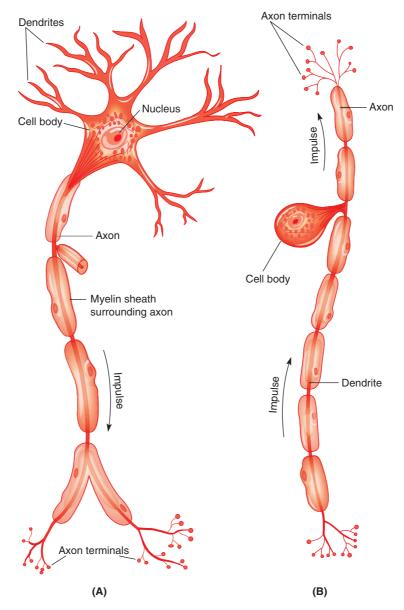

FIGURE 10.2 The structure of two type of neurons. (A) Motor neurons. (B) Sensory neurons.

- Terminal end fibers are the branching fibers at the end of the axon that lead the nervous impulse from the axon to the synapse.
- A synapse (SIN-apps) is the space between two neurons or between a neuron and a receptor organ.
   A single neuron can have a few, or several hundred, synapses.

## **Neurotransmitters**

**Neurotransmitters** (new-roh-trans-MIT-erz) are chemical substances that make it possible for messages to cross from the synapse of a neuron to the target receptor. There are between 200 and 300 known neurotransmitters, and each has a specialized function. Examples of neurotransmitters and their roles are shown below.

- Acetylcholine is released at some synapses in the spinal cord and at neuromuscular junctions; it influences muscle action.
- Dopamine is released within the brain. It is believed to be involved in mood and thought disorders and in abnormal movement disorders such as Parkinson's disease.
- *Endorphins* are naturally occurring substances that are produced by the brain to help relieve pain.
- Norepinephrine, which is released at synaptic nerve endings, responds to hypotension and physical stress.

Serotonin, which is released in the brain, has roles in sleep, hunger, and pleasure recognition. It is also sometimes linked to mood disorders.

## **Glial Cells**

**Glial cells** provide support and protection for neurons, and their four main functions are: (1) to surround neurons and hold them in place, (2) to supply nutrients and oxygen to neurons, (3) to insulate one neuron from another, and (4) to destroy and remove dead neurons.

## The Myelin Sheath

A **myelin sheath** (**MY**-eh-lin) is the protective covering made up of glial cells. This white sheath forms the white matter of the brain, and covers some parts of the spinal cord and the axon of most peripheral nerves (see Figure 10.2).

- The portion of the nerve fibers that are myelinated are known as *white matter*. The term *myelinated* means having a myelin sheath. It is the color of this covering that makes these fibers white.
- The portion of the nerve fibers that are unmyelinated are known as gray matter. The term unmyelinated means

lacking a myelin sheath. It is the lack of the myelin sheath that creates the gray color of the brain and spinal cord.

## THE CENTRAL NERVOUS SYSTEM

The **central nervous system** is made up of the brain and spinal cord. These structures are protected externally by the bones of the cranium and the vertebrae of the spinal column, which are discussed in Chapter 3. Within these bony structures, the brain and spinal cord are further protected by the meninges and the cerebrospinal fluid (Figure 10.3).

## **The Meninges**

The **meninges** (meh-**NIN**-jeez) are the system of membranes that enclose the brain and spinal cord of the central nervous (singular *meninx*). The meninges consist of three layers of connective tissue. These are the dura mater, arachnoid membrane, and the pia mater (see Figure 10.3).

## The Dura Mater

The **dura mater** (**DOO**-rah **MAH**-ter) is the thick, tough, outermost membrane of the meninges. *Dura* means hard, and *mater* means mother.

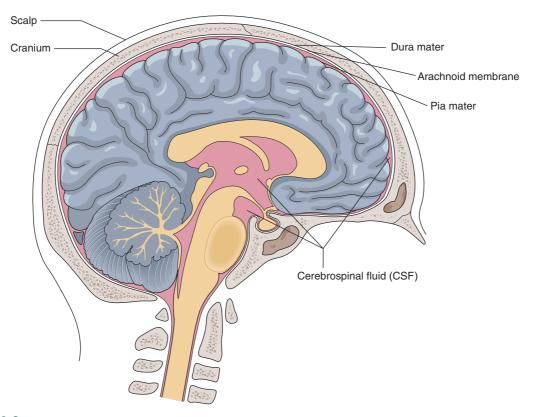

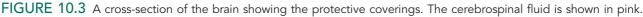

- The inner surface of cranium (skull) is lined with dura mater.
- The inner surface of the vertebral column is known as the *epidural space*. This space, which is located between the walls of the vertebral column and the dura mater of the meninges, contains fat and supportive connective tissues to cushion the dura mater.
- In both the skull and vertebral column, the *subdural space* is located between the dura mater and the arachnoid membrane.

## The Arachnoid Membrane

The **arachnoid membrane** (ah-**RACK**-noid), which resembles a spider web, is the second layer of the meninges and is located between the dura mater and the pia mater. *Arachnoid* means having to do with spiders.

- The arachnoid membrane is loosely attached to the other meninges to allow space for fluid to flow between the layers.
- The *subarachnoid space*, which is located below the arachnoid membrane and above the pia mater, contains cerebrospinal fluid.

## The Pia Mater

The **pia mater** (**PEE**-ah **MAH**-ter), which is the third layer of the meninges, is located nearest to the brain and spinal cord. It consists of delicate connective tissue that contains a rich supply of blood vessels. *Pia* means tender or delicate, and *mater* means mother.

## **Cerebrospinal Fluid**

**Cerebrospinal fluid** (**ser**-eh-broh-**SPY**-nal), also known as *spinal fluid*, is produced by special capillaries within the four ventricles located in the middle region of the cerebrum (see Figures 10.3 and 10.4). Cerebrospinal fluid is a clear, colorless, and watery fluid that flows throughout the brain and around the spinal cord. The functions of this fluid are to:

- Cool and cushion these organs from shock or injury.
- Nourish the brain and spinal cord by transporting nutrients and chemical messengers to these tissues.

## The Parts of the Brain

The brain parts are shown in Figures 10.4 through 10.7. The body functions that are controlled by these brain parts are

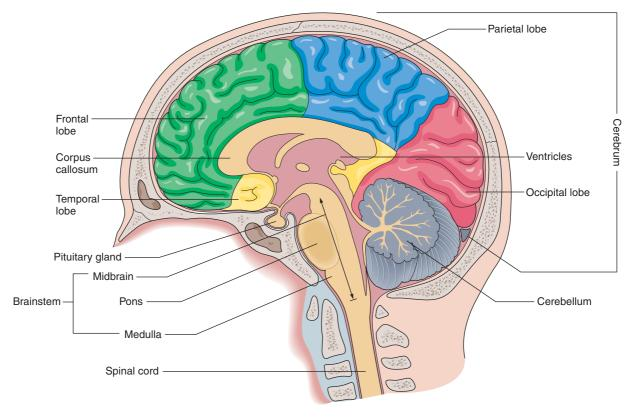

FIGURE 10.4 A cross-section showing the major parts of the brain.

summarized in Table 10.2. Notice that the functions most essential to the support of life are located within the most protected portions of the brain.

## **The Cerebrum**

The **cerebrum** (seh-**REE**-brum) is the largest and uppermost portion of the brain. It is responsible for all thought, judgment, memory, and emotion, as well as for controlling and integrating motor and sensory functions. Note that *cerebrum* and *cerebellum* are similar words, but refer to very different parts of the brain. Memory aid: The cere*bel*lum is *bel*ow the cerebrum.

- The term cerebral (SER-eh-bral) means pertaining to the cerebrum or to the brain (cerebr means brain, and -al means pertaining to).
- The *cerebral cortex*, which is made up of gray matter, is the outer layer of the cerebrum and is arranged in deep folds known as fissures. As used here, a *fissure* is a normally occurring deep groove. Skin fissures, which are crack-like sores, are discussed in Chapter 12.

## The Cerebral Hemispheres

The cerebrum is divided to create two **cerebral hemispheres** that are connected at the lower midpoint by the *corpus callosum* (Figure 10.5).

- The *left cerebral hemisphere* controls the majority of functions on the right side of the body. An injury to the left hemisphere produces sensory and motor deficits on the right side of the body.
- The *right cerebral hemisphere* controls most of functions on the left side of the body. An injury to the right hemisphere produces sensory and motor deficits on the left side of the body.
- The crossing of nerve fibers that makes this arrangement possible occurs in the brain stem (see Figure 10.4).

## **The Cerebral Lobes**

Each cerebral hemisphere is subdivided to create pairs of **cerebral lobes**. Each lobe is named for the bone of the cranium that covers it (Figure 10.6).

The *frontal lobe* controls skilled motor functions, memory, and behavior.

### **TABLE 10.2**

#### BRAIN PARTS AND THEIR FUNCTIONS

Functions
Controls the highest level of thought, including judg- ment, memory, association, and critical thinking. It also processes sensations and controls all voluntary muscle activity.
Relays sensory stimuli from the spinal cord and midbrain to the cerebral cortex. The thalamus suppresses some stimuli and magnifies others.
Controls vital bodily functions (Table 10.3).
Coordinates muscular activity and balance for smooth and steady movements.
Controls the functions necessary for survival (breathing, digestion, heart rate, and blood pressure), and for arousal (being awake and alert).

medulla

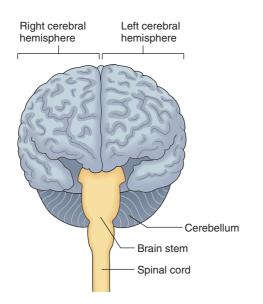

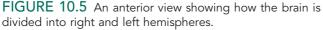

- The *parietal lobe* receives and interprets nerve impulses from sensory receptors in the tongue, skin, and muscles.
- The *occipital lobe* controls eyesight.
- The *temporal lobe* controls the senses of hearing and smell, and the ability to create, store, and access new information.

## The Thalamus

The **thalamus** (**THAL**-ah-mus), which is located below the cerebrum, produces sensations by relaying impulses to and from the cerebrum and the sense organs of the body (Figure 10.7).

## **TABLE 10.3**

**REGULATORY FUNCTIONS OF THE HYPOTHALAMUS** 

## **1.** Regulates and integrates the autonomic nervous system, including controlling heart rate, blood pressure, respiratory rate, and digestive tract activity.

- 2. Regulates emotional responses, including fear and pleasure.
- 3. Regulates body temperature.
- 4. Regulates food intake by controlling hunger sensations.
- 5. Regulates water balance by controlling thirst sensations.
- 6. Regulates sleep-wakefulness cycles.
- 7. Regulates the pituitary gland and endocrine system activity (see Chapter 13).

## The Hypothalamus

The **hypothalamus** (**high**-poh-**THAL**-ah-mus) is located below the thalamus (see Figure 10.7). The seven major regulatory functions of the hypothalamus are summarized in Table 10.3.

## The Cerebellum

The **cerebellum** (**ser**-eh-**BELL**-um) is the second-largest part of the brain. It is located at the back of the head below the posterior portion of the cerebrum (see Figures 10.4–10.7).

- The cerebellum receives incoming messages regarding movement within joints, muscle tone, and positions of the body. From here, messages are relayed to the different parts of the brain that control the motions of skeletal muscles.
- The general functions of the cerebellum are to produce smooth, coordinated movements, to maintain equilibrium, and to sustain normal postures.

## **The Brainstem**

The **brainstem** is the stalk-like portion of the brain that connects the cerebral hemispheres with the spinal cord. It is made up of three parts: the midbrain, pons, and medulla (see Figures 10.3 and 10.7).

- The midbrain and pons (PONZ) provide conduction pathways to and from the higher and lower centers in the brain. They also control reflexes for movements of the eyes and head in response to visual and auditory stimuli. (*Pons* is the Latin word for bridge.)
- The medulla (meh-DULL-ah), which is located at the lowest part of the brainstem, is connected to the spinal cord. It controls basic survival functions, including the

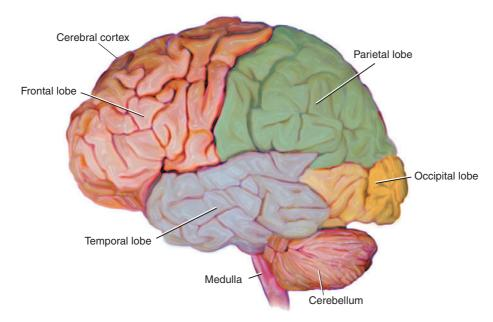

FIGURE 10.6 A left lateral view of the exterior of the brain showing the four cerebral lobes plus the medulla and the cerebellum.

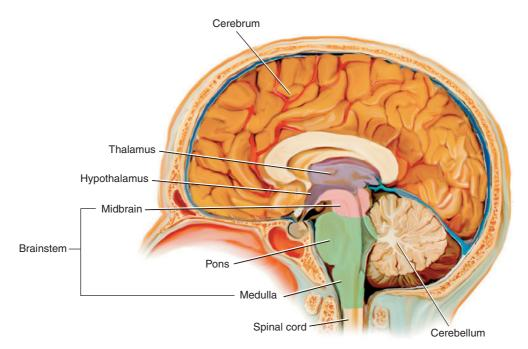

FIGURE 10.7 A schematic representation of the inner structures of the brain.

muscles that make possible respiration, heart rate, and blood pressure, as well as reflexes for coughing, sneezing, swallowing, and vomiting.

## **The Spinal Cord**

The **spinal cord** is a long, fragile tube-like structure that begins at the end of the brain stem and continues

down almost to the bottom of the spinal column (see Figure 10.1).

- The spinal cord contains all the nerves that affect the limbs and lower part of the body, and serves as the pathway for impulses traveling to and from the brain.
- The spinal cord is surrounded and protected by cerebrospinal fluid and the meninges.

## THE PERIPHERAL NERVOUS SYSTEM

The **peripheral nervous system** consists of the 12 pairs of cranial nerves that extend from the brain, plus 31 pairs of spinal nerves that extending from the spinal cord. *Peripheral* means pertaining to body parts that are away from the center of the body.

Three types of specialized peripheral nerves transmit signals to and from the central nervous system. These are autonomic, sensory, and somatic nerve fibers.

- Autonomic nerve fibers carry instructions to the organs and glands and from the autonomic nervous system.
- Sensory nerve fibers receive external stimuli, such as how something feels, and transmit this information to the brain where it is interpreted. Somatic nerve fibers, which are also known as motor nerve fibers, convey

information that controls the body's voluntary muscular movements.

## **The Cranial Nerves**

The 12 pairs of **cranial nerves** originate from the undersurface of the brain. The two nerves of a pair are identical in function and structure, and each nerve of a pair serves half of the body.

These cranial nerves are identified by Roman numerals and are named for the area or function they serve (Figure 10.8).

## **The Peripheral Spinal Nerves**

The 31 pairs of **peripheralspinal nerves** are grouped together, and named, based on the region of the body they innervate, as shown in Figure 10.9.

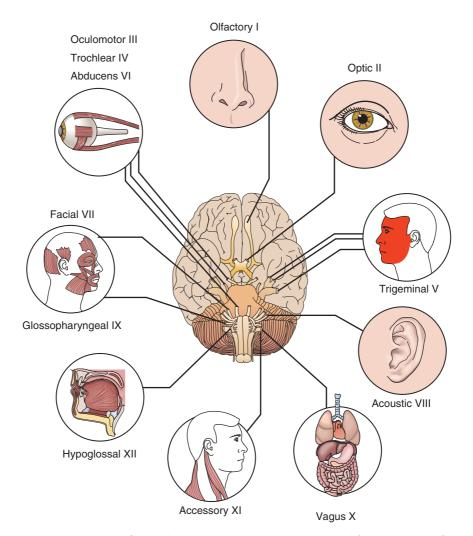

FIGURE 10.8 Cranial nerves are identified with Roman numerals and are named for the area, or function, they serve.

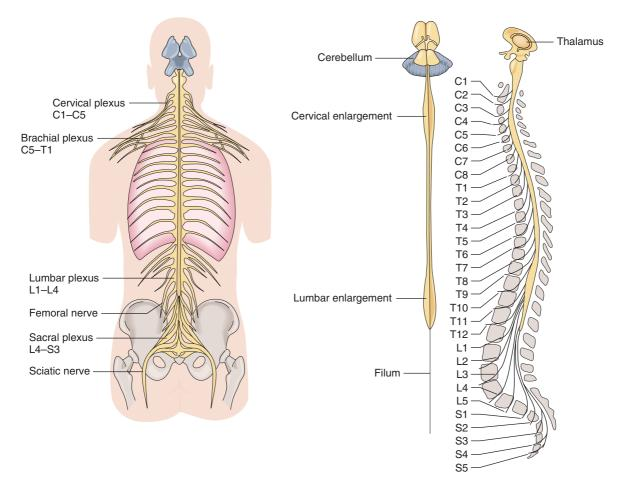

FIGURE 10.9 The spinal cord and nerves. Most spinal cord plexuses are named for the corresponding vertebrae.

- Within each region, the nerves are referred to by number. The cervical nerves are C1-C8, the thoracic nerves are T1-T12, the lumbar nerves are L1-L5, and the sacral nerves are S1-S5.
- Spinal nerves sometimes join with others to form a plexus to innervate a certain area. The lumbar plexus, as shown in Figure 10.9, is made up of the first four lumbar nerves (L1–L4) and serves the lower back.

## THE AUTONOMIC NERVOUS SYSTEM

The **autonomic nervous system**, which is organized into two divisions, controls the involuntary actions of the body such as the functioning of internal organs (Figures 10.10 and 10.11). In order to maintain homeostasis within the body, each division balances the activity of the other division. *Homeostasis* is the process of maintaining the constant internal environment of the body.

The sympathetic nervous system prepares the body for emergencies and stress by increasing the breathing rate, heart rate, and blood flow to muscles (Figure 10.10). The parasympathetic nervous system returns the body to normal after a response to stress (Figure 10.11). It also maintains normal body functions during ordinary circumstances that are not emotionally or physically stressful.

## MEDICAL SPECIALTIES RELATED TO THE NERVOUS SYSTEM

- An anesthesiologist (an-es-thee-zee-OL-oh-jist) is a physician who specializes in administering anesthetic agents before and during surgery (an- means without, esthesi means feeling, and -ologist means specialist).
- An anesthetist (ah-NES-theh-tist) is a medical professional who specializes in administering anesthesia, but is not a physician, for example, a nurse anesthetist (an- means without, esthet means feeling, and -ist means specialist).
- A neurologist (new-ROL-oh-jist) is a physician who specializes in diagnosing and treating diseases and disorders of the nervous system (neur means nerve, and -ologist means specialist).

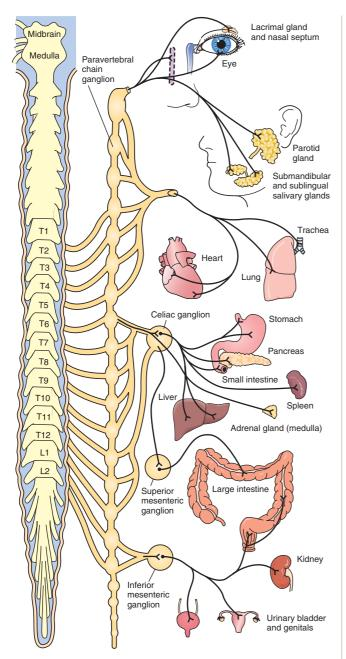

**FIGURE 10.10** The nerve pathways of the sympathetic division of the autonomic nervous system.

- A **neurosurgeon** is a physician who specializes in surgery of the nervous system.
- A psychiatrist (sigh-KYE-ah-trist) is a physician who specializes in diagnosing and treating chemical dependencies, emotional problems, and mental illness (psych means mind, and -iatrist means specialist).
- A psychologist (sigh-KOL-oh-jist) holds an advanced degree, but is not a medical doctor (MD). This specialist evaluates and treats emotional problems and mental illness (psych means mind, and -ologist means specialist).

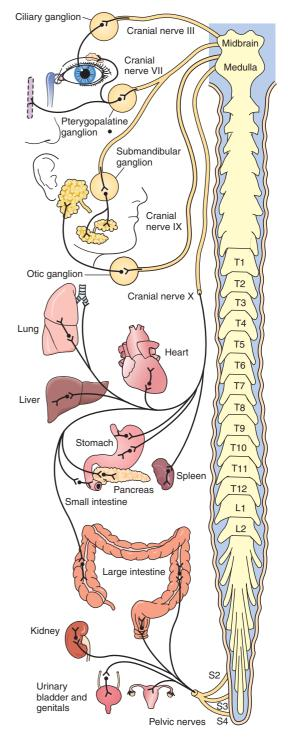

**FIGURE 10.11** The nerve pathways of the parasympathetic division of the autonomic nervous system.

## PATHOLOGY OF THE NERVOUS SYSTEM

## The Head and Meninges

Cephalalgia (sef-ah-LAL-jee-ah), also known as a *headache*, is pain in the head (cephal means head, and -algia means pain).

- A migraine headache (MY-grayn), which can be preceded by a warning aura, is characterized by throbbing pain on one side of the head. As used here, a *warning aura* is a sensation perceived by the patient that precedes a migraine. These headaches, which affect primarily women, are accompanied by nausea, vomiting, and sensitivity to light or sound.
- Cluster headaches are intensely painful headaches that affect one side of the head and may be associated with tearing of the eyes and nasal congestion. These headaches, which affect primarily men, are named for their repeated occurrence in groups or clusters.
- An encephalocele (en-SEF-ah-loh-seel), also known as a *craniocele*, is a congenital herniation of brain tissue through a gap in the skull (encephal/o means brain, and -cele means hernia). *Congenital* means present at birth, and *herniation* means protrusion of a structure from its normal position. Compare this with a *meningocele*.
- A meningocele (meh-NING-goh-seel) is the congenital herniation of the meninges through a defect in the skull or spinal column (mening/o means meninges, and -cele means hernia). Compare this with an *encephalocele*.
- Hydrocephalus (high-droh-SEF-ah-lus) is a condition in which excess cerebrospinal fluid accumulates in the ventricles of the brain (hydr/o means water, cephal means head, and -us is a singular noun ending). This condition can occur at birth or develop later on in life from obstructions related to meningitis, brain tumors, or other causes.
- Meningitis (men-in-JIGH-tis) is an inflammation of the meninges of the brain and spinal cord (mening means meninges, and -itis means inflammation). This condition, which can be fatal, is usually caused by a bacterial or viral infection and is characterized by fever, vomiting, intense headache, and a stiff neck. Compare with *encephalitis*.

#### **Disorders of the Brain**

- Alzheimer's disease (ALTZ-high-merz) is a group of disorders involving the parts of the brain that control thought, memory, and language. It is marked by progressive deterioration that affects both the memory and reasoning capabilities of an individual.
- The term cognition (kog-NISH-un) describes the mental activities associated with thinking, learning, and memory. *Mild cognitive impairment* is a memory

disorder, usually associated with recently acquired information, that may be an early predictor of Alzheimer's disease.

- Dementia (dee-MEN-shee-ah) is a slowly progressive decline in mental abilities, including memory, thinking, and judgment, that is often accompanied by personality changes.
- Encephalitis (en-sef-ah-LYE-tis), which is an inflammation of the brain, can be caused by a viral infection such as rabies (encelphal means brain, and -itis means inflammation). Compare with *meningitis*.
- Parkinson's disease (PD) is a chronic, degenerative central nervous disorder characterized by fine muscle tremors, rigidity, and a slow or shuffling gait. *Gait* describes the manner of walking. This slow or shuffling gait is caused by the gradually progressive loss of control over movements due to inadequate levels of the neurotransmitter dopamine in the brain.
- Reye's syndrome (RS) is a potentially serious or deadly disorder in children that is characterized by vomiting and confusion. This syndrome usually follows a viral illness in which the child was treated with aspirin.
- Tetanus (TET-ah-nus), also known as *lockjaw*, is an acute and potentially fatal infection of the central nervous system caused by a toxin produced by the tetanus bacteria. Tetanus can be prevented through immunization. Without this protection, this condition is typically acquired through a deep puncture wound.

#### **Brain Injuries**

- Amnesia (am-NEE-zee-ah) is a memory disturbance characterized by a total or partial inability to recall past experiences. This condition can be caused by a brain injury, illness, or a psychological disturbance.
- A concussion (kon-KUSH-un) is a violent shaking up or jarring of the brain (concuss means shaken together, and -ion means condition or state of). A concussion may result in a temporary loss of awareness and function. Compare with a *cerebral contusion*.
- A cerebral contusion (SER-eh-bral kon-TOO-zhun) is the bruising of brain tissue as the result of a head injury that causes the brain to bounce against the rigid bone of the skull (contus means bruise, and -ion means condition). Compare with *concussion*.
- A cranial hematoma (hee-mah-TOH-mah) is a collection of blood trapped in the tissues of the brain (hemat means blood, and -oma means tumor).

Named for their location, the types of cranial hematomas include an *epidural hematoma* located above the dura mater or a *subdural hematoma*, which is located below the dura mater (Figure 10.12).

#### **Traumatic Brain Injury**

A **traumatic brain injury** is a blow to the head or a penetrating head injury that damages the brain. Not all blows to the head result in damage to the brain. When an injury does occur, it can range from mild, with only a brief change in mental status, to severe, with longer lasting effects.

- The term *coup* describes an injury occurring within the skull near the point of impact, such as hitting the windshield in an auto accident. A *contrecoup*, also described as a *counter blow*, is an injury that occurs beneath the skull opposite to the area of impact (Figure 10.13).
- Shaken baby syndrome describes the results of a child being violently shaken by someone. This action can cause brain injury, blindness, fractures, seizures, paralysis, and death.

#### Levels of Consciousness

**Levels of consciousness** (LOC) are terms used to describe alterations of consciousness caused by injury, disease, or substances such as medication, drugs, or alcohol.

- Being conscious is the state of being awake, alert, aware, and responding appropriately.
- Being unconscious is a state of being unaware and unable to respond to any stimuli including pain.

- Lethargy (LETH-ar-jee) is a lowered level of consciousness marked by listlessness, drowsiness, and apathy. As used here, *apathy* means indifference and a reduced level of activity. The term *lethargic* refers to a person who is at this level of consciousness.
- A stupor (STOO-per) is an unresponsive state from which a person can be aroused only briefly and with vigorous, repeated attempts.
- **Syncope** (**SIN**-koh-pee), also known as *fainting*, is the brief loss of consciousness caused by the decreased flow of blood to the brain.
- A coma (KOH-mah) is a profound (deep) state of unconsciousness marked by the absence of spontaneous eye movements, no response to painful stimuli, and the lack of speech. The term *comatose* refers to a person who is in a coma.
- A persistent vegetative state is a type of coma in which the patient exhibits alternating sleep and wake cycles; how-ever, due to severe damage to certain areas of the brain, the person is unconscious even when appearing to be awake.

#### Delirium

**Delirium** (dee-**LIR**-ee-um) is an acute condition of confusion, disorientation, disordered thinking and memory, agitation, and hallucinations.

This condition is usually caused by a treatable physical condition, such as a high fever. An individual suffering from this condition is described as being *delirious*.

#### **Brain Tumors**

A **brain tumor** is an abnormal growth located inside the skull (Figure 10.14).

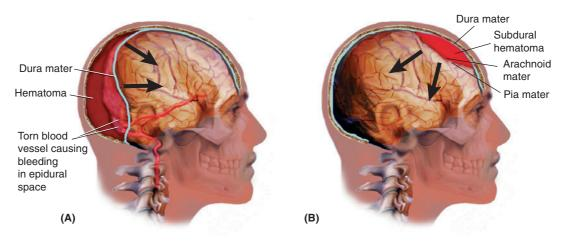

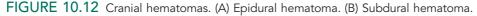

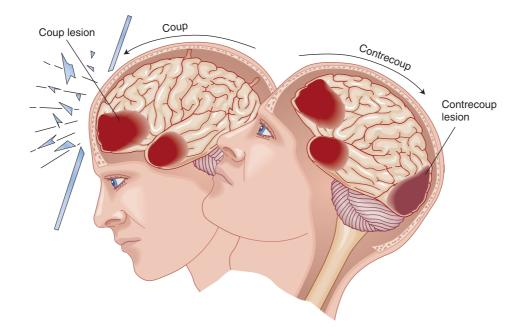

FIGURE 10.13 Coup and contrecoup brain injuries.

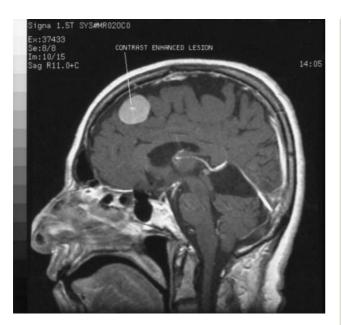

FIGURE 10.14 A brain tumor visualized by magnetic resonance imaging (MRI).

- An invasive *malignant brain tumor* destroys brain tissue. When this cancer originates in the brain, it is considered to be the primary site. If this cancer metastasizes (spreads) to the brain from another body system, it is considered to be a secondary site.
- A *benign brain tumor* does not invade the brain tissue; however, because this growth is surrounded by

rigid bone, as the tumor enlarges, it can damage the brain tissue by placing pressure against the tissues and by increasing the intracranial pressure.

Intracranial pressure is the amount of pressure inside the skull (intra- means within, crani means cranium, and -al means pertaining to). Elevated intracranial pressure can be due to a tumor, an injury, or improper drainage of cerebrospinal fluid.

#### **Strokes**

A stroke, or CVA, is properly known as a **cerebrovascular accident** (**ser**-eh-broh-**VAS**-kyou-lar). This condition is damage to the brain that occurs when the blood flow to the brain is disrupted because a blood vessel is either blocked or has ruptured. The location of the disruption determines the symptoms that will be present. Damage to the right side of the brain produces symptoms on the left side of the body. Damage to the left side of the brain produces symptoms on the right side of the body (Figure 10.15).

#### **Ischemic Stroke**

An **ischemic stroke** (iss-**KEE**-mick), which is the most common type of stroke in older people, occurs when the flow of blood to the brain is blocked. This type of stroke may be caused by narrowing of the carotid artery or by a cerebral thrombosis. A *cerebral thrombosis* occurs when a blood clot blocks an artery that supplies blood to the cerebrum. This

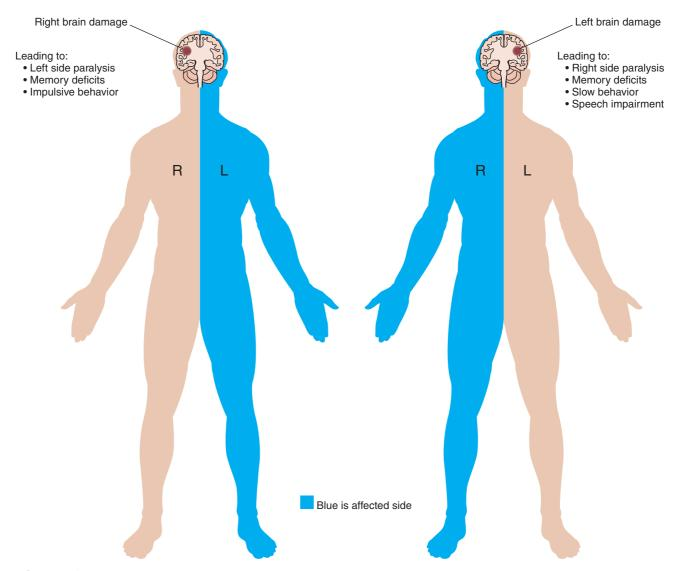

FIGURE 10.15 The location of the damage caused by a cerebrovascular accident depends upon which side of the brain is affected.

blockage damages the controls of movement, senses, and speech.

- A transient ischemic attack (TIA), pronounced as *T-I-A*, is the temporary interruption in the blood supply to the brain. *Transient* means passing quickly, and *ischemic* means pertaining to the disruption of the blood supply. Symptoms of a TIA include numbness, blurred vision, dizziness, or loss of balance. A TIA passes in less than an hour; however, this incident is often a warning sign that the individual is at risk for a more serious and debilitating stroke.
- Aphasia (ah-FAY-zee-ah), which is often caused by brain damage associated with a stroke, is the loss of the ability to speak, write, and/or comprehend the written or spoken word (a- means without, and -phasia means speech).

#### Hemorrhagic Stroke

A **hemorrhagic stroke** (**hem**-oh-**RAJ**-ick), also known as a *bleed*, occurs when a blood vessel in the brain leaks. A bleed also occurs when an aneurysm within the brain ruptures. An *aneurysm* is a localized, weak, balloon-like enlargement of an artery wall. This type of stroke is less common than ischemic strokes and is often fatal. A hemorrhagic stroke affects the area of the brain damaged by the leaking blood (Figures 10.16 and 10.17).

#### **Sleep Disorders**

Insomnia is the prolonged or abnormal inability to sleep. This condition is usually a symptom of another problem such as depression, pain, or excessive caffeine

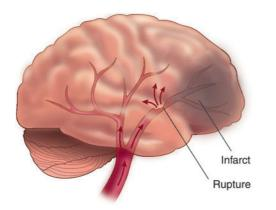

**FIGURE 10.16** In a hemorrhagic stroke, the rupture of a blood vessel causes decreased blood flow to an area of the brain tissue. An *infarct* is a localized area of dead tissue caused by a lack of blood.

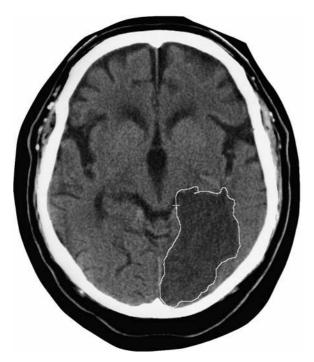

**FIGURE 10.17** Magnetic resonance image of a brain with the area of a bleed visible in the lower right.

(in- means without, **somn** means sleep, and **-ia** means abnormal condition).

- Narcolepsy (NAR-koh-lep-see) is a sleep disorder consisting of sudden and uncontrollable brief episodes of falling asleep during the day (narc/o means stupor, and -lepsy means seizure).
- Sleep deprivation is a sufficient lack of restorative sleep over cumulative period so as to cause physical or psychiatric symptoms and affect routine performance or tasks.

Somnambulism (som-NAM-byou-lizm), also known as sleepwalking or noctambulism, is the condition of walking or performing some other activity without awakening (somn means sleep, ambul means to walk, and -ism means condition of).

#### **The Spinal Cord**

- Myelitis (my-eh-LYE-tis) is an inflammation of the spinal cord (myel means spinal cord and bone marrow, and -itis means inflammation). The term *myelitis* also means inflammation of bone marrow.
- A myelosis (my-eh-LOH-sis) is a tumor of the spinal cord (myel means spinal cord and bone marrow, and -osis means abnormal condition). *Myelosis* also means an abnormal proliferation of bone marrow tissue.
- Poliomyelitis (poh-lee-oh-my-eh-LYE-tis), also known as *polio*, is a highly contagious viral disease (poli/o means gray, myel means spinal cord and bone marrow, and -itis means inflammation). There is no known cure for polio; however, it can be prevented through vaccination.
- Post-polio syndrome is the recurrence later in life of some polio symptoms in individuals who have had childhood poliomyelitis and have recovered from it.
- **Spinal cord injuries** are discussed in Chapter 4 under Paralysis.

#### **Pinched Nerves**

**Radiculitis** (rah-**dick**-you-**LYE**-tis), also known as a *pinched nerve*, is an inflammation of the root of a spinal nerve that causes pain and numbness radiating down the affected limb (**radicul** means root or nerve root, and -**itis** means inflammation). This term usually applies to that portion of the root that lies between the spinal cord and the intervertebral canal of the spinal column. Figure 3.20 shows one cause of this condition.

- Cervical radiculopathy (rah-dick-you-LOP-ah-thee) is nerve pain caused by pressure on the spinal nerve roots in the neck region (radicul/o means nerve root, and -pathy means disease).
- Lumbar radiculopathy is nerve pain in the lower back caused by muscle spasms or by nerve root irritation from the compression of vertebral disks such as a herniated disk.

#### **Multiple Sclerosis**

**Multiple sclerosis** (skleh-**ROH**-sis) is a progressive autoimmune disorder characterized by inflammation that causes demyelination of the myelin sheath. This scars the brain, spinal cord, and optic nerves and disrupts the transmission of nerve impulses. This damage leaves the patient with varying degrees of pain plus physical and cognitive problems.

- *Demyelination* is the loss of patches of the protective myelin sheath.
- The disease is characterized by periods of *exacerba-tions*, which are episodes of worsening symptoms that are also referred to as *flares*. Between these episodes, the patient may be in remission. *Remission* is a time during which the symptoms ease, but the disease has not been cured.

#### Nerves

- Amyotrophic lateral sclerosis (ah-my-oh-TROH-fick), also known as *Lou Gehrig's disease*, is a rapidly progressive neurological disease that attacks the nerve cells responsible for controlling voluntary muscles. Patients affected with this condition become progressively weaker until they are completely paralyzed and die.
- Bell's palsy is the temporary paralysis of the seventh cranial nerve that causes paralysis only of the affected side of the face. In addition, paralysis symptoms can include the inability to close the eye, pain, tearing, drooling, hypersensitivity to sound in the affected ear, and impairment of taste.
- Guillain-Barré syndrome (gee-YAHN-bah-RAY), also known as *infectious polyneuritis*, is an inflammation of the myelin sheath of peripheral nerves, characterized by rapidly worsening muscle weakness that can lead to temporary paralysis. This condition is an autoimmune reaction that can occur after certain viral infections or an immunization.
- Sciatica (sigh-AT-ih-kah) is inflammation of the sciatic nerve that results in pain, burning, and tingling along the course of the affected sciatic nerve through the thigh, leg, and foot (see Figure 10.9).
- Trigeminal neuralgia (try-JEM-ih-nal new-RAL-jeeah) is characterized by severe lightning-like pain due to an inflammation of the fifth cranial nerve. These sudden, intense, brief attacks of sharp pain affect the cheek, lips, and gums only on the side of the face innervated by the affected nerve.

#### **Cerebral Palsy**

**Cerebral palsy** (SER-eh-bral PAWL-zee) is a condition characterized by poor muscle control, spasticity, speech defects, and other neurologic deficiencies due to damage that affects the cerebrum. *Spasticity* is a condition in which certain muscles are continuously contracted. *Palsy* means paralysis of a body part that is often accompanied by loss of feeling and uncontrolled body movements, such as shaking.

- Cerebral palsy occurs most frequently in premature or low-birthweight infants.
- Cerebral palsy is usually caused by an injury that occurs during pregnancy, birth, or soon after birth.

#### **Epilepsy and Seizures**

**Epilepsy** (**EP**-ih-**lep**-see) is a chronic neurological condition characterized by recurrent episodes of seizures of varying severity. Also known as a *seizure disorder*, epilepsy can usually be controlled with medication.

A **seizure** (**SEE**-zhur) is a sudden surge of electrical activity in the brain that affects how a person feels or acts for a short time. Some seizures can hardly be noticed, whereas others cause a brief loss of consciousness. Seizures are symptoms of different disorders that can affect the brain and also can be caused by extreme high fever, brain injury, or brain lesions.

#### **Abnormal Sensations**

- Causalgia (kaw-ZAL-jee-ah) is persistent, severe burning pain that usually follows an injury to a sensory nerve (caus means burning, and -algia means pain).
- Complex regional pain syndrome, also known as reflex sympathetic dystrophy syndrome, is pain that occurs after an injury to an arm or a leg, a heart attack, stroke, or other medical problem. This condition is a form of causalgia with burning pain that is much worse than would be expected due to the injury.
- Hyperesthesia (high-per-es-THEE-zee-ah) is a condition of abnormal and excessive sensitivity to touch, pain, or other sensory stimuli (hyper- means excessive, and -esthesia means sensation or feeling).
- Paresthesia (pair-es-THEE-zee-ah) refers to a burning or prickling sensation that is usually felt in the hands, arms, legs, or feet, but can also occur in other parts of the body (par- means abnormal, and -esthesia means sensation or feeling). These sensations may constitute the first symptoms of peripheral neuropathy or it may be a drug side effect.
- Peripheral neuropathy (new-ROP-ah-thee), also known as *peripheral neuritis*, is a disorder of the nerves that carry information to and from the brain

and spinal cord. This produces pain, the loss of sensation, and the inability to control muscles, particularly in the arms or legs.

Restless legs syndrome (RLS) is a neurological disorder characterized by uncomfortable feelings in the legs, producing a strong urge to move them. The sensation is usually most noticeable at night or when trying to rest.

# DIAGNOSTIC PROCEDURES OF THE NERVOUS SYSTEM

- Magnetic resonance imaging (MRI) and computed tomography (CT) are important neuroimaging tools because they facilitate the examination of the soft tissue structures of the brain and spinal cord (see Figures 10.14 and 10.17). These diagnostic techniques are discussed further in Chapter 15.
- Carotid ultrasonography (ul-trah-son-OG-rah-fee) is an ultrasound study of the carotid artery (ultra- means beyond, son/o means sound, and -graphy means the process of producing a picture or record). This diagnostic test is performed to detect plaque buildup in the artery to predict or diagnose an ischemic stroke.
- Echoencephalography (eck-oh-en-sef-ah-LOG-rah-fee) is the use of ultrasound imaging to diagnose a shift in the midline structures of the brain (ech/o means sound, encephal/o means brain, and -graphy means the process of producing a picture or record).
- Electroencephalography (ee-leck-troh-en-sef-ah-LOG-rah-fee) is the process of recording the electrical activity of the brain through the use of electrodes attached to the scalp (electr/o means electric, encephal/o means brain, and -graphy means the process of producing a picture or record). The resulting record is an *electroencephalogram*. This electrical activity may also be displayed on a monitor as brain waves.
- Myelography (my-eh-LOG-rah-fee) is a radiographic study of the spinal cord after the injection of a contrast medium through a lumbar puncture (myel/o means spinal cord, and -graphy means the process of producing a picture or record). The resulting record is a myelogram.
- A lumbar puncture, also known as a *spinal tap*, is the process of obtaining a sample of cerebrospinal fluid by inserting a needle into the subarachnoid space of the lumbar region to withdraw fluid. Changes in the composition of the cerebrospinal fluid can be an indication of injury, infection, or disease.

## TREATMENT PROCEDURES OF THE NERVOUS SYSTEM

#### **Sedative and Hypnotic Medications**

- Amobarbital (am-oh-BAR-bih-tal) is a barbiturate used as a sedative and hypnotic.
- A **hypnotic** depresses the central nervous system and usually produces sleep.
- An anticonvulsant (an-tih-kon-VUL-sant) is administered to prevent seizures such as those associated with epilepsy.
- Barbiturates (bar-BIT-you-raytz) are a class of drugs whose major action is a calming or depressed effect on the central nervous system.
- Phenobarbital (fee-noh-BAR-bih-tal) is a barbiturate used as a sedative and as an anticonvulsant.
- A sedative depresses the central nervous system to produce calm and diminished responsiveness without producing sleep. *Sedation* is the effect produced by a sedative.

#### Anesthesia

Anesthesia (an-es-THEE-zee-ah) is the absence of normal sensation, especially sensitivity to pain, that is induced by the administration of an anesthetic (an- means without, and -esthesia means feeling).

- An anesthetic (an-es-THET-ick) is the medication used to induce anesthesia. The anesthetic may be topical, local, regional, or general (an- means without, esthet means feeling, and -ic means pertaining to).
- Topical anesthesia numbs only the tissue surface and is applied as a liquid, ointment, or spray.
- Local anesthesia causes the loss of sensation in a limited area by injecting an anesthetic solution near that area.
- Regional anesthesia, the temporary interruption of nerve conduction, is produced by injecting an anesthetic solution near the nerves to be blocked.
- Epidural anesthesia (ep-ih-DOO-ral an-es-THEEzee-ah) is regional anesthesia produced by injecting a local anesthetic into the epidural space of the lumbar or sacral region of the spine. When administered during childbirth, it numbs the nerves from the uterus and birth passage without stopping labor (Figure 10.18).
- Spinal anesthesia is produced by injecting an anesthetic into the subarachnoid space that is located below the arachnoid membrane and above the pia mater that surrounds the spinal cord.

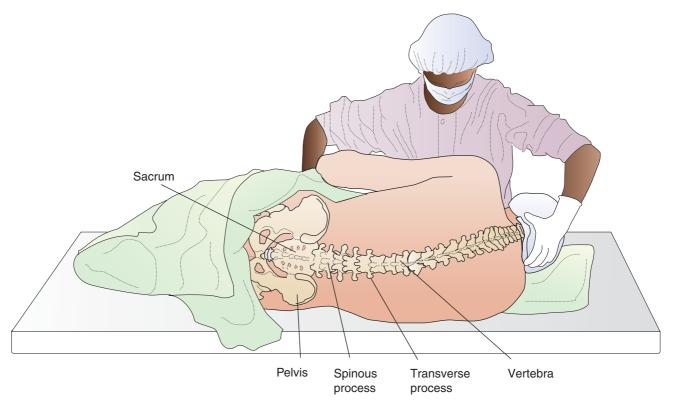

FIGURE 10.18 Epidural anesthesia administered during childbirth numbs the nerves from the uterus and birth passage without stopping labor.

General anesthesia involves the total loss of body sensation and consciousness induced by anesthetic agents administered primarily by inhalation or intravenous injection.

#### **The Brain**

- A lobectomy (loh-BECK-toh-mee) is surgical removal of a portion of the brain to treat brain cancer or seizure disorders that cannot be controlled with medication.
- A thalamotomy (thal-ah-MOT-oh-mee) is a surgical incision into the thalamus (thalam means thalamus, and -otomy means surgical incision). This procedure, which destroys brain cells, is primarily performed to quiet the tremors of Parkinson's disease.

#### Nerves

- Neuroplasty (NEW-roh-plas-tee) is the surgical repair of a nerve or nerves (neur/o means nerve, and -plasty means surgical repair).
- Neurorrhaphy (new-ROR-ah-fee) is surgically suturing together the ends of a severed nerve (neur/o means nerve, and -rrhaphy means surgical suturing).

 A neurotomy (new-ROT-oh-mee) is a surgical incision or the dissection of a nerve (neur means nerve, and -otomy means a surgical incision).

#### **MENTAL HEALTH**

Although described as being disorders of mental health, the causes of the following conditions also include congenital abnormalities, physical changes, substance abuse, medications, or any combination of these factors.

#### **Anxiety Disorders**

**Anxiety disorders** are mental conditions characterized by excessive, irrational dread of everyday situations, or fear that is out of proportion to the real danger in a situation. Without treatment, an anxiety disorder can become chronic.

A generalized anxiety disorder is characterized by chronic anxiety plus exaggerated worry and tension even when there is little or nothing to provoke these feelings. Physical symptoms associated with this condition include muscle tension, sleep disturbance, and restlessness.

- Obsessive-compulsive disorder is an anxiety disorder characterized by recurrent, unwanted obsessions (repetitive thoughts or impulses) and/or recurrent compulsions (unwanted impulses to act). Repetitive compulsive behaviors, such as hand washing, are often performed with the hope of preventing obsessive thoughts or making them go away. Performing these so-called "rituals" provides only temporary relief, and not performing them markedly increases anxiety.
- A panic disorder is an anxiety disorder characterized by unexpected and repeated episodes known as panic attacks. These attacks are caused by an unwarranted arousal of the sympathetic nervous system, which is the body's fight or flight response to danger.
- A panic attack is characterized by a group of intense emotional feelings that include apprehension, fearfulness, and terror. These emotions are accompanied by physical symptoms that can include shortness of breath, feelings of unreality, sweating, heart palpitations, chest pain, and choking sensations.
- Posttraumatic stress disorder (PTSD) may develop after an event involving actual or threatened death or injury to the individual or someone else, during which the person felt intense fear, helplessness, or horror. Military service, a natural disaster, or a hostage situation can cause this disorder, with symptoms including diminished responsiveness to stimuli, anxiety, sleep disorders, persistent reliving of the event, and difficulty concentrating.

#### **Phobias**

A **phobia** (**FOH**-bee-ah) is a persistent irrational fear of a specific thing or situation, strong enough to cause significant distress, to interfere with functioning, and to lead to the avoidance of the thing or situation that causes this reaction. There are countless types of phobias, and they are named by adding **-phobia** to the name of the object.

- Acrophobia (ack-roh-FOH-bee-ah) is an excessive fear of being in high places (acr/o means top, and -phobia means abnormal fear).
- Agoraphobia (ag-oh-rah-FOH-bee-ah) is an excessive fear of situations in which having a panic attack seems likely and/or dangerous or embarrassing. An example is a person who fears leaving the familiar setting of home and going out in public because social situations may provoke anxiety (agor/a means marketplace, and -phobia means abnormal fear).

- Arachnophobia (ah-rach-noh-FOH-bee-ah) is an excessive fear of spiders (arachn/o means spider, and -phobia means abnormal fear).
- Claustrophobia (klaws-troh-FOH-bee-ah) is an abnormal fear of being in narrow or enclosed spaces (claustr/o means barrier, and -phobia means abnormal fear).

#### **Developmental Disorders**

- Autism (AW-tizm), also known as *autistic disorders*, describes a group of conditions in which a young child cannot develop normal social relationships, compulsively follows repetitive routines, and frequently has poor communication skills.
- Asperger's syndrome is a less severely affected subgroup of the autism disorder spectrum. Individuals with Asperger's usually have normal or aboveaverage intelligence but are impaired in social interactions and nonverbal communication.
- An attention deficit disorder (ADD) is characterized by a short attention span and impulsive behavior that is inappropriate for the child's developmental age. The term attention deficit/hyperactivity disorder (ADHD) is sometimes used if there is a consistently high level of activity. Hyperactivity is restlessness or a continuing excess of movement. These conditions may persist into adulthood.
- Dyslexia (dis-LECK-see-ah), also known as a *develop-mental reading disorder*, is a learning disability characterized by substandard reading achievement due to the inability of the brain to process symbols.
- Learning disabilities are disorders found in children of normal intelligence who have difficulties in learning specific skills such as processing language or grasping mathematical concepts.
- A diagnosis of mental retardation is based on three criteria: (1) significant below-average intellectual functioning; (2) significant deficits in adaptive functioning; and (3) onset during the developmental period of life, which is before age 18.

#### **Dissociative Disorders**

**Dissociative disorders** occur when normal thought is separated from consciousness.

 Dissociative identity disorder, formerly known as multiple personality disorder, is a mental illness characterized by the presence of two or more distinct personalities, each with its own characteristics, which appear to exist within the same individual.

#### **Factitious Disorders**

A **factitious disorder** (fack-**TISH**-us) is a condition in which an individual acts as if he or she has a physical or mental illness when he or she is not really sick. The term *factitious* means artificial, self-induced, or not naturally occurring. Visible symptoms are self-inflicted and the motivation is the patient's desire to receive attention and sympathy.

A factitious disorder by proxy is a form of child abuse. Although seeming very concerned about the child's wellbeing, the mentally ill parent will falsify an illness in a child by making up, or inducing symptoms, and then seeking medical treatment, even surgery, for the child.

#### **Impulse-Control Disorders**

**Impulse-control disorders** are a group of psychiatric disorders characterized by the inability to resist an impulse despite potential negative consequences. In additional to the examples listed below, this disorder includes compulsive shopping and gambling.

- Kleptomania (klep-toh-MAY-nee-ah) is a disorder characterized by repeatedly stealing objects neither for personal use nor for their monetary value (klept/o means to steal, and -mania means madness).
- Pyromania (pye-roh-MAY-nee-ah) is a disorder characterized by repeated, deliberate fire setting (pyr/o means fire, and -mania means madness).
- Trichotillomania (trick-oh-till-oh-MAY-nee-ah) is a disorder characterized by the repeated pulling out of one's own hair (trichotill/o means related to hair, and -mania means madness).

#### **Mood Disorders**

- A bipolar disorder is a condition characterized by cycles of severe mood changes shifting from highs (manic behavior) and severe lows (depression) that affect a person's attitude, energy, and ability to function.
- Manic behavior includes an abnormally elevated mood state, including inappropriate elation, increased irritability, severe insomnia, poor judgment, and inappropriate social behavior.
- Depression is a common mood disorder characterized by lethargy and sadness, as well as the loss of interest or

pleasure in normal activities. Severe depression may lead to feelings of worthlessness and thoughts of death or suicide.

- Dysthymia (dis-THIGH-mee-ah), also known as a *dysthymic disorder*, is a low-grade chronic depression with symptoms that are milder than those of severe depression but are present on a majority of days for 2 or more years (dys- means bad, thym means mind, and -ia means condition).
- Seasonal affective disorder (SAD) is a seasonal bout of depression associated with the decrease in hours of daylight during winter months.

#### **Personality Disorders**

A **personality disorder** is a chronic pattern of inner experience and behavior that causes serious problems with relationships and work. This pattern is pervasive and inflexible, has an onset in adolescence or early adulthood, is stable over time, and leads to distress or impairment.

- An *antisocial personality disorder* is a pattern of disregard for, and violation of, the rights of others. This pattern brings the individual into continuous conflict with society.
- A *borderline personality disorder* is characterized by impulsive actions, often with the potential for selfharm, as well as mood instability and chaotic relationships.
- A narcissistic personality disorder is a pattern of extreme preoccupation with the self and complete lack of empathy for others. *Empathy* is the ability to understand another person's mental and emotional state without becoming personally involved.

#### **Psychotic Disorders**

A **psychotic disorder** (sigh-**KOT**-ick) is characterized by the loss of contact with reality and deterioration of normal social functioning.

- Catatonic behavior (kat-ah-TON-ick) is marked by a lack of responsiveness, stupor, and a tendency to remain in a fixed posture.
- A delusion (dee-LOO-zhun) is a false personal belief that is maintained despite obvious proof or evidence to the contrary. The belief is not one ordinarily accepted by other members of the individual's culture or religious faith.
- A hallucination (hah-loo-sih-NAY-shun) is a sensory perception (sight, touch, sound, smell, or taste) experienced in the absence of an external stimulation.

Schizophrenia (skit-soh-FREE-nee-ah) is a psychotic disorder usually characterized by withdrawal from reality, illogical patterns of thinking, delusions, and hallucinations, and accompanied in varying degrees by other emotional, behavioral, or intellectual disturbances.

#### **Somatoform Disorders**

A **somatoform disorder** (soh-**MAT**-oh-**form**) is characterized by physical complaints or concerns about one's body that are out of proportion to any physical findings or disease.

- A conversion disorder is characterized by serious temporary or ongoing changes in function, such as paralysis or blindness, that are triggered by psychological factors rather than by any physical cause.
- Hypochondriasis (high-poh-kon-DRY-ah-sis) is characterized by fearing that one has a serious illness despite appropriate medical evaluation and reassurance. A person exhibiting this syndrome is known as a hypochondriac.
- Malingering (mah-LING-ger-ing) is characterized by the intentional creation of false or grossly exaggerated physical or psychological symptoms. In contrast to a factitious disorder, this condition is motivated by incentives such as avoiding work.

#### **Substance-Related Disorders**

**Substance abuse** is the addictive use of tobacco, alcohol, medications, or illegal drugs. This abuse leads to significant impairment in functioning, danger to one's self or others, and recurrent legal and/or interpersonal problems (Figure 10.19).

- Alcoholism (AL-koh-hol-izm) is chronic alcohol dependence with specific signs and symptoms upon withdrawal. *Withdrawal* is a psychological or physical syndrome (or both) caused by the abrupt cessation (stopping) of the use of alcohol or a drug in an addicted individual.
- Delirium tremens (dee-LIR-ee-um TREE-mens) is a disorder involving sudden and severe mental changes or seizures caused by abruptly stopping the use of alcohol.

#### **Medications to Treat Mental Disorders**

An antidepressant is administered to prevent or relieve depression. Some of these medications are also used to treat obsessive-compulsive and generalized anxiety disorders and to help relieve chronic pain.



FIGURE 10.19 Substance abuse includes the use of illegal drugs.

- An antipsychotic drug (an-tih-sigh-KOT-ick) is administered to treat symptoms of severe disorders of thinking and mood that are associated with neurological and psychiatric illnesses such as schizophrenia, mania, and delusional disorders (anti- means against, psych/o means mind, and -tropic means having an affinity for).
- An anxiolytic drug (ang-zee-oh-LIT-ick), also known as an *antianxiety drug* or *tranquilizer*, is administered to temporarily relieve anxiety and to reduce tension (anxi/o means anxiety, and -lytic means to destroy).
- Mood stabilizing drugs, such as lithium, are used to treat mood instability and bipolar disorders.
- A psychotropic drug (sigh-koh-TROP-pick) acts primarily on the central nervous system, where it produces temporary changes affecting the mind, emotions, and behavior (psych/o means mind, and -tropic means having an affinity for). These drugs are used as medications to control pain, and to treat narcolepsy and attention disorders.

A stimulant works by increasing activity in certain areas of the brain to increase concentration and wakefulness. Drug therapies using stimulants have been effective in treating ADHD and narcolepsy. The overuse of stimulants, including caffeine, can cause sleeplessness and palpitations.

#### Psychological Therapies to Treat Mental Disorders

In addition to drug treatments, mental disorders are often treated with individual or group therapy by a qualified psychotherapist.

- Psychoanalysis (sigh-koh-ah-NAL-ih-sis) is based on the idea that mental disorders have underlying causes stemming from childhood and can only be overcome by gaining insight into one's feelings and patterns of behavior.
- Behavioral therapy focuses on changing behavior by identifying problem behaviors, replacing them with

appropriate behaviors, and using rewards or other consequences to make the changes.

- Cognitive therapy focuses on changing cognitions or thoughts that are affecting a person's emotions and actions. These are identified and then are challenged through logic, gathering evidence, and/or testing in action. The goal is to change problematic beliefs.
- *Cognitive-behavioral therapy* combines the techniques of cognitive and behavioral therapy.
- Hypnotherapy is the use of hypnosis to produce a relaxed state of focused attention in which the patient may be more willing to believe and act on suggestions.

# ABBREVIATIONS RELATED TO THE NERVOUS SYSTEM

Table 10.4 presents an overview of the abbreviations related to the terms introduced in this chapter. Note: To avoid errors or confusion, always be cautious when using abbreviations.

#### **TABLE 10.4**

ABBREVIATIONS RELATED TO THE NERVOUS SYSTEM

Alzheimer's disease = AD	<b>AD</b> = Alzheimer's disease
amyotrophic lateral sclerosis = ALS	<b>ALS</b> = amyotrophic lateral sclerosis
attention deficit hyperactivity disorder = ADHD	<b>ADHD</b> = attention deficit hyperactivity disorder
cerebral palsy = CP	<b>CP</b> = cerebral palsy
cerebrospinal fluid = CSF	<b>CSF</b> = cerebrospinal fluid
electroencephalography = ECG	<b>ECG</b> = electroencephalography
epidural anesthesia = EPAN	<b>EPAN</b> = epidural anesthesia
intracranial pressure = ICP	<b>ICP</b> = intracranial pressure
levels of consciousness = LOC	<b>LOC</b> = levels of consciousness
multiple sclerosis = MS	<b>MS</b> = multiple sclerosis
obsessive-compulsive disorder = OCD	<b>OCD</b> = obsessive-compulsive disorder



## LEARNING EXERCISES

#### MATCHING WORD PARTS 1

Write the correct answer in the middle column.

	Definition	Correct Answer	Possible Answers
10.1.	feeling		psych/o
10.2.	brain		encephal/o
10.3.	bruise		contus/o
10.4.	mind		concuss/o
10.5.	shaken together		esthet/o

#### MATCHING WORD PARTS 2

Write the correct answer in the middle column.

Definition	Correct Answer	Possible Answers
10.6. brain covering		-esthesia
10.7. process of recording an image		-graphy
10.8. sensation, feeling		klept/o
10.9. spinal cord		mening/o
10.10. to steal		myel/o

#### MATCHING WORD PARTS 3

Write the correct answer in the middle column.

	Definition	Correct Answer	Possible Answers
10.11.	abnormal fear		-tropic
10.12.	burning sensation		-phobia

10.13.	madness		1	neur/o
10.14.	nerve, nerves			-mania
10.15.	having an affinity for			caus/o
	IITIONS			
Select	the correct answer and write	it on the line provided.		
10.16.	The space between two neuro	ons or between a neuron and a	ı receptor is known as a _	
	dendrite	ganglion	plexus	synapse
10.17.	The white protective covering			
		neuroglia	neurotransmitter	pia mater
10.18.	The	are the root-like structur	es of a nerve that receive	impulses and conduct them
	to the cell body.			
	axons	dendrites	ganglions	neurotransmitters
10.19.	The		is the layer of the me	ninges that is located nearest
	the brain and spinal cord.			
	arachnoid membrane	dura mater	meninx	pia mater
10.20.	Seven vital body functions ar	e controlled by the		
	cerebral cortex	cerebellum	hypothalamus	thalamus
10.21.	The	nervous system is the di	vision of the autonomic r	nervous system that is
	concerned with body function	ns.		
	afferent	parasympathetic	peripheral	sympathetic
10.22.	A	is a network of intersecting	nerves.	
	ganglion	plexus	synapse	tract
10.23.	Cranial nerves are part of the	9	nervous system.	
	autonomic	central	cranial	peripheral

#### **312** CHAPTER 10

10.24. The	relays sensory stimuli from the spinal cord and midbrain to the cerebral cortex.			
cerebellum	hypothalamus	medulla	thalamus	
10.25. The	neurons carry impulses away from the brain and spinal cord.			
afferent	associative	efferent	sensory	

#### MATCHING STRUCTURES

Write the correct answer in the middle column.

Definition	<b>Correct Answer</b>	Possible Answers			
10.26. connects the brain and spinal cord	l	medulla			
10.27. controls vital body functions		hypothalamus			
10.28. coordinates muscular activity		cerebrum			
10.29. most protected brain part		cerebellum			
10.30. uppermost layer of the brain		brainstem			
WHICH WORD? Select the correct answer and write it on t	WHICH WORD? Select the correct answer and write it on the line provided.				
10.31. A physician who specializes in adm	ninistering anesthetic agents is an	·			
anesthetist anes	thesiologist				
10.32. A is a is a movements, no response to painfu	profound state of unconsciousness marked by the lack of speech.	e absence of spontaneous eye			
coma stupe	or				
10.22 An	rug is also known as a tranguilizar				

10.33. An \_\_\_\_\_\_ drug is also known as a tranquilizer.

antipsychotic anxiolytic

10.34. A/An \_\_\_\_\_\_ is a sense perception that has no basis in external stimulation.

delusion hallucination

10.35. An excessive fear of heights is \_\_\_\_\_\_.

acrophobia

agoraphobia

#### SPELLING COUNTS

Find the misspelled word in each sentence. Then write that word, spelled correctly, on the line provided.

10.36. A miagraine headache is characterized by throbbing pain on one side of the head.

- 10.37. Altzheimer's disease is a group disorders involving the parts of the brain that control thought, memory, and language.
- 10.38. An anesthethic is medication that is administered to block the normal sensation

of pain. \_\_\_\_\_

10.39. Epalepsy is a chronic neurological condition characterized by recurrent episodes of seizures of varying severity.

10.40. Schiatica is a nerve inflammation that may result in pain through the thigh and leg.

#### **ABBREVIATION IDENTIFICATION**

In the space provided, write the words that each abbreviation stands for.

10.41.	СР	
10.42.	CVA	
10.43.	OCD	
10.44.	PTSD	
10.45.	TIA	

#### TERM SELECTION

Select the correct answer and write it on the line provided.

10.46. 7	The acute condition	caused by a high	fever that is	characterized b	y confusion,	disorientation,	disordered	thinking
----------	---------------------	------------------	---------------	-----------------	--------------	-----------------	------------	----------

	agitation, and hallucinations is known as					
	delirium	dementia	lethargy	stupor		
10.47.	The term meaning inflamma	tion of the spinal cord is	·	This term also means		
	inflammation of bone marrow.					
	encephalitis	myelitis	myelosis	radiculitis		
10.48.	The medical term meaning a	an abnormal fear of being in r	narrow or enclosed spaces			
	is					
	acrophobia	claustrophobia	kleptomania	pyromania		

10.49.	The condition know	wn as	i	s characterized by severe
	lightning-like pain	due to an inflammation of the fifth	cranial nerve.	
	Bell's palsy	Guillain-Barré syndrome	Lou Gehrig's disease	trigeminal neuralgia
10.50.	The medical term	for the condition also known as a c	levelopmental reading disorder	
	is			
	autism	dissociative disorder	dyslexia	mental retardation
Senti	ENCE COMPLETION	1		
Write	the correct term on	the line provided.		
10.51.	A		is the bruising of brain	tissue as a result of a head
	injury.			
10.52.	The mental condition	ons characterized by excessive, irration	nal dread of everyday situations o	r fear that is out of proportion
	to the real danger ir	a situation are known as		
10.53.	The disorder chara	acterized by repeated, deliberate fire	e setting is known as	·
10.54.	A/An	disorder is a condit	ion in which an individual acts	as if he or she has a physical
	or mental illness w	hen he or she is not really sick.		
10.55.	A/An	drug is administer	ed to treat severe mental disord	lers including schizophrenia
	and mania.			
Wor	D SURGERY			
Divide	each term into its	component word parts. Write these	word parts, in sequence, on th	ne lines provided. When
necess	ary use a slash (/) t	to indicate a combining vowel. (You	a may not need all of the lines	provided.)
10.56.	An <b>anesthetic</b> is t	he medication used to induce the	loss of normal sensation, esp	ecially sensitivity to pain.
10.57.	<b>Somnambulism</b> i	s commonly known as sleepwalkir	ng.	

10.58. **Electroencephalography** is the process of recording the electrical activity of the brain through the use of electrodes attached to the scalp.

\_\_\_\_\_

\_

- 10.59. **Echoencephalography** is the use of ultrasound imaging to diagnose a shift in the midline structures of the brain.
- 10.60. Poliomyelitis is a viral infection of the gray matter of the spinal cord that may result in paralysis.

#### TRUE/FALSE

If the statement is true, write **True** on the line. If the statement is false, write **False** on the line.

- 10.61. \_\_\_\_\_\_ A hemorrhagic stroke occurs when a blood vessel in the brain leaks.
- 10.62. \_\_\_\_\_ Arachnophobia is an excessive fear of spiders.
- 10.63. \_\_\_\_\_\_ A sedative is administered to prevent the seizures associated with epilepsy.
- 10.64. \_\_\_\_\_\_ A patient in a persistent vegetative state sleeps through the night and is awake during the day.
- 10.65. \_\_\_\_\_\_ A psychotropic drug acts primarily on the central nervous system where it produces temporary changes affecting the mind, emotions, and behavior.

#### **CLINICAL CONDITIONS**

Write the correct answer on the line provided.

- 10.66. Harvey Ikeman has mood shifts from highs to severe lows that affect his mood, energy, and ability to function.Harvey's doctor describes this condition as a/an \_\_\_\_\_\_ disorder.
- 10.67. In the auto accident, Anthony DeNicola hit his head on the windshield. The paramedics were concerned that this jarring of the brain had caused a/an \_\_\_\_\_\_\_.
- 10.68. Georgia Houghton suffered a \_\_\_\_\_\_ attack (TIA), and her doctors were concerned that this was a warning of an impending stroke.
- 10.69. To control her patient's tremors caused by Parkinson's disease, Dr. Wang performed a/an \_\_\_\_\_\_\_. This is a surgical incision into the thalamus.
- 10.70. Mary Beth Cawthorn was diagnosed as having \_\_\_\_\_ (MS).

This autoimmune disease is characterized by patches of demyelinated nerve fibers.

#### **316** CHAPTER 10

- 10.71. After several months of being unable to sleep well, Wayne Ladner visited his doctor about this problem. His doctor recorded this condition as being \_\_\_\_\_\_\_.
- 10.72. After her stroke, Rosita Valladares was unable to understand written or spoken words. This condition is known as \_\_\_\_\_\_\_.
- 10.73. Jill Beck said she fainted. The medical term for this brief loss of consciousness caused by a lack of oxygen in the brain is \_\_\_\_\_\_\_.
- 10.74. The Baily baby was born with \_\_\_\_\_\_\_. This condition is an abnormally increased amount of cerebrospinal fluid within the brain.
- 10.75. The MRI indicated that Mrs. Hoshi had a collection of blood trapped in the tissues of her brain. This condition, which was caused by a head injury, is called a cranial \_\_\_\_\_\_\_.

#### WHICH IS THE CORRECT MEDICAL TERM?

Select the correct answer and write it on the line provided.

10.76. Persistent severe burning pain that usually follows an injury to a sensory nerve is known

	as	·		
	causalgia	hyperesthesia	hypoesthesia	paresthesia
10.77.	The classification of drug that	depresses the central nervou	s system and usually produces	s sleep is known as
	a/an			
	anesthetic	barbiturate	hypnotic	sedative
10.78.	A/An	disorder is characterized	l by serious temporary or ongo	oing changes in function,
	such as paralysis or blindnes	s, which are triggered by psyc	hological factors rather than b	y any physical cause.
	anxiety	conversion	factitious	panic
10.79.	During childbirth,	anesthesia i	s administered to numb the ne	erves from the uterus and
	birth passage without stoppir	ag labor.		
	epidural	local	regional	topical

10.80.	The condition known as			_ (ALS) is a rapidly
	progressive neurological disease that atta	acks the nerve cells respor	nsible for controlling	voluntary muscles.
	amyotrophic lateral sclerosis	cerebral palsy	epilepsy	multiple sclerosis

#### CHALLENGE WORD BUILDING

These terms are *not* found in this chapter; however, they are made up of the following familiar word parts. If you need help in creating the term, refer to your medical dictionary.

poly-	encephal/o	-algia
	mening/o	-itis
	myel/o	-malacia
	neur/o	-oma
		-pathy
10.81. Based on word parts, the term	meaning any disease or disorders	of a nerve or nerves
is		
10.82. Abnormal softening of the men	inges is known as	·
10.83. A benign neoplasm made up of	nerve tissue is a/an	
10.84. Based on word parts, the term	meaning any degenerative disease	of the brain is
10.85. An inflammation affecting man	y nerves is known as	·
10.86. Abnormal softening of nerve tis	sue is known as	
10.87. Inflammation of the meninges	and the brain is known as	
10.88. Based on word parts, the term	meaning any pathological conditio	n of the spinal cord
is		
10.89. Abnormal softening of the brain	n is known as	
10.90. Inflammation of the meninges,	brain, and spinal cord is known as	5

#### **318** CHAPTER 10

#### LABELING EXERCISES

Identify the numbered items on the accompanying figures.

10.91	_ cortex	10.96.	
10.92	lobe	10.97.	
10.93.	lobe	10.98.	
10.94	lobe	10.99.	cord
10.95	lobe	10.100	

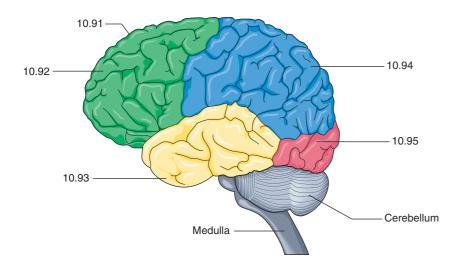

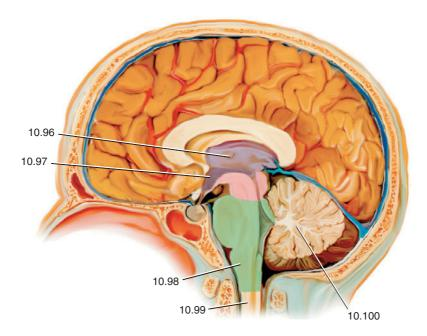

## THE HUMAN TOUCH: CRITICAL THINKING EXERCISE

The following story and questions are designed to stimulate critical thinking through class discussion or as a brief essay response. There are no right or wrong answers to these questions.

Calle Washington read the information Dr. Thakker gave her with numb disbelief. "Multiple sclerosis is a neurological disorder characterized by demyelination of nerve fibers in the brain and spinal column. This disease may be progressively debilitating with symptoms that could include numbness, paralysis, ataxia, pain, and blindness. Some patients do experience life-threatening complications. This disease attacks young adults. It affects more women than men."

"Well, I sure fit the profile," thought Calle bitterly. She took a deep breath, trying to quiet the fluttering in her stomach. How could this happen now? Everything was so perfect. Her wedding gown was getting its last alterations, and the tickets for their honeymoon in Jamaica were in the desk drawer. Gabe was putting the final touches on the house where they planned on raising their family. She couldn't expect Gabe to waste his future caring for someone in a wheelchair, could she? Suddenly, her fairy tale life was turning into a nightmare.

Calle occasionally has the symptom of being off balance. If this happened suddenly, would this put the children she worked with at the day care center at risk? What would happen once her fellow teachers at the day care center noticed that? She would not risk hurting one of the children, but if she lost her job she'd lose her health insurance. Dr. Thakker had said there were new drugs for MS, but he'd mentioned that they were very expensive. And what about the children that she and Gabe both wanted? Could she still have a baby and take care of it?

"Maybe I should take out an ad that says '25-year-old female seeks cure for deadly disease before marrying Prince Charming," she thought, trying to laugh through her tears ...

#### **Suggested Discussion Topics**

- **1.** Which symptoms of Calle's condition might affect her job? She has been working with the youngest children. Should she consider resigning or could she ask for a different assignment?
- **2.** Calle and Gabe decide to go ahead with the wedding. If they have children, is there a risk that Calle will transmit this condition? If Calle can not have children, what other options are open to have that would enable them to have the family they both want.
- **3.** After their marriage, Calle will be covered by her husband's health insurance. Calle is ethical in completing her application for this coverage and mentions the MS diagnosis. But she has questions. Where could Calle get information as to whether or not the insurance company will ever cover her for this disease? Will her coverage begin immediately?
- **4.** Calle is an excellent teacher and the children love her. In the past, her coworkers have commented, *"I wish I could learn to be as good at this as you are."* Even with multiple sclerosis, could Calle have a future in training other teachers? What other positive steps might she contemplate taking?



# Special Senses: The Eyes and Ears

## Overview of Structures, Combining Forms, and Functions

## OF THE EYES AND EARS

Major Structures	Related Combining Forms	PRIMARY FUNCTIONS
Eyes	opt/i, opt/o, optic/o, ophthalm/o	Receptor organs for the sense of sight.
Iris	ir/i, ir/o, irid/o, irit/o	Controls the amount of light entering the eye.
Lens	phac/o, phak/o	Focuses rays of light on the retina.
Retina	retin/o	Converts light images into electrical impulses and transmits them to the brain.
Lacrimal Apparatus	dacryocyst/o, lacrim/o	Accessory structures of the eyes that produce, store, and remove tears.
Ears	acous/o, acoust/o, audi/o, audit/o, ot/o	Receptor organs for the sense of hearing; also help to maintain balance.
Outer Ear	pinn/i	Transmits sound waves to the middle ear.
Middle Ear	myring/o, tympan/o	Transmits sound waves to the inner ear.
Inner Ear	labyrinth/o	Receives sound vibrations and trans- mits them to the brain.

## VOCABULARY RELATED TO THE SPECIAL SENSES

This list contains essential word parts and medical terms for this chapter. These terms are pronounced on the student StudyWARE<sup>TM</sup> CD-ROM and Audio CDs that are available for use with this text. These and the other important **primary terms** are shown in boldface throughout the chapter. *Secondary terms*, which appear in *orange* italics, clarify the meaning of primary terms.

#### **Word Parts**

- blephar/o
- -cusis
- irid/o
- kerat/o
- myring/o
- ophthalm/o
- 🗌 -opia
- opt/o
- ot/o
- phak/o
- presby/o
- retin/o
- scler/o
- trop/o
- tympan/o

#### **Medical Terms**

- adnexa (ad-NECK-sah) **amblyopia** (am-blee-OH-pee-ah) ametropia (am-eh-TROH-pee-ah) anisocoria (an-ih-so-KOH-ree-ah) astigmatism (ah-STIG-mah-tizm) **barotrauma** (bar-oh-TRAW-mah) □ **blepharoptosis** (**blef**-ah-roh-**TOH**-sis) **cataract** (KAT-ah-rakt) □ chalazion (kah-LAY-zee-on) □ cochlear implant (KOCK-lee-ar) **conjunctivitis** (kon-**junk**-tih-**VYE**-tis) ☐ dacryoadenitis (dack-ree-oh-ad-eh-NIGH-tis) ☐ **diplopia** (dih-**PLOH**-pee-ah) **ectropion** (eck-**TROH**-pee-on) emmetropia (em-eh-TROH-pee-ah) entropion (en-TROH-pee-on)
- esotropia (es-oh-TROH-pee-ah)
- eustachitis (you-stay-KYE-tis)

1
<b>exotropia</b> (eck-soh-TROH-pee-ah)
<b>fluorescein angiography</b> (flew-oh-RES-ee-in
an-jee-OG-rah-fee)
<b>glaucoma</b> (glaw- <b>KOH-</b> mah)
hemianopia (hem-ee-ah-NOH-pee-ah)
<b>hordeolum</b> (hor- <b>DEE</b> -oh-lum)
hyperopia (high-per-OH-pee-ah)
<b>infectious myringitis</b> (mir-in-JIGH-tis)
<b>iridectomy</b> ( <b>ir</b> -ih- <b>DECK</b> -toh-mee)
☐ iritis (eye-RYE-tis)
keratitis (ker-ah-TYE-tis)
☐ labyrinthectomy (lab-ih-rin-THECK-toh-mee)
□ laser trabeculoplasty (trah-BECK-you-loh-
plas-tee)
<b>mastoidectomy</b> (mas-toy-DECK-toh-mee)
🔲 myopia (my-OH-pee-ah)
myringotomy (mir-in-GOT-oh-mee)
🔲 nyctalopia (nick-tah-LOH-pee-ah)
<b>nystagmus</b> (nis- <b>TAG</b> -mus)
ophthalmoscopy (ahf-thal-MOS-koh-pee)
<b>optometrist</b> (op- <b>TOM</b> -eh-trist)
<b>otitis media</b> (oh- <b>TYE</b> -tis <b>MEE</b> -dee-ah)
<b>otomycosis</b> ( <b>oh</b> -toh-my- <b>KOH</b> -sis)
<b>otopyorrhea</b> ( <b>oh</b> -toh- <b>pye</b> -oh- <b>REE</b> -ah)
🔲 otorrhagia (oh-toh-RAY-jee-ah)
<b>otosclerosis</b> ( <b>oh</b> -toh-skleh- <b>ROH</b> -sis)
🔲 papilledema (pap-ill-eh-DEE-mah)
🗌 periorbital edema
presbycusis (pres-beh-KOO-sis)
🔲 presbyopia (pres-bee-OH-pee-ah)
<b>pterygium</b> (teh- <b>RIJ</b> -ee-um)
radial keratotomy (ker-ah-TOT-oh-mee)
retinopexy (RET-ih-noh-peck-see)
scleritis (skleh-RYE-tis)
stapedectomy (stay-peh-DECK-toh-mee)
Strabismus (strah-BIZ-mus)
tarsorrhaphy (tahr-SOR-ah-fee)
☐ <b>tinnitus</b> (tih- <b>NIGH</b> -tus)
<b>tonometry</b> (toh- <b>NOM</b> -eh-tree)
<b>tympanometry</b> ( <b>tim</b> -pah- <b>NOM</b> -eh-tree)
<b>tympanostomy tubes</b> (tim-pan-OSS-toh-mee)
<b>vertigo</b> (VER-tih-go)
□ vitrectomy (vih-TRECK-toh-mee)

**xerophthalmia** (zeer-ahf-THAL-mee-ah)

#### BJECTIVES

On completion of this chapter, you should be able to:

- 1. Describe the functions and structures of the eyes and their accessory structures.
- 2. Recognize, define, spell, and pronounce terms related to the pathology and diagnostic and treatment procedures of the eyes and vision.
- 3. Describe the functions and structures of the ears.
- 4. Recognize, define, spell, and pronounce terms related to the pathology and diagnostic and treatment procedures of the ears and hearing.

#### FUNCTIONS OF THE EYES

The eyes are the receptor organs of sight and their functions are to receive images and transmit them to the brain. The abbreviations relating to the eyes, with the Latin words from which they originated, are shown in Table 11.1.

#### STRUCTURES OF THE EYES

The structures of the eye include the eyeball and the adnexa that are attached to or surround the eyeball (Figure 11.1).

#### Adnexa of the Eyes

The **adnexa of the eyes**, also known as *adnexa oculi*, are the structures outside the eyeball, and these include the orbit, eye muscles, eyelids, eyelashes, conjunctiva, and lacrimal apparatus. **Adnexa** (ad-**NECK**-sah) means appendages or accessory structures of an organ.

#### The Orbit

The **orbit**, also known as the *eye socket*, is the bony cavity of the skull that contains and protects the eyeball and its associated muscles, blood vessels, and nerves.

#### Muscles of the Eye

Six major **eye muscles**, which are arranged in three pairs, are attached to each eye. These are the superior and inferior oblique muscles, the superior and inferior rectus muscles,

#### **TABLE 11.1**

ABBREVIATIONS RELATING TO THE EYES

OD	Right eye (Oculus Dexter)
OS	Left eye (Oculus Sinister)
OU	Each eye or both eyes (Oculus Uterque)

and the lateral and medial rectus muscles (Figure 11.2). These muscles make a wide range of very precise eye movements possible.

The muscles of both eyes work together in coordinated movements that enable normal **binocular vision** (**bin-** means two, **ocul** means eye, and **-ar** means pertaining to). The term *binocular* refers the use of both eyes working together.

#### The Eyelids, Eyebrows, and Eye Lashes

The **upper** and **lower eyelids** of each eye help protect the eyeball from foreign matter, excessive light, and injuries due to other causes (see Figure 11.1).

- The canthus (KAN-thus) is the angle where the upper and lower eyelids meet (canth means corner of the eye, and -us is a singular noun ending) (plural, *canthi*).
- The **inner canthus** is where the eyelids meet *nearest* the nose.
- The epicanthus (ep-ih-KAN-thus) is a vertical fold of skin on either side of the nose.
- The **outer canthus** is where the eyelids meet *farthest from* the nose.
- The tarsus (TAHR-suhs), also known as the *tarsal plate*, is the framework within the upper and lower eyelids that provides the necessary stiffness and shape (tars means edge of the eyelid, and -us is a singular noun ending) (plural, *tarsi*). Note: *Tarsus* also refers to the seven tarsal bones of the instep.
- The eyebrows and eyelashes prevent foreign matter from reaching the eyes. The eyelashes consist of small hairs known as cilia (SIL-ee-ah). Cilia are also found in the nose.
- The edges of the eyelids contain oil-producing sebaceous glands. These glands are discussed in Chapter 12.

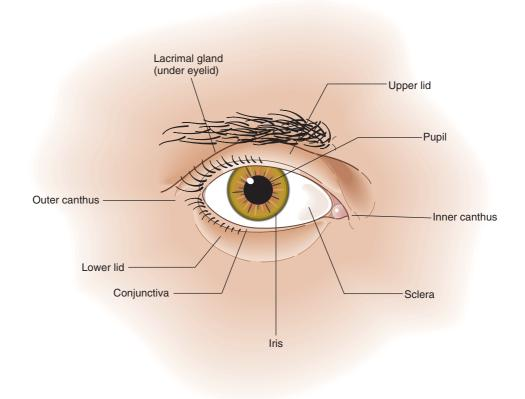

FIGURE 11.1 Major structures of the adnexa of the right eye.

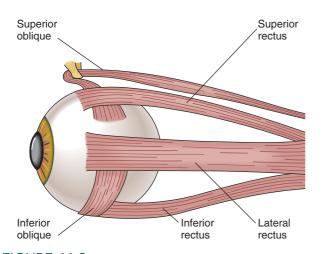

**FIGURE 11.2** Six muscles, arranged as three pairs, make major eye movement possible. The medial rectus muscle is not visible here.

#### The Conjunctiva

The **conjunctiva** (**kon**-junk-**TYE**-vah) is the transparent mucous membrane that lines the underside of each eyelid and continues to form a protective covering over the exposed surface of the eyeball (plural, *conjunctivae*) (see Figure 11.1).

#### The Lacrimal Apparatus

The **lacrimal apparatus** (LACK-rih-mal), also known as the *tear apparatus*, consists of the structures that produce, store, and remove tears.

- The lacrimal glands, which secrete lacrimal fluid (tears), are located on the underside of the upper eyelid just above the outer corner of each eye (see Figure 11.1).
   *Lacrimation* is the secretion of tears.
- The function of **lacrimal fluid**, also known as *tears*, is to maintain moisture on the anterior surface of the eyeball. Blinking distributes the lacrimal fluid across the eye.
- The lacrimal canal (LACK-rih-mal) consists of a duct at the inner corner of each eye. These ducts collect tears and empty them into the lacrimal sacs. Crying is the overflowing of tears from the lacrimal canals.
- The lacrimal sac, also known the tear sac, is an enlargement of the upper portion of the lacrimal duct.
- The lacrimal duct, also known as the *nasolacrimal duct*, is the passageway that drains excess tears into the nose.

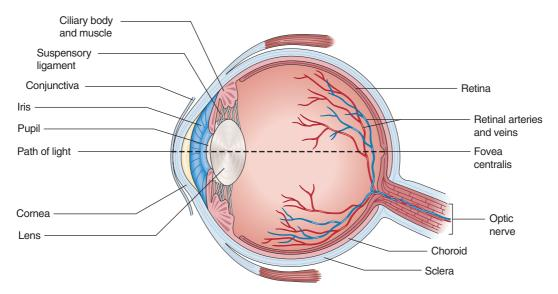

FIGURE 11.3 The structures of the eyeball shown in cross-section.

#### The Eyeball

The **eyeball**, also known as the *globe*, is a 1-inch sphere with only about one-sixth of its surface visible (Figure 11.3).

- The term optic means pertaining to the eye or sight (opt means sight, and -ic means pertaining to).
- Ocular (OCK-you-lar) means pertaining to the eye (ocul means eye, and -ar means pertaining to).
- Extraocular (eck-strah-OCK-you-lar) means outside the eyeball (extra- means on the outside, ocul means eye, and -ar means pertaining to).
- Intraocular (in-trah-OCK-you-lar) means within the eyeball (intra- means within, ocul means eye and -ar means pertaining to).

#### Walls of the Eyeball

The walls of the eyeball are made up of three layers: the sclera, choroid, and retina (Figure 11.4).

- The sclera (SKLEHR-ah), also known as the *white of the eye*, maintains the shape of the eye and protects the delicate inner layers of tissue. This tough, fibrous tissue forms the outer layer of the eye, except for the part covered by the cornea. Note: The combining form scler/o means the white of the eye, and it also means hard.
- The choroid (KOH-roid), also known as the choroid coat, is the opaque middle layer of the eyeball that contains many blood vessels and provides the blood supply for the entire eye.
   Opaque means that light cannot pass through this substance.

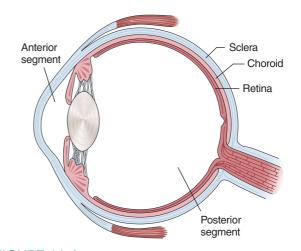

**FIGURE 11.4** The walls of the eyeball are made up of the sclera, choroid, and retina.

The retina (RET-ih-nah) is the sensitive innermost layer that lines the posterior segment of the eye. The retina receives nerve impulses and transmits them to the brain via the *optic nerve*. This is also known as the *second cranial nerve* and is discussed in Chapter 10 (see Figure 11.4).

#### Segments of the Eyeball

The interior of the eyeball is divided into the anterior and posterior segments (see Figures 11.4 and 11.5).

#### Anterior Segment of the Eye

The **anterior segment** makes up the front one-third of the eyeball. This segment is divided into anterior and posterior chambers (see Figures 11.5 and 11.6).

- The anterior chamber is located behind the cornea and in front of the iris. The posterior chamber is located behind the iris and in front of the ligaments holding the lens in place. Note: Don't confuse the posterior chamber with the posterior segment.
- These chambers are filled with aqueous fluid, also known as *aqueous humor*. *Aqueous* means watery or containing water. As used here, a *humor* is any clear body liquid or semifluid substance.
- Aqueous fluid helps the eye maintain its shape and nourishes the intraocular structures. This fluid is constantly filtered and drained through the trabecular meshwork and the canal of Schlemm (Figure 11.6).
- Intraocular pressure (IOP) is a measurement of the fluid pressure inside the eye. The rate at which aqueous fluid enters and leaves the eye regulates this pressure.

#### Posterior Segment of the Eye

The **posterior segment**, which makes up the remaining two-thirds of the eyeball, is lined with the retina and filled with **vitreous gel** (**VIT**-ree-us). Also known as *vitreous humor*, this is a soft, clear, jelly-like mass that contains millions of fine fibers. These fibers, which are attached to the surface of the retina, help the eye maintain its shape (see Figures 11.3–11.5).

#### Structures of the Retina

The rods and cones of the retina receive images that have passed through the lens of the eye. These images are converted into nerve impulses and transmitted to the brain via the optic nerve. *Rods* are the black and white receptors, and *cones* are the color receptors.

- The macula (MACK-you-lah), also known as the macula lutea, is a clearly defined yellow area in the center of the retina. This is the area of sharpest central vision.
- The fovea centralis (FOH-vee-ah sen-TRAH-lis) is a pit in the middle of the macula. Color vision is best in this area because it contains a high concentration of cones and no rods.
- The optic disk, also known as the *blind spot*, is a small region in the eye where the nerve endings of the retina enter the optic nerve. This is called the blind spot because it does not contain any rods or cones to convert images into nerve impulses.
- The **optic nerve** transmits these nerve impulses from the retina to the brain.

#### The Uveal Tract

The **uveal tract** (**YOU**-vee-ahl) is the pigmented layer of the eye. It has a rich blood supply and consists of the choroid, ciliary body, and iris (see Figure 11.3).

#### The Ciliary Body

The **ciliary body** (**SIL**-ee-ehr-ee), which is located within the choroid, is a set of muscles and suspensory ligaments that adjust the thickness of the lens to refine the focus of light rays on the retina (see Figure 11.6).

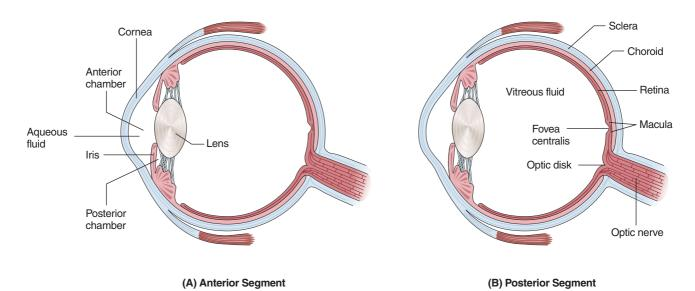

FIGURE 11.5 The segments of the eyeball. (A) The anterior segment is divided into anterior and posterior chambers. (B) The posterior segment.

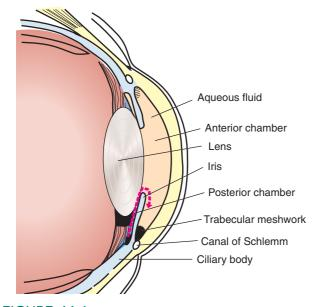

**FIGURE 11.6** The flow of aqueous fluid in the anterior segment of the eye.

- The ciliary body produces the aqueous fluid that fills the anterior segment of the eye.
- To focus on nearby objects, these muscles adjust the lens to make it *thicker*.
- To focus on distant objects, these muscles stretch the lens so it is *thinner*.

#### The Iris

The **iris** is the colorful muscular layer of the eye that surrounds the pupil (see Figure 11.3). The muscles within the iris control the amount of light that is allowed to enter the eye through the pupil.

- To *decrease* the amount of light, these circular muscles contract and make the pupil smaller.
- To *increase* the amount of light, the muscles dilate (relax) and make the pupil larger.

#### The Cornea, Pupil, and Lens

- The cornea (KOR-nee-ah) is the transparent outer surface of the eye covering the iris and pupil. It is the primary structure focusing light rays entering the eye (see Figure 11.3).
- The **pupil** is the black circular opening in the center of the iris that permits light to enter the eye.
- The lens, also known as the *crystalline lens*, is the clear, flexible, curved structure that focuses images on the retina. The lens is contained within a clear capsule located behind the iris and pupil.

#### Normal Action of the Eyes

- Accommodation (ah-kom-oh-DAY-shun) is the process whereby the eyes make adjustments for seeing objects at various distances. These adjustments include contraction (narrowing) and dilation (widening) of the pupil, movement of the eyes, and changes in the shape of the lens.
- Convergence (kon-VER-jens) is the simultaneous inward movement of the eyes toward each other. This occurs in an effort to maintain single binocular vision as an object comes nearer.
- Emmetropia (em-eh-TROH-pee-ah) is the normal relationship between the refractive power of the eye and the shape of the eye that enables light rays to focus correctly on the retina (emmetr means in proper measure, and -opia means vision condition).
- Refraction, also *refractive power*, is the ability of the lens to bend light rays so they focus on the retina. Normal refraction is shown in Figure 11.10A.
- Visual acuity (ah-KYOU-ih-tee) is the ability to distinguish object details and shape at a distance. *Acuity* means sharpness (see Figure 11.8A).

#### MEDICAL SPECIALTIES RELATED TO THE EYES

- An ophthalmologist (ahf-thal-MOL-oh-jist) is a physician who specializes in diagnosing and treating diseases and disorders of the eyes and vision (ophthalm means eye, and -ologist means specialist).
- An optometrist (op-TOM-eh-trist) holds a Doctor of Optometry degree and specializes in measuring the accuracy of vision to determine whether corrective lenses are needed (opt/o means vision, and -metrist means one who measures).

#### PATHOLOGY OF THE EYES AND VISION

#### The Eyelids

- Blepharoptosis (blef-ah-roh-TOH-sis), also known simply as *ptosis*, is drooping of the upper eyelid that is usually due to paralysis (blephar/o means eyelid, and -ptosis means drooping or sagging).
- A chalazion (kah-LAY-zee-on), also known as an *internal stye*, is a localized swelling inside the eyelid resulting from obstruction a sebaceous gland. Compare with a *hordeolum*.

- Ectropion (eck-TROH-pee-on) is the eversion of the edge of an eyelid (ec- mean out, trop means turn, and -ion means condition). *Eversion* means turning outward. This usually affects the lower lid, thereby exposing the inner surface of the eyelid to irritation and preventing tears from draining properly (Figure 11.7A). Ectropion is the opposite of *entropion*.
- Entropion (en-TROH-pee-on) is the inversion of the edge of an eyelid (en- means in, trop means turn, and -ion means condition). *Inversion* means turning inward. This usually affects the lower eyelid and causing the eyelashes to rub against the cornea (Figure 11.7B). Entropion is the opposite of *ectropion*.
- A hordeolum (hor-DEE-oh-lum), also known as a *stye*, is a pus-filled lesion on the eyelid resulting from an infection in a sebaceous gland. Compare with a *chalazion*.
- Periorbital edema is swelling surrounding the eye or eyes (peri- means surrounding, orbit means eyeball, and -al means pertaining to). *Edema* means swelling of the tissues. This swelling can cause the eyes to be partially closed by the swollen eyelids. It can also give the face a bloated appearance. This swelling is associated with conditions including allergic reactions (Chapter 6), nephrotic syndrome (Chapter 9), and cellulitis (Chapter 12).

#### **Additional Adnexa Pathology**

 Conjunctivitis (kon-junk-tih-VYE-tis), also known as pinkeye, is an inflammation of the conjunctiva that is usually caused by an infection or allergy (**conjunctiv** means conjunctiva, and **-itis** means inflammation).

- Dacryoadenitis (dack-ree-oh-ad-eh-NIGH-tis) is an inflammation of the lacrimal gland that can be caused by a bacterial, viral, or fungal infection (dacry/o means tear, aden means gland, and -itis means inflammation). Signs and symptoms of this condition include sudden severe pain, redness, and pressure in the orbit of the eye.
- Subconjunctival hemorrhage is bleeding between the conjunctiva and the sclera. This common condition, which is usually caused by an injury, creates a red area over the white of the eye.
- Xerophthalmia (zeer-ahf-THAL-mee-ah), also known as *dry eye*, is drying of eye surfaces including the conjunctiva (xer means dry, ophthalm means eye, and -ia means abnormal condition). This condition is often associated with aging. In addition, it can be due to systemic diseases such as rheumatoid arthritis or to a lack of vitamin A.

#### Uveal Tract, Cornea, Iris, and Sclera

- Iritis (eye-RYE-tis), also known as *anterior uveitis*, is an inflammation of the uveal tract affecting primarily structures in the front of the eye (ir means iris, and -itis means inflammation). This condition can be acute or chronic.
- A corneal abrasion is an injury, such as a scratch or irritation, to the outer layers of the cornea. Compare with *corneal ulcer*.

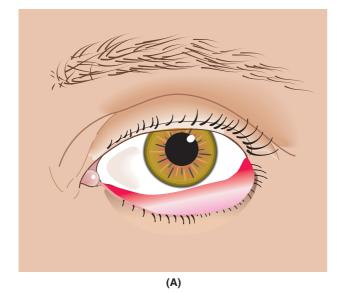

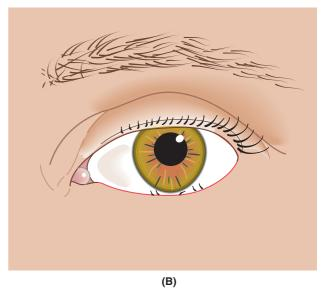

FIGURE 11.7 Disorders of the eyelid. (A) Ectropion. (B) Entropion.

- A **corneal ulcer** is a pitting of the cornea caused by an infection or injury. Although these ulcers heal with treatment, they can leave a cloudy scar that impairs vision. Compare with corneal abrasion.
- **Keratitis** (ker-ah-TYE-tis) is an inflammation of the cornea (kerat means cornea, and -itis means inflammation). Note: kerat/o also means hard. This condition can be due to many causes including bacterial, viral, or fungal infections.
- A **pterygium** (teh-**RIJ**-ee-um) is a benign growth on the cornea that can become large enough to distort vision.
- **Scleritis** (skleh-**RYE**-tis) is an inflammation of the sclera (scler means white of eye, and -itis means inflammation). This condition is usually associated with infections, chemical injuries, or autoimmune diseases.
- **Synechia** (sigh-NECK-ee-ah) is an adhesion that binds the iris to an adjacent structure such as the lens or

cornea (plural, synechiae). An adhesion holds structures together abnormally.

#### The Eye

- Anisocoria (an-ih-so-KOH-ree-ah) is a condition in which the pupils are unequal in size (anis/o means unequal, **cor** means pupil, and **-ia** means abnormal condition). This condition can be congenital or caused by a head injury, aneurysm, or pathology of the central nervous system.
- A cataract (KAT-ah-rakt) is the loss of transparency of the lens that causes a progressive loss of visual clarity. The formation of most cataracts is associated with aging; however, this condition can be congenital or due to an injury or disease (Figure 11.8B).
- **PERRLA** is an abbreviation meaning **P**upils are Equal, Round, Responsive to Light and Accommodation. This





(A)



(C)

FIGURE 11.8 Normal vision and pathologic vision changes. (A) Normal vision. (B) Vision reduced by cataracts. (C) The loss of peripheral vision due to untreated glaucoma. (D) The loss of central vision due to macular degeneration.

is a diagnostic observation, and any abnormality here could indicate a head injury or damage to the brain.

- In a retinal detachment, also known as a *detached retina*, the retina is pulled away from its attachment to the choroid in the back of the eye (Figure 11.9).
- Floaters, also known as *vitreous floaters*, are particles of cellular debris that float in the vitreous fluid and cast shadows on the retina. Floaters occur normally with aging or in association with vitreous detachments, retinal tears, or intraocular inflammations.
- Nystagmus (nis-TAG-mus) is an involuntary, constant, rhythmic movement of the eyeball that can be congenital or caused by a neurological injury or drug use.
- Papilledema (pap-ill-eh-DEE-mah), also known as choked disk, is swelling and inflammation of the optic nerve at the point of entrance into the eye through the optic disk (papill means nipple-like, and -edema means swelling). This swelling is caused by increased intracranial pressure and can be due to a tumor pressing on the optic nerve.
- A retinal tear occurs when a hole develops in the retina as it is pulled away from its normal position. See *vitreous detachment*.
- Retinitis pigmentosa (ret-ih-NIGH-tis pig-men-TOH-sah) is a progressive degeneration of the retina that affects night and peripheral vision. It can be detected by the presence of dark pigmented spots in the retina.
- Vitreous detachment occurs as aging causes the vitreous gel to slowly shrink. With this shrinkage, the fine fibers within the gel pull on the retinal surface. Usually the fibers break, allowing the vitreous to separate and shrink from the retina. In most cases, this condition is not sight-threatening and does not require

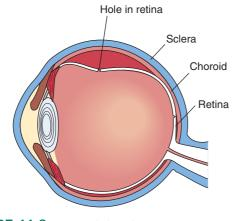

FIGURE 11.9 A retinal detachment.

treatment; however, if the fibers pull hard enough on the retina, they can cause a retinal tear.

#### Glaucoma

**Glaucoma** (glaw-**KOH**-mah) is a group of diseases characterized by increased intraocular pressure that cause damage to the retinal nerve fibers and the optic nerve (see Figure 11.8C). This increase in pressure is caused by a blockage in the flow of fluid out of the eye. If left untreated, this pressure can cause the loss of peripheral vision and eventually blindness.

- **Open-angle glaucoma**, also known as *chronic glaucoma*, is the most common form of this condition. Here the trabecular meshwork gradually becomes blocked, and this causes a buildup of pressure. Symptoms of this condition are not noticed by the patient until the optic nerve has been damaged; however, it can be detected earlier through regular eye examinations including tonometry and visual field testing. See Diagnostic Procedures of the Eyes.
- In closed-angle glaucoma, also known as *acute glaucoma*, the opening between the cornea and iris narrows so that fluid cannot reach the trabecular meshwork. This narrowing can cause a sudden increase in the intraocular pressure that produces severe pain, nausea, redness of the eye, and blurred vision. Without immediate treatment, blindness can occur in as little as 2 days.

#### Macular Degeneration

**Macular degeneration** (MACK-you-lar) is a gradually progressive condition in which the macula at the center of the retina is damaged, resulting in the loss of central vision, but not in total blindness (macul means spot, and -ar mean pertaining to). See Figure 11.8D.

- Age-related macular degeneration occurs most frequently in older people and is the leading cause of legal blindness in those over age 60.
- Dry type macular degeneration, which accounts for 90% of cases, is caused by the deterioration of the cells of the macula.
- *Wet type macular degeneration* is caused by the formation of new blood vessels that produce small hemorrhages, damaging the macula.

#### **Functional Defects**

Diplopia (dih-PLOH-pee-ah), also known as *double vision*, is the perception of two images of a single object (dipl means double, and -opia means vision

condition). It is sometimes a symptom of a serious underlying disorder such as multiple sclerosis or a brain tumor.

- Hemianopia (hem-ee-ah-NOH-pee-ah) is blindness in one-half of the visual field (hemi- mean half, anmeans without, and -opia means vision).
- Monochromatism (mon-oh-KROH-mah-tizm), also known as *color blindness*, is the inability to distinguish colors (mon/o means one, chromat means color, and -ism means condition).
- Nyctalopia (nick-tah-LOH-pee-ah), also known as night blindness, is a condition in which an individual with normal daytime vision has difficulty seeing at night (nyctal means night, and -opia means vision condition).
- Presbyopia (pres-bee-OH-pee-ah) is the condition of common changes in the eyes that occur with aging (presby means old age, and -opia means vision condition). With age, near vision declines noticeably as the lens becomes less flexible and the muscles of the ciliary body become weaker. The result is that the eyes are no longer able to focus the image properly on the retina.

#### **Strabismus**

**Strabismus** (strah-**BIZ**-mus) is a disorder in which the eyes point in different directions or are not aligned correctly because the eye muscles are unable to focus together.

- Esotropia (es-oh-TROH-pee-ah), also known as *cross-eyes*, is strabismus characterized by an inward deviation of one or both eyes (eso- means inward, trop means turn, and -ia means abnormal condition). Esotropia is the opposite of *exotropia*.
- Exotropia (eck-soh-TROH-pee-ah), also known as *walleye*, is strabismus characterized by the outward deviation of one eye relative to the other (exo- means outward, trop means turn, and -ia means abnormal condition). Exotropia is the opposite of *esotropia*.

#### **Refractive Disorders**

A **refractive disorder** is a focusing problem that occurs when the lens and cornea do not bend light so that it focuses properly on the retina (Figure 11.10).

Ametropia (am-eh-TROH-pee-ah) is any error of refraction in which images do not focus properly on the retina (ametr means out of proportion, and -opia means vision condition). Astigmatism, hyperopia, and myopia are all forms of ametropia.

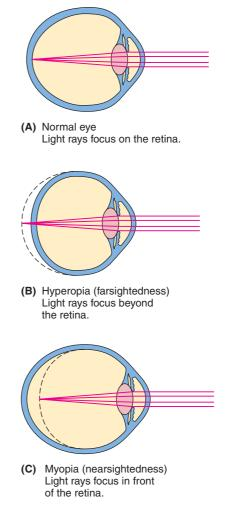

**FIGURE 11.10** Refraction. (A) Normal eye. (B) Hyperopia. (C) Myopia.

- Astigmatism (ah-STIG-mah-tizm) is a condition in which the eye does not focus properly because of uneven curvatures of the cornea.
- Hyperopia (high-per-OH-pee-ah), also known as farsightedness, is a defect in which light rays focus beyond the retina (hyper- means excessive and -opia means vision condition). This condition can occur in childhood, but usually causes difficulty after age 40 (Figure 11.10B). Hyperopia is the opposite of myopia.
- Myopia (my-OH-pee-ah), also known as *nearsightedness*, is a defect in which light rays focus in front of the retina. This condition occurs most commonly around puberty (Figure 11.10C). Myopia is the opposite of *hyperopia*.

#### **Blindness**

**Blindness** is the inability to see. Although some sight remains, *legal blindness* is the point at which, under law,

an individual is considered to be blind. A commonly used standard is that a person is legally blind when his or her best-corrected vision is reduced to 20/200 or less. See Normal Action of the Eyes earlier in this chapter.

- Amblyopia (am-blee-OH-pee-ah) is a dimness of vision or the partial loss of sight, especially in one eye, without detectable disease of the eye (ambly means dim or dull, and -opia means vision condition).
- Scotoma (skoh-TOH-mah), also known as *blind spot*, is an abnormal area of absent or depressed vision surrounded by an area of normal vision.

# DIAGNOSTIC PROCEDURES OF THE EYES AND VISION

- A Snellen chart (SC) is used to measure visual acuity. The results for each eye are recorded as a fraction with 20/20 being considered normal (Figure 11.11). The *first number* indicates the standard distance from the chart, which is 20 feet. The *second number* indicates the deviation from the norm based on the ability to read progressively smaller lines of letters on the chart.
- Refraction is an examination procedure to determine an eye's refractive error so that the best corrective lenses to be prescribed.
- A diopter (dye-AHP-tur) is the unit of measurement of a lens' refractive power.
- Ophthalmoscopy (ahf-thal-MOS-koh-pee), also known as *funduscopy*, is the visual examination of the



FIGURE 11.11 A Snellen chart is used to measure visual acuity.

fundus (back part) of the eye with an ophthalmoscope (see Figure 15.8). This examination includes the retina, optic disk, choroid, and blood vessels.

- When ophthalmoscopy is performed as part of a complete eye examination, dilation is required. *Dila-tion* in preparation for an examination of the interior of the eye is the artificial enlargement of the pupil through the use of mydriatic drops.
- Mydriatic drops (mid-ree-AT-ick) are medicated drops placed into the eyes that produce temporary paralysis. This paralysis forces the pupils to remain dilated (wide open) even in the presence of bright light.
- Slit-lamp ophthalmoscopy (ahf-thal-MOS-koh-pee) is a diagnostic procedure in which a narrow beam of light is focused onto parts of the eye to permit the ophthalmologist to examine the structures at the front of the eye including the cornea, iris, and lens.
- Tonometry (toh-NOM-eh-tree) is the measurement of intraocular pressure (ton/o means tension, and -metry means to measure). Abnormally high pressure can be an indication of glaucoma.

#### **Specialized Diagnostic Procedures**

- Fluorescein staining (flew-oh-RES-ee-in) is the application of fluorescent dye to the surface of the eye. This dye causes a corneal abrasion to appear bright green.
- Fluorescein angiography (flew-oh-RES-ee-in an-jee-OG-rah-fee) is a radiographic study of the blood vessels in the retina of the eye following the intravenous injection of a fluorescein dye as a contrast medium. The resulting *angiograms* are used to determine whether there is proper circulation in the retinal vessels.
- Visual field testing, also known as *perimetry*, is performed to determine losses in peripheral vision.
   *Peripheral* means occurring away from the center.
   Blank sections in the visual field can be symptomatic of glaucoma or an optic nerve disorder.

# TREATMENT PROCEDURES OF THE EYES AND VISION

#### The Orbit and Eyelids

An orbitotomy (or-bih-TOT-oh-mee) is a surgical incision into the orbit (orbit means bony socket, and -otomy means surgical incision). This procedure is performed for biopsy, abscess drainage, or to remove a tumor or foreign object.

- Tarsorrhaphy (tahr-SOR-ah-fee) is the partial, or complete, suturing together of the upper and lower eyelids (tars/o means eyelid, and -rrhaphy means surgical suturing). This procedure is sometimes performed to protect the eye when the lids are paralyzed and unable to close normally.
- Cosmetic procedures relating to the eyelids are discussed in Chapter 12.

#### The Conjunctiva and Eyeball

- Conjunctivoplasty (kon-junk-TYE-voh-plas-tee) is the surgical repair of the conjunctiva (conjunctiv means conjunctiva, and -plasty means surgical repair).
- A corneal transplant, also known as *keratoplasty*, is the surgical replacement of a scarred or diseased cornea with clear corneal tissue from a donor.
- An iridectomy (ir-ih-DECK-toh-mee) is the surgical removal of a portion of the tissue of the iris (irid means iris, and -ectomy means surgical removal). This procedure is most frequently performed to treat closedangle glaucoma.
- An ocular prosthesis, also known as an *artificial eye*, may be fitted to wear over a malformed eye or to replace an eyeball that is either congenitally missing or has been surgically removed. A *prosthesis* is an artificial substitute for a diseased or missing body replacement part.
- A radial keratotomy (ker-ah-TOT-oh-mee) is a surgical procedure to treat myopia (kerat means cornea, and -otomy means surgical incision). During the surgery, incisions are made in the cornea to cause it to flatten. These incisions allow the sides of the cornea to bulge outward and thereby flatten the central portion of the cornea. This brings the focal point of the eye closer to the retina and improves distance vision. Compare with LASIK.
- Vitrectomy (vih-TRECK-toh-mee) is the removal of the vitreous fluid and its replacement with a clear solution (vitr means vitreous fluid, and -ectomy means removal). This procedure is sometimes performed to treat a retinal detachment or when diabetic retinopathy causes blood to leak and cloud the vitreous fluid.

#### **Cataract Surgery**

• Lensectomy (len-SECK-toh-mee) is the general term used to describe the surgical removal of a cataract-

clouded lens (**lens** means lens, and **-ectomy** means surgical removal).

- Phacoemulsification (fack-koh-ee-mul-sih-fih-KAY-shun) is the use of ultrasonic vibration to shatter and remove the lens clouded by a cataract. This is performed through a very small opening, and the same opening is used to slide the intraocular lens into place (intra- means within, ocul means eye, and -ar mean pertaining to).
- An **intraocular lens** (IOL) is a surgically implanted replacement for a natural lens that has been removed.
- Pseudophakia (soo-doh-FAY-kee-ah) is an eye in which the natural lens has been replaced with an intraocular lens (pseudo/o means false, phak means lens, and -ia means abnormal condition).

#### **Corrective Lenses**

Refractive errors in the eye can often be corrected with lenses that alter the angle of light rays before they reach the cornea. *Concave lenses* (curved inward) are used for myopia, or nearsightedness, and *convex lenses* (curved outward) for hyperopia (farsightedness).

- Corrective lenses can combine two or three different refractive powers, one above the other, to allow for better distance vision when looking up and near vision when looking down. *Bifocals* are lenses with two powers. *Trifocals* are lenses with three powers.
- Strabismus is sometimes treated with corrective lenses, or an eye patch, covering the stronger eye and thus strengthening the muscles in the weaker eye.
- Contact lenses are refractive lenses that float directly on the tear film in front of the eye. Rigid and gaspermeable lenses cover the central part of the cornea, and disposable soft lenses cover the entire cornea.

#### Laser Treatments of the Eyes

In the treatment of eye disorders, lasers are used for many reasons. For more details on how lasers work, see Chapter 12.

- A laser iridotomy (ir-ih-DOT-oh-mee) uses a focused beam of light to create a hole in the iris of the eye (irid means iris, and -otomy means surgical incision). This procedure is performed to treat closed-angle glaucoma by creating an opening that allows aqueous fluid to flow between the anterior and posterior chambers of the front part of the eye.
- Laser trabeculoplasty (trah-BECK-you-loh-plas-tee) is used to treat open-angle glaucoma by creating openings in the trabecular meshwork to allow fluid to drain properly.

- LASIK is the acronym for Laser-Assisted in Situ
   Keratomileusis (kerat/o means cornea, and -mileusis means carving). *In situ* means in its original place.
   LASIK is used to treat vision conditions, such as myopia, that are caused by the shape of the cornea.
   During this procedure, a flap is opened in the surface of the cornea and then a laser is used to change the shape of a deep corneal layer. Compare with *radial keratotomy*.
- Photocoagulation is the use of lasers to treat some forms of wet macular degeneration by sealing leaking or damaged blood vessels.
- Retinopexy (RET-ih-noh-peck-see) is used to reattach the detached area in a retinal detachment (retin/o means retina, and -pexy means surgical fixation).
- Lasers are used to treat retinal tears by sealing the torn portion.
- Lasers are used to remove clouded tissue that can have formed in the posterior portion of the lens capsule after cataract extraction.

#### FUNCTIONS OF THE EARS

The ears are the receptor organs of hearing, and their functions are to receive sound impulses and transmit them to the brain. The inner ear also helps to maintain balance. The abbreviations relating to the ears, with the Latin words from which they originated, are shown in Table 11.2.

- The term auditory (AW-dih-tor-ee) means pertaining to the sense of hearing (audit means hearing or sense of hearing, and -ory means pertaining to).
- Acoustic (ah-KOOS-tick) means relating to sound or hearing (acous means hearing or sound, and -tic means pertaining to).

#### STRUCTURES OF THE EARS

The ear is divided into three separate regions: the outer ear, the middle ear, and the inner ear (Figure 11.12).

#### **TABLE 11.2**

#### ABBREVIATIONS RELATING TO THE EARS

AD	Right ear (Auris Dexter)
AS	Left ear (Auris Sinister)
AU	Each ear or both ears (Auris Uterque)

#### The Outer Ear

- The pinna (PIN-nah), also known as the *auricle*, is the external portion of the ear. This structure catches sound waves and transmits them into the external auditory canal.
- The **external auditory canal** transmits sound waves from the pinna to the tympanic membrane (eardrum) of the middle ear.
- Cerumen (seh-ROO-men), also known as *earwax*, is secreted by ceruminous glands that line the auditory canal. This sticky yellow-brown substance has protective functions because it traps small insects, dust, debris, and certain bacteria to prevent them from entering the middle ear.

#### The Middle Ear

The **middle ear**, which located between outer ear and the inner ear, transmits sound across this space (Figure 11.13).

- The tympanic membrane (tim-PAN-ick), also known as the *eardrum*, is located between the outer and middle ear (Figure 11.13). The word parts myring/o and tympan/o both mean tympanic membrane. When sound waves reach the eardrum, this membrane transmits the sound by vibrating.
- The middle ear is surrounded by the mastoid bone cells, which are hollow air spaces located in the mastoid process of the temporal bone.

#### The Auditory Ossicles

The **auditory ossicles (OSS**-ih-kulz) are three small bones found in the middle ear (see Figure 11.12). These bones transmit the sound waves from the eardrum to the inner ear by vibration. These bones, which are named for the Latin terms that describe their shapes, are the

- Malleus (MAL-ee-us), also known as the hammer.
- Incus (ING-kus), also known as the *anvil*.
- **Stapes** (STAY-peez), also known as the *stirrup*.

#### The Eustachian Tubes

The **eustachian tubes** (you-**STAY**-shun), also known as the *auditory tubes*, are narrow tubes that lead from the middle ear to the nasal cavity and the throat. These tubes equalize the air pressure in the middle ear with that of the outside atmosphere.

#### The Inner Ear

The **inner ear**, also known as the *labyrinth*, contains the sensory receptors for hearing and balance (see Figure 11.12).

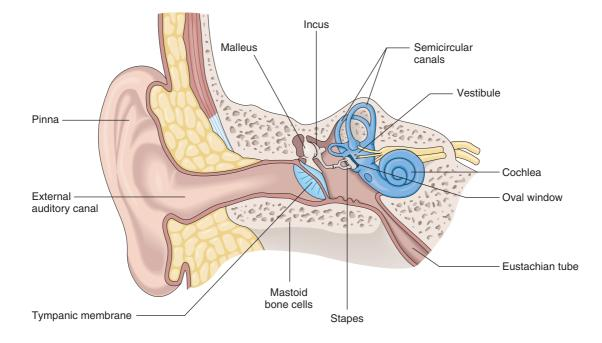

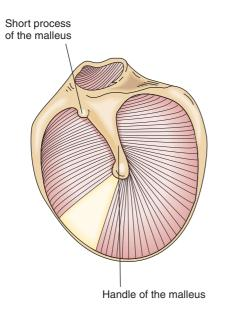

FIGURE 11.13 Schematic of the normal tympanic membrane as viewed from the auditory canal.

- The oval window, which is located under the base of the stapes, is the membrane that separates the middle ear from the inner ear. Vibrations enter the inner ear through this structure.
- The cochlea (KOCK-lee-ah) is the snail-shaped, fluid-filled structure that forms the inner ear. Located within the cochlea are the cochlear duct, the organ of Corti, the semicircular canals, and the acoustic nerves.
- The cochlear duct is a fluid filled cavity within the cochlea that vibrates when sound waves strike it.

- The organ of Corti receives the vibrations from the cochlear duct and relays them to the auditory nerve fibers. These fibers transmit them to the auditory center of the brain's cerebral cortex, where they are heard and interpreted.
- The three semicircular canals contain the liquid *endo-lymph* and sensitive hair-like cells. The bending of these hair-like cells in response to the movements of the head sets up impulses in nerve fibers to help maintain equilibrium. *Equilibrium* is the state of balance.
- The acoustic nerves (cranial nerve VIII) transmit this information to the brain, and the brain sends messages to muscles in all parts of the body to ensure that equilibrium is maintained.

# **Normal Action of the Ears**

- Air conduction is the process by which sound waves enter the ear through the pinna. These waves then travel down the external auditory canal and strike the tympanic membrane between the outer and middle ear.
- Bone conduction occurs as the eardrum vibrates and moves the auditory ossicles. These bones conduct the sound waves through the middle ear to the oval window of the inner ear.
- Sensorineural conduction occurs when sound vibrations reach the inner ear. From here, the structures of the inner ear receive the sound waves and relay them to auditory nerve for transmission to the brain.

# MEDICAL SPECIALTIES RELATED TO THE EARS

An audiologist (aw-dee-OL-oh-jist) specializes in the measurement of hearing function and in the rehabilitation of persons with hearing impairments (audi means hearing, and -ologist means specialist).

# PATHOLOGY OF THE EARS AND HEARING

# The Outer Ear

- Impacted cerumen is an accumulation of earwax that forms a solid mass by adhering to the walls of the external auditory canal. *Impacted* means lodged or wedged firmly in place.
- Otalgia (oh-TAL-gee-ah), also known as an *earache*, is pain in the ear (ot means ear, and -algia means pain).
- Otitis (oh-TYE-tis) means any inflammation of the ear (ot means ear, and -itis means inflammation). The second part of the term gives the location of the inflammation: *otitis externa* is an inflammation of external auditory canal; *otitis media* is an inflammation of the middle ear; and *otitis interna* is an inflammation of the inner ear.
- Otomycosis (oh-toh-my-KOH-sis), also known as swimmer's ear, is a fungal infection of the external auditory canal (ot/o means ear, myc means fungus, and -osis means abnormal condition).
- Otopyorrhea (oh-toh-pye-oh-REE-ah) is the flow of pus from the ear (ot/o means ear, py/o means pus, and -rrhea means flow or discharge).
- Otorrhagia (oh-toh-RAY-jee-ah) is bleeding from the ear (ot/o means ear, and -rrhagia means bleeding).

# The Middle Ear

- Barotrauma (bar-oh-TRAW-mah) is pressure-related ear discomfort that can be caused by pressure changes when flying, driving in the mountains, scuba diving, or when the eustachian tube is blocked (bar/o means pressure, and -trauma means injury).
- Eustachitis (you-stay-KYE-tis), also known as *salpin-gitis*, is inflammation of the eustachian tube (eustach means eustachian tube, and -itis means inflammation).
- Mastoiditis (mas-toy-DYE-tis) is an inflammation of any part of the mastoid bone cells (mastoid means mastoid process, and -itis means inflammation). This condition may develop when an infection in the middle

ear that cannot be controlled with antibiotics spreads to the mastoid cells.

- Infectious myringitis (mir-in-JIGH-tis) is a contagious inflammation that causes painful blisters on the eardrum (myring means eardrum, and -itis means inflammation). This condition is associated with a middle ear infection.
- Otosclerosis (oh-toh-skleh-ROH-sis) is the ankylosis of the bones of the middle ear, resulting in a conductive hearing loss (ot/o means ear, and -sclerosis means abnormal hardening). *Ankylosis* means fused together. This condition is treated with a stapedectomy.
- Patulous eustachian tube (PAT-you-lus) is distention of the eustachian tube. *Patulous* means extended, spread wide open.

## **Otitis Media**

**Otitis media** (oh-**TYE**-tis **MEE**-dee-ah) is an inflammation of the middle ear.

- Acute otitis media is usually associated with an upper respiratory infection and is most commonly seen in young children. This condition can lead to a *ruptured eardrum* due to the buildup of pus or fluid in the middle ear.
- Serous otitis media is a fluid buildup in the middle ear that can follow acute otitis media or can be caused by obstruction of the eustachian tube (Figure 11.14A).
- Acute purulent otitis media is a buildup of pus within the middle ear due to infection (Figure 11.14B).
   *Purulent* means producing or containing pus.

## The Inner Ear

- Labyrinthitis (lab-ih-rin-THIGH-tis) is an inflammation of the labyrinth that can result in vertigo and deafness (labyrinth means labyrinth, and -itis means inflammation).
- Vertigo (VER-tih-goh) is a sense of whirling, dizziness, and the loss of balance, that is often combined with nausea and vomiting. Although it is a symptom of many disorders, recurrent vertigo is sometimes associated with inner ear problems such as Ménière's syndrome.
- Ménière's syndrome is a rare chronic disease in which the amount of fluid in the inner ear increases intermittently, producing attacks of vertigo, a fluctuating hearing loss (usually in one ear), and tinnitus.
- Tinnitus (tih-NIGH-tus) is a ringing, buzzing, or roaring sound in one or both ears. It is often associated with

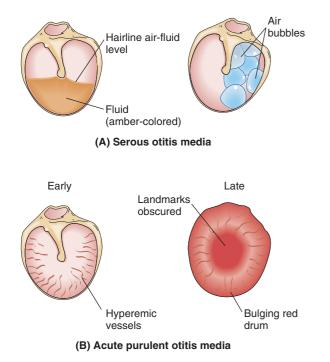

**FIGURE 11.14** The tympanic membrane in the presence of otitis media. (A) Serous otitis media. (B) Acute purulent otitis media. *Hyperemic* means increased blood within these vessels.

hearing loss, and is more likely to occur when there has been prolonged exposure to loud noises.

# **Hearing Loss**

- Deafness is the complete or partial loss of the ability to hear. It can range from the inability to hear sounds of a certain pitch or intensity, to a complete loss of hearing.
- Presbycusis (pres-beh-KOO-sis) is a gradual loss of sensorineural hearing that occurs as the body ages (presby means old age, and -cusis means hearing).
- A conductive hearing loss occurs when sound waves are prevented from passing from the air to the fluidfilled inner ear. Causes of this hearing loss include a buildup of earwax, infection, fluid in the middle ear, a punctured eardrum, otosclerosis, and scarring.
- A sensorineural hearing loss, also known as *nerve deafness*, develops when the auditory nerve or hair cells in the inner ear are damaged. The source of this hearing loss can be located in the inner ear, in the nerve from the inner ear to the brain, or in the brain.

## **Noise-Induced Hearing Loss**

A **noise-induced hearing loss** (NIHL) is a type of nerve deafness caused by repeated exposure to extremely loud

noises such as a gunshot, or to moderately loud noise that continues for long periods of time.

- These noises can permanently damage the hair cells in the cochlea, and at least partial hearing loss occurs. Unfortunately, this gradual hearing loss usually isn't noticed until some hearing has been permanently destroyed.
- Any sound above 90 decibels (db) can cause some hearing loss if the exposure is prolonged (Figure 11.15). Most portable music players can produce sounds up to 120 db which is louder than a lawn mower or a chain saw and is the equivalent to an ambulance siren.

# DIAGNOSTIC PROCEDURES OF THE EARS AND HEARING

An audiological evaluation, also known as speech audiometry, is the measurement of the ability to hear and understand speech sounds based on their pitch and loudness. This testing is best achieved in a soundtreated room with earphones. The resulting graph is

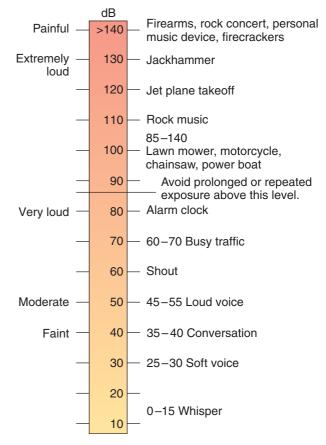

FIGURE 11.15 A decibel scale of frequently heard sounds.

an *audiogram* that represents the ability to hear a variety of sounds at various loudness levels.

- Audiometry (aw-dee-OM-eh-tree) is the use of an audiometer to measure hearing acuity (audi/o means hearing, and -metry means to measure). An *audiometer* is an electronic device that produces acoustic stimuli of a set frequency and intensity.
- Sound is measured in two different ways. A hertz (Hz) is a measure of sound frequency that determines how high or low a pitch is. A decibel is commonly used as the measurement of the loudness of sound.
- An *otoscope*, which is used to examine the external ear canal, is discussed in Chapter 15.
- Monaural testing (mon-AW-rahl) involves one ear (mon- means one, aur means hearing, and -al means pertaining to). Compare with *binaural testing*.
- Binauraltesting (bye-NAW-rul *or* bin-AW-rahl) involves both ears (bi- means two, aur means hearing, and -al means pertaining to). Compare with *monaural testing*.
- Tympanometry (tim-pah-NOM-eh-tree) is the use of air pressure in the ear canal to test for disorders of the middle ear (tympan/o means eardrum, and -metry means to measure). The resulting record is a tympanogram. This is used to test for middle ear fluid buildup or eustachian tube obstruction, or to evaluate a conductive hearing loss.

# TREATMENT PROCEDURES OF THE EARS AND HEARING

# The Outer Ear

 Otoplasty (OH-toh-plas-tee) is the surgical repair of the pinna of the ear (ot/o means ear, and -plasty means surgical repair).

# The Middle Ear

- A mastoidectomy (mas-toy-DECK-toh-mee) is the surgical removal of mastoid cells (mastoid means mastoid process, and -ectomy means surgical removal). This procedure is used to treat a mastoiditis that cannot be controlled with antibiotics or in preparation for the placement of a cochlear implant.
- A myringotomy (mir-in-GOT-oh-mee) is the surgical incision in the eardrum to create an opening for the placement of tympanostomy tubes (myring means eardrum, and -otomy means surgical incision).
- Tympanostomy tubes (tim-pan-OSS-toh-mee), also known as *pediatric ear tubes*, are tiny ventilating tubes placed through the eardrum to provide ongoing drainage for fluids and to relieve pressure that can build up after childhood ear infections (Figure 11.16).
- Tympanoplasty (tim-pah-noh-PLAS-tee) is the surgical correction of a damaged middle ear, either to cure chronic inflammation or to restore function (tympan/o means eardrum, and -plasty means a surgical repair).
- A stapedectomy (stay-peh-DECK-toh-mee) is the surgical removal of the top portion of the stapes bone and the insertion of a small prosthetic device known as a piston that conducts sound vibrations to the inner ear.

# The Inner Ear

- Fenestration (fen-es-TRAY-shun) is a surgical procedure in which a new opening is created in the labyrinth to restore hearing (fenestra means window, and -tion means process).
- A hearing aid is an external electronic device that uses a microphone to detect sounds. The sounds may be

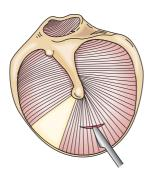

Tympanic membrane incision

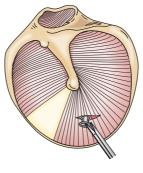

Tube placement

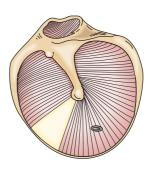

Tympanoplasty completed

FIGURE 11.16 Tympanoplasty and the placement of a pediatric ear tube.

coded into a digital representation and are filtered to best compensate for the hearing loss before being amplified into the ear canal. Sensorineural hearing loss can sometimes be corrected with a hearing aid.

- A labyrinthectomy (lab-ih-rin-THECK-toh-mee) is the surgical removal of all or a portion of the labyrinth (labyrinth means labyrinth, and -ectomy means surgical removal). This procedure is performed to relieve uncontrolled vertigo; however, this procedure causes a complete hearing loss in the affected ear.
- A labyrinthotomy (lab-ih-rin-THOT-oh-mee) is a surgical incision between two of the fluid chambers of the labyrinth to allow the pressure to equalize (labyrinth means labyrinth, and -otomy means a surgical incision). This procedure is performed to relieve severe vertigo; however, about half of patients suffer some loss of high tone hearing in the affected ear.

#### **Cochlear Implant**

A **cochlear implant** (**KOCK**-lee-ar) is an implanted electronic device that can give a deaf person a useful auditory understanding of the environment and/or hearing and help them to understand speech (Figure 11.17). The external speech processor captures sounds and converts them into digital signals. Electrodes implanted in the cochlea receive the signals and stimulate the auditory nerve. The brain receives these signals and perceives them as sound.

# ABBREVIATIONS RELATED TO THE SPECIAL SENSES

Table 11.3 presents an overview of the abbreviations related to the terms introduced in this chapter. Note: To avoid errors or confusion, always be cautious when using abbreviations.

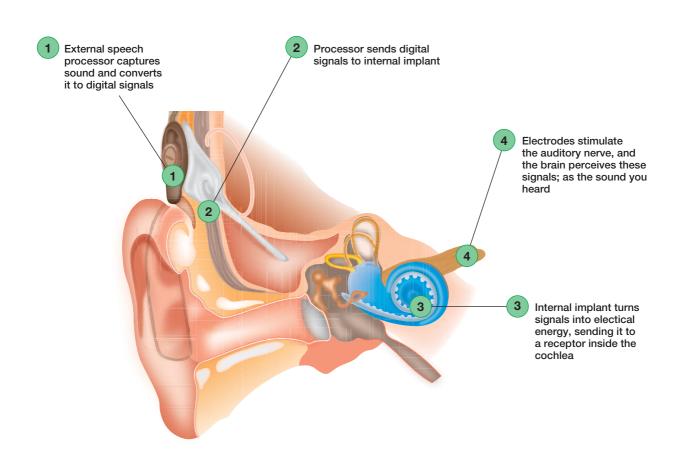

FIGURE 11.17 A cochlear implant transmits signals to electrodes that are implanted in the cochlea. This provides limited hearing for an individual who has been deaf since birth.

#### **TABLE 11.3**

ABBREVIATIONS RELATED TO THE SPECIAL SENSES

astigmatism = AS	AS = astigmatism
cataract = CAT	<b>CAT</b> = cataract
conjunctivitis = Cl	<b>CI</b> = conjunctivitis
<b>diopter</b> = D, Dptr	D, Dptr = diopter
emmetropia = EM, em	EM, em = emmetropia
fluorescein angiography = FA, FAG	<b>FA</b> , <b>FAG</b> = fluorescein angiography
<b>glaucoma</b> = G, glc	<b>G, glc</b> = glaucoma
macular degeneration = MD	<b>MD</b> = macular degeneration
radial keratotomy = RK	<b>RK</b> = radial keratotomy
retinal detachment = RD	<b>RD</b> = retinal detachment
visual acuity = V, VA	V, VA = visual acuity

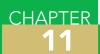

# LEARNING EXERCISES

# MATCHING WORD PARTS 1

Write the correct answer in the middle column.

	Definition	Correct Answer	Possible Answers
11.1.	cornea, hard		opt/o
11.2.	eyelid		-metry
11.3.	eyes, vision		kerat/o
11.4.	hearing		-cusis
11.5.	to measure		blephar/o

# MATCHING WORD PARTS 2

Write the correct answer in the middle column.

	Definition	Correct Answer	Possible Answers
11.6.	eardrum		presby/o
11.7.	eye, vision		-opia
11.8.	iris of the eye		ophthalm/o
11.9.	old age		myring/o
11.10.	vision condition		irid/o

# MATCHING WORD PARTS 3

Write the correct answer in the middle column.

Definition	Correct Answer	Possible Answers
11.11. ear		tympan/o
11.12. eardrum		trop/o
11.13. hard, white of eye		scler/o

11.14. retina			1	etin/o
11.15. turn				ot/o
DEFINITIONS				
Select the correct ans	wer and write it on	the line provided.		
11.16. The		is the structure that mai	ntains the shape of the ey	e and protects the delicate
inner tissues.				
choroid	con	junctiva	cornea	sclera
11.17. The			is the snail-shaped, flu	uid-filled structure that forms
the inner ear.				
cochlea	eus	tachian tube	organ of Corti	semicircular canal
11.18. The			is also known as the	blind spot of the eye.
fovea central	is mae	cula	optic disk	optic nerve
11.19. The			lies between the out	er ear and the middle ear.
mastoid cells	s ova	l window	pinna	tympanic membrane
11.20. The			separates the middle	ear from the inner ear.
eustachian tu	ıbe inn	er canthus	oval window	tympanic membrane
11.21. The auditory of	ossicle, which is als	o known as the anvil, is t	he	
incus	laby	yrinth	malleus	stapes
11.22. The term mea	ning lessening of th	ne accommodation of the	lens that occurs normally	v with aging
is				

	ametropia	amblyopia	presbyopia	presbycusis
11.23.	Laser	is used to repair a det	ached retina.	
	keratoplasty	photocoagulation	retinopexy	trabeculoplasty
11.24.	The turning inward of the e	dge of the eyelid is known as		
	ectropion	emmetropia	entropion	esotropia

#### **342** CHAPTER 11

11.25. Acute \_\_\_\_\_\_ otitis media is a buildup of pus within the middle ear.

effusive	inflammatory	purulent	serous
----------	--------------	----------	--------

# MATCHING CONDITIONS

Write the correct answer in the middle column.

Definition	Correct Answer	<b>Possible Answers</b>
11.26. cross-eyes		strabismus
11.27. double vision		myopia
11.28. farsightedness		hyperopia
11.29. nearsightedness		esotropia
11.30. squint		diplopia

# WHICH WORD?

Select the correct answer and write it on the line provided.

11.31.	Α	is the unit of measurement of a lens' refractive power.
	decibel	diopter
11.32.	The term meaning bleeding	from the ears is
	otorrhagia	otorrhea
11.33.	A	is the surgical incision of the eardrum to create an opening for the placement of
	tympanostomy tubes.	
	myringotomy	tympanoplasty
11.34.	A visual field test to determine	ne losses in peripheral vision is used to diagnose
	cataracts	glaucoma
11.35.	A	hearing test that involves both ears.
	binaural	binocular

#### SPELLING COUNTS

Find the misspelled word in each sentence. Then write that word, spelled correctly, on the line provided.

- 11.36. The euctachian tubes lead from the middle ear to the nasal cavity and the throat.
- 11.37. Cerunem, also known as earwax, is secreted by glands that line the external auditory
  - canal.
- 11.38. Astegmatism is a condition in which the eye does not focus properly because of uneven curvatures of the cornea.
- 11.39. A laberinthotomy is a surgical incision between two of the fluid chambers of the labyrinth to allow the pressure to equalize.

11.40. A Snellan chart is used to measure visual acuity.

#### **ABBREVIATION IDENTIFICATION**

In the space provided, write the words that each abbreviation stands for.

11.41. AS	
11.42. <b>IOL</b>	
11.43. <b>UD</b>	
11.44. <b>IOP</b>	
11.45. <b>MD</b> .	

## TERM SELECTION

Select	Select the correct answer and write it on the line provided.				
11.46.	11.46. A radial keratotomy is performed to treat				
	cataracts	hyperopia	myopia	strabismus	
11.47.	-	oupils are unequal in size is k	nown		
	as		·		
	anisocoria	choked disk	macular degeneration	synechia	
11.48.	Α	is performed in preparation	n for the placement of a cochl	ear implant.	
	keratoplasty	labyrinthectomy	mastoidectomy	myringoplasty	

11.49.	The condition also know	n as a stye is		
	blepharoptosis	chalazion	hordeolum	subconjunctival hemorrhage
11.50.	The medical term for the	condition commonly know	n as swimmer's ear is _	
	otalgia	otitis	otomycosis	otopyorrhea
SENTE	INCE COMPLETION			
Write (	he correct term on the lir	ne provided.		
11.51.	The ability of the lens to	bend light rays so they focu	is on the retina is know	n as
11.52.	A sense of whirling, dizzi	ness, and the loss of balance	e is called	
11.53.	A/An	is a specialist in a	measuring the accuracy	of vision.
11.54.	An inflammation of the c	cornea that can be due to m	any causes, including b	acterial, viral, or fungal infections,
	is known as	·		
11.55.	The medical term meaning	ng color blindness is	·	
Wor	SURGERY			
Divide	each term into its compo	nent word parts. Write thes	e word parts, in sequen	ce, on the lines provided. When
necess	ary use a slash (/) to indi	cate a combining vowel. (Ye	ou may not need all of t	he lines provided.)
11.56.	<b>Ophthalmoscopy</b> is the	visual examination of the	fundus of the eye.	
11.57.	<b>Emmetropia</b> is the norr	nal relationship between th	ne refractive power of the	he eye and the shape of the eye
	that enables light rays to	o focus correctly on the ret	ina	
11.58.	<b>Otopyorrhea</b> is the flow	of pus from the ear.		
11.59.	Presbycusis is a gradua	l loss of sensorineural hear	ing that occurs as the b	body ages.
11.59.	Presbycusis is a gradua	l loss of sensorineural hear	ing that occurs as the b	body ages.

11.60. Xerophthalmia is drying of eye surfaces, including the conjunctiva, that is often associated with aging.

### TRUE/FALSE

If the statement is true, write **True** on the line. If the statement is false, write **False** on the line.

- 11.61. \_\_\_\_\_ Rods in the retina are the receptors for color.
- 11.62. \_\_\_\_\_ Aqueous fluid is drained through the canal of Schlemm.
- 11.63. \_\_\_\_\_\_ Visual field testing is performed to determine the presence of cataracts.
- 11.64. \_\_\_\_\_ Dacryoadenitis is an inflammation of the lacrimal gland that can be caused by a bacterial, viral, or fungal infection.

11.65. \_\_\_\_\_ Tarsorrhaphy is the suturing together of the upper and lower eyelids.

#### **CLINICAL CONDITIONS**

Write the correct answer on the line provided.

- 11.66. Following a boxing match, Jack Lawson required \_\_\_\_\_\_ to repair the injured pinna of his ear.
- 11.67. During his scuba diving expedition, Jose Ortega suffered from pressure-related ear discomfort. The medical term for this condition is \_\_\_\_\_\_.
- 11.68. Margo Spencer was diagnosed with closed-angle glaucoma affecting her left eye. She is scheduled to have a/an \_\_\_\_\_\_ performed to treat this condition.
- 11.69. Edward Cooke was diagnosed as having \_\_\_\_\_\_. This condition is characterized by blindness in one-half of the visual field.
- 11.70. While gathering branches after the storm, Vern Passman scratched the cornea of his eye. To diagnose the damage, his ophthalmologist performed \_\_\_\_\_\_\_ staining, which caused the corneal abrasions to appear bright green.
- 11.71. Ted Milligan was treated for an allergic reaction to being stung by a wasp. His reaction was swelling around his eyes, and this is known as \_\_\_\_\_\_ edema.
- 11.72. Adrienne Jacobus is unable to drive at night because she suffers from night blindness. The medical term for this condition is \_\_\_\_\_\_\_.

#### 346 CHAPTER 11

11.73. James Escobar complained of a ringing sound in his ears. His physician refers to this condition

as \_\_\_\_\_ .

- 11.74. Although it is a benign growth, the \_\_\_\_\_\_ on Ingrid's eye required treatment because it had grown large enough to distort her vision.
- 11.75. Susie Harris was diagnosed as having \_\_\_\_\_\_\_. Her mother referred to this condition as pinkeye.

WHICH IS THE CORRECT MEDICAL TERM?

Select the correct answer and write it on the line provided.

11.76. Commonly known as choked disk, \_\_\_\_\_\_ is swelling and inflammation of the optic nerve at the point of entrance into the eye through the optic disk.

eustachitis	papilledema	tinnitus	xerophthalmia
-------------	-------------	----------	---------------

11.77. An adhesion that binds the iris to an adjacent structure such as the lens or cornea is known

	as	·		
	blepharoptosis	convergence	scleritis	synechia
11.78.	The term	describes any error	of refraction in which images	do not focus properly on
	the retina.			
	ametropia	diplopia	esotropia	hemianopia
11.79.	A	is a localized swelling insid	le the eyelid resulting from ob	ostruction of one of the
	sebaceous glands.			
	chalazion	hordeolum	papilledema	pterygium
11.80.	The term		describes an accum	ulation of earwax in the
	auditory canal.			
	canthus	impacted cerumen	otitis externa	pseudophakia

#### CHALLENGE WORD BUILDING

These terms are *not* found in this chapter; however, they are made up of the following familiar word parts. If you need help in creating the term, refer to your medical dictionary.

blephar/o	-algia
irid/o	-ectomy
lacrim/o	-edema
ophthalm/o	-itis
labyrinth/o	-ology
retin/o	-otomy

-pathy

11.81. Pain felt in the iris is known as \_\_\_\_\_\_.

11.82. Inflammation of the eyelid is known as \_\_\_\_\_\_.

11.83. An incision into the iris is a/an \_\_\_\_\_\_.

11.84. The term \_\_\_\_\_ means any disease of the retina.

11.85. The medical specialty concerned with the eye, its diseases, and refractive errors is known

as \_\_\_\_\_ .

11.86. Swelling of the eyelid is known as \_\_\_\_\_\_.

11.87. A surgical incision into the lacrimal duct is a/an \_\_\_\_\_\_.

11.88. The surgical removal of the labyrinth of the inner ear is a/an \_\_\_\_\_\_.

11.89. The term meaning any disease of the iris is \_\_\_\_\_\_.

11.90. Inflammation of the retina is known as \_\_\_\_\_\_.

#### 348 CHAPTER 11

#### LABELING EXERCISES

Identify the numbered items on the accompanying figures.

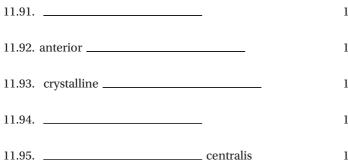

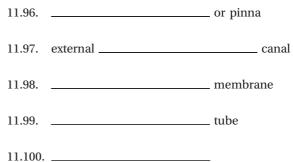

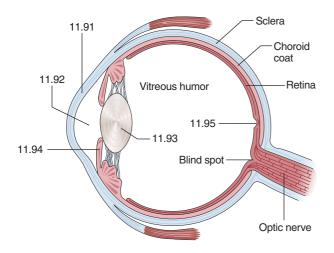

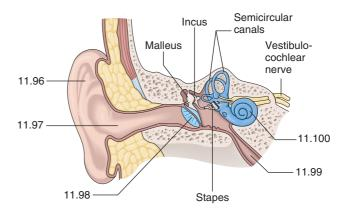

# THE HUMAN TOUCH: CRITICAL THINKING EXERCISE

The following story and questions are designed to stimulate critical thinking through class discussion or as a brief essay response. There are no right or wrong answers to these questions.

William Davis is 62 years old. He was employed as a postal worker until his declining eyesight forced him into early retirement a few months ago. His wife, Mildred, died last year of complications from diabetes after a prolonged and expensive hospitalization. Mr. Davis does not trust the medical community and because of this distrust, he has not been to a doctor since his wife's death.

*Mr.* Davis is not considered legally blind, but his presbyopia and the advancing cataract in his right eye are starting to interfere with his ability to take care of himself. He still drives to the market once a week, but other drivers get angry and honk at him. He pays for his groceries with a credit card because he is afraid the cashier will cheat him if he accidentally gives her the wrong bills. He complains that the cleaning lady hides things from him and deliberately leaves the furniture out of place. When she leaves, he can't find his slippers or an ashtray. Yesterday, he put his lit pipe down in a wooden bowl by accident.

His son insists on taking him to see the ophthalmologist who treated his wife's diabetic retinopathy. Dr. Hsing believes Mr. Davis's sight can be improved in the right eye by performing cataract surgery. Mr. Davis listens in fear as the doctor explains. "Without this procedure, your sight will only get worse."

Mr. Davis thinks about all the medical procedures that were tried on Mildred, and she died anyway. He doesn't want to go into the hospital, and he doesn't want any operations. But his son is talking about taking away his car if he doesn't do something about his failing sight. "What more can be taken away from me?" he thinks bitterly. "First my wife, then my job, and now my independence."

#### **Suggested Discussion Topics**

- **1.** Discuss how Mr. Davis's loss of sight is affecting the way he treats others and is treated by them.
- **2.** Mr. Davis is a patient at the clinic where you work. Discuss the ways you would adjust your usual routine to accommodate his needs.
- **3.** Discuss why cataract surgery would be scary to Mr. Davis and what Dr. Hsing and his staff could do to ease his apprehension.
- **4.** If Mr. Davis does not go ahead with the surgery, what help might he receive from an agency for the visually impaired? What groups might be available to help him deal with his grief and depression?



CHAPTER

# SKIN: THE INTEGUMENTARY **S**YSTEM

# **Overview of Structures, Combining Forms, and Functions**

# OF THE INTEGUMENTARY SYSTEM

Major Structures	Related Combining Forms	PRIMARY FUNCTIONS
Skin	cutane/o, dermat/o, derm/o	Intact skin is the first line of defense for the immune system. Waterproofs the body and is the major receptor for the sense of touch.
Sebaceous Glands	seb/o	Secrete sebum (oil) to lubricate the skin and discourage the growth of bacteria on the skin.
Sweat Glands	hidr/o	Secrete sweat to regulate body temperature and water content, and excrete some metabolic waste.
Hair	pil/i, pil/o	Aids in controlling the loss of body heat.
Nails	onych/o, ungu/o	Protect the dorsal surface of the last bone of each finger and toe.

# VOCABULARY RELATED TO THE INTEGUMENTARY SYSTEM

This list contains essential word parts and medical terms for this chapter. These terms are pronounced on the student StudyWARE<sup>™</sup> CD-ROM and Audio CDs that are available for use with this text. These and the other important **primary terms** are shown in boldface throughout the chapter. *Secondary terms*, which appear in *orange* italics, clarify the meaning of primary terms.

#### **Word Parts**

- bi/o
- derm/o, dermat/o
- erythr/o
- hidr/o
- hirsut/o
- kerat/o
- lip/o
- melan/o
- myc/o
- onych/o
- pedicul/o
  rhytid/o
- seb/o
- □ urtic/o □ xer/o

# **Medical Terms**

- actinic keratosis (ack-TIN-ick kerr-ah-TOH-sis)
- □ albinism (AL-bih-niz-um)
- **alopecia** (al-oh-PEE-shee-ah)
- □ blepharoplasty (BLEF-ah-roh-plas-tee)
- Dulla (BULL-ah)
- **carbuncle** (KAR-bung-kul)
- **cellulitis** (sell-you-LYE-tis)
- Chloasma (kloh-AZ-mah)
- **cicatrix** (sick-AY-tricks)
- □ comedo (KOM-eh-doh)
- debridement (day-breed-MON)
- dermatitis (der-mah-TYE-tis)
- diaphoresis (dye-ah-foh-REE-sis)
- dysplastic nevi (dis-PLAS-tick NEE-vye)
- cchymosis (eck-ih-MOH-sis)
- eczema (ECK-zeh-mah)
- erythema (er-ih-THEE-mah)
- erythroderma (eh-rith-roh-DER-mah)

- exfoliative dermatitis (ecks-FOH-lee-ay-tiv eh-rith-roh-DER-mah)
   folliculitis (foh-lick-you-LYE-tis)
- **furuncles** (FYOU-rung-kulz)
- **granuloma** (gran-you-LOH-mah)
- hematoma (hee-mah-TOH-mah)
- hirsutism (HER-soot-izm)
- **ichthyosis** (ick-thee-OH-sis)
- impetigo (im-peh-TYE-go)
- keloid (KEE-loid)
- keratosis (kerr-ah-TOH-sis)
- koilonychia (koy-loh-NICK-ee-ah)
- □ **lipedema** (lip-eh-**DEE**-mah)
- lipoma (lih-POH-mah)
- □ **lupus erythematosus** (LOO-pus er-ih-theemah-TOH-sus)
- **macule** (MACK-youl)
- malignant melanoma (mel-ah-NOH-mah)
- ☐ miliaria (mill-ee-AYR-ee-ah)
- **necrotizing fasciitis (fas**-ee-EYE-tis)
- **onychocryptosis** (on-ih-koh-krip-**TOH**-sis)
- onychomycosis (on-ih-koh-my-KOH-sis)
- **papilloma** (**pap**-ih-**LOH**-mah)
- **papule** (PAP-youl)
- **paronychia** (par-oh-NICK-ee-ah)
- **pediculosis** (pee-dick-you-LOH-sis)
- **petechiae** (pee-**TEE**-kee-ee)
- **pruritus** (proo-**RYE**-tus)
- **psoriasis** (soh-**RYE**-uh-sis)
- **purpura** (**PUR**-pew-rah)
- **purulent** (**PYOU**-roo-lent)
- **rhytidectomy** (**rit**-ih-**DECK**-toh-mee)
- **rosacea** (roh-**ZAY**-shee-ah)
- **scabies** (SKAY-beez)
- **scleroderma** (sklehr-oh-DER-mah)
- seborrhea (seb-oh-REE-ah)
- squamous cell carcinoma (SKWAY-mus)
- strawberry hemangioma (hee-man-jee-OH-mah)
- **tinea** (**TIN**-ee-ah)
- urticaria (ur-tih-KARE-ree-ah)
- verrucae (veh-ROO-kee)
- vitiligo (vit-ih-LYE-goh)
- wheal (WHEEL)
- **xeroderma** (zee-roh-**DER**-mah)

# 

On completion of this chapter, you should be able to:

- 1. Identify and describe the functions and structures of the integumentary system.
- 2. Identify the medical specialists associated with the integumentary system.
- 3. Recognize, define, spell, and pronounce the terms used to describe the pathology

and the diagnostic and treatment procedures related to the skin.

4. Recognize, define, spell, and pronounce terms used to describe the pathology and the diagnostic and treatment procedures related to hair, nails, and sebaceous glands.

# FUNCTIONS OF THE INTEGUMENTARY SYSTEM

The **integumentary system** (in-**teg**-you-**MEN**-tah-ree), which is made up of the skin and its related structures, performs important functions in maintaining the health of the body.

# **Functions of the Skin**

The skin forms the protective outer covering of the entire body.

- The skin waterproofs the body and prevents fluid loss.
- Intact (unbroken) skin plays an important role in the immune system by blocking the entrance of pathogens into the body (see Chapter 6).
- Skin is the major receptor for the sense of touch.
- Skin helps the body manufacture vitamin D, an essential nutrient, from the sun's ultraviolet light, while screening out some harmful ultraviolet radiation.

## **Functions of Related Structures**

The related structures of the integumentary system are the sebaceous glands, sweat glands, hair, and nails (Figure 12.1).

- The sebaceous glands (seh-BAY-shus) secrete sebum (oil) that lubricates the skin and discourages the growth of bacteria on the skin.
- The sweat glands help regulate body temperature and water content by secreting sweat. A small amount of metabolic waste is also excreted through the sweat glands.
- Hair helps control the loss of body heat.
- Nails protect the dorsal surface of the last bone of each toe and finger.

# THE STRUCTURES OF THE SKIN AND ITS RELATED STRUCTURES

### **The Skin**

**Skin** covers the external surfaces of the body. The average adult has two square yards of skin, making it the largest bodily organ. The terms **cutaneous** (kyou-**TAY**-nee-us) means relating to the skin (**cutane** means skin, and **-ous** means pertaining to).

The skin is a complex system of specialized tissues and is made up of three basic layers: the epidermis, dermis, and the subcutaneous layer (see Figures 12.1 and 12.2).

# The Epidermis

The **epidermis** (**ep**-ih-**DER**-mis), which is the outermost layer of the skin, is made up of several specialized epithelial tissues.

- **Epithelial tissues (ep**-ih-**THEE**-lee-al) form a protective covering for all of the internal *and* external surfaces of the body.
- Squamous epithelial tissue (SKWAY-mus) forms the upper layer of the epidermis. *Squamous* means scalelike. This layer consists of flat, scaly cells that are continuously shed.
- The epidermis, which does not contain any blood vessels or connective tissue, is dependent on lower layers for nourishment.
- The *basal layer* is the lowest layer of the epidermis. It is here that cells are produced and then pushed upward. When these cells reach the surface, they die and become filled with keratin.
- Keratin (KER-ah-tin) is a fibrous, water-repellent protein. Soft keratin is a primary component of the epidermis. Hard keratin is found in the hair and nails.

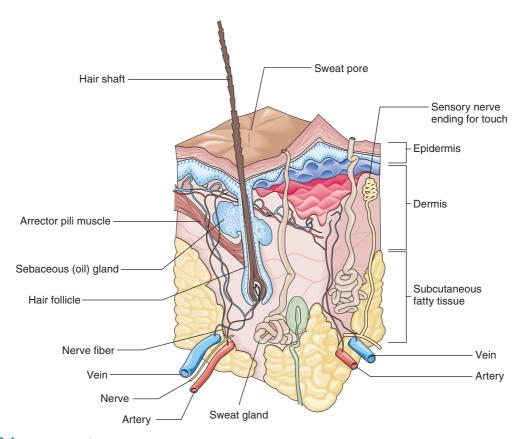

FIGURE 12.1 Structures of the skin.

- The basal cell layer also contains special cells called melanocytes (MEL-ah-noh-sights). These cells produce and contain a dark brown to black pigment called *melanin*. The type and amount of melanin pigment determines the color of the skin. It also produces spots of color such as freckles.
- Melanin has the important function of protecting the skin against some of the harmful ultraviolet rays of the sun. *Ultraviolet* (UV) refers to light that is beyond the visible spectrum at the violet end. Some UV rays help the skin produce vitamin D; however, other rays damage the skin.

#### The Dermis

The **dermis** (**DER**-mis), also known as the *corium*, is the thick layer of living tissue directly below the epidermis. It contains connective tissue, blood and lymph vessels, and nerve fibers. It also contains the associated structures of the skin, which are the hair follicles plus the sebaceous and sweat glands.

**Sensory nerve endings** in the dermis are the sensory receptors stimuli such as touch, temperature, pain, and pressure.

#### **Tissues Within the Dermis**

- Collagen (KOL-ah-jen), which means glue, is a tough, yet flexible, fibrous protein material found in the skin and in the bones, cartilage, tendons, and ligaments.
- Mast cells, which are found in the connective tissue of the dermis, respond to injury, infection, or allergy by producing and releasing substances, including heparin and histamine.
- Heparin (HEP-ah-rin), which is released in response to an injury, is an anticoagulant. An *anticoagulant* prevents blood clotting.
- Histamine (HISS-tah-meen), which is released in response to allergens, causes the signs of an allergic response, including itching and increased mucus secretion.

#### The Subcutaneous Layer

The **subcutaneous layer**, which is located just below the skin, connects the skin to the surface muscles.

 This layer is made up of loose connective tissue and adipose tissue (AD-ih-pohs). *Adipose* means fat.

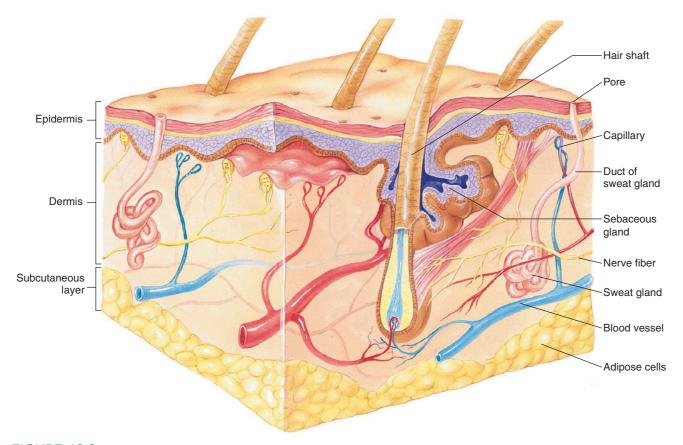

FIGURE 12.2 Sweat and sebaceous glands are associated structures of the skin.

- *Cellulite* is a term sometimes used to describe deposits of dimpled fat. This is not a medical term, and medical authorities agree that cellulite is simply ordinary fatty tissue. Note: Do not confuse cellulite with cellulitis, which is discussed later in this chapter.
- Lipocytes (LIP-oh-sights), also known as *fat cells*, are predominant in the subcutaneous layer where they manufacture and store large quantities of fat (lip/o means fat, and -cytes means cells).

# The Sebaceous Glands

**Sebaceous glands** (seh-**BAY**-shus) are located in the dermis layer of the skin and are closely associated with hair follicles (see Figures 12.1 and 12.2).

- These glands secrete sebum (SEE-bum), which is released through ducts opening into the hair follicles.
   From here, the sebum moves onto the surface and lubricates the skin.
- Because sebum is slightly acidic, it discourages the growth of bacteria on the skin.
- The milk-producing mammary glands, which are modified sebaceous glands, are sometimes classified

with the integumentary system. However, they also are part of the reproductive system and are discussed in Chapter 14.

## The Sweat Glands

**Sweat glands**, also known as *sudoriferous glands*, are tiny, coiled glands found on almost all body surfaces. They are most numerous in the palms of the hands, the soles of the feet, the forehead, and the armpits.

- **Pores** are the openings on the surface of the skin for the ducts of the sweat glands.
- Perspiration, also known as *sweat*, is secreted by sweat glands and is made up of 99% water plus some salt and metabolic waste products.
- Perspiring, also known as *sweating*, is one way in which the body excretes excess water. As the sweat evaporates into the air it also cools the body. Body odor associated with sweat comes from the interaction of the perspiration with bacteria on the skin's surface.
- Hidrosis (high-DROH-sis) is the production and excretion of sweat.

# The Hair

Hair fibers are rod-like structures composed of tightly fused, dead protein cells filled with hard keratin. The darkness and color of the hair is determined by the amount and type of melanin produced by the melanocytes that surround the core of the hair shaft.

- Hair follicles are the sacs that hold the root of the hair fibers. The shape of the follicle determines whether the hair is straight or curly.
- Although hair is dead tissue, it appears to grow because the cells at the base of the follicle divide rapidly and push the old cells upward. As these cells are pushed upward, they harden and undergo pigmentation.
- The arrector pili (ah-RECK-tor PYE-lye) are tiny muscle fibers attached to the hair follicles that cause the hair to stand erect. In response to cold or fright, these muscles contract, causing raised areas of skin known as goose bumps. This action reduces heat loss through the skin.

# **The Nails**

An **unguis** (**UNG**-gwis), commonly known as a fingernail or toenail, is the keratin plate protecting the dorsal surface of the last bone of each finger and toe (plural, *ungues*). Each nail consists of these parts (Figure 12.3):

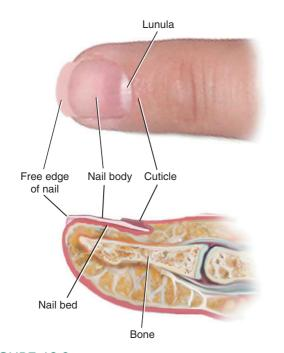

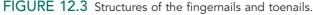

- The *nail body*, which is translucent, is closely molded to the surface of the underlying tissues. It is made up of hard, keratinized plates of epidermal cells.
- The *nail bed*, which joins the nail body to the underlying connective tissue, nourishes the nail. The blood vessels here give the nail its characteristic pink color.
- The *free edge*, which is the portion of the nail not attached to the nail bed, extends beyond the tip of the finger or toe.
- The lunula (LOO-new-lah) is a pale half-moon-shaped region at every nail root that is generally most easily seen in the thumbnail (plural, *lunulae*). This is the active area of the nail, where new keratin cells form. *Lunula* means little moon.
- The cuticle is a narrow band of epidermis attached to the surface of the nail just in front of the root, protecting the new keratin cells as they form. *Cuticle* means little skin.
- The nail root fastens the nail to the finger or toe by fitting into a groove in the skin.

## MEDICAL SPECIALTIES RELATED TO THE INTEGUMENTARY SYSTEM

- A dermatologist (der-mah-TOL-oh-jist) is a physician who specializes in diagnosing and treating disorders of the skin (dermat means skin, and -ologist means specialist).
- A cosmetic surgeon, also known as a *plastic surgeon*, is a physician who specializes in the surgical restoration and reconstruction of body structures. As used here, *plastic* refers to the suffix -plasty, meaning surgical repair.

# PATHOLOGY OF THE INTEGUMENTARY SYSTEM

# **The Sebaceous Glands**

- Acne vulgaris (ACK-nee vul-GAY-ris), commonly known as *acne*, is a chronic inflammatory disease characterized by pustular eruptions of the skin caused by an overproduction of sebum. Although often triggered by hormones in puberty and adolescence, it also occurs in adults. *Vulgaris* is a Latin term meaning common.
- A comedo (KOM-eh-doh) is a noninfected lesion formed by the buildup of sebum and keratin in a hair follicle (plural, *comedones*). Comedones are often

associated with acne vulgaris. When a sebum plug is exposed to air, it oxidizes and becomes a *blackhead*.

- A sebaceous cyst (seh-BAY-shus SIST) is a closed sac associated with a sebaceous gland that is found just under the skin. These cysts contain yellow, fatty material and are usually found on the face, neck, or trunk.
- Seborrhea (seb-oh-REE-ah) is overactivity of the sebaceous glands that results in the production of an excessive amount of sebum (seb/o means sebum, and -rrhea means flow or discharge).
- Seborrheic dermatitis (seb-oh-REE-ick der-mah-TYE-tis) is an inflammation that causes scaling and itching of the upper layers of the skin or scalp. Extensive *dandruff* is a form of seborrheic dermatitis, as is the scalp rash in infants known as *cradle cap*. In contrast, mild dandruff is usually caused by a yeast-like fungus on the scalp.
- A seborrheic keratosis (seb-oh-REE-ick kerr-ah-TOH-sis) is a benign skin growth that has a waxy or "pasted-on" look. These growths, which can vary in color from light tan to black, occur most commonly in the elderly.

# **The Sweat Glands**

- Anhidrosis (an-high-DROH-sis) is the abnormal condition of lacking sweat in response to heat (an- means without, hidr means sweat, and -osis means abnormal condition).
- Diaphoresis (dye-ah-foh-REE-sis) is profuse sweating (dia- means through or complete, phor means movement, and -esis means abnormal condition). This is a normal condition when brought on by heat or exertion, but can also be the body's response to emotional or physical distress.
- Hyperhidrosis (high-per-high-DROH-sis) is a condition of sweating in one area or over the whole body (hyper- means excessive, hidr means sweat, and -osis means abnormal condition).
- Miliaria (mill-ee-AYR-ee-ah), also known as *heat rash* and *prickly heat*, is an intensely itchy rash caused by blockage of the sweat glands by bacteria and dead cells. Caution: Do not confuse this condition with the infectious disease *malaria*.
- Sleep hyperhidrosis, commonly known as *night sweats*, is the occurrence of excessive hyperhidrosis during sleep. There are many potential causes of this condition, including menopause, certain medications, and some infectious diseases.

# The Hair

**Folliculitis** (foh-lick-you-LYE-tis) is an inflammation of the hair follicles (follicul means the hair follicle, and -itis means inflammation). This condition is especially common on the limbs and in the beard area of men.

#### **Excessive Hairiness**

**Hirsutism** (**HER**-soot-izm) is the presence of excessive body and facial hair in women, usually occurring in a male pattern (**hirsut** means hairy, and **-ism** means condition). This condition can be hereditary or caused by a hormonal imbalance.

### **Abnormal Hair Loss**

- Alopecia (al-oh-PEE-shee-ah), also known as *bald-ness*, is the partial or complete loss of hair, most commonly on the scalp (alopec means baldness, and -ia means condition).
- Alopecia areata is an autoimmune disorder that attacks the hair follicles, causing well-defined bald areas on the scalp or elsewhere on the body. This condition often begins in childhood. *Areata* means occurring in patches.
- Alopecia capitis totalis is an uncommon condition characterized by the loss of all the hair on the scalp. *Capitis* means head.
- Alopecia universalis is the total loss of hair on all parts of the body. Universalis means total.
- Female pattern baldness is a condition in which the hair thins in the front and on the sides of the scalp and sometimes on the crown. This condition rarely leads to total hair loss.
- Male pattern baldness is a common hair-loss pattern in men, with the hairline receding from the front to the back until only a horseshoe-shaped area of hair remains in the back and at the temples.

# **The Nails**

- Clubbing is abnormal curving of the nails that is often accompanied by enlargement of the fingertips. This condition can be hereditary, but usually is caused by changes associated with oxygen deficiencies related to coronary or pulmonary disease.
- Koilonychia (koy-loh-NICK-ee-ah), also known as spoon nail, is a malformation of the nails in which the outer surface is concave or scooped out like the bowl of a spoon (koil means hollow or concave, onych means fingernail or toenail, and -ia means condition).

Koilonychia is often an indication of iron-deficiency anemia.

- Onychia (oh-NICK-ee-ah), also known as *onychitis*, is an inflammation of the matrix of the nail that usually results in the loss of the nail (onych means fingernail or toenail, and -ia means condition).
- Onychocryptosis (on-ih-koh-krip-TOH-sis) is commonly known an *ingrown toenail* (onych/o means fingernail or toenail, crypt means hidden, and -osis means abnormal condition). The edges of a toenail, usually on the big toe, curve inward and cut into the skin. The affected area is prone to inflammation or infection.
- Onychomycosis (on-ih-koh-my-KOH-sis) is a fungal infection of the nail (onych/o means fingernail or toenail, myc means fungus, and -osis means abnormal condition). Depending on the type of fungus involved, this condition can cause the nails to turn white, yellow, green, or black and to become thick or brittle.
- Onychophagia (on-ih-koh-FAY-jee-ah) means nail biting or nail eating (onych/o means fingernail or toenail, and -phagia means eating or swallowing).
- Paronychia (par-oh-NICK-ee-ah) is an acute or chronic infection of the skin fold around a nail (parmeans near, onych means fingernail or toenail, and -ia means condition).

# **Skin Pigmentation**

- Albinism (AL-bih-niz-um) is a genetic condition characterized by a deficiency or the absence of pigment in the skin, hair, and irises of the eyes (albin means white, and -ism means condition). This condition is the result of a missing enzyme that is necessary for the production of melanin. A person with this condition is known as an *albino*.
- Chloasma (kloh-AZ-mah), also known as *melasma* or the *mask of pregnancy*, is a pigmentation disorder characterized by brownish spots on the face. This can occur during pregnancy, especially among women with dark hair and fair skin, and usually disappears after delivery.
- Melanosis (mel-ah-NOH-sis) is any condition of unusual deposits of black pigment in different parts of the body (melan means black, and -osis means abnormal condition).
- Vitiligo (vit-ih-LYE-goh) is a skin condition resulting from the destruction of the melanocytes due to

unknown causes. Vitiligo is characterized by irregular patches of white skin. Hair growing in an affected area is also white.

# **Bleeding into the Skin**

- A contusion (kon-TOO-zhun) is an injury to underlying tissues without breaking the skin and is characterized by discoloration and pain (contus means bruise, and -ion means condition). The discoloration is caused by an accumulation of blood within the skin.
- An ecchymosis (eck-ih-MOH-sis), also known as a *bruise*, is a large, irregular area of purplish discolor-ation due to bleeding under the skin (ecchym means pouring out of juice, and -osis means abnormal condition) (plural, ecchymoses).
- Purpura (PUR-pew-rah) is the appearance of multiple purple discolorations on the skin caused by bleeding underneath the skin (purpur means purple, and -a is a noun ending). These areas of discoloration are smaller than ecchymosis and larger than petechiae.
- Petechiae (pee-TEE-kee-ee) are very small, pinpoint hemorrhages that are less than 2 mm in diameter (singular, *petechia*). These hemorrhages sometimes result from high fevers.
- A hematoma (hee-mah-TOH-mah), which is usually caused by an injury, is a swelling of clotted blood trapped in the tissues (hemat means blood, and -oma means tumor). The body eventually resorbs this blood. A hematoma is often named for the area where it occurs. For example, a *subungual hematoma* is blood trapped under a finger or toenail.

# **Surface Lesions**

A **lesion** (**LEE**-zhun) is a pathologic change of the tissues due to disease or injury. Skin lesions are described by their appearance, location, color, and size as measured in centimeters (cm) (Figure 12.4).

- A crust, also known as *scab*, is a collection of dried serum and cellular debris (Figure 12.5A).
- A macule (MACK-youl), also known as a *macula*, is a discolored, flat spot that is less than 1 cm in diameter. Freckles, or flat moles, are examples of macules (Figure 12.5B).
- A nodule is a solid, raised skin lesion that is *larger than* 0.5 cm in diameter and deeper than a papule. In acne vulgaris, nodules can cause scarring.

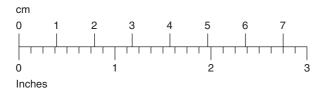

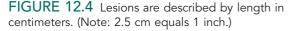

- A papule (PAP-youl) is a small, raised red lesion that is less than 0.5 cm in diameter and does not contain pus. Small pimples and insect bites are types of papules (Figure 12.5C).
- A plaque (PLACK) is a scaly, solid raised area of closely spaced papules. For example, the lesions of psoriasis are plaques (see Figure 12.10). Note: The term *plaque* also means a fatty buildup in the arteries and a soft substance that forms on the teeth.
- Scales are flakes or dry patches made up of excess dead epidermal cells. Some shedding of scales is normal; however, excessive shedding is associated with skin disorders such as psoriasis (see Figure 12.10).
- Verrucae (veh-ROO-kee), also known as *warts*, are small, hard skin lesions caused by the human papilloma virus (singular, *verruca*). *Plantar warts* develop on the sole of the foot.
- A wheal (WHEEL), also known as a *welt*, is a small bump that itches. Wheals can appear as a symptom of an allergic reaction (Figure 12.5D).

# **Fluid-Filled Lesions**

- An abscess (AB-sess) is a closed pocket containing pus that is caused by a bacterial infection. An abscess can appear on the skin or within other structures of the body. **Purulent** (**PYOU**-roo-lent) means producing or containing pus.
- A cyst (SIST) is an abnormal sac containing gas, fluid, or a semisolid material (see Figure 12.6A). The term *cyst* can also refer to a sac or vesicle elsewhere in the body. The most common type of skin cyst is a sebaceous cyst.
- A pustule (PUS-tyoul), also known as a *pimple*, is a small, circumscribed lesion containing pus (see Figure 12.6B). *Circumscribed* means contained within a limited area. Pustules can be cause by acne vulgaris, impetigo, or other infections.
- A vesicle (VES-ih-kul) is a small blister, *less than* 0.5 cm in diameter, containing watery fluid (see Figure 12.6C). For example, the rash of poison oak consists of vesicles (see Figure 12.9).
- A bulla (BULL-ah) is a large blister that is usually more than 0.5 cm in diameter (plural, bullae) (see Figure 12.6D).

## Lesions Through the Skin

An abrasion (ah-BRAY-zhun) is an injury in which superficial layers of skin are scraped or rubbed away. The term *abrasion* also describes a treatment that involves scraping or rubbing away skin. See dermabrasion later in this chapter.

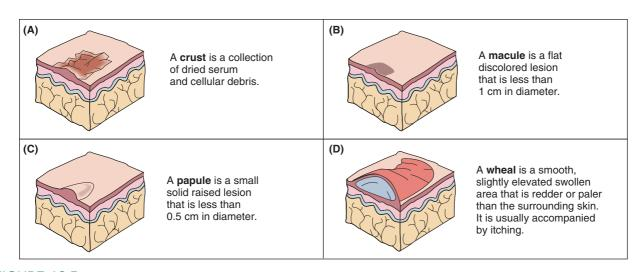

FIGURE 12.5 Surface lesions of the skin. (A) Crust. (B) Macule. (C) Papule. (D) Wheal.

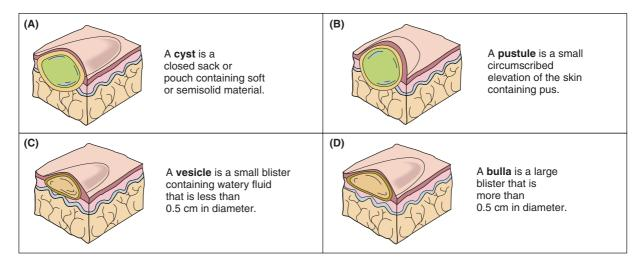

FIGURE 12.6 Fluid-filled lesions in the skin. (A) Cyst. (B) Pustule. (C) Vesicle. (D) Bulla.

- A pressure sore, previously known as a *decubitus ulcer* or *bedsore*, is an ulcerated area in which prolonged pressure has caused tissue death. Without proper care, open sores quickly become infected.
- A fissure is a groove or crack-like break in the skin (Figure 12.7A). In tinea pedis (athlete's foot), fissures are commonly present between the toes. The term *fissure* also describes normal folds in the contours of the brain.
- A laceration (lass-er-AY-shun) is a torn or jagged wound, or an accidental cut wound.
- A puncture wound is a deep hole made by a sharp object such as a nail. The risk for infection, especially tetanus, is greater with this type of wound. A *needlestick injury*, which can transmit infection, is an accidental puncture caused by a used hypodermic needle.
- An ulcer (UL-ser) is an open lesion of the skin or mucous membrane resulting in tissue loss around the edges (Figure 12.7B). Note: Ulcers also occur inside the body. Those associated with the digestive system are discussed in Chapter 8.

# **Birthmarks**

- A port-wine stain is a large, reddish-purple discoloration of the face or neck. This discoloration will not resolve without treatment (Figure 12.8A). See Laser Treatment of Skin Conditions later in this chapter.
- A strawberry hemangioma (hee-man-jee-OH-mah) is a soft, raised, dark-reddish-purple birthmark (hem means blood, angi/o means blood or lymph vessels, and -oma means tumor). A *hemangioma* is a benign tumor made up of newly formed blood vessels. These birthmarks often, but not always, resolve by the age 5 without treatment (Figure 12.8B).

## **Dermatitis**

The term **dermatitis** (**der**-mah-**TYE**-tis) means an inflammation of the skin (**dermat** means skin, and **-itis** means inflammation). This condition, which takes many forms, usually includes redness, swelling, and itching.

Contact dermatitis (CD) is a localized allergic response caused by contact with an irritant, for example, as seen with diaper rash. It is also caused by exposure to an

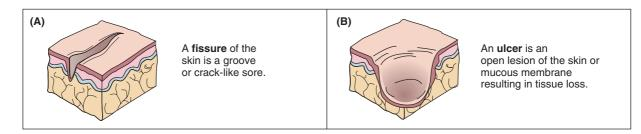

FIGURE 12.7 Lesions extending through the skin. (A) Fissure. (B) Ulcer.

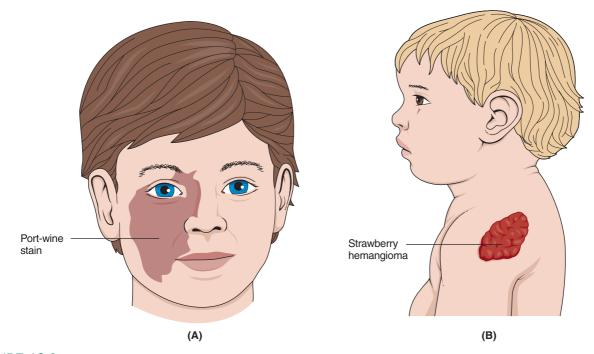

FIGURE 12.8 Types of birthmarks. (A) A port-wine stain is flat and consists of pigmented cells. (B) A strawberry hemangioma is raised and consists of blood vessels.

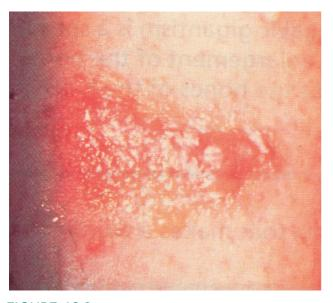

**FIGURE 12.9** Contact dermatitis caused by poison oak. (Courtesy of Timothy Berger, MD, Associate Clinical Professor, Department of Dermatology, University of California, San Francisco, CA.)

allergen, such as an allergic reaction to latex gloves (Figure 12.9).

Eczema (ECK-zeh-mah) is a form of persistent or recurring dermatitis that is usually characterized by redness, itching, and dryness, with possible blistering, cracking, oozing, or bleeding. This chronic condition appears to be an abnormal response of the body's immune system.

 Pruritus (proo-RYE-tus), also known as *itching*, is associated with most forms of dermatitis (prurit means itching, and -us is a singular noun ending).

# **Erythema**

**Erythema** (**er**-ih-**THEE**-mah) is redness of the skin due to capillary dilation (**erythem** means flushed, and **-a** is a noun ending).

- Erythema multiforme is a skin disorder resulting from a generalized allergic reaction to an illness, infection, or medication. This reaction, which affects the skin and/or mucous membranes, is characterized by a rash that may appear as nodules or papules (raised red bumps), macules (flat discolored areas), or vesicles or bullae (blisters).
- *Erythema infectiosum*, also known as *fifth disease*, is a mildly contagious viral infection that is common in childhood. This infection produces a red, lace-like rash on the child's face that looks as if the child has been slapped.
- *Erythema pernio*, also known as *chilblains*, is a purple-red inflammation that occurs when the small blood vessels below the skin are damaged, usually due to exposure to cold and damp weather. When

warmth restores full circulation, the affected areas begin to itch; however, they usually heal without treatment.

- Erythroderma (eh-rith-roh-DER-mah) is abnormal redness of the entire skin surface (erythr/o means red, and -derma means skin).
- Sunburn is a form of erythema in which skin cells are damaged by exposure to the ultraviolet rays in sunlight. This damage increases the chances of later developing skin cancer.
- Exfoliative dermatitis (ecks-FOH-lee-ay-tiv eh-rithroh-DER-mah) is a condition in which there is widespread scaling of the skin, often with pruritus, erythroderma, and hair loss. It may occur in severe cases of many common skin conditions, include eczema, psoriasis, and allergic reactions.

# **General Skin Conditions**

- Dermatosis (der-mah-TOH-sis) is a general term used to denote skin lesions or eruptions of any type that are *not* associated with inflammation (dermat means skin, and -osis means abnormal condition).
- Ichthyosis (ick-thee-OH-sis) is a group of hereditary disorders characterized by dry, thickened, and scaly skin (ichthy means dry or scaly, and -osis means abnormal condition). These conditions are caused either by the slowing of the skin's natural shedding process or by a rapid increase in the production of the skin's cells.
- Lipedema (lip-eh-DEE-mah), also known as painful fat syndrome, is a chronic abnormal condition that is characterized by the accumulation of fat and fluid in the tissues just under the skin of the hips and legs (lip means fat, and -edema means swelling). This condition usually affects women and, even when weight is lost, this localized excess fat does not go away.
- Lupus erythematosus (LOO-pus er-ih-thee-mah-TOH-sus), also known as *lupus*, is an autoimmune disorder characterized by a red, scaly rash on the face and upper trunk. In addition to the skin, this condition also attacks the connective tissue in other body systems, especially in the joints.
- Psoriasis (soh-RYE-uh-sis) is a common skin disorder characterized by flare-ups in which red papules covered with silvery scales occur on the elbows, knees, scalp, back, or buttocks (Figure 12.10).

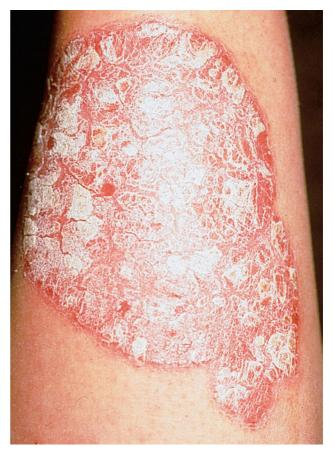

**FIGURE 12.10** Psoriasis is characterized by plaques and silvery scales. (Courtesy of Robert A. Silverman, MD, Clinical Associate Professor, Department of Pediatrics, Georgetown University, Washington, DC.)

- Rosacea (roh-ZAY-shee-ah), which is also known as *adult acne*, is characterized by tiny red pimples and broken blood vessels. This chronic condition of unknown cause usually develops individuals with fair skin, between 30 and 60 years of ages.
- Rhinophyma (rye-noh-FIGH-muh), also known as bulbous nose, usually occurs in older men (rhin/o means nose, and -phyma means growth). This condition is characterized by hyperplasia (overgrowth) of the tissues of the nose and is associated with advanced rosacea (Figure 12.14).
- Scleroderma (sklehr-oh-DER-mah) is an autoimmune disorder in which the connective tissues become thickened and hardened, causing the skin to become hard and swollen (scler/o means hard, and -derma means skin). This condition can also affect the joints and internal organs.
- Urticaria (ur-tih-KARE-ree-ah), also known as *hives*, are itchy wheals caused by an allergic reaction (urtic means rash, and -aria means connected with).

Xeroderma (zee-roh-DER-mah), also known as *xero-sis*, is excessively dry skin (xer/o means dry, and -derma means skin).

# **Bacterial Skin Infections**

- A **carbuncle** (**KAR**-bung-kul) is a cluster of connected furuncles (boils).
- Cellulitis (sell-you-LYE-tis) is an acute, rapidly spreading infection within the connective tissues that is characterized by malaise, swelling, warmth, and red streaks. *Malaise* is a feeling of general discomfort or uneasiness that is often the first indication of an infection or other disease.
- Furuncles (FYOU-rung-kulz), also known as *boils*, are large, tender, swollen areas caused by a staphylococcal infection around hair follicles or sebaceous glands.
- Gangrene (GANG-green), which is tissue necrosis (death), is most commonly caused by a loss of circulation to the affected tissues. The tissue death is followed by bacterial invasion that causes putrefaction, and if this infection enters the bloodstream, it can be fatal. *Putrefaction* is decay that produces foulsmelling odors.
- Impetigo (im-peh-TYE-goh) is a highly contagious bacterial skin infection that commonly occurs in children. This condition is characterized by isolated pustules that become crusted and rupture.
- Necrotizing fasciitis (fas-ee-EYE-tis) is a severe infection caused by Group A strep bacteria (also known as *flesh-eating bacteria*). *Necrotizing* means causing tissue death, and *fasciitis* is inflammation of fascia. These bacteria normally live harmlessly on the skin; however, if they enter the body through a skin wound, this serious infection can result. If untreated, the infected body tissue is destroyed, and the illness can be fatal.
- Pyoderma (pye-oh-DER-mah) is any acute, inflammatory, pus-forming bacterial skin infection such as impetigo (py/o means pus, and -derma means skin).

# **Fungal Skin Infections**

Tinea (TIN-ee-ah) is a fungal infection that can grow on the skin, hair, or nails. This condition is also known as *ringworm*, not because a worm is involved, but because as the fungus grows, it spreads out in a worm-like circle leaving normal-looking skin in the middle.

- Tinea capitis is found on the scalps of children. *Capitis* means head.
- Tinea corporis is a fungal infection of the skin on the body. *Corporis* means body.
- Tinea cruris, also known as *jock itch*, is found in the genital area.
- Tinea pedis, also known as *athlete's foot*, is found between the toes and on the feet. *Pedis* means feet.
- Tinea versicolor, also known as *pityriasis versicolor*, is a fungal infection that causes painless, discolored areas on the skin. *Versicolor* means a variety of color.

## **Parasitic Skin Infestations**

An **infestation** is the dwelling of microscopic parasites on external surface tissue. Some parasites live temporarily on the skin. Others lay eggs and reproduce there.

- Pediculosis (pee-dick-you-LOH-sis) is an infestation with *lice* (pedicul means lice, and -osis means abnormal condition). The lice eggs, known as *nits*, must be destroyed in order to get rid of the infestation. There are three types of lice, each attracted to a specific part of the body:
  - Pediculosis capitis is an infestation with head lice.
  - Pediculosis corporis is an infestation with body lice.
  - **Pediculosis pubis** is an infestation with lice in the pubic hair and pubic region.
- Scabies (SKAY-beez) is a skin infection caused by an infestation with the *itch mite*, which causes small, itchy bumps and blisters due to tiny mites that burrow into the top layer of human skin to lay their eggs. Medications applied to the skin kill the mites; however, itching may persist for several weeks.

# **Skin Growths**

- A callus (KAL-us) is a thickening of part of the skin on the hands or feet caused by repeated rubbing. Compare with *callus* in Chapter 3. A *clavus*, or *corn*, is a callus in the keratin layer of the skin covering the joints of the toes, usually caused by ill-fitting shoes.
- A **cicatrix** (sick-**AY**-tricks) is a normal scar resulting from the healing of a wound (plural, *cicatrices*).
- Granulation tissue is the tissue that normally forms during the healing of a wound. This tissue eventually forms the scar.
- Granuloma (gran-you-LOH-mah) is a general term used to describe small, knot-like swellings of

granulation tissue in the epidermis (**granul** meaning granular, and **-oma** means tumor). Granulomas can result from inflammation, injury, or infection.

- A keloid (KEE-loid) is an abnormally raised or thickened scar that expands beyond the boundaries of the incision (kel means growth or tumor, and -oid means resembling). A tendency to form keloids is often inherited, and is more common among people with dark-pigmented skin.
- A keratosis (kerr-ah-TOH-sis) is any skin growth, such as a wart or a callus, in which there is overgrowth and thickening of the skin (kerat means hard or horny, and -osis means abnormal condition). Note: kerat/o also refers to the cornea of the eye (plural, keratoses).
- A lipoma (lih-POH-mah) is a benign, slow-growing fatty tumor located between the skin and the muscle layer (lip means fatty, and -oma means tumor). This fatty tumor is usually harmless, and treatment is rarely necessary unless the tumor is in a bothersome location, is painful, or is growing rapidly.
- Nevi (NEE-vye), also known as *moles*, are small, dark, skin growths that develop from melanocytes in the skin (singular, *nevus*). Normally, these growths are benign. In contrast, dysplastic nevi (dis-PLAS-tick NEE-vye) are atypical moles that can develop into skin cancer.
- A papilloma (pap-ih-LOH-mah) is a benign, superficial wart-like growth on the epithelial tissue or elsewhere in the body, such as in the bladder (papill means resembling a nipple, and -oma means tumor.)
- Polyp (POL-ip) is a general term used most commonly to describe a mushroom-like growth from the surface of a mucous membrane, such as a polyp in the nose. These growths have many causes and are not necessarily malignant.
- Skin tags are small, flesh-colored or light-brown polyps that hang from the body by fine stalks. Skin tags are benign and tend to enlarge with age.

# **Skin Cancer**

**Skin cancer** is a harmful, malignant growth on the skin, which can have many causes, including repeated severe sunburns or long-term exposure to the sun. There are three main types of skin cancer: basal cell carcinoma, squamous cell carcinoma, and melanoma.

An actinic keratosis (ack-TIN-ick kerr-ah-TOH-sis) is a precancerous skin growth that occurs on sun-damaged skin. It often looks like a red scaly patch and feels like sandpaper. *Precancerous* describes a growth that is not yet malignant; however, if not treated, it is likely to become malignant.

- A basal cell carcinoma is a malignant tumor of the basal cell layer of the epidermis. This is the most common, and least harmful, type of skin cancer because it is slow growing and rarely spreads to other parts of the body. The lesions, which occur mainly on the face or neck and tend to bleed easily, are usually pink, smooth, and are raised with a depression in the center (see Figure 12.11).
- Squamous cell carcinoma (SKWAY-mus) originates as a malignant tumor of the scaly squamous cells of the epithelium; however, it can quickly spread to other body systems. These cancers begin as skin lesions that appear to be sores that will not heal or that have a crusted look (see Figure 12.12).

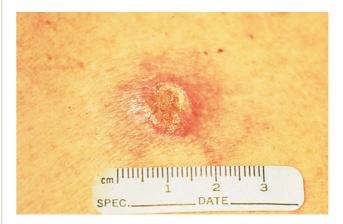

FIGURE 12.11 Basal cell carcinoma. (Courtesy of Robert A. Silverman, MD, Clinical Associate Professor, Department of Pediatrics, Georgetown University, Washington, DC.)

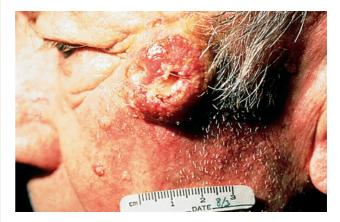

FIGURE 12.12 Squamous cell carcinoma. (Courtesy of Robert A. Silverman, MD, Clinical Associate Professor, Department of Pediatrics, Georgetown University. Washington, DC.)

Malignant melanoma (mel-ah-NOH-mah), also known as *melanoma*, is a type of skin cancer that occurs in the melanocytes (melan means black, and -oma means tumor). This is the most serious type of skin cancer and often the first signs are changes in the size, shape, or color of a mole (see Figure 12.13).

### **Burns**

A **burn** is an injury to body tissues caused by heat, flame, electricity, sun, chemicals, or radiation. The severity of a burn is described according to the percentage of the total body skin surface affected (more than 15% is considered

serious). It is also described according to the depth or layers of skin involved (Table 12.1 and Figure 12.14).

# DIAGNOSTIC PROCEDURES OF THE INTEGUMENTARY SYSTEM

A **biopsy** (**BYE**-op-see) is the removal of a small piece of living tissue for examination to confirm or establish a diagnosis (**bi** means pertaining to life, and **-opsy** means view of).

In an *incisional biopsy*, a piece, but not all, of the tumor or lesion is removed. The term *incision* means to cut into.

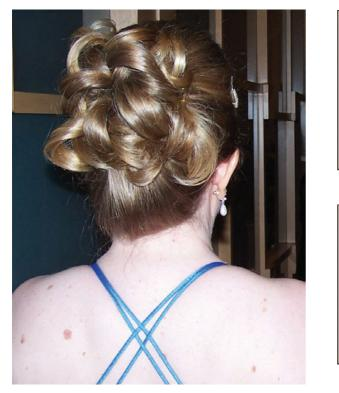

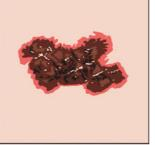





(B)



FIGURE 12.13 Left: Melanoma in situ visible on the left shoulder blade. (Photo courtesy of Sherry Morris.) Right: The A-B-C-D signs of melanoma are (A) asymmetry, (B) border irregularity, (C) color variation, and (D) diameter larger than a pencil eraser.

#### **TABLE 12.1**

#### CLASSIFICATION OF BURN SEVERITY

Type of Burn	Also Known As	Layers of Skin Involved
First-degree burn	Superficial burn	No blisters, superficial damage to the epidermis
Second-degree burn	Partial thickness burn	Blisters, damage to the epidermis, and dermis.
Third-degree burn	Full thickness burn	Damage to the epidermis, dermis, and subcutane- ous layers, and possibly also the muscle below.

- In an *excisional biopsy*, the entire tumor or lesion and a margin of surrounding tissue are removed. *Excision* means the complete removal of a lesion or organ.
- In a *needle biopsy*, a hollow needle is used to remove a core of tissue for examination.
- Exfoliative cytology is a technique in which cells are scraped from the tissue and examined under a microscope. To *exfoliate* means to remove a specimen in flakes or scales.

# TREATMENT PROCEDURES OF THE INTEGUMENTARY SYSTEM

# **Preventive Measures**

**Sunscreen** that blocks out the harmful ultraviolet B (UVB) rays is sometimes measured in terms of the strength of the *sun protection factor*. Some sunscreens also give protection against ultraviolet A (UVA rays).

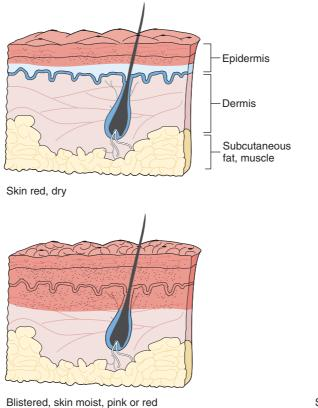

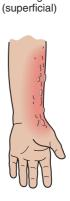

First-degree

Second-degree (partial thickness)

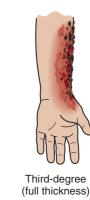

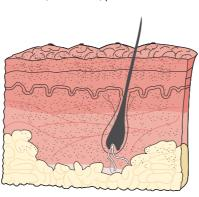

Charring, skin black, brown, red

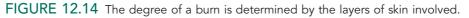

# **Tissue Removal**

- Cauterization (kaw-ter-eye-ZAY-zhun) is the destruction of tissue by burning.
- **Chemabrasion**, also known as *chemical peel*, is the use of chemicals to remove the outer layers of skin to treat acne scaring, fine wrinkling, and keratoses.
- Cryosurgery (krye-oh-SIR-jur-ee) is the destruction or elimination of abnormal tissue cells, such as warts or tumors, through the application of extreme cold by using liquid nitrogen (cry/o means cold, and -surgery means operative procedure).
- **Curettage** (**kyou**-reh-**TAHZH**) is the removal of material from the surface by scraping. One use of this technique is to remove basal cell tumors.
- Debridement (day-breed-MON) is the removal of dirt, foreign objects, damaged tissue, and cellular debris from a wound to prevent infection and to promote healing.
- Dermabrasion (der-mah-BRAY-zhun) is a form of abrasion involving the use of a revolving wire brush or sandpaper. It is used to remove acne and chickenpox scars as well as for facial skin rejuvenation.
- Incision and drainage (I & D) involves incision (cutting open) of a lesion, such as an abscess, and draining the contents.
- Mohs surgery is a technique used to treat skin cancer. Individual layers of cancerous tissue are removed and examined under a microscope one at a time until all cancerous tissue has been removed.

### Laser Treatment of Skin Conditions

The term **laser** is an acronym. The letters stand for *light amplification by stimulated emission of radiation*. Lasers are used to treat skin conditions and other disorders of the body.

A laser tube can be filled with a solid, liquid, or gas substance that is stimulated to emit light at a specific wavelength. Some wavelengths are capable of destroying all skin tissue; others target tissue of a particular color.

- Port-wine stain is treated using short pulses of laser light to remove the birthmark (Figure 12.9A). Treatment can require many sessions, because only a small section is treated at a time.
- Rhinophyma is treated by using a laser to reshape the nose by vaporizing the excess tissue (see Figure 12.15).

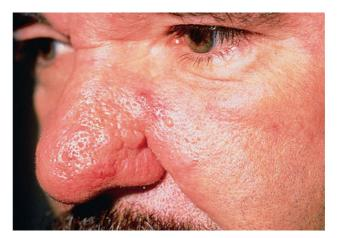

**FIGURE 12.15** Rhinophyma before laser treatment. (Courtesy of Robert A. Silverman, MD, Clinical Associate Professor, Department of Pediatrics, Georgetown University, Washington, DC.)

- Tattoos are removed by using lasers that target particular colors.
- Lasers are also used in the treatment of some skin cancers, precancer of the lip, and warts that recur around nails and on the soles of feet.

# **Cosmetic Procedures**

- Blepharoplasty (BLEF-ah-roh-plas-tee), also known as a *lid lift*, is the surgical reduction of the upper and lower eyelids by removing excess fat, skin, and muscle (blephar/o means eyelid, and -plasty means surgical repair).
- Botox is a formulation of botulinum toxin type A. This is the neurotoxin that is responsible for the form of food poisoning known as botulism. Botox injections, which temporarily block the nerve signals to the injected muscle, reduce moderate to severe frown lines for up to 3-4 months. *Frown lines* are located between the eyebrows.
- Collagen replacement therapy is a form of soft-tissue augmentation used to soften facial lines or scars or to make lips appear fuller. Tiny quantities of collagen are injected under a line or scar to boost the skin's natural supply of collagen. The effect usually lasts for 3–12 months.
- Dermatoplasty (DER-mah-toh-plas-tee), also known as a *skin graft*, is the replacement of damaged skin with healthy tissue taken from a donor site on the patient's body (dermat/o means skin, and -plasty means surgical repair).

- Electrolysis is the use of electric current to destroy hair follicles in order to produce the relatively permanent removal of undesired hair (electr/o means electric, and -lysis means destruction).
- Lipectomy (lih-PECK-toh-mee) is the surgical removal of fat beneath the skin (lip means fat, and -ectomy means surgical removal).
- Liposuction (LIP-oh-suck-shun), also known as suction-assisted lipectomy, is the surgical removal of fat beneath the skin with the aid of suction.
- Rhytidectomy (rit-ih-DECK-toh-mee), also known as a *facelift*, is the surgical removal of excess skin and fat around the face to eliminate wrinkles (rhytid means wrinkle, and -ectomy means surgical removal).
- Sclerotherapy (sklehr-oh-THER-ah-pee) is used in the treatment of spider veins. *Spider veins* are small, non-essential veins that can be seen through the skin. This treatment involves injecting a sclerosing solution (saline solution) into the vein being treated. This solution irritates the tissue, causing the veins to collapse and disappear.

# ABBREVIATIONS RELATED TO THE INTEGUMENTARY SYSTEM

Table 12.2 presents an overview of the abbreviations related to the terms introduced in this chapter. Note: To avoid errors or confusion, always be cautious when using abbreviations.

#### **TABLE 12.2**

ABBREVIATIONS RELATED TO THE INTEGUMENTARY SYSTEM

alopecia areata = AA	<b>AA</b> = alopecia areata
basal cell carcinoma = BCC, BCCA	BCC, BCCA = basal cell carcinoma
cauterization = caut	<b>caut</b> = cauterization
cryosurgery = CRYO	<b>CRYO</b> = cryosurgery
debridement = debm	<b>debm</b> = debridement
eczema = Ecz, Ez	Ecz, Ez = eczema
lupus erythematosus = LE	<b>LE</b> = lupus erythematosus
malignant melanoma = MM, mm	<b>MM</b> , <b>mm</b> = malignant melanoma
necrotizing fasciitis = NF	<b>NF</b> = necrotizing fasciitis
<b>psoriasis</b> = PS, Ps	<b>PS, Ps</b> = psoriasis
sclerotherapy = ST	<b>ST</b> = sclerotherapy
squamous cell carcinoma = SCC	<b>SCC</b> = squamous cell carcinoma



# LEARNING EXERCISES

# MATCHING WORD PARTS 1

Write the correct answer in the middle column.

	Definition	Correct Answer	Possible Answers
12.1.	life		urtic/o
12.2.	rash		rhytid/o
12.3.	red		hidr/o
12.4.	sweat		erythr/o
12.5.	wrinkle		bi/o

# MATCHING WORD PARTS 2

Write the correct answer in the middle column.

Definition	Correct Answer	<b>Possible Answers</b>
12.6. black, dark		pedicul/o
12.7. fat, lipid		melan/o
12.8. horny, hard		lip/o
12.9. lice		kerat/o
12.10. skin		dermat/o

# MATCHING WORD PARTS 3

Write the correct answer in the middle column.

	Definition	Correct Answer	Possible Answers
12.11.	dry		xer/o
12.12.	fungus		seb/o
12.13.	hairy		onych/o

12.14.	nail		r	nyc/o
12.15.	sebum		ŀ	nirsut/o
	NITIONS			
Select	the correct answer and write	it on the line provided.		
12.16.	An acute, rapidly spreading	infection within the connectiv	re tissues is known as	
	abscess	cellulitis	fissure	ulcer
12.17.	Atypical moles that can deve	elop into skin cancer are know	vn as	
	dysplastic nevi		malignant keratoses	papillomas
12.18.	The autoimmune disorder in	n which there are well-defined	l bald areas is known	
	as			
	alopecia areata alo	pecia capitis	alopecia universalis	psoriasis
12.19.	A/An	is a swelling of clotted	blood trapped in the tissu	les.
	abscess	contusion	hematoma	petechiae
12.20.	The term	means profuse sw	eating.	
	anhidrosis	diaphoresis	hidrosis	miliaria
12.21.	A normal scar resulting from	n the healing of a wound is ca	illed a	·
	cicatrix	keloid	keratosis	papilloma
12.22.	A large blister that is usually	7 more than 0.5 cm in diamet	er is known as a/an	
	abscess	bulla	pustule	vesicle
12.23.	The removal of dirt, foreign	objects, damaged tissue, and	cellular debris from a wou	nd is
	called			
	cauterization	curettage	debridement	dermabrasion
12.24.	Α	burn has blisters plus dan	nage only to the epidermis	and dermis.
	first-degree	fourth-degree	second-degree	third-degree

12.25.	Commonly known as warts,		are small, hard, skin lesions caused by the human		
	papilloma virus.				
	nevi	petechiae	scabies	verrucae	
Мато	CHING STRUCTURES				
Write	the correct answer in the r	niddle column.			
	Definition		<b>Correct Answer</b>	Possible Answers	
12.26.	fibrous protein found in l	nair, nails, and skin		unguis	
12.27.	fingernails and toenails	-		sebaceous glands	
12.28.	glands secreting sebum	-		mammary glands	
12.29.	milk-producing sebaceou	s glands		keratin	
12.30.	the layer of skin below th	e epidermis		dermis	
<b>W</b> ніс	H Word?				
Select	the correct answer and wr	ite it on the line provided			
12.31.	The medical term for the	condition commonly know	wn as an ingrown toenail is _	·	
	onychomycosis	onychocryptosis	-		
12.32.	The bacterial skin infection	on characterized by isolate	d pustules that become cruste	ed and rupture is known	
	as	This highly contag	gious condition commonly occ	curs in children.	
	impetigo	xeroderma			
12.33.	A torn or jagged wound of	or an accidental cut wound	l is known as a		
	laceration	lesion			
12.34.	The lesions of		carcino	na tend to bleed easily.	
	basal cell	squamous cell			
12.35.	Group A strep, also know	n as flesh-eating bacteria,			
	causes				
	lupus erythematosus	necrotizing fasciitis			

#### SPELLING COUNTS

Find the misspelled word in each sentence. Then write that word, spelled correctly, on the line provided.

- 12.36. Soriasis is a chronic disease of the skin characterized by itching and by red papules covered with silvery scales. \_\_\_\_\_
- 12.37. Exema is an inflammatory skin disease with erythema, papules, and scabs.

12.38. An absess is a localized collection of pus.

- 12.39. Onyochia is an inflammation of the nail bed that usually results in the loss of the nail.
- 12.40. Skleroderma is an autoimmune disorder in which the connective tissues become thickened and hardened, causing the skin to become hard and swollen. \_\_\_\_\_

#### **ABBREVIATION IDENTIFICATION**

In the space provided, write the words that each abbreviation stands for.

12.41.	BCC, BCCA	
12.42.	I & D	
12.43.	LE	
12.44.	MM, mm	
12.45.	SCC	

#### TERM SELECTION

Select the correct answer and write it on the line provided.

12.46.	Α	is small, knot-like swelling of granulation tissue in the epidermis.					
	cicatrix	granuloma	keratosis	petechiae			
12.47.	An infestation of body lice is	known as		·			
	pediculosis capitis	pediculosis corporis	pediculosis pubis	scabies			
12.48.	The term	is used to describe	any redness of the skin due to	o dilated capillaries.			
	dermatitis	ecchymosis	erythema	urticaria			

12.49.	Flakes or dry patches	made up of excess dead epi	dermal cells are a known as	·
	bullae	macules	plaques	scales
12.50.	A cluster of connected	d boils is known as a/an	·	
	acne vulgaris	carbuncle	comedo	furuncle
Sente	ENCE COMPLETION			
Vrite	the correct term on the	e line provided.		
2.51.	The term meaning pr	oducing or containing pus is	3	
2.52.	The term meaning a	fungal infection of the nail is	·	
2.53.	Tissue death followed	by bacterial invasion and p	utrefaction is known as	
2.54.	Any condition of unu	sual deposits of black pigme	nt in different parts of the bo	ody is known
	as	·		
2.55.	Commonly known as	hives,	are itchy welts cause	d by an allergic reaction.
Nori	SURGERY			
Divide	each term into its cor	nponent word parts. Write tl	nese word parts, in sequence	, on the lines provided. When
ecess	ary use a slash (/) to i	ndicate a combining vowel.	(You may not need all of the	lines provided.)
2.56.	A <b>rhytidectomy</b> is the	ne surgical removal of exces	s skin for the elimination of	wrinkles.
2.57.	Onychomycosis is a	fungal infection of the nail.		
2.58.	Folliculitis is an inflation area of men.	ammation of the hair follicle	es that is especially commo	n on the limbs and in the bear
2.59.	<b>Pruritus</b> , which is co	ommonly known as itching,	is associated with most for	ns of dermatitis.
2.60.	<b>Ichthyosis</b> is a group	o of hereditary disorders that	at are characterized by dry,	thickened, and scaly skin.

\_

#### TRUE/FALSE

If the statement is true, write **True** on the line. If the statement is false, write **False** on the line.

- 12.61. \_\_\_\_\_ An actinic keratosis is a precancerous skin growth that occurs on sun-damaged skin.
- 12.62. \_\_\_\_\_ A skin tag is a malignant skin enlargement commonly found on the elderly.

12.63. \_\_\_\_\_ The arrector pili cause the raised areas of skin known as goose bumps.

12.64. \_\_\_\_\_ A keratosis is abnormally raised scar.

12.65. \_\_\_\_\_ Lipedema, which is also known as painful fat syndrome, affects mostly women.

#### **CLINICAL CONDITIONS**

Write the correct answer on the line provided.

- 12.66. Carmella Espinoza underwent \_\_\_\_\_\_ for the treatment of spider veins.
- 12.67. Jordan Caswell is an albino. This disorder, which is known as \_\_\_\_\_\_, is due to a missing enzyme necessary for the production of melanin.
- 12.68. Soon after Ying Li hit his thumb with a hammer, a collection of blood formed beneath the nail. This condition is a subungual \_\_\_\_\_\_\_.
- 12.69. Trisha fell off her bicycle and scraped off the superficial layers on skin on her knees. This type of injury is known as a/an \_\_\_\_\_\_\_.
- 12.70. Molly Malone had a severe fever and then she developed very small, pinpoint hemorrhages under her skin. The doctor described these as being \_\_\_\_\_\_.
- 12.71. Many of the children in the Happy Hours Day Care Center required treatment for \_\_\_\_\_\_\_, which is commonly known as an itch mite. The small itchy bumps and blisters of this infestation were caused by tiny mites that burrow into the top layer of human skin to lay their eggs.

#### **374** CHAPTER 12

12.73.	Mrs. Garrison had	cosmetic surg	ery that is	commonly	known	as a li	d lift.	The	medical	term	for th	is surgi	cal
	treatment is a/an												

12.74. Manuel developed a/an \_\_\_\_\_\_\_. This condition is a closed pocket containing pus that is caused by a bacterial infection.

12.75. Agnes Farrington calls them night sweats; however, the medical term for this condition

is \_\_\_\_\_ .

## WHICH IS THE CORRECT MEDICAL TERM?

Select the correct answer and write it on the line provided.

12.76.	The term that refers to an acute infection of the fold of skin at the margin of a nail is					
	onychia	onychocryptosis	paronychia	vitiligo		
12.77.	When the sebum plug of a _	i	s exposed to air, it oxidizes an	d becomes a blackhead.		
	chloasma	comedo	macule	pustule		
12.78.	The condition known as	is a	common skin disorder charad	cterized by flare-ups in		
	which red papules covered w	vith silvery scales occur on th	e elbows, knees, scalp, back, c	or buttocks.		
	chloasma	miliaria	psoriasis	rosacea		
12.79.	The medical term referring t	o a malformation of the nail i	s	This condition is also		
	called spoon nail.					
	clubbing	koilonychia	onychomycosis	paronychia		
12.80.	Commonly known as moles,		are small, dark, skin growths	that develop from		
	melanocytes in the skin.					
	keloids	nevi	papillomas	verrucae		

#### CHALLENGE WORD BUILDING

These terms are *not* found in this chapter; however, they are made up of the following familiar word parts. If you need help in creating the term, refer to your medical dictionary.

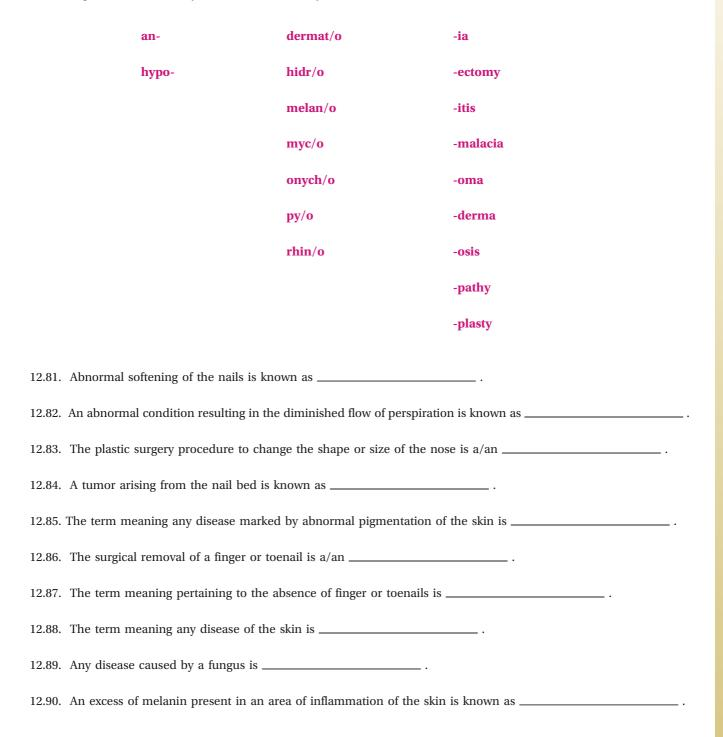

#### **376** CHAPTER 12

#### LABELING EXERCISES

Identify the lesions (numbered items) on the accompanying figures.

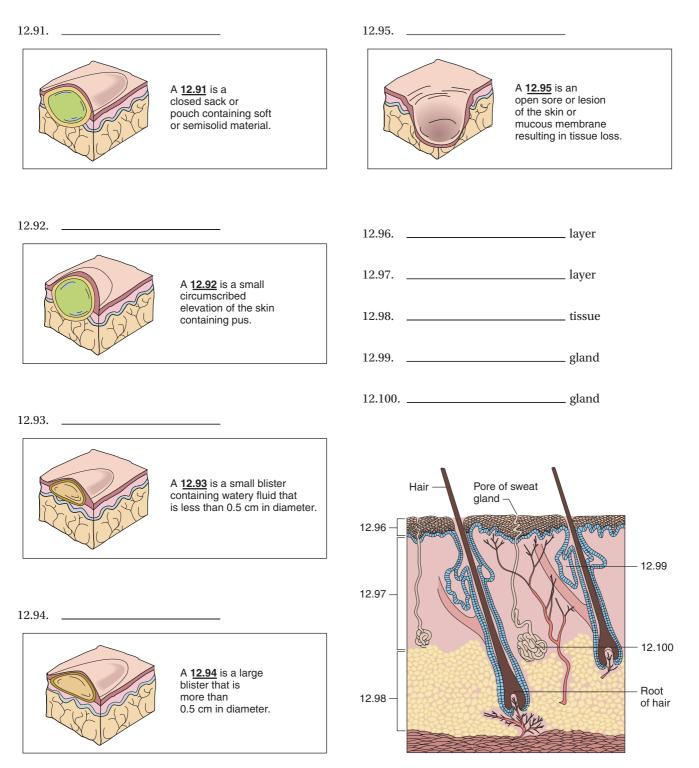

# THE HUMAN TOUCH: CRITICAL THINKING EXERCISE

The following story and questions are designed to stimulate critical thinking through class discussion or as a brief essay response. There are no right or wrong answers to these questions.

"OK, guys, we're late again." Shaylene Boulay calls out to her two oldest sons, Nathan Jr., 10, and Carl, 12. Grabbing the lunches Nate Sr. packed, she walks out the back door. "Come on, Michel, school time!" Shaylene peers under the porch for her 5-year-old. Their house is only a mile from the waterfront, and he loves to race cars between their dog Bubba's big paws in the cool sand underneath the porch. "Look at you!" As Shaylene dusts him off and heads to the truck, she notices that the rash of blisters on his leg is still bright red. "Must be ant bites, she thinks."

"Have a good day!" Shaylene hands Nathan and Carl their lunches as they hop out of the truck at the middle school. Next stop, Oak Creek Elementary. As Michel starts to get out, clutching his brown lunch bag tightly, his kindergarten teacher comes rushing over. "Michel, what are you doing here today? Didn't you give your mother the note from the nurse?"

"What note? Michel, honey, did you forget to give Mama something from school?" Michel smiles sheepishly and reaches into his shorts pocket for a wadded up piece of paper. The note says: "We believe Michel has impetigo. Since this condition is very contagiou, please consult your doctor as soon as possible. We will need a note from him before we can allow Michel to reenter class."

"Oh, no," Shaylene thinks. "I'm due for my shift at the diner in 15 minutes. Nobody's home to watch Miche and we don't have the money to see Dr. Gaines again. And what if this rash on my arm is that thing Michel has?" She sits clutching the wheel of the old pickup, asking herself over and over, "What am I gonna do?"

#### **Suggested Discussion Topics**

- 1. Discuss why the school wants Michael to have completed treatment before he returns to class.
- **2.** You work in Dr. Gaines's office and you know that the Boulay's appointment today is about a potential contagious rash. What precautions should you take when the family arrives?
- **3.** Discuss how you might explain to Shaylene what impetigo is, how it spreads, and what she can do to prevent her other children from getting it.
- **4.** Shaylene is in a very difficult, and all too common, situation. Discuss possible answers to her question *"What am I gonna do?"*

# The Endocrine System

# Overview of Structures, Combining Forms, and Functions

# OF THE ENDOCRINE SYSTEM

MAJOR STRUCTURES	Related Combining Forms	PRIMARY FUNCTIONS
Adrenal Glands	adren/o	Regulate electrolyte levels, influence metabolism, and respond to stress.
Gonads Male: testicles Female: ovaries	gonad/o	Regulate development and maintenance of secondary sex characteristics.
Pancreatic Islets	pancreat/o	Control blood sugar levels and glucose metabolism.
Parathyroid Glands	parathyroid/o	Regulate calcium levels through- out the body.
Pineal Gland	pineal/o	Influences the sleep- wakefulness cycle.
Pituitary Gland	pituit/o, pituitar/o	Secretes hormones that control the activity of the other endocrine glands.
Thymus	thym/o	Plays a major role in the immune reaction.
Thyroid Gland	thyr/o, thyroid/o	Stimulates metabolism, growth, and the activity of the nervous system.

# **V**OCABULARY RELATED TO THE ENDOCRINE SYSTEM

This list contains essential word parts and medical terms for this chapter. These terms are pronounced on the student StudyWARE<sup>™</sup>CD-ROM and Audio CDs that are available for use with this text. These and the other important **primary terms** are shown in boldface throughout the chapter. *Secondary terms*, which appear in *orange* italics, clarify the meaning of primary terms.

#### **Word Parts**

- acr/o
- adren/o
- crin/o
- -dipsia
- glyc/o
- gonad/o
- -ism
- pancreat/o
- parathyroid/o
- pineal/o
- pituitar/o
- **poly**-
- somat/o
- thym/o
- ☐ thyr/o, thyroid/o

## **Medical Terms**

- acromegaly (ack-roh-MEG-ah-lee)
- Addison's disease (AD-ih-sonz)
- adrenalitis (ah-dree-nal-EYE-tis)
- □ aldosteronism (al-DOSS-teh-roh-niz-em)
- antidiuretic hormone (an-tih-dye-you-RET-ick)
- **calcitonin** (kal-sih-TOH-nin)
- □ chemical thyroidectomy (thigh-roi-DECK-toh-mee)
- Conn's syndrome
- **cortisol** (KOR-tih-sol)
- **cretinism** (CREE-tin-izm)
- Cushing's syndrome (KUSH-ingz)
- ☐ diabetes insipidus (dye-ah-BEE-teez in-SIP-ih-dus)
- ☐ diabetes mellitus (dye-ah-BEE-teez mel-EYE-tus)
- ☐ diabetic retinopathy (ret-ih-NOP-ah-thee)
- electrolytes (ee-LECK-troh-lytes)
- epinephrine (ep-ih-NEF-rin)
- estrogen (ES-troh-jen)
- exophthalmos (eck-sof-THAL-mos)
- ☐ follicle-stimulating hormone follicle (FOL-lick-kul)

- **fructosamine test** (fruck-**TOHS**-ah-meen)
- **gestational diabetes** (jes-**TAY**-shun-al **dye**ah-**BEE**-teez)
- **gigantism** (jigh-**GAN**-tiz-em)
- **glucagon** (**GLOO**-kah-gon)
- **glucose** (GLOO-kohs)
- **glycogen** (GLYE-koh-jen)
- Graves' disease (GRAYVZ dih-ZEEZ)
- **gynecomastia** (guy-neh-koh-MAS-tee-ah)
- ☐ Hashimoto's thyroiditis (hah-shee-MOH-tohz thigh-roi-DYE-tis)
- hypercalcemia (high-per-kal-SEE-mee-ah)
- hypercrinism (high-per-KRY-nism)
- hyperglycemia (high-per-glye-SEE-mee-ah)
- □ hyperinsulinism (high-per-IN-suh-lin-izm)
- hyperpituitarism (high-per-pih-TOO-ih-tah-rizm)
- □ hyperthyroidism (high-per-THIGH-roid-izm)
- hypoglycemia (high-poh-gly-SEE-mee-ah)
- hypothyroidism (high-poh-THIGH-roid-izm)
- insulinoma (in-suh-lin-OH-mah)
- interstitial cell-stimulating hormone
- □ laparoscopic adrenalectomy (ah-dree-nal-ECK-toh-mee)
- leptin (LEP-tin)
- □ **luteinizing hormone (LOO**-tee-in-eye-zing)
- myxedema (mick-seh-DEE-mah)
- **norepinephrine** (nor-ep-ih-NEF-rin)
- **oxytocin** (ock-sih-TOH-sin)
- pancreatalgia (pan-kree-ah-TAL-jee-ah)
- **pancreatitis** (pan-kree-ah-**TYE**-tis)
- pheochromocytoma (fee-oh-kroh-moh-sigh-TOH-mah)
- **pinealoma** (pin-ee-ah-LOH-mah)
- **pituitarism** (pih-**TOO**-ih-tar-izm)
- pituitary adenoma (pih-TOO-ih-tair-ee adeh-NOH-mah)
- **polydipsia** (pol-ee-DIP-see-ah)
- **polyphagia** (pol-ee-FAY-jee-ah)
- **polyuria** (pol-ee-YOU-ree-ah)
- **progesterone** (proh-**JES**-ter-ohn)
- **prolactinoma** (proh-lack-tih-NOH-mah)
- **testosterone** (tes-**TOS**-teh-rohn)
- **thymectomy** (thigh-**MECK**-toh-mee)
- **thymitis** (thigh-**MY**-tis)
- **thymosin** (THIGH-moh-sin)
- **thyroxine** (thigh-**ROCK**-sin)

# 

On completion of this chapter, you should be able to:

- 1. Describe the role of the endocrine glands in maintaining homeostasis.
- 2. Name and describe the functions of the primary hormones secreted by each of the endocrine glands.
- 3. Recognize, define, spell, and pronounce terms relating to the pathology and the diagnostic and treatment procedures of the endocrine glands.

# FUNCTIONS OF THE ENDOCRINE SYSTEM

The primary function of the endocrine system is to produce hormones that work together to maintain *homeostasis* (constant internal environment) throughout the body systems.

- Hormones are chemical messengers that are secreted by endocrine glands and have specialized functions in regulating the activities of specific cells, organs, or both.
- Because the hormones are secreted directly into the bloodstream, they are able to reach cells and organs throughout the body. Blood, or urine, tests are used to

measure hormone levels. These tests are discussed in Chapter 15.

The major hormones, their sources, and functions are described in Table 13.1.

# STRUCTURES OF THE ENDOCRINE SYSTEM

There are 13 major glands of the endocrine system (Figure 13.1):

- One **pituitary gland** (divided into two lobes)
- One pineal gland
- One thyroid gland

#### **TABLE 13.1**

HORMONES FROM A TO T

Hormone	Source	Functions
Aldosterone (ALD) Androgens	Adrenal cortex Adrenal cortex and gonads	Aids in regulating the levels of salt and water in the body. Influence sex-related characteristics.
Adrenocorticotropic hormone (ACTH)	Pituitary gland	Stimulates the growth and secretions of the adrenal cortex.
Antidiuretic hormone (ADH)	Secreted by the hypothalamus, then stored and released from the pituitary gland.	Helps control blood pressure by reducing the amount of water that is excreted.
Calcitonin (CAL)	Thyroid gland	Works with the parathyroid hormone to regulate calcium levels in the blood and tissues.
Cortisol	Adrenal cortex	Regulates the metabolism of carbohydrates, fats, and proteins in the body. Also has an anti-inflammatory action.
Epinephrine (Epi, EPI)	Adrenal medulla	Stimulates the sympathetic nervous system.

## **TABLE 13.1**

# HORMONES FROM A TO T (Continued)

Hormone	Source	Functions
Estrogen (E)	Ovaries	Develops and maintains the female secondary sex character- istics and regulates the menstrual cycle.
Follicle-stimulating hormone (FSH)	Pituitary gland	In the female, stimulates the secretion of estrogen and the growth of ova (eggs). In the male, stimulates the production of sperm.
Glucagon (GCG)	Pancreatic islets (alpha cells)	Increases the level of glucose in the bloodstream.
Growth hormone (GH)	Pituitary gland	Regulates the growth of bone, muscle, and other body tissues.
Human chorionic gonadotropin (HCG)	Placenta	Stimulates the secretion of the hormones required to maintain pregnancy.
Insulin	Pancreatic islets (beta cells)	Regulates the transport of glucose to body cells and stimulates the conversion of excess glucose to glycogen for storage.
Interstitial cell- stimulating hormone (ICSH)	Pituitary gland	Stimulates ovulation in the female. Stimulates the secretion of testosterone in the male.
Lactogenic hormone (LTH)	Pituitary gland	Stimulates and maintains the secretion of breast milk.
Luteinizing hormone (LH)	Pituitary gland	In the female, stimulates ovulation. In the male, stimulates testosterone secretion.
Melanocyte-stimulating hormone (MSH)	Pituitary gland	Increases the production of melanin in melanocytes of the skin.
Melatonin	Pineal gland	Influences the sleep-wakefulness cycles.
Norepinephrine	Adrenal medulla	Stimulates the sympathetic nervous system.
Oxytocin (OXT)	Pituitary gland	Stimulates uterine contractions during childbirth. It also causes milk to flow from the mammary glands after childbirth.
Parathyroid hormone (PTH)	Parathyroid glands	Works with calcitonin to regulate calcium levels in the blood and tissues.
Progesterone	Ovaries	Completes preparation of the uterus for possible pregnancy.
Testosterone	Testicles	Stimulates the development of male secondary sex characteristics.
Thymosin	Thymus	Plays an important role in the immune system.
<b>Thyroxine</b> (T <sub>4</sub> ) and <b>triiodothyronine</b> (T <sub>3</sub> )	Thyroid gland	Regulate the rate of metabolism.
Thyroid-stimulating hormone (TSH)	Pituitary gland	Stimulates the secretion of hormones by the thyroid gland.

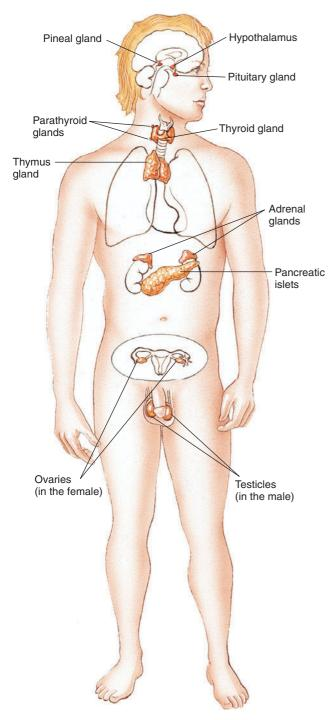

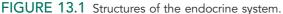

- Four parathyroid glands
- One thymus
- One pancreas (pancreatic islets)
- Two adrenal glands
- Two gonads (ovaries in females, testes in males)

# **Specialized Types of Hormones**

There are several specialized types of hormones that do not fit the tradition hormone definition.

#### Steroids

A **steroid** (**STEHR**-oid) is any one of a large number of hormone-like substances secreted by endocrine glands or artificially produced as medications to relieve swelling and inflammation in conditions such as asthma.

Anabolic steroids (an-ah-BOL-ick STEHR-oidz) are chemically related to the male sex hormone testosterone. These have been used illegally by athletes to increase strength and muscle mass. Serious side effects of anabolic steroid use include liver damage, altered body chemistry, testicular shrinkage, and breast development in males, plus unpredictable mood swings and violence.

#### Hormones Secreted by Fat Cells

Fat is not commonly thought of as an endocrine gland; however, research has revealed that fat cells do secrete at least one, and possibly more, hormones that play an important role in the balance and health of the body.

- **Leptin** (**LEP**-tin) is a hormone secreted by *adipocytes* (fat cells).
- Leptin leaves the fat cells and travels in the bloodstream to brain centers. Here, it acts to control the balance of food intake and energy expenditure.
- Leptin also affects female reproduction, immune function, and the function of many other hormones, including insulin.

#### **Neurohormones**

Unlike the hormones, which are secreted by endocrine glands, **neurohormones** (**new**-roh-**HOR**-mohnz) are secreted by specialized cells of the brain. Although produced in the brain, they are able to affect cells throughout distant parts of the body (see Figure 13.2).

## MEDICAL SPECIALTIES RELATED TO THE ENDOCRINE SYSTEM

An endocrinologist (en-doh-krih-NOL-oh-jist) is a physician who specializes in diagnosing and treating diseases and malfunctions of the endocrine glands (endocrin means to secrete within, and -ologist means specialist).

# PATHOLOGY OF THE ENDOCRINE SYSTEM

- Endocrinopathy (en-doh-krih-NOP-ah-thee) is any disease caused by a disorder of the endocrine system (endo- means within, crin/o means to secrete, and -pathy means disease).
- Hypercrinism (high-per-KRY-nism) is a condition due to excessive secretion of any gland, especially an endocrine gland (hyper- means excessive, crin means to secrete, and -ism means condition). Hypercrinism is the opposite of *hypocrinism*.
- Hypocrinism (high-poh-KRY-nism) is a condition caused by deficient secretion of any gland, especially an endocrine gland (hypo- means deficient, crin means to secrete, and -ism means condition). Hypocrinism is the opposite of *hypercrinism*.

# THE PITUITARY GLAND

The pea-sized **pituitary gland** (pih-**TOO**-ih-**tair**-ee), which is composed of anterior and posterior lobes, hangs from the infundibulum below the hypothalamus, which is part of the brain (Figure 13.2). An *infundibulum* is a stalk-like structure.

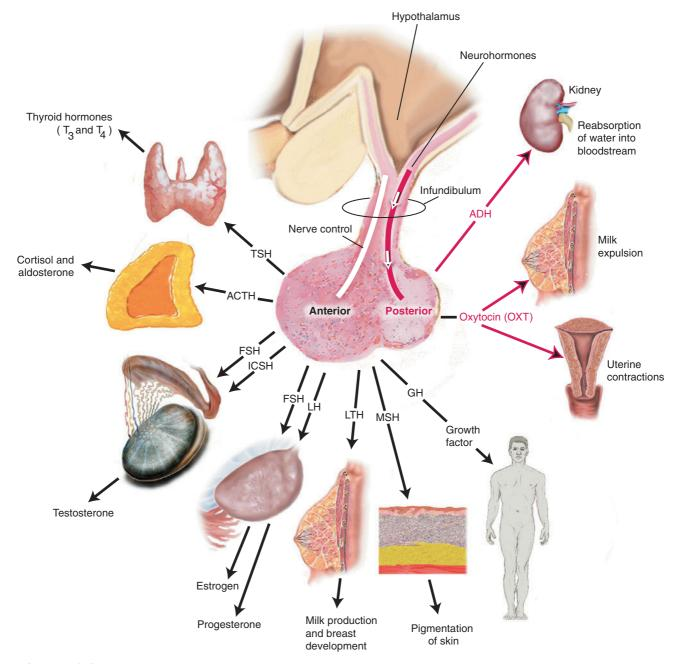

FIGURE 13.2 The pituitary gland secretes hormones that control the activities of other endocrine glands.

# **Functions of the Pituitary Gland**

The primary function of the pituitary gland is to secrete hormones that control the activity of other endocrine glands (see Figure 13.2). The pituitary acts in response to stimuli from the hypothalamus. This creates a system of checks and balances to maintain an appropriate blood level of each hormone.

## Secretions of the Pituitary Gland: Anterior Lobe

- The **adrenocorticotropic hormone** (ACTH) stimulates the adrenal cortex to secrete cortisol.
- The follicle-stimulating hormone (FSH) stimulates the secretion of estrogen and the growth of ova (eggs) in the ovaries of the female. In the male, it stimulates the production of sperm in the testicles.
- The growth hormone (GH), also known as a *somato-tropic hormone*, regulates the growth of bone, muscle, and other body tissues (somat/o means body and -tropic means having an affinity for).
- The interstitial cell-stimulating hormone (ICSH) stimulates ovulation in the female. In the male, it stimulates the secretion of testosterone.
- The lactogenic hormone (LTH), also known as *prolactin*, stimulates and maintains the secretion of breast milk in the mother after childbirth.
- The luteinizing hormone (LOO-tee-in-eye-zing) stimulates ovulation in the female and production of the female sex hormone progesterone. In the male, LH it stimulates the secretion of testosterone.
- The melanocyte-stimulating hormone (MSH) increases the production of melanin in melanocytes, thereby causing darkening the pigmentation of the skin (see Chapter 12).
- The **thyroid-stimulating hormone** (TSH) stimulates the growth and secretions of the thyroid gland.

## Secretions of the Pituitary Gland: Posterior Lobe

The antidiuretic hormone (an-tih-dye-you-RET-ick) maintains the water balance within the body by promoting the reabsorption of water through the kidneys (see Chapter 9). When more antidiuretic hormone is secreted, less urine is produced. In contrast, a *diuretic* is a medication that is administered to increase urine secretion.

Oxytocin (ock-sih-TOH-sin) (OXT) stimulates uterine contractions during childbirth (oxy- means swift, and -tocin means labor). After childbirth, oxytocin stimulates the flow of milk from the mammary glands.
 *Pitocin* is a synthetic form of oxytocin that is administered to induce or speed up labor.

## Pathology of the Pituitary Gland

- Acromegaly (ack-roh-MEG-ah-lee) is abnormal enlargement of the extremities (hands and feet) that is caused by excessive secretion of growth hormone *after* puberty (acr/o means extremities, and -megaly means abnormal enlargement). Contrast with *gigantism*.
- Gigantism (jigh-GAN-tiz-em), also known as *giantism*, is abnormal overgrowth of the entire body that is caused by excessive secretion of the growth hormone *before* puberty. Contrast with *acromegaly*.
- Hyperpituitarism (high-per-pih-TOO-ih-tah-rizm) is pathology resulting in the excessive secretion by the anterior lobe of the pituitary gland (hyper- means excessive, pituitar means pituitary, and -ism means condition). Hyperpituitarism is the opposite of hypopituitarism.
- Hypopituitarism (high-poh-pih-TOO-ih-tah-rizm) is a condition of reduced secretion due to the partial, or complete, loss of the function of the anterior lobe of the pituitary gland (hypo- means deficient, pituitar means pituitary, and -ism means condition). Hypopituitarism is the opposite of *hyperpituitarism*.
- Pituitarism (pih-TOO-ih-tar-izm) is any disorder of pituitary function (pituitar means pituitary, and -ism means condition).
- A pituitary adenoma (pih-TOO-ih-tair-ee ad-eh-NOH-mah), also known as a *pituitary tumor*, is a slow-growing, benign tumor of the pituitary gland. The two types of these tumors are functioning and nonfunctioning pituitary tumors. *Functioning pituitary tumors* often produce hormones in large and unregulated amounts. *Nonfunctioning pituitary tumors* do not produce significant amounts of hormones.
- A prolactinoma (proh-lack-tih-NOH-mah), also known as a prolactin-producing adenoma, is a benign tumor of the pituitary gland that causes it to produce too much prolactin. In females, this overproduction causes infertility and changes in menstruation. In males, it causes impotence (see Chapter 14).

#### **Diabetes Insipidus**

**Diabetes insipidus (dye**-ah-**BEE**-teez in-**SIP**-ih-dus) is caused by insufficient production of the antidiuretic hormone or by the inability of the kidneys to respond appropriately to this hormone.

When there is an insufficient quantity of ADH, too much fluid to be excreted by the kidneys. This causes extreme polydipsia (excessive thirst) and polyuria (excessive urination). If this problem is not controlled, it can become a very serious condition due to dehydration.

# Treatment Procedures of the Pituitary Gland

The **human growth hormone**, also known as *recombinant GH*, is a synthetic version of the growth hormone that is administered to stimulate growth when the natural supply of growth hormone is insufficient for normal development.

# THE PINEAL GLAND

The **pineal gland** (**PIN**-ee-al) is very small endocrine gland that is located in the central portion of the brain (Figure 13.3)

# **Functions of the Pineal Gland**

The pineal gland, also known as the *pineal body*, influences the sleep-wakefulness cycle.

# Secretion of the Pineal Gland

The pineal gland secretes the hormone **melatonin** (**mel**-ah-**TOH**-nin), which influences the sleep and wakefulness portions of the circadian cycle. The term *circadian cycle* refers to the biological functions that occur within a 24-hour period.

# Pathology and Treatment of the Pineal Gland

- A pinealoma (pin-ee-ah-LOH-mah) is a tumor of the pineal gland that can disrupt the production of melatonin (pineal means pineal gland, and -oma means tumor). This tumor can also cause insomnia by disrupting the circadian cycle.
- A pinealectomy (pin-ee-al-ECK-toh-mee) is the surgical removal of the pineal gland (pineal means pineal gland, and -ectomy means surgical removal).

# THE THYROID GLAND

The butterfly-shaped **thyroid gland** lies on either side of the larynx, just below the thyroid cartilage (Figure 13.4).

# **Functions of the Thyroid Gland**

 One of the primary functions of the thyroid gland is to regulate the body's metabolism. The term *metabolism* describes all of the processes involved in the body's

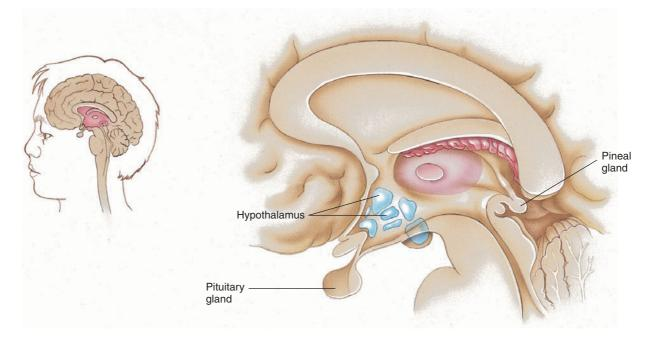

FIGURE 13.3 The pineal gland is located within the brain.

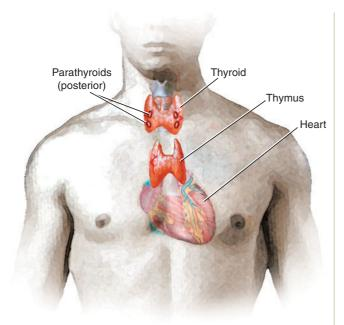

FIGURE 13.4 The thyroid, parathyroids, and thymus glands.

use of nutrients, including the rate at which they are utilized.

Thyroid secretions also influence growth and the functioning of the nervous system.

# Secretions of the Thyroid Gland

- The two primary thyroid hormones are thyroxine (thigh-ROCK-sin) and triiodothyronine (try-eye-ohdoh-THIGH-roh-neen). The rate of metabolism is influenced by these hormones. The rate of secretion of these hormones is controlled by the thyroid-stimulating hormone produced by the anterior lobe of the pituitary gland.
- Calcitonin (kal-sih-TOH-nin), which is secreted by cells of the thyroid gland, works with the parathyroid hormone to regulate the calcium levels in the blood and tissues. Calcitonin *decreases* blood levels by moving calcium into storage in the bones and teeth. Compare with the function of the *parathyroid hormone*.

# Pathology of the Thyroid Gland

#### **Insufficient Thyroid Secretion**

Hashimoto's thyroiditis (hah-shee-MOH-tohz thigh-roi-DYE-tis), also known as *chronic lymphocytic thyroiditis*, is an autoimmune disease in which the body's own antibodies attack and destroy the cells of the thyroid gland.

- Hypothyroidism (high-poh-THIGH-roid-izm), also known as an *underactive thyroid*, is caused by a deficiency of thyroid secretion (hypo- means deficient, thyroid means thyroid, and -ism means condition). Symptoms include fatigue, depression, sensitivity to cold, and a decreased metabolic rate.
- Cretinism (CREE-tin-izm) is a congenital form of hypothyroidism. If treatment is not started soon after birth, cretinism causes arrested physical and mental development.
- Myxedema (mick-seh-DEE-mah), which is also known as *adult hypothyroidism*, is caused by extreme deficiency of thyroid secretion. Symptoms include swelling, particularly around the eyes and cheeks, fatigue, and a subnormal temperature.

#### **Excessive Thyroid Secretion**

- Hyperthyroidism (high-per-THIGH-roid-izm), also known as *thyrotoxicosis*, is an imbalance of metabolism caused by the overproduction of thyroid hormones (hyper- means excessive, thyroid means thyroid, and -ism means condition). Symptoms include an increased metabolic rate, sweating, nervousness, and weight loss.
- A thyroid storm, also known as a *thyrotoxic crisis*, is a relatively rare, life-threatening condition caused by exaggerated hyperthyroidism. Patients experiencing a thyroid storm may complain of fever, chest pain, palpitations, shortness of breath, tremors, increased sweating, disorientation, and fatigue.

#### **Graves'** Disease

**Graves' disease (GRAYVZ** dih-**ZEEZ)**, which is an autoimmune disorder that is caused by hyperthyroidism, is characterized by goiter and/or exophthalmos.

- Goiter (GOI-ter), also known as *thyromegaly*, is an abnormal nonmalignant enlargement of the thyroid gland (thyr/o means thyroid, and -megaly means abnormal enlargement). This enlargement produces a swelling in the front of the neck. A simple goiter usually occurs when the thyroid gland is not able to produce enough thyroid hormone to meet the body's needs.
- **Exophthalmos** (eck-sof-THAL-mos) is an abnormal protrusion of the eyeball out of the orbit.

## Diagnostic and Treatment Procedures Related to the Thyroid Gland

• A **thyroid-stimulating hormone assay** is a diagnostic test to measure the circulating blood level of thyroid-stimulating hormone. This test is used to detect abnormal thyroid activity resulting from excessive pituitary stimulation.

- A thyroid scan, which measures thyroid function, is a form of nuclear medicine that is discussed in Chapter 15.
- An antithyroid drug is a medication administered to slow the ability of the thyroid gland to produce thyroid hormones.
- A chemical thyroidectomy (thigh-roi-DECK-tohmee), also known as *radioactive iodine therapy*, is the administration of radioactive iodine to destroy thyroid cells. This procedure, which disables at least part of the thyroid gland, is used to treat chronic hyperthyroid disorders such as Graves' disease.
- A lobectomy (loh-BECK-toh-mee) is the surgical removal of one lobe of the thyroid gland. This term is also used to describe the removal of a lobe of the liver, brain, or lung.
- **Synthetic thyroid hormones** are administered to replace lost thyroid function.

## THE PARATHYROID GLANDS

The four **parathyroid glands**, each of which is about the size of a grain of rice, are embedded in the posterior surface of the thyroid gland (see Figure 13.4).

# **Functions of the Parathyroid Glands**

The primary function of the parathyroid glands is to regulate calcium levels throughout the body. These calcium levels are important to the smooth functioning of the muscular and nervous systems.

#### **Secretions of the Parathyroid Glands**

The **parathyroid hormone** works with the hormone calcitonin that is secreted by the thyroid gland. Together, they regulate the calcium levels in the blood and tissues. The parathyroid hormone *increases* calcium levels in the blood by mobilizing the release of calcium from storage in the bones and teeth. Compare with the function of the *calcitonin*.

# Pathology and Treatment of the Parathyroid Glands

 Hyperparathyroidism (high-per-par-ah-THIGH-roidizm), which is the overproduction of the parathyroid hormone, causes the condition known as hypercalcemia (hyper- means excessive, parathyroid means parathyroid, and -ism means condition). *Primary hyperparathyroidism* is due to a disorder of the parathyroid gland. *Secondary hyperparathyroidism* is due to a disorder elsewhere in the body, such as kidney failure. Hyperparathyroidism is the opposite of *hypoparathyroidism*.

- Hypercalcemia (high-per-kal-SEE-mee-ah) is characterized by abnormally *high* concentrations of calcium circulating in the blood instead of being stored in the bones (hyper- means excessive, calc means calcium, and -emia means blood condition). This can lead to weakened bones and the formation of kidney stones. Hypercalcemia is the opposite of *hypocalcemia*.
- Hypocalcemia (high-poh-kal-SEE-mee-ah) is characterized by abnormally *low* levels of calcium in the blood (hypo-means deficient, calc means calcium, and -emia means blood condition). Hypocalcemia is the opposite of *hypercalcemia*.
- Hyperparathyroidism (high-per-par-ah-THIGH-roidizm) is the overproduction of the parathyroid hormone (hyper- means excessive, parathyroid means parathyroid, and -ism means condition). This condition causes hypercalcemia that can lead to weakened bones and the formation of kidney stones. Hyperparathyroidism is the opposite of *hypoparathyroidism*.
- Osteitis fibrosa is a complication of hyperparathyroidism in which bone becomes softened and deformed, and may develop cysts. This condition can be caused by overproduction of parathyroid hormone or by parathyroid cancer.
- Hypoparathyroidism (high-poh-par-ah-THIGH-roidizm) is caused by an insufficient or absent secretion of the parathyroid hormone (hypo- means deficient, parathyroid means parathyroid, and -ism means condition). This condition causes hypocalcemia, and in severe cases, it leads to tetany. *Tetany* is the condition of periodic, painful muscle spasms and tremors. Hypoparathyroidism is the opposite of *hyperparathyroidism*.
- A parathyroidectomy (par-ah-thigh-roi-DECK-tohmee), which is the surgical removal of one or more of the parathyroid glands, is performed to control hyperparathyroidism.

# THE THYMUS

The **thymus** (**THIGH**-mus) is located near the midline in the anterior portion of the thoracic cavity. It is posterior to (behind) the sternum and slightly superior to (above) the heart (see Figure 13.4).

### **Functions of the Thymus**

The thymus functions as part of the endocrine system by secreting a hormone that functions as part of the immune system.

## **Secretions of the Thymus**

 Thymosin (THIGH-moh-sin) stimulates the maturation of lymphocytes into T cells of the immune system. These mature cells are important in coordinating immune defenses (see Chapter 6).

# Pathology and Treatment of the Thymus

- Thymitis (thigh-MY-tis) is an inflammation of the thymus gland (thym means thymus, and -itis means inflammation).
- A thymectomy (thigh-MECK-toh-mee) is the surgical removal of the thymus gland (thym means thymus, and -ectomy means surgical removal).

# THE PANCREATIC ISLETS

The **pancreas** (**PAN**-kree-as) is a feather-shaped organ located posterior to the stomach that functions as part of both the digestive and the endocrine systems (see Figure 13.1).

The **pancreatic islets** (**pan**-kree-**AT**-ick **EYE**-lets) are those parts of the pancreas that have endocrine functions.

# **Functions of the Pancreatic Islets**

The endocrine functions of these islets are to control blood sugar levels and glucose metabolism throughout the body.

- Glucose (GLOO-kohs), also known as *blood sugar*, is the basic form of energy used by the body.
- Glycogen (GLYE-koh-jen) is the form in which the liver stores the excess glucose.

# **Secretions of the Pancreatic Islets**

Glucagon (GLOO-kah-gon) is the hormone secreted by the *alpha cells* of the pancreatic islets in response to low blood sugar levels. Glucagon increases the glucose level by stimulating the liver to convert glycogen into glucose for release into the bloodstream. Insulin (IN-suh-lin) is the hormone secreted by the *beta cells* of the pancreatic islets in response to high blood sugar levels. It functions in two ways. First, insulin allows glucose to enter the cells for use as energy. When additional glucose is *not* needed, insulin stimulates the liver to convert glucose into glycogen for storage.

## Pathology and Treatment of the Pancreas

- An insulinoma (in-suh-lin-OH-mah) is a benign tumor of the pancreas that causes hypoglycemia by secreting additional insulin (insulin means insulin, and -oma means tumor).
- Pancreatalgia (pan-kree-ah-TAL-jee-ah) is pain in the pancreas (pancreat means pancreas, and -algia means pain).
- Pancreatitis (pan-kree-ah-TYE-tis) is an inflammation of the pancreas (pancreat means pancreas, and -itis means inflammation). Long-term alcohol abuse is a leading cause of pancreatitis.
- A pancreatectomy (pan-kree-ah-TECK-toh-mee) is the surgical removal all or part of the pancreas (pancreat means pancreas, and -ectomy means surgical removal). A *total pancreatectomy* is performed to treat pancreatic cancer, and this procedure involves the spleen, gallbladder, common bile duct, and portions of the small intestine and stomach.

#### **Abnormal Blood Sugar Levels**

- Hyperglycemia (high-per-glye-SEE-mee-ah) is an abnormally high concentration of glucose in the blood (hyper- means excessive, glyc means sugar, and -emia means blood condition). Hyperglycemia is seen primarily in patients with diabetes mellitus. The symptoms include polydipsia, polyphagia, and polyuria. Hyperglycemia is the opposite of *hypoglycemia*.
- Polydipsia (pol-ee-DIP-see-ah) is excessive thirst (poly- means many, and -dipsia means thirst).
- Polyphagia (pol-ee-FAY-jee-ah) is excessive hunger (poly- means many, and -phagia means eating).
- Polyuria (pol-ee-YOU-ree-ah) is excessive urination (poly- means many, and -uria means urination).
- Hyperinsulinism (high-per-IN-suh-lin-izm) is the condition of excessive secretion of insulin in the bloodstream (hyper- means excessive, insulin means insulin, and -ism means condition). Hyperinsulinism can cause hypoglycemia.

Hypoglycemia (high-poh-glye-SEE-mee-ah) is an abnormally low concentration of glucose in the blood (hypo- means deficient, glyc means sugar, and -emia means blood condition). Symptoms include nervousness and shakiness, confusion, perspiration, or feeling anxious or weak. Hypoglycemia is the opposite of hyperglycemia.

#### **Diabetes Mellitus**

**Diabetes mellitus** (**dye**-ah-**BEE**-teez **MEL**-ih-tus) is a group of metabolic disorders characterized by hyperglycemia resulting from defects in insulin secretion, insulin action, or both.

- This condition is described as type 1 and type 2.
- Many patients present with symptoms of both types of diabetes, and their treatment must be modified accordingly.
- In the past, when a child developed diabetes, this condition was referred to as *juvenile diabetes*; however, the condition in children in now described as being type 1 or type 2.
- The treatment goals for all types of diabetes are to most effectively control the blood sugar levels and prevent complications.

#### **Type 1 Diabetes**

**Type 1 diabetes** is an autoimmune insulin deficiency disorder caused by the destruction of pancreatic islet beta cells. *Insulin deficiency* means that the pancreatic beta cells do not secrete enough insulin.

- Symptoms of type 1 diabetes include polydipsia, polyphagia, polyuria, weight loss, blurred vision, extreme fatigue, and slow healing.
- Type 1 diabetes is treated with diet and exercise as well as carefully regulated insulin replacement therapy administered by injection or pump.

#### Type 2 Diabetes

**Type 2 diabetes** is an insulin resistance disorder. *Insulin resistance* means that insulin is being produced, but the body does not use it effectively. In an attempt to compensate for this lack of response, the body secretes more insulin.

- With the rise of childhood obesity, type 2 diabetes is increasingly common in children and young adults. Obese adults are also at high risk for this condition.
- *Prediabetes* is a condition in which the blood sugar level is higher than normal, but not high enough to be

classified as type 2 diabetes. However, this condition indicates an increased risk of developing type 2 diabetes, heart disease, and stroke.

- Type 2 diabetes can have no symptoms for years. When symptoms do occur, they include those of type 1 diabetes plus recurring infections, irritability, and a tingling sensation in the hands or feet.
- Type 2 diabetes is usually treated with diet, exercise, and oral medications.
- *Oral hypoglycemics* lower blood sugar by causing the body to release more insulin.
- Glucophage (metformin hydrochloride) and similar medications work within the cells to combat insulin resistance and to help insulin let blood sugar into the cells.

#### **Gestational Diabetes**

**Gestational diabetes** (jes-**TAY**-shun-al **dye**-ah-**BEE**-teez) is a form of diabetes mellitus that occurs during some pregnancies. This condition usually disappears after delivery; however, many of these women later develop type 2 diabetes.

#### **Diabetes Mellitus Diagnostic Procedures**

- A fasting blood sugar test measures the glucose (blood sugar) levels after the patient has not eaten for 8-12 hours. This test is used to screen for diabetes. This test is also used to monitor treatment of this condition.
- An oral glucose tolerance test is performed to confirm a diagnosis of diabetes mellitus and to aid in diagnosing hypoglycemia.
- Home blood glucose monitoring measures the current blood sugar level. This test, which requires a drop of blood, is performed by the patient.
- The fructosamine test (fruck-TOHS-ah-meen) measures average glucose levels over the past 3 weeks. The fructosamine test is able to detect changes more rapidly than the HbA1c test.
- Hemoglobin A1c testing, also known as *HbA1c* and pronounced as "*H-B A-one-C*," is a blood test that measures the average blood glucose level over the previous 3–4 months.

#### **Diabetic Emergencies**

Diabetic emergencies are due to either too much or too little blood sugar. Treatment depends on accurately diagnosing the cause of the emergency (Figure 13.5).

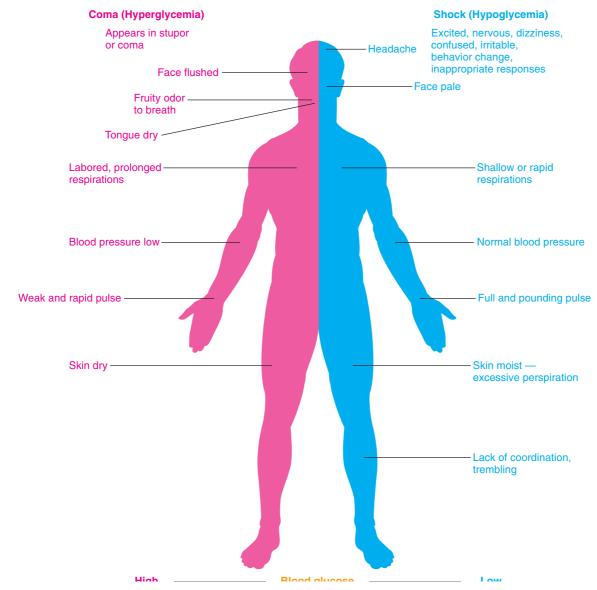

FIGURE 13.5 Left: Diabetic coma (hyperglycemia). Right: Insulin shock (hypoglycemia).

- Insulin shock is caused by very low blood sugar (hypoglycemia). Oral glucose, which is a sugary substance that can quickly be absorbed into the bloodstream, is administered orally to rapidly raise the blood sugar level.
- A diabetic coma is caused by very high blood sugar (hyperglycemia). Also known as *diabetic ketoacidosis*, this condition is treated by the prompt administration of insulin.

#### **Diabetic Complications**

Most diabetic complications result from the damage to capillaries and other blood vessels due to long-term exposure to excessive blood sugar.

- Diabetic retinopathy (ret-ih-NOP-ah-thee) occurs when diabetes damages the tiny blood vessels in the retina, causing blood to leak into the posterior segment of the eyeball. This can cause the loss of vision.
- *Heart disease* occurs because excess blood sugar makes the walls of the blood vessels sticky and rigid. This encourages hypertension and atherosclerosis (see Chapter 5).
- *Kidney disease* can lead to renal failure because damage to the blood vessels reduces blood flow through the kidneys (see Chapter 9).

*Peripheral neuropathy* is damage to the nerves affecting the hands and feet (see Chapter 10).

# THE ADRENAL GLANDS

The **adrenal glands** are also known as the *suprarenals* because they are located with one on top of each kidney. Each of these glands consists of an outer portion, known as the *adrenal cortex*, and the middle portion, which is the *adrenal medulla*. Each of these parts has a specialized role, and the entire gland is surrounded by an *adrenal capsule* (Figure 13.6).

#### **Functions of the Adrenal Glands**

One of the primary functions of the adrenal glands is to control electrolyte levels within the body.

- Electrolytes (ee-LECK-troh-lytes) are mineral substances, such as sodium and potassium, that are normally found in the blood.
- Other important functions of the adrenal glands include helping to regulate metabolism and interacting with the sympathetic nervous system in response to stress.

# **Secretions of the Adrenal Cortex**

**Corticosteroids (kor**-tih-koh-**STEHR**-oidz) are the steroid hormones produced by the adrenal cortex. The same term describes synthetically produced equivalents that are administered as medications.

 Aldosterone (al-DOSS-ter-ohn) regulates the salt and water levels in the body by increasing sodium reabsorption and potassium excretion by the kidneys. *Reabsorption* means returning a substance to the bloodstream.

- Androgens (AN-droh-jenz) are hormones that influence sex-related characteristics. Normally, in adults the production of androgens in the adrenal cortex is minimal; instead, these hormones are produced in the male and female gonads.
- Cortisol (KOR-tih-sol), also known as *hydrocortisone*, has an anti-inflammatory action, and it regulates the metabolism of carbohydrates, fats, and proteins in the body.

#### **Secretions of the Adrenal Medulla**

- Epinephrine (ep-ih-NEF-rin), also known as *adrena-line*, stimulates the sympathetic nervous system in response to stress or other stimuli. It makes the heart beat faster and can raise blood pressure. It also helps the liver release glucose (sugar) and limits the release of insulin.
- Norepinephrine (nor-ep-ih-NEF-rin) is both a hormone and a neurohormone. It is released as a neurohormone by the sympathetic nervous system and as a hormone by the adrenal medulla. It plays an important role in the "fight-or-flight response" by raising blood pressure, strengthening the heartbeat, and stimulating muscle contractions.

#### Pathology of the Adrenal Glands

- Addison's disease (AD-ih-sonz) occurs when the adrenal glands do not produce enough of the hormones cortisol or aldosterone. This condition is characterized by chronic, worsening fatigue and muscle weakness, loss of appetite, and weight loss.
- Adrenalitis (ah-dree-nal-EYE-tis) is inflammation of the adrenal glands (adrenal means adrenal glands, and -itis means inflammation).

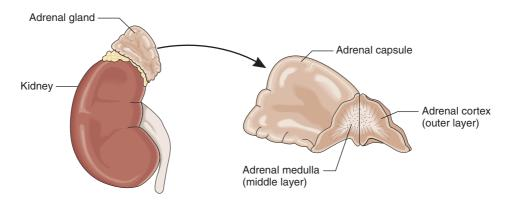

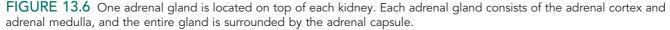

- Aldosteronism (al-DOSS-teh-roh-niz-em) is an abnormality of electrolyte balance caused by the excessive secretion of aldosterone.
- **Conn's syndrome** is a disorder of the adrenal glands due to excessive production of aldosterone.
- A pheochromocytoma (fee-oh-kroh-moh-sigh-TOH-mah) is a benign tumor of the adrenal medulla that causes the gland to produce excess epinephrine (phe/o means dusky, chrom/o means color, cyt means cell, and -oma means tumor).

#### **Cushing's Syndrome**

**Cushing's syndrome** (**KUSH**-ingz **SIN**-drohm), also known as *hypercortisolism*, is caused by prolonged exposure to high levels of cortisol. The symptoms include a rounded or "moon face" (Figure 13.7).

This condition can be caused by overproduction of cortisol by the body or by taking glucocorticoid hormone medications to treat inflammatory diseases such as asthma and rheumatoid arthritis.

### Treatment Procedures of the Adrenal Glands

A laparoscopic adrenalectomy (ah-dree-nal-ECK-toh-mee) is a minimally invasive procedure to surgically remove one or both adrenal glands (adrenal means adrenal gland, and -ectomy means surgical removal).

FIGURE 13.7 Cushing's syndrome causes a characteristic "moon" face. (Courtesy of Matthew C. Leinung, MD, Acting head, Division of Endocrinology Albany Medical College, Albany, NY.)

- Cortisone (KOR-tih-sohn), also known as *hydrocortisone*, is the synthetic equivalent of corticosteroids produced by the body. Cortisone is administered to suppress inflammation and as an immunosuppressant.
- Epinephrine is a synthetic hormone used as a vasoconstrictor to treat conditions such as heart dysrhythmias and asthma attacks. A *vasoconstrictor* causes the blood vessels to contract.

# **THE GONADS**

The **gonads** (**GOH**-nadz), which are ovaries in females and testicles in males, are gamete-producing glands.

- A **gamete** (**GAM**-eet) is a reproductive cell. These are sperm in the male and ova (eggs) in the female.
- Gonadotropin is any hormone that stimulates the gonads (gonad/o means gonad, and -tropin means to simulate).

# **Functions of the Gonads**

The gonads secrete the hormones that are responsible for the development and maintenance of the secondary sex characteristics that develop during puberty. The additional functions of these glands are discussed in Chapter 14.

- Puberty is the condition of first being capable of reproducing sexually. It is marked by maturing of the genital organs, development of secondary sex characteristics, and by the first occurrence of menstruation in the female. The average age at which puberty occurs is 12 years in females and 14 in males.
- Precocious puberty is the early onset of the changes of puberty. This is before age 9 years in females and before age 10 in males.

#### **Secretions of the Testicles**

- Testosterone (tes-TOS-teh-rohn), which is secreted by the testicles, stimulates the development of male secondary sex characteristics (Figure 13.8).
- The term virile (VIR-ill) means having the nature, properties, or qualities of an adult male.

# **Secretions of the Ovaries**

• Estrogen (ES-troh-jen) is important in the development and maintenance of the female secondary sex characteristics and in regulation of the menstrual cycle (Figure 13.9).

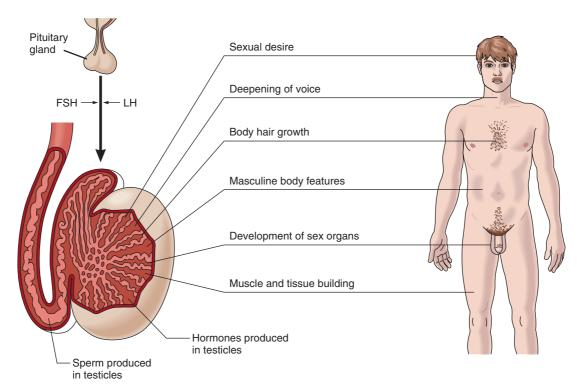

FIGURE 13.8 In the male, the luteinizing hormone, which is secreted by the pituitary gland, stimulates the testicles to secrete testosterone. Testosterone then stimulates the development of the secondary sex characteristics of the male.

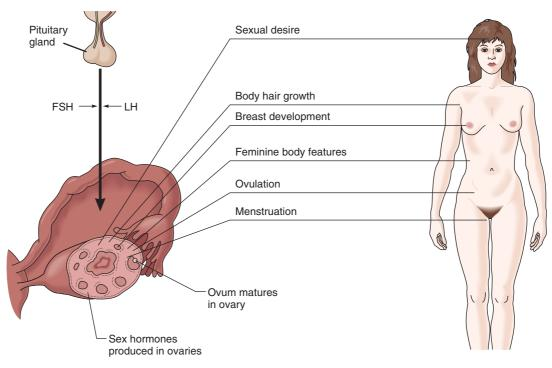

FIGURE 13.9 In the female, the luteinizing hormone, which is secreted by the pituitary gland, stimulates the secretion of estrogen by the ovaries. Estrogen then stimulates the development of the secondary sex characteristics of the female.

- Progesterone (proh-JES-ter-ohn) is the hormone released during the second half of the menstrual cycle by the corpus luteum in the ovary. Its function is to complete the preparations for pregnancy.
- If pregnancy occurs, the placenta takes over the production of progesterone.
- If pregnancy does not occur, secretion of the hormone stops and is followed by the menstrual period.

#### The Placenta

During pregnancy, the placenta secretes the hormone **human chorionic gonadotropin** (kor-ee-ON-ick gon-ah-doh-**TROH**-pin) to stimulate the corpus luteum to continue producing the hormones required to maintain the pregnancy. It also stimulates the hormones required to stimulate lactation after childbirth. The *placenta* and *corpus luteum* are discussed in Chapter 14.

# Pathology and Treatment of the Gonads

- Hypergonadism (high-per-GOH-nad-izm) is the condition of excessive secretion of hormones by the sex glands (hyper- means excessive, gonad means sex gland, and -ism means condition).
- Hypogonadism (high-poh-GOH-nad-izm) is the condition of deficient secretion of hormones by the sex

#### **TABLE 13.2**

ABBREVIATIONS RELATED TO THE ENDOCRINE SYSTEM

glands (hypo- means deficient, gonad means sex gland, and -ism means condition).

- Gynecomastia (guy-neh-koh-MAS-tee-ah) is the condition of excessive mammary development in the male (gynec/o means female, mast means breast, and -ia means abnormal condition).
- Treatment procedures of the gonads are discussed in Chapter 14.

# ABBREVIATIONS RELATED TO THE ENDOCRINE SYSTEM

Table 13.2 presents an overview of the abbreviations related to the terms introduced in this chapter. Note: To avoid errors or confusion, always be cautious when using abbreviations.

diabetes insipidus = DI	<b>DI</b> = diabetes insipidus
diabetes mellitus = DM	<b>DM</b> = diabetes mellitus
diabetic retinopathy = DR, DRP	<b>DR, DRP</b> = diabetic retinopathy
fasting blood sugar = FBS	<b>FBS</b> = fasting blood sugar
fructosamine test = FA	<b>FA</b> = fructosamine test
Graves' disease = GD	<b>GD</b> = Graves' disease
hypoglycemia = HG	<b>HG</b> = hypoglycemia
leptin = LEP, LPT	LEP, LPT = leptin
<b>pheochromocytoma =</b> PC, PCC, Pheo	PC, PCC, Pheo = pheochromocytoma

# LEARNING EXERCISES

# MATCHING WORD PARTS 1

Write the correct answer in the middle column.

	Definition	Correct Answer	Possible Answers
13.1.	adrenal glands		acr/o
13.2.	extremities		adren/o
13.3.	ovaries or testicles		crin/o
13.4.	thirst		-dipsia
13.5.	to secrete		gonad/o

# MATCHING WORD PARTS 2

Write the correct answer in the middle column.

	Definition	Correct Answer	Possible Answers
13.6.	condition		pituitar/o
13.7.	pancreas		pineal/o
13.8.	parathyroid		parathyroid/o
13.9.	pineal gland		pancreat/o
13.10.	pituitary		-ism

# MATCHING WORD PARTS 3

Write the correct answer in the middle column.

Definition	Correct Answer	Possible Answers
13.11. body		thym/o
13.12. many		thyroid/o
13.13. sugar		somat/o

CHAPTER

13

adrenocorticotropic

13.14.	thyroid			poly-	
13.15.	thymus, soul			glyc/o	
DEFIN	IITIONS				
Select	Select the correct answer and write it on the line provided.				
13.16.	The	hormone stimulates ovu	lation in the female.		
	estrogen	follicle-stimulating	lactogenic	luteinizing	

13.17. The	gland secretes hor	mones that control the a	ctivity of the other endocrine glands.
adrenal	hypothalamus	pituitary	thymus

- 13.18. The \_\_\_\_\_\_ hormone stimulates the growth and secretions of the adrenal cortex. melanocyte-stimulating thyroid-stimulating
- \_\_\_\_\_ gland has functions in the endocrine and immune systems. 13.19. The \_\_\_\_\_ adrenal parathyroid pineal thymus

growth

13.20. The hormone \_\_\_\_\_\_ works with the parathyroid hormone to regulate calcium levels in the blood and tissues.

	aldosterone	calcitonin	glucagon	leptin
13.21.	Cortisol is secreted by the			
	adrenal cortex	adrenal medulla	pituitary gland	thyroid gland
13.22.	The amount of glucose in the	e bloodstream is increased by	the hormone	
	adrenaline	glucagon	hydrocortisone	insulin
13.23.	Norepinephrine is secreted b	y the		·
	adrenal cortex	adrenal medulla	pancreatic islets	pituitary gland
13.24.	The hormone	stimulates uter	ine contractions during childl	oirth.
	estrogen	oxytocin	progesterone	testosterone

13.25. The development of the male secondary sex characteristics is stimulated by the

13.23.	The development of u	ie male secondary sex characte	clistics is sumulated by the	
	hormone	· •		
	parathyroid	pitocin	progesterone	testosterone
Мато	CHING STRUCTURES			
Write	the correct answer in th	e middle column.		
	Definit	ion	<b>Correct Answer</b>	Possible Answers
13.26.	controls blood sugar le	evels		thyroid gland
13.27.	controls the activity of	other endocrine glands		pituitary gland
13.28.	influences the sleep-w	akefulness cycle		pineal gland
13.29.	regulates electrolyte le	vels		pancreatic islets
13.30.	stimulates metabolism			adrenal glands
		write it on the line provided.		
13.31.	The hormonal disorde	r that results from too much g	rowth hormone in adults is kno	own
	as	·		
	acromegaly	gigantism		
13.32.	The growth hormone	is secreted by the		of the
	pituitary gland.			
	anterior lobe	posterior lobe		
13.33.	Diabetes type 2 is an _		disc	order.
	insulin deficiency	insulin resistance		
13.34.	Insufficient production	of ADH causes		
	diabetes insipidus	Graves' disease		

13.35.			is caused by prolonged ex	posure to high levels
	of cortisol.			
	Addison's disease	Cushing's synd	rome	
	ING COUNTS			
Find tl	he misspelled word in eac	ch sentence. Then write that w	rord, spelled correctly, on the	line provided.
13.36.	Metebolism is the rate a	t which the body uses energy	and the speed at which body	functions
	work			
13.37.	Diabetes mellatus is a g	oup of diseases characterized	by defects in insulin production	on, use, or
	both			
13.38.	Myxedemia is also know	m as adult hypothyroidism		
13.39.	The hormone progestaro	ne is released during the secor	nd half of the menstrual cycle.	
13.40.	Thymoxin is secreted by	the thymus gland.		
ABBR	eviation Identification	N		
In the	space provided, write the	e words that each abbreviation	stands for.	
13.41.	ACTH			
13.42.	ADH			
13.43.	DM			
13.44.	OGTT			
13.45.	FSH			
Term	SELECTION			
Select	the correct answer and w	rite it on the line provided.		
13.46.	A condition caused by e	xcessive secretion of any gland	l is known as	
	endocrinopathy	goiter	hypercrinism	hypocrinism
13.47.	The condition known as		is characterized by abnormally	v high concentrations of
	calcium circulating in th	e blood instead of being store	d in the bones.	
	hypercalcemia	hyperthyroidism	hypocrinism	polyphagia

13.48.	The four	glands, each of which	is about the size of a grain	of rice, are embedded in	
	the posterior surface of the thyroid gland.				
	adrenal	pancreatic	parathyroid	pineal	
13.49.	A/An	is a benign tumor of the	pituitary gland that causes	it to produce too much	
	prolactin.				
	insuloma	pheochromocytoma	pituitary adenoma	prolactinoma	
13.50.	The average blood sugar over	the past 3 weeks is measured	by the		
				test.	
	blood sugar monitoring	fructosamine	glucose tolerance	hemoglobin A1c	
Sente	ENCE COMPLETION				
Write	the correct term on the line pr	ovided.			
13.51.	The mineral substances know	n as	are found in the blood	and include sodium and	
	potassium.				
13.52.	The two primary hormones se	creted by the thyroid gland are	triiodothyronine and	·	
13.53.	Damage to the retina of the e	ye caused by diabetes mellitus	is known as diabetic	·	
13.54.	The medical term meaning ex	ccessive hunger is			
13.55.	Abnormal protrusion of the ey	ye out of the orbit is known as		_ ·	
Wor	SURGERY				
Divide	each term into its component	word parts. Write these word	parts, in sequence, on the l	ines provided. When	
necess	ary use a slash (/) to indicate a	a combining vowel. (You may	not need all of the lines pro	vided.)	
13.56.	Hyperpituitarism is patholog	y resulting in the excessive sec	retion by the anterior lobe o	of the pituitary gland.	
13.57.	Hypoglycemia is an abnorm	ally low concentration of gluc	ose in the blood.		

13.58. Hyperinsulinism is the condition of excessive secretion of insulin in the bloodstream.

\_\_\_\_

\_

\_\_\_\_

\_\_\_\_\_

13.59. Gynecomastia, is the condition of excessive mammary development in the male.

13.60. Hypocalcemia is characterized by abnormally low levels of calcium in the blood.

#### TRUE/FALSE

If the statement is true, write **True** on the line. If the statement is false, write **False** on the line.

- 13.61. \_\_\_\_\_ The beta cells of the pancreatic islets secrete glucagon in response to low blood sugar levels.
- 13.62. \_\_\_\_\_ A pheochromocytoma is a benign tumor of the adrenal medulla that causes the gland to produce excess epinephrine.

13.63. \_\_\_\_\_ Human chorionic gonadotropin (HCG) is secreted by the adrenal cortex.

13.64. \_\_\_\_\_ An insulinoma is a malignant tumor of the pancreas that causes hypoglycemia by secreting insulin.

13.65. \_\_\_\_\_ Polyuria is excessive urination.

#### **CLINICAL CONDITIONS**

Write the correct answer on the line provided.

- 13.66. During his studies, Rodney Milne learned that the \_\_\_\_\_\_ hormone maintains the water balance within the body by promoting the reabsorption of water through the kidneys.
- 13.67. Eduardo Chavez complained of being thirsty all the time. His doctor noted this excessive thirst on his chart as \_\_\_\_\_\_\_.
- 13.68. Mrs. Wei's symptoms included chronic, worsening fatigue and muscle weakness, loss of appetite, and weight loss because her adrenal glands do not produce enough cortisol. Her doctor diagnosed this condition
  - as \_\_\_\_\_ .
- 13.69. Linda Thomas was diagnosed as having a/an \_\_\_\_\_\_. This is a benign tumor of the pancreas that causes hypoglycemia by secreting insulin.

- 13.72. Holly Yates was surprised to learn that \_\_\_\_\_\_\_, which is a hormone secreted by fat cells, travels to the brain and controls the balance of food intake and energy expenditure.
- 13.73. As a result of a congenital lack of thyroid secretion, the Vaugh-Eames child suffers

from \_\_\_\_\_\_, which is a condition of arrested physical and mental development.

- 13.74. Ray Grovenor is excessively tall and large. This condition, which was caused by excessive functioning of the pituitary gland before puberty, is known as \_\_\_\_\_\_\_.
- 13.75. Rosita DeAngelis required the surgical removal of her pancreas. The medical term for this procedure is a/an \_\_\_\_\_\_.

#### WHICH IS THE CORRECT MEDICAL TERM?

Select the correct answer and write it on the line provided.

13.76.	Although they are produced by specialized cells in the brain,			are able to travel
	through the bloodstream and	d affect cells throughout dista	nt parts of the body.	
	hormones	neurohormones	neurotransmitters	steroids
13.77.	A/An		is a slow-growing, benig	gn tumor of the pituitary
	gland that is a functioning tumor (secreting hormones) or a nonfunctioning tumor (not secreting hormones).			secreting hormones).
	hyperpituitarism	hypopituitarism	pituitary adenoma	prolactinoma
13.78.		disease, which is an autoim	nune disorder caused by hype	rthyroidism, is
	characterized by goiter and/	or exophthalmos.		
	Addison's	Cushing's	Graves'	Hashimoto's
13.79.	The diabetic emergency cau	sed by very high blood sugar	is a/an	
		. This condition must be trea	ted by the prompt administration	tion of insulin.
	diabetic coma	hypoglycemia	insulin shock	insuloma

13.80.	). The hormone,		which is secreted by the pineal gland, influe	ences the
	sleep-wakefulness cycles.			
	glucagon	melatonin	parathyroid	thymosin

# CHALLENGE WORD BUILDING

These terms are *not* found in this chapter; however, they are made up of the following familiar word parts. If you need help in creating the term, refer to your medical dictionary.

	endo-	adren/o	-emia		
		crin/o	-itis		
		insulin/o	-megaly		
		pancreat/o	-ology		
		pineal/o	-oma		
		thym/o	-otomy		
		thyroid/o	-pathy		
13.81.	The term meaning any disease of the add	renal glands is	·		
13.82.	2. The study of endocrine glands and their secretions is known as				
13.83.	. Abnormal enlargement of the adrenal glands is known as				
13.84.	. The term meaning any disease of the thymus gland is				
13.85.	Inflammation of the thyroid gland is know	wn as			
13.86.	. A surgical incision into the pancreas is a/an				
13.87.	A surgical incision into the thyroid gland	is a/an	·		
13.88.	The term meaning any disease of the pin	neal gland is	·		
13.89.	Abnormally high levels of insulin in the b	blood are known as			
13.90.	Inflammation of the adrenal glands is kn	own as	·		

#### LABELING EXERCISES

Identify the numbered items on the accompanying figure.

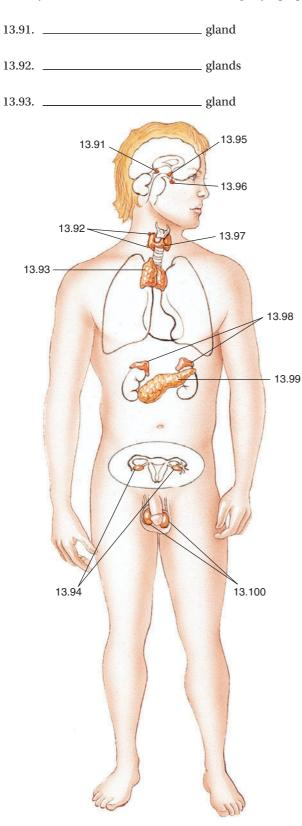



# THE HUMAN TOUCH: CRITICAL THINKING EXERCISE

The following story and questions are designed to stimulate critical thinking through class discussion or as a brief essay response. There are no right or wrong answers to these questions.

By the time 14-year-old Jacob Tuls got home, he was sick enough for his mom to notice. He seemed shaky and confused, and was sweaty even though the fall weather was cool. "Jake, let's get you a glass of juice right away," his mother said as calmly as she could. She was all too familiar with the symptoms of hypoglycemia brought on by Jake's type 1 diabetes. Ever since he was diagnosed at age six, she had carefully monitored his insulin, eating, and exercise. But now that he was in middle school, the ball was in his court, and it really worried her that he often seemed to mess up.

"Yeah, I know I shouldn't have gone so long without eating," Jake muttered once he was feeling better. "But you don't understand. I don't want to be different from the other kids." Before he could finish, his mom was on the telephone to the school nurse's office.

Jacob needed to inject himself with insulin three times a day. He knew what happened when his blood sugar got too high or if he didn't eat on schedule and it got too low. But when he was on a field trip with his friends, he hated to go to the chaperone and say that he needed to eat something right away. And he hated it when some kid walked in while he was injecting. His mom had made arrangements with the school nurse for him to go to her office to get some privacy, but whenever he didn't show up between fourth and fifth period, she'd come into the classroom to get him as if he was some kind of sick "dweeb."

He was tired of having this disease, sick of shots, and angry that he couldn't sleep late and skip meals like other kids. He made a face at his mother as she talked on the telephone to the nurse, and slammed the back door on his way out to find his friend Joe.

#### **Suggested Discussion Topics**

- **1.** Why is it more difficult for Jacob to maintain his injection routine in middle school than it was in elementary school?
- **2.** Knowing that missing an insulin injection could cause a diabetic coma and possibly death. Why do you think Jacob isn't more conscientious in his self-care?
- **3.** Do you think Jacob's schoolmates talk about him, or does he just think they do? Discuss both possibilities. What steps can Jacob take to help his classmates understand his condition?
- **4.** Jacob is having problems coping with his diabetes in middle school. Do you think managing his diabetes will be easier, or more difficult, when he enters high school?

# The Reproductive Systems

# Everview of Structures, Combining Forms, and Functions

Major Structures	Related Combining Forms	PRIMARY FUNCTIONS
Male		
Penis	pen/i, phall/i	Used for sexual intercourse and urination.
Testicles, Testes	orch/o, orchid/o, test/i, test/o	Produce sperm and the hormone testosterone.
Female		
Ovaries	oophor/o, ovari/o	Produce ova (eggs) and female hormones.
Fallopian Tubes	salping/o	Catch the mature ovum (egg) and transport it to the uterus. Also the site of fertilization.
Uterus	hyster/o, metr/o, metri/o, uter/o	Protects and supports the develop- ing child.
Vagina	vagin/o, colp/o	Used for sexual intercourse, acts as channel for menstrual flow, and functions as the birth canal.
Placenta	placent/o	Exchanges nutrients and waste between the mother and fetus during pregnancy.

## CABULARY RELATED TO THE REPRODUCTIVE SYSTEMS

This list contains essential word parts and medical terms for this chapter. These terms are pronounced on the student StudyWARE<sup>TM</sup> CD-ROM and Audio CDs that are available for use with this text. These and the other important **primary terms** are shown in boldface throughout the chapter. *Secondary terms*, which appear in *orange* italics, clarify the meaning of primary terms.

chapter. Secondary terms, which appear in orange italics,	<b>gonorrhea</b> (gon-oh-REE-ah)
clarify the meaning of primary terms.	hemospermia (hee-moh-SPER-mee-ah)
March Data	hydrocele (HIGH-droh-seel)
Word Parts	hypomenorrhea (high-poh-men-oh-REE-ah)
cervic/o	hysterectomy (hiss-teh-RECK-toh-mee)
□ colp/o	hysterosalpingography (hiss-ter-oh-sal-pin-
🗌 -gravida	GOG-rah-fee)
gynec/o	hysteroscopy (hiss-ter-OSS-koh-pee)
hyster/o	leukorrhea (loo-koh-REE-ah)
mast/o	🔲 mastalgia (mass-TAL-jee-ah)
men/o	<b>mastopexy</b> (MAS-toh-peck-see)
🗌 nulli-	<b>menarche</b> (meh- <b>NAR</b> -kee)
ov/o	<b>menometrorrhagia</b> (men-oh-met-roh-RAY-jee-ah)
🗌 ovari/o	<b>metrorrhea</b> (mee-troh-REE-ah)
🗌 -para	<b>neonate</b> (NEE-oh-nayt)
-pexy	🔲 nulligravida (null-ih-GRAV-ih-dah)
salping/o	🔲 nullipara (nuh-LIP-ah-rah)
test/i, test/o	<b>obstetrician</b> (ob-steh-TRISH-un)
🗌 vagin/o	oligomenorrhea (ol-ih-goh-men-oh-REE-ah)
Medical Terms	orchidectomy (or-kih-DECK-toh-mee)
Medical Terms	orchiopexy (or-keeoh-PECK-see)
amenorrhea (ah-men-oh-REE-ah)	<b>ovariectomy</b> ( <b>oh</b> -vay-ree- <b>ECK</b> -toh-mee)
amniocentesis (am-nee-oh-sen-TEE-sis)	ovariorrhexis (oh-vay-ree-oh-RECK-sis)
andropause (AN-droh-pawz)	perimenopause (pehr-ih-MEN-oh-pawz)
Apgar score	<b>Peyronie's disease</b> (pay-roh- <b>NEEZ</b> )
<b>azoospermia</b> (ay- <b>zoh</b> -oh- <b>SPER</b> -mee-ah)	placenta previa (plah-SEN-tah PREE-vee-ah)
<b>cervical dysplasia (SER</b> -vih-kal dis- <b>PLAY</b> -see-ah)	<b>polycystic ovary syndrome (pol</b> -ee- <b>SIS</b> -tick)
<b>cervicitis (ser</b> -vih- <b>SIGH</b> -tis)	<b>preeclampsia</b> ( <b>pree</b> -ee- <b>KLAMP</b> -see-ah)
□ chlamydia (klah-MID-ee-ah)	🔲 priapism (PRYE-ah-piz-em)
□ chorionic villus sampling (kor-ee-ON-ick VIL-us)	primigravida (prye-mih-GRAV-ih-dah)
colostrum (kuh-LOS-trum)	<b>primipara</b> (prye- <b>MIP</b> -ah-rah)
<b>colpopexy</b> (KOL-poh-peck-see)	<b>pruritus vulvae</b> (proo- <b>RYE</b> -tus <b>VUL</b> -vee)
<b>colporrhaphy</b> (kol- <b>POR</b> -ah-fee)	salpingo-oophorectomy (sal-ping-goh oh-ahf-oh-
colposcopy (kol-POS-koh-pee)	RECK-toh-mee)
dysmenorrhea (dis-men-oh-REE-ah)	<b>syphilis</b> (SIF-ih-lis)
clampsia (eh-KLAMP-see-ah)	<b>trichomoniasis</b> (trick-oh-moh-NYE-ah-sis)
<b>ectopic pregnancy</b> (eck- <b>TOP</b> -ick)	<b>uterine prolapse</b> (proh-LAPS)
endocervicitis (en-doh-ser-vih-SIGH-tis)	varicocele (VAR-ih-koh-seel)
<b>endometriosis (en</b> -doh- <b>mee</b> -tree- <b>OH</b> -sis)	vasovasostomy (vay-soh-vah-ZOS-toh-mee)

epididymitis (ep-ih-did-ih-MY-tis)

galactorrhea (gah-lack-toh-REE-ah)

fibroadenoma (figh-broh-ad-eh-NOH-mah)

fibrocystic breast disease (figh-broh-SIS-tick)

episiotomy (eh-piz-ee-OT-oh-mee)

#### BJECTIVES

On completion of this chapter, you should be able to:

- 1. Identify and describe the major functions and structures of the male reproductive system.
- 2. Recognize, define, spell, and pronounce the terms related to the pathology and the diagnostic and treatment procedures of the male reproductive system.
- 3. Name at least six sexually transmitted diseases.
- 4. Identify and describe the major functions and structures of the female reproductive system.
- 5. Recognize, define, spell, and pronounce the terms related to the pathology and the diagnostic and treatment procedures of the female reproductive system.
- 6. Recognize, define, spell, and pronounce the terms related to the pathology and the diagnostic and treatment procedures of the female during pregnancy, childbirth, and the postpartum period.

#### TERMS RELATED TO THE REPRODUCTIVE SYSTEMS OF BOTH SEXES

The **genitalia** (**jen**-ih-**TAY**-lee-ah) are the organs of reproduction and their associated structures. *External genitalia* are reproductive organs located outside of the body cavity. *Internal genitalia* are reproductive organs protected within the body.

The **perineum** (pehr-ih-**NEE**-um) is the external surface region in both males and females between the pubic symphysis and the coccyx.

- The *male perineum* extends from the scrotum to the anus.
- The *female perineum* extends from the vaginal orifice to the anus (see Figure 14.6).

#### FUNCTIONS OF THE MALE REPRODUCTIVE SYSTEM

The primary function of the male reproductive system is to produce millions of sperm and deliver them into the female body where one sperm can unite with a single ovum (egg) to create a new life. The structures of the male reproductive system that also function as part of the urinary system are discussed in Chapter 9.

#### STRUCTURES OF THE MALE REPRODUCTIVE SYSTEM

The *external male genitalia* are the penis and the scrotum, which contains two testicles.

 The *internal male genitalia* includes the remaining structures of the male reproductive system (Figures 14.1 and 14.2).

#### The Scrotum and Testicles

The **scrotum** (**SKROH**-tum) is the saclike structure that surrounds, protects, and supports the testicles. This scrotum is suspended from the pubic arch behind the penis and lies between the thighs.

The **testicles**, also known as *testes*, are the two small, egg-shaped glands that produce the sperm (singular, *testis*). These glands develop within the abdomen of the male fetus and normally descend into the scrotum before, or soon after, birth.

- Sperm are formed within the seminiferous tubules (see-mih-NIF-er-us TOO-byouls) of each testicle (see Figure 14.2).
- The epididymis (ep-ih-DID-ih-mis) is a coiled tube at the upper part of each testicle. This tube runs down the length of the testicle then turns upward toward the body. Here, it narrows to form the tube known as the *vas deferens*.
- The spermatic cord extends upward from the epididymis and is attached to each testicle. Each cord contains a vas deferens plus the arteries, veins, nerves, and lymphatic vessels required by each testicle.

#### **The Penis**

The **penis** (**PEE**-nis) is the male sex organ that transports the sperm into the female vagina. The penis is composed of three columns of erectile tissue (see Figures 14.1 and 14.2).

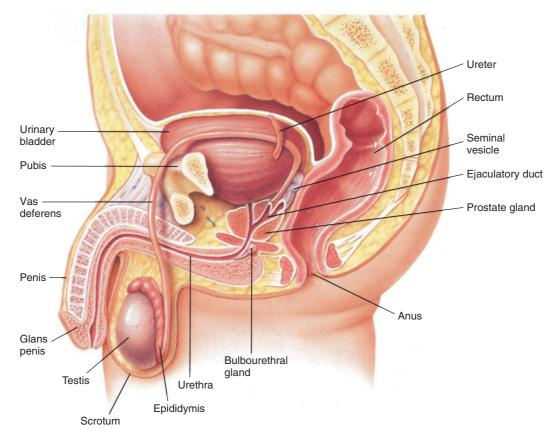

FIGURE 14.1 Organs and ducts of the male reproductive system shown in a lateral cross-section.

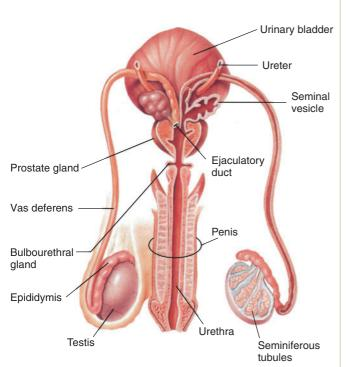

**FIGURE 14.2** Structures of the male reproductive system as shown in an anterior cross-section view.

- During sexual stimulation, the erectile tissue fills with blood under high pressure. This causes the swelling, hardness, and stiffness known an *erection*.
- The adjectives *penile* and *phallic* both mean relating to the penis (both **pen/i** and **phall/i** mean penis).
- The glans penis (glanz PEE-nis), also known as the *head of the penis*, is the sensitive region located at the tip of the penis (see Figure 14.1).
- The foreskin, also known as the *prepuce*, is a retractable double-layered fold of skin and mucous membrane that covers and protects the glans penis.

## The Vas Deferens, Seminal Vesicles, and the Ejaculatory Duct

- The vas deferens (vas DEF-er-enz), also known as the ductus deferens, are the long, narrow continuations of each epididymis. These structures lead upward, eventually join the urethra (see Figures 14.1 and 14.2).
- The seminal vesicles (SEM-ih-nal) are glands that secrete a thick, yellow substance to nourish the sperm cells. This secretion forms 60% of the volume of semen. These glands

are located at the base of the urinary bladder and open into the vas deferens as it joins the urethra.

- The ejaculatory duct, which begins at the vas deferens, passes through the prostate gland, and empties into the urethra. During ejaculation, a reflex action caused by these ducts, semen passes into the urethra, which exits the body via the penis.
- Semen (SEE-men) is the whitish fluid containing sperm that is ejaculated through the urethra at the peak of male sexual excitement. The term *ejaculate* means to expel suddenly.

#### The Prostate Gland

The **prostate gland** (**PROS**-tayt) lies under the bladder and surrounds the end of the urethra in the region where the vas deferens enters the urethra (see Figures 14.1 and 14.2).

During ejaculation, the prostate gland secretes a thick, alkaline fluid into the semen that aids the motility of the sperm. *Motility* means ability to move. Disorders and treatment of the prostate gland are discussed in Chapter 9.

#### **The Bulbourethral Glands**

The two **bulbourethral glands** (**bul**-boh-you-**REE**-thral), also known as *Cowper's glands*, are located just below the prostate gland. One of these glands is located on either side of the urethra, and they open into the urethra (see Figures 14.1 and 14.2).

During sexual arousal, these glands secrete a fluid known as *pre-ejaculate*. This fluid helps flush out any residual urine or foreign matter in the urethra. It also lubricates the urethra for sperm to pass through. This fluid can contain sperm and is able to cause pregnancy even if ejaculation does not occur.

#### **The Urethra**

The **urethra** passes through the penis to the outside of the body. In the male, the urethra serves both the reproductive and the urinary systems. Disorders of the urethra are discussed in Chapter 9.

#### **Semen Formation**

- Spermatogenesis (sper-mah-toh-JEN-eh-sis) is the process of sperm formation (spermat/o means sperm, and -genesis means creation).
- The ideal temperature for sperm formation is 93.2°F. The scrotum aids in maintaining this temperature by adjusting how closely it holds the testicles to the body.

- Sperm are the male gametes (reproductive cells). Also known as *spermatozoa*, these gametes are formed in the seminiferous tubules of the testicles.
- From here, the sperm move into the epididymis where they become motile and are temporarily stored. *Motile* means capable of spontaneous motion.
- From the epididymis, the sperm travel upward into the body and enter the vas deferens. Here, the seminal vesicles and the prostate gland add their secretions to form semen.

#### MEDICAL SPECIALTIES RELATED TO THE MALE REPRODUCTIVE SYSTEM

A **urologist** (you-**ROL**-oh-jist) is a physician who specializes in diagnosing and treating diseases and disorders of the urinary system of females and the genitourinary system of males (**ur** means urine, and **-ologist** means specialist). The term *genitourinary* refers to both the genital and urinary organs.

#### PATHOLOGY OF THE MALE REPRODUCTIVE SYSTEM

#### **The Penis**

- Balanitis (bal-ah-NIGH-tis) is an inflammation of the glans penis that is usually caused by poor hygiene in men who have not had the foreskin removed by circumcision (balan means glans penis, and -itis means inflammation).
- Phimosis (figh-MOH-sis) is a narrowing of the opening of the foreskin so it cannot be retracted (pulled back) to expose the glans penis. This condition can be present at birth or become apparent during childhood.
- Impotence (IM-poh-tens), also known as *erectile dysfunction*, is the inability of the male to achieve or maintain a penile erection. A penis that is not erect is referred to as being *flaccid* (limp).
- Peyronie's disease (pay-roh-NEEZ), also known as penile curvature, is a form of sexual dysfunction in which the penis is bent or curved during erection.
- Premature ejaculation is a condition in which the male reaches climax too soon, usually before, or shortly after, penetration of the female.

#### **The Testicles and Related Structures**

Andropause (AN-droh-pawz), which is often referred to as *male menopause*, is marked by the decrease of the male hormone testosterone (andr/o means male or masculine, and **-pause** means stopping). This change is also referred to as *ADAM* (*Androgen Decline in the Aging Male*). It usually begins in the late 40s and progresses very gradually over several decades.

- Anorchism (an-OR-kizm) is the absence of one or both testicles (an- means without, orch means testicle, and -ism means abnormal condition). This condition can be congenital or caused by trauma or surgery (Figure 14.3A).
- Cryptorchidism (krip-TOR-kih-dizm), also known as an *undescended testicle*, is a developmental defect in which one or both of the testicles fail to descend into their normal position in the scrotum (crypt/o means hidden, orchid means testicle, and -ism means abnormal condition).
- Epididymitis (ep-ih-did-ih-MY-tis) is inflammation of the epididymis that is frequently caused by the spread of infection from the urethra or the bladder (epididym means epididymis, and -itis means inflammation) (Figure 14.3B).
- A hydrocele (HIGH-droh-seel) is a fluid-filled sac in the scrotum along the spermatic cord leading from the testicles (hydr/o means relating to water, and -cele means a hernia or swelling). Note: The term hydrocele is also used to describe the accumulation of fluid in any body cavity.
- Priapism (PRYE-ah-piz-em) is a painful erection that lasts 4 hours or more but is not accompanied by sexual excitement. The condition can be caused by

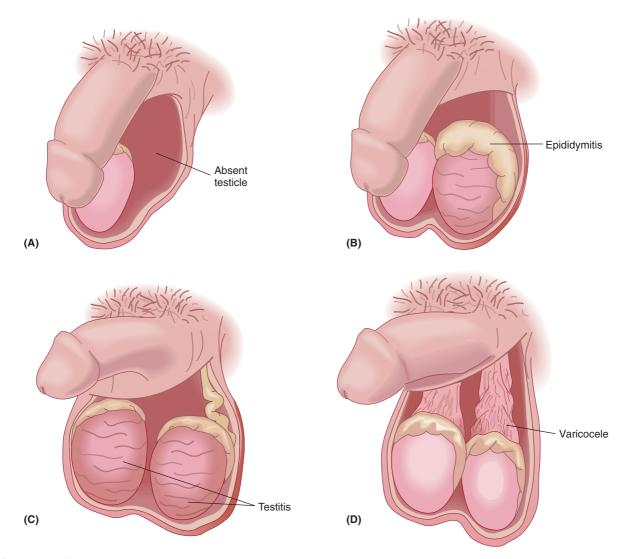

**FIGURE 14.3** Pathology of the testicles. (A) Anorchism in which one testicle is absent. (B) Epididymitis of the left testicle. (C) Testitis of both testicles. (D) A varicocele affecting the left testicle.

medications or by blood-related diseases such as sickle cell anemia or leukemia.

- A spermatocele (sper-MAH-toh-seel) is a cyst that develops in the epididymis and is filled with a milky fluid containing sperm (spermat/o means sperm, and -cele means hernia, tumor, or swelling).
- Testicular cancer is the most common cancer in American males between the ages of 15 and 34 years. This cancer is highly treatable when diagnosed early.
- Testicular pain, also known as orchalgia, is pain in one or both testicles. This pain can be due to an injury, testicular torsion, epididymitis, or a spermatocele.
- Testicular torsion is a sharp pain in the scrotum caused by twisting of the vas deferens and blood vessels leading into the testicle. *Torsion* means twisting.
- Testitis (test-TYE-tis), also known as orchitis, is inflammation of one or both testicles (test means testicle, and -itis means inflammation) (Figure 14.3C).
- A varicocele (VAR-ih-koh-seel) is a knot of varicose veins in one side of the scrotum (varic/o means varicose veins, and -cele means a hernia or swelling). Varicose veins are abnormally swollen veins (Figure 14.3D).

#### Sperm Count

A **normal sperm count** is 20–120 million or more sperm per milliliter (ml) of semen.

- Azoospermia (ay-zoh-oh-SPER-mee-ah) is the absence of sperm in the semen (a- means without, zoo means life, sperm means sperm, and -ia means abnormal condition).
- A low sperm count, also known as *oligospermia* (ol-ih-goh-SPER-mee-ah), is a sperm count below 20 million/ml (olig/o means few, sperm means sperm, and -ia means abnormal condition).
- Hemospermia (hee-moh-SPER-mee-ah) is the presence of blood in the seminal fluid (hem/o means blood, sperm means sperm, and -ia means abnormal condition). This condition can be caused by infections of the seminal vesicles, prostatitis, urethritis, or urethral strictures which are discussed in Chapter 9.

#### DIAGNOSTIC PROCEDURES OF THE MALE REPRODUCTIVE SYSTEM

Sperm count, also known as a *sperm analysis*, is the testing of freshly ejaculated semen to determine the

volume plus the number, shape, size, and motility of the sperm.

 Testicular self-examination is a self-help step in early detection of testicular cancer by detecting lumps, swelling, or changes in the skin of the scrotum.

## TREATMENT PROCEDURES OF THE MALE REPRODUCTIVE SYSTEM

#### **General Treatment Procedures**

- **Circumcision** (ser-kum-SIZH-un) is the surgical removal of the foreskin of the penis. This procedure is usually performed within a few days of birth.
- An orchidectomy (or-kih-DECK-toh-mee), also spelled as orchiectomy, is the surgical removal of one or both testicles (orchid means testicle, and -ectomy means surgical removal).
- Orchiopexy (or-kee-oh-PECK-see) is endoscopic surgery to move an undescended testicle into its normal position in the scrotum (orchi/o means testicle, and -pexy means surgical fixation). This procedure is usually performed on infants before the age of 1 year.
- A varicocelectomy (var-ih-koh-sih-LECK-toh-mee) is the removal of a portion of an enlarged vein to relieve a varicocele (varic/o means varicose vein, cel means swelling, and -ectomy means surgical removal).

#### **Male Sterilization**

**Sterilization** is any procedure rendering an individual (male or female) incapable of reproduction.

- Castration (kas-TRAY-shun), also known as *bilateral* orchidectomy, is the surgical removal or destruction of both testicles.
- A vasectomy (vah-SECK-toh-mee) is the male sterilization procedure in which a small portion of the vas deferens is surgically removed (vas means vas deferens, and -ectomy means surgical removal). This prevents sperm from entering the ejaculate, but does not change the volume of semen (Figure 14.4).
- A vasovasostomy (vay-soh-vah-ZOS-toh-mee), also known as a vasectomy reversal, is a procedure performed as an attempt to restore fertility to a vasectomized male (vas/o means blood vessel, vas means the vas deferens, and -ostomy means surgically creating an opening).

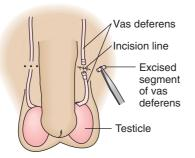

**FIGURE 14.4** In a vasectomy, a portion of the vas deferens is removed to prevent sperm from entering the semen.

#### SEXUALLY TRANSMITTED DISEASES

**Sexually transmitted diseases** (STDs), also known as *venereal diseases* (VD), are infections that affect both males and females. These conditions are commonly spread through sexual intercourse or other genital contact.

A pregnant woman who is infected with one of these diseases can transmit it to her baby during birth. For this reason, all newborns receive one drop of silver nitrate or an antibiotic ointment in each eye immediately after birth to prevent *ophthalmia neonatorum*. This condition is a form of conjunctivitis that is caused by the bacteria responsible for chlamydia or gonorrhea.

#### Chlamydia

**Chlamydia** (klah-**MID**-ee-ah), which is caused by the bacterium *Chlamydia trachomatis*, is the most commonly reported STD in the US. It is highly contagious and requires early treatment with antibiotics.

- In females, chlamydia can damage the reproductive organs. Even though symptoms are usually mild or absent, serious complications can cause irreversible damage, including infertility.
- In males, chlamydia is one of the causes of urethritis (see Chapter 9).

#### **Other Sexually Transmitted Diseases**

 Bacterial vaginosis (vaj-ih-NOH-sis) is a condition in women in which there is an abnormal overgrowth of certain bacteria in the vagina (vagin means vagina, and -osis means abnormal condition or disease). This condition can cause complications during pregnancy and an increased risk of HIV infection. Symptoms sometimes include a discharge, odor, pain, itching, or burning.

- Genital herpes (HER-peez) is caused by the herpes simplex virus type 2. Symptoms include itching or burning before the appearance of lesions (sores). This condition is highly contagious at all times, including when visible lesions are not present. Antiviral drugs ease symptoms and can suppress future outbreaks; however, currently there is no cure. Note: The herpes simplex virus type 1, which causes cold sores, is discussed in Chapter 8.
- Genital warts, which are caused by the *human* papilloma virus (HPV), are highly contagious. In the male, this virus infects the urethra. In the female, it infects the external genitalia, cervix, and vagina. It also increases the risk of cervical cancer.
- A human papilloma virus vaccine is available to prevent the spread of this disease. It is recommended that it be administered to girls between the ages 11 and 12 or before they become sexually active.
- Gonorrhea (gon-oh-REE-ah) is a highly contagious condition caused by the bacterium *Neisseria gonorrhoeae*. In women, this condition affects the cervix, uterus, and fallopian tubes. In men, it affects the urethra by causing painful urination and an abnormal discharge. It can also affect the mouth, throat, and anus of both men and women.
- The human immunodeficiency virus (HIV) is transmitted through exposure to infected body fluids, particularly through sexual intercourse with an infected partner. HIV and AIDS are discussed in Chapter 6.
- Syphilis (SIF-ih-lis), which is caused by the bacterium *Treponema pallidum*, has many symptoms that are difficult to distinguish from other STDs. Syphilis is highly contagious and is passed from person to person through direct contact with a *chancre*, which is a sore caused by syphilis. This condition can be detected through the VDRL (Venereal Disease Research Laboratory) blood test before the lesions appear. The RPR test (Rapid plasma reagin) is another blood test for syphilis.
- Trichomoniasis (trick-oh-moh-NYE-ah-sis), also known as *trich*, is an infection caused by the protozoan parasite *Trichomonas vaginalis*. One of the most common symptoms in infected women is a thin, frothy, yellow-green, foul-smelling vaginal discharge. Infected men often do not have symptoms; however, when symptoms are present, they include painful urination or a clear discharge from the penis.

#### FUNCTIONS OF THE FEMALE REPRODUCTIVE SYSTEM

The primary function of the female reproductive system is the creation and support of new life.

- The ovaries produce mature eggs to be fertilized by the sperm.
- The uterus provides the environment and support for the developing child.
- After birth, the breasts produce milk to feed the child.

#### STRUCTURES OF THE FEMALE REPRODUCTIVE SYSTEM

The structures of the female reproductive system are described as being the external female genitalia and the internal female reproductive organs (Figure 14.5).

#### The External Female Genitalia

The external female genitalia are located posterior to the **mons pubis** (monz **PYOU**-bis), which is a rounded, fleshy

prominence located over the pubic symphysis (Figure 14.6). These structures are known collectively as the **vulva** (**VUL**-vah) or the *pudendum*. The vulva consists of the labia, clitoris, Bartholin's glands, and vaginal orifice.

- The labia majora and labia minora are the vaginal lips that protect the other external genitalia and the urethral meatus (singular, *labium*). The *urethral meatus*, which is the external opening of the urethra, is discussed in Chapter 9.
- The clitoris (KLIT-oh-ris) is an organ of sensitive, erectile tissue located anterior to the urethral meatus and the vaginal orifice.
- Bartholin's glands produce a mucus secretion to lubricate the vagina. These two small, round glands are located on either side of the vaginal orifice.
- The vaginal orifice is the exterior opening of the vagina. Orifice means opening. The hymen (HIGH-men) is a mucous membrane that partially covers this opening before a woman has had intercourse. However, this tissue can be absent in a woman who has not been sexually active.

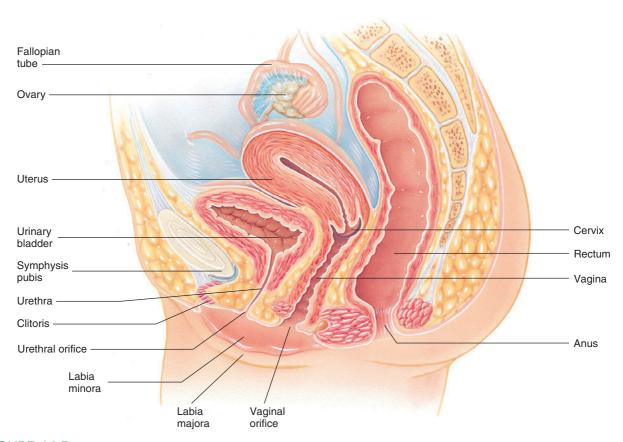

FIGURE 14.5 Structures of the female reproductive system shown in a lateral cross-section.

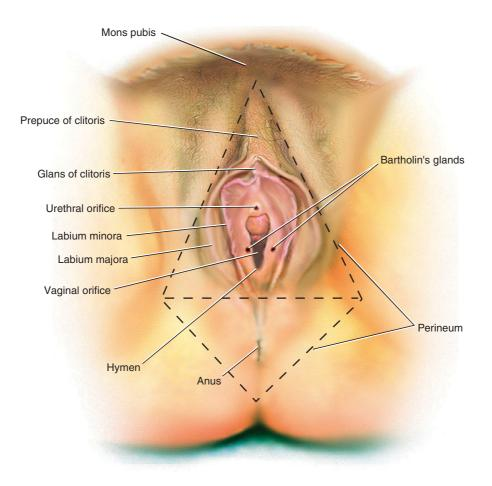

FIGURE 14.6 Female external genitalia.

#### The Mammary Glands

Breasts are made up of fat, connective tissue, and the mammary glands (the word parts mamm/o and mast/o both mean breast). Each breast is fixed to the overlying skin and the underlying pectoral muscles by suspensory ligaments (Figure 14.7). Breast cancer, its diagnosis and treatment, are discussed in Chapter 6.

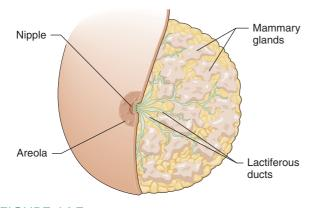

FIGURE 14.7 Structures of the breast.

- Mammary glands, also known as the *lactiferous glands*, are the milk-producing glands that develop during puberty.
- The lactiferous ducts (lack-TIF-er-us), also known as milk ducts, carry milk from the mammary glands to the nipple (lact means milk, and -iferous means carrying or producing).
- Breast milk flows through the nipple, which is surrounded by the dark-pigmented area known as the areola (ah-REE-oh-lah).

#### The Internal Female Genitalia

The internal female genitalia are located within the pelvic cavity where they are protected by the bony pelvis. These structures include two ovaries, two fallopian tubes, one uterus, and the vagina (see Figures 14.5 and 14.8).

#### The Ovaries

The **ovaries** (**OH**-vah-rees) are a pair of small, almondshaped organs located in the lower abdomen, one on either side of the uterus.

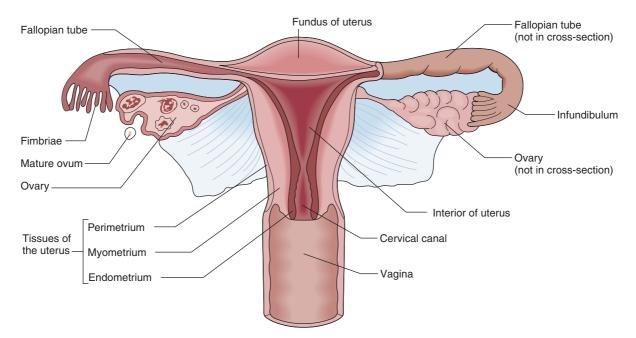

FIGURE 14.8 An anterior schematic view of the female reproductive organs. The left ovary, shown in cross-section, contains developing ova in different stages of maturation. Also shown on the left is a mature ovum that has just been released.

- A follicle (FOL-lick-kul) is a fluid-filled sac containing a single ovum (egg). There are thousands of these sacs on the inside surface of the ovaries.
- The ova (OH-vah), also known as eggs, are the female gametes (singular, ovum). These immature ova are present at birth. Normally, after puberty, one ovum matures and is released each month.
- The ovaries also produce the sex hormones estrogen and progesterone, which are discussed in Chapter 13.

#### The Fallopian Tubes

There are two **fallopian tubes** (fal-**LOH**-pee-an), which are also known as *uterine tubes*. These tubes extend from the upper end of the uterus to a point near, but not attached to, an ovary.

- The infundibulum (in-fun-DIB-you-lum) is the funnelshaped opening into the fallopian tube near the ovary.
- The fimbriae (FIM-bree-ee) are the fringed, finger-like extensions of this opening. Their role is to catch the mature ovum when it leaves the ovary (singular, *fimbria*).
- Each month, one of these tubes carries a mature ovum from the ovary to the uterus (see Figure 14.8). These tubes also carry sperm upward from the uterus toward the descending mature ovum so that fertilization can occur.

#### The Uterus

The **uterus** (**YOU**-ter-us), formerly known as the *womb*, is a pear-shaped organ with muscular walls and a mucous

membrane lining filled with a rich supply of blood vessels (see Figure 14.8).

- The uterus is located between the urinary bladder and the rectum and midway between the sacrum and the pubic bone.
- In its normal position, which is known as anteflexion (an-tee-FLECK-shun), the body of the uterus is bent forward (ante- means forward, flex means bend, and -ion means condition) (see Figure 14.5).

#### The Parts of the Uterus

The body of the uterus consists of three major anatomic areas.

- The **fundus** (**FUN**-dus) is the bulging, rounded part above the entrance of the fallopian tubes.
- The corpus (KOR-pus), also known as the body of the uterus, is the middle portion.
- The cervix (SER-vicks), also known as the *cervix uteri*, is the lower, narrow portion that extends into the vagina.

#### The Tissues of the Uterus

The uterus is composed of three major layers of tissue.

The perimetrium (pehr-ih-MEE-tree-um) is the tough, membranous outer layer (peri- means surrounding, metri means uterus, and -um is a singular noun ending). *Membranous* means pertaining to a thin layer of tissue.

- The myometrium (my-oh-MEE-tree-um) is the muscular middle layer (my/o means muscle, metri means uterus, and -um is a singular noun ending).
- The endometrium (en-doh-MEE-tree-um), which is the inner layer of the uterus, consists of specialized epithelial mucosa that is rich in blood vessels (endomeans within, metri means uterus, and -um is a singular noun ending). *Mucosa* means referring to mucous membrane.

#### Vagina

The **vagina** (vah-**JIGH**-nah) is the muscular tube lined with mucosa that extends from the cervix to the outside of the body. The word parts **colp/o** and **vagin/o** both mean vagina (see Figures 14.7 and 14.8).

#### **Menstruation**

**Menstruation** (men-stroo-AY-shun), also known as *men-ses*, is the normal periodic discharge of the endometrial lining and unfertilized egg from uterus.

- Menarche (meh-NAR-kee) is the beginning of the menstrual function (men means menstruation, and -arche means beginning). This function begins after the maturation that occurs during puberty.
- The average *menstrual cycle* consists of 28 days. These days are grouped into four phases and are summarized in Table 14.1.

- Menopause (MEN-oh-pawz) is the normal termination of the menstrual function (men/o means menstruation and -pause means stopping). Menopause is considered to be confirmed when a woman has gone 1 year without having a period.
- Perimenopause (pehr-ih-MEN-oh-pawz) is the term used to designate the transition phase between regular menstrual periods and no periods at all (peri- means surrounding, men/o means menstruation, and -pause means stopping). During this phase, which can last as long as 10 years, changes in hormone production can cause symptoms including irregular menstrual cycles, hot flashes, mood swings, and disturbed sleep.

#### MEDICAL SPECIALTIES RELATED TO THE FEMALE REPRODUCTIVE SYSTEM AND CHILDBIRTH

- A gynecologist (guy-neh-KOL-oh-jist) is a physician who specializes in diagnosing and treating diseases and disorders of the female reproductive system (gynec means female, and -ologist means specialist).
- An obstetrician (ob-steh-TRISH-un) is a physician who specializes in providing medical care to women during pregnancy, childbirth, and immediately thereafter. This specialty is referred to as *obstetrics*.
- A neonatologist (nee-oh-nay-TOL-oh-jist) is a physician who in diagnosing and treating disorders of the

#### **TABLE 14.1**

PHASES OF THE MENSTRUAL CYCLE

Approximately Days 1–5	<i>Menstrual phase</i> . These are the days when the endometrial lining of the uterus is sloughed off and discharged through the vagina as the menstrual flow.
Approximately Days 6–12	<i>Postmenstrual phase</i> . After the menstrual period, the pituitary gland secretes follicle-stimulating hormone (FSH), causing an ovum to mature. Estrogen, which is secreted by the ovaries, stimulates the lining of the uterus to prepare itself to receive a zygote (fertilized egg).
Approximately Days 13–14	<i>Ovulatory phase</i> . On, or about, the 13th or 14th day of the cycle ovulation occurs. Ovulation is the release of a mature ovum. The mature egg leaves the ovary and travels slowly down the fallopian tube toward the uterus. During this time, the female is fertile and can become pregnant.
Approximately Days 15–28	<i>Premenstrual phase.</i> If fertilization does not occur, hormone levels change to cause the breakdown of the uterine endometrium and the beginning of a new menstrual cycle.

newborn (**neo**- means new, **nat** means born, and **-ologist** means specialist).

A pediatrician (pee-dee-ah-TRISH-un) is a physician who specializes in diagnosing, treating, and preventing disorders and diseases of children. This specialty is known as *pediatrics*.

#### PATHOLOGY OF THE FEMALE REPRODUCTIVE SYSTEM

## The Ovaries, Fallopian Tubes, and Ovulation

- Anovulation (an-ov-you-LAY-shun) is the absence of ovulation when it would be normally expected (an- means without, and ovulation means the release of a mature egg). This condition can be caused by stress, inadequate nutrition, or hormonal imbalances. Menstruation can continue, although ovulation does not occur.
- Oophoritis (oh-ahf-oh-RYE-tis) is inflammation of an ovary (oophor means ovary, and -itis means inflammation). This condition frequently occurs when salpingitis or pelvic inflammatory disease are present.
- Ovarian cancer originates within the cells of the ovaries. These cancer cells can break away from the ovary and spread (metastasize) to other tissues and organs within the abdomen or travel through the blood stream to other parts of the body.
- Ovariorrhexis (oh-vay-ree-oh-RECK-sis) is the rupture of an ovary (ovari/o means ovary, and -rrhexis means to rupture).
- Pelvic inflammatory disease (PID) is any inflammation of the female reproductive organs that is not associated with surgery or pregnancy. This condition occurs most frequently as a complication of a sexually transmitted disease and can lead to infertility, ectopic pregnancy, and other serious disorders.
- Polycystic ovary syndrome (pol-ee-SIS-tick), also known as *Stein-Leventhal syndrome*, is a condition caused by a hormonal imbalance in which the ovaries are enlarged by the presence of many cysts formed by incompletely developed follicles.
- Pyosalpinx (pye-oh-SAL-pinks) is an accumulation of pus in the fallopian tube (py/o means pus, and -salpinx means fallopian tube).
- Salpingitis (sal-pin-JIGH-tis) is an inflammation of a fallopian tube (salping means fallopian or eustachian tube, and -itis means inflammation).

#### **The Uterus**

- Endometriosis (en-doh-mee-tree-OH-sis) is a condition in which patches of endometrial tissue escape the uterus and become attached to other structures in the pelvic cavity (endo- means within, metri means uterus, and -osis means abnormal condition). It is a leading cause of infertility.
- Metrorrhea (mee-troh-REE-ah) is an abnormal discharge, such as mucus or pus, from the uterus (metr/o means uterus, and -rrhea means flow or discharge).
- Uterine cancer involves cancerous growth on the lining of the uterus. One of the earliest symptoms of this cancer that frequently occurs after menopause is abnormal bleeding from the uterus.
- A uterine fibroid, also known as a *myoma*, is a benign tumor composed of muscle and fibrous tissue that occurs in the wall of the uterus.
- A uterine prolapse (proh-LAPS), also known as a *pelvic floor hernia*, is the condition in which the uterus slides from its normal position in the pelvic cavity and sags into the vagina (see Figure 14.9). *Prolapse* means the falling or dropping down of an organ or internal part.

#### **The Cervix**

- Cervical cancer is the second-most common cancer in women and usually affects women between the ages of 45 and 65 years. It can be detected early through routine Pap tests.
- Cervical dysplasia (SER-vih-kal dis-PLAY-see-ah), also known as *precancerous lesions*, is the growth of abnormal cells in the cervix, which can be detected by a Pap smear. Without early detection and treatment, these cells can become malignant.

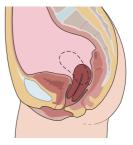



- Cervicitis (ser-vih-SIGH-tis) is an inflammation of the cervix that is usually caused by an infection (cervic means cervix, and -itis means inflammation).
- Endocervicitis (en-doh-ser-vih-SIGH-tis) is an inflammation of the mucous membrane lining of the cervix (endo- means within, cervic means cervix, and -itis means inflammation).

#### The Vagina

- Colporrhexis (kol-poh-RECK-sis) means tearing or laceration of the vaginal wall (colp/o means vagina, and -rrhexis means to rupture). A *laceration* is a torn, ragged wound or an accidental cut.
- Leukorrhea (loo-koh-REE-ah) is a profuse, whitish mucus discharge from the uterus and vagina (leuk/o means white, and -rrhea means flow or discharge). Women normally have a vaginal discharge; however, leukorrhea describes a change and increase in this discharge that can be due to an infection, malignancy, or hormonal changes.
- Vaginal candidiasis (kan-dih-DYE-ah-sis), also known as vaginal thrush or a yeast infection, is a vaginal infection caused by the yeast-like fungus Candida albicans. The growth of this fungus in the vagina is usually controlled by the bacteria normally present there. When these bacteria are not able to control the fungal growth, symptoms occur that include burning, itching, and a "cottage cheese-like" vaginal discharge.
- Vaginitis (vaj-ih-NIGH-tis), also known as *colpitis*, is an inflammation of the lining of the vagina (vagin and colp both mean vagina, and -itis means inflammation). The most common causes of a vaginal inflammation are bacterial vaginosis, trichomoniasis, and vaginal candidiasis.

#### The External Genitalia

- Pruritus vulvae (proo-RYE-tus VUL-vee) is a condition of severe itching of the external female genitalia.
   Pruritus means itching.
- Vulvodynia (vul-voh-DIN-ee-ah) is a syndrome of unknown cause that is characterized by chronic burning, pain during sexual intercourse, itching, or stinging irritation of the vulva (vulv/o means vulva, and -dynia means pain).
- Vulvitis (vul-VYE-tis) is an inflammation of the vulva (vulv means vulva, and -itis means inflammation).
   Possible causes include fungal or bacterial infections,

chafing, skin conditions, or allergies to products such as soaps and bubble bath.

#### **Breast Diseases**

- Breast cancer, its diagnosis and treatment, are discussed in Chapter 6.
- A fibroadenoma (figh-broh-ad-eh-NOH-mah) is a round, firm, rubbery mass that arises from excess growth of glandular and connective tissue in the breast (see Figure 14.10). These masses, which can grow to the size of a small plum, are benign and usually painless. Fibroadenomas often enlarge during pregnancy and shrink during menopause.
- Fibrocystic breast disease (figh-broh-SIS-tick) is the presence of single or multiple benign cysts in the breasts. This condition occurs more frequently in older women. A *cyst* is a closed sac containing fluid or semisolid material.
- Galactorrhea (gah-lack-toh-REE-ah) is the production of breast milk in a woman who is not breastfeeding (galact/o means milk, and -rrhea means flow or discharge). This condition is caused by a malfunction of the thyroid or pituitary gland.
- Mastalgia (mass-TAL-jee-ah), also known as *masto-dynia*, is pain in the breast (mast means breast, and -algia means pain).
- Mastitis (mas-TYE-tis) is a breast infection that is most frequently caused by bacteria that enter the breast tissue during breastfeeding (mast means breast, and -itis means inflammation).

#### **Menstrual Disorders**

Amenorrhea (ah-men-oh-REE-ah) is an abnormal absence of menstrual periods for 3 or more months

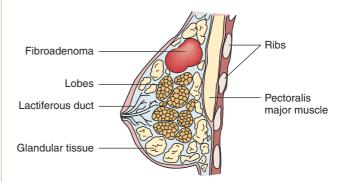

FIGURE 14.10 A fibroadenoma of the breast.

(a- means without, **men/o** means menstruation, and -**rrhea** means flow or discharge). This condition is normal only before puberty, during pregnancy, while breastfeeding, and after menopause.

- Dysmenorrhea (dis-men-oh-REE-ah) is pain caused by uterine cramps during a menstrual period (dys- means bad, men/o means menstruation, and -rrhea means flow or discharge). This pain, which occurs in the lower abdomen, can be sharp, intermittent, dull, or aching.
- Hypermenorrhea (high-poh-men-oh-REE-ah), also known as *menorrhagia*, is an excessive amount of menstrual flow over a period of more than 7 days (hyer- means excessive, men/o means menstruation, and -rrhea means flow or discharge). Hypermenor-rhea is the opposite of *hypomenorrhea*.
- Hypomenorrhea (high-poh-men-oh-REE-ah) is an unsually small amount of menstrual flow during a shortened regular menstrual period (hypo- means deficient, men/o means menstruation, and -rrhea means flow or discharge). Hypomenorrhea is the opposite of hypermenorrhea.
- Menometrorrhagia (men-oh-met-roh-RAY-jee-ah), also known as *intermenstrual bleeding*, is excessive uterine bleeding at both the usual time of menstrual periods and at other irregular intervals (men/o means menstruation, metr/o means uterus, and -rrhagia means abnormal bleeding).
- Oligomenorrhea (ol-ih-goh-men-oh-REE-ah) is the term used to describe infrequent or very light men-struation in a woman with previously normal periods (olig/o means scanty, men/o means menstruation, and -rrhea means flow or discharge). Oligomenorrhea is the opposite of *polymenorrhea*.
- Polymenorrhea (pol-ee-men-oh-REE-ah) is the occurrence of menstrual cycles more frequently than is normal (poly- means many, men/o means menstruation, and -rrhea means flow or discharge). Polymenorrhea is the opposite of *oligomenorrhea*.
- Premature menopause is a condition in which the ovaries cease functioning before age 40 years due to disease, a hormonal disorder, or surgical removal. This causes infertility and often bringing on menopausal symptoms.
- Premenstrual syndrome (PMS) is a group of symptoms experienced by some women within the 2-week period before menstruation. These symptoms can include bloating, swelling, headaches, mood swings, and breast discomfort.

Premenstrual dysphoric disorder (PMDD) is a condition associated with severe emotional and physical problems that are closely linked to the menstrual cycle. Symptoms occur regularly in the second half of the cycle and end when menstruation begins or shortly thereafter.

#### DIAGNOSTIC PROCEDURES OF THE FEMALE REPRODUCTIVE SYSTEM

- Colposcopy (kol-POS-koh-pee) is the direct visual examination of the tissues of the cervix and vagina (colp/o means vagina, and -scopy means direct visual examination). This examination is performed using a binocular magnifier known as a *colposcope*.
- In an endometrial biopsy, a small amount of the tissue from the lining the uterus is removed for microscopic examination. This test is most often used to determine the cause of abnormal vaginal bleeding.
- Endovaginal ultrasound (en-doh-VAJ-ih-nal) is performed to determine the cause of abnormal vaginal bleeding. This test is performed by placing an ultrasound transducer in the vagina so that the sound waves can create images of the uterus and ovaries.
- Hysterosalpingography (hiss-ter-oh-sal-pin-GOG-rah-fee) is a radiographic examination of the uterus and fallopian tubes (hyster/o means uterus, salping/o means tube, and -graphy means the process of producing a picture or record). This test requires the instillation of radiopaque contrast material into the uterine cavity and fallopian tubes to make them visible. *Instillation* means slowly pouring a liquid onto a body part or into a body cavity.
- Hysteroscopy (hiss-ter-OSS-koh-pee) is the direct visual examination of the interior of the uterus and fallopian tubes (hyster/o means uterus, and -scopy means direct visual examination). This examination is performed by using the magnification of a hysteroscope (see Figure 15.19).
- A Papanicolaou test (pap-ah-nick-oh-LAY-ooh), also known as a *Pap smear*, is an exfoliative biopsy for the detection of conditions that can be early indicators of cervical cancer (Figure 14.11). As used here, *exfoliative* means that cells are scraped from the tissue and examined under a microscope.
- Ultrasound and laparoscopy, which are also used to diagnose disorders of the reproductive system, are discussed further in Chapter 15.

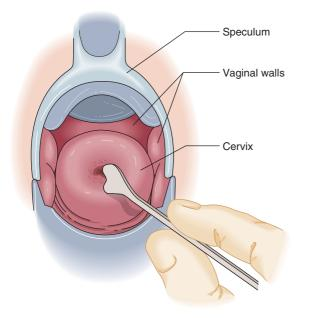

**FIGURE 14.11** A Pap smear involves the removal of a few cervical cells for microscopic examination.

## TREATMENT PROCEDURES OF THE FEMALE REPRODUCTIVE SYSTEM

#### **Medications**

- A contraceptive is a measure taken, or a device used, to lessen the likelihood of conception and pregnancy.
   *Birth control pills* are a form of hormones that are administered as a contraceptive.
- An intrauterine device is a molded plastic contraceptive inserted through the cervix into the uterus (intrameans within, and uterine means uterus).
- Hormone replacement therapy is the use of the female hormones estrogen and progestin to replace those the body no longer produces during and after perimenopause. *Progestin* is a synthetic form of the female hormone progesterone.

#### The Ovaries and Fallopian Tubes

- An ovariectomy (oh-vay-ree-ECK-toh-mee), also known as an *oophorectomy*, is the surgical removal of one or both ovaries (ovari mean ovary, and -ectomy means surgical removal). If both ovaries are removed in a premenopausal woman, the patient experiences *surgical menopause*.
- A salpingectomy (sal-pin-JECK-toh-mee) is the surgical removal of one or both fallopian tubes (salping means tube, and -ectomy means surgical removal).

- A salpingo-oophorectomy (sal-ping-goh oh-ahf-oh-RECK-toh-mee) (SO) is the surgical removal of a fallopian tube and ovary (salping/o means tube, oophor means ovary, and -ectomy means surgical removal). A *bilateral salpingo-oophorectomy* is the removal of both of the fallopian tubes and ovaries.
- Tubal ligation is a surgical sterilization procedure in which the fallopian tubes are sealed or cut to prevent sperm from reaching a mature ovum.

#### The Uterus, Cervix, and Vagina

- A colpopexy (KOL-poh-peck-see), also known as vaginofixation, is the surgical fixation of a prolapsed vagina to a surrounding structure such as the abdominal wall (colp/o means vagina, and -pexy means surgical fixation in place).
- Conization (kon-ih-ZAY-shun), also known as a *cone biopsy*, is the surgical removal of a cone-shaped specimen of tissue from the cervix. This is performed as a diagnostic procedure or to remove abnormal tissue.
- Colporrhaphy (kol-POR-ah-fee) is the surgical suturing of a tear in the vagina (colp/o means vagina, and -rrhaphy means surgical suturing).
- Dilation and curettage (dye-LAY-shun and kyou-reh-TAHZH), commonly known as a *D* & *C*, is a surgical procedure in which the cervix is dilated and the endometrium of the uterus is scraped away. This can be performed as a diagnostic or a treatment procedure (Figure 14.12). *Dilation* means the expansion of an opening. *Curettage* is the removal of material from the surface by scraping with an instrument known as a curette.
- A myomectomy (my-oh-MECK-toh-mee) is the surgical removal of uterine fibroids (myom means muscle tumor, and -ectomy means surgical removal).

#### **Hysterectomies**

A **hysterectomy** (**hiss**-teh-**RECK**-toh-mee) is the surgical removal of the uterus (**hyster** means uterus, and **-ectomy** means surgical removal). The procedure is further described depending upon the structures that are removed (Figure 14.13).

- In a total hysterectomy, also known as a *complete hysterectomy*, the uterus and cervix are removed. This procedure can be performed through the vagina or laparoscopically through the abdomen.
- In a *partial* or *subtotal hysterectomy*, the uterus is removed and the cervix is left in place.

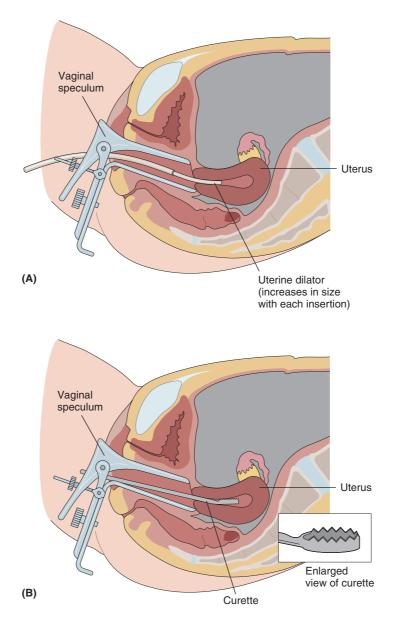

FIGURE 14.12 Dilation and curettage (D & C). (A) Dilation is the expansion of the cervical opening. (B) Curettage is the removal of material from the surface of the uterus.

A radical hysterectomy, also known as a *bilateral hysterosalpingo-oophorectomy*, is most commonly performed to treat uterine cancer (Figure 14.13B). This procedure includes the surgical removal of the ovaries and fallopian tubes, the uterus and cervix, plus nearby lymph nodes. If this surgery is performed before natural menopause, the patient immediately experiences *surgical menopause*.

#### Mammoplasty

**Mammoplasty** (MAM-oh-**plas**-tee), also spelled *mammaplasty*, is a general term for a cosmetic operation on the breasts (mamm/o means breast, and -plasty means surgical repair).

- Breast augmentation is mammoplasty performed to increase breast size. *Augmentation* means the process of adding to make larger. Breast augmentation is the opposite of *breast reduction*.
- Breast reduction is mammoplasty performed to decrease and reshape excessively large, heavy breasts. Breast reduction is the opposite of *breast augmentation*.
- Mastopexy (MAS-toh-peck-see) is mammoplasty to affix sagging breasts in a more elevated position (mast/o means breast, and -pexy means surgical fixation).

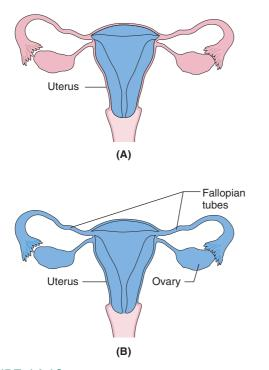

**FIGURE 14.13** Types of hysterectomy. (A) In a total hysterectomy, the uterus and cervix are removed. (B) In a radical hysterectomy, the ovaries, fallopian tubes, uterus, and cervix are removed.

Breast reconstruction following a mastectomy is discussed in Chapter 6.

#### PREGNANCY AND CHILDBIRTH

#### **Ovulation**

**Ovulation** (**ov**-you-**LAY**-shun) is the release of a mature egg from a follicle on the surface of the ovary.

- After the ovum is released, it is caught up by the fimbriae of the fallopian tube. Wave-like peristaltic actions move the ovum down the fallopian tube toward the uterus.
- It usually takes an ovum about 5 days to pass through the fallopian tube. If sperm are present, fertilization occurs within the fallopian tube.
- After the ovum has been released, the ruptured follicle enlarges, takes on a yellow fatty substance, and becomes the corpus luteum.
- The corpus luteum (KOR-pus LOO-tee-um) secretes the hormone progesterone during the second half of the menstrual cycle. This maintains the growth of the uterine lining in preparation for the fertilized egg.
- If the ovum is not fertilized, the corpus luteum dies, and the endometrium lining of the uterus sloughs off as the menstrual flow occurs.

If the ovum is fertilized, the corpus luteum continues to secrete the hormones required to maintain the pregnancy.

#### **Fertilization**

- During coitus (KOH-ih-tus), also known as *copulation* or *sexual intercourse*, the male ejaculates approximately 100 million sperm into the female's vagina. The sperm travel upward through the vagina, into the uterus, and on into the fallopian tubes.
- Conception occurs when a sperm penetrates and fertilizes the descending ovum. This union, which is the beginning of a new life, forms a single cell known as a zygote (ZYE-goht).
- After fertilization occurs in the fallopian tube, the zygote travels to the uterus where it is implanted. *Implantation* is the embedding of the zygote into the lining of the uterus.
- From implantation through the 8th week of pregnancy, the developing child is known as an embryo (EM-breeoh).
- From the 9th week of pregnancy, to the time of birth, the developing child in utero is known as a fetus (fet means unborn child, and -us is a singular noun ending). *In utero* means within the uterus (Figure 14.14).

#### **Multiple Births**

If more than one egg is passing down the fallopian tube when sperm are present, the fertilization of more than one egg is possible.

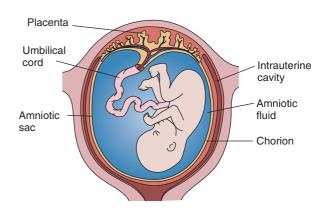

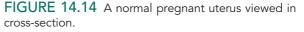

- Fraternal twins result from the fertilization of separate ova by separate sperm cells. These develop into two separate embryos.
- Identical twins are formed by the fertilization of a single egg cell by a single sperm that divides to from two embryos. Each of these twins receives exactly the same genetic information from the parents.
- The term **multiples** is used to describe a birth involving more than two infants.

#### The Chorion and Placenta

- The chorion (KOR-ee-on) is the thin outer membrane that encloses the embryo. It contributes to the formation of the placenta (see Figure 14.14).
- The placenta (plah-SEN-tah) is a temporary organ that forms within the uterus to allow the exchange of nutrients, oxygen, and waste products between the mother and fetus without allowing maternal blood and fetal blood to mix (Figure 14.15). The placenta also produces hormones necessary to maintain the pregnancy. These hormones are discussed in Chapter 13.
- After delivery of the newborn, the placenta is expelled as the **afterbirth**.

#### The Amniotic Sac

The **amniotic sac** (**am**-nee-**OT**-ick), which is also known as the *amnion*, is the innermost membrane that surrounds the embryo in the uterus (see Figure 14.14). The common name for this structure is the *bag of waters*.

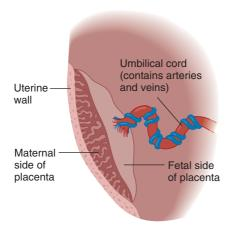

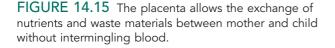

- The developing embryo is surrounded by the amniotic cavity. This is the fluid-filled space between the embryo and the amniotic sac.
- Amnionic fluid (am-nee-ON-ick), also known as amniotic fluid, is the liquid that protects the fetus and makes possible its floating movements.

#### The Umbilical Cord

The **umbilical cord** (um-**BILL**-ih-kal) is the tube that carries blood, oxygen, and nutrients from the placenta to the developing child. It also transports waste from the fetus to be disposed of through the mother's excretory system. This cord is cut soon after the birth of the infant and before the delivery of the placenta.

After birth, the navel, also known as the *belly button*, is formed where the umbilical cord was attached to the fetus.

#### Gestation

**Gestation** (jes-**TAY**-shun), which lasts approximately 280 days, is the period of development of the child in the mother's uterus. Upon completion of this developmental time, the fetus is described as being *at term* and should be ready for birth (see Figure 14.16).

- The term **pregnancy**, which is often used interchangeably with *gestation*, means the condition of having a developing child in the uterus.
- The length of pregnancy is described according to the number of weeks of gestation (usually 40 weeks total).
   For descriptive purposes, pregnancy can also be divided into three trimesters of about 13 weeks each.
- The due date, or *estimated date of confinement*, is calculated from the first day of the last menstrual period (LMP). *Confinement* is an old-fashioned term describing the period of rest for the mother that followed childbirth.
- Quickening is the first movement of the fetus in the uterus that can be felt by the mother. This usually occurs during the 16th to 20th week of pregnancy.
- Braxton Hicks contractions are intermittent painless uterine contractions that occur with increasing frequently as the pregnancy progresses. These contractions are not true labor pains and are usually infrequent, irregular, and essentially painless.
- The fetus is described as being viable when it is capable of living outside the uterus. Viability depends on the developmental age, birth weight, and developmental stage of the lungs of the fetus.

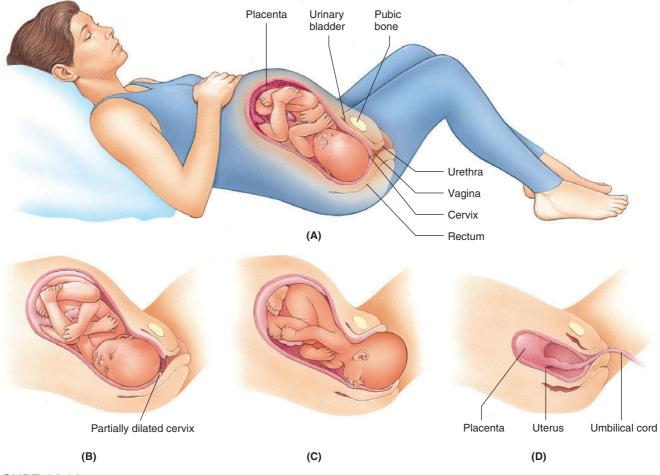

FIGURE 14.16 The stages of labor. (A) Position of the fetus before labor. (B) First state of labor, cervical dilation. (C) Second stage of labor, fetal delivery. (D) Third stage of labor, delivery of the placenta.

The term antepartum (an-tee-PAHR-tum) refers to the final stage of pregnancy just before the onset of labor.

#### The Mother

- A nulligravida (null-ih-GRAV-ih-dah) is a woman who has never been pregnant (nulli- means none, and -gravida means pregnant). Compare with *nullipara*.
- A nullipara (nuh-LIP-ah-rah) is a woman who has never borne a viable child (nulli- means none, and -para means to bring forth). Compare with *nulligravida*.
- A primigravida (prye-mih-GRAV-ih-dah) is a woman during her first pregnancy (primi- means first, and -gravida means pregnant). Compare with *primipara*.
- A primipara (prye-MIP-ah-rah) is a woman who has borne one viable child (primi- means first, and -para means to bring forth). Compare with *primigravida*.
- Multiparous (mul-TIP-ah-rus) means a woman who has given birth two or more times (multi- means many, and -parous means having borne one or more children).

#### Childbirth

**Labor and delivery**, also known as *childbirth* or *parturition*, occurs in three stages. These are dilation, delivery of the baby, and expulsion of the afterbirth (Figure 14.16).

#### The First Stage

During the first, and longest, stage of labor, the changes that occur include the gradual dilatation and effacement of the cervix and the rupture of the amniotic sac. *Effacement* is the process by which the cervix prepares for delivery as it gradually softens, shortens, and becomes thinner (see Figure 14.16B).

• Fetal monitoring is the use of an electronic device to record the fetal heart rate and the maternal uterine contractions during labor.

#### The Second Stage

The second stage is the delivery of the infant. As the uterine contractions become stronger and more frequent, the mother pushes to help expel the child through the *birth canal* (vagina). Normally, the baby's head presents first. *Crowning* describes when the head can be seen at the vaginal opening (see Figure 14.16C).

#### The Third Stage

The third stage is the expulsion of the placenta as the *afterbirth* (see Figure 14.16D).

#### Postpartum

The term **postpartum** (pohst-**PAR**-tum) means after childbirth.

#### The Mother

- Puerperium (pyou-er-PEE-ree-um) is the time from the delivery of the placenta through approximately the first 6 weeks after the delivery. By the end of this period, most of the changes in the mother's body due to pregnancy have resolved, and the body has reverted to the nonpregnant state.
- Lochia (LOH-kee-ah) is the postpartum vaginal discharge that typically continues for 4–6 weeks after childbirth (loch means childbirth, and -ia means pertaining to). It consists of blood, mucus, and placental tissue.
- Uterine involution is the return of the uterus to its normal size and former condition after delivery.
   *Involution* means the return of an enlarged organ to its normal size.
- Colostrum (kuh-LOS-trum) is a specialized form of milk that delivers essential nutrients and antibodies in a form that the newborn can digest. Colostrum is produced by the mammary glands in late pregnancy and during the first few days after giving birth.
- Lactation (lack-TAY-shun) is the process of forming and secreting milk from the breasts as nourishment for the infant. The breast milk develops a few days after giving birth to replace the colostrum.
- Postpartum depression is a mood disorder characterized by feelings of sadness and the loss of pleasure in normal activities that can occur shortly after giving birth. One cause of this depression is the rapid change in the hormone levels that occurs after giving birth. When the depression is severe, treatment is required.

#### The Baby

The newborn infant is known as a **neonate** (**NEE**-oh-nayt) during the first 4 weeks after birth.

• Vernix(VER-nicks) is a greasy substance that protects the fetus in utero and can still be present at birth.

• **Meconium** (meh-**KOH**-nee-um) is the greenish material that collects in the intestine of a fetus and forms the first stools of a newborn.

#### **Apgar Scores**

An **Apgar score** is a scale of 1–10 to evaluate a newborn infant's physical status at 1 and 5 minutes after birth.

- The newborn is evaluated by assigning numerical values (0-2) to each of five criteria: (1) heart rate, (2) respiratory effort, (3) muscle tone, (4) response stimulation, and (5) skin color.
- A total score of 8–10 indicates the best possible condition.

#### PATHOLOGY OF PREGNANCY AND CHILDBIRTH

#### Pregnancy

- An abortion (ah-BOR-shun) is the interruption or termination of pregnancy before the fetus is viable. A *spontaneous abortion*, also known as a *miscarriage*, usually occurs early in the pregnancy and is due to an abnormality or genetic disorder.
- An *induced abortion*, caused by human intervention, is achieved through the use of drugs or suctioning. When done for medical purposes, it is known as known as a *therapeutic abortion*.
- An ectopic pregnancy (eck-TOP-ick), also known as an *extrauterine pregnancy*, is a potentially dangerous condition in which a fertilized egg is implanted and begins to develop outside of the uterus. *Ectopic* means out of place, and Figure 14.17 illustrates three of these potential locations.

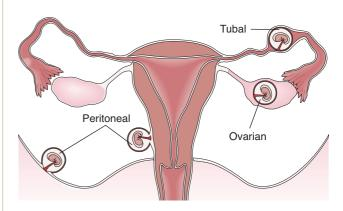

FIGURE 14.17 Potential sites of an ectopic pregnancy.

- Preeclampsia (pree-ee-KLAMP-see-ah), also known as pregnancy-induced hypertension or toxemia, is a complication of pregnancy characterized by hypertension (high blood pressure), edema (swelling), and proteinuria (an abnormally high level of protein in the urine).
- Eclampsia (eh-KLAMP-see-ah), which is a more serious form of preeclampsia, is characterized by convulsions and sometimes coma. Treatment for this condition is delivery of the fetus.

#### The Rh Factor

When the mother's blood is Rh-negative (Rh–), and the father's is Rh-positive (Rh+), the baby can inherit the Rh+ factor from the father. The Rh factor is discussed further in Chapter 5.

- During labor or a miscarriage of a first pregnancy, some of the baby's Rh+ blood can enter the mother's Rh– blood circulation. This can cause the mother's body to develop Rh+ antibodies, and these antibodies can cause problems during subsequent pregnancies.
- Blood tests of the parents can identify this potential problem. If it exists, the mother is vaccinated with Rh immune globulin to prevent the development of these antibodies.

#### Childbirth

- Abruptio placentae (ab-RUP-shee-oh plah-SEN-tee) is an abnormal disorder in which the placenta separates from the uterine wall before the birth of the fetus.
- Breech presentation is one in which the buttocks or feet of the fetus are positioned to enter the birth canal first instead of the head.
- Placenta previa (plah-SEN-tah PREE-vee-ah) is the abnormal implantation of the placenta in the lower portion of the uterus. *Previa* means appearing before or in front of. Symptoms include painless, suddenonset bleeding during the third trimester.
- A **premature infant**, also known as a *preemie*, is a fetus born before the 37th week of gestation.
- A **stillbirth** is the birth of a fetus that died before, or during, the delivery.

## Diagnostic Procedures Related to Pregnancy and Childbirth

• A **pregnancy test** is performed to detect an unusually high level of the human chorionic gonadotropin

hormone in either a blood or urine specimen, which is usually an indication of pregnancy. A "home pregnancy test" uses a urine specimen. A pregnancy test based on a blood specimen usually provides more reliable results.

- Fetal ultrasound is discussed in Chapter 15.
- First trimester screening, also known as *combined screening*, is performed between 11 and 13 weeks of pregnancy and involves an ultrasound and a finger-stick blood test. The combined results of these two measurements, plus the mother's age, detect most of the fetuses at risk for Down syndrome. Diagnostic tests, such as amniocentesis or chorionic villus sampling, are recommended for those at increased risk for this condition.
- Chorionic villus sampling (kor-ee-ON-ick VIL-us) is the examination of cells retrieved from the chorionic villi, which are minute, vascular projections on the chorion. This test is performed between the 8th and 10th weeks of pregnancy to search for genetic abnormalities in the developing fetus.
- Amniocentesis (am-nee-oh-sen-TEE-sis) is a surgical puncture with a needle to obtain a specimen of amniotic fluid (amnio means amnion and fetal membrane, and -centesis means a surgical puncture to remove fluid). This specimen, which is obtained after the 14th week of pregnancy, is used to evaluate fetal health and to diagnose certain congenital disorders.
- Pelvimetry (pel-VIM-eh-tree) is a radiographic study to measure the dimensions of the pelvis to evaluate its capacity to allow passage of the fetus through the birth canal (pelvi means pelvis, and -metry means to measure).

## Treatment Procedures Related to Pregnancy and Childbirth

- A cesarean section (seh-ZEHR-ee-un SECK-shun), also known as a *C-section*, is the delivery of the child through an incision in the maternal abdominal and uterine walls. This is usually performed when a vaginal birth would be unsafe for either the mother or baby.
- *VBAC* is the acronym used to describe Vaginal Birth After a Cesarean.
- An episiotomy (eh-piz-ee-OT-oh-mee) is a surgical incision made through the perineum to enlarge the vaginal orifice to prevent tearing of the tissues as the infant moves out of the birth canal (episi means vulva, and -otomy means a surgical incision).

An episiorrhaphy (eh-piz-ee-OR-ah-fee) is the surgical suturing to repair an episiotomy (episi/o means vulva, and -rrhaphy means surgical suturing).

#### **ASSISTED REPRODUCTION**

**Infertility** is the inability of a couple to achieve pregnancy after 1 year of regular, unprotected intercourse, or the inability of a woman to carry a pregnancy to a live birth.

An infertile couple may seek the help of an infertility specialist, also known as a *fertility specialist*, who diagnoses and treats problems associated with conception and maintaining pregnancy.  Table 14.2 summarizes the abbreviations and terms commonly associated with assisted reproduction.

## ABBREVIATIONS RELATED TO THE REPRODUCTIVE SYSTEMS

Table 14.3 presents an overview of the abbreviations related to the terms introduced in this chapter. Note: To avoid errors or confusion, always be cautious when using abbreviations.

#### **TABLE 14.2**

ABBREVIATIONS AND TERMS RELATED TO ASSISTED FERTILIZATION

AMA	<b>Advanced maternal age</b> is the term is applied to women in their late thirties to late forties. As the woman ages, the possibility of her becoming pregnant frequently decreases.
AI	<b>Artificial insemination</b> is a technique in which sperm from a woman's partner, or from a donor, are introduced into the vagina or uterus during the ovulatory phase of her menstrual cycle.
ART	The term <b>assisted reproductive technology</b> describes techniques used to aid an infertile couple in achieving a viable pregnancy.
IVF	<b>In vitro fertilization</b> is a procedure in which mature ova are removed from the mother to be fertilized. The resulting embryos are transferred into the uterus with the hope that they will implant and continue to develop as in a normal pregnancy. <i>In vitro</i> means in an artificial environment such as a test tube.

#### **TABLE 14.3**

ABBREVIATIONS RELATED TO THE REPRODUCTIVE SYSTEMS

amniocentesis = AMN	AMN = amniocentesis
bacterial vaginosis = BV	<b>BV</b> = bacterial vaginosis
chorionic villus sampling = CVS	<b>CVS</b> = chorionic villus sampling
circumcision = CIRC, circum	<b>CIRC, circum</b> = circumcision
digital rectal examination = DRE	<b>DRE</b> = digital rectal examination
erectile dysfunction = ED	<b>ED</b> = erectile dysfunction
hormone replacement therapy = HRT	<b>HRT</b> = hormone replacement therapy
human papilloma virus = HPV	<b>HPV</b> = human papilloma virus
hysterosalpingography = HSG	<b>HSG</b> = hysterosalpingography
hysteroscopy = HYS	<b>HYS</b> = hysteroscopy
intrauterine device = IUD	<b>IUD</b> = intrauterine device
labor and delivery = L & D	<b>L &amp; D</b> = labor and delivery
pelvic inflammatory disease = PID	<b>PID</b> = pelvic inflammatory disease
trichomoniasis = Trich	<b>Trich</b> = trichomoniasis

### LEARNING EXERCISES

#### MATCHING WORD PARTS 1

Write the correct answer in the middle column.

	Definition	Correct Answer	Possible Answers
14.1.	cervix		men/o
14.2.	female		gynec/o
14.3.	menstruation		-gravida
14.4.	pregnant		colp/o
14.5.	vagina		cervic/o

#### MATCHING WORD PARTS 2

Write the correct answer in the middle column.

	Definition	Correct Answer	Possible Answers
14.6.	egg		vagin/o
14.7.	ovary		test/i, test/o
14.8.	testicle		ov/o
14.9.	uterus		ovari/o
14.10.	vagina		hyster/o

#### MATCHING WORD PARTS 3

Write the correct answer in the middle column.

Definition	Correct Answer	Possible Answers
14.11. breast		salping/o
14.12. none		-pexy
14.13. surgical fixation		-para

CHAPTER

14

14.14.	to bring forth		r	ulli-
14.15.	tube		r	nast/o
	litions			
Select	the correct answer and write	it on the line provided.		
14.16.	The term that describes the i	nner layer of the uterus is		
	corpus	endometrium	myometrium	perimetrium
14.17.	The term describing the sing	le cells formed immediately a	fter conception is known	as
	a/an	·		
	embryo	fetus	gamete	zygote
14.18.	The mucus that lubricates the	vagina is produced by the		
	Bartholin's glands	bulbourethral glands	Cowper's glands	hymen glands
14.19.	The finger-like structures of	the fallopian tube that catch the	ne ovum are the	·
	fimbriae	fundus	infundibulum	oviducts
14.20.	The term	is used to designate	the transition phase betwe	en regular menstrual periods
	and no periods at all.			
	menarche	menopause	perimenopause	puberty
14.21.	The medical term for the cor	ndition also known as vaginal	thrush or a yeast infection	1
	is		_ ·	
	colporrhea	leukorrhea	pruritus vulvae	vaginal candidiasis
14.22.	Sperm are formed within the			of each testicle.
	ejaculatory ducts	epididymis	seminiferous tubules	urethra
14.23.	During puberty, the term	des	cribes the beginning of th	e menstrual function.
	menarche	menopause	menses	menstruation

14.24. In the female, the region between the vaginal orifice and the anus is known as the

	clitoris	mons pubis	perineum	vulva	
14.25.	.25. The release of a mature egg by the ovary is known as				
	coitus	fertilization	menstruation	ovulation	
ΜΑΤΟ	HING STRUCTURES				

Write the correct answer in the middle column.

	Definition	Correct Answer	Possible Answers
14.26.	carry milk from the mammary glands		vulva
14.27.	encloses the testicles		scrotum
14.28.	external female genitalia		lactiferous ducts
14.29.	protects the tip of the penis		foreskin
14.30.	sensitive tissue near the vaginal opening		clitoris

#### WHICH WORD?

Select	the correct answer and write	it on the line provided.		
14.31.	The term used to describe a woman during her first pregnancy is a			
	primigravida	primipara		
14.32.	The fluid secreted by the bre	easts during the first days after giving birth is		
	colostrum	meconium		
14.33.	The term	describes an inflammation of the cervix that is usually caused		

by an infection.

cervicitis

14.34. From implantation through the 8th week of pregnancy, the developing child is known as

vulvitis

a/an _	

embryo fetus

14.35. A \_\_\_\_\_\_\_ is a woman who has never borne a viable child.

nulligravida nullipara

#### SPELLING COUNTS

Find the misspelled word in each sentence. Then write that word, spelled correctly, on the line provided.

- 14.36. The prostrate gland secretes a thick fluid that aids the motility of the sperm.
- 14.37. The normal periodic discharge from the uterus is known as menstration.
- 14.38. The third stage of labor and delivery is the expulsion of the plasenta is delivered as the afterbirth. \_\_\_\_\_
- 14.39. The term hemaspermia is the presence of blood in the seminal fluid.
- 14.40. The surgical removal of the foreskin of the penis is known as cercumsion.

#### ABBREVIATION IDENTIFICATION

In the space provided, write the words that each abbreviation stands for.

14.41.	AMA	
14.42.	PID	
14.43.	PMDD	
14.44.	Trich	
14.45.	VD	

#### TERM SELECTION

Select the correct answer and write it on the line provided.

14.46.	An accumulation of pus in the fallopian tube is known as			
	oophoritis	pelvic inflammatory disease	pyosalpinx	salpingitis
14.47.	47. A is a knot of varicose veins in one side of the scrotum.			
	hydrocele	phimosis	priapism	varicocele

14.48	48. The direct visual examination of the tissues	of the cervix an	d vagina using a bi	nocular magnifier is known
	as			
	colposcopy endovaginal ultrasou	ind	hysteroscopy	laparoscopy
14.49.	49. The term used to describe infrequent or very	/ light menstru	ation in a woman v	vith previously normal periods
	is			
	amenorrhea hypomenorrhea		oligomenorrhea	polymenorrhea
14.50.	50. The examination of cells retrieved from the $\epsilon$	dge of the plac	enta between the 8	th and 10th weeks of pregnancy is
	known as			·
	amniocentesis chorionic villus sam	pling	fetal monitoring	pelvimetry
Sent	NTENCE COMPLETION			
Write	ite the correct term on the line provided.			
14.51.	51. The dark area surrounding the nipple is kno	wn as the		
14.52.	52. A fluid-filled sac in the scrotum along the sp	ermatic cord le	eading from the test	ticles is known as
	a/an			
14.53.	53. The serious complication of pregnancy that	s characterized	l by convulsions an	d sometimes coma is known
	as The treatm	ent for this cor	ndition is delivery o	f the fetus.
14.54.	54. Surgical suturing of a tear in the vagina is kr	nown as		
14.55.	55. The		is the tube that c	arries blood, oxygen, and nutrients
	from the placenta to the developing child.			
Wor	ORD SURGERY			
Divid	vide each term into its component word parts. W	rite these word	parts, in sequence	, on the lines provided. When
neces	cessary use a slash (/) to indicate a combining vo	wel. (You may	not need all of the	lines provided.)
14.56	56. Endocervicitis is an inflammation of the m	ucous membr	ane lining of the c	ervix.

14.57. **Menometrorrhagia** is excessive uterine bleeding at both the usual time of menstrual periods and at other irregular intervals.

#### 434 CHAPTER 14

14.58. Hysterosalpingography is a specialized radiographic examination of the uterus and fallopian tubes.

14.59. Anorchism is the absence of one or both testicles. This condition can be congenital or acquired.

14.60. Azoospermia is the absence of sperm in the semen.

#### TRUE/FALSE

If the statement is true, write **True** on the line. If the statement is false, write **False** on the line.

- 14.61. \_\_\_\_\_ Peyronie's disease causes a sexual dysfunction in which the penis is bent or curved during erection.
- 14.62. \_\_\_\_\_ Braxton Hicks contractions are the first true labor pains.
- 14.63. \_\_\_\_\_ An Apgar score is an evaluation of a newborn infant's physical status at 1 and 5 minutes

after birth.

- 14.64. \_\_\_\_\_ Breast augmentation is mammoplasty that is performed to reduce breast size.
- 14.65. \_\_\_\_\_ An ectopic pregnancy is a potentially dangerous condition in which a fertilized egg is implanted and begins to develop outside of the uterus.

#### **CLINICAL CONDITIONS**

Write the correct answer on the line provided.

- 14.66. Baby Ortega was born with cryptorchidism. When this testicle had not descended by the time he was 9 months old, a/an \_\_\_\_\_\_ was performed to move an undescended testicle into its normal position in the scrotum.
- 14.67. When she went into labor with her first child, Mrs. Hoshi's baby was in a breech presentation. Because of risks associated with this, her obstetrician delivered the baby surgically by performing a/an \_\_\_\_\_\_\_.
- 14.68. Dawn Grossman was diagnosed as having uterine fibroids that required surgical removal. Her gynecologist scheduled Dawn for a/an \_\_\_\_\_\_\_.

- 14.69. Rita Chen, who is 25 years old and knows that she is not pregnant, is concerned because she has not had a menstrual period for 3 months. Her doctor described this condition as \_\_\_\_\_\_\_.
- 14.70. Enrico's physician removed a portion of each vas deferens. The medical term for this sterilization procedure is a/an \_\_\_\_\_\_.
- 14.71. Tiffany developed a thin, frothy, yellow-green, foul-smelling vaginal discharge. She was diagnosed as having the venereal disease known as \_\_\_\_\_\_\_, which is caused by the protozoan parasite *Trichomonas vaginalis*.
- 14.72. Mr. Wolford, who is age 65, has been reading a lot about male menopause. His physician told him that the medical term for this condition is \_\_\_\_\_\_\_.
- 14.73. Just before the delivery of her baby, Barbara Klein's obstetrician performed a/an \_\_\_\_\_\_ to prevent tearing of the tissues as the child moved through the birth canal.
- 14.74. Jane Marsall's pregnancy was complicated by the abnormal implantation of the placenta in the lower portion of the uterus. The medical term for this condition is \_\_\_\_\_\_\_.
- 14.75. Immediately after birth, the Reicher baby was described as being a newborn or a/an \_\_\_\_\_

#### WHICH IS THE CORRECT MEDICAL TERM?

as \_\_\_

Select the correct answer and write it on the line provided.

14.76. The post-partum vaginal discharge during the first several week after childbirth is known

	colostrum	involution	lochia	meconium
14.77.	Abdominal pain caused by u	terine cramps during a menst	rual period is known as	
	dysmenorrhea	hypermenorrhea	menometrorrhagia	polymenorrhea
14.78.	78. The term that describes an inflammation of the glans penis is			
	anorchism	balanitis	epididymitis	testitis
14.79.	An inflammation of the lining	of the vagina is known as		
	The most common causes of	this condition are bacterial va	aginosis, trichomoniasis, and v	vaginal candidiasis.
	cervical dysplasia	cervicitis	colporrhexis	vaginitis

14.80. The term that describes a profuse white mucus discharge from the uterus and vagina

is \_\_\_\_\_\_. This type of discharge can be due to an infection, malignancy, or hormonal changes. endocervicitis leukorrhea pruritus vulvae vaginitis

#### CHALLENGE WORD BUILDING

endo-

These terms are *not* found in this chapter; however, they are made up of the following familiar word parts. If you need help in creating the term, refer to your medical dictionary.

hyster/o	-cele
mast/o	-dynia
metr/i	-itis
oophor/o	-pexy
orchid/o	-plasty
vagin/o	-rrhaphy
vulv/o	-rrhexis

14.81.	The term meaning a hernia protruding into the vagina is
14.82.	The term meaning the surgical repair of one or both testicles is
14.83.	The term meaning an inflammation of the endometrium is
14.84.	The term meaning the surgical repair of an ovary is a/an
14.85.	The term meaning pain in the vagina is
11.86.	The term meaning surgical suturing of the uterus is
14.87.	The term meaning a hernia of the uterus, particularly during pregnancy, is a/an
14.88.	The term meaning the surgical fixation of a displaced ovary is
14.89.	The term meaning the rupture of the uterus, particularly during pregnancy, is
14.90.	The term meaning an inflammation of the vulva and the vagina is

#### LABELING EXERCISES

Identify the numbered items on these accompanying figures.

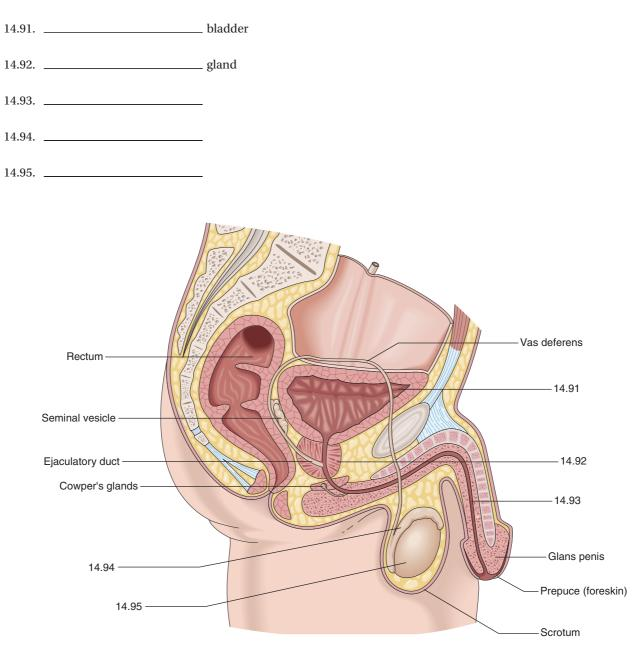

#### **438** CHAPTER 14



- 14.98. \_\_\_\_\_ bladder
- 14.99.

14.100. \_\_\_\_\_

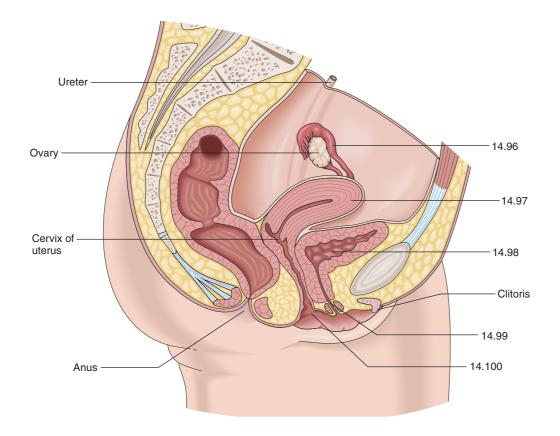

### THE HUMAN TOUCH: CRITICAL THINKING EXERCISE

The following story and questions are designed to stimulate critical thinking through class discussion or as a brief essay response. There are no right or wrong answers to these questions.

"But Sam, you promised!" Jamie Chu began.

"Please do not get so upset," her husband interrupted. "I know I agreed to a vasectomy, but Grandmother may have a point. I do not have a son. Our family name has to be considered. I just feel that we should think about this."

"But Sam, we already discussed it. You're scheduled for the procedure." It seemed to Jamie that they had already spent plenty of time considering the number of children they wanted and talking about various contraceptive methods. Jamie had problems taking the pill, and Sam didn't like using a condom. A tubal ligation could have been the answer, but Jamie had a fear of not waking up from the anesthesia. Besides, she had been the one to go through two pregnancies and childbirths. Sam had reluctantly agreed that it was his turn to take responsibility for family planning.

Their two daughters, 2-year-old Nanyn and her big sister Nadya, made the perfect size family, Jamie thought. She had grown up in a large family. A lot of her childhood was spent taking care of her brothers and sisters, and she rarely had her mother's undivided attention. She didn't want that for her children.

Sam's story was different. Before his parents immigrated to America, they had had four daughters. His father was so proud when Sam was born, a son to carry on the family tradition.

It had taken quite a long time to convince Sam that a family of only daughters could be considered complete. And now Grandmother was questioning that decision.

#### **Suggested Discussion Topics**

- 1. In a sexual relationship, which partner is responsible for birth control and why?
- **2.** If a couple cannot agree about family size or birth control methods, what options are available to them?
- **3.** Discuss how cultural differences and religious beliefs influence choices like family size and birth control.
- **4.** Some cultures value male children over female children. Discuss why you think this is so and how the changing cultural role of women may affect these values.

# **DIAGNOSTIC PROCEDURES** AND PHARMACOLOGY

#### Everview of Diagnostic Procedures and Pharmacology

## **MAJOR HEADINGS** INCLUDING **Basic Diagnostic Procedures** Vital signs **Examination Positions Laboratory Tests** Urinalysis Endoscopy Centesis **Imaging Techniques Nuclear Medicine** Pharmacology

Auscultation Palpation and percussion Basic examination instruments

**Recumbent** positions Sims' position Knee-chest position Lithotomy position

Blood tests

Endoscopes

Diagnostic procedures involving the removal of body fluids

Radiography Computed tomography Magnetic resonance imaging Fluoroscopy Ultrasonography

Nuclear medicine

Prescription and over-the-counter drugs Generic and brand-name drugs Terminology related to pharmacology Medications for pain management Methods of drug administration

#### VOCABULARY RELATED TO DIAGNOSTIC PROCEDURES AND PHARMACOLOGY

This list contains essential word parts and medical terms for this chapter. These terms are pronounced on the student StudyWARE<sup>™</sup> CD-ROM and Audio CDs that are available for use with this text. These and the other important **primary terms** are shown in boldface throughout the chapter. *Secondary terms*, which appear in *orange* italics, clarify the meaning of primary terms.

#### Word Parts

- albumin/o
- calc/i
- -centesis
- creatin/o
- glycos/o
- -graphy
- hemat/o
- lapar/o
- -otomy
- **phleb**/o
- radi/o
- -scope
- -scopy
- □ son/o □ -uria

#### **Medical Terms**

- acetaminophen (ah-seet-ah-MIN-oh-fen)
- albuminuria (al-byou-mih-NEW-ree-ah)
- analgesic (an-al-JEE-zick)
- antipyretic (an-tih-pye-RET-ick)
- **arthrocentesis** (ar-throh-sen-TEE-sis)
- auscultation (aws-kul-TAY-shun)
- **bacteriuria** (back-tee-ree-YOU-ree-ah)
- □ bruit (BREW-ee)
- **calciuria** (kal-sih-YOU-ree-ah)
- **compliance**
- **computed tomography** (toh-**MOG**-rah-fee)
- □ contraindication
- **creatinuria** (kree-**at**-ih-**NEW**-ree-ah)
- chocardiography (eck-oh-kar-dee-OG-rah-fee)
- **endoscope** (EN-doh-skope)
- ☐ fluoroscopy (floo-or-OS-koh-pee)
- 🗌 glycosuria (glye-koh-SOO-ree-ah)
- hematocrit (hee-MAT-oh-krit)

- hematuria (hee-mah-TOO-ree-ah) hyperthermia (high-per-THER-mee-ah) **hypothermia** (high-poh-THER-mee-ah) ☐ idiosyncratic reaction (id-ee-oh-sin-KRAT-ick) □ intradermal injection intramuscular injection □ intravenous injection ketonuria (kee-toh-NEW-ree-ah) □ laparoscopy (lap-ah-ROS-koh-pee) □ **lithotomy position** (lih-**THOT**-oh-mee) □ magnetic resonance imaging **ophthalmoscope** (ahf-**THAL**-moh-skope) □ **otoscope** (**OH**-toh-skope) **palliative** (PAL-ee-ay-tiv) **parenteral** (pah-**REN**-ter-al) percussion (per-KUSH-un) perfusion (per-FYOU-zuhn) pericardiocentesis (pehr-ih-kar-dee-oh-sen-**TEE**-sis) **phlebotomist** (fleh-**BOT**-oh-mist) **phlebotomy** (fleh-**BOT**-oh-mee) □ placebo (plah-SEE-boh) positron emission tomography  $\square$ **potentiation** (poh-ten-shee-AY-shun) prone position **proteinuria** (proh-tee-in-YOU-ree-ah) pyuria (pye-YOU-ree-ah) **radiolucent** (ray-dee-oh-LOO-sent) **radiopaque** (ray-dee-oh-PAYK) □ rale (RAHL) recumbent (ree-KUM-bent) rhonchus (RONG-kus) Sims' position single photon emission computed tomography  $\square$ speculum (SPECK-you-lum) **sphygmomanometer** (sfig-moh-mah-NOM-eh-ter) stethoscope (STETH-oh-skope) stridor (STRYE-dor) subcutaneous injection ☐ transdermal transesophageal echocardiography (trans-eh-sofah-JEE-al eck-oh-kar-dee-OG-rah-fee) **ultrasonography** (ul-trah-son-**OG**-rah-fee)
- **urinalysis** (you-rih-NAL-ih-sis)

#### 

On completion of this chapter, you should be able to:

- 1. Describe the vital signs recorded for most patients.
- 2. Recognize, define, spell, and pronounce the terms associated with basic examination procedures.
- 3. Identify and describe the basic examination positions.
- 4. Recognize, define, spell, and pronounce terms associated with frequently performed blood and urinalysis laboratory tests.
- 5. Recognize, define, spell, and pronounce terms associated with radiography and other imaging techniques.
- 6. Differentiate between projection and position, and describe basic radiographic projections.
- 7. Recognize, define, spell, and pronounce the pharmacology terms introduced in this chapter.

#### **BASIC EXAMINATION PROCEDURES**

Basic examination procedures are performed during the assessment of the patient's condition. As used in medicine, the term **assessment** means the evaluation or appraisal of a condition. This information is used in reaching a diagnosis and in formulating a patient care plan.

#### **Vital Signs**

**Vital signs** are the four key indications that the body systems are functioning. These signs, which are recorded for most patient visits, include temperature, pulse, respiration, and blood pressure.

#### Temperature

An average normal **temperature** is 98.6°F (Fahrenheit) or 37.0°C (Celsius) (Figure 15.1).

- Temperature readings are named for the location in which they are taken: *oral* (in the mouth), *aural* (in the ear), *axillary* (under the arm), and *rectal* (in the rectum). Caution: *oral* and *aural* sound alike; however, they require different equipment and are taken in different locations.
- Temperature readings vary slightly depending upon the location where they are taken (Figure 15.2).
- Hypothermia (high-poh-THER-mee-ah) is an abnormally low body temperature (hypo- means deficient, therm means heat, and -ia means pertaining to).
- Hyperthermia (high-per-THER-mee-ah) is an extremely high fever (hyper- means excessive, therm means heat, and -ia means pertaining to).

#### Pulse

The **pulse** is the rhythmic pressure against the walls of an artery caused by the contraction of the heart. The pulse rate reflects the number of times the heart beats each minute and is recorded as *bpm* (beats per minute). As shown in Figure 15.3, the pulse can be measured at different points on the body.

Normal resting pulse rates differ by age group. In adults, a normal resting pulse is from 50 to 80 bpm. Generally pulse rates are higher in younger people and for a newborn the pulse rate ranges from 100 to 160 bpm.

#### Respiration

Respiration, also known as the **respiratory rate** (RR), is the number of complete respirations per minute. One

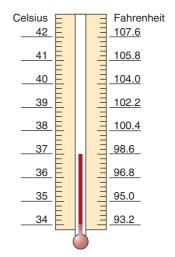

**FIGURE 15.1** The average normal body temperature is 37.0°C (Celsius) or 98.6°F (Fahrenheit).

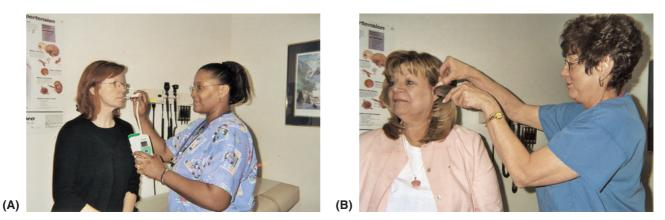

FIGURE 15.2 (A) An oral temperature reading is taken in the mouth. (B) An aural temperature reading is taken in the ear.

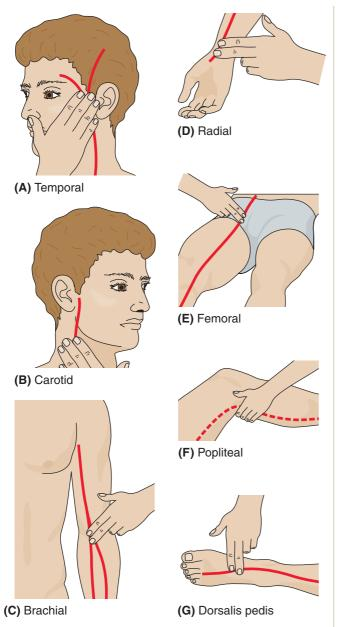

FIGURE 15.3 Pulse points of the body.

inhalation and one exhalation are counted as a single respiration (see Chapter 7). The normal respiratory rate for adults ranges from 12 to 20 respirations per minute.

#### **Blood Pressure**

**Blood pressure** is the force of the blood against the walls of the arteries. This force is measured using a **sphygmomanometer** (**sfig**-moh-mah-**NOM**-eh-ter). When using manual style, as shown in Figure 15.4, a stethoscope is required to listen to the blood sounds. A digital sphygmomanometer is automated and does not require the use of a stethoscope.

Blood pressure is recorded as a ratio with the systolic over the diastolic reading. For example, 120/80. Systolic (the first beat heard) and diastolic (the last beat heard) are explained in Chapter 5. Memory aid: SSSS-systolic is like steam going up. DDDD-diastolic as in going down (Figure 15.5).

#### Pain

In certain settings, such as a hospital, **pain** is considered to be the fifth vital sign. Since this is a subjective symptom that cannot be measured objectively, it must be determined as reported by the patient.

- Using a *pain rating scale*, the patient is asked to describe his or her level of pain.
- Acute pain, which comes on quickly, can be severe and lasts only a relatively short time.
- Chronic pain, which can be mild or severe, persists over a long period of time.

#### Auscultation

The term **auscultation** (**aws**-kul-**TAY**-shun) means listening for sounds within the body and is usually performed

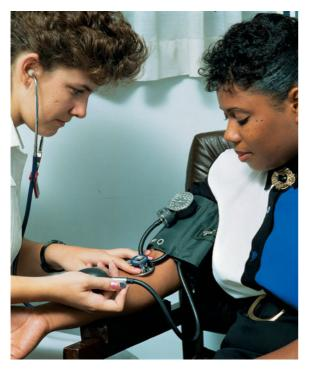

FIGURE 15.4 A manual sphygmomanometer being used with a stethoscope to measure blood pressure.

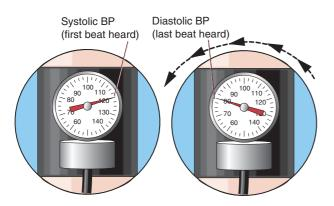

**FIGURE 15.5** Using a stethoscope, the systolic pressure is the first sound heard and the diastolic pressure is the last beat heard.

through a stethoscope (**auscult/a** means to listen, and **-tion** means the process of) (Figure 15.6).

#### **Respiratory Sounds**

Respiratory sounds heard through a stethoscope provide information about the condition of the lungs and pleura (see Chapter 7).

A rale (RAHL), also known as a *crackle*, is an abnormal rattle or crackle-like respiratory sound heard during inspiration (breathing in). Memory aid: Rale is a "rattley" sound.

- Rhonchus (RONG-kus), also known as *wheezing*, is an abnormal sound heard while listening to the chest during inspiration, expiration or both (plural, *rhonchi*). These sounds, which are low-pitched, whistle-like, or similar to snoring, are caused are partial obstruction of the airway. *Memory aid*: Rhonchus occurs in a partially blocked bronchus. Compare rhonchus with *stridor*.
- Stridor (STRYE-dor) is an abnormal high-pitched harsh sound heard during inhalation. Stridor is the result of a partial blockage of the pharynx, larynx, and trachea. Memory aid: Stridor is a harsh sound. Compare stridor with *rhonchus*.

#### **Heart Sounds**

The heartbeat heard through a stethoscope has two distinct sounds. These are known as the "lubb dupp" or "lub dub" sounds.

- The *lubb sound* is heard first. This is caused by the tricuspid and mitral valves closing between the atria and the ventricles.
- The *dupp sound*, which is shorter and higher pitched, is heard next. It is caused by the closing of the semilunar valves in the aorta and pulmonary arteries as blood is pumped out of the heart.
- A bruit (BREW-ee) is an abnormal sound heard during auscultation of an artery. These sounds are usually due to a partially blocked, narrowed, or diseased artery. These sounds are also produced by the blood flowing though a graft, fistula, or shunt.
- A **heart murmur** is an abnormal heart sound that is most commonly a sign of abnormal function of the heart valves.

#### **Abdominal Sounds**

**Abdominal sounds**, also known as *bowel sounds*, are normal noises made by the intestines. Auscultation of the abdomen is performed to evaluate these sounds and to detect abnormalities. For example, increased bowel sounds can indicate a bowel obstruction. The absence of these sounds can indicate ileus, which is the stopping of intestinal peristalsis (see Chapter 8).

#### **Palpation and Percussion**

Palpation (pal-PAY-shun) is an examination technique in which the examiner's hands are used to feel the texture, size, consistency, and location of certain body parts (Figure 15.7).

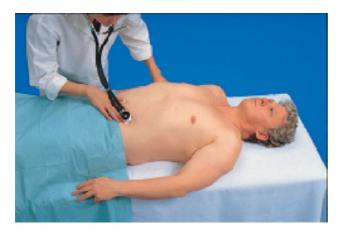

FIGURE 15.6 Auscultation is listening through a stethoscope to sounds within the body.

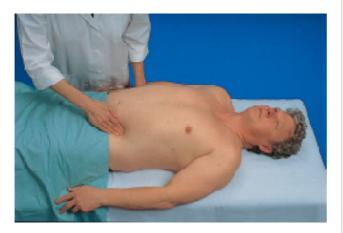

FIGURE 15.7 Palpation is an examination technique in which the examiner's hands are used to feel the texture, size, consistency, and location of certain body parts.

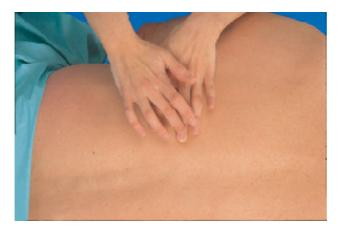

FIGURE 15.8 Percussion is a diagnostic procedure in which the examiner's hands are used to determine the density of a body area.

Percussion (per-KUSH-un) is a diagnostic procedure designed to determine the density of a body part by the sound produced by tapping the surface with the fingers. As shown in Figure 15.8, this is performed over the chest to determine the presence of normal air content in the lungs.

#### **Basic Examination Instruments**

- An ophthalmoscope (ahf-THAL-moh-skope) is an instrument used to examine the interior of the eye (ophthalm/o means eye, and -scope means instrument for visual examination) (Figure 15.9).
- An otoscope (OH-toh-skope) is an instrument used to visually examine the external ear canal and tympanic membrane (ot/o means ear, and -scope means instrument for visual examination) (Figure 15.10).
- A **speculum** (**SPECK**-you-lum) is an instrument used to enlarge the opening of any canal or cavity to facilitate inspection of its interior (Figure 15.11).
- A **stethoscope** (**STETH**-oh-skope) is an instrument used to listen to sounds within the body (see Figures 15.4 and 15.6).

#### **BASIC EXAMINATION POSITIONS**

Specific positions are used to examine different areas of the body.

#### **Recumbent Positions**

The term **recumbent** (ree-**KUM**-bent) describes any position in which the patient is lying down. This can be on the back, front, or side. In radiography the term *decubitus* is used to describe the patient lying in a recumbent position.

#### **Prone Position**

In a **prone position**, the patient is lying on the belly with the *face down*. The arms may be placed under the head for comfort (Figure 15.12). This position is used for the examination and treatment of the back and buttocks.

#### Horizontal Recumbent Position

In the **horizontal recumbent position**, also known as the *supine position*, the patient is lying on the back with the *face up* (Figure 15.13). This position is used for examination and treatment of the anterior surface of the body and for x-rays.

#### **Dorsal Recumbent Position**

In the **dorsal recumbent position**, the patient is lying on the back with the knees bent (Figure 15.14). This position

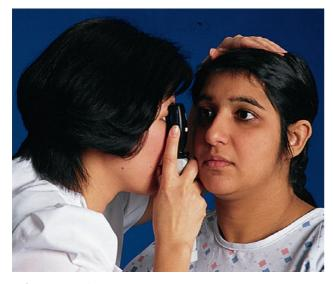

**FIGURE 15.9** An ophthalmoscope is used to examine the interior of the eye.

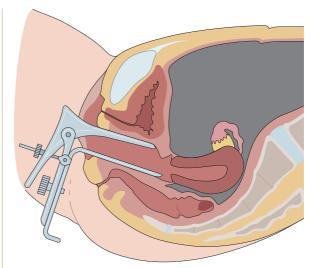

**FIGURE 15.11** A speculum is used to enlarge the opening of the vagina during the examination of the cervix and vagina.



FIGURE 15.10 An otoscope is used to examine the external ear canal and the tympanic membrane.

is used for the examination and treatment of the abdominal area and for vaginal or rectal examinations.

#### **Sims' Position**

In the **Sims' position**, the patient is lying on the left side with the right knee and thigh drawn up with the left arm placed along the back (Figure 15.15). This position is used in the examination and treatment of the rectal area. The name of this position is also spelled as *Sims position*.

#### **Knee-Chest Position**

In the **knee-chest position**, the patient is lying face down with the hips bent so that the knees and chest rest on the

table (Figure 15.16). This position is used for rectal examinations.

#### **Lithotomy Position**

In the **lithotomy position** (lih-**THOT**-oh-mee) the patient is lying on the back with the feet and legs raised and supported in stirrups (Figure 15.17). This position is used for vaginal and rectal examinations and during childbirth. The term *lithotomy* is also used to describe the removal of a stone from the urinary bladder (see Chapter 9).

#### LABORATORY TESTS

When a laboratory test is ordered **stat**, the results are needed immediately, and the tests have top priority in the laboratory. *Stat* comes from the Latin word meaning immediately.

#### **Blood Tests**

When used in regard to laboratory tests, the term **profile** means tests that are frequently performed as a group on automated multichannel laboratory testing equipment.

#### **Obtaining Specimens**

- A **phlebotomist** (fleh-**BOT**-oh-mist) is an individual trained and skilled in phlebotomy.
- Phlebotomy (fleh-BOT-oh-mee), which is also known as *venipuncture*, is the puncture of a vein for the purpose of drawing blood (phleb means vein, and -otomy means a surgical incision).

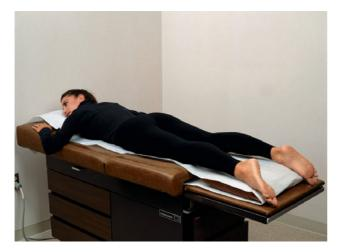

**FIGURE 15.12** In the prone position, this patient is lying flat on her belly.

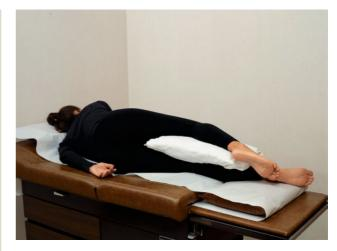

**FIGURE 15.15** In the Sims' position, this patient is lying on her left side with the right knee and thigh drawn up with the left arm placed along the back.

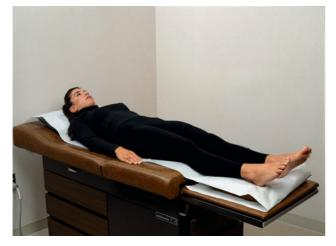

FIGURE 15.13 In the horizontal recumbent position, this patient is lying flat on her back.

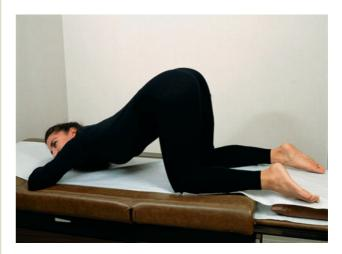

**FIGURE 15.16** In the knee-chest position, this patient is lying face down with the hips bent so that the knees and chest rest on the table.

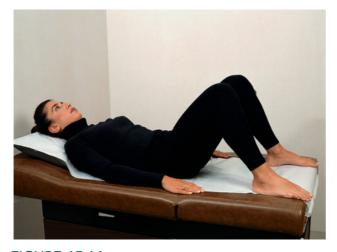

FIGURE 15.14 In the dorsal recumbent position, this patient is lying on her back with the knees drawn up.



FIGURE 15.17 In the lithotomy position, this patient is lying on her back with the feet and legs raised and supported in stirrups.

A capillary puncture is the technique used when only a small amount of blood is needed as a specimen for a blood test. Named for where it is performed, a capillary puncture is usually known as a *finger, heel*, or an *earlobe stick*.

#### **Complete Blood Cell Counts**

A **complete blood cell count** is a series of tests performed as a group to evaluate several blood conditions. Blood disorders are discussed in Chapter 5.

- **Erythrocyte sedimentation rate** (eh-**RITH**-roh-site), also known as a *sed rate*, is a test based on the speed at which the red blood cells separate from the plasma and settle to the bottom of the container. An elevated sed rate indicates the presence of inflammation in the body.
- The term hematocrit (hee-MAT-oh-krit) describes the percentage, by volume, of a blood sample occupied by red cells (hemat/o means blood, and -crit means to separate). This test is used to diagnose abnormal states of *hydration* (fluid levels in the body), *polycythemia* (excess red blood cells), and *anemia* (deficient red blood cells).
- A platelet count measures the number of platelets in a specified amount of blood and is a screening test to evaluate platelet function. It is also used to monitor changes in the blood associated with chemotherapy and radiation therapy. These changes include *thrombocytosis* (an abnormal increase in the number of platelets) and *thrombocytopenia* (an abnormal decrease in the number of platelets).
- A red blood cell count is a determination of the number of erythrocytes in the blood. A depressed count can indicate anemia or a hemorrhage lasting more than 24 hours.
- A total hemoglobin test (Hg) is usually part of a complete blood count (hem/o means blood, and -globin means protein). Elevated Hg levels indicate a higher than normal hemoglobin concentration in the plasma due to polycythemia or dehydration. Low Hg indicates lower then normal hemoglobin concentration due to anemia, recent hemorrhage, or fluid retention.
- A white blood cell count is a determination of the number of leukocytes in the blood. An elevated count can be an indication of infection or inflammation.
- A white blood cell differential test determines what percentage of the total count is composed of each of the five types of leukocyte. This test provides information

about the patient's immune system, detects certain types of leukemia, and determines the severity of infection.

#### **Additional Blood Tests**

- A basic metabolic panel is a group of eight specific blood tests that provide important information about the current status of the patient's kidneys, electrolyte balance, blood sugar, and calcium levels. Significant changes in these test results can indicate acute problems such as kidney failure, insulin shock or diabetic coma, respiratory distress, or heart rhythm changes.
- A blood urea nitrogen test measures the amount of nitrogen in the blood due to the waste product urea. This test is performed to obtain an indication of kidney function. Urea (you-REE-ah) is the major end product of protein metabolism found in urine and blood.
- Crossmatch tests are performed to determine the compatibility of donor and recipient blood before a transfusion. Agglutination is a positive reaction that indicates the donor unit is not a suitable match. *Agglutination* is the clumping together of the red blood cells.
- A C-reactive protein test (CRP) is performed to identify high levels of inflammation within the body. The information is obtained by the presence of the C-reactive protein, which is produced by the liver only during episodes of acute inflammation. Although this test does not identify the specific cause of the inflammation, an elevated level can be indicative of a heart attack or coronary artery disease.
- A lipid panel measures the amounts of total cholesterol, high-density lipoprotein (HDL), low-density lipoprotein (LDL), and triglycerides in a blood sample.
- Prothrombin time (proh-THROM-bin), also known as pro time, is a test used to diagnose conditions associated with abnormalities of clotting time and to monitor anticoagulant therapy. A longer prothrombin time can be caused by serious liver disease, bleeding disorders, blood-thinning medicines or a lack of vitamin K.
- A serum bilirubin test measures the ability of the liver ability to take up, process, and secrete bilirubin into the bile. This test is useful in determining whether a patient has liver disease or a blocked bile duct.
- A thyroid-stimulating hormone assay measures circulating blood levels of thyroid-stimulating hormone that can indicate abnormal thyroid activity (see Chapter 13).

#### **Urinalysis**

**Urinalysis** (you-rih-NAL-ih-sis) is the examination of the physical and chemical properties of urine to determine the presence of abnormal elements.

- Routine urinalysis is performed to screen for urinary and systemic disorders. This test utilizes a dipstick. This is a plastic strip impregnated with chemicals that react with substances in the urine and change color when abnormalities are present (Figure 15.18).
- Microscopic examination of the specimen is performed when more-detailed testing of the specimen is necessary, for example to identify casts. Casts are fibrous or protein materials, such as pus and fats, that are thrown off into the urine in kidney disease.

#### pH Values of Urine

The average normal **pH** range of urine is from 4.5 to 8.0. The abbreviation pH describes the degree of acidity or alkalinity of a substance.

- A pH value *below* 7 indicates acid urine and is an indication of acidosis. *Acidosis* is excessive acid in the body fluids.
- A pH value *above* 7 indicates alkaline urine and can indicate conditions such as a urinary tract infection.

#### **Specific Gravity**

The **specific gravity** of urine reflects the amount of wastes, minerals, and solids that are present.

Low specific gravity (dilute urine) is characteristic of diabetes insipidus, which is discussed in Chapter 13.

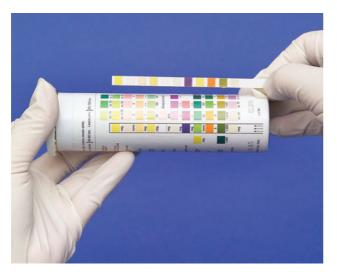

FIGURE 15.18 A dipstick is used for routine urinalysis.

 High specific gravity (concentrated urine) occurs in conditions such as dehydration, liver failure, or shock.

#### **Conditions Identified through Urinalysis**

- Acetone (ASS-eh-tohn), which has a sweet, fruity odor, is found in small quantities in normal urine and in larger amounts in the urine of a diabetic.
- Albuminuria (al-byou-mih-NEW-ree-ah) is the presence of the protein albumin in the urine and is a sign of impaired kidney function (albumin means albumin or protein, and -uria means urine). *Albumin* is a form of protein found in most body tissues.
- Bacteriuria (back-tee-ree-YOU-ree-ah) is the presence of bacteria in the urine (bacteri means bacteria, and -uria means urine).
- Calciuria (kal-sih-YOU-ree-ah) is the presence of calcium in the urine (calci means calcium, and -uria means urine). Abnormally high levels can be diagnostic for hyperparathyroidism as described in Chapter 13. Lower-than-normal levels can indicate osteomalacia, which is discussed in Chapter 3.
- Creatinuria (kree-at-ih-NEW-ree-ah) is an increased concentration of creatine in the urine (creatin means creatinine, and -uria means urine). *Creatinine* is a waste product of muscle metabolism that is normally removed by the kidneys. The presence of excess creatinine is an indication of increased muscle breakdown or a disruption of kidney function.
- A drug-screening urine test is a rapid method of identifying the presence in the body of one or more drugs of abuse such as cocaine, heroin, and marijuana. These tests are also used to detect the use of performance-enhancing drugs by athletes.
- Glycosuria (glye-koh-SOO-ree-ah), which is the presence of glucose in the urine, is most commonly caused by diabetes (glycos means glucose, and -uria means urine).
- Hematuria (hee-mah-TOO-ree-ah) is the presence of blood in the urine (hemat means blood, and -uria means urine). This condition can be caused by kidney stones, infection, damage to the kidney, or bladder cancer.
- In gross hematuria, the presence of blood can be detected without magnification because the urine is pink, brown, or bright red in color. In *microscopic hematuria*, the urine is clear; however, the blood cells can be seen under a microscope.
- Ketonuria (kee-toh-NEW-ree-ah) is the presence of ketones in the urine (keton means ketones, and -uria

means urine). *Ketones* are formed when the body breaks down fat. Their presence in urine can indicate starvation or uncontrolled diabetes.

- Proteinuria (proh-tee-in-YOU-ree-ah) is the presence of an abnormal amount of protein in the urine (protein means protein, and -uria means urine). This condition is usually a sign of kidney disease.
- Pyuria (pye-YOU-ree-ah) is the presence of pus in the urine (py means pus, and -uria means urine). When pus is present, the urine has a turbid appearance.
   *Turbid* means a cloudy or smoky appearance.
- Urine culture and sensitivity tests are laboratory tests that are used to identify the cause of a urinary tract infection and to determine which antibiotic would be the most effective treatment.

#### ENDOSCOPY

**Endoscopy** (en-**DOS**-koh-pee) is the visual examination of the interior of a body cavity (**endo**- means within, and **-scopy** means visual examination). These procedures are usually named for the organs involved. The term **endoscopic surgery** describes a surgical procedure performed through very small incisions with the use of an endoscope and specialized instruments. These procedures are named for the body parts involved, for example, arthroscopic surgery, which is discussed in Chapter 3.

#### **Endoscopes**

An **endoscope** (**EN**-doh-**skope**) is a small flexible tube with a light and a lens on the end. These fiber optic instruments are named for the body parts they are designed to examine. For example, a hysteroscope is used to examine the interior of the uterus while a laparoscope is used to examine the interior of the abdomen (Figure 15.19).

#### Laparoscopic Procedures

**Laparoscopy** (**lap**-ah-**ROS**-koh-pee) is the visual examination of the interior of the abdomen with the use of a laparoscope that is passed through a small incision in the abdominal wall (**lapar**/o means abdomen, and **-scopy** means visual examination).

Laparoscopic surgery involves the use of a laparoscope plus specialized instruments inserted into the abdomen

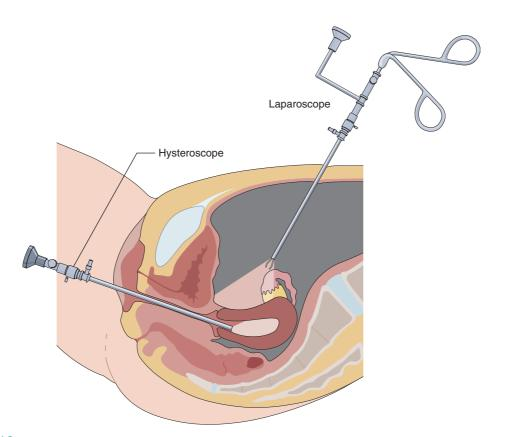

FIGURE 15.19 A laparoscope is used to examine the interior of the abdomen. A hysteroscope is used to examine the interior of the uterus.

through small incisions (see Figure 15.19). A laparoscope is used to:

- Explore and examine the interior of the abdomen.
- Take specimens to be biopsied.
- Perform surgical procedures.

#### CENTESIS

**Centesis** (sen-**TEE**-sis) is a surgical puncture to remove fluid for diagnostic purposes or to remove excess fluid. Note: Centesis is used alone as a noun or as a suffix in conjunction with the combining form describing the body part being treated.

- Abdominocentesis (ab-dom-ih-noh-sen-TEE-sis) is the surgical puncture of the abdominal cavity to remove fluid (abdomin/o means abdomen, and -centesis means a surgical puncture to remove fluid).
- *Amniocentesis*, which is a diagnostic test performed during pregnancy, is discussed in Chapter 14.
- Arthrocentesis (ar-throh-sen-TEE-sis) is a surgical puncture of the joint space to remove synovial fluid for analysis to determine the cause of pain or swelling in a joint (arthr/o means joint, and -centesis means a surgical puncture to remove fluid).
- Cardiocentesis (kar-dee-oh-sen-TEE-sis), also known as *cardiopuncture*, is the puncture of a chamber of the heart for diagnosis or therapy (cardi/o means heart, and -centesis means a surgical puncture to remove fluid).
- Pericardiocentesis (pehr-ih-kar-dee-oh-sen-TEE-sis) is the puncture of the pericardial sac for the purpose of

removing fluid (**peri**- means surrounding, **cardi**/o means heart, and **-centesis** means a surgical puncture to remove fluid). This procedure is performed to treat pericarditis (see Chapter 5).

Tympanocentesis (tim-pah-noh-sen-TEE-sis) is the surgical puncture of the tympanic membrane with a needle to remove fluid or pus from an infected the middle ear (tympan/o means eardrum, and -centesis means a surgical puncture to remove fluid).

#### IMAGING TECHNIQUES

Imaging techniques are used to visualize and examine internal body structures. The three most commonly used techniques are compared in Table 15.1. Two of these techniques are compared in Figure 15.20.

#### **Contrast Medium**

A **contrast medium** is administered by swallowing, via an enema, or intravenously to make specific body structures visible. Specialized substances are used depending upon the imaging systems and the body parts to be enhanced. These media are either radiopaque or radiolucent.

- Radiopaque (ray-dee-oh-PAYK) means that the substance *does not allow* x-rays to pass through and appears white or light gray on the resulting film. Radiopaque is the opposite of *radiolucent*.
- Radiolucent (ray-dee-oh-LOO-sent) means that the substance, such as air or nitrogen gas, *does allow* x-rays to pass through and appears black or dark gray on the resulting film. Radiolucent is the opposite of *radiopaque*.

#### **TABLE 15.1**

IMAGING SYSTEMS COMPARED

Method	How It Works
Radiography (x-ray)	Uses x-radiation (x-rays) passing through the patient to expose a film or create a digital image that shows the body in profile. In the resulting film, hard tissues are light, soft tissues are shades of gray, and air is black.
Computed tomography (CT)	Uses x-radiation (x-rays) with computer assistance to produce multiple cross-sectional views of the body. Hard tissues are light, and soft tissues appear as shades of gray.
Magnetic resonance imaging (MRI)	Uses a combination of radio waves and a strong magnetic field to produce images. Hard tissues are dark, and soft tissues appear as shades of gray.

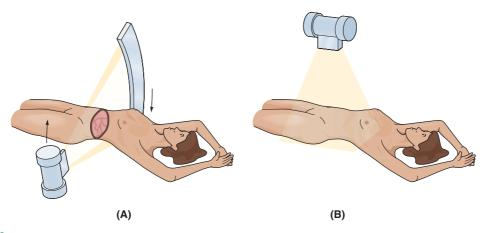

FIGURE 15.20 (A) Computed tomography provides cross-sectional images. (B) Conventional radiographs are able to capture images in only one plane and can superimpose

An intravenous contrast medium is injected into a vein to make the flow of blood through blood vessels and organs visible. This technique, which is usually named for the vessels or organs involved, is illustrated in Figure 5.22.

#### **Barium**

**Barium** (Ba) is a radiopaque contrast medium used primarily to visualize the gastrointestinal tract (Figure 15.21). It is administered orally as a *barium swallow* for an upper GI study. It is administered rectally as a *barium enema* for a lower GI study. Radiography and fluoroscopy are used to trace the flow of the barium.

#### Radiology

In conventional **radiology**, also known as *x-rays*, an image of hard-tissue internal structures is created by the exposure of sensitized film to x-radiation (**radi/o** means radiation, and **-graphy** means the process of producing a picture or record). The resulting film is known as a *radiograph* or *radiogram*; however, it is commonly referred to as an *x-ray*.

- X-radiation, which is also referred to as *ionizing radiation*, is beneficial in producing diagnostic images and in treating cancer; however, excess exposure to this radiation is dangerous, and the effects are cumulative. Because x-radiation is invisible, has no odor, and cannot be felt, appropriate precautions must always be taken to protect the technician and the patient.
- Radiographs are made up of shades of gray. Radiopaque hard tissues, such as bone and tooth enamel, appear white or light gray on the radiograph. Radiolu-

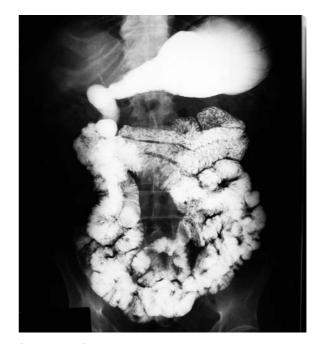

**FIGURE 15.21** A radiograph after a barium swallow. The stomach and a portion of the small intestine are visible.

cent soft tissues appear as shades of gray to black on the radiograph (Figure 15.22).

A radiologist (ray-dee-OL-oh-jist) is a physician who specializes in diagnosing and treating diseases and disorders with x-rays and other forms of radiant energy (radi means radiation, and -ologist means specialist).

#### Radiographic Positioning

The term **radiographic positioning** describes the body placement and the part of the body closest to the x-ray film. For example, in a left lateral position, the left side of the body is placed nearest the film.

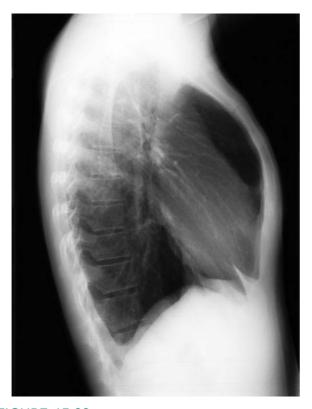

**FIGURE 15.22** A lateral chest x-ray. Bones of the spine are white, and the soft tissues are shades of gray. The surrounding air is black.

#### **Radiographic Projections**

The term **radiographic projection** describes the path that the x-ray beam follows through the body from entrance to exit.

- When the name of the projection combines two terms into a single word, the term listed first is the one that the x-ray penetrates first.
- The basic projections described in the next section can be used for most body parts (Figure 15.23). These projections can be exposed with the patient in a standing or recumbent position.

#### **Basic Radiographic Projections**

- An anteroposterior projection (AP) has the patient positioned with the back parallel to the film (anter/o means front, poster means back, and -ior means pertaining to). The x-ray beam travels from anterior (front) to posterior (back).
- A posteroanterior projection (PA) has the patient positioned facing the film and parallel to it (poster/o means back, anter means front, and -ior means pertaining to). The x-ray beam travels through the body from posterior to anterior.
- A lateral projection (LAT) has the patient positioned at right angles to the film. This view is named for the side of the body nearest the film.

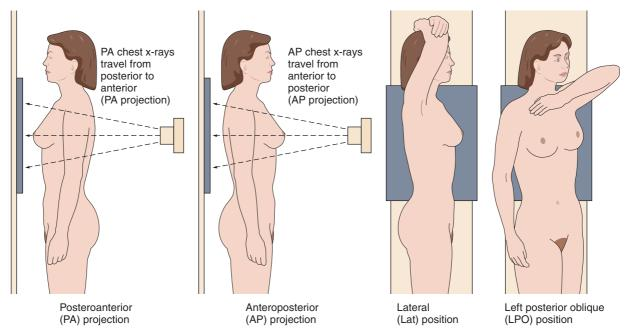

FIGURE 15.23 Radiographic projection positions: posteroanterior, anteroposterior, lateral, and left posterior oblique.

An oblique projection (OBL) has the patient positioned so the body is slanted sideways to the film. This is halfway between a parallel and a right angle position. This view is named for the side of the body nearest the film. *Oblique* means slanted sideways.

#### Dental Radiography

Specialized techniques and equipment are used in obtaining dental radiographs.

- The term extraoral radiography means that the film is placed and exposed outside of the mouth. Figure 15.24 is a panoramic radiograph, which is commonly known as a *Panorex*, which shows all of the structures in both dental arches in a single film.
- **Intraoral radiography** means that the film is placed within the mouth and exposed by a camera positioned next to the exterior of the cheek (Figure 15.25).
- Periapical radiographs show the entire tooth and some surrounding tissue (peri- means surrounding, apic means apex, and -al means pertaining to). These films are used to detect abnormalities, such as an abscess at the tip of the root (see Figure 15.25A).

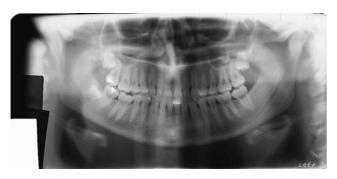

**FIGURE 15.24** A Panorex radiograph shows all of the teeth and surrounding structures of the upper and lower dental arches on a single film.

Bite-wing radiographs show the crowns of teeth in both arches on one side of the mouth. These films are used primarily to detect dental decay (cavities) between the teeth (see Figure 15.25B).

#### **Computed Tomography**

**Computed tomography** (toh-**MOG**-rah-fee) uses a thin, fan-shaped x-ray beam that rotates around the patient to produce multiple cross-sectional views of the body (**tom/o** means to cut, section, or slice, and **-graphy** means the process of recording a picture or record) (Figure 15.26).

- Information gathered by radiation detectors is downloaded to a computer, analyzed, and converted into gray-scale images corresponding to anatomic slices of the body (Figure 15.27). These images are viewed on a monitor, stored as digital files, or printed as films.
- Computed tomography is more effective than MRI at imaging compact bone and is frequently preferred for patients with head injuries or strokes.
- *Tomotherapy* is the combination of tomography with radiation therapy to precisely target the tumor being treated, avoiding healthy tissue.

#### **Magnetic Resonance Imaging**

**Magnetic resonance imaging**, also known as *MRI*, uses a combination of radio waves and a strong magnetic field to create signals that are sent to a computer and converted into images of any plane through the body.

- These images can be produced in coronal, sagittal, or oblique planes and are created without the use of ionizing radiation (x-rays).
- These images have excellent low-contrast resolution, which is useful for differentiating soft tissue densities such as the tissues of the heart, blood vessels, brain, spinal cord, joints, muscles, and internal organs (Figure 15.28).

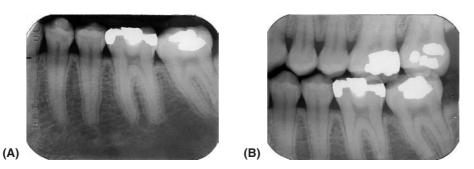

FIGURE 15.25 Intraoral dental radiographs. (A) A periapical film shows the entire length of a tooth and some of the tissues surrounding the root. (B) A bite-wing film shows the crowns of the upper and lower teeth in one area of both jaws. The white areas on these teeth are amalgam (silver) fillings.

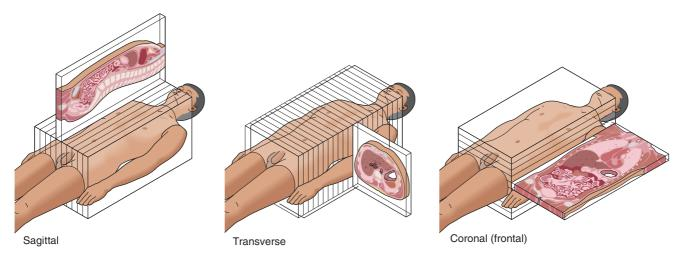

FIGURE 15.26 Computed tomography provides cross-sectional views of different body planes.

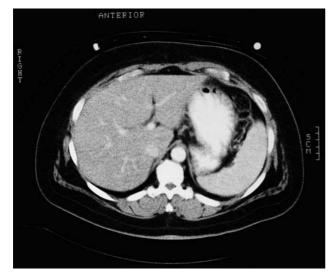

**FIGURE 15.27** An abdominal CT scan in which the liver is predominant in the upper left and the stomach is visible in the upper right.

- Because of the use of powerful magnets, the presence of metal implants such as a knee replacement, an artificial pacemaker, or metal stents can be contraindications for using an MRI on a patient.
- Closed architecture MRI, which is the most commonly used type of equipment, produces the most accurate images; however, patients can be uncomfortable because of the noise generated by the machine and the feeling of being closed in. As an alternative open architecture MRI is designed to be less confining and is more comfortable for some patients.
- Magnetic resonance angiography (MRA), also known as magnetic resonance angio, combines MRI with the use of a contrast medium to locate problems within blood

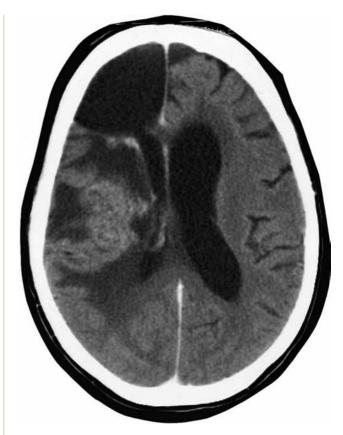

FIGURE 15.28 An MRI of the brain with a tumor visible in the upper left.

vessels throughout the body. This diagnostic imaging is frequently used as an alternative to conventional angiography, which is discussed in Chapter 5.

#### Fluoroscopy

**Fluoroscopy** (**floo**-or-**OS**-koh-pee) is the visualization of body parts in motion by projecting x-ray images on a luminous

fluorescent screen (**fluor**/**o** means glowing, and **-scopy** means visual examination). *Luminous* means glowing.

- Cineradiography (sin-eh-ray-dee-OG-rah-fee) is the recording of images as they appear in motion on a fluorescent screen (cine- means relationship to movement, radi/o means radiation, and -graphy means process of recording a picture or record).
- Fluoroscopy can also be used in conjunction with conventional x-ray techniques to capture a record of parts of the examination.

#### Ultrasonography

**Ultrasonography** (ul-trah-son-**OG**-rah-fee), commonly referred to as *ultrasound* or *diagnostic ultrasound*, is imaging of deep body structures by recording the echoes of pulses of sound waves that are above the range of human hearing (ultra- means beyond, **son/o** means sound, and **-graphy** means the process of recording a picture or record).

- A sonogram (SOH-noh-gram) is the image created by ultrasonography (son/o means sound, and -gram means a picture or record). These images are created by a *sonographer* who is a technician specifically trained in this technique.
- This technique is most effective for viewing solid organs of the abdomen and soft tissues where the signal is not stopped by intervening bone or air. Common uses of ultrasound include evaluating fetal development, detecting the presence of gallstones, or confirming the presence of a mass found on a mammogram.
- Carotid ultrasonography is the use of sound waves to image the carotid artery to detect an obstruction that could cause an ischemic stroke, which is described in Chapter 10.
- Echocardiography (eck-oh-kar-dee-OG-rah-fee) is an ultrasonic diagnostic procedure used to evaluate the structures and motion of the heart (ech/o means sound, cardi/o means heart, and -graphy means the process of recording a picture or record). The resulting record is an *echocardiogram*.
- A **Doppler echocardiogram** is performed in the same way as an echocardiogram; however, this procedure measures the speed and direction of the blood flow within the heart. Shown in Figure 15.29 is a Doppler echocardiogram computer-enhanced with color.
- Fetal ultrasound is a noninvasive procedure used to image and evaluate fetal development during pregnancy (Figure 15.30). 3D/4D ultrasound is a technique

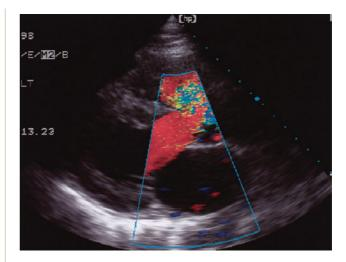

**FIGURE 15.29** A Doppler echocardiogram. The large area of red shows the flow of blood through an abnormal opening between the aorta and right atrium.

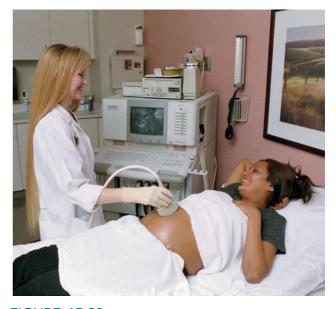

FIGURE 15.30 Fetal ultrasound is a noninvasive procedure used to image and evaluate fetal before birth.

that uses specialized equipment to create photograph-like images of the developing child.

Transesophageal echocardiography (trans-eh-sof-ah-JEE-al eck-oh-kar-dee-OG-rah-fee), also known as *TEE*, is an ultrasonic imaging technique used to evaluate heart structures. This diagnostic test is performed from inside the esophagus, and because the esophagus is so close to the heart, this technique produces clearer images than those obtained with echocardiography.

#### **Nuclear Medicine**

In **nuclear medicine** radioactive substances known as **radiopharmaceuticals** are administered for either diagnostic or treatment purposes. When used for diagnostic purposes, this is referred to as **nuclear imaging**, and these images document the structure and function of the organ or organs being examined.

- Each radiopharmaceutical contains a *radionuclide tracer*, also known as a *radioactive tracer*, which is specific to the body system being examined.
- Radiopharmaceuticals emit gamma rays that are detected by a gamma-ray camera attached to a computer. These data are used to generate an image showing the pattern of absorption that can be indicative of pathology.

#### **Nuclear Scans**

A **nuclear scan**, also known as a *scintigram*, is a diagnostic procedure that uses nuclear medicine technology to gather information about the structure and function of organs or body systems that cannot be seen on conventional x-rays.

#### **Bone Scans**

A **bone scan** is a nuclear scanning test that identifies new areas of bone growth or breakdown. The results are obtained after a radionuclide tracer is injected into the bloodstream, and the patient then waits while the material travels through the body tissues. This testing can be done to evaluate damage to the bones, detect cancer that has metastasized (spread) to the bones, and monitor conditions that can affect the bones. A bone scan can often detect a problem days to months earlier than a regular x-ray. Only pathology in the bones absorbs the radionuclide, and these are visible as dark areas on the scan shown in Figure 15.31, which shows bone cancer.

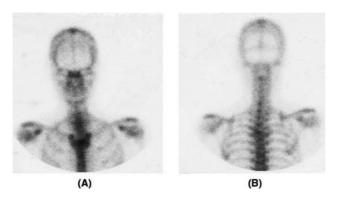

FIGURE 15.31 A bone scan of the head, shoulders, and upper spine. (A) Anterior view. (B) Posterior view.

#### **Thyroid Scans**

For a **thyroid scan**, a radiopharmaceutical containing radioactive iodine is administered. This scan makes use of the thyroid gland's ability to concentrate certain radioactive isotopes to generate images of it. A thyroid scan provides information about the size, shape, location, and relative activity of different parts of the thyroid gland.

# Single Photon Emission Computed Tomography

**Single photon emission computed tomography**, also known as *SPECT*, is a type of nuclear imaging test that produces 3D computer-reconstructed images showing perfusion through tissues and organs. **Perfusion** (per-**FYOU**-zuhn) means the flow of blood through an organ.

- SPECT scanning is used primarily to view the flow of blood through arteries and veins in the brain.
- It is also useful in diagnosing blood-deprived areas of brain following a stroke, and tumors.

#### **Positron Emission Tomography**

**Positron emission tomography**, also known as *PET imaging*, combines tomography with radionuclide tracers to produce enhanced images of selected body organs or areas.

- PET scans of the whole body are often used to detect cancer and to examine the effects of cancer therapy.
- PET scans of the heart are used to determine blood flow to the heart muscle. This procedure helps to evaluate signs of coronary artery disease or to differentiate nonfunctional heart muscle from tissue that would benefit from a procedure such as angioplasty or coronary artery bypass surgery.
- PET scans of the brain are used to evaluate patients who have memory disorders of an undetermined cause, suspected or proven brain tumors, or seizure disorders that are not responsive to medical therapy and are therefore candidates for surgery.

#### PHARMACOLOGY

**Pharmacology** is the study of the nature, uses, and effects of drugs for medical purposes (**pharmac** means drug, and **-ology** means study of).

A pharmacist is a licensed specialist who formulates and dispenses prescribed medications.

# Prescription and Over-the-Counter Drugs

- A prescription drug is a medication that can legally be dispensed only by a pharmacist with an order from a licensed professional such as a physician or dentist. Abbreviations commonly used in prescriptions and drug administration are shown in Table 15.2.
- An over-the-counter drug, also known as an OTC, is a medication that can be purchased without a prescription.

#### **Generic and Brand-Name Drugs**

- A generic drug is usually named for its chemical structure and is not protected by a brand name or trademark. For example, *diazepam* is the generic name of a drug frequently used as skeletal muscle relaxant, sedative, and antianxiety agent.
- A brand-name drug is sold under the name given the drug by the manufacturer. A brand name is always spelled with a capital letter. For example, *Valium* is a brand name for diazepam.

#### **Terminology Related to Pharmacology**

- An addiction is compulsive, uncontrollable dependence on a drug, alcohol, or other substance. It can also be a habit, or practice, which cannot be stopped without causing severe emotional, mental, or physiologic reactions.
- An adverse drug reaction (ADR), also known as a *side effect*, is an undesirable reaction that accompanies the principal response for which the drug was taken.
- **Compliance** is the patient's consistency and accuracy in following the regimen prescribed by a physician or other health care professional. As used here, *regimen* means directions or rules.
- A **contraindication** is a factor in the patient's condition that makes the use of a medication or specific treatment dangerous or ill advised.
- A drug interaction is the result of drugs reacting with each other, often in ways that are unexpected or potentially harmful. Such interactions can also occur when medications are taken along with herbal remedies.
- An idiosyncratic reaction (id-ee-oh-sin-KRAT-ick) is an unexpected reaction to a drug that is peculiar to the individual.

#### **TABLE 15.2**

#### FREQUENTLY USED DRUG ADMINISTRATION ABBREVIATIONS AND SYMBOLS

Abbreviation	Meaning	Abbreviation	Meaning
@	at	q.i.d.	four times a day
ac	before meals	$\uparrow$	Increase
ad lib	as desired	$\downarrow$	decrease
amt	amount	>	greater than
b.i.d., bid	twice a day	2	greater than or equal to
Ē	with	<	less than
NPO	nothing by mouth	≤	less than or equal to
p.c.	after meals	Rx	prescription
p.o.	by mouth	sig	to be labeled accordingly
p.r.n.	as needed	t.i.d.	three times a day
q.d.	every day	Ŷ	female
q.h.	every hour	ď	male

- A palliative (PAL-ee-ay-tiv) is a substance that eases the pain or severity of the symptoms of a disease, but does not cure it.
- A paradoxical reaction is the result of medical treatment that yields the exact opposite of normally expected results. *Paradoxical* means not being normal or the usual kind.
- A placebo (plah-SEE-boh) is an inactive substance, such as a sugar pill or liquid, that is administered only for its suggestive effects. In medical research, a placebo is administered to one group and the drug being studied is administered to another group.
- In medicine, potentiation (poh-ten-shee-AY-shun) is a drug interaction that occurs when the effect of one drug is increased by another drug, herbal remedy, or other treatment. *Potentiate* means to enhance the effects of a drug.
- An antipyretic (an-tih-pye-RET-ick) is medication administered to prevent or reduce fever (anti- means against, pryet means fever, and -ic means pertaining to). These medications, such as aspirin and acetaminophen, act by lowering a raised body temperature; however, they do not affect a normal body temperature when a fever is not present.
- An anti-inflammatory relieves inflammation and pain without affecting consciousness.

#### **Medications for Pain Management**

*Acute pain* generally comes on suddenly as the result of disease, inflammation, or injury to tissues. When the cause of the pain is diagnosed and treated, the pain goes away.

*Chronic pain* persists over a longer period of time than acute pain and is resistant to most medical treatments. It often causes severe problems for the patient.

#### Analgesics

The term **analgesic** (**an**-al-**JEE**-zick) refers to the class of drugs that relieves pain without affecting consciousness. These include such drugs as aspirin, acetaminophen, and ibuprofen.

*Nonnarcotic analgesics*, such as aspirin, are sold over the counter for mild to moderate pain. Prescription pain relievers, sold through a pharmacy under the direction of a physician, are used for more moderate to severe pain.

*Narcotic analgesics*, such as morphine, Demerol, and codeine are available by prescription only to relieve severe pain. These medications also have a sedative

(calming) effect, and can cause physical dependence or addiction.

- Acetaminophen (ah-seet-ah-MIN-oh-fen) is an analgesic that reduces pain and fever, but does not relieve inflammation; however, it does not have the negative side effects of NSAIDS. This substance is basic ingredient found in Tylenol<sup>®</sup> and its generic equivalents.
- Nonsteroidal anti-inflammatory drugs, commonly known as *NSAIDs*, are nonnarcotic analgesics administered to control pain by reducing inflammation and swelling. NSAIDS, such as aspirin and ibuprofen, are available over the counter. Stronger NSAIDs are available by prescription. Medications in this group can cause side effects, including attacking the stomach lining and thinning the blood.
- Ibuprofen (eye-byoo-pro-fen) is a nonsteroidal antiinflammatory medicine that is sold over the counter under the brand names of Advil and Motrin. This medication acts an analgesic to relieve the pain of arthritis. It also acts as an antipyretic.
- Although pain management is not their primary roles, anticonvulsants and antidepressants have been found to be effective as part of some chronic pain management programs. *Anticonvulsants* are traditionally administered to prevent seizures such as those associated with epilepsy. *Antidepressants* are primarily administered to prevent or relieve depression.

#### Addition Pain Control Methods

**Pain-relieving creams** are applied topically to relieve pain due to conditions such as osteoarthritis and rheumatoid arthritis. The primary active ingredient in these ointments is *capsaicin*, a chemical found in chili peppers.

**Transcutaneous electronic nerve stimulation**, also known as *TENS*, is a method of pain control by wearing a device that delivers small electrical impulses, as needed, to the nerve endings through the skin (**trans**- means across, **cutane** means skin, and **-ous** means pertaining to). These electrical impulses cause changes in muscles, such as numbness or contractions, which produce temporary pain relief. The term *transcutaneous* means performed through the unbroken skin.

#### Methods of Drug Administration

Inhalation administration describes vapors and gases taken in through the nose or mouth and absorbed into the bloodstream through the lungs. One example is the use of a metered-dose inhaler to treat asthma (see Chapter 7) or the gases used for general anesthesia (see Chapter 10).

- Oral administration refers to medications taken by mouth to be absorbed through the walls of the stomach or small intestine. These drugs can be in the form of liquids, tablets (pills), or capsules. Medications to be released in the small intestine are covered with an *enteric coating* to prevent them from being absorbed in the stomach.
- Rectal administration is the insertion of medication in the rectum either in the form of a suppository or a liquid. A *suppository* is medication in a semisolid form that is introduced into the rectum. The suppository melts at body temperature, and the medication is absorbed through the surrounding tissues.
- Sublingual administration is the placement of medication under the tongue where it is allowed to dissolve slowly (sub- means under, lingu means tongue, and -al means pertaining to). Because the sublingual tissues are highly vascular, the medication is quickly absorbed directly into the bloodstream. *Highly vascular* means containing many blood vessels.
- A topical application is a liquid or ointment that is rubbed into the skin on the area to be treated.
   Examples: *cortisone ointment* is applied topically to relieve itching and to speed healing; *antibiotic ointments* are applied over minor wounds to prevent infection.
- A transdermal medication is administered from a patch that is applied to unbroken skin (trans- means through or across, derm means skin, and -al means pertaining to). The medication, which is continuously released by the patch, is absorbed through the skin and transmitted to the bloodstream so that it can produce a systemic effect. These multilayered patches are used to

convey medications, such as nitroglycerin for angina, hormones for hormone replacement therapy, or nicotine patches for smoking cessation (Figure 15.32).

#### **Parenteral Administration**

The term **parenteral** (pah-**REN**-ter-al) means taken into the body, or administered, in a manner other than through the digestive tract. The most common use of parenteral administration is by injection through a *hypodermic syringe* (Figure 15.33).

- A **subcutaneous injection** (SC) is made into the fatty layer just below the skin.
- An **intradermal injection** is made into the middle layers of the skin.
- An intramuscular injection (IM) is made directly into muscle tissue.
- An intravenous injection (IV) is made directly into a vein. A peripherally inserted central catheter,

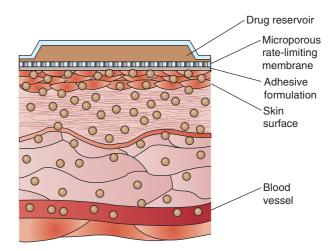

FIGURE 15.32 Transdermal medication administered by a "patch" is released through the intact skin at a controlled rate. This provides timed release into the bloodstream.

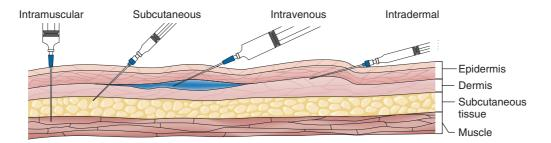

FIGURE 15.33 Types of injections.

commonly known as a *PICC line*, may be used for a patient who will need IV therapy for more than 7 days.

A bolus (BOH-lus), also known as a *bolus infusion*, is a single, concentrated dose of drug usually injected into a blood vessel over a short period of time. The term bolus is also used in relation to the digestive system and is discussed in Chapter 8.

#### ABBREVIATIONS RELATED TO DIAGNOSTIC PROCEDURES AND PHARMACOLOGY

Table 15.3 presents an overview of the abbreviations related to the terms introduced in this chapter. Note: To avoid errors or confusion, always be cautious when using abbreviations.

#### **TABLE 15.3**

ABBREVIATIONS RELATED TO THE DIAGNOSTIC PROCEDURES AND PHARMACOLOGY

beats per minute = bpm	<b>bpm</b> = beats per minute
blood pressure = BP	<b>BP</b> = blood pressure
blood urea nitrogen = BUN	<b>BUN</b> = blood urea nitrogen
complete blood count = CBC	<b>CBC</b> = complete blood count
endoscopy = endo	endo = endoscopy
erythrocyte sedimentation rate = ESR	<b>ESR</b> = erythrocyte sedimentation rate
hematocrit = Hct, hct	Hct, hct = hematocrit
red blood count = RBC	<b>RBC</b> = red blood count
respiratory rate = RR	<b>RR</b> = respiratory rate
temperature, pulse, respiration = TPR	<b>TPR</b> = temperature, pulse, respiration
white blood count = WBC	<b>WBC</b> = white blood count



# LEARNING EXERCISES

#### MATCHING WORD PARTS 1

Write the correct answer in the middle column.

	Definition	Correct Answer	Possible Answers
15.1.	abdomen		lapar/o
15.2.	albumin, protein		glycos/o
15.3.	calcium		creatin/o
15.4.	creatinine		calc/i
15.5.	sugar		albumin/o

#### MATCHING WORD PARTS 2

Write the correct answer in the middle column.

Definition		Correct Answer	Possible Answers
15.6.	surgical puncture for the removal of fluid		son/o
15.7.	blood		-otomy
15.8.	surgical incision		hemat/o
15.9.	process of producing a picture or record		-graphy
15.10.	sound		-centesis

#### MATCHING WORD PARTS 3

Write the correct answer in the middle column.

	Definition	Correct Answer	Possible Answers
15.11.	direct visual examination		-uria
15.12.	radiation		-scopy

15.13.	urine			-scope
15.14.	vein			radi/o
15.15.	visual examination instrume	nt		phleb/o
	IITIONS			
Select	the correct answer and write	it on the line provided.		
15.16.	In radiography, a/an	proje	ection has the patient positioned a	at right angles to the film.
	anteroposterior	lateral	oblique	posteroanterior
15.17.	A/An	is used to enlarge the	e opening of any body canal or cav	vity to facilitate inspection
	of its interior.			
	endoscope	otoscope	speculum	sphygmomanometer
15.18.	The imaging technique that	produces multiple cross-se	ectional images using x-radiation	
	is			
	computed tomography	fluoroscopy	magnetic resonance imaging	radiography
15.19.	A/An			test a screening
	test to evaluate platelet func	tion and to monitor chang	es in the blood associated with c	hemotherapy and
	radiation therapy.			
	basic metabolic panel	erythrocyte sedimentatio	n hematocrit	platelet count
15.20.	The diagnostic technique		crea	ates images of deep body
	structures by recording the e	echoes of pulses of sound v	vaves that are above the range o	f human hearing.
	cineradiography	extraoral radiography	fluoroscopy	ultrasonography
15.21.	The presence of calcium in t	the urine is known as		
	albuminuria	calciuria	creatinuria	glycosuria
15.22.	A/An			test is used to
	monitor anticoagulant theraj	py. It is performed to ident	ify high levels of inflammation w	rithin the body.
	blood urea nitrogen	C-reactive protein	erythrocyte sedimentation	serum bilirubin

15.23. In the position, th			position, the pati	ent is lying on the back with the
	knees bent.			
	dorsal recumbent	horizontal recumbent	knee-chest	supine
15.24.	A	is an abnormal sound	heard during of auscultation	on of an artery.
	bruit	rale	rhonchus	stridor
15.25.	The substance, which h	as a sweet, fruity odor, that is	found in small quantities in	n normal urine and in larger
	amount in diabetic urin	e is		
	acetone	creatinine	ketone	urea
Мато	CHING TECHNIQUES			
Write	the correct answer in the	middle column.		
	Definition		<b>Correct Answer</b>	Possible Answers
15.26.	produces cross-sectiona	l views		x-rays
15.27.	produces views in only	one direction		MRI
15.28.	the removal of fluid for	diagnostic purposes		fluoroscopy
15.29.	uses a glowing screen			centesis
15.30.	uses powerful magnets			CT
Wнic	CH Word?			
Select	the correct answer and w	vrite it on the line provided.		
15.31.	A/An	reaction is an unex	pected reaction to a drug t	hat is peculiar to the individual.
	idiosyncratic	palliative		
15.32.				tomography combines
	tomography with radior	nuclide tracers to produce enha	anced images of selected b	ody organs or areas.
	Positron emission	Single photon emission	computed	
15.33.	A substance that does n	ot allow x-rays to pass through	n is described as being	·
	radiolucent	radiopaque		

15.34.	A bite-wing de	ental film is an e	xample of		radiograph	<i>ī</i> .
	extraoral	i	ntraoral			
15.35.	A				drug is sold under th	e name given the drug by the
	manufacturer.	These drug nan	nes are always sp	elled with a	capital letter.	
	brand name	٤	generic			
SPELL	ING COUNTS					
Find tl	he misspelled w	vord in each sen	tence. Then write	e that word,	spelled correctly, on th	ne line provided.
15.36.	Listening throu	igh a stethoscop	e for sounds with	in the body t	o determine the condi	tion of the lungs, pleura, heart,
	and abdomen	is known as asu	ltation			
15.37.	A sphygnomar	nometer is used	to measure blood	d pressure		
15.38.	Fluroscopy is t	the visualization	of body parts in	motion by p	rojecting x-ray images	on a luminous fluorescent
	screen					
15.39.	A conterindica	ition is a factor i	n the patient's co	ondition that	makes the use of a m	edication or specific treatment
	dangerous or i	ill advised				
15.40.	An opthalmose	cope is used to e	examine the inter	rior of the ey	е	
	eviation Iden	TIFICATION				
In the	space provided	l, write the word	s that each abbre	eviation stan	ds for.	
10.41.	ESR .					_
10.42.	NPO					_
10.43.	<b>p.r.n.</b>					_
10.44.	TPR .					_
10.45.	WBC					-
Term	<b>S</b> ELECTION					
Select	the correct ans	wer and write it	on the line provi	ided.		

15.46. Drawing fluid from the sac surrounding the heart is known as \_\_\_\_\_\_.

abdominocentes is

cardiocentesis

pericardiocentesis

15.47.	The abnormal presence of b	lood in the urine is known as	i	
	albuminuria	creatinuria	hematuria	ketonuria
15.48.	A/An	projection has the pat	ient positioned with the back	parallel to the film.
	anteroposterior	lateral	oblique	posteroanterior
15.49.	A/An	relieves inflammation	and pain without affecting co	nsciousness.
	acetaminophen	analgesic	anti-inflammatory	palliative
15.50.	The term	means the admini	stration of a medication by in	jection.
	hypodermic	parenteral	transcutaneous	transdermal
Sent	ENCE COMPLETION			
Write	the correct term on the line p	provided.		
15.51.	The term radiographic	desci	ribes the path that the x-ray b	eam follows through the
	body from entrance to exit.			
15.52.	The term	describes an abnor	mal, high-pitched harsh or cro	owing sound that is heard
	during inspiration.			
15.53.	A/An	is an individual traine	d and skilled in drawing blood	l to be tested.
15.54.	A/An	is an instrument used	to visually examine the extern	nal ear and the eardrum.
15.55.	A/An	is compulsive, uncontr	ollable dependence on a subst	ance, habit, or practice to
	the degree that stopping causes severe emotional, mental, or physiologic reactions.			
Wor	D SURGERY			

Divide each term into its component word parts. Write these word parts, in sequence, on the lines provided. When necessary use a slash (/) to indicate a combining vowel. (You may not need all of the lines provided.)

15.56. **Tympanocentesis** is the surgical puncture of the tympanic membrane with a needle to remove fluid from the middle ear.

\_\_\_\_\_

\_

15.57. Cineradiography is the recording of images as they appear in motion on a fluorescent screen.

\_\_\_\_

- 15.58. **Echocardiography** is an ultrasonic diagnostic procedure used to evaluate the structures and motion of the heart.
- 15.59. Bacteriuria is the presence of bacteria in the urine.
- 15.60. Pharmacology is the study of the nature, uses, and effects of drugs for medical purposes.

#### TRUE/FALSE

If the statement is true, write **True** on the line. If the statement is false, write **False** on the line.

- 15.61. \_\_\_\_\_ An oblique projection has the patient's body positioned parallel to the film.
- 15.62. \_\_\_\_\_ Casts are fibrous or protein materials, such as pus and fats, that are thrown off into the urine in kidney disease.
- 15.63. \_\_\_\_\_ A placebo has the potential to cure a disease.
- 15.64. \_\_\_\_\_ An MRI creates images by combining high-frequency ultrasonic waves and strong magnets.
- 15.65. \_\_\_\_\_ Compliance means that the patient has accurately followed instructions.

#### **CLINICAL CONDITIONS**

Write the correct answer on the line provided.

15.66. The urinalysis for Sophia showed the presence of pus. The medical term for this condition

is \_\_\_\_\_ .

15.67. Dr. Jamison suspected her patient had an infection. An elevated count in the patient's \_\_\_\_\_

\_\_\_\_\_ cell count test would confirm her diagnosis.

- 15.68. Kelly Harrison was extremely cold after being stranded in a snow storm. When rescued, the paramedics said she was suffering from \_\_\_\_\_\_\_.
- 15.69. During his examination of the patient, Dr. Wong used \_\_\_\_\_\_ to feel the texture, size, consistency, and location of certain body parts.

- 15.70. Dr. McDowell ordered a blood transfusion. Before the transfusion \_\_\_\_\_\_\_, tests were required to determine the compatibility of donor's and recipient's blood.
- 15.71. In preparation for his upper GI series, Dwight Oshone swallowed a liquid containing the contrast medium \_\_\_\_\_\_\_.
- 15.72. Maria Martinez required \_\_\_\_\_\_\_\_ echocardiography (TEE) to evaluate the structures of her heart.
- 15.73. In preparation for his back examination, Scott Cunningham was placed in a \_\_\_\_\_\_ position. Scott was lying on his belly with his face down and his arms were placed under his head for comfort.
- 15.74. The urinalysis for Kathleen McCaffee showed \_\_\_\_\_\_. This is the presence of glucose in the urine.
- 15.75. Dr. Roberts used \_\_\_\_\_\_ during the examination. This technique involves tapping the surface of the body with a finger or instrument.

#### WHICH IS THE CORRECT MEDICAL TERM?

Select the correct answer and write it on the line provided.

\_\_\_\_\_ drug reaction is an undesirable reaction that accompanies the principal 15.76. A/An \_\_\_\_ response for which the drug was taken. adverse idiosyncratic potentiation synergism 15.77. The urinalysis indicated \_\_\_\_\_\_\_. This is an increased concentration of creatinine in the urine. glycosuria creatinuria ketonuria proteinuria \_\_\_\_\_ dental radiograph shows the entire tooth and some of the surrounding tissue. 15.78. A/An \_\_\_\_ bite-wing periapical extraoral survey \_\_\_\_\_ examination, some patients feel uncomfortable because of the noise 15.79. During a \_\_\_\_ generated by the machine and the feeling of being closed in. CT MRI PET x-ray

15.80. The examination position that has the patient in a supine position with the feet and legs supported in stirrups

is the		position.	
dorsal recumbent	lithotomy	prone	Sims'

#### **CHALLENGE WORD BUILDING**

.

These terms are *not* found in this chapter; however, they are made up of the following familiar word parts. If you need help in creating the term, refer to your medical dictionary.

hyper-	albumin/o	-centesis
hypo-	calc/i	-emia
	cyst/o	-scope
	glycos/o	-uria
	protein/o	
	pleur/o	
	py/o	

15.81. The term meaning the presence of abnormally low concentrations of protein in the blood

	18				
15.82.	The term meaning abnormally high levels of albumin in the blood is				
15.83.	The term meaning unusually large amounts of sugar in the urine is				
15.84.	1. The instrument used to visually examine the interior of the urinary bladder is a/an				
15.85.	The term meaning the presence of pus in excreted urine is				
15.86.	. The term meaning a surgical puncture of the chest wall with a needle to obtain fluid from the pleural cavity				
	is This procedure is also known as thoracentesis.				
15.87.	The term meaning an abnormally low level of calcium in the circulating blood is				
15.88.	The term meaning an abnormally low level of calcium in the circulating blood is				
15.88. 15.89.	The term meaning an abnormally low level of calcium in the circulating blood is				

#### **470** CHAPTER 15

#### LABELING EXERCISES

Identify the numbered items on the accompanying figures.

- 15.91. This is the \_\_\_\_\_ position.
- 15.92. This is the \_\_\_\_\_

recumbent position.

- 15.93. This is the \_\_\_\_\_ position.
- 15.94. This is the \_\_\_\_\_\_ recumbent position.
- 15.95. This is the \_\_\_\_\_ position.
- 15.96. This is the \_\_\_\_\_ position.

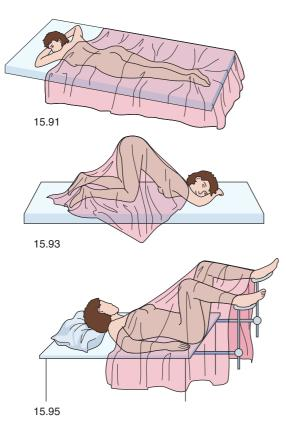

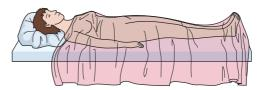



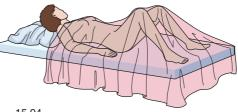

15.94

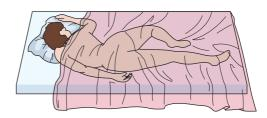

15.96

- 15.97. This is a/an \_\_\_\_\_\_ injection.
- 15.98. This is a/an \_\_\_\_\_ injection.
- 15.99. This is a/an \_\_\_\_\_ injection.
- 15.100. This is a/an \_\_\_\_\_\_ injection.

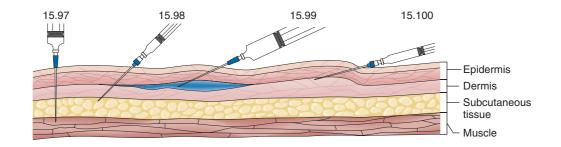

## THE HUMAN TOUCH: CRITICAL THINKING EXERCISE

The following story and questions are designed to stimulate critical thinking through class discussion or as a brief essay response. There are no right or wrong answers to these questions.

Terrance Ortega had finally made it. Standing behind the counter of the pharmacy at SuperDrug, he thought back on his years at pharmacology school. He had studied hard, and it paid off when he landed this job.

A young man approached the counter and said, "I'm James Tirendale, and I'm here to pick up my mom Ginny's prescription for MS Contin." He flashed a handwritten scrawled note from his mother. "Sure thing James, let me just find that for you."

Terrance headed to the counter where filled prescriptions were kept and grabbed the one marked "Ginny Tirendale." Sure enough, there was a prescription for MS Contin; a palliative usually prescribed for pain.

He explained to James the adverse affects that this drug could have, that it was to be administered orally, and that it was not to be crushed or cut. James paid cash and headed out of the store in a hurry.

Later that day, a woman on crutches came up to the pharmacy counter. She explained that her name was Ginny Tirendale and that she needed to pick up some pain medication because she'd just had knee surgery. A confused look came over Terrance's face. "Your son already picked that up, Ms. Tirendale," he explained. "Oh no!" Ginny replied, "I knew I shouldn't have told him I was coming here this afternoon. He must have realized which drug I was prescribed and got here before me."

Suddenly Terrance realized that he should have looked at the note more closely or called Ms. Tirendale before giving out a prescription for a drug with such a high "street value." It occurred to him that potentiation would occur if MS Contin was taken with alcohol, and it could easily lead to psychological and physical dependence if abused. What if her son didn't know that and died, or sold it to someone else who abused it?

#### Suggested Discussion Topics

- 1. What precaution had James taken in case the pharmacist asked questions?
- **2.** Suppose Terrance was suspicious about allowing James to pick up the prescription. Discuss the steps Terrance might have taken, including involving his supervisor.
- **3.** Terrance appears to blame himself for what happened with the MS Contin prescription. Discuss what might have happened if another pharmacist was on duty when Ms. Tirendale came to pick up her prescription?
- **4.** Ms. Tirendale is obviously suspicious of her son's actions regarding the prescription. Discuss the steps she might take to help him if she thinks he is abusing drugs.

# Comprehensive Medical Terminology Review

# Overview of Comprehensive Medical Terminology Review

Study Tips	Hints to help you review more effectively.
Answer Sheets	Write the <i>letter</i> of the correct answer for the questions in the review tests. Although only one set of answer sheets are included, you can take these tests as often as you want.
Review Session	A 100-multiple-choice question Review Session to help you determine where you need more study emphasis. However, be aware that none of these questions is from the actual final test.
Simulated Medical Terminology Final Test	A 100-multiple-choice question "mock" final test to help you evaluate your progress. The "Simulated Medical Terminology Final Test." However, be aware that none of these questions is from the actual final test.
Answer Keys	The answer keys for self-grading of these practice tests are at the end of respective Review Sections.

#### **STUDY TIPS**

#### **Use Your Vocabulary Lists**

- Photocopy the vocabulary list for each chapter in your textbook and add any terms suggested by your instructor. This creates a study aid that is easy to carry with you for additional review whenever you have a free minute.
- Review the terms on each list. When you have mastered a term, put a check in the box next to it. If you cannot spell and define a term, highlight it for further study.
- Look up the meanings of the highlighted terms in the textbook and work on mastering them.
- When using a list isn't convenient, consider listening to the Audio CDs that accompany this text.
- Caution: Do not limit your studying to these lists.
   Although they contain important terms, there are many additional important words in each chapter that you need to know.

#### **Use Your Flash Cards**

- Use the flash cards from the back of this book.
- As you go through them, remove from the stack all those word parts you can define.

 Keep working until you have mastered all of these word parts.

#### Make Your Own Study List

 By now you should have greatly reduced the number of terms still to be mastered. Make a list of these terms and word parts, and concentrate on them.

#### **Review Your Learning Exercises**

As your corrected Learning Exercises are returned, save them. As review time go through these sheets and note where you made mistakes. Ask yourself, *"Do I know the correct answer now?"* If it is not correct, add the term or word part to your study list.

#### **Help Someone Else**

One of the greatest ways to really learn something is to teach it! If a classmate is having trouble, tutoring that person will help both of you learn the material.

#### **Use the Practice Sessions**

The next two pages are answer sheets to be used with the "Review Session" and "Simulated Medical Terminology Final Test" that follow. The answer keys for self-grading of these tests are at the end of respective Sections.

### Review Session Answer Sheet

Write the **letter** of the correct answer on the line next to the question number.

#### Name \_\_\_\_\_

RS.1.	RS.26.	RS.51.	RS.76.
RS.2.	RS.27.	RS.52.	RS.77.
RS.3.	RS.28.	RS.53.	RS.78.
RS.4.	RS.29.	RS.54.	RS.79.
RS.5.	RS.30.	RS.55.	RS.80.
RS.6.	RS.31.	RS.56.	RS.81.
RS.7.	RS.32.	RS.57	RS.82.
RS.8.	RS.33.	RS.58.	RS.83.
RS.9.	RS.34	RS.59.	RS.84.
RS.10.	RS.35.	RS.60.	RS.85.
RS.11	RS.36.	RS.61.	RS.86.
RS.12.	RS.37	RS.62.	RS.87.
RS.13.	RS.38.	RS.63.	RS.88.
RS.14.	RS.39.	RS.64.	RS.89.
RS.15.	RS.40.	RS.65.	RS.90.
RS.16.	RS.41.	RS.66.	RS.91.
RS.17.	RS.42.	RS.67.	RS.92.
RS.18.	RS.43.	RS.68.	RS.93.
RS.19.	RS.44.	RS.69.	RS.94.
RS.20.	RS.45.	RS.70.	RS.95.
RS.21.	RS.46.	RS.71.	RS.96.
RS.22.	RS.47	RS.72.	RS.97.
RS.23.	RS.48.	RS.73.	RS.98.
RS.24.	RS.49.	RS.74.	RS.99.
RS.25.	RS.50.	RS.75	RS.100.

\_\_\_\_\_

## Simulated Medical Terminology Final Test Answer Sheet

Write the **letter** of the correct answer on the line next to the question number.

#### Name \_\_\_\_

FT.1.	FT.26.	FT.51.	FT.76.
FT.2.	FT.27	FT.52.	FT.77
FT.3.	FT.28.	FT.53.	FT.78.
FT.4.	FT.29.	FT.54	FT.79.
FT.5.	FT.30.	FT.55	FT.80.
FT.6.	FT.31	FT.56.	FT.81.
FT.7.	FT.32.	FT.57	FT.82.
FT.8.	FT.33	FT.58.	FT.83.
FT.9.	FT.34	FT.59	FT.84
FT.10.	FT.35	FT.60	FT.85.
FT.11	FT.36	FT.61.	FT.86.
FT.12.	FT.37	FT.62.	FT.87.
FT.13.	FT.38	FT.63.	FT.88
FT.14.	FT.39.	FT.64.	FT.89.
FT.15	FT.40.	FT.65.	FT.90.
FT.16.	FT.41.	FT.66.	FT.91.
FT.17.	FT.42.	FT.67.	FT.92.
FT.18.	FT.43	FT.68.	FT.93.
FT.19.	FT.44	FT.69.	FT.94.
FT.20.	FT.45	FT.70.	FT.95.
FT.21.	FT.46	FT.71.	FT.96.
FT.22.	FT.47	FT.72.	FT.97.
FT.23.	FT.48	FT.73	FT.98.
FT.24.	FT.49	FT.74	FT.99.
FT.25.	FT.50	FT.75	FT.100

#### **REVIEW SESSION**

- RS.1. An abnormally rapid rate of respiration of more than 20 breaths per minute is known as \_\_\_\_\_\_.
  - a. bradypnea
  - b. eupnea
  - c. hyperventilation
  - d. tachypnea
- RS.2. An abnormally slow heart rate of less than 60 beats per minute is known as \_\_\_\_\_\_ .
  - a. atrial fibrillation
  - b. bradycardia
  - c. palpitation
  - d. tachycardia

RS.3. The suffix \_\_\_\_\_ means surgical fixation.

- a. -desis
- b. -lysis
- c. -pexy
- d. -ptosis

RS.4. The presence of glucose in the urine is known as \_\_\_\_\_\_.

- a. albuminuria
- b. calciuria
- c. glycosuria
- d. hematuria
- RS.5. A collection of pus within a body cavity is known as a/an \_\_\_\_\_\_.
  - a. cyst
  - b. empyema
  - c. hernia
  - d. tumor
- RS.6. An \_\_\_\_\_\_ is the surgical removal of a joint.
  - a. angiectomy
  - b. arteriectomy
  - c. atherectomy
  - d. arthrectomy

- RS.7. The abnormal development or growth of cells is known as \_\_\_\_\_\_.
  - a. anaplasia
  - b. dysplasia
  - c. hyperplasia
  - d. hypertrophy
- RS.8. Which form of anemia is a genetic disorder?
  - a. aplastic
  - b. hemolytic
  - c. megaloblastic
  - d. sickle cell
- RS.9. The medical term for the condition commonly known as brown lung disease is \_\_\_\_\_\_\_.
  - a. anthracosis
  - b. byssinosis
  - c. pneumoconiosis
  - d. silicosis
- RS.10. \_\_\_\_\_\_ is an inflammation of the myelin sheath of peripheral nerves, characterized by rapidly worsening muscle weakness that can lead to temporary paralysis.
  - a. Bell's palsy
  - b. Guillain-Barré syndrome
  - c. Lou Gehrig's disease
  - d. Raynaud's phenomenon
- RS.11. The term \_\_\_\_\_\_ describes weakness or wearing away of body tissues and structures caused by pathology or by disuse of the muscle over a long period of time.
  - a. adhesion
  - b. ankylosis
  - c. atrophy
  - d. contracture

RS.12.	The suffix means blood or blood condition.		c. hematoma d. lesion
	aemia	RS.18.	The acute respiratory syndrome known
	boma		as, is characterized in children and infants by obstruction of the larynx, hoarseness,
	cpnea		and a barking cough.
	d <b>uria</b>		a. asthma
RS.13.	The procedure in which an anastomosis is created		b. croup
	between the upper portion of the stomach and the		c. diphtheria
	duodenum is a/an		d. pneumonia
	a. esophagogastrectomy	RS.19.	is a condition in which the immune
	b. esophagoplasty		system mistakenly attacks and progressively de- stroys the thyroid gland.
	c. gastroduodenostomy		a. Conn's disease
	d. gastrostomy		<ul><li>b. Hashimoto's thyroiditis</li></ul>
RS.14.	The term, which is also known as		
	wheezing, is the sound heard during breathing out as air passes out through a partially obstructed		c. Lou Gehrig's disease
	airway.		d. Grave's disease
	a. bruit	RS.20.	Which sexually transmitted disease can be detected through the VDRL blood test before the lesions
	b. rale		appear?
	c. rhonchus		a. chlamydia
	d. stridor		b. gonorrhea
RS.15.	The term means abnormal en-		c. syphilis
	largement of the liver.		d. trichomoniasis
	a. hepatitis	RS.21.	A blood clot attached to the interior wall of a vein or
	b. hepatomalacia		artery is known as a/an
	c. hepatomegaly		a. embolism
	d. hepatorrhexis		b. embolus
RS.16.	The term describing the prolapse of a kidney		c. thrombosis
	is		d. thrombus
	a. nephrectasis	RS.22.	The term describes the removal
	b. nephroptosis		of a body part or the destruction of its func- tion by surgery, hormones, drugs, heat,
	c. nephropyosis		chemical destruction, electrocautery,
	d. nephropexy		or other methods.
RS.17.	Which of these conditions is commonly known as a		a. ablation
	bruise?		b. abrasion
	a. ecchymosis		c. cryosurgery
	b. epistaxis		d. exfoliative cytology

- RS.23. The term \_\_\_\_\_\_ describes any restriction to the opening of the mouth caused by trauma, surgery, or radiation associated with the treatment of oral cancer.
  - a. atresia
  - b. cachexia
  - c. steatosis
  - d. trismus

RS.24. A woman who has delivered one child is referred to as a \_\_\_\_\_\_.

- a. nulligravida
- b. nullipara
- c. primigravida
- d. primipara
- RS.25. The term \_\_\_\_\_ means inflammation of the pancreas.
  - a. pancreatalgia
  - b. pancreatectomy
  - c. pancreatitis
  - d. pancreatotomy
- RS.26. The condition in which excess cerebrospinal fluid accumulates in the ventricles of the brain is known as \_\_\_\_\_\_\_.
  - a. encephalocele
  - b. hydrocephalus
  - c. hydronephrosis
  - d. hydroureter
- RS.27. A \_\_\_\_\_\_ is the surgical fixation of a prolapsed vagina to a surrounding structure.
  - a. colpopexy
  - b. colporrhaphy
  - c. cystopexy
  - d. cystorrhaphy

RS.28. The combining form metr/o means \_\_\_\_\_

a. breast

- b. cervix
- c. menstruation
- d. uterus

- RS.29. Which statement is accurate regarding cystic fibrosis (CF)?
  - a. CF is a congenital disorder in which red blood cells take on a sickle shape.
  - b. CF is also known as iron overload disease.
  - c. CF is a genetic disorder that affects the lungs and digestive system.
  - d. CF is characterized by short-lived red blood cells.
- RS.30. The condition \_\_\_\_\_\_\_, which is thinner than average bone density, causes the patient to be at an increased risk of developing osteoporosis.
  - a. osteochondroma
  - b. osteopenia
  - c. osteosclerosis
  - d. rickets
- RS.31. A/An \_\_\_\_\_\_ is a specialist who provides medical care to women during pregnancy, childbirth, and immediately thereafter.
  - a. geriatrician
  - b. gynecologist
  - c. neonatologist
  - d. obstetrician
- RS.32. \_\_\_\_\_\_ is characterized by exophthalmos.
  - a. Conn's syndrome
  - b. Graves' disease
  - c. Hashimoto's thyroiditis
  - d. Huntington's disease
- RS.33. The hormone \_\_\_\_\_\_ stimulates uterine contractions during childbirth.
  - a. estrogen
  - b. oxytocin
  - c. progesterone
  - d. testosterone
- RS.34. A/An \_\_\_\_\_\_ is an unfavorable response due to prescribed medical treatment.
  - a. idiopathic disorder
  - b. nosocomial infection
  - c. infectious disease
  - d. iatrogenic illness

RS.35.	The procedure of freeing of a kidney from adhesions is known as	RS.41.	When he fell, Manuel tore the posterior femoral muscles in his left leg. This is known as
	a. nephrolithiasis		a/an injury.
	b. nephrolysis		a. Achilles tendon
	c. nephropyosis		b. hamstring
	d. pyelitis		c. myofascial
RS.36.	is the tissue death of an artery or arteries.	RS.42.	d. shin splint Mrs. Valladares has a bacterial infection of the lining of her heart. This condition is known as
	a. Arterionecrosis		bacterial
	b. Arteriostenosis		a. endocarditis
	c. Atherosclerosis		b. myocarditis
	d. Arthrosclerosis		c. pericarditis
RS.37.	The plane divides the body		d. valvulitis
	vertically into unequal left and right portions. a. frontal	RS.43.	The condition of is commonly known as tooth decay.
	b. midsagittal		a. dental caries
	c. sagittal		b. dental plaque
	d. transverse		c. gingivitis
RS.38.	The term means toward or nearer the midline.	RS.44.	d. periodontal disease Henry was diagnosed as having an inflammation of
	a. distal		the bone marrow. Which term describes this condition?
	b. dorsal		a. encephalitis
	c. medial		b. meningitis
	d. ventral		c. myelitis
RS.39.	A was performed as a definitive test to determine if Alice Wilkinson has osteoporosis.	RS.45.	d. myelosis The term describes the unnatural and irresistible urge to pull out one's own hair.
	a. bone marrow biopsy		a. acrophobia
	b. dual x-ray absorptiometry test		b. agoraphobia
	c. MRI		c. kleptomania
	d. nuclear bone scan		d. trichotillomania
RS.40.	The term means movement away from the midline of the body.	RS.46.	The term describes drooping of the upper eyelid that is usually due to paralysis.
	a. abduction		a. blepharoptosis
	b. adduction		b. dacryocystitis
	c. extension		c. scleritis
	d. flexion		d. synechia

RS.47. The combining form \_\_\_\_\_ means old age.

- a. percuss/o
- b. presby/o
- c. prurit/o
- d. pseud/o
- RS.48. Mr. Ramirez had a heart attack. His physician recorded this as \_\_\_\_\_\_.
  - a. angina
  - b. a myocardial infarction
  - c. congestive heart failure
  - d. ischemic heart disease
- RS.49. \_\_\_\_\_\_ is an abnormal increase in the number of red cells in the blood due to excess production of these cells by the bone marrow.
  - a. Anemia
  - b. Polycythemia
  - c. Thrombocytosis
  - d. Thrombocytopenia
- RS.50. The common skin disorder \_\_\_\_\_\_ is characterized by flare-ups in which red papules covered with silvery scales occur on the elbows, knees, scalp, back, or buttocks.
  - a. ichthyosis
  - b. lupus erythematosus
  - c. psoriasis
  - d. rosacea
- RS.51. \_\_\_\_\_\_ is a group of disorders involving the parts of the brain that control thought, memory, and language.
  - a. Alzheimer's disease
  - b. Catatonic behavior
  - c. Persistent vegetative state
  - d. Reye's syndrome
- RS.52. A/An \_\_\_\_\_\_ is a physician who specializes in physical medicine and rehabilitation with the focus on restoring function.
  - a. exercise physiologist
  - b. orthopedist
  - c. physiatrist
  - d. rheumatologist

- RS.53. The term \_\_\_\_\_\_ describes a bone disorder of unknown cause that destroys normal bone structure and replaces it with fibrous tissue.
  - a. costochondritis
  - b. fibrous dysplasia
  - c. osteomyelitis
  - d. periostitis

as \_

- RS.54. Slight paralysis of one side of the body is known
  - a. hemiparesis
  - b. hemiplegia
  - c. myoparesis
  - d. quadriplegia
- RS.55. The \_\_\_\_\_\_ are the specialized cells that play an important role in blood clotting.
  - a. basophils
  - b. erythrocytes
  - c. leukocytes
  - d. thrombocytes
- RS.56. The term \_\_\_\_\_ describes blood in the urine.
  - a. hemangioma
  - b. hematemesis
  - c. hematoma
  - d. hematuria
- RS.57. The \_\_\_\_\_\_ receives the sound vibrations and relays them to the auditory nerve fibers.
  - a. cochlea
  - b. eustachian tube
  - c. organ of Corti
  - d. semicircular canal
- RS.58. The \_\_\_\_\_\_ patrol the body, searching for antigens that produce infections. When such a cell is found, these cells grab, swallow, and internally break apart the captured antigen.
  - a. B cells
  - b. dendritic cells
  - c. lymphokines
  - d. T cells

RS.59.	The medical term for the congenital condition commonly known as clubfoot is		space created by the fascia that separates groups of muscles.
	a. hallux valgus		a. Chronic fatigue syndrome
	b. rickets		b. Compartment syndrome
	c. spasmodic torticollis		c. Fibromyalgia syndrome
	d. talipes		d. Myofascial pain syndrome
RS.60.	A is a normal scar resulting from the healing of a wound. a. callus	RS.66.	A/An, also known as a <i>boil</i> , is a large, tender, swollen area caused by a staphylo-coccal infection around a hair follicle or sebaceous
	b. cicatrix		gland.
	c. crepitus		a. abscess
	d. keloid		b. carbuncle
RS.61.	The is commonly known as the		c. furuncle
	collar bone.		d. pustule
	a. clavicle b. olecranon	RS.67.	Which term refers to a class of drugs that relieves pain without affecting consciousness?
	c. patella		a. analgesic
	d. sternum		b. barbiturate
RS.62.	are spiral-shaped bacteria that have		c. hypnotic
	flexible walls and are capable of movement.		d. sedative
	a. Bacilli	RS.68.	Fine muscle tremors, a mask-like facial expression,
	b. Spirochetes		and a shuffling gait are all symptoms of the progressive condition known as
	c. Staphylococcus		
	d. Streptococcus		a. multiple sclerosis
RS.63.	A/An is a malignant tumor usually involving the upper shaft of long bones, the pelvis,		b. muscular dystrophy
	or knee.		c. myasthenia gravis
	a. adenocarcinoma	DC CO	d. Parkinson's disease
	b. Hodgkin's lymphoma	KS.69.	, formerly known as <i>blood poison-</i> <i>ing</i> , is a systemic condition caused by the spread of
	c. osteochondroma		microorganisms and their toxins via the circulating
	d. osteosarcoma		blood.
RS.64.	Which of these diseases is transmitted to humans		a. Septicemia b. Botulism
	by mosquito or tick bites?		c. Tetanus
	a. cytomegalovirus		d. Toxoplasmosis
	b. human immunodeficiency virus	RS.70.	During her pregnancy, Ruth had a skin condition
	c. rabies		commonly known as the mask of pregnancy. Th
	d. West Nile virus		medical term for this condition is
RS.65.	involves compression of nerves and		a. chloasma
	blood vessels due to swelling within the enclosed		b. albinism

- c. melanosis
- d. vitiligo
- RS.71. \_\_\_\_\_\_ is caused by the failure of the bones of the limbs to grow to an appropriate length.
  - a. Acromegaly
  - b. Gigantism
  - c. Hyperpituitarism
  - d. Short stature
- RS.72. In a \_\_\_\_\_\_ fracture, one of the bones is crushed.
  - a. comminuted
  - b. compound
  - c. compression
  - d. spiral
- RS.73. The combining form \_\_\_\_\_ means vertebra or vertebral column.
  - a. synovi/o
  - b. spondyl/o
  - c. scoli/o
  - d. splen/o
- RS.74. Which heart chamber receives oxygen-poor blood from all tissues, except the lungs?
  - a. left atrium
  - b. left ventricle
  - c. right atrium
  - d. right ventricle
- RS.75. Which substance is commonly known as good cholesterol?
  - a. high-density lipoprotein cholesterol
  - b. homocysteine
  - c. low-density lipoprotein cholesterol
  - d. triglycerides
- RS.76. Which symbol means less than?
  - a. >
  - b. ≥
  - c. <
  - d. ≤

- RS.77. When medication is placed under the tongue and allowed to dissolve slowly, this is known
  - as \_\_\_\_\_ administration.
  - a. oral
  - b. parenteral
  - c. sublingual
  - d. topical
- RS.78. A sonogram is the image created by \_\_\_\_\_\_.
  - a. computerized tomography
  - b. fluoroscopy
  - c. magnetic resonance imaging (MRI)
  - d. ultrasonography
- RS.79. Which combining form means red?
  - a. **melan/o**
  - b. leuk/o
  - c. erythr/o
  - d. cyan/o
- RS.80. The surgical puncture of the eardrum with a needle to remove fluid or pus from an infected middle ear is known
  - as \_\_\_\_\_
  - a. abdominocentesis
  - b. arthrocentesis
  - c. thoracentesis
  - d. tympanocentesis
- RS.81. The term \_\_\_\_\_\_ describes inflammation of the gallbladder.
  - a. cholecystectomy
  - b. cholecystitis
  - c. cholecystotomy
  - d. cholelithiasis
- RS.82. The term \_\_\_\_\_ means vomiting.
  - a. emesis
  - b. epistaxis
  - c. reflux
  - d. singultus

RS.83.	The bluish discoloration of the skin caused by a lack of adequate oxygen is known as		c. liposuction d. sclerotherapy	
	a. cyanosis b. erythema	RS.90.	The instrument used to view the interior of the ear canal is known as a/an	
	c. jaundice		a. anoscope	
	d. pallor		b. ophthalmoscope	
RS.84.	is a disorder of the adrenal glands		c. otoscope	
	due to excessive production of aldosterone.		d. speculum	
	a. Conn's syndrome	RS.91.	Which condition is breast cancer at its earliest stage	
	b. Crohn's disease		before the cancer has broken through the wall of	
	c. Cushing's syndrome		the milk duct?	
	d. Raynaud's phenomenon		a. ductal carcinoma in situ	
RS.85.	A/An is any substance that the body		b. infiltrating lobular carcinoma	
	regards as being foreign.		c. inflammatory breast cancer	
	a. allergen		d. invasive lobular carcinoma	
	b. antibody	RS.92.	Enlarged and swollen veins at the lower end of the esophagus are known as	
	c. antigen		a. esophageal aneurisms	
	d. immunoglobulin		b. esophageal varices	
RS.86.	Which condition has purple discolorations on the skin due to bleeding underneath the skin? a. dermatosis		c. hemorrhoids	
			d. varicose veins	
	b. pruritus c. purpura	RS.93.	is a progressive autoimmune disorder characterized by scattered patches of demyelination of nerve fibers of the brain and	
	d. suppuration		spinal cord.	
RS.87.	is an excessive fear of spiders.		a. Lupus erythematosus	
	a. Acrophobia		b. Multiple sclerosis	
	b. Agoraphobia		c. Muscular dystrophy	
	c. Arachnophobia		d. Spina bifida	
	d. Claustrophobia	RS.94.	The abdominal region located below the stomach is	
RS.88.	A band of fibrous tissue that holds structures together abnormally is a/an		known as the region. a. epigastric	
	a. adhesion			
	b. ankylosis		b. hypogastric	
	c. contracture		c. left hypochondriac	
	d. ligation		d. umbilical	
RS.89.	Which procedure is performed to treat spider veins?	RS.95.	Which of these sexually transmitted disease is a bacterial infection?	
	a. blepharoplasty		a. acquired immunodeficiency syndrome	
	a. blepharoplasty b. Botox		<ul><li>a. acquired immunodeficiency syndrome</li><li>b. gonorrhea</li></ul>	

- c. genital herpes
- d. trichomoniasis
- RS.96. Narrowing of the opening of the foreskin so that it cannot be retracted to expose the glans penis is known as \_\_\_\_\_\_\_\_.
  - a. balanitis
  - b. Peyronie's disease
  - c. phimosis
  - d. priapism
- RS.97. A/An \_\_\_\_\_\_ is an exfoliative screening biopsy for the detection and diagnosis of conditions of the cervix and surrounding tissues.
  - a. endometrial biopsy
  - b. lymph node dissection
  - c. Papanicolaou test
  - d. sentinel node biopsy
- RS.98. In the field of assisted fertilization, the abbreviation AMA stands for \_\_\_\_\_\_.
  - a. advanced maternal age
  - b. against medical advice
  - c. American Medical Association
  - d. American Mother's Association

- RS.99. The term \_\_\_\_\_\_ describes turning the palm upward or forward.
  - a. circumduction
  - b. pronation
  - c. rotation
  - d. supination
- RS.100. The term \_\_\_\_\_ describes the inflammation of a vein.
  - a. angiitis
  - b. arteritis
  - c. phlebitis
  - d. phlebostenosis

# Review Session Answer Key

RS.1.	D	RS.26.	В	RS.51.	А	RS.76.	С
RS.2.	В	RS.27.	А	RS.52.	С	RS.77.	С
RS.3.	С	RS.28.	D	RS.53.	В	RS.78.	D
RS.4.	С	RS.29.	С	RS.54.	А	RS.79.	С
RS.5.	В	RS.30.	В	RS.55.	D	RS.80.	D
RS.6.	D	RS.31.	D	RS.56.	D	RS.81.	В
RS.7.	В	RS.32.	В	RS.57.	С	RS.82.	А
RS.8.	D	RS.33.	В	RS.58.	В	RS.83.	А
RS.9.	В	RS.34.	D	RS.59.	D	RS.84.	А
RS.10.	В	RS.35.	В	RS.60.	В	RS.85.	С
RS.11.	С	RS.36.	А	RS.61.	А	RS.86.	С
RS.12.	А	RS.37.	С	RS.62.	В	RS.87.	С
RS.13.	С	RS.38.	С	RS.63.	D	RS.88.	А
RS.14.	С	RS.39.	В	RS.64.	D	RS.89.	D
RS.15.	С	RS.40.	А	RS.65.	В	RS.90.	С
RS.16.	В	RS.41.	В	RS.66.	D	RS.91.	А
RS.17.	А	RS.42.	А	RS.67.	А	RS.92.	В
RS.18.	В	RS.43.	А	RS.68.	D	RS.93.	В
RS.19.	В	RS.44.	С	RS.69.	А	RS.94.	В
RS.20.	С	RS.45.	D	RS.70.	А	RS.95.	В
RS.21.	D	RS.46.	А	RS.71.	D	RS.96.	С
RS.22.	А	RS.47.	В	RS.72.	А	RS.97.	С
RS.23.	D	RS.48.	В	RS.73.	В	RS.98.	А
RS.24.	D	RS.49.	В	RS.74.	С	RS.99.	D
RS.25.	С	RS.50.	С	RS.75.	А	RS.100.	С

#### SIMULATED FINAL TEST

- FT.1. The term \_\_\_\_\_\_ describes a torn or ragged wound.
  - a. fissure
  - b. fistula
  - c. laceration
  - d. lesion
- FT.2. The bone and soft tissues that surround and support the teeth are known as the \_\_\_\_\_\_ .
  - a. dentition
  - b. rugae
  - c. gingiva
  - d. periodontium
- FT.3. A chronic condition in which the heart is unable to pump out all of the blood that it receives is known as \_\_\_\_\_\_\_.
  - a. atrial fibrillation
  - b. congestive heart failure
  - c. tachycardia
  - d. ventricular fibrillation
- FT.4. Inflammation of the connective tissues that encloses the spinal cord and brain is known as \_\_\_\_\_\_.
  - a. encephalitis
  - b. encephalopathy
  - c. meningitis
  - d. myelopathy
- FT.5. \_\_\_\_\_\_ is the partial or complete blockage of the small and/or large intestine that is caused by the cessation of intestinal peristalsis.
  - a. Crohn's disease
  - b. Ileus
  - c. Intussusception
  - d. Intestinal obstruction
- FT.6. The term \_\_\_\_\_\_ describes a condition in which the eye does not focus properly because of uneven curvatures of the cornea.
  - a. ametropia
  - b. astigmatism
  - c. ectropion
  - d. entropion

- FT.7. Which term means abnormal softening of the kidney?
  - a. nephromalacia
  - b. nephrosclerosis
  - c. neuromalacia
  - d. neurosclerosis
- FT.8. The term \_\_\_\_\_\_ describes persistent severe burning pain that usually follows an injury to a sensory nerve.
  - a. causalgia
  - b. hyperesthesia
  - c. paresthesia
  - d. peripheral neuropathy
- FT.9. A/An \_\_\_\_\_\_ is performed to reduce the risk of a stroke caused by a disruption of the blood flow to the brain.
  - a. aneurysmectomy
  - b. arteriectomy
  - c. carotid endarterectomy
  - d. coronary artery bypass graft
- FT.10. The term \_\_\_\_\_ means bleeding from the ear.
  - a. barotrauma
  - b. otomycosis
  - c. otopyorrhea
  - d. otorrhagia
- FT.11. The medical term meaning itching is \_\_\_\_\_
  - a. perfusion
  - b. pruritus
  - c. purpura
  - d. suppuration
- FT.12. \_\_\_\_\_\_\_ is a condition characterized by episodes of severe chest pain due to inadequate blood flow to the myocardium.
  - a. Angina
  - b. Claudication
  - c. Cyanosis
  - d. Myocardial infarction

FT.13.	The greenish material that forms the first stools of a newborn is known as	FT.19.	A closed sac associated with a sebaceous gland that contains yellow, fatty material is known as
	a. colostrum		a
	b. lochia		a. comedo
	c. meconium		b. sebaceous cyst
	d. vernix		c. seborrheic dermatitis
FT.14.	A/An is the result of medical		d. seborrheic keratosis
	treatment that yields the exact opposite of nor- mally-expected results.	FT.20.	The term describes the condition commonly known as swollen glands.
	a. drug interaction		a. adenoiditis
	b. paradoxical reaction		b. angiitis
	c. placebo		c. lymphadenitis
	d. potentiation		d. lymphangioma
FT.15.	A is a prediction of the probable course and outcome of a disease or disorder.	FT.21.	A/An is a sudden, violent, involun- tary contraction of one or more muscles.
	a. differential diagnosis		a. adhesion
	b. diagnosis		b. contracture
	c. prognosis		c. spasm
	d. syndrome		d. sprain
FT.16.	is a yellow discoloration of the skin,	FT.22.	is the respiratory disease commonly
	mucous membranes, and the eyes.		known as whooping cough.
	a. Vitiligo		a. Coup
	b. Jaundice		b. Diphtheria
	c. Erythema		c. Emphysema
	d. Albinism		d. Pertussis
FT.17.	A/An occurs at the lower end of the radius when a person tries to break a fall by landing on his or her hands.	FT.23.	The bone disorder of unknown cause that destroys normal bone structure and replaces it with scar-like tissue is known as
	a. Colles' fracture		a. ankylosing spondylitis
	b. comminuted fracture		b. fibrous dysplasia
	c. osteoporotic hip fracture		c. Paget's disease
	d. spiral fracture		d. Wilms tumor
FT.18.	The term describes excessive urination during the night.	FT.24.	is an abnormal lateral curvature of the spine.
	a. nocturia		a. Kyphosis
	b. polydipsia		b. Lordosis
	c. polyuria		c. Lumbago
	d. urinary retention		d. Scoliosis

- FT.25. The surgical creation of an artificial excretory opening between the ileum and the outside of the abdominal wall is a/an \_\_\_\_\_\_\_\_.
  - a. colostomy
  - b. enteropexy
  - c. gastroptosis
  - d. ileostomy
- FT.26. Which examination technique is the visualization of body parts in motion by projecting x-ray images on a luminous fluorescent screen?
  - a. computed tomography
  - b. fluoroscopy
  - c. magnetic resonance imaging
  - d. radiography
- FT.27. As the condition known as \_\_\_\_\_ progresses, the chest sometimes assumes an enlarged barrel shape.
  - a. asthma
  - b. diphtheria
  - c. emphysema
  - d. epistaxis
- FT.28. The term \_\_\_\_\_ means to stop or control bleeding.
  - a. hemorrhage
  - b. hemostasis
  - c. homeostasis
  - d. thrombocytopenia
- FT.29. An accumulation of pus in the fallopian tube is known as \_\_\_\_\_\_.
  - a. leukorrhea
  - b. otopyorrhea
  - c. pyosalpinx
  - d. salpingitis

FT.30. A \_\_\_\_\_\_ is the bruising of brain tissue as a result of a head injury.

- a. cerebral contusion
- b. concussion
- c. hydrocele
- d. meningocele

- FT.31. The term \_\_\_\_\_ means vomiting blood.
  - a. epistaxis
  - b. hemarthrosis
  - c. hematemesis
  - d. hyperemesis

FT.32. \_\_\_\_\_\_ is a diagnostic procedure designed to determine the density of a body part by the sound produced by tapping the surface with the fingers.

- a. Auscultation
- b. Palpation
- c. Percussion
- d. Range of motion
- FT.33. Abnormally rapid, deep breathing resulting in decreased levels of carbon dioxide at the cellular level is known as \_\_\_\_\_\_\_.
  - a. apnea
  - b. dyspnea
  - c. hyperventilation
  - d. hypoventilation
- FT.34. The term \_\_\_\_\_ describes difficult or painful urination.
  - a. dyspepsia
  - b. dysphagia
  - c. dystrophy
  - d. dysuria

FT.35. A \_\_\_\_\_\_ is a false personal belief that is maintained despite obvious proof to the contrary.

- a. delusion
- b. dementia
- c. mania
- d. phobia
- FT.36. In \_\_\_\_\_\_\_, the normal rhythmic contractions of the atria are replaced by rapid irregular twitching of the muscular wall of the heart.
  - a. atrial fibrillation
  - b. bradycardia
  - c. tachycardia
  - d. ventricular fibrillation

FT.37.	The eye condition known as		FT.44.		. is an outbreak of a disease ge geographic area that is
	a. cataracts			possibly worldwide.	
	b. glaucoma			a. endemic	
	c. macular degeneration			b. epidemic	
	d. monochromatism			c. pandemic	
FT 38	is the presence of blood in t	the		d. syndrome	
11.001	seminal fluid.	]	FT.45.	is an	abnormal accumulation of
	a. Azoospermia			serous fluid in the pe	eritoneal cavity.
	b. Hematuria			a. Ascites	
	c. Hemospermia			b. Aerophagia	
	d. Prostatorrhea			c. Melena	
FT.39.	The condition of common changes in the ey	ves that		d. Steatosis	
1 11001	occur with aging is known as		FT.46.		a small, flat, discolored lesion
	a. hyperopia			such as a freckle.	
	b. presbycusis			a. macule	
	c. presbyopia			b. papule	
	d. strabismus			c. plaque	
FT 40	Which body cavity protects the brain?	,	CTC 477	d. vesicle	
1 11101		1	F1.47.		st is used to
	a. anterior			a. confirm an HIV in	
	b. cranial			b. detect hepatitis C	
	c. caudal			c. diagnose Kaposi's	
	d. ventral	,	CT 40	d. test for tuberculos	
FT.41.	A hernia of the bladder through the vaginal	wall is	F1.48.	uterine bleeding at 1	describes excessive both the usual time
	known as a			-	s and at other irregular
	a. cystocele			intervals.	
	b. cystopexy			a. dysmenorrhea	
	c. vaginocele			b. hypermenorrhea	
	d. vesicovaginal fistula			c. menometrorrhagi	а
FT.42.	Which condition of a young child is charac	terized		d. oligomenorrhea	
	by the inability to develop normal social	1	FT.49.		form of sexual dysfunction in
	relationships?			_	ent or curved during erection.
	a. autism			a. Anorchism	
	b. attention deficit disorder			b. Peyronie's disease	9
	c. dyslexia			c. Phimosis	
	d. mental retardation			d. Priapism	
FT.43.	A ringing, buzzing, or roaring sound in one ears is known as	or both l	FT.50.		is an abnormal harsh or d during of auscultation of an
	a. labyrinthitis			a. auscultation	
	b. syncope			b. bruit	
	c. tinnitus			c. rhonchus	
	d. vertigo			d. stridor	

- FT.51. The condition commonly known as wear-and-tear arthritis is \_\_\_\_\_\_.
  - a. gouty arthritis
  - b. osteoarthritis
  - c. rheumatoid arthritis
  - d. spondylosis
- FT.52. The term \_\_\_\_\_ means to free a tendon from adhesions.
  - a. tenodesis
  - b. tenolysis
  - c. tenorrhaphy
  - d. tenoplasty
- FT.53. The malignant condition known as \_\_\_\_\_\_ is distinguished by the presence of Reed-Sternberg cells.
  - a. Hodgkin's lymphoma
  - b. leukemia
  - c. non-Hodgkin's lymphoma
  - d. osteosarcoma
- FT.54. The progressive, degenerative disease characterized by disturbance of structure and function of the liver is \_\_\_\_\_\_\_\_.
  - a. cirrhosis
  - b. hepatitis
  - c. hepatomegaly
  - d. jaundice

FT.55. \_\_\_\_\_\_ removes waste products directly from the bloodstream of patients whose kidneys no longer function.

- a. Diuresis
- b. Epispadias
- c. Hemodialysis
- d. Peritoneal dialysis
- FT.56. The medical term for the condition commonly known as fainting is \_\_\_\_\_\_ .
  - a. comatose
  - b. singultus
  - c. stupor
  - d. syncope

- FT.57. \_\_\_\_\_\_ is a condition in which the oxygen supply is insufficient to a part of the body because of restricted blood flow.
  - a. Angina
  - b. Infarction
  - c. Ischemia
  - d. Perfusion
- FT.58. A collection of blood in the pleural cavity is known as a \_\_\_\_\_\_\_.
  - a. hemophilia
  - b. hemoptysis
  - c. hemostasis
  - d. hemothorax
- FT.59. The return of swallowed food into the mouth is known as \_\_\_\_\_.
  - a. dysphagia
  - b. emesis
  - c. pyrosis
  - d. regurgitation
- FT.60. An inflammation of the lacrimal gland that can be a bacterial, viral, or fungal infection is known
  - a. anisocoria
  - b. dacryoadenitis

as \_\_\_\_\_ .

- c. exophthalmos
- d. hordeolum
- - a. albinism
  - b. cyanosis
  - c. jaundice
  - d. melanosis
- FT.62. The term \_\_\_\_\_ means excessive urination.
  - a. enuresis
  - b. oliguria
  - c. overactive bladder
  - d. polyuria

FT.63. The surgical removal of the gallbladder is known as	c. leptin
a	d. neurohormone
a. cholecystectomy	ET 70. When the body has too much thursid hormone due
b. cholecystostomy	FT.70. When the body has too much thyroid hormone due to taking too much thyroid hormone medication,
c. cholecystotomy	the condition known as develops.
d. choledocholithotomy	a. factitious hyperthyroidism
FT.64. An elevated indicates the presence	b. goiter
of inflammation in the body.	c. myxedema
a. complete blood cell count	d. thyroid storm
b. erythrocyte sedimentation rate	FT.71. A/An is acquired in a hospital or
c. platelet count	clinic setting.
d. total hemoglobin test	a. functional disorder
FT.65. A/An is a groove or crack-like sore	b. iatrogenic illness
or break in the skin.	c. idiopathic disorder
a. abrasion	d. nosocomial infection
b. fissure	
c. laceration	FT.72 is breast cancer at its earliest stage before the cancer has broken through the wall of
d. ulcer	the milk duct.
FT.66. A/An injection is made into the fatty	a. Ductal carcinoma in situ
layer just below the skin.	b. Infiltrating ductal carcinoma
a. intradermal	c. Infiltrating lobular carcinoma
b. intramuscular	d. Inflammatory breast cancer
c. intravenous	FT.73. The term describes an eye disorder
d. subcutaneous	that can develop as a complication of diabetes.
FT.67. The has roles in both the immune	a. diabetic neuropathy
and endocrine systems.	b. diabetic retinopathy
a. pancreas b. pituitary	c. papilledema
c. spleen	d. retinal detachment
d. thymus	FT.74. The physical wasting with the loss of weight and
	muscle mass due to diseases such as advanced
FT.68. The medical term describes an inflammation of the brain.	cancer is known as
a. encephalitis	a. cachexia
b. mastitis	b. anorexia nervosa
c. meningitis	c. bulimia nervosa
d. myelitis	d. malnutrition
FT.69. The hormone secreted by fat cells is known	FT.75. The term means difficulty in
as	swallowing.
a. interstitial cell-stimulating hormone	a. aerophagia
b. growth hormone	b. dyspepsia

- c. dysphagia
- d. eructation
- FT.76. A/An \_\_\_\_\_\_ occurs when a blood vessel in the brain leaks or ruptures.
  - a. cerebral hematoma
  - b. embolism
  - c. hemorrhagic stroke
  - d. ischemic stroke
- FT.77. The hormonal disorder known as \_\_\_\_\_\_ results from the pituitary gland producing too much growth hormone in adults.
  - a. acromegaly
  - b. cretinism
  - c. gigantism
  - d. pituitarism
- FT.78. The term \_\_\_\_\_\_ describes the condition commonly known an ingrown toenail.
  - a. cryptorchidism
  - b. onychocryptosis
  - c. onychomycosis
  - d. priapism
- FT.79. An \_\_\_\_\_\_ is the instrument used to examine the interior of the eye.
  - a. ophtalmoscope
  - b. ophthalmoscope
  - c. opthalmoscope
  - d. opthlmoscope
- FT.80. A/An \_\_\_\_\_\_ is a protrusion of part of the stomach through the esophageal sphincter in the diaphragm.
  - a. esophageal hernia
  - b. esophageal varices
  - c. hiatal hernia
  - d. hiatal varices

- FT.81. An \_\_\_\_\_\_ is a surgical incision made to enlarge the vaginal orifice to facilitate childbirth.
  - a. episiorrhaphy
  - b. episiotomy
  - c. epispadias
  - d. epistaxis
- FT.82. Severe itching of the external female genitalia is known as \_\_\_\_\_\_.
  - a. colpitis
  - b. leukorrhea
  - c. oruritus vulvae
  - d. vaginal candidiasis
- FT.83. \_\_\_\_\_\_ is a urinary problem caused by interference with the normal nerve pathways associated with urination.
  - a. Neurogenic bladder
  - b. Overactive bladder
  - c. Polyuria
  - d. Trigonitis
- FT.84. A/An \_\_\_\_\_\_ is used to enlarge the opening of a canal or body cavity to make it possible to inspect its interior.
  - a. endoscope
  - b. speculum
  - c. sphygmomanometer
  - d. stethoscope
- FT.85. A \_\_\_\_\_\_, also known as *scab*, is a collection of dried serum and cellular debris.
  - a. crust
  - b. nodule
  - c. plaque
  - d. scale
- FT.86. A \_\_\_\_\_\_ is a type of cancer that occurs in blood-making cells found in the red bone marrow.
  - a. carcinoma
  - b. myeloma
  - c. osteochondroma
  - d. sarcoma

FT.87.	can occur when a foreign substance,	FT.93.	Which structure secretes bile?
	such as vomit, is inhaled into the lungs.		a. gallbladder
	a. Aspiration pneumonia		b. liver
	b. Bacterial pneumonia		c. pancreas
	c. Mycoplasma pneumonia		d. spleen
	d. Pneumocystis carinii pneumonia	FT.94.	is the process of recording electrical brain wave activity.
FT.88.	The condition known as, is ankylosis		a. Echoencephalograph
	of the bones of the middle ear that causes a conduc-		b. Electroencephalography
	tive hearing loss.		c. Electromyography
	a. labyrinthitis		d. Electroneuromyography
	<ul><li>b. mastoiditis</li><li>c. osteosclerosis</li></ul>	FT.95.	The suffix means surgical fixation.
	d. otosclerosis		arrhagia
FT.89.	The procedure known as, is the		brrhaphy
	surgical fusion of two bones to stiffen a joint.		c rrhea
	a. arthrodesis		drrhexis
	b. arthrolysis	FT.96.	The eye condition that causes the loss of central
	c. synovectomy	1 110 01	vision, but not total blindness, is known
	d. tenodesis		as
FT.90.	The suffix means rupture.		a. cataracts
	arrhage		b. glaucoma
	b <b>rrhaphy</b>		c. macular degeneration
	crrhea		d. presbyopia
	drrhexis	FT.97.	A/An is performed to remove excess
FT.91.	An abnormal fear of being in narrow or enclosed		skin for the elimination of wrinkles.
	spaces is known as		a. ablation
	a. acrophobia		b. blepharoplasty
	b. agoraphobia		c. rhytidectomy
	c. arachnophobia		d. sclerotherapy
	d. claustrophobia	ET 09	The condition known as describes
FT.92.	is the distortion, or impairment, of voluntary movement such as in a tic or spasm.	11.30.	total paralysis affecting only one side of the body.
	a. Bradykinesia		a. hemiparesis
	b. Dyskinesia		b. hemiplegia
	c. Hyperkinesia		c. paraplegia
	d. Myoclonus		d. quadriplegia

- FT.99. \_\_\_\_\_\_ is a new cancer site that results from the spreading process.
  - a. In situ
  - b. Metabolism
  - c. Metastasis
  - d. Metastasize

- FT.100. Which of these hormone is produced by the pituitary gland?
  - a. adrenocorticotropic hormone
  - b. calcitonin
  - c. cortisol
  - d. epinephrine

# Simulated Medical Terminology Final Test Answer Key

FT.1.	С	FT.26. B	FT.51. B	FT.76. C
FT.2.	D	FT.27. C	FT.52. B	FT.77. A
FT.3.	В	FT.28. B	FT.53. A	FT.78. B
FT.4.	C	FT.29. C	FT.54. A	FT.79. B
FT.5.	B	FT.30. A	FT.55. C	FT.80. C
FT.6.	В	FT.31. C	FT.56. D	FT.81. B
FT.7.	A	FT.32. C	FT.57. C	FT.82. C
FT.8.	A	FT.33. C	FT.58. D	FT.83. A
FT.9.	C	FT.34. D	FT.59. D	FT.84. B
FT.10. FT.11.		FT.35. A	FT.60. B	FT.85. A
		FT.36. A	FT.61. C	FT.86. B
FT.12. FT.13.		FT.37. B	FT.62. C	FT.87. A
FT.14.		FT.38. C	FT.63. A	FT.88. D
FT.15.		FT.39. C	FT.64. B	FT.89. A
FT.16.		FT.40. B	FT.65. B	FT.90. D
FT.17.		FT.41. A	FT.66. D	FT.91. D
FT.18.		FT.42. A	FT.67. D	FT.92. B
FT.19.		FT.43. C	FT.68. A	FT.93. B
FT.20.		FT.44. C	FT.69. C	FT.94. B
FT.21.		FT.45. A	FT.70. A	FT.95. D
FT.22.		FT.46. A	FT.71. D	FT.96. C
FT.23.		FT.47. A	FT.72. A	FT.97. C
FT.23.		FT.48. C	FT.73. B	FT.98. B
FT.24.		FT.49. B	FT.74. A	FT.99. C
1°1,2J.	D	FT.50. B	FT.75. C	FT.100. A

# Prefixes, Combining Forms, and Suffixes

#### **Pertaining to**

-ac	pertaining to
-al	pertaining to
-ar	pertaining to
-ary	pertaining to
-eal	pertaining to
-ical	pertaining to
-ial	pertaining to
-ic	pertaining to
-ine	pertaining to
-ior	pertaining to
-ior -ory	pertaining to pertaining to
	1 0
-ory	pertaining to

#### **Abnormal Conditions**

-ago	abnormal condition, disease
-esis	abnormal condition, disease
-ia	abnormal condition, disease
-iasis	abnormal condition, disease
-ion	condition
-ism	condition, state of
-osis	abnormal condition, disease

### **Noun Endings**

-a	noun ending
-e	noun ending
-um	singular noun ending
-us	singular noun ending
- <b>y</b>	noun ending

А	
a-	no, not, without, away from, negative
-a	noun ending
ab-	away from, negative, absent
abdomin/o	abdomen
-able	capable of, able to
abort/o	premature expulsion of a
	nonviable fetus
abrad/o, abras/o	rub or scrape off
abrupt/o	broken away from
abs-	away from
abscess/o	collection of pus, going away
absorpt/o	suck up, suck in
-ac	pertaining to
acanth/o	spiny, thorny
acetabul/o	acetabulum (hip socket)
-acious	characterized by
acne/o	point or peak
acous/o,	hearing, sound
acoust/o	
acquir/o	get, obtain
acr/o	extremities (hands and feet), top,
	extreme point
acromi/o	acromion, point of shoulder blade
actin/o	light
acu/o	sharp, severe, sudden
acuit/o, acut/o	sharp, sharpness
acust/o, -acusia,	hearing, sense of hearing
-acusis	
ad-	toward, to, in the direction of
aden/o	gland
adenoid/o	adenoids
adhes/o	stick to, cling to
adip/o	fat
adnex/o	bound to
adren/o,	adrenal glands
adrenal/o	
aer/o	air, gas
aesthet/o	sensation, sense of perception
af-	toward, to
affect/o	exert influence on
agglutin/o	clumping, stick together
aggress/o	attack, step forward
-ago	abnormal condition, disease
agor/a	marketplace
-agra	excessive pain, seizure, attack of
	severe pain
-aise	comfort, ease
-al	pertaining to
	-

alb/i, alb/o, albumin/o alg/e, algi/o, alg/o, algesi/o -algesia, -algesic -algia align/o aliment/o all/o, allalopec/o alveol/o ambiambly/o ambul/o, ambulat/o ametr/o -amine amni/o amphamput/o, amputat/o amyl/o anan-, anaan/o -an -ancy andr/o aneurysm/o angi/o angin/o anis/o ankyl/o anomal/o anteanter/o anthrac/o antianxi/o, anxiet/o aort/o ap--apheresis aphth/o apic/o ap-, apoaplast/o aponeur/o

white

albumin, protein

relationship to pain

painful, pain sense

pain, painful condition

bring into line or correct position

to nourish other, different from normal, reversal baldness, mangy alveolus, air sac, small sac both sides, around or about, double dull, dim walk out of proportion nitrogen compound amnion, fetal membrane around, on both sides, doubly cut away, cut off a part of the body starch no, not, without up, apart, backward, excessive anus, ring characteristic of, pertaining to state of relationship to the male aneurysm blood or lymph vessel angina, choking, strangling unequal crooked, bent, stiff irregularity before, in front of before, front coal, coal dust against anxiety, anxious, uneasy aorta toward, to removal ulcer apex separation, away from, opposed, detached defective development, lack of development aponeurosis (type of tendon)

apoplect/o	a stroke
append/o,	appendix
appendic/o	
aqu/i, aqu/o,	water
aque/o	
-ar	pertaining to
arachn/o	spider web, spider
arc/o	bow, arc or arch
-arche	beginning
areat/o	occurring in patches or circum- scribed areas
areol/o	little open space
-aria	connected with
arrect/o	upright, lifted up, raised
arter/o, arteri/o	artery
arthr/o	joint
articul/o	joint
-ary	pertaining to
as-	toward, to
asbest/o	asbestos
-ase	enzyme
aspir/o, aspirat/o	to breathe in
asthen-, -asthenia	weakness, lack of strength
asthmat/o	gasping, choking
astr/o	star, star-shaped
at-	toward, to
atel/o	incomplete, imperfect
ather/o	plaque, fatty substance
athet/o	uncontrolled
atop/o	strange, out of place
atres/i	without an opening
atri/o	atrium
attenuat/o	diluted, weakened
aud-, audi/o,	ear, hearing, the sense of hearing
audit/o	
aur/i, aur/o	ear, hearing
auscult/a,	listen
auscult/o	
aut/o	self
-ax	noun ending
ax/o	axis, main stem
axill/o	armpit
azot/o	urea, nitrogen
D	

# В

bacill/o	rod-shaped bacterium (plural,
	bacteria)
bacteri/o	bacteria (singular, bacterium)
balan/o	glans penis
bar/o	pressure, weight

bartholin/o Bartholin's gland bas/o base, opposite of acid bitwice, double, two bi/o life bifid/o split, divided into two parts bifurcat/o divide or fork into two branches bil/i bile, gall bilirubin/o bilirubin hintwo by two -blast embryonic, immature, formative element blephar/o eyelid borborygm/o rumbling sound brachi/o arm brachyshort bradyslow brev/i, brev/o short bronch/i, bronchi/o, bronchial tube, bronchus bronch/o bronchiol/o bronchiole, bronchiolus brux/o grind bucc/o cheek burs/o bursa, sac of fluid near joint byssin/o cotton dust

# (

cadaver/o calcane/o calc/i calci-, calc/o calcul/o cali/o, calic/o call/i, callos/o calor/i canalicul/o canth/o capill/o capit/o capn/o capsul/o carb/o carbuncl/o carcin/o cardi/o, card/o cari/o carot/o carp/o cartilag/o

dead body, corpse calcaneus, heel bone calcium, lime, the heel calcium stone, little stone cup, calyx hard, hardened and thickened heat little canal or duct corner of the eye hair head carbon dioxide, sooty or smoky appearance little box carbon carbuncle cancerous heart rottenness, decay stupor, sleep wrist bones cartilage, gristle

caruncul/o cat-, cata-, cathcatabol/o cathart/o cathet/o caud/o caus/o, caust/o cauter/o, caut/o cav/i, cav/o cavern/o cec/o -cele celi/o, cel/o cement/o cent--centesis cephal/o, -ceps ceracerebell/o cerebr/o cerumin/o cervic/o cheil/o cheir/o chem./i, chem/o, chemic/o chir/o chlor/o chlorhydr/o chol/e cholangi/o cholecyst/o choledoch/o cholesterol/o chondr/i, chondr/o chord/o chore/o chori/o, chorion/o choroid/o chrom/o, chromat/o chron/o chym/o cib/o cicatric/o -cidal -cide

bit of flesh down, lower, under, downward a breaking down cleansing, purging insert, send down lower part of body, tail burning, burn heat, burn hollow, cave containing hollow spaces cecum hernia, tumor, swelling abdomen, belly cementum, a rough stone hundred surgical puncture to remove fluid head wax cerebellum cerebrum, brain cerumen, earwax neck, cervix (neck of uterus) lip or lips hand drug, chemical hand green hydrochloric acid bile, gall bile duct gallbladder common bile duct cholesterol cartilage spinal cord, cord dance chorion, membrane choroid layer of eye color time to pour, juice meal scar pertaining to killing causing death

cili/o cinecirc/i circulat/o circumcircumcis/o circumscrib/o cirrh/o cis/o clasis, -clast claudicat/o claustr/o clav/i clavicul/o, cleid/o climacter/o clitor/o -clonus clus/o -clysis cocoagul/o, coagulat/o coarct/o, coarctat/o cocc/i, cocc/o, -coccus coccyg/o cochle/o coher/o, cohes/o coit/o col/o coll/a colon/o colp/o column/o comcomat/o comminut/o communic/o compatibil/o conconcav/o concentr/o concept/o conch/o concuss/o condyl/o confus/o

eyelashes, microscopic hair-like projections relationship to movement ring or circle circulate, go around in a circle around, about cutting around confined, limited in space orange-yellow, tawny cut break down limping barrier kev clavicle, collar bone crisis, rung of a ladder clitoris violent action shut or close irrigation, washing together, with clotting, coagulation press together, narrow spherical bacteria coccyx, tailbone spiral, snail, snail shell cling, stick together a coming together colon, large intestine glue colon, large intestine vagina pillar together, with deep sleep break into pieces share, to make common sympathize with together, with hollow condense, intensify, remove excess water become pregnant shell shaken together, violently agitated knuckle, knob confusion, disorder

coni/o conjunctiv/o

consci/o consolid/o constipat/o constrict/o -constriction

contact/o

contagi/o

contaminat/o contine/o, continent/o contracontracept/o contus/o convalesc/o convex/o convolut/o convuls/o copi/o copulat/o cor/o cord/o cordi/o core/o cori/o corne/o coron/o corp/u, corpor/o corpuscul/o cortcortic/o cost/o cox/o crani/o -crasia creatin/o crepit/o, crepitat/o crin/o, -crine cris/o, critic/o -crit cry/o crypt/o cubit/o cuboid/o culd/o cult/o -cusis

hidden

elbow

cube-like

cultivate

hearing

cul-de-sac, blind pouch

dust conjunctiva, joined together, connected aware, awareness become firm or solid pressed together, crowded together draw tightly together narrowing touched, infected infection, unclean, touching of something render unclean by contact, pollute keep in, contain, hold back, restrain against, counter, opposite prevention of conception bruise recover, become strong arched, vaulted coiled, twisted pull together plentiful joining together, linking pupil cord, spinal cord heart pupil skin, leather cornea coronary, crown body little body covering cortex, outer region rib hip, hip joint skull a mixture or blending creatine crackling, rattling secrete turning point to separate cold

cusp/i cutane/o cyan/o cycl/o -cyesis cyst-, -cyst cyst/o cyt/o, -cyte -cytic -cytosis point, pointed flap skin blue ciliary body of eye, cycle pregnancy bladder, bag urinary bladder, cyst, sac of fluid cell pertaining to a cell condition of cells

### D

dacry/o dacryocyst/o dactyl/o dedebrid/e deca-, decidecidu/o decubit/o defec/o, defecat/o defer/o degenerat/o deglutit/o dehisce/o deliri/o delt/o delus/o dem/o -dema demidendr/o dent/i, dent/o depilate/o depress/o derma-, dermat/o, derm/o desic/o -desis deteriorat/o dextr/o didia-

diaphor/o

diastole/o

diaphragmat/o

tear, lacrimal duct (tear duct) lacrimal sac (tear sac) fingers, toes down, lack of, from, not, removal open a wound ten, tenth shedding, falling off lying down free from waste, clear carrying down or out gradual impairment, breakdown, diminished function swallow burst open, split wandering in the mind Greek letter delta, triangular shape delude, mock, cheat people, population swelling (fluid) half branching, resembling a tree tooth, teeth hair removal press down, lower, pressed or sunk down skin drying surgical fixation of bone or joint, to bind, tie together worsening or gradual impairment right side twice, twofold, double through, between, apart, complete sweat

diaphragm, wall across standing apart, expansion

testes, twins, double

divide, distribute

spread out, expand

dissolve, separate

widening, stretching, expanding

negative, apart, absence of

finger or toe

membrane

displacement

cutting apart

widely scattered

stretch apart, expand

tending to increase urine output

double

thirst

far

pour out, spread apart

didym/o diffus/o digest/o digit/o dilat/o, dilatat/o -dilation dilut/o diphther/o dipl/o dips/o, -dipsia disdislocat/o dissect/o disseminat/o dist/o distend/o. distent/o diur/o, diuret/o divert/i domin/o don/o dors/i, dors/o -dote -drome -duct duct/o duoden/i. duoden/o -dural -dynia dys-

turning aside controlling, ruling give back of body what is given to run, running opening to lead, carry duodenum, first part of small intestine pertaining to dura mater pain bad, difficult, or painful

# E

e-

-e

-eal

ec-

ech/o

ecto-

-ectomy

-ectopy

-edema

out of, from noun ending pertaining to out, outside ecchym/o pouring out of juice sound flashing or shining forth eclamps/o, eclampt/o ectasia, -ectasis stretching, dilation, enlargement out, outside surgical removal, cutting out, excision displacement eruption eczemat/o swelling edem-, edemat/o swelling, fluid, tumor

edentul/o efeffect/o effus/o ejaculat/o electr/o eliminat/o ememaciat/o embol/o embry/o -emesis emet/o -emia emmetr/o emolli/o enencephal/o end-, endoendocrin/o enem/o enter/o entoeosin/o epiepidemi/o epididym/o epiglott/o episi/o epithel/i, epitheli/o epithelium equin/o -er erect/o erg/o, -ergy erot/o eruct/o, eructat/o erupt/o erythem/o, erythemat/o erythr/o es--esis esoesophag/o -esthesia, esthesi/o esthet/o estr/o ethm/o eti/o cause eugood, normal, well, or easy

without teeth out bring about a response, activate pouring out throw or hurl out electricity, electric expel from the body in wasted by disease something inserted or thrown in fertilized ovum, embryo vomiting vomit blood, blood condition in proper measure make soft. soften in, within, into brain in, within, inside secrete within end in, inject small intestine within red. rosv above, upon, on among the people, an epidemic epididymis epiglottis vulva pertaining to a horse one who upright work sexual love belch forth break out, burst forth flushed. redness red out of, outside, away from abnormal condition, disease inward esophagus sensation, feeling feeling, nervous sensation, sense of perception female sieve

-eurysm
evacu/o, evacuat/o
ex-
exacerbat/o
exanthemat/o
excis/o
excori/o, excoriat/o
excret/o
excruciat/o
exhal/o, exhalat/o
exo-
exocrin/o
expector/o
expir/o, expirat/o
exstroph/o
extern/o
extra-
extreme/o,
extremit/o
extrins/o
exud/o, exudat/o

# F

faci/o -facient fasci/o fascicul/o fatal/o fauc/i febr/i fec/i, fec/o femor/o fenestr/o fer/o -ferent -ferous fertil/o fet/i, fet/o fibr/o fibrill/o fibrin/o fibros/o fibul/o -fic, fic/o -fication -fida filtr/o, filtrat/o fimbri/o fiss/o, fissur/o fistul/o

widening empty out out of, outside, away from aggravate, irritate rash cutting out abrade or scratch separate, discharge intense pain, agony breathe out out of, outside, away from secrete out of cough up breathe out turned or twisted out outside, outer on the outside, beyond, outside extremity, outermost

from the outside, contained outside to sweat out

#### face. form making, producing fascia, fibrous band little bundle pertaining to fate, death narrow pass, throat fever dregs, sediment, waste femur, thigh bone window bear, carry carrying bearing, carrying, producing fertile, fruitful, productive fetus, unborn child fiber muscular twitching fibrin, fibers, threads of a clot fibrous connective tissue fibula making, producing, forming process of making split filter, to strain through fringe crack, split, cleft tube or pipe

flat/o flex/o flu/o fluor/o foc/o foll/i follicul/o foramin/o fore--form, form/o fornic/o foss/o fove/o fract/o fren/o frigid/o front/o -fuge funct/o, function/o fund/o fung/i furc/o furuncul/o -fusion

#### flatus, breaking wind, rectal gas bend flow glowing, luminous focus, point bag, sac follicle, small sac opening, foramen before, in front of resembling, in the shape of arch, vault, brothel ditch, shallow depression pit break, broken device that limits movement cold forehead, brow to drive away perform, function bottom, base, ground fungus forking, branching furunculus, a boil, an infection pour

#### G

galact/o gamet/o gangli/o, ganglion/o gangren/o gastr/o gastrocnemi/o gemin/o gen-, gen/o, -gen -gene -genic, -genesis genit/o -genous ger/i germin/o geront/o gest/o, gestat/o gigant/o gingiv/o glauc/o glen/o gli/o

milk wife or husband, egg or sperm ganglion eating sore, gangrene stomach, belly gastrocnemius, calf muscle twin, double producing, forming production, origin, formation creation, reproduction produced by, birth, reproductive organs producing old age bud, sprout, germ old age bear, carry young or offspring giant, very large gingival tissue, gums gray socket or pit neurologic tissue, supportive tissue of nervous system

globin/o, -globulin	protein
globul/o	little ball
glomerul/o	glomerulus
gloss/o	tongue
glott/i, glott/o	back of the tongue
gluc/o	glucose, sugar
glute/o	buttocks
glyc/o, glycos/o	glucose, sugar
glycer/o	sweet
glycogen/o	glycogen, animal starch
gnath/o	jaw
-gnosia	knowledge, to know
-gog, -gogue	make flow
goitr/o	goiter, enlargement of the thyroid
	gland
gon/e, gon/o	seed
gonad/o	gonad, sex glands
goni/o	angle
gracil/o	slender
grad/i	move, go, step, walk
-grade	go
-gram	a picture or record
granul/o	granule(s)
-graph	a picture or record, machine for
	recording record
-graphy	the process of producing a picture
	or record
gravid/o	pregnancy
-gravida	pregnant
gynec/o	woman, female
gyr/o	turning, folding

# Η

hal/o, halit/o breath halluc/o great or large toe hallucin/o hallucination, to wander in the mind hem/e deep red iron-containing pigment hem/o, hemat/o blood, relating to the blood hemihalf hemoglobin hemoglobin/o hepat/o liver hered/o, heredit/o inherited, inheritance hernia herni/o herpet/o creeping heter/o other, different -hexia habit hiat/o opening hidr/o sweat hil/o hilum, notch or opening from a body part

hirsut/o hairy, rough hist/o, histi/o tissue all same, like, alike sameness, unchanging, constant hormon/o hormone humer/o humerus (upper arm bone) hydr/o, hydrarelating to water healthful hygien/o hymen/o hymen, a membrane excessive, increased deficient, decreased sleep deficient, decreased

uterus

holo-

hom/o

home/o

hyper-

hyphypn/o

hypohyster/o

-ia	abnormal condition, disease, plural
	of -ium
-ial	pertaining to
-ian	specialist
-iasis	abnormal condition, disease
iatr/o	physician, treatment
-iatrics	field of medicine, healing
-iatrist	specialist
-iatry	field of medicine
-ible	capable of, able to
-ic	pertaining to
ichthy/o	dry, scaly
-ician	specialist
icter/o	jaundice
idi/o	peculiar to the individual or organ, one, distinct
-iferous	bearing, carrying, producing
-ific	making, producing
-iform	shaped or formed like, resembling
-igo	attack, diseased condition
-ile	capable of
ile/o	ileum, small intestine
ili/o	ilium, hip bone
illusi/o	deception
im-	not
immune/o	immune, protection, safe
impact/o	pushed against, wedged against, packed
impress/o	pressing into
impuls/o	pressure or pushing force, drive,
	urging on
in-	in, into, not, without
incis/o	cutting into

incubat/o	incubation, h
indurat/o	hardened
-ine	pertaining to
infarct/o	filled in, stuff
infect/o	infected, tain
infer/o	below, benea
infest/o	attack, assail,
inflammat/o	flame within,
infra-	below, benea
infundibul/o	funnel
ingest/o	carry or pour
inguin/o	groin
inhal/o, inhalat/o	breathe in
inject/o	to force or th
innominat/o	unnamed, na
inocul/o	implant, intro
insipid/o	tasteless
inspir/o, inspirat/o	breathe in
insul/o	island
insulin/o	insulin
intact/o	untouched, v
inter-	between, am
intermitt/o	not continuo
intern/o	within, inner
interstiti/o	the space bet
intestin/o	intestine
intim/o	innermost
intoxic/o	put poison in
intra-	within, inside
intrins/o	contained wi
intro-	within, into,
introit/o	entrance or p
intussuscept/o	take up or re
involut/o	rolled up, cu
iod/o	iodine
-ion	action, proce
ion/o	ion, to wande
-ior	pertaining to
ipsi-	same
ir-	in
-is	noun ending
ir/i, ir/o,	iris, colored p
irid/o, irit/o	
is/o	same, equal
isch/o	to hold back
ischi/o	ischium
-ism	condition, sta
iso-	equal
-ist	a person who
-isy	noun ending
	Ũ

ncubation, hatching ardened ertaining to illed in, stuffed nfected, tainted elow, beneath ttack, assail, molest lame within, set on fire elow, beneath, inferior to unnel arry or pour in roin reathe in o force or throw in innamed, nameless mplant, introduce asteless reathe in sland nsulin intouched, whole etween, among ot continuous vithin, inner he space between things ntestine nnermost ut poison in vithin, inside ontained within vithin, into, inside ntrance or passage ake up or receive within olled up, curled inward odine ction, process, state or condition on, to wander ertaining to ame n oun ending ris, colored part of eye ame, equal o hold back schium ondition, state of qual person who practices, specialist

-iumstructure-iveperforms-izeto make,	, tends toward to treat
J	
jejun/o jejunum jugul/o throat juxta- beside, r	ear, nearby

### Κ

kal/i	potassium
kary/o	nucleus, nut
kata-, kath-	down
kel/o	growth, tumor
kera-	horn, hardness
kerat/o	horny, hard, cornea
ket/o, keton/o	ketones, acetones
kines/o, kinesi/o,	movement
-kinesia	
-kinesis	motion
klept/o	to steal
koil/o	hollow or concave
kraur/o	dry
kyph/o	bent, hump

labi/o lip labyrinth/o maze, labyrinth, the inner ear lacer/o, lacerat/o torn, mangled lacrim/o tear, tear duct, lacrimal duct lact/i, lact/o milk lactat/o secrete milk lamin/o lamina lapar/o abdomen, abdominal wall slip, fall, slide laps/o -lapse to slide, fall, sag larynx, throat laryng/o lat/i, lat/o broad side later/o wash, bathe lav/o, lavat/o lax/o, laxat/o loosen, relax leiomy/o smooth (visceral) muscle lemm/o husk, peel, bark -lemma sheath, covering lent/i the lens of the eye

lens

seizure

thin, slender

small. soft

raise, lift up

word, phrase

ligament

tongue

fat, lipid

slipping

place

light

moon

wolf

vellow

to slide

lymph gland

lymph vessel

crescent

study of

stone, calculus

presence of stones

long-lived, long life

lower back, loin

curve, swayback bent

lymph, lymphatic tissue

destruction, loosening

to reduce, destroy

breakdown, separation, setting free,

agent that causes lysis or loosening

childbirth, confinement

white

to seize, take hold of

drowsiness, oblivion

binding or tying off

lenticul/o

-lepsy lept/o -leptic leptoletharg/o leuk/o lev/o, levat/o lex/o, -lexia libid/o, libidin/o ligament/o ligat/o lingu/o lipid/o, lip/o -listhesis lith/o, -lith lithiasis lob/i. lob/o loc/o loch/i -logy longev/o lord/o lumb/o lumin/o lun/o. lunat/o lunul/o lup/i, lup/o lute/o lux/o lymph/o lymphaden/o lymphangi/o -lysis -lyst

-lytic

### M

macrolarge, abnormal size or length, long macul/o spot magn/o great, large major/o larger malbad, poor, evil -malacia abnormal softening malign/o bad. evil malle/o malleus. hammer malleol/o malleolus, little hammer

shaped like a lens, pertaining to a mamm/o man/i man/i, man/o mandibul/o -mania manipul/o manubri/o masset/o mast/o mastic/o, sexual drive, desire, passion masticat/o mastoid/o matern/o matur/o maxill/o maxim/o meat/o medi/o lobe, well-defined part of an organ mediastin/o medic/o medicat/o medull/o -megaly mei/o melan/o mellit/o men/o

mega-, megal/o membran/o mening/o, meningi/o menisc/o mens/o menstru/o, menstruat/o ment/o mesmesenter/o mesi/o meso meta-

metabol/o metacarp/o metatars/o

-meter metr/i, metr/o, metri/o

breast madness, rage hand mandible, lower jaw obsessive preoccupation use of hands handle chew breast chew mastoid process maternal. of a mother ripe maxilla (upper jaw) largest, greatest opening or passageway middle mediastinum, middle medicine, physician, healing medication, healing medulla (inner section), middle, soft. marrow large, great enlargement less. meiosis black, dark honey, honeyed membrane, thin skin menstruation, menses membranes, meninges meniscus, crescent

menstruate, menstruation, menses occurring monthly

mind, chin middle mesentery middle, median plane middle change, beyond, subsequent to, behind, after or next change metacarpals, bones of the hand bones of the foot between the tarsus and toes measure, instrument used to measure uterus

-metrist -metry micr/o, micromictur/o, micturit/o midmidsagitt/o milli--mimetic mineral/o minim/o minor/o mio--mission mit/o mitr/o mobil/o monil/i monomorbid/o moribund/o morph/o mort/i, mort/o, mort/u mortal/i mot/o, motil/o mu/o muc/o, mucos/o multimuscul/o mut/a mut/o mutagen/o my/o myc/e, myc/o mydri/o mydrias/i mvel/o myocardi/o myom/o myos/o miring/o myx/o, myxa-

### Ν

nar/i narc/o nas/i, nas/o nat/i

one who measures to measure small urinate middle from front to back, at the middle one-thousandth mimic, copy mineral smallest, least smaller smaller. less to send a thread a miter, having two points on top capable of moving string of beads, genus of parasitic mold or fungus one, single disease, sickness dving shape, form death, dead pertaining to death, subject to death motion, movement close, shut mucus many, much muscle genetic change unable to speak, inarticulate causing genetic change muscle fungus

fungus wide dilation of the pupil spinal cord, bone marrow myocardium, heart muscle muscle tumor muscle tympanic membrane, eardrum mucus

nostril numbness, stupor nose birth

natr/o nause/o necr/o -necrosis neo-, ne/o nephr/o nerv/o, neur/i, neur/o neutr/o nev/o nid/o niter-, nitronoct/i nod/o nodul/o nom/o nonnornorm/o nuch/o nucle/o nucleol/o nullinumer/o nunci/o nutri/o, nutrit/o nyct/o, nyctal/o

sodium nausea, seasickness death tissue death new, strange kidney nerve, nerve tissue neither, neutral birthmark, mole next nitrogen night knot, swelling little knot law, control no chemical compound normal or usual the nape nucleus little nucleus, nucleolus none number, count messenger nourishment, food, nourish, feed night

### C

obobes/o obliqu/o oblongat/o obstetr/i, obstetr/o occipit/o occlud/o, occlus/o occult/o ocul/o odont/o -oid -ole olecran/o olfact/o olig/o -ologist -ology -oma om/o oment/o omphal/o

against obese, extremely fat slanted, sideways oblong, elongated midwife, one who stands to receive back of the skull, occiput shut, close up hidden, concealed eye tooth like, resembling little, small elbow, olecranon smell, sense of smell scanty, few specialist the science or study of tumor, neoplasm shoulder omentum, fat umbilical cord, the navel

onc/o -one onych/o 0/0, 00/0 oophor/o opac/o, opacit/o -opaque oper/o, operat/o opercul/o ophthalm/o -opia opisth/o -opsia, -opsis, -opsy opt/i, opt/o, optic/o or/o orbit/o orch/o, orchid/o, orchi/o -orexia organ/o orgasm/o orth/o -ory OS--ose -osis osm/o -osmia oss/e. oss/i ossicul/o oste/o, ost/o -ostomy -ostosis ot/o -otia -otomy ov/i, ov/o ovari/o ovul/o ox/i, ox/o, ox/y -oxia oxid/o oxy/o

tumor hormone fingernail or toenail egg ovary shaded, dark, impenetrable to light obscure perform, operate, work cover or lid eye, vision vision condition backward vision. view of eye, vision mouth, oral cavity orbit, bony cavity or socket testicles, testis, testes appetite organ swell, be excited

straight, normal, correct pertaining to mouth, bone full of, pertaining to, sugar abnormal condition, disease pushing, thrusting smell, odor bone ossicle (small bone) bone surgically creating an opening condition of bone ear, hearing ear condition cutting, surgical incision egg, ovum ovary egg oxygen oxygen condition containing oxygen the presence of oxygen in a compound

### Ρ

pachypalat/o heavy, thick palate, roof of mouth pall/o, pallid/o palliat/o palm/o palpat/o palpebr/o palpit/o panpancreat/o papill/i, papill/o papul/o par-, parapar/o -para paralys/o, paralyt/o parasit/o parathyroid/o pares/i -paresi paret/o -pareunia pariet/o parotid/o -parous paroxysm/o -partum, parturit/o childbirth, labor patell/a, patell/o path/o, -pathy paus/o -pause pector/o ped/o pedi/a pedicul/o pelv/i, pelv/o pen/i pend/o -penia peps/i, -pepsia, pept/o perpercept/o percuss/o periperine/o peristals/o, peristalt/o peritone/o perme/o

pale, lacking or drained of color cloaked, hidden palm of the hand touch, feel, stroke evelid throbbing, quivering all, entire, every pancreas nipple-like pimple beside, near, beyond, abnormal, apart from, opposite, along side of to bear, bring forth, labor to give birth disable parasite parathyroid glands to disable partial or incomplete paralysis to disable sexual intercourse wall parotid gland having borne one or more children sudden attack patella, kneecap disease, suffering, feeling, emotion cessation, stopping stopping chest child. foot child louse (singular), lice (plural) pelvic bone, pelvic cavity, hip penis to hang deficiency, lack, too few digest, digestion excessive, through become aware, perceive strike, tap, beat surrounding, around perineum constrict around

peritoneum to pass or go through

destructive, harmful -plasm formative material of cells pernici/o something molded or formed perone/o fibula plasm/o perspiration -plastic pertaining to formation perspir/o intensive cough surgical repair pertuss/i -plasty petechi/o skin spot ple/o more, many surgical fixation paralysis, stroke -pexy -plegia lens of eye one affected with paralysis -plegic phac/o eat, swallow pleura, side of the body phag/o pleur/o a cell that destroys, eat, swallow -phage plex/o plexus, network fold or ridge -phagia eating, swallowing plic/o breath, breathing phak/o lens of eye pne/ophalanges, finger and toe breathing phalang/o -pnea pertaining to breathing phall/i, phill/o penis -pneic pharmac/o, drug lung, air pneum/o, pneumon/o pharmaceut/o pharyng/o throat, pharynx foot pod/o phas/o speech -poiesis formation, to make -phasia speak or speech poikil/o varied, irregular phe/o dusky pol/o extreme pher/o to bear or carry poli/o gray matter of brain and spinal cord -pheresis removal pollic/o thumb phil/o, -phil, attraction to, like, love polymany -philia polyp/o polyp, small growth phleb/o vein pont/o pons (a part of the brain), bridge thick mucus phlegm/o poplit/o back of the knee phob/o, -phobia abnormal fear por/o pore, small opening phon/o, -phonia sound. voice -porosis lessening in density, phor/o carry, bear, movement porous condition -phoresis carrying, transmission port/i gate, door to bear, carry, feeling, mental state after, behind -phoria postbehind, toward the back phot/o light poster/o diaphragm, mind phren/o potent/o powerful -phthisis wasting away pract/i, practic/o practice, pursue an occupation protective, preventive prandi/o, -prandial meal -phylactic -phylaxis protection -praxia action, condition concerning the nature, physical performance of movements physi/o, physic/o -physis to grow -praxis act, activity, practice use plant before, in front of phyt/o, -phyte prepigment/o pigment, color early, premature precoc/i pil/i, pil/o hair pregn/o pregnant, full of pineal/o pineal gland prematur/o too early, untimely pinn/i external ear, auricle preputi/o foreskin, prepuce pituit/o, pituitar/o pituitary gland presby/o old age plac/o flat plate or patch press/o press, draw placent/o placenta, round flat cake priap/o penis plak/o, -plakia plaque, plate, thin flat layer or scale primifirst flat before, in behalf of plan/o proplant/i, plant/o sole of foot process/o going forth plas/i, plas/o, development, growth, formation procident/o fall down or forward -plasia procreat/o reproduce

anus and rectum

bent forward

prostate gland

addition, appendage

before

first

near

false

mind

a fall

saliva

lung

pupil

purple

pus-filled

fever, fire

infected pimple

pyramid-shaped

renal pelvis, bowl of kidney

pylorus, pyloric sphincter

pus

pus

spitting

ripe age, adult

childbearing, labor

beat, beating, striking

sting, prick, puncture

pudendum

fleshy, pulpy

protein

itching

itch, itching

droop, sag, prolapse, fall

pubis, part of hip bone

running ahead, precursor

reproduce, bear offspring

proct/o prodrom/o product/o prolaps/o prolifer/o pron/o, pronat/o prosprostat/o prosth/o, prosthet/o prot/o, prote/o protein/o proxim/o prurit/o pseud/o psor/i, psor/o psych/o ptomat/o -ptosis -ptyal/o -ptysis pub/o pubert/o pudend/o puerper/i pulm/o, pulmon/o pulpos/o puls/o punct/o pupill/o pur/o purpur/o purul/o pustul/o py/o pyel/o pylor/o pyr/o, pyret/o pyramid/o

quadr/i, quadr/o four

### R

rabi/o madness, rage rachi/o spinal column, vertebrae radi/o radiation, x-rays, radius (lateral lower arm bone)

radiat/o radicul/o lead forward, yield, produce raph/o fall downward, slide forward rerecept/o recipi/o rect/o recticul/o recuperat/o reduct/o refract/o regurgit/o remiss/o ren/o restor/o resuscit/o retent/o reticul/o retin/o retract/o retrorhabd/o rhabdomy/o rheum/o, rheumat/o rhin/o rhiz/o rhonc/o rhythm/o rhytid/o rigid/o ris/o roentgen/o rotat/o -rrhage, -rrhagia -rrhaphy -rrhea -rrhexis ruberug/o

# S

sacc/i, sacc/o sacchar/o sacr/o saliv/o salping/o

giving off rays or radiant energy nerve root seam, suture back, again receive, receiver receive, take to oneself rectum, straight network recover, regain health bring back together bend back, turn aside flood or gush back give up, let go, relax kidney rebuild, put back, restore revive hold back network retina. net draw back or in behind, backward, back of rod, rod-shaped striated muscle watery flow, subject to flow nose root snore, snoring rhythm wrinkle stiff laugh x-ray rotate, revolve bleeding, abnormal excessive fluid discharge surgical suturing flow or discharge rupture red

sac sugar sacrum saliva uterine (fallopian) tube, auditory (eustachian) tube

wrinkle, fold

-salpinx	uterine
san/o	sound,
sangu/i, sanguin/o	blood
sanit/o	soundr
saphen/o	clear, a
sapr/o	decayiı
sarc/o	flesh, c
scalp/o	carve, s
scapul/o	scapula
schiz/o	divisio
scintill/o	spark
scirrh/o	hard
scler/o	sclera,
-sclerosis	abnorn
scoli/o	curved
-scope	instrun
-scopic	pertain
-scopy	visual e
scot/o	darkne
scrib/o, script/o	write
scrot/o	bag or
seb/o	sebum
secret/o	produc
sect/o, secti/o	cut, cu
segment/o	pieces
sell/o	saddle
semi-	half
semin/i	semen,
sen/i	old
senesc/o	grow o
senil/o	old age
sens/i	feeling,
sensitiv/o	sensitiv
seps/o	infectio
sept/o	infectio
ser/o	serum
seros/o	serous
sial/o	saliva
sialaden/o	salivary
sider/o	iron
sigm/o	Greek
sigmoid/o	sigmoi
silic/o	glass
sin/o, sin/u	hollow
sinistr/o	left, lef
sinus/o	sinus
-sis	abnorn
sit/u	place
skelet/o	skeleto
soci/o	compa
5001/ U	compa

e (fallopian) tube healthy, sane ness, health apparent, manifest ing, rotten connective tissue scrape la, shoulder blade on, split white of eye, hard mal hardening l, bent ment for visual examination ning to visual examination examination ess pouch ce, separate out itting n, seed, sperm old e g, sensation ve to, affected by on on, partition ry gland letter sigma id colon v, sinus ft side mal condition, disease on panion, fellow being

aal	adution
-sol	solution
solut/o, solv/o	loosened, dissolved
soma-, somat/o	body
somn/i, somn/o	sleep
son/o	sound
sopor/o	sleep
spad/o	draw off, draw
-spasm, spasmod/o	sudden involuntary contraction, tightening, or cramping
spec/i	look at, a kind or sort
specul/o	mirror
-	sperm, spermatozoa, seed
sphen/o	sphenoid bone, wedge
-	round, sphere, ball
spher/o	_
sphincter/o	tight band
sphygm/o	pulse
spin/o	spine, backbone
spir/o	to breathe
spirill/o	little coil
spirochet/o	coiled microorganism
splen/o	spleen
spondyl/o	vertebrae, vertebral column, backbone
spontane/o	unexplained, of one's own accord
spor/o	seed, spore
sput/o	sputum, spit
squam/o	scale
-stalsis	contraction, constriction
staped/o, stapedi/o	stapes (middle ear bone)
staphyl/o	clusters, bunch of grapes
-stasis, -static	control, maintenance of a constant
,	level
steat/o	fat, lipid, sebum
sten/o	narrowing, contracted
-stenosis	abnormal narrowing
ster/o	solid structure
stere/o	solid, three-dimensional
steril/i	sterile
stern/o	sternum, the breastbone
stert/o	snore, snoring
steth/o	chest
-sthenia	strength
stigmat/o	point, spot
stimul/o	goad, prick, incite
stol/o	send or place
stom/o, stomat/o	mouth, oral cavity
-stomosis, -stomy	furnish with a mouth or outlet, new
	opening
strab/i	squint, squint-eyed
strat/i	layer

strept/o twisted chain striat/o stripe, furrow, groove stricnarrowing strict/o draw tightly together, bind or tie strid/o harsh sound stup/e benumbed, stunned pen, pointed instrument styl/o under, less, below subsubluxat/o partial dislocation sucr/o sugar sudor/i sweat suffoc/o, suffocat/o choke, strangle sulc/o furrow, groove super-, super/o above, excessive, higher than superflu/o overflowing, excessive supin/o lying on the back supinat/o bend backward, place on the back suppress/o press down suppur/o, to form pus suppurate/o supraabove, upper, excessive supraren/o above or on the kidney, suprarenal gland -surgery operative procedure sutur/o stitch, seam symwith, together, joined together symptomat/o falling together, symptom syntogether, with, union, association point of contact synaps/o, synapt/o to cut short, cut off syncop/o surgical fixation of vertebrae -syndesis syndesm/o ligament syndrom/o running together synovial membrane, synovial fluid synovi/o, synov/o syphil/i, syphil/o syphilis syring/o tube system/o, body system systemat/o systol/o contraction

# Т

tachy-fast, rapidtact/itouchtalip/ofoot and ankle deformitytars/otarsus (ankle bone), instep, edge of<br/>the eyelidtax/ocoordination, ordertechn/o, techni/oskilltectori/ocovering, roof-like

tele/o tempor/o ten/o, tend/o tenac/i tendin/o tens/o terat/o termin/o test/i. test/o tetan/o tetrathalam/o thalass/o thanas/o, thanat/o the/o thec/o thel/o therap/o, therapeut/o therm/o thiothora/o, thorac/o -thorax thromb/o thym/o -thymia -thymic thyr/o, thyroid/o tibi/o -tic tine/o tinnit/o -tion toc/o, -tocia, -tocin tom/o -tome -tomy ton/o tone/o tonsill/o top/o tors/o tort/i tox/o, toxic/o trabecul/o trache/i, trache/o trachel-

distant, far temporal bone, temple tendon, stretch out, extend, strain holding fast, sticky tendon stretch out, extend, strain malformed fetus end, limit testicle, testis rigid, tense four thalamus, inner room sea death put, place sheath nipple treatment heat sulfur chest chest, pleural cavity clot thymus gland, soul a state of mind pertaining to the mind, relating to the thymus gland thyroid gland tibia (shin bone) pertaining to gnawing worm, ringworm ringing, buzzing, tinkling process, state or quality of labor. birth cut, section, slice instrument to cut process of cutting tension, tone, stretching to stretch tonsil, throat place, position, location twist, rotate twisted poison, poisonous little beam marked with cross bars or beams trachea, windpipe neck

tract/o draw, pull, path, bundle of nerve fibers tranquil/o quiet, calm, tranquil transacross, through transfus/o pour across, transfer transit/o changing transvers/o across, crosswise traumat/o injury trem/o shaking, trembling tremul/o fine tremor or shaking treponem/o coiled, turning microbe three tritrich/o hair trigon/o trigone -tripsy to crush instrument for crushing -trite trop/o, -tropia turn, change troph/o, -trophy development, nourishment -tropic having an affinity for to stimulate, act on -tropin tub/i, tub/o tube, pipe tubercul/o little knot, swelling tunic/o covering, cloak, sheath turbinat/o coiled, spiral shaped tuss/i cough tympan/o tympanic membrane, eardrum -type classification, picture

# U

-ula	small, little
-ule	small one
ulcer/o	sore, ulcer
uln/o	ulna (medial lower arm bone)
ultra-	beyond, excess
-um	singular noun ending
umbilic/o	navel
un-	not
ungu/o	nail
uni-	one
ur/o	urine, urinary tract
-uresis	urination
ureter/o	ureter
urethr/o	urethra
urg/o	press, push
-uria	urination, urine
urin/o	urine or urinary organs
urtic/o	nettle, rash, hives
-us	thing, singular noun ending
uter/i, uter/o	uterus

#### uve/o uvul/o

iris, choroid, ciliary body, uveal tract uvula, little grape

#### V

V	
vaccin/i, vaccin/o	vaccine
vacu/o	empty
vag/o	vagus nerve, wandering
vagin/o	vagina
valg/o	bent or twisted outward
valv/o, valvul/o	valve
var/o	bent or twisted inward
varic/o	varicose veins, swollen or dilated
	vein
vas/o	vas deferens, vessel
vascul/o	blood vessel, little vessel
vast/o	vast, great, extensive
vect/o	carry, convey
ven/o	vein
vener/o	sexual intercourse
venter-	abdomen
ventilat/o	expose to air, fan
ventr/o	in front, belly side of body
ventricul/o	ventricle of brain or heart, small
	chamber
venul/o	venule, small vein
verg/o	twist, incline
verm/i	worm
verruc/o	wart
-verse, -version	to turn
vers/o, vert/o	turn
vertebr/o	vertebra, backbone
vertig/o,	whirling round
vertigin/o	
vesic/o	urinary bladder
vesicul/o	seminal vesicle, blister, little bladder
vestibul/o	entrance, vestibule
vi/o	force
vill/i	shaggy hair, tuft of hair
vir/o	poison, virus
viril/o	masculine, manly
vis/o	seeing, sight
visc/o	sticky
viscer/o	viscera, internal organ
viscos/o	sticky
vit/a, vit/o	life
viti/o	blemish, defect
vitre/o	glassy, made of glass
voc/i	voice
vol/o	palm or sole

#### 514 APPENDIX A

volv/o vulgar/i vulv/o	roll, turn common vulva, covering	-y	noun ending	
X xanth/o	yellow	Z		
xen/o	strange, foreign	zo/o	animal life	
xer/o	dry	zygomat/o	cheek bone, yoke	
xiph/i, xiph/o	sword	zygot/o	joined together	

Reminders about abbreviations: (1) An abbreviation can have several meanings. (2) A term can have several abbreviations. When in doubt, always verify the meaning of the abbreviation!

### Α

· · ·		
A2 or A <sub>2</sub>	aortic valve closure	
Α	abnormal; adult; age; allergy; anaphylaxis;	
	anesthesia; anterior; antibody; auscultation	
a	accommodation; acid	
aa	amino acid	
AA, AC	alopecia areata; asthma; asthmatic	
AAA	abdominal aortic aneurysm	
AAL	anterior axillary line	
AAV	adeno-associated virus	
A&B	apnea and bradycardia	
A/B	acid-base ratio	
AB, Ab,	abortion	
ab		
AB, Abnl,	abnormal	
abn		
Ab	antibody	
ABC	aspiration, biopsy, cytology	
Abd,	abdomen	
Abdo		
ABE	acute bacterial endocarditis	
ABG	arterial blood gases	
ABP	arterial blood pressure	
ABR	auditory brainstem response	
abx	antibiotics	
ac	acute	
AC, ac	anticoagulant; before meals	
acc	accident; accommodation	

# **A**BBREVIATIONS AND THEIR **M**EANINGS

ACD	absolute cardiac dullness; acid-citrate-dex-
	trose; anterior chest diameter; area of
	cardiac disease
ACE	acute care of the elderly; aerobic chair
	exercises; angiotensin-converting enzyme
ACG	angiocardiogram; angiocardiography; apex cardiogram
ACH	adrenocortical hormone
ACL	anterior cruciate ligament
ACLS	advanced cardiac life support
ACT	activated coagulation time; anticoagulant
	therapy
ACTH	adrenocorticotropic hormone
ACU	acute care unit; ambulatory care unit
ACVD	acute cardiovascular disease
AD	admitting diagnosis; advanced directive; after
	discharge; Alzheimer's disease; right ear
ADC	AIDS dementia complex
ADD	attention deficit disorder
ADE	acute disseminated encephalitis; adverse
	drug event
ADH	adhesion; antidiuretic hormone
ADHD	attention deficit hyperactivity disorder
ADL	activities of daily life; activities of daily living
ad lib	as desired
adm	admission
ADR	adverse drug reaction
ADS	antibody deficiency syndrome
ADT	admission, discharge, transfer
AE, A/E	above elbow
AED	automated external defibrillation
AF	acid-fast; amniotic fluid; atrial flutter
AF, A fib,	atrial fibrillation
AFib	
AFB	acid-fast bacilli

AFP	alpha-fetoprotein	ANS	anterior nasal spine; autonomic nervous
Ag	antigen		system
AH	abdominal hysterectomy	ant, ANT	anterior
AHD	antihypertensive drug; arteriosclerotic heart	ANUG	acute necrotizing ulcerative gingivitis
	disease; autoimmune hemolytic disease	AOD	arterial occlusive disease
AI	accidentally incurred; aortic insufficiency;	AODM	adult-onset diabetes mellitus
	atherogenic index	AOM	acute otitis media
AID	acute infectious disease; artificial insemina- tion donor	A & P	anatomy and physiology; anterior and posterior; auscultation and percussion
AIDS	acquired immunodeficiency syndrome	AP	abruptio placenta; angina pectoris; ante-
AIH	artificial insemination husband		roposterior; anterior-posterior; appendec-
AIHA	autoimmune hemolytic anemia		tomy; appendicitis
AJ, aj	ankle jerk	APAP	acetaminophen
AK	above knee	Aph	aphasia
AKA	above-knee amputation	APLD	aspiration percutaneous lumbar diskectomy
alb	albumin	aPTT	activated partial thromboplastin time
ALD	aldosterone	aq	aqueous; water
alk	alkaline	AR	abnormal record; achievement ration; alarm
ALL	acute lymphoblastic leukemia; acute	4.85	reaction; artificial respiration
	lymphocytic leukemia	ARD	acute respiratory disease
ALND	axillary lymph node dissection	ARDS	acute respiratory distress syndrome; adult
ALP	acute lupus pericarditis; alkaline phosphatase	ARF	respiratory distress syndrome acute renal failure; acute respiratory failure
ALS	advanced life support; amyotrophic lateral	ARI	acute respiratory infection
<b>MLO</b>	sclerosis; antilymphocytic serum	ARM	artificial rupture of membranes
ALT, alt	alternative; altitude	ART	arthritis; assisted reproductive technology
alt dieb	alternate days; every other day	AS	ankylosing spondylitis; aortic stenosis;
alt hor	alternate hours		astigmatism; left ear
alt noct	alternate nights	ASA	acetylsalicylic acid (aspirin)
Am	amnion	ASAP	as soon as possible
AMA	advanced maternal age; against medical	ASCVD	arteriosclerotic cardiovascular disease
	advice; American Medical Association	ASD	atrial septal defect
amb	ambulance; ambulatory	ASH	asymmetrical septal hypertrophy
AMD	age-related macular degeneration	ASHD	arteriosclerotic heart disease
AMI	acute myocardial infarction	ASO	administrative services only; arteriosclerosis
AML	acute myeloblastic leukemia; acute myelo-		obliterans
	cytic leukemia; amyotrophic lateral	ASS	anterior superior spine
	sclerosis	AST	Aphasia Screening Test; aspartate amino-
AMN	amniocentesis		transferase
amp	amplification; ampule; amputate	As tol	as tolerated
AMS	altered mental status; automated multi-	AT	Achilles tendon
	phasic screening	ATP	adenosine triphosphate
amt	amount	atr	atrophy
AN	aneurysm; anorexia nervosa	AU	aures unitas; both ears
ANA ANAS	antinuclear antibodies anastomosis	AUL	acute undifferentiated leukemia
anat		aus, ausc, auscul	auscultation
anes,	anatomy anesthesia; anesthetic	A-V, AV	aortic valve; artificial ventilation;
anes, anesth	ancourcoia, ancoulcue	11-V; 11V	arteriovenous; atrioventricular
ANLL	acute nonlymphocytic leukemia	AVM	arteriovenous, antoventieular

AVN	atrioventricular node	
AVR	aortic valve replacement	
A & W	alive and well	
Ax, ax	axilla; axillary	
AZT	Aschheim-Zondek test	
В		
В	bruit	
B/A	backache	
BA	bronchial asthma	
Ba	barium	
BAC	blood alcohol concentration	
BACT,	bacteria; bacterium	
Bact,		
bact		
BaE	barium enema	
BAO	basal acid output	
bas	basophils	
BBB	blood-brain barrier; bundle branch block	
BBT	basal body temperature	
BC	bone conduction	
BCC	basal cell carcinoma	
BD	bronchodilator	
BDT	bone density testing	
BE	barium enema; below elbow	
BEAM	brain electrical activity map	
BED	binge eating disorder	
BFP	biologic false positive	
bid, b.i.d.	bis in die; twice a day	
BID	brought in dead	
BIL, Bil,	bilirubin	
Bili		
bil	bilateral	
BIN, bin	twice a night	
BJ	Bence Jones	
BK	below knee	
BKA	below-knee amputation	
Bld	blood	
BM BMB	bone marrow; bowel movement	
BMB BMD	bone marrow biopsy Becker's muscular dystrophy; bone mineral	
BMD	density	
BMI	body mass index	
BMR	basal metabolic rate	
BMT	barium meal test; bone marrow transplant	
BNO	bladder neck obstruction	
BNR	bladder neck resection	
BOM	bilateral otitis media	
BP	Bell's palsy; bedpan; bathroom privileges;	
	blood pressure	

BPD	borderline personality disorder
BPH	benign prostatic hyperplasia; benign
	prostatic hypertrophy
BPM	beats per minute
bpm	breaths per minute
BP&P	blood pressure and pulse
BPPV	benign paroxysmal positional vertigo
BR, Br	bed rest; bronchitis
BRBPR	bright red blood per rectum
BRO,	bronchoscope; bronchoscopy
Bronch	
BRP	bathroom privileges
BS	blood sugar; bowel sounds; breath sounds
BSE	breast self-examination
BSO	bilateral salpingo-oophorectomy
BT	bleeding time
BUN	blood urea nitrogen
BV	bacterial vaginosis; blood volume
Bx, bx	biopsy

## С

C1 through	cervical vertebrae	
<b>C7</b>		
С	centigrade; Celsius; cholesterol;	
	convergence; cyanosis	
С.	chlamydia	
С	centimeter	
ī	with	
<u>c</u>	without	
Ca	calcium	
CA, Ca	cancer; cardiac arrest; carcinoma;	
	chronological age	
CAB	coronary artery bypass	
CABG	coronary artery bypass grafting	
CAD	computer-assisted diagnosis; coronary ar-	
	tery disease	
CAL	calcitonin	
cal	calorie	
cap, caps	capsule	
CAPD	continuous ambulatory peritoneal dialysis	
card cath	cardiac catheterization	
CAT	cataract	
cath	catheter; catheterization; catheterize	
caut	cauterization	
CAVH	continuous arteriovenous hemofiltration	
CBC, cbc	complete blood count	
CBF	capillary blood flow; coronary blood flow	
CBI	continuous bladder irrigation	
CBR	complete bedrest	

CBS	chronic brain syndrome	CMG	cystometrogram
CC	chief complaint; colony count; cardiac cycle;	CML	chronic myelocytic leukemia
00	cardiac cauterization; creatinine clearance	СММ	cutaneous malignant melanoma
сс	cubic centimeter (1/1,000 liter)	CMV	controlled mechanical ventilation;
CCA	circumflex coronary artery		cytomegalovirus
CCCR	closed chest cardiopulmonary resuscitation	CNS	central nervous system; cutaneous nerve
CCE	cholecystectomy		stimulation
CCPD	continuous cycle peritoneal dialysis	C/O, c/o	complains of
CCr	creatinine clearance	CO	carbon monoxide; coronary occlusion;
CCU	coronary care unit		coronary output
CD	communicable disease; contact dermatitis;	CO <sub>2</sub>	carbon dioxide
	Crohn's disease	COD	cause of death
CDC	calculated date (day) of confinement; Cen-	СОН	carbohydrate
	ters for Disease Control and Prevention	COL	colonoscopy
CDE	common duct exploration	COLD	chronic obstructive lung disease
CDH	congenital dislocation of the hip	comp	compound
CEA	carotid endarterectomy	cond	condition
СЕРН	cephalic	contra	against
CF	complete fixation; counting fingers; cystic	COPD	chronic obstructive pulmonary disease
	fibrosis	СР	cardiopulmonary; cerebral palsy
CFS	chronic fatigue syndrome	СРА	carotid phonoangiograph
CGL	chronic granulomatous leukemia	СРАР	continuous positive airway pressure
C gl	with correction; with glasses	СРС	clinicopathologic conference
СН	chromosome	CPD	cephalopelvic disproportion
СНВ	complete heart block	СРЕ	cardiopulmonary edema
CHD	congenital heart defects; coronary heart	СРК	creatine phosphokinase
0111	disease	CPN	chronic pyelonephritis
CHF	congestive heart failure	СРРВ	continuous positive-pressure breathing
СНО	carbohydrate	CPR	cardiopulmonary resuscitation
chol	cholesterol	CPS	cycles per second
chole CI	cholecystectomy	CR	closed reduction; complete response; con- ditioned reflex
cib	conjunctivitis; coronary insufficiency food	CRC	colorectal carcinoma
CID	cytomegalic inclusion disease	CRD	chronic respiratory disease
CID CIR, CIRR	cirrhosis	creat	creatinine
CIRC,	circumcision	CRF	chronic renal failure
circum		CRP	C-reactive protein
CIS	carcinoma in situ	CRPS	complex regional pain syndrome
CIT	conventional insulin treatment	CRYO	cryosurgery
СК	creatine kinase	C & S	culture and sensitivity
ck	check	CS	central supply; complete stroke; conditioned
Cl, cl	clinic; chloride		stimulus; Cushing's syndrome
CL	cholelithiasis; chronic leukemia; cirrhosis of	CSAP	cryosurgical ablation of the prostate
	the liver; cleft lip; corpus luteum	<b>C-section</b>	cesarian section
CLD	chronic liver disease	CSF	cerebrospinal fluid
CLL	chronic lymphocytic leukemia	CSO	craniostenosis
cl liq	clear liquid	CSR	central supply room; Cheyne-Stokes
cm	centimeter (1/100 meter)		respiration
cm <sup>3</sup>	cubic centimeter	СТ	computed tomography
CME	cystoid macular edema	CTCL	cutaneous T cell lymphoma

CTD	cumulative trauma disorders		
CTR	carpal tunnel release		
CTS	carpal tunnel syndrome		
cu	cubic		
CUC	chronic ulcerative colitis		
CUG	cystourethrogram		
CV	cardiovascular		
CVA	cardiovascular accident; cerebrovascular		
	accident		
CVD	cardiovascular disease		
CVL	central venous line		
CVP	central venous pressure; Cytoxan, vincris-		
	tine, prednisone		
CVS	chorionic villus sampling		
CWP	childbirth without pain		
Сх	cervix		
CX, CXR	chest x-ray film		
cysto	cystoscopic examination; cystoscopy		
cyt	cytology; cytoplasm		

#### D

D	diopter; dorsal	
d	day	
DAT	diet as tolerated	
db, dB	decibel	
D & C	dilation and curettage	
D/C, d/c	diarrhea/constipation	
DCC	direct-current cardioversion	
DCIS	ductal carcinoma in situ	
DCR	direct cortical response	
D/D, DD,	differential diagnosis	
DDx, Ddx		
D & E	dilation and evacuation	
debr	debridement	
Dg, dg	diagnosis	
del	delivery	
DES	diethylstilbestrol	
DEXA	dual energy x-ray absorptiometry	
DF	dorsiflexion	
DG, dg	diagnosis	
DGE	delayed gastric emptying	
DHFS	dengue hemorrhagic fever shock syndrome	
DI	diabetes insipidus	
Diag, diag	diagnosis	
DIC	diffuse intravascular coagulation	
diff	differential diagnosis	
diopt, Dptr	diopter	
DIP	distal interphalangeal	
diph	diphtheria	

disch	discharge
	discharge
DJD	degenerative joint disease diabetic ketoacidosis
DKA	
DL	danger list
DLE	discoid lupus erythematosus
DM	dermatomyositis; diabetes mellitus; diastolic
DIG	murmur
DMD	Duchenne's muscular dystrophy
DNA	deoxyribonucleic acid
DNR	do not resuscitate
DNS	deviated nasal septum
DOA	dead on arrival
DOB	date of birth
DOC	date of conception
DOE	dyspnea on exertion
DOMS	delayed-onset muscle soreness
DOT	directly observed therapy
DPT	diphtheria-pertussis-tetanus
DQ	developmental quotient
DR	diabetic retinopathy; digital radiography;
	doctor
dr	dram; dressing
DRD	developmental reading disorder
DRE	digital rectal exam
DRG	diagnosis-related group
DRP	diabetic retinopathy
D/S	dextrose in saline
DS	Down syndrome
DSA	digital subtraction angiography
DSD	dry sterile dressing
dsg	dressing
DT	diphtheria and tetanus toxoids
DT, DT's,	delirium tremens
DTs	
DTP	diphtheria, tetanus toxoids, and pertussis
	vaccine
DTR	deep tendon reflex
du	decubitus ulcer
DUB	dysfunctional uterine bleeding
DVA	distance visual acuity
DVI	digital vascular imaging
DVT	deep vein thrombosis
D/W	dextrose in water
DX, Dx	diagnosis
DXA	dual x-ray absorptiometry
Е	

#### 1

Е

e

encephalitis; enema; etiology

epinephrine; estrogen

EBL	estimated blood loss	epi, epil	epilepsy
EBP	epidural blood patch	epid	epidemic
EBV	Epstein-Barr virus	epis	episiotomy
ECC	endocervical curettage; extracorporeal	EPO	erythropoietin
	circulation	EPR	electron paramagnetic resonance; emer-
ECCE	extracapsular cataract extraction		gency physical restraint
ECG	electrocardiogram; electrocardiography	EPS	extrapyramidal symptoms; exophthalmos-
ЕСНО	echocardiogram; echocardiography		producing substance
E coli	Escherichia coli	ER	emergency room; epigastric region
ECT	electroconvulsive therapy	ERCP	endoscopic retrograde cholangiopancreato-
ED	effective dose; emergency department; epi-		graphy
	dural; erythema dose; erectile dysfunction	ERPF	effective renal plasma flow
EDA	epidural anesthesia	ERT	estrogen replacement therapy; external
EDC	estimated date (day) of confinement		radiation therapy
EDD	end-diastolic dimension	ERV	expiratory reserve volume
EDS	Ehlers-Danlos syndrome	ESD	end-systolic dimension
EDV	end-diastolic volume	ESPF	end-stage pulmonary fibrosis
EECG	electroencephalography	ESR	erythrocyte sedimentation rate
EEE	eastern equine encephalomyelitis	EST	electric shock therapy
EEG	electroencephalogram; electroencephalo	ESRD	end-stage renal disease
	graphy	ESWL	extracorporeal shock-wave lithotripsy
EENT	eye, ear, nose, and throat	ESV	end-systolic volume
EFM	electronic fetal monitor	ET	embryo transfer; enterically transmitted;
EGD	esophagogastroduodenoscopy	ot	esotropia; eustachian tube and
EIA	enzyme immunoassay	et ETF	eustachian tube function
EIB Fi	exercise-induced bronchospasm elbow jerk	ETI	endotracheal intubation
Ej EKG	electrocardiogram; electrocardiography	etiol	etiology
ELISA	enzyme-linked immunosorbent assay	ETT	endotracheal tube; exercise tolerance test
elix	elixir	EU	Ehrlich units; emergency unit; etiology
EM	electron microscope; emmetropia; erythema		unknown
	multiforme	EV	esophageal varices
emb	embolism	EWB	estrogen withdrawal bleeding
EMG	electromyogram; electromyography	ex	excision; exercise
EMP	emphysema	exam	examination
EMR	educable mentally retarded; electronic	exp	expiration
	medical record; eye movement record	ext	extraction; external
EMS	early morning specimen; electromagnetic spectrum	Ez	eczema
EN, endo	endoscopy	F	
Endo	endometriosis		
ENG	electronystagmography	F	Fahrenheit
ENT	ear, nose, and throat	FA	fluorescein angiography; fluorescent anti-
EOG	electro-oculogram		body; fructosamine test
EOM	extraocular muscles; extraocular movement	FAS	fetal alcohol syndrome
Eos, eosins	eosinophils	FB	foreign body
EP	ectopic pregnancy; evoked potential	FBS	fasting blood sugar
EPF	early pregnancy factor; exophthalmos-	FCD	fibrocystic disease
	producing factor	FDP	fibrin-fibrinogen degradation products
Epi, EPI	epinephrine	FECG	fetal electrocardiogram

FEF	forced expiratory flow
FESS	functional endoscopic sinus surgery
fet	fetus
FEV	forced expiratory volume
FFA	free fatty acids
FH	family history
FHR	fetal heart rate
FHS	fetal heart sounds
FHT	fetal heart tones
FIA	fluorescent immunoassay; fluoroimmuno
	assay
Fluor	fluoroscopy
fMRI	functional magnetic resonance imaging
FMS	fibromyalgia syndrome
FNA	fine-needle aspiration
FOBT	fecal occult blood test
FPG	fasting plasma glucose
fr	French (catheter size)
FRC	functional residual capacity
FROM	full range of motion
FS	frozen section
FSH	follicle-stimulating hormone
FSP	fibrin-fibrinogen split products
FSS	functional endoscopic sinus surgery
FT	family therapy
FTND	full-term normal delivery
FTT	failure to thrive
FU, F/U	follow-up; follow up
FUO	fever of unknown origin
FX, Fx	fracture

## G

G	gingiva; glaucoma; glycogen
g	gram; gravida (pregnancy)
GA	gastric analysis; general anesthesia
ga	gallium
GAD	generalized anxiety disorder
GB	gallbladder
GBM	glomerular basement membrane
GBS	gallbladder series; Guillain-Barré syndrome
G-Cs	glucocorticoids
GC	gonorrhea
GCG	glucagon
G&D	growth and development
GD	Graves' disease
GDM	gestational diabetes mellitus
GE	gastroenteritis
GER	gastroesophageal reflux
GERD	gastroesophageal reflux disease

GFR	glomerular filtration rate
GG	gamma globulin
GGT	gamma-glutamyl transferase
GH	growth hormone
GHb	glycohemoglobin
GI	gastrointestinal
GIFT	gamete intrafallopian transfer
GIT	gastrointestinal tract
glau, glc	glaucoma
GLTT	glucose tolerance test
gm	gram
GN	glomerulonephritis
GP	general practice
gr	grain
grav I	pregnancy one; primigravida
GS	general surgery
GSW	gunshot wound
GT	glucose tolerance
GTT	glucose tolerance test
gtt	drops
GU	genitourinary
GVHD	graft-versus-host disease
GxT	graded exercise test
GYN, Gyn	gynecology

## Η

н	hydrogen; hypodermic; hyperopia
h	hour
H & H	hemoglobin and hematocrit
HA	hemolytic anemia; histamine
HAA	hepatitis associated antigen; hepatitis Australia antigen
halluc	hallucination
HASHD	hypertensive arteriosclerotic heart disease
HAV	hepatitis A virus
HB	heart block; hemoglobin; hepatitis B; His
	bundle
Hb	hemoglobin
HBE	His bundle electrocardiogram
HbF	fetal hemoglobin
HBGM	home blood glucose monitoring
HBP	high blood pressure
HbS	sickle cell hemoglobin
HBV	hepatitis B virus
HC	Huntington's cholera
HCD	heavy-chain disease
HCG	human chorionic gonadotropin
HCl	hydrochloric acid
HCL	hairy cell leukemia

HCVhspatishspatishspatisHCVhypertensive cardiovascular diseaseHSGhysterosalpingagramHCVhearing distances heard disease; hemodialyHSVherpes simplex virus type 1six hig disarticulation; Hodgkin's disease;HSV-1oral herpes simplex virus type 1HDLhigh-density lipoproteinsHTHTHDLhigh-density lipoproteinsHTHTHDShermited dis syndromeHThigh thial actscotawyHBherditary elliptocytosis; hyperestensionHVhallax valgus; hospital visitHEhelium; hemorthageHVDhyperestensive vascular diseaseHERMhemauriaHXhistoryHEMhemauriaHXhistoryHEMhemauriaHXhistoryHEMhemauriaHXhistoryHEMhemauriaHZherpes zosterHemahemitaplexHZherpes zosterHemahemagobinHZherpes avoit componeHemahemagobinHAPhistoryHgmercuryHAPHAPHghypodi schemic encephalopathyHAPintra-sortic balloon punpHghistolHAPintra-sortic balloon punpHghistologyHDindrammatory bowed diseaseHghistologyHDintra-sortic balloor removelHghistologyHDintra-sortic balloor removelHgheard fallurefiHAPintra-sortic balloor removelHg <t< th=""><th>HCT, Hct, hct</th><th>hematocrit</th><th>HS</th><th>hamstring; heavy smoker; herpes simplex; hospital stay</th></t<>	HCT, Hct, hct	hematocrit	HS	hamstring; heavy smoker; herpes simplex; hospital stay
HCVDhypertensive cardiovascular diseaseHSGhysterosalpingogramHDhearing distance; hear disease, hemodialyHSVherpes simplex virus type 1HDIhigh-density lipoproteinsHSV-1herpes simplex virus type 1HDLhigh-density lipoproteinsHTHashimoto's thyroidiris; hormone therapyHDNhemolytic disease of the newbornhtheight; hematucritHDShereitated disk syndromeHTOhigh tibial osteotomyHEhereitated disk syndromeHTOhigh tibial osteotomyHEhereitated disk syndromeHTOhigh tibial osteotomyHEhereitated disk syndromeHTOhigh tibial osteotomyHEhereitate disk syndromeHTOhigh tibial osteotomyHEhereitate disk syndromeHTOhigh tibial osteotomyHEhereitate disk syndromeHTOhigh tibial osteotomyHEhereitateHThigh tibial osteotomyHEhereitateHThigh tibial osteotomyHEMhematucritHXhistoryHEMhematucritHXhistoryHEMhematucritHZhereitateHerhematucritHZheres sosterHEMhematucritHZheres sosterHEMhemoglobin testIinteractic balloon pumpHGhypoglycemiaHAPinteractic langencism; indineHghhistaniheeniaRAPinteractic langencism; indineHghhistaniheeniaRAPi		hepatitis C virus	hs. h.s.	- ·
HDherring distance; heart disease; hemodialy sis; hip disarticulation; Hodgkin's disease; HUntington's diseaseHSVherpes simplex virus ype 1HDLhigh-density lipoproteinsHTHashimot's thyroiditis; hormone therapy hitHDNhemolytic disease of the newhornHTHashimot's thyroiditis; hormone therapyHDNhemolytic disease of the newhornHTHashimot's thyroiditis; hormone therapyHEhereidtary elliptocytosis; hyperextensionHVhaltox's thyroiditis; hormone therapyHEhead, eys, ears, nose, throatHVhaltox's vascular diseaseHEMhemophilia; hemodialysisHyphyporentaicianHEMhemophilia; hemodialysisHyphyporentaichemithematoritHZhepres zosterhemithematoritHZherpes zosterHFhead cys, ears, nose, throatHHit'shemithematoritHZherpes zosterHFhematoritHZherpes zosterHFhematoritHZherpes zosterHgmercuryIintra-aortic counterpulsationHghemoglobinHABPintra-aortic counterpulsationHHhitablerniaHADHinappropriate antidurecit hormoneHghitablerniaIADHinappropriate antidurecit hormoneHghemoglobinHSinterartial septil defectHghemoglobinIADPintra-aortic counterpulsationHHhitablerniaIADHinappropriate antidureci hormone		-		_
six hip disarticulation; Hodgkin's disease; Humington's diseaseHSV-1 HSV-2oral herpes simplex virus type 1 HSV-2HDLhigh-density lipoproteinsHTHeshinuot's through virus type 2HDNhemolytic disease of the newbornHTheigh tibial osteotomyHDSherneidray dilporytosis; HyperextensionHTOhigh tibial osteotomyHEherediray elliporytosis; HyperextensionHVDhyperensite vascular diseaseHEEhead, eys; ans, nose, throatHVThyperensite vascular diseaseHEMhead, eys; ans, nose, throatHVThyperensite vascular diseaseHEMhematuriaHXhistoryHEMhematoritHZherpes zosterhemathematoritHZherpes zosterhemathemoretitHZherpes zosterhemathemologijaItintensity of magnetism; iodineHgmercuryIintensity of magnetism; iodineHgheroglobinLACPIntra-aortic balloon pumpHGEhuman granulocytic ehrlichiosisLACPintra-aortic balloon pumpHIEhistadineIBCintra-aortic balloon pumpHIEhistadineIBCintra-aortic balloon pumpHIEhistadineIBCintra-aortic balloon pumpHiGEhistadineIBCintra-aortic balloon pumpHiGEhistadineICCPintra-aortic balloon pumpHIEhistadineICCintra-aortic balloon pumpHIEhistadineICC<			HSV	
Hundlington's diseaseHSV-2herpes simplex virus type 2HDLhigh-density lipoproteinsHTHashimoto's thyroiditis, hormone therapyHDNhernolytic disease of the newbornhtheight, hematocritHDShernolytic disease of the newbornHTheight, hematocritHBSherndited disk syndromeHTOhight inhantocritHEherditary elliptocytosis, hyperextensionHVDhaltux valgus, hospital visitHEherditary elliptocytosis, hyperextensionHVDhyperventilationHEMhemothila, hemothalgeHVDhyperventilationHEMhemothila, hemothalgesHVDhypoetrenichemathemothila, hemothalgesHYShypoetrenichemathemothila, hemothalgesHYShypoetrenichemathemotheranHYShypoetrenichemathematoritHYhertzhemathemotopicHYShypoetrenichemathemolopicItintensity of magnetism; iodineHgmercuryItintensity of magnetism; iodineHggycohemoglobin testIAIADHHgbhuman granulocytic ehrlichiosisIACPintra-aortic counterpulsationHHhital herniaIADHintagent appropriate antidirucit hormoneHgbhuman immunodeficiency virusICinspiratory capacity; intermittent claudica- tory, interstital cystitial		-	HSV-1	
HTLhigh-density lipoproteinsHTHashimoto's thyroiditis; hormone therapyHDNhernoited disk syndromeHThigh thild solectormyHEShereditary elliptocytosis; hyperextensionHTOhigh thild solectormyHEheldium; hernorrhageHVDhyperensive vascular diseaseHEMhead, eyes, eas, nose, throatHVThyporetraitistionHEMhemaduriaHxhistoryHEMhematuriaHxhistoryHEMhematoritHZhyporetraitistionhemathematoritHZhertsecopyhemathematoritHZhertzHEheart failureIintensity of magnetism; iodineHGhypoglycemiaIintra-aortic balloon pumpHGEhuman granulocytic chritchiosisIAPPintra-aortic balloon pumpHGEhistal herniaIADPintra-aortic balloon pumpHIRhistal minumodeficiency virusICinspiratory capacity; itermittent claudica- torn-binding capacityHIRhistal mununodeficiency virusICCintra-arracic balloor pureHIVhuman elukocyte antigenICCEintra-arracic pacity; itermittent claudica- torn-interstuit al cystikHINhuman elukocyte antigenICCEintra-arracic pacity; itermittent claudica- torn-interstuit al cystikHIVhuman elukocyte antigenICCEintra-arracic pacity; itermittent claudica- torn-interstuit al cystikHINhard tung soletaICCintra-arracic pacity; itermittent claudica- <th></th> <th>Huntington's disease</th> <th>HSV-2</th> <th></th>		Huntington's disease	HSV-2	
HDSherniaed disk syndromeHTOhigh tibial osteotomyHEhereditary elliptocytosis, typerextensionHVhalux valgus; hospital visitHEhelium; hemorrhageHVDhyperentilationHEMhemotorrhageHVThyperentilationHEMhemotorrhageHVThyperentilationHEMhemotorrhageHVDhypotenmichemohemotorritaHVDhypotenmichemohemotorritaHVDhypotenmichemohemotorritaHVDhypotenmichemihemotorritaHZherrozorritaHFheart failureIherrozorritaHGhypogtverniaIintensity of magnetism; iodineHgmercuryIintensity of magnetism; iodineHghemoglobin testIAPintra-aortic balloon pumpHGEhuman granulocytic chrlichiosisIACPintra-aortic balloon pumpHGEhyposti schemic encephalopathyIASDintenatrial septal defectHI, hishistalherniaIADHinaperopriate antidiuretic hormoneHIEhyposti schemic encephalopathyIBSinflammatory bowel diseaseHWhuman immunodeficiency virusIBCinspirator young; intermittent claudicaHIAhuman leukocyte antigenICCIintracapular lens certactionHWhuman leukocyte antigenICCIintracapular lens certactionHIAhadrotin, Holer monitorICFintracellular linidHIAhadrotin, Holer monitor<	HDL	high-density lipoproteins	HT	
HEhereditary elliptocytosis; hyperextensionHVhallux valgus; hospial visitHehelium; hemorrhageHVDhypertensive vascular diseaseHEENThead, eyes, ears, nose, throatHXhyportensive vascular diseaseHEMhematuriaHXhistoryHEM,hematuriaHXhistoryHEM,hematoritHXhistoryhemathematoritHXhyporexostoryhemathematoritHZhertez sosterhemiheart failureHZhertezHGhypoglyceniaIIintensity of magnetism; iodineHgbmercuryIIintensity of magnetism; iodineHgbhemoglobin testIAPintra-aortic balloon pumpHGEhuman granulocytic chrlichiosisIACPintra-aortic counterpulsationHHhiatal herriaIADHinappropriate antidiureti chormoneHBhistologyHBSintra-aortic counterpulsationHHhiatal herriaIADHinappropriate antidiureti chormoneHIKhistologyHBSintra-aortic counterpulsationHIKhistologyIBDinflammatory bowed liseaseHIVhuman immunodeficiency virusICinspiratory capacity; intermittent claudica- tori, interstitial septal defectHINhand motion; Holter monitorICCUintensive coronary care unitHIXhand motion; Holter monitorICCUintensive coronary care unitHIAhand motion; Holter monitorICCIintra-applil	HDN	hemolytic disease of the newborn	ht	height; hematocrit
Hehelium; hemorrhageHVDhypertensive vascular diseaseHEENThead, eyes, ears, nose, throatHVThyperventilationHEMhemothilis; hemodialysisHyphypothypodermichemoHTShypothypodermichemothemotorilia; hemodialysisHyphypothypodermichemathemotorilia; hemodialysisHZherpes zosterhemathemitolegiaHZhertzHFheart failureHZhertzHFmacruryIintensity of magnetism; iodineHgmercuryIintensity of magnetism; iodineHgbhemoglobinLABPintra-aortic counterpulsationHGEhuman granulocytic chrlichiosisIADHinappropriate antifurretic hormoneHBhistal herniaIADHinappropriate antifurretic hormoneHIEhyposit ischemic encephalopathyIASDinteratrial septal defectHIS, Histo, histologyIBCinon-binding capacityHIShistolicincy virusICinspiratory capacity; intermitten claudicatitiHIVhuman immunodeficiency virusICinspiratory capacity;HILHodgkin's lymphomaICCEintracapsular lens extractionHIKheart and lungsICCEintracapsular lens extractionHINhand motion; Holter monitorICFintracellular fluidHIMhand motion; Holter monitorICFintracellular fluidHIMhand motion; Holter monitorICFintracellular fluidHIM<	HDS	herniated disk syndrome	НТО	high tibial osteotomy
HEENThead, eyes, ears, nose, throatHVThyperventilationHEMhematuriaHRhistoryHEM,hemophilia; hemodialysisHyphypotermichemothemotophilia; hemodialysisHyphypsteroscopyhemathemitoritHZherpes zosterhemihemitoritHZhertzHFheart failureHZhertzHGhypoglycemiaIintensity of magnetism; iodineHgAtglycohemolgobin testIintra-aortic balloon pumpHGEhuman granulocycie ehrlichiosisIACPintra-aortic counterpulsationHBhiatal herniaIADPintra-aortic counterpulsationHIEhypoxic ischemic encephalopathyIASDinteratrial septal defectHis, Histo,histologyIBSinflammatory bowel diseaseHIVhuman immunodeficiency virusICinspiratory capacity; intermittent claudica-torin; interstitial cystitisHIAHodgkin's lymphomaICCUintensive coronary care unitHIAhuman leukocyte antigenICCintractanial pressureHIMhand motion; Holter monitorICFintractanial pressureHIMhand membrane diseaseICPintractorial pressureHIMhand motior; Holter monitorICFintractorial pressureHIAhand motior; Holter monitorICFintractorial pressureHIMhand motior; Holter monitorICFintractorial pressureHIMhand motior; Holter monitorICF<	HE	hereditary elliptocytosis; hyperextension	HV	hallux valgus; hospital visit
HEMhematuriaHxhistoryHEMhematuriahypehypodermichemathematoritHYShysteroscopyhemathematoritHYZhertpes zosterhemihemiplegiaHzhertzHFheart failureHGhypoglycemiaHgmercuryHgALglycohemoglobin testIintensity of magnetism; iodineHgbhemoglobinIABPintra-aortic balloon pumpHGEhuman granulocytic ehrlichiosisIACPintra-aortic counterpulsationHHhiatal herniaIADHinappropriate antiduretic hormoneHIEhypoglyceniaIBDinflammatory bowel diseaseHIEhistorineIBCirritable bowel syndromeHGEhistolIACPintra-aortic counterpulsationHHhistologyIBDinflammatory bowel diseaseHis, histohistongyIBDinflammatory bowel diseaseHWhuman inmunodeficiency virusICintersitual cystitisHLHodgkin's lymphomaICCEintracapular lens extractionHIAhand motion; Holter monitorICFintracellular fluidHIMhand motion; Holter monitorICFintracellular fluidHIMhand motion; Holter monitorICFintracellular fluidHIMhand motion; Holter monitorICFintracellular fluidHIMheatl maintenance organizationICFintracellular fluid<	Не	helium; hemorrhage	HVD	hypertensive vascular disease
HEM, hemohemodialysishypohypodermichemohemotoritHYShysteroscopyhemathemiplegiaHZherpes zosterHemihemiplegiaHZhertzHFheart failurehertzhertzHGhypoglycemia	HEENT	head, eyes, ears, nose, throat	HVT	hyperventilation
hemoHYShysteroscopyhemithemitocritHZherpes zosterhemithemiplegiaHZherpes zosterhemitheart failureHZhertzHGhypoglycemiaHzhertzHgmercuryIintensity of magnetism; iodineHgALeglycohemoglobin testIABPintra-aortic balloon pumpHGEhuman granulocytic ehrlichiosisIACPintra-aortic counterpulsationHHhiatal herniaIADHinappropriate antidiuretic hormoneHIEhypoxic ischemic encephalopathyIASDinteratrial septal defectHI, hishistologyIBCiron-binding capacityHKhuman immunodeficiency virusICinspiratory capacity; intermittent claudica- tion; interstitial cystitisHLHodgkin's lymphomaICCUintracapsular lens extractionHLAhouran leukocyte antigenICCUintracapsular fluidHLMhad motion; Holter monitorICFintracarnial pressureHMOhadine membrane diseaseICPintracarnial pressureHMOheath multenance organizationICSIincoronbs' test insulin coma therapyHOhyperbaric oxygenICUintensive care unitHMOheath duclus pulposusICTindirections disease; intrademalHLAheatr and lungeICCUintensive care unitHLAheatoritICSIintracrotid pressureHMDheath multenance organizationICSindirections disease; intrad	HEM	hematuria	Hx	history
hemathematocritHZherpes zosterhemathemiplegiaHZhertzHFheart failureHZhertzHGhypoglycemia	HEM,	hemophilia; hemodialysis	hypo	hypodermic
heminhemiplegiaHzhertzHFheart failurehertzHGhypoglycemiaintensity of magnetism; iodineHgmercuryintensity of magnetism; iodineHgAlcglycohemoglobin testIHgbhemoglobinIABPHGEhuman granulocytic ehrlichiosisIACPHHhiatal herniaIADHHIEhypoxic ischemic encephalopathyIASDHIEhypoxic ischemic encephalopathyIASDHIS, Histo,histologyIBCinstamineIBCHIVhuman immunodeficiency virusICHIVhuman immunodeficiency virusICHLHodgkin's lymphomaICCEHLAhuman leukocyte antigenICCUHLAhuman leukocyte antigenICCUHLAhuman leukocyte antigenICCHLAhuman leukocyte antigenICCHLAhad motion; Holter monitorICFHMDhyaline membrane diseaseICPHMDheadt maintenance organizationICSHOBhead of bedI & DHOBhead of bedI & DHPOhyporyand physicalIDHPOhyporyand physicalIDHPOhyporyand physicalIDHPOhyporyand physicalIDHPOhyporhalamic-pituitary-ovarianHPOhyporhalamic-pituitary-ovarianHPOhyporhalamic-pituitary-ovarianHPOhypothalamic-pituitary-ovarianHPO <t< th=""><th>hemo</th><th></th><th>HYS</th><th>hysteroscopy</th></t<>	hemo		HYS	hysteroscopy
HFheart failureHGhypoglycemiaHgmercuryHgAtcglycohemoglobin testHgbhemoglobinHgbhemoglobinHGEhuman granulocytic ehrlichiosisIABPintra-aortic balloon pumpHGEhuman granulocytic ehrlichiosisHHhiatal herniaHDEhypoxic ischemic encephalopathyHShistonineHIEhypoxic ischemic encephalopathyHShistologyHShistologyHIVhuman immunodeficiency virusHCirrable bowel syndromeHIVheart and lungsHLHodgkin's lymphomaHLHodgkin's lymphomaHLAhuman leukocyte antigenHLAheart-lung resuscitationHMDhaline membrane diseaseICPintra-could grassureHMDhealth maintenance organizationHSilocccal sphincter; intercostal spaceIMMhead of bedHAPhistory and physicalHPOhypothalamic-pituitary-ovarianHPOhypothalamic-pituitary-ovarianHPOhypothalamic-pituitary-ovarianHPOhypothalamic-pituitary-ovarianHPOhuman papilloma virusHPVhuman papilloma virusHPVhuman papilloma virusHPNheat of bedHADindicticut disease; intradermalHPOhypothalamic-pituitary-ovarianHDDinsulin-dependent diabetesHPPheat of bed <tr< th=""><th>hemat</th><th>hematocrit</th><th>HZ</th><th>herpes zoster</th></tr<>	hemat	hematocrit	HZ	herpes zoster
HGhypoglycemiaIHgmercuryIHgA1cglycohemoglobin testIHgA1cglycohemoglobin testIHgbhemoglobinIABPHrahama granulocytic ehrlichiosisIACPHHhiatal herniaIADHIntra-aortic counterpulsationHHhiatal herniaIADHIntra-aortic counterpulsationHHhistamineIBCHIS, Histo,histonineHShistonineIBCInflxhistamineIBCInflxhistamineHVhuman immunodeficiency virusICHINhougkin's lymphomaICCEHLAHodgkin's lymphomaICCEHLAheart and lungsICCUHIAhand motion; Holter monitorICFHIMhand motion; Holter monitorICFHMheard-lung resuscitationICSIHMDhyaline membrane diseaseICPHMDhyaline membrane diseaseICSIHMDhyaline diseaseICSIHMDhyaline truckus pulposusICTHMDhyaline diseaseICUHMPheinited nucleus pulposusICIHMDhyaline diseaseICIHMDhyaline diseaseICIHMDhyaline diseaseICIHMDhyaline diseaseICIHMDhyaline diseaseICIHMDhyaline diseaseICIHMDhyaline diseaseICIHMD <th>hemi</th> <th></th> <th>Hz</th> <th>hertz</th>	hemi		Hz	hertz
HgmercuryHgAlcglycohemoglobin testIHgAlcglycohemoglobin testIHgbhemoglobinIABPHGEhuman granulocytic ehrlichiosisIACPHHhiatal herniaIADHIHEhypoxic ischemic encephalopathyIASDHIEhypoxic ischemic encephalopathyIASDHIEhypoxic ischemic encephalopathyIASDHIEhypoxic ischemic encephalopathyIASDHIEhypoxic ischemic encephalopathyIBSInteratrial septal defectinteratrial septal defectHistohistolIBDInflammatory bowel diseaseIBSintritable bowel syndromeICINVhuman immunodeficiency virusICHIHodgkin's lymphomaICCEILLHodgkin's lymphomaICCEILLheart and lungsICCUHLAhoughin grasuscitationICCILLheart-lung resuscitationICCFILLheart-lung resuscitationICFILLheart and unceus pulposusICSIIHMDhyaline membrane diseaseICCPINDhead of bedI & DINPheraiced nucleus pulposusICCIIndirect Coombs' test; insulin coma therapyHOhyperbaric oxygenICUINPhead of bedI & DINPhead of bedI & DHNPhead of bedI & DHNPheatarie-prituitary-ovarianIDCHDNhypertension<	HF	heart failure		
HgA1cglycohomoglobin testIintensity of magnetism; iodineHgbhemoglobinLABPintra-aortic balloon pumpHGEhuman granulocytic ehrlichiosisIACPintra-aortic counterpulsationHHhiatal herniaIADHinappropriate antidiuretic hormoneHHEhypxic ischemic encephalopathyIASDinteratrial septal defectHi, hishistamineIBCiron-binding capacityHIS, HistohistologyIBDinflammatory bowel diseasehistolinteratrial septal defectinteratrial septal defectHIVhuman immunodeficiency virusIGCinspiratory capacity; intermittent claudica- ton; interstitial cystitisHLheart and lungsICCEintracapsular lens extractionHLAhodgkin's lymphomaICCEintracapsular lens extractionHLAhand motion; Holter monitorICFintractelluar fluidHMDhyaline membrane diseaseICSiloceceal sphincter; intercostal spaceHMMhematocritICSIinteractonal pressureHMDhyerbaric oxygenICUintensive care unitHNPhematocritISAIindicet Coombs' test; insulin coma therapyHOBhead of bedI & Dindication and crainageHNPhistory and physicalIDCinfiltrating ductal carcinoma; invasive ductal carcinomaHNPhypertensionIDCinfiltrating ductal carcinoma; invasive ductal carcinomaHNDhypertensionIDDinsulin-dependent diabetes <t< th=""><th>HG</th><th>hypoglycemia</th><th></th><th></th></t<>	HG	hypoglycemia		
HgbhemoglobinIABPintra-aortic balloon pumpHGEhuman granulocytic ehrlichiosisIACPintra-aortic counterpulsationHHhiatal herniaIADHinappropriate antidiuretic hormoneHIEhypoxic ischemic encephalopathyIASDinteratrial septal defectHIBhistamineIBCinron-binding capacityHIS, Histo,histologyIBDinflammatory bowel diseasehistolIBSirritable bowel syndromeHIVhuman immunodeficiency virusICinspiratory capacity; intermittent claudica- tion; interstitial cystitisHLHodgkin's lymphomaICCEintracaspular lens extractionHLAHodgkin's lymphomaICCUinteracellular fluidHLAhuman leukocyte antigenICCPintracallular fluidHLMhard motion; Holter monitorICFintracarial pressureHMOhygline membrane diseaseICPintracarial pressureHMOhogline uncleus pulposusICTindirect coombs' test; insulin coma therapyHOhyperbaric oxygenICUintensive care unitHNPhead of bedI & Dinfectious disease; intradermalHNPheatory hyperparathyroidismIDCinfiltrating ductal carcinoma; invasive ductal carcinomaHNPhyperharic oxygenIDDinsulin-dependent diabetesHMOhyperharic oxygenIDDinsulin-dependent diabetesHNPheat of bedI & Dinsulin-dependent diabetesHNPhyperharicspituitary-ova	-		-	
HCEhuman granulocytic ehrlichiosisIACPintra-aortic counterpulsationHHhiatal herniaIADHinappropriate antidiuretic hormoneHEhypoxic ischemic encephalopathyIASDinteratrial septal defectHI, hishistamineIBCiron-binding capacityHIS, Histo,histologyIBDinflammatory bowel diseasehistolIBSirritable bowel syndromeHIVhuman immunodeficiency virusICinspiratory capacity; intermittent claudica- tion; interstitial cystitisHLHodgkin's lymphomaICCEintracapsular lens extractionHLAhuman leukocyte antigenICCUimplantable cardioverter defibrillatorHLAheart-lung resuscitationICCFintracapsular lens extractionHLMhad motion; Holter monitorICFintracanial pressureHMOheath maintenance organizationICSileocecal sphincter; intercostal spacehmthematocritICSinteractival capeHOBhayperbaric oxygenICUinterstive care unitHOBhead of bedI & Dincision and drainageHOhypothalanic-pituitary-ovarianIDCinfiltrating ductal carcinoma; invasive ductal carcinomaHPNhypothalanic-pituitary-ovarianIDDinsulin-dependent diabetesHRhantavirus pulpnonary syndromeIDMinsulin-dependent diabetesHPNhantavirus pulpnonary syndromeIDMinsulin-dependent diabetesHPNhantavirus pulpnonary syndromeIDMinsu	-			
HHhiatal herniaIADHinappropriate antidiuretic hormoneHIEhypoxic ischemic encephalopathyIASDinteratrial septal defectHi, hishistamineIBCiron-binding capacityHIS, Histo,histologyIBDinflammatory bowel diseasehistolIBDinflammatory bowel diseasehistolIBSirritable bowel syndromeHIVhuman immunodeficiency virusICinspiratory capacity; intermittent claudica- tion; interstitial cystitisHLhodgkin's lymphomaICCEintracapsular lens extractionHLAhuman leukocyte antigenICCUintensive coronary care unitHLRheart-lung resuscitationICFintracellular fluidHMDhyaline membrane diseaseICPintracrellular fluidHMDhyaline membrane diseaseICSindracytoplasmic sperm injectionHMPhermated nucleus pulposusICTindrect Coombs' test; insulin coma therapyHOhyperbaric oxygenICUintensive care unitHOBhead of bedI & Dinfltrating ductal carcinoma; invasive ductal carcinomaHPhemipelvectomy; hyperparathyroidismIDCinfltrating ductal carcinoma; invasive ductal carcinomaHPOhypotalamic-pituitary-ovarianIDDinsulin-dependent diabetesHPShantavirus pulmonary syndromeIDDMinsulin-dependent diabetesHPhemipelvectomy; hyperorainaIDDinsulin-dependent diabetesHPYhuman papilloma virusIDKinternal dera		-		
HIEhypoxic ischemic encephalopathyIASDinteratrial septal defectHi, hishistamineIBCiron-binding capacityHIS, Histo,histologyIBDinflammatory bowel diseasehistolIBSirritable bowel syndromeHIVhuman immunodeficiency virusICinspiratory capacity; intermittent claudica- tion; interstitial cystitisHIHodgkin's lymphomaICCEintracapsular lens extractionHLAHodgkin's lymphomaICCUintensive coronary care unitHLRheart-lung resuscitationICPintracapsular lens extractionHMDhyaline membrane diseaseICPintracalular fluidHMDhealth maintenance organizationICSileocecal sphincter; intercostal spaceHNPherniated nucleus pulposusICTindirect Coombs' test; insulin coma therapyHOhyperbaric oxygenICUintensive care unitHOBhead of bedI & Dinficiting ductal carcinoma; invasive ductalHPNheyperbaric oxygenIDCinfiltrating ductal carcinoma; invasive ductalHPNhypetnesioncarcinomacarcinomaHPOhypothalamic-pituitary-ovarianIDDinsulin-dependent diabetesHPNhantavirus pulmonary syndromeIDDMinsulin-dependent diabetesHPNheart rateIDSinsulin-dependent diabetesHPNheart rateIDSinsulin-dependent diabetesHPNheart rateIDSinsulin-dependent diabetesHPNheart rate <th></th> <th></th> <th></th> <th>_</th>				_
Hi, hishistamineIBCiron-binding capacityHIS, Histo,histologyIBDinflammatory bowel diseasehistolIBSirritable bowel syndromeHIVhuman immunodeficiency virusICinspiratory capacity; intermittent claudica- tion; interstitial cystitisHLHodgkin's lymphomaICCEintracapsular lens extractionHLAhuman leukocyte antigenICCUinteractive coronary care unitHLRheart-lung resuscitationICCimplantable cardioverter defibrillatorHMhand motion; Holter monitorICFintraccellular fluidHMOhyaline membrane diseaseICPintracranial pressureHMOhealth maintenance organizationICSileocecal sphincter; intercostal spacehmthematocritICSintracytoplasmic sperm injectionHNPherniated nucleus pulposusICTindirect Coombs' test; insulin coma therapyHOhyperbaric oxygenICUintensive care unitHOBhead of bedI & Dinfictious disease; intradermalHPhemipelvectomy; hyperparathyroidismIDCinfiltrating ductal carcinoma; invasive ductalHPNhypertanisoncarcinomacarcinomaHPOhypothalamic-pituitary-ovarianIDDinsulin-dependent diabetesHPNhuman papilloma virusIDMinsulin-dependent diabetesHPVhuman papilloma virusIDKinternal derangement of the kneeHPNheart rateIDSimmunity deficiency state<				
HS, Histo, histologyhistologyIBDinflammatory bowel disease histolHIVhuman immunodeficiency virusICinspiratory capacity; intermittent claudica- tion; interstitial cystitsHLHodgkin's lymphomaICCEintracapsular lens extractionHLAhouman leukocyte antigenICCUintensive coronary care unitHLRheart-lung resuscitationICDimplantable cardioverter defibrillatorHMhand motion; Holter monitorICFintracellular fluidHMDhyaline membrane diseaseICPintracranial pressureHMOheath maintenance organizationICSIintercet combs' test; insulin coma therapyHOhyperbaric oxygenICUintensive care unitHOBhead of bedI & Dincision and drainageHAhemipelvectomy; hyperparathyroidismIDCinfiltrating ductal carcinoma; invasive ductal carcinomaHPOhypothalamic-pituitary-ovarianIDDinsulin-dependent diabetesHPVhuman papilloma virusIDKinternal derangement of the kneeHRheart rateIDSimmunity deficiency state				_
histolIBSirritable bowel syndromeHIVhuman immunodeficiency virusICinspiratory capacity; intermittent claudica- tion; interstitial cystitisH & Lheart and lungsICCEintracapsular lens extractionHLAhuman leukocyte antigenICCUintensive coronary care unitHLRheart-lung resuscitationICDimplantable cardioverter defibrillatorHMhand motion; Holter monitorICFintracellular fluidHMDhyaline membrane diseaseICPintracranial pressureHMOhealth maintenance organizationICSileocecal sphincter; intercostal spacehmthematocritICSIintractoplasmic sperm injectionHNPherniated nucleus pulposusICTindirect Coombs' test; insulin coma therapyHOhyperbaric oxygenIDinfectious disease; intradermalHPNhead of bedI & Dincision and drainageH & Phemipelvectomy; hyperparathyroidismIDCinfltrating ductal carcinoma; invasive ductalHPNhypothalamic-pituitary-ovarianIDDinsulin-dependent diabetesHPShantavirus pulmonary syndromeIDDMinsulin-dependent diabetes mellitusHPVhuman papilloma virusIDKinternal derangement of the kneeHRheart rateIDSimmunity deficiency state				
HIVhuman immunodeficiency virusICinspiratory capacity; intermittent claudication; interstitial cystitisH & Lheart and lungsitor; interstitial cystitisHLHodgkin's lymphomaICCEintracapsular lens extractionHLAhuman leukocyte antigenICCUintensive coronary care unitHLRheart-lung resuscitationICDimplantable cardioverter defibrillatorHMhand motion; Holter monitorICFintracellular fluidHMDhyaline membrane diseaseICPintracranial pressureHMOhealth maintenance organizationICSileocecal sphincter; intercostal spacehmthematocritICSIintracytoplasmic sperm injectionHNPherniated nucleus pulposusICIintensive care unitHOBhead of bedI & Dinfectious disease; intradermalHPNhyperbaric oxygenIDCinflitrating ductal carcinoma; invasive ductalHPNhemjelvectomy; hyperparathyroidismIDCinsulin-dependent diabetesHPNhypothalamic-pituitary-ovarianIDMinsulin-dependent diabetes mellitusHPVhuman papilloma virusIDKinternal derangement of the kneeHRheart rateIDSimmunity deficiency state		histology		-
H & Lheart and lungston; interstitial cystitisHLHodgkin's lymphomaICCEintracapsular lens extractionHLAhuman leukocyte antigenICCUintensive coronary care unitHLRheart-lung resuscitationICDimplantable cardioverter defibrillatorHMhand motion; Holter monitorICFintracellular fluidHMDhyaline membrane diseaseICPintracranial pressureHMOheath maintenance organizationICSileocecal sphincter; intercostal spacehmthematocritICSIintracytoplasmic sperm injectionHNPherniated nucleus pulposusICTindirect Coombs' test; insulin coma therapyHOhyperbaric oxygenICUintensive care unitHOBhead of bedI & Dincision and drainageHPhistory and physicalIDCinfiltrating ductal carcinoma; invasive ductalHPNhypertensionIDCinsulin-dependent diabetesHPShantavirus pulmonary syndromeIDDMinsulin-dependent diabetes mellitusHPVhuman papilloma virusIDKinternal derangement of the kneeHRheart rateIDSimmunity deficiency state		1 . 10		•
HLHodgkin's lymphomaICCEintracapsular lens extractionHLAhuman leukocyte antigenICCUintensive coronary care unitHLRheart-lung resuscitationICDimplantable cardioverter defibrillatorHMhand motion; Holter monitorICFintracellular fluidHMDhyaline membrane diseaseICPintracranial pressureHMOhealth maintenance organizationICSileocecal sphincter; intercostal spacehmthematocritICSIintracytoplasmic sperm injectionHNPherniated nucleus pulposusICTindirect Coombs' test; insulin coma therapyHOhygerbaric oxygenICUintensive care unitHOBhead of bedI & Dinfectious disease; intradermalHPhemipelvectomy; hyperparathyroidismIDCinfiltrating ductal carcinoma; invasive ductalHPNhypothalamic-pituitary-ovarianIDDinsulin-dependent diabetesHPShantavirus pulmonary syndromeIDMinsulin-dependent diabetes mellitusHPVhuman papilloma virusIDKinternal derangement of the kneeHRheart rateIDSimmunity deficiency state			IC	
HLAhuman leukocyte antigenICCUintensive coronary care unitHLRheart-lung resuscitationICDimplantable cardioverter defibrillatorHMhand motion; Holter monitorICFintracellular fluidHMDhyaline membrane diseaseICPintracranial pressureHMOhealth maintenance organizationICSileocecal sphincter; intercostal spacehmthematocritICSIintracytoplasmic sperm injectionHNPherniated nucleus pulposusICTindirect Coombs' test; insulin coma therapyHOhyperbaric oxygenICUintensive care unitHOBhead of bedI & Dincision and drainageH & Phistory and physicalIDinflitrating ductal carcinoma; invasive ductalHPNhypertensionIDDinsulin-dependent diabetesHPShantavirus pulmonary syndromeIDDMinsulin-dependent diabetes mellitusHPVhuman papilloma virusIDKinternal derangement of the kneeHRheart rateIDSimmunity deficiency state		-	ICCE	-
HLRheart-lung resuscitationICDimplantable cardioverter defibrillatorHMhand motion; Holter monitorICFintracellular fluidHMDhyaline membrane diseaseICPintracranial pressureHMOhealth maintenance organizationICSileocecal sphincter; intercostal spacehmthematocritICSIintracytoplasmic sperm injectionHNPherniated nucleus pulposusICTindirect Coombs' test; insulin coma therapyHOhyperbaric oxygenICUintensive care unitHOBhead of bedI & Dincision and drainageH & Phistory and physicalIDCinfiltrating ductal carcinoma; invasive ductalHPNhypertensionIDDinsulin-dependent diabetesHPShantavirus pulmonary syndromeIDDMinsulin-dependent diabetes mellitusHPVhuman papilloma virusIDKinternal derangement of the kneeHRheart rateIDSimmunity deficiency statehrhourIEMGintegrated electromyogram				-
HMhand motion; Holter monitorICFintracellular fluidHMDhyaline membrane diseaseICPintracellular fluidHMOhealth maintenance organizationICSileocecal sphincter; intercostal spacehmthematocritICSIintracytoplasmic sperm injectionHNPherniated nucleus pulposusICTindirect Coombs' test; insulin coma therapyHOhyperbaric oxygenICUintensive care unitHOBhead of bedI & Dincision and drainageH & Phistory and physicalIDinfectious disease; intradermalHPNhemipelvectomy; hyperparathyroidismIDCinfiltrating ductal carcinoma; invasive ductalHPShantavirus pulmonary syndromeIDDinsulin-dependent diabetesHPVhuman papilloma virusIDKinternal derangement of the kneeHRheart rateIDSimmunity deficiency statehrhourIEMGintegrated electromyogram				•
HMDhyaline membrane diseaseICPintracranial pressureHMOhealth maintenance organizationICSileocecal sphincter; intercostal spacehmthematocritICSIintracytoplasmic sperm injectionHNPherniated nucleus pulposusICTindirect Coombs' test; insulin coma therapyHOhyperbaric oxygenICUintensive care unitHOBhead of bedI & Dincision and drainageH & Phistory and physicalIDinfectious disease; intradermalHPNhemipelvectomy; hyperparathyroidismIDCinfiltrating ductal carcinoma; invasive ductalHPNhypothalamic-pituitary-ovarianIDDinsulin-dependent diabetesHPShantavirus pulmonary syndromeIDKinternal derangement of the kneeHRheart rateIDSimmunity deficiency statehrhourIEMGintegrated electromyogram		-		*
HMOhealth maintenance organizationICSileocecal sphincter; intercostal spacehmthematocritICSIintracytoplasmic sperm injectionHNPherniated nucleus pulposusICTindirect Coombs' test; insulin coma therapyHOhyperbaric oxygenICUintensive care unitHOBhead of bedI & Dincision and drainageH & Phistory and physicalIDinfectious disease; intradermalHPNhypertensionIDCinfiltrating ductal carcinoma; invasive ductalHPNhypothalamic-pituitary-ovarianIDDinsulin-dependent diabetesHPShantavirus pulmonary syndromeIDDMinsulin-dependent diabetes mellitusHRheart rateIDSimmunity deficiency statehrhourIEMGitegrated electromyogram				
hmthematocritICSIintracytoplasmic sperm injectionHNPherniated nucleus pulposusICTindirect Coombs' test; insulin coma therapyHOhyperbaric oxygenICUintensive care unitHOBhead of bedI & Dincision and drainageH & Phistory and physicalIDinfectious disease; intradermalHPhemipelvectomy; hyperparathyroidismIDCinfiltrating ductal carcinoma; invasive ductalHPNhypothalamic-pituitary-ovarianIDDinsulin-dependent diabetesHPShantavirus pulmonary syndromeIDDMinsulin-dependent diabetes mellitusHPVhuman papilloma virusIDSimmunity deficiency statehrhourIEMGintegrated electromyogram		-		_
HNPherniated nucleus pulposusICTindirect Coombs' test; insulin coma therapyHOhyperbaric oxygenICUintensive care unitHOBhead of bedI & Dincision and drainageH & Phistory and physicalIDinfectious disease; intradermalHPhemipelvectomy; hyperparathyroidismIDCinfiltrating ductal carcinoma; invasive ductalHPNhypertensionIDDinsulin-dependent diabetesHPShantavirus pulmonary syndromeIDDinsulin-dependent diabetes mellitusHPVhuman papilloma virusIDKinternal derangement of the kneeHRheart rateIDSimmunity deficiency statehrhourIEMGIEMG		-		
HOhyperbaric oxygenICUintensive care unitHOBhead of bedI & Dincision and drainageH & Phistory and physicalIDinfectious disease; intradermalHPhemipelvectomy; hyperparathyroidismIDCinfiltrating ductal carcinoma; invasive ductalHPNhypertensionIDDinsulin-dependent diabetesHPShantavirus pulmonary syndromeIDDMinsulin-dependent diabetes mellitusHPVhuman papilloma virusIDKinternal derangement of the kneeHRhourIDSimmunity deficiency statehorhourIEMGintegrated electromyogram				
HOBhead of bedI & Dincision and drainageH & Phistory and physicalIDinfectious disease; intradermalHPhemipelvectomy; hyperparathyroidismIDCinfiltrating ductal carcinoma; invasive ductalHPNhypertensionIDDinsulin-dependent diabetesHPOhypothalamic-pituitary-ovarianIDDinsulin-dependent diabetesHPShantavirus pulmonary syndromeIDKinternal derangement of the kneeHRheart rateIDSimmunity deficiency statehourIEMGintegrated electromyogram				
H & Phistory and physicalIDinfectious disease; intradermalHPhemipelvectomy; hyperparathyroidismIDCinfiltrating ductal carcinoma; invasive ductal carcinomaHPNhypertensionIDDinsulin-dependent diabetesHPOhypothalamic-pituitary-ovarianIDDinsulin-dependent diabetesHPShantavirus pulmonary syndromeIDMinsulin-dependent diabetes mellitusHPVhuman papilloma virusIDKinternal derangement of the kneeHRheart rateIDSimmunity deficiency statehourIEMGintegrated electromyogram				
HPhemipelvectomy; hyperparathyroidismIDCinfiltrating ductal carcinoma; invasive ductal carcinomaHPNhypertensionIDCinfiltrating ductal carcinoma; invasive ductal carcinomaHPOhypothalamic-pituitary-ovarianIDDinsulin-dependent diabetesHPShantavirus pulmonary syndromeIDDMinsulin-dependent diabetes mellitusHPVhuman papilloma virusIDKinternal derangement of the kneeHRheart rateIDSimmunity deficiency statehurhourIEMGintegrated electromyogram			ID	-
HPNhypertensioncarcinomaHPOhypothalamic-pituitary-ovarianIDDinsulin-dependent diabetesHPShantavirus pulmonary syndromeIDDMinsulin-dependent diabetes mellitusHPVhuman papilloma virusIDKinternal derangement of the kneeHRheart rateIDSimmunity deficiency statehurhourIEMGintegrated electromyogram			IDC	
HPOhypothalamic-pituitary-ovarianIDDinsulin-dependent diabetesHPShantavirus pulmonary syndromeIDDMinsulin-dependent diabetes mellitusHPVhuman papilloma virusIDKinternal derangement of the kneeHRheart rateIDSimmunity deficiency statehourIEMGintegrated electromyogram				-
HPShantavirus pulmonary syndromeIDDMinsulin-dependent diabetes mellitusHPVhuman papilloma virusIDKinternal derangement of the kneeHRheart rateIDSimmunity deficiency statehrhourIEMGintegrated electromyogram			IDD	insulin-dependent diabetes
HPVhuman papilloma virusIDKinternal derangement of the kneeHRheart rateIDSimmunity deficiency statehrhourIEMGintegrated electromyogram			IDDM	_
HRheart rateIDSimmunity deficiency statehrhourIEMGintegrated electromyogram	HPV		IDK	internal derangement of the knee
	HR		IDS	immunity deficiency state
HRT hormone replacement therapy IF interferon; interstitial fluid	hr	hour	IEMG	integrated electromyogram
	HRT	hormone replacement therapy	IF	interferon; interstitial fluid

IFG	impaired fasting glucose
Ig	immunoglobulin
IgA	immunoglobulin A
IgD	immunoglobulin D
IgE	immunoglobulin E
IgG	immunoglobulin G
IgM	immunoglobulin M
IGT	impaired glucose tolerance
IH	infectious hepatitis; inguinal hernia
IHD	ischemic heart disease
IL	interleukin
ILC	infiltrating lobar carcinoma; invasive lobular carcinoma
ILD	interstitial lung diseases
IM	infectious mononucleosis; intramuscular
IMAG	internal mammary artery graft
IMF	idiopathic myelofibrosis
IMI	immunofluorescence
IMV	intermittent mandatory ventilation
inf	inferior; infusion
Inflam,	inflammation
Inflamm	
I & O	intake and output
10	intestinal obstruction; intraocular
IOD	iron-overload disease (hemochromatosis)
IOL	intraocular lens
ΙΟΡ	intraocular pressure
IPF	idiopathic pulmonary fibrosis
IPG	impedance plethysmography
IPPB	intermittent positive-pressure breathing
IQ	intelligence quotient
irrig	irrigation
IS	impingement syndrome; intercostal space
ISG	immune serum globulin
isol	isolation
IT	immunotherapy
ITP	idiopathic thrombocytopenic purpura
IU	international unit
IUD	intrauterine device
IUP	intrauterine pressure
IV	intravenous; intravenously
IVC	inferior vena cava
IVCP	inferior vena cava pressure
IVD	intervertebral disk
IVDA	intravenous drug abuse
IVF	in vitro fertilization
IVFA	intravenous fluorescein angiography
IVP	intravenous pyelogram
IVSD	interventricular septal defect
IVU	intravenous urogram

#### J

j, jaund	jaundice
jct	junctions
JOD	juvenile-onset diabetes
JRA	juvenile rheumatoid arthritis
Jt	joint
JVP	jugular venous pressure; jugular venous pulse
	-

## Κ

K	potassium
KB	ketone bodies
KCF	key clinical findings
KCl	potassium chloride
KD	knee disarticulation
KE	kinetic energy
kg	kilogram
kj	knee jerk
КО	keep open
КОН	potassium hydrochloride
KS	Kaposi's sarcoma
KUB	kidneys, ureters, bladder
KVO	keep vein open

#### L

1	liter
L1 through	lumbar vertebrae
L5	
L & A	light and accommodation
LA	left atrium
lab	laboratory
lac	laceration
LAD	left anterior descending
LAP	laparoscopy; leucine aminopeptidase
lap	laparotomy
lar, lx	larynx
laryn	laryngitis; laryngoscopy
laser	light amplification by stimulated emission of radiation
LASIK	laser in situ keratomileusis
lat	lateral
LAVH	laparoscopically assisted vaginal hysterectomy
LB	large bowel; low back
lb	pound
LBBB	left bundle branch block
LBP	low back pain

MAO

maximal acid output; monoamine oxidase

LBW	low birth weight	MAR	multiple antibiotic resistant
LBBX	left breast biopsy and examination	MBC	maximal breathing capacity
LCIS	lobular carcinoma in situ	MBD	minimal brain damage
L & D	labor and delivery	mc	millicurie
LDD	light-dark discrimination	mcg	microgram
LDL	low-density lipoproteins	MCH	mean corpuscular hemoglobin
LE	left eye; life expectancy; lower extremity; lupus erythematosus; lymphedema	МСНС	mean corpuscular hemoglobin concentration
LES	lower esophageal sphincter	МСТ	mean circulation time
lg	large	MCV	mean corpuscular volume
LH	luteinizing hormone	MD	macular degeneration; medical doctor;
LHBD	left heart bypass device		muscular dystrophy
LHF	left-sided heart failure	MDS	myelodysplastic syndrome
lig	ligament	MDR-TB	multidrug-resistant tuberculosis
liq	liquid	ME	middle ear
litho	lithotripsy	MED	minimal effective dose; minimal erythema
LLE	lower left extremity		dose
LLL	left lower lobe	men	meningitis; menstruation
LLQ	left lower quadrant	men,	meningitis
LLSB	left lower sternal border	mgtis	
L/min	liters per minute	mEq	milliequivalent
LMP	last menstrual period	MET	metastasis
LNMP	last normal menstrual period	met	metastasize
LOC	level of consciousness; loss of consciousness	M & F	mother and father
LOM	limitation of motion; loss of motion	MFT	muscle function test
LOS	length of stay	mg	milligram
LP	light perception; lumbar puncture; lumbo-	MG	myasthenia gravis
LDE	peritoneal	mgm	milligram
LPF	low-power field	MH	malignant hyperpyrexia; malignant hyper-
LPS	lipase	мнс	thermia; marital history mental health care
LR LRDKT	light reaction	MIC	mitral insufficiency; myocardial infarction
LRDKI	living related donor kidney transplant lower respiratory tract	MICU	medical intensive care unit; mobile intensive
LSB	left sternal border	MICO	care unit
lt	left	MID	multi-infarct dementia
LTB	laryngotracheobronchitis	MIDCAB	minimally invasive direct coronary artery
LTC	long-term care		bypass
LTH	lactogenic hormone; luteotropic hormone	MIP	maximal inspiratory pressure
LUE	left upper extremity	ml, mL	milliliter
LUL	left upper lobe	MLD	manual lymph drainage; minimum lethal
LUQ	left upper quadrant		dose
LV	left ventricle	MM	multiple myeloma; malignant melanoma
LVH	left ventricle hypertrophy	mm	millimeter
lymphs	lymphocytes	mm Hg	millimeters of mercury
		MND	motor neuron disease
Μ		MNT	medical nutrition therapy
		МО	morbid obesity
Μ	meter; murmur; myopia	MODY	maturity-onset diabetes of the young
MABS	monoclonal antibodies	MOM	milk of magnesia

mono

monocytes

MP	metacarpal-phalangeal
MPD	myofascial pain dysfunction
MR	mental retardation; metabolic rate; mitral
	regurgitation
MRA	magnetic resonance angiography
MRD	medical record department
MRI	magnetic resonance imaging
MS	mitral stenosis; multiple sclerosis; muscu-
	loskeletal
MSH	melanocyte-simulating hormone
MTD	right eardrum
MTS	left eardrum
MTX	methotrexate
MV	mitral valve
MVP	mitral valve prolapse
MY, Myop	myopia
myel	myelogram
туор	myopia

## Ν

N & T	nose and throat
NA	not applicable; numerical aperture
Na	sodium
NaCl	sodium chloride
NAD	no acute disease; no apparent distress
NB	newborn
N/C	no complaints
NCV	nerve conduction velocity
NED	no evidence of disease
NEG, neg	negative
Neph	nephron
neuro	neurology
NF	National Formulary; necrotizing fasciitis;
	neurofibromatosis
N/G	nasogastric (tube)
ng	Neisseria gonorrhoeae
NGF	nerve growth factor
NGU	nongonococcal urethritis
NHL	non-Hodgkin's lymphoma
NI	nuclear imaging
NICU	neurologic intensive care unit
NIDDM	non-insulin-dependent diabetes mellitus
NK cell	natural killer cell
NKA	no known allergies
NLP	neurolinguistic programming
N & M	nerves and muscles; night and morning
NM	nuclear medicine
nm	neuromuscular
NMR	nuclear magnetic resonance

No	number
noc, noct	night
NOFTT	nonorganic failure to thrive
NP	nasopharynx
NPC	no point of convergence
NPO	nothing by mouth
NR	no response
NREM	no rapid eye movements
NS	nephrotic syndrome; normal saline; not
	stated; not significant; not sufficient
NSAID	nonsteroidal anti-inflammatory drug
NSR	normal sinus rhythm
nst	nystagmus
NSU	nonspecific urethritis
Nt	neutralization
NTD	neural tube defect
NTG	nitroglycerin
N & V	nausea and vomiting
NVA	near visual acuity
NVD	nausea, vomiting, and diarrhea; neck vein
	distention
NVS	neural vital signs
NYD	not yet diagnosed
ny	5 0

### Ο

OA	osteoarthritis
OAB	overactive bladder
OB	obstetrics
<b>OB-GYN</b>	obstetrics and gynecology
obl	oblique
OBS	organic brain syndrome
Obs	obstetrics
OC	office call; oral contraceptive
OCC	occasional
OCD	obsessive compulsive disorder
OCT	oral contraceptive therapy
OD	overdose; right eye (oculus dexter)
od	once a day
OGN	obstetric-gynecologic-neonatal
OGTT	oral glucose tolerance test
oint	ointment
OJD	osteoarthritic joint disease
OM	otitis media
OME	otitis media with effusion
OMR	optic mark recognition
OOB	out of bed
0 & P	ova and parasites
ОР	oropharynx; osteoporosis; outpatient

OPA	oropharyngeal airway
OPD	outpatient department
Ophth	ophthalmic
OPT	outpatient
OPV	oral poliovirus vaccine
OR	operating room
ORIF	open reduction internal fixation
ORT	oral rehydration therapy
Orth	orthopedics
OS	left eye (oculus sinister)
08	mouth
OSA	obstructive sleep apnea
ОТ	occupational therapy; old tuberculin
OTC	over-the-counter
Oto	otology
OU	each eye (oculus unitas)
oz	ounce
OXT	oxytocin

Ρ

Р	percussion; phosphorus; physiology; poste- rior; presbyopia; progesterone; prolactin; pulse
P & A	percussion and auscultation
PA	pernicious anemia; physician's assistant;
	polyarteritis; posteroanterior; pulmonary artery
PA, pa	pathology
PAC	premature atrial contraction
PACAB	port-access coronary artery bypass
PADP	pulmonary artery diastolic pressure
PAMP	pulmonary arterial mean pressure
Pap	Papanicolaou smear
PAR	perennial allergic rhinitis; postanesthetic recovery
PARA (P <sub>1</sub> )	full-term infants delivered
paren	parenterally
PASP	pulmonary artery systolic pressure
PAT	paroxysmal atrial tachycardia
Path	pathology
Pb	presbyopia
PBC	primary biliary cirrhosis
PBI	protein-bound iodine
PBP	progressive bulbar palsy
PBT <sub>4</sub>	protein-bound thyroxine
PC	pheochromocytoma; prostate cancer
p.c.	after meals

РСА	prostate cancer
PCKD,	polycystic kidney disease
PKD	F J - J J
PCNL	percutaneous nephrolithotomy
PCO,	polycystic ovary syndrome
PCOS	
РСР	Pneumocystis carinii pneumonia
РСТ	plasmacrit time
PCU	progressive care unit
PCV	packed cell volume
PD	interpupillary distance; Parkinson's disease;
	peritoneal dialysis; postural drainage
PDA	patent ductus arteriosus
PDD	pervasive developmental disorder
PDL	periodontal ligament
PE	physical examination; preeclampsia
PEA	pulseless electrical activity
Peds	pediatrics
PEEP	positive end-expiratory pressure
PEF	peak expiratory flow rate
PEG	pneumoencephalogram; pneumoencepha-
DEL	lography
PEL	permissible exposure limit
per	by; through
PERLA	pupils equally reactive (responsive) to light and accommodation
PERRLA	pupils equal, round, reactive to light and accommodation
PET	positron emission tomography; preeclamp- tic toxemia
PFT	pulmonary function test
PG	pregnant; prostaglandin
PGH	pituitary growth hormone
PGL	persistent generalized lymphadenopathy
PH	past history; personal history; public health
рН	acidity; hydrogen ion concentration
PHN	postherpetic neuralgia
PI	present illness
PICU	pulmonary intensive care unit
PID	pelvic inflammatory disease
PIF	peak inspiratory flow
PIH PK	pregnancy-induced hypertension
PK PKD	pyruvate kinase; pyruvate kinase deficiency polycystic kidney disease
PKD PKR	partial knee replacement
PKK PKU	phenylketonuria
PKO PL	light perception
pl	placenta
PLC	platelet count
PLMS	periodic limb movements in sleep
	r F

PLS	primary lateral sclerosis	preg	pregnant
PLTS	platelets	preop	preoperative
PM	evening or afternoon; physical medicine;	prep	prepare
	polymyositis; postmortem	PRK	photorefractive keratectomy
РМА	progressive muscular atrophy	p.r.n.	as needed
PMDD	premenstrual dysphoric disorder	proct	proctology
РМН	past medical history	prog,	prognosis
PMI	point of maximal impulse	progn	1 0
PMN	polymorphonuclear neutrophils	PROM	passive range of motion; premature rupture
PMP	past menstrual period; previous menstrual		of membranes
	period	pro time	prothrombin time
PMR	physical medicine and rehabilitation; poly-	PRRE	pupils round, regular, and equal
	myalgia rheumatica	Prx	prognosis
PMS	premenstrual syndrome	PS, Ps	psoriasis
PMT	premenstrual tension	PSA	prostate-specific antigen
PMVS	prolapsed mitral valve syndrome	PSS	progressive systemic sclerosis; physiologic
PN	peripheral neuropathy; postnatal		saline solution
PN, Pn,	pneumonia	psych	psychiatry
PNA,		РТ	paroxysmal tachycardia; physical therapy;
pneu,			prothrombin time
pneum		pt	patient; pint
PND	paroxysmal nocturnal dyspnea; postnasal drip	PTA	percutaneous transluminal angioplasty
PNH	postnatal headache	PTE	pulmonary thromboembolism
Pno PNP	pneumothorax	PTC PTCA	percutaneous transhepatic cholangiography
PNP PNS	peripheral neuropathy parasympathetic nervous system; peripheral	PICA	percutaneous transluminal coronary angioplasty
<b>FN3</b>	nervous system	PTD	permanent and total disability
РО, р.о.	by mouth; orally; phone order; postoperative	PTE	parathyroid extract; pulmonary thrombo-
POC	products of conception		embolism
polys	polymorphonuclear leukocytes	РТН	parathyroid hormone; parathormone
POMR	problem-oriented medical record	PTSD	posttraumatic stress disorder
POS	polycystic ovary syndrome	PTT	partial thromboplastin time; prothrombin
pos	positive		time
post-op	postoperatively	PU	peptic ulcer; pregnancy urine; prostatic
РР	placenta previa; postpartum; postprandial		urethra
	(after meals); pulse pressure	PUD	peptic ulcer disease; pulmonary disease
ppb	parts per billion	pul	pulmonary
PPBS	postprandial blood sugar	P & V	pyloroplasty and vagotomy
PPD ppm	purified protein derivative parts per million	PV	peripheral vascular; plasma volume; poly- cythemia vera
PPS	postperfusion syndrome; postpolio syn-	PVC	premature ventricular contraction
	drome; progressive systemic sclerosis	PVD	peripheral vascular disease
РРТ	partial prothrombin time	PVE	prosthetic valve endocarditis
PPV	positive-pressure ventilation	PVOD	peripheral vascular occlusive disease
PR	peripheral resistance; pulse rate	PVS	persistent vegetative state
Pr	presbyopia; prism	PVT	paroxysmal ventricular tachycardia
pr	by rectum	pvt	private
PRA	plasma renin activity	PWB	partial weight-bearing
PRC	packed red cells	PWP	pulmonary wedge pressure
PRE	progressive restrictive exercise	Px	prognosis

Q	
q	every
qd, q.d.	every day
qh, q.h	every hour
q 2 h	every 2 hours
QID, qid,	four times a day
q.i.d.	
qm	every morning
qn	every night
qns	quantity not sufficient
qod	every other day
qoh	every other hour
QOL	quality of life
qs	quantity sufficient
qt	quart; quiet
<b>q.q.</b>	each
quad	quadrant; quadriplegia; quadriplegic

## R

R	rectal; respiration; right
RA	refractory anemia; rheumatoid arthritis;
	right arm; right atrium
rad	radiation absorbed dose
RAF	rheumatoid arthritis factor
RAI	radioactive iodine
RAIU	radioactive iodine uptake determination
RAS	reticular activating system
RAST	radioallergosorbent
RAT	radiation therapy
RBBB	right bundle branch block
RBC	red blood cell; red blood count
RBCV	red blood cell volume
RBE	relative biologic effects
RCA	right coronary artery
RD	respiratory distress; retinal detachment
RDA	recommended daily allowance
RDS	respiratory distress syndrome
RE	right eye
reg	regular
rehab	rehabilitation
rem	roentgen-equivalent-man
<b>REM sleep</b>	rapid eye movement sleep
RER	renal excretion rate
resp	respiration
RF	renal failure; respiratory failure; rheumatoid factor; rheumatic fever
RFS	renal function study
RH	right hand

RHD	rheumatic heart disease
Rh neg	Rhesus factor negative
Rh pos	Rhesus factor positive
RIA	radioimmunoassay
RICE	rest, ice, compression, elevate
Rick	rickettsia
RIST	radioimmunosorbent
RK	radial keratotomy
RL	right leg
RLC	residual lung capacity
RLD	related living donor
RLE	right lower extremity
RLL	right lower lobe
RLQ	right lower quadrant
RLS	restless legs syndrome
RM	respiratory movement
RMD	repetitive motion disorder
RML	right mediolateral
RMSF	Rocky Mountain spotted fever
RNA	ribonucleic acid
RND	radical neck dissection
R/O	rule out
ROA	radiopaque agents
ROM	range of motion; rupture of membranes
ROP	retinopathy of prematurity
ROPS	rollover protection structures
ROS	review of systems
ROT	right occipitis transverse
RP	radiopharmaceuticals; Raynaud's phenom-
	enon; relapsing polychondritis; retrograde
	pyelogram
RPF	renal plasma flow
RPG	retrograde pyelogram
rpm	revolutions per minute
RPO	right posterior oblique
RPR	rapid plasma reagin
RQ	respiratory quotient
R&R	rate and rhythm
RR	recovery room; respiratory rate
RSD	repetitive stress disorder
RSDS	reflex sympathetic dystrophy syndrome
RSHF	right-sided heart failure
RSI RSR	repetitive stress injuries regular sinus rhythm
RSV	
-	right subclavian vein
RT	radiation therapy; renal transplantation;
rt	respiratory therapy right; routine
RTA	renal tubular acidosis
rt lat	right lateral
11 141	iigiit latelal

rtd	retarded
RU	roentgen unit; routine urinalysis
RUE	right upper extremity
RUL	right upper lobe
RUQ	right upper quadrant
RV	residual volume; right ventricle
RVG	radionuclide ventriculogram
RVH	right ventricular hypertrophy
RVS	relative value schedule
RW	ragweed
Rx	prescription; take; therapy; treatment

### S

C			
		SH	seru
<u>s</u>	without	sh	sho
S-A	sinoatrial node	SI	satı
S & A	sugar and acetone	SICU	sur
SA	salicylic acid; sinoatrial; sperm analysis;	SIDS	sud
	surgeon's assistant	sig	let i
SAAT	serum aspartate aminotransferase	SIRS	syst
SAB	spontaneous abortion	SIS	sali
SACH	self-assessed change in health	SISI	sho
SAD	seasonal affective disorder	SLE	St. 1
SAH	subarachnoid hemorrhage		er
SAL	sensorineural activity level; sterility assur-	SLND	sen
	ance level; suction-assisted lipectomy	SLPS	seru
Sal, Salm	salmonella	SM	sim
SALP	salpingectomy; salpingography; serum	sm	sma
	alkaline phosphatase	SMA	seq
Salpx	salpingectomy	SMAC	seq
SAM	self-administered medication program	SMG	sen
SARS	severe acute respiratory syndrome	SMR	sub
SAS	short arm splint; sleep apnea syndrome; social	SMRR	sub
	adjustment scale; subarachnoid space	SNR	sigr
SB	small bowel; spina bifida; stillbirth; suction	SNRI	sero
	biopsy		in
SBE	subacute bacterial endocarditis	SNS	sen
SBO	small bowel obstruction		ne
SC, sc	subcutaneous	<b>SO</b>	salp
SC	Snellen chart; spinal cord	SOAP	sym
SCA	sickle cell anemia		su
SCC	squamous cell carcinoma	SOB	sho
SCD	sudden cardiac death	SOM	sero
schiz	schizophrenia	SONO	son
SCI	spinal cord injury	SOP	star
SCID	severe combined immune deficiency	SOS	if n
SCT	sickle cell trait	spec	spe
SD	septal defect; shoulder disarticulation;	SPECT	sing
	spontaneous delivery; standard deviation;		to
	sudden death	SPF	skir

SDAT	senile dementia of Alzheimer's type
SDAT	standard deviation of the mean
SDM	sudden death syndrome
sec	second
sed rate	sedimentation rate
seg	segmented neutrophils
SEM	scanning electron microscopy
semi	half
SES	subcutaneous electric stimulation
sev	sever; severed
SF	scarlet fever; spinal fluid
SG	serum globulin; skin graft
SGA	small for gestational age
SH	serum hepatitis; sex hormone; social history
sh	shoulder
SI	saturation index
SICU	surgical intensive care unit
SIDS	sudden infant death syndrome
sig	let it be labeled
SIRS	systemic inflammatory response syndrome
SIS	saline infusion sonohysterography
SISI	short increment sensitivity index
SLE	St. Louis encephalitis; systemic lupus erythematosus
SLND	sentinel lymph node dissection
SLPS	serum lipase
SM	simple mastectomy
sm	small
SMA	sequential multiple analysis
SMAC	sequential multiple analysis computer
SMG	senile macular degeneration
SMR	submucous resection
SMRR	submucous resection and rhinoplasty
SNR	signal-to-noise ratio
SNRI	serotonin and norepinephrine reuptake
	inhibitor
SNS	sensory nervous system; sympathetic
6 <b>0</b>	nervous system
SO SOAD	salpingo-oophorectomy
SOAP	symptoms, observations, assessments, plan; subjective, objective, assessment, plan
SOB	shortness of breath
SOM	serous otitis media
SONO	sonography
SOP	standard operating procedure
SOS	if necessary
spec	specimen
SPECT	single photon emission computerized
	tomography
SPF	skin protective factor; sun protective factor

sp gr	specific gravity	TAH-BSO	total abdominal hysterectomy with bilateral
SPP	suprapubic prostatectomy		salpingo-oophorectomy
SPR	scanned projection radiography	TAO	thromboangiitis obliterans
SQ	subcutaneous	ТВ	tuberculosis
SR	sedimentation rate; stimulus response;	TBD	total body density
	system review	TBF	total body fat
SRS	smoker's respiratory syndrome	TBG	thyroxine-binding globulin
<b>SS</b>	half	TBI	thyroxine-binding index
SS	signs and symptoms; Sjögren's syndrome;	TBW	total body weight
	soap solution	TCD	transcranial doppler
SSE	soap suds enema	TCDB	turn, cough, deep breathe
SSRI	selective serotonin reuptake inhibitor	ТСР	time care profile
SSU	sterile supply unit	TD	total disability; transdermal
ST	esotropia; sclerotherapy	TDM	therapeutic drug monitoring
staph	staphylococcus	TDT	tone decay test
stat	immediately	TE	tetanus; tonsillectomy
STD	sexually transmitted disease; skin test dose	TEE	transesophageal echocardiography
STH	somatotropic hormone	temp	temperature
STK	streptokinase	TEN	toxic epidermal necrolysis
strab	strabismus	TENS	transcutaneous electrical nerve stimulation
strep	streptococcus	TES	treadmill exercise score
STS	serologic test for syphilis	TFS	thyroid function studies
STSG	split thickness skin graft	TGA	transposition of great arteries
subcu,	subcutaneous	THA	total hip arthroplasty
sub-Q		THR	total hip replacement
SUI	stress urinary incontinence	TIA	transient ischemic attack
supp	suppository	TIA-IR	transient ischemic attack incomplete
surg	surgical; surgery		recovery
SVC	superior vena cava	TIBC	total iron-binding capacity
SVD	spontaneous vaginal delivery	TID, tid,	times interval difference; three times a day
SVG	saphenous vein graft	t.i.d.	
SVN	small volume nebulizer	tinct	tincture
SX	symptom reduction	TJA	total joint arthroplasty
Sx	symptoms	ТКА	total knee arthroplasty
Sz	seizure	ТКО	to keep open
		TKR	total knee replacement
		TLC	tender loving care; total lung capacity
Т		TLE	temporal lobe epilepsy
-		ТМ	temporomandibular; tympanic membrane
Т	temperature; thrombosis	TMD	temporomandibular disease; temporoman-
T1 through	thoracic vertebrae		dibular disorder
T12		TMJ	temporomandibular joint
T3	triiodothyronine	TMs	tympanic membranes
<b>T4</b>	thyroxine	Tn	normal intraocular tension
T & A	tonsillectomy and adenoidectomy	TND	term normal delivery

TNF

TNI

TNM

ТО

top

tumor necrosis factor total nodal irradiation

telephone order

topically

tumor, nodes, metastases

TA, TAB

tab

TACT

TAF

TAH

therapeutic abortion

tumor angiogenesis factor

total abdominal hysterectomy

target air-enema computed tomography

tablet

ТР	testosterone propionate; total protein
TPA, tPA	tissue plasminogen activator; Treponema
	pallidum agglutination
TPBF	total pulmonary blood flow
TPI	Treponema pallidum immobilization
TPN	total parenteral nutrition
TPR	temperature, pulse, respiration
TPUR	transperineal urethral resection
TR	tuberculin residue
tr	tincture
trach	trachea; tracheostomy
TRBF	total renal blood flow
TRH	thyrotropin-releasing hormone
Trich	trichomonas
TS	Tourette syndrome
TSD	Tay-Sachs disease
TSE	testicular self-examination
TSH	thyroid-stimulating hormone
TSP	total serum protein
TSS	toxic shock syndrome
TST	thallium stress test; tuberculin skin test
TT	thrombin time
TTH	thyrotropic hormone
TULIP	transurethral ultrasound-guided laser-
	induced proctectomy
TUMT	transurethral microwave therapy
TUR	transurethral resection
TURP	transurethral resection of prostate; prostatectomy
TV	tidal volume; tricuspid valve
TVH	total vaginal hysterectomy
TW	tap water
TWE	tap water enema
Tx	traction; treatment

## U

U	units
U/A, UA	urinalysis
UB	urinary bladder
UC	ulcerative colitis; urine culture; uterine
	contractions
UCD	usual childhood diseases
UCG	urinary chorionic gonadotropin; uterine
	chorionic gonadotropin
UCR	unconditioned reflex
UE	upper extremity
UFR	uroflowmeter; uroflowmetry
UG	upper gastrointestinal; urogenital
UGI	upper gastrointestinal

UK	unknown
UL	upper lobe
	* *
ULQ	upper left quadrant
umb	umbilical; umbilicus
UN	urea nitrogen
ung	ointment
UOQ	upper outer quadrant
UPP	urethral pressure profile
UR	upper respiratory
ur	urine
URD	upper respiratory disease
URI	upper respiratory infection
urol	urology
URQ	upper right quadrant
URT	upper respiratory tract
US	ultrasonic; ultrasonography
USP	United States Pharmacopeia
UTI	urinary tract infection
UV	ultraviolet
UVJ	ureterovesical junction

### V

V	ventral; visual acuity
VA	vacuum aspiration; visual acuity
vag	vaginal
VAS	vasectomy
VB	viable birth
VBAC	vaginal birth after cesarean
VBP	ventricular premature beat
VC	acuity of color vision; vena cava; vital
	capacity
VCUG	voiding cystourethrogram
VD	venereal disease
VDG	venereal disease, gonorrhea
VDH	valvular disease of heart
VDRL	Venereal Disease Research Laboratory
VDS	venereal disease, syphilis
VE	visual efficiency
Vent, ventr	ventral
VEP	visual evoked potential
VER	visual evoked response
VF	ventricular fibrillation; visual field; vocal fremitus
V fib	ventricular fibrillation
VG	ventricular gallop
VH	vaginal hysterectomy
VHD	valvular heart disease; ventricular heart
<b>X</b> /T	disease
VI	volume index

vit cap	vital capacity
VLDL	very-low-density lipoprotein
VP	venipuncture; venous pressure
V & P	vagotomy and pyloroplasty
VPC	ventricular premature contraction
VPRC	volume of packed red cells
VS, vs	vital signs
VSD	ventricular septal defect
VTAs	vascular targeting agents
VV	varicose veins
VVF	vesicovaginal fistula
VZV	varicella-zoster virus (chickenpox)

## W

W	water
WA	while awake
WB	weight-bearing; whole blood
WBC	white blood cell; white blood count
W/C, w/c	wheelchair
wd	wound
WD, w/d	well-developed
WDWN	well-developed, well-nourished
wf	white female
w/n	well-nourished
WNL	within normal limits

w/o	without
WR, W.r.	Wassermann reaction
wt	weight
w/v	weight by volume

## Х

X	xerophthalmia
x	multiplied by; times
XDP	xeroderma pigmentosum
XM	cross-match
XR	x-ray
XT	exotropia
XU	excretory urogram

### Y

y/o	year(s) old
YOB	year of birth
yr	year
Ζ	
Z	atomic number; no effect; zero
zyg	zygote

## INDEX

Note: Page numbers in **boldface** indicate tables/figures.

### А

Abbreviations, 1 assisted fertilization, 427 cardiovascular system, 150 diagnostic procedures/pharmacology, 461 digestive system, 247 drug administration, 458 ears, 333 endocrine system, 394 eyes, 322 integumentary system, 367 lymphatic and immune systems, 181, 182 medical terminology, introduction to, 15 muscular system, 112, 113 nervous system, 309 relating to human body, in health and disease, 41 reproductive system, 428 respiratory system, 212, 213 skeletal system, 82, 83 special senses, 339 urinary system, 274 using, 1, 11 Abdomen, 41 quadrants of, 33 regions of, 32-33 Abdominal aortic aneurysms, 141 breathing, 211 cavity, 32 CT, 243 hysterectomy, 420 sounds, 444 ultrasound, 243 thrust maneuver, 208 Abdominocentesis, 6, 451 Abdominopelvic cavity, 32 Abduction, muscular, 99 Abductor, 99 Ablation, 273 Abnormal, 8 Abortion, 425 Abrasion, 358 Abruption placentae, 426

Abscess, 358 Absence epilepsy, 303 Absorption, 233 Accessory organs, 226 Accommodation, 326 ACE, 288 inhibitor, 147 Acetabulum, 70 Acetaminophen, 459 Acetone, 449 Acetylcholine, 289 Achilles tendinitis, 109 Achilles tendon, 96 Acid reducers, 244 Acidosis, 449 Acne vulgaris, 355 Acne, 355 Acoustic, 333 nerves, 334 Acquired immunity, 170 Acquired immunodeficiency syndrome (AIDS), 172, 173 Acromegaly, 384 Acromion, 67 Acronym, 13 Acrophobia, 306 ACTH (Adrenocorticotropic hormone), 380, 384 Actinic keratosis, 363 Active immunity, 170 Activities of daily living, 111 Acuity, 326 Acute, 13 glaucoma, 329 nasopharyngitis, 202, 519 necrotizing ulcerative gingivitis, 235 otitis media, 335 pain, 443, 459 purulent otitis media, 335 renal failure, 263 respiratory distress syndrome (ARDS), 205 ADAM (Androgen Decline in the Aging Male), 410 Adam's apple, 197 ADD (Attention deficit disorder), 306 Addiction, 8, 458 Addison's disease, 391

Adduction, muscular, 99 Adductor, 99 Adenectomy, 39 Adenitis, 38 Adenocarcinoma, 38, 177 Adenoids, 161, 166 Adenoma, 38 Adenomalacia, 38 Adenosclerosis, 38 Adenosis, 38 ADH (Antidiuretic hormone), 380, 384 ADHD (Attention deficit/hyperactivity disorder), 306 Adhesion, 105, 271, 328 Adipocytes, 382 Adipose layer, 353 tissue, 37, 353 Adjective, 4 Adjunct, 111 Adjuvant, 181 Adjuvant therapy, breast cancer and, 181 Adnexa eye, 322, 323 oculi, 322 pathology, 327 Adrenal, 391 capsule, 391 cortex, 391 glands, 260, 378, 382, 391 functions of, 391-392 medulla, 391 Adrenaline, 391 Adrenalitis, 391, 520 Adrenocorticotropic hormone (ACTH), 380, 384 Adult acne, 361 hypothyroidism, 386 rickets, 75 stem cell, 35 Advanced maternal age, 427 Adverse drug reaction, 458 Aerophagia, 238 Afferent neurons, 288 A fib, 140 Afterbirth, 423, 425 Age, immune response and, 170 Age-related macular degeneration, 329 Agglutination testing, 448 Aging, 41 Agoraphobia, 306 AIDS (Acquired immunodeficiency syndrome), 172, 173 Airborne transmission, 39 Air conduction, 334 Air embolism, 142 Air sacs, 198

Airway inflammation, 202 obstruction, 208 Albinism, 357 Albino, 357 Albumin, 449 Albuminuria, 449 Alcoholic hepatitis, 241 Alcoholism, 308 ALD (Aldosterone), 380, 391 Aldosterone (ALD), 380, 391 Aldosteronism, 392 Alert, 299 Allergen, 168, 170 Allergic reaction, 170 Allergic rhinitis, 203 Allergist, 163 Allergy, 170, 203 desensitization, 172 Allogenic bone marrow transplant, 79 ALND (Axillary lymph node dissection), 179 Alopecia, 356 areata, 356 capitis totalis, 356 universalis, 356 Alpha cells, 388 ALS (Amyotrophic lateral sclerosis), 303 Altitude anoxia, 208 hypoxia, 208 sickness, 208 Alveoli, 193, 198 Alzheimer, Alois, 13 Alzheimer's disease, 13, 298 Amblyopia, 331 Amebiasis, 240 Amebic dysentery, 240 Amenorrhea, 418-419 Ametropia, 330 Amnesia, 298 Amniocentesis, 426, 451 Amnion, 423 Amnionic fluid, 423 Amniotic cavity, 423 fluid, 423 sac. 423 Amobarbital, 304 Amyotrophic lateral sclerosis (ALS), 303, 521 Anabolic steroids, 382 Anabolism, 233 Anal atresia, 40 Anal fissure, 240 Anal sphincter muscles, 102 Analgesic, 459 Anaphylactic shock, 170

Anaphylaxis, 170 Anaplasia, 38 Anastomosis, 245 Anatomic position, 28 Anatomic reference system, 26, 28-31 Anatomy, 28, 41 Androgen Decline in the Aging Male (ADAM), 410 Androgens, 380, 391 Andropause, 409-410 Anemia, 143, 448 pathologies of, 143-144 Anemia sickle cell, 35, 144 Anesthesia, 304-305 Anesthesiologist, 296 Anesthetic, 304 Anesthetist, 296 Aneurysm, 141, 149, 301 Aneurysmectomy, 149 Aneurysmoplasty, 149 Aneurysmorrhaphy, 149 Angiitis, 140 Angina, 137 pectoris, 137 Angiogenesis, 177 Angiogram, 6, 145, 331 Angiography, 6, 145 Angiostenosis, 140 Angiotensin-Converting Enzyme, 147 Anhidrosis, 356 Anisocoria, 328 Ankles, 71 Ankylosing spondylitis, 74 Ankylosis, 72, 335 Anomaly, 40 Anorchism, 410 Anorectal, 231 disorders, 240-241 Anorexia, 237 nervosa, 237 Anoscope, 243 Anoscopy, 243 Anovulation, 417 Anoxia, 208 Antacids, 244 Antagonistic muscle pairs, 98 Anteflexion, 415 Antepartum, 424 Anterior, 30, 31, 41 chamber, 325 cruciate ligament, 71 fontanelle, 61 segment of eyes, 324-325 uveitis, 327 Anterior lobe pituitary gland, 384 Anteroposterior projection, 453

Anthracosis, 206 Antiangiogenesis, 177 Antianxiety drugs, 308 Antiarrhythmic, 147 Antibiotic, 176 ointment, 460 resistant bacteria, 175 Antibody, 168, 169 therapy, 172-173 Anticholingeric, 111 Anticoagulant, 147, 353 Anticonvulsant, 304, 459 Antidepressant, 308, 459 Antidiuretic hormone (ADH), 380, 384 Antiemetic, 244 Antifungal, 176 Antigen, 136, 168 Antigen-antibody reaction, 168 reaction specialized cells of, 169-170 Antihistamines, 170 Antihypertensive, 146 Anti-inflammatory, 459 Antimycotic, 176 Antineoplastic, 180 Antipsychotic drug, 308 Antipyretic, 459 Antisocial personality disorder, 307 Antispasmodic, 111 Antithyroid drug, 387 Antitussive, 210 Antiviral drug, 176 Antrum, 229 Anuria, 263 Anus, 224, 226, 231, 246 Anvil, 333 Anxiety disorders, 305-306 Anxiolytic drugs, 308 Aorta, 131 Aortic aneurysms, 141 Aortic semilunar valve, 127, 129 Aortic valve stenosis, 140 Aparoscopy, 419 Apathy, 299 Apex, 126 Apgar score, 425 Aphasia, 301 Aphonia, 204 Aphthous ulcers, 234 Aplasia, 38 Aplastic anemia, 143 Apnea, 207 Aponeurosis, 96 Appendage, 63 Appendectomy, 12 Appendicitis, 11 Appendicular, 63 skeleton, 63

Appendix, vermiform, 167, 230 Aqueous, 325 fluid, 325 humor, 325 Arachnoid membrane, 291 Arachnophobia, 306 ARDS (Acute respiratory distress syndrome), 205 Areata, 356 Areola, 414 Arms, 67-68 Arrector pili, 355 Arrhythmias, cardiac, 140, 149 Arterial blood, 131 Arterial circulation, 131–132 Arteriectomy, 149 Arteries, 124, 131-132 coronary, 127 hardening of, 141 pathology of, 141 Arterioles, 132 Arteriomalacia, 6 Arterionecrosis, 6 Arteriosclerosis, 6, 141 Arteriostenosis, 6 Arthralgia, 12 Arthritis, 73 Arthrocentesis, 78, 451 Arthrodesis, 79 Arthrolysis, 79 Arthroplasty, 79-80 Arthrosclerosis, 72 Arthroscope, 78 Arthroscopic surgery, 79 Arthroscopy, 78 Articular cartilage, 61 Articulations, 61 Artificial eye, 332 Artificial immunity, 170 Artificial insemination, 427 Artificial kidney, 270 Artificial pacemaker, 148 Asbestosis, 206 Ascending, 230 colon, 230 tracts, 288 Ascites, 241 Asperger's disorder, 306 Asperger's syndrome, 306 Asphyxia, 208 Asphyxiation, 208–209 Aspiration, 206 Aspiration pneumonia, 206 Aspirin, 147 baby, 147 Assessment, 442 Assisted fertilization, abbreviations/terms related to, 427 Assisted reproductive technology, 427 Associative neurons, 288 Asthma, 201-202 peak flow meter, 209 treatment, 202 Asthmatic, 201 Astigmatism, 330 Ataxia, 106 Atelectasis, 205 Atherectomy, 147 Atheroma, 12, 137 Atherosclerosis, 136 Athlete's foot, 175, 362 Atonic, 106 Atresia, 40 Atria, 127 Atrial disorders, 140 Atrial fibrillation, 140 Atrioventricular node, 131 Atrophy, 105 Atropine, 111 Attention deficit disorder (ADD), 306 Attention deficit/hyperactivity disorder (ADHD), 306 At term, 423 Atypical pneumonia, 205-206 Audiogram, 337 Audiological evaluation, 336 Audiologist, 335 Audiometer, 337 Audiometry, 337 Auditory, 333 nerve fibers, 334 ossicles, 65, 333 tubes, 333 Augmentation, 421 Aural temperature reading, 442 Auricle, 333 Auscultation, 443-444 Autism, 306 Autistic disorder, 306 Autoimmune disorders, 170, 171 Autologous bone marrow transplant, 79 Automated external defibrillator, 149 Autonomic nerve fibers, 295 Autonomic nervous system, 296 AV node, 131 Axial skeleton, 63 Axillary lymph node dissection (ALND), 179 Axillary lymph nodes, 166 Axillary temperature reading, 442 Axis, 100 Axon, 288 Azoospermia, 411

#### В

Baby aspirin, 147

Baby teeth, 228 Bacilli, 174 Bacteria, 174-175 antibiotic resistant bacteria, 175 septic shock, 175 Bacterial endocarditis, 139 pneumonia, 206 skin infections, 362 vaginosis, 412 Bactericide, 176 Bacteriostatic, 176 Bacteriuria, 449 Bad breath, 236 cholesterol, 144 Bag of waters, 423 Balanitis, 409 Baldness, 356 Ball and socket joints, 62 Balloon angioplasty, 147 Barbiturate, 304 Bariatrics, 234 Bariatric surgery gastric bypass surgery, 245 gastric lap-band, 245 Barium, 452 enema, 243, 452 swallow, 243, 452 Barotrauma, 335 Bartholin's glands, 413 Basal cell carcinoma, 363 layer, 352 Bashful bladder syndrome, 268 Basic diagnostic procedures, 440 Basic metabolic panel, 448 Basophils, 135 B cells, 169 Beats per minute (bpm), 442 Becker's muscular dystrophy, 107 Bedsore, 359 Bed-wetting, 268 Behavioral therapy, 309 Bell's palsy, 303 Belly button, 33, 423 Benign, 38, 76, 176 brain tumor, 300 prostatic hyperplasia, 266 prostatic hypertrophy, 267 tumors, 176 Beta-blockers, 147 Beta cells, 388 Biceps, 102 brachii, 102 femoris, 102

Bicuspids, 129, 228 Bicuspid valve, 129 Bifida, 74 Bifocals, 332 Bilateral, 31 hysterosalpingo-oophorectomy, 421 orchidectomy, 411 salpingo-oophorectomy, 420 Bile, 231 Biliary, 232 calculus, 242 system, 232 tree, 232 Bilirubin, 231 Binaural testing, 337 Binocular, 322 vision, 322 Biopsy, 364 breast, 179 Bipolar disorders, 307 Birth canal, 425 control pills, 420 defect, 40 injuries, 41 multiple, 422-423 Birthmarks, 359 Bitewing radiographs, 454 Blackhead, 356 Black lung disease, 206 Bladder retraining, 274 ultrasound, 268 Bleed, 301 Blepharoplasty, 366 Blepharoptosis, 326 Blindness, 330-331 Blind spot, 325, 331 Blood, 124 arterial, 131 components, 135 disorders of, 142 dyscrasia, 142 flow, 165 through the heart, 127, 129 gases, 136 poisoning, 143 Rh factor, 136 sugar, 231 tests, 145, 446-448 types, 136 urea nitrogen, 448 vessels, 124, 131, 140 Bloodborne, transmission, 39 Blood pressure, 134, 432, 443 classifications of, 145

B lymphocytes, 169 Body, 229 cavities, 26, 31-34 directions, 28, 30 planes, 30 of sternum, 67 systems, 26, 29 uterus, 415 vertebrae, 69 Body mass index, 238 Boils, 362 Bolus, 233, 461 infusion, 461 Bone, 58 anatomic landmarks of, 61 conduction, 334 density testing, 78 marrow, 58, 61, 161 marrow aspiration, 78 marrow biopsy, 78 marrow transplants, 78 pathology of, 75-77 scans, 78, 457 skull, 65-66 structure of, 60 surgery on, 81 tissues of, 60-61 tumors of, 76 Bone-conserving hip resurfacing, 80 Borborygmus, 234 Borderline personality disorder, 307 Borrelia burgdorferi, 174 Botox, 366 Botulism, 240 Bowels, 226 incontinence, 240 movement, 234 sounds, 444 bpm (Beats per minute), 442 Brachytherapy, 180 Bradycardia, 140 Bradykinesia, 106 Bradypnea, 207 Brain, 285 cross section, 290, 291 disorders, 298 injuries, 298-299 inner structures of, 294 parts and functions of, 292 protective covering, 290 tumors, 299-300 waves, 288 Brainstem, 292, 293-294 Brand name drugs, 458 Braxton Hicks contractions, 423 Breast(s)

augmentation, 421 cancer, 418 detection of, 178-179 male, 178 treatment of, 179 types of, 178 palpation, 179 pathology of, 418 reconstruction, 422 reduction, 421, 525 self-examination, 178-179 structures of, 414 treatment of, 421-422 Breastbone, 67 Breathing, 199 Breathing disorders, 207-208 Breech presentation, 426 Bright red blood in the stool, 241 Bright's disease, 264 Broken bone, 76 Broken hip, 76 Bronchi, 193, 198 pathology of, 204 treatment of, 210 Bronchial tree, 198 Bronchioles, 198 Bronchodilator, 202, 210 Bronchopneumonia, 205 Bronchorrhea, 204 Bronchoscope, 209 Bronchoscopy, 209 Bronchospasm, 202 Brown lung disease, 206 Bruise, 357 Bruit, 444 Bruxism, 236 Bulbourethral glands, 409 Bulbous nose, 361 Bulimia, 237 nervosa, 237 Bulk-forming laxatives, 244 Bulla, 358 Bundle of His, 131 Bunion, 73 Burn, 364 classifications of, 364 Bursa, 58, 62-63 Bursectomy, 79 Bursitis, 73 Buttonhole bypass, 148 Bypass surgery, 148 Byssinosis, 206

### С

Cachexia, 237

Calcaneus, 71 Calcitonin, 380 Calcium channel blockers, 147 Calciuria, 449 Calculus, 236 dental, 236 urinary, types/locations of, 265 Callus, 77, 362 Canal of Schlemm, 325 Cancer, 176, 177, 179–181. See also Specific types of cancer Cancer of the testis, 411 Candida albicans, 235 Candidiasis, 175 Canines, 228 Canker sores, 234 Canthus, 322 Capillaries, 124, 133-134 Capillary puncture, 448 Capitis, 356, 362 Capsaicin, 459 Capsule endoscopy, 243 Caput medusae, 241 Carbohydrate, 233 Carbon dioxide (CO2), 136 Carbuncle, 362 Carcinoma, 177 in situ, 177 Cardiac, 4 arrest, 140 ischemia, 137 Cardiac apex, 127 arrhythmia, 140 catheterization, 145 dysrhythmias, 392 muscle, 98 sphincter, 229 Cardiocentesis, 451 Cardiologist, 136 Cardiomegaly, 139 Cardiomyopathy, 139 Cardioplegia, 110 Cardiopulmonary resuscitation (CPR), 149 Cardiopuncture, 451 Cardiovascular, 126 Cardiovascular system, 29 abbreviations for, 150 diagnostic procedures, 145–146 functions of, 126 medical specialties related to, 136 pathology of, 136-145 structures of, 126-131 blood vessels, 131-134 heart, 126–131 treatment procedures of, 146-150 Cardioversion, 149

Carditis, 139 Carotid artery, 131 Carotid endarterectomy, 148 Carotid ultrasonography, 304, 456 Carpals, 68, 107 Carpal tunnel, 107 release, 107 syndrome, 107-108 Carpi, 101 Carrier, 240 Cartilage, 58, 61 Cartilaginous joint, 62 Castration, 411 Casts, 449 Catabolism, 233 Cataract, 328 surgery, 332 Catatonic behavior, 307 Catheterization, 268, 273 CAT scan, 269 Caudal, 30 Causalgia, 303 Cauterization, 366 Cavity, 236 CBC (Complete blood cell) count, 448 CD (Contact dermatitis), 359 Cecum, 167, 230 Cell membrane, 34 Cells, 34 somatic, 35 stem, 34-35 structure, 34 Cellular response, 170 Cellulite, 354 Cellulitis, 362 Cementum, 228 Centesis, 6, 440, 451 Central nervous system (CNS), 287, 290-295 Cephalalgia, 297 Cephalic, 30 Cerebellum, 292, 293 Cerebral, 292 concussion, 298 contusion, 298 cortex, 292 hemispheres, 292 lobes, 292-293 palsy, 41, 303 thrombosis, 300-301 Cerebrospinal fluid, 291 Cerebrovascular accident, 300 Cerebrum, 292 Cerumen, 333 Cervical, 69 cancer, 417 dysplasia, 417

lymph nodes, 166 radiculopathy, 302 vertebrae, 69 Cervicitis, 418 Cervix, 415 pathology of, 417-418 of tooth, 228 treatment of, 420 uteri, 415 Cesarean delivery, 426 section, 426 CF (Cystic fibrosis), 37, 206-207 CFS (Chronic fatigue syndrome), 13, 105 Chalazion, 326 Chancre, 412 Cheekbones, 65 Cheilitis, 234 Cheilosis, 234 Chemabrasion, 366 Chemical peel, 366 thyroidectomy, 387 Chemoprevention, breast cancer and, 179-180 Chemotherapy, 179 Chest cavity, 31 imaging, 209 percussion, 207 x-rays, 209 Chewing, 233 Cheyne-Stokes breathing, 213 Cheyne-Stokes respiration, 207 Chickenpox, 176 Chilblains, 360 Childbirth, 426 diagnostic procedures for, 426 pathology of, 425-427 treatment procedures for, 426-427 Chiropractor, 71 Chlamydia, 412 Chloasma, 357 Choked disk, 329 Choking, 208 Cholangiogram, 243 Cholangiography, 243 Cholangitis, 242 Cholecystalgia, 242 Cholecystectomy, 246 Cholecystic, 232 Cholecystitis, 242 Choledocholithotomy, 246 Cholelith, 242 Cholelithiasis, 243 Cholera, 240 Cholesterol, 143

interpretation, 144 lowering drugs, 147 Chondroma, 73 Chondromalacia, 73 Chondroplasty, 79 Chorion, 423 Chorionic villus sampling, 426 Choroid, coat, 324 Chromosomes, 35-36, 41 Chronic bronchitis, 201 glaucoma, 329 lymphocytic thyroiditis, 386 pain, 443, 459 renal failure, 263 venous insufficiency, 141-142 Chronic fatigue syndrome (CFS), 13, 105 Chronic obstructive pulmonary disease (COPD), 201 Chyme, 234 Cicatrix, 362 Cilia, 196, 322 Ciliary body, 325-326 Cineradiography, 456 Circadian cycle, 385 Circumcision, 411 Circumduction, 100 muscular. 99 Circumscribed, 358 Cirrhosis, 241 Claudication, 106 Claustrophobia, 306 Clavicle, 67 Clavus, 362 Cleft lip, 235 palate, 235 Clitoris, 413 Clone, 173 Closed angle glaucoma, 329 architecture MRI, 455 fracture, 76 Closed reduction, bone fracture, 81 Clot-busting drug, 147 Clubbing, 356 Clubfoot, 76 Cluster headaches, 298 CMV (Cytomegalovirus), 176 CNS (Central nervous system), 287, 290-295 Coagulation, 147 Coal miners pneumoconiosis, 206 Coccyx, 70 Cochlea, 334 Cochlear duct, 334 Cochlear implant, 338 Cognition, 298

Cognitive-behavioral therapy, 309 Cognitive therapy, 309 Coitus, 422 Cold sores, 235 Colectomy, 245 Colic, 264 Collagen, 353 Collagen replacement therapy, 366 Collapsed lung, 205 Collar bone, 67 Colles' fracture, 76 Colon, 230-231 Colonoscopy, 243 Color blindness, 330 word roots indicating, 5 Colorectal carcinoma, 178, 238 Colostomy, 12, 245 Colostrum, 425 Colotomy, 13 Colpitis, 418 Colpopexy, 420 Colporrhaphy, 420 Colporrhexis, 418 Colposcopy, 419 Coma, 299 Comatose, 299 Combined screening, 426 Combining forms, 1, 4 Comedo, 355 Comminuted fracture, 76 Common bile duct, 232 carotid, 131 cold, 202-203 hepatic duct, 232 Communicable disease, 39, 41 Comorbidity, 238 Compact bone, 60 Compartment syndrome, 107 Complement, 170 Complete blood cell (CBC) counts, 448 Complete fracture, 76 hysterectomy, 420 Complete injury, spinal cord, 109-110 Complex regional pain syndrome, 303 Compliance, 458 Compound fracture, 76 Compression fracture, 76 Compromised, 171 Compulsions, 306 Computed tomography (CT) scan, 243, 269, 304, 451, 454 Concave lenses, 332 Conception, 422 Concussion, 298

Conduction system, 130 Conductive hearing loss, 336 Cone biopsy, 420 Cones, 325 Confinement, 423 Congenital disorder, 26, 40-41 immunodeficiency, 171 Congestion, 138 Congestive heart failure, 10, 138-139 Conization, 420 Conjunctiva, 323 treatment of, 323 Conjunctivitis, 327 Conjunctivoplasty, 332 Connecting neurons, 288 Connective tissue, 37-38 Conn's syndrome, 392 Conscious, 299 Consciousness, 299 Constipation, 240 Contact dermatitis (CD), 359 Contact lenses, 332 Contagious disease, 39 Contaminated, 39 Context, 8 Continuous ambulatory peritoneal dialysis, 271 cycling peritoneal dialysis, 271 Continuous positive airway pressure (CPAP), 211-212 Contraceptives, 420 Contraction, 98 Contracture, 106 Contraindication, 458 Contrast medium, 451-452 Contrecoup, 299 Controller medicines, asthma treatment, 202 Contusion, 357 cerebral, 299 Conventional radiography, 452 Conventional radiology, 452 Convergence, 326 Conversion disorder, 308 Convex lenses, 332 Cooley's anemia, 144 COPD (Chronic obstructive pulmonary disease), 201 Copulation, 422 Cord blood, 35 Corium, 353 Corn, 362 Cornea, 326 pathology of, 326-327 treatment of, 332 Corneal abrasion, 327

transplant, 332 ulcer, 328 Coronal plane, 28, 455 Coronary arteries and veins, 127, 131 artery, 127 artery bypass graft, 148 artery disease, 136 thrombosis, 142 Corporis, 362 Corpus, 415 callosum, 292 luteum, 394, 422 Corrective lenses, 332 Corticosteroid, 391 drug, 173 Cortisol, 380, 391 Cortisone, 392 Cortisone ointment, 460 Cosmetic surgeon, 355 Costals, 67 Costochondritis, 73 Cough medicine, 210 Coumadin, 147 Counter blow, 299 Coup, 299 Cowper's glands, 409 CPAP (Continuous positive airway pressure), 211-212 CPR (Cardiopulmonary resuscitation), 149 Crackle, 444 Cradle cap, 356 Cramp, 106 Cranial, 31 cavity, 31 hematoma, 298-299 nerves, 295 Craniectomy, 81 Craniocele, 298 Cranioplasty, 81 Craniostenosis, 75 Craniotomy, 81 Cranium, 4, 63 C-reactive protein (CRP), 448 Creatinine, 448 Creatinuria, 449 Crepitation, 77 Crepitus, 77 Cretinism, 386 Crib death, 209 Crohn's colitis, 239 Crohn's disease, 239 Cross-eyes, 330 Crossmatch test, 448 Croup, 203 Crown, tooth, 229 Crowning, 425

CRP (C-reactive protein), 448 Cruciate ligament, 71 Crust, 357 Cryosurgery, 366 Cryptorchidism, 410 Crystalline lens, 326 C-section, 426 CT (Computed tomography) scan, 243, 269, 454 Curettage, 366, 420 Curette, 420 Cushing's syndrome, 392 Cuspids, 228 Cutaneous, 352 Cuticle, 355 Cyanosis, 5, 208 Cyst, 348 Cystalgia, 265 Cystectomy, 272 Cystic duct, 232 Cystic fibrosis (CF), 37, 206-207 Cystitis, 265 Cystocele, 266 Cystodynia, 265 Cystogram, 268 Cystography, 268 Cystolith, 265 Cystopexy, 272 Cystorrhaphy, 272 Cystoscope, 268 Cystoscopy, 268 Cytology, 34, 41 Cytomegalovirus (CMV), 176 Cytoplasm, 34, 41 Cytotoxic drug, 173, 180

### D

D & C (Dilation and curettage), 420 Dacryoadenitis, 327 Dandruff, 356 Deafness, 336 Debridement, 366 Decibels, 337 Deciduous dentition, 228 Decubitus, 445 ulcer, 359 Deep tendon reflexes (DTR), 110 Deep veins, 132 Deep vein thrombosis (DVT), 142 Defecation, 234 Defibrillation, 149 Defibrillator, 149 Degenerative, 241 joint disease, 73 Dehydration, 237, 530 Delirious, 299

Delirium, 299 tremens, 308 Deltoid muscle, 102 Delusion, 307 Dementia, 298 Demyelination, 303 Dendrites, 288 Dendritic cells, 169 Dense connective tissues, 37 Dental calculus, 236 caries, 236 diseases, 235-236 plaque, 236 prophylaxis, 244 radiography, 454 Dentin, 228 Dentist, 234 Dentition, 228 Deoxygenated, 130 Deoxyribonucleic acid (DNA), 36 Depression, 99, 307 muscular, 99 Depressor, 99 Depressor anguli oris, 99 Dermabrasion, 366 Dermatitis, 359-360 Dermatologist, 14, 355 Dermatopathy, 366 Dermatoplasty, 366 Dermatosis, 361 Dermis structure of, 353 tissues within, 353 Descending, 231 colon, 231 tracts, 288 Detached retina, 329 laser treatment of, 332 Deterioration, 105 Developmental disorder, 40 Developmental reading disorder, 306 Diabetes insipidus, 385 mellitus, 389 Diabetic coma, 390 ketoacidosis, 390 nephropathy, 263 retinopathy, 390 Diagnosis, 13 Diagnostic procedures, abbreviations related to, 461 Diagnostic ultrasound, 146, 456 Dialysate, 270 Dialysis, 270-271 Diaphoresis, 356

Diaphragm, 31, 198-199, 200 Diaphragmatic breathing, 211 Diaphysis, 61 Diarrhea, 6, 241 Diastole, 134 Diastolic pressure, 134, 443 Diazepam, 458 Dictionary, 1 using, 9-10 Differential diagnosis, 13 Differentiation, 169 Digestion, 233 Digestive enzymes, 233 Digestive system, 38, 168 abbreviations, 247 diagnostic procedures of, 243 structures of, 226-235 treatment procedures of, 244-246 Digital, 269 rectal examination, 269 subtraction angiography, 145 Digitalis, 147 Digoxin, 147 Dilated cardiomyopathy, 139 Dilation, 420 childbirth and, 424 of eyes, 331 Dilation and curettage (D & C), 420 Diopter, 331 Diphtheria, 203 Diplopia, 329-330 Dipstick, 449 Direct fetal monitoring, 424 Diseases outbreak of, 40 transmission of, 39 types of, 40 Dislocation, 73 Dissociative disorders, 306-307 Dissociative identity disorder, 306-307 Distal, 30-31 epiphysis, 61 Distal phalange, 68 Distention, 263 Diuresis, 268 Diuretics, 147, 270, 384 Diverticulectomy, 245 Diverticulitis, 238 Diverticulosis, 238 Diverticulum, 238 DNA (Deoxyribonucleic acid), 36 Dominant gene, 35 Dopamine, 289 Doppler echocardiogram, 456 Doppler ultrasound, 146 Dorsal, 30, 41

cavity, 31 recumbent position, 445-446 surface, 31 Dorsiflexion, 100 muscular, 99 Dorsum, 227 Double helix, 36 pneumonia, 205 vision, 329 Double RRs, 6 Dowager's hump, 75, 76 Down syndrome, 37 Drug antipsychotic, 308 interaction, 458 methods of administration, 459-460 screening, 449 clot-busting, 147 Drug administration, abbreviations and symbols, 458 Dry eye, 327 Dry mouth, 235 Dry type macular degeneration, 329 DTR (Deep tendon reflexes), 110 Dual x-ray absorptiometry, 78 Duchenne muscular dystrophy, 107 Ductal carcinoma in situ, 178 Ducts, 165 Ductus deferens, 408 Due date, 423 Duodenal ulcers, 237 Duodenum, 230 Duplex ultrasound, 145–146 Dupp sound, 444 Dura mater, 290-291 DVT (Deep vein thrombosis), 142 Dwarfism, 76 Dysfunctional, 8 Dyskinesia, 106 Dyslexia, 306 Dysmenorrhea, 419 Dyspepsia, 238 Dysphagia, 236 Dysphonia, 204 Dysplasia, 38 Dysplastic nevi, 363 Dyspnea, 207, 531 Dysrhythmia, 392 Dystaxia, 106 Dysthymia, 307 Dysthymic disorder, 307 Dystonia, 106 Dysuria, 268

### Ε

E. coli, 240, 263

Earache, 335 Eardrum, 333 Earlobe stick, 447 Ears, 285, 320 abbreviations relating to, 333 diagnostic procedures of, 336-337 functions of, 333 medical specialties related to, 335 normal action of, 334 pathology of, 335-336 structures of, 333-334 treatment procedures of, 337-338 Earwax, 333 Eating disorders, 237, 257 EBV (Epstein-Barr virus), 175 Ecchymosis, 357 Echocardiogram, 456 Echocardiography, 456 Echoencephalography, 304 Eclampsia, 426 Ectopic, 425 pregnancy, 425 Ectropion, 327 Eczema, 360 Edema, 11, 263, 327 Edentulous, 228 Effacement, 424 Efferent neurons, 288 Egg, 415 EIB (Exercise-induced bronchospasm), 202 Ejaculate, 409 Ejaculatory duct, 409 Electrical impulses, 130 Electrocardiogram, 146 Electrocardiography, 146 Electroencephalogram, 304 Electroencephalography, 304 Electrolysis, 367 Electrolytes, 270, 391 Electromyogram, 111 Electromyography (EMG), 111 Electroneuromyography, 111 Elevation, 99 muscular, 99 ELISA (Enzyme-linked immunosorbent assay), 172 Emaciated, 237 Embolism, 142 air, 142 fat, 142 Embolus, 77, 142 Embryo, 422 Embryonic stem cell, 35 Emesis, 238 EMG (Electromyography), 111 Emmetropia, 326 Empathy, 307

Emphysema, 201, 203 Empyema, 205 Emulsification, 234 Enamel, tooth, 228 Encephalitis, 298 Encephalocele, 298 Endarterectomy, 148 Endarterial, 11, 131 Endemic, 40 Endocarditis, 139, 175 Endocardium, 126 Endocervicitis, 418 Endocrine glands, 38 system, 29 abbreviations related to, 394 functions of, 380 medical specialties related to, 382 pathology of, 383 structures of, 380, 382 Endocrinologist, 382 Endocrinopathy, 383 Endolymph, 334 Endometrial biopsy, 419 Endometriosis, 417 Endometritis, 417 Endometrium, 416 Endorphins, 289 Endoscope, 243, 450 Endoscopic surgery, 450 Endoscopy, 440, 450-451 procedures, 243 Endosteum, 61 Endothelium, 37 Endotracheal intubation, 210 Endovaginal ultrasound, 419 End-stage coronary artery disease, 136 End-stage renal disease (ESRD), 263 Enema, 243 Enlarged prostate, 267 Enteric coating, 460 Enteric fever, 240 Enteritis, 238 Entropion, 327 Enuresis, 268 Enzyme-linked immunosorbent assay (ELISA), 172 Eosinophils, 135 Epicanthus, 322 Epicardium, 126 Epicondylitis, 108 Epidemic, 40, 41 Epidemiologist, 40 Epidermis, 352-353 Epididymis, 407 Epididymitis, 410 Epidural

anesthesia, 304 hematoma, 299 space, 291 Epigastric region, 32 Epiglottis, 193, 197, 229 Epilepsy, 303 Epinephrine, 380, 391 Epiphysis, 61 Episiorrhaphy, 427 Episiotomy, 426 Epispadias, 267 Epistaxis, 204 Epithelial tissues, 37, 352 Epithelium, 37 Eponym, 13 Epstein-Barr virus (EBV), 175 Equilibrium, 334 Erectile dysfunction, 409 Erection, 408 Ergonomics, 111 Eructation, 238 Erythema, 360-361 Erythema infectiosum, 360 Erythema multiforme, 360 Erythema pernio, 360 Erythrocytes, 5, 36, 135, 136, 144, 145, 146, 167, 199, 231, 448 Erythrocyte sedimentation rate, 448 Erythroderma, 361 Esophageal reflux, 236 varices, 236 Esophagogastroduodenoscopy, 243 Esophagus, 224, 226, 229 pathology of, 236 role of, 229 treatment of, 244 Esotropia, 330 ESRD (End-stage renal disease), 263 Essential hypertension, 145 Estimated date of confinement, 423 Estrogen, 381, 392 ESWL (Extracorporeal shockwave lithotripsy), 271 Ethmoid bone, 65 Ethmoid sinuses, 197 Etiology, 39 Eupnea, 207, 208 Eustachian tubes, 333 Eustachitis, 335 Euthyroid, 8 Eversion, 327 Exacerbation, 303 Examination positions, 440, 445-446 Examination procedures, 442-445 Excessive mucus production, 201 Exchange of gases, 199

Excision, 112, 365 Excisional biopsy, 365 Excretory urography, 268 Exercise-induced bronchospasm (EIB), 202 Exercise physiologist, 102 Exfoliate, 365 Exfoliative, 419 cytology, 365 dermatitis, 361 Exhalation, 199 Exocrine glands, 38, 39 Exophthalmos, 386 Exostosis, 76 Exotropia, 330 Extension, muscular, 99 Extensor, 99 Extensor carpi muscles, 101 External anal sphincter, 231 auditory canal, 333 auditory meatus, 65 carotid, 131 fixation, bone fracture, 82 genitalia, 407 oblique, 101 respiration, 199 Extracorporeal shockwave lithotripsy (ESWL), 271 Extraocular, 324 Extraoral radiography, 454 Extrauterine pregnancy, 425 Exudate, 13 Eyeball, 324 segments of, 324-325 treatment of, 332 Eyebrows, 322 Eyelashes, 322 Eyelids, 322 pathology of, 326-327 treatment of, 332 Eyes, 320 abbreviations related to, 339 adnexa of, 310-312 artificial, 332 diagnostic procedures of, 331 functions of, 322 laser treatments of, 332-333 medical specialties related to, 326 muscles of, 322, 323 normal action of, 326 pathology of, 326-331 structures of, 322-326 treatment procedures of, 331-333 white of, 324 Eye socket, 322

#### F

Face, bones of, 65-66 Facelift, 367 Factitious disorder, 307 by proxy, 307 Fainting, 299 Fallen bladder, 266 Fallopian tubes, 405, 415 pathology of, 417 treatment of, 420 False positive, 172 False ribs, 67 Farsightedness, 330 FAS (Fetal alcohol syndrome), 10, 40 Fascia, 94, 96, 112 Fasciitis, 102, 362 Fascioplasty, 112 Fasciotomy, 112 Fasting blood sugar, 389 Fat, 37, 163 cells, 354 hormone secreted by, 382 embolus, 77 Fat embolism, 142 Fat-soluble vitamins, 163 Fecal occult blood test, 243 transmission, 39 Feces, 234 Feet, 71 Female genitalia external, 407, 413 internal, 407, 414 pattern baldness, 356 perimeum, 407 reproductive system, 29 secondary sex characteristics, 393 urethra, 262 Femoral, 71 neck, 71 Femur, 71 Fenestration, 337 Fertility specialist, 427 Fertilization, 422 FESS (Functional endoscopic sinus surgery), 210 Fetal alcohol syndrome (FAS), 10, 40 monitoring, 424 ultrasound, 426, 456 Fetus, 422 Fever blisters, 235 Fibrillation, 140 Fibrinogen, 134

Fibroadenomas, 418 Fibrocystic breast disease, 418 Fibromyalgia syndrome, 102 Fibrosis, 206 Fibrous dysplasia, 75 Fibrous joints, 61 Fibula, 71 Fifth disease, 360 Fimbriae, 415 Fingernails, structures of, 355 Fingers, 68, 448 First degree burn, 365 First number, Snellen chart, 331 First trimester screening, 426 Fissure, 13, 240, 292, 359 Fistula, 13, 266 Flaccid, 409 Flares, 238, 303 Flat-plate of the abdomen, 269 Flatulence, 234 Flatus, 234 Flesh-eating bacteria, 362 Flexion, 99 muscular, 99 Flexor, 99 carpi muscles, 101 Floaters, 329 Floating kidney, 264 ribs, 67 Flu, 204 Fluid-filled lesions, 358 Fluorescein angiography, 331 Fluorescein staining, 331 Fluoroscopy, 455-456 Follicle, 415 Follicle stimulating hormone (FSH), 381, 384 Folliculitis, 356 Fontanele, 61 Foodborne transmission, 39 Food poisoning, 240 Foramen, 61 magnum, 61 Foreskin, 408 Formed elements, blood, 135 Fovea centralis, 325 Fracture treatment of, 81-82 wrist, 76 Fraternal twins, 423 Free edge, 355 Frontal bone, 63 lobe, 292 plane, 28

sinuses, 197 Frown lines, 366 Fructosamine test, 389 FSH (Follicle stimulating hormone), 381, 384 Full thickness burn, 365 Functional disorder, 40 endoscopic sinus surgery (FESS), 210 Functioning pituitary tumors, 384 Fundus, 229, 331, 415 Funduscopy, 331 Fungal skin infections, 362 Fungus, 175 Funny bone, 68 Furuncles, 362 Fusion, 79, 81

#### G

Gait, 398 Galactorrhea, 418 Gallbladder, 224, 226, 232 pathology of, 242-243 treatment of, 246 Gallstone, 242 Gamete, 36, 392 Gametic cell mutation, 37 Gamma cameras, 457 Gamma-ray camera, 457 Ganglion, 108, 288 Ganglion cyst, 108 Gangrene, 239, 362 Gastralgia, 5 Gastrectomy, 244 Gastric bypass, 245 juices, 233-234 lap-band, 245 ulcers, 237 Gastritis, 6, 237 Gastroduodenostomy, 245 Gastrodynia, 5 Gastroenteritis, 5, 237 Gastroenterologist, 234 Gastroesophageal reflux disease (GERD), 236 Gastroesophageal sphincter, 229 Gastrointestinal (GI), tract, 226 Gastrorrhea, 237 Gastrosis, 4 Gastrostomy tube, 244 Gender, 237 Gene, 35 General anesthesia, 305 health, 170

Generalized anxiety disorder, 305 seizure, 303 Generic drug, 458 Genes, 35 Genetic, 26 disorders, 37 engineering, 37 mutation, 36-37 Geneticist, 35 Genetics, 35 Genital herpes, 412 Genitalia, 407 Genital warts, 412 Genitourinary, 263, 409 Genome, 35 GERD (Gastroesophageal reflux disease), 236 Geriatrics, 41 Geriatrician, 41 German measles, 176 Gerontologist, 41 Gerontology, 41 Gestation, 423-424 Gestational diabetes mellitus, 389 GH (Growth hormone), 381, 384 Giantism, 384 Gigantism, 384 Gingiva, 227 Gingivectomy, 244 Gingivitis, 236 Girdle, 67 GI (Gastrointestinal) series, 243 GI (Gastrointestinal) tract, 226 Glands, 26, 38 pathology/procedures of, 38-39 Glans penis, 408 Glaucoma, 329 Glial cells, 290 Globe, 324 Glomerulonephritis, 264 Glomerulus, 260 Glucagon, 381, 388 Glucocorticoids, 392 Glucophage, 389 Glucose, 231, 388 Gluteus maximus, 102 Glycogen, 231, 388 Glycosuria, 449 Goiter, 386 Golfer's elbow, 109 Gonadotropin, 392 Gonads, 378, 382 functions of, 392-394 pathology of, 394 treatment of, 394 Gonorrhea, 412

Good cholesterol, 144 Gout, 73 Gouty arthritis, 73 Granulation tissue, 362 Granuloma, 362-363 Graves' disease, 386 Gray matter, 290 Greenstick fracture, 76 Groin, 32 Gross hematuria, 449 Group A strep, 362 Growth hormone (GH), 381, 384 Guillain-Barré syndrome, 303 Gums, 227 Gynecologist, 416 Gynecomastia, 394

## Η

Hair, 350, 352, 355 follicles, 355 pathology of, 356 Halitosis, 236 Hallucination, 307 Hallux valgus, 73 Hammer, 333 Hamstring group of muscles, 102 Hamstring injury, 109 Hands, 68 Hard palate, 227 Hard tissue sarcomas, 177 Harelip, 235 Hashimoto's thyroiditis, 386 HbA1c, 389 HCG (Human chorionic gonadotropin), 381 HDL (High-density lipoprotein) cholesterol, 144 Head femur, 71 pathology of, 297-298 Headache, 297 Health, immune response and, 170 Hearing diagnostic procedures of, 336-337 loss, 336 pathology of, 335-336 treatment procedures of, 337-338 Hearing aid, 337 Heart, 124, 126 attack, 137 blood flow through, 127, 129 chambers, 127 congestive failure, 138 cross section of, 128 diseases, diabetes and, 390 external view, 127

failure, 138 murmur, 139, 444 pericardium, 126 pulmonary circulation, 130 sounds, 444 systemic circulation, 130 valves, 127-130, 139-140 walls of, 126-127 Heartbeat, 130-131, 140 Heartburn, 14, 236 Heat rash, 356 Heel, 447 bone, 71 spurs, 109 Heimlich maneuver, 208 Helicobacter pylori, 237 Helix, 36 Hemangioma, 140, 359 Hemarthrosis, 73 Hematemesis, 238 Hematocrit, 448 Hematologist, 136, 163 Hematoma, 357 cranial, 298-299 epidural, 299 subdural, 299 Hematopoietic, 61 Hematuria, 449 Hemianopia, 330 Hemiparesis, 110 Hemiplegia, 110 Hemiplegic, 110 Hemoccult test, 243 Hemochromatosis, 142 Hemodialysis, 270 Hemoglobin, 135 A1c testing, 389 Hemolytic, 144, 167 anemia, 144 uremic syndrome, 263 Hemophilia, 37, 41 Hemopoietic, 35, 61 Hemoptysis, 205 Hemorrhage, 6, 143 Hemorrhagic stroke, 301 Hemorrhoidectomy, 246 Hemorrhoids, 241 Hemospermia, 411 Hemostasis, 149 Hemothorax, 205 Heparin, 353 Hepatectomy, 246 Hepatic, 231 Hepatitis, 241 virus A, 241

B, 241 C, 241 D, 241 E, 241 Hepatomegaly, 6, 241 Hepatorrhaphy, 246 Hereditary disorders, 37 Heredity, immune response and, 170 Hernia, 105, 236 Herniated disk, 74 Herniation, 298 Herpes labialis, 235 Herpes simplex virus type 2, 412 Herpes zoster, 175 Hertz (Hz), 337 Hiatal hernia, 236 Hiccups, 106 Hicks, John Braxton, 423 Hidrosis, 354 High blood pressure, 144 High-density lipoprotein (HDL) cholesterol, 144 Highly vascular, 227, 460 High specific gravity, 449 Hinge joints, 62 Hips, 70 osteoporotic fracture of, 76 replacement of, 80 Hip socket, 70 Hirsutism, 356 His, bundle of, 131 Histamine, 170, 353 Histologist, 37 Histology, 37, 41 HIV (Human immunodeficiency virus), 39, 171, 412 Hives, 361 Hobnail liver, 241 Hodgkin's disease, 178 lymphoma, 178 Holter monitor, 146 Home blood glucose monitoring, 389 Homeostasis, 31, 260, 296, 380 Hordeolum, 327 Horizontal planes, 28 Horizontal recumbent position, 445 Hormone replacement therapy, 420 Hormones, 380 fat cells, secreted by, 382 Hormone therapy, prostate cancer and, 274 HPV (Human papilloma virus), 412 Human chorionic gonadotropin (HCG), 381, 394 genome, 35 growth hormone, 381 therapy, 385 papilloma virus (HPV), 412

Human body, structure of, 34 Human immunodeficiency virus (HIV), 39, 171, 412 Humerus, 67 Humor, 325 Humpback, 75 Huntington's disease, 37 Hydration, 448 Hydrocele, 410 Hydrocephalus, 175, 298 Hydrocortisone, 392 Hydronephrosis, 263 Hydroureter, 265 Hymen, 413 Hyperactivity, 106, 306 Hypercalcemia, 387 Hypercapnia, 208 Hypercortisolism, 392 Hypercrinism, 383 Hyperemesis, 238 Hyperesthesia, 303 Hyperextension, 99 Hyperglycemia, diabetes and, 388 Hypergonadism, 394 Hyperhidrosis, 356 Hyperinsulinism, 388 Hyperkinesia, 106 Hyperlipidemia, 143 Hypermenorrhea, 419 Hyperopia, 330 Hyperparathyroidism, 387 Hyperpituitarism, 384 Hyperplasia, 38 Hyperpnea, 208 Hyperproteinuria, 263 Hypersensitivity, 170 Hypertension, 8, 144-145 pathology of, 144 treatment of, 146-147 Hyperthermia, 442 Hyperthyroidism, 386 Hypertonia, 106 Hypertrophy, 38, 267 Hyperventilation, 208 Hypnotherapy, 309 Hypnotic, 304 Hypocalcemia, 387 Hypochondriac, 32, 308 Hypochondriasis, 308 Hypocrinism, 383 Hypodermic syringe, 460 Hypogastric region, 33 Hypoglycemia, diabetes and, 389 Hypogonadism, 394 Hypokinesia, 106 Hypomenorrhea, 419 Hypoparathyroidism, 387

Hypoperfusion, 140 Hypopituitarism, 384 Hypoplasia, 38 Hypopnea, 208 Hypoproteinemia, 263 Hypospadias, 267 Hypotension, 8, 145 Hypothalamus, 292, 293, 383 regulatory functions of, 294 Hypothermia, 442 Hypothyroidism, 386 Hypotonia, 106 Hypoxemia, 208 Hypoxia, 208 altitude, 208 Hysterectomy, 420 types of, 420-421 Hysterosalpingography, 419 Hysteroscope, 419 Hysteroscopy, 419 Hz (Hertz), 337

latrogenic illness, 40 IBC (Inflammatory breast cancer), 178 IBD (Inflammatory bowel disease), 238-239 Ibuprofen, 459 Ichthyosis, 361 ICSH (Interstitial cell-stimulating hormone), 381 I & D (Incision and drainage), 366 Identical twins, 423 Idiopathic disorder, 40 hypertension, 145 pulmonary fibrosis, 206 Idiosyncratic reaction, 458 IF (Intrinsic factor), 144 lq, 169 lleectomy, 245 lleitis, 239 lleocecal sphincter, 230 lleostomy, 245 Ileum, 13, 167, 230 lleus, 238 Iliac region, 33 llium, 13, 70 Imaging systems, compared, 451 techniques, 440, 451-452 Immobilization, 81 Immune serum, 172 Immune system, 29, 161 abbreviations, 181, 182 functions/structures of, 168-174

lymph nodes, cooperating with, 163 medical specialties related to, 163 pathology/diagnostic procedures of, 170-172 treatment of, 172-174 Immune reaction, 168 Immunity, 170 Immunization, 170 Immunodeficiency disorder, 171 Immunoglobulin, 168, 169 Immunologist, 163 Immunosuppressant, 173 Immunosuppression, 173 Immunotherapy, 172 Impacted, 335 cerumen, 335 Impetigo, 362 Impingement syndrome, 107 Implant, 80 Implantable cardioverter defibrillator, 149 Implantation, 422 Impotence, 409 Impulse, 288 Impulse-control disorders, 307 Incision, 364 Incisional biopsy, 364 Incision and drainage (I & D), 366 Incisors, 228 Incomplete fracture, 76 Incontinence, 268 Incomplete injury, spinal cord, 109 Incus, 333 Indigestion, 238 Indirect contact transmission, 39 Induced abortion, 425 Indwelling catheter, 273 Infantile osteomalacia, 75-76 Infarction, 138 Infection, 13 medications to control, 176 Infectious disease, 40 hepatitis, 241 mononucleosis, 175 myringitis, 323 polyneuritis, 303 Inferior, 30 conchae, 66 vena cava, 133 Infertility, 427 specialist, 427 Infestation, 362 Infiltrating, 178 ductal carcinoma, 178 lobular carcinoma, 178 Inflammation, 13 Inflammatory bowel disease (IBD), 238-239 Inflammatory breast cancer (IBC), 178

Influenza, 204, 540 Infundibulum, 415 Ingrown toenail, 357 Inguinal hernia, 239, 540 lymph nodes, 166 Inhalation, 199 administration, 459-460 Inhaled corticosteroids, 202 Inhaler, 210 Inhibit, 176 Injections, types of, 460 Inner canthus, 322 ear, 320 pathology of, 335-336 structures of, 333-334 treatment procedures for, 337-338 Innervation, 288 Insomnia, 301 Instillation, 419 Insulin, 381, 388 deficiency, 389 resistance, 389 Insulinoma, 388 Insulin shock, 390 Intact skin, 168 Integumentary system, 29, 352 abbreviations, 367 diagnostic procedures of, 364-365 functions of, 352 medical specialties related to, 355 pathology of, 355-363, 364 structures of, 352-355 treatment of, 365-367 Interatrial septum, 127 Intercellular fluid, 165 Interferon, 169 Intermenstrual bleeding, 419 Intermittent claudication, 106 Internal anal sphincter, 231 Internal carotid, 131 fixation, 82 genitalia, 407 oblique, 101 respiration, 199 stye, 326 Internet, searching for definitions on, 10 Internist, 234 Interstitial, 8, 266 cell-stimulating hormone (ICSH), 384 cystitis, 266 fibrosis, 206 fluid, 165 lung diseases, 206

Interventricular septum, 127 Intervertebral disks, 70 Intestinal adhesions, 239 obstruction, 239 Intestines diseases of, infectious, 240 treatment of, 245 See also Large intestine; Small intestine Intracranial pressure, 81, 300 Intradermal injection, 460 Intramuscular, 8 injection, 460 Intraocular, 324 lens, 332 pressure (IOP), 325 Intraoral radiography, 454 Intrauterine device (IUD), 420 Intravenous contrast medium, 452 injection, 460 Intravenous pyelogram (IVP), 268-269 Intrinsic factor (IF), 144 Intubation, 210 Intussusception, 239 In utero, 422 Invasive ductal carcinoma, 178 lobular carcinoma, 178 In vitro fertilization, 427 Inversion, 327 Involuntary muscles, 98 Involution, 425 Ionizing radiation, 452 IOP (Intraocular pressure), 324 Iridectomy, 332 Iridotomy, 332 Iris, 320, 326 pathology of, 327-328 treatment of, 332 Iritis, 327 Iron deficiency anemia, 144 overload disease, 142 Irritable bowel syndrome, 238 Ischemia, 137 Ischemic, 137, 301 heart disease, 137 stroke, 300-301 Ischium, 70 Itching, 360 Itch mite, 362 IUD (Intrauterine device), 420 IVP (Intravenous pyelogram), 268-269

#### J

```
Jaundice, 241
Jawbone, 66
Jejunum, 230
Jock itch, 362
Joint replacement, 79–80
Joints, 58
pathology of, 72–73
replacement of, 79–80
surgery on, 79–80
types of, 61–63
Juvenile
diabetes, 389
rheumatoid arthritis, 73
```

### K

Kaposi's sarcoma, 172 Kegel exercises, 274 Keloid, 363 Keratin, 352 Keratitis, 328 Keratoplasty, 332 Keratosis, 363 Ketones, 450 Ketonuria, 449-450 Keyhole bypass, 148 Kidneys, 258 diseases, diabetes and, 390 failure, 263 pathology of, 263-268 stones, 265 removal of, 271 transplant, 271 treatment of, 271 urinary system and, 260-262 Kidney, Ureters, Bladder (KUB), 269 Kleptomania, 307 Kneecap, 71 Knee-chest position, 446 Knees, 71 ligaments of, 63 replacement of, 80 Koilonychia, 356 KUB (Kidney, Ureters, Bladder), 269 Kyphosis, 74-75

### L

Labia, 226, 413 majora, 413 minora, 413 Labial frenum, 226 Labor stages of, 424 and childbirth, 424-425 and delivery, 424 Laboratory tests, 440, 446-450 Labyrinth, 333 Labyrinthectomy, 338 Labyrinthitis, 335 Labyrinthotomy, 338 Laceration, 14, 359, 418 Lacrimal apparatus, 320, 323 bones, 66 canal, 323 duct, 323 fluid, 323 glands, 323 sac, 323 Lacrimation, 323 Lactation, 425 Lacteals, 163, 233 Lactiferous ducts, 414 glands, 414 Lactogenic hormone, 381, 384 Lamina, 69 Laminectomy, 81 Laparoscope, 246, 451 Laparoscopic adrenalectomy, 392 cholecystectomy, 246 procedures, 450-451 Laparoscopy, 419, 450-451 Lap choley, 246 Large intestine, 224 digestive system and, 226, 230 Laryngectomy, 210 Laryngitis, 204 Laryngopharynx, 197 Laryngoplasty, 210 Laryngoplegia, 204 Laryngoscopy, 209 Laryngospasm, 204 Larynx, 193, 197 pathology of, 204 Laser (Light amplification by stimulated emission of radiation), 13, 366 iridotomy, 332 trabeculoplasty, 332 Laser-Assisted in Situ Keratomileusis (LASIK), 333 LASIK (Laser-Assisted in Situ Keratomileusis), 333 Last menstrual period, 423 Lateral, 31 epicondylitis, 108 projection, 453

Lateralis, 101 Laxatives, 244 LDL (Low-density lipoprotein), 144 Learning disorder, 306 Left atrium, 129 Left cerebral hemisphere, 292 Left hypochondriac region, 32 Left iliac region, 33 Left lower quadrant (LLQ), 33 Left lumbar region, 32 Left lung, 198 Left-sided heart failure, 138 Left upper quadrant (LUQ), 33 Left ventricle, 129 Legal blindness, 330-331 Legs, lower, 71 Lens, 320, 326 Lensectomy, 332 Leptin, 382, 394 Lesions, 14, 357 fluid-filled, 358 surface, 357-358 through the skin, 358-359 Lethargic, 299 Lethargy, 299 Leukemia, 143 Leukocytes, 5, 135-136 Leukopenia, 142 Leukorrhea, 418 Levator, 99 Levator anguli oris, 99 Levels of consciousness, 299, 309 LH (Luteinizing hormone), 381, 384 Lice, 362 Lid lift, 366 Ligaments, 58, 62 Ligation, 246 Light amplification by stimulated emission of radiation (Laser), 366 Lingual, 166 frenum, 227 tonsils, 166 Lipectomy, 367 Lipedema, 361 Lipid panel, 448 Lipocytes, 354 Lipoma, 363 Liposuction, 367 Lips, 226 Liquid connective tissue, 38 Liquid tissue sarcomas, 177 Lithotomy, 9, 271-272, 446 position, 446 Lithotripsy, 271 Little people, 76 Liver, 224, 226

digestive system and, 231 pathology of, 241 transplant, 246 treatment of, 246 LLQ (Left lower quadrant), 33 Lobar pneumonia, 205 Lobectomy, 211, 305, 387 Lobes, 198, 292 Local anesthesia, 304 Localized allergic response, 170 Lochia, 425 Lockjaw, 174, 298 Loose connective tissue, 38 Lordosis, 75 Lou Gehrig's disease, 303 Low back pain, 74 specific gravity, 449 sperm count, 411 Low-density lipoprotein (LDL), 144 Lower esophageal sphincter, 229 extremities, 63 eyelid, 322 GI tract, 226 series, 243 jaw, 228 jawbone, 66 leg, 71 respiratory tract, 196 Lubb sound, 444 Lumbago, 74 Lumbar, 33, 69 puncture, 304 radiculopathy, 302 regions, 32 vertebrae, 69 Lumen, 136 Luminous, 454 Lumpectomy, 179 Lung cancer, 207 Lungs, 193, 198 exchange of gases in, 199 external view of, 199 pathology of, 204-207 treatment of, 211-212 Lunula, 355 Lupus erythematosus, 361, 367 LUQ (Left upper quadrant), 33 Luteinizing hormone (LH), 381, 384 Luxation, 73 Lyme disease, 174 Lymph, 161, 165 capillaries, 165 nodes, 161, 163, 166 vessels, 163, 165

Lymphadenitis, 167 Lymphadenopathy, 167 Lymphangioma, 167 Lymphatic circulation, 163, 164 Lymphatic system, 29 abbreviations, 181, 182 additional structures, 166-167 fats/fat-soluble vitamins, absorption of, 163 functions of, 163 immune system and, 163 medical specialties related to, 163 pathology/diagnostic procedures of, 167-168 structures of, 163-167 tissues, waste removal from, 163 vessels, 161 Lymphedema, 168, 182 Lymph node dissection, 179 Lymph nodes, 161, 163 sites, 166 Lymphocytes, 135, 161, 163, 169 immune response and, 169 Lymphoid, 166 Lymphokines, 169 Lymphoma, 177-178

### Μ

Macrophage, 170 Macula, 325, 357 Macula lutea, 325 Macular degeneration, 329 Macule, 357 Magnetic resonance angiography, 455 Magnetic resonance imaging (MRI), 78, 304, 453-454 Malabsorption, 237 Malaise, 13, 362 Malaria, 175 Male, 405 breast cancer, 178 genitalia external, 407-408 internal, 408-409 menopause, 409 pattern baldness, 356 perineum, 407 reproductive system, 29 secondary sex characteristics, 393 sterilization, 411, 412 urethra, 262, 267 Malignant, 38, 76, 176 brain tumor, 300 cells, 168 hypertension, 145 melanoma, 364 tumors, 177

Malingering, 308 Malleolus, 71 Malleus, 333 Malnutrition, 237 Malocclusion, 228 Mammary glands, 354, 414 Mammograms, 179 Mammography, 179 Mammoplasty, 421-422 Mandible, 66 Mandibular arch, 228 Manic behavior, 307 Manipulation, 81 Manipulative treatment, 71 Mantoux PPD skin test, 210 Manubrium, 67 Mask of pregnancy, 357 Mastalgia, 418 Mastication, 233 Mast cells, 353 Mastectomy, 179, 422 Mastitis, 418 Mastodynia, 418 Mastoid bone cells, 333 Mastoid process, 61 Mastoidectomy, 337 Mastoiditis, 335 Mastopexy, 421 Mater, 290, 291 Maturation, 169 Maxillae, 65 Maxillary arches, 228 bones, 65 sinuses, 197 Maxillofacial surgery, 244 Measles, 175 Measles, mumps, and rubella vaccination (MMR), 176 Meatotomy, 273 Meatus, 65, 262 Meconium, 425 Medial, 31 epicondylitis, 109 Medialis, 101 Mediastinum, 198 Medical dictionary, 1 using, 9 Medical terms, basic, 13 Medulla, 260, 293-294 Medullary, 61 cavity, 60-61 Megaloblastic anemia, 144 Melanin, 353 Melanocytes, 353 Melanocyte-stimulating hormone (MSH), 384 Melanoma, 364

Melanosis, 5, 357 Melasma, 357 Melatonin, 381, 385 Melena, 241 Membrane, 33 Membranous, 126, 415 Memory aid, 288 Menarche, 416 Ménière's syndrome, 335 Meninges, 290-291 pathology of, 297-298 Meningitis, 298 Meningocele, 298 Meniscus, 61 Menometrorrhagia, 419 Menopause, 416 Menorrhagia, 419 Menses, 416 Menstrual cycle, 418 phases of, 416 Menstruation, 416 disorders of, 418-419 Mental health, 305-309 retardation, 37, 306 Mental disorders, treatments for, 308-309 Mesentery, 33 Metabolism, 233, 385-386 Metacarpals, 68 Metastasis, 177 Metastasize, 177 Metatarsals, 71 Metered-dose inhaler, 210 Methicillin-resistant Staphylococcus aureus (MRSA), 175 Metrorrhea, 417 Microcephalus, 175 Microorganism, 174 Microscopic examination, 449 Microscopic hematuria, 449 Micturate, 262 Micturition, 262 Midbrain, 293 Middle ear, 320, 333 pathology of, 335 structure of, 333 treatment procedures for, 337 Midline, 28 Midsagittal plane, 28, 30 Migraine headache, 298 Mild cognitive impairment, 298 Miliaria, 356 Milk ducts, 414 Minimally invasive coronary artery bypass, 148 Mirror laryngoscopy, 209 Miscarriage, 425 Mitral, 129

Mitral valve, 127, 129 Mitral valve prolapse, 139 MMR (Measles, mumps, and rubella vaccination), 176 Mobility, 72 Modified radical mastectomy, 179 Mohs' surgery, 366 Molars, 228 Moles, 363 Monaural testing, 337 Moniliasis, 175 Monochromatism, 330 Monoclonal, 173 Monoclonal antibodies, 173 Monocytes, 135–136 Mons pubis, 413 Mood disorders, 307 Mood stabilizing drugs, 308 Morbid, 238 Morbid obesity, 238 Morning sickness, 238 Motile, 409 Motility, 409 Motor nerve fibers, 295 Motor neurons, 288 Mouth, 224, 226 Mouth ulcers, 234 MRA, 454 MRI (Magnetic resonance imaging), 304, 451, 453-454 MRSA (Methicillin-resistant Staphylococcus aureus), 175 MSH (Melanocyte-stimulating hormone), 384 Mucosa, 416 Mucous, 14 membranes, 196 Mucus, 14, 196 Multidrug-resistant tuberculosis, 205 Multiparous, 424 Multiple births, 422-423 Multiple dysplastic nevi, 363 Multiple personality disorder, 306-307 Multiple sclerosis, 302-303 Multiples, 423 Mumps, 175-176 Muscle atrophy, 105 fibers, 96, 101-102 function, 106 innervation, 98 relaxant, 111 tissue, 38 types of, 96-98 tone, 105-106 voluntary movement of, 106 Muscles, 94 anterior view of, 103 contrasting motions of, 99 insertion, 101

naming, 100-102 origin, 101 posterior view of, 104 range of motion, 110 Muscular dystrophy, 37, 107, 545 Muscular system, 29 abbreviations related to, 112, 113 diagnostic procedures of, 110 functions of, 96 medical specialties related to, 102 pathology of, 102-110 structures of, 96 treatment procedures of, 111-112 Myalgia, 105 Myasthenia, 107 Myasthenia gravis, 107 Mycoplasma pneumonia, 206 Mycosis, 14 Mydriatic drops, 331 Myectomy, 112 Myelinated, 290 Myelin sheath, 290 Myelitis, 302 Myelodysplastic syndrome, 143 Myelogram, 304 Myelography, 304 Myeloma, 76 Myelopathy, 14 Myelosis, 302 Myocardial infarction, 137-138 muscle, 98, 126 Myocarditis, 139 Myocardium, 98, 126 blood supply to, 127 diseases of, 139 Myocele, 105 Myoclonus, 106 Myodynia, 105 Myofascial, 96 Myofascial pain syndrome, 107 Myofascial release, 111 Myolysis, 105 Myoma, 176, 417 Myomalacia, 105 Myomectomy, 420 Myometrium, 416 Myoparesis, 110 Myopathy, 14 Myopia, 330 Myoplasty, 6, 112 Myorrhaphy, 6, 112 Myorrhexis, 7, 105 Myosarcoma, 177 Myotomy, 112 Myotonia, 106

Myringotomy, 337 Myxedema, 386

### Ν

NAFLD (Nonalcoholic fatty liver disease), 242 Nails, 350, 352, 355 bed, 355 body, 355 pathology of, 356-357 Narcissistic personality disorder, 307 Narcolepsy, 302 Narcotic analgesics, 459 Nasal bones, 65 cannula, 212 cavity, 196 septum, 66, 196 Nasogastric intubation, 244 Nasolacrimal duct, 323 Nasopharyngeal tonsils, 166 Nasopharynx, 197 Natal, 7 Natural immunity, 170 pacemaker, 130 Nausea, 238 Navel, 33, 423 Nearsightedness, 330 Nebulizer, 210 Neck, tooth, 228 Necrotizing, 235, 362 Necrotizing fasciitis, 175, 362 Needle biopsy, 365 Needle breast biopsy, 179 Needlestick injury, 359 Neisseria gonorrhoeae, 412 Neonate, 425 Neonatologist, 416 Neonatology, 14 Neoplasm, 176 Nephrectasis, 263 Nephrectomy, 284 Nephritis, 264 Nephrolith, 265 Nephrolithiasis, 265 Nephrolithotomy, 271 Nephrologist, 262 Nephrolysis, 271 Nephrons, 260 Nephropathy, 263 Nephropexy, 271 Nephroptosis, 264 Nephropyosis, 264 Nephrorrhaphy, 271

Nephroscope, 271 Nephrosis, 263 Nephrostomy, 271 Nephrotic syndrome, 263 Nerve conduction studies, 111 Nerve deafness, 336 impulse, 98 Nerves, 285, 287 pathology of, 303 tissue of, 38 treatment of, 305 Nervous system, 29 abbreviations, 309 autonomic, 296 central, 290-295 diagnostic procedures of, 304 functions of, 288 medical specialties related to, 296-297 pathology of, 297-304 peripheral, 295-296 structures of, 287-290 treatment of, 304-305 Neuritis, 5 Neurohormones, 382 Neurologist, 102, 296 Neuromuscular, 98 blocker, 111 blocking agent, 111 Neurons, 288 parts of, 288-290 types of, and functions of, 288 Neuropathy, 267 Neuroplasty, 5, 305 Neurorrhaphy, 305 Neurosurgeon, 297 Neurotomy, 305 Neurotransmitters, 289 examples/functions of, 289 Neutrophils, 135 Nevi, 363 Night blindness, 330 sweats, 356 NIHL (Noise-induced hearing loss), 336 Nipple, 414 Nitrogen (N2), 136 Nitroglycerin, 147 Nits, 362 Noctambulism, 302 Nocturia, 268 Nocturnal, 106, 268 Nocturnal enuresis, 268 Nocturnal myoclonus, 106 Nodule, 357 Noise-induced hearing loss (NIHL), 336

Nonalcoholic fatty liver disease (NAFLD), 242 Nonalcoholic steatohepatitis, 242 Nonfunctioning pituitary tumors, 384 Non-Hodgkin's lymphoma, 178 Nonnarcotic analgesics, 459 Non-rebreather mask, 212 Nonsteroidal anti-inflammatory drugs (NSAIDs), 459 Norepinephrine, 289, 381, 391 Nose, 193, 196, 285 treatment of, 210-211 Nosebleed, 204 Nosocomial, 40 Nosocomial infection, 40 Noun, 4 Noun endings, 4 NSAIDs (Nonsteroidal anti-inflammatory drugs), 459 Nuclear imaging, 457 medicine, 440, 457 scans, 457 Nucleus (nuclei), 34 Nulligravida, 424 Nullipara, 424 Nyctalopia, 330 Nystagmus, 329

### 0

OAB (Overactive bladder), 268 Obese, 237 Obesity, 237-238 Objective, 13 Oblique, 101, 454 fracture, 76 projection, 454 Obsessions, 306 Obsessive-compulsive disorder, 306 Obstetrician, 416 Obstetrics, 416 Occipital bone, 63 lobe, 293 Occlusion, 138, 142, 228 Occupational therapy, 111 Ocular, 324 Ocular prosthesis, 332 Olecranon process, 68 Olfactory receptors, 196 Oligomenorrhea, 419 Oligospermia, 411 Oliguria, 268 Oncologist, 163 Oncology, 176 Onychia, 357 Onychitis, 357

Onychocryptosis, 357 Onychomycosis, 357 Onychophagia, 357 Oophorectomy, 420 Oophoritis, 417 O & P, 243 Opaque, 324 Open angle glaucoma, 329 architecture MRI, 455 cholecystectomy, 246 fracture, 76 reduction bone fracture, 81 internal fixation, 82 Open reduction internal fixation (ORIF), 82 Ophthalmia neonatorum, 412 Ophthalmologist, 326 Ophthalmoscope, 445 Ophthalmoscopy, 331 Opportunistic infection, immune response and, 171-172 Optic, 324 disk, 325 nerve, 324, 325 Optometrist, 326 Oral, 442 administration, 460 rehydration therapy, 244 Oral cavity, 226-229 major structures of, 226 treatment of, 244 Oral glucose, 390 Oral glucose tolerance test, 389 Oral hypoglycemics, 389 Oral temperature reading, 442 Oral thrush, 235 Orbit, 65, 322 treatment of, 331-332 Orbitotomy, 331 Orchalgia, 411 Orchidectomy, 411 Orchiectomy, 411 Orchiopexy, 411 Orchitis, 411 Organic disorder, 40 Organ of Corti, 334 Organs, 39 ORIF (Open reduction internal fixation), 82 Orifice, 413 Oropharynx, 197 Orthodontist, 234 Orthopedic surgeon, 71 Orthopedist, 71 Orthostatic, 145 Orthostatic hypotension, 145 Orthotic, 79

Ostealgia, 75 Ostectomy, 81 Osteitis, 75 deformans, 75 fibrosa, 387 Osteoarthritis, 73 Osteochondroma, 76 Osteoclasis, 81 Osteodynia, 75 Osteomalacia, 75 Osteomyelitis, 75 Osteonecrosis, 75 Osteopathic physician, 71 Osteopath, 71 Osteopathy, 71 Osteopenia, 76 Osteoplasty, 81 Osteoporosis, 76 Osteoporotic, 76 Osteoporotic hip fracture, 76 Osteorrhaphy, 81 Osteosarcoma, 177 Osteotomy, 81 Ostitis, 75 Ostomy, 245 Otalgia, 335 OTC (Over-the-counter) drug, 458 Otitis, 335 externa, 335 media, 335 Otolaryngologist, 201 Otolaryngology, 9 Otomycosis, 335 Otoplasty, 337 Otopyorrhea, 335 Otorhinolaryngology, 8 Otorrhagia, 335 Otosclerosis, 335 Otoscope, 337, 445 Outer canthus, 322 Outer ear, 320 pathology of, 335 structures of, 333 treatment procedures for, 337 Ova, 243, 415 Oval window, 334 Ovarian cancer, 417 Ovariectomy, 420 Ovaries, 405, 414-415 pathology of, 417 secretions of, 392-393 treatment of, 420 Ovariorrhexis, 417 Overactive bladder (OAB), 268 Over-the-counter (OTC) drug, 458 Overuse

injuries, 107 tendinitis, 107 tendinosis, 107 Ovulation, 422 pathology of, 417 Ovulatory phase, **416** Oxygen (O2), 136 Oxygenated, 130 Oxytocin, **381**, 384

### Ρ

Pacemaker, 149 Paget's disease, 75 Pain, 443 medications for, 459 rating scale, 443 Painful fat syndrome, 361 Pain-relieving creams, 459 Palate, 226-227 Palatine, 166 Palatine bones, 65 Palatine tonsils, 166 Palatoplasty, 244 Palliative, 459 Palpate, 269 Palpation, 14, 179, 444 Palpitation, 14, 140 Palsy, 303 Pancreas, 224, 232-233, 243, 382, 388-391 Pancreatalgia, 388 Pancreatectomy, 388 Pancreatic, 232 ducts, 232, 233 islets, 378, 382, 388 juices, 232 Pancreatitis, 388 Pandemic, 40 Panic attack, 306 disorders, 306 Panoramic radiograph, 454 Panorex, 454 Papanicolaou test, 419 Papillae, 227 Papilledema, 329 Papilloma, 363 Pap smear, 419 Papule, 358 Paradoxical, 459 reaction, 459 Paralysis, 110 Paranasal sinuses, 196-197 Paraplegia, 110 Paraplegic, 110

Parasite, 175, 243 Parasitic skin infestations, 362 Paraspadias, 267 Parasympathetic nervous system, 296 Parathyroid gland, 378, 381, 382, 387 functions of, 387 pathology of, 387 secretions, 387 treatment of, 387 hormone (PTH), 381, 387 Parathyroidectomy, 387 Parenteral, 245 administration, 460 Paresthesia, 107, 303 Parietal, 33, 198 bones, 63 lobe, 293 pericardium, 126 peritoneum, 33 pleura, 198 Parkinson's disease, 298 Paronychia, 357 Parotid glands, 229 Paroxysmal, 140, 204 atrial tachycardia (PAT), 140 Partial ataxia, 106 hysterectomy, 420 knee replacement, 80 thickness burn, 365 Parturition, 424 Passive immunity, 170 PAT (Paroxysmal atrial tachycardia), 140 Patella, 71 Pathogen, 39, 168, 174 Pathogenic organisms, 174 Pathologic fracture, 76-77 Pathologist, 39 Pathology, 5, 26, 39-41 Patulous, 335 eustachian tube, 335 Peak flow meter, 209 Pectoral, 67 Pectoral girdle, 67 Pectoralis major, 101 Pediatric ear tubes, 337 Pediatrician, 417 Pediatrics, 417 Pediculosis, 362 capitis totalis, 362 corporis, 362 pubis, 362 Pedis, 362 Pelvic cavity, 32

floor hernia, 417 girdle, 70 inflammatory disease (PID), 417 Pelvimetry, 426 Pelvis, 70 Penile, 408 curvature, 409 Penis, 405, 407-408 pathology of, 409 Peptic ulcers, 237 Percussion, 445 Percutaneous, 81, 271 diskectomy, 81 nephrolithotomy, 271 transluminal coronary angioplasty, 147 vertebroplasty, 81 Perforating ulcer, 237 Perforation, 239 Perfusion, 140, 457 Periapical radiographs, 454 Pericardial fluid, 126 Pericardial sac, 126 Pericardiocentesis, 451 Pericarditis, 139 Pericardium, 126 Perimenopause, 416 Perimetrium, 415 Perimetry, 331 Perimeum, 407 Perinatal, 7 Perineum female, 407 male, 407 Periodontal disease, 236 Periodontist, 234 Periodontitis, 236 Periodontium, 227 Periorbital edema, 327 Periosteotomy, 81 Periosteum, 60 Periostitis, 75 Peripheral, 295, 331 arterial occlusive disease, 140 artery disease, 140 nerves, types of, 295 nervous system (PNS), 287, 295-296 neuritis, 303 neuropathy, 303, 391 spinal nerve, 295 vascular disease, 140-141 Peripherally inserted central catheter (PICC), 460 Peristalsis, 233, 262 Peritoneal dialysis, 270-271 Peritoneum, 33, 260 Peritonitis, 34 Permanent dentition, 228

Pernicious anemia, 144 PERRLA (Pupils are Equal, Round, Responsive to Light and Accommodation), 328-329 Persistent generalized lymphadenopathy, 167 vegetative state, 299 Personality disorder, 307 Perspiration, 354 Perspiring, 354 Pertussis, 204 Pessary, 420 PET (Positron emission tomography), 457 Petechiae, 357 Peyer's patches, 167 Peyronie's disease, 409 pH, of urine, 449 Phacoemulsification, 332 Phagocyte, 170 Phagocytosis, 135, 170 Phalanges, 12 feet, 71 hands, 68 Phalanx, 11 Phallic, 408 Pharmacist, 457 Pharmacology, 440, 457-461 abbreviations related to, 461 terminology related to, 458-459 Pharyngitis, 204 Pharyngoplasty, 210 Pharyngotomy, 211 Pharynx, 193, 197, 224, 229 digestive system and, 299, 233 Phenobarbital, 304 Phenylketonuria (PKU), 37 Pheochromocytoma, 392 Phimosis, 409 Phlebitis, 142 Phlebogram, 146 Phlebography, 146 Phlebotomist, 446 Phlebotomy, 446 Phlegm, 209 Phobia, 306 Photocoagulation, 333 Photophobia, 175 Phrenic nerve, 199 Physiatrist, 102 Physical therapy, 111 Physiology, 28, 41 Pia, 291 Pia mater, 291 Pica, 237 PICC (Peripherally inserted central catheter) line, 460-461 PID (Pelvic inflammatory disease), 417 Piles, 241

Pimple, 358 Pinched nerve, 302 Pineal gland, 378, 380, 385 Pinealectomy, 385 Pinealoma, 385 Pinkeye, 327 Pinna, 333 Pitcher's shoulder, 107 Pitocin, 384 Pituitarism, 384 Pituitary adenoma, 384 Pituitary gland, 378, 380, 383 functions of, 384 pathology of, 384-385 secretions of anterior lobe, 384 posterior lobe, 384 treatment of, 385 tumor, 384 Pityriasis versicolor, 362 PKU (Phenylketonuria), 37 Placebo, 459 Placenta, 394, 405, 423 previa, 426 Plantar, 100 fasciitis, 109 flexion, 100 muscular, 99 warts, 358 Plaque, 136, 236, 358 Plasma, 134 B cell, 169 cells, 169 Plasmapheresis, 150 Plastic surgeon, 355 Platelet count, 448 Platelets, 136 Pleura, 198 treatment of, 211-212 Pleural cavity, 198 effusion, 205 space, 198 Pleurectomy, 211 Pleurisy, 204 Pleuritis, 204 Pleurodynia, 204 Plexus, 288 Plural endings, 11 Plural forms, unusual, 11 PMDD (Premenstrual dysphoric disorder), 419 PMS (Premenstrual syndrome), 419 Pneumoconiosis, 206 Pneumocystis carinii pneumonia, 206 Pneumonectomy, 211 Pneumonia, 205

Pneumorrhagia, 205 Pneumothorax, 204 PNS (Peripheral nervous system), 287 Podiatrist, 71 Polio, 302 Poliomyelitis, 5, 302 Polyarteritis, 140 Polyarteritis nodosa, 140 Polycystic kidney disease, 264 ovary syndrome, 417 Polycythemia, 143, 448 Polydipsia, 388 Polymenorrhea, 419 Polymyositis, 105 Polyp, 363 Polyphagia, 388 Polysomnography, 209 Polyuria, 268, 388 Pons, 293 Popliteal, 71 Popliteal aneurysms, 141 Pores, 354 Port-wine stain, 359 laser treatment of, 366 Positive pressure ventilation device, 211 Positron emission tomography (PET), 457 Posterior, 30, 31, 41 cruciate ligament, 71 chamber, 325 lobe, pituitary gland, 384 segment of eyes, 325 Posteroanterior projection, 453 Postexposurem, 173 Postmenstrual phase, 416 Postmortem, 39 Postnatal, 7 Postoperative ileus, 238 Postpartum, 425 Postpartum depression, 425 Post-polio syndrome, 302 Posttraumatic stress disorder (PTSD), 306 Postural drainage, 207 hypotension, 145 Potentiate, 459 Potentiation, 459 Precancerous, 363 Precancerous lesions, 417 Precocious puberty, 392 Prediabetes, 389 Preeclampsia, 426 Pre-ejaculate, 409 Preemie, 426 Prefixes, 1, 3, 7 contrasting and confusing, 7

Pregnancy, 422-425 diagnostic procedures for, 426 pathology of, 425-426 test, 426 treatment of, 426-427 Pregnancy-induced hypertension, 426 Preleukemia, 143 Premature birth, 41 ejaculation, 409 infant, 426 menopause, 419 Premenstrual dysphoric disorder (PMDD), 419 phase, 416 syndrome (PMS), 419 Premolars, 228 Prenatal, 7 Prenatal influences, 40 Prepuce, 408 Presbycusis, 336 Presbyopia, 330 Prescription drug, 458 Pressure sore, 359 ulcer, 359 Previa, 426 Priapism, 410-411 Prickly heat, 356 Primary bone cancer, 76 bronchi, 198 dentition, 228 hyperparathyroidism, 387 lymphedema, 168 Primigravida, 426 Primipara, 424 Process, 61, 288 Proctectomy, 246 Proctologist, 234 Proctopexy, 246 Proctoplasty, 246 Professional palpation of the breast, 179 Profile, 446 Progesterone, 381, 393 Progestin, 420 Prognosis, 13 Prolactin, 384 producing adenoma, 384 Prolactinoma, 384 Prolapse, 139, 246, 264 Proliferation, 180 Pronation, 100 muscular, 99 Prone position, 445

Prophylaxis, 244 Prostate, 14, 258, 409 cancer, 268 gland, 262, 267, 409 diagnostic procedures of, 269-270 specific antigen (PSA), 269 treatment, 273 Prostatectomy, 273 radical, 273 transurethral, 273 Prostatism, 267 Prostatitis, 268 Prostatomegaly, 266 Prosthesis, 79, 332 Prostrate, 14 Protein, 233, 263 Proteinuria, 450 Prothrombin, 134 time, 448 Pro time, 448 Proximal, 30, 31 epiphysis, 61 phalanges, 68 Pruritus, 360 vulvae, 418 PSA (Prostate-specific antigen) test, 269 Pseudophakia, 332 Psoriasis, 361 Psychiatrist, 297 Psychoanalysis, 309 Psychologist, 297 Psychotic disorder, 307 Psychotropic drugs, 308 Pterygium, 328 PTH (Parathyroid hormone), 381 Ptosis, 326 PTSD (Posttraumatic stress disorder), 306 Puberty, 392 Pubic bones, 70 symphysis, 70 Pubis, 70 Pudendum, 413 Puerperium, 425 Pulmonary, 129 arteries, 130 edema, 138, 205 fibrosis, 206 function tests, 209 semilunar valve, 129 veins, 130 Pulmonologist, 201 Pulp, 229 Pulp cavity, 229 Pulse, 134, 442 rate, 134

oximeter, 209, 210 Puncture wound, 359 Pupil, 326 Pupils are Equal, Round, Responsive to Light and Accommodation (PERRLA), 328 Purkinje fibers, 131 Purpura, 357 Purulent, 335, 358 Pustule, 358 Putrefaction, 362 P wave, 131 Pyelitis, 14, 265 Pyelonephritis, 265 Pyeloplasty, 271 Pyelotomy, 271 Pyloric sphincter, 230 Pylorus, 229 Pyoderma, 14, 362 Pyonephrosis, 264 Pyosalpinx, 417 Pyothorax, 205 Pyromania, 307 Pyrosis, 14, 236 Pyuria, 450

### С

QRS complex, 131 Quadrant, 33 Quadriplegia, 110 Quadriplegic, 110 Quickening, 423 Quick-relief, 202

### R

Rabies, 176 Radial keratotomy, 332 Radiation therapy, 180, 274 breast cancer and, 180-181 Radical hysterectomy, 421 mastectomy, 179 prostatectomy, 273 Radiculitis, 302 Radioactive iodine therapy, 387 tracer, 457 Radiograph, 78, 452 Radiographic contrast medium, 451-452 projections/positioning, 452-453 Radiography, 452 dental, 454

Radiologist, 452 Radiology, 452-454 Radiolucent, 451 contrast medium, 451 Radionuclide tracer, 457 Radiopaque, 451 contrast medium, 451 Radiopharmaceuticals, 457 Radius, 67 Rale, 444 Range of motion, 99 exercises, 110 testing, 110 Rapid plasma reagin (RPR) test, 412 Raynaud's phenomenon, 140-141 RBCs (Red blood cells) count, 448 Reabsorbed, 165 Reabsorption, 260, 391 Rebreather mask, 212 Receptors, 288 Recessive gene, 35 Recombinant GH, 385 Rectal, 442 administration, 460 temperature reading, 442 Rectum, 224, 231, 246 Rectus, 102 abdominis, 102 Recumbent, 445 position, 445-446 Red blood cells (RBCs) count, 448 Red bone marrow, 61 Reed-Sternberg cells, 178 Referred pain, 107 Reflexes, 288 Reflex sympathetic dystrophy syndrome, 303 Reflux, 236 Refraction, 326, 331 Refractive disorder, 330 Refractive power, 326 Regimen, 458 Regional anesthesia, 304 Regional ileitis, 239 Regurgitating, 229 Regurgitation, 238 Rehabilitation, 102 Relaxation, muscular, 98 Remission, 13, 303 Renal, 260 calculus, 265 colic, 264 cortex, 260 failure, 263 pelvis, 258, 260, 265 transplant, 271

Repetitive motion disorders, 107 stress disorders, 107 Repress, 172 Reproduction, assisted, 427 Reproductive system, 29 abbreviations, 428 both sexes, terms related to, 407 female diagnostic procedures of, 419 functions of, 413 medical specialties related to, 416-417 pathology of, 417-419 structures of, 413-416 treatment of, 420-422 male diagnostic procedures of, 411 functions of, 407 medical specialties related to, 409 pathology of, 409-411 structures of, 407-409 treatment of, 411 Rescue medicines, asthma treatment, 202 Resectoscope, 273 Respiration, 199, 442-443 Respirator, 212 Respiratory acidosis, 209 failure, 209 patterns, 208 rate, 209, 442 sounds, 444 therapy, 211-212 Respiratory system, 29, 168, 195 abbreviations, 212, 213 diagnostic procedures of, 209-210 functions of, 195 medical specialties related to, 201 pathology of, 201-209 structures of, 195-199 treatment procedures of, 210–212 Rest, Ice, Compression, and Elevation (RICE), 111-112 Restenosis, 147 Restless legs syndrome (RLS), 304 Retina, 320, 324 Retinal detachment, 329 tear, 329 Retinitis pigmentosa, 329 Retinopexy, 333 Retrograde urography, 269 Retroperitoneal, 33, 260 Revision surgery, 80 Reye's syndrome (RS), 298 Rheumatism, 73 Rheumatoid arthritis, 73

Rheumatologist, 102 Rh factor, 136, 426 Rhinophyma, 361, 366 Rhinorrhea, 204 Rh negative, 136, 426 Rhonchus, 444 Rh positive, 136, 426 Rhytidectomy, 367 Rib cage, 66, 196 Ribs, 67 RICE (Rest, Ice, Compression, and Elevation), 111-112 Rickets, 75-76 Rickettsia, 174 Right atrium, 129 Right cerebral hemisphere, 292 Right hypochondriac region, 32 Right iliac region, 33 Right lower quadrant (RLQ), 33 Right lumbar region, 32–33 Right lung, 198 Right lymphatic duct, 165 Right-sided heart failure, 138–139 Right upper quadrant (RUQ), 33 Right ventricle, 129 Ringworm, 362 RLS (Restless legs syndrome), 304 RLQ (Right lower quadrant), 33 Rocky Mountain spotted fever, 174 Rods, 325 Root, 228 canals, 229 hair, 355 nails, 355 Rosacea, 361 Rotation, 100 muscular, 99 Rotator cuff, 100 tendinitis, 107 muscle, 100 Routine urinalysis, 449 RPR (Rapid plasma reagin) test, 412 RS (Reye's syndrome), 298 Rubber band ligation, 246 Rubella, 176 infection, 40 Rubeola virus, 175 Rugae, 227, 229 Runny nose, 204 Ruptured disk, 74 eardrum, 335 rotator cuff, 107 RUQ (Right upper quadrant), 33

### S

SA node, 130 Sacroiliac, 70 Sacrum, 70 SAD (Seasonal affective disorder), 307 Sagittal plane, 28, 455 Saliva, 229 Salivary glands, 229 Salmonella, 240 Salmonellosis, 240 Salpingectomy, 420 Salpingitis, 335, 417 Salpingo-oophorectomy, 420 Sarcoma, 76, 177 Sarcopenia, 105 SARS (Severe acute respiratory syndrome), 205 SC (Snellen chart), 331 Scab, 357 Scabies, 362 Scales, 358 Scapula, 67 Schizophrenia, 308 Sciatica, 303 Scintigram, 457 Sclera, 324 pathology of, 328 Scleritis, 328 Scleroderma, 361 Sclerotherapy, 367 Scoliosis, 75 Scotoma, 331 Scratch test, 170 Scrotum, 407 Seasonal affective disorder (SAD), 307 Sebaceous cyst, 356 glands, 350, 352, 354 pathology of, 355-356 Seborrhea, 356 Seborrheic dermatitis, 356 keratosis, 356 Sebum, 352, 354 Secondary aldosteronism, 391 bone cancer, 76 circulatory system, 165 hyperparathyroidism, 387 hypertension, 145 lymphedema, 168 Second cranial nerve, 324 Second degree burn, 365 Second number, Snellen chart, 331 Secretion, 38

Sedation, 304 Sedative, 304 Sed rate, 448 Seizure, 303 Seizure disorder, 303 Semen, 409 Semicircular canals, 334 Semilunar, 129 Semimembranosus, 102 Seminal vesicles, 408-409 Seminiferous tubules, 407 Semitendinosus, 102 Sensorineural conduction, 334 hearing loss, 336 Sensory nerve endings, 353 nerve fibers, 295 neurons, 288 organs and receptors, 285 Sentinel node, 179 Sentinel-node biopsy, 179 Septicemia, 143 Septic shock, 175 Septoplasty, 211 Septum, 127, 196 Serotonin, 290 Serous, 241 Serous otitis media, 335 Serum, 134 bilirubin test, 448 hepatitis, 241 Severe acute respiratory syndrome (SARS), 205 Sex cell, 36 Sexual intercourse, 422 Sexually transmitted diseases (STDs), 39, 412 Shaken baby syndrome, 299 Shin bone, 71, 109 Shingles, 175 Shin splint, 109 Shortness of breath, 207 Short stature, 76 Shoulder blade, 67 girdle, 67 Shunt, 270 Sick building syndrome, 223 Sickle cell anemia, 35, 144 Side effect, 458 Side view, 454 SIDS (Sudden infant death syndrome), 209 Sigmoid colon, 231 Sigmoidoscopy, 243 Sign, 13 Silent infection, CMV, 176

Silicosis, 206 Simple fracture, 76 Sims' position, 446 Single fracture, 76 Single photon emission computed tomography (SPECT), 457 Singular endings, 11 Singultus, 106 Sinoatrial node, 130 Sinuses, 193, 196 Sinusitis, 204 Skeletal muscles, 97 disorders, 102 muscle relaxant, 111 Skeletal system, 29, 60 abbreviations related to, 82, 83 diagnostic procedures of, 78 functions of, 61 medical specialties related to, 71 pathology of, 71-77 structures of bone, 60-61 joints, 61-62 skeleton, 63-71 treatment procedures of, 78-82 Skeleton, 63-71 anterior view, 64 posterior view, 64 Skin, 285, 350 burns, 363 classification, 365 cancer, 363 conditions, 361-362 cosmetic procedures, 366-367 functions of, 352 glands and associated structures of, 354 graft, 366 growths, 362-363 immune system and, 168 infections bacterial, 362 fungal, 362 parasitic, 362 lesions through, 358-359 pigmentation, 357 structures of, 352-354 surface lesions of, 358 tags, 363 treatment of, by laser, 366 Skull, 63 anterior view of, 66 bones of, 63 lateral view of, 65 Sleep apnea study, 209, 212 apnea syndromes, 207

deprivation, 302 disorders, 301-302 hyperhidrosis, 356 Sleepwalking, 302 Slipped disk, 74 Slit-lamp ophthalmoscopy, 331 Small intestine, 224, 230, 234 Smoke inhalation, 209 Smooth muscles, 97-98 disorders, 105 Snellen chart (SC), 331 Snoring, 207 Soft palate, 220, 227 spot, 61 tissue sarcomas, 177 Somatic cell, 35 mutation, 37 Somatic nerve fibers, 295 Somatic stem cell, 35 Somatoform disorders, 308 Somatotropic hormone, 384 Somnambulism, 302 Sonogram, 456 Sonographer, 456 Sore throat, 175, 204 Spasm, 106 Spasmodic, 106 Spasmodic torticollis, 106 Spastic colon, 238 Spasticity, 303 Special senses, 29 abbreviations for, 339 Specific gravity, 449 SPECT (Single photon emission computed tomography), 457 Speculum, 243, 445 Speech audiometry, 336 Spelling, 10 accuracy, 11 unfamiliar terms, 10 Sperm, 409 analysis, 411 count, 411 Spermatic cord, 407 Spermatocele, 411 Spermatogenesis, 409 Spermatozoa, 409 Sphenoid bone, 65 sinuses, 197 Sphincter, 102, 222, 262 Sphygmomanometer, 443 Spider veins, 367 Spina, 77 Spina bifida, 74

Spinal anesthesia, 304 cavity, 31 column, 69 anterior view of, 69 pathology of, 72-74 cord, 285, 294 injuries, 109-110, 302 pathology of, 302-303 fluid, 291 fusion, 81 nerves, 295-296 osteoarthritis, 73 tap, 304 Spine, curvatures of, 74-75 Spiral fracture, 77 Spirochetes, 174 Spirometer, 209 Spleen, 161, 163, 167 Splenomegaly, 168 Splenorrhagia, 168 Spondylitis, 73 Spondylolisthesis, 74 Spondylosis, 74 Spongy bone, 60 Spontaneous abortion, 425 Spoon nail, 356 Sports injuries, 109 Sports medicine physician, 102 Sprain, 109 Sputum, 209 cytology, 207 Squamous, 352 cell carcinoma, 363 epithelial tissue, 352 Stabilization, bone fracture and, 81 Staging, tumors, 177 Stapedectomy, 337 Stapes, 333 Staph aureus, 174 Staphylococci, 174 Staphylococcus aureus, 174 Stat, 446 Statins, 144 STDs (Sexually transmitted diseases), 39, 412 Steatosis, 242 Stein-Leventhal syndrome, 417 Stem cells, 34 transplant, 78 Stenosis, 139-140 aortic valve, 139-140 Stent, 147 Sterilization, 411 Sternocleidomastoid muscle, 101 Sternum, 67 Steroid, 382

Stethoscope, 445 Stillbirth, 426 Stimulants, 309 Stimulate, 172 Stimulus, 288 Stirrup, 333 Stoma, 211, 245 Stomach, 224, 229, 233-234, 237 bariatric surgery, 245 pathology of, 237 structures of, 230 treatment of, 244 Stomach ache, 5 Stomatomycosis, 235 Stomatoplasty, 244 Stomatorrhagia, 235 Stones, 265 kidney, 264 removal of, 271 urinary, types/locations of, 265 Stools, 234 Stool samples, 243 Strabismus, 330 treatment of, 332 Strain, 109 Strangulated hernia, 240 Strangulating obstruction, 239 Strawberry hemangioma, 359 Strep throat, 175 Streptococci, 174–175 Stress fracture, 77, 107 incontinence, 268 tests, 144, 146 Striated muscles, 98 Stricture, 263 Stridor, 444 Stroke, 300 hemorrhagic, 301, 302 ischemic, 301 Stupor, 299 Stye, 327 Subarachnoid space, 291 Subconjunctival hemorrhage, 327 Subcostal, 8 **Subcutaneous** injection, 460 layer, 353-354 Subdural hematoma, 299 Subdural space, 291 Subjective, 13 Sublingual, 227 administration, 460 glands, 229 surface, 227 Subluxation, 73

Subtotal hysterectomy, 420 Subungual hematoma, 357 Submandibular glands, 229 Substance abuse, 308 Suction-assisted lipectomy, 367 Sudden cardiac death, 140 Sudden infant death syndrome (SIDS), 209 Sudoriferous glands, 352, 354 Suffixes, 1, 3, 4-8 Suffocation, 208 Sunburn, 361 Sun protection factor, 365 Sunscreen, 365 Superbugs, 175 Superficial burn, 365 Superficial veins, 132 Superior, 30 vena cava, 133 Supination, 14, 100 muscular, 99 Supine position, 446 Supplemental oxygen, 212 Suppositories, 460 Suppuration, 14, 264 Supracostal, 8 Suprapubic catheterization, 273 Suprarenals, 391 Surface lesions, 357-358 Surfactant, 198 Surgery, breast cancer, 179 Surgical ankylosis, 79 Surgical biopsy, 179 Suture, 61 Surgical menopause, 420, 421 Swallowing mechanisms, 197 Swayback, 75 Sweat, 354 glands, 350, 352, 354 pathology of, 356 Sweating, 354 Swimmer's ear, 335 Swollen glands, 167 Sympathetic nervous system, 296 Symphyses, 62 Symptom, 13 Synapses, 289 Syncope, 299 Syndrome, 13 Synechia, 328 Synovectomy, 79 Synovial capsule, 62 fluid, 58, 62 joints, 62-63 structures of, 62 membrane, 58, 62

sarcoma, 177 Synovitis, 73 Synthetic immunoglobulins, 172–173 interferon, 173 thyroid hormones, 387 Syphilis, 412 Systemic circulation, 130 reaction, 170 Systole, 134 Systolic, 134, 443 Systolic pressure, 134, **444** 

## ٦

Tachycardia, 140 Tachypnea, 207 Tailbone, 70 Talipes, 76 Talus, 71 Targeted therapy, breast cancer and, 181 Tarsal plate, 322 Tarsals, 71 Tarsorrhaphy, 332 Tarsus, 322 Tartar, 236 Taste buds, 227 Tattoos, laser treatment of, 366 Tay-Sachs disease, 37 T cells, 169 Tear apparatus, 323 Tears, 323 Tear sac, 323 Teeth baby, 228 structures/tissues of, 228 terms related to, 228 Teletherapy, 180 Temperature, 442 Temporal bones, 65 lobe, 293 Temporomandibular disorders (TMD), 236 Temporomandibular joint (TMJ), 66, 228 Tenalgia, 102 Tendinitis, 102 Tendinoplasty, 112 Tendolysis, 112 Tendonitis, 102 Tendons, 63, 94, 96, 112 Tendotomy, 112 Tenectomy, 112 Tennis elbow, 108 Tennis shoulder, 107

Tenodesis, 112 Tenodynia, 102 Tenolysis, 112 Tenonectomy, 112 Tenonitis, 102 Tenontitis, 102 Tenoplasty, 112 Tenorrhaphy, 112 Tenotomy, 112 TENS (Transcutaneous electronic nerve stimulation), 459 Terminal end fibers, 289 Testes, 405, 407 Testicles, 405, 407 pathology of, 409-411 secretions of, 392 Testicular cancer, 411 pain, 411 self-examination, 411 torsion, 411 Testitis, 411 Testosterone, 381, 392 Tetanus, 174, 298 Tetany, 387 Tetracyclines, 176 Thalamotomy, 305 Thalamus, 292, 293 Thalassemia, 144 Thallium stress test, 146 Therapeutic abortion, 425 ultrasound, 111 Thigh bone, 70 Third-degree burn, 365 Thoracentesis, 211 Thoracic, 69 cavity, 31, 66-67, 196 duct, 165 vertebrae, 69 Thoracoscope, 211 Thoracostomy, 211 Thoracotomy, 211 Thorax, 31 regions, 32-33 treatment of, 211-212 3D/4D ultrasound, 456 3-day measles, 176 Throat, 197, 226 treatment of, 210-211 Thrombocytes, 136 Thrombocytopenia, 143, 263, 448 Thrombocytosis, 143, 448 Thrombolytic, 147 Thrombosis, 142 Thrombotic, 142 Thrombotic occlusion, 142

Thrombus, 142 Thrush, 175 Thymectomy, 388 Thymitis, 388 Thymosin, 169, 381, 388 Thymus, 161, 163, 166–167, 378, 382, 387–388 Thyroid cartilage, 197 gland, 378, 380, 381 functions of, 385-386 pathology of, 386 secretions of, 386 treatment of, 386-387 scans, 387, 457 storm, 386 Thyroid-stimulating hormone (TSH), 381, 384, 386 assay, 448 Thyromegaly, 386 Thyrotoxic crisis, 386 Thyrotoxicosis, 386 Thyroxine, 386 TIA (Transient ischemic attack), 301 Tibia, 71 Tic, 106 Tinea, 362 capitis, 362 corporis, 362 cruris, 362 pedis, 175, 362 versicolor, 362 Tinnitus, 335-336 Tissue, 26, 37 bone, 60 fluid, 165 formation, pathology of, 38 plasminogen activator, 147 removal, 366 types of, 37-38 waste removal from, 163 T lymphocytes, 169 TMD (Temporomandibular disorders), 236 TMJ (Temporomandibular joint), 66, 228 Toenails, structures of, 355 Toes, 71 Tomotherapy, 454 Tongue, 227, 285 Tonometry, 331 Tonsillectomy, 4, 168 Tonsillitis, 4, 168 Tonsils, 161, 163, 166, 196 Tonus, 105-106 Tooth decay, 236 Topical administration, 460 anesthesia, 304 application, 460

Torn tendon, 108 Torsion, 411 of testis, 411 Torticollis, 106 Total cholesterol, 144 hemoglobin test, 448 hip arthroplasty, 80 hip replacement, 80 hysterectomy, 420 knee arthroplasty, 80 knee replacement, 80 pancreatectomy, 388 parenteral nutrition, 244-245 Toxemia of pregnancy, 426 Toxic shock syndrome, 174 Toxins, 168 Toxoplasmosis, 175 Trabecular meshwork, 325 Trachea, 193, 198 treatment of, 211 Tracheoplasty, 211 Tracheorrhagia, 204 Tracheostomy, 211 Tracheotomy, 211 Tract, nerve, 288 Traction, bone fracture and, 82 Tranquilizers, 308 Transcutaneous, 459 Transcutaneous electronic nerve stimulation (TENS), 459 Transdermal medications, 460 Transesophageal echocardiography, 456 Transfusion reaction, 143 Transient, 301 Transient ischemic attack (TIA), 301 Transmission, 39 Transurethral prostatectomy (TURP), 273 Transverse, 102, 230 abdominis, 102 colon, 230 fracture, 77 plane, 28, 455 Trauma, 14 Traumatic brain injury, 299 Trench mouth, 235 Treponema pallidum, 412 Triage, 14 Triceps, 102 brachii, 102 Trich, 412 Trichomoniasis, 412 Trichotillomania, 307 Tricuspid, 129 Tricuspid valve, 128, 129 Trifocals, 332 Trigeminal neuralgia, 303

Trigger points, 107 Triglycerides, 144 Trigone, 262 Trigonotis, 266 Triiodothyronine, 386 Trimesters, 423 Trismus, 235 True ribs, 67 TSH (Thyroid-stimulating hormone), 381, 384 assay, 448 Tubal ligation, 420 Tuberculin skin testing, 209-210 tine test, 210 Tuberculosis, 205 Tubule, 260 Tumors, 176-177 benign, 176 bone, 76 brain, 299-300 malignant, 177 Turbid, 450 TURP (Transurethral prostatectomy), 273 T wave, 131 Twins, 423 Tympanic membrane, 333 Tympanocentesis, 451 Tympanogram, 337 Tympanometry, 337 Tympanoplasty, 337 Tympanostomy, 337 tubes, 337 Type 1 diabetes, 389 Type 2 diabetes, 389 Typhoid fever, 240

### U

Ulcer, 237, 359 Ulcerative colitis, 239 Ulna, 67 Ultrasonic bone density testing, 78 diagnostic procedures, 145 Ultrasonography, 456 Ultrasound, 179, 419, 456 Ultraviolet (UV), 353 Umbilical, 41 cord, 423 region, 33 Umbilicus, 33 Unconscious, 299 Underactive thyroid, 386 Undescended testicle, 410 Unguis, 355

Unstriated muscles, 98 Upper extremities, 63 eyelid, 322 GI tract, 219, 226 series, 243 jaw, 228 respiratory tract, 195 diseases, 202-203 Urea, 260, 448 Uremia, 263 Uremic poisoning, 263 Ureteral orifices, 262 Ureterectasis, 265 Ureterectomy, 272 Ureterolith, 265 Ureteroplasty, 272 Ureterorrhagia, 265 Ureterorrhaphy, 272 Ureters, 258, 262 pathology of, 265 treatment of, 272 Urethra, 258, 261-262 female, 262 male, 262, 409 pathology of, 267 treatment of, 273 Urethral catheterization, 273 meatus, 262, 413 openings, abnormal, 267 Urethritis, 265, 412 Urethropexy, 273 Urethrorrhagia, 267 Urethrorrhea, 267 Urethrostenosis, 267 Urethrostomy, 273 Urethrotomy, 273 Urge incontinence, 268 Uric acid, 73 Urinalysis, 268, 449-450 Urinary bladder, 258, 262 neurogenic, 266 pathology of, 265-266 treatment of, 272-273 catheterization, types of, 273 hesitancy, 268 incontinence, 268 meatus, 262 retention, 268 sphincters, 262 stones types and locations of, 265 tract, 260

infections, 265 Urinary system, 29 abbreviations, 274 diagnostic procedures of, 268-269 functions of, 260 medical specialties related to, 262-263 pathology of, 263-268 structures of, 260-262 treatments of, 270-274 Urinate, 262 Urination, 262 pathology of, 268 Urine, 258, 260 culture and sensitivity, 450 excretion of, 262 pH values of, 449 Urochrome, 260 Urologist, 262, 409 Urticaria, 361 Uterine cancer, 417 fibroid, 417 involution, 425 prolapse, 417 tubes, 415 Uterus, 405, 415 pathology of, 417 treatment of, 420 UV (Ultraviolet), 353 Uveal tract, 325 Uvula, 227

### V

Vaccine, 170 Vaccination, 170 Vagina, 405, 416 pathology of, 418 treatment of, 420 Vaginal candidiasis, 418 hysterectomy, 420 orifice, 413 thrush, 418 Vaginal Birth After a Cesarean (VBAC), 426 Vaginitis, 418 Vaginofixation, 420 Valves, heart, 127-129, 138 Valvoplasty, 149 Valvular prolapse, 139 Valvular stenosis, 139 Valvulitis, 139 Valvuloplasty, 149 Varicella, 176 Varicella-zoster virus (VZV), 176

Varicocele, 411 Varicocelectomy, 411 Varicose veins, 142, 411 Vascular, 133 Vascular surgeon, 136 Vasculitis, 140 Vas deferens, 407, 408 Vasectomy, 411 reversal, 411 Vasoconstrictor, 147, 392 Vasodilator, 147 Vasovasostomy, 411 Vastus lateralis, 101 medialis, 101 VATS (Video-assisted thoracic surgery), 211 VBAC (Vaginal Birth After a Cesarean), 426 VD (Venereal diseases), 412 VDRL (Venereal Disease Research Laboratory), 412 Vector, 40 Vector-borne transmission, 40 Veins, 124, 131, 132-133, 141-142 coronary, 127 pathology of, 141-142 Venae cavae, 133 Venereal Disease Research Laboratory (VDRL), 412 Venereal diseases (VD), 10, 412 Venipuncture, 446 Venography, 146 Venous circulation, 133 insufficiency, 141-142 Ventilator, 212 Ventral, 30, 41 cavity, 31-32 surface, 31 Ventricles, 127 Ventricular, 127 fibrillation, 140 Venules, 132 Vermiform appendix, 167, 230 Vernix, 425 Verrucae, 358 Versicolor, 362 Vertebrae structures of, 69 types of, 69 Vertebral, 69 column, 69 crush fracture, 76 foramen, 69 Vertical planes, 28 Vertigo, 335 Vesicle, 358 Vesicovaginal fistula, 266 V fib, 140

Viable, 423 Video-assisted thoracic surgery (VATS), 211 Villi, 163 Viral, 15 hepatitis, 241 infections, 175-176 pneumonia, 206 Virile, 15, 392 Virtual colonoscopy, 243 Viruses, 175-176 Visceral, 33, 198 muscles, 98 pericardium, 126 peritoneum, 33 pleura, 198 Vision diagnostic procedures of, 331 pathology of, 326-331 treatment of, 331-333 Visual acuity, 326 field test, 331 Vital signs, 442-443 Vitamins, 233 Vitiligo, 357 Vitrectomy, 332 Vitreous detachment, 329 floaters, 329 gel, 325 humor, 325 Vocal cords, 197 Voice box, 197 disorders of, 204 Voiding, 262 cystourethrography, 269 Voluntary muscles, 97 Volvulus, 239 Vomer bone, 66 Vomiting, 238 Vowels, combining, 5 rules for, 5 V tach, 140 Vulgaris, 355 Vulva, 413 Vulvitis, 418 Vulvodynia, 418 VZV (Varicella-zoster virus), 176

### W

Walking pneumonia, 206 Walleye, 330 Warfarin, 147 Warning aura, 298 Warts, 358 Waterborne transmission, 39 WBCs (White blood cells), 135, 448 Wear-and-tear arthritis, 73 Welt, 358 Western blot test, 172 West Nile virus, 176, 563 Wet type macular degeneration, 329 Wheal, 358 Wheezing, 201, 444 White blood cells (WBCs), 135 count, 448 differential, 448 White matter, 290, 324 White of the eye, 324 Whooping cough, 204 Wilms tumor, 265 Windpipe, 198 Withdrawal, 308 Womb, 415 Word parts, 1, 3 determining meanings on the basis of, 8 sound-alike terms and, 11-15 roots, 1, 3 indicating color, 4 Wrists, 68 Wryneck, 106

### Х

Xeroderma, 362 Xerophthalmia, 327 Xerosis, 362 Xerostomia, 235 Xiphoid process, 67 X-rays, 78, 452, 453

Yeast, 175 infection, 175, 418 Yellow bone marrow, 61

### Ζ

Zygomatic bones, 65 Zygote, 422 This page intentionally left blank

#### License Agreement for Delmar Cengage Learning

**IMPORTANT! READ CAREFULLY:** This End User License Agreement ("Agreement") sets forth the conditions by which Delmar Learning will make electronic access to the Delmar Learning-owned licensed content and associated media, software, documentation, printed materials, and electronic documentation contained in this package and/or made available to you via this product (the "Licensed Content"), available to you (the "End User"). BY CLICKING THE "I ACCEPT" BUTTON AND/OR OPENING THIS PACKAGE, YOU ACKNOWLEDGE THAT YOU HAVE READ ALL OF THE TERMS AND CONDITIONS, AND THAT YOU AGREE TO BE BOUND BY ITS TERMS, CONDITIONS, AND ALL APPLICABLE LAWS AND REGULATIONS GOVERNING THE USE OF THE LICENSED CONTENT.

#### 1.0 SCOPE OF LICENSE

- 1.1 <u>Licensed Content</u>. The Licensed Content may contain portions of modifiable content ("Modifiable Content") and content which may not be modified or otherwise altered by the End User ("Non-Modifiable Content"). For purposes of this Agreement, Modifiable Content and Non-Modifiable Content may be collectively referred to herein as the "Licensed Content." All Licensed Content shall be considered Non-Modifiable Content, unless such Licensed Content is presented to the End User in a modifiable format and it is clearly indicated that modification of the Licensed Content is permitted.
- 1.2 Subject to the End User's compliance with the terms and conditions of this Agreement, Delmar Learning hereby grants the End User, a nontransferable, nonexclusive, limited right to access and view a single copy of the Licensed Content on a single personal computer system for noncommercial, internal, personal use only. The End User shall not (i) reproduce, copy, modify (except in the case of Modifiable Content), distribute, display, transfer, sublicense, prepare derivative work(s) based on, sell, exchange, barter or transfer, rent, lease, loan, resell, or in any other manner exploit the Licensed Content; (ii) remove, obscure, or alter any notice of Delmar Learning's intellectual property rights present on or in the Licensed Content, including, but not limited to, copyright, trademark, and/or patent notices; or (iii) disassemble, decompile, translate, reverse engineer, or otherwise reduce the Licensed Content.

#### 2.0 TERMINATION

2.1 Delmar Learning may at any time (without prejudice to its other rights or remedies) immediately terminate this Agreement and/or suspend access to some or all of the Licensed Content, in the event that the End User does not comply with any of the terms and conditions of this Agreement. In the event of such termination by Delmar Learning, the End User shall immediately return any and all copies of the Licensed Content to Delmar Learning.

#### **3.0 PROPRIETARY RIGHTS**

- 3.1 The End User acknowledges that Delmar Learning owns all rights, title and interest, including, but not limited to all copyright rights therein, in and to the Licensed Content, and that the End User shall not take any action inconsistent with such ownership. The Licensed Content is protected by U.S., Canadian and other applicable copyright laws and by international treaties, including the Berne Convention and the Universal Copyright Convention. Nothing contained in this Agreement shall be construed as granting the End User any ownership rights in or to the Licensed Content.
- 3.2 Delmar Learning reserves the right at any time to withdraw from the Licensed Content any item or part of an item for which it no longer retains the right to publish, or which it has reasonable grounds to believe infringes copyright or is defamatory, unlawful, or otherwise objectionable.

#### 4.0 PROTECTION AND SECURITY

4.1 The End User shall use its best efforts and take all reasonable steps to safeguard its copy of the Licensed Content to ensure that no unauthorized reproduction, publication, disclosure, modification, or distribution of the Licensed Content, in whole or in part, is made. To the extent that the End User becomes aware of any such unauthorized use of the Licensed Content, the End User shall immediately notify Delmar Learning. Notification of such violations may be made by sending an e-mail to delmar.help@cengage.com.

#### 5.0 MISUSE OF THE LICENSED PRODUCT

5.1 In the event that the End User uses the Licensed Content in violation of this Agreement, Delmar Learning shall have the option of electing liquidated damages, which shall include all profits generated by the

End User's use of the Licensed Content plus interest computed at the maximum rate permitted by law and all legal fees and other expenses incurred by Delmar Learning in enforcing its rights, plus penalties.

#### 6.0 FEDERAL GOVERNMENT CLIENTS

6.1 Except as expressly authorized by Delmar Learning, Federal Government clients obtain only the rights specified in this Agreement and no other rights. The Government acknowledges that (i) all software and related documentation incorporated in the Licensed Content is existing commercial computer software within the meaning of FAR 27.405(b)(2); and (ii) all other data delivered in whatever form, is limited rights data within the meaning of FAR 27.401. The restrictions in this section are acceptable as consistent with the Government's need for software and other data under this Agreement.

#### 7.0 DISCLAIMER OF WARRANTIES AND LIABILITIES

7.1 Although Delmar Learning believes the Licensed Content to be reliable, Delmar Learning does not guarantee or warrant (i) any information or materials contained in or produced by the Licensed Content, (ii) the accuracy, completeness or reliability of the Licensed Content, or (iii) that the Licensed Content is free from errors or other material defects. THE LICENSED PRODUCT IS PROVIDED "AS IS," WITHOUT ANY WARRANTY OF ANY KIND AND DELMAR LEARNING DISCLAIMS ANY AND ALL WARRANTIES, EXPRESSED OR IMPLIED, INCLUDING, WITHOUT LIMITATION, WARRANTIES OF MERCHANTABILITY OR FITNESS FOR A PARTICULAR PURPOSE. IN NO EVENT SHALL DELMAR LEARNING BE LIABLE FOR: INDIRECT, SPECIAL, PUNITIVE OR CONSEQUENTIAL DAMAGES INCLUDING FOR LOST PROFITS, LOST DATA, OR OTHERWISE. IN NO EVENT SHALL DELMAR LEARNING'S AGGREGATE LIABILITY HEREUNDER, WHETHER ARISING IN CONTRACT, TORT, STRICT LIABILITY OR OTHERWISE, EXCEED THE AMOUNT OF FEES PAID BY THE END USER HEREUNDER FOR THE LICENSE OF THE LICENSED CONTENT.

#### 8.0 GENERAL

- 8.1 <u>Entire Agreement</u>. This Agreement shall constitute the entire Agreement between the Parties and supercedes all prior Agreements and understandings oral or written relating to the subject matter hereof.
- 8.2 <u>Enhancements/Modifications of Licensed Content</u>. From time to time, and in Delmar Learning's sole discretion, Delmar Learning may advise the End User of updates, upgrades, enhancements and/or improvements to the Licensed Content, and may permit the End User to access and use, subject to the terms and conditions of this Agreement, such modifications, upon payment of prices as may be established by Delmar Learning.
- 8.3 <u>No Export</u>. The End User shall use the Licensed Content solely in the United States and shall not transfer or export, directly or indirectly, the Licensed Content outside the United States.
- 8.4 <u>Severability</u>. If any provision of this Agreement is invalid, illegal, or unenforceable under any applicable statute or rule of law, the provision shall be deemed omitted to the extent that it is invalid, illegal, or unenforceable. In such a case, the remainder of the Agreement shall be construed in a manner as to give greatest effect to the original intention of the parties hereto.
- 8.5 <u>Waiver</u>. The waiver of any right or failure of either party to exercise in any respect any right provided in this Agreement in any instance shall not be deemed to be a waiver of such right in the future or a waiver of any other right under this Agreement.
- 8.6 <u>Choice of Law/Venue</u>. This Agreement shall be interpreted, construed, and governed by and in accordance with the laws of the State of New York, applicable to contracts executed and to be wholly preformed therein, without regard to its principles governing conflicts of law. Each party agrees that any proceeding arising out of or relating to this Agreement or the breach or threatened breach of this Agreement may be commenced and prosecuted in a court in the State and County of New York. Each party consents and submits to the nonexclusive personal jurisdiction of any court in the State and County of New York in respect of any such proceeding.
- 8.7 <u>Acknowledgment</u>. By opening this package and/or by accessing the Licensed Content on this Web site, THE END USER ACKNOWLEDGES THAT IT HAS READ THIS AGREEMENT, UNDERSTANDS IT, AND AGREES TO BE BOUND BY ITS TERMS AND CONDITIONS. IF YOU DO NOT ACCEPT THESE TERMS AND CONDITIONS, YOU MUST NOT ACCESS THE LICENSED CONTENT AND RETURN THE LICENSED PRODUCT TO DELMAR LEARNING (WITHIN 30 CALENDAR DAYS OF THE END USER'S PURCHASE) WITH PROOF OF PAYMENT ACCEPTABLE TO DELMAR LEARNING, FOR A CREDIT OR A REFUND. Should the End User have any questions/comments regarding this Agreement, please contact Delmar Learning at delmar.help@cengage.com.

# **FLASH CARDS**

#### **INSTRUCTIONS**

- Carefully remove the flash card pages from the textbook and separate them to create 160 flash cards.
- There are three types of cards: prefixes (such as a- and hyper-), suffixes (such as -graphy and -rrhagia), and word roots/combining forms (such as gastr/o and arthr/o). For the prefixes and suffixes, the type of word part is listed on the front on each card. The definition is on the back.
- The word root/combining form cards are arranged by body systems. This allows you to sort out the cards you want to study based on where you are in the book. Use the "general" cards as they apply throughout your course.
- Use the flash cards to memorize word parts, to test yourself, and to serve as a periodic review.
- By putting cards together, you can create terms just as you did in the challenge word building exercises.

### WORD PART GAMES

Here are games you can play with one or more partners to help you learn word parts using your flash cards.

#### **The Review Game**

**Word Parts Up:** Shuffle the deck of flash cards. Put the pile, word parts up, in the center of the desk. Take turns

choosing a card from anywhere in the deck and giving the definition of the word part shown. If you get it right, you get to keep it. If you miss, it goes into the discard pile. When the draw pile is gone, whoever has the largest pile wins.

**Definitions Up:** Shuffle the deck of flash cards and place them with the definition side up. Play the review game the same way.

#### The Create-a-Word Game

Shuffle the deck and deal each person 14 cards, word parts up. Place the remaining draw pile in the center of the desk, word parts down.

Each player should try to create as many legitimate medical words as possible using the cards he or she has been dealt, then take turns discarding one card (word part up, in the discard pile) and taking one. When it is your turn to discard a card, you may choose either the card the previous player discarded, or a "mystery card" from the draw pile. Continue working on words until all the cards in the draw pile have been taken.

To score, each player must define every word created correctly. If the definition is correct, the player receives one point for each card used. If it is incorrect, two points are deducted for each card in that word. Cards left unused each count as one point off. Whoever has the highest number of points wins. Note: Use your medical dictionary if there is any doubt that a word is legitimate! prefix

prefix

prefix

## A-, AN-END-, ENDO-

prefix

**ANTE-**

**ANTI-**

**BRADY-**

DYS-

prefix

prefix

prefix

**HYPO-**

**INTER-**

**HEMI-**

**HYPER-**

prefix

prefix

prefix

within, in, inside

without, away from, negative, not

half

before, toward

excessive, increased

against, counter

deficient, decreased

slow

between, among

bad, difficult, painful

prefix

prefix

INTRA- POST-

prefix prefix NEO- PRE-

prefix prefix

PER- SUB-

prefix prefix

SUPER-, SUPRA-

prefix

POLY-

prefix

**PERI-**

TACHY-

after

within, inside

before

new, strange

below

excessive, through

above, excessive

surrounding, around

fast, rapid

many

suffix

suffix

suffix



	suffix	
-ALGIA		-DESIS

suff	ïx	suffix





suffix

suffix

-ECTASIS

suffix



-CELE



cell

pertaining to, relating to

surgical fixation of bone or joint, to bind, tie together

pain, suffering

surgical removal

pertaining to

stretching, enlargement

hernia, tumor, swelling

blood, blood condition

surgical puncture to remove fluid

suffix

suffix

suffix

-ESTHESIA -ITIS

suffix

# -GRAM, -GRAPH

suffix

-GRAPHY

suffix

-IA

suffix

-IC

-NECROSIS

suffix

-MEGALY

suffix

-MALACIA

-LYSIS

suffix

inflammation

sensation, feeling

breakdown, separation, setting free, destruction, loosening

a picture or record

abnormal softening

the process of recording a picture or record

enlargement

state or condition

tissue death

pertaining to

suffix

suffix



-OSTOMY

-PLASTY

surgical incision

disease, suffering, feeling, emotion

the science or study of

stopping

tumor

surgical fixation, to put in place

abnormal condition

surgical creation of an opening

surgical repair

#### specialist

suffix

suffix

suffix

suffix

-PLEGIA	-RRHEA

<b></b>	
SUTTIX	

# -PNEA

suffix

-PTOSIS

## -SCLEROSIS

-RRHEXIS

suffix

-RRHAGIA, -RRHAGE

suffix

## -RRHAPHY

-SCOPY

suffix

-SCOPE

suffix

abnormal flow or discharge

paralysis

rupture

breathing

abnormal hardening

prolapse, drooping forward

instrument for visual examination

bleeding, abnormal excessive fluid discharge

to see, visual examination

to suture

suffix

**Cardiovascular System** 



ARTER/O, ARTERI/O

suffix

-TRIPSY

Cardiovascular System

ATHER/O

suffix

-URIA

**Cardiovascular System** 

CARD/O, CARDI/O

Cardiovascular System

ANGI/O

**Cardiovascular System** 

AORT/O

Cardiovascular System

HEM/O, HEMAT/O

**Cardiovascular System** 

PHLEB/O

artery

abnormal narrowing

plaque, fatty substance

to crush

heart

urination, urine

blood, pertaining to the blood pertaining to blood or lymph vessels

**Digestive System** 

### **THROMB/O**

Cardiovascular System

**VEN/O** 

**Digestive System** 

DUODEN/I, DUODEN/O

**Diagnostic Procedures** 

**Digestive System** 

ECH/O

**ENTER/O** 

**Diagnostic Procedures** 

**Digestive System** 

RADI/O

ESOPHAG/O

**Digestive System** 

**Digestive System** 

CHOLECYST/O

**GASTR/O** 

colon, large intestine

duodenum

vein

clot

small intestine

sound

esophagus

radiation, x-rays

stomach

gallbladder

**Endocrine System** 

**HEPAT/O** 



**Digestive System** 

## SIGMOID/O

ADIP/O

**Endocrine System** 

#### ADREN/O, ADRENAL/O

Endocrine & Reproductive Systems

**Endocrine & Digestive** 

**Systems** 

**GONAD/O** 

General

General

General

**CEPHAL/O** 

**ALBIN/O** 

General

**PANCREAT/O** 

**CERVIC/O** 

thyroid gland

sigmoid colon

liver

white

fat

adrenal glands

head

sex gland

neck, cervix (neck of uterus)

pancreas

General

General

General

CORON/O LAPAR/O

General

General

General

CYAN/O

LEUK/O

General

CYT/O

**ERYTHR/O** 

LIP/O

General

**MELAN/O** 

General

General

HIST/O

MYC/O

abdomen, abdominal wall

coronary, crown

white

blue

fat, lipid

cell

black, dark

red

fungus

tissue

General

Immune System

PATH/O

ONC/O

General

**Integumentary System** 

**CUTANE/O** 

General

PYR/O

PY/O

**Integumentary System** 

DERM/O, DERMAT/O

General

SARC/O

Immune System

**CARCIN/O** 

**Integumentary System** 

HIDR/O

**Integumentary System** 

SEB/O

tumor

disease, suffering, feeling, emotion

skin

pus

skin

fever, fire

sweat

flesh (connective tissue)

sebum

cancerous

**Muscular System** 





**Integumentary System** 

Muscular System

XER/O



Lymphatic System

**Nervous System** 

**ADEN/O** 

**ENCEPHAL/O** 

Lymphatic System

**Nervous System** 

SPLEN/O

**MENING/O** 

**Muscular System** 

**Nervous System** 

FASCI/O

**NEUR/I, NEUR/O** 

tendon, stretch out, extend, strain

muscle

dry

nail

brain

gland

meninges

spleen

nerve, nerve tissue

fascia, fibrous band

**Reproductive Systems** 

COLP/O



**Reproductive Systems** 

**HYSTER/O** 

#### **Reproductive Systems**

#### ORCH/O, ORCHI/O, ORCHID/O

**Reproductive Systems** 

**MEN/O** 

Reproductive Systems & Special Senses

SALPING/O

**Reproductive Systems** 

**Reproductive Systems** 

METR/O, METRI/O

**Reproductive Systems** 

00/0, 0V/I, 0V/0 UTER/O

**Reproductive Systems** 

VAGIN/O

ovary

vagina

testicles, testis, testes

uterus

uterine (fallopian) tube, auditory (eustachian) tube

menstruation, menses

uterus

uterus

vagina

egg

**Respiratory System** 

### BRONCH/O, BRONCHI/O

**Respiratory System** 

# LARYNG/O

**Respiratory System** 

**TRACHE/O** 

**Respiratory System** 

**Skeletal System** 

**PHARYNG/O** 

ANKLY/O

**Respiratory System** 

**Skeletal System** 

PLEUR/O

**ARTHR/O** 

**Respiratory System** 

PNEUM/O, PNEUMON/O **Skeletal System** 



lung

bronchial tube, bronchus

trachea, windpipe

larynx, voice box

crooked, bent, stiff

throat, pharynx

joint

pleura, side of the body

cartilage

lung, air

**Skeletal & Respiratory Systems** 

COST/O

## **THORAC/O**

**Skeletal System** 

**CRANI/O** 

Special Senses & Integumentary System

**KERAT/O** 

Skeletal System & Nervous System

**MYEL/O** 

**Special Senses** 

**MYRING/O** 

**Skeletal System** 

**Special Senses** 

OPTIC/O, OPT/O

**Special Senses** 

OT/O

OSS/E, OSS/I, OST/O, OSTE/O

**Skeletal System** 

SPONDYL/O

chest

horny, hard, cornea

skull

tympanic membrane, eardrum spinal cord, bone marrow

eye, vision

bone

ear, hearing

vertebrae, vertebral column, back bone **Special Senses** 

**Urinary System** 

**RETIN/O** 

**NEPHR/O** 

Special Senses & Integumentary System

**SCLER/O** 

**Urinary System** 

**PYEL/O** 

**Special Senses** 

**Urinary System** 

**TYMPAN/O** 

CYST/O

**REN/O** 

**Urinary System** 

**Urinary System** 

**URETER/O** 

Urinary System & Digestive System

LITH/O

**Urinary System** 

**URETHR/O** 

kidney

retina

renal pelvis, bowl of kidney sclera, white of eye, hard

kidney

tympanic membrane, eardrum

ureter

urinary bladder, cyst, sac of fluid

urethra

stone, calculus